



Impaired Ganglion Cell Function Objectively Assessed by the Photopic Negative Response in Affected and Asymptomatic Members From Brazilian Families With Leber's Hereditary Optic Neuropathy

Gabriel Izan Santos Botelho¹, Solange Rios Salomão¹, Célia Harumi Tengan², Rustum Karanjia^{3,4,5,6}, Felipe Victor Moura², Daniel Martins Rocha¹, Paula Baptista Eliseo da Silva¹, Arthur Gustavo Fernandes¹, Sung Eun Song Watanabe¹, Paula Yuri Sacai¹, Rubens Belfort Jr.^{1,7}, Valerio Carelli⁸, Alfredo Arrigo Sadun^{3,4} and Adriana Berezovsky^{1*}

OPEN ACCESS

Edited by:

Heather E. Moss,
Stanford University, United States

Reviewed by:

Gregory Van Stavem,
Washington University in St. Louis,
United States
Marcela Votruba,
Cardiff University, United Kingdom

*Correspondence:

Adriana Berezovsky
aberezovsky@unifesp.br

Specialty section:

This article was submitted to
Neuro-Ophthalmology,
a section of the journal
Frontiers in Neurology

Received: 10 November 2020

Accepted: 21 December 2020

Published: 18 January 2021

Citation:

Botelho GIS, Salomão SR, Tengan CH, Karanjia R, Moura FV, Rocha DM, Silva PBE, Fernandes AG, Watanabe SES, Sacai PY, Belfort R Jr, Carelli V, Sadun AA and Berezovsky A (2021) Impaired Ganglion Cell Function Objectively Assessed by the Photopic Negative Response in Affected and Asymptomatic Members From Brazilian Families With Leber's Hereditary Optic Neuropathy. *Front. Neurol.* 11:628014. doi: 10.3389/fneur.2020.628014

¹ Departamento de Oftalmologia e Ciências Visuais, Escola Paulista de Medicina, Universidade Federal de São Paulo, São Paulo, Brazil, ² Departamento de Neurologia e Neurocirurgia, Escola Paulista de Medicina, Universidade Federal de São Paulo, São Paulo, Brazil, ³ Doheny Eye Institute, University of California Los Angeles, Los Angeles, CA, United States, ⁴ Department of Ophthalmology, Doheny Eye Center, David Geffen School of Medicine at UCLA, Los Angeles, CA, United States, ⁵ Ottawa Eye Institute, University of Ottawa, Ottawa, ON, Canada, ⁶ Ottawa Hospital Research Institute, Ottawa, ON, Canada, ⁷ Instituto da Visão-IPEPO, São Paulo, Brazil, ⁸ Department of Biomedical and NeuroMotor Sciences (DIBINEM), University of Bologna School of Medicine, Bologna, Italy

Purpose: The photopic negative response (PhNR) is an electrophysiological method that provides retinal ganglion cell function assessment using full-field stimulation that does not require clear optics or refractive correction. The purpose of this study was to assess ganglion cell function by PhNR in affected and asymptomatic carriers from Brazilian families with LHON.

Methods: Individuals either under suspicion or previously diagnosed with LHON and their family members were invited to participate in this cross-sectional study. Screening for the most frequent LHON mtDNA mutations was performed. Visual acuity, color discrimination, visual fields, pattern-reversal visual evoked potentials (PRVEP), full-field electroretinography and PhNR were tested. A control group of healthy subjects was included. Full-field ERG PhNR were recorded using red (640 nm) flashes at 1 cd.s/m², on blue (470 nm) rod saturating background. PhNR amplitude (μV) was measured using baseline-to-trough (BT). Optical coherence tomography scans of both the retinal nerve fiber layer (RNFL) and ganglion cell complex (GCC) were measured. PhNR amplitudes among affected, carriers and controls were compared by Kruskal-Wallis test followed by *post-hoc* Dunn test. The associations between PhNR amplitude and OCT parameters were analyzed by Spearman rank correlation.

Results: Participants were 24 LHON affected patients (23 males, mean age=30.5 ± 11.4 yrs) from 19 families with the following genotype: m.11778G>A [N = 15 (62%), 14 males]; m.14484T>C [N = 5 (21%), all males] and m.3460G>A [N = 4 (17%), all males]

and 14 carriers [13 females, mean age: 43.2 ± 13.3 yrs; m.11778G>A ($N = 11$); m.3460G>A ($N = 2$) and m.14484T>C ($N = 1$)]. Controls were eight females and seven males (mean age: 32.6 ± 11.5 yrs). PhNR amplitudes were significantly reduced ($p = 0.0001$) in LHON affected ($-5.96 \pm 3.37 \mu\text{V}$) compared to carriers ($-16.53 \pm 3.40 \mu\text{V}$) and controls (-23.91 ± 4.83 ; $p < 0.0001$) and in carriers compared to controls ($p = 0.01$). A significant negative correlation was found between PhNR amplitude and total macular ganglion cell thickness ($r = -0.62$, $p < 0.05$). Severe abnormalities in color discrimination, visual fields and PRVEPs were found in affected and subclinical abnormalities in carriers.

Conclusions: In this cohort of Brazilian families with LHON the photopic negative response was severely reduced in affected patients and mildly reduced in asymptomatic carriers suggesting possible subclinical abnormalities in the latter. These findings were similar among pathogenic mutations.

Keywords: leber's hereditary optic neuropathy, photopic negative response, retinal ganglion cell, visual evoked cortical potentials, electroretinography

INTRODUCTION

Leber's hereditary optic neuropathy (LHON) is a disease characterized by a sub-acute, painless loss of central vision, either simultaneously or in one eye followed by the other eye within weeks to months, affecting mainly young male adults between 15 and 35 years of age (1). The loss of vision is due to selective vulnerability of retinal ganglion cells (RGCs) in the papillomacular bundle that causes central scotoma and subsequent optic atrophy (2, 3).

The disease is caused by mutations in the mitochondrial DNA (mtDNA) that disrupt critical complex I subunits of the mitochondrial respiratory chain, causing impaired cellular ATP synthesis and increased production of reactive oxygen species (4, 5). The main mutations are m.11778G>A (ND4), m.14484T>C (ND6) and m.3460G>A (ND1) considered the three primary variations and representing over 90% of all LHON cases (5).

LHON is the most common of the mtDNA diseases, but epidemiological studies on prevalence and incidence involving different countries are scarce. A recent meta-analysis in Europe, estimated LHON prevalence of one in 40,000 (6). LHON is more frequent in males with the male/female ratio varying from 3:1 to 8:1, depending on the LHON mutation and the population studied (1, 7). The penetrance of the disease is incomplete with

only about 50% of males and 10% of females carrying a genetic defect becoming affected and a substantial number of individuals along the maternal line carrying the genetic defect remaining asymptomatic lifelong (1).

A very large Brazilian pedigree with m.11778G>A/haplogroup J LHON (SOA-BR) has been extensively studied (3, 8–32) but information on other Brazilian LHON families has not been thoroughly investigated. A major obstacle in a developing country is the poor access to genetic analysis which provides confirmation of one of the three primary LHON mtDNA mutations, even though a strong clinical suspicion of the disease was present based on symptoms and neuro-ophthalmological assessment (33).

The involvement of RGCs on the LHON pathophysiology has been confirmed by funduscopy, optical coherence tomography (OCT) and histopathological studies (23, 33–35). Recently, it was discovered that RGCs also generate a slow negative wave response observable on the full-field electroretinogram (ff-ERG) immediately following the b-wave of the cone response. This component of the ERG is referred to as the photopic negative response (PhNR) (36) and it has not been fully incorporated in conventional full-field ERG protocols as it is recommended as an expanded testing protocol by the ISCEV (37, 38). Reduced PhNR amplitudes have been reported in patients with RGCs pathologies such as glaucoma (39–42), optic atrophy (43, 44), childhood optic glioma (45), retinal vascular diseases (46–50) and idiopathic intracranial hypertension (51, 52).

A previous study including only members from the SOA-BR pedigree reported that PhNR amplitude is significantly decreased in patients affected by LHON compared to carriers and there was also a decrease in PhNR in carriers, suggesting potential subclinical RGC dysfunction (32). Electrophysiological assessment including PhNR performed in LHON families from the United Kingdom harboring one of the three common mtDNA mutations, was attenuated in affected individuals (53).

Abbreviations: BT, Baseline to trough; SOA-BR, Brazilian pedigree with m.11778G>A/haplogroup J LHON; DTL-PlusTM, Dawson-Trick-Litzkow; ETDRS, Early Treatment Diabetic Retinopathy Study; UNIFESP, Federal University of São Paulo; N75, First negative deflection; P100, First positive deflection; FVEP, Flash Visually Evoked Potential; ff-ERG, Full-field electroretinogram; GCC, Ganglion cell complex; GCL, Ganglion cell layer; IPL, Inner plexiform layer; ISCEV, International Society of Clinical Electrophysiology of Vision; k Ω , Kilo Ohms; LHON, Leber's hereditary optic neuropathy; logMAR, Logarithm of the minimum angle of resolution; MD, Mean deviation; μV , Microvolt; ms, Millisecond; mtDNA, Mitochondrial DNA; nm, Nanometer; OPL, Outer plexiform layer; PRVEP, Pattern-Reversal Visually Evoked Potential; PT, Peak to trough; PhNR, Photopic negative response; ROC, Receiver operating characteristic; RGCs, Retinal ganglion cells.

Our purpose was to prospectively investigate a cohort of Brazilian families other than the extensively studied SOA-BR pedigree, aiming to assess ganglion cell function by PhNR in affected and asymptomatic carriers. Additionally, other clinical features were studied by comprehensive ophthalmic and electrophysiological testing including visual acuity, fundus exam, optical coherence tomography, color discrimination, visual fields, visually evoked potentials and full-field electroretinography.

METHODS

In this prospective, observational, cross-sectional study, patients with a clinical suspicion or diagnosis of LHON and their family members were invited for a free-of-charge assessment in the Clinical Electrophysiology of Vision Laboratory of the Federal University of São Paulo (UNIFESP) from August 2018 to January 2020. The inclusion criteria were the presence of the following features: (a) clinical symptoms suggesting LHON including painless and subacute blurred vision either bilateral or in one eye followed by the other; (b) vascular tortuosity of the central retinal vessels, swelling of the retinal nerve fiber layer and peripapillary telangiectatic microangiopathy and optic disc atrophy or paleness; (c) dyschromatopsia or color blindness and central scotoma, and (d) family history of individuals with bilateral sequential visual loss in the maternal line. Subjects with macular degeneration or signs of pathology of the optic nerve other than LHON were excluded.

A control group was included with healthy volunteers recruited among students and employees from the Federal University of São Paulo. Inclusion criteria for the control group were: visual acuity with current correction in either eye = 0.0 logMAR and normal ophthalmic examination. The exclusion criteria were: high ametropia (spherical equivalent = ± 5.00 diopters), any systemic disease, family history of glaucoma, history of previous eye surgery and history of hereditary eye diseases.

This study has been approved by the Committee of Ethics in Research of the Federal University of São Paulo and adhered to the tenets of the Declaration of Helsinki. All participants provided informed consent.

PROCEDURES

Clinical Parameters

A thorough history was taken to determine demographic features as age, sex, associated symptoms, age at onset of vision loss and time between the first and second affected eyes. Family history of LHON was collected and a family pedigree was elaborated. Any known exposure to environmental toxins, tobacco, alcohol, and drugs was also noted. Additional information included whether patients were currently being treated with idebenone.

Visual Electrophysiological Assessment Pattern-Reversal Visually Evoked Potential and Flash Visually Evoked Potential

PRVEP and FVEP were done with natural pupils in a darkened room using the UTAS E-3000 Electrodiagnostic System (LKC

Technologies Inc., Gaithersburg, MD, USA), in accordance with International Society of Clinical Electrophysiology of Vision (ISCEV) guidelines (54). PRVEP of each eye were obtained using electrodes placed according to the 10–20 system. The active, reference, and ground electrodes were placed at O_z , FP_z , and C_z respectively. Stimuli were presented in a monochromatic CRT display at a 1 m distance using two check sizes subtending 15' and 60' visual angles.

The PRVEP waveforms were triphasic. The main positive deflection was the P100, the preceding and following negative deflections were the N75 and the N135, respectively. Peak-to-peak amplitudes were measured from the first negative deflection (N75) to the following positive deflection (P100) and expressed in microvolts (μV). Peak times were measured for P100 in milliseconds (ms). Amplitudes were classified as normal or reduced and P100 peak times as normal or delayed in relation to normative cutoffs obtained from normal values of our own laboratory (55).

FVEP was presented inside a Ganzfeld dome and the waveforms were composed by successive deflections and named in order of appearance. The first and the second positive deflections were named P1 and P2, respectively, and their preceding negative deflections, N1 and N2. Peak-to-peak amplitudes (μV) were measured for N1–P1 and N2–P2 complexes. Peak times (ms) were measured for all deflections (N1, P1, N2, and P2).

Full-field ERG

ERGs were performed following ISCEV standardized protocol in both eyes (37). Both pupils were dilated (pupil diameter >7 mm) after administering a drop of tropicamide 1% and a drop of phenylephrine 10%, and all subjects were dark-adapted for 30 min. The corneal surface was anesthetized with two drops of tetracaine 1.0% and a bipolar contact lens electrode (Burian-Allen bipolar electrode, Hansen Ophthalmic Development Lab, Coralville, IA, USA) was placed on the corneal surface with a drop of methylcellulose 2%. A gold cup ground electrode was applied to the earlobe. All stimuli were presented in a Ganzfeld dome. Dark-adapted responses from rods, combined rod and cone and oscillatory potentials followed by light-adapted photopic responses from single-flash cone and 30-Hz flicker were recorded. Signals were amplified, digitized, averaged and saved by a digital plotter (UTAS E-3000 System, LKC Technologies Inc., Gaithersburg, MD, USA). The peak-to-peak amplitude (μV) and the implicit time (ms) from each step of the ISCEV standard protocol were determined. The oscillatory potential amplitude was calculated as the sum of each wavelet and automatically analyzed by the UTAS E-3000 system (56). Amplitudes and peak times were classified in relation to normal values obtained in our own laboratory (57).

PhNR of the Light-Adapted ERG

Both pupils were dilated (pupil diameter >7 mm) with one drop each of tropicamide 1% and phenylephrine 10% and then light-adapted for 10 min followed by 1 min of preadaptation to the blue background light before the first stimulus. The corneal surface was anesthetized with two drops of tetracaine 1%.

ERGs were registered with Dawson-Trick-Litzkow (DTL-Plus™) micro conductors (Diagnosys LLC, Lowell, MA, USA) attached to the nasal and temporal canthus with the fiber positioned on the lower border of the cornea. Gold cup electrodes were used in the temple for reference and Fz for ground. Electrode impedance was checked and set at 5 kilo Ohms ($k\Omega$) or less. All stimuli were presented in a LED-based ColorBurst™ mini-ganzfeld handheld stimulator (Diagnosys LLC, Lowell, MA, USA) as previously described (58).

A flash of a red stimulus (640 nm) lasting 4 ms was recorded at a rate of 2 Hz against a blue (470 nm) background saturation. The flashing red stimulus was presented at 1 cd.s/m^2 , while the blue background remained at 10 cd/m^2 . Three sets of 50 sweeps lasting 150 ms were recorded using a bandpass filter between 0.3 and 300 Hz. The PhNR waveforms were amplified, digitized and saved by an Espion e2™ (Diagnosys LLC, Lowell, MA, USA). Each of the three repetitions was edited to eliminate artifacts and determine a constant average value. The records were obtained and analyzed from both eyes (58).

The a-wave, b-wave and PhNR were determined for each peak time (ms) and amplitudes (μV) by two experienced examiners (AB, GISB). PhNR was specified as a negative-going wave that occurs after the b-wave. PhNR can be measured from baseline to trough (BT, the amplitude to the trough of the PhNR measured from pre-stimulus baseline of $0 \mu\text{V}$) or from peak to trough (PT, the amplitude between the peak of the b-wave and the trough of the PhNR). Wave ratios BT/b and PT/b were also evaluated (58).

Fundus Photography and OCT Imaging

Dilated indirect ophthalmoscopy and fundus photography (iCam Camera, Optovue, Fremont, CA, USA) were performed. Spectral-domain OCT (iVue SD-OCT, Optovue, Fremont, CA, USA) was used for imaging of the macula and the optic nerve head from both eyes under pupil dilation. Automated segmentation (manually confirmed) and thickness analyses were performed for macular ganglion cell complex (GCC) and peripapillary retinal nerve fiber layer (RNFL) thickness. For peripapillary RNFL measurement, a 3.45 mm diameter circular scan centered on the optic disc was used and the data of four sectors (temporal, superior, nasal and inferior) were collected. Scans with a $6 \times 6 \text{ mm}$ circular field were used for acquire global macular GCC (comprised of retinal ganglion cell layer, inner plexiform layer and RNFL). The normal range of global macular GCC and RNFL thickness were considered from database of SD-OCT Optovue. The image acquisition software had its own quality indicator based on the signal power index (SQI), which classifies the mappings as “good” (if $\text{SQI} \geq 60$) or “bad” (if $\text{SQI} < 60$). Images with segmentation failures, significant motion artifacts, or signal strength < 60 were excluded.

Psychophysical Testing: Visual Acuity, Color Vision, and Visual Fields

Visual acuity was measured with current correction by using a retro-illuminated Early Treatment Diabetic Retinopathy Study (ETDRS) chart positioned at 4 m, expressed as a logarithm of

the minimum angle of resolution (logMAR). Counting fingers, hand movements, light perception and no light perception, were respectively, converted to 1.8; 2.3; 2.8, and 3.0 logMAR (59).

Color discrimination was estimated by two distinct tests: The Pseudo-Isochromatic Plates for Testing Color Perception (American Optical Corporation) and the Farnsworth-Munsell 100 Hue Color Test (13). The Pseudo-Isochromatic Test is composed by 15 plates of numeric patterns of one or two digits and the score was set as the number of plates identified. Farnsworth-Munsell 100-hue color test was used for monocular color vision assessment and the scoring software was used to evaluate subject's color vision discrimination providing error score and axis.

Visual field testing was performed in either eye of affected and unaffected subjects according to the visual status. For eyes with $\text{VA} < 20/200$ the Goldmann kinetic perimetry was performed whereas eyes with $\text{VA} \geq 20/200$ had their visual fields tested with the Humphrey visual field analyzer (HVF) with SITA-Standard 30-2 protocol (HFAII 750 Threshold Test, Carl Zeiss Meditec, Jena, Germany). Visual field defects were quantified by measurement of mean deviation (MD) in Humphrey visual field test and the occurrence of central scotoma (defined as isolated scotoma in the circular area between 0 and 10 degrees), cecentral scotoma or full-field defect in both perimeters.

Molecular Analysis

Genomic DNA was extracted from blood samples using the QIAamp DNA Mini Kit (Qiagen®). Screening of the m.11778G>A, m.3460G>A, and m.14484 T>C mutations was performed by Sanger Sequencing. We amplified the regions encompassing these mutations by polymerase chain reaction (PCR) with the following pairs of primers: (from mtDNA position 11,640 to 12,413) 5'- TAGCCCTCGTAGTAACAG CCATT-3' and 5'- GGGTTAACGAGGGTGGTAAGG-3'; (from mtDNA position 3,130 to 3,751) 5'- AGGACAAGAGAA ATAAGGCC-3' and 5'- TGATGGCTAGGGGTGACTTCAT-3'; (from mtDNA position 14,150 to 14,810) 5' - CTATCCCC GAGCAATCTCAATT-3' and 5' CCACATCATTATCGACCT CC-3'. PCR products were purified with the QIAEX II Gel Extraction Kit (Qiagen®), and 90 ng of the purified product was used for sequencing reactions with BigDye™ Terminator v3.1 Cycle Sequencing kit (Applied Biosystems™), and according to manufacturer's instructions. Sequencing PCR products were electrophoresed in a 3,130 Genetic Analyzer (Applied Biosystems™), and the obtained sequences compared to the revised Cambridge Reference Sequence (NC_12920).

The presence of heteroplasmy was confirmed by restriction fragment length polymorphism analysis (RFLP). For the m.11778G>A mutation, we amplified a region between mtDNA positions 11,640 and 12,898, which was digested with *BmsI* (*SfaNI* isoschizomer; Invitrogen™). This fragment contains restriction sites for *BmsI* at positions 11,787, 12,466, and 12,813, giving rise to fragments with 147 bp, 679 bp, 347 bp, and 85 bp. The mutation abolishes the restriction site located at position 11787, generating fragments with 826 bp, 347 bp, and 85 bp. In the case of the m.3460G>A mutation, the fragment between positions 3,130 and 3,751 was digested

with *Hin1I* (*Bsa*HI isoschizomer; Thermo Scientific). This fragment contains a restriction site for *Hin1I*, at position 3,459, generating two fragments: with 329 bp and 292 bp. The m.3460G>A mutation abolishes this restriction site. In both cases, digested products were run in a 2% agarose gel, stained with ethidium bromide, and visualized under UV light (60).

Statistical Analysis

Statistical analyses were performed using Stata/SE Statistical Software, Release 14.0, 2015 (Stata Corp, College Station, Texas, USA). Frequency tables were used for descriptive

analysis. The association of continuous results with categorical predictors was evaluated through Kruskal-Wallis test followed by *post-hoc* analysis of Dunn. Receiver operating characteristic (ROC) curve was constructed to determine the best cut-off of PhNR BT amplitudes for detecting affected participants as well as to determine sensitivity and specificity. Correlations between different continuous parameters were evaluated using Spearman correlation test. *P*-values ≤ 0.05 were considered statistically significant.

Both eyes from each participant were tested for all procedures. However, for statistical analysis, only data from one eye of each

TABLE 1 | Demographics, visual acuity, substance usage and idebenone therapy from 24 genotyped affected LHON participants.

Subject Family #	Age (years)	Sex	Genotype	VA (logMAR)		Age onset (years)	Interval between eyes (months)	Substance usage	Idebenone
				RE	LE				
A1	1	M	m.11778G>A homoplasmic	1.9	HM	12	2	None	N
A2	2	M	m.11778G>A homoplasmic	1.2	1.4	11	0.5	None	N
A3	3 ⁺	M	m.11778G>A homoplasmic	0.2	0.9	16	0	None	Y
A4	4	M	m.11778G>A homoplasmic	1.9	1.9	15	1	None	Y
A5	3 ⁺	M	m.11778G>A homoplasmic	0.5	CF	20	0.5	None	N
A6	5	M	m.11778G>A homoplasmic	1.3	1.0	17	0.25	A	N
A7	6 ⁺	M	m.11778G>A homoplasmic	0.7	0	20	0	None	N
A8	6 ⁺	M	m.11778G>A homoplasmic	1.0	1.2	19	0	None	N
A9	7	M	m.11778G>A homoplasmic	1.6	1.5	25	4.5	A	N
A10	8	M	m.11778G>A homoplasmic	HM	HM	20	0	None	N
A11	9	M	m.11778G>A heteroplasmic	1.5	1.4	27	12	A	Y
A12	10	M	m.11778G>A homoplasmic	CF	HM	15	0	None	N
A13	11	M	m.11778G>A homoplasmic	HM	HM	25	5	None	N
A14	12 [§]	F	m.11778G>A homoplasmic	CF	CF	11	0.25	None	N
A15	12 [§]	M	m.11778G>A homoplasmic	HM	HM	18	6	A, T	N
		$\bar{X} = 28.5 \pm 27.4$				$\bar{X} = 18.3 \pm 4.8$	$\bar{X} = 2.1 \pm 3.4$		
A16	13	M	m.14484T>C homoplasmic	0.9	1.0	14	3	None	N
A17	14	M	m.14484T>C homoplasmic	1.5	1.0	38	5	A, T	N
A18	15	M	m.14484T>C homoplasmic	1.4	1.1	28	6	A	N
A19	16 ⁺	M	m.14484T>C homoplasmic	0.8	0.9	14	2	None	N
A20	16 ⁺	M	m.14484T>C homoplasmic	0.4	0.3	25	0.5	A, T	N
		$\bar{X} = 40.9 \pm 7.6$				$\bar{X} = 24.1 \pm 9.8$	$\bar{X} = 3.2 \pm 2.2$		
A21	17 [*]	M	m.3460G>A heteroplasmic	1.6	1.8	14	0	A, T, C	N
A22	17 [*]	M	m.3460G>A heteroplasmic	1.8	1.6	15	1	A, C	N
A23	18	M	m.3460G>A homoplasmic	1.1	1.3	22	2	None	Y
A24	19	M	m.3460G>A homoplasmic	1.8	CF	29	1	A, T	N
		$\bar{X} = 24.7 \pm 4.8$				$\bar{X} = 20.5 \pm 7.0$	$\bar{X} = 1.0 \pm 0.8$		
Overall	$\bar{X} = 30.5 \pm 11.4$					$\bar{X} = 20.4 \pm 6.4$	$\bar{X} = 2.0 \pm 2.9$		

*index (A21) and twin brother; §index (A14) & maternal uncle; +index (A3, A20) and brother.

A, alcohol; C, Cannabis; CF, counting fingers; F, female; HM, hand movements; M, male; N, no; T, tobacco; Y, yes. Visual acuity from first affected eye is shown in bold; \bar{X} , mean value followed by \pm standard deviation.

participant were included. In the affected group only data from the first affected eye were used whereas for carriers and controls only data from the right eye were used.

RESULTS

Demographics, Genotype, Clinical Features, Color Vision, and Visual Field

A total of 41 individuals with suspected mutation of LHON were referred, from different geographical regions of Brazil (28 cities) and were genotyped for one of the three LHON pathogenic mtDNA mutations. Out of these, 38 (92.6%) participants (24 affected and 14 carriers of 19 families) had the confirmation of one of the three LHON pathogenic mtDNA mutations (m.11778G>A; m.14484T>C and m. 3460 G>A). In **Table 1** demographics, genotype, clinical features (age at onset, visual acuity, interval between first and second affected eye and idebenone usage) for affected patients are shown. Demographics, genotype and visual acuity for unaffected carriers are shown in **Table 2**.

In the 24 LHON affected subjects (23 males, mean age = 30.5 ± 11.4 years; median: 28 years) the genotype was m.11778G>A [$N = 15$ (62.5%)]; m.14484T>C [$N = 5$ (20.8%)] and m.3460G>A [$N = 4$ (16.7%)]. Carriers (mean age: 43.2 ± 13.3 years) were 13 females and one male [m.11778G>A - $N = 12$ (78.5%), m.14484T>C - $N = 1$ (7.2%), and m.3460G>A - $N = 2$ (14.3%)]. Controls were eight females and seven males (mean age: 32.6 ± 11.5 years).

The age onset vision loss ranged from 11.8 to 38.0 (mean 20.4 ± 6.4 years; median: 19.8). The duration of symptoms ranged from 5 to 516 months (mean 120 ± 129.6 months; median: 78.4 months) and the visual acuity was severely impaired in both eyes in most cases (mean logMAR 1.65 ± 0.90 ; median: 1.5). The right eye was first affected in 54% of subjects, with 4 (16%) affected subjects on continuous use of idebenone.

Color discrimination tests were performed in 22 affected, with two affected not able to be tested due to severe vision loss (subjects A15 and A24). All tested affected subjects showed severe diffuse dyschromatopsia. All asymptomatic carriers had normal Pseudo-Isochromatic test scores in both eyes, with 10 showing low color discrimination scores in at least one eye in Farnsworth-Munsell 100 Hue Color Test (error scores ranging from 40 to 400 losses were detected in 10/14 LHON asymptomatic carriers).

Ten affected subjects had both eyes tested with HVFA, with reliable results in five subjects (A3, A7, A16, A19, and A20); in two subjects (A3 and A16) absolute central scotoma were found in both eyes; cecocentral scotoma in one eye and central scotoma in the contralateral eye were found in two brothers with m.m.3460G>AT>C mutation (A19 and A20) and in one subject (A7) there was a central scotoma in the right eye and normal exam in the left eye. In 13 affected subjects the visual fields were tested by Goldmann perimetry, with 11 of them showing absolute central scotoma in both eyes (A1, A2, A4, A8, A9, A12, A13, A14, A21, A22, and A23), one subject with only small peripheric island of vision in both eyes (A15) and one subject (A10) with a peripheric island of vision in one eye and central scotoma in

TABLE 2 | Demographics and visual acuity from 14 carrier LHON participants.

Subject	Family #	Age (years)	Sex	Genotype	VA (logMAR)	
					RE	LE
C1	12	14	F	m.11778G>A homoplasmic	0	0
C2	11	18	M	m.11778G>A heteroplasmic	-0.2	-0.2
C3	3	36	F	m.11778G>A homoplasmic	0	0
C4	12	36	F	m.11778G>A homoplasmic	0	0
C5	11	38	F	m.11778G>A heteroplasmic	-0.1	-0.1
C6	6	44	F	m.11778G>A homoplasmic	0.6	0
C7	6	45	F	m.11778G>A homoplasmic	0	1
C8	11	48	F	m.11778G>A heteroplasmic	0	0
C9	2	48	F	m.11778G>A homoplasmic	0	0
C10	11	56	F	m.11778G>A homoplasmic	0.1	0.2
C11	12	57	F	m.11778G>A homoplasmic	0.2	0.2
C12	13	58	F	m.14484T>C homoplasmic	-0.1	0
C13	18	47	F	m.3460G>A homoplasmic	0	0
C14	17	52	F	m.3460G>A heteroplasmic	0	0
		$\bar{X} = 43.2$				
		± 13.3				

F, female; M, male; logMAR, logarithm of the minimum angle of resolution; RE, right eye; LE, left eye; VA, visual acuity.
 \bar{X} , mean followed by \pm standard deviation.

the contralateral eye (A10). In one subject (A17) HVF disclosing ceco-central scotoma in left eye and central scotoma in his right eye by Goldmann perimetry.

All 14 carriers had both eyes tested by HVFA with reliable results in 12 subjects. In 10 subjects the visual fields were completely normal in both eyes (C1, C2, C3, C4, C5, C8, C9, C11, C12, and C13). Central scotoma in the right eye and normal VF was found in one subject (C6) and normal VF in the right eye with central scotoma in the left eye (C7).

Photopic Negative Response

The PhNR parameters (a-wave, b-wave, BT, PT, BT/b and PT/b) for the LHON affected, LHON carrier and control subjects are summarized and compared in **Table 3** and shown in **Figure 1**. PhNR (BT, BT/b and PT/b) amplitudes were significantly reduced ($p < 0.0001$) in LHON affected (BT = $-5.96 \pm 3.37 \mu\text{V}$) compared to carriers (BT = $-16.53 \pm 3.4 \mu\text{V}$) and controls (BT = $-23.91 \pm 4.83 \mu\text{V}$), and in carriers compared to controls ($p < 0.0001$). PhNR amplitudes

TABLE 3 | Mean, median and respective standard deviations PhNR amplitudes (BT and PT), PhNR amplitude ratios (PT/b and BT/b) and PhNR peak times of affected, carrier and controls.

	Affected Mean ± SD (median)	Carrier Mean ± SD (median)	Control Mean ± SD (median)	p-value [†]
Amplitude (μV)				
PhNR (BT)	-5.96 ± 3.37 (5.20)*	-16.53 ± 3.41 (15.78)**	-23.91 ± 4.83 (22.54)	0.0001
PhNR (PT)	-105.53 ± 28.43 (105.98)*	-138.27 ± 35.63 (127.92)	-121.64 ± 30.27 (117.07)	0.0002
PhNR Amplitudes ratios				
BT/B (μV)	0.06 ± 0.04 (0.06)*	0.14 ± 0.02 (0.14)**	0.27 ± 0.11 (0.24)	0.0001
PT/B (μV)	1.06 ± 0.04 (1.06)*	1.14 ± 0.02 (1.14)**	1.27 ± 0.11 (1.24)	0.0001
Peak times (ms)				
PhNR	62.54 ± 2.03 (60.07)	63.58 ± 2.95 (63.63)	62.79 ± 3.38 (62.98)	0.6677

[†]Kruskal-Wallis test.

BT, baseline to trough; μV, microvolts, ms, milliseconds; PhNR, photopic negative response; PT, peak-to-trough; SD, standard deviation.

*p < 0.05 by Dunn test, comparing affected with carrier and affected with control.

**p < 0.05 by Dunn test, comparing carrier with control.



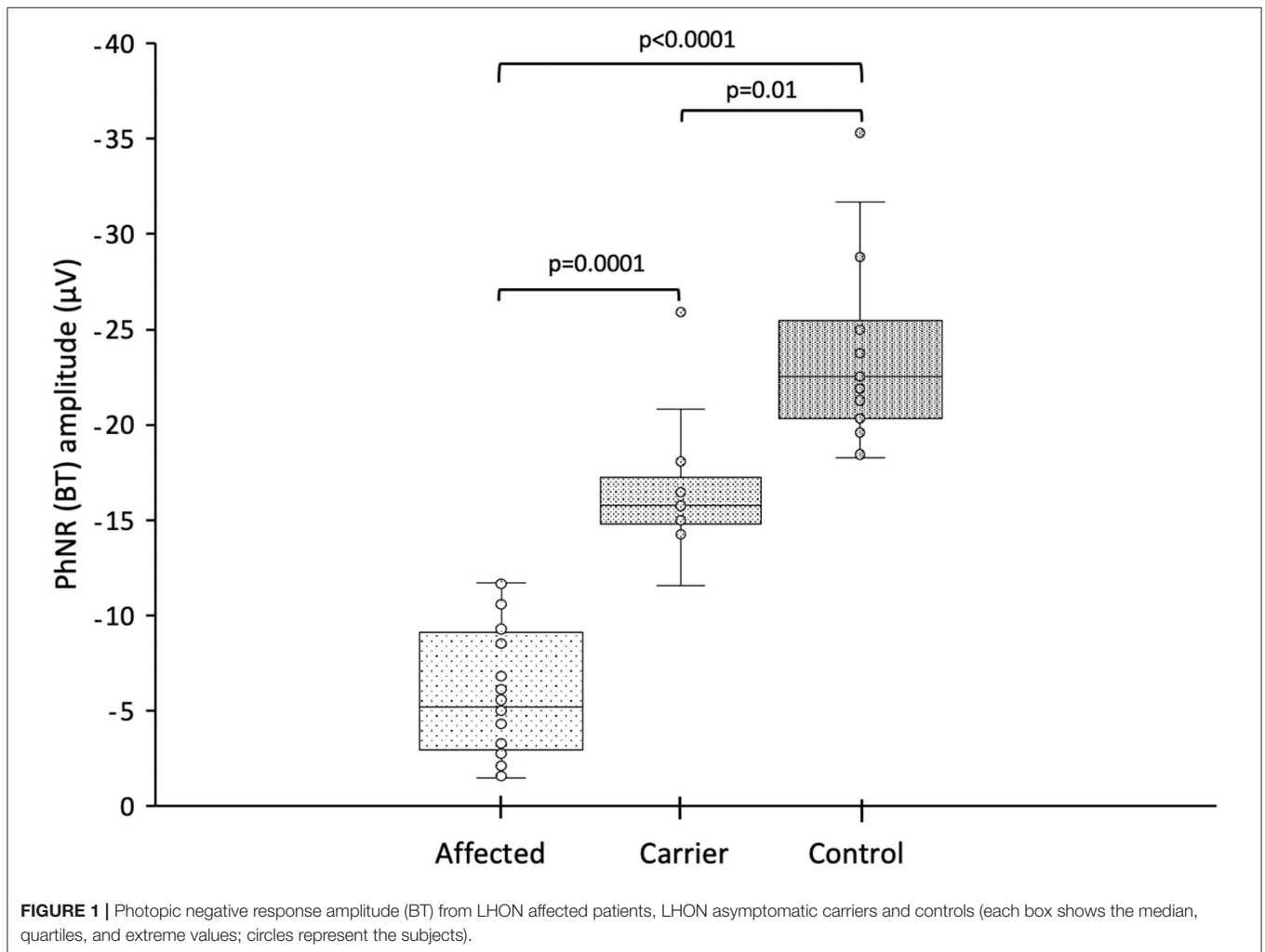

either by BT or PT were comparable among the three LHON mtDNA pathogenic mutations. There was no correlation between PhNR amplitude (BT) with age, use of idebenone or duration of symptoms.

Representative PhNR amplitudes for affected, carrier and control individuals are shown in **Figure 2**. ROC curve analysis revealed PhNR amplitude of BT to be a good parameter (**Figure 3**) to detect cases yielding a positive predictive value of



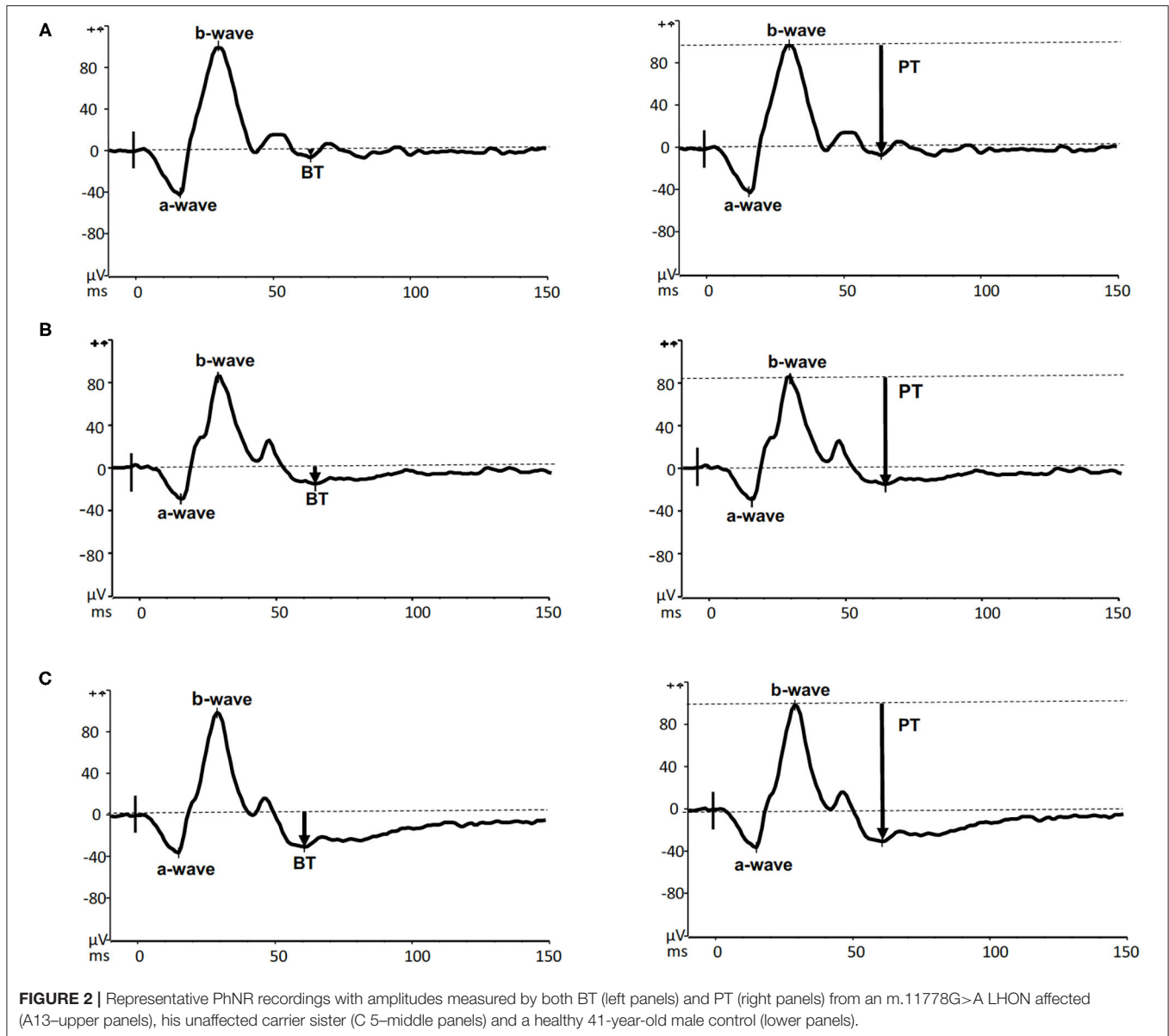

100%, a sensitivity of 96.5% and specificity of 100% at the cutoff of 11.72 μV . PhNR amplitude (BT) was significantly correlated ($r = -0.62$; $p < 0.05$) with the macular GCC thickness in affected, carrier and control as shown in **Figure 4**.

Fundoscopy and OCT Imaging

Bilateral optic atrophy was found LHON affected subjects, except subject A5 who presented in the acute phase of the disease with optic disk edema and peripapillary telangiectasia in his right eye and mild temporal optic disk pallor in his left eye.

Macular SD-OCT revealed selective loss of the global macular GCC thickness in affected LHON compared with carrier and control as shown in **Table 4** and **Figure 5** ($p < 0.001$). Global macular GCC thickness did not show significant changes in unaffected carrier compared to control. This occurred in parallel

with loss of the average peripapillary RNFL thickness and was similar in temporal, nasal, inferior, and superior quadrants ($p < 0.001$) (**Figure 6**). In one particular family (#6) macular microcysts were found (**Figure 7**). The unaffected mother (C7) had strabismic amblyopia in her left eye (VA 20/200) and 20/20 vision in her right eye, with few microcysts in the macular innermost retina in the left eye. Her two affected sons (A7 and A8) had macular microcysts, A7 in right eye and A8 in both eyes.

PRVEP, FVEP, and ff-ERG

Abnormalities in PRVEPs were found in all affected individuals, with 12 (50%) showing undetectable PRVEP for both 15' and 60' check sizes (A1, A4, A9, A10, A11, A12, A13, A14, A15, A21, A22, and A24). In 4 affected patients (17%) there were abnormal responses (reduced amplitudes and delayed latencies)

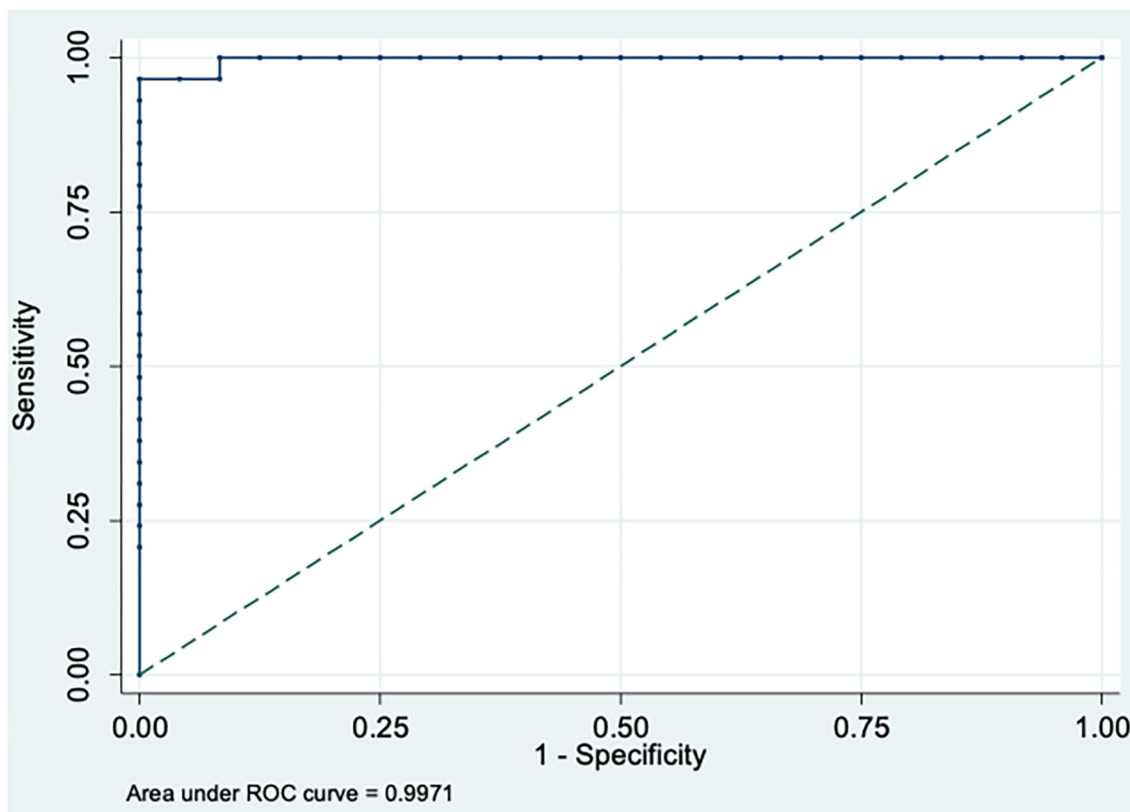

FIGURE 3 | Receiver Operating Characteristic (ROC) curve for affected vs. controls plotted at best cut-off at 11.72 μ V for PhNR amplitude (BT) showing high sensitivity and specificity with area under the curve (AUC) = 0.997 (95%CI: 0.990–1.000).

for both check sizes in both eyes (A3, A8, A16, and A20). Non-detectable responses only for the smaller checks along with abnormal responses for larger checks in both eyes were found in 3 (13%) affected (A6, A19, and A23). Responses for smaller checks with either reduced amplitude or delayed latencies in at least one eye were found in 4 (17%) affected (A2, A5, A17, and A7). One patient (A10) showed undetectable responses for both check sizes in one eye and abnormal response for the larger checks in the contralateral eye.

For those 12 affected patients with undetectable pattern-reversal responses in both eyes for both check sizes, normal flash VEPs in both eyes were found in seven (A4, A9, A12, A13, A15, A21, and A22) whereas abnormal responses in both eyes were found in the remaining (A1, A10, A11, A14, and A24). In 12 patients with PRVEP recordable responses, FVEP normal responses for both eyes were found in 6 participants (A7, A16, A17, A19, A20, and A23), two patients showed normal response in one eye and delayed latencies in the contralateral eye (A3, A5) and in three patients (A6, A8, and A18) abnormal flash VEPs were found in both eyes.

All carriers had normal pattern-reversal and flash VEPs in both eyes, except two participants with previous strabismic amblyopia (C6 and C7) disclosing only abnormalities (reduced PRVEP P100 amplitudes) in their amblyopic eyes.

Normal scotopic and photopic ff-ERGs in both eyes (ISCEV standard protocol) were found in 38 participants with two affected (A7 and A8) showing reduced b/a ratio for the maximal response in both eyes consistent with OCT findings of macular microcysts in both eyes.

DISCUSSION

The assessment of the ganglion cell function by PhNR in LHON carrier and affected subjects confirmed and extended previous findings with significantly reduced mean PhNR amplitude (BT) and the PhNR/bwave amplitudes ratios (BT/b and PT/b) in both affected and carriers compared to the responses from the normal controls (32, 53). Accordingly, the ROC analysis also confirmed that the PhNR (BT) amplitude showed the best discrimination between control, LHON carrier and affected groups confirming findings from the SOA-BR pedigree (32). The current findings suggest that the PhNR amplitude can reveal functional abnormality in LHON carriers with normal vision while the SD-OCT decreases later in the course of the chronic disease in affected subjects. Our study also indicated severe RGC dysfunction in LHON affected subjects. The amplitude of PhNR in LHON does not seem to be influenced by



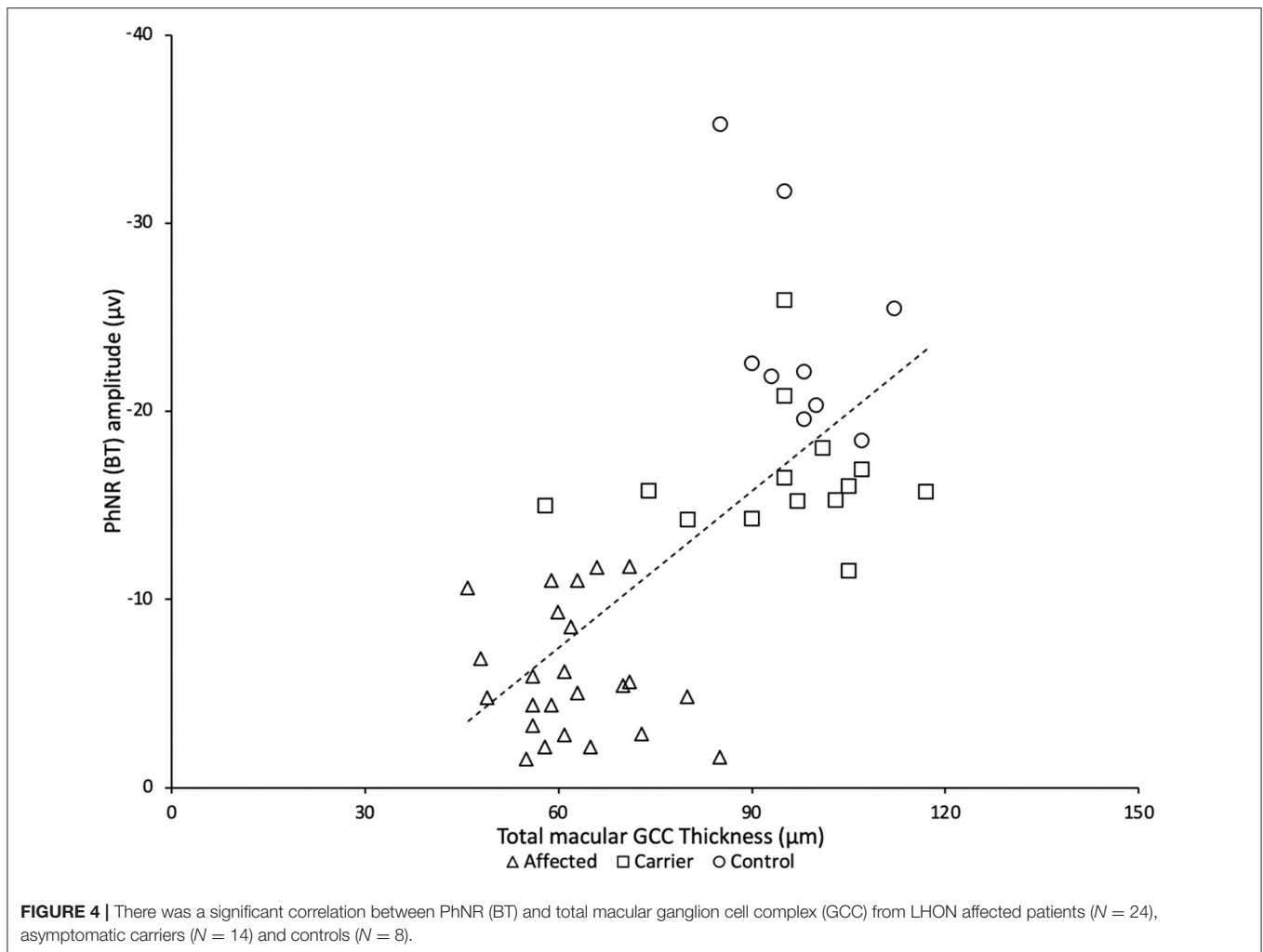

the specific mtDNA mutation, visual acuity, age or duration of symptoms.

Our results demonstrate the usefulness of the PhNR in both clinical care and research of diseases affecting RGCs, as LHON. Since the PhNR objectively and quantitatively reflects the overall function of the RGCs, it seemed a suitable quantitative test to monitor disease severity and could also represent a useful additional tool in clinical trials to investigate new therapeutic approaches for these conditions. This can be confirmed by the significant correlation found between PhNR amplitude and macular GCC thickness assessed by OCT. Furthermore, the PhNR offers advantages over other electrophysiological tests based on pattern stimuli, since it is a full field test that does not require clear optics or refractive correction. To note, PhNR, as other electrophysiological tests, might precede structural changes or even monitor changes at a different rate than changes in visual structure and function.

The affected LHON subjects showed a significant reduction in macular GCC and RNFL thickness in all quadrants compared with carriers and control subjects. The present study provides

key corroboration with previous investigations that reveal OCT an important feature in structural analyses of LHON including optic disk size, RNFL and GCC (22, 23, 61). Furthermore, it has been showed that RGCs loss occurs before RNFL in time of LHON visual loss in acute vision loss, whereas in our study mostly chronic LHON affected subjects were included and we found diffuse reduction of RGCs and RNFL thickness (34). A statistically significant association between the PhNR BT amplitude and total macular ganglion cell complex thickness using SD-OCT was found. Since PhNR is likely to reflect the activity of RGCs, this linear relationship between function and structure was already described in previous studies and indicates that RGCs function declines proportionately with neural loss (32).

In Family#6 (homoplasmic m.11778G>A), macular microcysts were found in a carrier (C7) and her two sons (A7 and A8), consistent with previous findings including the SOA-BR pedigree which demonstrate that macular microcysts occur in about 5.6% of patients with LHON (29). Some authors have proposed that the young age of these patients supports the

TABLE 4 | Peripapillary retinal nerve fiber layer thickness and macular ganglion cell complex, as measured by optical coherence tomography.

	Affected Mean ± sd (median)	Carrier Mean ± sd (median)	Control Mean ± sd (median)	p-value[†]
RFNL thickness (μm)				
Average	61.58 ± 15.24 (56.50)*	101.86 ± 15.08 (101.50)	105.67 ± 9.87 (105.00)	0.0001
Superior	75.42 ± 25.19 (71.00)*	125.79 ± 21.51 (128.00)	132.56 ± 20.12 (128.00)	0.0001
Temporal	42.46 ± 9.62 (41.00)*	73.43 ± 16.07 (75.50)	76.00 ± 6.56 (77.00)	0.0001
Inferior	76.08 ± 18.42 (74.00)*	127.64 ± 21.71 (132.00)	138.78 ± 14.45 (139.00)	0.0001
Nasal	52.21 ± 15.88 (49.50)*	81.14 ± 9.28 (80.00)	77.67 ± 8.73 (79.00)	0.0001
Macular GCC thickness (μm)	62.21 ± 9.43 (61.00)*	94.43 ± 15.16 (96.00)	97.56 ± 8.26 (98.00)	0.0001

[†]Kruskal-Wallis test.

RFNL, retinal nerve fiber layer; GCC, macular ganglion cell complex; μm, micra.

*p < 0.05 by Dunn test, comparing affected with carrier and affected with control.



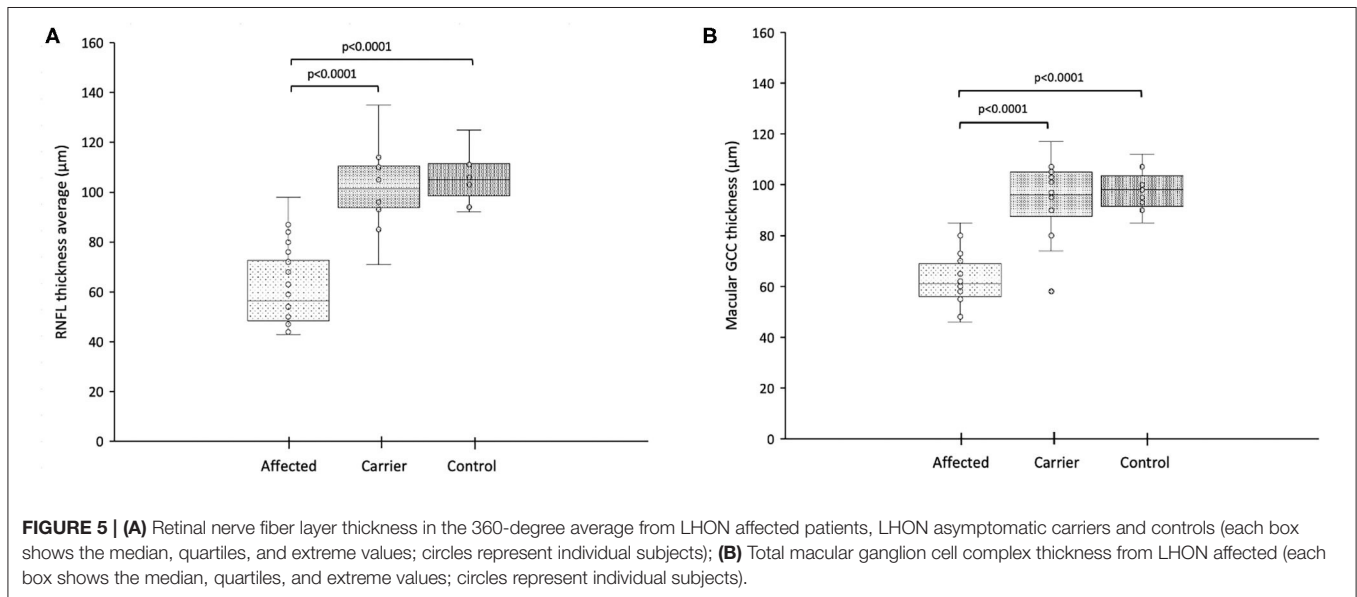

hypothesis of vitreoretinal adhesion and traction, as vitreous is known to be more firmly adherent in youth (62). It has also been proposed that macular microcysts are caused by the effects of trans-synaptic retrograde degeneration (63, 64).

Other Tests and Demographics

Since currently mtDNA testing is not available in the Brazilian public health system (Sistema Único de Saúde – SUS), the opportunity to have genotype provided free-of-charge, as part of this study, was of assistance to patients. Out of the 24 affected subjects, 12 (A1, A2, A3, A4, A5, A6, A7, A8, A9, A12, A17, and A24) were from very low-income sociodemographic background and anxious for the diagnosis confirmation, with a waiting time up to 18 years (mean = 4.5 years). Limitations of this study were the genotype testing including only the three more frequently found mtDNA mutations, which excluded three recruited individuals that might harbor other mutations and the restrict recruitment interval that might have impacted the sample size.

In this group of 19 Brazilian families genotyped for LHON the distribution of the three most common mtDNA mutations found was comparable to previous reports from other parts of the world with 62% of m.11778G>A, 21% of m.14484T>C and 16% of m.3460G>A (6, 7). While it is known that LHON affects prevalently males and in the studied sample there was only one female (4%) affected at 11 years of age among the 24 affected subjects compared to 15% affected females in the original description of the SOA-BR pedigree (8). We believe that this male:female ratio is an underestimation related to the recruitment interval and the small sample size. Longitudinal studies with larger samples could provide a better representation of the disease in Brazil.

An international consensus has recommended idebenone as the standard therapy for LHON, mainly in the acute phase of the disease (65). However, this substance is not registered in the Brazilian regulatory agency (Agência Nacional de Vigilância Sanitária – ANVISA) as a therapy for LHON and consequently is not available in the market. In our sample only 17% of



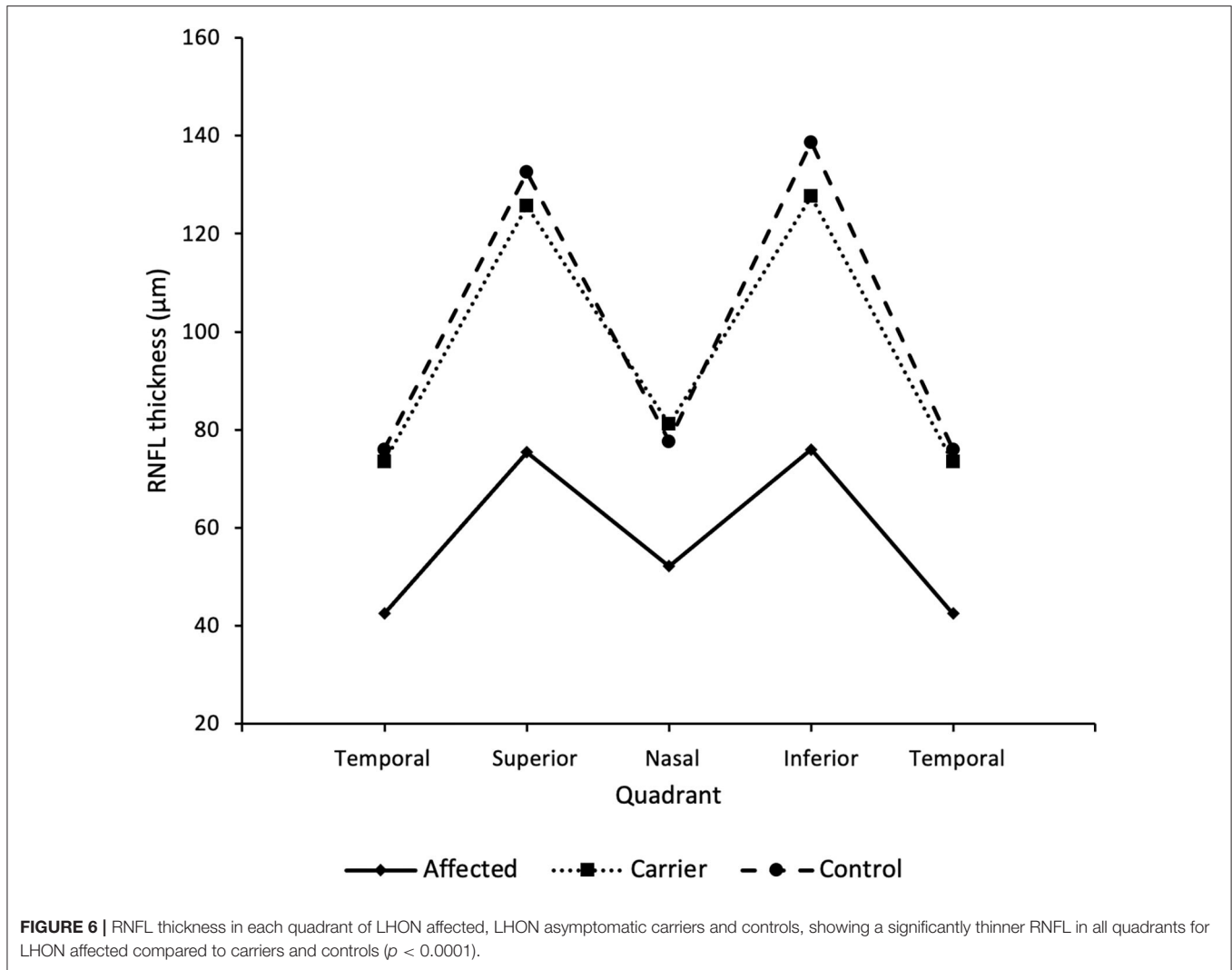

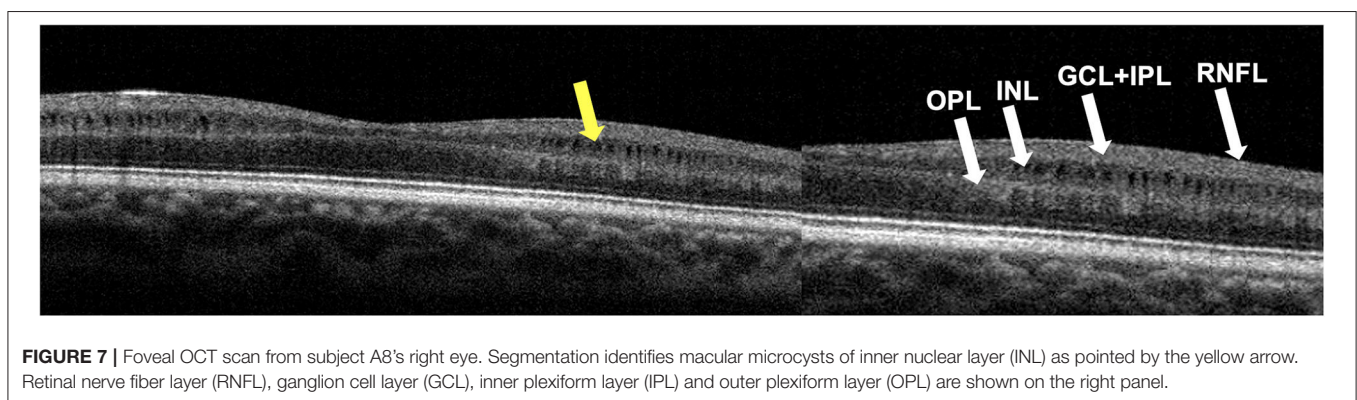

affected subjects reported idebenone treatment, with some of them obtaining the medication after legal appeal. To note, one patient who was not under idebenone therapy (A7 m.11778G>A) referred spontaneous recovery of vision in his left eye, with 20/20 visual acuity, relative central scotoma and reduced responses only for the smaller check size in the PRVEP. This particular case

points out that recovery might have implications in therapeutic approaches (66).

A pair of monozygotic twin brothers harboring the m.3460G>A mutation presented the disease onset quite closely from each other (Table 1 subjects A21 and A22). Subject A21 developed visual loss at the age of 14 years in his right

eye being affected firstly followed by left eye less than a month later, whereas the twin brother (A22) had visual loss at 15 years of age also in his right followed by left eye a month later. This concordant LHON cases in monozygotic twin brothers had already being reported with m.11778G>A (67) and m.14484T>C (68) mutations with the patients showing similar genotypic and clinical features as the pair of Brazilian twin brothers.

Our study shows the severe abnormalities in psychophysical and electrophysiological tests found in affected subjects as diffuse dyschromatopsia, central scotoma and reduced or non-recordable PRVEPs. A number of studies have reported abnormal PRVEP and flash VEP responses in LHON affected subjects (11, 69). Subclinical abnormalities in PhNR, color discrimination and PRVEPs were present in some carriers, confirming findings from the SOA-BR pedigree (12, 13, 21, 32).

In this representative cohort of Brazilian families with LHON the impairment of the ganglion cell function assessed by photopic negative response was found in both affected and carrier subjects harboring one of the three most frequent pathogenic mutations. These results show that PhNR is a promising tool for future clinical trials and function-structure studies in this disease. The present study provided important demographic features of LHON in Brazilian families as the distribution of the three major mtDNA mutations and gender prevalence along with the clinical and electrophysiological characterization of affected and carrier individuals.

DATA AVAILABILITY STATEMENT

The raw data supporting the conclusions of this article will be made available by the authors, without undue reservation.

REFERENCES

- Barboni P, Sadun AA, Balducci N, Carelli V. Natural history. Atlas of LHON. In: Barboni P, Sadun AA, editors. *Chapter I*. Netherlands: MEDonline International (2019). p. 6–29.
- Carelli V, La Morgia C, Valentino ML, Barboni P, Ross-Cisneros FN, Sadun AA. Retinal ganglion cell neurodegeneration in mitochondrial inherited disorders. *Biochim Biophys Acta*. (2009) 1787:518–28. doi: 10.1016/j.bbabi.2009.02.024
- Hwang TJ, Karanjia R, Moraes-Filho MN, Gale J, Tran JS, Chu ER, et al. Natural history of conversion of leber's hereditary optic neuropathy: a prospective case series. *Ophthalmology*. (2017) 124:843–50. doi: 10.1016/j.ophtha.2017.01.002
- Yu-Wai-Man P, Griffiths PG, Chinnery PF. Mitochondrial optic neuropathies: disease mechanisms and therapeutic strategies. *Prog Retin Eye Res*. (2011) 30:81–114. doi: 10.1016/j.preteyeres.2010.11.002
- Meyerson C, Van Stavern G, McClelland C. Leber hereditary optic neuropathy: current perspectives. *Clin Ophthalmol*. (2015) 9:1165–76. doi: 10.2147/OPTH.S62021
- Mascialino B, Leinonen M, Meier T. Meta-analysis of the prevalence of Leber hereditary optic neuropathy mtDNA mutations in Europe. *Eur J Ophthalmol*. (2012) 22:461–5. doi: 10.5301/ejo.5000055
- Poincenot L, Pearson AL, Karanjia R. Demographics of a large international population of patients affected by leber's hereditary optic neuropathy. *Ophthalmology*. (2020) 127:679–88. doi: 10.1016/j.ophtha.2019.1.014

ETHICS STATEMENT

The studies involving human participants were reviewed and approved by the Committee of Ethics in Research of Federal University of São Paulo. All procedures performed in studies involving human participants were in accordance with the ethical standards of the institutional and/or national research committee and with the 1964 Helsinki declaration, its later amendments or comparable ethical standards. All participants provided informed consent. (Reference of ethics committee approval: UNIFESP-Hospital São Paulo - CAAE: 89695718.0.0000.55.05). Written informed consent to participate in this study was provided by the participants' legal guardian/next of kin.

AUTHOR CONTRIBUTIONS

AB, SS, CT, RK, VC, RB, and AS: conceptualization. AB, GB, PSa, DR, PSi, FM, SS, and SW: data collection. AB, GB, SS, CT, and AF: data analysis. AB, GB, SS, CT, RK, FM, DR, PSi, AF, SW, PSa, RB, VC, and AS: writing and review of manuscript. AB, SS, RB, RK, VC, and AS: funding acquisition. All authors contributed to the article and approved the submitted version.

FUNDING

Fundação de Amparo à Pesquisa do Estado de São Paulo (FAPESP), research grant #2018/058869-9 to AB; Coordenação de Aperfeiçoamento de Pessoal de Nível Superior (CAPES, Brasília, Brasil) Finance Code 001 to GISB; Conselho Nacional de Desenvolvimento Científico e Tecnológico (CNPq, Brasília, Brasil) research scholarship to RB; International Foundation for Optic Nerve Disease (IFOND) for SS, RK, AS and VC.

- Sadun AA, Carelli V, Salomao SR, Berezovsky A, Quiros P, Sadun F, et al. A very large Brazilian pedigree with m.11778G>A Leber's hereditary optic neuropathy. *Trans Am Ophthalmol Soc*. (2002) 100:169–79.
- Sadun AA, Carelli V, Salomao SR, Berezovsky A, Quiros PA, Sadun F, et al. Extensive investigation of a large Brazilian pedigree of m.11778G>A/haplogroup J Leber hereditary optic neuropathy. *Am J Ophthalmol*. (2003) 136:231–8. doi: 10.1016/S0002-9394(03)00099-0
- Sadun F, De Negri AM, Carelli V, Salomao SR, Berezovsky A, Andrade R, et al. Ophthalmologic findings in a large pedigree of m.11778G>A/Haplogroup J Leber hereditary optic neuropathy. *Am J Ophthalmol*. (2004) 137:271–7. doi: 10.1016/j.ajo.2003.08.010
- Salomão SR, Berezovsky A, Andrade RE, Belfort R Jr, Carelli V, Sadun AA. Visual electrophysiologic findings in patients from an extensive Brazilian family with Leber's hereditary optic neuropathy. *Doc Ophthalmol*. (2004) 108:147–55. doi: 10.1023/B:DOOP.0000036829.37053.31
- Ventura DF, Quiros P, Carelli V, Salomão SR, Gualtieri M, Oliveira AG, et al. Chromatic and luminance contrast sensitivities in asymptomatic carriers from a large Brazilian pedigree of m.11778G>A Leber hereditary optic neuropathy. *Invest Ophthalmol Vis Sci*. (2005) 46:4809–14. doi: 10.1167/iovs.05-0455
- Quiros PA, Torres RJ, Salomao S, Berezovsky A, Carelli V, Sherman J, et al. Colour vision defects in asymptomatic carriers of the Leber's hereditary optic neuropathy (LHON) mtDNA m.11778G>A mutation from a large Brazilian LHON pedigree: a case-control study. *Br J Ophthalmol*. (2006) 90:150–3. doi: 10.1136/bjo.2005.074526
- Sadun AA, Salomao SR, Berezovsky A, Sadun F, Denegri AM, Quiros PA, et al. Subclinical carriers and conversions in Leber hereditary optic

- neuropathy: a prospective psychophysical study. *Trans Am Ophthalmol Soc.* (2006) 104:51–61.
15. Hudson G, Carelli V, Spruijt L, Gerards M, Mowbray C, Achilli A, et al. Clinical expression of Leber hereditary optic neuropathy is affected by the mitochondrial DNA-haplogroup background. *Am J Hum Genet.* (2007) 81:228–33. doi: 10.1086/519394
 16. Ventura DF, Gualtieri M, Oliveira AG, Costa MF, Quiros P, Sadun F, et al. Male prevalence of acquired color vision defects in asymptomatic carriers of Leber's hereditary optic neuropathy. *Invest Ophthalmol Vis.* (2007) 48:2362–70. doi: 10.1167/iovs.06-0331
 17. Gualtieri M, Bandeira M, Hamer RD, Costa MF, Oliveira AG, Moura AL, et al. Psychophysical analysis of contrast processing segregated into magnocellular and parvocellular systems in asymptomatic carriers of m.11778G>A Leber's hereditary optic neuropathy. *Vis Neurosci.* (2008) 25:469–74. doi: 10.1017/S0952523808080462
 18. Guy J, Shaw G, Ross-Cisneros FN, Quiros P, Salomao SR, Berezovsky A, et al. Phosphorylated neurofilament heavy chain is a marker of neurodegeneration in Leber hereditary optic neuropathy (LHON). *Mol Vis.* (2008) 14:2443–50.
 19. Shankar SP, Fingert JH, Carelli V, Valentino ML, King TM, Daiger SP, et al. Evidence for a novel x-linked modifier locus for leber hereditary optic neuropathy. *Ophthalmic Genet.* (2008) 29:17–24. doi: 10.1080/13816810701867607
 20. Ramos Cdo V, Bellucci C, Savini G, Carbonelli M, Berezovsky A, Tamaki C, et al. Association of optic disc size with development and prognosis of Leber's hereditary optic neuropathy. *Invest Ophthalmol Vis Sci.* (2009) 50:1666–74. doi: 10.1167/iovs.08-2695
 21. Sacai PY, Salomão SR, Carelli V, Pereira JM, Belfort R Jr, Sadun AA, et al. Visual evoked potentials findings in non-affected subjects from a large Brazilian pedigree of m.11778G>A Leber's hereditary optic neuropathy. *Doc Ophthalmol.* (2010) 121:147–54. doi: 10.1007/s10633-010-9241-2
 22. La Morgia C, Ross-Cisneros FN, Sadun AA, Hannibal J, Munarini A, Mantovani V, et al. Melanopsin retinal ganglion cells are resistant to neurodegeneration in mitochondrial optic neuropathies. *Brain.* (2010) 133:2426–38. doi: 10.1093/brain/awq155
 23. Barboni P, Carbonelli M, Savini G, Ramos Cdo V, Carta A, Berezovsky A, et al. Natural history of Leber's hereditary optic neuropathy: longitudinal analysis of the retinal nerve fiber layer by optical coherence tomography. *Ophthalmology.* (2010) 117:623–7. doi: 10.1016/j.ophtha.2009.07.026
 24. Barboni P, Savini G, Feuer WJ, Budenz DL, Carbonelli M, Chicani F, et al. Retinal nerve fiber layer thickness variability in Leber hereditary optic neuropathy carriers. *Eur J Ophthalmol.* (2012) 22:985–91. doi: 10.5301/ejo.5000154
 25. Pan BX, Ross-Cisneros FN, Carelli V, Rue KS, Salomao SR, Moraes-Filho MN, et al. Mathematically modeling the involvement of axons in Leber's hereditary optic neuropathy. *Invest Ophthalmol Vis Sci.* (2012) 53:7608–17. doi: 10.1167/iovs.12-10452
 26. Yee KM, Ross-Cisneros FN, Lee JG, Da Rosa AB, Salomao SR, Berezovsky A, et al. Neuron-specific enolase is elevated in asymptomatic carriers of Leber's hereditary optic neuropathy. *Invest Ophthalmol Vis Sci.* (2012) 53:6389–92. doi: 10.1167/iovs.12-9677
 27. Moura AL, Nagy BV, La Morgia C, Barboni P, Oliveira AG, Salomão SR, et al. The pupil light reflex in Leber's hereditary optic neuropathy: evidence for preservation of melanopsin-expressing retinal ganglion cells. *Invest Ophthalmol Vis Sci.* (2013) 54:4471–7. doi: 10.1167/iovs.12-11137
 28. Giordano C, Iommarini L, Giordano L, Maresca A, Pisano A, Valentino ML, et al. Efficient mitochondrial biogenesis drives incomplete penetrance in Leber's hereditary optic neuropathy. *Brain.* (2014) 137:335–53. doi: 10.1093/brain/awt343
 29. Carbonelli M, La Morgia C, Savini G, Cascavilla ML, Borrelli E, Chicani F, et al. Macular microcysts in mitochondrial optic neuropathies: prevalence and retinal layer thickness measurements. *PLoS ONE.* (2015) 10:e0127906. doi: 10.1371/journal.pone.0127906
 30. Giordano L, Deceglie S, d'Adamo P, Valentino ML, La Morgia C, Fracasso F, et al. Cigarette toxicity triggers Leber's hereditary optic neuropathy by affecting mtDNA copy number, oxidative phosphorylation and ROS detoxification pathways. *Cell Death Dis.* (2015) 6:e2021. doi: 10.1038/cddis.2015.364
 31. Carelli V, d'Adamo P, Valentino ML, La Morgia C, Ross-Cisneros FN, Caporali L, et al. Parsing the differences in affected with LHON: genetic vs. environmental triggers of disease conversion. *Brain.* (2016) 139:e17. doi: 10.1093/brain/awv339
 32. Karanjia R, Berezovsky A, Sacai PY, Cavascan NN, Liu HY, Nazarali S, et al. The photopic negative response: an objective measure of retinal ganglion cell function in patients with Leber's hereditary optic neuropathy. *Invest Ophthalmol Vis Sci.* (2017) 58:8527–33. doi: 10.1167/iovs.17-21773
 33. Carelli V, Ross-Cisneros FN, Sadun AA. Optic nerve degeneration and mitochondrial dysfunction: genetic and acquired optic neuropathies. *Neurochem Int.* (2002) 40:573–84. doi: 10.1016/S0197-0186(01)00129-2
 34. Balducci N, Savini G, Cascavilla ML, La Morgia C, Triolo G, Giglio R, et al. Macular nerve fibre and ganglion cell layer changes in acute Leber's hereditary optic neuropathy. *Br J Ophthalmol.* (2016) 100:1232–7. doi: 10.1136/bjophthalmol-2015-307326
 35. Asanad S, Tian JJ, Frousiakis S, Jiang JB, Kogachi K, Felix CM, et al. Optical coherence tomography of the retinal ganglion cell complex in leber's hereditary optic neuropathy and dominant optic atrophy. *Curr Eye Res.* (2019) 44:638–44. doi: 10.1080/02713683.2019.1567792
 36. Viswanathan S, Frishman LJ, Robson JG, Harwerth RS, Smith EL III. The photopic negative response of the macaque electroretinogram: reduction by experimental glaucoma. *Invest Ophthalmol Vis Sci.* (1999) 40:1124–36.
 37. McCulloch DL, Marmor MF, Brigell MG, Hamilton R, Holder GE, Tzekov R, et al. ISCEV Standard for full-field clinical electroretinography (2015 update). *Doc Ophthalmol.* (2015) 130:1–12. doi: 10.1007/s10633-014-9473-7
 38. Frishman L, Sustar M, Kremers J, McAnany JJ, Sarossy M, Tzekov R, et al. ISCEV extended protocol for the photopic negative response (PhNR) of the full-field electroretinogram. *Doc Ophthalmol.* (2018) 136:207–11. doi: 10.1007/s10633-018-9638-x
 39. Viswanathan S, Frishman LJ, Robson JG, Walters JW. The photopic negative response of the flash electroretinogram in primary open angle glaucoma. *Invest Ophthalmol Vis Sci.* (2001) 42:514–22.
 40. Wakili N, Horn FK, Jünemann AG, Nguyen NX, Mardin CY, Korth M, et al. The photopic negative response of the blue-on-yellow flash-electroretinogram in glaucomas and normal subjects. *Doc Ophthalmol.* (2008) 117:147–54. doi: 10.1007/s10633-008-9116-y
 41. Senger C, Moreto R, Watanabe S, Matos AG, Paula JS. Electrophysiology in glaucoma. *J Glaucoma.* (2020) 29:147–53. doi: 10.1097/IJG.0000000000001422
 42. North RV, Jones AL, Drasdo N, Wild JM, Morgan JE. Electrophysiological evidence of early functional damage in glaucoma and ocular hypertension. *Invest Ophthalmol Vis Sci.* (2010) 51:1216–22. doi: 10.1167/iovs.09-3409
 43. Gotoh Y, Machida S, Tazawa Y. Selective loss of the photopic negative response in patients with optic nerve atrophy. *Arch Ophthalmol.* (2004) 122:341–6. doi: 10.1001/archoph.122.3.341
 44. Tamada K, Machida S, Yokoyama D, Kurosaka D. Photopic negative response of full-field and focal macular electroretinograms in patients with optic nerve atrophy. *Jpn J Ophthalmol.* (2009) 53:608–14. doi: 10.1007/s10384-009-0731-2
 45. Abed E, Piccardi M, Rizzo D, Chiarelli A, Ambrosio L, Petroni S, et al. Functional loss of the inner retina in childhood optic gliomas detected by photopic negative response. *Invest Ophthalmol Vis Sci.* (2015) 56:2469–74. doi: 10.1167/iovs.14-16235
 46. Chen H, Wu D, Huang S, Yan H. The photopic negative response of the flash electroretinogram in retinal vein occlusion. *Doc Ophthalmol.* (2006) 113:53–9. doi: 10.1007/s10633-006-9015-z
 47. Matsumoto CS, Shinoda K, Yamada K, Nakatsuka K. Photopic negative response reflects severity of ocular circulatory damage after central retinal artery occlusion. *Ophthalmologica.* (2009) 223:362–9. doi: 10.1159/000227782
 48. Moon CH, Ahn SI, Ohn YH, Kwak HW, Park TK. Visual prognostic value of photopic negative response and optical coherence tomography in central retinal vein occlusion after anti-VEGF treatment. *Doc Ophthalmol.* (2013) 126:211–9. doi: 10.1007/s10633-013-9379-9
 49. Noma H, Mimura T, Kuse M, Yasuda K, Shimura M. Photopic negative response in branch retinal vein occlusion with macular edema. *Int Ophthalmol.* (2015) 35:19–26. doi: 10.1007/s10792-014-0012-z
 50. Park JC, Chau FY, Lim JJ, McAnany JJ. Electrophysiological and pupillometric measures of inner retina function in nonproliferative diabetic retinopathy. *Doc Ophthalmol.* (2019) 139:99–111. doi: 10.1007/s10633-019-09699-2

51. Moss HE, Park JC, McAnany JJ. The photopic negative response in idiopathic intracranial hypertension. *Invest Ophthalmol Vis Sci.* (2015) 56:3709–14. doi: 10.1167/iovs.15-16586
52. Park JC, Moss HE, McAnany JJ. Electroretinography in idiopathic intracranial hypertension: comparison of the pattern ERG and the photopic negative response. *Doc Ophthalmol.* (2018) 136:45–55. doi: 10.1007/s10633-017-9620-z
53. Majander A, Robson AG, João C, Holder GE, Chinnery PF, Moore AT, et al. The pattern of retinal ganglion cell dysfunction in Leber hereditary optic neuropathy. *Mitochondrion.* (2017) 36:138–49. doi: 10.1016/j.mito.2017.07.006
54. Odom JV, Bach M, Brigell M, Holder GE, McCulloch DL, Mizota A, et al. International society for clinical electrophysiology of vision. ISCEV standard for clinical visual evoked potentials: (2016 update). *Doc Ophthalmol.* (2016) 133:1–9. doi: 10.1007/s10633-016-9553-y
55. Dotto PF, Berezovsky A, Sacai PY, Rocha DM, Salomão SR. Gender-based normative values for pattern-reversal and flash visually evoked potentials under binocular and monocular stimulation in healthy adults. *Doc Ophthalmol.* (2017) 135:53–67. doi: 10.1007/s10633-017-9594-x
56. Berezovsky A, Rocha DM, Sacai PY, Watanabe SS, Cavascan NN, Salomão SR. Visual acuity and retinal function in patients with Bardet-Biedl syndrome. *Clinics (São Paulo).* (2012) 67:145–9. doi: 10.6061/clinics/2012(02)09
57. Pereira JM, Mendieta L, Sacai PY, Salomão SR, Berezovsky A. Normative values for full-field electroretinogram in healthy young adults. *Arq Bras Oftalmol.* (2003) 66:137–44. doi: 10.1590/S0004-27492003000200005
58. Berezovsky A, Karanjia R, Fernandes AG, Botelho GIS, Bueno TLN, Ferraz NN, et al. Photopic negative response using a handheld mini-ganzfeld stimulator in healthy adults: normative values, intra- and inter-session variability. *Doc Ophthalmol.* (2020). doi: 10.1007/s10633-020-09784-x
59. Schulze-Bonsel K, Feltgen N, Burau H, Hansen L, Bach M. Visual acuities “hand motion” and “counting fingers” can be quantified with the freiburg visual acuity test. *Invest Ophthalmol Vis Sci.* (2006) 47:1236–40. doi: 10.1167/iovs.05-0981
60. Moraes CT, Atencio DP, Oca-Cossio J, Diaz F. Techniques and pitfalls in the detection of pathogenic mitochondrial DNA mutations. *J Mol Diagn.* (2003) 5:197–208. doi: 10.1016/S1525-1578(10)60474-6
61. Akiyama H, Kashima T, Li D, Shimoda Y, Mukai R, Kishi S. Retinal ganglion cell analysis in Leber’s hereditary optic neuropathy. *Ophthalmology.* (2013) 120:1943–4. doi: 10.1016/j.ophtha.2013.05.031
62. Gupta P, Yee KMP, Garcia P, Rosen RB, Parikh J, Hageman GS, et al. Vitreoschisis in macular diseases. *Br J Ophthalmol.* (2011) 95:376–80. doi: 10.1136/bjo.2009.175109
63. Abegg M, Zinkernagel M, Wolf S. Microcystic macular degeneration from optic neuropathy. *Brain.* (2012) 135:e225. doi: 10.1093/brain/aws215
64. Abegg M, Dysli M, Wolf S, Kowal J, Dufour P, Zinkernagel M. Microcystic macular edema. Retrograde maculopathy caused by optic neuropathy. *Ophthalmol.* (2014) 121:142–9. doi: 10.1016/j.ophtha.2013.08.045
65. Carelli V, Carbonelli M, de Coo IF, Kawasaki A, Klopstock T, Lagrèze WA, et al. International consensus statement on the clinical and therapeutic management of leber hereditary optic neuropathy. *J Neuroophthalmol.* (2017) 37:371–81. doi: 10.1097/WNO.0000000000000570
66. Newman NJ. Hereditary optic neuropathies: from the mitochondria to the optic nerve. *Am J Ophthalmol.* (2005) 140:517–23. doi: 10.1016/j.ajo.2005.03.017
67. Lam BL. Identical twins no longer discordant for Leber’s hereditary optic neuropathy. *Arch Ophthalmol.* (1998) 116:956–7.
68. Biousse V, Brown MD, Newman NJ, Allen JC, Rosenfeld J, Meola G, et al. De novo 14484 mitochondrial DNA mutation in monozygotic twins discordant for Leber’s hereditary optic neuropathy. *Neurology.* (1997) 49:1136–8. doi: 10.1212/WNL.49.4.1136
69. Ziccardi L, Sadun F, De Negri AM, Barboni P, Savini G, Borrelli E, et al. Retinal function and neural conduction along the visual pathways in affected and unaffected carriers with Leber’s hereditary optic neuropathy. *Invest Ophthalmol Vis Sci.* (2013) 54:6893–901. doi: 10.1167/iovs.13-12894

Conflict of Interest: The authors declare that the research was conducted in the absence of any commercial or financial relationships that could be construed as a potential conflict of interest.

Copyright © 2021 Botelho, Salomão, Tengan, Karanjia, Moura, Rocha, Silva, Fernandes, Watanabe, Sacai, Belfort, Carelli, Sadun and Berezovsky. This is an open-access article distributed under the terms of the Creative Commons Attribution License (CC BY). The use, distribution or reproduction in other forums is permitted, provided the original author(s) and the copyright owner(s) are credited and that the original publication in this journal is cited, in accordance with accepted academic practice. No use, distribution or reproduction is permitted which does not comply with these terms.