


CASE REPORT

Open Access



# Fatal haemorrhage and neoplastic thrombosis in a captive African lion (*Panthera leo*) with metastatic testicular sex cord–stromal tumour

Omar Antonio Gonzales-Viera<sup>1,2</sup>, Angélica María Sánchez-Sarmiento<sup>1\*</sup> , Natália Coelho Couto de Azevedo Fernandes<sup>3</sup>, Juliana Mariotti Guerra<sup>3</sup>, Rodrigo Albergaria Ressio<sup>3</sup> and José Luiz Catão-Dias<sup>1</sup>

## Abstract

**Background:** The study of neoplasia in wildlife species contributes to the understanding of cancer biology, management practices, and comparative pathology. Higher frequencies of neoplasms among captive non-domestic felids have been reported most commonly in aging individuals. However, testicular tumours have rarely been reported. This report describes a metastatic testicular sex cord–stromal tumour leading to fatal haemorrhage and thrombosis in a captive African lion (*Panthera leo*).

**Case presentation:** During necropsy of a 16-year-old male African lion, the left testicle and spermatic cord were found to be intra-abdominal (cryptorchid), semi-hard and grossly enlarged with multiple pale-yellow masses. Encapsulated haemorrhage was present in the retroperitoneum around the kidneys. Neoplastic thrombosis was found at the renal veins opening into the caudal vena cava. Metastases were observed in the lungs and mediastinal lymph nodes. Histology revealed a poorly differentiated pleomorphic neoplasm comprised of round to polygonal cells and scattered spindle cells with eosinophilic cytoplasm. An immunohistochemistry panel of inhibin- $\alpha$ , Ki-67, human placental alkaline phosphatase, cytokeratin AE1/AE3, cKit, vimentin and S100 was conducted. Positive cytoplasmic immunolabeling was obtained for vimentin and S100.

**Conclusions:** The gross, microscopic and immunohistochemical findings of the neoplasm were compatible with a poorly differentiated pleomorphic sex cord–stromal tumour. Cause of death was hypovolemic shock from extensive retroperitoneal haemorrhage and neoplastic thrombosis may have contributed to the fatal outcome. To our knowledge, this is the first report of sex cord–stromal tumour in non-domestic felids.

**Keywords:** Immunohistochemistry, *Panthera leo*, Sex cord–stromal gonadal tumour

## Background

The study of neoplasia in wildlife species contributes to the understanding of cancer biology, species management [1] and comparative pathology due to the diverse cancer presentations and complementary diagnostic

techniques such as immunohistochemistry in non-domestic species. Studies of tumour prevalence in captive felids are scarce and originate from zoo collections, but suggest high frequencies of neoplasia, up to 51% [2–4]. Nevertheless, testicular tumours have rarely been reported. Those previously reported include: Sertoli cell tumour in a snow leopard (*Panthera uncia*) [5], a clouded leopard (*Neofelis nebulosa*) [6], an Amur tiger (*Panthera tigris altaica*) [7], and a jungle cat (*Felis chaus*) with multiple neoplasms [8]; and seminoma in a clouded leopard

\*Correspondence: amssarmiento@yahoo.com.br

<sup>1</sup> Laboratório de Patologia Comparada de Animais Selvagens, Departamento de Patologia, Faculdade de Medicina Veterinária e Zootecnia, Universidade de São Paulo, São Paulo, SP 05508270, Brazil  
Full list of author information is available at the end of the article

[9], snow leopards and a tiger [3, 10]. Studies indicate that older non-domestic felids are more likely to develop testicular neoplasms than juveniles as is recognized in other species. Although, testicular neoplasms are rarely seen in domestic cats, seminoma, Sertoli cell and interstitial cell tumours have been reported [11]. Testicular neoplasms are most commonly found in dogs, with interstitial cell tumours occurring mainly in mature and old animals [11]. In dogs, the three main testicular neoplasms are the two types of sex cord–stromal tumours: the Sertoli cell tumour (sustentacular) and interstitial (endocrine) Leydig cell tumour, and the germ cell tumour: seminoma. The next most common type is the mixed germ cell–sex cord stromal neoplasm (gonadoblastoma) [11]. This study describes a case of metastatic testicular sex cord–stromal tumour with fatal haemorrhage and neoplastic thrombosis in an African lion (*Panthera leo*).

### Case presentation

A 16-year-old male African lion was presented for necropsy to the School of Veterinary Medicine and Animal Sciences, University of São Paulo, Brazil. The animal had lived for 13 years in a circus and was then transferred to an exotic felid sanctuary. According to the sanctuary veterinarian, the day before death the animal appeared depressed, regurgitated, and was ataxic, falling multiple times. An unknown dose of morphine was administered and the animal died 5 h later. At necropsy, both kidneys were surrounded by clotted blood in the retroperitoneum (Fig. 1a). The left testicle and spermatic cord were found intra-abdominal (cryptorchid) and grossly enlarged (30 × 9 cm) (Fig. 1a, b) compared to the right testicle (10 × 1.5 cm) (Fig. 1c), which was found in the scrotum. The enlarged left testicle was semi-hard with multiple yellow nodules from 0.5 to 6 cm in diameter involving the epididymis, pampiniform plexus, and deferent duct (Fig. 1b). On section, the masses were white to grey heterogeneous and vascular. Furthermore, a thrombus of 5 × 1.5 cm was found at the opening of the renal veins into the caudal vena cava (Fig. 1d). The lungs and mediastinal lymph nodes exhibited multiple semi-soft white nodules from 1 to 5 cm in diameter, consistent with metastases.

Samples were fixed in 10% neutral buffered formalin, processed by routine methods, embedded in paraffin wax, sectioned at 4 µm and stained with haematoxylin and eosin (HE) and periodic acid Schiff reaction (PAS). Immunohistochemistry against inhibin-α, Ki-67, human placental alkaline phosphatase (PLAP), cytokeratin AE1 + AE3, cKit, vimentin and S100 was carried out. Heat induced epitope retrieval was performed at 120 °C (pressure cooker) for 3 min in 10 mmol/L citrate buffer, pH 6.0. All primary antibodies were incubated overnight

at 4 °C. For amplification and detection, the horseradish peroxidase polymer system (Hidex detection<sup>®</sup>, Cell Marque, Rocklin, CA, USA) and the avidin–biotin complex (Vectastain<sup>®</sup>, Vector Laboratories, Burlingame, CA, USA; for PLAP) were employed with 3,3'-diaminobenzidine as the chromogen and Harris's Haematoxylin for counterstaining. Antibodies were tested with an internal control (cells expected to display positivity in lion tissues), as well as human and/or another felid (tiger) tissues as positive controls (Table 1).

Histologically, a highly cellular poorly differentiated pleomorphic neoplasm was present at the left testicle, composed predominantly of round to polygonal cells with scattered spindle cells (Fig. 2a) and “signet ring” cells (Fig. 2b). Neoplastic cells had moderate to abundant eosinophilic cytoplasm, were poorly delineated with round nuclei, fine chromatin and prominent nucleoli. Marked anisocytosis, anisokaryosis, karyomegaly (Fig. 2c), and a mitotic rate of 5 mitotic figures/high-power field (40 ×) was observed (Microscope Olympus, Model BX40). Multiple foci of mononuclear cell infiltration and mineralization were seen in the mass. Metastases had similar histologic features to the primary tumour. At the openings of the renal veins into the caudal vena cava, the thrombus showed multiple clusters of neoplastic cells attached to the luminal surface, surrounded by fibrin, erythrocytes and leukocytes (Fig. 2d). The right testicle was atrophied with no evidence of active spermatogenesis. Other diagnoses included multiple peribiliary cysts and proliferative glomerulonephritis with focally extensive erosive pyelitis. Neoplastic cells were PAS-negative, and presented strong positive cytoplasmic immunolabeling for vimentin (Fig. 2e) and S100 (Fig. 2f) immunohistochemistry. Antibody specificity, dilution, positive controls and immunohistochemistry results are displayed in Table 1.

### Discussion and conclusions

Considering the gross, microscopic and immunohistochemical findings, the neoplasm was diagnosed as a poorly differentiated pleomorphic sex cord–stromal tumour [12]. This classification has only been used in human medicine with support from immunohistochemistry with regard to differential diagnoses [13]. PLAP is a widely used antibody for seminoma diagnosis in humans and in domestic dogs. Classical seminoma is the predominant form in humans, expresses the germ cell markers PLAP and cKit, and is PAS-positive. The spermatocytic seminoma is derived from more differentiated cells and is the predominant form of seminoma in dogs [14–16]. The spermatocytic seminoma is PAS and vimentin negative and does not, or only focally, express PLAP and cKit in humans [17, 18]. cKit also has shown marked positivity in



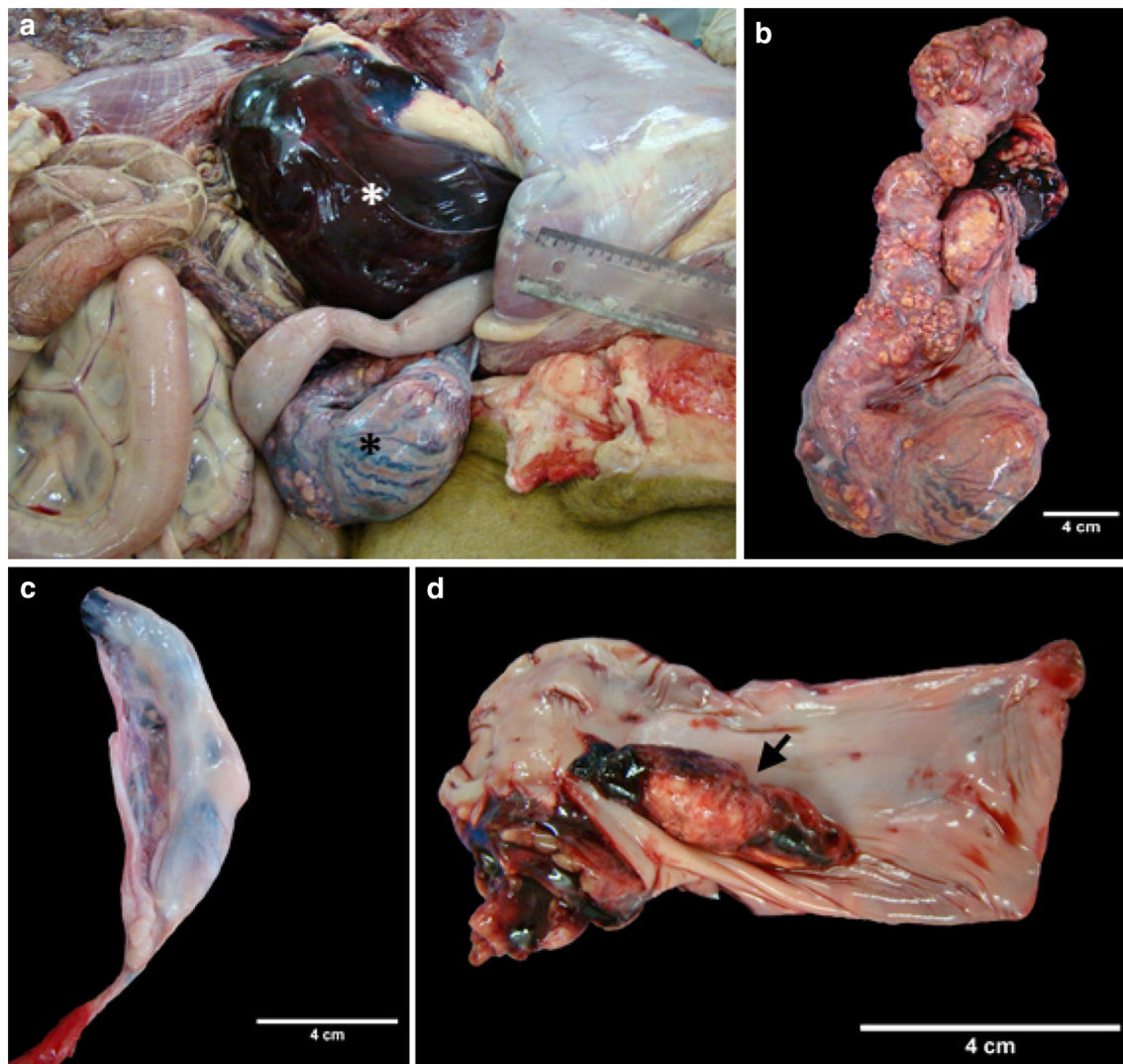

**Fig. 1** Gross images, African lion. **a** Abdominal cavity, note marked encapsulated haemorrhage on the parietal sub-peritoneum around the left kidney (white asterisk) and enlarged left testicle (black asterisk). **b** Enlarged left testicle exhibiting multiple yellow nodules involving the epididymis, pampiniform plexus, and deferent duct. **c** Right testicle evidencing decreased size. **d** Marked thrombus at the opening of the renal veins into the caudal vena cava (arrow)

**Table 1 Immunohistochemistry panel: specificity, positive control, dilution and result for each antibody used for analyses**

Primary antibody	Antibody specificity	Positive control	Dilution	Result
Vimentin	Clone V9 (Invitrogen <sup>®</sup> )	Internal (mesenchymal cells; fibroblasts lion)	1:2000/1500	(+)
S100	Polyclonal (Dako <sup>®</sup> )	Human intestine and tiger intestine (neural plexus)	1:5000	(+)
PLAP	Clone 8A9 (Dako <sup>®</sup> )	Human and tiger testicle (placental alkaline phosphatase in germ cells)	1:200	(-)
Inhibin	Clone Bc/R1 (Biocare <sup>®</sup> )	Human and tiger testicle (stromal and sex cord cells)	1:200	NI
Cytokeratin AE1 + AE3	Clone Isotyp IgG1 (Biocare <sup>®</sup> )	Human intestine and tiger intestine (epithelium)	1:1000	(-)
cKit/CD117	Clone YR145 (Cell Marque <sup>®</sup> )	Skin metastasis of human gastrointestinal stromal tumour and lion skin (cutaneous mastocytes)	1:500	(-)
Ki67	Clone MIB-1 (Dako <sup>®</sup> )	Human tonsil (tonsillar epithelium) and tiger intestine (epithelium)	1:100	NI

NI no-immunoreactivity





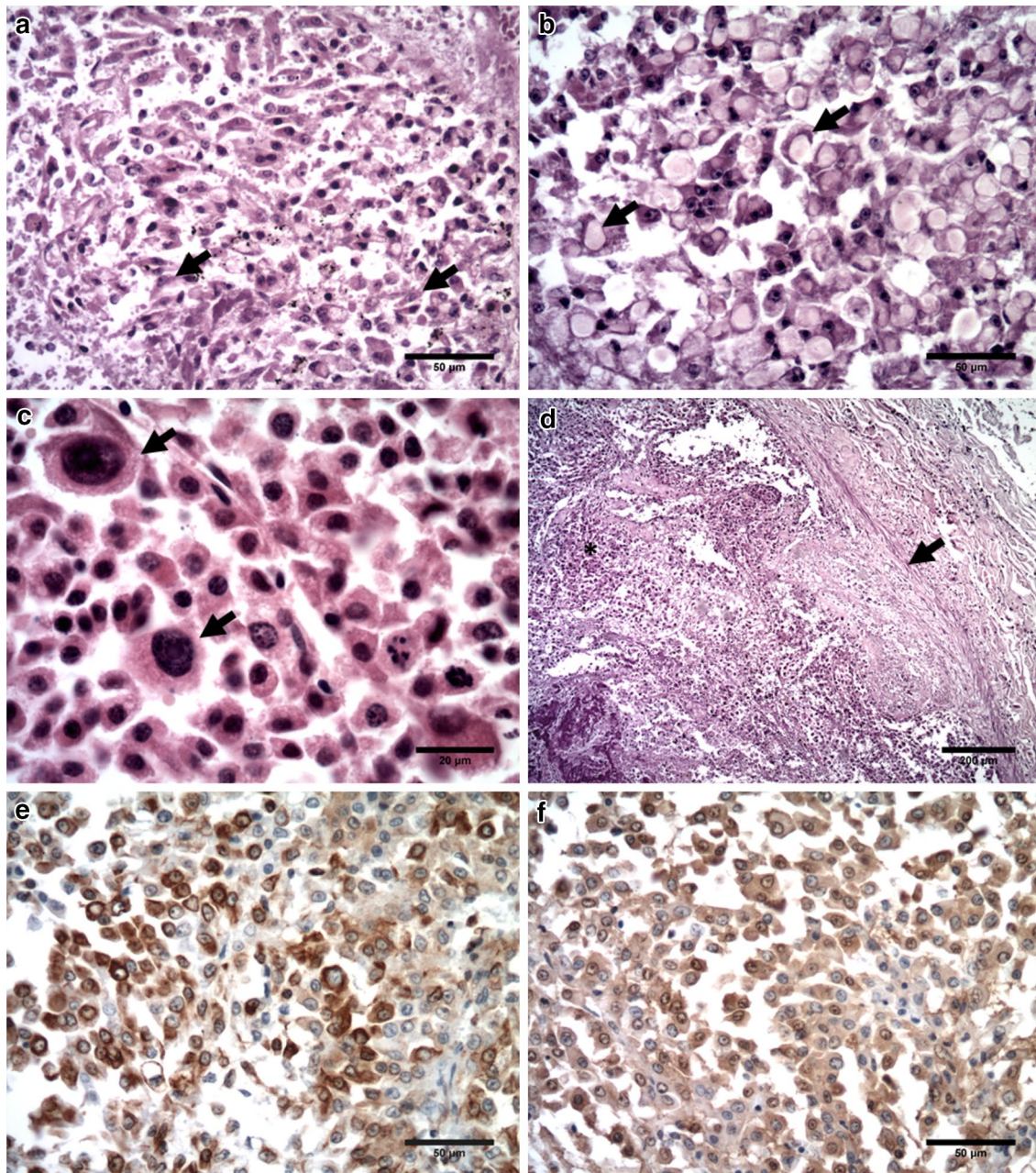

**Fig. 2** Microscopic images, neoplasm seen at the left testicle is poorly differentiated and pleomorphic composed of **a** round to polygonal cells with eosinophilic cytoplasm and scattered spindle cells (arrows), HE and **b** signet ring cells (arrows), HE. **c** Marked anisocytosis, anisokaryosis and karyomegaly (arrows) was noted in the neoplastic cells, HE. **d** Histological section of the neoplastic thrombus at a renal vein, the attachment is composed of fibrin (arrow). The lumen is occluded by a meshwork of tumour cells with fibrin (asterisk), HE. **e** Tumour cells shown strong cytoplasmic positive immunolabeling for vimentin. **f** Cytoplasm of neoplastic cells was positive for S100

spermatocytic seminoma in humans [19]. Seminomas are mostly negative for cytokeratin AE1/AE3 [17, 20, 21] and S-100 [22], while Sertoli and Leydig cell tumours have a variable response for cytokeratin AE1/AE3 [23].

Because the histological and immunohistochemical features excluded the germ cell component, a poorly

differentiated Leydig/Sertoli or sex cord–stromal neoplasm was considered. Occasional tumours of the testicles are considered in the sex cord–stromal tumour category, but as they do not fit into more specific categories, they are considered unclassified [24]. Some sex cord–stromal tumours are cytokeratin negative and

label positive for S100 [22, 25], including those unclassified [12] and comprised predominantly of spindle cells [13]. Inhibin is a sensitive marker for sex cord–stromal tumours in humans [23] and Ki-67 is an important marker of proliferation, used for evaluating the prognosis of testicular neoplasms in several species such as dogs [26]. Inhibin and Ki-67 showed no immunoreactivity in the lion tissues in this study, either due to a lack of cross reactivity between the antibodies clones Bc/R1 (Inhibin) and MIB-1 (Ki-67) and the equivalent protein in lion's tissues, or by a decrease/impairment of immunorecognition by processing conditions: e.g., xylene and/or paraffin infiltration, 10% neutral buffered formalin along with fixation time progression [27].

Sex cord–stromal tumours; Sertoli or Leydig cells tumours comprise a small percentage (~ 4%) of testicular neoplasms in men [12]. Unclassified sex cord–stromal tumours of the testicles are extremely rare in men [12] and should be considered to have a malignant potential [24]. Old age and cryptorchidism are important contributing factors to the development of testicular neoplasms, especially in dogs [11]. Sertoli cell tumours are the most common, especially when testicles are retained in the abdomen. Seminomas, the second most common neoplasm occurs mostly in inguinal retained testicles [11]. Cryptorchidism plays a role in the development of interstitial cell tumours in stallions and probably also in cats [11, 28]. Testicular tumour is 3–5% more likely in cases of cryptorchidism in humans [29]. Cryptorchidism is one of the most common abnormalities of the male reproductive system in humans and the most common in domestic cats [11]. Bilateral and multiple testicular tumours are relatively common, but metastases are rare [11]. Neoplasia in a retained testicle may be identified late in development, and they may become large and metastasize widely [11]. Sex cord stromal tumour, such as Sertoli cell tumour may infiltrate tissues adjacent to the testis, invade local vasculature and colonize adjacent lymph nodes and internal organs [28].

Thrombosis and haemorrhage are two major complications reported in cancer patients [30]. Thrombogenesis is based on Virchow's triad: aberrant blood flow, loss of vascular integrity and altered blood components [31]. Neoplastic cells can activate the clotting system directly generating thrombin or indirectly by stimulating mononuclear cells to synthesize and express various pro-coagulants or by injuring endothelial cells and increasing coagulability [32]. Among humans with testicular tumours, those with germ cell tumours are at higher risk of thromboembolic events than those with non-germ cell tumours [33]. In germ cell tumours, metastases in the retro-peritoneum may invade or obstruct adjacent structures including the inferior vena cava [34, 35].

Involvement of the inferior vena cava in human germ cell tumours is uncommon [36]. In men, sex cord stromal tumour may mimic germ cell tumour and is occasionally aggressive [12].

The large size of the tumour in the lion, metastasis to the lung and mediastinal lymph nodes and thrombosis at the opening of the renal veins into the caudal vena cava may explain the behaviour and course of the neoplasm. In lions, a wide variant of carcinomas have been described to have metastasized [3, 37–40]. Pathological findings reported in other cases of testicular tumours in wild felids have included epistaxis [10] and pulmonary thrombosis [6], but this is the first report of a caudal vena cava thrombotic episode.

A metastatic sex cord–stromal tumour has not been previously reported in non-domestic felids. The severe perirenal retroperitoneal haemorrhage caused hypovolemic shock and is assumed to have been the cause of death of the lion.

#### Authors' contributions

OGV and JLCD performed the necropsy. OGV, NCCAF, JMG and JLCD performed the histological examination. AMSS and RAR performed the immunohistochemical analyzes. AMSS drafted the manuscript. All authors gave substantial input to the manuscript. All authors read and approved the final manuscript.

#### Author details

<sup>1</sup> Laboratório de Patologia Comparada de Animais Selvagens, Departamento de Patologia, Faculdade de Medicina Veterinária e Zootecnia, Universidade de São Paulo, São Paulo, SP 05508270, Brazil. <sup>2</sup> Present Address: Department of Pathology, Microbiology and Immunology, University of California, Davis, USA. <sup>3</sup> Centro de Patologia, Instituto Adolfo Lutz, São Paulo, SP 01246000, Brazil.

#### Acknowledgements

We would like to thank Renata F. Santos, Marina O. Cesar, and Ralph E. T. Vanstreels for assisting during necropsy. We thank Dr. Barbara C. Shock and Dr. Daphne R. Pringle for their insights that helped to improve our manuscript.

#### Competing interests

The authors declare that they have no competing interests.

#### Availability of data and materials

All data generated or analysed during this study are included in this published article.

#### Consent for publication

Not applicable.

#### Ethics approval and consent to participate

Not applicable.

#### Funding

Not applicable.

#### Publisher's Note

Springer Nature remains neutral with regard to jurisdictional claims in published maps and institutional affiliations.

Received: 20 February 2017 Accepted: 8 October 2017

Published online: 13 October 2017



## References

- McAloose D, Newton AL. Wildlife cancer: a conservation perspective. *Nat Rev Cancer*. 2009;9:517–26.
- Lombard LS, Witte EJ. Frequency and types of tumors in mammals and birds of the Philadelphia Zoological Garden. *Cancer Res*. 1959;19:127–41.
- Owston MA, Ramsay EC, Rotstein DS. Neoplasia in felids at the Knoxville Zoological Gardens, 1979–2003. *J Zoo Wildl Med*. 2008;39:608–13.
- Junginger J, Hansmann F, Herder V, Lehmbecker A, Peters M, Beyerbach M, et al. Pathology in captive wild felids at German Zoological Gardens. *PLoS ONE*. 2015;10:e0130573.
- Effron M, Griner L, Benirschke K. Nature and rate of neoplasia found in captive wild mammals, birds, and reptiles at necropsy. *J Natl Cancer Inst*. 1977;59:185–98.
- Griner L. Pathology of zoo animals: a review of necropsies conducted over a fourteen-year period at the San Diego Zoo and San Diego Wild Animal Park. San Diego: Zoological Society of San Diego; 1983.
- Scudamore CL, Meredith AL. Sertoli cell tumour in an Amur tiger. *J Comp Pathol*. 2001;124:79–82.
- Sagartz JW, Garner FM, Sauer RM. Multiple neoplasia in a captive Jungle cat (*Felis chaus*) thyroid adenocarcinoma, gastric adenocarcinoma, renal adenoma, and sertoli cell tumor. *J Wildl Dis*. 1972;8:375–80.
- Wallach JD, Boever WJ. Diseases of exotic animals: medical and surgical management. Philadelphia: Saunders; 1983.
- Doster AR, Armstrong DL, Bargar TW. Seminoma and parathyroid adenoma in a Snow leopard (*Panthera unica*). *J Comp Pathol*. 1989;100:475–80.
- Foster RA. Male genital system. In: Maxie MG, editor. *Jubb, Kennedy Palmer's. Pathology of domestic animals*, vol. 3. 6th ed. Philadelphia: Elsevier Saunders; 2016. p. 465–510.
- Cheville JC. Classification and pathology of testicular germ cell and sex cord–stromal tumors. *Urol Clin*. 1999;26(3):595–609.
- Tarjã M, Sarkissov G, Tot T. Unclassified sex cord/gonadal stromal testis tumor with predominance of spindle cells. *Acta Pathol Microbiol Immunol Scand*. 2006;114:465–9.
- Bush JM, Gardiner DW, Palmer JS, Rajpert-De Meyts E, Veeramachaneni DNR. Testicular germ cell tumours in dogs are predominantly of spermatocytic seminoma type and are frequently associated with somatic cell tumours. *Int J Androl*. 2011;34:288–95.
- Hohšteter M, Artuković B, Severin K, Kurilj A, Beck A, Šoštarić-Zuckermann I-C, et al. Canine testicular tumors: two types of seminomas can be differentiated by immunohistochemistry. *BMC Vet Res*. 2014;10:169.
- Thorvaldsen TE, Nødtvedt A, Grotmol T, Gunnes G. Morphological and immunohistochemical characterisation of seminomas in Norwegian dogs. *Acta Vet Scand*. 2012;54:52.
- Cummings OW, Ulbright TM, Eble JN, Roth LM. Spermatocytic seminoma: an immunohistochemical study. *Hum Pathol*. 1994;25:54–9.
- Stoop H, Honecker F, van de Geijn GJM, Gillis AJM, Cools MC, de Boer M, et al. Stem cell factor as a novel diagnostic marker for early malignant germ cells. *J Pathol*. 2008;216:43–54.
- Haroon S, Tariq MU, Fatima S, Kayani N. Spermatocytic seminoma: a 21 years' retrospective study in a tertiary care hospital in Pakistan. *Int J Clin Exp Pathol*. 2013;6:2350–6.
- Ulbright TM, Young RH. Seminoma with tubular, microcystic, and related patterns: a study of 28 cases of unusual morphologic variants that often cause confusion with yolk sac tumor. *Am J Surg Pathol*. 2005;29:500–5.
- Sung M-T, MacLennan GT, Cheng L. Retroperitoneal seminoma in limited biopsies: morphologic criteria and immunohistochemical findings in 30 cases. *Am J Surg Pathol*. 2006;30:766–73.
- Emerson RE, Ulbright TM. The use of immunohistochemistry in the differential diagnosis of tumors of the testis and paratestis. *Semin Diagn Pathol*. 2005;22:33–50.
- Iczkowski KA, Bostwick DG, Roche PC, Cheville JC. Inhibin A is a sensitive and specific marker for testicular sex cord–stromal tumors. *Mod Pathol*. 1998;11:774–9.
- Young RH. Sex cord–stromal tumors of the ovary and testis: their similarities and differences with consideration of selected problems. *Mod Pathol*. 2005;18(Suppl 2):81–98.
- Renshaw AA, Gordon M, Corless CL. Immunohistochemistry of unclassified sex cord–stromal tumors of the testis with a predominance of spindle cells. *Mod Pathol*. 1997;10:693–700.
- Papaioannou N, Psalla D, Zavlaris M, Loukopoulos P, Tziris N, Vlemmas I. Immunohistochemical expression of dogTERT in canine testicular tumours in relation to PCNA, ki67 and p53 expression. *Vet Res Commun*. 2009;33:905–19.
- Otali D, Stockard CR, Oelschlager DK, Wan W, Manne U, Watts SA, et al. The combined effects of formalin fixation and individual steps in tissue processing on immuno-recognition. *Biotech Histochem*. 2009;84:223–47.
- MacLachlan NJ, Kennedy PC. Tumors of the genital systems. In: Meuten D, editor. *Tumors in domestic animal*. 4th ed. Ames: Iowa state press; 2002. p. 547–73.
- Richie JP. Neoplasms of the testis. In: Walsh PC, Retik AB, Stamey TA, Vaughan ED, editors. *Campbell's Urol*. 6th ed. Philadelphia: W.B. Saunders Company; 1992. p. 1222–63.
- DeSancho MT, Rand JH. Bleeding and thrombotic complications in critically ill patients with cancer. *Oncol Crit Care*. 2001;17:599–622.
- Kwaan HC, Vicuna B. Thrombosis and bleeding in cancer patients. *Oncol Rev*. 2007;1:14–27.
- Prandoni P, Piccioli A, Girolami A. Cancer and venous thromboembolism: an overview. *Haematologica*. 1999;84:437–45.
- Piketty A-C, Fléchon A, Laplanche A, Nouyrigat E, Droz J-P, Théodore C, et al. The risk of thrombo-embolic events is increased in patients with germ-cell tumours and can be predicted by serum lactate dehydrogenase and body surface area. *Br J Cancer*. 2005;93:909–14.
- Hassan B, Tung K, Weeks R, Mead GM. The management of inferior vena cava obstruction complicating metastatic germ cell tumors. *Cancer*. 1999;85:912–8.
- Leslie JA, Stegemann L, Miller AR, Thompson IM. Metastatic seminoma presenting with pulmonary embolus, inferior vena caval thrombosis, and gastrointestinal bleeding. *Urology*. 2003;62:144.
- Husband JE, Bellamy EA. Unusual thoracoabdominal sites of metastases in testicular tumors. *Am J Roentgenol*. 1985;145:1165–71.
- Lepri E, Sforza M, Chiara B, Vitellozzi G. Cholangiocarcinoma of intrahepatic bile ducts with disseminated metastases in an African lion (*Panthera leo*). *J Zoo Wildl Med*. 2013;44:509–12.
- Cagnini DQ, Salgado BS, Linardi JL, Grandi F, Rocha RM, Rocha NS, et al. Ocular melanoma and mammary mucinous carcinoma in an African lion. *BMC Vet Res*. 2012;8:176.
- Dorso L, Risi E, Triau S, Labrut S, Nguyen F, Guigand L, et al. High-grade mucoepidermoid carcinoma of the mandibular salivary gland in a lion (*Panthera leo*). *Vet Pathol*. 2008;45:104–8.
- Sakai H, Yanai T, Yonemaru K, Hirata A, Masegi T. Gallbladder adenocarcinomas in two captive African lions (*Panthera leo*). *J Zoo Wildl Med*. 2003;34:302–6.