



Citation: Sundberg JP, Pratt CH, Goodwin LP, Silva KA, Kennedy VE, Potter CS, et al. (2020)
Keratinocyte-specific deletion of SHARPIN induces atopic dermatitis-like inflammation in mice. PLoS ONE 15(7): e0235295. https://doi.org/10.1371/journal.pone.0235295

Editor: Michel Simon, INSERM, FRANCE

Received: February 17, 2020

Accepted: June 12, 2020

Published: July 20, 2020

Copyright: © 2020 Sundberg et al. This is an open access article distributed under the terms of the Creative Commons Attribution License, which permits unrestricted use, distribution, and reproduction in any medium, provided the original author and source are credited.

Data Availability Statement: All data pertaining to the new strain will be available on The Jackson Laboratory's website for finding mice (https:// www.jax.org/mouse-search). This includes access to the mice and details on genotyping, etc.

Funding: JPS, HH R01 AR049288 National Institutes of Health NIAMS https://www.niams.nih.gov/. The sponsors and funders played no role in the study design, data collection, analysis, decision to publish, or preparation of the manuscript. JPS CA034196 National Institutes of Health NCI https://www.nih.gov/about-nih/what-we-do/nih-almanac/

RESEARCH ARTICLE

Keratinocyte-specific deletion of SHARPIN induces atopic dermatitis-like inflammation in mice

John P. Sundberg 1*, C. Herbert Pratt, Leslie P. Goodwin 1, Kathleen A. Silva, Victoria E. Kennedy, Christopher S. Potter, Anisa Dunham, Beth A. Sundberg 1, Harm Hogen Esch 1,2

- 1 The Jackson Laboratory, Bar Harbor, ME, United States of America, 2 Department of Comparative Pathobiology, College of Veterinary Medicine, Purdue University, West Lafayette, IN, United States of America
- * john.sundberg@jax.org

Abstract

Introduction

Spontaneous mutations in SHANK-associated RH domain interacting protein (*Sharpin*) result in a chronic proliferative dermatitis (allele symbol: *cpdm*) phenotype in two different strains of laboratory mice (C57BL/KaLawRij-*Sharpin*^{cpdm}/RijSunJ and CBy.OcB3/Dem-*Sharpin*^{cpdm-Dem}) [1, 2]. In the *Sharpin*^{cpdm} mutant mice, a single base pair deletion was observed resulting in a shift of the open reading frame predicted to cause an early stop codon beginning at position 624 (numbered sequence is based on Ensembl cDNA transcript ENSMUST00000023211). The *Sharpin*^{cpdm-Dem} mutants there was a C to A transition at position 434 in Exon 1 followed by a 14-bp deletion where the 14-bp deletion disrupted the reading frame resulting in an early stop codon. Western blot analysis confirmed loss of SHARPIN protein resulting in both alleles being null mutations [2].

national-cancer-institute-nci. The sponsors and funders played no role in the study design, data collection, analysis, decision to publish, or preparation of the manuscript.

Competing interests: The authors have declared that no competing interests exist.

Abbreviations: cIAP1/2, Cellular Inhibitor of Apoptosis Protein 1/2; cpdm, chronic proliferative dermatitis mutant mouse allele of Sharpin, Crerecombinase, a tyrosine recombinaseenzymederived from theP1 bacteriophage; Cyc1, cytochrome c-1; flt, flippase; frt, flippase recognition target; Loxp, locus of crossover in P1; LUBAC, linear ubiquitination assembly complex; Maf1, MAF1 homolog, negative regulator of RNA polymerase III; neo, neomycin resistance; PGK-neo, phosphoglycerine kinaseneomycin resistance; PTEN, phosphatase and tensin homolog; RIPK1, receptor (TNFRSF)interacting serine-threonine kinase 1; Sharpin/ SHARPIN, (gene/protein) SHANK-associated RH domain interactor; Sharpin-/, B6(Cg)-Tyrc-2J Sharpintm1Sun/Sun; TNFR1, tumor necrosis factor receptor superfamily, member 1a; Tyr, tyrosinase gene; UBL, ubiquitin-like domain.

In both mutant mouse strains, homozygous mutants develop a severe, chronic, autoinflammatory disease, affecting multiple organs but especially the skin, where it is typified by progressive epidermal hyperplasia, marked apoptosis of keratinocytes, and a mixed, primarily eosinophilic, dermal inflammation. Homozygous mutant mice exhibit multi-organ eosinophilic inflammation, defective T_H1 cytokine production, abnormal T cell development, diminished immunoglobulin isotype switching, splenomegaly, early regression of Peyer's patches, and an absence of B cell follicles, follicular dendritic cells, and germinal centers in secondary lymph organs [3–5]. This phenotype is consistent in both spontaneous null alleles; however, CBy.OcB3/Dem-Sharpin^{cpdm-Dem} mice have a more rapid onset of symptoms and a shorter lifespan, reflecting strain specific effects [6].

SHARPIN is a highly conserved protein that is widely expressed in cells and tissues of mammalian species. It contains three domains, an amino-terminal coiled-coil (CC) domain, an ubiquitin-like (UBL) domain, and an Npl4 zinc finger (NZF) domain [7-9]. SHARPIN was originally described as a structural component of the postsynaptic density of the excitatory synapse in the rat brain where it interacts with SHANK proteins via its CC domain [10]. More recently, SHARPIN was identified as a component of the linear ubiquitin chain assembly complex (LUBAC) which is required for activation of the NFkB signaling pathway [11–14]. LUBAC is composed of an E3 ubiquitin ligase, RING finger protein 31 (RNF31, also known as HOIP), associated with RanBP-type and C3HC4-type zinc finger-containing protein 1 (RBCK1, also known as HOIL1) and SHARPIN. TNF induced cell death is a driver of the cell death seen in the skin of Sharpin^{cpdm} mice as evidenced by the sensitivity of SHARPIN-deficient cells to TNF-induced necroptosis and the lack of dermatitis in TNF-deficient Sharpin^{cpdm} mice [15, 16] TNFR1 results in recruitment of LUBAC to a signaling complex that initiates NFkB signaling. LUBAC catalyzes the addition of linear ubiquitin chains, connected by Met1 linkages, to RIPK1 and NEMO. The degree of ubiquitination is carefully controlled by deubiquitinases, in particular the ubiquitin carboxyl-terminal hydrolase CYLD that hydrolyzes Lys63 and Met1 linkages, and OTULIN that is specific for linear ubiquitin chains [17–19]. Preliminary observations of compound mutant mice (Sharpin^{cpdm} and Cyld^{tm1Scs}) suggest that the Sharpin^{cpdm} phenotype may be due to the failure to inactivate CYLD (https://www.biorxiv.org/ content/10.1101/2020.01.27.919076v1.full). Genetically determined deficiencies in RNF31 and RBCK1 cause immune deficiency, autoinflammatory disease, and glycogen storage disease in human patients [20-23], whereas absence of OTULIN has been reported in six patients with an autoinflammatory syndrome [24, 25].

Fibroblasts, B cells, and dendritic cells isolated from patients or mice deficient in LUBAC components have decreased NFkB signaling in response to TNF and TLR agonists resulting in decreased activation and secretion of cytokines. These findings seem inconsistent with the inflammatory phenotype of LUBAC-deficient patients and mice. Similarly, the association of autoinflammatory disease with both increased and decreased linear ubiquitination and the coexistence of immunodeficiency and autoinflammation in RNF31- and RBCK1-deficient patients seem contradictory. Fibroblasts from patients multi-organ autoinflammation, immunodeficiency, and amylopectinosis due to loss of function mutations in RBCK1 and RNF31 exhibited diminished IL1B- and TNF-induced NFκB activation yet monocytes were hyperresponsive to IL1B [26]. These observations point to tissue and cell-specific roles of factors associated with linear ubiquitination. This is also suggested by the reduced response to IL1B in fibroblasts and increased response in whole blood or monocyte cultures from patients with RBCK1- and RNF31-deficiency [21]. In *Sharpin^{cpdm}* mice IL1B modulates the cutaneous inflammation [27]. In addition to the role of SHARPIN as a structural component of the excitatory synapse and of LUBAC, SHARPIN suppresses B1-integrin activation [28, 29]. There are many other molecular pathways affected directly and indirectly [15, 16, 30–34].

To date, absence of SHARPIN has not been reported in human patients. However, autosomal defects in LUBAC, which SHARPIN is part of, are associated with autoinflammatory and immunodeficiency diseases in humans [35]. Increased expression of SHARPIN was reported in different types of cancers in human patients and appears to be associated with increased malignant behavior [36–41]. This may be in part due to its role in increasing neovascularization in cancer models [42].

The mechanism of carbon tetrachloride and acetaminophen-induced hepatic cirrhosis in mice was shown to be the effects of reduction of SHARPIN in the liver of treated mice [43] and it may play a role in nonalcoholic steatohepatitis [44].

The complex phenotype affecting multiple organ systems evidenced in *Sharpin* mutant mice suggests that *Sharpin* function may vary according to cell type. Many of the studies that detail the biochemical studies of SHARPIN function cited above were done *in vitro* using immortalized mouse embryonic fibroblast cell cultures. In primary cell cultures SHARPIN deficiency sensitized mouse and human keratinocytes as well as mouse embryonic fibroblasts to TNF-induced apoptosis [15]. We hypothesized that the variation in results was because the mouse *Sharpin* gene is primarily expressed in keratinocytes not fibroblasts. To investigate this, a conditional *Sharpin* null (B6(Cg)-*Tyr*^{c-2J} *Sharpin*^{tm1Sun}/Sun) was created that developed large differences in disease severity, anatomic involvement, to normality depending upon which *cre*-recombinase was used indicating anatomic site specificity.

Methods and materials

Source and management of mice

All mice were maintained in the humidity, temperature, and light cycle (12:12) controlled vivarium under specific pathogen-free conditions (http://jaxmice.jax.org/genetichealth/health_program.html). Mice were housed in double-pen polycarbonate cages (330 cm² floor area) at a maximum capacity of four mice per pen. Mice were allowed free access to autoclaved food (NIH 31, 6% fat; LabDiet 5K52, Purina Mills, St. Louis, MO) and acidified water (pH 2.8–3.2). All work was done with the approval of The Jackson Laboratory Animal Care and Use Committee under approval number 07005.

All mice used in these studies were obtained from or created at The Jackson Laboratory (Bar Harbor, ME). The neo cassette was removed by reciprocal matings between homozygous B6(Cg)-Tyr^{c-2J} (stock no. 000058), B6(Cg)-Sharpin^{tm1Sun}/Sun to create an albino strain. Mice negative for the *neo* cassette were bred back to the strain of origin, B6(Cg)-Tyr^{c-2J}/J to remove the flp allele and mice heterozygous for Sharpin and flp negative were mated to produce a homozygous colony. B6. Cg-Tg(ACTFLPe)9205Dym/J (stock no. 005703), both homozygous female and male mice, were mated to homozygous female and male B6(Cg)-Tyr^{c-2J} Sharpin^{tm1.1Sun}/Sun mice to remove the neo cassette (stock no. 012631). The resulting mice were crossed with BALB/c-Tg(CMV-cre)1Cgn/J (stock no. 003465) or B6.C-Tg(CMV-cre)1Cgn/J (stock no. 006054) to remove Sharpin expression in all cells (ubiquitous expression). In order to only remove Sharpin expression from keratinocytes, B6(Cg)- Tyr^{c-2J} $Sharpin^{tm1Sun}$ /Sun with the neo removed were crossed with STOCK Tg(KRT14-cre)1Amc/J (stock no. 004782). To eliminate Sharpin expression from adipocytes, hemizygous male B6.FVB-Tg(Adipoq-cre) 1Evdr/J (stock no. 010803) mice were mated to female B6(Cg)-Tyr^{c-2J} Sharpin^{tm1Sun}/Sun. To remove Sharpin from fibroblasts the mice were crossed with BALB/c-Tg(S100a4-cre)1Eng/ YunkJ (stock no. 012641). F1 mice, heterozygous for both Sharpin and cre-recombinase, were crossed to produce F2s that were genotyped for Sharpin and for cre-recombinase using the generic cre quantitative QPCR using protocols described on The Jackson Laboratory's website (http://jaxmice.jax.org) for the respective strain.

Creation of Sharpin conditional null mice

To create a conditional knockout line, a Sharpin conditional targeting vector was generated using standard recombineering techniques [45]. A mini-retrieval vector was prepared using PCR products of 500 bp for the 5' and 3' mini homology segments (Sharpin 5'ret-F 5' -GCGG CCGCAACTCAGCACTGGCTGACAG-3' and Sharpin 5'ret-R 5' GGATCC GCTGCAGTGCCT CATGGGAC-3' and Sharpin 3'ret-F 5'-GGATCCAGGCGACCCAGCATAGAA-3', Sharpin 3'ret-R 5' -CTCGAGTGAGCTCAAGGTTCATGCATG-3') which contained restriction sites for cloning into pBlight (a plasmid with a MCI_TK cassette downstream of the 3' retrieval arm, gift of S. Warming [45]). The linearized mini-retrieval vector was used to retrieve 9.6 kb of Sharpin and flanking genomic sequence from BAC RP23-204K8 (Children's Hospital Oakland Research Institute, Oakland, CA) by gap repair. The retrieved genomic sequence contained the entire Sharpin gene of 4.07 kb including 9 exons of which 8 are coding, as well as 978 bp of Maf1 sequence 5' of the Sharpin gene, and the 2.1 kb gene sequence for Cyc1 present within the region comprising the 4kb 3' homology arm. The placement of the frt-PGK-neo-frt cassette was designed to avoid repetitive sequences in intron 2 of Sharpin using the online application RepeatMasker (http://www.repeatmasker.org/cgi-bin/WEBRepeatMasker). Exons 3–9 of the *Sharpin* gene (3kb) were floxed using *loxP* sites that were inserted by recombineering. On the 3' end of exon 9 a floxed neo cassette was engineered that was subsequently exposed to cre-recombinase to leave a single loxP site on the 5' end of Sharpin exons 3–9. In intron 2, a frt-PGK-neo-frt loxP cassette was inserted by recombineering, to effectively flank functionally essential parts of the gene with *loxP* sites for removal in a temporal and spatial manner by breeding to a *cre*-expressing strain. The *PGK-neo* cassette was flanked by *frt* sequences to facilitate its removal independent of the loxP. The frt-PGK-neo-frt-loxP cassette was preceded by a 2.3 kB arm of the Sharpin gene sequence. 3' of the floxed Sharpin exons is 4kb of sequence comprising the 3' retrieval arm (Fig 1A).

The correct sequence was confirmed by Sanger sequencing. The plasmid was purified using the Midi-prep kit (Qiagen, Valencia, CA).

Plasmid DNA (60 ug) was linearized with *Sspl* precipitated with ethanol and submitted to the Cell Biology Core at The Jackson Laboratory for B6-*Tyr* embryonic stem (ES) cell electroporation. Stably transfected cells were selected by *G418* resistance. A total of 360 B6-*Tyr* ES cell clones were screened for homologous insertion of the transgene by Southern blot after digestion with *DraIII*, using as a probe a PCR product (primers Forward 5 ' - AGCTTACCTGCT GGGACTGAGG-3' and Reverse 5 ' - GGAGCTAGGTAGCCATGCTGG -3') whose sequence lay outside of the 5' homology arm.

Primers used for the detection of *Sharpin* post *flp* and post *cre* were GGGATGTATCTGTCA GGGAAC-mutant, GCCCTTGGAGGCTATTTGTT -common, and GCCCAGCTTTTCCATCAC TA -wildtype reverse.

Phenotyping mutant mice

For each comparison conducted in this study, age matched female and male mutant and control mice were collected, euthanized by CO₂ asphyxiation using approved methods, and complete necropsies performed using previously described methods [46]. Briefly, hematoxylin and eosin (H&E) stained slides were examined by experienced board certified veterinary anatomic pathologists (JPS, HH) and all lesions subjectively scored (normal, 0; mild, 1; moderate, 2; severe, 3; extreme, 4) and data (with diagnosis and anatomic site) entered into the Mouse Disease Information Database (MoDIS) [47]. These data were used to generate spreadsheets for semi-quantitative analysis. Morphometric analyses of tissue sections were conducted to determine epidermal thickness (dorsal interscapular skin) along the linear length of sample. In each

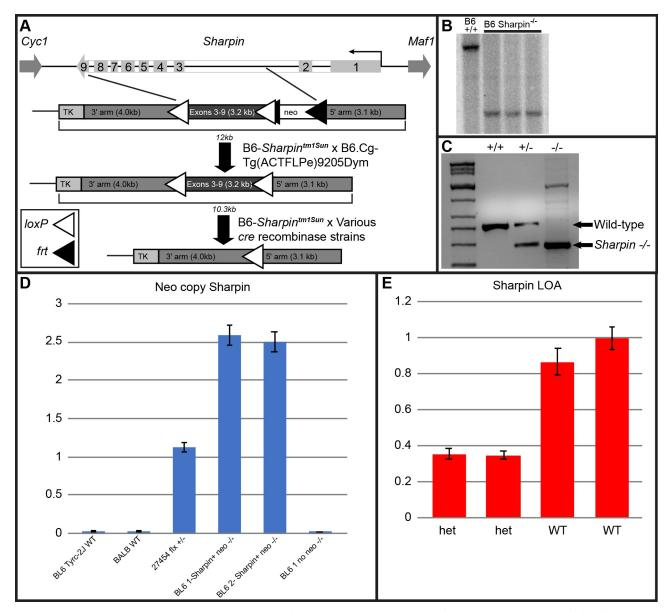

Fig 1. Identification of correctly targeted ES cell clones. Homologous recombination between the *Sharpin* cko-targeting vector and the *Sharpin* genomic locus, flanked by *Cyc1* and *Maf1*. The correctly targeted locus is 12kb, when mated to *Flpe*, the removal of neo will leave a 10.3 kb targeted allele and mating to various *cre*-recombinase strains will leave 7kb for the *Sharpin*. allele. LoxP sites are depicted by white triangles and *frt* sites by black triangles (A). Southern blot analysis of the ES cell clones. (B6+/+) Wild-type ES clones; (B6 *Sharpin*) conditional knockout ES clones. Correctly targeted ES cells (cko allele) have a 5.0-kb DraIII band, the wild type allele shows 8.5 kb band, following hybridization with the 5' probe (B). Genotyping assay for *Sharpin* alleles. Primers were designed to discriminate between the *Sharpin* alleles, WT+/+, het +/-, and null -/-. Arrows point to the expected size band, wild-type or *Sharpin*-1. Lane 1 shows molecular weight marker (C). Neo copy Sharpin. A copy number QPCR assay was performed on the various *Sharpin* alleles. Lane 1 and 2- BL6 *Tyr*-2. and BALB WT do not contain any neo copies, lane 3-27454 *Sharpin* het (+/-) post *cre*, pre *Flpe* shows a single neo copy, lanes 4 and 5 are homozygous null pre *Flpe*, and lane 6 is BL6-1 after *Flpe* mating (D). *Sharpin* loss of allele (LOA). QPCR LOA assay was performed to detect the presence of absence of the *Sharpin* exon 4. The first 2 het samples show the loss of a *Sharpin* allele as compared with the WT sample (E).

https://doi.org/10.1371/journal.pone.0235295.g001

case, five measurements were made along an H&E stained section of dorsal skin from each mouse. The thickness of the Malpighian layer (basement membrane to the base of the stratum corneum) was measured in vertical sections (perpendicular to the basement membrane) in which the entire length of the hair follicle was visible in the field to assure consistent

orientation. Stratum corneum was measured immediately above the Malpighian layer. The thicknesses of both layers were added to yield the total epidermal thickness of the sample. Measurements were done manually at 400x magnification using a DP27 digital camera on a BX50F4 photomicroscope (Olympus, Tokyo, Japan) and DP controller 3.2 software (Olympus, Center Valley, PA) by one pathologist (JPS).

Hematology

Whole blood (200 μ l) was collected in soda lime glass micro-hematocrit capillary tubes (stock no. 51608, Globe Scientific, Paramus, NJ). The uncoagulated blood was run without separation on a Siemens Advia 2120 Hematology Analyzer (Siemens Healthcare Diagnostics Inc., Tarrytown, NY).

Immunohistochemistry

To determine where SHARPIN protein was expressed, immunohistochemistry was done using a Ventana XT autostainer (Tuscon, AZ) with an antibody directed against SHARPIN (Sharpin (Y-14) stock no. sc~98129, Santa Cruz, Dallas, TX). Immunohistochemistry was tested using 5 different fixatives. Only 4% paraformaldehyde fixed sections worked with this antibody. For immunohistochemistry, 1 male 121 day old C57BLKaLawRij-Sharpin^{cpdm}/Rij-SunJ (null mutant), 1 male 133 day old C57BLKaLawRij/RijSunJ (wildtype control), one 57 day old CByJ.OcB3-Sharpin^{cpdm-Dem}/Sz (null mutant), and 1 CBy.OcB3/Sz (wildtype control) had skin collected and fixed in 4% paraformaldehyde. Slides were run using a Ventana Discovery XT autostainer (Ventana, Tuscon, AZ) with diaminobenzidine (Sigma, St. Louis, MO) used as chromogen.

Quantitative real-time RT-PCR (qRT-PCR) to genotype for Sharpin

The expression of mRNA in the skin of 4-week old mice was determined by qRT-PCR [48]. Skin from 4 weeks of age/sex matched mice was collected and stored in RNALater (Qiagen, Valencia, CA) at -80°C until samples from all replicates were collected. RNA was then extracted using a PureLink RNA Mini Kit (Invitrogen, Grand Island, NY). For each qRT-PCR, a 15ul reaction was run with 7.5 μ l Taqman One-Step RT-PCR Master Mix 2X (Life Technologies, Grand Island, NY), 0.4ul, 40X Multiscribe and Rnase Inhibitor Mix, 0.75 μ l of 20X Assays on Demand Taqman primer and probe set and 100ng RNA. The qRT-PCR was performed in a Mastercycler® realplex4 (Eppendorf, Hauppauge, NY) programmed at 40 cycles of 42 C for 50 minutes, 90 C for 10 minutes, 95 C for 15 seconds, 60 C for 1 minute, and 72 C for 1 minute. The Ct values for each chemokine were normalized by subtracting the Ct values for the house-keeping gene *Actb* (Delta Ct). The relative fold-change in mRNA expression between wild-type mice and mutant mice was calculated by the $2^{-(delta-delta Ct)}$ method [49].

Localization of gene expression for *cre*-recombinase transgenic mice

While a review of the literature can suggest where genes are naturally expressed, it is always important to verify this when various promoters are used with *cre*-recombinases. To do this, slides were obtained from the Comprehensive *cre* Characterization Resource at The Jackson Laboratory where whole slide scanned images of embryos (E15.5) or tissues (at P7 and P56) can be viewed online (http://www.informatics.jax.org/home/recombinase) [50]. The slides were created using frozen sections of tissues (or embryos) from crosses between each of the *cre*-recombinase transgenic mice listed above and B6.129S4-*Gt* (*Rosa*) 26Sor^{tm1Sor}/J (Stock No. 3474). Fresh frozen sections were labeled as previously described [51].

Serum immunoglobulins and serum IL-18

Concentrations of serum IgM, IgG, IgA, and IgE were determined by ELISA using isotype-specific reagents obtained from Southern Biotech (Birmingham, AL) as previously described [3]). The concentration of IL18 in serum of mice was determined using a commercially available ELISA (MBL International, Woburn, MA).

Cytokines

RNA isolation and analysis from skin samples was done as previously described [52]. Skin samples collected from the left side of mice were homogenized in TRI-reagent (Sigma-Aldrich). Total RNA was isolated by standard TRI-reagent methods according to the manufacturer's protocols and quantitated at 260 nm. RNA was analyzed by quantitative real time RT-PCR (qPCR) and custom eTags™ multiplex assays (ACLARA Biosciences, Mountain View, CA).

For qPCR, RNA was reverse transcribed for 1 hour at 42° C in 30μ L volumes containing 0.5 μ g RNA, 2.8U Recombinant RNasin Ribonuclease Inhibitor, 400U M-MLV Reverse Transcriptase, 6.0 μ L M-MLV Reverse Transcriptase 5X buffer, 0.25 μ g Oligo(dT) 15 Primer, and 0.5 μ m of each nucleotide (Promega, Madison, WI) in a Peltier Thermal Cycler 200 (MJ Research/Bio-Rad Laboratories, Waltham, MA). The cDNA was analyzed with *Assays on Demand* Taqman® primer and probe sets following the manufacturer's instructions using the 7300 Real Time PCR System and Sequence Detection Software v1.2.1 (Applied Biosystems, Foster City, CA). The Ct values for each chemokine were normalized by subtracting the Ct values for the housekeeping gene actin beta (*Actb*, ID Mm00607939_s1). The difference in mRNA expression between mice was calculated with the difference in normalized Ct values (fold change = $2^{-\Delta\Delta Ct}$) [49].

Statistical analysis

Results

Creation of the conditional *Sharpin* allelic mutation

The wild-type *Sharpin* allele consists of 9 exons, which encode 387 amino acids, producing a 40kd protein (Fig 1). An alternative start site is hypothesized to exist at exon 6 that encodes a 60 kd splice variant (www.ensembl.org). Given the high number of repetitive sequences in intron 2, a targeting vector was constructed in which exons 3–9 were flanked by *Frt-neo-Frt-loxP* and *loxp* sites.

Mice positively expressing the new allele that also contained the *Frt-neo-Frt*-cassette had the latter cassette removed by crossing the mice with by reciprocal matings between homozygous B6(Cg)-*Tyr*^{c-2J} and B6(Cg)-*Sharpin*^{tm1Sun}/Sun, to create an albino stock, and B6.Cg-Tg (ACTFLPe)9205Dym/J mice (Fig 1). Mice negative for the neo cassette were bred back to the strain of origin, B6(Cg)-*Tyr*^{c-2J}/J to remove the *flp* allele and mice heterozygous for *Sharpin* and *flp* negative were mated to produce a homozygous colony. Once viable conditional *Sharpin* null (B6(Cg)-*Tyr*^{c-2J} *Sharpin*^{tm1.1Sun}/Sun, hereafter referred to as *Sharpin*^{-/-}) mice were confirmed, crosses were established with transgenic mice carrying cell specific promoters driving *cre*-recombinase in order to ubiquitously or selectively inactivate *Sharpin*.

Expression of SHARPIN protein in various organs

To determine the distribution of SHARPIN protein expression, immunohistochemistry was done on tissues from wild type controls and $Sharpin^{cpdm}$ mutant mice. Tissues from the $Sharpin^{cpdm}$ null mice were negative (except for endogenous peroxidase activity in a few cells such as mast cells) which served as a negative control. SHARPIN was not expressed in the liver, Peyer's patches, or intestine. However, SHARPIN was detected in epithelial cells of the skin and hair follicles, foot pad, eccrine gland, tongue, lingual gland, esophagus, hard palate, nasal epithelium, tooth (ameloblasts), nail unit (hyponychium and proximal nail fold), forestomach, cornea and lens of the eye, and Purkinje cells of the cerebellum (Fig 2).

Expression of cre-recombinases in the skin

To verify that the transgenic mice carrying *cre*-recombinases expressed the *cre* where it was expected, they were crossed with transgenic mice carrying a LacZ reporter. The CMV ubiquitously expressing *cre*-recombinase exhibited widespread expression on the BALB/c and C57BL/6 background (data not shown). *Krt14-cre* transgene was expressed in the epidermis

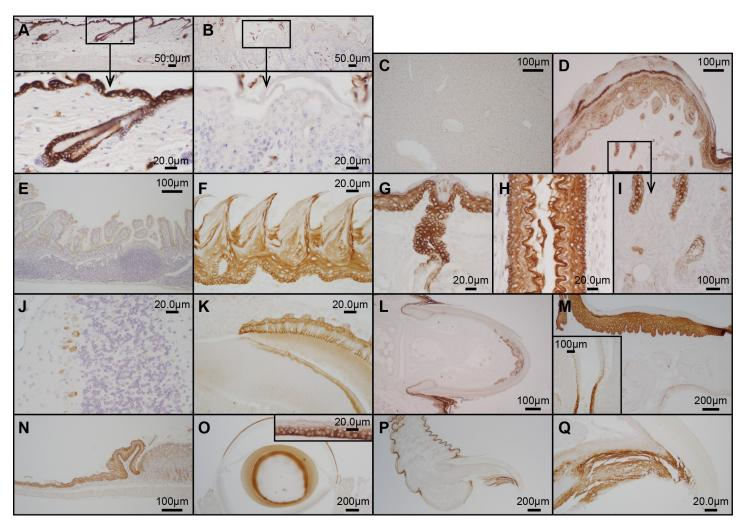

Fig 2. Immunohistochemical localization of SHARPIN protein. SHARPIN protein was normally expressed in the epidermis and hair follicles (A) of wild type, control mice (N = 2) but not in the spontaneous chronic proliferative dermatitis ($Sharpin^{cpdm/cpdm}$) null mutant mice (N = 2, B), which served as a negative control. In normal wild type mice SHARPIN was not expressed in the liver (C), Peyer's patches, or intestine (E). However, SHARPIN was expressed in epithelial cells of the foot pad (D) and eccrine gland (D, I), tongue (F), lingual gland (G), esophagus (H), hard palate (M) and nasal epithelium (M and insert), tooth (ameloblasts) (K), nail unit (hyponychium and proximal nail fold, L, P, Q), forestomach (N), cornea and lens of the eye (O), and Purkinje cells of the cerebellum (J).

https://doi.org/10.1371/journal.pone.0235295.g002

and hair follicles (and other epidermal structures) similar to immunohistochemical localization of KRT14 (S1A Fig) [53]. S100 calcium binding protein A4 (S100A4) is still published as fibroblast-specific protein [54], but the S100-cre transgene was detected in the epidermis and infundibulum of hair follicles (S1B Fig). S100a4-cre transgenic mice exhibited less expression in basal keratinocytes and the base of hair follicles relative to the Krt14-cre mice which probably accounts for the reduced severity when crossed with the inducible Sharpin null mice. The Adipoq-cre transgene was expressed in adipose tissue (S1C Fig). Additional images are available online (http://www.informatics.jax.org/home/recombinase) [50].

Overall comparisons of phenotypes

Control mice and all crosses survived until at least 10 weeks of age with exception of the B6-CMV-cre Sharpin-/- mice (hereafter all compound mutants will have cre left out), most of which died by 6 weeks of age. Therefore, most of the comparative studies were done at 6 weeks of age. BALB-CMV Sharpin-/-, B6-CMV Sharpin-/-, and Krt14 Sharpin-/- mutant mice developed extensive dermatitis similar to the two spontaneous allelic null mutations, Sharpin-cpdm and Sharpin-cpdm-Dem/cpdm-Dem with no sexual dimorphism [1, 2]. The mice had severe pruritus and scratched frequently which led to skin erosions and ulcers necessitating euthanasia at 8–10 weeks of age for the BALB-CMV Sharpin-/- and Krt14 Sharpin-/- mice.

Body weights were measured on at least 5 mice of each genotype, females and males. Males were consistently higher in weight than females. Control mice and mutant mice with no or mild skin lesions gained weight during the 4–10 week of age observation period (S2 Fig). Degree of failure to gain weight reflected the severity of systemic disease in each cross due to loss of *Sharpin*. The ubiquitously expressing *cre*-recombinases resulted in the most severe disease and failure to survive or gain weight. Those with primarily skin lesions (*Krt14* cross) were moderately affected. Those with no (*Adipoq*) or relatively minor lesions, primarly referring to the skin disease (*S100a4*) were within or at the bottom of the normal range for gain of body weight. The B6-*CMV Sharpin*-1- mice gained little weight until they died by 6 weeks of age. The BALB-*CMV Sharpin*-1- mice gained some weight but lagged below the other crosses. The *Krt14 Sharpin*-1- mice had moderate weight gain but less than the control mice whereas *S100a4 Sharpin*-1- mice were within the normal range for body weight.

Mice carrying the spontaneous *Sharpin*^{cpdm/cpdm} mutation had marked changes in the peripheral blood white blood cell count and differentials [6]. Changes in the blood confirmed the chronic proliferative dermatitis phenotype in the ubiquitously expressing *CMV Sharpin*^{-/-} mutant mice on both backgrounds but with a high degree of variability between individuals. However, there was a significant increase of neutrophils in both the *Krt14* and *S100a4 Sharpin*^{-/-} mice, but only eosinophils for the *Krt14 Sharpin* mutant mice (S3 Fig). As with the spontaneous *Sharpin* null mice [6], there was no sexual dichotomy. There was no change in the peripheral blood for the *Adipog Sharpin*^{-/-} mutant mice.

Epidermal hyperplasia is a hallmark of the chronic proliferative dermatitis phenotype [1, 6] and a useful marker for quantitative assessment of the dermatitis. The thickness of both the Malpighian layer (stratum basale and stratum spinosum) and the stratum corneum in both the B6-CMV Sharpin^{-/-} and BALB-CMV Sharpin^{-/-} mutant mice was significantly greater than the controls, similar to that found the two spontaneous allelic null mutations (Sharpin^{cpdm/cpdm} and Sharpin^{cpdm-Dem/cpdm-Dem}) (Fig 3) [6]. Krt14 Sharpin^{-/-} mice had a similar increase of epidermal thickness as mice with ubiquitously deleted Sharpin. The S100a4 Sharpin^{-/-} mice had a thicker epidermis than controls but it was significantly less so than the CMV Sharpin^{-/-} and Krt14 Sharpin^{-/-} crosses. There was no difference in epidermal thickness between the Adipoq Sharpin^{-/-} and control mice (Fig 3).

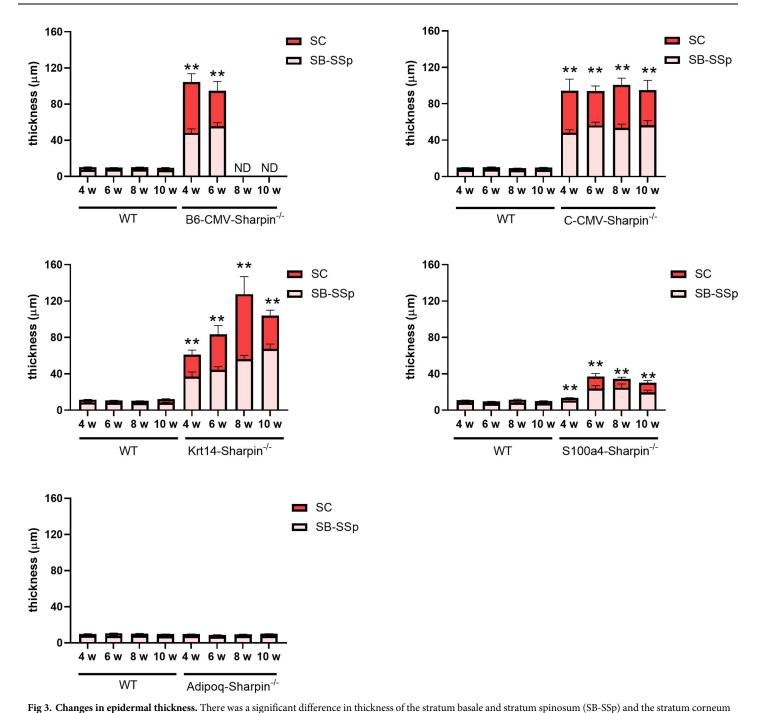

(SC) between the control mice (WT) and B6-CMV, C-CMV, Krt14, and S100a4 Sharpin^{-/-} mutant mice (** p < 0.01). Epidermal thickness was similar in the Krt14 Sharpin^{-/-} to those ubiquitously expressing CMV-cre, but less in S100a4 Sharpin^{-/-} mice. The Adipoq Sharpin^{-/-} mutant mice were unaffected, identical to the controls. Bars represent the mean + SEM of 4–10 mice per group. ND–not done.

https://doi.org/10.1371/journal.pone.0235295.g003

Cre-specific phenotypes

Lesions varied by their presence or absence in different organs as well as the severity in specific organs based on the *cre*-recombinase used. Lesions were compared with those in the spontaneous null allele *Sharpin*^{cpdm/cpdm} (Table 1). Major lesions are described by each cross and the accompanying figures compare lesions from the same sites for all the crosses.

Strain	Skin	Forestomach	Liver	Lung	Shoulder	Knee	Middle Ear	Peyer's Patch	Spleen	Lymph Node
Sharpin +/-	Normal	Normal	Normal	Normal	Normal	Normal	Normal	Normal	Normal	Normal
Sharpin ^{cpdm/cpdm}	Severe	Severe	Severe	Severe	Severe	Severe	Severe	Missing	Severe	Severe
BALB-CMV-cre Sharpin ^{-/-}	Severe	Severe	Severe	Mild	Variable	Minimal	Severe	Missing	Severe	Severe
B6-CMV-cre Sharpin ^{-/-}	Severe	Severe	Severe	Severe	Normal	Mild	Severe	Missing	Severe	Severe
Krt14-cre Sharpin ^{-/-}	Severe	Normal	Normal	Normal	Normal	Normal	Normal	Normal	Normal	Normal
S100a4-cre Sharpin ^{-/-}	Mild	Normal	Normal	Severe	Severe	Mild	Normal	Normal	Normal	Mild
Adipoq-cre Sharpin ^{-/-}	Normal	Normal	Normal	Normal	Normal	Normal	Normal	Normal	Normal	Normal

Table 1. Histologic lesions in wild type and mutant 6 week old mice. Note variation in lesion distribution and severity based on where SHARPIN was deleted.

https://doi.org/10.1371/journal.pone.0235295.t001

F1 mice heterozygous for both *Sharpin* and *cre*-recombinase were crossed to produce F2 mice that were genotyped for *Sharpin* and for *cre* using quantitative QPCR. All genotypes were evaluated but only those homozygous for *Sharpin*^{tm1.1Sun} and homozygous or heterozygous for the *cre*-recombinase developed lesions. Results were similar in mice carrying one or both copies of the *cre*-recombinase.

B6(Cg)-*Tyr*^{*c-2I*} *Sharpin*^{tm1Sun}/Sun mice recapitulate the *cpdm* phenotype when crossed to mice ubiquitously expressing *cre*-recombinase. Conditional *Sharpin* null mice were crossed with a *CMV* ubiquitously expressing *cre*-recombinase on two different genetic backgrounds. The BALB/c transgenic line was initially available, which resulted in a hybrid stock, potentially complicating interpretation of the phenotype. When the B6 transgenic line became available this construct was also used.

Lesions were largely similar to what has been earlier described in *Sharpin^{cpdm-Cpdm}* and *Sharpin^{cpdm-Dem/cpdm-Dem/cpdm-Dem/m* mice with the spontaneous null mutation [1, 6, 55]. The mice had prominent skin lesions (Fig 4). The epidermis contained scattered apoptotic keratinocytes (arrow, Fig 4E) and was significantly increased in thickness as a result of acanthosis and orthoand parakeratotic hyperkeratosis (Fig 3). There was inflammation of the dermis comprised of accumulations of granulocytes and macrophages. Eosinophils were also present in the epidermis and occasionally formed intracorneal and subcorneal pustules. There were increased numbers of cross-sections of small blood vessels in the dermis as found in the spontaneous mutants [56]. The dermis of older mice had an increase of collagen deposition (fibrosis).}

There was moderate to severe hyperplasia of the epithelium of the esophagus with scattered apoptotic epithelial cells (data not shown). The cornified layer of the epithelium was thickened and there was accumulation of eosinophils in the subepithelial propria mucosae and the basal layer of the epithelium. Changes were similar to those described in *Sharpin*^{cpdm/cpdm} mice [57].

Changes in the forestomach varied from the presence of a few apoptotic epithelial cells to marked and diffuse thickening of the epithelium (S4 Fig). A few inflammatory cells, mostly eosinophils, were present in the subepithelial connective tissue. Mild hyperplasia and a few apoptotic epithelial cells were observed on the epithelium of the oral cavity. These changes resemble those found in the spontaneous mutant mice [57].

There was mild to extensive inflammation in the portal areas and surrounding the central veins of the liver (S5 Fig), and around the bronchioles and blood vasculature of the lungs (S6 Fig). The inflammation in the liver consisted mostly of a mixed population of granulocytes and macrophages with mild fibrosis. In the lungs, the majority of cells were lymphocytic with fewer granulocytes and macrophages. Inflammatory changes were observed in the joints of some mice (S7 and S8 Figs). The most severely affected joint was the humeroscapular (shoulder joint) with accumulation of granulocytes in the synovial membrane and surrounding tissues and fibrosis. Milder changes were seen in the knee joints. Similar inflammatory changes were observed in the middle ear (S9 Fig).

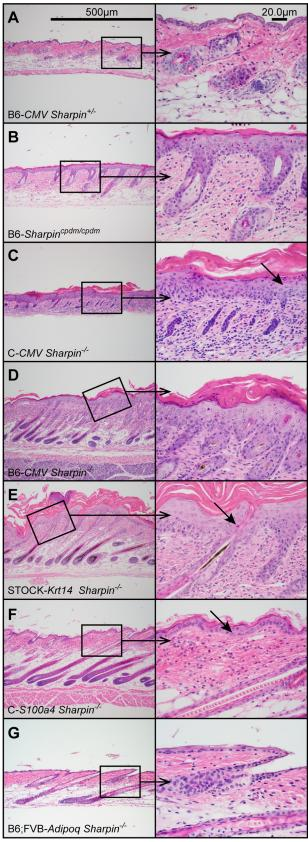

Fig 4. Dorsal skin histology. Female mice, 6 weeks of age, carrying any of the *cre*-recombinase transgenes but no or only one copy of the conditional *Sharpin* null gene were normal (A). Normal epidermis was thin with few, if any inflammatory cells in the dermis. However, mice carrying one or two copies of the ubiquitously expressing *CMV-cre*

and homozygous for the conditional *Sharpin* gene (*Sharpin* -(C, D) had lesions identical to the spontaneous *Sharpin* cpdm mice (B). The epidermis was moderately to severely acanthotic with orthokeratotic hyperkeratosis. Apoptosis (arrows) of keratinocytes was common. Dermis had various degrees of inflammation consisting of a mixture of eosinophils, neutrophils, and macrophages. Lesions were the same for the *Krt14* mice (E) but much less severe, although present, in the *S100a4* mice (F). *Adipoq Sharpin* were normal. Low magnification 100X, high magnification 400X (G).

https://doi.org/10.1371/journal.pone.0235295.g004

Similar to *Sharpin^{cpdm/cpdm}* mice, in both of the *CMV-cre Sharpin^{-/-}* strains there was a nearly complete loss of lymphoid tissues in the small and large intestine (S10 Fig). In younger mice, small aggregates of lymphocytes often mixed with granulocytes, mostly eosinophils (confirmed using eosinophilic major basic protein by immunohistochemistry, data not shown), could occasionally be found in the submucosa and lamina propria of the small and large intestine. These represent remnants of the Peyer's patches and large intestinal follicles following a process of involution as previously described [5].

Well-defined lymphoid follicles were absent from the white pulp of the spleen and from lymphoid follicles. There was a mild to moderate increase of myelopoiesis in the red pulp (S11 Fig). There was marked lymphoid depletion with effacement of the lymph node by eosinophils in the spontaneous and ubiquitously deleted *Sharpin* null mice (S12 Fig). The thymus of *Sharpin* mice was often smaller in size, but maintained a well populated cortex which was clearly separated from the medulla. By contrast, mild to severe involution of the thymus was present in *CMV-cre* mice. In the mildly affected mice, the overall thymus was markedly reduced in size, but there was a clearly defined cortex that was densely populated with thymocytes. In more advanced lesions, there was a marked increase of apoptosis of thymocytes in both the cortex and medulla. In the most advanced lesions, a single remnant of the thymus could be identified consisting of a small sheet of epithelial cells with few lymphocytes. Cysts lined by ciliated epithelial cells were present in the thymic remnant of one mouse.

Krt14-cre-recombinase mice. No lesions were observed in the control mice. The epidermis of Krt14 Sharpin^{-/-} mice contained numerous apoptotic keratinocytes and had marked acanthosis and ortho- and parakeratotic hyperkeratosis resulting in a significant increase of epidermal thickness (Figs 3 and 4E). The increased epidermal thickness was similar to that seen in the spontaneous and ubiquitously deleted Sharpin mutant mice. There was abundant mixed cellular inflammation in the dermis. Granulocytes, both eosinophils and neutrophils, were common in the dermis and epidermis and frequently formed intracorneal or subcorneal microabscesses. There were occasional apoptotic epithelial cells in the oral mucosa with mild acanthosis and focal areas of parakeratotic hyperkeratosis. A few granulocytes were present in the subepithelial propria mucosae and in the epithelium. No changes were observed in the mucosa of the esophagus or forestomach (S4E Fig) in contrast to Sharpin^{cpdm/cpdm} mice with generalized deletion of the SHARPIN protein. Lymphoid tissues appeared normal including the presence of Peyer's patches in the small intestine (S10E Fig) and well-defined lymphoid follicles in lymph nodes (S12E Fig) and spleen (S11E Fig). There was a mild increase of extracellular hematopoiesis, primarily myelopoiesis, in the red pulp of the spleen of a few mice (S11E Fig). No evidence of inflammation was present in the liver (S5E Fig), lungs (S6E Fig), joints (S7E and S8E Figs) or middle ears (S9E Fig) of Krt14 Sharpin^{-/-} mice at 4, 6, and 8 weeks of age. However, one 10-week-old female mouse had severe inflammation characterized by accumulation of granulocytes and macrophages with fibrosis around central veins and in portal areas. There were no lesions in the lungs or joints in this mouse.

\$100a4-cre-recombinase mice. No lesions were observed in the control mice. The epidermis of *\$100a4 Sharpin*^{-/-} mice contained apoptotic keratinocytes and had various degrees of acanthosis and orthokeratotic hyperkeratosis resulting in mild to moderate increase of epidermal

thickness (Figs 3 and 4F) which were less severe than seen in the ubiquitously deleted Sharpin or Krt14 Sharpin^{-/-} mice. Mild to moderate mixed cellular inflammation was present in the dermis with occasional presence of inflammatory cells in the epidermis. By contrast to Sharpin^{cpdm/cpdm} or CMV Sharpin-/- mice with generalized deletion of the SHARPIN protein, lymphoid tissues appeared normal including the presence of Peyer's patches in the small intestine (S10F Fig) and well defined lymphoid follicles in lymph nodes (S12F Fig) and spleen (S11F Fig). There was a mild to moderate increase of extracellular hematopoiesis and primarily myelopoiesis in the red pulp of the spleen. The shoulder (humeroscapular) joints of 15 of the 16 mice in which this joint could be evaluated had severe arthritis characterized by accumulation of fibrin in the joint space and infiltration of the synovia and surrounding tissues by granulocytes and macrophages (S7F Fig). Fibrotic changes were occasionally observed. There was no light microscopic evidence of damage to the articular cartilage. Mild to moderate arthritis and tendinitis was present in the knee joints of 10 mice. There was also inflammation of the temporomandibular joints in five of 13 mice in which these tissues could be examined (data not shown). The inflammation varied from mild accumulation of granulocytes to the presence of fibrin and numerous granulocytes. No evidence of inflammation was present in the elbow, phalangeal, and intervertebral joints. There was inflammation characterized by accumulation of granulocytes admixed with macrophages in the connective tissue at the base of the heart of four mice, extending into the base of the aorta in two mice. There was mild mixed cellular perivascular and peribronchiolar inflammation in the lungs and inflammation in periportal triads of the liver in one 10-week-old S100a4 Sharpin^{-/-} mouse. The lungs (S6F Fig) and liver (S5F Fig) of the other S100a4 Sharpin^{-/-} mice had no inflammation.

Adipoq-cre **recombinase mice.** There were no differences noted between the control mice and *Adipoq Sharpin*^{-/-} mice (Fig 3G, S6–S12G Figs).

Serum immunoglobulins and serum IL18

Mice with the spontaneous *Sharpin^{cpdm/cpdm}* mutation have a defect in isotype switching resulting in a marked decrease of total serum IgG and IgA, and nearly undetectable IgE (S13 Fig) [3]. *S100a4 Sharpin*^{-/-} mice had similar concentrations of IgG, IgA, and IgE as control mice, and a slightly reduced concentration of IgM (Fig 5). *Krt14 Sharpin*^{-/-} mice had normal

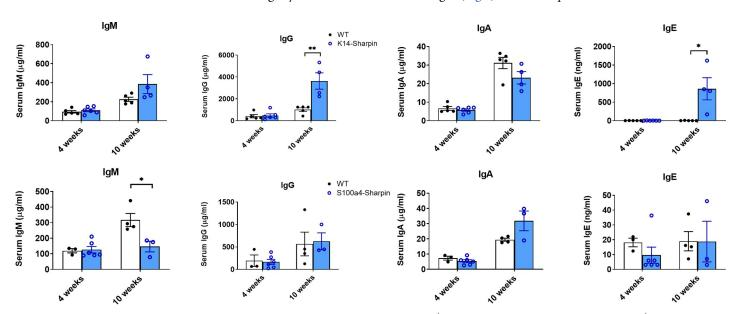

Fig 5. Serum immunoglobulins. Concentration of immunoglobulin in the serum of Krt14 Sharpin^{-/-} and WT mice (top panels) and S100a4 Sharpin^{-/-} and WT mice (bottom panels). Bars indicate the mean \pm SEM of 3–6 mice per group. * p < 0.05; ** p < 0.01.

https://doi.org/10.1371/journal.pone.0235295.g005

immunoglobulin concentrations at 4 weeks of age, but significantly increased concentrations of serum IgG and IgE at 10 weeks of age (Fig 5). These data indicate that these mice with selective deletion of *Sharpin* in non-immune cells did not have a defect in isotype switching and, secondly, demonstrated that the dermatitis in the *Krt14 Sharpin*^{-/-} mice was associated with a marked increase of serum IgE.

IL18 induces an increase of IgE in mice [58], and increased concentration of serum IL18 has been reported in human patients with atopic dermatitis [59, 60]. We therefore determined the concentration of IL18 in the serum of control and mutant mice. There was a significant increase of IL18 in the serum of *Sharpin*^{cpdm/cpdm} mice compared with control mice (Fig 6). A similar increase was observed in the serum of *Krt14 Sharpin*^{-/-} and *S100a4 Sharpin*^{-/-} mice. The concentration increased with the age of the mice and the progression of the dermatitis, and was much higher in the *Krt14 Sharpin*^{-/-} mice than the other mutant strains.

Cutaneous expression of cytokines and proteases

The spontaneous $Sharpin^{cpdm/cpdm}$ null mice developed a persistent dermatitis associated with increased expression of T_H2 cytokines, chitinase-like 3 protein (CHIL3), a sensitive marker of alternatively activated macrophages, and eosinophil-specific chemokines [4, 48]. The type 2 inflammation may result from lack of SHARPIN in stromal cells, immune cells, or both. To determine the effect of loss of Sharpin in non-immune cell types on expression of type 1 and type 2 cytokines, changes in various cytokine mRNA levels were evaluated in CMV, Krt14, and $S100a4\ Sharpin^{-1-}$ mice, and appropriate controls.

The dermatitis in the skin of all mutant mice was associated with a highly significant (p < 0.0005) increased expression of *Chil3* consistent with type 2 inflammation (S14 Fig). This was supported by the increase of *Il4*, *Il5*, and *Il13* mRNA expression and decreased expression of *Ifng* except in the BALB-*CMV Sharpin*^{-/-} mice (Fig 7). The change in cytokine expression was greatest in the B6-*CMV Sharpin*^{-/-} mice and least in the *S100a4 Sharpin*^{-/-} mice reflecting the severity of the inflammation observed by light microscopy. These data indicate that the selective deletion of SHARPIN in stromal cells did not change the type of inflammation.

We previously reported increased expression of the epithelial cytokines thymic stromal lymphopoietin (TSLP) and IL33 in the skin of *Sharpin*^{cpdm/cpdm} mice [6]. There was significant increase of *Tslp* and *Il33* mRNA in the skin of *CMV Sharpin*^{-/-} mice, but only an increase of *Tslp* mRNA and not *Il33* mRNA in the skin of *Krt14 Sharpin*^{-/-} mice (Fig 7).

CCL11 (eotaxin) and CCL24 (eotaxin-2) are two eosinophil-specific chemokines that attract eosinophils into tissues and can induce their activation. We observed significantly

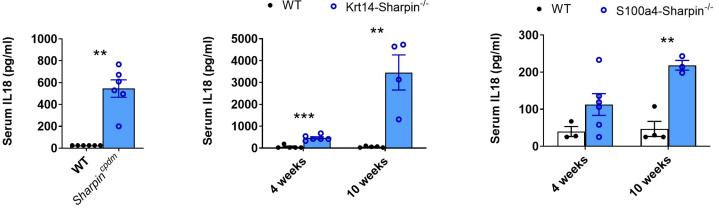

Fig 6. Serum IL18. Concentration of IL18 in the serum of (A) WT and Sharpin^{cpdm} mice (5–7 weeks of age, 6 mice/group), (B) Krt14 Sharpin^{-/-} and control mice (4–6 mice/group) and (C) S100a4 Sharpin^{-/-} and control mice (3–5 mice/group). Bars indicate the mean ± SEM. ** p < 0.01; *** p < 0.001.

https://doi.org/10.1371/journal.pone.0235295.g006

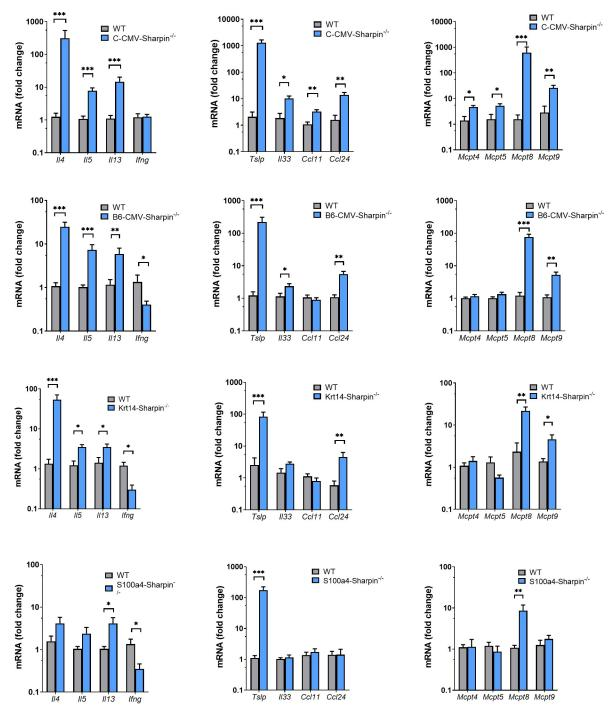

Fig 7. Expression of mRNA of cytokines and inflammation-related proteins in the skin of control and *C-CMV Sharpin*- $^{J-}$, *B6-CMV Sharpin*- $^{J-}$, and *S100a4 Sharpin*- $^{J-}$ mice. The fold change of mRNA expression compared with control skin was calculated using the $2^{-\Delta\Delta Ct}$ method. Bars represent the mean + SEM of 6 mice/group. * p < 0.05; ** p < 0.01; *** p < 0.01.

https://doi.org/10.1371/journal.pone.0235295.g007

increased expression of *Ccl11* and *Ccl24* mRNA in the skin of *B6-CMV Sharpin*^{-/-} mice, but only increased expression of *Ccl24* mRNA in the skin of *B6-CMV* and *Krt14 Sharpin*^{-/-} mice. There was no significant increase in the expression of these chemokines in the skin of *S100a4 Sharpin*^{-/-} mice (**Fig 7**).

There was a marked accumulation of mast cells in the skin of *Sharpin*^{cpdm/cpdm} mice [1]. We examined the expression of mast cell protease genes. *Mcpt4* and 5 are specifically expressed by connective tissue mast cells [61], and *Mcpt8* by basophils [62]. Surprisingly, there was a significant, but modest increase of *Mcpt4* and *Mcpt5* mRNA in the skin of *B6-CMV Sharpin*^{-/-} mice, but not in the skin of the other mutant mice. By contrast, the expression of *Mcpt8* mRNA was increased significantly in all mutant mice. The mast cell protease 9, encoded by *Mcpt9*, was initially reported to be selective expressed in uterine mast cells in mice [63], but is also expressed in mast cell lines derived from spleens [64]. The expression of *Mcpt9* was increased in all mutant mice except for the *S100a4 Sharpin*^{-/-} mice (Fig 7).

Discussion

Correlating the specific cell types in which a gene is highly expressed and its biological function is not always straightforward. For example, the ATP-binding cassette, sub-family C (CFTR/MRP), member 6 (*Abcc6*) gene is normally highly expressed in the liver and to a lesser extent in the kidney, yet lesions, ectopic mineralization in this case, occur at other anatomical sites [65]. In this case, the ABCC6 protein acts as a transmembrane ATP efflux transporter. In other cases, genes can be highly expressed in locations where lesions occur when they are mutated, such as stearoyl-Coenzyme A desaturase 1 (Scd1), which regulates lipid metabolism and results in severe abnormalities in sebaceous glands when missing [66]. In the case of the Sharpin gene, immortalized mouse embryonic fibroblasts have been used extensively to define its biochemical functions yet the data generated has not always matched experimental results using live mice carrying spontaneous null mutations in the gene as indicated in the introduction. Primary cultures of human keratinocytes as well as mouse keratinocytes and embryonic fibroblasts have been used to study the effect of SHARPIN deficiency on TNF-induced apoptosis [12-16]. SHARPIN-deficiency leads to increased sensitivity of these cells as well as myeloid cells to TNF-induced cell death [16]. Systemic deletion of TNFR1 prevented both the dermatitis and inflammation in the liver and lungs [14, 15]. However, specific deletion of TNFR1 in keratinocytes prevented keratinocyte cell death and dermatitis, but did not ameliorate systemic inflammation [15]. Both keratinocyte and systemic cell death and inflammation are dependent on enzymatically active RIPK1 [67]. By contrast, RIPK3 and MLKL-deficiency had no effect on the dermatitis, but greatly reduced systemic inflammation [16]. This indicates cell and tissue type-specific effects and mechanisms of TNF-induced cell death caused by deficiency of SHARPIN. To begin to address the role of SHARPIN in specific cell types, a conditional Sharpin null mouse was created. Mutant mice were crossed with transgenic strains carrying promotors that drove cre-recombinase expression ubiquitously throughout the body, which would recapitulate the spontaneous Sharpin null allele phenotypes, or ones that expressed cre in keratinocytes (*Krt14*), fibroblasts (*S100a4*), or adipocytes (*Adipoq*).

Inbred, congenic, hybrid, or mixed genetic backgrounds often have major effects on single gene mutations that have a major effect on the health of the mouse which reflects effects of various modifier genes in one strain versus another [68]. Lack of large-scale standardization of strain background used to make many of the *cre*-recombinases can be a problem in some studies as was in this one. A differential effect in disease severity was observed with two different spontaneous allelic mutations in *Sharpin* where both were functional null alleles, one on a B6 substrain and the other on a BALB congenic strain, the latter being more severely affected [6]. To recapitulate this, B6- and BALB-*CMV-cre*-recombinases transgenic mice were crossed with the B6.Cg conditional *Sharpin* allele. This was initially set up using the BALB allele as it was the only one available at the time. When the B6 allele became available, it was used. Both had similar lesions at the gross, hematological, and histopathological levels; however, the B6 strain

was more severely affected than the BALB, opposite that of the spontaneous null alleles of *Sharpin*. These results limited comparative studies at older ages. Since the overall disease was the same with only differences in life expectancy, identification of modifier genes could be relatively difficult. Alternatively, the effect of the *Sharpin* null mutation is quite severe and overriding more subtle differences in phenotyping. This observation allows one to be less concerned about strain background in the crosses used in this study than in other studies where background effects play a major role.

Restricting the loss of SHARPIN expression to specific cell types resulted in different phenotypes. Absence of SHARPIN expression in adipocytes did not result in an abnormal phenotype. By contrast, skin disease was severe in the ubiquitously and keratin (Krt14) inactivated Sharpin and mild in the S100a4 Sharpin -- cross. Verification of the expression of S100a4-crerecombinase revealed that it was expressed in keratinocytes, albeit less so than for the Krt14-cre, but not in skin fibroblasts. While S100A4 is still sometimes published as fibroblastspecific protein [54], results shown here reveal this is not the case, rather it is expressed in the epidermal and infundibular keratinocytes. This is also the case in human skin where \$100A4 is expressed in the hair follicle, Langerhans cells, and melanocytes [69, 70]. The gene/protein name has been changed to \$100 calcium binding protein A4 in Mouse Genome Informatics (http://www.informatics.jax.org; 22 Jan 2020). S100a4-cre-recombinase expression in keratinocytes explains why lesions were present in the skin. Reduced expression of the cre-recombinase in the mouse skin for the S100a4 versus the Krt14 may explain the qualitative and quantitative differences between these two crosses. While lesions were observed in mice of both sexes at relatively the same levels, in the S100a4 Sharpin^{-/-} joint lesions were more severe than in the other crosses and more severe in the females. The knee joint was less often affected or less severely affected in males. Shoulder joints were more severely affected. S100A4 is involved in promoting cancer progression and metastasis, fibrosis, inflammation, immune response, neuroprotection, angiogenesis, and some common non-tumor diseases including being upregulated in cells infiltrating rheumatoid arthritis synovial tissue [71, 72]. Images on the cre-recombinase website (http://www.informatics.jax.org/recombinase/specificity?id= MGI:3712292&system=skeletal+system; 6 Feb 2020) reveal that S100a4 is expressed in bone and bone marrow which helps to partially explain the joint specific lesions in these mice. Two factors were probably involved in the variability in arthritis between individuals. One is that inbred strains could not be used as the cre-recombinase transgenic mice were not on the same background or were mixed backgrounds. This alone results in phenotypic variability. The second was that since some of the crosses were very detrimental, all mice were evaluated at 6 weeks of age as that was the only age at which representative mutant mice could be obtained from all the crosses. Lesions developed more consistently with age in those that were destined to develop lesions in affected organs, especially in the joints. This work needs to be repeated in detail to determine what cell types in the bone marrow and joints that express \$100a4. This cross provides a useful model for studying autoinflammatory arthritis. These observations combined with protein localization using immunohistochemistry support keratinocytes as the primary cell type involved in many of the lesions, particular the skin.

The dermatitis in *Sharpin*^{cpdm/cpdm} mice has many features in common with atopic dermatitis, but is not associated with an increase of serum IgE [3]. Indeed, previous work demonstrated that the dermatitis develops in the absence of functional B and T cells [6]. Mutant *Sharpin*^{cpdm/cpdm} mice have decreased or undetectable serum IgG, IgA, and IgE and a modest increase of serum IgM [3]. This indicates a defect in isotype switching consistent with the impairment of NFkB signaling upon activation of B cells with anti-CD40 [12–14]. Remarkably, selective deletion of *Sharpin* in keratinocytes is sufficient to recapitulate the dermatitis of mice with the spontaneous *Sharpin* mutation, and this was associated with a marked increase of

serum IgE as the B cells in *Krt14 Sharpin*-/- mice were able to undergo isotype switching. The mechanism that underlies the increase of serum IgE is not entirely clear, but it likely involves increased secretion of IL18. The serum concentration of IL18 was increased dramatically in *Krt14 Sharpin*-/- mice. Transgenic mice with overexpression of IL18 in the epidermis develop a type 2 inflammatory dermatitis and increase of serum IgE [73]. In the absence of STAT6, required for signaling through the IL4 and IL13 receptor, these mice had undetectable IgE, but developed a similar dermatitis indicating that the IgE was not necessary for the development of the dermatitis. A direct role for IL18 in the increase of IgE is further supported by the observation that daily injection of IL18 induces an increase of serum IgE in an IL4-dependent manner [58]. An increase of serum IL18 has also been observed in human patients with atopic dermatitis and it has been suggested that IL18 can serve as a biomarker of disease severity [74].

TSLP and IL33 can be secreted by epithelial cells upon damage or stress and induce local inflammation through the activation of dendritic cells, type 2 innate lymphoid cells (ILC2), basophils, and mast cells [75]. Both *Tslp* and *Il33* mRNA were increased in the skin of BALB-and *B6-CMV Sharpin*-/- mice, but only *Tslp* mRNA was increased in the skin of *Krt14 Sharpin*-/- and *S100a4 Sharpin*-/- mice. TSLP and IL33 both play a role in the induction of atopic dermatitis-like skin lesions following topical application of the vitamin D analogue calcipotriol [76, 77], and overexpression of TSLP and IL33 in the epidermis of transgenic mice induced a type 2 inflammatory response with accumulation of mast cells, eosinophils, and an increase of serum IgE [78, 79]. The expression of TSLP and IL33 is increased in the skin of human patients with atopic dermatitis [80, 81]. The dermatitis in SHARPIN-deficient mice is associated with apoptosis of keratinocytes [1]. The apoptosis and dermatitis were inhibited by deletion of TNFR1 [15, 16, 82]. This suggests that keratinocyte damage in the absence of SHARPIN may lead to release of TSLP and IL33, which initiate the dermatitis through the activation of ILC2 and basophils.

CCL11 and CCL24 are both ligands of the chemokine receptor CCR3 expressed on eosinophils and are involved in the recruitment and activation of eosinophils [83]. They are both secreted by fibroblasts upon stimulation with IL4 and IL13, but they have overlapping but distinct expression patterns and functions. Using genetically engineered mice, it was demonstrated that CCL24 had a dominant role in the recruitment of eosinophils into the airways of mice in an asthma model [84]. The expression of CCL24 was more consistently and strongly increased compared with CCL11 in the skin of mutant mice suggesting a more important role for CCL24 in the dermatitis of SHARPIN-deficient mice.

The dermatitis in mutant *Sharpin^{cpdm/cpdm}* mice is characterized by a marked increase of the number of mast cells. It was therefore surprising that the expression of mast cell proteases *Mcpt4* and *Mcpt5*, expressed in dermal connective tissue mast cells [61], was not or only minimally increased in the skin of mutant mice. However, treatment of bone marrow-derived mast cells with IL4 decreased the expression of *Mcpt4* [85], suggesting that the expression of mast cell proteases is affected by the cytokines in a type 2 inflammatory environment. The mast cell protease 9 was initially reported to be exclusively expressed in mast cells isolated from the uterus in mice [63]. However, it can be expressed by other mast cells [64], and we show here that its expression is increased in the skin of mutant mice with dermatitis. The mast cell protease 8 is used as a marker of basophils based on the exclusive expression in these cells [62], although a report suggests that it is also expressed in granulocyte-macrophage progenitor cells [86]. Nevertheless, in the skin *Mcpt8* expression is associated with basophils, and the marked increased expression of *Mcpt8* suggests an increased number of basophils in the skin. Both TSLP and IL33 enhance the production and activation of basophils [87, 88].

Spontaneous *Sharpin* mutations that arose in laboratory mice [2] provided useful models to dissect linear ubiquitin chain assembly complex (LUBAC) which is required for activation of

the NFkB signaling pathway [12–14, 89] and they continue to do so [16, 27, 30, 34, 90]. The conditional *Sharpin* null allele, which is publicly available at The Jackson Laboratory, provides a new tool to further investigate this molecular pathway. Refining the mouse model, especially using the *S100a4-cre*-recombinase transgenic mouse, provides tools to investigate autoinflammatory arthritis and atopic dermatitis.

Supporting information

S1 Fig. Cre-recombinase expression for the different promotors used. *Krt14-cre* was expressed throughout the epidermis and hair follicles (A). *S100A4-cre*, which was expected to be limited to fibroblasts, was strongly expressed in keratinocytes of the epidermis and parts of the hair follicle (B). *Adipoqu-cre* expression was limited to white and brown adipose tissue (C). (TIF)

S2 Fig. Change in body weight by cross. Males were consistently heavier than females. Mice with severe skin or skin and visceral lesions had moderate to severe weight loss as they aged. (TIF)

S3 Fig. Peripheral blood values. White blood cells in peripheral blood of wild-type (WT), $Krt14 \ Sharpin^{-/-}$ (Krt14-Sharpin), and $S100a4 \ Sharpin^{-/-}$ (S100a4-Sharpin) mice. Bars represent the mean + SEM. * P < 0.05; ** P < 0.01. (TIF)

S4 Fig. Limiting ridge and forestomach histology. The normal forestomach of mice is lined by stratified squamous epithelium. The epithelium forms a papillomatous structure, stratified squamous epithelium on a fibrovascular stalk, called the limiting ridge that forms a junction with the glandular stomach. Female mice, 6 weeks of age, carrying any of the *cre*-recombinase transgenes but no or only one copy of the conditional *Sharpin* gene were normal (A). Mice carrying one or two copies of the ubiquitously expressing *CMV-cre* and homozygous for the conditional *Sharpin* gene (*Sharpin*^{-/-}) (C, D) had lesions identical to the spontaneous *Sharpin*^{cpdm/cpdm} mice (B). The squamous epithelia were moderately to severely acanthotic with orthokeratotic hyperkeratosis and moderate apoptosis of keratinocytes, very similar to epidermal changes in affected mice. While KRT14 is expressed in the forestomach by immunohistochemistry (data not shown) similar to where SHARPIN is expressed (Fig 2N) the forestomach was normal in the *Krt14-cre* mice (E). Mice carrying the *S100a4-cre* (F) or *Adipoq-cre* (G) all had normal forestomach anatomy. Low magnification 100X, high magnification 400X. (TIF)

S5 Fig. Liver histology. Female mice, 6 weeks of age, carrying any of the *cre*-recombinase transgenes but no or only one copy of the conditional *Sharpin* gene were normal (A). Mice carrying one or two copies of the ubiquitously expressing *CMV-cre* and homozygous for the conditional *Sharpin* gene (*Sharpin*^{-/-}) (C, D) had lesions identical to the spontaneous *Sharpin*^{cpdm/cpdm} mice (B). A mixed inflammatory cell infiltrate was present surrounding large hepatic veins and portal triads. Fibrosis was a feature of the inflammation around large veins. Mice carrying the *Krt14-cre* (E), *S100a4-cre* (F), or *Adipoq-cre* (G) all had normal livers. Low magnification 40X, high magnification 40X.

S6 Fig. Lung histology. Female mice, 6 weeks of age, carrying any of the *cre*-recombinase transgenes but no or only one copy of the conditional *Sharpin* gene were normal (A). Mice carrying one or two copies of the ubiquitously expressing *CMV-cre* and homozygous for the conditional *Sharpin* gene (*Sharpin*^{-/-}) (C, D) had lesions identical to the spontaneous *Sharpin*^{cpdm/}

^{cpdm} mice (E). There was a mixed inflammatory cell infiltrate around the bronchioles and pulmonary veins. Mice that were *Krt14* (E), *S100a4* (F), or *Adipoq Sharpin*^{-/-} (G) all had normal lungs. Low magnification 40X, high magnification 400X. (TIF)

S7 Fig. Shoulder joint. Female mice, 6 weeks of age, carrying any of the *cre*-recombinase transgenes but no or only one copy of the conditional *Sharpin* gene were normal (A). Mice carrying one or two copies of the ubiquitously expressing *CMV-cre* and homozygous for the conditional *Sharpin* gene (*Sharpin*^{-/-}) (C, D) had lesions similar to but less severe than in the spontaneous *Sharpin*^{cpdm/cpdm} mice (B). The soft tissue surrounding the joint capsule had mild infiltration by granulocytes. Granulocytes and fibrin were present within the joint space. Severity varied between individuals with some males having more severe lesions. *Krt14 Sharpin*^{-/-} mice were normal (E). *S100a4 Sharpin*^{-/-} consistently had severe lesions (F). *Adipoq Sharpin*^{-/-} mice were unaffected. Low magnification 40X, high magnification 400X. (TIF)

S8 Fig. Knee joint histology. Female mice, 6 weeks of age, carrying any of the *cre*-recombinase transgenes but no or only one copy of the conditional *Sharpin* gene were normal (A). Mice carrying one or two copies of the ubiquitously expressing *CMV-cre* and homozygous for the conditional *Sharpin* gene (*Sharpin*^{-/-}) (C, D) had lesions identical to the spontaneous *Sharpin*^{cpdm/cpdm} mice (B). The soft tissue surrounding the joint capsule had mild infiltration by granulocytes. Granulocytes were present within the joint space but were few in number. *Krt14* (E) and *Adipoq Sharpin*^{-/-} (G) joints were unaffected. However, joint lesions were more prominent and severe in the *S100a4-cre* mice (F) but less so than in the knee or temporomandibular joints. Low magnification 40X, high magnification 400X. (TIF)

S9 Fig. Middle ear histology. Female mice, 6 weeks of age, carrying any of the *cre*-recombinase transgenes but no or only one copy of the conditional *Sharpin*^{-/-} gene were normal (A) having middle ears with no evidence of inflammation. By contrast, mice homozygous for the spontaneous *Sharpin*^{cpdm/cpdm} mutation consistently had moderate to severe mixed inflammatory cells in the middle ear and surrounding soft tissues (B). Mice carrying one or two copies of the ubiquitously expressing *CMV-cre* and homozygous for the conditional *Sharpin* gene (*Sharpin*^{-/-}) (C, D) also had middle ear inflammation. Mice carrying the *Krt14* (E), *S100a4* (F), or *Adipoq Sharpin*^{-/-} (G) all had normal, unaffected, middle ears. Low magnification 40X, high magnification 400x. (TIF)

S10 Fig. Peyer's patch histology. Female mice, 6 weeks of age, carrying any of the *cre*-recombinase transgenes but no or only one copy of the conditional *Sharpin*^{-/-} gene were normal (A) having Peyer's patches in their small intestines. Mice carrying one or two copies of the ubiquitously expressing *CMV-cre* and homozygous for the conditional *Sharpin* gene (*Sharpin*^{-/-}) (C, D) had lesions identical to the spontaneous *Sharpin*^{cpdm/cpdm} mice (B). At this age either there was no evidence of Peyer's patches (C, D) or remnants effaced by eosinophils (B, high mag). Mice carrying the *Krt14* (E), *S100a4* (F), or *Adipoq Sharpin*^{-/-} (G) all had normal Peyer's patches. Low magnification 40X, high magnification 400X. (TIF)

S11 Fig. Spleen histology. Female mice, 6 weeks of age, carrying any of the *cre*-recombinase transgenes but no or only one copy of the conditional *Sharpin* gene were normal (A). Mice carrying one or two copies of the ubiquitously expressing *CMV-cre* and homozygous for the

conditional *Sharpin* gene (*Sharpin*^{-/-}) (C, D) had lesions identical to the spontaneous *Sharpin*^{cpdm/cpdm} mice (B). In all 3 of these groups the spleen had severely disrupted white pulp microarchitecture. There was no separate T- and B-cell areas, lack of follicles, marginal zone, and follicular dendritic cells [91]. Mice carrying the *Krt14* (E), *S100a4* (F), or *Adipoq* (G) all had normal spleens. Low magnification 40X, high magnification 400X. (TIF)

S12 Fig. Cervical lymph node histology. Female mice, 6 weeks of age, carrying any of the *cre*-recombinase transgenes but no or only one copy of the conditional *Sharpin* gene were normal (A). Mice homozygous for the spontaneous chronic proliferative dermatitis (*Sharpin*^{cpdm/cpdm}) null mutation had marked lymphoid depletion with effacement of the lymph node by eosinophils (B). Mice carrying one or two copies of the ubiquitously expressing *CMV-cre* on either the BALB (C) or B6 (D) background and homozygous for the conditional *Sharpin* gene (*Sharpin*^{-/-}) had lesions identical to the spontaneous *Sharpin*^{cpdm/cpdm} mice (B). All lymph nodes throughout the body were similarly affected. The cortex and follicles were missing, effaced by a population of granulocytes that were primarily eosinophils. Occasionally areas of the medulla had fibrin deposition and necrosis in the regions where follicles are usually found, as shown for *Sharpin*^{cpdm/cpdm} (B, higher magnification). Mice carrying the *Krt14* (E), *S100a4* (F), or *Adipoq Sharpin*^{-/-} (G) all had normal lymph nodes throughout the body. Low magnification 40X, high magnification 400X.

S13 Fig. Serum immunoglobulins in 5–7 week old WT and *Sharpin*^{cpdm/cpdm} mice. Bars represent the mean \pm SE of 6 mice/group. * p < 0.05. (TIF)

S14 Fig. Expression of mRNA of *Chil3* in wild type (WT) and the indicated mutant mice. Bars represent the mean + SEM of fold change in gene expression in mutant vs. WT mice. *** P < 0.001. (TIF)

S15 Fig. Original uncropped and unadjusted images underlying results reported in Fig 1. (TIF)

Acknowledgments

The authors thank Zoe Reifsnyder for assistance with the figures and Nicholas E. Gott in the Histopathology Scientific Service for performing the histology and immunohistochemistry.

Author Contributions

Conceptualization: John P. Sundberg, Leslie P. Goodwin, Harm HogenEsch.

Formal analysis: John P. Sundberg, Christopher S. Potter, Beth A. Sundberg, Harm HogenEsch.

Funding acquisition: John P. Sundberg, Harm HogenEsch.

Investigation: John P. Sundberg, Kathleen A. Silva, Victoria E. Kennedy, Christopher S. Potter, Anisa Dunham, Harm HogenEsch.

Methodology: John P. Sundberg, Harm HogenEsch.

Project administration: John P. Sundberg, Harm HogenEsch.

Resources: John P. Sundberg, Leslie P. Goodwin, Harm HogenEsch.

Supervision: John P. Sundberg, Harm HogenEsch.

Validation: John P. Sundberg, Harm HogenEsch.

Writing - original draft: John P. Sundberg, C. Herbert Pratt, Harm HogenEsch.

Writing – review & editing: John P. Sundberg, C. Herbert Pratt, Leslie P. Goodwin, Kathleen A. Silva, Victoria E. Kennedy, Christopher S. Potter, Anisa Dunham, Beth A. Sundberg, Harm HogenEsch.

References

- HogenEsch H, Gijbels MJ, Offerman E, van Hooft J, van Bekkum DW, Zurcher C. A spontaneous mutation characterized by chronic proliferative dermatitis in C57BL mice. Am J Pathol. 1993; 143(3):972–82. PMID: 8362989; PubMed Central PMCID: PMC1887192.
- Seymour RE, Hasham MG, Cox GA, Shultz LD, Hogenesch H, Roopenian DC, et al. Spontaneous mutations in the mouse Sharpin gene result in multiorgan inflammation, immune system dysregulation and dermatitis. Genes Immunity. 2007; 8(5):416–21. https://doi.org/10.1038/sj.gene.6364403 PMID: 17538631.
- Hogenesch H, Janke S, Boggess D, Sundberg JP. Absence of Peyer's patches and abnormal lymphoid architecture in chronic proliferative dermatitis (*cpdm/cpdm*) mice. J Immunol. 1999; 162(7):3890–6. PMID: 10201907.
- 4. Hogenesch H, Torregrosa SE, Boggess D, Sundberg BA, Carroll J, Sundberg JP. Increased expression of type 2 cytokines in chronic proliferative dermatitis (*cpdm*) mutant mice and resolution of inflammation following treatment with IL-12. Eur J Immunol. 2001; 31(3):734–42. https://doi.org/10.1002/1521-4141 (200103)31:3<734::aid-immu734>3.0.co;2-9 PMID: 11241277.
- Seymour R, Shirley BJ, Hogenesch H, Shultz LD, Sundberg JP. Loss of function of the mouse Sharpin gene results in Peyer's patch regression. PloS one. 2013; 8(2):e55224. https://doi.org/10.1371/journal. pone.0055224 PMID: 23424624; PubMed Central PMCID: PMC3570409.
- 6. Potter CS, Wang Z, Silva KA, Kennedy VE, Stearns TM, Burzenski L, et al. Chronic proliferative dermatitis in Sharpin null mice: development of an autoinflammatory disease in the absence of B and T lymphocytes and IL4/IL13 signaling. PloS one. 2014; 9(1):e85666. https://doi.org/10.1371/journal.pone. 0085666 PMID: 24465642; PubMed Central PMCID: PMC3897490.
- Wang Z, Potter CS, Sundberg JP, Hogenesch H. SHARPIN is a key regulator of immune and inflammatory responses. J Cell Mol Med. 2012; 16(10):2271–9. https://doi.org/10.1111/j.1582-4934.2012.01574. x PMID: 22452937; PubMed Central PMCID: PMC3402681.
- Sasaki K, Iwai K. Roles of linear ubiquitinylation, a crucial regulator of NF-kappaB and cell death, in the immune system. Immunol Rev. 2015; 266(1):175–89. https://doi.org/10.1111/imr.12308 PMID: 26085215.
- Rittinger K, Ikeda F. Linear ubiquitin chains: enzymes, mechanisms and biology. Open Biol. 2017; 7(4). https://doi.org/10.1098/rsob.170026 PMID: 28446710; PubMed Central PMCID: PMC5413910.
- Lim S, Sala C, Yoon J, Park S, Kuroda S, Sheng M, et al. Sharpin, a novel postsynaptic density protein that directly interacts with the shank family of proteins. Mol Cell Neurosci. 2001; 17(2):385–97. https:// doi.org/10.1006/mcne.2000.0940 PMID: 11178875.
- Haas TL, Emmerich CH, Gerlach B, Schmukle AC, Cordier SM, Rieser E, et al. Recruitment of the linear ubiquitin chain assembly complex stabilizes the TNF-R1 signaling complex and is required for TNFmediated gene induction. Mol Cell. 2009; 36(5):831–44. https://doi.org/10.1016/j.molcel.2009.10.013 PMID: 20005846.
- Ikeda F, Deribe YL, Skanland SS, Stieglitz B, Grabbe C, Franz-Wachtel M, et al. SHARPIN forms a linear ubiquitin ligase complex regulating NF-kappaB activity and apoptosis. Nature. 2011; 471 (7340):637–41. https://doi.org/10.1038/nature09814 PMID: 21455181; PubMed Central PMCID: PMC3085511.
- Tokunaga F, Nakagawa T, Nakahara M, Saeki Y, Taniguchi M, Sakata S, et al. SHARPIN is a component of the NF-kappaB-activating linear ubiquitin chain assembly complex. Nature. 2011; 471 (7340):633–6. https://doi.org/10.1038/nature09815 PMID: 21455180.
- Gerlach B, Cordier SM, Schmukle AC, Emmerich CH, Rieser E, Haas TL, et al. Linear ubiquitination prevents inflammation and regulates immune signalling. Nature. 2011; 471(7340):591–6. https://doi. org/10.1038/nature09816 PMID: 21455173.

- Kumari S, Redouane Y, Lopez-Mosqueda J, Shiraishi R, Romanowska M, Lutzmayer S, et al. Sharpin prevents skin inflammation by inhibiting TNFR1-induced keratinocyte apoptosis. Elife. 2014; 3. https://doi.org/10.7554/eLife.03422 PMID: 25443631; PubMed Central PMCID: PMC4225491.
- Rickard JA, Anderton H, Etemadi N, Nachbur U, Darding M, Peltzer N, et al. TNFR1-dependent cell death drives inflammation in Sharpin-deficient mice. Elife. 2014; 3. https://doi.org/10.7554/eLife.03464 PMID: 25443632; PubMed Central PMCID: PMC4270099.
- Takiuchi T, Nakagawa T, Tamiya H, Fujita H, Sasaki Y, Saeki Y, et al. Suppression of LUBAC-mediated linear ubiquitination by a specific interaction between LUBAC and the deubiquitinases CYLD and OTU-LIN. Genes Cells. 2014; 19(3):254–72. https://doi.org/10.1111/gtc.12128 PMID: 24461064.
- Elliott PR, Leske D, Hrdinka M, Bagola K, Fiil BK, McLaughlin SH, et al. SPATA2 Links CYLD to LUBAC, Activates CYLD, and Controls LUBAC Signaling. Mol Cell. 2016; 63(6):990–1005. https://doi. org/10.1016/j.molcel.2016.08.001 PMID: 27591049; PubMed Central PMCID: PMC5031558.
- Kupka S, De Miguel D, Draber P, Martino L, Surinova S, Rittinger K, et al. SPATA2-Mediated Binding of CYLD to HOIP Enables CYLD Recruitment to Signaling Complexes. Cell Rep. 2016; 16(9):2271–80. https://doi.org/10.1016/j.celrep.2016.07.086 PMID: 27545878; PubMed Central PMCID: PMC5009064.
- Boisson B, Laplantine E, Dobbs K, Cobat A, Tarantino N, Hazen M, et al. Human HOIP and LUBAC deficiency underlies autoinflammation, immunodeficiency, amylopectinosis, and lymphangiectasia. J Exp Med. 2015; 212(6):939–51. https://doi.org/10.1084/jem.20141130 PMID: 26008899; PubMed Central PMCID: PMC4451137.
- Boisson B, Laplantine E, Prando C, Giliani S, Israelsson E, Xu Z, et al. Immunodeficiency, autoinflammation and amylopectinosis in humans with inherited HOIL-1 and LUBAC deficiency. Nat Immunol. 2012; 13(12):1178–86. https://doi.org/10.1038/ni.2457 PMID: 23104095; PubMed Central PMCID: PMC3514453.
- Nilsson J, Schoser B, Laforet P, Kalev O, Lindberg C, Romero NB, et al. Polyglucosan body myopathy caused by defective ubiquitin ligase RBCK1. Ann Neurol. 2013; 74(6):914–9. https://doi.org/10.1002/ana.23963 PMID: 23798481.
- Wang K, Kim C, Bradfield J, Guo Y, Toskala E, Otieno FG, et al. Whole-genome DNA/RNA sequencing identifies truncating mutations in RBCK1 in a novel Mendelian disease with neuromuscular and cardiac involvement. Genome Med. 2013; 5(7):67. https://doi.org/10.1186/gm471 PMID: 23889995; PubMed Central PMCID: PMC3971341.
- Damgaard RB, Walker JA, Marco-Casanova P, Morgan NV, Titheradge HL, Elliott PR, et al. The Deubiquitinase OTULIN is an essential negative regulator of inflammation and autoimmunity. Cell. 2016; 166 (5):1215–30 e20. https://doi.org/10.1016/j.cell.2016.07.019 PMID: 27523608; PubMed Central PMCID: PMC5002269.
- Zhou Q, Yu X, Demirkaya E, Deuitch N, Stone D, Tsai WL, et al. Biallelic hypomorphic mutations in a linear deubiquitinase define otulipenia, an early-onset autoinflammatory disease. Proc Natl Acad Sciences USA. 2016; 113(36):10127–32. https://doi.org/10.1073/pnas.1612594113 PMID: 27559085; PubMed Central PMCID: PMC5018768.
- Steiner A, Harapas CR, Masters SL, Davidson S. An Update on Autoinflammatory diseases: relopathies. Curr Rheumatol Rep. 2018; 20(7):39. https://doi.org/10.1007/s11926-018-0749-x PMID: 29846841.
- Gurung P, Sharma BR, Kanneganti TD. Distinct role of IL-1beta in instigating disease in Sharpin(cpdm) mice. Scientific Reports. 2016; 6:36634. https://doi.org/10.1038/srep36634 PMID: 27892465; PubMed Central PMCID: PMC5125001.
- Rantala JK, Pouwels J, Pellinen T, Veltel S, Laasola P, Mattila E, et al. SHARPIN is an endogenous inhibitor of beta1-integrin activation. Nat Cell Biol. 2011; 13(11):1315–24. https://doi.org/10.1038/ ncb2340 PMID: 21947080; PubMed Central PMCID: PMC3257806.
- Pouwels J, De Franceschi N, Rantakari P, Auvinen K, Karikoski M, Mattila E, et al. SHARPIN regulates uropod detachment in migrating lymphocytes. Cell Rep. 2013; 5(3):619–28. https://doi.org/10.1016/j. celrep.2013.10.011 PMID: 24210817; PubMed Central PMCID: PMC3852511.
- Sharma BR, Karki R, Lee E, Zhu Q, Gurung P, Kanneganti TD. Innate immune adaptor MyD88 deficiency prevents skin inflammation in SHARPIN-deficient mice. Cell Death Differ. 2019; 26(4):741–50. https://doi.org/10.1038/s41418-018-0159-7 PMID: 30038386; PubMed Central PMCID: PMC6460383.
- Khan MH, Salomaa SI, Jacquemet G, Butt U, Miihkinen M, Deguchi T, et al. The Sharpin interactome reveals a role for Sharpin in lamellipodium formation via the Arp2/3 complex. J Cell Sci. 2017; 130 (18):3094–107. https://doi.org/10.1242/jcs.200329 PMID: 28775156; PubMed Central PMCID: PMC5612173.
- 32. Zinngrebe J, Rieser E, Taraborrelli L, Peltzer N, Hartwig T, Ren H, et al.—LUBAC deficiency perturbs TLR3 signaling to cause immunodeficiency and autoinflammation. J Exp Med. 2016; 213(12):2671–89. https://doi.org/10.1084/jem.20160041 PMID: 27810922; PubMed Central PMCID: PMC5110014.

- Douglas T, Champagne C, Morizot A, Lapointe JM, Saleh M. The inflammatory caspases-1 and -11 mediate the pathogenesis of dermatitis in Sharpin-deficient Mice. J Immunol. 2015; 195(5):2365–73. https://doi.org/10.4049/jimmunol.1500542 PMID: 26216893.
- Gurung P, Lamkanfi M, Kanneganti TD. Cutting edge: SHARPIN is required for optimal NLRP3 inflammasome activation. J Immunology. 2015; 194(5):2064–7. https://doi.org/10.4049/jimmunol.1402951 PMID: 25637014; PubMed Central PMCID: PMC4340749.
- Brazee P, Dada LA, Sznajder JI. Role of linear ubiquitination in health and disease. Am J Respir Cell Mol Biol. 2016; 54(6):761–8. https://doi.org/10.1165/rcmb.2016-0014TR PMID: 26848516; PubMed Central PMCID: PMC4942223.
- Jung J, Kim JM, Park B, Cheon Y, Lee B, Choo SH, et al. Newly identified tumor-associated role of human Sharpin. Mol Cell Biochem. 2010; 340(1–2):161–7. https://doi.org/10.1007/s11010-010-0413-x PMID: 20179993.
- De Melo J, Tang D. Elevation of SIPL1 (SHARPIN) increases breast cancer risk. PloS one. 2015; 10(5): e0127546. https://doi.org/10.1371/journal.pone.0127546 PMID: 25992689; PubMed Central PMCID: PMC4438068.
- Tanaka Y, Tateishi K, Nakatsuka T, Kudo Y, Takahashi R, Miyabayashi K, et al. Sharpin promotes hepatocellular carcinoma progression via transactivation of Versican expression. Oncogenesis. 2016; 5 (12):e277. https://doi.org/10.1038/oncsis.2016.76 PMID: 27941932; PubMed Central PMCID: PMC5177774.
- Zhuang T, Yu S, Zhang L, Yang H, Li X, Hou Y, et al. SHARPIN stabilizes estrogen receptor α and promotes breast cancer cell proliferation. Oncotarget. 2017; 8(44):77137–51. https://doi.org/10.18632/oncotarget.20368 PMID: 29100376
- 40. Fu T, Lv X, Kong Q, Yuan C. A novel SHARPIN-PRMT5-H3R2me1 axis is essential for lung cancer cell invasion. Oncotarget. 2017; 8(33):54809–20. https://doi.org/10.18632/oncotarget.18957 PMID: 28903384
- Ojo D, Seliman M, Tang D. Signatures derived from increase in SHARPIN gene copy number are associated with poor prognosis in patients with breast cancer. BBA Clin. 2017; 8:56–65. https://doi.org/10.1016/j.bbacli.2017.07.004 PMID: 28879097; PubMed Central PMCID: PMC5582379.
- 42. Siitonen R, Peuhu E, Autio A, Liljenback H, Mattila E, Metsala O, et al. (68)Ga-DOTA-E[c(RGDfK)]2 PET imaging of SHARPIN-regulated integrin activity in mice. J Nucl Med. 2019; 60(10):1380–7. https://doi.org/10.2967/jnumed.118.222026 PMID: 30850498; PubMed Central PMCID: PMC6785786.
- 43. Yamamotoya T, Nakatsu Y, Matsunaga Y, Fukushima T, Yamazaki H, Kaneko S, et al. Reduced SHARPIN and LUBAC formation may contribute to CCI(4)- or acetaminophen-induced liver cirrhosis in mice. Int J Mol Sci. 2017; 18(2). https://doi.org/10.3390/ijms18020326 PMID: 28165393; PubMed Central PMCID: PMC5343862.
- Matsunaga Y, Nakatsu Y, Fukushima T, Okubo H, Iwashita M, Sakoda H, et al. LUBAC formation is impaired in the livers of mice with MCD-dependent nonalcoholic steatohepatitis. Mediators Inflamm. 2015; 2015:125380. https://doi.org/10.1155/2015/125380 PMID: 26170532; PubMed Central PMCID: PMC4478366.
- Liu P, Jenkins NA, Copeland NG. A highly efficient recombineering-based method for generating conditional knockout mutations. Genome Res. 2003; 13(3):476–84. https://doi.org/10.1101/gr.749203 PMID: 12618378; PubMed Central PMCID: PMC430283.
- Silva K, Sundberg JP. Necropsy methods. In: Hedrich HJ, editor. The laboratory mouse. Second edition / ed. Amsterdam: AP, Elsevier; 2012. p. 779–806 p.
- 47. Sundberg JP, Sundberg BA, Schofield P. Integrating mouse anatomy and pathology ontologies into a phenotyping database: tools for data capture and training. Mam Genome. 2008; 19(6):413–9. https://doi.org/10.1007/s00335-008-9123-z PMID: 18797968; PubMed Central PMCID: PMC2844541.
- 48. Renninger ML, Seymour R, Lillard JW Jr., Sundberg JP, HogenEsch H. Increased expression of chemokines in the skin of chronic proliferative dermatitis mutant mice. Exp Dermatol. 2005; 14(12):906–13. https://doi.org/10.1111/j.1600-0625.2005.00378.x PMID: 16274458.
- 49. Livak KJ, Schmittgen TD. Analysis of relative gene expression data using real-time quantitative PCR and the 2(-Delta Delta C(T)) method. Methods. 2001; 25(4):402–8. https://doi.org/10.1006/meth.2001. 1262 PMID: 11846609.
- Heffner CS, Herbert Pratt C, Babiuk RP, Sharma Y, Rockwood SF, Donahue LR, et al. Supporting conditional mouse mutagenesis with a comprehensive cre characterization resource. Nature Com. 2012; 3:1218. https://doi.org/10.1038/ncomms2186 PMID: 23169059; PubMed Central PMCID: PMC3514490.
- Bolon B. Whole mount enzyme histochemistry as a rapid screen at necropsy for expression of betagalactosidase (LacZ)-bearing transgenes: considerations for separating specific LacZ activity from

- nonspecific (endogenous) galactosidase activity. Toxicol Pathol. 2008; 36(2):265–76. https://doi.org/10.1177/0192623307312693 PMID: 18369090.
- Renninger ML, Seymour RE, Whiteley LO, Sundberg JP, Hogenesch H. Anti-IL5 decreases the number of eosinophils but not the severity of dermatitis in Sharpin-deficient mice. Exp Dermatol. 2010; 19 (3):252–8. https://doi.org/10.1111/j.1600-0625.2009.00944.x PMID: 19650867; PubMed Central PMCID: PMC2852468.
- 53. Sundberg JP, Stearns TM, Joh J, Proctor M, Ingle A, Silva KA, et al. Immune status, strain background, and anatomic site of inoculation affect mouse papillomavirus (MmuPV1) induction of exophytic papillomas or endophytic trichoblastomas. PloS one. 2014; 9(12):e113582. https://doi.org/10.1371/journal.pone.0113582 PMID: 25474466; PubMed Central PMCID: PMC4256377.
- Louka ML, Ramzy MM. Involvement of fibroblast-specific protein 1 (S100A4) and matrix metalloproteinase-13 (MMP-13) in CCl4-induced reversible liver fibrosis. Gene. 2016; 579(1):29–33. https://doi.org/10.1016/j.gene.2015.12.042 PMID: 26721462.
- Gijbels MJ, Zurcher C, Kraal G, Elliott GR, HogenEsch H, Schijff G, et al. Pathogenesis of skin lesions in mice with chronic proliferative dermatitis (cpdm/cpdm). Am J Pathol. 1996; 148(3):941–50. PMID: 8774148; PubMed Central PMCID: PMC1861706.
- Hogenesch H, Sola M, Stearns TM, Silva KA, Kennedy VE, Sundberg JP. Angiogenesis in the skin of SHARPIN-deficient mice with chronic proliferative dermatitis. Exp Mol Pathol. 2016; 101(3):303–7. https://doi.org/10.1016/j.yexmp.2016.05.015 PMID: 27794420; PubMed Central PMCID: PMC5164954.
- 57. Chien SJ, Silva KA, Kennedy VE, HogenEsch H, Sundberg JP. The pathogenesis of chronic eosino-philic esophagitis in SHARPIN-deficient mice. Exp Mol Pathol. 2015; 99(3):460–7. https://doi.org/10.1016/j.yexmp.2015.08.012 PMID: 26321245; PubMed Central PMCID: PMC4679700.
- 58. Yoshimoto T, Mizutani H, Tsutsui H, Noben-Trauth N, Yamanaka K, Tanaka M, et al. IL-18 induction of IgE: dependence on CD4+ T cells, IL-4 and STAT6. Nat Immunol. 2000; 1(2):132–7. https://doi.org/10.1038/77811 PMID: 11248805.
- Yoshizawa Y, Nomaguchi H, Izaki S, Kitamura K. Serum cytokine levels in atopic dermatitis. Clin Exp Dermatol. 2002; 27(3):225–9. https://doi.org/10.1046/j.1365-2230.2002.00987.x PMID: 12072014.
- 60. Trzeciak M, Glen J, Bandurski T, Sokolowska-Wojdylo M, Wilkowska A, Roszkiewicz J. Relationship between serum levels of interleukin-18, IgE and disease severity in patients with atopic dermatitis. Clin Exp Dermat. 2011; 36(7):728–32. https://doi.org/10.1111/j.1365-2230.2011.04113.x PMID: 21689145.
- Pejler G, Abrink M, Ringvall M, Wernersson S. Mast cell proteases. Adv Immunol. 2007; 95:167–255. https://doi.org/10.1016/S0065-2776(07)95006-3 PMID: 17869614.
- 62. Poorafshar M, Helmby H, Troye-Blomberg M, Hellman L. MMCP-8, the first lineage-specific differentiation marker for mouse basophils. Elevated numbers of potent IL-4-producing and MMCP-8-positive cells in spleens of malaria-infected mice. Eur J Immunol. 2000; 30(9):2660–8. https://doi.org/10.1002/1521-4141(200009)30:9<2660::AID-IMMU2660>3.0.CO;2-I PMID: 11009100.
- 63. Hunt JE, Friend DS, Gurish MF, Feyfant E, Sali A, Huang C, et al. Mouse mast cell protease 9, a novel member of the chromosome 14 family of serine proteases that is selectively expressed in uterine mast cells. J Biol Chem. 1997; 272(46):29158–66. https://doi.org/10.1074/jbc.272.46.29158 PMID: 9360993.
- 64. Ge Y, Jippo T, Lee YM, Adachi S, Kitamura Y. Independent influence of strain difference and mi transcription factor on the expression of mouse mast cell chymases. Am J Pathol. 2001; 158(1):281–92. https://doi.org/10.1016/S0002-9440(10)63967-3 PMID: 11141502; PubMed Central PMCID: PMC1850270.
- 65. Li Q, Kingman J, van de Wetering K, Tannouri S, Sundberg JP, Uitto J. Abcc6 knockout rat model highlights the role of liver in PPi homeostasis in pseudoxanthoma elasticum. J Invest Dermatol. 2017; 137 (5):1025–32. https://doi.org/10.1016/j.jid.2016.11.042 PMID: 28111129.
- 66. Sundberg JP, Boggess D, Sundberg BA, Eilertsen K, Parimoo S, Filippi M, et al. Asebia-2J (Scd^{fab2J}): a new allele and a model for scarring alopecia. Am J Pathol. 2000; 156(6):2067–75. https://doi.org/10.1016/S0002-9440(10)65078-X PMID: 10854228; PubMed Central PMCID: PMC1850069.
- 67. Berger SB, Kasparcova V, Hoffman S, Swift B, Dare L, Schaeffer M, et al. Cutting Edge: RIP1 kinase activity is dispensable for normal development but is a key regulator of inflammation in SHARPIN-deficient mice. J Immunol. 2014; 192(12):5476–80. https://doi.org/10.4049/jimmunol.1400499 PMID: 24821972; PubMed Central PMCID: PMC4048763.
- 68. Sproule TJ, Bubier JA, Grandi FC, Sun VZ, Philip VM, McPhee CG, et al. Molecular identification of collagen 17a1 as a major genetic modifier of laminin gamma 2 mutation-induced junctional epidermolysis bullosa in mice. PLoS genetics. 2014; 10(2):e1004068. https://doi.org/10.1371/journal.pgen.1004068 PMID: 24550734; PubMed Central PMCID: PMC3923665.

- Zhu L, Okano S, Takahara M, Chiba T, Tu Y, Oda Y, et al. Expression of S100 protein family members in normal skin and sweat gland tumors. J Dermatol Sci. 2013; 70(3):211–9. https://doi.org/10.1016/j. jdermsci.2013.03.002 PMID: 23623205.
- Mitoma C, Kohda F, Mizote Y, Miake A, Ijichi A, Kawahara S, et al. Localization of S100A2, S100A4, S100A6, S100A7, and S100P in the human hair follicle. Fukuoka Igaku Zasshi. 2014; 105(7):148–56. PMID: 25507257.
- Fei F, Qu J, Li C, Wang X, Li Y, Zhang S. Role of metastasis-induced protein S100A4 in human non-tumor pathophysiologies. Cell Biosci. 2017; 7:64. https://doi.org/10.1186/s13578-017-0191-1 PMID: 29204268; PubMed Central PMCID: PMC5702147.
- Klingelhofer J, Senolt L, Baslund B, Nielsen GH, Skibshoj I, Pavelka K, et al. Up-regulation of metastasis-promoting S100A4 (Mts-1) in rheumatoid arthritis: putative involvement in the pathogenesis of rheumatoid arthritis. Arthritis Rheum. 2007; 56(3):779–89. https://doi.org/10.1002/art.22398 PMID: 17328050.
- 73. Konishi H, Tsutsui H, Murakami T, Yumikura-Futatsugi S, Yamanaka K, Tanaka M, et al. IL-18 contributes to the spontaneous development of atopic dermatitis-like inflammatory skin lesion independently of IgE/stat6 under specific pathogen-free conditions. Proc Natl Acad Sci USA. 2002; 99(17):11340–5. https://doi.org/10.1073/pnas.152337799 PMID: 12151598; PubMed Central PMCID: PMC123258.
- Thijs JL, Nierkens S, Herath A, Bruijnzeel-Koomen CA, Knol EF, Giovannone B, et al. A panel of biomarkers for disease severity in atopic dermatitis. Clin Exp Allergy. 2015; 45(3):698–701. https://doi.org/10.1111/cea.12486 PMID: 25599896.
- Hammad H, Lambrecht BN. Barrier epithelial cells and the control of type 2 immunity. Immunity. 2015; 43(1):29–40. https://doi.org/10.1016/j.immuni.2015.07.007 PMID: 26200011.
- Salimi M, Barlow JL, Saunders SP, Xue L, Gutowska-Owsiak D, Wang X, et al. A role for IL-25 and IL-33-driven type-2 innate lymphoid cells in atopic dermatitis. J Exp Med. 2013; 210(13):2939–50. https://doi.org/10.1084/jem.20130351 PMID: 24323357; PubMed Central PMCID: PMC3865470.
- Kim BS, Siracusa MC, Saenz SA, Noti M, Monticelli LA, Sonnenberg GF, et al. TSLP elicits IL-33-independent innate lymphoid cell responses to promote skin inflammation. Sci Transl Med. 2013; 5 (170):170ra16. https://doi.org/10.1126/scitranslmed.3005374 PMID: 23363980; PubMed Central PMCID: PMC3637661.
- 78. Yoo J, Omori M, Gyarmati D, Zhou B, Aye T, Brewer A, et al. Spontaneous atopic dermatitis in mice expressing an inducible thymic stromal lymphopoietin transgene specifically in the skin. J Exp Med. 2005; 202(4):541–9. https://doi.org/10.1084/jem.20041503 PMID: 16103410; PubMed Central PMCID: PMC2212851
- Imai Y, Yasuda K, Sakaguchi Y, Haneda T, Mizutani H, Yoshimoto T, et al. Skin-specific expression of IL-33 activates group 2 innate lymphoid cells and elicits atopic dermatitis-like inflammation in mice. Proc Natl Acad Sci USA. 2013; 110(34):13921–6. https://doi.org/10.1073/pnas.1307321110 PMID: 23918359; PubMed Central PMCID: PMC3752227.
- Soumelis V, Reche PA, Kanzler H, Yuan W, Edward G, Homey B, et al. Human epithelial cells trigger dendritic cell mediated allergic inflammation by producing TSLP. Nat Immunol. 2002; 3(7):673–80. https://doi.org/10.1038/ni805 PMID: 12055625.
- 81. Pushparaj PN, Tay HK, H'Ng S C, Pitman N, Xu D, McKenzie A, et al. The cytokine interleukin-33 mediates anaphylactic shock. Proc Natl Acad Sci USA. 2009; 106(24):9773–8. https://doi.org/10.1073/pnas.0901206106 PMID: 19506243; PubMed Central PMCID: PMC2700978.
- Peltzer N, Darding M, Montinaro A, Draber P, Draberova H, Kupka S, et al. LUBAC is essential for embryogenesis by preventing cell death and enabling haematopoiesis. Nature. 2018; 557(7703):112– 7. https://doi.org/10.1038/s41586-018-0064-8 PMID: 29695863; PubMed Central PMCID: PMC5947819.
- **83.** Rothenberg ME, Hogan SP. The eosinophil. Annu Rev Immunol. 2006; 24:147–74. https://doi.org/10.1146/annurev.immunol.24.021605.090720 PMID: 16551246.
- 84. Pope SM, Zimmermann N, Stringer KF, Karow ML, Rothenberg ME. The eotaxin chemokines and CCR3 are fundamental regulators of allergen-induced pulmonary eosinophilia. J Immunol. 2005; 175 (8):5341–50. https://doi.org/10.4049/jimmunol.175.8.5341 PMID: 16210640.
- 85. Eklund KK, Ghildyal N, Austen KF, Stevens RL. Induction by IL-9 and suppression by IL-3 and IL-4 of the levels of chromosome 14-derived transcripts that encode late-expressed mouse mast cell proteases. J Immunol. 1993; 151(8):4266–73. PMID: 7691943.
- 86. El Hachem C, Hener P, Kirstetter P, Li J, Chan S, Li M. Treatment of MCPT8(DTR) mice with high- or low-dose diphtheria toxin leads to differential depletion of basophils and granulocyte-macrophage progenitors. Eur J Immunol. 2018; 48(5):861–73. https://doi.org/10.1002/eji.201747351 PMID: 29315532.
- 87. Schneider E, Petit-Bertron AF, Bricard R, Levasseur M, Ramadan A, Girard JP, et al. IL-33 activates unprimed murine basophils directly in vitro and induces their in vivo expansion indirectly by promoting

- hematopoietic growth factor production. J Immunol. 2009; 183(6):3591–7. https://doi.org/10.4049/jimmunol.0900328 PMID: 19684081.
- Siracusa MC, Saenz SA, Hill DA, Kim BS, Headley MB, Doering TA, et al. TSLP promotes interleukin-3independent basophil haematopoiesis and type 2 inflammation. Nature. 2011; 477(7363):229–33. https://doi.org/10.1038/nature10329 PMID: 21841801; PubMed Central PMCID: PMC3263308.
- 89. Tokunaga F, Sakata S, Saeki Y, Satomi Y, Kirisako T, Kamei K, et al. Involvement of linear polyubiquity-lation of NEMO in NF-kappaB activation. Nat Cell Biol. 2009; 11(2):123–32. https://doi.org/10.1038/ncb1821 PMID: 19136968.
- 90. Shimizu S, Fujita H, Sasaki Y, Tsuruyama T, Fukuda K, Iwai K. Differential involvement of the Npl4 zinc finger domains of SHARPIN and HOIL-1L in linear ubiquitin chain assembly complex-mediated cell death protection. Mol Cell Biol. 2016; 36(10):1569–83. https://doi.org/10.1128/MCB.01049-15 PMID: 26976635; PubMed Central PMCID: PMC4859691.
- Seymour R, Sundberg JP, Hogenesch H. Abnormal lymphoid organ development in immunodeficient mutant mice. Vet Pathol. 2006; 43(4):401–23. https://doi.org/10.1354/vp.43-4-401 PMID: 16846982.