





CASE REPORT

A case of invasive pulmonary aspergillosis associated with clozapine-induced agranulocytosis

Akiyoshi Yokode M.D.¹ | Masaki Fujiwara M.D., Ph.D.¹  | Toshiki Terao M.D.²  |
 Shinji Sakamoto M.D., Ph.D.¹ | Yuto Yamada M.D., Ph.D.³  | Ryota Sato M.D.⁴ |
 Momoko Mishima M.D.⁴ | Yuji Yada M.D., Ph.D.⁴ | Ken-Ichi Matsuoka M.D., Ph.D.⁵ |
 Manabu Takaki M.D., Ph.D.³ 

¹Department of Neuropsychiatry, Okayama University Hospital, Okayama, Japan

²Department of Hematology and Oncology, Okayama University Hospital, Okayama, Japan

³Department of Neuropsychiatry, Okayama University Graduate School of Medicine, Dentistry, and Pharmaceutical Sciences, Okayama, Japan

⁴Okayama Psychiatric Medical Center, Okayama, Japan

⁵Department of Hematology, Endocrinology and Metabolism, Tokushima University Graduate School of Biomedical Sciences, Tokushima, Japan

Correspondence

Masaki Fujiwara M.D., Ph.D., Department of Neuropsychiatry, Okayama University Hospital, 2-5-1 Shikata-cho, Kita-ku, Okayama, Japan.
 Email: mfujiwara@okayama-u.ac.jp

Abstract

Background: Clozapine-induced agranulocytosis (CLIA) is a rare but serious complication. Fever associated with CLIA is typically treated with broad-spectrum antimicrobials, but empiric antifungal therapy is rarely used. While bacterial and viral infections have been reported in CLIA cases, no cases of fungal infections complicated by CLIA have been documented. We report the first case of CLIA complicated by invasive pulmonary aspergillosis (IPA) in a patient with schizophrenia. The diagnosis of IPA was made using serum β -D-glucan, *Aspergillus* galactomannan antigen tests, and chest computed tomography (CT).

Case presentation: We present a case of a 51-year-old man with schizophrenia who developed CLIA complicated by IPA. The patient, diagnosed with treatment-resistant schizophrenia, was started on clozapine, but 9 months later he presented with fever, cough, leukopenia, and neutropenia. Clozapine was discontinued, and empirical treatments with cefepime and filgrastim were initiated. Serum β -D-glucan and *Aspergillus* galactomannan antigen tests were positive, and chest CT showed well-circumscribed nodules, leading to a probable diagnosis of IPA. Antifungal therapy was switched from micafungin to voriconazole according to guidelines. His neutropenia and fever improved, and he was re-transferred to a psychiatric hospital.

Conclusion: CLIA can be complicated by fungal infections. When patients with CLIA present with fever, fungal infections, including IPA, should be considered in the differential diagnosis. Serological tests, including β -D-glucan and *Aspergillus* galactomannan, are useful for the diagnosis of IPA as well as the appropriate use of antifungal agents in patients with CLIA.

KEYWORDS

clozapine-induced agranulocytosis, fungal infections, invasive pulmonary aspergillosis, schizophrenia

This is an open access article under the terms of the [Creative Commons Attribution-NonCommercial](https://creativecommons.org/licenses/by-nc/4.0/) License, which permits use, distribution and reproduction in any medium, provided the original work is properly cited and is not used for commercial purposes.

© 2025 The Author(s). *Psychiatry and Clinical Neurosciences Reports* published by John Wiley & Sons Australia, Ltd on behalf of Japanese Society of Psychiatry and Neurology.

BACKGROUND

Clozapine-induced agranulocytosis (CLIA) occurs in 0.4%–0.9% of patients treated with clozapine.^{1,2} When CLIA presents with fever, broad-spectrum antimicrobials are administered empirically, but empiric antifungal therapy is not usually provided.³ Although bacterial or viral infections associated with CLIA have been reported,^{4,5} there are no reports of fungal infection complicated by CLIA. Here, we report a case of schizophrenia with CLIA and invasive pulmonary aspergillosis (IPA). We successfully diagnosed IPA using serum β -D-glucan, an *Aspergillus* galactomannan antigen test, and chest computed tomography (CT). To the best of our knowledge, this is the first report of a fungal infection complicated by CLIA.

CASE PRESENTATION

A 51-year-old man with a history of schizophrenia presented with catatonia at a local psychiatric hospital. His medical history was otherwise unremarkable, including no history of diabetes. He had been taking olanzapine for the past 10 years but discontinued medication because his auditory hallucinations relapsed. He was hospitalized and treated with antipsychotics, including olanzapine

20 mg/day and lurasidone 80 mg/day for 3 months, but his psychotic symptoms did not improve, therefore he was diagnosed with treatment-resistant schizophrenia. Clozapine was initiated and the dose was titrated to 250 mg/day. Blood tests were performed every 1–2 weeks to monitor blood cell counts. The patient had poor tolerability to further increases in clozapine dosage due to sedation and constipation. As the improvement in psychiatric symptoms was insufficient, risperidone was added as augmentation therapy 7 months after starting clozapine and was titrated up to 4 mg. Nine months after the initiation of clozapine, he presented with a fever of 38.6°C and a cough. His other vital signs remained stable. His blood count indicated leukopenia and neutropenia (white cell count 1600/ μ L, absolute neutrophil count 35/ μ L). He was diagnosed with CLIA and transferred to our university hospital on the same day for treatment in collaboration with the hematology department. On admission, clozapine was discontinued, and he was started on filgrastim 75 μ g/day and cefepime 2 g q8h. The sputum culture and the blood culture test were negative. Serum β -D-glucan was detected on day 2 and micafungin 150 mg/day was added as an empirical antifungal treatment. On day 7, *Aspergillus* galactomannan antigen was detected in serum. Non-contrast chest CT revealed dense, well-circumscribed nodules (Figure 1) and he was diagnosed with probable IPA.⁶ We changed antifungal agents from micafungin to voriconazole

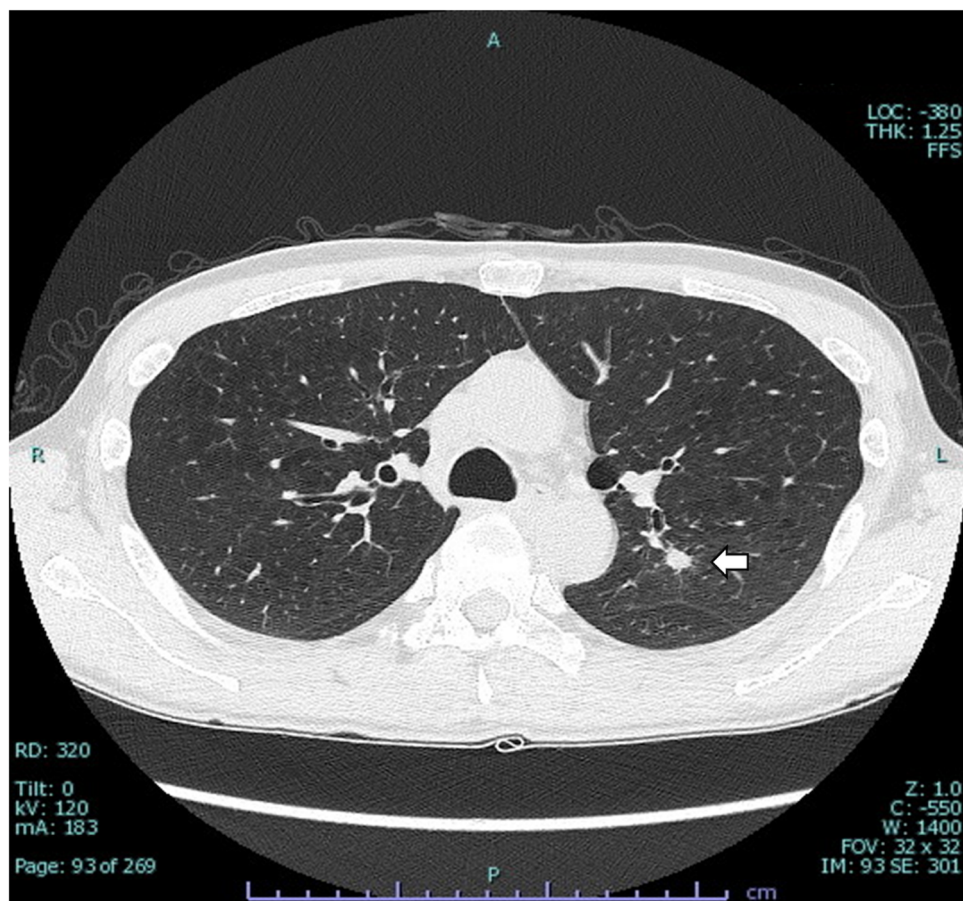

FIGURE 1 Chest computed tomography scan showing a well-circumscribed nodular lesion in the left upper lobe (arrow).

400 mg/day according to the current guidelines for aspergillosis.³ Because his fever and neutropenia improved, filgrastim and cefepime were discontinued on day 9. On day 13, he was re-transferred to the local psychiatric hospital for continued psychiatric treatment. Risperidone 4 mg/day was continued and delusion persisted. The duration of voriconazole treatment was until the nodules disappeared on CT chest images (Figure 2). The course of treatment is shown in Figure 3.

DISCUSSION

This is the first case report of a fungal infection and IPA complicated by CLIA. In this case, IPA was diagnosed at an early stage of fever by combined tests for β -D-glucan and *Aspergillus* antigen. In general, empiric antifungal therapy is not recommended for febrile neutropenia without prolonged neutropenia or persistent fever, and neutropenia for more than 10 days is a risk for fungal infection.³ Because the median number of days to recovery from CLIA was reported to be 10 days (range 2–68 days),⁷ an examination for fungal infection is required. Furthermore, the early initiation of antifungal treatment is warranted for patients with strongly suspected IPA.³ Because

invasive fungal infections are a major cause of morbidity and mortality in immunocompromised patients, prompt diagnosis using serological tests and initiation of preemptive antifungal treatment may help avoid serious complications in CLIA patients.

In this case, the use of combined tests for β -D-glucan and *Aspergillus* antigen enabled the differentiation of invasive aspergillosis from other fungal infections, leading to the appropriate antifungal drug administration. In neutropenic patients, micafungin is tolerated better than voriconazole,⁸ and it is widely used as an empiric antifungal therapy, especially in patients with suspected *Candida* infection. However, voriconazole, but not micafungin, is recommended as an initial treatment for IPA because limited data are available for echinocandins, including micafungin, as primary therapy.³ Therefore, it is important to differentiate *Aspergillus* infection from other fungal infections, especially when respiratory symptoms are present and CT chest imaging reveals well-circumscribed nodules in CLIA patients.

A proven diagnosis of IPA requires histopathological evidence of mycelium with tissue damage or the detection of *Aspergillus* spp. by the culture of specimens obtained from lung biopsies.⁶ These tests have low sensitivity, and immunocompromised patients have a higher risk for complications of transbronchial lung biopsy or bronchoalveolar lavage.⁹ Noninvasive serological tests may be useful for

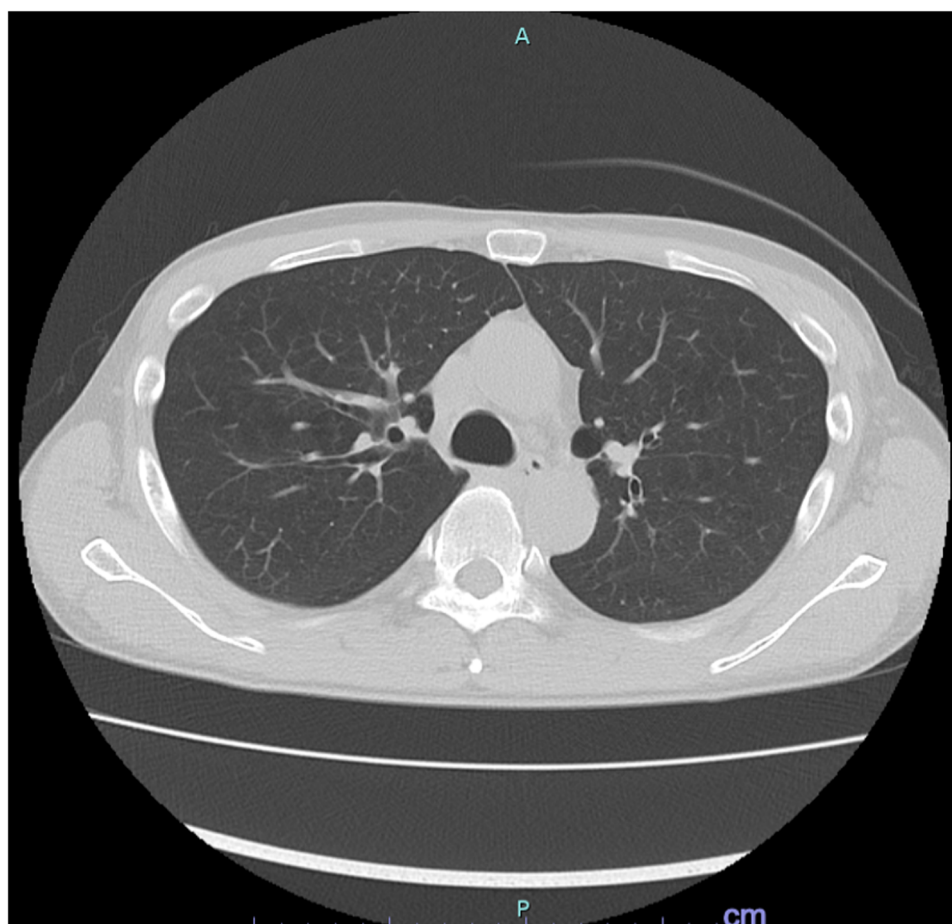

FIGURE 2 One month after the transfer, a chest computed tomography scan showed that the nodular lesion had disappeared.

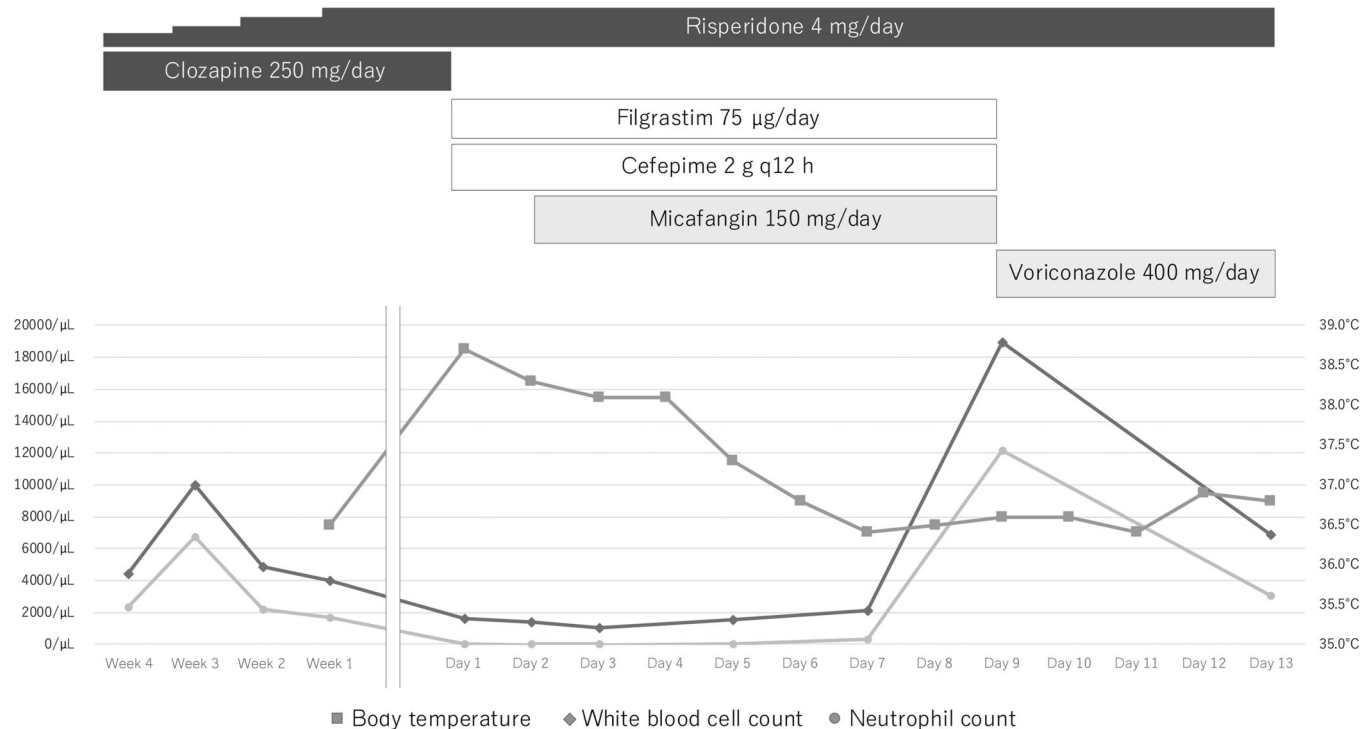

FIGURE 3 Progress chart showing temperature and blood counts. On the left of the two lines are the results of weekly blood tests prior to admission. wk, week.

immunocompromised CLIA patients with psychotic symptoms because invasive diagnostic tests may be difficult to perform in these patients.

CLIA is most commonly observed within the first 6 months after the initiation of clozapine. However, a study investigating the onset timing of CLIA reported that 21% of cases occurred after 6 months.¹⁰ In cases of late-onset agranulocytosis, it is essential to rule out the possibility of neutropenia caused by medications other than clozapine. In this case, the improvement in the neutrophil count after discontinuing clozapine suggests that risperidone-induced neutropenia is unlikely, and clozapine is considered the causative drug.

When selecting an alternative antipsychotic to clozapine under antifungal therapy, caution must be exercised due to potential drug interactions. Voriconazole is metabolized by cytochrome P450 enzymes, including CYP2C9, CYP2C19, and CYP3A4, and it inhibits CYP3A4. As a result, several antipsychotic drugs are contraindicated for co-administration according to Japanese package inserts. Risperidone is partially metabolized by CYP3A4, so caution is required when using these medications together.¹¹ Adverse effects, including QT prolongation, were monitored and no adverse events were observed.

CONCLUSION

In conclusion, CLIA can be complicated by fungal infections. When patients with CLIA present with fever, fungal infections including IPA should be considered in the differential diagnosis. The above

serological tests are useful for the diagnosis of IPA as well as the appropriate use of antifungal agents in CLIA patients.

AUTHOR CONTRIBUTIONS

Akiyoshi Yokode: Conceptualization; literature search; writing—original draft. **Masaki Fujiwara:** Conceptualization; project administration; supervision; writing—review and editing. **Toshiki Terao:** Conceptualization; writing—review and editing. **Shinji Sakamoto:** Conceptualization; writing—review and editing. **Yuto Yamada:** Conceptualization; writing—review and editing. **Ryota Sato:** Conceptualization; writing—review and editing. **Momoko Mishima:** Conceptualization; writing—review and editing. **Yuji Yada:** Conceptualization; writing—review and editing. **Ken-ichi Matsuoka:** Conceptualization; writing—review and editing. **Manabu Takaki:** Conceptualization; supervision; writing—review and editing.

ACKNOWLEDGMENTS

We thank J. Ludovic Croxford, PhD, from Edanz (<https://jp.edanz.com/ac>) for editing a draft of this manuscript.

CONFLICT OF INTEREST STATEMENT

Akiyoshi Yokode declares no conflict of interest. Masaki Fujiwara reports personal fees from Mochida and Eisai outside the submitted work. Manabu Takaki reports personal fees from Otsuka, Viatrix, Takeda, Sumitomo Pharma, Meiji, and Eisai outside the submitted work. Manabu Takaki is an Editorial Board member of *Psychiatry and Clinical Neurosciences Reports* and a co-author of this article. To minimize bias, they were excluded from all editorial decision-making

related to the acceptance of this article for publication. Shinji Sakamoto personal fees from Otsuka, Meiji, Kyowa, and Eisai outside the submitted work. Yuto Yamada reports personal fees from Meiji and Sumitomo Pharma outside the submitted work. Yuji Yada reports personal fees from Otsuka and Sumitomo Pharma outside the submitted work. The remaining authors declare no conflicts of interest.

DATA AVAILABILITY STATEMENT

N/A.

ETHICS APPROVAL STATEMENT

This is a case report which does not require ethics committee approval.

PATIENT CONSENT STATEMENT

Written informed consent for publication was obtained from the surrogate of the patient.

CLINICAL TRIAL REGISTRATION

N/A.

ORCID

Masaki Fujiwara  <http://orcid.org/0000-0002-6181-3166>

Toshiki Terao  <http://orcid.org/0000-0002-6728-3346>

Yuto Yamada  <http://orcid.org/0000-0001-8170-4795>

Manabu Takaki  <http://orcid.org/0000-0002-7371-2821>

REFERENCES

1. Li XH, Zhong XM, Lu L, Zheng W, Wang S, Rao W, et al. The prevalence of agranulocytosis and related death in clozapine-treated patients: a comprehensive meta-analysis of observational studies. *Psychol Med*. 2020;50:583–94.
2. Alvir JMJ, Lieberman JA, Safferman AZ, Schwimmer JL, Schaaf JA. Clozapine-induced agranulocytosis. incidence and risk factors in the United States. *N Engl J Med*. 1993;329:162–7.
3. Patterson TF, Thompson GR, Denning DW, Fishman JA, Hadley S, Herbrecht R, et al. Practice guidelines for the diagnosis and management of aspergillosis: 2016 update by the Infectious Diseases Society of America. *Clin Infect Dis*. 2016;63:e1–e60.
4. Melzer M, Hassanyeh FK, Snow MH, Ong ELC. Sepsis and neutropenia induced by clozapine. *Clin Microbiol Infect*. 1998;4:604–5.
5. Verbeeck W, Berk M. Clozapine associated neutropenia and cytomegalovirus colitis. *Pharmacopsychiatry*. 1998;31:236–7.
6. Donnelly JP, Chen SC, Kauffman CA, Steinbach WJ, Baddley JW, Verweij PE, et al. Revision and update of the consensus definitions of invasive fungal disease from the European Organization for Research and Treatment of Cancer and the Mycoses Study Group Education and Research Consortium. *Clin Infect Dis*. 2020;71:1367–76.
7. Matsui K, Ishibashi M, Kawano M, Oshibuchi H, Ishigooka J, Nishimura K, et al. Clozapine-induced agranulocytosis in Japan: Changes in leukocyte/neutrophil counts before and after discontinuation of clozapine. *Hum Psychopharmacol*. 2020;35:e2739.
8. Oyake T, Kowata S, Murai K, Ito S, Akagi T, Kubo K, et al. Comparison of micafungin and voriconazole as empirical antifungal therapies in febrile neutropenic patients with hematological disorders: a randomized controlled trial. *Eur J Haematol*. 2016;96:602–9.
9. Du Rand IA, Blaikley J, Booton R, Chaudhuri N, Gupta V, Khalid S, et al. British Thoracic Society guideline for diagnostic flexible bronchoscopy in adults: accredited by NICE. *Thorax*. 2013;68:i1–i44.
10. Lahdelma L, Appelberg B. Clozapine-induced agranulocytosis in Finland, 1982–2007: long-term monitoring of patients is still warranted. *J Clin Psychiatry*. 2012;73:837–42.
11. Spina E, Barbieri MA, Cicala G, de Leon J. Clinically relevant interactions between atypical antipsychotics and anti-infective agents. *Pharmaceuticals*. 2020;13:439.

How to cite this article: Yokode A, Fujiwara M, Terao T, Sakamoto S, Yamada Y, Sato R, et al. A case of invasive pulmonary aspergillosis associated with clozapine-induced agranulocytosis. *Psychiatry Clin Neurosci Rep*. 2025;4:e70077. <https://doi.org/10.1002/pcn5.70077>