Images in Clinical Tropical Medicine

Spinal Tuberculosis

Melody Lyn Chipeio, ¹ Anousheh Sayah, ² and Christian John Hunter ³*

¹Intermediate Hospital Katutura, Ministry of Health and Social Services, Windhoek, Namibia; ²Division of Neuroradiology and Neurointerventional Radiology, Department of Radiology, MedStar Georgetown University Hospital, Washington, District of Columbia; ³School of Medicine, University of Namibia, Windhoek, Namibia

A 23-year-old young woman who was previously healthy presented to our medicine outpatient department with a 1-year history of lower back pain that now inhibited her activities

systemic complaints. The pain was described as a persistent dull aching pain that does not radiate but is associated with a growing mass or deformity in the lumbar region, as well as

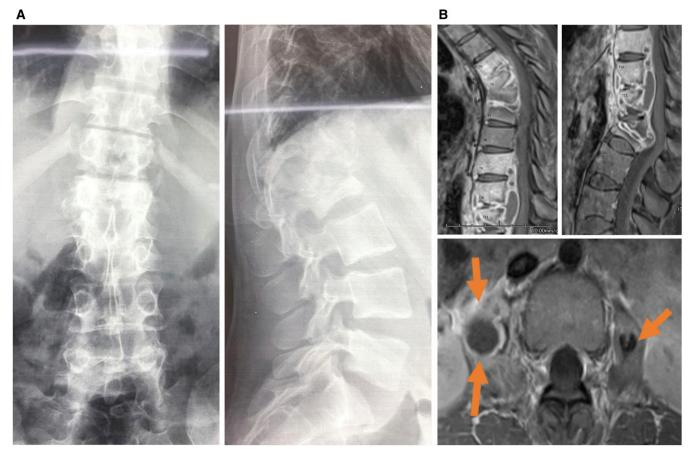

FIGURE 1. (A)Anterior/posterior and lateral views of the lumbar spine demonstrate severe compression deformity of T12 and L1 vertebral bodies, with focal kyphosis at the T12-L1 level. The lower thoracic vertebrae also demonstrate diffuse demineralization. There is prominence of the paraspinal soft tissues in the lower thoracic/upper lumbar region. The severe collapse of a vertebral body, also known as vertebra plana, can be seen with TB, especially in the absence of trauma. (B). MRI of the thoracolumbar region demonstrates enhancement of multiple lower thoracic and upper lumbar levels with severe compression deformity of T12 and L1 vertebral bodies with focal kyphosis. There is also compression deformity of T4-T7 levels with associated focal kyphosis. Rim-enhancing collections surround these levels and are found within bilateral psoas muscles (arrows), compatible with the cold abscesses of TB. There is subligamentous spread from the vertebral level to the level with some areas where the disc spaces are spared from disease, an imaging finding suggestive of TB. TB = tuberculosis. This figure appears in color at www.ajtmh.org.

of daily living. She lives in a village near a river bordering Southern Angola with her mother and sister where she was referred to our center by the local clinic. She has no other weakness in her lower limbs. She had no history of trauma and no familial history of malignancy. She reported unintentional weight loss, night sweats, and loss of appetite over the last 6 months. She denied any history of cough. She had no urinary or bowel incontinence.

On examination, she appeared healthy and was not in distress. Her lower back and sacrum were tender to light palpation. Her gait was normal. There was small structural

^{*} Address correspondence to Christian John Hunter, School of Medicine, University of Namibia, Windhoek, Namibia. E-mail: cjhunter@gmail.com

1606 CHIPEIO AND OTHERS

kyphosis apparent in her lumbar region (gibbus deformity). Neurological examination was unremarkable, except for mild lower extremity weakness. Her rectal sphincter tone was normal. A HIV test was not reactive. Complete blood count, differential renal function, and electrolytes were all within normal range. Sputum was negative for tuberculosis (TB) by a cartridge-based nucleic acid amplification test. Her erythrocyte sedimentation rate was 130 (normal range 29) mm/hour. Her chest radiograph showed no evidence of pulmonary TB. Her spine radiograph and magnetic resonance imaging (MRI) of the spine are shown in Figure 1. Biopsy of the lesion was not possible due to lack of local resources.

In light of her history, symptoms, and radiographic images, she was started on standard TB therapy, despite the lack of biopsy and proven TB. She was discharged home to be followed up in the spine clinic after 2 months.

Tuberculosis usually infects the lungs; however, in a significant minority (10–15%), there is extrapulmonary manifestation. Extrapulmonary manifestation is usually associated with HIV infection in our region. Spinal involvement occurs in 1–2% of all patients with TB. Our region has a very high burden of both HIV and TB; this is a reason for patients presenting with back pain. A negative chest radiograph or sputum test is not sufficient to rule out the diagnosis extrapulmonary TB with spinal involvement. If the lesion is large, the treatment procedure consists of prolonged treatment with standard TB medications before and after debridement of the site, followed by stabilization and reconstruction surgeries if necessary. Unfortunately, the availability of both MRI and spinal surgeons in this region is very limited, and many of these patients are not

able to receive treatment even if disease is advanced. Untreated, spinal TB can lead to compression of neural structures and debilitating deformity.³ Recognition of the incidence and findings in developing countries is key to detect cases early enough to be treated and medically managed and to avoid serious complications.

Received December 1, 2020. Accepted for publication January 14, 2021

Published online March 15, 2021.

Authors' addresses: Melody Lyn Chipeio and Christian John Hunter, School of Medicine, University of Namibia Faculty of Health Sciences, Windhoek, Namibia, E-mails: mechipeio@gmail.com and chunter@unam.na. Anousheh Sayah, Department of Radiology, MedStar Georgetown University Hospital, Washington, DC, E-mail: anousheh. sayah@qunet.georgetown.edu.

This is an open-access article distributed under the terms of the Creative Commons Attribution (CC-BY) License, which permits unrestricted use, distribution, and reproduction in any medium, provided the original author and source are credited.

REFERENCES

- 1. Moore SL, Rafii M, 2001. Imaging of musculoskeletal and spinal tuberculosis. *Radiol Clin North America* 39: 329–342.
- Turgut M, 2001. Spinal tuberculosis (Pott's disease): its clinical presentation, surgical management, and outcome. A survey study on 694 patients. Neurosurg Rev 24: 8–13.
- Dunn R, van der Horst A, Lippross S, 2015. Tuberculosis of the spine–prospective neurological and patient reported outcome study. Clin Neurol Neurosurgery 133: 96–101.