



Difference in the efficacy of intravitreal dexamethasone implant before and after silicone oil removal

A case report

Jae Hong An, MD, Yu Cheol Kim, MD, PhD*

Abstract

Rationale: An intravitreal dexamethasone (IV-DEX) implant is safe and effective for the treatment of macular edemas; however, the efficacy of IV-DEX implants in silicone oil (SO)-filled eyes remains controversial. There is no previous study comparing an IV-DEX implant in the same eye with and without intravitreal SO.

Patient concerns: A 72-year-old man with proliferative diabetic retinopathy, macular edema, and rhegmatogenous retinal detachment, treated with pars plana vitrectomy with SO tamponade had refractory macular edema.

Diagnosis: Refractory macular edema.

Intervention: Subtenon triamcinolone injection, intravitreal anti-vascular endothelial growth factor injection, and IV-DEX implantation were performed; this was followed by intravitreal SO removal combined with IV-DEX implantation.

Outcomes: The macular edema did not decrease significantly with posterior subtenon triamcinolone injection, intravitreal antivascular endothelial growth factor injection, and IV-DEX implantation; however, the edema was relieved after SO removal and a new IV-DEX implantation.

Lessons: IV-DEX implant may be less efficacious in the treatment of macular edema in an SO-filled eye than that in a normal vitreous cavity.

Abbreviations: BCVA = best-corrected visual acuity, CSMT = central subfield macular thickness, IV-DEX = intravitreal dexamethasone, PPV = pars plana vitrectomy, SO = silicone oil.

Keywords: dexamethasone, efficacy, intravitreal implant, macular edema, silicone oil

1. Introduction

An intravitreal dexamethasone implant (IV-DEX implant; Ozurdex, Allergan, Inc., CA, USA) for the sustained release of

Editor: Maya Saranathan.

This research was supported by the Bisa Research Grant of Keimyung University in 2020 and Keimyung University and National Research Foundation of Korea (NRF-2019R1G1A1011559).

A written informed consent was obtained from the patient for publication of this case report.

The authors have no conflicts of interests to disclose.

All data generated or analyzed during this study are included in this published article [and its supplementary information files].

Department of Ophthalmology, Keimyung University Dongsan Medical Center, Daegu, Republic of Korea.

* Correspondence: Yu Cheol Kim, Department of Ophthalmology, Keimyung University School of Medicine, 1095 Dalgubeol-daro, Dalseo-gu, Daegu 42601, Republic of Korea (e-mail: eyedr@dsmc.or.kr).

Copyright © 2021 the Author(s). Published by Wolters Kluwer Health, Inc. This is an open access article distributed under the Creative Commons Attribution License 4.0 (CCBY), which permits unrestricted use, distribution, and reproduction in any medium, provided the original work is properly cited.

How to cite this article: An JH, Kim YC. Difference in the efficacy of intravitreal dexamethasone implant before and after silicone oil removal: a case report. Medicine 2021;100:11(e25161).

Received: 15 December 2020 / Received in final form: 14 February 2021 / Accepted: 25 February 2021

http://dx.doi.org/10.1097/MD.0000000000025161

dexamethasone ($700\,\mu g$) is safe and effective for the treatment of macular edemas in patients with various retinal conditions. Eyes with silicone oil (SO) often have refractory macular edema, which is considered curable with a IV-DEX implant; however, the efficacy of IV-DEX implants in SO-filled eyes remains controversial. To our best knowledge, no study has compared the efficacy of an IV-DEX implant in the same eye with and without SO. Here, we report the variable efficacy of an IV-DEX implant before and after SO removal.

2. Case report

A 72-year-old man with a history of diabetes and hypertension visited our hospital with a chief complaint of right vision deterioration. His left eye was diagnosed with postoperative endophthalmitis by pars plana vitrectomy (PPV) at a local ophthalmic clinic 1 month prior; therefore, he underwent an immediate PPV with SO tamponade at our hospital. Postoperatively, his best-corrected visual acuity (BCVA) ended with nonlight perception. His right eye was pseudophakic with a BCVA of 20/400 (Snellen chart) and intraocular pressure of 13 mm Hg (applanation tonometry), and a history of PPV for proliferative diabetic retinopathy and diabetic macular edema. The macula of his right eye was edematous and detached with a 1/5 disc-diameter-sized retinal break, which was 3-disc-diameter temporal to the fovea on optical coherence tomography imaging and fundus examination. In addition, the vitreous

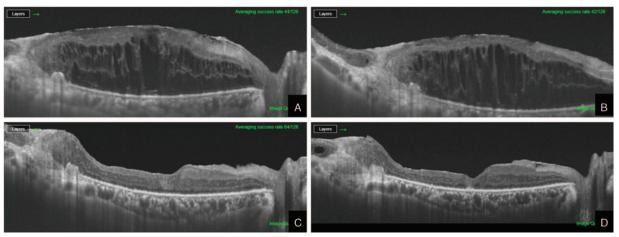

Figure 1. Optical coherence tomography images of the horizontal line scans through the macula of the patient's right eye. (A) Before the implantation of the intravitreal dexamethasone (IV-DEX) implant (central subfield macular thickness [CSMT], 860 μ m). (B) One month after the implantation of the IV-DEX implant in the silicone oil-filled vitreous cavity (CSMT, 786 μ m) (C) One month after the implantation of the IV-DEX implant after silicone oil removal (CSMT, 301 μ m). (D) Fourteen months after implantation of the second IV-DEX implant, which was 2 months after the third implantation (CSMT, 229 μ m).

cavity was filled with SO. After another PPV with SO tamponade, the retina was completely reattached; however, the macular edema persisted postoperatively. The macular edema did not decrease despite posterior subtenon triamcinolone injection and intravitreal anti-vascular endothelial growth factor injection (Fig. 1a); therefore, he was treated with an IV-DEX implant. One week later, the implant was identified at the far peripheral fundus. The central subfield macular thickness (CSMT) had decreased slightly from 860 µm to 786 µm over a month (Fig. 1b). Three months after the first IV-DEX implant, the SO was removed and another IV-DEX implant was placed at the end of the surgery. One month after the SO removal, the macular edema had relieved, and the CSMT was 301 µm. This decrease remained stable postoperatively even at 14-month follow-up without additional treatment except an additional IV-DEX implant 1-year postoperatively (CSMT at postoperative 14 months, 229 µm). Moreover, the patient's BCVA improved to 40/200 (Fig. 1c and d). There were no postoperative complications during the follow-up period.

3. Discussion

This case report shows that macular edema refractory to posterior subtenon triamcinolone injection, intravitreal antivascular endothelial growth factor administration, and an IV-DEX implant in an eye with SO was effectively relieved with the IV-DEX implant only after SO removal.

Previous case studies have reported contrasting findings on the behavior and efficacy of IV-DEX implants in eyes with a SO-filled vitreous cavity. Flores Villalobos et al reported that in vitro, DEX implants had less anti-inflammatory effects and more irregularity in its levels in SO than those in saline solution, and suggested that relatively denser mediums alter the pharmacokinetics of the IV-DEX implant; therefore, the IV-DEX implant should not be used in dense SO-filled eyes. [3] However, Afshar et al and Esenulku et al reported that the IV-DEX implant trapped at the macula in an SO-filled eye could improve BCVA and relieve macular edema. [4,5] In light of these previous reports, the pharmacological effects of an IV-DEX implant is presumed to be more sensitive to

its proximity to the target tissues. In contrast, Kim et al reported that an IV-DEX implant in an SO-filled eye with macular edema secondary to chronic non-infectious uveitis was efficacious in improving BCVA and CSMT, regardless of the implant's proximity to the macula; the efficacy in the previous study might have decreased because of inflammation and not by the direct effect of DEX on the macula. [6] An IV-DEX implant rarely localizes to the macula because of the buoyancy of SO, and moreover, its location hardly changes in SO-filled eyes until it disappears.

In this case, the first IV-DEX implant was not efficacious presumably because it was not sufficiently close to the macula to deliver a therapeutic level of DEX through the SO. However, after SO removal, the second IV-DEX implant may have stably delivered a therapeutic dose of DEX to the macula without any hindrance.

In conclusion, this case shows that the efficacy of IV-DEX implant differs before and after SO removal. Moreover, the IV-DEX implant is less efficacious in the treatment of a macular edema in a SO-filled eye than that in a normal vitreous cavity, and especially when the implant is not proximal to the macula.

Author contributions

Conceptualization: Yu Cheol Kim.

Data curation: Jae Hong An, Yu Cheol Kim.

Investigation: Jae Hong An.

Methodology: Jae Hong An, Yu Cheol Kim.

Supervision: Yu Cheol Kim.

Visualization: Yu Cheol Kim, Jae Hong An.

Writing - original draft: Jae Hong An.

Writing - review & editing: Yu Cheol Kim.

References

- [1] Rajesh B, Zarranz-Ventura J, Fung AT, et al. Safety of 6000 intravitreal dexamethasone implants. Br J Ophthalmol 2020;104:39–46.
- [2] Castro-Navarro V, Cervera-Taulet E, Navarro-Palop C, et al. Intravitreal dexamethasone implant Ozurdex in naïve and refractory patients with

- different subtypes of diabetic macular edema. BMC Ophthalmol 2019;19:15.
- [3] Flores-Villalobos EO, Ramírez-Estudillo JA, Robles-Contreras A, et al. Dexamethasone implant in silicone oil: in vitro behavior. Int J Retina Vitreous 2018;4:24.
- [4] Afshar AR, Loh AR, Pongsachareonnont P, et al. Dexamethasone intravitreal implant trapped at the macula in a silicone oil-filled eye. Ophthalmology 2013;120:2748–9. e1.
- [5] Esenulku CM, Gunay M. Location of a dexamethasone implant at the macula after intravitreal injection in a silicone oil-filled eye. Case Rep Ophthalmol Med 2016;2016: 5107652.
- [6] Kim JT, Yoon YH, Lee DH, et al. Dexamethasone intravitreal implant in the silicone oil-filled eye for the treatment for recurrent macular oedema associated with ankylosing spondylitis: a case report. Acta Ophthalmol 2013;91:e331–2.