

# Posterior Approach and Inferior Capsulotomy in Bipolar Hemiarthroplasty for Femoral Neck Fractures: Comparison with Superior Capsulotomy

Young-Seung Ko, MD<sup>\*,\*</sup>, Jung-Wee Park, MD<sup>†</sup>, Jinwoo Kim, MD<sup>‡</sup>, Jun-Il Yoo, MD<sup>§</sup>, Jung-Taek Kim, MD<sup>"</sup>, Ki-Choul Kim, MD<sup>1</sup>, Tae-Young Kim, MD<sup>\*\*</sup>, Young-Kyun Lee, MD<sup>†</sup>

\*Department of Orthopedic Surgery, Seoul National University Hospital, Seoul,

<sup>†</sup>Department of Orthopedic Surgery, Seoul National University Bundang Hospital, Seongnam,

<sup>‡</sup>Department of Orthopaedic Surgery, Nowon Eulji Medical Center, Eulji University, Seoul,

<sup>§</sup>Department of Orthopaedic Surgery, Inha University Hospital, Incheon,

<sup>II</sup>Department of Orthopaedic Surgery, Ajou Medical Center Hospital, Ajou University School of Medicine, Suwon,

<sup>1</sup>Department of Orthopaedic Surgery, Dankook University Hospital, Cheonan,

\*\*Department of Orthopaedic Surgery, Konkuk University Medical Center, Seoul, Korea

**Background:** Hemiarthroplasty is frequently used to treat displaced femoral neck fractures in elderly patients, but it has a higher risk of postoperative dislocation. We introduced the posterior approach and inferior capsulotomy (PAICO) to enhance joint stability after bipolar hemiarthroplasty for femoral neck fracture. We evaluated whether the PAICO would have a lower dislocation rate than the conventional posterior approach with superior capsulotomy.

**Methods:** From January 2021 to December 2021, we prospectively recruited 25 patients (25 hips) aged 50 years or older who underwent bipolar hemiarthroplasty for femoral neck fractures due to low-energy trauma as the PAICO group. We compared the PAI-CO group with a historical control group who had undergone hemiarthroplasty in 7 institutes between 2010 and 2020. The primary endpoint was dislocation within 1 year after the surgery. We compared data from the PAICO group with the data from the historical control group from the Korean Hip Fracture Registry which was carried out in South Korea.

**Results:** A total of 25 patients (25 hips) were enrolled in the present study; 3,477 patients (3,571 hips) who underwent bipolar hemiarthroplasty were reviewed as the historical control group. In the PAICO group, we observed no dislocation, whereas the dislocation rate in the control group was 1.3%.

**Conclusions:** In patients with displaced femoral neck fractures, the PAICO approach demonstrated comparable results in operation time and complication rates when compared to bipolar hemiarthroplasty using superior capsulotomy. Notably, there were no observed cases of dislocation among patients who underwent the PAICO approach. We recommend this PAICO approach to surgeons using the posterior approach, hoping to prevent dislocation in bipolar hemiarthroplasty.

Keywords: Surgical procedure, Posterior capsulotomy, Hemiarthroplasty, Hip doslocation

Received August 22, 2023; Revised September 12, 2023; Accepted September 12, 2023

Correspondence to: Young-Kyun Lee, MD

Department of Orthopedic Surgery, Seoul National University Bundang Hospital, 82 Gumi-ro 173beon-gil, Bundang-gu, Seongnam 13620, Korea Tel: +82-31-787-7204, Fax: +82-31-787-4056, E-mail: ykleemd@gmail.com

Young-Seung Ko and Jung-Wee Park contributed equally to this work as co-first authors.

<sup>#</sup>Current affiliation: Department of Orthopedic Surgery, Hallym University Dongtan Sacred Heart Hospital, Hwaseong, Korea

 $\operatorname{Copyright} @$  2024 by The Korean Orthopaedic Association

This is an Open Access article distributed under the terms of the Creative Commons Attribution Non-Commercial License (http://creativecommons.org/licenses/by-nc/4.0) which permits unrestricted non-commercial use, distribution, and reproduction in any medium, provided the original work is properly cited.

Clinics in Orthopedic Surgery • pISSN 2005-291X eISSN 2005-4408

Femoral neck fracture is one of the most common fractures in the elderly population.<sup>1)</sup> The displaced femoral neck fracture is associated with an increased risk of femoral head necrosis due to a disrupted blood flow, delayed union or nonunion, and failure of internal fixation. For this reason, displaced femoral neck fractures in older patients are often treated with hemiarthroplasty.<sup>2-4)</sup> Hemiarthroplasty enables early mobilization, which is desirable in elderly patients because prolonged immobilization is associated with higher morbidity, mortality, and increased healthcare costs.<sup>5-8)</sup>

The results of hemiarthroplasty are known to be related to the surgical approach.<sup>9-11)</sup> Hip arthroplasties are most typically performed using posterior, direct lateral, anterolateral, and direct anterior approaches. The most common approach, the posterior approach, is technically simpler than other approaches, but is associated with a higher risk of postoperative dislocation.<sup>11-15)</sup>

Traditionally, the posterior approach in hip arthroplasty is performed by cutting short external rotators, posterior capsulotomy, and posterior dislocation. The postoperative dislocation, therefore, typically occurs in posterior and superior directions when the hip is adducted, flexed, and internally rotated.<sup>11)</sup> It is reported that repair of posterior soft tissue plays a crucial role in reducing dislocation rate.<sup>11,12,16-19)</sup> Results of the prior studies implied the dislocation rate would be even lower with an intact posterior capsule. Therefore, we began conducting inferior capsulotomy in the posterior approach to reduce the dislocation rate after bipolar hemiarthroplasty for patients with femoral neck fractures.

The aim of this study was to evaluate the clinical outcomes of bipolar hemiarthroplasty using the posterior approach and inferior capsulotomy (PAICO) and to determine whether shifting the site of capsulotomy (inferior vs. superior) altered the operation time and complication rates, including the dislocation rate, in patients undergoing bipolar hemiarthroplasty.

# **METHODS**

The design and protocol of this prospective study were approved by the Institutional Review Board at Seoul National University Bundang Hospital, and all patients who were enrolled in the prospective cohort provided informed consent preoperatively (IRB No. B-2012-652-306). The study was registered in the Clinical Trials.gov Protocol Registration System (trial no. NCT04719936).

# **Study Design**

This is a prospective, single-center, open-label, non-randomized study with a historical control group.

#### PAICO Group

From January 2021 to December 2021, 25 consecutive patients (25 hips) underwent bipolar hemiarthroplasty with PAICO in a single tertiary medical institution. Inclusion criteria were patients with displaced femoral neck fractures resulting from low-energy trauma, who were aged 50 years or older. A fall was defined as a drop down from standing height or less. Exclusion criteria included highenergy trauma, metabolic bone disease such as Paget's disease, and pathologic fractures.

#### **Historical Control Group**

For the historical control group, we referred to the results from a retrospective cohort involving 7 institutes and 5,412 patients who underwent bipolar hemiarthroplasty with the posterior approach and superior capsulotomy at 7 centers from 2010 to 2020. Of those, 3,743 patients (3,855 hips) had the surgery due to the femoral neck fracture. This group's inclusion and exclusion standards were the same as those of the PAICO group. The mean follow-up period was 15.1 months (range, 12.2–25.6 months) (Table 1).

We chose this cohort because 7 surgeons in 7 hospitals had 1 year's experience of fellowship training in the same tertiary teaching hospital at different periods. After then, each surgeon performed annually at least 100 THAs and bipolar hemiarthroplasties using the conventional posterolateral approach in each hospital. Their data can be reliable and representative for the conventional posterolateral approach with superior capsulotomy.

Surgeons have similar surgical volumes and degrees of experience performing 100 to 200 surgeries due to hip

Table 1. Demographics of the PAICO Group and the Historical           Control Group					
Variable	PAICO group (n = 25)	Control group (n = 3,477)	<i>p</i> -value		
Sex			0.57		
Male	8 (32)	956 (27.5)			
Female	17 (68)	2,521 (72.5)			
Age (yr)	80.8 ± 9.6	$79.4 \pm 8.0$	0.40		
BMI (kg/m <sup>2</sup> )	22.3 ± 3.8	21.7 ± 3.5	0.44		

Values are presented as number (%) or mean ± standard deviation. PAICO: posterior approach and inferior capsulotomy, BMI: body mass index. fractures per year. Various modern prostheses were used according to surgeons' preference. Surgeon expertise and surgical approach did not change during the study period from 2010 to 2020.

#### Demographics

There were 25 patients in the PAICO group and 3,743 patients in the historical control group with superior capsulotomy. In the control group, 205 patients died and 63 patients did not attend the hospital at least 1 year following the operation. No subsequent losses occurred in the PAICO group. Thus, 25 patients (25 hips) of the PAICO group (no one had bilateral surgeries) and 3,477 patients (3,571 hips) of the historical control group (94 patients had bilateral surgeries) were included in the final analysis.

## **Prosthesis**

All operations in the PAICO group were performed by 1 surgeon (YKL) using a single cementless prosthesis design. All operation in the historical control groups were performed by 7 surgeons using a several modern prostheses.

In the PAICO group, the femoral component was a slightly tapered, rectangular, collarless titanium stem (Bencox M stem, Corentec). The proximal one-third of the stem was coated with plasma spray. A 28-mm alumina femoral head (BIOLOX forte, CeramTec AG, Plochingen) was used in all patients. The outer diameter of the bipolar cup ranged from 39 mm to 54 mm (46.1  $\pm$  3.7 mm). In the historical control group, a variety of stems were used based on the surgeons' preferences (Supplementary Table 1). A

22-mm cobalt-chromium head was used in small-sized acetabulum. The outer diameter of the bipolar cup ranged from 39 mm to 60 mm ( $46.1 \pm 3.16$  mm).

## Surgical Technique for Posterior Approach

For the posterior approach, we used the technique described by Langenbeck.<sup>20)</sup> The patient was placed on the lateral decubitus position and the hip was flexed by 30°. A straight skin incision was made over the center of the greater trochanter, equidistant cephalad, and caudad to the center of the trochanter. The length of skin incision ranged from 12 cm to 18 cm. The fascia lata was incised between the muscle bellies of the tensor fascia lata and the gluteus maximus. The trochanteric bursa was incised, and fat tissue overlying short external rotators was gently removed with a gauze to identify the posterior borders of the gluteus medius and the short external rotators. Short external rotators were detached with electrocautery as close as possible from their trochanteric insertion. After reflecting these muscles, the posterior capsule was exposed along the base of the neck. Using electrocautery, the capsule was incised from the piriformis fossa to the upper portion of the lesser trochanter along the base of the neck. For both approaches, the joint capsule was opened with a T-incision. Vertical capsulotomy was made along the axis of the femoral neck. Conventionally, capsulotomy was made at the level of the upper border of the femoral neck (superior capsulotomy) (Fig. 1). In the PAICO group, the capsulotomy was located at the level of the lower border of the femoral neck (inferior capsulotomy) (Fig. 2).

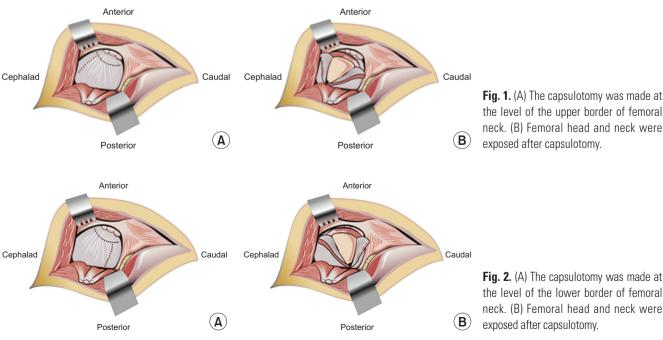

Fig. 1. (A) The capsulotomy was made at the level of the upper border of femoral neck. (B) Femoral head and neck were exposed after capsulotomy.

A trapezoidal posteriorly broad-based capsular flap was created. The femoral head was removed posteriorly from the acetabulum using a corkscrew, which was placed centrally in the head and twisted in. After implantation of the prosthesis, the joint capsule and short external rotators were repaired with sutures using the technique described by Ji et al.<sup>11)</sup> Absorbable mattress sutures were passed through the superior and inferior margins of the capsular flap, and then the capsular flap was reflected in 1 piece. The posterior capsular flap and the short rotators were reinserted to the posterior trochanteric edge, using either tendon-to-tendon sutures or tendon-to-bone sutures. Except for the location of capsulotomy, all surgical procedures including repair were done in the same manner. Patients were instructed to walk with partial weight-bearing with the aid of 2 crutches or walkers for 4 to 6 weeks after surgery.

#### **Follow-up Evaluations**

Routine follow-up visits were scheduled for 6 weeks, 3, 6, 9, 12, and 12 months after surgery. Twenty-five patients (25 hips) with PAICO and 3,477 patients (3,571 hips) with superior capsulotomy were compared with respect to sex, age, height, weight, body mass index (BMI), type of anesthesia and American Society of Anesthesiologists score, operation time, perioperative complications, length of hospital stay, and dislocation rate within 1 year.

# Sample Size Calculation

Our null hypothesis was that the dislocation rate in the PAICO group would be higher than that of the conventional posterior approach with superior capsulotomy (noninferiority analysis). Our alternative hypothesis was that the dislocation rate in the PAICO group would not be higher than that of the conventional posterior approach. Sample size calculations were performed assuming a 2-arm study (PAICO vs. historical control group). This was designed to test the noninferiority of the PAICO versus historical control, with respect to the primary endpoint of dislocation rate within 12 months.

The dislocation rate of the historical control group was derived from a literature review using the conventional posterior approach. In the literature review, the dislocation rate after bipolar hemiarthroplasty ranged from 0.5% to 5%.<sup>21-28)</sup> Based on the literature review, the dislocation rate in the historical control group could be assumed to be 1%, and our sample size calculation was based on this. Assuming a 12-month dislocation rate of 1 % for the conventional hemiarthroplasty, no difference between groups, a noninferiority margin of 5%, a 1-sided type 1 error of 0.05, a sample ratio (sample size/control size) of 200, and a total sample size of 25 patients in the PAICO group would provide 80% power to show the noninferiority of the PAICO using the chi-square test.

#### **Statistical Analysis**

Continuous data are expressed as mean  $\pm$  standard deviation. Categorical data are reported as numbers and percentages. After testing for normal distribution with the Kolmogorov-Smirnov and the Shapiro-Wilk test, the independent sample *t*-test or Mann-Whitney *U*-test was used for continuous variables, and the chi-square tests or Fisher's exact test for categorized data. To determine confounding factors, univariate comparisons between the PAICO group and the historical control group were made based on the demographic data, including age, sex, and BMI.

Multivariable logistic regression analyses were performed with all variables with a *p*-value less than 0.1 in the univariate analyses. The independent variables tested for the multivariable logistic regression analyses included age and BMI as confounding factors; the dependent variable was whether the dislocation occurred within 1 year after the surgery. From the multivariable regression analyses, it was assessed which variables were the independent risk factors for the occurrence of dislocation.

Statistical inferences were made on the basis of a two-sided significance level of p < 0.05. All analyses were performed using IBM SPSS version 22.0 for Windows (IBM Corp.).

# RESULTS

The PAICO was used to operate on 25 patients (PAICO group: 8 men and 17 women). The mean age of the patients at the operation was 80.8 years (range, 57.2–93.6 years) and the mean BMI was 22.3 kg/m<sup>2</sup> (range, 15.3–31.1 kg/m<sup>2</sup>). The posterior approach with superior capsulotomy was used to operate on 3,477 patients (historical control group), of whom 956 were men and 2,521 were women. The mean age of the patients at the operation was 79.4 years (range, 50–102 years) and the mean BMI was 21.7 kg/m<sup>2</sup> (range, 12.4–33.2 kg/m<sup>2</sup>). The mean follow-up period was 29.2 months (range, 0–135.5 months).

#### **Operative Parameters**

The mean operation time was 70.4 minutes (range, 45–105 minutes) in the PAICO group and 67.2 minutes (range, 30–145 minutes) in the historical control group (p = 0.46). The length of hospital stay was 11.4 days (range, 5–58 days) in the PAICO group and 18.4 days (range, 3–146 days) in the historical control group (p = 0.03) (Table 2).

Ko et al. Posterior Approach and Inferior Capsulotomy in Bipolar Hemiarthroplasty
Clinics in Orthopedic Surgery • Vol. 16, No. 3, 2024 • www.ecios.org

Table 2. Operative Parameters						
	Variable	PAICO group (n=25)	Control group (n=3,571)	<i>p</i> -value		
ASA				0.83		
1		1 (4.0)	283 (7.9)			
2		11 (44.0)	1,721 (48.2)			
3		13 (52.0)	1,508 (42.2)			
4		0	59 (1.5)			
Cup size	e (mm)	46.1 ± 3.7	46.1 ± 3.16	0.98		
Operation time (min)		70.4 ± 15.3	67.2 ± 21.5	0.46		
Length of hospital stay (day)		11.4 ± 10.8	18.4 ± 15.9	0.03		

Values are presented as number (%) or mean ± standard deviation.

PAICO: posterior approach and inferior capsulotomy, ASA: American Society of Anesthesiologists.

#### Complications

In the PAICO group, there were no hip dislocations, stem loosening, osteolysis, periprosthetic fractures, periprosthetic joint infections, leg length discrepancy (LLD), nerve injury, vessel injury, heterotrophic ossification, deep vein thrombosis, pulmonary embolism, or myocardial infarction. On the other hand, 7 stem loosening (0.2%), 52 osteolysis (1.5%), 73 periprosthetic fractures (2.0%), 49 periprosthetic joint infections (1.4%), 19 LLD (0.5%), 11 nerve injuries (0.3%), 154 heterotrophic ossification (4.3%), and 28 venous thromboembolisms (0.8%) occurred in the historical control group. While there were no hip dislocations in the PAICO group, 47 hip dislocations (1.3%) occurred in the historical group in the first year after surgery (Table 3).

# DISCUSSION

In this prospective study with the historical control group, we demonstrated that the PAICO approach was noninferior to the conventional posterior approach and superior capsulotomy in bipolar hemiarthroplasty for displaced femoral neck fractures. Moreover, the PAICO technique showed no dislocation after surgery.

Considering the zona orbicularis of the hip joint capsule as the key structure for hip stability, repair of capsulotomy to restore locking ring wrapping around the femoral neck is very important to reduce the risk of dislocation.<sup>29)</sup> In addition to the repair, the location of capsulotomy is also important because the direction of dislocation is usually towards the posterosuperior direction of the hip.

# **Table 3.** Perioperative Complications of the PAICO Group and the Historical Control Group

Historical Control Gi			
Variable	PAICO (n = 25)	Historical (n = 3,571)	<i>p</i> -value
1-Year dislocation	0	47 (1.3)	0.54
Stem loosening	0	7 (0.2)	0.81
Osteolysis	0	52 (1.5)	0.51
Periprosthetic fracture	0	73 (2.0)	0.57
Periprosthetic joint infection	0	49 (1.4)	0.53
Leg length discrepancy	0	19 (0.5)	0.81
Nerve injury	0	11 (0.3)	0.84
Heterotrophic ossification	0	154 (4.3)	0.25
Venous thromboembolism	0	28 (0.8)	0.63

Values are presented as number (%).

PAICO: posterior approach and inferior capsulotomy.

When the hip is flexed, adducted, and internally rotated, the head will move in a posterosuperior manner. Dislocation after THA might be avoided, if the superior capsule was preserved with inferior capsulotomy.

The posterior approach to the hip joint with superior capsulotomy is a representative surgical approach that allows a wide vision of the surgical field. However, previous studies reported up to 10% high rate of dislocation after the posterior approach because of the injury to the posterior capsule.<sup>12-15)</sup> The PAICO group in this study had a dislocation rate of 0%, although the statistical comparison of the findings between the 2 groups did not reveal superior outcomes in the dislocation. The superior capsule has been preserved as a result of the inferior capsulotomy. Some studies have emphasized the importance of preserving posterior soft tissue by repairing the posterior capsule and soft tissue to decrease dislocation.<sup>11,12,16-18,30)</sup> White et el.<sup>12)</sup> proposed posterior approaches include posterior capsular and short external rotator repair when comparing groups of complete posterior capsulectomy and of posterior capsule and short external rotator repair; 52 of 1,078 primary total hip replacements (4.8%) had an early posterior dislocation within the first 6 months after operation in patients with a complete posterior capsulectomy, whereas in patients with posterior capsular and short external rotator repair, 3 of 437 primary total hip replacements (0.7%) had an early posterior dislocation. Moon et el.<sup>31)</sup> reported short external rotator repair using the tendon-to-bone technique with drilling to the trochanter (1.1%) reduced

the postoperative dislocation rate compared to that of the tendon-to-tendon repair group (7.5%) (p=0.041). Weeden et el.<sup>32)</sup> reported only 9 dislocations (0.85%) occurred in 945 total hip arthroplasty procedures and short external rotator repair using tendon-to-bone repair without drilling prevented dislocation.

Some studies introduced modified capsulotomies to preserve posterior soft tissue in order to prevent dislocations in the posterior approach. Capuano et al.<sup>33)</sup> used a tissue-preserving technique by piriformis release and superior capsulotomy without the release of short external rotators in total hip arthroplasty and reported favorable results compared to the conventional posterior approach. In 2019, Yilmaz<sup>34)</sup> more specifically compared effects of the method of capsulotomy (longitudinal versus conventional T-shape) with the identical posterior approach. He reported that no dislocation was observed in 146 patients who underwent bipolar hemiarthroplasty through the posterior approach with longitudinal capsulotomy and significant difference (p = 0.007) was found in the rate of postoperative dislocation compared to the posterior approach (5%) with T-shape capsulotomy.<sup>34)</sup> Martinez et el.<sup>18)</sup> reported that only 1 dislocation of 88 patients (1.1%) occurred after hemiarthroplasty with the modified posterior approach preserving the piriformis and the labrum increased the stability of hemiarthroplasty, in comparison to the 7 dislocations of 95 patients (7.4%) in the classical posterior approach (*p* < 0.05).

There are some disadvantages of the PAICO approach. As capsulotomy is located inferiorly, the direct visualization of the hip joint can be limited, and it is not easy to remove the ligament teres. This disadvantage can make it difficult to apply the PAICO to total hip arthroplasty. In our study, proper femur placement with flexion, internal rotation, and adduction allowed sufficient vision for surgery and achieved satisfactory clinical results. In addition, the limited capsular window requires caution during the reduction of the hip after implantation. Excessive rotational force during difficult reduction can result in torsional force in femoral shaft during reduction and create an intraoperative femoral fracture. There was no iatrogenic fracture in our series.

There are some limitations of our study. First, it did not involve random allocation and it was susceptible to bias in interpreting the results. Second, the various implants were used in the control group, while the single implant was used in the PAICO group. Third, the sample size was too small; however, our prior sample size calculation demonstrated that a total sample size of 25 patients in the PAICO group would provide 80% power to show the noninferiority of the PAICO using the chi-square test. Last, most study variables and results did not reveal any statistically significant differences between the 2 groups. However, the length of hospital stay was longer in the control group. Although a longer hospital stay may be considered a health difference between the 2 groups, hospitals' strategies to shorten hospital stay are becoming more and more apparent as a possible explanation.

As we know, the standard posterior approach is commonly used for hemiarthroplasty by many orthopedic surgeons worldwide. Surgeons familiar with a posterior approach can apply our PAICO approach easily and directly without any learning curve.

PAICO is an effective surgical technique for bipolar hemiarthroplasty in patients with displaced femoral neck fracture. In the present study, PAICO showed no dislocation after surgery and did not increase operation time and any perioperative complications. We recommend this PAICO approach to surgeons using the posterior approach hoping to prevent dislocation in bipolar hemiarthroplasty.

# **CONFLICT OF INTEREST**

No potential conflict of interest relevant to this article was reported.

# ACKNOWLEDGEMENTS

This study was supported by a grant (grant No. 21172MFD S202) from the Ministry of Food and Drug Safety in 2021.

This study was a part of the Hip Research Collaborative (HRC) that was performed by the colleagues with hip fellow experience of Seoul National University Bundang Hospital.

# ORCID

 Young-Seung Ko
 https://orcid.org/0000-0002-1075-0580

 Jung-Wee Park
 https://orcid.org/0000-0002-4515-1895

 Jinwoo Kim
 https://orcid.org/0000-0003-0186-5834

 Jun-Il Yoo
 https://orcid.org/0000-0002-3575-4123

 Jung-Taek Kim
 https://orcid.org/0000-0003-4243-5793

 Ki-Choul Kim
 https://orcid.org/0000-0002-7012-0695

 Tae-Young Kim
 https://orcid.org/0000-0003-2028-0460

 Young-Kyun Lee
 https://orcid.org/0000-0001-6564-4294

# SUPPLEMENTARY MATERIAL

Supplementary material is available in the electronic version of this paper at the CiOS website, www.ecios.org

# REFERENCES

- 1. Quaranta M, Miranda L, Oliva F, Migliorini F, Pezzuti G, Maffulli N. Haemoglobin and transfusions in elderly patients with hip fractures: the effect of a dedicated orthogeriatrician. J Orthop Surg Res. 2021;16(1):387.
- Chammout GK, Mukka SS, Carlsson T, Neander GF, Stark AW, Skoldenberg OG. Total hip replacement versus open reduction and internal fixation of displaced femoral neck fractures: a randomized long-term follow-up study. J Bone Joint Surg Am. 2012;94(21):1921-8.
- Leonardsson O, Karrholm J, Akesson K, Garellick G, Rogmark C. Higher risk of reoperation for bipolar and uncemented hemiarthroplasty. Acta Orthop. 2012;83(5):459-66.
- 4. Stoen RO, Lofthus CM, Nordsletten L, Madsen JE, Frihagen F. Randomized trial of hemiarthroplasty versus internal fixation for femoral neck fractures: no differences at 6 years. Clin Orthop Relat Res. 2014;472(1):360-7.
- Burge R, Dawson-Hughes B, Solomon DH, Wong JB, King A, Tosteson A. Incidence and economic burden of osteoporosis-related fractures in the United States, 2005-2025. J Bone Miner Res. 2007;22(3):465-75.
- Pillai A, Eranki V, Shenoy R, Hadidi M. Age related incidence and early outcomes of hip fractures: a prospective cohort study of 1177 patients. J Orthop Surg Res. 2011;6:5.
- Bhandari M, Devereaux PJ, Tornetta P 3rd, et al. Operative management of displaced femoral neck fractures in elderly patients: an international survey. J Bone Joint Surg Am. 2005;87(9):2122-30.
- Iorio R, Schwartz B, Macaulay W, Teeney SM, Healy WL, York S. Surgical treatment of displaced femoral neck fractures in the elderly: a survey of the American Association of Hip and Knee Surgeons. J Arthroplasty. 2006;21(8):1124-33.
- Petis S, Howard JL, Lanting BL, Vasarhelyi EM. Surgical approach in primary total hip arthroplasty: anatomy, technique and clinical outcomes. Can J Surg. 2015;58(2):128-39.
- Park JH, Chung YY, Baek SN, Park TG. Hemiarthroplasty through direct anterior approach for unstable femoral intertrochanteric fractures in the elderly: analysis of early cases. Hip Pelvis. 2022;34(2):79-86.
- 11. Ji HM, Kim KC, Lee YK, Ha YC, Koo KH. Dislocation after total hip arthroplasty: a randomized clinical trial of a posterior approach and a modified lateral approach. J Arthroplasty. 2012;27(3):378-85.
- White RE Jr, Forness TJ, Allman JK, Junick DW. Effect of posterior capsular repair on early dislocation in primary total hip replacement. Clin Orthop Relat Res. 2001;(393):163-7.

- Sierra RJ, Raposo JM, Trousdale RT, Cabanela ME. Dislocation of primary THA done through a posterolateral approach in the elderly. Clin Orthop Relat Res. 2005;441:262-7.
- 14. Crompton J, Osagie-Clouard L, Patel A. Do hip precautions after posterior-approach total hip arthroplasty affect dislocation rates?: a systematic review of 7 studies with 6,900 patients. Acta Orthop. 2020;91(6):687-92.
- 15. Marcovigi A, Sandoni D, Ciampalini L, et al. Dislocation risk after robotic arm-assisted total hip arthroplasty: a comparison of anterior, lateral and posterolateral approaches. Hip Int. 2023;33(3):426-33.
- 16. Suh KT, Park BG, Choi YJ. A posterior approach to primary total hip arthroplasty with soft tissue repair. Clin Orthop Relat Res. 2004;(418):162-7.
- 17. Ko CK, Law SW, Chiu KH. Enhanced soft tissue repair using locking loop stitch after posterior approach for hip hemiarthroplasty. J Arthroplasty. 2001;16(2):207-11.
- Martinez AA, Herrera A, Cuenca J, Panisello JJ, Tabuenca A. Comparison of two different posterior approachs for hemiarthroplasty of the hip. Arch Orthop Trauma Surg. 2002; 122(1):51-2.
- 19. Kang JS, Nam YC, Kwon DG, Ryu DJ. Results of hip arthroplasty using a COREN stem at a minimum of ten years. Hip Pelvis. 2022;34(4):211-8.
- 20. Langenbeck BV. Uber die Endresultate der Gelenkresectionen im Kriege. Langenbecks Arch Klin Chir Ver Dtsch Z Chir. 1874;16:353-479.
- 21. Lewis DP, Wever D, Thorninger R, Donnelly WJ. Hemiarthroplasty vs total hip arthroplasty for the management of displaced neck of femur fractures: a systematic review and meta-analysis. J Arthroplasty. 2019;34(8):1837-43.
- 22. Baker RP, Squires B, Gargan MF, Bannister GC. Total hip arthroplasty and hemiarthroplasty in mobile, independent patients with a displaced intracapsular fracture of the femoral neck: a randomized, controlled trial. J Bone Joint Surg Am. 2006;88(12):2583-9.
- 23. Cadossi M, Chiarello E, Savarino L, et al. A comparison of hemiarthroplasty with a novel polycarbonate-urethane acetabular component for displaced intracapsular fractures of the femoral neck: a randomised controlled trial in elderly patients. Bone Joint J. 2013;95(5):609-15.
- 24. Hedbeck CJ, Enocson A, Lapidus G, et al. Comparison of bipolar hemiarthroplasty with total hip arthroplasty for displaced femoral neck fractures: a concise four-year follow-up of a randomized trial. J Bone Joint Surg Am. 2011;93(5):445-50.

- 25. Keating JF, Grant A, Masson M, Scott NW, Forbes JF. Randomized comparison of reduction and fixation, bipolar hemiarthroplasty, and total hip arthroplasty: treatment of displaced intracapsular hip fractures in healthy older patients. J Bone Joint Surg Am. 2006;88(2):249-60.
- 26. Macaulay W, Nellans KW, Garvin KL, et al. Prospective randomized clinical trial comparing hemiarthroplasty to total hip arthroplasty in the treatment of displaced femoral neck fractures: winner of the Dorr Award. J Arthroplasty. 2008; 23(6 Suppl 1):2-8.
- 27. Narayan KK, George T. Functional outcome of fracture neck of femur treated with total hip replacement versus bipolar arthroplasty in a South Asian population. Arch Orthop Trauma Surg. 2006;126(8):545-8.
- 28. van den Bekerom MP, Hilverdink EF, Sierevelt IN, et al. A comparison of hemiarthroplasty with total hip replacement for displaced intracapsular fracture of the femoral neck: a randomised controlled multicentre trial in patients aged 70 years and over. J Bone Joint Surg Br. 2010;92(10):1422-8.
- 29. Ito H, Song Y, Lindsey DP, Safran MR, Giori NJ. The proximal hip joint capsule and the zona orbicularis contribute to hip joint stability in distraction. J Orthop Res. 2009;27(8):

989-95.

- Tsai SJ, Wang CT, Jiang CC. The effect of posterior capsule repair upon post-operative hip dislocation following primary total hip arthroplasty. BMC Musculoskelet Disord. 2008; 9:29.
- 31. Moon JK, Kim Y, Hwang KT, Yang JH, Kim YH. The incidence of hip dislocation and suture failure according to two different types of posterior soft tissue repair techniques in total hip arthroplasty: a prospective randomized controlled trial. Int Orthop. 2018;42(9):2049-56.
- 32. Weeden SH, Paprosky WG, Bowling JW. The early dislocation rate in primary total hip arthroplasty following the posterior approach with posterior soft-tissue repair. J Arthroplasty. 2003;18(6):709-13.
- 33. Capuano N, Grillo G, Carbone F, Del Buono A. Total hip arthroplasty performed with a tissue-preserving technique using superior capsulotomy. Int Orthop. 2018;42(2):281-7.
- Yilmaz A. Efficacy of different posterior capsulotomies on dislocations in hip hemiarthroplasty: T-shaped capsulotomy versus longitudinal capsulotomy. Indian J Orthop. 2019; 53(3):402-6.