CASE REPORT

Open Access

Aortotracheal fistula after slide tracheoplasty in a patient with dextrocardia, left pulmonary artery sling and tracheal stenosis: a case report



Yu-san Chien¹, Yen-Chun Chao², Kuo-Sheng Lee³ and Kang-Hong Hsu^{4*}

Abstract

Background: Aortotracheal fistula (ATF) is an uncommon and fatal complication of tracheal or aortic surgery, especially among pediatric patients.

Case presentation: We reported a case in a 1-year-old boy with dextrocardia, left pulmonary artery sling and long segment tracheal stenosis. He received slide tracheoplasty at 9 months of age and had post-operative refractory granulation at distal trachea status post repeated balloon dilatation and laser vaporization. Episodes of hemoptysis occurred on post-operative day 81. Bronchoscopy revealed a pulsating pseudoaneurysm at lower trachea which ruptured during the procedure

Urgent surgical repair under cardiopulmonary bypass with deep hypothermic circulatory arrest was done. No recurrent bleeding or significant neurologic deficits noticed at a 4-month follow-up.

Conclusion: Congenital anomaly that changes the spatial relationship between trachea and aorta could have contributed to formation of ATF. This warrant future attention when managing tracheal granulation with this not uncommon anatomy.

Keywords: Aortotracheal fistula, Slide tracheoplasty, Dextrocardia, Case report

Background

Aortotracheal fistula (ATF) is a rare and potentially fatal complication of aortic or tracheal surgery [1–3]. An early review of 62 adult patients found that 86% of the fistulas were between descending aortas and left bronchopulmonary trees [4]. An ATF involving aortic arch is uncommon and could considerably increase the difficulty of treatment. Here we presented an unusual case of ATF in a 1-year-old boy with dextrocardia, left pulmonary artery sling and

* Correspondence: erythlet@gmail.com

⁴Department of Cardiovascular Surgery Mackay Memorial Hospital, CVICU-B, 7F, No. 92, Sec. 2, Zhongshan N. Rd, Taipei City, Taiwan Full list of author information is available at the end of the article



tracheal stenosis status post re-implantation of left pulmonary artery and slide tracheoplasty.

Case presentation

A 1-year-old boy presented with intermittent hemoptysis during hospitalization in our pediatric intensive care unit. He had history of left pulmonary artery sling, long segment funnel-shaped tracheal stenosis (O-ring with the smallest inner diameter of 2.5 mm), and dextrocardia. Due to frequent lower airway infections and progressive respiratory distress, re-implantation of left pulmonary artery and slide tracheoplasty were done at 9-months-old. His trachea was transected 2.5 cm above carina and was shortened by approximately 1 cm after

© The Author(s). 2021 **Open Access** This article is licensed under a Creative Commons Attribution 4.0 International License, which permits use, sharing, adaptation, distribution and reproduction in any medium or format, as long as you give appropriate credit to the original author(s) and the source, provide a link to the Creative Commons licence, and indicate if changes were made. The images or other third party material in this article are included in the article's Creative Commons licence, unless indicated otherwise in a credit line to the material. If material is not included in the article's Creative Commons licence and your intended use is not permitted by statutory regulation or exceeds the permitted use, you will need to obtain permission directly from the copyright holder. To view a copy of this licence, visit http://creativecommons.org/licenses/by/4.0/. The Creative Commons Public Domain Dedication waiver (http://creativecommons.org/publicdomain/zero/1.0/) applies to the data made available in this article, unless otherwise stated in a credit line to the data.

surgery. His post-operative course was complicated by tracheobronchomalacia and restenosis of distal trachea caused by granulation tissue at anastomotic sites. Balloon dilatation, Holmium laser vaporization and granulation tissue removal were performed five times but with limited effects. The patient experienced four unsuccessful extubation within 2 months.

On post-operative day 81, the child presented with hemosputum, airway obstruction and hypercapnia. Diluted epinephrine was repeatedly administered via endotracheal tube and the bleeding resolved. Laboratory examinations revealed normocytic anemia and a normal coagulation profile. Minimal infiltrates over left lower lung field was seen on chest radiograph. Rigid bronchoscopy performed 8 h later did not find bleeding foci despite some blood clots visible in distal trachea and both main bronchus orifices. Technetium-99 m-labeled red blood cell scan on the same day did not show abnormal radiotracer accumulation in the chest. Another episode of hemoptysis occurred 2 days later. Under guidance of fiberoptic bronchoscopy, endotracheal tube was withdrawn, and a protruding pulsating lesion appeared at anterior wall of lower trachea. Witnessed rupture of the suspected pseudoaneurysm with concomitant massive bleeding occurred during the procedure (Fig. 1, Video). Endotracheal tube was placed back immediately for direct compression and bleeding temporarily stopped. Contrast-enhanced computed tomography angiography (CTA) showed poor differentiation of the borders between posterior wall of distal aortic arch and anterior wall of trachea 1.5 cm above carina but no contrast extravasation into airway (Fig. 2). Combined the findings of bronchoscopy and CTA, aortotracheal fistula was impressed and the patient was taken to operation theater for urgent repair.

After median sternotomy, the child was put on cardiopulmonary bypass (CPB) by cannulation to ascending aorta and right atrium. The patient was cooled down to 18 °C for possible circulatory arrest during aortic arch repair. His proximal aorta was cross clamped and antegrade cardioplegia was given. Deep hypothermic circulatory arrest (DHCA) was initiated with selective antegrade cerebral perfusion (SACP) by advancing the arterial cannula to innominate artery with a flow at 50 ml/min/kg and a right radial artery pressure around 50 mmHg. Near-infrared spectroscopy was used for monitoring bilateral cerebral perfusion. Because of severe adhesion between aortic arch and reconstructed trachea, intra-luminal approach of the fistula with an incision along the aortic arch curvature was tried first. A 2 mm defect was identified on the posterior wall of aortic arch with a thin membranous structure left between arch and trachea. Direct closure of fistula ostium with 6-0 running proline sutures was done. During rewarming, intra-operative bronchoscopy showed much fresh blood in the patient's airway. He was then cooled down to 18 °C with DHCA with SACP again. After meticulous dissection of aortic arch from trachea and surrounding firm adhesions, a generous autologous pericardial patch was used to cover the posterior wall of aortic arch and to seal the defect. During rewarming, tracheal defect was repaired using another autologous pericardium. No more bleeding was identified by the bronchoscopy. Post-operative course was uneventful. No recurrent bleeding happened, and no significant neurologic deficits noticed at a 4-month follow-up. The patient passed away on 2 months later due to airway obstruction and ventilation failure caused by recurrent refractory tracheal granulation.

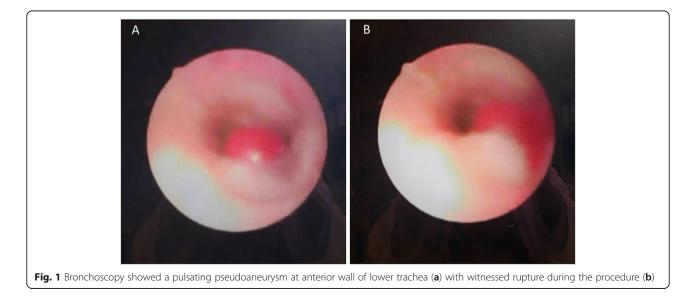

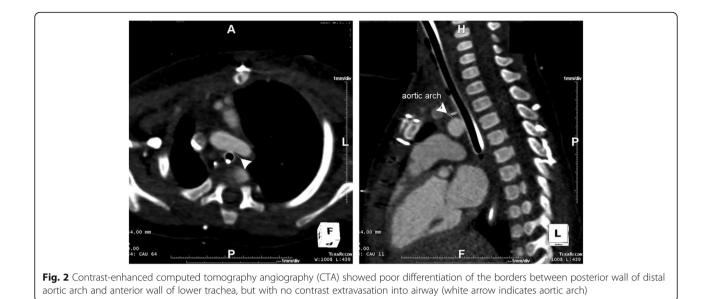

Discussion and conclusions

Information regarding the epidemiology, pathogenesis, and management of aorto-tracheal fistula is scarce, probably because this condition is so fatal that most patients succumb before any treatment can be initiated. An adult series in 2014 showed an incidence of aorto-bronchial fistula of 0.56% after thoracic endovascular aortic repair [5]. Another report in 2003 found 1 out of 51 children who underwent major reconstructive tracheal surgery had ATF [1]. But the actual incidence of ATF remains unknown, especially among pediatric patients.

In terms of pathophysiology, catastrophic bleeding from fistulas between great vessel and major airway often involves pressure necrosis or chronic infection / inflammation of tracheal mucosa [6, 7]. Congenital anomalies that change the anatomic relationship between trachea and aorta had been reported to be associated with ATF, such as double aortic arch, and left pulmonary artery sling [1, 8, 9]. Our patient has dextrocardia, which resulted in compression of his lower trachea by distal arch (Fig. 3) and received repeated laser ablation and balloon dilatation for tracheal stenosis at similar level. Both could have contributed to the near fatal event and warrant future attention when managing refractory tracheal granulation with this not uncommon anatomy.

Sentinel bleeding has been reported as a dangerous sign in up to 35% of tracheoinnominate fistula [10] and had happened in our patient. Despite the critical nature of aortotracheal fistula, bronchoscopy or tagged red blood cell scan performed hours after the episode of hemorrhage could not identify the etiology. CTA could delineate the anatomic relationship between airway and vascular structures, but it did not clearly demonstrate the fistula either. Real time bronchoscopy was risky but seemed to be more helpful in making diagnosis. A contingency plan must be in place in case massive bleeding occurs.

Unlike fistulas involving descending aorta or innominate artery that could be successfully treated through

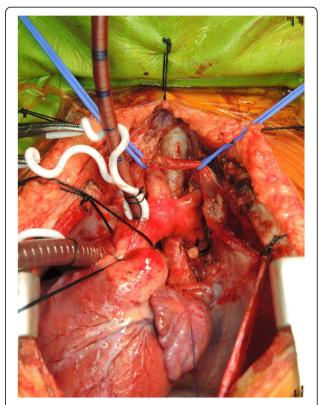

Fig. 3 Dextrocardia with left aortic arch sitting across his lower trachea

direct ligation or endovascular repair [11, 12], full support with cardiopulmonary bypass and deep hypothermic circulatory arrest were required for surgical intervention in our patient because the suspected defect located at transverse aortic arch. From our experience, direct closure of the vascular defect could lead to greater tension of the sutures and therefore unable to achieve a complete hemostasis. One patch method with only a thin layer between great artery and the airway was not used considering a possible higher risk of pseudoaneurysm formation and sepsis caused by respiratory tract infection. Two patch method is recommended. During the procedure, arterial cannula was advanced to innominate artery for antegrade cerebral perfusion and his neurologic function was well preserved after the operation. This strategy could be adapted by other physicians when facing a similar scenario.

In conclusion, aortotracheal fistula may occur after repeated tracheal surgeries, especially in patients with congenital anomalies that change the anatomic relationship between major airway and great vessels.

Supplementary Information

The online version contains supplementary material available at https://doi. org/10.1186/s13019-021-01438-6.

Additional file 1: Video.

Abbreviations

ATF: Aortotracheal fistula; CTA: Contrast-enhanced computed tomography angiography; CPB: Cardiopulmonary bypass; DHCA: Deep hypothermic circulatory arrest; SACP: Selective antegrade cerebral perfusion

Acknowledgements

Not applicable.

Authors' contributions

YC wrote the manuscript. YC was in charge of clinical care. KL performed bronchoscopy examination repeatedly and offered photos and video of the procedures. KH repaired the patient's aorta and revised the manuscript. All authors read and approved the final manuscript.

Funding

The authors did not receive any specific grant from funding agencies in the public, commercial, or not-for-profit sectors.

Availability of data and materials

Not applicable.

Declarations

Ethics approval and consent to participate Not applicable.

Consent for publication

The patient's father had given his consent for publication.

Competing interests

The authors declare that they have no competing interests.

Author details

¹Department of Critical Care Mackay Memorial Hospital, CVICU-B, 7F, No. 92, Sec. 2, Zhongshan N. Rd, Taipei City, Taiwan. ²Department of Pediatric

Cardiology Mackay Children's Hospital, PICU, 11F, No. 92, Sec. 2, Zhongshan N. Rd, Taipei City, Taiwan. ³Department of Otorhinolaryngology and Head & Neck Surgery Mackay Memorial Hospital, No. 92, Sec. 2, Zhongshan N. Rd, Taipei City, Taiwan. ⁴Department of Cardiovascular Surgery Mackay Memorial Hospital, CVICU-B, 7F, No. 92, Sec. 2, Zhongshan N. Rd, Taipei City, Taiwan.

Received: 27 April 2020 Accepted: 16 March 2021 Published online: 31 March 2021

References

- Ricci M, Cohen GA, Roebuck D, Elliott MJ. Management of complex tracheoaortic fistula following neonatal tracheal reconstruction. Ann Thorac Surg. 2003;75(4):1325–8.
- Picichè M, De Paulis R, Fabbri A, Chiariello L. Postoperative aortic fistulas into the airways: etiology, pathogenesis, presentation, diagnosis, and management. Ann Thorac Surg. 2003;75(6):1998–2006.
- Chiesa R, Melissano G, Marone EM, Marrocco-Trischitta MM, Kahlberg A. Aorto-oesophageal and Aortobronchial fistulae following thoracic endovascular aortic repair: a national survey. Eur J Vasc Endovasc Surg. 2010;39(3):273–9.
- MacIntosh EL, Parrott JCW, Unruh HW. Fistulas between the aorta and traceobronchial tree. Ann Thorac Surg. 1991;51(3):515–9.
- Czerny M, Reser D, Eggebrecht H, Janata K, Sodeck G, Etz C, et al. Aortobronchial and aorto-pulmonary fistulation after thoracic endovascular aortic repair: an analysis from the European registry of endovascular aortic repair complications. Eur J Cardiothorac Surg. 2014;48(2):252–7.
- Chien Y-S, Chao Y-C, Lee K-S, Hsu K-H. Successful rescue of a ruptured tracheoinnominate fistula with extracorporeal membrane oxygenation, endovascular stents, and debranching surgical bypass. Ann Thorac Cardiovasc Surg. 2018;26:166–9.
- Chauhan JC, Hertzog JH, Viteri S, Slamon NB. Tracheoinnominate artery fistula formation in a child with long-term tracheostomy dependence. J Pediatr Intensive Care. 2019;08(02):096–9.
- Atsumi N, Matsubara M, Kimura N, Terada M. Fatal aortotracheal fistula combined with aortoesophageal fistula in an infant with double aortic arch: a warning. Gen Thorac Cardiovasc Surg. 2015;63(10):579–82.
- Rees AB, Rodney JP, Gilbert MR, Kaiser CA, Gelbard AH. Adult Aortotracheal fistula as Sequela of double aortic arch repair in infancy: a case report. Ann Otol Rhinol Laryngol. 2020;129(7):649–52. https://doi.org/10.1177/000348942 0904739.
- Ridley RW, Zwischenberger JB. Tracheoinnominate fistula: surgical management of an iatrogenic disaster. J Laryngol Otol. 2006;120(8):676–80.
- Riesenman PJ, Brooks JD, Farber MA. Thoracic endovascular aortic repair of aortobronchial fistulas. J Vasc Surg. 2009;50(5):992–8.
- Taechariyakul T, Keller FS, Jahangiri Y. Endovascular treatment of Tracheoinnominate artery fistula: case report and literature review with pooled cohort analysis. Semin Thorac Cardiovasc Surg. 2020;32(1):77–84.

Publisher's Note

Springer Nature remains neutral with regard to jurisdictional claims in published maps and institutional affiliations.

Ready to submit your research? Choose BMC and benefit from:

- fast, convenient online submission
- thorough peer review by experienced researchers in your field
- rapid publication on acceptance
- support for research data, including large and complex data types
- gold Open Access which fosters wider collaboration and increased citations
- maximum visibility for your research: over 100M website views per year

At BMC, research is always in progress.

Learn more biomedcentral.com/submissions

