

## Associations Between Carotid Plaque Characteristics and Perioperative Cerebral Blood Flow Determined by Arterial Spin Labeling Imaging in Patients With Moderate-to-Severe Stenosis Undergoing Carotid Endarterectomy

#### OPEN ACCESS

#### Edited by:

Norbert Nighoghossian, Université Claude Bernard Lyon 1, France

#### Reviewed by:

Gador Canton, University of Washington, United States Qichang Fu, First Affiliated Hospital of Zhengzhou University, China

\*Correspondence:

Huishu Yuan huishuy@bjmu.edu.cn

#### Specialty section:

This article was submitted to Applied Neuroimaging, a section of the journal Frontiers in Neurology

Received: 19 March 2022 Accepted: 07 June 2022 Published: 05 July 2022

#### Citation:

Liu Y, Huo R, Xu H, Zhou G, Wang T, Yuan H and Zhao X (2022) Associations Between Carotid Plaque Characteristics and Perioperative Cerebral Blood Flow Determined by Arterial Spin Labeling Imaging in Patients With Moderate-to-Severe Stenosis Undergoing Carotid Endarterectomy. Front. Neurol. 13:899957. doi: 10.3389/fneur.2022.899957 Ying Liu<sup>1</sup>, Ran Huo<sup>1</sup>, Huimin Xu<sup>1</sup>, Guangjin Zhou<sup>1</sup>, Tao Wang<sup>2</sup>, Huishu Yuan<sup>1\*</sup> and Xihai Zhao<sup>3</sup>

<sup>1</sup> Department of Radiology, Peking University Third Hospital, Beijing, China, <sup>2</sup> Department of Neurosurgery, Peking University Third Hospital, Beijing, China, <sup>3</sup> Center for Biomedical Imaging Research, Department of Biomedical Engineering, School of Medicine, Tsinghua University, Beijing, China

**Purpose:** To examine the associations between carotid plaque characteristics and perioperative cerebral blood flow (CBF) by arterial spin labeling (ASL) imaging.

**Materials and Methods:** Patients with unilateral moderate-to-severe carotid stenosis referred for carotid endarterectomy (CEA) were recruited and underwent carotid vessel wall and brain ASL magnetic resonance imaging. The following imaging features were measured: relative CBF ( $rCBF = CBF_{index-hemisphere}/CBF_{contralateral-hemisphere}$ ) in the middle cerebral artery territory; plaque burden and the presence of lipid-rich necrotic core; intraplaque hemorrhage (IPH); calcification; ulcer and fibrous-cap rupture; and the volume and maximum plaque components' area percentages. The associations between plaque characteristics and perioperative CBF were analyzed.

**Results:** Sixty-one patients (mean age, 66.6 ± 7.8 years; 55 males) were included. Univariate linear regression showed that rCBF<sub>pre-CEA</sub> was associated with stenosis [ $\beta$ , -0.462; 95% confidence interval (CI), from -0.797 to -0.126; p = 0.008], calcification ( $\beta$ , 0.103; 95% CI, 0.005–0.201; p = 0.040), maximum IPH area percentage ( $\beta$ , -0.127; 95% CI, from -0.223 to -0.030; p = 0.012), and ulcer ( $\beta$ , 0.069; 95% CI, 0.025–0.113; p = 0.005); rCBF<sub>post-CEA</sub> was associated with the IPH volume ( $\beta$ , -0.060; 95% CI, from -0.107 to -0.014; p = 0.013). After adjusting for the confounding factors, the associations of calcification with rCBF<sub>pre-CEA</sub> ( $\beta$ , 0.099; 95% CI, from 0.004 to -0.194; p = 0.042) and IPH volume with rCBF<sub>post-CEA</sub> ( $\beta$ , -0.060; 95% CI, from -0.109 to -0.011; p = 0.020) remained statistically significant, while those of rCBF<sub>pre-CEA</sub> with maximum IPH area percentage ( $\beta$ , -0.089; 95% CI, from -0.188 to 0.011; p = 0.080) and ulcer ( $\beta$ , 0.050; 95% CI, from -0.012 to 0.112; p = 0.100) did not remain statistically significant.

1

**Conclusion:** The compositional characteristics of carotid atherosclerotic plaques, particularly IPH, were associated with perioperative CBF in patients with unilateral moderate-to-severe carotid stenosis undergoing CEA. Our findings indicated that the patients with larger carotid IPH could expect smaller improvement in CBF following CEA.

Keywords: carotid atherosclerosis, magnetic resonance imaging, arterial spin labeling, cerebral blood flow, carotid endarterectomy

## INTRODUCTION

Stroke, characterized by high morbidity, disability, and mortality (1, 2), is one of the major causes of death worldwide. Carotid atherosclerosis stenosis accounts for 25–30% of adult strokes. The previous studies reported the reduction and redistribution of cerebral perfusion in patients with carotid stenosis and asymptomatic patients with subclinical cerebrovascular atherosclerosis (3, 4). Carotid endarterectomy (CEA) is a key intervention for moderate-to-severe carotid stenosis through which plaque removal, recanalization, and improved cerebral perfusion reduce the risk of a future stroke (5–7). Cerebral blood flow (CBF), a major physiological parameter of cerebral perfusion, usually changes before clinical symptoms appearing in patients with cerebrovascular disease (8–10). Therefore, an early description of the changes in CBF could help prevent ischemic events and evaluate the effects of vascular interventions.

Carotid atherosclerotic stenosis directly leads to reduction of ipsilateral CBF (11). Furthermore, disruption of the vulnerable carotid plaque characterized by intraplaque hemorrhage (IPH) or ulcer contributes to cerebral microcirculation obstruction by microemboli (12, 13). The previous studies demonstrated that perioperative CBF in patients with moderate-to-severe carotid stenosis was associated with plaque burden and components. Jongen et al. (14) found that carotid plaque burden and degree of stenosis were negatively associated with ipsilateral CBF as measured by computed tomography (CT) perfusion imaging in patients with symptomatic carotid stenosis (stenosis  $\geq$ 50%) at baseline. A clinical study of 72 patients with carotid stenosis demonstrated that carotid IPH and calcification were significantly associated with baseline CBF and cerebrovascular reactivity which were determined by Xe-CT (15). Investigators also determined the relationships between carotid plaque characteristics and post-CEA CBF. Lishmanov et al. (16) reported that the CBF and cerebral blood volume measured by singlephoton emission CT increased after CEA in patients with carotid stenosis. Our previous study demonstrated that both plaque burden and lipid-rich necrotic core (LRNC) were correlated with changes in CT perfusion measurements following CEA (17) indicating that, carotid plaque characteristics could predict the CBF in patients with carotid stenosis undergoing CEA.

The CBF can be assessed using cerebral perfusion technologies, including CT perfusion, dynamic susceptibility contrast magnetic resonance (MR) perfusion, and arterial spin labeling (ASL)-based perfusion imaging. However, CT imaging that emits ionizing radiation is not an ideal methodology for a repeated monitoring of cerebral perfusion changes

perioperatively. Dynamic susceptibility contrast MR perfusion imaging is contraindicated for CBF assessment in patients with renal dysfunction. Arterial spin labeling (ASL) MR imaging (MRI) has good reproducibility and permits non-invasive quantification of blood flow using the protons of arterial blood water molecules as endogenous diffusible tracers (18-20). A study by Han et al. showed a reduced CBF in asymptomatic subjects with cerebrovascular atherosclerosis assessed by pseudo-continuous arterial spin labeling (pcASL) MRI (3). A clinical study of 19 patients with unilateral internal carotid atherosclerotic stenosis undergoing CEA demonstrated the effectiveness of ASL MRI in predicting the surgical hemodynamic outcomes (21). Other investigators reported the characteristics of territorial CBF distribution in patients undergoing carotid stenting and CEA assessed by ASL MRI (22). However, few studies utilized ASL MRI to determine the associations between carotid plaque characteristics and perioperative CBF in patients undergoing CEA.

This study aimed to evaluate the associations between the carotid plaque characteristics and CBF in patients with unilateral moderate-to-severe carotid stenosis before and after CEA, using carotid vessel wall and brain ASL MRI. This study could help find a surrogate indicator of CBF for perioperative brain perfusion in patients undergoing CEA.

#### MATERIALS AND METHODS

#### **Study Sample**

Symptomatic and asymptomatic patients with moderate-tosevere unilateral carotid stenosis (50-99%) determined by CT angiography and referred for CEA were prospectively recruited and underwent brain and carotid artery MRI. The exclusion criteria included: (1)  $\geq$ 50% stenosis in the contralateral internal carotid artery; (2) significant stenoses  $(\geq 50\%)$  or occlusions in the intracranial vasculature; (3) acute infarction; (4) cerebral tumors; (5) underwent a vascular intervention treatment such as CEA or carotid stenting; (6) contraindications to MRI examination. Clinical information (e.g., age, sex, and history of hypertension, diabetes, hyperlipidemia, smoking, and drinking) was collected from the clinical records. This study was approved by the local ethic committee. The study was performed in accordance with the ethical standards laid down in the 1964 Declaration of Helsinki and its later amendments. All enrolled patients signed written informed consent.

Mean $\pm$ SD, <i>n</i> (%)	Range	
$66.6 \pm 7.8$	52–85	
55 (90.2)	-	
41 (67.2)	-	
$132.1 \pm 16.4$	91–200	
$80.3 \pm 9.0$	60–100	
33 (54.1)	-	
$1.1 \pm 0.3$	0.7–2.0	
$2.2 \pm 0.8$	0.9–4.2	
$3.7\pm0.9$	2.4-6.1	
$1.4 \pm 0.7$	0.4–3.1	
23 (37.7)	-	
$6.1 \pm 1.5$	4.2-11.3	
37 (60.7)	-	
40 (65.6)	-	
	$66.6 \pm 7.8$ $55 (90.2)$ $41 (67.2)$ $132.1 \pm 16.4$ $80.3 \pm 9.0$ $33 (54.1)$ $1.1 \pm 0.3$ $2.2 \pm 0.8$ $3.7 \pm 0.9$ $1.4 \pm 0.7$ $23 (37.7)$ $6.1 \pm 1.5$ $37 (60.7)$	

SBP, systolic blood pressure; DBP, diastolic blood pressure; HDL, high density lipoprotein; LDL, low density lipoprotein; TC, total cholesterol; TG, triglyceride; Glu, glucose. The categorical variables were described as percentage and continuous variables were described as median and interquartile range.

#### **Carotid Artery and Brain MRI**

The carotid vessel wall MRI was performed on a 3.0 T scanner (uMR780, United Imaging Healthcare, Shanghai, China) with an 8-channel carotid coil within 1 week before the CEA. The multi-contrast MR vessel wall imaging protocol consisted of (1) 3D time-of-flight: gradient echo; repetition time (TR)/echo time (TE), 17.6/6.7 ms; flip angle,  $8^{\circ}$ ; slice thickness, 2 mm. (2) 2D T1-MATRIX (modulated flip angle technique in refocused imaging with extended echo train): fast spin echo (FSE); TR/TE, 850/13.44 ms; slice thickness, 2 mm. (3) 2D T2-MATRIX: FSE; TR/TE, 2,000/96.6 ms; slice thickness, 2 mm. (4) Simultaneous non-contrast angiography intraplaque hemorrhage sequence: gradient echo; TR/TE, 9.6/4.0 ms; flip angle, 12°; slice thickness, 1 mm. The field of view, spatial resolution, and longitudinal coverage were  $140 \times 140 \text{ mm}^2$ ,  $0.55 \times 0.55 \text{ mm}^2$ , and 32 mm, respectively. The MR scanning was centered on the index carotid artery, defined as the artery with moderate-to-severe stenosis referred for CEA.

All patients also underwent brain MRI on a 3.0 T scanner (Discovery 750, GE Medical Systems) equipped with an 8channel head coil within 1 week before and 72 h after the CEA. The conventional imaging sequences and parameters were as follows: (1) T1-weighted imaging: FSE; TR/TE, 2,374/24 ms; matrix size,  $352 \times 256$ . (2) T2-weighted imaging: FSE; TR/TE, 9,266/73 ms; matrix size,  $384 \times 384$ . (3) Fluid-attenuated inversion recovery: FSE; TR/TE, 8,400/140 ms; matrix size, 284  $\times$  224. (4) Diffusion-weighted imaging: echo-planar imaging; TR/TE, 3,000/71 ms; matrix size,  $160 \times 160$ ; b = 0 and b = 1,000. All sequences were acquired with the same field of view of 250  $\times$  250 mm<sup>2</sup> and slice thickness of 5 mm. In addition, a 3D-pcASL sequence was acquired for the entire brain with the following parameters: TR/TE, 4,632/10.5 ms; slice thickness, **TABLE 2** | Carotid plaque characteristics of study population (n = 61).

	Median (IQR), n (%)
Morphology	
Mean lumen area, mm <sup>2</sup>	26.1 (21.1, 32.6)
Mean wall area, mm <sup>2</sup>	41.6 (31.6, 56.2)
Mean total vessel area, mm <sup>2</sup>	67.4 (57.5, 87.6)
Maximum wall thickness, mm	6.0 (4.8, 7.3)
Mean normalized wall index, %	61.8 (55.8, 66.0)
Stenosis, %	74.5 (68.8, 82.1)
Presence of plaque components	
LRNC	52 (85.2)
IPH	28 (45.9)
Calcification	48 (78.7)
Ulcer	15 (24.6)
FCR	32 (52.5)
Volume of plaque components*	
LRNC, mm <sup>3</sup>	416.6 (159.1, 789.7)
IPH, mm <sup>3</sup>	374.9 (159.9, 688.7)
Calcification, mm <sup>3</sup>	41.3 (14.5, 74.7)
Ulcer, mm <sup>3</sup>	19.3 (6.2, 44.3)
Maximum area percentage of plaque components*	
LRNC, %	62.5 (38.1, 72.1)
IPH, %	50.7 (35.4, 61.4)
Calcification, %	8.8 (5.6, 16.6)
Ulcer, %	4.4 (3.3, 17.9)

LRNC, lipid-rich necrotic core; IPH, intraplaque hemorrhage. All the measurements were described as median and interquartile range. \*Only patients with the corresponding component present were included in the comparison.

4 mm; slice interval, 0; voxel size,  $2 \times 2 \times 4 \text{ mm}^3$ ; post-labeling delay, 2,000 ms; scanning time, 3 min 45 s.

#### **Surgical Procedures**

All CEA procedures were conducted by the same senior neurosurgeon with over 30 years of experience, following standardized surgical procedures under general anesthesia. Cerebral oxygen saturation and microembolism were monitored throughout the perioperative period. Deep neck dissection and vessel manipulation were performed under a microscope. The plaques and thickened intima were carefully removed to achieve a smooth vessel wall.

#### **Data Analysis**

The carotid vessel wall MR images were reviewed by two trained observers with >2 years of experience in cerebrovascular imaging using custom-designed software (Vessel Explorer 2, TSimaging Healthcare, Beijing, China). When the interpretation results were inconsistent between these two observers, a senior observer with more than 10 years of experience reviewed the images. All three observers were blinded to the clinical information and status of the cerebral collateral circulation. The image quality was assessed using a 4-point scale (1 = poor, 2 = marginal, 3 = good, and 4 = excellent). Only those with image quality  $\geq$  2 were included for further

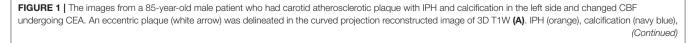

Liu et al.

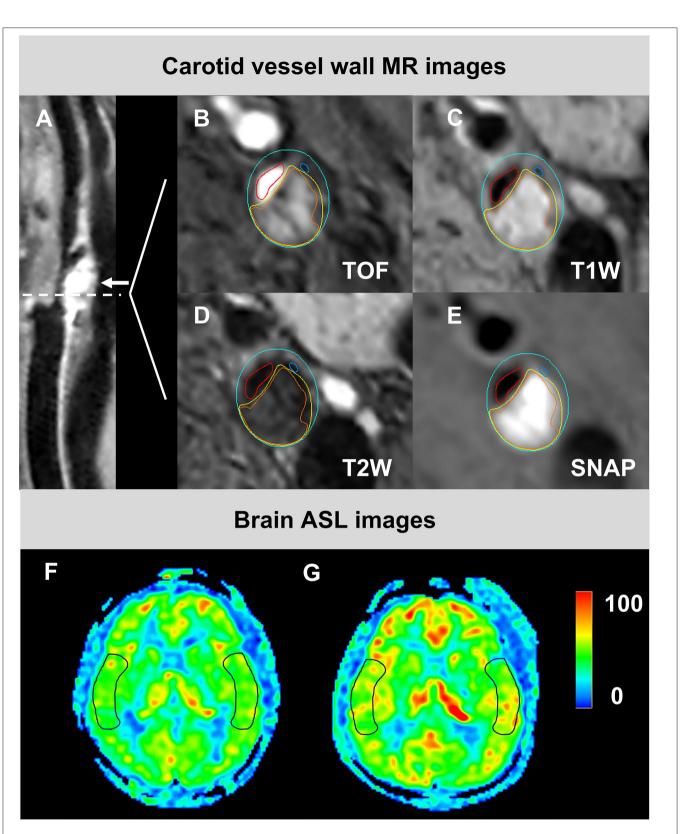

FIGURE 1 | and LRNC (yellow) were demonstrated on the axial multi-contrast MR images with the manually outlied lumen (red), wall (blue), and component boundaries (B–E). The preoperative (F) and postoperative (G) CBF maps were shown, respectively. The ROIs on images (F,G) were located at the cortical flow territory of the middle cerebral artery on both index and contralateral sides. CBF, cerebral blood flow; CEA, carotid endarterectomy; IPH, intraplaque hemorrhage; LRNC, lipid-rich necrotic core; ROIs, region of interests; SNAP, Simultaneous non-contrast angiography intraplaque hemorrhage; T1W, T1-weighted; T2W, T2-weighted. TOF, time-of-flight.

analysis. The plaque morphology assessment included: mean lumen, wall, and total vessel areas; maximum wall thickness; and normalized wall index [(%) = wall area/total vessel area  $\times 100$ ]. These were measured by manually outlining the lumen and wall boundaries for each index artery. The presence of carotid plaque components, including calcification, LRNC, IPH, ulcer, and fibrous cap rupture, was assessed using published criteria (23). The volume and maximum area percentage of plaque components, including calcification, LRNC, and IPH, were measured for each patient. Excellent inter-observer and intra-observer agreements were found in carotid plaque morphology evaluations (17).

The whole-brain 3D-pcASL MRI scans were transferred to an MR workstation (AW 4.6, GE Healthcare, Waukesha, WI, USA) for post-processing. Two observers with more than 2 years of experience in processing ASL images drew the regions of interest corresponding to the cortical flow territory of the middle cerebral artery on the index and contralateral sides of each axial slice. The observers were blinded to the degree of carotid stenosis, carotid vessel wall images, and clinical information. Three slices, one at the level of the basal ganglia and the adjacent up and down slices, were used to eliminate changes in the CBF value in the middle cerebral artery territory. The regions of obsolete cerebral infarction within the regions of interest were excluded from the CBF calculations. The average absolute CBF value was calculated from the CBF measurement of the three slices on each side. The relative CBF (rCBF) was calculated by dividing the absolute CBF value on the index side by the absolute CBF value on the contralateral side. The rCBF values were calculated before and after the CEA procedure, respectively.

#### **Statistical Analysis**

Continuous variables with normal distribution are presented as means with standard deviations, and those with abnormal distribution are described as medians with interquartile ranges. The correlation between rCBF and the clinical information was analyzed using the Pearson's or Spearman's correlation coefficients. The correlations between the plaque characteristics and rCBF were also analyzed by univariate and multi-variate linear regressions before and after adjusting for confounding factors. Two-tailed p < 0.05 was considered statistically significant. Statistical analysis was performed using IBM SPSS Statistics for Windows, Version 19.0 (IBM Corp., Armonk, NY, USA).

## RESULTS

### **Clinical and Carotid Plaque Characteristics**

This study enrolled 66 patients, of which 5 patients were excluded because of the missing postoperative whole-brain 3D-pcASL MRI

(n = 3) or poor vessel wall MRI quality due to the motion artifacts (n = 2). Of the remaining 61 patients (mean age, 66.6  $\pm$  7.8 years), 55 (90.2%) are males, 41 (67.2%) had hypertension, 33 (54.1%) had hyperlipidemia, 23 (37.7%) had diabetes, 40 (65.6%) were smokers (present or past), and 12 (30.8%) were drinkers (present or past). The patient and clinical characteristics are summarized in **Table 1**.

Among the 61 patients, 52 (85.2%), 28 (45.9%), 48 (78.7%), 15 (24.6%), and 32 (52.5%) had carotid LRNC, IPH, calcification, ulcer, and fibrous cap rupture, respectively. Other morphological and component characteristics are shown in **Table 2**.

# Correlations Between Clinical Information and CBF

The associations of the clinical risk factors with  $CBF_{pre-CEA}$  and  $CBF_{post-CEA}$  (**Figure 1**) on the index side are summarized in **Table 3**. A significant correlation was found between diastolic blood pressure and  $CBF_{pre-CEA}$  (r = -0.279, p = 0.029). No significant correlations were found between other clinical factors and CBF measurements (all p > 0.05).

TABLE 3	Correlations betweer	n clinical information	and CBF ( $n = 61$ ).
---------	----------------------	------------------------	-----------------------

	rCBF <sub>pr</sub>	e-CEA	<b>rCBF</b> post-CEA		
	r	p	r	p	
Age, years	-0.005	0.972	0.188	0.147	
Gender, male	0.100	0.443	0.109	0.401	
Hypertension	-0.083	0.523	-0.143	0.272	
SBP, mmHg	0.035	0.789	-0.065	0.619	
DBP, mmHg	-0.279	0.029	-0.092	0.479	
Hyperlipidemia	-0.032	0.808	-0.051	0.694	
HDL, mmol/L	0.059	0.650	0.016	0.906	
LDL, mmol/L	0.140	0.282	-0.137	0.292	
TC, mmol/L	0.157	0.228	-0.185	0.154	
TG, mmol/L	0.008	0.954	-0.225	0.081	
Diabetes	-0.086	0.508	0.044	0.735	
Glu, mmol/L	0.060	0.646	0.101	0.438	
Smoking history	0.162	0.212	0.081	0.535	
Alcohol history	-0.014	0.916	-0.052	0.691	

SBP, systolic blood pressure; DBP, diastolic blood pressure; HDL, high density lipoprotein; LDL, low density lipoprotein; TC, total cholesterol; TG, triglyceride; Glu, glucose. The categorical variables were described as percentage and continuous variables were described as median and interquartile range. **TABLE 4** | Univariate linear regression analysis between plaque characteristics and CBF (n = 61).

	<b>rCBF</b> pre-CEA			<b>rCBF</b> post-CEA		
	β	95% CI	p	β	95% CI	p
Morphology						
Mean lumen area, mm²	-0.003	-0.007, 0.001	0.194	-0.001	-0.005, 0.002	0.375
Mean wall area, mm <sup>2</sup>	-0.001	-0.003, 0.001	0.278	-0.001	-0.003, 0.001	0.314
Mean total vessel area, mm <sup>2</sup>	-0.001	-0.003, 0.001	0.178	-0.001	-0.002, 0.001	0.260
Max WT, mm	-0.009	-0.031, 0.013	0.398	-0.014	-0.031, 0.003	0.099
Mean NWI, %	0.001	-0.004, 0.005	0.819	0.002	-0.002, 0.006	0.300
Stenosis, %	-0.462	-0.797, -0.126	0.008	0.057	-0.221, 0.336	0.683
Presence of plaque components						
LRNC	-0.018	-0.135, 0.100	0.762	0.028	-0.064, 0.119	0.549
IPH	-0.016	-0.099, 0.068	0.708	0.053	-0.011, 0.117	0.101
Calcification	0.103	0.005, 0.201	0.040	-0.014	-0.094, 0.065	0.722
Ulcer	0.083	-0.011, 0.177	0.084	-0.025	-0.100, 0.051	0.515
FCR	0.020	-0.063, 0.103	0.631	0.044	-0.020, 0.108	0.176
Volume of plaque components <sup>*#</sup>						
LRNC, mm <sup>3</sup>	-0.029	-0.077, 0.020	0.240	-0.030	-0.065, 0.006	0.098
IPH, mm <sup>3</sup>	-0.045	-0.114, 0.023	0.182	-0.060	-0.107, -0.014	0.013
Calcification, mm <sup>3</sup>	0.022	-0.019, 0.063	0.286	-0.004	-0.033, 0.025	0.805
Ulcer, mm <sup>3</sup>	0.041	-0.011, 0.093	0.112	0.013	-0.023, 0.049	0.454
Maximum area percentage of plaque	e components <sup>*#</sup>					
LRNC, %	-0.029	-0.091, 0.033	0.355	-0.001	-0.048, 0.046	0.965
IPH, %	-0.127	-0.223, -0.030	0.012	-0.026	-0.106, 0.055	0.515
Calcification, %	0.026	-0.019, 0.070	0.251	0.012	-0.019, 0.043	0.441
Ulcer, %	0.069	0.025, 0.113	0.005	0.025	-0.010, 0.061	0.146

\*Only patients with the corresponding component present were included in the comparison. #The increment of these continuous variables was 1 standard deviation. LA, lumen area; WA, wall area; TVA, total vessel area; Max WT, maximum wall thickness; NWI, normalized wall index; LRNC, lipid-rich necrotic core; IPH, intraplaque hemorrhage; and FCR, fibrous cap rupture.

### **Correlations Between the Carotid Plaque Characteristics and CBF**

The associations of the carotid plaque characteristics with CBF<sub>pre-CEA</sub> and CBF<sub>post-CEA</sub> are shown in **Tables 4**, **5**. A significant negative correlation was found between carotid stenosis and CBF<sub>pre-CEA</sub> ( $\beta$ , -0.462; 95% CI, from -0.797 to -0.126; p = 0.008). No significant correlations were found between other morphological characteristics and CBF (all p > 0.05).

The univariate linear regression analysis showed a significant association between calcification and CBF<sub>pre-CEA</sub> ( $\beta$ , 0.103; 95% CI, 0.005–0.201; p = 0.040). After adjusting for age, sex, index-stenosis, and DBP, this association remained statistically significant ( $\beta$ , 0.099; 95% CI, from 0.004 to -0.194; p = 0.042). No other plaque components were found to be associated with any of the CBF measurements before or after adjusting for the confounding factors (all p > 0.05). The univariate linear regression analysis showed significant associations between CBF measurements and the IPH size (maximum IPH area percentage with rCBF<sub>pre-CEA</sub>:  $\beta$ , -0.127; 95% CI, from -0.223 to -0.030; p = 0.012; maximum ulcer area percentage with rCBF<sub>pre-CEA</sub>:  $\beta$ , -0.060; 95% CI, from -0.107 to -0.014; p = 0.013). After adjusting for the confounding factors, the

association between IPH volume and rCBF<sub>post-CEA</sub> remained statistically significant ( $\beta$ , -0.060; 95% CI, from -0.109 to -0.011; p = 0.020), but the associations between rCBF<sub>pre-CEA</sub> and the maximum IPH area percentage ( $\beta$ , -0.089; 95% CI, from -0.188 to 0.011; p = 0.080) and ulcer ( $\beta$ , 0.050; 95% CI. -0.012 to 0.112; P = 0.100) did not remain statistically significant. No significant correlations were found between other plaque size measurements and any of the CBF measurements before and after adjusting for the confounding factors (all p > 0.05).

#### DISCUSSION

This study investigated the associations between the carotid plaque characteristics and the perioperative CBF in patients with unilateral moderate-to-severe stenosis using multi-contrast carotid vessel wall and whole-brain 3D-pcASL MRI. We found that calcification was positively correlated with CBF before CEA, and the IPH size was negatively correlated with CBF after CEA. The data indicated that the patients with calcification had higher CBF at baseline than those without, and patients with large carotid IPH achieved lower CBF following CEA than those with small or no carotid IPH.

We found that the stenosis of index carotid artery was negatively correlated with the CBF at baseline, consistent with

**TABLE 5** | Multi-variate linear regression analysis between plaque characteristics and CBF (n = 61).

	* <b>rCBF</b> pre-CEA			** <b>rCBF</b> post-CEA		
	β	95% CI	p	В	95% CI	p
Morphology						
Mean lumen area, mm <sup>2</sup>	-0.001	-0.005, 0.003	0.548	-0.002	-0.005, 0.001	0.300
Mean wall area, mm <sup>2</sup>	-0.0004	-0.003, 0.002	0.725	-0.0009	-0.003, 0.001	0.311
Mean total vessel area, mm <sup>2</sup>	-0.0004	-0.002, 0.001	0.607	-0.0008	-0.002, 0.001	0.236
Mas WT, mm	-0.003	-0.024, 0.018	0.797	-0.011	-0.028, 0.006	0.193
Mean NWI, %	0.002	-0.003, 0.007	0.373	0.002	-0.003, 0.006	0.415
Presence of plaque components						
LRNC	0.008	-0.111, 0.128	0.888	0.022	-0.077, 0.121	0.659
IPH	-0.022	-0.109, 0.064	0.606	0.051	-0.020, 0.121	0.154
Calcification	0.099	0.004, 0.194	0.042	-0.055	-0.139, 0.030	0.200
Ulcer	0.054	-0.037, 0.146	0.238	-0.012	-0.089, 0.065	0.749
FCR	0.016	-0.065, 0.098	0.689	0.033	-0.034, 0.100	0.327
Volume of plaque components <sup>#<math>^{t}</math></sup>						
LRNC, mm <sup>3</sup>	-0.026	-0.070, 0.019	0.260	-0.024	-0.060, 0.011	0.174
IPH, mm <sup>3</sup>	-0.038	-0.099, 0.023	0.213	-0.060	-0.109, -0.011	0.020
Calcification, mm <sup>3</sup>	0.022	-0.019, 0.062	0.285	-0.007	-0.037, 0.022	0.618
Ulcer, mm <sup>3</sup>	0.026	-0.031, 0.083	0.329	0.021	-0.024, 0.065	0.322
Maximum area percentage of plaqu	e components $*^{\dagger}$					
LRNC, %	-0.017	-0.076, 0.042	0.559	0.002	-0.044, 0.048	0.933
IPH, %	-0.089	-0.188, 0.011	0.080	0.040	-0.130, 0.051	0.371
Calcification, %	0.026	-0.018, 0.071	0.233	0.011	-0.021, 0.043	0.497
Ulcer, mm <sup>3</sup>	0.050	-0.012, 0.112	0.100	0.038	-0.004, 0.081	0.072

\*Adjusted for age, sex, index-stenosis and DBP; \*\*Adjusted for age, sex, index-stenosis and TG; <sup>#</sup>Only patients with the corresponding component present were included in the comparison.<sup>†</sup> The increment of these continuous variables was 1 standard deviation. Max WT, maximum wall thickness; NWI, normalized wall index; LRNC, lipid-rich necrotic core; IPH, intraplaque hemorrhage; FCR, fibrous cap rupture.

the previous studies (14, 24). Many studies demonstrated that the CBF decreased with the increase of the carotid stenosis degree (14, 24). Tang et al. (24) reported that the carotid artery blood flow on the index side decreased from 418.4 ml/min to 301.0 ml/min, with stenosis of index carotid artery increasing from no stenosis to severe stenosis. Carotid artery stenosis will directly lead to hypoperfusion in the downstream cerebral tissues if the collateral circulation is insufficient. Furthermore, the investigators found that the atherosclerotic plaque vulnerability was significantly associated with the degree of carotid stenosis. Zhao et al. (25) reported that the prevalence of fibrous cap rupture was 23.2%, 33.3%, and 53.8% in carotid arteries with 1-49%, 50-69%, and  $\geq$ 70% stenosis, respectively. The European Carotid Surgery Trial included 3,007 patients with symptomatic carotid stenosis, reported that the prevalence of plaque surface irregularity (35-65%) and thrombus formation (20-45%) increased with the increase of degree of carotid stenosis from 10 to 99% (4). Fibrous cap rupture or surface irregularity in carotid arteries stimulates thrombosis that might lead to embolism and cerebral hypoperfusion.

In the present study, we found a positive correlation between calcification and the CBF at baseline, consistent with previous studies (15). A clinical study of 72 patients with unilateral carotid stenosis reported that intraplaque calcification was positively correlated with cerebrovascular reactivity ( $r^2 = 0.282$ , p = 0.016)

(15). Our findings might have arisen from various compensatory mechanisms during carotid plaque progression. Atherosclerosis is a chronic inflammatory disease of the arteries. It starts with the internalization and deposition of lipids in the intima, followed by phagocytosis of the lipids by macrophages to form foam cells. Calcium deposition occurs at advanced stages. Calcification might be a marker of a long-term progression of the carotid plaque, yielding blood flow compensation in the downstream tissues through either the Circle of Willis or leptomeningeal collateral channels. These compensatory mechanisms partially accounted for the small impact of the reduced CBF at baseline. This study suggested that patients with a calcified carotid plaque may better compensate for the reduced CBF through collaterals than those without calcification.

This study revealed that the carotid IPH size was negatively correlated with CBF after CEA. We speculated that this finding might be attributed to the rapid carotid plaque progression caused by IPH and the subsequent downstream micro-disruption. Several studies suggested that IPH was a trigger of plaque vulnerability and a powerful indicator of plaque progression (26–30). Histopathological studies suggested that IPH was primarily related to the extravasation of erythrocytes and leucocytes from immature micro-vessels in the adventitia (26, 31). An autopsy study showed that IPH might be a potent atherogenic stimulus by contributing to macrophage infiltration, free cholesterol deposition, and enlargement of the lipid-rich necrotic core (27). Another longitudinal *in vivo* study suggested that carotid IPH accelerated plaque progression over an 18-month follow-up period (28). Impaired microcirculation in patients with carotid stenosis and a larger-sized vulnerable IPH plaque might account for the diminished improvement in CBF after removing the plaque (12, 13). Our findings suggested that the patients with large-sized carotid IPH might experience a smaller improvement in the CBF after revascularization than those with smaller carotid IPH.

This study had several limitations. First, its small sample warrants further large-sample studies. Second, the collateral circulation status, particularly in the Circle of Willis, was not analyzed. Such collateral circulation could affect the perioperative CBF. Third, we only used one post-labeling delay (2,000 ms) during the ASL imaging, which may have led to an underestimation of the CBF in patients with slow blood flow due to severe carotid stenosis. Future studies using multiple delay times during ASL imaging are suggested. Finally, this study evaluated the CBF for only 72 h after CEA. Long-term CBF improvement after CEA needs further investigation.

In conclusion, compositional characteristics of carotid atherosclerotic plaques, particularly IPH, were associated with perioperative CBF in patients with unilateral moderate-to-severe carotid stenosis undergoing CEA. Clinicians should focus on plaque calcification and IPH, in addition to the level of carotid

#### REFERENCES

- Feigin VL, Forouzanfar MH, Krishnamurthi R, Mensah GA, Connor M, Bennett DA, et al. Global and regional burden of stroke during 1990–2010: findings from the Global Burden of Disease Study 2010. *Lancet.* (2014) 383:245–54. doi: 10.1016/S0140-6736(13)61953-4
- Zhou M, Wang H, Zeng X, Yin P, Zhu J, Chen W, et al. Mortality, morbidity, and risk factors in China and its provinces, 1990–2017: a systematic analysis for the Global Burden of Disease Study 2017. *Lancet.* (2019) 394:1145– 58. doi: 10.1016/S0140-6736(19)30427-1
- Han H, Zhang R, Liu G, Qiao H, Chen Z, Liu Y, et al. Reduction of cerebral blood flow in community-based adults with subclinical cerebrovascular atherosclerosis: a 30T magnetic resonance imaging study. *Neuroimage*. (2019) 188:302–8. doi: 10.1016/j.neuroimage.2018.12.021
- Rothwell PM, Gibson R, Warlow CP. Interrelation between plaque surface morphology and degree of stenosis on carotid angiograms and the risk of ischemic stroke in patients with symptomatic carotid stenosis. *Stroke.* (2000) 31:615–21. doi: 10.1161/01.STR.31.3.615
- Luebke T, Aleksic M, Brunkwall J. Meta-analysis of randomized trials comparing carotid endarterectomy and endovascular treatment. *Eur J Vasc Endovasc Surg.* (2007) 34:470–9. doi: 10.1016/j.ejvs.2007. 06.001
- Lan Y, Lyu J, Ma X, Ma L, Lou X. Longitudinal assessment of cerebral blood flow changes following carotid artery stenting and endarterectomy. *Radiol Med.* (2019) 124:636–42. doi: 10.1007/s11547-018-00986-7
- Lattanzi S, Carbonari L, Pagliariccio G, Bartolini M, Cagnetti C, Viticchi G, et al. Neurocognitive functioning and cerebrovascular reactivity after carotid endarterectomy. *Neurology*. (2018) 90:e307– 15. doi: 10.1212/WNL.000000000004862
- Straka M, Albers GW, Bammer R. Real-time diffusion-perfusion mismatch analysis in acute stroke. J Magn Reson Imaging. (2010) 32:1024–37. doi: 10.1002/jmri.22338

stenosis. This study suggested that plaques with calcification were more stable, and patients with atherosclerotic carotid stenosis and large IPH might achieve smaller CBF improvement after CEA than those without.

## DATA AVAILABILITY STATEMENT

The original contributions presented in the study are included in the article/supplementary material, further inquiries can be directed to the corresponding author/s.

### **ETHICS STATEMENT**

The studies involving human participants were reviewed and approved by the Medical Ethics Committee of Peking University Third Hospital. The patients/participants provided their written informed consent to participate in this study.

### **AUTHOR CONTRIBUTIONS**

Material preparation and data collection and analysis were performed by YL, RH, HX, TW, and GZ. The first manuscript draft was written by YL. Manuscript revision was made by HY, XZ, RH, and YL. All authors contributed to the study conception and design. All authors commented on previous versions of the manuscript and approved the final one.

- Surikova I, Meisel S, Siebler M, Wittsack H-J, Seitz RJ. Significance of the perfusion-diffusion mismatch in chronic cerebral ischemia. J Magn Reson Imaging. (2006) 24:771–8. doi: 10.1002/jmri.20686
- Sato S, Fujiwara S, Miyoshi K, Chida K, Kobayashi M, Kubo Y, et al. Improvement in gait function after carotid endarterectomy is associated with postoperative recovery in perfusion and neurotransmitter receptor function in the motor-related cerebral cortex: a 123I-iomazenil SPECT study. *Nucl Med Commun.* (2020) 41:1161–8. doi: 10.1097/MNM.000000000001275
- Shakur SF, Hrbac T, Alaraj A, Du X, Aletich VA, Charbel FT, et al. Effects of extracranial carotid stenosis on intracranial blood flow. *Stroke.* (2014) 45:3427–9. doi: 10.1161/STROKEAHA.114.006622
- Mitchell CC, Wilbrand SM, Kundu B, Steffel CN, Varghese T, Meshram NH, et al. Transcranial doppler and microemboli detection: relationships to symptomatic status and histopathology findings. *Ultrasound Med Biol.* (2017) 43:1861–7. doi: 10.1016/j.ultrasmedbio.2017.04.025
- Altaf N, Kandiyil N, Hosseini A, Mehta R, MacSweeney S, Auer D. Risk factors associated with cerebrovascular recurrence in symptomatic carotid disease: a comparative study of carotid plaque morphology, microemboli assessment and the European Carotid Surgery Trial risk model. J Am Heart Assoc. (2014) 3:e000173. doi: 10.1161/JAHA.113.000173
- Jongen LM, van der Worp HB, Waaijer A, van der Graaf Y, Mali WPTM. Interrelation between the degree of carotid stenosis, collateral circulation and cerebral perfusion. *Cerebrovasc Dis.* (2010) 30:277–84. doi: 10.1159/000319070
- Hashimoto N, Hama S, Yamane K, Kurisu K. Carotid arterial intraplaque hemorrhage and calcification influences cerebral hemodynamics. *Neurosurg Rev.* (2013) 36:421–7. doi: 10.1007/s10143-012-0445-7
- Lishmanov Y, Shvera I, Ussov W, Shipulin V. The effect of carotid endarterectomy on cerebral blood flow and cerebral blood volume studied by SPECT. J Neuroradiol. (1997) 24:155–62.
- 17. Huo R, Xu H, Yang D, Qiao H, Li J, Han H, et al. Associations between carotid plaque characteristics and improvement of cerebral

blood perfusion in patients with moderate to severe carotid stenosis undergoing carotid endarterectomy. *J Magn Reson Imaging*. (2021) 53:613– 25. doi: 10.1002/jmri.27365

- Alsop DC, Detre JA, Golay X, Günther M, Hendrikse J, Hernandez-Garcia L, et al. Recommended implementation of arterial spin-labeled perfusion MRI for clinical applications: a consensus of the ISMRM perfusion study group and the European consortium for ASL in dementia. *Magn Reson Med.* (2015) 73:102–16. doi: 10.1002/mrm.25197
- Gevers S, van Osch MJ, Bokkers RPH, Kies DA, Teeuwisse WM, Majoie CB, et al. Intra- and multicenter reproducibility of pulsed, continuous and pseudocontinuous arterial spin labeling methods for measuring cerebral perfusion. J Cereb Blood Flow Metab. (2011) 31:1706–15. doi: 10.1038/jcbfm.2011.10
- Petersen ET, Mouridsen K, Golay X, all named co-authors of the QUASAR test-retest study. The QUASAR reproducibility study, part II: results from a multi-center arterial spin labeling test-retest study. *Neuroimage.* (2010) 49:104–13. doi: 10.1016/j.neuroimage.2009.07.068
- Jones CE, Wolf RL, Detre JA, Das B, Saha PK, Wang J, et al. Structural MRI of carotid artery atherosclerotic lesion burden and characterization of hemispheric cerebral blood flow before and after carotid endarterectomy. NMR Biomed. (2006) 19:198–208. doi: 10.1002/nbm.1017
- Van Laar PJ, Hendrikse J, Mali WPThM, Moll FL, van der Worp HB, van Osch MJP, et al. Altered flow territories after carotid stenting and carotid endarterectomy. J Vasc Surg. (2007) 45:1155–61. doi: 10.1016/j.jvs.2006.11.067
- Saam T, Ferguson MS, Yarnykh VL, Takaya N, Xu D, Polissar NL, et al. Quantitative evaluation of carotid plaque composition by in vivo MRI. *Arterioscler Thromb Vasc Biol.* (2005) 25:234– 9. doi: 10.1161/01.ATV.0000149867.61851.31
- Tang Y, Wang M-Y, Wu T-T, Zhang J-Y, Yang R, Zhang B, et al. The role of carotid stenosis ultrasound scale in the prediction of ischemic stroke. *Neurol Sci.* (2020) 41:1193–9. doi: 10.1007/s10072-019-04204-8
- Zhao X, Underhill HR, Q Zhao, Cai J, Li F, Oikawa M, et al. Discriminating carotid atherosclerotic lesion severity by luminal stenosis and plaque burden: a comparison utilizing high-resolution magnetic resonance imaging at 30 Tesla. *Stroke.* (2011) 42:347–53. doi: 10.1161/STROKEAHA.110.597328
- Michel J-B, Virmani R, Arbustini E, Pasterkamp G. Intraplaque haemorrhages as the trigger of plaque vulnerability. *Eur Heart J.* (2011) 32:1977– 85. doi: 10.1093/eurheartj/ehr054
- 27. Kolodgie FD, Gold HK, Burke AP, Fowler DR, Kruth HS, Weber DK, et al. Intraplaque hemorrhage and progression of coronary

atheroma. N Engl J Med. (2003) 349:2316–25. doi: 10.1056/NEJMoa03 5655

- Takaya N, Yuan C, Chu B, Saam T, Polissar NL, Jarvik GP, et al. Presence of intraplaque hemorrhage stimulates progression of carotid atherosclerotic plaques: a high-resolution magnetic resonance imaging study. *Circulation.* (2005) 111:2768–75. doi: 10.1161/CIRCULATIONAHA.104.50 4167
- Altaf N, Goode SD, Beech A, Gladman JRF, Morgan PS, MacSweeney ST, et al. Plaque hemorrhage is a marker of thromboembolic activity in patients with symptomatic carotid disease. *Radiology*. (2011) 258:538– 45. doi: 10.1148/radiol.10100198
- Kockx MM, Cromheeke KM, Knaapen MWM, Bosmans JM, De Meyer GRY, Herman AG, et al. Phagocytosis and macrophage activation associated with hemorrhagic microvessels in human atherosclerosis. *Arterioscler Thromb Vasc Biol.* (2003) 23:440–6. doi: 10.1161/01.ATV.0000057807.28754.7F
- 31. Crombag GAJC, Schreuder FHBM, van Hoof RHM, Truijman MTB, Wijnen NJA, Vöö SA, et al. Microvasculature and intraplaque hemorrhage in atherosclerotic carotid lesions: a cardiovascular magnetic resonance imaging study. J Cardiovasc Magn Reson. (2019) 21:15. doi: 10.1186/s12968-019-0524-9

**Conflict of Interest:** The authors declare that the research was conducted in the absence of any commercial or financial relationships that could be construed as a potential conflict of interest.

**Publisher's Note:** All claims expressed in this article are solely those of the authors and do not necessarily represent those of their affiliated organizations, or those of the publisher, the editors and the reviewers. Any product that may be evaluated in this article, or claim that may be made by its manufacturer, is not guaranteed or endorsed by the publisher.

Copyright © 2022 Liu, Huo, Xu, Zhou, Wang, Yuan and Zhao. This is an open-access article distributed under the terms of the Creative Commons Attribution License (CC BY). The use, distribution or reproduction in other forums is permitted, provided the original author(s) and the copyright owner(s) are credited and that the original publication in this journal is cited, in accordance with accepted academic practice. No use, distribution or reproduction is permitted which does not comply with these terms.