Human Molecular Genetics, 2020, Vol. 29, No. 18 2989–3002

doi: 10.1093/hmg/ddaa166 Advance Access Publication Date: 3 August 2020 General Article

GENERAL ARTICLE

SLC38A8 mutations result in arrested retinal development with loss of cone photoreceptor specialization

Helen J. Kuht^{1,†}, Jinu Han^{2,†}, Gail D.E. Maconachie^{1,3,†}, Sung Eun Park², Seung-Tae Lee⁴, Rebecca McLean¹, Viral Sheth¹, Michael Hisaund¹, Basu Dawar¹, Nicolas Sylvius⁵, Usman Mahmood⁶, Frank A. Proudlock¹, Irene Gottlob¹, Hyun Taek Lim^{7,*} and Mervyn G. Thomas^{1,*}

¹The University of Leicester Ulverscroft Eye Unit, Department of Neuroscience, Psychology and Behaviour, University of Leicester – RKCSB, PO Box 65, Leicester LE2 7LX, UK, ²Institute of Vision Research, Department of Ophthalmology, Gangnam Severance Hospital, Yonsei University College of Medicine, Seoul 06273, Korea, ³Academic Unit of Ophthalmology and Orthoptics, University of Sheffield, Sheffield S10 2RX, UK, ⁴Department of Laboratory Medicine, Severance Hospital, Yonsei University College of Medicine, Seoul 06273, Korea, ⁵Department of Genetics and Genome Biology, University of Leicester, Leicester LE1 7RH, UK, ⁶Department of Ophthalmology, Hull and East Yorkshire Hospitals NHS Trust, Hull HU3 2JZ, UK and ⁷Department of Ophthalmology, Asan Medical Center, University of Ulsan College of Medicine, Seoul 05505, Korea

*To whom correspondence should be addressed. Tel: +44 (0)116 252 5879; Fax: +44 (0)116 223 1996; Email: mt350@le.ac.uk and htlim@amc.seoul.kr

Abstract

Foveal hypoplasia, optic nerve decussation defects and anterior segment dysgenesis is an autosomal recessive disorder arising from SLC38A8 mutations. SLC38A8 is a putative glutamine transporter with strong expression within the photoreceptor layer in the retina. Previous studies have been limited due to lack of quantitative data on retinal development and nystagmus characteristics. In this multi-centre study, a custom-targeted next generation sequencing (NGS) gene panel was used to identify SLC38A8 mutations from a cohort of 511 nystagmus patients. We report 16 novel SLC38A8 mutations. The sixth transmembrane domain is most frequently disrupted by missense SLC38A8 mutations. Ninety percent of our cases were initially misdiagnosed as PAX6-related phenotype or ocular albinism prior to NGS. We characterized the retinal development *in vivo* in patients with SLC38A8 mutations using high-resolution optical coherence tomography. All patients had severe grades of arrested retinal development with lack of a foveal pit and no cone photoreceptor outer segment lengthening. Loss of foveal specialization features such as outer segment lengthening implies reduced foveal cone density, which contributes to reduced visual acuity. Unlike other disorders (such as albinism or PAX6 mutations) which exhibit a spectrum of foveal hypoplasia, SLC38A8 mutations have arrest of retinal development at an earlier stage resulting in a more under-developed retina and severe phenotype.

© The Author(s) 2020. Published by Oxford University Press.

This is an Open Access article distributed under the terms of the Creative Commons Attribution License (http://creativecommons.org/licenses/by/4.0/), which permits unrestricted reuse, distribution, and reproduction in any medium, provided the original work is properly cited.

[†]These authors contributed equally to this work.

Received: June 10, 2020. Revised: July 9, 2020. Accepted: July 10, 2020

Introduction

Phenotypical characteristics of foveal hypoplasia (FH) and abnormalities of optic nerve decussation have previously been described in association with albinism and albinism syndromes due to disruption of the melanin biosynthesis pathway (1). Al-Araimi et al. described a new recessively inherited disorder called FH, optic nerve decussation defects and anterior segment dysgenesis (FHONDA), which had significant overlap of phenotypical characteristics with albinism. However, in FHONDA, there were no features of cutaneous or ocular hypopigmentation (2). Poulter et al. identified that mutations of *SLC38A8*, a putative glutamine transporter gene found on chromosomes 16q23.3–24.1, were causative of FHONDA (3). This is thought to be part of a melanin-independent pathway affecting foveal development.

To date, 17 SLC38A8 mutations have been described (3,4,5,6,7). The mutational spectrum is varied (Fig. 1), and includes missense, nonsense and frameshift mutations. Splice mutations have not been described. Infantile nystagmus (IN) and FH are the most consistent phenotypes observed in all previously described families. Optic nerve decussation defects are also likely to be a consistent phenotype, however, not reported in all cases due to lack of visual evoked potentials (VEP) in some cases (4,5). It is hypothesized that more deleterious mutations may be associated with anterior segment dysgenesis (ASD) (5). Recently, two patients with FHONDA were reported to have iris transillumination defects (TID). Both with compound heterozygous mutation of SLC38A8; with an amino acid substitution at Thr308 (6). This further blurs the phenotypical overlap between albinism and FHONDA. The detailed phenotypical characteristics including nystagmus features and degree of arrested retinal development in SLC38A8 mutations have not been systematically analyzed in relation to genotypes.

We studied 11 subjects from nine families with SLC38A8 mutations, which represents the largest number of families with SLC38A8 mutations reported and describe for the first time the detailed eye movement characteristics, foveal developmental abnormalities and expand the genotypic spectrum of SLC38A8 mutations.

Results Genetics

We identified a total of 17 SLC38A8 mutations in 11 affected subjects from nine families (Table 1). The American College of Medical Genetics (ACMG) classification of the variants and segregation analyses are provided in Table 1. Sixteen of these mutations were novel and one (c.101 T > G; p.(Met34Arg)) previously reported (2). The location of each of the mutations is shown in the schematic in Figure 1. Of the nine families, two had homozygous mutations (F7: c.101 T > G; p.(Met34Arg) and F8: c.632 + 2 T > G). The remaining families (F1–F6), Korean in ethnicity, had compound heterozygous mutations. One Caucasian British family (F9) also had a compound heterozygous mutation.

The six missense mutations resulting in amino acid substitutions at positions 215, 228, 231, 232, 285 and 376 not only involve highly conserved residues that are invariant in Rattus norvegicus, Mus musculus, Gallus gallus, Xenopus tropicalis and Danio rerio (Supplementary Material, Fig. S1) but are also located within invariant blocks of highly conserved residues. Thus suggesting that mutations at these locations are critical to the normal function of the protein. The residues at position 228, 231 and 232 are within the sixth transmembrane domain, which appears to be a commonly affected domain (previous mutations in this domain: Glu233Lys (two separate reports) (3,6) and Val236Asp) (3). Structural modelling shows that all amino acid substitutions, except Trp215Leu, are within α -helices deep within the protein structure. The Trp215 residue is located within a coil region in the extracellular area between transmembrane domains 5 and 6 (Fig. 2). All amino acid substitutions are predicted to be destabilizing (Fig. 2). The six missense mutations all have a CADD score above 20.0 indicating they are predicted to be in the 1% most deleterious substitutions that can be applied to the human genome.

In our cohort, we identified three splice mutations. The c.632 + 2 T > G and c.954-1G > C alters the splice donor (at exon 4–intron4 junction) and acceptor (at intron7–exon8 junction) sites, respectively (Fig. 2). Both alter the strongly conserved canonical donor (+1 and + 2 nucleotides) or acceptor (-1 and - 2 nucleotides) sites and are predicted to be pathological by

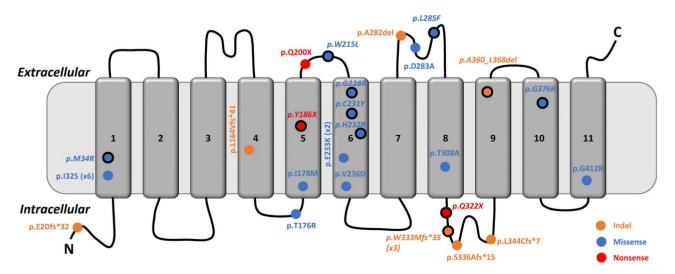

Figure 1. (A) Schematic representation of the SLC38A8 protein with 11 transmembrane domains and location of amino acid changes in relation to the protein domains. Mutations in italics and with a solid black outline are ones reported in this study. Transmembrane domain 6 has recurrent missense mutations. c.995dupG: p.(W333Mfs*35) was a recurrent frameshift mutation reported in this study that was observed in three separate Korean families. Similarly, p.132S is a recurrent mutation (reported in six separate families) observed in both Indian and Karaite Jewish ethnicities.

Iable I.	יחווו סעסכחדכ	Iaule 1. Shusono III ula luolis lueli uleu	neu							
Pedigree		Gene	Mutation (s)	Zygosity	gnomAD	CADD	FATHMM	ACMG	Segregation	Previous
<u>a</u>	CII				(MAF)					literature
F1	F1:II-1	SLC38A8	c.692G > A:p.(Cys231Tyr)	Compound	1/223 834	27.2	0.96	LP	Paternal	Novel
	and	SLC38A8	c.964C > T:p.(Gln322 ^a)	heterozygous	2/248 656	37.0	0.97	Ъ	Maternal	Novel
F2	F2:II-2	SLC38A8	c.558C > A:p.(Tyr186 ^a)	Compound	None	58.0	0.93	Ъ	Maternal	Novel
		SLC38A8	c.1078_1104del:p.(Ala360_Leu368del)	heterozygous	None	16.3	0.99	LP	Paternal	Novel
F3	F3:II-1	SLC38A8	c.995dupG:p.(Trp333Metfs*35)	Compound	1/249 760	22.9	0.72	Р	Paternal	Novel
		SLC38A8	c.1214 + 5G > C	heterozygous	None	14.0	0.99	NS	Maternal	Novel
F4	F4:II-1	SLC38A8	c.855G > C:p.(Leu285Phe)	Compound	None	35.0	0.67	LP	Maternal	Novel
		SLC38A8	c.995dupG:p.(Trp333Metfs*35)	heterozygous	1/249 760	16.3	0.72	Ъ	Paternal	Novel
F5a	F5:II-1	SLC38A8	c.644G > T:p.(Trp215Leu) ^c	Compound	10/251 306	33.0	0.97	NS	NA	Novel
	and	SLC38A8	c.682G > A:p.(Gly228Arg) ^c	heterozygous	7/282 722	32.0	0.99	NS	NA	Novel
	F5:II-2	SLC38A8	c.695A > G:p.(His232Arg)		1/234 770	23.7	0.95	NS	Maternal	Novel
F6	F6:II-2	SLC38A8	c.954-1G > C	Compound	None	23.5	0.98	Ъ	Detected	Novel ^e
				heterozygous					in trans ^d	
		SLC38A8	c.995dupG:p.(Trp333Metfs*35)		1/249 760	16.3	0.72	Р	Detected	Novel
									in trans ^b	
F7	F7:II-3	SLC38A8	c.101 T > G:p.Met34Arg	Homozygous	None	17.2	0.99	LP	Maternal	Reported ^e
									and	
									Paternal ^d	
$F8^{b}$	F8:II-1	SLC38A8	c.632 + 2 T > G	Homozygous	None	22.9	0.99	Р	Maternal	Novel
									and	
									Paternal	
F9	F9:II-1	SLC38A8	Exon 1 deletion	Compound	None	,		Ъ	Maternal	Novel
		SLC38A8	c.1126G > A:p.(Gly376Arg)	heterozygous	2/2 282	27.1	0.96	LP	Paternal	Novel
					530					
^a Addition ^b Addition ^c These tv ^d These tv ^e Poulter, Abbreviat	nal variant in F5: nal variant in F8: <i>v</i> variants were vo variants were (A., Al-Araimi, M ions: ACMG = Ar	FRMD7 (NM_194; TYR (NM_000372) present in cis co. present in trans t, Conte, I. et al. F nerican College of	^a Additional variant in F5: FRMD7 (NM. 194277.2): c.875 T > C:p.(Leu292Pro) (heterozygous and hemizygous in F5:II-2, respectively). ^b Additional variant in F8: TYR (NM_000372): c.1205G > A:p.(Arg402Gln) (homozygous). ^c These two variants were present in cis configuration, confirmed by JGV. ^d These two variants were present in trans configuration, confirmed by JGV. ^e Poulter, J.A., Al-Araimi, M., Conte, I. et al. Recessive mutations in SLC38A8 cause foveal hypoplasia and optic nerve misrouting without albinism. Am J Hum Genet. 2013, 1143–1150. Abbreviations: ACMG = American College of Medical Genetics; CADD = combined annotation dependent depletion; FATHMM = functional analysis through Hidden Markov Models; I.P = likely pathogenic; NA = not available;	d hemizygous in F5:1 splasia and optic nei on dependent deple	II-1 and F5:II-2, resj II-1 and F5:II-2, resj II-1 and F5:II-2, resj II-2 and F5:II-2, resj II-2 and F5:II-2, resj II-2 and F5:II-2, resj II-2 and F5:II-2, resj II-1 and F5:II-2, resj	pectively). hout albinism. An unctional analysis	a J Hum Genet. 2013, 1 5 through Hidden Ma	143–1150. rkov Models, LP=lik	cely pathogenic; NA	= not available;
P=patho	genic and US = ui	P = pathogemc and US = uncertain significance.	ince.							

 Table 1. SLC38A8 mutations identified

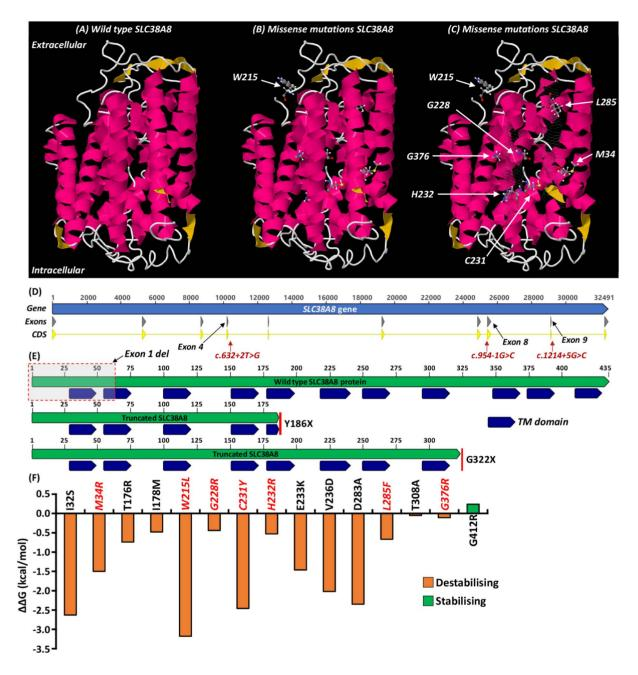

Figure 2. (A) Predicted wild type SLC38A8 protein 3D structure. (B and C) Location of the missense mutations resulting in amino acid substitutions at residue positions 34, 215, 228, 231, 232, 285 and 376. The residues 59–74 and 252–274 have been made see-through (C) to allow visualization of inner structure including transmembrane domain 6. Residue 215 is located within a coil region in the extracellular area between transmembrane domains 5 and 6. (D) SLC38A8 gene structure and location of novel splice mutations. (E) Schematic depicts location of nonsense mutations resulting in truncated protein. (F) Amino acid substitutions and predicted stability change $(\Delta \Delta G)$. The Gibbs free energy gap difference $(\Delta \Delta G = \Delta G_m - \Delta G_w)$ between the mutant (ΔG_m) and wild type (ΔG_w) protein. Negative changes in $\Delta \Delta G$ were predicted to be destabilizing. Variants reported in this study are shown in red and italics. TM domain = transmembrane domain.

classical exon skipping and nonsense mediated decay (NMD). The c.1214+5G > C mutation is predicted (Supplementary Material, Fig. S2) to alter the wild type splice donor site (at exon9–intron9 junction) (Fig. 2), and thus also pathological by exon skipping and NMD.

The nonsense mutations Tyr186* and Gln322* predict truncating proteins containing 43% and 74% of the protein, respectively (Fig. 2). We identified a recurrent frameshift mutation (c.995dupG: p.(W333Mfs*35)) in three Korean families (F3, F4, F6) (Table 1). We identified a deletion (exon 1) (in F9). The frameshift and nonsense mutations resulting in a premature termination codon and truncated protein are predicted be pathological by NMD. Similarly, exon 1 deletion is also predicted to be pathological by NMD.

In F5, we also identified an FRMD7 variant c.875 T > C:p. (Leu292Pro). Similarly, in F8, we identified a homozygous TYR variant c.1205G > A:p.(Arg402Gln) (Table 1) (see discussion for postulated implications).

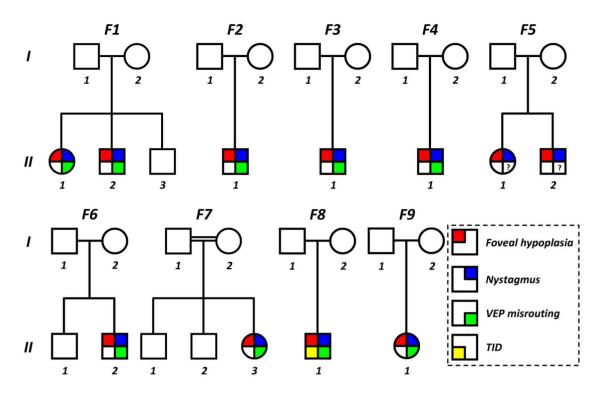

Figure 3. Pedigrees of families with SLC38A8 mutations. VEP = visual evoked potentials; TID = trans-illumination defects of the iris; ? = unknown (not performed)...

Clinical characteristics

The pedigrees and summary of clinical characteristics of the families with SLC38A8 mutations are shown in Fig. 3 and Table 2, respectively.

Prior to genetic and VEP testing, the provisional clinical diagnoses are shown in Table 2. Only one family (F7) had a clinical diagnosis of possible FHONDA. Most families had a suspected diagnosis of PAX6-related phenotype (6/11 patients), ocular albinism (3/11 patients) or idiopathic IN (1/11 patients). F3:II-1 had fundus hypopigmentation and F8:II-1 had TID of the iris. All other patients did not have any evidence of cutaneous hypopigmentation, iris TID or fundus hypopigmentation. The best corrected visual acuity (VA) ranged between 0.30 and 0.78 logMAR with a median VA of 0.52 logMAR. The median spherical equivalent was +0.625 diopters (D) (range: -1.75 to 2.5D) in the right eye and +0.50D (range: -2.5 to 3.5D) in the left eye. All patients, except one (F9:II-1) had moderate-to-high with the rule astigmatism (WTR) (Table 2). Six of the patients (54%) had strabismus (Table 2). There was no evidence of ASD in any of the affected family members. All patients had nystagmus, FH and VEP crossed asymmetry similar to albinism suggestive of chiasmal misrouting (VEP was not available for family F5).

Nystagmus characteristics

All affected patients had horizontal conjugate nystagmus with infantile onset (within first 6 months after birth). Eye movement recordings revealed the characteristic accelerating slow phase seen in IN (Fig. 4). Bidirectional jerk nystagmus was the most common type of nystagmus seen (Fig. 4 and Table 2). Other waveforms included: dual jerk nystagmus (F1:II-2), pseudopendular with foveating saccades (F2:II-1) and pendular with foveating saccades (F1:II-1, F6:II-2 and F7:II-3). Periodic alternating nystagmus (PAN) was identified in F8:II-1 (Fig. 4). The PAN cycle had a periodicity of 190 s. Nystagmus

frequency ranged between 2.0 and 4.7 Hz with a mean of 3.6 Hz. Nystagmus amplitude ranged between 3.7 and 6.7° with a mean of 4.7°. Plots of nystagmus amplitude and frequency are shown in Figure 4.

Foveal hypoplasia

On morphological assessment, none of the patients with SLC38A8 mutations had a foveal pit or photoreceptor OS lengthening. The only OCT feature of foveal specialization observed was ONL widening (grade 3 FH). Thus, all affected patients had high grades of FH (either grade 3 or 4) (Fig. 5). The foveal retina was significantly thicker in the SLC38A8 group (mean \pm SD: 322 \pm 23.3 µm) compared with the control group (mean \pm SD: 223 \pm 14.8 µm; P = 3.42 \times 10⁻¹³) (Fig. 5). The retinal layers RNFL, GCL, IPL and INL and OPL were significantly thicker in patients with SLC38A8 mutations compared with controls (P < 0.0001, Fig. 5). The ONL and OS were significantly thinner in patients with SLC38A8 mutations compared with controls (P < 0.0001, Fig. 5). There was no significant difference in IS thickness (P = 0.11).

In the parafoveal region, we find a nasotemporal asymmetry in thickness measurements between patients with SLC38A8 mutations and controls. No significant difference was seen in total RT in the nasal parafovea (at both 1 and 2 mm away from the fovea), however, in the temporal parafovea (at both 1 and 2 mm), the SLC38A8 group had significantly reduced RT compared with controls (P < 0.0001). This was attributed to a significantly thinner GCL, IPL, INL, OPL, ONL and IS compared with controls (Fig. 5). Although differences in RNFL were noted at 1 mm both nasally and temporally, no significant (P > 0.05) differences were noted at 2 mm away from the fovea.

Ultra-widefield imaging revealed the concentric macular ring (CMR) sign (Fig. 6) in four patients that had the imaging. Corresponding OCT scan showed the alternating hypo- and

:												;	2	:		
Pedigree ID	Pedigree Patient ID ID	Initial clinical diagnosis	Genetic diagnosis	Sex	Age (years)	Ethnicity	Refraction	ction	BCVA	Aª	Anterior Segment	Strabismus	Nystagmus ^v	Ultra-wide field imaging	ocT ²	VEP
							RE	LE	RE	LE						
F1	F1:II-1	PAX6-related	SLC38A8	F	18	Korean	+2.00-3.00 Ax180	+2.00-3.00 Ax180	0.52	0.70	Normal	No	PFS	N/A	Grade 3	Chiasmal
F1	F1:II-2	phenotype PAX6-related	SLC38A8	М	15.8	Korean	-0.25 -3.00 Ax180	-0.50 -4.00 Ax180	0.70	0.52	Normal	Exotropia	DJ	N/A	Grade 3	misrouting Chiasmal
F2	F2:II-1	phenotype PAX6-related	SLC38A8	М	10	Korean	+2.75-3.50 Ax180	+3.25-2.75 Ax15	0.30	0.52	Normal	No	PPFS	N/A	Grade 3	misrouting Chiasmal
F3	F3:II-1	phenotype Ocular albinism	SLC38A8	W	0.6	Korean	+2.00-3.00 Ax180	+2.00-4.00 Ax180	CSM	CSM	Normal	No	BDJ	N/A	N/A	misrouting Chiasmal
F4	F4:II-1	Idiopathic infantile	SLC38A8	М	9	Korean	+3.25-2.00 Ax180	+2.75-2.50 Ax180	0.40	0.40	Normal	No	BDJ	CMR	Grade 3	misrouting Chiasmal
FS	F5:II-1	nystagmus PAX6-related	SLC38A8	ц	14	Korean	+4.50-4.00 Ax170	+5.00-3.00 Ax180	0.30	0.52	Normal	No	BDJ	N/A	Grade 3	misrouting NA
FS	F5:II-2	phenotype PAX6-related	SLC38A8	М	12	Korean	+1.75-3.50 Ax180	+2.00-3.50 Ax180	0.30	0.52	Normal	Esotropia	BDJ	N/A	Grade 3	NA
F6	F6:II-2	phenotype PAX6-related	SLC38A8	M	27	Korean	+2.00-2.00 Ax180	+3.25-2.50 Ax10	0.52	0.40	Normal	Exotropia	PFS	CMR	Grade 3	Chiasmal
F7	F7:II-3	phenotype ?FHONDA	SLC38A8	щ	13	Turkish	+1.00-2.00 Ax180	+1.00-2.00 Ax180	0.78	0.64	Normal	Esotropia	PFS	N/A	Grade 3	misrouting Chiasmal
F8	F8:II-1	Ocular albinism	SLC38A8	Я	28	Caucasian	+3.75-4.50 Ax180	+4.00-4.00 Ax180	0.60	0.60	UIT	Esotropia	PAN	N/A	Grade 4	misrouting Chiasmal
F9	F9:II-1	Albinism	SLC38A8	ц	36	Caucasian	+1.25-1.25 Ax160	+1.00-1.00 Ax180	0.64	0.60	TID	Exotropia	BDJ	N/A	Grade 4	misrouting Chiasmal
																misrouting
^a BCVA ré ^b All nyst. ^c Structur	^a BCVA reported in logMAR. ^b All nystagmus was horizo [.] ^c Structural grading was bas	^a BCVA reported in logMAR. ^b All nystagmus was horizontal and conjugate with accelerating slow phases. ^c Structural grading was based on the scheme previously described: Thomas	ate with acc ne previous	elerating ly descri	g slow phi bed: Tho	ases. nas M.G., Kun	nar A., Mohammad S	M.G., Kumar A., Mohammad S. et al. Structural grading of foveal hypoplasia using spectral-domain optical coherence tomography a predictor of visual	ding of for	veal hypo	plasia usin	g spectral-dom	ain optical coh	erence tomogra	phy a predic	tor of visual

Table 2. Clinical characteristics of natients with SLC38A8 mutations

succuda grading was based on the scheme previously described. Finding M.V., Nutlatillad S. et al. Succuda grading of roveal hypophasia band spectral-contence contence winding a predictor of visual acuity? Opth Bandles (R = night eye; IE = left eye; BCVA = best corrected visual acuity; CSM = central steady and maintained; OCT = optical coherence tomography; VEP = visual evoked potentials; TID = trans-illumination defects of iris; BDJ = Bidirectional jerk; PPS = pseudopendular with foveating saccades; PFS = pendular with foveating nystagmus; NA = not available; CAR = central steady and maintained; OCT = optical coherence tomography; VEP = visual evoked potentials; TID = trans-illumination defects of iris; BDJ = Bidirectional jerk; PPS = pseudopendular with foveating saccades; PFS = pendular with foveating nystagmus; NA = not available; CAR = concentric macular ring sign present.

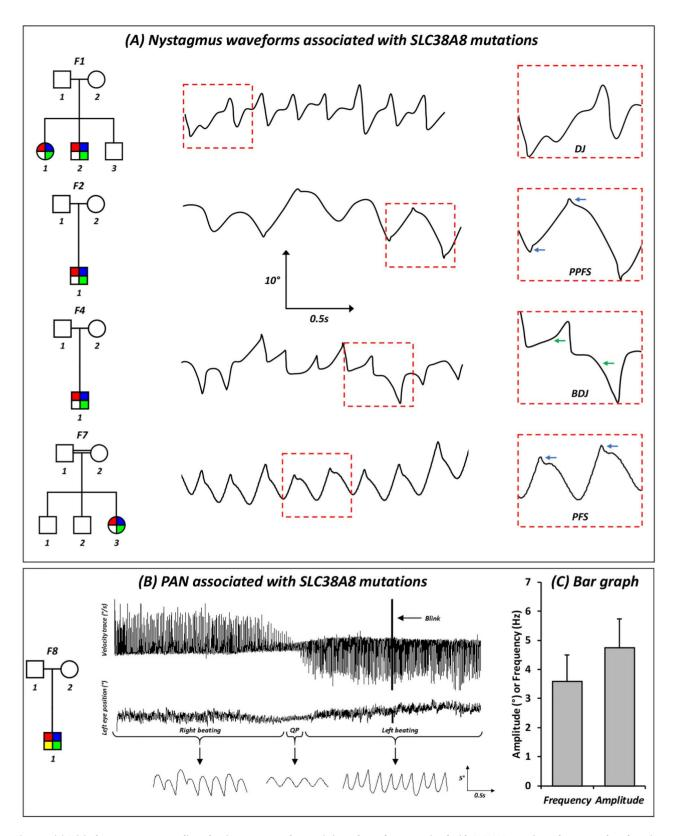

Figure 4. (A) Original eye movement recordings showing nystagmus characteristics and waveforms associated with SLC38A8 mutations. Blue arrows show foveating saccades and green arrow show accelerating slow phase, a characteristic of infantile nystagmus. (B) PAN associated with a SLC38A8 mutation in F8:II-1. Top panel shows the horizontal velocity trace (in degrees per second). The middle and bottom panels show the horizontal eye position of the left eye (degrees) in a compressed view and magnified views, respectively. The magnified traces show the different parts of the PAN cycle, initially right beating nystagmus followed by a short quiet phase, which has pendular nystagmus and subsequently switching to left beating nystagmus. The switch in direction of the PAN cycle is also readily seen in the velocity trace. For all eye movement traces—a deflection of the trace upwards signifies movement of the eyes to the right and a deflection downwards represents movement of the eye to the left. Scales for the magnified view are shown in the bottom panel. (C) Bar graph illustrating the mean frequency (Hz) and amplitude (°) in patients with SLC38A8 mutations. The error bars indicate the standard deviation (SD). Abbreviations: DJ = dual jerk; PPFS = pseudopendular with foveating saccades; BDJ = bidirectional jerk; PFS = pendular with foveating saccades.

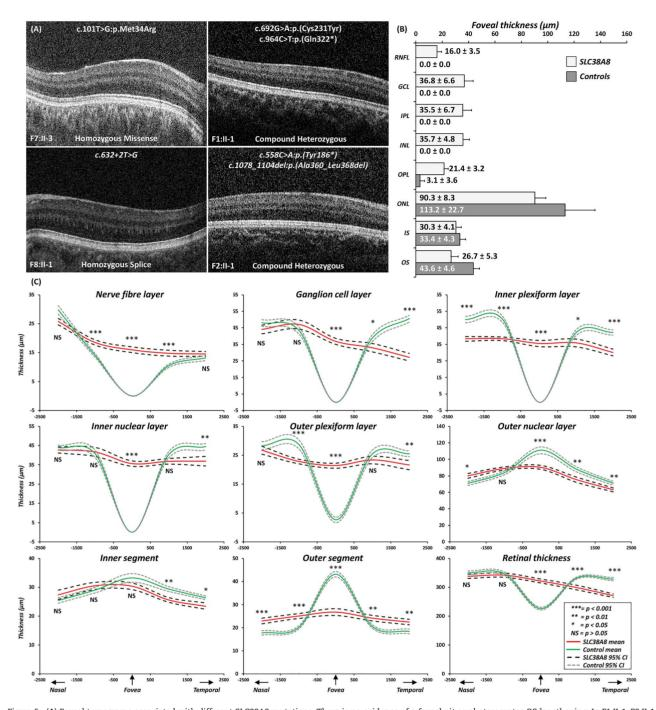

Figure 5. (A) Foveal tomograms associated with different SLC38A8 mutations. There is no evidence of a foveal pit or photoreceptor OS lengthening. In F1:II-1, F2:II-1 and F7:II-3, there some evidence of ONL widening, consistent with grade 3 foveal hypoplasia. In F8:II-1, there is no ONL widening which is characteristic of grade 4 foveal hypoplasia. (B) Bar graph showing the mean thickness for intra-retinal layers at the fovea for SLC38A8 patients and controls. The error bars indicate SD. (C) Mean thickness plots of each retinal layer with 95% confidence intervals for SLC38A8 patients (red) and controls (green). X-axis represents distance away from fovea in the nasal and temporal directions (in microns). For statistical comparisons thickness measurements were compared at the fovea, 1 and 2 mm from fovea in both the nasal and temporal directions. Levels of significance indicated alongside the relevant position (***=P < 0.001; **=P < 0.05; NS=not significant (P > 0.05)). Abbreviations: RNFL=retinal nerve fibre layer; GCL=ganglion cell layer; IPL=inner plexiform layer; INL=inner nuclear layer; OPL=outer plexiform layer; ONL=outer nuclear layer; IS=inner segment; OS=outer segment.

hyper-reflective vertical bands in the parafoveal Henle fibre layer (Fig. 6).

Discussion

In this study, we describe the detailed genetic and phenotypical characteristics in patients with SLC38A8 mutations. This is

the first study describing the nystagmus characteristics and comprehensive retinal abnormalities in patients with SLC38A8 mutations. Due to the rarity of this disorder, previous studies have been limited to case reports (5) or series (4,6,7) with partial phenotypic data. Thus, it has not been possible to systematically investigate the phenotypical characteristics associated with SLC38A8 mutations. Over the last 7 years since the

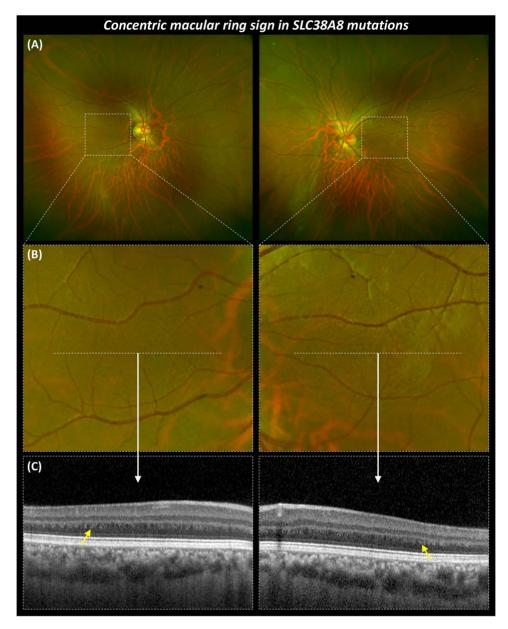

Figure 6. Multimodal imaging highlighting the CMR sign in SLC38A8 mutations. (A) Ultra-widefield fundus imaging from the right and left eyes of F6:II-2. (B) Magnified (5x) images show concentric rings surrounding expected location of fovea. (C) OCT scans showing foveal hypoplasia and highlighting (yellow arrow) the alternating hypo- and hyper-reflective vertical bands in the parafoveal Henle fibre layer.

identification of SLC38A8 mutations causing FHONDA (3), a total of 17 SLC38A8 mutations have been described. We describe a further 16 SLC38A8 mutations and thus expand the genotypic spectrum including splice mutations associated with this disorder. Moreover, we describe for the first-time patients from Korean descent with SLC38A8 mutations. Taking together the mutations, we describe in this study with those reported in the literature, we find that the sixth transmembrane domain in SLC38A8 is most frequently affected from missense mutations. We show that this is a highly conserved region of the SLC38A8 protein (Supplementary Material, Fig. S1), suggesting that the residues within this domain are critical to the normal functioning of the protein. Using three-dimensional (3D) modelling, we also predict that this domain is an alpha-helix residing within the core of this putative sodium-coupled neutral amino acid transporter.

Diagnosing FHONDA is challenging. This is partly due to its rarity and secondly our knowledge of the phenotypic spectrum is limited. In the original descriptions of FHONDA, ASD features as a prominent part of the phenotype (2). However, subsequent reports (4,5,6,7) and certainly in our cohort of patients, we did not identify any cases of ASD. It was previously hypothesized that ASD is only seen in severe cases of FHONDA associated with deletions (5). However, in our cohort, we had five families (F2, F3, F6, F8 and F9) with predicted truncating mutations with no ASD. Thus, ASD likely represents a minor association with this disorder exhibiting variable expressivity. Among Jewish ethnicities a founder mutation (c.95 T > G; p.(Ile32Ser)) has been described (4,7), of the nine affected individuals (from five families described by Weiner et al. (7) and one family described by Perez et al. (4)) only one (11%) had mild posterior embryotoxon (7). Considering that the normal prevalence of posterior embryotoxon is 6.8% in the general population and 22.5% in the younger age groups (8), this could also be a phenocopy. In one of our patients (F8:II-1) (1/11), we identified mild iris TID. However, careful examination of all variants in our nystagmus panel revealed a homozygous TYR variant (c.1205G > A; p.(Arg402Gln)), which could explain the TID. Subtle TID can also been seen in carriers of albinism. Similarly, in F5:II-1 and F5:II-2, we also identified an FRMD7 variant (c.875 T > C:p.(Leu292Pro)) (see Table 1), which has previously been reported (9). Thus both these mutations could also be contributory to the phenotype and may represent dual diagnoses. However, there have been no cases of grade 3 or 4 FH reported with FRMD7 mutations (10). Consistently in all affected patients with SLC38A8 mutations, we observe: (1) high grade FH (grade 3 or 4), (2) IN and (3) chiasmal misrouting detected on VEP. The median VA of our patients with SLC38A8 mutations was 0.52 logMAR. This is similar to the median VA seen in albinism (0.50 logMAR) (1). In PAX6 mutations, the median VA ranges between 0.48 and 1.52 logMAR depending on the type of mutation (33). In addition to FH, PAX6 mutations can be associated with keratopathy, cataracts, glaucoma and optic nerve hypoplasia thus resulting in much more reduced vision compared with SLC38A8 mutations and albinism (11). In our cohort of patients with FH and IN, SLC38A8 mutations only accounted for 1% (3 families/300 unrelated patients) and 2.8% (6 families/211 unrelated patients) in a UK and a Korean tertiary paediatric ophthalmology department respectively. In a large French cohort of suspected cases of albinism, SLC38A8 mutations were identified in 0.4% (4/990) cases (6). This raises the possibility that SLC38A8 mutations may have a higher disease burden in Korea. This could be related to the high allele frequency of c.995dupG variant in Korean and Japanese populations (0.0026 in gnomAD Korean population and 0.0015 in 4.7 K ToMMo Japanese). Based on our initial clinical examination, most common provisional diagnoses were PAX6-related phenotype and ocular albinism. This was due to the significant phenotypic overlap between these disorders. Typically, PAX6 mutations are associated with aniridia, however, recent studies have reported cases with milder phenotypes with minimal to no iris abnormalities (12,13). Thus from the initial clinical examination (prior to VEP testing), in the absence of ocular or cutaneous hypopigmentation, PAX6-related phenotype could be considered a differential diagnosis. However, once chiasmal misrouting is established on VEP testing, only albinism and SLC38A8 mutations are considered as differentials. Though hypopigmentation (ocular and/or cutaneous) is a characteristic of albinism, significant phenotypic heterogeneity is associated with albinism (1), thus making the diagnosis more challenging. We have devised a diagnostic algorithm, which can be helpful in prioritizing differential diagnoses and investigations (Fig. 7). The advent of targeted re-sequencing IN panels (14,15) can potentially obviate the need for the battery of tests these patients often undergo (14). However, the main disadvantages of next generation sequencing (NGS) are the lag time to obtaining results and, in some instances, determining pathogenicity of variants. Nevertheless, NGS can be a valuable frontline diagnostic tool as demonstrated in this study where we revised our initial diagnosis in 10/11 cases, it also provides deeper insight into the phenotypes seen (as demonstrated for example with patient F8:II-1) and opportunities for genetic counselling.

We describe for the first time the nystagmus characteristics seen in patients with SLC38A8 mutations. Similar to other forms of IN (16), the nystagmus is horizontal conjugate with the characteristic increasing slow phase velocity. Kumar et al. showed that albinism had a higher proportion of jerk waveforms in comparison with FRMD7-related IN (17). In most patients with SLC38A8 mutations, we observe a jerk nystagmus. However, we also describe pendular nystagmus with foveating saccades in three patients (F1:II-1, F6:II-2 and F7:II-3). The periodicity and features of PAN we describe in F8:II-1 are similar to what has been documented with albinism and FRMD7 mutations (17,18,19). Previous work has shown that the frequency of nystagmus is significantly different between albinism (mean = 3.3 Hz) and FRMD7 mutations (mean = 4.3 Hz), in our study, we find that the mean frequency in the SLC38A8 group is 3.6 Hz. Thus, within the same range as other forms of IN. The shared characteristics between different forms of IN has been hypothesized to arise from failure of the smooth-pursuit damping circuitry to properly calibrate during early development (20,21). Recent work by Winkelman et al. show that congenital stationary night blindness (CSNB) in humans and a nyx mouse model (nob mice) have horizontal nystagmus with a frequency of 4–7 Hz, interestingly the ON direction-selective ganglion cells (GC) that project to the accessory optic system had electrical oscillations at the same frequency as the ocular oscillations. They propose the origin for these oscillations is presynaptic to GC and arise from AII amacrine cells (22). These cells generate intrinsic oscillations (23) that drive oscillatory firing of ON-and OFF-GCs in antiphase (24). Moreover, pharmacological modulation of the oscillatory frequency of these cells also results in modulation of the nystagmus frequency in nob mice (22). SLC38A8 is expressed within the plexiform layers in the retina (3), however, it is not known if it localizes to a specific retinal cell type. Further work is needed to understand whether the findings by Winkelman et al. (22) can be extended to other forms of IN including nystagmus associated with SLC38A8 mutations.

Most of our patients (10/11) had significant WTR astigmatism. This is an interesting observation we report and comparison with previous cases (Supplementary Material, Table S1), we find that all have significant WTR astigmatism. Taken together, this suggests that patients with *SLC38A8* mutations almost always have significant WTR astigmatism. Previous work on the distribution of refractive errors between idiopathic IN and albinism showed that albinism was more commonly associated with significant astigmatism (primarily WTR) when compared with idiopathic nystagmus (25). Furthermore, longitudinal data from IN syndrome (INS) show meridional emmetropization in children with INS and WTR astigmatism (26).

Using OCT, we have been able to quantify the degree of arrested retinal development in patients with SLC38A8 mutations for the first time. Interestingly, all the patients in our study had high grades of FH (either grade 3 or 4) (27). Reviewing literature, we are able to identify OCT scans available (n = 9 foveal scans) in a few of the SLC38A8 mutation reports (3,4,5,7). We graded the available scans and find that all patients had either grade 3 (n=6) or grade 4 FH (n=3) (3,4,5,7). Taken together this means that the retinal phenotype is more severe in SLC38A8 mutations suggestive of an earlier foveal developmental arrest, hence, we see no signs foveal pit formation or cone outer segment lengthening. In albinism, PAX6 mutations and other isolated cases we find a larger spectrum of FH (grades 1-4) (27). We also find that the foveal outer segment thickness reduced significantly in the SLC38A8 group, which morphologically is seen as a lack of OS lengthening and thus cone specialization. Previous work in albinism has shown that the OS length is a surrogate marker of peak foveal cone density (28). Thus, we hypothesize that the reduced OS length in SLC38A8 mutations likely represents a reduced foveal cone density. This is consistent

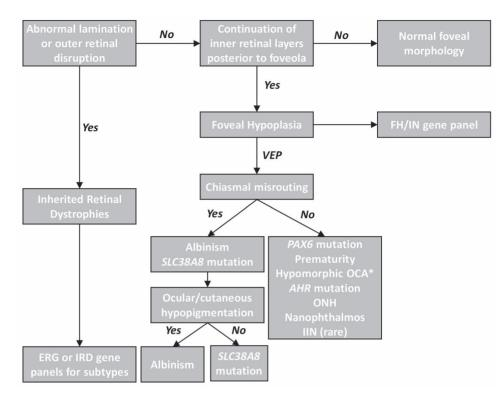

Figure 7. Clinical diagnostic algorithm for abnormal retinal development. The hallmark of typical foveal hypoplasia is continuation of inner retinal layers posterior to the foveola. Outer retinal changes or abnormal lamination suggests an inherited retinal dystrophy (IRD). Electroretinogram (ERG) or IRD gene panels can differentiate between the IRD subtypes. FH or IN gene panels can readily differentiate the genetic subtypes that can cause FH. In the absence of genetic panels, VEP is helpful in broadly differentiating the diagnoses based on chiasmal misrouting. In some cases of albinism* (hypomorphic mutations or carriers), normal VEP responses maybe present. ONH = optic nerve hypoplasia, IIN = idiopathic infantile nystagmus.

with SLC38A8 immunohistochemistry data, which show protein expression in plexiform and photoreceptor layers (3). In the parafovea, we report nasotemporal asymmetry of total retinal thickness with the temporal parafovea significantly thinner in the SLC38A8 group compared with controls. This is due to the asymmetrical developmental sequence within the retina, the temporal (temporal to incipient fovea) and peripheral retina are slower to develop and differentiate compared with the central retina (29). As the fovea pit forms, there is centrifugal displacement of the inner retinal layers (27,30), however, this developmental event does not occur in SLC38A8 mutations. Further comparisons with other forms of FH are important to differentiate whether different mechanisms for arrested retinal development exist.

We also report for the first time that the CMR sign is present in SLC38A8 mutations. This sign was initially identified using infrared reflectance imaging and reported in FH associated with albinism and aniridia (31). Recently, it was also shown using ultra-wide field imaging and provided evidence to suggest that the concentric rings seen are due to alternating hypo- and hyperreflective vertical bands in the parafoveal Henle fibre layer. Moreover, the horizontal diameter of the largest outer ring significantly correlates to the FH grading and VA (32). The presence of CMR in another disorder (SLC38A8 mutations) associated with FH expands the spectrum of diseases associated with this sign.

In conclusion, we expand on the genotypic and phenotypic spectrum of SLC38A8 mutations. We describe for the first time the nystagmus characteristics and quantify the retinal abnormalities associated with this disorder. SLC38A8 mutations share similar nystagmus characteristics to other forms of IN suggesting a common pathophysiological mechanism. However, the degree of arrested retinal development is more severe and quantitative measurements show reduced thickness of the cone photoreceptor outer segments indicative of reduced foveal cone photoreceptor density.

Methods

Genotyping

As part of a large-scale genotyping project, patients with IN (n=511) were recruited at one centre in the UK (University Hospitals of Leicester) and two centres in Korea (Yonsei University College of Medicine and University of Ulsan College of Medicine) over a period of 5 years (2014–2019). Informed consent was obtained from all participants involved. The study was approved with a local ethics committee and all aspects of the study were conducted in accordance with the Tenets of the Declaration of Helsinki.

The details of our pilot genotyping project have been previously described (14,15). Briefly, this included extraction of genomic DNA from saliva samples (DNA Genotek OG-500 and OG-575 Oragene saliva kits (Ottawa, Ontario, Canada)) or peripheral blood and subsequently performing targeted NGS using our nystagmus gene capture panels or whole exome sequencing. Our nystagmus gene panels included all known nystagmus genes described in the literature (14,15). Our initial panels were revised to also include the recently identified nystagmus gene, AHR, mutations of which we have described to be causative of IN and FH (33). Our aim was to identify the prevalence of SLC38A8 mutations in our cohorts and describe the phenotypical characteristics.

Variant filtering and classification

The pathogenicity of missense variants was predicted using in silico prediction algorithms, including SIFT, PolyPhen2, FATHMM and CADD (34). Splice site analysis was performed using the MaxEntScan, NNSPLICE (Neural Network Splice Prediction), Human Splice Finder, GeneSplicer and SpliceFinder-like algorithms implemented in the Alamut Visual software (Interactive Biosoftware, Rouen, France). Segregation analysis was performed in all families except F5 (father (F5:I-1) was not available for genetic testing). The interpretation of variants followed the five-tier classification system recommended by the ACMG and Genomics and the Association for Molecular Pathology (Table 1) (35). The exact 3D structure of SLC38A8 protein is unknown, thus we used I-TASSER v5.1 (36,37) deployed within our highperformance computing cluster, ALICE to predict the SLC38A8 protein 3D structure and map the amino acid substitutions from missense mutations. I-TASSER is considered one of the best protein structure prediction algorithms, which uses metathreading and ab initio modelling methods to match fragments of the protein sequence onto the 3D structure of other solved proteins deposited in the protein data bank (PDB: https://www. rcsb.org/) (36,37). Subsequently, we also modelled the missense mutations using STRUM (15) predicting stability changes ($\Delta \Delta G$) of SLC38A8 missense mutations. Where the Gibbs free energy gap difference $(\Delta \Delta G = \Delta G_m - \Delta G_w)$ between the mutant (ΔG_m) and wild type (ΔG_w) protein is a measure of how the mutation affects protein stability. A $\triangle \triangle G$ below zero means that the mutation causes destabilization; otherwise, it induces stabilization (38).

Phenotyping

All subjects underwent detailed ophthalmic examination and investigations to determine the phenotypical characteristics. This included a full orthoptic assessment, anterior segment slit lamp examination to identify TID of the iris and ASD. Fundoscopy and optical coherence tomography (OCT) was performed to identify FH. OCT was performed using either Envisu C2300 (Leica Microsystems, Wetzlar, Germany) or Heidelberg Spectralis (Heidelberg Engineering, Heidelberg, Germany). A 3D horizontal raster scan protocol (AxB scans: 600 x 80; scan window 12 x 8 mm), centred at the macula (39,40). The central foveal B-scan was selected based on the scan with the deepest foveal pit. In the absence of a foveal, pit features of cone photoreceptor specialization were used (27,41). Conversion factors for both lateral (0.989) and axial (0.975) measurements were applied to Spectralis tomograms to allow translation of quantitative data across our OCT platforms (42). The retinal layers were segmented using a semi-automated ImageJ macro as described (39,40). Retinal thickness measurements obtained were: nerve fibre layer (NFL), GC layer (GCL), inner plexiform layer (IPL), inner nuclear layer (INL), outer plexiform layer (OPL), outer nuclear layer (ONL), inner segment (IS), outer segment (OS) and total retinal thickness (RT). For purposes of statistical comparisons, measurements were extracted from five positions: foveal centre, 1 and 2 mm away from the fovea in the nasal and temporal directions. We have previously shown good reliability and reproducibility of retinal thickness measurements from patients with nystagmus (43). Control data (age and gender matched) (n = 18; 12 male, 6 female, mean age \pm SD 14.9 \pm 7.1) were obtained from the Leicester OCT normative dataset. The control group had no known eye pathology, systemic disease or previous intraocular surgery. There was no history of prematurity in both the SLC38A8 and control group. OCT

images were graded using the Foveal Hypoplasia Grading Scale (27) with Grade 1 subdivided into 1a and 1b as per Wilk et al. (44). This has prognostic value in preverbal children with nystagmus (45). VEP (ISCEV standards) were used to assess misrouting of retinal GC axons at the optic chiasm. All patients except F5:II-1 and F5:II-2 (Table 2) underwent VEP recordings as per ISCEV standards (46). Patients had a multichannel VEP with either a pattern onset/offset stimulus (F7:II-3, F8:II-1 and F9:II-1) or a flash stimulus (F1-F4 and F6, see Table 2). Eye movement recordings were obtained using an infra-red video pupil tracker (Eyelink II, SR Research, Osgoode, Canada and SLMED, Seoul, Korea). Nystagmus waveform at primary position was classified into 12 categories (Dell'Osso and Daroff Classification) (47). An extended fixation task was utilized for detection of PAN as described (19). To assess whether the CMR sign (31,32,48) is present in patients with SLC38A8 mutations and FH, we obtained ultra-widefield fundus images (Optos PLC, Dunfermline, UK) in four eyes of two patients with SLC38A8 mutations.

Statistical analyses

Statistical analysis was performed using IBM SPSS Statistics software (version 24, IBM Corp.). A generalized linear mixed model was used to determine significant differences in retinal layer thickness measurements between patients and controls. Within the model, eye (left vs right) was assigned as a repeated measure, fixed factor was the diagnosis (patients vs controls) and random factors included age, gender, ethnicity and refraction. Bonferroni correction was applied for multiple testing. P < 0.05 was considered statistically significant.

Supplementary Material

Supplementary Material is available at HMG online.

Acknowledgements

This research used the ALICE High Performance Computing Facility at the University of Leicester.

Conflict of Interest statement. No conflicting relationship exists for any author.

Funding

This work was supported by Ulverscroft Foundation, Fight for Sight (grant ref: 5009/5010 and 24NN181), the Medical Research Council (MRC), London, UK (grant number: MR/J004189/1, MRC/N004566/1 and MC_PC_17171), a fund (#2018-ER6902-00) from the Research of Korea Centers for Disease Control and Prevention and a grant (No. 2019IL0366) from the Asan Institute for Life Sciences, Asan Medical Center, Seoul, Korea. B.D. is supported by the National Institute of Health Research (NIHR) (ACF-2019-11-003). M.G.T. is supported by the NIHR (CL-2017-11-003).

References

- Kruijt, C.C., de Wit, G.C., Bergen, A.A., Florijn, R.J., Schalij-Delfos, N.E. and van Genderen, M.M. (2018) The phenotypic spectrum of albinism. Ophthalmology, **125**, 1953–1960.
- Al-Araimi, M., Pal, B., Poulter, J.A., van Genderen, M.M., Carr, I., Cudrnak, T., Brown, L., Sheridan, E., Mohamed, M.D.,

Bradbury, J. et al. (2013) A new recessively inherited disorder composed of foveal hypoplasia, optic nerve decussation defects and anterior segment dysgenesis maps to chromosome 16q23.3-24.1. Mol. Vis., **19**, 2165–2172.

- 3. Poulter, J.A., Al-Araimi, M., Conte, I., van Genderen, M.M., Sheridan, E., Carr, I.M., Parry, D.A., Shires, M., Carrella, S., Bradbury, J. et al. (2013) Recessive mutations in SLC38A8 cause foveal hypoplasia and optic nerve misrouting without albinism. Am. J. Hum. Genet., **93**, 1143–1150.
- Perez, Y., Gradstein, L., Flusser, H., Markus, B., Cohen, I., Langer, Y., Marcus, M., Lifshitz, T., Kadir, R. and Birk, O.S. (2014) Isolated foveal hypoplasia with secondary nystagmus and low vision is associated with a homozygous SLC38A8 mutation. *Eur. J. Hum. Genet.*, 22, 703–706.
- Toral, M.A., Velez, G., Boudreault, K., Schaefer, K.A., Xu, Y., Saffra, N., Bassuk, A.G., Tsang, S.H. and Mahajan, V.B. (2017) Structural modeling of a novel SLC38A8 mutation that causes foveal hypoplasia. *Mol. Genet. Genomic Med.*, 5, 202–209.
- Lasseaux, E., Plaisant, C., Michaud, V., Pennamen, P., Trimouille, A., Gaston, L., Monferme, S., Lacombe, D., Rooryck, C., Morice-Picard, F. and Arveiler, B. (2018) Molecular characterization of a series of 990 index patients with albinism. *Pigment Cell. Melanoma Res.*, **31**, 466–474.
- Weiner, C., Hecht, I., Rotenstreich, Y., Guttman, S., Or, L., Morad, Y., Shapira, G., Shomron, N. and Pras, E. (2020) The pathogenicity of SLC38A8 in five families with foveal hypoplasia and congenital nystagmus. *Exp. Eye Res.*, **193**, 107958.
- Rennie, C.A., Chowdhury, S., Khan, J., Rajan, F., Jordan, K., Lamb, R.J. and Vivian, A.J. (2005) The prevalence and associated features of posterior embryotoxon in the general ophthalmic clinic. *Eye* (Lond.), **19**, 396–399.
- Choi, J.H., Jung, J.H., Oh, E.H., Shin, J.H., Kim, H.S., Seo, J.H., Choi, S.Y., Kim, M.J., Choi, H.Y., Lee, C. and Choi, K.-D. (2018) Genotype and phenotype spectrum of FRMD7-associated infantile nystagmus syndrome. *Invest. Ophthalmol. Vis. Sci.*, 59, 3181–3188.
- Thomas, M.G., Crosier, M., Lindsay, S., Kumar, A., Araki, M., Leroy, B.P., McLean, R.J., Sheth, V., Maconachie, G., Thomas, S. et al. (2014) Abnormal retinal development associated with FRMD7 mutations. *Hum. Mol. Genet.*, 23, 4086–4093.
- Hingorani, M., Williamson, K.A., Moore, A.T. and van Heyningen, V. (2009) Detailed ophthalmologic evaluation of 43 individuals with PAX6 mutations. *Invest. Ophthalmol. Vis. Sci.*, 50, 2581–2590.
- Thomas, S., Thomas, M.G., Andrews, C., Chan, W.M., Proudlock, F.A., McLean, R.J., Pradeep, A., Engle, E.C. and Gottlob, I. (2014) Autosomal-dominant nystagmus, foveal hypoplasia and presenile cataract associated with a novel PAX6 mutation. *Eur. J. Hum. Genet.*, 22, 344–349.
- Yahalom, C., Blumenfeld, A., Hendler, K., Wussuki-Lior, O., Macarov, M., Shohat, M. and Khateb, S. (2018) Mild aniridia phenotype: an under-recognized diagnosis of a severe inherited ocular disease. *Graefes Arch. Clin. Exp. Ophthalmol.*, 256, 2157–2164.
- Thomas, M.G., Maconachie, G., Sheth, V., McLean, R.J. and Gottlob, I. (2017) Development and clinical utility of a novel diagnostic nystagmus gene panel using targeted nextgeneration sequencing. *Eur. J. Hum. Genet.*, 25, 725–734.
- 15. Rim, J.H., Lee, S.T., Gee, H.Y., Lee, B.J., Choi, J.R., Park, H.W., Han, S.H. and Han, J. (2017) Accuracy of next-generation

sequencing for molecular diagnosis in patients with infantile nystagmus syndrome. JAMA Ophthalmol., **135**, 1376–1385.

- Hertle, R.W., Bedell, H.E., Dell'Osso, L.F., Leigh, R.J., Avallone, J., Birch, E.E., Cotter, S., Demer, J.L., Good, W.V., Garnet, D.B. et al. (2001) A classification of eye movement abnormalities and strabismus (CEMAS). pp. 1–56
- Kumar, A., Gottlob, I., Mclean, R.J., Thomas, S., Thomas, M.G. and Proudlock, F.A. (2011) Clinical and oculomotor characteristics of albinism compared to FRMD7 associated infantile nystagmus. *Invest. Ophthalmol. Vis. Sci.*, 52, 2306–2313.
- Abadi, R.V. and Pascal, E. (1994) Periodic alternating nystagmus in humans with albinism. Invest. Ophthalmol. Vis. Sci., 35, 4080–4086.
- Thomas, M.G., Crosier, M., Lindsay, S., Kumar, A., Thomas, S., Araki, M., Talbot, C.J., McLean, R.J., Surendran, M., Taylor, K. et al. (2011) The clinical and molecular genetic features of idiopathic infantile periodic alternating nystagmus. *Brain*, 134, 892–902.
- 20. Jacobs, J.B. and Dell'Osso, L.F. (2004) Congenital nystagmus: hypotheses for its genesis and complex waveforms within a behavioral ocular motor system model. J. Vis., **4**, 604–625.
- Brodsky, M.C. and Dell'Osso, L.F. (2014) A unifying neurologic mechanism for infantile nystagmus. JAMA Ophthalmol., 132, 761–768.
- Winkelman, B.H.J., Howlett, M.H.C., Holzel, M.B., Joling, C., Fransen, K.H., Pangeni, G., Kamermans, S., Sakuta, H., Noda, M., Simonsz, H.J. *et al.* (2019) Nystagmus in patients with congenital stationary night blindness (CSNB) originates from synchronously firing retinal ganglion cells. *PLoS Biol.*, **17**, e3000174.
- Choi, H., Zhang, L., Cembrowski, M.S., Sabottke, C.F., Markowitz, A.L., Butts, D.A., Kath, W.L., Singer, J.H. and Riecke, H. (2014) Intrinsic bursting of AII amacrine cells underlies oscillations in the rd1 mouse retina. J. Neurophysiol., 112, 1491–1504.
- Margolis, D.J., Gartland, A.J., Singer, J.H. and Detwiler, P.B. (2014) Network oscillations drive correlated spiking of ON and OFF ganglion cells in the rd1 mouse model of retinal degeneration. PLoS One, 9, e86253.
- Sampath, V. and Bedell, H.E. (2002) Distribution of refractive errors in albinos and persons with idiopathic congenital nystagmus. Optom. Vis. Sci., 79, 292–299.
- Wang, J., Wyatt, L.M., Felius, J., Stager, D.R., Stager, D.R.S., Birch, E.E. and Bedell, H.E. (2010) Onset and progression of with-the-rule astigmatism in children with infantile nystagmus syndrome. *Invest. Ophthalmol. Vis. Sci.*, 51, 594–601.
- Thomas, M.G., Kumar, A., Mohammad, S., Proudlock, F.A., Engle, E.C., Andrews, C., Chan, W.M., Thomas, S. and Gottlob, I. (2011) Structural grading of foveal hypoplasia using spectral-domain optical coherence tomography a predictor of visual acuity? Ophthalmology, **118**, 1653–1660.
- Wilk, M.A., Wilk, B.M., Langlo, C.S., Cooper, R.F. and Carroll, J. (2017) Evaluating outer segment length as a surrogate measure of peak foveal cone density. Vis. Res., 130, 57–66.
- 29. Hendrickson, A. (2016) Development of retinal layers in prenatal human retina. Am J. Ophthalmol., **161**, 29–35.e1.
- Hendrickson, A.E. and Yuodelis, C. (1984) The morphological development of the human fovea. Ophthalmology, 91, 603–612.
- Cornish, K.S., Reddy, A.R. and McBain, V.A. (2014) Concentric macular rings sign in patients with foveal hypoplasia. JAMA Ophthalmol., 132, 1084–1088.

- Ramtohul, P., Comet, A. and Denis, D. (2020) Multimodal imaging correlation of the concentric macular rings sign in foveal hypoplasia. Ophthalmol Retina (Article in Press). https://doi.org/10.1016/j.oret.2020.03.022.
- 33. Mayer, A.K., Mahajnah, M., Thomas, M.G., Cohen, Y., Habib, A., Schulze, M., Maconachie, G.D.E., AlMoallem, B., De Baere, E., Lorenz, B. et al. (2019) Homozygous stop mutation in AHR causes autosomal recessive foveal hypoplasia and infantile nystagmus. Brain, 142, 1528–1534.
- 34. Kircher, M., Witten, D.M., Jain, P., O'Roak, B.J., Cooper, G.M. and Shendure, J. (2014) A general framework for estimating the relative pathogenicity of human genetic variants. Nat. Genet., 46, 310–315.
- 35. Richards, S., Aziz, N., Bale, S., Bick, D., Das, S., Gastier-Foster, J., Grody, W.W., Hegde, M., Lyon, E., Spector, E. et al. (2015) Standards and guidelines for the interpretation of sequence variants: a joint consensus recommendation of the American college of medical genetics and genomics and the association for molecular pathology. *Gen. Med.*, 17, 405–424.
- Roy, A., Kucukural, A. and Zhang, Y. (2010) I-TASSER: a unified platform for automated protein structure and function prediction. Nat. Protoc., 5, 725–738.
- Yang, J. and Zhang, Y. (2015) I-TASSER server: new development for protein structure and function predictions. Nucleic Acids Res., 43, 174.
- Quan, L., Lv, Q. and Zhang, Y. (2016) STRUM: structure-based prediction of protein stability changes upon single-point mutation. Bioinformatics, 32, 2936–2946.
- Pilat, A., Sibley, D., McLean, R.J., Proudlock, F.A. and Gottlob, I. (2015) High-resolution imaging of the optic nerve and retina in optic nerve hypoplasia. *Ophthalmology*, **122**, 1330–1339.
- 40. Papageorgiou, E., Pilat, A., Proudlock, F., Lee, H., Purohit, R., Sheth, V., Vasudevan, P. and Gottlob, I. (2018) Retinal and

optic nerve changes in microcephaly: an optical coherence tomography study. *Neurology*, **91**, e571–e585.

- Mohammad, S., Gottlob, I., Kumar, A., Thomas, M., Degg, C., Sheth, V. and Proudlock, F.A. (2011) The functional significance of foveal abnormalities in albinism measured using spectral-domain optical coherence tomography. *Ophthalmol*ogy, **118**, 1645–1652.
- 42. Folgar, F.A., Yuan, E.L., Farsiu, S. and Toth, C.A. (2014) Lateral and axial measurement differences between spectraldomain optical coherence tomography systems. *J. Biomed. Opt.*, **19**, 16014.
- Thomas, M.G., Kumar, A., Thompson, J.R., Proudlock, F.A., Straatman, K. and Gottlob, I. (2013) Is high-resolution spectral domain optical coherence tomography reliable in nystagmus? Br. J. Ophthalmol., 97, 534–536.
- Wilk, M.A., McAllister, J.T., Cooper, R.F., Dubis, A.M., Patitucci, T.N., Summerfelt, P., Anderson, J.L., Stepien, K.E., Costakos, D.M., Connor, T.B. et al. (2014) Relationship between foveal cone specialization and pit morphology in albinism. *Invest. Ophthalmol. Vis. Sci.*, 55, 4186–4198.
- 45. Rufai, S.R., Thomas, M.G., Purohit, R., Bunce, C., Lee, H., Proudlock, F.A. and Gottlob, I. (2019) Can structural grading of foveal hypoplasia predict future vision in infantile nystagmus?: a longitudinal study. *Ophthalmology*, **127**(4), 492–500.
- Odom, J.V., Bach, M., Brigell, M., Holder, G.E., McCulloch, D.L., Mizota, A. and Tormene, A.P. (2016) ISCEV standard for clinical visual evoked potentials: (2016 update). Doc. Ophthalmol., 133, 1–9.
- Dell'Osso, L.F. and Daroff, R.B. (1975) Congenital nystagmus waveforms and foveation strategy. Doc. Ophthalmol., 39, 155–182.
- Ramtohul, P. and Denis, D. (2019) Concentric macular rings sign in Chediak-Higashi syndrome. Ophthalmology, 126, 1616.