



Since January 2020 Elsevier has created a COVID-19 resource centre with free information in English and Mandarin on the novel coronavirus COVID-19. The COVID-19 resource centre is hosted on Elsevier Connect, the company's public news and information website.

Elsevier hereby grants permission to make all its COVID-19-related research that is available on the COVID-19 resource centre - including this research content - immediately available in PubMed Central and other publicly funded repositories, such as the WHO COVID database with rights for unrestricted research re-use and analyses in any form or by any means with acknowledgement of the original source. These permissions are granted for free by Elsevier for as long as the COVID-19 resource centre remains active.

Research Article

Intensity of hypermetabolic axillary lymph nodes in oncologic patients in relation to timeline following COVID-19 vaccination

Ning Su^a, Christiane Wiefels^{a,b,c}, Ran Klein^{a,b,d}, Wanzhen Zeng^a and Farzad Abbaspour^{a,*}

Division of Nuclear Medicine, Department of Medicine, The Ottawa Hospital and University of Ottawa, 1053 Carling Ave, Ottawa, ON, K1Y 4E9, Canada

Division of Cardiology, Department of Medicine, University of Ottawa Heart Institute, Ottawa, Canada.

Federal Fluminense University, Niteroi, Rio de Janeiro, Brazil

Department of Systems and Computer Engineering, Carleton University, Ottawa, Canada

ABSTRACT

Purpose: First discovered in Wuhan, China in December 2019, severe acute respiratory syndrome coronavirus 2 (SARS-COV-2) is a highly contagious and deadly novel virus that quickly wreaked havoc throughout the world. As mass vaccination are now underway worldwide, clinicians have started to encounter a new clinical entity, COVID-19 vaccine-associated axillary lymphadenopathy. This presents a unique challenge to medical imagers, particularly in oncologic patients.

Methods: In this retrospective study, we assessed metabolic activity, size, and timeline of COVID-19 vaccine-associated axillary hypermetabolic lymph nodes in 202 oncologic patients post vaccination with 18-fluorodeoxyglucose positron emission tomography (18-FDG PET).

Results: When present, COVID-19 vaccine-associated hypermetabolic lymph nodes demonstrate a mean maximum standard uptake value (SUV_{max}) of 2.5 ± 0.3 , and more common in younger patients. The metabolic activity is the most intense in the first two weeks post vaccination and diminishes over time. By approximately 5-6 weeks, only about half of the patients demonstrated appreciable, low grade uptake compared to background.

Conclusion: Based on our preliminary results, we would recommend correlation with a history and time of vaccination and routine use of a pre-study patient questionnaire to guide interpretation to prevent

over-diagnosis of axillary nodal metastases and/or unnecessary work-up in oncologic patients.

RÉSUMÉ

Bute: Découvert pour la première fois à Wuhan, en Chine, en décembre 2019, le coronavirus 2 du syndrome respiratoire aigu sévère (SRAS-COV-2) est un nouveau virus très contagieux et mortel qui a rapidement fait des ravages dans le monde entier. Alors que la vaccination de masse est en cours dans le monde entier, les cliniciens ont commencé à rencontrer une nouvelle entité clinique, la lymphadénopathie axillaire associée au vaccin COVID-19. Cela représente un défi unique pour les imageurs médicaux, en particulier chez les patients oncologiques.

Méthodologie: Dans cette étude rétrospective, nous avons évalué l'activité métabolique, la taille et la chronologie des ganglions lymphatiques axillaires hypermétaboliques associés au vaccin COVID-19 chez 202 patients oncologiques après la vaccination, à l'aide de la tomographie par émission de positrons au 18-fluorodésoxyglucose. (TEP 18-FDG).

Résultats: Lorsqu'ils sont présents, les ganglions lymphatiques hypermétaboliques associés au vaccin COVID-19 présentent une valeur de captation standard maximale moyenne (SUV_{max}) de $2,5 \pm 0,3$, et sont plus fréquents chez les jeunes patients. L'activité métabolique est la plus intense dans les deux premières semaines suivant la vaccination

Funding: Not applicable.

Conflicts of interest/Competing interests: None.

Availability of data and material (data transparency): Full dataset available upon request for transparency.

Ethics approval: This is a retrospective single-center study, approved by the local Research Ethics Board.

Contributors: All authors contributed to the study conception and design. Material preparation, data collection and analysis were performed by Ning Su, Christiane Wiefels, Wanzhen Zeng and Farzad Abbaspour. The first draft of the manuscript was written by Ning Su and all authors commented on previous versions of the manuscript. All authors read and approved the final manuscript.

* Corresponding author.

E-mail address: fabbaspour@toh.ca (F. Abbaspour).

et diminue avec le temps. Au bout de 5 à 6 semaines environ, seule la moitié des patients présentait une captation appréciable et de faible intensité par rapport au bruit de fond.

Conclusion: Sur la base de nos résultats préliminaires, nous recommandons une corrélation avec les antécédents et le moment de la vac-

Keywords: FDG PET/CT; lymphadenopathy; COVID-19; coronavirus

Background

Functional imaging with 18-fluorodeoxyglucose positron emission tomography (18-FDG PET) has become an integral component of modern medical imaging, with increasing utility in and beyond oncology, especially when combined with conventional anatomical imaging modalities such as conventional transmission computed tomography (CT).

As our world enters a new phase of COVID-19 pandemic with mass vaccination, an ever-increasing number of people, especially people with chronic conditions (including oncologic patients), received, or are soon to receive COVID-19 vaccines. As of July 1, 2021, over 2.95 billion vaccine doses have been administered worldwide [1].

Health Canada has approved five COVID-19 vaccines for human use under emergency authorization. Over 25 million Canadians (65.9% of the population) have received at least one dose, and over 7.3 million Canadians, or 19.3% of the population are fully vaccinated, with over 38.2 million doses administered [2]. Among those five vaccines, two messenger RNA (mRNA) vaccines, Pfizer-BioNTech (tozinameran) and Moderna (mRNA-1273 SARS-CoV-2) and a viral vector vaccine made by Oxford–AstraZeneca saw particularly rapid nationwide deployment.

Vaccine-associated lymphadenopathy is a known clinical entity long before the current pandemic [3]. As COVID-19 vaccines are typically administered intramuscularly in the deltoid muscle, regional lymphadenopathy in the axilla has become an increasingly common clinical scenario, considering the sheer number of people who are either partially or fully vaccinated. This also presents a unique challenge to medical imagers, especially in patients with certain malignancy with a predilection to axillary nodal spread, such as breast cancer, lymphoma, and melanoma. Therefore, it is crucial for medical imagers to recognize this potential imaging pitfall as an incidental finding in oncologic settings, with consideration of the intensity of FDG uptake in relation to the timeline of COVID-19 vaccination, to prevent over-diagnosis.

Although there are multiple studies recognizing COVID-19 vaccine associated lymphadenopathy [4-7], to our knowledge, to date, there is no current detailed study addressing its timeline and the degree of metabolic activity. Locally, COVID-19 vaccine associated lymphadenopathy is a commonly encountered clinical scenario. Given Canada's unique situation currently, having one of the highest rates of vaccination worldwide

et l'utilisation systématique d'un questionnaire préalable au patient pour guider l'interprétation afin d'éviter un surdiagnostic des métastases ganglionnaires axillaires et/ou des examens inutiles chez les patients oncologiques.

especially with mRNA vaccines, we aim to conduct a retrospective chart review to address this gap in knowledge, and to help guide clinical management. The objective of the study was to assess timeline and degree of 18-FDG avidity axillary lymph node in patients post COVID-19 vaccination.

Methods

This is a retrospective single-center study, approved by the local Research Ethics Board.

Patients

All adult patients who underwent an 18-FDG PET/CT study from May 13th to July 8th, 2021, with a history of COVID-19 vaccination identified on patient pre-study questionnaire were also included in the study. Basic demographic information including age and sex, as well as prior oncologic history was recorded. In addition, the date of administration, type of COVID-19 vaccine, vaccination site, and number of COVID-19 vaccine doses received (first versus second), were recorded using the data provided from the patients' electronic medical records. Other basic demographic information including age, sex and type of malignancy was also recorded.

Exclusion criteria

Patients with unknown vaccination date or type, and patients who had vaccines not yet approved in Canada were excluded. The presence of extensive FDG-avid metastatic lymphadenopathy, or suspected FDG-avid axillary nodal metastatic disease were the two other criteria for exclusion.

Imaging protocol and analysis

Patient preparation and 18-FDG PET/CT image acquisition followed standard institutional protocol. After intravenous administration of 4.99 MBq per kilogram to a maximum of 444 MBq and an initial uptake phase of approximately 60 minutes, a low dose CT scan without IV contrast was acquired for attenuation correction and localization purposes. Subsequently, PET images were acquired on GE PET/CT Discovery 710 scanner and reconstructed using OSEM with 2 iterations, 24 subsets and corrections for time-of-flight, point-spread function, scatter, and attenuation. CT, PET, and fused images were reconstructed in the transaxial, coronal, and sagittal projections.

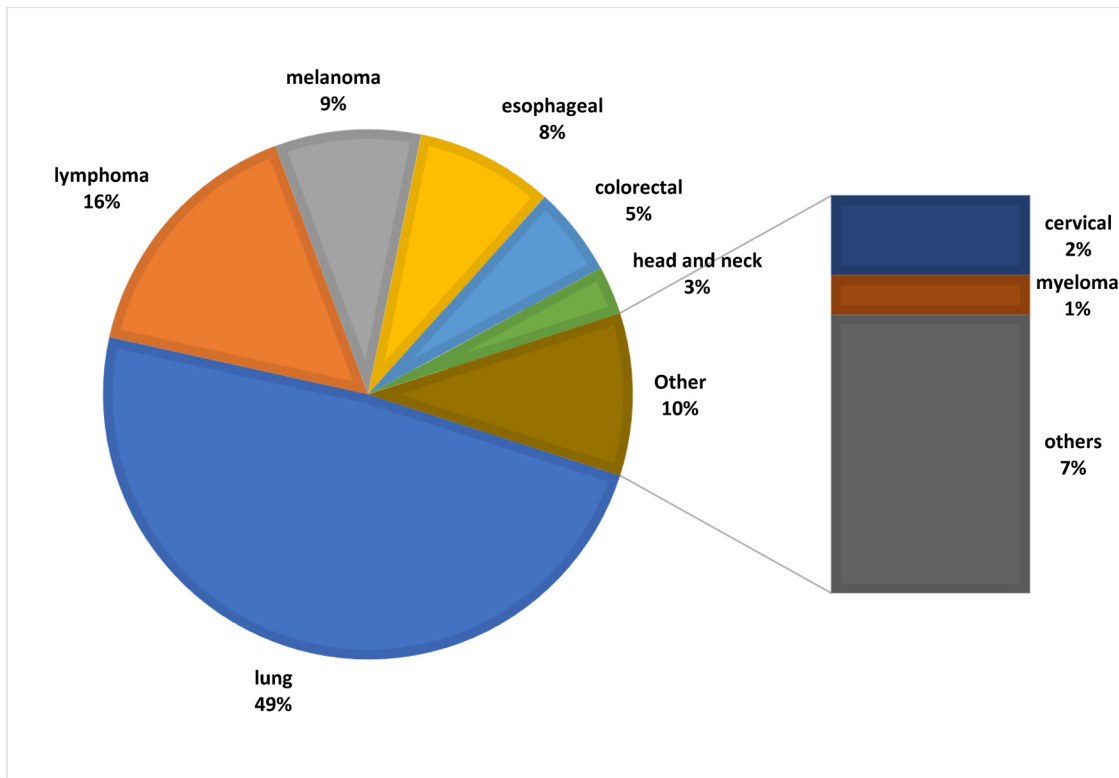

Fig. 1. Primary lung cancer, lymphoma, or esophageal cancer are the top three most common malignancy in the sample population (n=202 patients), followed by melanoma, colorectal cancer, cancer of the head and neck region, cervical cancer, and myeloma. Other, rarer malignancies encountered not presented in this chart include adrenocortical carcinoma, sarcoma, gastroenteropancreatic neuroendocrine neoplasms, germ cell tumors, and ovarian cancer, as well as malignancy of unknown origin.

For each patient, PET/CT images were re-evaluated on a HERMES workstation by one of the two board-certified Nuclear Medicine physicians, each with more than 5 years of experience. The most intense ipsilateral axillary lymph node against background was first identified visually, with its maximum standard uptake value (SUV_{max}) recorded. This lymph node was measured on the low dose transaxial CT images in the maximal short dimension and recorded in millimetres. Liver SUV_{max} was also measured as an internal reference. The patients were divided in two groups for comparison purposes: (1) ≥ 1 FDG avid lymph node and (2) absence of FDG avid lymph node. The avidity of the lymph nodes (SUV_{max}) was then correlated with the time post-injection (0 to 2, 3 to 4 and greater than 5 weeks). The effects of the different vaccines were also evaluated.

Statistical analysis was performed using IBM SPSS platform. Standard errors were reported in 95 percent confidence interval (CI) unless stated otherwise. Averages were compared using two-tailed student t-test. Ratios were compared using the two-proportions z-test. P-values less than 0.05 were considered statistically significant.

Results

In total, 202 patients, the mean age of 66.9 ± 1.9 and male to female ratio of 1:1.1, met the inclusion criteria. Lung cancer was the most encountered primary malignancy and ac-

counted for half of the patients, followed by lymphoma (16%), melanoma (9%) and esophageal carcinoma (8%) (Fig. 1).

The average number of days between the most recent dose of vaccine and PET/CT study was 31.0 ± 3.3 days (range 0-108 days). In terms of the vaccination status, 116 patients (57.4%) had received one dose of COVID-19 vaccine, and the rest (42.6%) had received two doses. Most of the patients, 194 out of 202, or 96.5%, received at least one dose of mRNA vaccine, either Pfizer-BioNTech (152) or Moderna (42). Three patients received their first dose of the Pfizer-BioNTech vaccine followed by a second dose of the Moderna vaccine. Five patients received at least one dose of the Oxford–AstraZeneca vaccine. No one in the sample population had received any of the other two vaccines currently approved in Canada (COVISHIELD Verity/Serum Institute of India (SII) (COVISHIELD) and Janssen).

Clinical and imaging features of FDG avid ipsilateral axillary lymph nodes

In total, 126 patients (62.4%) had one or more FDG avid axillary lymph nodes. The mean age was 63.4 ± 2.4 years old, with a male to female ratio of 1:1.1. When present, most patients had two or more FDG avid axillary lymph nodes. The mean SUV_{max} value was 2.5 ± 0.3 (range: 1.0 – 9.2). The mean size of the most hypermetabolic lymph node was 6.2 ± 0.4 mm in the short axis.

Table 1

Demographic and imaging characteristics of patients with ≥ 1 FDG-avid lymph node over time post-vaccination. When patients with at least one FDG-avid lymph node is subcategorized in order of time to the most recent vaccination, an apparent trend start to emerge. Although the basic demographic information stays approximately the same between the subgroups, SUV_{max} value of the most avid ipsilateral lymph node diminish significantly over time, with the highest value seen in the first two weeks ($p < 0.05$).

	Week 0 – 2	Week 3 – 4	> Week 5
Number of patients with ≥ 1 FDG-avid lymph node	46	34	46
Number of patients without FDG-avid lymph node	19	14	43
Percentage of patients with no FDG-avid lymph node	9.4%	9.4%	21.3%*
Age	63.8 \pm 4.3	61.1 \pm 4.3	64.8 \pm 3.9
M:F	1:1.6	1.4:1*	1:1.2
SUV_{max}	3.5 \pm 0.6*	2.4 \pm 0.5*	1.7 \pm 0.2*
Lymph node size (mm)	6.6 \pm 0.6	5.8 \pm 0.6	5.8 \pm 0.8

* indicates $p < 0.05$ between groups

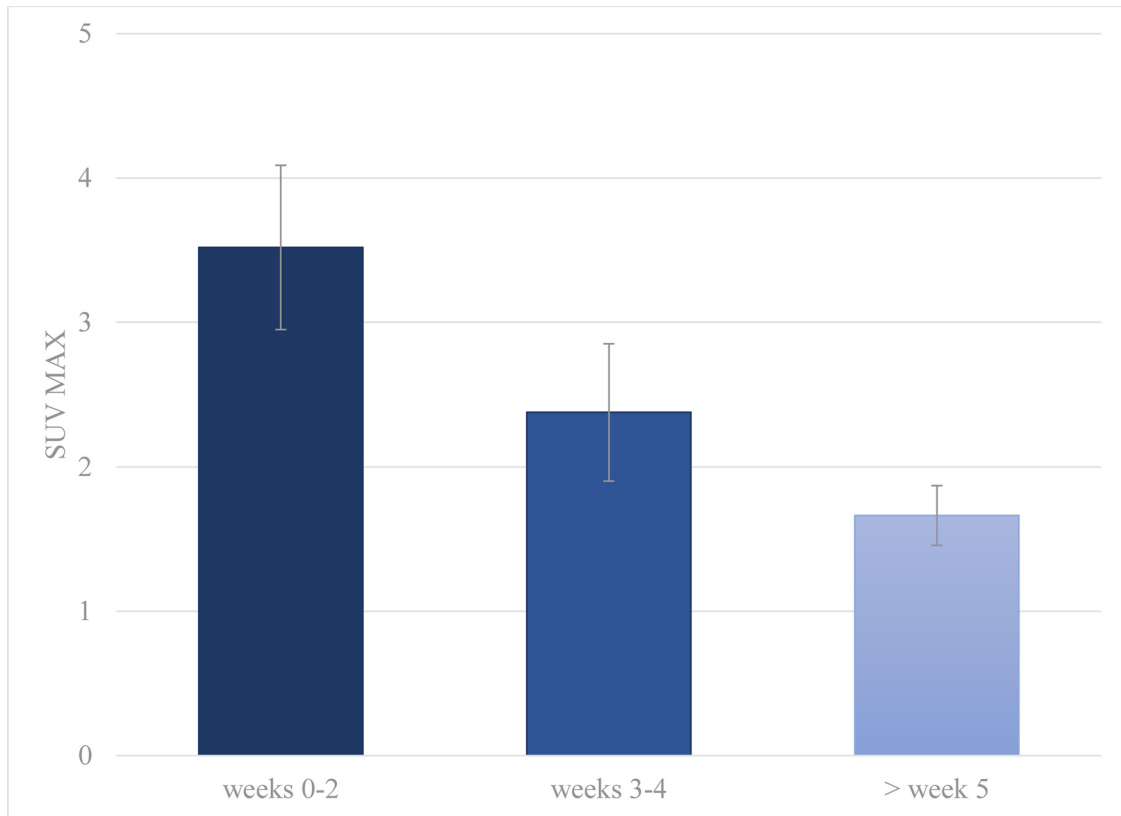

Fig. 2. SUV_{max} of the most hypermetabolic lymph node over time post-vaccination. This figure demonstrates, visually, the diminishing SUV_{max} values of the most FDG avid ipsilateral lymph node over time. The grey bars represent the calculated 95% CI.

Evolution of FDG avid ipsilateral axillary lymphadenopathy over time

The ipsilateral axillary lymphadenopathy was the most FDG-avid in the first two weeks post vaccination, with a mean SUV_{max} value of 3.5 ± 0.6 . There was a significant reduction in SUV_{max} value two to four weeks post injection, with a mean SUV_{max} value of 2.4 ± 0.5 ($p < 0.01$, Table 1). There was a further decrease in SUV_{max} value beyond the fifth week ($SUV_{max} = 1.7 \pm 0.2$, $p < 0.01$, Table 1 and Fig. 2).

In term of lymph node size, there was an apparent decrease of nodal size over time, from 6.6 ± 0.6 mm in the short axis in the first two weeks, to 5.8 ± 0.8 mm beyond

the fifth week ($p = 0.06$, Table 1). This subtle difference did not reach statistical significance. There were no statistical differences in mean patient age, prevalence of primary disease, but a higher ratio of male patients was noted for the weeks 3-4 group.

No FDG avid ipsilateral lymph node could be identified in 76 (37.6%) patients. These patients were statistically significantly older than the FDG avid group at 72.6 ± 2.6 years ($p < 0.001$, Table 1). The average number of days post vaccination was 38.0 ± 6.0 days, significantly longer than the average number of days post vaccination for the FDG-avid group, 25.4 ± 3.5 days ($p < 0.001$).

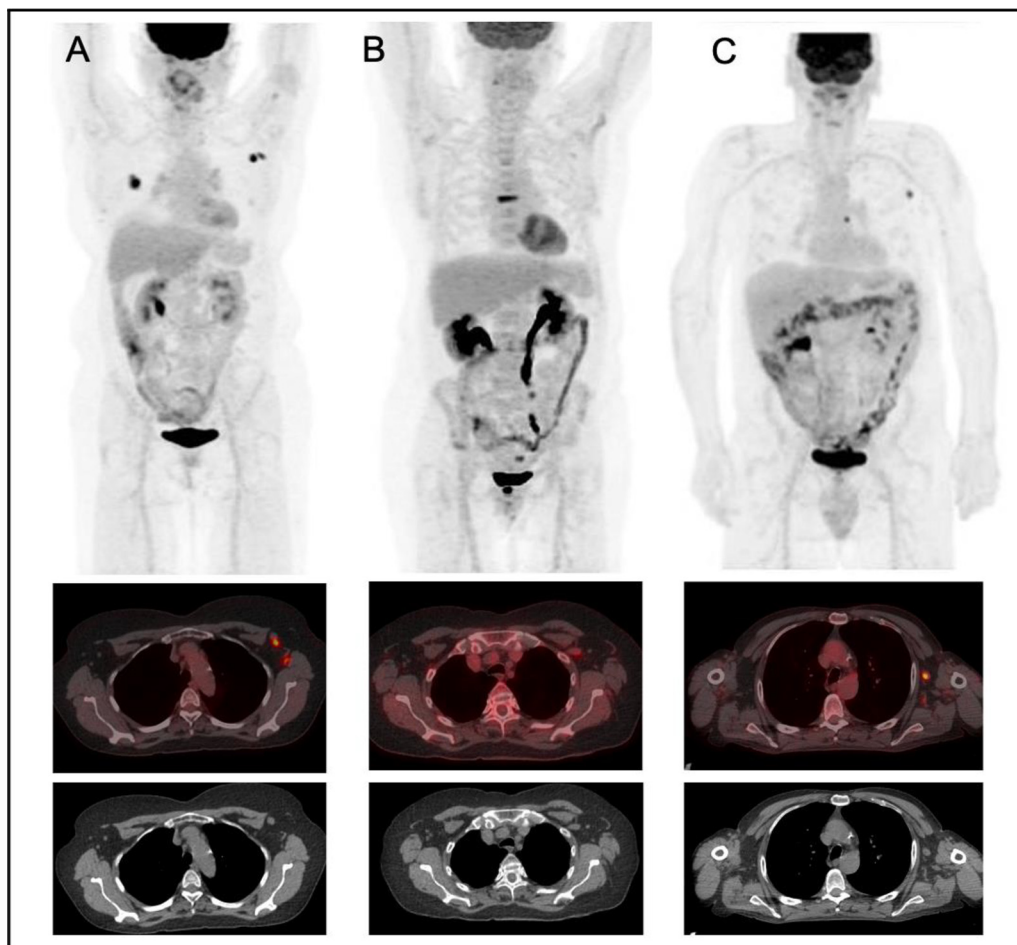

Fig. 3. Whole-body maximum intensity projection images and transaxial images of fused PET/CT and CT show: A) Multiple hypermetabolic axillary lymph nodes are identified, in this 66-year-old female patient with a primary adenocarcinoma of the right middle lobe, 9 days after the first dose of Moderna vaccine. The most intense lymph node demonstrates a SUV_{max} of 13.1, and measures 9 mm in the short axis. These lymph nodes are ipsilateral to the vaccine injection and contralateral to the known primary malignancy and thought to be vaccine-related rather than metastatic disease. B) In comparison, this 69-year-old female patient with minimally FDG-avid left perihilar adenocarcinoma, 7 days after the first dose of Moderna vaccine, demonstrates a more typical PET/CT appearance. The most intense axillary lymph node is barely perceivable on the MIP image, measuring 7 mm in the short axis with a SUV_{max} of 2.7. Incidental benign compression fracture in the midthoracic spine is also noted. C) In this 59-year-old male with primary adenocarcinoma in the left perihilar region, moderate hypermetabolic activity (SUV_{max} 6.6) is noted in a 9 mm left axillary lymph node 10 days after the first dose of Pfizer-BioNTech vaccine.

Patients with non-FDG-avid lymph nodes were similarly subcategorized by weeks post-injection. The proportion of non-FDG-avid patients tended to increase with time post vaccination from 9.4% in the first four weeks, to 21.3% beyond the fifth week (Table 1). There was no statistically significant difference between the three groups, in term of patient's age and sex ratio. The top three most encountered malignancies in all three groups remained the same.

Effects of different vaccines and number of doses

Between the two patient groups who received either one of the two mRNA vaccines, there was no statistically significant difference in basic demographics (Table 2). In terms of the PET/CT measurements, there was no statistically significant differences in SUV_{max} measurements or nodal size between the two groups.

Table 2

Effect of different mRNA vaccination on PET/CT. There is no statistical significance in patient's basic demographics, number of days from vaccination, SUV_{max} values or nodal size between the two groups.

	Pfizer-BioNTech	Moderna
Number of patients with ≥ 1 FDG avid lymph node	93	29
Age	66.2 ± 2.3	67.7 ± 3.3
Sex ratio (M:F)	1:1.1	1:1
Days from vaccination	31.2 ± 3.9	27.8 ± 9.1
SUV_{max}	2.4 ± 0.3	2.7 ± 0.7
Lymph node size (mm)	6.3 ± 0.5	5.9 ± 0.7

There is a statistically significant difference in SUV_{max} value in patients who received one or both doses of the mRNA vaccine. The average SUV_{max} value in patients who received the first dose was 2.1 ± 0.3 , versus an average SUV_{max} value of 3.0

± 0.4 in patients who received both doses, although this is confounded by the fact that the PET/CT studies are done earlier in the second group (34.5 ± 4.9 days, versus 15.2 ± 3.2 days). There is no statistically significant difference in nodal size in these two groups (5.7 ± 0.5 mm versus 6.6 ± 0.6 mm).

Rare exceptions

The typical FDG uptake in the axillary lymph nodes post COVID-19 vaccination was mild to moderate in our study (Fig. 3B and C). However, there were notable exceptions.

In a patient with biopsy-proven lung cancer in the right middle lobe ($SUV_{max}=12.5$), there were no other abnormal findings except two hypermetabolic lymph nodes in the left axilla (index node 0.9×1.1 cm, $SUV_{max}=13.1$). The patient was 9 days post vaccination with Moderna vaccine in the left deltoid (Fig. 3A). The case was discussed at our local thorax tumor board and the lymphatic activity was considered to be vaccine-related.

Discussion and Conclusion

Vaccine-associated lymphadenopathy is a well-established clinical scenario. In the published COVID-19 vaccine clinical trial data, axillary swelling or tenderness occurs in 10.1% and 14.2% of patients after first and second doses in receipts of Moderna vaccine [8]. In the Pfizer-BioNTech cohort, the incidence of possible vaccine related lymphadenopathy is reported to be 0.3% in all participants, slightly more common in the younger age group, age 16-55, at 0.5% [9].

Our data suggests that vaccine-associated lymph node inflammation is a more common clinical entity than what has been reported previously; 62.4% of the patients with a history of COVID-19 vaccination demonstrated at least one FDG-avid lymph node. The discrepancy between the clinical findings and our imaging findings may suggest the activity may be physiologic. Alternatively, if inflammation is present, it is most likely subclinical and low grade.

Regarding the time course, we found that the FDG activity was the most intense in the first two weeks. The activity decreases and gradually resolves over time, which suggests that it is likely transient. From our data, this activity likely returns to background level 5 to 6 weeks post vaccination. This could be considered as a reasonable time point for follow up in case of any diagnostic uncertainty, such as in the special case presented above. There is an apparent further downward trend in axillary nodal metabolic activity beyond the end of the fourth week although it might not be statistically significant. This could serve as a starting point for future research, by recruiting more patients and improving statistics.

In term of patient's age, we found that younger vaccinated patients were more likely to develop FDG-avid axillary lymph node, which mirrors the clinical findings published in the Pfizer-BioNTech vaccine trial [9]. Low grade axillary nodal FDG activity may simply reflect increased physiologic activity post vaccination, rather than true inflammation. Our data also

suggests that there is no set size criterion to predict metabolic activity.

There are several limitations in the study. Firstly, as the axillary lymph nodes are often sub-centimeter in size, partial volume average artifact may result in underestimation of the true metabolic activity. Secondly, as most of the patients have an underlying malignancy, diagnosis of vaccine related hypermetabolic axillary lymph nodes is usually based on clinical consensus, without definite pathologic confirmation. At the same time, pathologic diagnosis might be difficult to obtain for a patient population large enough to acquire statistical significance. Follow-up imaging may be difficult to justify as well for most of the patients, due to radiation and financial concerns, as the activity is often mild and can only be seen on PET/CT studies. Thirdly, we have only encountered the three vaccines approved by Health Canada. Unfortunately, the number of patients who had received the Oxford–AstraZeneca vaccine, or a mixture of different vaccines, is too small for us to draw any useful conclusions. The other adenovirus vector-based vaccines were not encountered during this study and their effects remain unknown. Finally, further expansion to include all vaccinated patients who had a PET/CT study in the entire study period would likely improve statistical significance of findings in the non-FDG avid group. Nevertheless, even in this relatively small sample size statistically significant findings between the two groups were demonstrated.

In conclusion, vaccine related ipsilateral hypermetabolic lymph nodes are a common incidental finding on 18-FDG PET/CT post COVID-19 vaccination. The typical intensity of the FDG uptake is mild to moderate and it tends to decrease over time, the majority resolving by the fourth to fifth weeks post vaccination. Vaccine related ipsilateral hypermetabolic lymph nodes are more likely to occur in younger patients, and often subclinical. Medical imagers should be aware of this entity to avoid over-diagnosis. Careful patient history in the form of a pre-PET/CT questionnaire may be helpful.

References

- [1] WHO Coronavirus (COVID-19) Dashboard. World Health Organization website. Updated July 2, 2021. Accessed July 2, 2021. <https://covid19.who.int/>
- [2] COVID-19 vaccination in Canada. Government of Canada website. Last updated on June 25, 2021. Accessed on July 2, 2021. <https://health-infobase.canada.ca/covid-19/vaccination-coverage/>
- [3] Shirone N, Shinkai T, Yamane T, et al. Axillary lymph node accumulation on FDG-PET/CT after influenza vaccination. *Ann Nucl Med*. 2012;26(3):248–252. doi:10.1007/s12149-011-0568-x.
- [4] Adin ME, Isufi E, Kulon M, Pucar D. Association of COVID-19 mRNA Vaccine With Ipsilateral Axillary Lymph Node Reactivity on Imaging. *JAMA Oncol*. June 10, 2021. Published online. doi:10.1001/jamaoncol.2021.1794.
- [5] Özütemiz C, Krystosek LA, Domingo-Musibay E, Steinberger D. Lymphadenopathy in COVID-19 vaccine recipients: diagnostic dilemma in oncology patients. *Radiology*. Feb 24 2021;300(1). doi:10.1148/radiol.2021210275.
- [6] McIntosh LJ, Bankier AA, Vijayaraghavan GR, Licho R, Rosen MP. COVID-19 vaccination-related uptake on FDG PET/CT: an emerging

- dilemma and suggestions for management. *Am J Roentgenol*. Published online March 1, 2021:AJR.21.25728. doi:[10.2214/AJR.21.25728](https://doi.org/10.2214/AJR.21.25728).
- [7] Shah S, Wagner T, Nathan M, Szyszko T. COVID-19 vaccine-related lymph node activation – patterns of uptake on PET-CT. *BJR|case reports*. 2021;7(3):20210040. doi:[10.1259/bjcr.20210040](https://doi.org/10.1259/bjcr.20210040).
- [8] Baden LR, El Sahly HM, Essink B, et al. Efficacy and safety of the mRNA-1273 SARS-CoV-2 vaccine. *N Engl J Med*. 2021;384(5):403–416. doi:[10.1056/NEJMoa2035389](https://doi.org/10.1056/NEJMoa2035389).
- [9] Polack FP, Thomas SJ, Kitchin N, et al. Safety and Efficacy of the BNT162b2 mRNA COVID-19 Vaccine. *N Engl J Med*. 2020;383(27):2603–2615. doi:[10.1056/NEJMoa2034577](https://doi.org/10.1056/NEJMoa2034577).