ORIGINAL RESEARCH

Revised: 5 June 2017

WILEY Brain and Behavior

Peripheral neuropathy in limbic encephalitis with anti-glutamate receptor antibodies: Case report and systematic literature review

Yi-Chia Wei^{1,2,3} \bigcirc | Chin-Chang Huang⁴ | Chi-Hung Liu^{4,5} | Hung-Chou Kuo⁴ |

¹Department of Neurology, Chang Gung Memorial Hospital, College of Medicine, Chang Gung University, Keelung, Taiwan

Jainn-Jim Lin^{6,7}

²Community Medicine Research Center, Keelung Chang Gung Memorial Hospital, Keelung, Taiwan

³Institute of Neuroscience, National Yang-Ming University, Taipei, Taiwan

⁴Department of Neurology, Linkou Medical Center, Chang Gung Memorial Hospital, College of Medicine, Chang Gung University, Taoyuan, Taiwan

⁵Graduate Institute of Clinical Medical Sciences, Division of Medical Education, College of Medicine, Chang Gung University, Taoyuan, Taiwan

⁶Division of Pediatric Neurology, College of Medicine, Chang Gung University, Taoyuan, Taiwan

⁷Chang Gung Children's Hospital Study Group for Children with Encephalitis/Encephalopathy Related Status Epilepticus and Epilepsy (CHEESE), Taoyuan, Taiwan

Correspondence

Chi-Hung Liu, Department of Neurology, Chang Gung Memorial Hospital, Linkou Medical Center, Taoyuan, Taiwan. Email: ivanliu001@adm.cgmh.org.tw

Abstract

Introduction: Autoantibodies to the alpha-amino-3-hydroxy-5-methyl-4-isoxazolepropionic acid (AMPA) receptor and *N*-methyl-D-aspartate (NMDA) receptor are known to be the causes of autoimmune encephalitis particularly limbic encephalitis. The involvement of the peripheral nervous system is rarely reported.

Methods: We analyzed the serial nerve conduction studies of a previously reported case of anti-AMPA receptor encephalitis, who was presented with conscious disturbance and quadriplegia. Initial nerve conduction studies (NCS) revealed motor axonal polyneuropathy with active denervation. We also performed systematic review of similar cases with overlapped peripheral neuropathy and glutamate receptor encephalitis through Embase, PubMed, and MEDLINE.

Results: Follow-up NCS of the patient with anti-AMPA receptor encephalitis found reverse of the acute neuropathy, which was compatible with clinical recovery of quad-riplegia. The systematic review identified 10 cases with overlapping peripheral neuropathy with anti-AMPA or NMDA receptor encephalitis. Motor or sensorimotor neuropathies were more common than pure sensory neuropathies. Anti-Hu, anti-amphiphysin, or anti-gnaglioside antibodies coexisted in some cases and might be associated with the peripheral symptoms.

Conclusions: Both anti-AMPA and anti-NMDA receptor encephalitis could overlap with acute peripheral neuropathy. It is important to consider peripheral symptoms and perform diagnostic tests.

KEYWORDS

anti-AMPA receptor encephalitis, anti-NMDA receptor encephalitis, glutamate receptor encephalitis, peripheral nervous system, polyneuropathy

1 | INTRODUCTION

Alpha-amino-3-hydroxy-5-methyl-4-isoxazolepropionic acid (AMPA) and N-methyl-D-aspartate (NMDA) receptors are two major glutamate

receptors and are antigens of patients with autoimmune limbic encephalitis (Lai et al., 2009; Dalmau et al., 2008). B-cell immunity and antibody-mediated neuronal dysfunction are pathogenic of these glutamate receptor encephalitis (Peng et al., 2014; Dalmau, Lancaster,

This is an open access article under the terms of the Creative Commons Attribution License, which permits use, distribution and reproduction in any medium, provided the original work is properly cited.

 $\ensuremath{\mathbb{C}}$ 2017 The Authors. Brain and Behavior published by Wiley Periodicals, Inc.

WILEY_Brain and Behavior

Martinez-Hernandez, Rosenfeld, & Balice-Gordon, 2011), while role of T-cell immunity seem to be minor (Liba et al., 2016). Although NMDA and AMPA receptors are two major excitatory synaptic proteins in the central nervous system (CNS), these glutamate receptors also distribute peripherally (Coggeshall & Carlton, 1998). Theoretically, the pathogenic circulating antibodies are able to affect not only the CNS but also the peripheral nervous system (PNS). However, the involvement of the PNS has rarely been emphasized. Our study described serial nerve conduction studies (NCS) of a previously reported patient with anti-AMPA receptor encephalitis (Wei et al., 2013) and systematically reviewed the peripheral neuropathy in glutamate receptor encephalitis.

2 | MATERIALS AND METHODS

2.1 | Clinical presentations and initial NCS of anti-AMPA receptor encephalitis

In 2012, a 30-year-old pregnant woman developed headache (day 1), memory impairment, fever and confusion (day 7), unsteady gait (day 9), quadriparesis (day 11), and myoclonic seizure (day 13). The study of cerebrospinal fluid (CSF) showed that eosinophilic pleocytosis with elevated protein and IgG index (protein 112 mg/dl; white blood cell 70 cells/µl; IgG index 7.38). She was initially treated with antimicrobial agents (acyclovir between day 8 and 19, and albendazole between day 10 and 13) and intravenous dexamethasone (between day 8 and 18). She developed status epilepticus (day 13). She received intravenous anesthesia for status epilepticus (midazolam infusion from day 13 to 15 and propofol infusion from day 13 to 14), and antiepileptic drugs (phenytoin between day 13 and 16, levetiracetam between day 13 and 65, lamotrigine between day 14 and 19, and topiramate between day 19 and 56). Seizure was well controlled without recurrence.

Immunoactivity assay using human embryonic kidney-293 cells, which were transfected with neuronal surface antigen-containing plasmids, revealed antibodies to GluA2 subunit of AMPA receptor in both serum and CSF (Wei et al., 2013). She received plasmapheresis (between day 17 and 26), plasma exchange (between day 38 and 46), and methylprednisolone pulse therapy (between day 35 and 36, 52 and 55). However, the patient became stuporous and had quadriplegia, areflexia, and silent plantar responses since intensive care unit (ICU) admission (day 13). The first NCS on day 35 revealed reduced amplitudes of compound muscle action potential (CMAP) in bilateral median, ulnar, tibial, and deep peroneal nerves (Table 1, column 1 m). There was neither conduction block nor reduced conduction velocity of motor nerve conduction. Sensory nerve conduction was intact. The patient was likely to have a motor-predominant polyneuropathy.

2.2 | Systematic literature reviews of peripheral neuropathy in glutamate receptor encephalitis

We conducted systematic reviews of three main databases of medical literatures in English: Embase[®], PubMed[®], and MEDLINE[®]. Two searching strategies were applied. First, we searched literatures by combining keywords of glutamate receptor encephalitis and of peripheral

neuropathies: ("glutamate receptor encephalitis" OR "AMPA receptor encephalitis" OR "NMDA receptor encephalitis" OR "anti-N-methyl-D-aspartate receptor encephalitis") AND ("peripheral nerve" OR "polyneuropathy" OR "peripheral neuropathy" OR "Miller Fisher syndrome" OR "chronic inflammatory demyelinating polyneuropathy" OR "Guillain Barre syndrome" OR "demyelinating neuropathy" OR "axonal neuropathy" OR "nerve conduction" OR "electromyography"). Because narrations of patients' symptoms and signs were commonly covered in contents of case series or cohort studies, the second part of searching used combination of three sets of keywords to find out clinical studies of antineuronal surface antigen encephalitis: ("neuronal surface" OR "synapse" OR "synaptic" OR "anti-neuronal surface" OR "AMPA receptor" OR "anti-AMPA" OR "NMDA receptor" OR "anti-NMDA" OR "N-methyl-D-aspartate receptor" OR "glutamate receptor") AND ("antibody" OR "autoantibody") AND ("encephalitis" OR "encephalopathy"). Then, we further narrowed the results down by Boolean logic: NOT ("case report" OR "abstract" OR "conference" OR "review article") NOT ("animal" OR "rat" OR "mouse" OR "in vivo" OR "in vitro" OR "cell line"). The results from Embase, PubMed, and MEDLINE were merged to remove duplicates and underwent full-text review. The cases with coexisting peripheral neuropathy were collected (Figure 1).

This study had been approved by the Institutional Review Board of Chang Gung Memorial Hospital and underwent with patient's consensus.

3 | RESULTS

3.1 | Serial NCS and clinical follow-up of the case

The patient received aggressive immunotherapy after diagnosis of anti-AMPA receptor encephalitis. Her consciousness gradually improved, but guadriparesis and hyporeflexia remained. Therefore, the second NCS and electromyography (EMG) were arranged 2 months after symptom onset (Table 1, column 2 m). Motor amplitudes were reduced, and peroneal F waves and H-reflex were absent. There is neither conduction block, prolonged latency, nor abnormal sensory conduction. EMG study showed various degree of fibrillations and positive sharp waves with severely reduced recruitment, and normal motor unit potentials in bilateral dorsal interosseous, biceps, and anterior tibialis muscles, suggesting active denervation of diffuse motor axonal neuropathy. She kept receiving immunotherapy and rehabilitation. Her muscle strength returned to normal 1 year after onset. Neuropsychological assessments also revealed significant improvement but remaining mild cognitive impairment (Mini-Mental State Examination 26/30; impaired in recall 0/3 and orientation 9/10). She only took low-dose prednisolone 5 mg, bisoprolol 2.5 mg, and amantadine 200 mg per day. The NCS performed 2 years after onset was much improved with only residual peroneal neuropathy (Table 1, column 2y).

3.2 | Differential diagnoses of the peripheral neuropathy in this case

3.2.1 | Myelopathy

Cervical magnetic resonance imaging study was unremarkable.

image ju		Right			Left				Kignt			Теп				Right			Left		
conduction study Orient ligency (mi) Amplitude (mi)	Time from onset	1 m	2 m	2y	1 m		2γ		1 m	2 m	2у	1 m	2 m	2у	Ref.	1 m	2 m	2γ		E	2y Ref.
17 10 10 13 33 34 23 34 23 34 35 34 30 35 31 30<	Sensory nerve conduction study	Onset I	atency (ms)					Amplitud	le (mV)						Cond	iction v	elocity (n/s)		
10 16 16 16 16 31 23 32 32 31<	Median		1.7		1.0		1.8	< 3.5		32.3		34		25.7	>13		71		50	•	55 >50
1 1 1 2 3 3 1	Ulnar	1.8	1.6		1.6		1.6	<3.1	50	35.7		41		55.5	>12	09	63		73	•	53 >50
orditationationationationationationationati	Sural		2.5	3.1		2.3	2.9	<3.6		17.0	9.6		16.6	19.8	- 8		56	45	Ũ		48 >38
(vit) (2) </td <td>Motor nerve conduction study</td> <td>Onset I.</td> <td>atency (</td> <td>ms)</td> <td></td> <td></td> <td></td> <td></td> <td>Amplitud</td> <td>le (mV)</td> <td></td> <td></td> <td></td> <td></td> <td></td> <td>Cond</td> <td>uction v</td> <td>elocity (</td> <td>n/s)</td> <td></td> <td></td>	Motor nerve conduction study	Onset I.	atency (ms)					Amplitud	le (mV)						Cond	uction v	elocity (n/s)		
Ibowe 67 63 63 28 31 28 373 595		2.9	2.7		2.9	2.8	2.7	<4.2	2.8	4.3		3.0	3.7	10.7	×6						
visit 24 21 23 13 53 53 53 54 55 51 52 Biowelbow 58 52 52 52 52 52 53 53 54 74 55 Biowelbow 75 64 20 53 55 55 74 74 56 Weiebow 75 13 32 33 35 55 55 74 74 56 Weiebow 12 13 32 32 35 35 55 74 95 74 56 Weiebow 12 13 12 12 12 12 12 12 12 12 12 12 12 14	Elbow	6.7	6.5		6.6		6.3		2.8	3.1		2.8		10.6		57.9	55		59.5	Ū	51 >50
elowelow 58 52 52 69 61 23 134 ubovelow 76 67 70 70 128 71 134 134 ubovelow 76 67 70 70 0.65 59 20 128 556 67 714 56 ubovelow 10 101 115 30 31 30 55 15 714 74 56 ubovelubur-head 128 101 115 313 32 32 135 135 136 70 714 74 74 74 ubovelubur-head 126 130 316 121 111 127 135 136 70 70 70 714 74		2.4	2.1		2.3	1.8	2.0	< 3.4	2.0	6.0		3.3	5.3	13.4	>5.5						
Ubove ebove 76 6.6 70 70 71 714 714 7 vide 42 41 43 39 55 15 06 56 7 714 714 7 vide 42 41 43 39 55 15 08 05 16 29 74 74 74 biowe fibular-head 103 115 122 124 026 05 06 06 70 60 74 74 74 74 biowe fibular-head 126 130 122 124 225 026 07 06 06 74	Below elbow	5.8	5.2		5.2		5.2		0.99	6.1		2.3		13.4							
while 42 41 43 39 31 39 45 45 16 23 elow fibular-head 108 107 115 102 39 393 50 5	Above elbow	7.6	6.7		6.6		7.0		0.68	5.9		2.0		12.8		55.6	67		71.4		56 >50
elew fibular-head 108 107 115 102 19 193 07 16 06 06 08 04 08 vbw effular-head 126 130 136 122 124 21 0.2 0.5 0.5 0.6 06 44 49 40 4		4.2	4.1	4.3	3.9	3.1	3.9	<5.5	1.5	0.8	0.4	0.98	0.5	1.6	^2						
Holove filtual-head 126 130 136 124 21 0.25 0.2 0.5 0.6 0.6 0.4 43 40		10.8	10.7	11.5	10.2	9.9	19.3		0.78	0.6	0.5	0.89	0.4	0.8							
whele 29 36 32 32 32 31 <		12.6	13.0	13.6	12.2	12.4	22.1		0.25	0.2	0.5	0.7	0.6	0.6		44.4	43	40			36 >40
oplited fose 98 114 120 10.2 11.1 9.7 7.5 10.8 6.7 4.5 9.4 4.5 4.4 4.5 4.4 4.5		2.9	3.6	3.9	3.3	3.5	3.2	<7	11.3	9.1	15.9	7.0	4.6	15.1	4<						
by*FibrillationsPositive sharp wavesteroseous m++++++lis m++++lis m++++ue23421.5++ve23431.525.4248ve23.123.423.420ve23.123.42030ve45.545.05050ve45.545.05051ve45.545.051ve45.545.051ve45.545.051ve45.545.051ve45.545.051ve45.545.051ve45.545.051ve45.545.051ve45.545.051ve45.545.051ve45.545.051ve45.545.051ve45.545.745.5ve45.545.745.5ve45.545.745.5ve45.545.745.5ve45.545.745.5ve45.545.745.5ve45.545.745.5ve45.545.745.5ve45.545.745.5ve45.545.745.5ve45.545.745.5ve45.545.745.5ve45.5 <td< td=""><td>Popliteal fossa</td><td>9.8</td><td>11.4</td><td>12.0</td><td>10.2</td><td>11.2</td><td>11.1</td><td></td><td>9.7</td><td>7.5</td><td>10.8</td><td>6.7</td><td>4.5</td><td>9.4</td><td></td><td>50.7</td><td>49</td><td>47</td><td></td><td></td><td>t9 >40</td></td<>	Popliteal fossa	9.8	11.4	12.0	10.2	11.2	11.1		9.7	7.5	10.8	6.7	4.5	9.4		50.7	49	47			t9 >40
teroseous m ++ ++ lis m ++ + lis m ++ ++ lis m ++ ++ ve 23.4 31.5 25.4 24.8 ve 23.1 23.4 22.3 30 ve 23.1 23.4 22.3 30 ve 23.1 23.3 30 30 e Ve N N 80 80 h 45.5 45.7 43.8 45.0 45.0 h N N 70 70 70	Electromyography ^a	Fibrillat	tions						Positive :	sharp wa	ives					Recru	itment				
lis m ++ ++ lis m ++ ++ lis m ++ ++ lis m	First dorsal interosseous m		+ + +							‡ ‡							\rightarrow				
Iii m ++ ++ lis m	Biceps m									+							\rightarrow				
list nit Latency (ms) ve 23.4 31.5 25.4 24.8 <29	Anterior tibialis m		‡							‡							\rightarrow				
Latency (ms)	Vastus medialis m																\rightarrow				
23.4 24.5 25.4 24.8 23.1 23.4 24.8 -wave NR NR NR NR NR 13.8 45.0 ND ND ND 20.7	Late responses	Latency	/ (ms)																		
wave 23.1 23.4 22.3 roneal F-wave NR NR NR NR NR wave 45.5 45.7 43.8 45.0 ND <	Median F-wave		23.4		31.5	25.4	24.8	<29													
roneal F-wave NR NR NR NR NR NR wave 45.5 45.7 43.8 45.0 MD ND ND 20.7	Ulnar F-wave	23.1			23.4		22.3	<30													
Mave 45.5 45.7 43.8 45.0 ND ND ND ND 20.7	Deep peroneal F-wave		NR	NR		NR	NR	<50													
707 DIN DIN DIN	Tibial F-wave		45.5	45.7		43.8	45.0	<51													
	H-reflex		NR	NR		NR	29.7	<31													

WEI ET AL.

 TABLE 1
 Serial nerve conduction studies and electromyography

WILEY

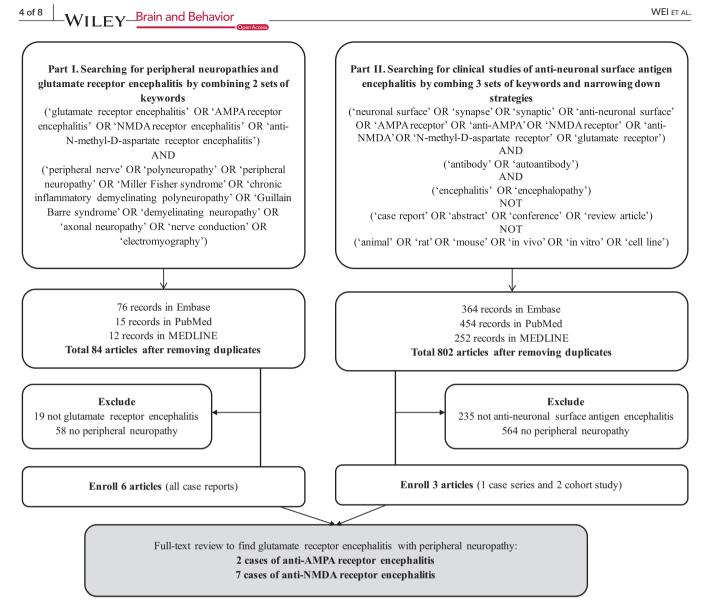

FIGURE 1 Flowchart of systematic reviews: peripheral neuropathies in patients with glutamate receptor encephalitis. AMPA, alpha-amino-3-hydroxy-5-methyl-4-isoxazolepropionic acid; NMDA, *N*-methyl-D-aspartate

3.2.2 | Metabolic, nutritional, inflammatory, and drug-induced neuropathies

The laboratory studies did not find diabetes mellitus, renal function impairment (creatinine 0.31 mg/dl; reference 0.44–1.03 mg/dl), abnormal thyroid function (free-T4 0.96 ng/dl; reference 0.76–1.64 ng/dl), vitamin B12 deficiency (223.2 pg/ml; reference 211–946 pg/ml), porphyria (porphobilinogen 1.44 mg/day; reference 0–2 mg/day), paraproteinemia (negative result in serum protein electrophoresis and immunofixation electrophoresis), vasculitis (negative for antineutrophil cytoplasmic antibody), hepatitis C virus, human immunodeficiency virus infection, syphilis, or heavy metal intoxication by serum tests of lead <0.6 μ g/L (reference <23 μ g/L), cadmium 1.5 μ g/L (reference <2.6 μ g/L), mercury <0.9 μ g/L (reference <10 μ g/L), and arsenic 19.35 μ g/g (reference <100 μ g/g). She did not have alcohol consumption habit, previous history of polyneuropathy, or hereditary neuropathy in her family. There was also no exposure

history to offending agents of drug-induced neuropathies. Her disease course was similar to that of acute motor axonal neuropathy (AMAN). Although anti-ganglioside antibodies were not checked in this patient, she did not have common anticipating events of AMAN, such as diarrhea or upper respiratory tract infection. Therefore, she was not likely to have metabolic, nutritional, inflammatory, or druginduced neuropathy.

3.2.3 | Paraneoplastic syndrome

The surveillance for malignancy included gynecological sonography, breast sonography, pelvis MRI, CSF cytology, peripheral blood smear, tumor markers (CA199 3.12 U/ml, CA153 12.8 U/ml, CEA <0.50 ng/ml, AFP 11.9 ng/ml, SCC 1.70 ng/ml, CA125 487.7 U/ml possibly related to endometriosis, beta HCG 144,559 mIU/ml during pregnancy), and contrast-enhanced chest computed tomography

Type of antibodies	Reference	Age/ sex	CNS symptoms	PNS symptoms	neuropatny by NCS/EMG	additional antibodies	Tested anti-neuronal and paraneoplastic antibodies	Tumor	lmmuno- therapy	to treatment
Anti-AMPA receptor	Hoftberger et al. (2015)	72/M	Short-term memory loss, ataxia, insomnia, psychotic features	Sensory polyneuropathy	S+/M-, D?/A?	Amphiphysin	NMDAR, AMPAR, GABAbR, LGI1, CASPR2, Hu, Yo, Ri, Ma1/2, Tr, amphiphysin, SOX1, ZIC4, GAD65, AK5, Homer3	Lung cancer	Steroid	Poor, died of cancer
	Zekeridou et al. (2016)	NA	Encephalopathy with limbic or cortical manifestations, insomnia	Peripheral neuropathy, rigidity	A		NMDAR, AMPAR, GABAbR, GABAaR, VGKC, CASPR2, mGluR1, mGluR5, GlyR, AQP4, AChR	Thymoma	AN	AN
	Wei et al. (2013) (This case)	30/F	Short-term memory loss, ataxia, confusion, coma	Quadriplegia, areflexia	S-/M+, D-/A+ Reversible		NMDAR, AMPAR, GABAbR, LGI1, CASPR2, GAD65	None	Steroid/PE/ PP/ Azathioprine	Good
Anti- NMDA receptor	Samejima et al. (2010)	75/M	Memory loss, ophthalmople- gia, seizure	Distal weakness and muscle atrophy of limbs	S+/M+ motor predominant, D+/A+	Hu	NMDAR, Hu, Yo, Ri, Ma, CV2, amphiphysin	Lung cancer	Mg	Poor, died of cancer
	Hatano et al. (2011)	23/F	Ophthalmoplegia, nystag- mus, ataxia, orolingual dyskinesia, psychosis	Ataxia, areflexia, atypical Miller-Fisher syndrome.	AN	GQ1b, GT1a	NMDAR, GQ1b, GT1a (complete panel not listed)	None	Steroid/IVIg	Good
	Tojo et al. (2011)	19/M	Psychomotor agitation, orolingual dyskinesia, status epilepticus	Preceding Guillain- Barré Syndrome	S-/M+, D+/A-		NMDAR, GM1, GQ1b	None	Steroid/IVIg	Partial
	Ishikawa et al. (2013)	26/F	Ophthalmoplegia, confusion, hypoventilation, dysautonomia,	Flaccid paraplegia	S-/M+, D?/A? Reversible		NMDAR, VGKC, GM1, GD1a, GD1b, GQ1b, GT1a	Ovarian teratoma	Steroid/IVIg	Good
	Pruss et al. (2014)	75/M	Agitation, hyperkinetic movement, fever, respiratory failure	Lower limb predomi- nant ascending pain and numbness, difficulties of walking	S+/M+, D+/ A+		NMDAR, AMPAR, GABAbR, LGI1, CASPR2, GlyR, AQP4, Tr, Hu, Yo, Ri, Ma/Ta, amphiphy- sin, GAD65, MAG, myelin	None	Steroid/IVIg/ PE/rituximab	Partial
	Pohley et al. (2015)	32/M	Headache, hallucination, ataxia, ophthalmoplegia, anisocoria, seizure	Lower limb hyperes- thesia and areflexia. Myositis with myalgia and muscle atrophy	S+/M+, D+/A-	Hu	NMDAR, Hu (Euroimmun, complete panel not listed)	Primary mediastinal seminoma	Steroid/IVIg/ PP	Poor
	Byun et al. (2016)	67/M	Visual hallucination, ataxia	Polyneuropathy pattern	AN	Hu	NMDAR, AMPAR, GABAbR, LGI1, CASPR2, Hu, Yo, Ri, Ma2, CV2/CRMP5, Amphiphysin	NA	NA	AA

5 of 8

WILEY

WILEY_Brain and Behavior

(after termination of pregnancy). However, no malignant tumor was found.

3.2.4 | Critical illness neuropathy and critical illness myopathy

Critical illness neuropathy (CIN) and critical illness myopathy (CIM) are difficult to be distinguished from other acute neuropathies by NCS and EMG studies. Clinical history and laboratory exclusion of other causes are essential. Several predisposing factors are highly correlated to CIN and CIM, including sepsis, multiple organ failure, acute respiratory distress syndrome, ICU admission, and prolonged neuromuscular blocking or sedative agents (Dyck & Thomas, 2005; Katirji, 2002; Hermans, De Jonghe, Bruyninckx, & Van den Berghe, 2008). Although the patient had ICU admission and short-term midazolam and propofol infusion, gait disturbance and quadriparesis developed before seizure and ICU admission. The absence of sepsis and multiple organ failure suggested low risk of CIN. Most of CINs are axonal type with sensorimotor (60%-71%), followed by pure motor (19%-40%) and pure sensory (0%-10%) pattern (Khan, Harrison, Rich, & Moss, 2006; Zifko, Zipko, & Bolton, 1998). According to the serial NCS, the patient's pure motor neuropathy was the less common type of CIN. Serum creatine kinase (CK) of this patient was normal (160 U/L; reference 20-180 U/L; day 13). Although CIM is usually non-necrotizing myopathy with limited CK elevation (Hermans et al., 2008), the normal motor unit potentials and severely reduced recruitment of EMG suggested neuropathy rather than myopathy of our patient (Table 1, column 2 m). Therefore, CIN and CIM were less likely to be the cause of the patient's weakness.

3.3 | Results of systematic review of glutamate receptor encephalitis and peripheral neuropathy

Through the protocol of systematic review (Figure 1), part I searching yielded 76 records in Embase, 15 in PubMed, and 12 in MEDLINE. Full-text review of 84 merged articles found six case reports of peripheral neuropathy in anti-NMDA receptor encephalitis (Pohley et al., 2015; Hatano et al., 2011; Tojo et al., 2011; Ishikawa et al., 2013; Pruss, Hoffmann, Stenzel, Saschenbrecker, & Ebinger, 2014; Samejima et al., 2010). One report describing a case with severe axonal neuropathy 33 months before the detection of NMDA receptor antibodies was excluded due to difficulty in identifying the correlation between neuropathy and encephalitis (Köhler et al., 2012). Part II review found 364 records in Embase, 454 in PubMed, and 252 in MEDLINE. One case of anti-NMDA receptor encephalitis (Byun et al., 2016) and two cases of anti-AMPA receptor encephalitis were identified (Zekeridou, McKeon, & Lennon, 2016; Hoftberger et al., 2015).

Table 2 summarized the symptoms and NCS/EMG findings of our patient and the nine cases from systematic reviews. Pure motor or motor-predominant neuropathies were relative common among these cases (4 motor or motor predominant, 3 sensorimotor, 1 pure sensory; Table 2). Response to immunotherapy and reverse of neuropathy were found by serial NCS in at least 2 over 9 cases.

4 | DISCUSSIONS

The serial NCS/EMG findings of our patient suggested that acute reversible motor axonal polyneuropathy could coexist with acute anti-AMPA receptor encephalitis. We also found nine similar cases combining acute neuropathies with acute anti-AMPA or NMDA receptor encephalitis in systematic literature review. Anti-NMDA receptor encephalitis may also overlap with other diseases. Demyelinating diseases including neuromyelitis optica spectrum disorder (NMOSD) (Titulaer et al., 2014), brain stem encephalitis, leukoencephalopathy following herpes simplex encephalitis, and acquired demyelination syndrome could overlap with anti-NMDA receptor encephalitis (Hacohen et al., 2014). Coexisting antibodies including antibodies against aquaporin-4 (AQP4) and myelin oligodendrocyte glycoprotein (MOG) were found in the patients who had overlapping anti-NMDA receptor encephalitis and NMOSD (Titulaer et al., 2014). From our systematic literature review, anti-Hu antibody was found to be the coexisting antibody in three cases and was assumed to be the paraneoplastic antibody in two of them (Pohley et al., 2015; Samejima et al., 2010). The clinical manifestations of these cases were typical for anti-Hu antibody associated neuropathy (Camdessanche et al., 2002). Besides, antibodies against amphiphysin was noted in another case with anti-AMPA receptor encephalitis and was assumed to be the paraneoplastic antibodies of lung cancer (Hoftberger et al., 2015; Saiz et al., 1999). Antibodies to ganglioside were also found in another reported case with anti-NMDA receptor encephalitis (Hatano et al., 2011). However, this case probably had overlapped Miller-Fisher syndrome (Kaida et al., 2006). In summary, the presence of coexisting antibodies may indicate an overlapping syndrome. It is important to arrange diagnostic tests like NCS/EMG in anti-AMPA and anti-NMDA receptor encephalitis patients when peripheral nervous system involvement is suspected. It is also important to arrange comprehensive work-ups of possible malignancy when these coexisting antibodies are well-known paraneoplastic antibodies.

Another reasonable anatomical explanation of our patient's presentation might be motor neuron dysfunction due to delayed late response with pure motor involvement. Both NMDA receptors (Spalloni, Nutini, & Longone, 2013) and AMPA receptors (Tomiyama et al., 1996) are not only widespread in the neocortex, but also are distributed in anterior horn cells of the spinal cord. Antibody-mediated damage on motor neurons had been found in autopsy of a case with anti-NMDA receptor encephalitis (Tuzun et al., 2009). AMPA receptor GluA2 subunit RNA editing error also played roles in developing motor neuron disease (Hideyama et al., 2012). Therefore, motor neuron injury in acute anti-AMPA receptor encephalitis could be another possible cause of motor paresis. Immunohistological statins or animal studies are warranted in the future for further confirmation.

To date, concurrent motor paresis or peripheral presentations had rarely been described in anti-AMPA receptor encephalitis. (Lai et al., 2009) only reported one patient with rigidity due to coexisting stiff-person syndrome and another with gait disturbance in a case series of 10 patients. Besides, anticipating Guillain-Barré syndrome (GBS) had also been reported in patients with anti-NMDA receptor encephalitis (Tojo et al., 2011; Pruss et al., 2014). Moreover, GBS may also develop concurrently with acute disseminated encephalomyelitis (Bernard, Riou, Rosenblatt, Dilenge, & Poulin, 2008), Bickerstaff's brainstem encephalitis (Odaka et al., 2003; Han et al., 2012), and combined central and peripheral demyelination (Ogata et al., 2016; Cortese et al., 2016). In clinical practice, peripheral symptoms may be masked by severe CNS dysfunctions (Joubert et al., 2015). Therefore, localization of motor weakness requires comprehensive history taking, neurological examination, assistance of electrophysiological tools, and neuroimaging. However, differentiating overlapping syndromes from patients with concurrent CNS and PNS disorders is still challenging. We wish our study will help to improve the detection of PNS involvement in glutamate receptor encephalitis in the future.

This literature review was based on previously published reports. Due to the rarity of this disease, the majority of articles were case reports and the clinical correlations were difficultly studied. For example, although patients with underlying malignancies (e.g., two lung cancers and one seminoma in Table 2) had poor outcomes in our review, registry studies with larger patient numbers in the future may be needed to examine the statistical correlation. Second, the literature searching was based on full-text or abstract in English and publications in other languages could also be missed. Third, some paraneoplastic autoantibodies including anti-Hu antibody were not examined in this patient, which may lead to bias of our results.

5 | CONCLUSIONS

PNS and CNS presentations could overlap in anti-AMPA receptor and anti-NMDA receptor encephalitis. It is important to arrange proper diagnostic tests when peripheral neuropathy is considered.

ACKNOWLEDGMENTS

None.

CONFLICT OF INTEREST

All authors declare that there's no conflict of interest existed.

REFERENCES

- Bernard, G., Riou, E., Rosenblatt, B., Dilenge, M. E., & Poulin, C. (2008). Simultaneous Guillain-Barre syndrome and acute disseminated encephalomyelitis in the pediatric population. *Journal of Child Neurology*, 23(7), 752–757.
- Byun, J. I., Lee, S. T., Jung, K. H., Sunwoo, J. S., Moon, J., Kim, T. J., ... Lee, S. K. (2016). Prevalence of antineuronal antibodies in patients with encephalopathy of unknown etiology: Data from a nationwide registry in Korea. *Journal of Neuroimmunology*, 293, 34–38.
- Camdessanche, J. P., Antoine, J. C., Honnorat, J., Vial, C., Petiot, P., Convers, P., & Michel, D. (2002). Paraneoplastic peripheral neuropathy associated with anti-Hu antibodies. A clinical and electrophysiological study of 20 patients. *Brain*, 125(Pt 1), 166–175.

- Coggeshall, R. E., & Carlton, S. M. (1998). Ultrastructural analysis of NMDA, AMPA, and kainate receptors on unmyelinated and myelinated axons in the periphery. *Journal of Comparative Neurology*, 391(1), 78–86.
- Cortese, A., Franciotta, D., Alfonsi, E., Visigalli, N., Zardini, E., Diamanti, L., ... Marchioni, E. (2016). Combined central and peripheral demyelination: Clinical features, diagnostic findings, and treatment. *Journal of the Neurological Sciences*, 363, 182–187.
- Dalmau, J., Gleichman, A. J., Hughes, E. G., Rossi, J. E., Peng, X., Lai, M., ... Lynch, D. R. (2008). Anti-NMDA-receptor encephalitis: Case series and analysis of the effects of antibodies. *The Lancet Neurology*, 7(12), 1091–1098.
- Dalmau, J., Lancaster, E., Martinez-Hernandez, E., Rosenfeld, M. R., & Balice-Gordon, R. (2011). Clinical experience and laboratory investigations in patients with anti-NMDAR encephalitis. *Lancet Neurology*, 10(1), 63–74.
- Dyck, P. J., & Thomas, P. K. (2005). *Peripheral neuropathy*, 4th ed. (pp. 2027–2028). Philadelphia: Saunders.
- Hacohen, Y., Absoud, M., Hemingway, C., Jacobson, L., Lin, J. P., Pike, M., ... Lim, M. (2014). NMDA receptor antibodies associated with distinct white matter syndromes. *Neurology(R) Neuroimmunology & Neuroinflammation*, 1(1), e2.
- Han, C., Wang, Y., Jia, J., Ji, X., Fredrickson, V., & Ding, Y., ... Sun, Y. X. (2012). Bickerstaff's brainstem encephalitis, Miller Fisher syndrome and Guillain-Barre syndrome overlap in an asthma patient with negative anti-ganglioside antibodies. *BMC Research Notes*, 5, 295.
- Hatano, T., Shimada, Y., & Kono, A., Kubo, S., Yokoyama, K., Yoritaka, A., ... Hattori, N. (2011). A typical Miller Fisher syndrome associated with glutamate receptor antibodies. *BMJ Case Reports*, doi:10.1136/ bcr.08.2010.3228
- Hermans, G., De Jonghe, B., Bruyninckx, F., & Van den Berghe, G. (2008). Clinical review: Critical illness polyneuropathy and myopathy. *Critical Care*, 12(6), 238.
- Hideyama, T., Yamashita, T., Aizawa, H., Tsuji, S., Kakita, A., Takahashi, H., & Kwak, S. (2012). Profound downregulation of the RNA editing enzyme ADAR2 in ALS spinal motor neurons. *Neurobiology of Disease*, 45(3), 1121–1128.
- Hoftberger, R., van Sonderen, A., Leypoldt, F., Houghton, D., Geschwind, M., Gelfand, J., ... Dalmau, J. (2015). Encephalitis and AMPA receptor antibodies: Novel findings in a case series of 22 patients. *Neurology*, 84(24), 2403–2412.
- Ishikawa, Y., Ikeda, K., Murata, K., Hirayama, T., Takazawa, T., Yanagihashi, M., ... Iwasaki, Y. (2013). Ophthalmoplegia and flaccid paraplegia in a patient with anti-NMDA receptor encephalitis: A case report and literature review. *Internal Medicine*, 52(24), 2811–2815.
- Joubert, B., Kerschen, P., Zekeridou, A., Desestret, V., Rogemond, V., Chaffois, M. O., ... Honnorat, J. (2015). Clinical spectrum of encephalitis associated with antibodies against the alpha-amino-3-hydroxy-5methyl-4-isoxazolepropionic acid receptor: Case series and review of the literature. JAMA Neurology, 72(10), 1163–1169.
- Kaida, K., Kanzaki, M., Morita, D., Kamakura, K., Motoyoshi, K., Hirakawa, M., & Kusunoki, S. (2006). Anti-ganglioside complex antibodies in Miller Fisher syndrome. *Journal of Neurology, Neurosurgery and Psychiatry*, 77(9), 1043–1046.
- Katirji, B. (2002). Neuromuscular disorders in clinical practice (pp. 1305– 1306). Boston: Butterworth-Heinemann.
- Khan, J., Harrison, T. B., Rich, M. M., & Moss, M. (2006). Early development of critical illness myopathy and neuropathy in patients with severe sepsis. *Neurology*, 67(8), 1421–1425.
- Köhler, A., Hofstadt-van Oy, U., Pötzl, U., Wandinger, K. P., Weis, J., Oschmann, P. (2012). A 58-year-old female with encephalopathy and acute axonal and severe autonomic neuropathy of undetermined cause developing ovarian carcinoma and NMDA-receptor antibodies 33 months later. *Journal of Neurology*, 259(1), S99–S100.
- Lai, M., Hughes, E. G., Peng, X., Zhou, L., Gleichman, A. J., Shu, H., ... Dalmau, J. (2009). AMPA receptor antibodies in limbic encephalitis alter synaptic receptor location. *Annals of Neurology*, 65(4), 424–434.

WILEY

- Liba, Z., Kayserova, J., Elisak, M., Marusic, P., Nohejlova, H., Hanzalova, J., ... Sediva, A. (2016). Anti-N-methyl-D-aspartate receptor encephalitis: The clinical course in light of the chemokine and cytokine levels in cerebrospinal fluid. *Journal of Neuroinflammation*, 13(1), 55.
- Odaka, M., Yuki, N., Yamada, M., Koga, M., Takemi, T., Hirata, K., & Kuwabara, S. (2003). Bickerstaff's brainstem encephalitis: Clinical features of 62 cases and a subgroup associated with Guillain-Barre syndrome. *Brain*, 126(Pt 10), 2279–2290.
- Ogata, H., Matsuse, D., Yamasaki, R., Kawamura, N., Matsushita, T., Yonekawa, T., ... Kira, J. (2016). A nationwide survey of combined central and peripheral demyelination in Japan. *Journal of Neurology*, *Neurosurgery and Psychiatry*, 87(1), 29–36.
- Peng, X., Hughes, E. G., Moscato, E. H., Parsons, T. D., Dalmau, J., & Balice-Gordon, R. J. (2014). Cellular plasticity induced by anti-AMPA receptor encephalitis antibodies. *Annals of Neurology*, 77(3), 381–398.
- Pohley, I., Roesler, K., Wittstock, M., Bitsch, A., Benecke, R., & Wolters, A. (2015). NMDA-receptor antibody and anti-Hu antibody positive paraneoplastic syndrome associated with a primary mediastinal seminoma. *Acta Neurologica Belgica*, 115(1), 81–83.
- Pruss, H., Hoffmann, C., Stenzel, W., Saschenbrecker, S., & Ebinger, M. (2014). A case of inflammatory peripheral nerve destruction antedating anti-NMDA receptor encephalitis. *Neurology(R) Neuroimmunology & Neuroinflammation*, 1(2), e14.
- Saiz, A., Dalmau, J., Butler, M. H., Chen, Q., Delattre, J. Y., De Camilli, P., & Graus, F. (1999). Anti-amphiphysin I antibodies in patients with paraneoplastic neurological disorders associated with small cell lung carcinoma. *Journal of Neurology, Neurosurgery and Psychiatry, 66*(2), 214–217.
- Samejima, S., Tateishi, T., Arahata, H., Shigeto, H., Ohyagi, Y., & Kira, J. (2010). A case of anti-Hu antibody- and anti-GluR epsilon2 antibody-positive paraneoplastic neurological syndrome presenting with limbic encephalitis and peripheral neuropathy. *Rinsho Shinkeigaku*, 50(7), 467–472.
- Spalloni, A., Nutini, M., & Longone, P. (2013). Role of the N-methyl-daspartate receptors complex in amyotrophic lateral sclerosis. *Biochimica* et Biophysica Acta, 1832(2), 312–322.

- Titulaer, M. J., Hoftberger, R., lizuka, T., Leypoldt, F., McCracken, L., Cellucci, T., ... Dalmau, J. (2014). Overlapping demyelinating syndromes and anti-N-methyl-D-aspartate receptor encephalitis. *Annals of Neurology*, 75(3), 411–428.
- Tojo, K., Nitta, K., Ishii, W., Sekijima, Y., Morita, H., Takahashi, Y., ... Ikeda, S. (2011). A young man with anti-NMDAR encephalitis following Guillain-Barre syndrome. *Case Reports in Neurology*, 3(1), 7–13.
- Tomiyama, M., RodriguezPuertas, R., Cortes, R., Christnacher, A., Sommer, B., Pazos, A., ... Mengod, G. (1996). Differential regional distribution of AMPA receptor subunit messenger rnas in the human spinal cord as visualized by in situ hybridization. *Neuroscience*, 75(3), 901–915.
- Tuzun, E., Zhou, L., Baehring, J. M., Bannykh, S., Rosenfeld, M. R., & Dalmau, J. (2009). Evidence for antibody-mediated pathogenesis in anti-NMDAR encephalitis associated with ovarian teratoma. Acta Neuropathologica, 118(6), 737–743.
- Wei, Y. C., Liu, C. H., Lin, J. J., Lin, K. J., Huang, K. L., Lee, T. H., ... Huang, C. C. (2013). Rapid progression and brain atrophy in anti-AMPA receptor encephalitis. *Journal of Neuroimmunology*, 261(1–2), 129–133.
- Zekeridou, A., McKeon, A., & Lennon, V. A. (2016). Frequency of synaptic autoantibody accompaniments and neurological manifestations of thymoma. JAMA Neurology, 73(7): 853–859.
- Zifko, U. A., Zipko, H. T., & Bolton, C. F. (1998). Clinical and electrophysiological findings in critical illness polyneuropathy. *Journal of the Neurological Sciences*, 159(2), 186–193.

How to cite this article: Wei Y-C, Huang C-C, Liu C-H, Kuo H-C, Lin J-J. Peripheral neuropathy in limbic encephalitis with anti-glutamate receptor antibodies: Case report and systematic literature review. *Brain Behav.* 2017;7:e00779. https://doi.org/10.1002/brb3.779