

A 71-year-old woman with recurrent falls and confusion

Mansoor Mehmood MD¹, Omar N Nadhem MD¹, Faisal A Khasawneh MD²

CASE PRESENTATION

A 71-year-old African-American woman presented to the authors' hospital with recurrent falls and confusion. She reported fatigue, loss of appetite and weight loss that had been progressing over several months. In the two days before her presentation, she felt dizzy and the family noticed intermittent confusion. She denied fever, respiratory or urinary symptoms. She reported chronic constipation but no abdominal pain or vomiting. Her medical history was significant for rheumatoid arthritis (RA) and hypertension. The patient's RA had never been treated, despite disease progression over the years; meanwhile, her hypertension was well controlled on hydrochlorothiazide and amlodipine. The patient denied smoking, alcohol abuse or illicit drug use. She also denied any recent medical procedures or dental work.

On examination, she was afebrile, with a temperature of 37.4°C and a blood pressure of 96/58 mmHg. Her heart rate was 92 beats/min and her oxygen saturation was 94% on room air. She was cachectic with no lymphadenopathy. She was edentulous with no gum line swelling or tenderness. Her skin was intact, with no bruising or rashes. She had clear lung fields, regular heart sounds without murmurs and soft abdomen with no organomegaly. She had obvious chronic joint deformities related to her RA. Her neurological examination was nonfocal.

Laboratory test results revealed a hemoglobin level of 98 g/L and white blood cell count of 10.6×10^9 cells/L. Chemistry tests showed a creatinine level of 106.1 $\mu\text{mol/L}$ and albumin level of 19.0 g/L; alkaline phosphatase, total bilirubin and liver transaminase levels were normal. Computed tomography scans of the brain were negative. Urinalysis and chest x-ray were negative. The anaerobic bottles of the blood culture sets obtained on admission were observed to be positive after 24 h. The Gram stain of the positive bottles is shown in Figure 1.

What is your diagnosis?

DIAGNOSIS

The Gram stain showed Gram-positive bacilli that were identified to be *Clostridium perfringens*. The bacterium grew in the automatic blood culture system VersaTrek (TREK Diagnostic Systems, USA) and was identified using the Microscan WalkAway Plus system (Siemens, Germany). Antibiotic susceptibility testing was not performed on the isolated bacteria because the authors' clinical laboratory did not have the capability to perform such testing on anaerobic bacteria. The patient was started on benzathine penicillin G and clindamycin. The patient's history and physical examination was not suspicious for soft tissue, odontogenic or procedural sources of this infection. Based on the above, an underlying abdominal or pelvic pathology, especially a malignancy, was suspected. She underwent computed tomography scan of the abdomen and pelvis with contrast as well as colonoscopy that were negative. She completed a 14-day course of the above-mentioned

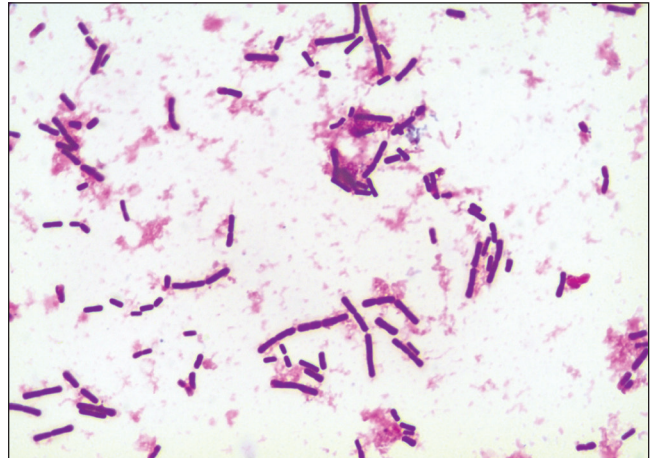

Figure 1) Gram stain of the positive anaerobic blood culture bottle showing Gram-positive boxcar-shaped bacilli

antibiotics with no side effects. The patient's cachexia and chronic constitutional complaints were attributed to undiagnosed depression and she continues to be followed in the outpatient clinic.

DISCUSSION

Bacteremia due to obligate anaerobes is uncommon. *Clostridium* species account for <1% of positive blood cultures and are second to *Bacteroides* among isolated anaerobes (1-3). *C perfringens* is the most commonly isolated *Clostridium* species in blood cultures. A retrospective population-based surveillance in Calgary, Alberta, identified 904 cases of anaerobic bacteremia between 2000 and 2008, with an overall population incidence of 8.7 per 100,000 per year (1). The most commonly identified bacteria were *Bacteroides fragilis*, *Clostridium non-perfringens* species, *Peptostreptococcus* species and *C perfringens*, respectively.

Clostridium species are nonmotile, obligate anaerobic Gram-positive bacteria that are capable of forming endospores and are ubiquitous in nitrate-rich environments, such as sewage and soil, as well as in the intestinal tract of humans and animals (2).

C perfringens has been implicated in causing a wide variety of clinical syndromes ranging from skin and soft tissue infections and gas gangrene, to gastroenteritis and enteritis necroticans (3-6).

After acquiring the bacteria, or its spores, from exogenous or endogenous sources, and in the presence of suitable anaerobic conditions, *C perfringens* vegetates and multiplies rapidly, producing a wide variety of toxins that mediate its pathogenicity. Those toxins include

¹Department of Internal Medicine; ²Section of Infectious Diseases, Department of Internal Medicine, Texas Tech University Health Sciences Center, Amarillo, Texas, USA

Correspondence: Dr Faisal A Khasawneh, Section of Infectious Diseases, Department of Internal Medicine, Texas Tech University Health Sciences Center, 1400 South Coulter Street, Amarillo, Texas 79106, USA. Telephone 806-354-5480, fax 806-354-5765, e-mail faisal.khasawneh@ttuhsc.edu

cytolytic enzymes, enterotoxins, collagenases, proteases and other necrotoxins (7-9).

Clinical correlates determine the exact significance of clostridial bacteremia. It may be a transient bacteremia or, potentially, a pseudo-bacteremia (a contaminant), if the patient had no risk factors or symptoms and signs consistent with an infection (10). More commonly, however, it is a life-threatening event, and the patient is profoundly septic and at high risk for death (10,11). Furthermore, it can be a surrogate of underlying malignancy necessitating further investigation (4).

Reported *C. perfringens* bacteremia risk factors include neutropenia and other immunocompromising disorders, advanced age, hemodialysis and inflammatory bowel diseases (12-16). Poorly attended traumatic wounds and suboptimal surgical techniques can also put the patient at risk for this infection (5,7,8). This bacteremia has rarely complicated routine colonoscopy, evacuating molar pregnancy, choledocholithiasis and strongyloidiasis (9,12-14). It is noteworthy that a substantial number of patients with *C. perfringens* bacteremia do not have an obvious source (15).

The presentation of *C. perfringens* bacteremia is nonspecific and depends on disease severity, concomitant infection and organ systems involvement. Nausea, vomiting, abdominal pain, jaundice, loss of appetite and melena are common complaints (5). Other common findings include fever, hypotension and elevated white blood cell counts. A classical picture of *C. perfringens* septicemia has been described in elderly patients with underlying malignancy, and encompasses abdominal pain and septic shock complicated by severe anemia due to massive intravascular hemolysis caused by a specific clostridial toxin (alpha toxin). Reported mortality rates for the latter condition range from 70% to 100% (16).

REFERENCES

- Ngo JT, Parkins MD, Gregson DB, et al. Population-based assessment of the incidence, risk factors, and outcomes of anaerobic bloodstream infections. *Infection* 2013;41:41-8.
- Heikinheimo A, Lindstrom M, Granum PE, Korkeala H. Humans as reservoir for enterotoxin gene – carrying *Clostridium perfringens* type A. *Emerg Infect Dis* 2006;12:1724-9.
- Leal J, Gregson DB, Ross T, Church DL, Laupland KB. Epidemiology of *Clostridium* species bacteremia in Calgary, Canada, 2000-2006. *J Infect* 2008;57:198-203.
- Rechner PM, Agger WA, Mruz K, Cogbill TH. Clinical features of clostridial bacteremia: A review from a rural area. *Clin Infect Dis* 2001;33:349-53.
- Fujita H, Nishimura S, Kurosawa S, Akiya I, Nakamura-Uchiyama F, Ohnishi K. Clinical and epidemiological features of *Clostridium perfringens* bacteremia: A review of 18 cases over 8 year-period in a tertiary care center in metropolitan Tokyo area in Japan. *Intern Med* 2010;49:2433-7.
- Juntermanns B, Radunz S, Heuer M, et al. Fulminant septic shock due to *Clostridium perfringens* skin and soft tissue infection eight years after liver transplantation. *Ann Transplant* 2011;16:143-6.
- Chen YM, Lee HC, Chang CM, Chuang YC, Ko WC. *Clostridium* bacteremia: Emphasis on the poor prognosis in cirrhotic patients. *J Microbiol Immunol Infect* 2001;34:113-8.
- Tabarelli W, Bonatti H, Cejna M, Hartmann G, Stelzmueller I, Wenzl E. *Clostridium perfringens* liver abscess after pancreatic resection. *Surg Infect (Larchmt)* 2009;10:159-62.
- Adams BN, Lekovic JP, Robinson S. *Clostridium perfringens* sepsis following a molar pregnancy. *Am J Obstet Gynecol* 2014;210:e13-4.
- Yang CC, Hsu PC, Chang HJ, Cheng CW, Lee MH. Clinical significance and outcomes of *Clostridium perfringens* bacteremia – a 10-year experience at a tertiary care hospital. *Int J Infect Dis* 2013;17:e955-60.
- Shah M, Bishburg E, Baran DA, Chan T. Epidemiology and outcomes of clostridial bacteremia at a tertiary-care institution. *ScientificWorldJournal* 2009;9:144-8.
- Shea YF, Chau KM, Hung IF, Chu LW. Strongyloidiasis in a nonagenarian who previously worked in conservancy services. *Hong Kong Med J* 2013;19:74-6.
- Kunz AN, Riera D, Hickey P. Case of *Clostridium perfringens* bacteremia after routine colonoscopy and polypectomy. *Anaerobe* 2009;15:195-6.
- Atia A, Raiyani T, Patel P, Patton R, Young M. *Clostridium perfringens* bacteremia caused by choledocholithiasis in the absence of gallbladder stones. *World J Gastroenterol* 2012;18:5632-4.
- Nelson RM, Wilson RF, Osmer RL. *Clostridium perfringens* bacteremia. Opportunist or killer? *Am Surg* 1985;51:301-3.
- Pirrota MT, Bucalossi A, Forconi F, et al. Massive intravascular hemolysis: A fatal complication of *Clostridium perfringens* septicemia in a patient with acute lymphoblastic leukemia. *Leuk Lymphoma* 2005;46:793.
- Rajendran G, Bothma P, Brodbeck A. Intravascular haemolysis and septicaemia due to *Clostridium perfringens* liver abscess. *Anaesth Intensive Care* 2010;38:942-5.

DISCLOSURES: The authors have no conflicts of interest to declare.
