



Spine and Sacroiliac Joints Lesions on Magnetic Resonance Imaging in Early Axial-Spondyloarthritis During 24-Months Follow-Up (Italian Arm of SPACE Study)

Mariagrazia Lorenzin¹, Augusta Ortolan¹, Mara Felicetti¹, Stefania Vio², Marta Favero¹, Pamela Polito¹, Carmelo Lacognata², Vanna Scapin², Andrea Doria¹ and Roberta Ramonda^{1*}

¹ Rheumatology Unit, Department of Medicine–DIMED, University of Padova, Padova, Italy, ² Radiology Unit, University of Padova, Padova, Italy

OPEN ACCESS

Edited by:

Erminia Mariani, University of Bologna, Italy

Reviewed by:

Maria Sole Chimenti, Policlinico Tor Vergata, Italy Ennio Lubrano, University of Molise, Italy

*Correspondence: Roberta Ramonda roberta.ramonda@unipd.it

Specialty section:

This article was submitted to Autoimmune and Autoinflammatory Disorders, a section of the journal Frontiers in Immunology

> Received: 17 December 2019 Accepted: 22 April 2020 Published: 15 May 2020

Citation:

Lorenzin M, Ortolan A, Felicetti M, Vio S, Favero M, Polito P, Lacognata C, Scapin V, Doria A and Ramonda R (2020) Spine and Sacroiliac Joints Lesions on Magnetic Resonance Imaging in Early Axial-Spondyloarthritis During 24-Months Follow-Up (Italian Arm of SPACE Study). Front. Immunol. 11:936. doi: 10.3389/fimmu.2020.00936 **Objectives:** Our study aimed to identify: (1) the prevalence of spine and pelvis magnetic resonance imaging (MRI-spine and MRI-SIJ) inflammatory and structural lesions in patients (pts) with a diagnosis of axial spondyloarthritis (axSpA); (2) the predictive factors for a severe disease pattern with a higher probability of radiographic progression.

Materials and Methods: Seventy-five pts with low back pain (LBP) (\geq 3 months, \leq 2 years, onset \leq 45 years) underwent physical examination, questionnaires, laboratory tests, X-rays, MRI-spine, and MRI-SIJ at baseline (T0) and during a 24-months follow-up. Two expert rheumatologists made axSpA diagnosis and classification (according ASAS criteria). MRI-spine, MRI-SIJ and X-rays were scored independently by 2 readers following the SPARCC, mSASSS, and mNY-criteria. According to ASAS criteria, 21 pts fulfilled imaging arm only and 29 clinical arm with/without imaging arm; 25 pts did not fulfill ASAS criteria.

Results: At T0 the mean \pm SD LBP onset was 28.51 \pm 8.05 years, 45.3% pts were male, 38.7% were HLA-B27+; 56% showed bone marrow oedema (BMO) at MRI-spine and 64% at MRI-SIJ. Signs of enthesitis were found in 58% pts in the thoracic spine. Eighteen (24%) pts presented BMO at MRI-spine with a negative MRI-SIJ. The prevalence of BMO lesions and the SPARCC SIJ and spine score decreased during the follow-up in the 2 cohorts meeting ASAS criteria. An early onset of LBP, a lower use of NSAIDs, a BASDAI>4 were identified as predictors of spine structural damage; the high SPARCC SIJ score appeared to be a predictor of SIJ structural damage. A higher mSASSS was predicted by a lower age of onset of LBP. Predictor of higher SPARCC spine was a higher NSAIDs and of higher SPARCC SIJ score the HLA-B27 positivity with increased inflammatory biomarkers.

Conclusions: At T0 a significant prevalence of BMO lesions was observed both in SIJ and spine, with predominant involvement of thoracic district. Since positive MRI-spine

1

images were observed in the absence of sacroiliitis, these findings seem to be relevant in the axSpA diagnosis. Early age of disease onset, long duration of LBP, increased inflammatory biomarkers, higher use of NSAIDs, male gender, HLA-B27 positivity, SPARCC SIJ score>2 appeared predictors of radiological damage and activity.

Keywords: diagnostic imaging, inflammatory biomarkers, low back pain, spine, disease process

INTRODUCTION

Spondyloarthritis (SpA) is a group of chronic inflammatory rheumatic diseases that share overlapping features and can be subdivided into axial SpA (axSpA) and peripheral SpA (pSpA) (1-3). AxSpA mainly affects the spine and the sacroiliac joints (SIJ), has an early onset at young age and can be further subdivided between non-radiographic (nr-axSpA) and radiographic axSpA (r-axSpA), the latter also known as ankylosing spondylitis (AS) (2). With the development of new effective treatment strategies, the need to identify patients in an earlier stage of disease has increased (3, 4). Early onset nr-axSpA may present as a very active disease with axial pain symptoms responding quickly and effectively to therapy. Therefore, the identification of these early forms becomes a priority in order to establish the most appropriate treatment (1, 3). The Assessment of SpondyloArthritis International Society (ASAS) has established classification criteria to identify patients with early stage axSpA (3); the imaging arm of the criteria requires the presence of sacroiliitis on magnetic resonance imaging (MRI) or on X-rays in addition to one SpA feature for patients with chronic low back pain (LBP) with onset \leq 45 years of age. Conventional X-rays of SIJ, still frequently used to detect sacroiliitis, do not appear to provide adequate information to classify patients with suspected early axSpA, as they detect only structural bone damage, indicative of a more advanced disease stage (3, 5). Thus, MRI represents an important additional screening option since it can detect inflammatory lesions of SIJ in patients with early-onset axSpA without evidence of radiographic sacroiliitis (6). Positive MRI-SIJ scans were defined by the ASAS/Outcome Measures in Rheumatology MRI working group (ASAS/OMERACT) as the presence of inflammatory lesions such as bone marrow edema (BMO) which is highly suggestive of SpA (6) (Figures 1A,B). Whether structural SIJ lesions should be added to this definition and whether structural and inflammatory spinal lesions could contribute to detecting axSpA remains a matter of debate (7). Inflammatory spinal lesions on MRIs may nevertheless occur in the absence of SIJ involvement (8, 9). These lesions include BMO adjacent to vertebral endplates at the attachment of the annulus fibrosus to the vertebral rim and at the insertion of anterior and posterior longitudinal ligaments, both within the facet joints (Figures 2A,B). Since there is evidence that spondylitis may also occur prior to -or even without- sacroiliitis, it was deemed important to define the characteristics of a MRI-spine considered positive for inflammation. The ASAS/OMERACT working group thus defined MRI-spine criteria of inflammatory lesions (spondylitis) and structural changes (fat deposition) (7). Imaging of the thoracic spine, often involved in axSpA, has instead not yet been taken into consideration in evaluation of structural damage (10–12). The goal of this study was to determine the prevalence of spine and SIJ lesions on MRI and their correlation with clinical and disease activity indices in patients with early axSpA included in the *SpondyloArthritis-Caught-Early* (SPACE) Italian cohort at baseline (T0) and during a 24-months follow-up. Secondary objectives included evaluation of: (a) the role of imaging in the diagnostic process of axSpA with or without SIJ involvement; (b) evolution of MRI features over time and their relationship to radiographic damage; (c) predictors of radiological progression and severe disease.

MATERIALS AND METHODS

Patients

The SPACE study is an on-going observational prospective cohort multi-center study II level evidence (Netherlands, Norway, Sweden, Italy). Patients who were at least 16 years old, suffering by chronic inflammatory LBP (≥ 3 months, ≤ 2 years, onset < 45 years) of unknown origin and referred to a rheumatologist were included. In the present study only patients from our center were considered. Approval by local Medical Ethics Committee (Azienda Ospedaliera di Padova [approval no. 2438P]) was obtained. Informed consent was required from the patients prior to inclusion. Eligible patients underwent physical examinations and laboratory tests following a standardized protocol at baseline (T0) and at 6, 12, 24 months (T6, T12, T24). The patients also completed questionnaires on disease activity, physical functioning, pain and disease-related impairment. SIJ and spinal plain radiographs and MRIs were performed at T0, T12 and T24. Axial pain and MRI lesions were localized in 4 sites: cervical/thoracic/lumbar spine and SIJ. X-rays and MRI images were read by two expert radiologists (SV and VS), while 2 experienced rheumatologists (RR and ML) made axSpA diagnosis and classified subjects according to ASAS criteria (3). The patients were subdivided into three cohorts: those fulfilling only the imaging arm of ASAS axSpA criteria (axSpA imaging arm), those fulfilling the clinical arm of ASAS axSpA criteria in presence/absence of imaging arm (axSpA clinical±imaging arm) and those not fulfilling ASAS axSpA criteria (not full ASAS axSpA). A detailed description of the recruitment and clinical assessment of the SPACE cohort has previously been published (13, 14). At T0 all the patients were being treated with non-steroidal anti-inflammatory drugs (NSAIDs). Afterwards, patients were being treated according to best clinical practice, with no limitation on pharmacological treatments, physical therapies or other treatments.

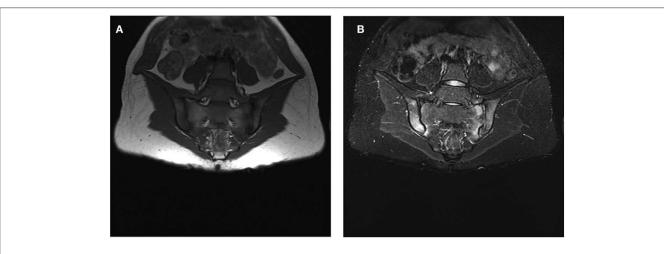

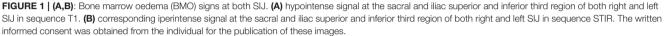

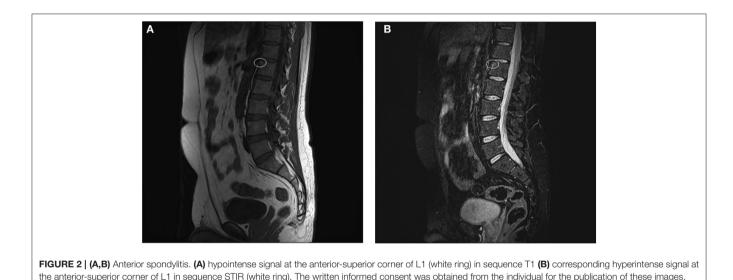

Methods

Physician Clinical, Questionnaires', and Biochemical Assessments

The clinical evaluation focused on an examination of the spine, SIJ and entheses, using the *Bath Ankylosing Spondylitis Metrology Index (BASMI)* and the *Maastricht Ankylosing enthesitis Spondilities Score (MASES)*. The patients' disease activity and physical functioning were assessed using self-reported questionnaires and composite indices: the *Bath Ankylosing Spondylitis Disease Activity Index (BASDAI)*, the *Bath Ankylosing Spondylitis Functional Index (BASDAI)*, the *Bath Ankylosing Spondylitis Functional Index (BASFI)*, the *Ankylosing Spondylitis Gisease activity score (ASDAS)*, the *Visual Analogue Scale (VAS) pain*, the *VAS night pain*, the *VAS disease activity*, the *Bath Ankylosing Spondylitis Patient Global Score (BASG1)*, the *BASG2*, the *Health Assessment Questionnaire (HAQ)*. Biochemical parameters included the erythrocyte sedimentation

rate (ESR) (Westergren method in mm after 1 h; normal range 0–15 mm/h) and C-reactive protein (CRP) (ELISA in mg/l; Research & Diagnostic Systems, Inc., expressed in mg/L, normal range 0–6 mg/L). DNA was also collected to perform HLA-B (complement-dependent microlymphocytic assay). Bank serum was be stored at -70C. Serum for the assays was separated by centrifugation at 3,000 rpm for 10 min. All blood samples were analyzed twice using the same method.

MRI and Radiographs Assessments

MRI-SIJ and MRI-spine were performed using a 1.5 T scanner Magnetom Harmony, Siemens AG Medical Solutions, Munich, with phased-array surphace coil, acquiring T1-weighted turbo spin echo (T1TSE; TR 583/TE 9.4) and short-tau inversion recovery (STIR; TR 2980/TE47) sequences. The coronal oblique and sagittal views of the SIJ and spine were taken, with a slice

thickness of 4 mm. Lateral view radiographs of the cervical and lumbar spine and anterior-posterior view radiographs of the pelvis were taken. The images were obtained with a Philips vertical bucky, with a focus-film distance of 140 cm, film size of 18×43 cm. MRI images were analyzed according to ASAS/OMERACT criteria (6, 7). The inflammatory positive MRI images were scored using the Spondyloarthritis Research Consortium of Canada (SPARCC) score (15, 16). For spine and SIJ X-rays the Stoke Ankylosing Spondylitis Spinal Score (SASSS) system modified by Creemers (mSASSS) (10) and mNY criteria (5) were used. All readers were blinded for clinical and laboratory data, and for the results of the other imaging methods. The temporal sequence of the images was unblinded to radiologists for the scoring. When two readers (SV and VS) both scored an SIJ image positive according to ASAS/OMERACT and mNY, the image was considered positive. In case of disagreement, an adjudicator was introduced (CL). If the primary readers agreed on a positive (or negative) MRI-SIJ, the mean SPARCC scores were calculated based on the scores of these primary readers. In cases of disagreement, the mean scores were based on the consensus scores of the adjudicator and 1 primary reader. A similar process was followed for calculating the mean SPARCC scores in the MRI-spine. The adjudicator (CL) was also introduced in case of disagreement between the readers regarding the presence/absence of spine radiological lesions on X-rays. In cases of agreement, the mean score between the 2 readers was calculated for mSASSS. Intra and inter-observer reliability was assessed.

Statistical Analysis

The Cohen's Kappa test was used to assess the intra and interobservational reliability between the two rheumatologists and radiologists. The non-parametric Kruskal-Wallis test (one-way ANOVA for ranks) for repeated measurements followed by the Dunn's multiple Comparison test were used to compare the clinical (BASMI, MASES), bioumoral (ESR, CRP), functional (BASFI, HAQ, BASG1, BASG2, VAS pain, VAS night pain, VAS disease activity) and disease activity indices (BASDAI, ASDAS) at T0, T6, T12 and T24. The same method was used to compare the imaging scores (mSASSS, score SIJ mNY, SPARCC SIJ, and SPARCC spine) at T0, T12 and T24 in all patients and among the three cohorts (axSpA imaging arm, axSpA clinical±imaging arm and not full ASAS axSpA). A linear regression analysis was performed to identify baseline predictors of inflammation and radiological progression of the disease evaluated using as outcomes mSASSS, score SIJ mNY, SPARCC SIJ and SPARCC spine indices at T24. The following independent variables were considered in the univariable analysis: female sex, age of LBP onset, duration of LBP, presence of HLA-B27, elevated inflammation indices, BASDAI>4, use of NSAIDs, SPARCC SIJ score>2. The significant independent variables (p < 0.1) at univariable analysis were introduced in the multivariable models. The radiographic progression of SIJ from T0 to T24 was defined as (17): (1) transition from nr-axSpA to r-axSpA according to the mNY criteria; (2) change of >1 degree of sacroiliitis but ignoring the transition from degree 0 to 1 of sacroiliitis. The radiographic progression of the spine from T0 to T24 was defined as (18) an increase in mSASSS score >2 over the course of 2 years of observation. All statistical analyses were performed using the SPSS 13.0 program (SSPS Inc, IL, USA). The values of p < 0.05 were considered statistically significant.

RESULTS

Seventy-five patients with chronic inflammatory LBP were enrolled. According to the ASAS criteria for axSpA, 21 (28%) patients were classified as axSpA imaging arm, 29 (38.7%) patients as axSpA clinical±imaging arm and 25 (33.3%) patients as not full ASAS criteria for axSpA. The agreement between the two clinicians was good (k 0.75). The average age at LBP onset was 28.51 \pm 8.05 years, 45.3% were male, 38.7% were HLA-B27+. Thirty-nine (52%) of patients presented an exclusive axial involvement, while 36 (48%) of patients also had peripheral involvement. A high prevalence of psoriasis and heel enthesitis was observed (33.3 and 72%, respectively). Other characteristics of the patients, including typical SpA features, have been reported in Table 1 and have previously been published (19). Out of all 75 patients, 37.3, 56, 100, and 64%, respectively, complained of cervical/thoracic/lumbar/buttock pain. We found a higher prevalence of HLA-B27, male gender, uveitis, increased serological markers and alternating buttock pain among subjects with MRI-SIJ+ for BMO lesions; instead a higher prevalence of inflammatory bowel diseases (IBD) in those with MRI-spine+ for BMO lesions. The other SpA features were comparable between subjects with MRI-SIJ+ and/or MRI-spine+ (Table 1). The clinical (MASES, BASMI), disease activity (BASDAI, ASDAS), functional (HAQ, BASFI, VAS pain, VAS pain night, VAS disease activity, BASG1, BASG2) indices as well as inflammatory biomarkers (ESR, CRP) were analyzed and measured at T0, T6, T12, and T24. Out of all 75 patients, 90.7% were evaluated at T6, of these 78.7% patients at T12, of these 72% at T24.

(A) The Prevalence of the Inflammatory and Structural Lesions on MRI at T0

The inter-observer reliability of MRI-SIJ and MRI-spine between two expert readers was good to moderate (kappa 0.75 for inflammatory lesions and 0.62 for structural lesions on MRIspine; kappa 0.76 for inflammatory lesions and 0.64 for structural lesions on MRI-SIJ, respectively). The inter-observer reliability of X-rays was good (kappa 0.81 for spine radiological lesions and kappa 0.79 for SIJ radiological lesions). Moreover, intraobserver reliability was good for all spine and SIJ images on X-rays and MRI (respectively, kappa 0.78 for spine and 0.84 for SIJ on X-Rays and kappa 0.80 for spine and 0.82 for SIJ on MRI). Fifty-two (69.3%) patients presented structural and/or inflammatory lesions on MRI-SIJ at T0 (on the right SIJ in 63% of the patients and on left one in 59% of the patients). BMO lesions were observed in 48 (64%) patients (58% on the right SIJ and 50% on the left one) and structural lesions on MRI-SIJ in 33 (44%) patients (37% on the right SIJ and 30% on the left one). Fifty (66.7%) patients had inflammatory and/or structural lesions on the MRI-spine at T0. BMO lesions on the anterior corner of the spine were observed TABLE 1 | Baseline features of all LBP patients in relation to the presence of BME lesions on MRI-spine and on MRI-SIJ.

Baseline features of all patients with inflammatory LBP	Total patients n = 75	$MRI-SIJ + / MRI-SPINE \pm,$ $n = 48$	vs.	MRI-SIJ – / MRI-SPINE ±, n = 27	p§	MRI-SPINE + / MRI-SIJ ±, n = 44	vs.	MRI-SPINE – / MRI-SIJ ±, n = 31	p§
Age of onset LBP, mean (± SD)	28.51 (± 8.05)	28.44 (± 7.24)		28.63 (± 9.48)	ns	28.11 (± 7.92)		29.06 (± 8.33)	ns
Male, n (%)	34 (45.3%)	27 (56.25%)		7 (25.93%)	< 0.05	20 (45.45%)		14 (45.16%)	ns
Duration (months) di LBP, mean (\pm SD)	13.37 (± 6.14)	14.25 (± 6.38)		11.81 (± 5.47)	ns	13.77 (±.67)		12.81 (± 5.39)	ns
Only axial involvement, n (%)	39 (52%)	25 (52.08%)		14 (51.85%)	ns	25 (56.82%)		14 (45.16%)	ns
Axial and peripheral involvment, n (%)	36 (48%)	23 (47.92%)		13 (48.15%)	ns	19 (43.18%)		17 (54.84%)	ns
HLA-B27 positive, n (%)	29 (38.7%)	26 (54.17%)		3 (11.11%)	< 0.05	19 (43.18%)		10 (32.26%)	< 0.05
Positive family history of SpA, n (%)	35 (46.7%)	24 (50%)		11 (40.74%)	ns	20 (45.45%)		15 (48.39%)	ns
Peripheral arthritis, n (%)	34 (45.3%)	23 (47.92%)		11 (40.74%)	ns	19 (43.18%)		15 (48.39%)	ns
Psoriasis, n (%)	25 (33.3%)	17 (35.42%)		8 (29.63%)	ns	13 (29.55%)		12 (38.71%)	ns
Dactylitis, n (%)	15 (20%)	8 (16.67%)		7 (25.93%)	ns	5 (11.36%)		10 (32.26%)	ns
Heel enthesitis, n (%)	54 (72%)	33 (68.75%)		21 (77.78%)	ns	29 (65.91%)		25 (80.65%)	ns
Uveitis, n (%)	7 (9.3%)	7 (14.58%)		0 (%)	< 0.05	4 (9.09%)		3 (9.68%)	< 0.05
IBD, n (%)	9 (12%)	4 (8.33%)		5 (18.52%)	< 0.05	7 (15.91%)		2 (6.45%)	< 0.05
Preceding infections, n (%) t	4 (5.3%)	3 (6.25%)		1 (3.70%)	ns	2 (4.55%)		2 (6.45%)	ns
Good response to NSAIDs, n (%)	73 (97.3%)	47 (97.92%)		26 (96.30%)	ns	43 (97.73%)		30 (96.77%)	ns
Elevated CRP/ESR, n (%)	42 (56%)	29 (60.42%)		13 (48.15%)	< 0.05	24 (54.55%)		18 (58.06%)	ns
Cervical pain, n (%)	28 (37.3%)	16 (33.33%)		12 (44.44%)	ns	18 (40.91%)		10 (32.26%)	ns
Thoracic pain, n(%)	42 (56%)	31 (64.58%)		11 (40.74%)	ns	25 (56.82%)		17 (54.84%)	ns
Buttock pain, n (%)	48 (64%)	35 (72.92%)		13 (48.15%)	< 0.05	31 (70.45%)		17 (54.84%)	ns
Alternating buttock pain, n (%)	37 (49.3%)	29 (60.42%)		8 (29.63%)	< 0.05	26 (59.10%)		11 (35.48%)	< 0.05
Morning stiffness, n (%)	57 (76%)	37 (77.08%)		20 (74.07%)	ns	36 (81.82%)		21 (67.74%)	ns
Night pain, n(%)	71 (94.7%)	46 (95.83%)		25 (92.60%)	ns	43 (97.73%)		28 (90.32%)	ns
Sacroiliitis MRI *, n (%)	48 (64%)	48 (100%)		0 (0%)	< 0.05	29 (65.91%)		19 (61.29%)	< 0.05
Sacroiliitis x-ray **, n (%)	25 (33.3%)	19 (39.58%)		6 (22.22%)	< 0.05	17 (38.64%)		8 (25.81%)	< 0.05
Weight (kg), mean (± SD)	70.22 (± 16.15)	71.25 (± 15.87)		68.05 (± 16.98)	ns	66.60 (± 11.12)		75.5 (± 20.65)	ns
Height (cm), mean (\pm SD)	170.6 (± 8.67)	172.23 (± 8.73)		167.71 (± 7.91)	ns	170.41 (± 8.42)		170.88 (± 9.15)	ns

HLA-B27, human leukocyte antigen; LBP, low back pain; IBD, inflammatory bowel disease; CRP, C-reactive protein; ESR, erythrocyte sedimentation rate; MRI, magnetic resonance imaging; SpA, spondyloarthritis; SIJ, sacroiliac joints; NSAID, non-steroidal antiinflammatory drugs; MRI+, presence of inflammatory lesions; ±, presence or absence of inflammatory lesions.

*sacrolliitis on MRI according ASAS/EULAR criteria. **sacrolliitis on X-Rays according modified New York criteria (0–4).[†] balanitis, urethritis, or cervicitis. p§, anova (Kruskal Wallis) a t0: p < 0.05; SD = deviation standard.

TABLE 2 | The prevalence of inflammatory and structural lesions at T0 and T24 in three cohorts (axSpA imaging arm, axSpA clinical ± imaging arm, not full ASAS axSpA).

	T0 MRI evaluation		
	axSpA imaging arm	axSpA clinical \pm imaging arm	Not full ASAS axSpA
Total number of patients	21 (28%)	29 (38.7%)	25 (33.3%)
SIJ total lesions	21 (100%)	27 (93.1%)	4 (16%)
BMO lesions	21 (100%)	27 (93.1%)	0 (0%)
Sclerosis lesions	10 (47.6%)	14 (48.28%)	0 (0%)
Fatty lesions	7 (33.3%)	2 (6.9%)	4 (16%)
Erosions lesions	8 (38.1%)	3 (10.3%)	0 (0%)
Spine total lesions	20 (95.2%)	19 (65.5%)	11 (44%)
BMO lesions	18 (85.7%)	15 (51.7%)	9 (36%)
Enthesitis lesions	17 (80.9%)	19 (65.5%)	11 (44%)
Fatty lesions	6 (28.6%)	7 (24.1%)	4 (16%)
Sclerosis/syndesmophytes lesions	6 (28.6%)	6 (20.7%)	3 (12%)
Erosions lesions	2 (9.5%)	2 (6.9%)	1 (4%)

T24 MRI evaluation

axSpA imaging arm	axSpA clinical \pm imaging arm	Not full ASAS axSpA
16 (29.6%)	22 (40.7%)	16 (29.6%)
16 (100%)	15 (68.2%)	1 (6.3%)
9 (56.3%)	13 (59.1%)	0 (0%)
7 (43.8%)	10 (45.5%)	0 (0%)
6 (37.5%)	4 (18.2%)	1 (6.3%)
3 (18.8%)	2 (9.1%)	0 (0%)
11 (68.8%)	4 (18.2%)	7 (43.8%)
7 (43.8%)	5 (22.7%)	5 (31.3%)
7 (43.8%)	6 (27.3%)	7 (43.8%)
6 (37.5%)	4 (18.2%)	4 (25%)
7 (43.8%)	3 (13.6%)	2 (12.5%)
1 (6.3%)	2 (9.1%)	0 (0%)
	16 (29.6%) 16 (100%) 9 (56.3%) 7 (43.8%) 6 (37.5%) 3 (18.8%) 11 (68.8%) 7 (43.8%) 7 (43.8%) 6 (37.5%) 7 (43.8%)	16 (29.6%) 22 (40.7%) 16 (100%) 15 (68.2%) 9 (56.3%) 13 (59.1%) 7 (43.8%) 10 (45.5%) 6 (37.5%) 4 (18.2%) 3 (18.8%) 2 (9.1%) 11 (68.8%) 4 (18.2%) 7 (43.8%) 5 (22.7%) 7 (43.8%) 6 (27.3%) 6 (37.5%) 4 (18.2%) 7 (43.8%) 3 (13.6%)

MRI, magnetic resonance imaging; SIJ, sacroiliac joints; BMO, bone marrow oedema; axSpA, Axial Spondyloarthritis; T0, 0 months; T24, 24 months.

in 42 (56%) patients (cervical/thoracic/lumbar regions: 19, 39, and 33%, respectively). Structural spine lesions were detected in 28 (37.3%) patients (cervical/thoracic/lumbar regions: 18, 14, and 19%, respectively). Signs of enthesitis were found in 47 (62.7%) patients: (cervical/thoracic/lumbar spine: 8, 58, and 11%, respectively). At T0 18 patients (8 fulfilling *axSpA clinical±imaging arm* and 10 not fulfilling ASAS axSpA criteria) with inflammatory lesions on MRI-spine showed no abnormalities in SIJ, while 11 (14.7%) patients without active sacroiliitis on MRI-SIJ did not present MRI-spine lesions.

(B) The Prevalence and Type of MRI Lesions in the 3 Cohorts at T0 and T24

The prevalence of inflammatory and structural MRI lesions in the three cohorts is outlined in **Table 2**. As it could be expected, an increased prevalence of structural lesions on MRI-SIJ was found at T0 in the *axSpA imaging arm* and *axSpA clinical±imaging arm* compared to those who did *not fulfill ASAS axSpA criteria*. In the cohorts who met axial ASAS criteria, a higher prevalence of

inflammatory and structural spinal lesions was observed, as well as a decrease of MRI lesions during the follow-up period.

(C) Analysis of Clinical, Serological, Disease Activity, Imaging Indices in Overall Patients, and in the 3 Cohorts Over 24 Months Follow-Up

All indices (values expressed as mean and standard deviation-SD), analyzed by Kruskal-Wallis test are reported in **Table 3** [data previously published elsewhere (19)]. Considering the whole population, a significant decrease in the following variables was noted from T0 to T24: MASES (p = 0.008), BASG1 (p = 0.02), BASG2 (p < 0.0001), HAQ (p = 0.0002), VAS pain (p = 0.01), VAS pain night (p = 0.04), VAS disease activity (p = 0.05), BASFI (p = 0.02), BASDAI (p < 0.0001), ASDAS (p < 0.0001). Conversely, BASMI, ESR, and CRP did not significantly decrease. Considering the patients subdivided in the 3 cohorts, a downward trend in all functional and disease activity indices was observed, which in some cases was significant

TABLE 3 | Clinical, functional, disease activity, and serological indices values from T0 to T24 in the whole group of patients (n = 75) and in three cohorts (axSpA imaging arm, axSpA clinical \pm imaging arm, not full ASAS axSpA).

	I	BASMI	MASES	BASFI	HAQ	BASG1	BASG2	VAS pain	VAS dis act	VAS pain N	BASDAI	ASDAS	ESR	CRP
axSpA imaging arm	TO	1 (1.18)	3.33 (2.65)	17.43 (20.21)	0.34 (0.53)	3.43 (2.79)	5.71 (3.02)	3.48 (2.82)	3.81 (3.03)	3.24 (3.33)	39.50 (25.99)	2.29 (0.86)	17.52 (12.98)	4.81 (3.61)
	T6 0.	80 (1.15)	3.30 (2.85)	17.95 (22.52)	0.21 (036)	3.15 (2.87)	4.80 (2.48)	3.40 (2.72)	3.35(2.91)	2.90 (2.92)	29.17 (26.19)	2.14 (0.98)	13.55(11.59)	3.04 (2.01)
	T12 0.	39 (0.78)	3.06 (2.98)	12.67 (12.82)	0.15 (0.31)	2.01(2.03)	3.71 (2.44)	3.47 (2.61)	3.18 (2.74)	2.06 (2.34)	29.06 (26.71)*	1.78 (0.87)*	15.06 (10.23)	4.06 (2.98)
	T24 0.	44 (0.63)	2.06 (2.11)*	9.25 (8.12)**	0.14 (0.38)**	2.29 (2.23)*	2.71 (2.64)**	1.75 (1.77)*	1.81 (1.71)*	1.56 (1.93)*	18.72 (18.25)**	1.36 (0.56)**	11.13(5.73)**	3.13 (1.31)
axSpA clinical \pm imaging arm	TO 0.	76 (1.02)	3.41 (2.35)	13.680 (15.14)	0.30 (0.38)	3.52 (2.77)	5.10 (2.77)	4.10 (2.97)	4.07 (3.15)	4.17 (3,57)	44.27 (25.03)	2.61 (0.56)	15.14 (11.76)	3.17 (3.32)
	T6 0.	54 (0.86)	2.58 (2.39)	15.85 (20.65)	0.21 (0.37)	2.73(2.54)	3.84 (2.31)	3.08 (2.64)	3.19 (2.80)	2.62 (2.70)	35.11 (24.70)	1.95 (0.79)	14.88 (9.27)	3.12 (2.19)
	T12 0.	43 (0.79)	2.39 (2.90)	11.04 (15.63)	0.10 (0.25)	2.67 (2.33)	3.33 (2.12)	2.41 (2.04)*	2.92 (2.22)	2.25 (2.26)*	25.48 (17.78)**	1.59 (0.54)*	12.73 (9.39)	4.05 (6.31)
	T24 0.	50 (0.86)	2.09 (2.37)*	10.27 (14.29)*	0.10 (0.23)*	1.50 (1.87)**	1.91 (1.98)**	2.23 (2.20)*	2.18 (2.32)*	2.36 (2.32)*	20.73 (18.76)***	1.33 (0.69)***	10.86 (5.54)*	3.59 (3.84)
Not full ASAS axSpA	T0 0.	92 (1.08)	3.56 (2.47)	22.44 (25.75)	0.52 (0.55)	4.64 (3.35)	5.28 (2.94)	5.08 (3.23)	5.04 (3.35)	4.20 (3.33)	53.48 (24.97)	2.66 (0.88)	21.68 (21.19)	4.24 (3.28)
	T6 0.	96 (1.22)	3.43 (2.59)	17.52 (21.71)	0.34 (0.41)	4.26 (3.01)	4.82 (3.52)	4.52 (3.36)	4.30 (3.21)	3.48 (3.17)	45.66 (27.37)	2.51 (1.19)	19.73 (17.01)	6.35 (10.33
	T12 0.	65 (0.81)	2.40 (2.14)	12.38 (14.63)*	0.20 (0.29)	3.35 (2.69)	3.18 (2.46)	3.58 (3.17)	4.70 (3.16)	3.10 (3.01)	31.26 (19.67)*	2.02 (0.99)	16.06 (13.06)	4.22 (3.67)
	T24 0.	50 (0.73)	2.40 (2.14)*	12.84 (12.63)**	0.15 (0.22)**	3.33 (2.19)*	3.67 (2,32)*	2.81 (2.32)**	2.81 (2.26)*	3.00 (2.59)*	24.80 (19.67)**	1.34 (0.61)*	14.25 (10.21)**	3.63 (2.03)
Total patients with IBP, $n = 75$	5 TO O.	88 (1.08)	3.44 (2.45)	17.65 (20.64)	0.39 (0.49)	3.87 (2.99)	5.33 (2.87)	4.25 (3.05)	4.32 (2.18)	3.92 (3.40)	46.01 (25.07)	2.54 (0.77)	17.99 (15.85)	3.98 (3.42)
	T6 0.	75 (1.08)	3.07 (2.59)	17.01 (21.26)	0,25 (0,38)	3.36 (2.83)	4.45 (2.82)	3.65 (2.95)	3.61 (2.97)	2.98 (2.91)	36.90 (26.51)	2.19 (1.01)	16.09 (13.05)	4.29 (6.33)
	T12 0.	49 (0.79)	2.59 (2.67)	11.95 (14.30)*	0,16 (0,30)**	2.67 (2.38) *	3.40 (2.29)**	3.08 (2.61)	3.57 (2.77)	2.47 (2.54)	28.37 (21.05)**	1.79 (0.82)**	14.48 (10.80)*	4.10 (4.62)
	T24 0.	48 (0.75)	2.12 (2.13)**	10.73 (12.12)**	0,14 (0,29)***	2.25 (2.17) **	2.63 (2.24)***	2.26 (2.12)**	2.26 (2.14)**	2.28 (2.30)**	21.34 (18.07)***	1.34 (0.61)***	11.94 (7.30)**	3.46 (2.75)

Data are expressed as mean ± SD. The test Kruskal Wallis repeated measures test and Dunn's multiple comparison test were used.

***p < 0.0001 vs. T0, **p < 0.001 vs. T0, *p < 0.01 vs. T0.

BASMI, bath ankylosing score metrology index; MASES, maastricht ankylosing spondilities enthesitis score; BASFI, bath ankylosing spondylitis functional index; HAQ, health assessment questionnaire; BASG1, bath ankylosing spondylitis patient global score 1; BASG2, bath ankylosing spondylitis patient global score 2; ESR, erytrocyte sedimentation rate; CRP, C-reactive protein; BASDAI, bath ankylosing spondylitis disease activity index; ASDAS, ankylosing spondylitis disease activity score; VAS pain, visual analog scale pain, visual analog scale pain, visual analog scale pain night.

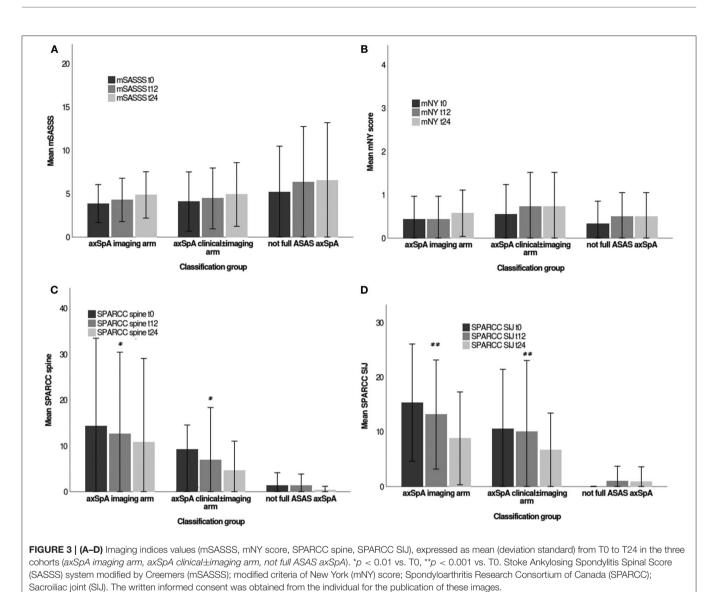

(see **Table 3**); however, no significant differences were found among the cohorts. A significant downtrend of SPARCC SIJ and SPARCC spine score was also observed in axSpA imaging arm of L and axSpA clinical \pm imaging arm cohorts (**Figures 3A–D**). a hi

(D) Regression Analysis to Identify the Predictors of Disease Activity and Radiological Progression

A regression analysis was performed to identify any baseline predictors of radiological activity on MRI at T24 (measured by continuous variables such as SPARCC SIJ and SPARCC spine) and of structural damage at T24 (measured by continuous variables such as mSASSS and SIJ mNY score and dichotomous variables such as presence/absence of structural lesions on X rays of SIJ and spine). As shown in **Tables 4–6**, at the multivariate analysis radiological spine structural damage was independently predicted by an early onset of LBP, a lower use of NSAIDs, a BASDAI>4. Radiological SIJ structural damage was

independently predicted by high SPARCC SIJ score. A higher mSASSS was independently predicted by a lower age of onset of LBP. Predictive factors of increased radiological activity were: a higher NSAIDs intake for a higher SPARCC spine score and the HLA-B27 positivity and increased serological inflammatory markers for a higher SPARCC SIJ score, respectively.

(E) Evaluation of the Pelvic and Spinal Radiographic Progression From T0 to T24

In our study SIJ radiographic progression (17) and spine radiographic progression (18) were not significant from T0 to T24.

DISCUSSION

Our study highlighted the presence of BMO both in the SIJ and in the spine, especially the thoracic spine. BMO seemed to be positively associated to HLA-B27 and inflammatory serological

TABLE 4 | Baseline predictors factors of mSASSS score at T24.

Independent variables	Univariable analy	ysis	Multivariable analysis		
	coeff (IC)	р	coeff (IC)	p	
Female sex	-0.80 (-2.55, 0.93)	0.359	_	_	
LBP onset age	0.21 (0.11, 0.30)	0.000	0.19 (0.09, 0.29)	0.000	
Duration of LBP	0.02 (-0.12, 0.16)	0.770	-	-	
HLA-B27+	-0.72 (-2.5, 1.08)	0.428	-	-	
Increased ESR/CRP	0.97 (-0.80, 2.75)	0.278	-	-	
BASDAI >=4	-0.48 (-2.22, 1.26)	0.583	-	-	
Use of NSAIDs	2.63 (-0.22, 5.48)	0.070	1.22 (-1.46, 3.90)	0.367	
SPARCC SIJ >2	0.91 (-0.84, 2.55)	0.233	-	-	

LBP, low back pain; HLA-B27, human leukocyte antigen B27; CRP, C-reactive protein; ESR, erythrocyte sedimentation rate; BASDAI, bath ankylosing spondylitis disease activity index; NSAIDs, non-steroidal antiinflammatory drugs; SPARCC, spondyloarthritis research consortium of Canada; SIJ,sacroiliac joints; mSASSS, modified Stoke ankylosing spondylitis spinal score (SASSS) system; T24, 24 months.

indices at the SIJ level, moreover it was negatively associated with NSAIDs use at the spine level. When present, BMO tended to decrease during follow-up, after beginning an adequate therapy for axSpA.

The advent and development of new imaging methods in the last two decades has increased the interest to diagnose axSpA forms in the earlier stages-before structural damage has occurred—aiming at an earlier and more effective treatment (3, 4, 20, 21). MRI has a high sensitivity in detection of inflammatory lesions of the spine and SIJ, hence its widespread use in clinical practice, especially in assessing patients with suspected axSpA and/or a history of chronic inflammatory LBP (6, 7, 22-25). MRI-SIJ is useful since it reveals the pathological lesions which led to an axSpA diagnosis (6). Based on the definition of the ASAS/OMERACT criteria, an MRI-SIJ is considered positive if at least one BMO, highly suggestive for SpA, is present on ≥ 2 consecutive slices or if ≥ 2 bone inflammatory lesions are visible on a single slice (26, 27). Nevertheless, a SPARCC score >2widely used because it measures inflammation on a continuous scale with good sensitivity to change (15, 16)-can be used to define a positive MRI-SIJ (ASAS definition) in clinical trials (28). Some studies have recently considered inflammatory and structural lesions observed on MRI-spine in SpA patients (7, 22): the most frequent and specific lesions are the BMO of the anterior vertebral corners, which is an expression of anterior osteitis (29); other possible lesions are fatty lesions-replacement of vertebral corners with fatty tissue-though they appear to be less specific for SpA and of later appearance (30-32). Likewise to previous studies, including those from ASAS/OMERACT MRI study group, the prevalence and type of both inflammatory and structural lesions in our study were analyzed in subjects with LBP and suspected early axSpA. In our study population, a higher prevalence of BMO lesions compared to structural lesions, has been noted at MRI, confirming the ability of this method in the visualization of inflammatory lesions. A significant prevalence of BMO lesions was observed in both SIJs and the spinal district, with predominant localization in the vertebral anterior corner.
 TABLE 5 | Baseline predictors factors of SPARCC spine score and SPARCC SSJ score at T24.

Independent variables	Univariable analy	Multivariable analysis		
	coeff (IC)	р	coeff (IC)	р
Female sex	-0.14 (-0.56, 0.28)	0.511	-	_
LBP onset age	-0.01 (-0.04, 0.00)	0.152	-0.02 (-0.05, 0.00) 0.124
Duration of LBP	0.02 (-0.01, 0.05)	0.154	0.02 (-0.01, 0.05)	0.192
HLA-B27+	0.35 (-0.06, 0.78)	0.099	0.12 (-0.33, 0.58)	0.582
Increased ESR/CRP	0.11 (-0.31, 0.54)	0.583	-	-
BASDAI>=4	-0.39(-0.81, 0.01)	0.058	-0.33 (73, 0.07)	0.104
Use of NSAIDs	0.60 (-0.26, 1.48)	<i>0</i> .168	0.88 (0.01, 1.75)	0.046
SPARCC SIJ>2	0.44 (-0.42, 0.65)	0.311	-	-

SPARCC SSJ score

Independent variables	Univariable analy	vsis	Multivariable and	alysis
	coeff (IC)	р	coeff (IC)	р
Female sex	-3.59 (-9.54, 2.36)	0.233	-	_
LBP onset age	-0.36 (-0.72, -0.004) 0.047	-0.25 (-0.60, 0.08) 0.140
Duration of LBP	0.00 (-0.48, 0.49)	0.980	-	-
HLA-B27+	9.41 (3.64, 15.18)	0.002	8.87 (3.08, 14.65)	0.003
Increased ESR/CRP	4.46 (-1.59, 10.51)	0.146	5.74 (0.15, 11.34)	0.044
BASDAI >=4	-3.94 (-9.85, 1.96)	0.187	-3.14 (-8.55, 2.26) 0.250
Use of NSAIDs	3.87 (-6.09, 13.84)	0.441	-	-

LBP, low back pain; HLA-B27, human leukocyte antigen B27; CRP, C-reactive protein; ESR, erythrocyte sedimentation rate; BASDAI, bath ankylosing spondylitis disease activity index; NSAIDs, non-steroidal antiinflammatory drugs; SPARCC, spondyloarthritis research consortium of Canada; SIJ, sacroiliac joints; T24, 24 months.

This observation, in keeping with previous studies, highlights the importance of spine involvement in the initial stage of the inflammatory process in axSpA (3, 29, 33, 34). This data are especially interesting in the nr-axSpA forms without sacroiliitis on MRI, suggesting that the inclusion of spine BMO lesions at MRI among the classification criteria for axSpA would decrease the number of false negative patients. In some studies, it has been shown that the determination of >3 inflammatory lesions (BMO) in the anterior vertebral site (anterior spondylitis) in subjects younger than 45 years increases the likelihood of axSpA diagnosis (32, 35, 36). On the other hand, although the appearance of multiple structural (at least three) and *fatty* lesions increases the probability of axSpA (37), it has been reported that these lesions tend to increase with aging and can be found even in healthy individuals or in those affected with other spinal degenerative diseases (38, 39). In a recent study the presence on MRI of ≥ 5 spinal inflammatory lesions or ≥ 5 spinal fatty lesions—unlike the presence of ≥ 3 spinal lesions—appears to discern between axSpA patients and non-SpA patients, while maintaining >95% specificity (40). Furthermore, while an association between inflammatory MRI lesions and LBP has been confirmed, it remains unclear whether axSpA spinal lesions could be associated with pain (41). Therefore, the inclusion of MRI-spine lesions

TABLE 6 B	aseline predictors	factors of spine	or pelvis structural	lesions at T24.
-------------	--------------------	------------------	----------------------	-----------------

Independent variables	Univariable ana	lysis	Multivariable analysis		
	OR (IC)	p	coeff (IC)	p	
Female sex	0.93 (0.69, 1.26)	0.661	-	-	
LBP onset age	0.90 (0.84, 0.97)	0.006	0.89 (0.82, 0.97)	0.010	
Duration of LBP	0.97 (0.90, 1.05)	0.495	-	-	
HLA-B27+	1.22 (0.48, 3.08)	0.672	-	-	
Increased ESR/CRP	0.46 (0.16, 1.31)	0.147	0.57 (0.16, 1.93)	0.369	
BASDAI >=4	2.15 (0.79, 5.85)	0.131	4.05 (1.15, 14.24)	0.029	
Use of NSAIDs	0.07 (0.008, 0.65)	0.019	0.09 (0.008, 0.99)	0.049	
SPARCC SIJ >2	1.28 (0.59, 2.44)	0.531	-	-	

Pelvis structural lesions (presence = 1; absence = 0)

Independent variables	Univariable ana	lysis	Multivariable analysis		
	OR (IC)	p	coeff (IC)	p	
Female sex	0.45 (0.17, 1.18)	0.107	0.65 (0.21, 2.01)	0.462	
LBP onset age	0.98 (0.92, 1.03)	0.527	-	-	
Duration of LBP	1.00 (0.92, 1.08)	0.951	-	-	
HLA-B27+	1.45 (0.58, 3.60)	0.423	-	-	
Increased ESR/CRP	1.27 (0.48, 3.35)	0.629	-	-	
BASDAI >=4	0.43 (0.16, 1.14)	0.091	0.60 (0.19, 1.84)	0.375	
Use of NSAIDs	1.77 (0.32, 9.84)	0.511	-	-	
SPARCC SIJ >2	1.07 (1.026, 1.13)	0.003	1.07 (1.01, 1.12)	0.007	

LBP, low back pain; HLA-B27, human leukocyte antigen B27; CRP, C-reactive protein; ESR, erythrocyte sedimentation rate; BASDAI, bath ankylosing spondylitis disease activity index; NSAIDs, non-steroidal antiinflammatory drugs; SPARCC, spondyloarthritis research consortium of Canada; SIJ, sacroiliac joints; T24, 24 months; OR, Odds Ratio.

in classification criteria is currently under discussion owing to its increased sensitivity-albeit with a reduced specificity. In the present study, MRI-spine also showed a high prevalence of inflammatory lesions attributable to enthesitis (47 patients) mostly in the thoracic district (58%) (42), suggesting an early involvement of this site in the initial stage of axSpA. We found no significant variations in the radiological progression of SIJ and spine evaluated by SIJ mNY and mSASSS scores from T0 to T24, according to definitions used in previous studies (17, 18). These results may be explained by the very early disease stage of our patients and the relatively short follow-up (24 months is a minimal timeframe to observe any significant radiological changes). A downward trend of radiological activity measured by \triangle SPARCC SIJ and \triangle SPARCC spine and of prevalence of inflammatory lesions on spinal and pelvic MRIs was observed in the 2 cohorts that met the ASAS criteria, probably due to the pharmacological treatment initiated after baseline evaluation and the diagnosis of axSpA (Figures 4A-F). However, due to the non-homogeneity in therapy and reduced sample size (n = 54patients) at T24 with available imaging, a comparative analysis on the \triangle SPARCC SIJ and the \triangle SPARCC spine by treatment type was not possible. Several studies systematically evaluated the concomitant use of MRI-spine and MRI-SIJ in patients with

suspected axSpA and healthy controls, highlighting an improved diagnostic capacity for the two techniques together compared to MRI-SIJ only (8, 43). However, other authors claim that this procedure only increases the level of diagnostic probability in patients with suspected axSpA due to the inclusion of false positives (37-39, 44). In another recent study the prevalence of lesions on MRI-spine in patients with \leq 3-year duration of chronic LBP included in SPACE and DESIR cohorts, was found in very few patients without sacroiliitis on X-rays or MRI-SIJ: 3/447 (1%) patients in SPACE cohort and 8/382 (2%) in DESIR cohort, respectively. The conclusion of this study was that the addition of MRI-spine in ASAS axSpA criteria yielded few newly classified patients (45). On the opposite, our study suggests that the use of MRI-spine along with MRI-SIJ could add a relevant information which can be useful in the diagnosis and in the the follow-up. In fact, at T0 we found 24% patients with positive MRI-spine and negative MRI-SIJ, as well as 14.7% patients with negative MRI-spine and positive MRIsacroiliitis. Predictors of radiological damage and activity in our population were: early age of disease onset and long duration of LBP, increased inflammatory biomarkers, higher use of NSAIDs, male gender, HLA-B27 positivity and a SPARCC SIJ score>2, in keeping with previous studies (46, 47). Moreover, in our study we observed as curiuos aspect that patients with positive MRI-spine had higher prevalence of IBD, instead patients with positive MRI-SIJ presented more frequently uveitis. Our study also investigated whether there were differences in clinical indices of disease activity according to the presence or absence of signs of sacroiliitis on X-rays and MRIs. Despite the differences at T0 in the three cohorts in the prevalence of sacroiliitis on MRIs, X-rays, and SPARCC SIJ score, no differences were found in clinical and disease activity indices. Patients with active MRI sacroiliitis did not show higher disease activity indices compared to those without inflammatory changes in the SIJs or those with initial signs of radiographic sacroiliitis. In contrast, several studies reported higher values of clinical, functional and disease activity indices in AS and r-axSpA in patients with long disease duration vs. subjects with nr-axSpA (46, 48-52). In our study a significant reduction of functional and disease activity indices was observed in all patients throughout the follow-up period. Nevertheless, no markedly significant decrease of these indices was observed in one cohort vs. the others. The improvement of these indices may depend on the successful pharmacological treatment after the diagnosis of axSpA.

Some of the limitations of this study pertain to the small sample size, the early disease stage which could limit the potential to detect radiographic changes, and the variability of treatments in the three cohorts. Conversely, the strengths are the prospective study design and the central reading by two expert radiologists.

CONCLUSIONS

A high prevalence of inflammatory lesions on MRI-SIJ and MRIspine was found in our patients. Since inflammatory lesions on MRI-spine can occur in the absence of SIJ involvement, the use of MRI-spine alongside MRI-SIJ may add a relevant information

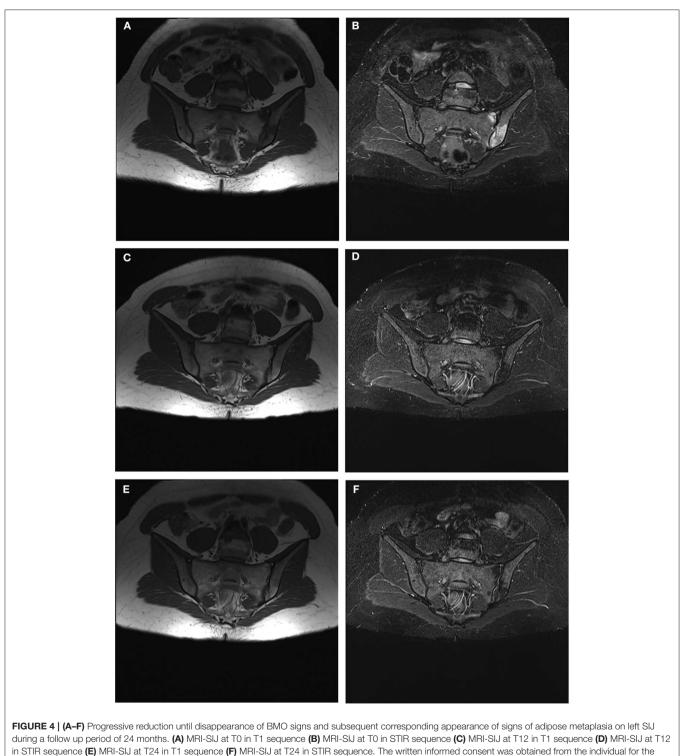

publication of these images.

which can be useful in the diagnosis, especially of nr-axSpA. As of today, no studies assessed the involvement of the thoracic spine by means of a spinal structural damage scoring method. Notably, we observed a significant involvement of the thoracic region in

our patients which warrants further investigation. In the current study, different types of axial involvement—presence/absence of sacroiliitis—were not associated to significant differences in clinical severity and disease activity indices in all three cohorts.

DATA AVAILABILITY STATEMENT

The datasets generated for this study are available on request to the corresponding author.

ETHICS STATEMENT

The studies involving human participants were reviewed and approved by the Medical Ethics Committee, Leiden University Medical Center (approval no. P08.105); and Azienda Ospedaliera di Padova (approval no. 2438P). The patients/participants provided their written informed consent to participate in this study.

AUTHOR CONTRIBUTIONS

ML participated in drafting the manuscript as well as gathering, analyzing, and interpreting the data. RR and AD conceived and designed the study, participated in data processing and drafting

REFERENCES

- Sieper J, Poddubnyy D. Axial spondyloarthritis. Lancet. (2017) 390:73– 84. doi: 10.1016/S0140-6736(16)31591-4
- Rudwaleit M, Landewé R, van der Heijde D, Listing J, Brandt J, Braun J, et al. The development of Assessment of Spondyloarthritis international Society classification criteria for axial spondyloarthritis (part I): classification of paper patients by expert opinion including uncertainty appraisal. *Ann Rheum Dis.* (2009) 68:770–6. doi: 10.1136/ard.2009.108217
- 3. Rudwaleit M, van der Heijde D, Landewé R, Listing J, Akkoc N, Brandt J, et al. The development of Assessment of Spondyloarthritis international Society classification criteria for axial spondyloarthritis (part II): validation and final selection. *Ann Rheum Dis.* (2009) 68:777–83. doi: 10.1136/ard.2009.108233
- van der Heijde D, Ramiro S, Landewé R, Baraliakos X, Van den Bosch F, Sepriano A, et al. 2016 update of the ASAS-EULAR management recommendations for axial spondyloarthritis. *Ann Rheum Dis*. (2017) 76:978– 91. doi: 10.1136/annrheumdis-2016-210770
- Van der Linden S, Valkenburg HA, Cats A. Evaluation of diagnostic criteria for ankylosing spondylitis. A proposal for modification of the New York criteria. *Arthritis Rheum.* (1984) 27:361–8. doi: 10.1002/art.1780270401
- Rudwaleit M, Jurik AG, Hermann KG, Landewé R, van der Heijde D, Baraliakos X, et al. Defining active sacroiliitis on magnetic resonance imaging (MRI) for classification of axial spondyloarthritis: a consensual approach by the ASAS/OMERACT MRI group. *Ann Rheum Dis.* (2009) 68:1520– 7. doi: 10.1136/ard.2009.110767
- Hermann KG, Baraliakos X, van der Heijde DM, Jurik AG, Landewé R, Marzo-Ortega H, et al.; Assessment in SpondyloArthritis international Society (ASAS). Assessment in SpondyloArthritis international Society (ASAS). Descriptions of MRI-spine lesions and definition of a positive MRI of the spine in axial spondyloarthritis: a consensual approach by the ASAS/OMERACT MRI study group. *Ann Rheum Dis.* (2012) 71:1278– 88. doi: 10.1136/ard.2011.150680
- van der Heijde D, Sieper J, Maksymowych WP, Brown MA, Lambert RG, Rathmann SS, et al. Spinal inflammation in the absence of sacroiliac joint inflammation on magnetic resonance imaging in patients with active non radiographic axial spondyloarthritis. *Arthritis Rheumatol.* (2014) 66:667– 73. doi: 10.1002/art.38283
- Braun J, Baraliakos X, Golder W, Brandt J, Rudwaleit M, Listing J, et al. Magnetic resonance imaging examinations of the spine in patients with ankylosing spondylitis, before and after successful therapy with infliximab: evaluation of a new scoring system. *Arthritis Rheum.* (2003) 48:1126– 36. doi: 10.1002/art.10883

the manuscript. CL, SV, and VS participated in performing spine and pelvis X-rays and MRIs and participated in reading the images. AO, MFe, PP, and MFa participated in gathering, analyzing, and interpreting the data. All the authors have made substantive intellectual contributions to the study, have reviewed the article, and have given final approval for the version being submitted.

ACKNOWLEDGMENTS

The authors wish to thank Eric Frank Nde for his assistance in editing the English version. The authors also wish to thank Mariagrazia Lorenzin for her contribution in performing and reporting results of this research in the Ph.D. thesis Spine and sacroiliac joints on nuclear magnetic resonance imaging and research of serological biomarkers predictive of severity and disease activity in early axial spondyloarthritis.

- Creemers MC, Franssen MJ, van't Hof MA, Gribnau FW, van de Putte LB, van Riel PL. Assessment of outcome in ankylosing spondylitis: an extended radiographic scoring system. *Ann Rheum Dis.* (2005) 64:127– 9. doi: 10.1136/ard.2004.020503
- Salaffi F, Carotti M, Garofalo G, Giuseppetti GM, Grassi W. Radiological scoring methods for ankylosing spondylitis: a comparison between the bath ankylosing spondylitis radiology index and the modified stoke ankylosing spondylitis spine score. *Clin Exp Rheumatol.* (2007) 25:67–74.
- 12. Spoorenberg A, de Vlam K, van der Linden S, Dougados M, Mielants H, van de Tempel H, et al. Radiological scoring methods in ankylosing spondylitis: reliability and change over 1 and 2 years. *J Rheumatol.* (2004) 31:125–32.
- 13. Van den Berg R, de Hooge M, van Gaalen F, Reijnierse M, Huizinga T, van der Heijde D. Percentage of patients with spondyloarthritis in patients referred because of chronic back pain and performance of classification criteria: experience from the spondyloarthritis caught early (SPACE) cohort. *Rheumatol.* (2013) 52:1492–9. doi: 10.1093/rheumatology/ket164
- 14. Lorenzin M. Spine and sacroiliac joints on nuclear magnetic resonance imaging and research of serological biomarkers predictive of severity and disease activity in early axial spondyloarthritis (dissertation/PhD thesis). University of Padova, Padova, Italy (2018).
- Maksymowych WP, Inman RD, Salonen D, Dhillon SS, Williams M, Stone M, et al. Spondyloarthritis Research Consortium of Canada magnetic resonance imaging index for assessment of sacroiliac joint inflammation in ankylosing spondylitis. *Arthritis Rheum.* (2005) 53:703–9. doi: 10.1002/art.21445
- Maksymowych WP, Inman RD, Salonen D, Dhillon SS, Krishnananthan R, Stone M, et al. Spondyloarthritis Research Consortium of Canada magnetic resonance imaging index for assessment of spinal inflammation in ankylosing spondylitis. *Arthritis Rheum.* (2005) 53:502–9. doi: 10.1002/art. 21337
- Dougados M, Sepriano A, Molto A, van Lunteren M, Ramiro S, de Hooge M, et al. Sacroiliac radiographic progression in recent onset axial spondyloarthritis: the 5-year data of the DESIR cohort. *Ann Rheum Dis.* (2017) 76:1823–8. doi: 10.1136/annrheumdis-2017-211596
- Poddubnyy D, Rudwaleit M, Haibel H, Listing J, Märker-Hermann E, Zeidler H, et al. Effect of non-steroidal anti-inflammatory drugs on radiographic spinal progression in patients with axial spondyloarthritis: results from the German Spondyloarthritis Inception Cohort. *Ann Rheum Dis.* (2012) 71:1616–22. doi: 10.1136/annrheumdis-2011-201252
- Lorenzin M, Ortolan A, Felicetti M, Favero M, Vio S, Zaninotto M, et al. Serological biomarkers in early axial spondyloarthritis during 24months follow up (Italian Arm of Space Study). *Front Med.* (2019) 6:177. doi: 10.3389/fmed.2019.00177

- Sieper J, van der Heijde D, Landewé R, Brandt J, Burgos-Vagas R, Collantes-Estevez E, et al. New criteria for inflammatory back pain in patients with chronic back pain: a real patient exercise by experts from the Assessment of SpondyloArthritis international Society (ASAS). *Ann Rheum Dis.* (2009) 68:784–8. doi: 10.1136/ard.2008.101501
- Rudwaleit M. New approaches to diagnosis and classification of axial and peripheral spondyloarthritis. *Curr Opin Rheumatol.* (2010) 22:375– 80. doi: 10.1097/BOR.0b013e32833ac5cc
- 22. Lukas C, Braun J, van der Heijde D, Hermann KG, Rudwaleit M, Østergaard M, et al. ASAS/OMERACT MRI in AS Working Group. 2007 Scoring inflammatory activity of the spine by magnetic resonance imaging in ankylosing spondylitis: a multireader experiment. J Rheumatol. (2007) 34:862–70.
- Weber U, Pfirrmann C WA, Kissling RO, Hodler J, Zanetti M. Whole body MR imaging in ankylosing spondyltis: a descriptive pilot study in patient with suspected early and active confirmed ankylosing spondylitis. *BMC Musuloskelet Disord*. (2007) 8:20. doi: 10.1186/1471-2474-8-20
- Kiltz U, Baraliakos X, Karakostas P, Igelmann M, Kalthoff L, Klink C, et al. Do patients with non-radiographic axial spondylarthritis differ from patients with ankylosing spondylitis? *Arthritis Care Res.* (2012) 64:1415– 22. doi: 10.1002/acr.21688
- 25. Paternotte S, van der Heijde D, Claudepierre P, Rudwaleit M, Dougados M. Evaluation of the validity of the different arms of the ASAS set of criteria for axial spondyloarthritis and description of the different imaging abnormalities suggestive of spondyloarthritis: data from the DESIR cohort. *Ann Rheum Dis.* (2015) 74:746–51. doi: 10.1136/annrheumdis-2013-204262
- 26. Baraliakos X, van der Heijde D, Braun J, Landewé RB. OMERACT magnetic resonance imaging initiative on structural and inflammatory lesions in ankylosing spondylitis-report of a special interest group at OMERACT 10 on sacroiliac joint and spine lesions. *J Rheumatol.* (2011) 38:2051– 4. doi: 10.3899/jrheum.110423
- 27. de Hooge M, van den Berg R, Navarro-Compán V, van Gaalen F, van der Heijde D, Huizinga T, et al. Magnetic resonance imaging of the sacroiliac joints in the early detection of spondyloarthritis: no added value of gadolinium compared with short tau inversion recovery sequence. *Rheumatology*. (2013) 52:1220–4. doi: 10.1093/rheumatology/ket012
- van den Berg R, de Hooge M, Bakker PA, van Gaalen F, Navarro-Compán V, Fagerli KM, et al. Metric Properties of the SPARCC Score of the Sacroiliac joints - data from baseline, 3-month, and 12-month followup in the SPACE cohort. J Rheumatol. (2015) 42:1186–93. doi: 10.3899/jrheum.140806
- Kim NR, Choi JY, Hong SH, Jun WS, Lee JW, Choi JA, et al. "MR corner sign": value for predicting presence of ankylosing spondylitis. *AJR Am J Roentgenol*. (2008) 191:124–8. doi: 10.2214/AJR.07.3378
- Bennett AN, Rehman A, Hensor EM, Marzo-Ortega H, Emery P, McGonagle D. The fatty Romanus lesion: a non-inflammatory spinal MRI lesion specific for axial spondyloarthropathy. *Ann Rheum Dis.* (2010) 69:891– 4. doi: 10.1136/ard.2009.112094
- Bennett AN, Rehman A, Hensor EM, Marzo-Ortega H, Emery P, McGonagle D. Evaluation of the diagnostic utility of spinal magnetic resonance imaging in axial spondylarthritis. *Arthritis Rheum*. (2009) 60:1331– 41. doi: 10.1002/art.24493
- 32. Weber U, Hodler J, Kubik RA, Rufibach K, Lambert RG, Kissling RO, et al. Sensitivity and specificity of spinal inflammatory lesions assessed by wholebody magnetic resonance imaging in patients with ankylosing spondylitis or recent-onset inflammatory back pain. *Arthritis Rheum.* (2009) 61:900– 8. doi: 10.1002/art.24507
- Baraliakos X, Landewé R, Hermann KG, Listing J, Golder W, Brandt J, et al. Inflammation in ankylosing spondylitis: a systematic description of the extent and frequency of acute spinal changes using magnetic resonance imaging. *Ann Rheum Dis.* (2005) 64:730–4. doi: 10.1136/ard.2004.02 9298
- 34. Ez-Zaitouni Z, Bakker PA, van Lunteren M, Berg IJ, Landewé R, van Oosterhout M, et al. Presence of multiple spondyloarthritis (SpA) features is important but not sufficient for a diagnosis of axial spondyloarthritis: data from the SPondyloArthritis Caught Early (SPACE) cohort. Ann Rheum Dis. (2017) 76:1086–92. doi: 10.1136/annrheumdis-2016-210119
- 35. Hermann KG, Althoff CE, Schneider U, Zühlsdorf S, Lembcke A, Hamm B, et al. Magnetic resonance imaging of spinal changes in patients

with spondyloarthritis and correlation with conventional radiography. *Radiographics.* (2005) 25:559–70. doi: 10.1148/rg.253045117

- Lambert RG, Pederson SJ, Maksymowych WP. Active inflammatory lesions detected by magnetic resonance imaging in the spine of patients with spondyloarthritis- definitions, assessment system, and reference image set. J Rheumatol. (2009) 84:3–17. doi: 10.3899/jrheum.090616
- 37. Song IH, Hermann KG, Haibel H, Althoff CE, Poddubnyy D, Listing J, et al. Relationship between active inflammatory lesions in the spine and sacroiliac joints and new development of chronic lesions on whole-body MRI in early axial spondyloarthritis: results of the ESTHER trial at week 48. Ann Rheum Dis. (2011) 70:1257–63. doi: 10.1136/ard.2010.147033
- Stäbler A, Baur A, Krüger A, Weiss M, Helmberger T, Reiser M. St. 1998 Differential diagnosis of erosive osteochondrosis and bacterial spondylitis: magnetic resonance tomography (MRT). *Rofo.* (1998)166:193–9.
- Resnick D, Shaul SR, Robins JM. Diffuse idiopathic skeletal hyperostosis (DISH): Forestier's disease with extraspinal manifestations. *Radiology*. (1975) 115:513–24. doi: 10.1148/15.3.513
- 40. de Hooge M, van den Berg R, Navarro-Compán V, Reijnierse M, van Gaalen F, Fagerli K, et al. Patients with chronic back pain of short duration from the SPACE cohort: which MRI structural lesions in the sacroiliac joints and inflammatory and structural lesions in the spine are most specific for axial spondyloarthritis? Ann Rheum Dis. (2016) 75:1308–14. doi: 10.1136/annrheumdis-2015-207823
- 41. de Hooge M, de Bruin F, de Beer L, Bakker P, van den Berg R, Ramiro S, et al. Is the site of back pain related to the location of magnetic resonance imaging lesions in patients with chronic back pain? Results from the spondyloarthritis caught early cohort. *Arthritis Care Res.* (2017) 69:717–23. doi: 10.1002/acr.22999
- 42. Lorenzin M, Ortolan A, Frallonardo P, Vio S, Lacognata C, Oliviero F, et al. Spine and sacroiliac joints on magnetic resonance imaging in patients with early axial spondyloarthritis: prevalence of lesions and association with clinical and disease activity indices from the Italian group of SPACE study. *Reumatismo*. (2016) 68:72–82. doi: 10.4081/reumatismo.2016.885
- Reveille JD. Biomarkers for diagnosis, monitoring of progression, and treatment responses in ankylosing spondylitis and axial spondyloarthritis. *Clin Rheumatol.* (2015) 34:1009–18. doi: 10.1007/s10067-015-2949-3
- 44. Weber U, Zubler V, Zhao Z, Lambert RG, Chan SM, Pedersen SJ, et al. Does spinal MRI add incremental diagnostic value to MRI of the sacroiliac joints alone in patients with non-radiographic axial spondyloarthritis? *Ann Rheum Dis.* (2015) 74:985–92. doi: 10.1136/annrheumdis-2013-2 03887
- 45. Ez-Zaitouni Z, Bakker PA, van Lunteren M, de Hooge M, van den Berg R, Reijnierse M, et al. The yield of a positive MRI of the spine as imaging criterion in the ASAS classification criteria for axial spondyloarthritis: results from the SPACE and DESIR cohorts. *Ann Rheum Dis.* (2017) 76:1731–6. doi: 10.1136/annrheumdis-2017-2 11486
- Poddubnyy D, Rudwaleit M, Haibel H, Listing J, Märker-Hermann E, Zeidler H, et al. Rates and predictors of radiographic sacroiliitis progression over 2 years in patients with axial spondyloarthritis. *Ann Rheum Dis.* (2011) 70:1369–74. doi: 10.1136/ard.2010.1 45995
- Bennett AN, McGonagle D, O'Connor P, Hensor EM, Sivera F, Coates LC, et al. Severity of baseline magnetic resonance imaging-evident sacroiliitis and HLA-B27 status in early inflammatory back pain predict radiographically evident ankylosing spondylitis at eight years. *Arthritis Rheum.* (2008) 58:3413– 18. doi: 10.1002/art.24024
- 48. Pedersen SJ, Sørensen IJ, Garnero P, Johansen JS, Madsen OR, Tvede N, et al. ASDAS, BASDAI and different treatment responses and their relation to biomarkers of inflammation, cartilage and bone turnover in patients with axial spondyloarthritis treated with TNFα inhibitors. *Ann Rheum Dis.* (2011) 70:1375–81. doi: 10.1136/ard.2010.1 38883
- 49. Pedersen SJ, Sørensen IJ, Lambert RG, Hermann KG, Garnero P, Johansen JS, et al. Radiographic progression is associated with resolution of systemic inflammation in patients with axial spondylarthritis treated with tumor necrosis factor α inhibitors: a study of radiographic progression, inflammation on magnetic resonance imaging, and circulating biomarkers of inflammation,

angiogenesis, and cartilage and bone turnover. *Arthritis Rheum.* (2011) 63:3789–800. doi: 10.1002/art.30627

- 50. De Vries MK, van Eijk IC, van der Horst-Bruinsma IE, Peters MJ, Nurmohamed MT, Dijkmans BA, et al. Erythrocyte sedimentation rate, Creactive protein level, and serum amyloid a protein for patient selection and monitoring of anti-tumor necrosis factor treatment in ankylosing spondylitis. *Arthritis Rheum*. (2009) 61:1484–90. doi: 10.1002/art.24838
- Poddubnyy DA, Rudwaleit M, Listing J, Braun J, Sieper J. Comparison of a high sensitivity and standard C reactive protein measurement in patients with ankylosing spondylitis and non-radiographic axial spondyloarthritis. *Ann Rheum Dis.* (2010) 69:1338–41. doi: 10.1136/ard.2009.12 0139
- 52. Visvanathan S, Wagner C, Marini JC, Baker D, Gathany T, Han J, et al. Inflammatory biomarkers, disease activity and spinal disease measures in

patients with ankylosing spondylitis after treatment with infliximab. *Ann Rheum Dis.* (2008) 67:511–7. doi: 10.1136/ard.2007.071605

Conflict of Interest: The authors declare that the research was conducted in the absence of any commercial or financial relationships that could be construed as a potential conflict of interest.

Copyright © 2020 Lorenzin, Ortolan, Felicetti, Vio, Favero, Polito, Lacognata, Scapin, Doria and Ramonda. This is an open-access article distributed under the terms of the Creative Commons Attribution License (CC BY). The use, distribution or reproduction in other forums is permitted, provided the original author(s) and the copyright owner(s) are credited and that the original publication in this journal is cited, in accordance with accepted academic practice. No use, distribution or reproduction is permitted which does not comply with these terms.