J Korean Neurosurg Soc 64 [4] : 665-670, 2021 https://doi.org/10.3340/jkns.2020.0206

Cerebral Vasospasm with Delayed Ischemic Neurologic Deficit after Unruptured Aneurysm Surgery : Report of Two Cases and Review of the Literature

Myungsoo Kim, Wonsoo Son, Dong-Hun Kang, Jaechan Park

Department of Neurosurgery, School of Medicine, Kyungpook National University, Daegu, Korea

Symptomatic cerebral vasospasm (CVS) and delayed ischemic neurologic deficit (DIND) after unruptured aneurysm surgery are extremely rare. Its onset timing is variable, and its mechanisms are unclear. We report two cases of CVS with DIND after unruptured aneurysm surgery and review the literature regarding potential mechanisms. The first case is a 51-year-old woman with non-hemorrhagic vasospasm after unruptured left anterior communicating artery aneurysm surgery. She presented with delayed vasospasm on postoperative day 14. The second case is a 45-year-old woman who suffered from oculomotor nerve palsy caused by an unruptured posterior communicating artery (PCoA) aneurysm. DIND with non-hemorrhagic vasospasm developed on postoperative day 12. To our knowledge, this is the first report of symptomatic CVS with oculomotor nerve palsy following unruptured PCoA aneurysm surgery. CVS with DIND after unruptured aneurysm surgery is very rare and can be triggered by multiple mechanisms, such as hemorrhage, mechanical stress to the arterial wall, or the trigemino-cerebrovascular system. For unruptured aneurysm surgery, although it is rare, careful observation and treatments can be needed for postoperative CVS with DIND.

Key Words : Intracranial aneurysm, Unruptured · Vasospasm · Pathogenesis.

INTRODUCTION

Cerebral vasospasm (CVS) with delayed ischemic neurologic deficit (DIND) is a well known serious complication of aneurysmal subarachnoid hemorrhage (aSAH), occurring in 20% to 40% of patients¹⁾. It is characterized by arterial narrowing seen on cerebral angiography and presents as a neurologic deficit after aSAH⁹⁾. Although the exact pathogenesis of DIND after SAH is not entirely clear, a thick subarachnoid clot filling with cistern or fissure had been regarded as an independent predictor⁵⁾.

CVS with DIND after unruptured aneurysm clipping surgery is extremely rare. To the best of our knowledge, there are 14 cases with DIND after unruptured aneurysm surgery in the literature, with one study reporting only a 0.08% incidence rate for 2427 patients¹⁹. Perhaps because of its rare incidence, there has been little attention paid to this condition.

We report two cases of CVS with DIND from 1075 patients who underwent unruptured clipping surgery between January 2010 and April 2020 at a single institution. We also review the

• Address for reprints : Jaechan Park

[•] Received : July 16, 2020 • Revised : September 8, 2020 • Accepted : October 9, 2020

Department of Neurosurgery, School of Medicine, Kyungpook National University, 130 Dongduk-ro, Jung-gu, Daegu 41944, Korea Tel : +82-53-200-5647, Fax : +82-53-423-0504, E-mail : jparkmd@hotmail.com, ORCID : https://orcid.org/0000-0001-7572-3260

This is an Open Access article distributed under the terms of the Creative Commons Attribution Non-Commercial License (http://creativecommons.org/licenses/by-nc/4.0) which permits unrestricted non-commercial use, distribution, and reproduction in any medium, provided the original work is properly cited.

literature to provide additional clinical and pathological information on this rare neurologic complication to contribute to the understanding of DIND after unruptured aneurysm surgery.

CASE REPORT

Case 1

History and examination

A 51-year-old right-handed woman underwent magnetic resonance imaging (MRI) of the head to investigate intermittent headache and an unruptured aneurysm was observed. A cerebral angiogram showed a 5-mm-diameter left anterior communicating artery aneurysm.

Operation

A left small supraorbital craniotomy exposed a lesion at the A1–A2 junction. Careful dissection of the aneurysm revealed a fragile wall with a daughter sac. The aneurysm had adhesion to the frontal lobe and a small perforating artery. During dissection of the aneurysm, it ruptured. Immediately, a temporal clip was applied to the left A1, and a permanent clip was successfully applied to the neck of the aneurysm.

Postoperative course

A routine postoperative computed tomography (CT) scan on the next day following surgery showed no blood in the sylvian fissure and basal cisterns. A postoperative CT angiogram showed successful clipping of the aneurysm and no vasospasm (Fig. 1A). The patient was discharged on postoperative day 8 without any neurological deficit. On postoperative day 14, however, motor dysphasia developed. Emergency MRI showed no acute infarction. A subsequent cerebral angiogram revealed vasospasms at the left proximal anterior communicating artery and left middle cerebral artery (MCA) (Fig. 1B). The vasospasms were treated with a 2 mg intra-arterial (IA) nimodipine injection. The patient was discharged with no residual neurological deficit.

Case 2

History and examination

A 45-year-old woman presented with a 1-day history of oculomotor nerve palsy of the left eye caused by an unruptured posterior communicating artery (PCoA) aneurysm (Fig. 1C). She had suffered from ptosis of the upper eyelid and the upward, downward, and medial gaze of the left eye was significantly impaired. The pupil was also dilated and slightly reactive to light.

Operation

She underwent surgery via a supraorbital craniotomy on the day of admission. The aneurysm was laterally positioned below the sphenoid wing. After drilling of the sphenoid wing, neck clipping was successfully done. A puncture of the aneurysm fundus was not undertaken. There was no rupture event during the operation.

Postoperative course

Immediate postoperative CT showed no subarachnoid hemorrhage. On postoperative day 2, the left ptosis was completely resolved, and gaze impairment also recovered. She had

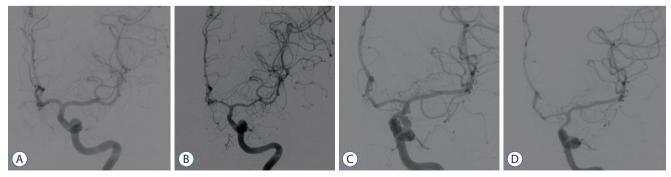

Fig. 1. A : Preoperative angiography of case 1. B : Postoperative angiography of case 1 presenting significant cerebral vasospasm on the left middle cerebral artery and A1. C : Preoperative angiography of case 2. D : Postoperative angiography of case 2 presenting significant cerebral vasospasm on left A1 and M1 segment.

Study	Sex/ age	Aneurysm Iocation	Aneurysm size	Neurologic deficit	POD	lntra op event	Postoperative hemorrhage	Location of vasospasm	Treatment	Recovery
Bloomfield and Sonntag ³⁾ (1985)	F/54	Rt. MCA bifurcation	7 mm	Lt. side weakness Gr. III	0	When clipped An. puncturing, MCA focal spasm revealed	N	Rt. ICA- supraclinoid, Rt. ACA, Rt. MCA	Hydration dexamethasone 4 mg/hr for 5 days	Partially Lt. side weakness IV
Gutiérrez et al. ¹⁰⁾ (2001)	F/55	Lt. opthalmic	5 mm	Rt. hemiparesis, aphasia	16 hours No after	No	No	M1, M2, A1, A2	IA papaverine M1, M2, A1, A2	Slight Rt. hemiparesis
Kitazawa et al. ¹⁴⁾ (2005)	F/21	Lt. paraclinoid	4 mm	Aphasia, gerstmann syndrome	12	No	No	Lt. M2	Chemical angioplasty Triple H	Fully
Kitazawa et al. ¹⁴⁾ (2005)	F/53	Lt. paraclinoid	4 mm	Aphasia	6		SAH		Triple H	Fully
Kitazawa et al ¹⁴⁾ (2005)	F/63	Lt. paraclinoid	5 mm	Aphasia,Rt. side weakness IV	Ś	No	Mild EDH	Rt. ACA, MCA	Triple H, IA papaverine	Fully
Paolini et al. ¹⁷⁾ (2005)	F/47	Rt. MCA bifurcation	8 mm	Lt. facial droop Lt. side weakness IV	28	No	Small ICH around clipping site	Rt. M1 segment	Hydration Antiplatelet	Fully
Hiroaki et al. ¹¹⁾ (2016)	F/62	Lt. PCoA	5 mm	Aphagia, Rt. hemiplegia	11	No	No	Bilateral A1, bilateral PCA, Lt. M1, Rt. M3–M4	Hypervolemic and antiplatelet Tx.	Acalculia and paraphasia
Yang et al. ²⁰ (2015)	F/41	Lt. ICA bifurcation	5 mm	Aphasia Rt. facial numbness	28	No	No	Lt. A1, M1	Hydration Antiplatelet Chemical angioplasty	Partially minimal aphasia
Yang et al. ²⁰ (2015)	F/61	Lt. MCA bifurcation	6 mm	Aphasia	10	No	No	I	Hydration Antiplatelet Chemical angioplasty	Partially minimal aphasia
Tsyben et al. ¹⁸⁾ (2016)	F/53	Lt. distal M1	5 mm	Dysphasia, Rt. hemiparesis predominantly upper limb	30 hours No after	0 Z	ON	Lt. MCA	lA verapamil	Minimal dysphasia right upper limb weakness
Tsyben et al. ¹⁸⁾ (2016)	W/70	ACoA, small two Lt. MCA		Right hemiparesis	7	QN	No	Lt. M2, M3	IA verapamil nimodipine 21 days moderate induced hypertension hypervolemia	Fully
Campe et al. ⁴⁾ (2019)	F/69	Rt. MCA	I	Left facial palsy Left hemiparesis	12	No	No	Rt. M1, M2	Antithrombotic Tx. with aspirin Oral nimodipine	Fully

Vasospasm after UIA Surgery | Kim M, et al.

J Korean Neurosurg Soc 64 | July 2021

2
Φ
-
.=
<u> </u>
_
0
Š
\sim
~
e 1. 0

Study	Sex/ age	Sex/ Aneurysm age location	Aneurysm size	Neurologic deficit	POD	Intra op event	Postoperative hemorrhage	Postoperative Location of hemorrhage vasospasm	Treatment	Recovery
Macro et al. ¹⁶⁾ (2020)	F/59	F/59 Lt. MCA bifurcation	5 mm	Rt. hemiparesis, aphasia	9	OZ	Lt. frontobasal Lt. M1, MCA and temporal bifurcation hypodensity	.: frontobasal Lt. M1, MCA and temporal bifurcation hypodensity	IA nimodipine	Dysphasia
Cuoco et al. ⁶⁾ (2020)	F/53	F/53 Lt. MCA bifurcation	5 mm	Rt. hemiparesis, hemianopsia	13 and No 26	Q	No	POD15-diffuse POD26-Rt. P1	POD15-diffuse Hypervolemia POD26-Rt. P1 IA nimodipine	Rt. Hemiphasesis hemianopsia

no neurologic deficit until postoperative day 12. On postoperative day 12, she presented with motor dysphasia and right hemiparesis. Cerebral angiography revealed significant vasospasm on the left A1 and M1 segment (Fig. 1D). After the IA nimodipine injection, the vasospasm was resolved on follow up angiography. The patient also fully recovered a few days after IA nimodipine.

DISCUSSION

CVS with DIND after unruptured aneurysm surgery is rare. We provide a review of the relevant literature. Then we discuss possible causes including hemorrhage, mechanical stress, and TCVS. Then we review our two cases with respect to these three possible causes of pathogenesis.

In our review of the literature, there have been 14 previous cases of CVS with DIND following unruptured intracranial aneurysm surgery^{3,4,10,11,14,16,17,19}. All cases had no SAH prior to unruptured aneurysm surgery. Clinical characteristics, artery of origin, size of aneurysm, time to onset of DIND, and postoperative courses are described in Table 1^{3,4,6,10,11,14,16,17,19,20)} Thirteen patients who suffered from DIND after unruptured clipping surgery were female, and only one patient was male. All aneurysms and CVSs after surgery were in the anterior circulation. All vasospasms were localized at the site of approach for the aneurysm. The size of aneurysm varied from 4 mm to 8 mm, and did not include large aneurysms. Two of 14 cases showed perioperative hemorrhage after postoperative CT, and the other 12 cases did not show postoperative hemorrhage. Paolini et al.¹⁷⁾ reported their vasospasm cases presented a small perioperative hemorrhage in the frontal lobe due to brain retraction after uneventful aneurysm surgery. The onset times of DIND varied considerably, ranging from 16 hours to 28 days after surgery. The mean onset time was 10.5 days for the 14 unruptured aneurysm patients. Three cases of early vasospasm occurred within 4 days after the operation, and 11 cases were delayed.

The first and most common cause of CVS with DIND is hemorrhage. In subarachnoid hemorrhage, several chemical products generating by erythrocyte and their breakdown products such as oxyhemoglobin have been regarded as a mediator of vasospasm. Oxyhemoglobin released from lysed erythrocytes produces reactive oxygen species (ROS) that ac-

artery, PCA : posterior cerebral artery, Tx : treatment, M : male, ACoA : anterior communicating artery

tivates the Rho kinase and protein kinase C pathways, which are known to cause smooth muscle contraction¹³⁾. In addition, ROS and oxyhemoglobin may inhibit nitric oxide (NO) synthase thereby decreasing the levels of NO, which can have a direct effect on arterial smooth muscle contraction. In addition, the production of endothelin, the most potent vasoconstrictor in both vascular endothelial cells and smooth-muscle cells generated by oxyhemoglobin, also may have a significant role in the pathogenesis of CVS¹³⁾. Because of these mechanisms, a thick subarachnoid clot filling with a cistern or fissure has been regarded as an independent predictor of CVS⁵⁾.

The second cause of CVS with DIND is mechanical stress. Mechanical stress is caused by operative manipulation and is another possible factor of cerebral ischemia after an operation. Dissection of the sylvian fissure, manipulation of MCA branches, and clipping and manipulation of the sac to dissect adhesion that irritates the endothelium of the aneurysm may induce a vasocontraction response along the vessels. Surgical manipulation of an aneurysm sac next to the midline on the hypothalamus has also been suggested as a possible mechanism of CVS after unruptured ophthalmic aneurysm surgery. However, these mechanical stresses influence the acute phase of an operation, so delayed onset of CVS suggests that mechanical stress may not explain all cases.

The third cause of CVS with DIND is the trigemino-cerebrovascular system (TCVS). TCVS has been also suggested as a possible factor of DIND and CVS. TCVS, the complex nerve network surrounding the arteries of the Willis circles, may be involved in maintaining a normal vessel diameter by the release of vasodilatory peptides¹⁸⁾. Calcitonin gene-related peptides (CGRPs) are among the most potent microvascular vasodilatory peptides. Vasoconstriction is supposed to be associated with a decrease in CGRP levels in the nerves and an increase in CGRP levels in blood¹⁵⁾. In SAH patients, the level of CGRP has been significantly decreased in severe CVS patients⁷). This suggests that the stimulation of TCVS nerve endings by blood breakdown products or surgery itself is supposed to activate the release of CGRP, which can lead to a delayed depletion of these CGRPs and may induce vasospasm^{2,7)}.

The first case of our reports presented non-hemorrhagic symptomatic CVS after elective clipping surgery. Although there was no perioperative hemorrhage on the postoperative CT scan, the aneurysm instantaneously ruptured during the operation. In the previous literature, mechanical stress occurring on the arterial wall has been investigated as possible source of spasm^{8,12}. We suggest that a momentary rupture can provoke stress on the arterial wall, which may cause mechanical stress and be a possible factor of DIND.

The second case of our reports may be caused by a combination of mechanical stress and TCVS. To the best of our knowledge, there are no reports of DIND where the operation for an unruptured PCoA aneurysm was associated with oculomotor nerve palsy. During the operation for the neck clipping, drilling of the sphenoid wing was performed. Kitazawa et al suggested that drilling of the anterior clinoid process and incision of the dural ring can be responsible for causing vasospasm following internal carotid artery (ICA) aneurysm clipping surgery¹⁴⁾. As sphenoid wings are near the anterior clinoid process and the dural ring of ICA, drilling of the sphenoid wing might provoke mechanical stress causing vasospasm. It may also be correlated with the stimulation of TCVS. The ophthalmic division of the trigeminal nerve that is innervated with intracranial vessels, meninges, and dura can be stimulated by mechanical stress due to drilling^{7,18)}.

CONCLUSION

CVS and delayed ischemic neurological deficit after unruptured aneurysm surgery is very rare. Its etiology and pathophysiology can be triggered by many mechanisms, such as chemical stimuli of blood breakdown products caused by hemorrhage, mechanical stress to an arterial wall, or TCVS. However, several cases show that vasospasm may recover with appropriate treatment. For unruptured aneurysm surgery, clinicians can keep in mind that careful observation and treatments may be needed for potential postoperative CVS with DIND.

CONFLICTS OF INTEREST

No potential conflict of interest relevant to this article was reported.

INFORMED CONSENT

Informed consent was obtained from all individual participants included in this study.

AUTHOR CONTRIBUTIONS

Conceptualization : MK, JP Data curation : MK, WS, DHK, JP Formal analysis : MK, WS Methodology : DHK, JP Project administration : DHK, JP Visualization : MK Writing - original draft : MK Writing - review & editing : MK, WS, JP

ORCID

Myungsoo Kim	https://orcid.org/0000-0003-2764-2508
Wonsoo Son	https://orcid.org/0000-0003-1148-1404
Dong-Hun Kang	https://orcid.org/0000-0002-2977-9340
Jaechan Park	https://orcid.org/0000-0001-7572-3260

References

- Al-Tamimi YZ, Orsi NM, Quinn AC, Homer-Vanniasinkam S, Ross SA : A review of delayed ischemic neurologic deficit following aneurysmal subarachnoid hemorrhage: historical overview, current treatment, and pathophysiology. World Neurosurg 73: 654-667, 2010
- Arienta C, Balbi S, Caroli M, Fumagalli G : Depletion of calcitonin generelated peptide in perivascular nerves during acute phase of posthemorrhagic vasospasm in the rabbit. Brain Res Bull 27 : 605-609, 1991
- Bloomfield SM, Sonntag VK : Delayed cerebral vasospasm after uncomplicated operation on an unruptured aneurysm: case report. Neurosurgery 17 : 792-796, 1985
- Campe C, Neumann J, Sandalcioglu IE, Rashidi A, Luchtmann M : Vasospasm and delayed cerebral ischemia after uneventful clipping of an unruptured intracranial aneurysm - a case report. BMC Neurol 19 : 226, 2019
- Claassen J, Bernardini GL, Kreiter K, Bates J, Du YE, Copeland D, et al. : Effect of cisternal and ventricular blood on risk of delayed cerebral ischemia after subarachnoid hemorrhage: the Fisher scale revisited. Stroke 32 : 2012-2020, 2001
- 6. Cuoco JA, Guilliams EL, Rogers CM, Patel BM, Marvin EA : Recurrent

cerebral vasospasm and delayed cerebral ischemia weeks subsequent to elective clipping of an unruptured middle cerebral artery aneurysm. **World Neurosurg 141 :** 52-58, 2020

- Edvinsson L, Juul R, Jansen I : Perivascular neuropeptides (NPY, VIP, CGRP and SP) in human brain vessels after subarachnoid haemorrhage.
 Acta Neurol Scand 90 : 324-330, 1994
- Findlay JM, Macdonald RL, Weir BK, Grace MG : Surgical manipulation of primate cerebral arteries in established vasospasm. J Neurosurg 75 : 425-432, 1991
- Frontera JA, Fernandez A, Schmidt JM, Claassen J, Wartenberg KE, Badjatia N, et al. : Defining vasospasm after subarachnoid hemorrhage: what is the most clinically relevant definition? Stroke 40 : 1963-1968, 2009
- Gutiérrez O, Caldas JG, Rabello JP : Unruptured aneurysm: vasospasm after surgery and endovascular treatment. A case report. Interv Neuroradiol 7 : 37-39, 2001
- Hashimoto H, Kameda M, Yasuhara T, Date I : A case of unexpected symptomatic vasospasm after clipping surgery for an unruptured intracranial aneurysm. J Stroke Cerebrovasc Dis 25 : e25-e27, 2016
- Hosoda K, Fujita S, Kawaguchi T, Shose Y, Hamano S, Iwakura M : Effect of clot removal and surgical manipulation on regional cerebral blood flow and delayed vasospasm in early aneurysm surgery for subarachnoid hemorrhage. Surg Neurol 51 : 81-88, 1999
- Kasuya H, Weir BK, White DM, Stefansson K : Mechanism of oxyhemoglobin-induced release of endothelin-1 from cultured vascular endothelial cells and smooth-muscle cells. J Neurosurg 79: 892-898, 1993
- Kitazawa K, Hongo K, Tanaka Y, Oikawa S, Kyoshima K, Kobayashi S : Postoperative vasospasm of unruptured paraclinoid carotid aneurysms: analysis of 30 cases. J Clin Neurosci 12: 150-155, 2005
- Kokkoris S, Andrews P, Webb DJ : Role of calcitonin gene-related peptide in cerebral vasospasm, and as a therapeutic approach to subarachnoid hemorrhage. Front Endocrinol (Lausanne) 3 : 135, 2012
- Marco C, Monica T, Pasquale A, Alessandro P, Alessandro D, Gianluigi Z, et al. : A case report of cerebral vasospasm following elective clipping of unruptured aneurysm: pathogenetic theories and clinical features of a dangerous underestimated event. Science Repository 3 : 1-6, 2020
- Paolini S, Kanaan Y, Wagenbach A, Fraser K, Lanzino G : Cerebral vasospasm in patients with unruptured intracranial aneurysms. Acta Neurochir (Wien) 147 : 1181-1188, 2005
- Tsyben A, Paldor I, Laidlaw J : Cerebral vasospasm and delayed ischaemic deficit following elective aneurysm clipping. J Clin Neurosci 34 : 33-38, 2016
- Uddman R, Edvinsson L, Ekman R, Kingman T, McCulloch J : Innervation of the feline cerebral vasculature by nerve fibers containing calcitonin gene-related peptide: trigeminal origin and co-existence with substance P. Neurosci Lett 62 : 131-136, 1985
- Yang K, Ahn JS, Park JC, Kwon DH, Kwun BD : Clinical and angiographical delayed cerebral vasospasms after uncomplicated surgical clipping of unruptured intracranial aneurysms: illustrated review and two case reports. **Turk Neurosurg 25 :** 662-665, 2015