

doi: 10.1093/jscr/rjw124 Case Report

CASE REPORT

# Intravascular extra-digital glomus tumor of the forearm

Mohammed Muneer<sup>1</sup>, Ali Alkhafaji<sup>1</sup>, Ayman El-Menyar<sup>2,3,\*</sup>, Talal Al-Hetmi<sup>1</sup>, Habib Al-Basti<sup>1</sup>, and Hassan Al-Thani<sup>1</sup>

<sup>1</sup>Department of Surgery, Hamad Medical Corporation, Doha, Qatar, <sup>2</sup>Clinical Research, Trauma Surgery, Hamad General Hospital, Doha, Qatar, and <sup>3</sup>Clinical Medicine, Weill Cornell Medical College, Doha, Qatar

\*Correspondence address. Clinical Research, Trauma Surgery, Hamad General Hospital, PO Box 3050, Doha, Qatar. Tel: +97444394029; Fax: +97444394031; E-mail: Aymanco65@yahoo.com

#### **Abstract**

Intravascular glomus tumor in the forearm is very rare and usually presents with persistent pain and focal tenderness. The diagnosis of this condition can be easily missed or delayed. There is no successful treatment so far other than surgical excision in most of cases. We presented a 45-year-old female presented with intravascular glomus tumor in her left forearm. The swelling was excised and the post-operative course was uneventful. Intravascular glomus tumor of the forearm is extremely rare and the persistent pain and tenderness are very suspicious. Diagnostic imaging may not be indicated in every case.

# INTRODUCTION

A glomus tumor is a benign vascular tumor that originates from the smooth muscle cells of the glomus body that involved in thermal regulation [1, 2]. It accounts for 1–2% of the soft tissue tumors of the hand [3, 4]. Subungual glomus tumors (75-90%) are more common because of the high concentration of glomus bodies [1, 5]. Extra-digital presentations mainly reported in the palm, wrist, forearm, foot, bone, stomach, colon, cervix and mesentery [5]. Intravascular glomus tumors are extremely uncommon especially that originate from the intravascular layer of the forearm [5–9]. Extra-digital glomus tumors are usually presented with pain and localized tenderness [1, 2]. The diagnosis is frequently delayed due to lack of awareness among physicians and low level of suspicion [1, 2]. A comprehensive physical examination, detailed medical history, in-depth imaging and early surgical excision upon clinical suspicion may prevent delayed or incorrect diagnosis [9]. We report a case of intravascular glomus tumor in the forearm of a 45-year-old female managed successfully by surgical incision.

# **CASE PRESENTATION**

A 45-year-old female presented with a persistently tender and painful swelling in her left forearm for more than 2 years. The lesion was of a small size (1  $\times$  2 cm size) as shown in Fig. 1. However, no sensory alteration or temperature hypersensitivity was observed. The patient denied any family history of similar condition or traumatic injury to the forearm. The swelling was excised (Fig. 2). Interestingly, a superficial vein was feeding the lesion. Therefore, the feeding vein was cauterized and the lesion was sent for histopathology that confirms the diagnosis of intravascular glomus tumor.

### DISCUSSION

Beham and Fletcher [6] described the origin of glomus tumor histogenetically as they derive from intramural epithelioid cells of the venous part of an arteriovenous anastomosis. Glomus tumor can be classified as digital/ subungual lesions or extra-

Received: May 24, 2016. Accepted: June 20, 2016

Published by Oxford University Press and JSCR Publishing Ltd. All rights reserved. © The Author 2016.

This is an Open Access article distributed under the terms of the Creative Commons Attribution Non-Commercial License (http://creativecommons.org/licenses/by-nc/4.0/), which permits non-commercial re-use, distribution, and reproduction in any medium, provided the original work is properly cited. For commercial re-use, please contact journals.permissions@oup.com

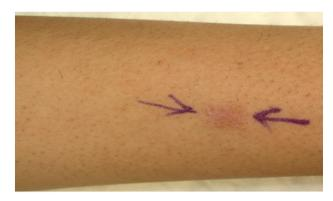

Figure 1: Small forearm discolored swelling

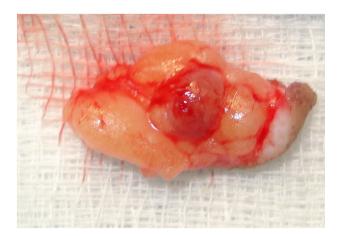

Figure 2: Glomus tumor after excision.

digital, solitary or multiple, sporadic or familial lesions. Intravascular glomus tumors are extremely rare [5]. There is marked predilection for fingers particularly subungual followed by palm, wrist, forearm and foot in occurrence of glomus tumors. To the best of our knowledge, only few cases of intravascular glomus tumor in forearm were reported in the medical literature published in English (Table 1) [1, 5-10]. Recently, Temiz et al. [1] described five extra-digital cases (four males and one female) with a mean age of 35 years. All treated surgically (two lesions were located at the arm region, two lesions at the crural region and one lesion at the sternal area).

The subungual lesions reported to be more common in women than in men, which are approximately three times [1-3]. However, the review of previous case reports on extradigital glomus tumors in the forearm revealed no gender predilection [5-9]. All reported cases were among adults with age ranging from 40 to 81 years [5-9].

These reports also revealed the presentation as persisting pain and focal tenderness, subcutaneous nodules or a mass with a variable symptoms [5-9]. Lee et al. [9] reported a 7-year history of chronic pain and focal tenderness of the forearm in a 44-yearold woman. Acebo et al. [8] also reported a case of glomus tumor in the forearm in which a 79-year-old woman presented with a history of pain and the dimension of the tumor was 14 cm, which is the largest intravenous growth ever reported. Our case also presented with a swelling in the forearm with a history of pain for more than 2 years with severe tenderness.

In addition, there was no sensory alteration or temperature hypersensitivity observed. This was in line with previously

Table 1 Case reports of forearm intravascular glomus tumor

-			•
Author (year)	Country	Age, gender	Immunohistology
Beham and Fletcher (1991) [6]	Austria	40, Male	Positive for vimentin, actin, myosin, S-100 protein and neurofilaments
Googe and Griffin (1993) [7]	USA	66, Male	Positive for vimentin, smooth muscle actin and muscle specific actin; negative for desmin, factor VIII- related antigen, epithelial membrane antigen, cytokeratins, S-100 protein and chromogranin
Acebo et al. (1997) [8]	Spain	79, Female	Positive for vimentin, alpha-smooth-muscle actin and collagen IV
Lee et al. (2010) [9]	Canada	81, Male	Smooth muscle actin immunoreactivity but negative for keratin and S-100
George et al. (2012) [10]	UK	65, Male	Positive staining with smooth muscle actin, vimentin and CD34. They did not stain with S-100, MNF-116 or CD31. Reticulin and elastic Van Gieson stains highlighted the involvement of the vein wall described.
Temiz et al. (2016) [1]	India	Two cases out of 5 <sup>a</sup>	Not mentioned
Lee et al. (2014) [5]	South Korea	44, Female	Smooth muscle actin
Present case	Qatar	45, Female	Positive for actin and S- 100 protein

<sup>&</sup>lt;sup>a</sup>Details of individual cases were not mentioned.

reported cases since none of them reported sensory alterations or temperature hypersensitivity that is more common with the subungual lesions [5-9]. Therefore, the clinical presentation of intravascular glomus tumors is variable. When a patient with a glomus tumor presents with a clear history of painful, focally tender and 'palpable' subcutaneous nodule or swelling; then the need for magnetic resonance imaging study is unjustified clinically and practically, unless it is requested for academic purpose. Ultrasound imaging could be useful in some cases. Therefore, most of the reported cases including ours where studied only histologically. Previous histological reports revealed that the neoplastic cells were positive for vimentin, smooth muscle actin and muscle specific actin [6-8].

There is no treatment for a glomus tumor except surgical excision; however, if the lesion is not palpable, it can be easily missed or confusing with other diagnoses such as neuralgia, arthritis and psychosomatic pain [5]. Small lesions can be treated with laser ablation using argon or carbondioxide lasers, sclerotherapy using sodium tetradesyl or hypertonic saline solution [1]. Recurrence is infrequent and is usually due to incomplete excision and fortunately; the conversion to a malignant tumor is reported to be very rare; about <1% [2, 5].

## CONCLUSIONS

Intravascular glomus tumor of the forearm is extremely rare and the persistent symptoms of pain and tenderness are very suspicious. In such clinical presentation, diagnostic imaging may not be indicated in every lesion.

# **COMPETING INTERESTS**

The authors declare that they have no competing interests and no financial issue to disclose.

This research did not receive any specific grant from any funding agency in the public, commercial or not-for-profit sector.

#### **ETHICS APPROVAL**

A waiver of consent was granted as the patient data were retrieved anonymously with confidentiality and the case report was approved by the medical research center at Hamad Medical Corporation with IRB #16141/16.

#### REFERENCES

1. Temiz G, Şirinoğlu H, Demirel H, Yeşiloğlu N, Sarıcı M, Filinte GT. Extradigital glomus tumor revisited: painful subcutaneous nodules located in various parts of the body. Indian J Dermatol 2016;61:118.doi:10.4103/0019-5154.174080.

- 2. Folpe AL, Fanburg-Smith JC, Miettinen M, Weiss SW. Atypical and malignant glomus tumors: analysis of 52 cases, with a proposal for the reclassification of glomus tumors. Am J Surg Pathol 2001;25:1-12.
- 3. Nigam JS, Misra V, Singh A, Karuna V, Chauhan S. A glomus tumour arising from the flexor aspect of the forearm: a case report with review of the literature. J Clin Diagn Res 2012:6:1559-61.
- 4. Smith KA, Mackinnon SE, Macauley RJ, Mailis AJ. Glomus tumor originating in the radial nerve: a case report. Hand Surg Am 1992;17:665-7.
- 5. Lee SK, Song DG, Choy WS. Intravascular glomus tumor of the forearm causing chronic pain and focal tenderness. Case Rep Orthop 2014;2014:619490. http://dx.doi.org/10.1155/ 2014/619490.
- 6. Beham A, Fletcher CD. Intravascular glomus tumour: a previously undescribed phenomenon. Virchows Arch A Pathol Anat Histopathol 1991;418:175-7.
- 7. Googe PB, Griffin WC. Intravenous glomus tumor of the forearm. J Cutan Pathol 1993;20:359-63.
- 8. Acebo E, Val-Bernal JF, Arce F. Giant intravenous glomus tumor. J Cutan Pathol 1997;24:384-9.
- 9. Lee S, Le H, Munk P, Malfair D, Lee ChH, Clarkson P. Glomus tumour in the forearm: a case report and review of MRI findings. JBR-BTR 2010;93:292-5.
- 10. George SM, Morrison IK, Farrant PB, Coburn PR. Intravenous glomus tumor of the upper arm. BMJ Case Rep 2012;2012. doi:10.1136/bcr.11.2011.5152.