



Case report

Bilateral kidney matrix stones: a rare case



Mounir Lahyani^{1,8}, Yassine Rhannam¹, Amine Slaoui¹, Alae Touzani¹, Tarik Karmouni¹, Khalid Elkhader¹, Abdellatif Koutani¹, Ahmed Ibn attya Andaloussi¹

¹Department of Urology B, Ibn Sina Hospital, Rabat, Maroc

&Corresponding author: Mounir Lahyani, Department of Urology B, Ibn Sina Hospital, Rabat, Maroc

Key words: Kidney stone, open surgery, PCNL, matrix

Received: 09/09/2015 - Accepted: 25/11/2015 - Published: 20/10/2016

Abstract

Kedney matrix stones are a rare form of calculi. Flank pain and urinary tract infections (UTI) are the most common presentations of matrix calculi. The diagnosis is usually made at surgery, but some preoperative radiographic findings might be suggestive. Open surgery was the method of choice for treatment. However, combination of ureterorenoscopy and percutaneous nephrolithotomy (PCNL) was found to be safe and effective. We report a rare case of renal and ureteral matrix stones that were diagnosed and treated by open surgery. We also describe its clinical, radiological and therapeutic features through a review of the literature.

Pan African Medical Journal. 2016; 25:102 doi:10.11604/pamj.2016.25.102.7926

This article is available online at: http://www.panafrican-med-journal.com/content/article/25/102/full/

© Mounir Lahyani et al. The Pan African Medical Journal - ISSN 1937-8688. This is an Open Access article distributed under the terms of the Creative Commons Attribution License (http://creativecommons.org/licenses/by/2.0), which permits unrestricted use, distribution, and reproduction in any medium, provided the original work is properly cited.



Introduction

Kidney matrix stones (KMS) are a rare form of urinary calculi, presenting a diagnostic and therapeutic dilemma to the practising urologist [1]. By contrast with the normally brittle calcigerous calculi, they are soft, pliable and amorphous [2]. These radiolucent concretions are composed primarily of a noncrystalline mucoprotein matrix.

Patient and observation

Mr A.A. 45 years old, without medical history, complains of right back pain with several episodes of pyelonephritis. Clinical examination was normal. The urinalysis revealed a urinary infection due to Escherichia-coli. The renal function was impaired (Creatinine = 25 mg / l) . X-ray showed no calcium Image of the urinary tract. Ultrasound shows an important right hydronephrosis with multiple slightly echogenic formations in the renal pelvis. CT found an hydronephrosis reducing the renal parenchyma secondary to several large ureteric and caliceal obstructive stones with a low density (520-680 UH) (Figure 1). The left kidney was hypotrophic. The metabolic and phosphocalcic analysis were normal. Antibiotic therapy was started and an open pelvis renal lithotomy was performed. The extracts stones had a soft consistency and look like the 'calamari' (Figure 2). The patient received two months later a rigid ureteroscopy which allowed the mechanical extraction of residual fragments which has migrated in the lower ureter.

Discussion

KMS also known as fibrinomas, colloid calculi or albumin calculi, are a rare form of calculi first described in 1908 by Gage and Beal [3]. The matrix is composed of \approx 64% protein, 9% free sugars, 5% glucosamines, 10% water and 12% inorganic ash . Boyce and Garvey demonstrated that this organic substance is similar, but not identical, to the matrix component of the calcareous stones [4]. According to their analysis, the matrix consisted of mucopolysaccharide (one third) and protein (two thirds); the main components of carbohydrates were hexose and hexosamine, whereas threonine, leucine, serine, tyrosine, arginine and lysine were the most common amino acids of the protein component. By

contrast with normal calcigerous renal calculi, which are more common in males, RMS are more common in females [2]. They also have tendency to occur in patients who are stone-formers, especially if they have previously had surgery for stone disease. The main risk factors for this type of stones are previous surgery for stone disease and/or recurrent UTIs, especially due to Proteus mirabilis or Escherichia-coli [5]. Proteinuric patients with glomerulonephritis on dialysis are also at high risk of developing matrix calculi. Seven such patients with considerable persistent proteinuria are reported [5]. The link between KMS and chronic kidney failure is of interest, especially in patients on maintenance hemodialysis, in whom proteinuria and/or UTI or positive urine culture could represent risk factors for developing matrix stones [6]. The clinical presentation of patients with matrix stones is similar to those with calcium nephrolithiasis, flank pain and UTI being the most common symptoms. The imaging of matrix stones can be difficult because no specific radiological investigation is available: in most cases, the diagnosis is only made after surgery [6]. Ultrasound shows solid structure without a hyperechogenicity of stones and acoustic shadowing, depending on the amount of mineralization.

The computed tomography (CT) appearance of KMS varies, depending on mineral volume, composition and internal distribution. Some authors described egg-shaped matrix stones with a mineral rim and soft tissue center [1]. MRI shows a hypointense signal in T1-weighted images and a slight hyper-intense signal in T2weighted images. No obvious contrast enhancement was found after gadolinium administration in T1-weighted images [7]. Histological examination of these calculi shows laminar concentric rings of organized matrix with an orderly, layered deposition of minerals. In the past, open surgery was the preferred technique [2]. Due to the soft consistency of the stones, methods like milking of the proteinaceous material from the ureter into the bladder or use of a special bottle brush to clear the pelvicalyceal system were used during this procedure [8]. Nowadays, the most appropriate choice in the treatment of KMS is the endourological option. Both procedures, the antegrade (PCNL) and the retrograde (RIRS) one, have been used by various authors [9]. PCNL may be safe and effective to remove matrix calculi in a single session, while the ureteroscopic approach is often inadequate with large bulk of stones. SWL is usually ineffective due to the stones gelatinous component and a lack of breakable mineral content [1]. Fortunately, these stones have a very low recurrence rate once the stone is completely cleared. Prophylaxis with antibiotics is believed to be effective to

avoid KMS recurrences. Several preparations for lowering urine pH might also be useful in treating patients with infected renal stones [10]. In future, prospective multicentre studies are necessary to provide insights into the aetiopathogenesis of this rare entity. Histochemical investigation can also provide an insight into the possible sequence of events in normal calculogenesis [2].

Conclusion

KMS are a rare entity. The diagnosis is usually made at surgery, but some preoperative radiographic findings might be suggestive. Open surgery was the method of choice for treating these patients in the past. However, recently it was replaced by endourological intervention. Washing the pelvis and prophylaxis with antibiotics are believed to be effective to avoid recurrences.

Competing interests

The authors declare no conflict of interests.

Authors' contributions

All authors mentioned have contributed to the development of this manuscript. All authors also declare to have read and approved the final manuscript.

Figures

Figure 1: CT showing a right hydronephrosis and hypotrophic left kidney secondary to bilateral renal pelvis and caliceal stones

Figure 2: Soft and whitish calculi extracted by renal pelvis lithotomy

References

- Bani-Hani AH, Segura JW, Leroy AJ. Urinary matrix calculi: our experience at a single institution. J Urol .2005; 173 (1): 120-3. PubMed | Google Scholar
- Stoller ML, Gupta M, Bolton D, Irby PB 3rd. Clinical correlates of the gross, radiographic, and histologic features of urinary matrix calculi. J Endourol. 1994; 8 (5): 335-40. PubMed | Google Scholar
- Gage H, Beal HW. Fibrinous calculi in the kidney. Ann Surg. 1998; 48 (3): 378-387. PubMed | Google Scholar
- Boyce WH, King JS Jr. Crystal-matrix interrelations in calculi. J Urol. 1959; 81 (3): 351. PubMed |Google Scholar
- Bommer J, Ritz E, Tschöpe W, Waldherr R, Gebhardt M.
 Urinary matrix calculi consisting of microfibrillar protein in patients on maintenance hemodialysis. Kidney Int. 1979; 16

 (6): 722-8. PubMed | Google Scholar
- Shah HN, Kharodawala S, Sodha HS, Khandkar AA, Hegde SS, Bansal MB. The management of renal matrix calculi: a singlecentre experience over 5 years. BJU Int. 2009; 103 (6): 810-814. PubMed | Google Scholar
- Liu CC, Li CC, Shih MC, Chou YH, Huang CH. Matrix stone. J Comput Assist Tomogr. 2003; 27 (5): 810-3.PubMed | Google Scholar
- Anjum MI, Palmer JH. Stone matrix clearance from the pelvicalyceal system using a bottle-brush. Br J Urol. 1996; 78 (3): 460-463. PubMed | Google Scholar
- Chan CH, El-Hakim A, Andonian S. Renal matrix stone managed by ureteroscopic holmium laser lithotripsy. Can J Urol.2010; 17 (2): 5127-5130. PubMed | Google Scholar
- Miwa S, Yamamoto H, Sugata T. Antibiotic's therapy was effective in preventing bilateral staghorn renal matrix stones.
 Urol Res. 2011; 39 (1): 69-72. PubMed | Google Scholar

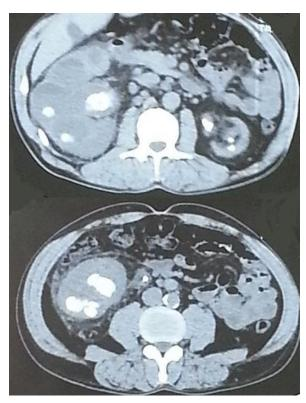

Figure 1: CT showing a right hydronephrosis and hypotrophic left kidney secondary to bilateral renal pelvis and caliceal stones

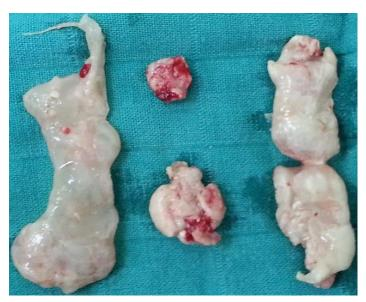

Figure 2: Soft and whitish calculi extracted by renal pelvis lithotomy