Acetabular Insufficiency Fracture Following Prolonged Alendronate Use and the Failure of Total Hip Arthroplasty in "Frozen" Bone: Two Cases Report

Sang-Joon Kwak, MD^{*,+}, Yoon-Je Cho, MD^{*}, Gwang-Young Jung, MD^{*}, Joo-Hyun Lee, MD^{*}, Young-Soo Chun, MD⁺, Kee-Hyung Rhyu, MD⁺

Department of Orthopaedic Surgery, Kyung Hee Medical Center, Kyung Hee University College of Medicine, Seoul, Korea* Department of Orthopaedic Surgery, Hallym University Hangang Sacred Heart Hospital, Hallym University College of Medicine, Seoul, Korea[†] Department of Orthopaedic Surgery, Kyung Hee University Hospital at Gangdong, Kyung Hee University College of Medicine, Seoul, Korea[†]

Atypical insufficiency fracture of the femur following prolonged bisphosphonate use is well described. Regardless of the cause, insufficiency fracture of the acetabulum is extremely rare, and no reports have described insufficiency fractures of the acetabulum that are associated with prolonged bisphosphonate use. This report demonstrates the possibility of insufficiency fracture at the acetabulum following long-term alendronate use and the necessity of particular care in managing insufficiency fractures in "frozen" bone. We describe two cases of insufficiency fracture of the acetabulum following 6 years of alendronate use. Given the patients' medical histories and bone biopsy findings, these insufficiency fractures were thought to be attributable to alendronate use. One case involved the left hip and the presence of pelvic fractures on the opposite side. The patient was treated using cementless total hip arthroplasty (THA), which failed 1 year after surgery. The hip was revised with a massive bone graft and a supportive wire mesh. The other case was managed via THA with a Ganz reinforcement ring due to concerns regarding the use of a cementless implant.

Key Words: Total hip replacement, Alendronate, Acetabulum, Insufficiency fracture

Submitted: January 20, 2017 1st revision: May 9, 2017 2nd revision: May 22, 2017 3th revision: August 23, 2017 Final acceptance: August 25, 2017 Address reprint request to

Yoon-Je, Cho, MD

Department of Orthopaedic Surgery, Kyung Hee Medical Center, Kyung Hee University College of Medicine, 23 Kyungheedae-ro, Dongdaemun-gu, Seoul 02447, Korea TEL: +82-2-2639-5305 FAX: +82-2-2633-7571 E-mail: yjcho@khmc.or.kr This is an Open Access article distributed under the terms of the Creative Commons Attribution Non-Commercial License (http://creativecommons. org/licenses/by-nc/4.0) which permits unrestricted non-commercial use, distribution, and reproduction in any medium, provided the original work is properly cited.

Sang-Joon Kwak et al. Acetabular Fracture Associated with Alendronate

Bisophosphonate agents effectively prevent fractures caused by osteoporosis and also produces excellent increases in bone mineral density (BMD) and several studies have demonstrated their outcomes¹). However, with respect to long-term bisphosphonate treatment, many researchers have reported decreases in the effects of bisphosphonate over time and many potential risks associated with bone weakness due to the prolonged suppression of bone turnover, such as the risks of atypical fractures in the femur²⁻⁴⁾. To date, most reports on atypical fractures due to long-term bisphosphonate use have described fractures in the subtrochanter or the diaphysis of the femur⁴, and no reports have described acetabular insufficiency fractures associated with prolonged bisphosphonate treatment. In this report, we described two cases of insufficiency fracture of the acetabulum following long-term treatment with alendronate.

CASE REPORT

1. Case 1

A 77-year-old female visited the clinic due to aggravating bilateral hip pain for several days without any history of recent trauma. Her history included hysterectomy for cervical cancer approximately 17 years ago and she had no radiation therapy for the cancer. She had started taking 70 mg of oral alendronate once per week 6 years ago due to a diagnosis of osteoporosis. Fractures of the right ramus of the pubis, the right wing of sacrum, the left medial acetabular wall and the left femoral head were diagnosed via hip X-rays (Fig. 1A). The lateral cortex of the lateral femur was observed to be thickened in comparing with right side, but it was not significant and authors could not have confidence that the finding was correlated with the significant change from the alendronate use (Fig. 1A). The BMD measured in the 2nd lumbar vertebra region was 0.821 g/cm². The T-score was –1.0. The BMD measured

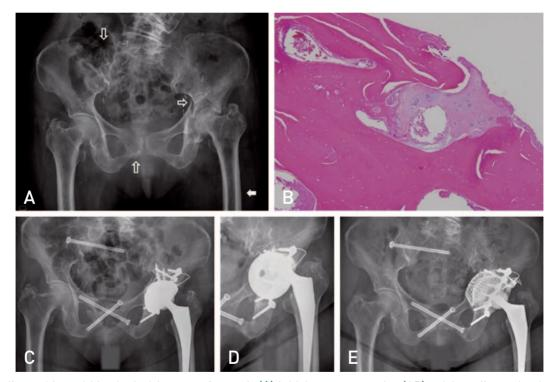

Fig. 1. Radiographic and histological images of case 1. (A) Initial anteroposterior (AP) pelvis radiograph, showing axial migration of the left femoral head into a protruding acetabulum with disruption of the medial wall. Concomitant fractures were found at ala of right sacrum and right pubis (arrows). (B) Histological findings of fractured fragmented bone from the patents of case 1, showing dead bone with empty lacunas and without any lining osteoblasts (H&E stain, ×100). (C) Postoperative AP pelvis radiograph, showing internal fixation with cannulated screw at ala of right sacrum and pubis. Left acetabular fracture was managed by internal fixation using a reconstructive plate on the posterior wall and wiring following total hip arthroplasty with primary cementless cup. (D) AP pelvis radiograph at 1 year after operation, revealing loosening failure of cementless acetabular cup. (E) Left acetabulum was reconstructed by impaction morselised bone graft on the wire mesh support.

Hip Pelvis 29(4): 286-290, 2017

in the right femoral neck was 0.748 g/cm². T-score was -1.8. Alkaline phosphatase (ALP) was 109 IU/L (normal range, 50-128 IU/L), osteocalcin was 4.4 ng/mL (normal range, 3.2-12.2 ng/mL) and cross-linked telopeptide of collagen type I (CTx) was 0.495 ng/mL (normal range, 0.01-1.00 ng/mL). All markers were within normal ranges. Surgery was performed on the right sacrum with a cortical screw and an external fixator, and the left acetabulum and the femoral head were treated using total hip arthroplasty (THA) (Fig. 1C). A cementless press-fit cup and stem were used for THA. Alendronate treatment was stopped, and treatment with human recombinant parathyroid hormone was started. The potential risk of metastatic malignancy from the patient's prior cervical cancer was excluded via bone biopsy at three points of acetabular dome and one point of fracture site. Bone biopsy results revealed no osteocytes in the lacuna and neither osteoclasts nor osteoblasts on the surface of the bone tissue (Fig. 1B). One year after THA was performed, the acetabular cup had protruded into the pelvic cavity, causing a large deficit in the medial wall (Fig. 1D). Revision arthroplasty was performed with a cancellous bone allograft supported by wire mesh (Fig. 1E).

2. Case 2

A 61-year-old female visited the clinic due to pain in the left inguinal area. The patient had no history of trauma, and her pain, which started 5 to 6 months earlier, was worsening. She had previously been diagnosed with rheumatoid arthritis (RA) and had received THA for her right hip 5 years ago. Her RA involved no sites other than both hips, and we

planned THA for the left hip with recovery of the right hip. Systemic manifestations due to RA were unremarkable and were controlled with nonsteroidal anti-inflammatory drugs. Rheumatoid factor was normal at 11.9 IU/mL (normal range, <14 IU/mL). The patient's osteoporosis had been treated with 70 mg alendronate for 6 years. At the clinic, a fracture in the left medial acetabular wall was observed in X-ray images (Fig. 2A). The BMD measured in the 2nd lumbar vertebra region was 1.081 g/cm². The T-score was -1.0. The BMD measured in the left femoral neck was 0.975 g/cm². T-score was -1.6. ALP and CTx were within normal ranges (ALP, 83 IU/L; CTx, 0.140 ng/mL), whereas osteocalcin levels were abnormally low (0.3 ng/mL). Bone biopsy were taken at two points of acetabular dome by bone biopsy needle. The biopsies revealed no osteocytes in the lacuna and neither osteoblasts nor osteoclasts on the surface of the bone tissue (Fig. 2B).Internal fixation of the fracture and the implantation of autologous cancellous bone on the medial wall were followed by THA with a Ganz reinforcement ring (Fig. 2C).

DISCUSSION

Researchers have reported low incidence rates of insufficiency fractures of the hip, most of which involve the pubis, sacrum, and/or femur⁵). For whatever reason, insufficiency fractures involving the acetabulum are extremely uncommon. Cases of insufficiency fractures in the acetabulum have been reported in patients with RA who were treated with high-dose corticosteroids⁶ and in a patient with severe osteoporosis⁷. We determined that the insufficiency fractures

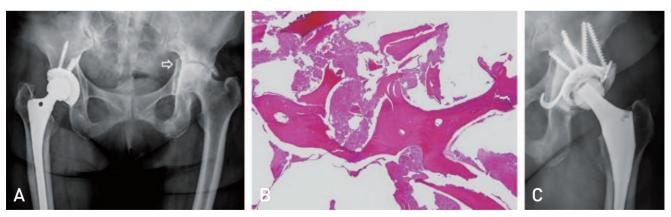

Fig. 2. Radiographic and pathologic images of case 2. (**A**) Initial plain radiograph of pelvis at the time with left hip pain, revealing axial migration of the left femoral head into a protruding acetabulum with disruption of the roof. (**B**) Biopsy of trabecular bone (H&E stain, ×100), showing very thin, fragmented lamella bone and absence of surface osteoid, osteoclasts, and osteoblastslooks like dead bone. (**C**) Anteroposterior pelvis radiograph taken 6 months after surgery with total hip arthroplasty using Ganz reinforcement ring and allogenous bone graft.

Sang-Joon Kwak et al. Acetabular Fracture Associated with Alendronate

described in the current report were caused by the long-term use of alendronate for the following reasons; First, the patients in these cases had experienced pain without any trauma. Second, we could not identify any ordinary cause of an insufficiency fracture, such as severe osteoporosis, advanced RA, radiation therapy, reconstructive surgery or a metabolic disease5. BMD for the involved patients produced higher T-scores than the diagnostic threshold for osteoporosis. The second patient had previously been diagnosed with RA but had no history of high-dose corticosteroid treatment. RA is a predisposing cause of insufficiency fracture because highdose corticosteroid treatment is used to treat patients with advanced RA⁶. Third, both of the described patients had used alendronate for more than 5 years, and biopsies revealed signs of an extreme reduction in bone metabolism, such as the loss of osteocytes in the lacunae and a sparse number of osteoblasts and osteoclasts^{4,8)}. These findings for atypical fractures due to bisphosphonate use are indicative of a phenomenon known as "frozen" bone²⁾.

Several cases of atypical insufficiency fractures of the femur following bisphosphonate use have been reported^{3,4)}. Currently, the dominant opinion is that bisphosphonate treatment increases the risk of insufficiency fractures by inhibiting bone turnover^{1,2,9)}. There are two possible reasons that the subtrochanter and the diaphysis of the femur are the most common regions where such insufficiency fractures occur. First, these areas have high levels of cortical bone. If bone turnover declines, the strength of cortical bone is significantly weakened, and the risk of fracture increases²). This explanation is also applicable to the acetabulum. Second, the lateral part of the femur is the site where tensile strength is concentrated, and the associated stress causes the area to become fragile in response to ordinary stress⁸. This explanation is not applicable to the acetabulum. However, a significant degree of weight stress can concentrate at the acetabulum because it is part of a weight-stress pathway down to the legs. Therefore, the acetabulum is also at risk for insufficiency fracture following bisphosphonate use. In this case, however, the fracture happened at the medial wall instead of acetabular dome area, where weight is largely concentrated on. This is assumed that the ratio of the cortical bone to the medial wall is relatively high and that the site is relatively thin.

Insufficiency fractures in the acetabulum require greater care to manage than fractures in the subtrochanter or the diaphysis because acetabulum fractures involve the joint. Thus, further treatment beyond osteosynthesis is generally needed for acetabulum fractures; in the cases described in this report, we conducted THA. Certain authors have reported the use of THA in cases involving an insufficiency fracture of the acetabulum^{6,7)}. Our cases, however, differed from cases described in prior reports because the cases in this study involved fractures in "frozen" bone due to alendronate use. The first case demonstrated that conventional THA with a cementless cup could potentially risk early failure in an acetabulum with "frozen" bone (Fig. 1B). The cementless cups that are commonly used today are fixed on the acetabulum via press-fitting at an early time point; over time, the cup undergoes prolonged fixation via the on-growth or in-growth of acetabular bone on the surface of the cup¹⁰⁾. In the first case, we achieved secure initial fixation but failed to attain prolonged fixation at a year after surgery. However, it is assumed that this failure may be the complication from the instability of the cementless cup due to complicated fracture, especially the fracture involved posterior column of pelvis. On the other hand, the authors noted the long-term use of alendronate as the potential cause of the fractures of this report. It was suspected that changes in bone quality in "frozen" bone may have inhibited the acetabular bone's ongrowth or in-growth process. We believe that it is necessary to perform preparative procedures to secure the acetabulum, such as cup reaming and bone grafting, and to consider other types of implants for the acetabulum, such as a revision cup and reinforcement rings.

In this study, the authors first considered that these cases would have potential for rapid destructive coxarthrosis (RDC). However, RDC has a limit to figure out as the definite cause and the cause of RDC is not clear. The patient's history and biopsy findings in this case showed the possibility of fracture due to prolonged use of alendronate. Particular care should be devoted to the management of this type of fracture because there exist many potential risks of failure associated with conventional treatment and a strong possibility of disability in patients who undergo THA.

CONFLICT OF INTEREST

The authors declare that there is no potential conflict of interest relevant to this article.

REFERENCES

- 1. Bone HG, Hosking D, Devogelaer JP, et al. *Ten years' experience with alendronate for osteoporosis in postmenopausal women.* N Engl J Med. 2004;350:1189-99.
- Odvina CV, Zerwekh JE, Rao DS, Maalouf N, Gottschalk FA, Pak CY. Severely suppressed bone turnover: a potential complication of alendronate therapy. J Clin Endocrinol

Hip Pelvis 29(4): 286-290, 2017

Metab. 2005;90:1294-301.

- 3. Ahn DK, Kim JH, Lee JI, Kim JW. Bilateral femoral neck insufficiency fractures after use of a long-term anti-resorptive drug therapy for osteoporosis: A case report. Hip Pelvis. 2015; 27:115-9.
- 4. Goh SK, Yang KY, Koh JS, et al. Subtrochanteric insufficiency fractures in patients on alendronate therapy: a caution. J Bone Joint Surg Br. 2007;89:349-53.
- 5. Cooper KL. Insufficiency stress fractures. Curr Probl Diagn Radiol. 1994;23:29-68.
- 6. Ozaki D, Shirai Y, Nakayama Y, Uesaka S. A case report of insufficiency fracture of the Fossa acetabuli in a patient with

rheumatoid arthritis. J Nippon Med Sch. 2000;67:267-70.

- Robinson SP, Hammoud S, Sculco TP. Insufficiency fracture of the acetabular medial wall. J Arthroplasty. 2007;22:768-70.
- 8. Nieves JW, Cosman F. Atypical subtrochanteric and femoral shaft fractures and possible association with bisphosphonates. *Curr Osteoporos Rep. 2010;8:34-9.*
- 9. Ott SM. Fractures after long-term alendronate therapy. J Clin Endocrinol Metab. 2001;86:1835-6.
- 10. Ries MD. Review of the evolution of the cementless acetabular cup. Orthopedics. 2008;31(12 Suppl 2): pii: orthosupersite. com/view.asp?rID=37178.