

Open Access: Full open access to this and thousands of other papers at http://www.la-press.com.

Journal of Central Nervous System Disease

Vanishing White Matter Disease in a Spanish Population

Eulàlia Turón-Viñas^{1,2}, Mercè Pineda^{1,2}, Victòria Cusí³, Eduardo López-Laso⁴, Rebeca Losada del Pozo⁵, Luis González Gutiérrez-Solana⁵, David Conejo Moreno⁶, Concha Sierra-Córcoles⁷, Naiara Olabarrieta-Hoyos⁸, Marcos Madruga-Garrido⁹, Javier Aguirre-Rodríguez¹⁰, Verónica González-Álvarez^{1,2}, Mar O'Callaghan^{1,2}, Jordi Muchart and Judith Armstrong-Moron^{2,11}

¹Neurology Department, Fundació, Hospital Sant Joan de Déu, Barcelona, Spain. ²Centro de Investigación Biomédica en Red de Enfermedades Raras (CIBERER), Instituto de Salud Carlos III, Spain. ³Pathology Department, Hospital Sant Joan de Déu, Barcelona, Spain. ⁴Pediatric Neurology Unit, Department of Pediatrics, Reina Sofia University Hospital, Maimonides Institute for Research in Biomedicine of Córdoba (IMIBIC), Córdoba, Spain. ⁵Neuropediatrics Unit, Hospital Infantil Niño Jesús, Madrid, Spain. ⁶Neuropediatrics Unit, Hospital Universitario de Burgos, Burgos, Spain. ⁷Neuropediatrics Unit, Hospital de Jaén, Jaén, Spain. ⁸Neuropediatrics Unit, Hospital de Cruces, Barakaldo-Bizkaia, Spain. ⁹Neuropediatrics Section, Hospital Universitario Virgen del Rocío, Sevilla, Spain. ¹⁰Neuropediatrics Unit, Hospital de Torrecárdenas, Almería, Spain. ¹¹Molecular Genetics Department, Hospital Sant Joan de Déu, Barcelona, Spain.

ABSTRACT: Vanishing white matter (VWM) leukoencephalopathy is one of the most prevalent hereditary white matter diseases. It has been associated with mutations in genes encoding eukaryotic translation initiation factor (*eIF2B*). We have compiled a list of all the patients diagnosed with VWM in Spain; we found 21 children. The first clinical manifestation in all of them was spasticity, with severe ataxia in six patients, hemiparesis in one child, and dystonic movements in another. They suffered from progressive cognitive deterioration and nine of them had epilepsy too. In four children, we observed optic atrophy and three also had progressive macrocephaly, which is not common in VWM disease. The first two cases were diagnosed before the 1980s. Therefore, they were diagnosed by necropsy studies. The last 16 patients were diagnosed according to genetics: we found mutations in the genes *eIF2B5* (13 cases), *eIF2B3* (2 cases), and *eIF2B4* (1 case). In our report, the second mutation in frequency was c.318A>T; patients with this mutation all followed a slow chronic course, both in homozygous and heterozygous states. Previously, there were no other reports to confirm this fact. We also found some mutations not described in previous reports: c.1090C>T in *eIF2B4*, c.314A>G in *eIF2B5*, and c.877C>T in *eIF2B5*.

KEYWORDS: vanishing white matter disease, leukodystrophy, genetics, pathology, children, Spain

CITATION: Turón-Viñas et al. Vanishing White Matter Disease in a Spanish Population. *Journal of Central Nervous System Disease* 2014:6 59–68 doi: 10.4137/JCNSD.S13540. RECEIVED: October 31, 2013. RESUBMITTED: March 16, 2014. ACCEPTED FOR PUBLICATION: April 9, 2014.

ACADEMIC EDITOR: Alexander Rotenberg, Editor in Chief

TYPE: Short Review

FUNDING: Authors disclose no funding sources.

COMPETING INTERESTS: Authors disclose no potential conflicts of interest.

COPYRIGHT: © the authors, publisher and licensee Libertas Academica Limited. This is an open-access article distributed under the terms of the Creative Commons CC-BY-NC 3.0 License.

CORRESPONDENCE: eturon@santpau.cat

This paper was subject to independent, expert peer review by a minimum of two blind peer reviewers. All editorial decisions were made by the independent academic editor. All authors have provided signed confirmation of their compliance with ethical and legal obligations including (but not limited to) use of any copyrighted material, compliance with ICMJE authorship and competing interests disclosure guidelines and, where applicable, compliance with legal and ethical guidelines on human and animal research participants.

Introduction

Vanishing white matter disease (VWMD), also known as childhood ataxia with central hypomyelination (CACH),¹ is one of the most prevalent hereditary white matter diseases.² It typically appears in a previously healthy child, and it produces a progressive neurological deterioration with some acute exacerbations in reaction to certain stimuli, such as infections, cranial trauma, and acute fright.^{3,4} It can also produce optic atrophy and progressive macrocephaly.⁵

The most frequent clinical forms of the disease have their onset during childhood: the early childhood-onset appears before five years of age and the late childhood-onset between ages 5 and 15.^{4,6} The disease may have a chronic progressive course or an acute form, and it is difficult to predict the evolution that each patient will follow even though some efforts to find a correlation between genotype and phenotype have been made. As published before, the evolution can be different even among affected members of the same family.⁶



MRI images show important diffuse abnormalities of the signal on T1 and T2 of almost all the cerebral white matter, with progressive rarefaction and cystic degeneration that leads to its complete disappearance. These findings are better seen on proton density and Fluid attenuated inversion recovery (FLAIR) images, where within the rarified and cystic white matter a stripe-like pattern can be found, which represents remaining tissue strands.

Proton magnetic-resonance spectroscopy shows normal signals at the beginning, but they progressively disappear and a spectrum similar to that of cerebrospinal fluid (CSF) can be recognized.⁷⁻¹¹ Sparing of the U fibers can be found to a variable extent, and it is best seen on T1-weighted images.

It is remarkable that even in the end-stage, when almost all white matter is cystic, atrophy is usually mild if any.

These abnormalities of the white matter are unique and completely different from those seen in other neuropsychiatric disorders because they diffuse and are homogeneous affecting brain and cerebellum.¹²

Radiological criteria for the diagnosis of VWM have been described for MRI studies such as Van der Knaap et al,⁴ and there is an MRI-based approach to the diagnosis of leukodystrophies made by Schiffmann and Van der Knaap in 2009.¹³

Other examinations are of little help in the diagnosis of VWM. There has been reported to be only a slight increase in glycine level in CSF, with a glycine CSF/plasma ratio mildly elevated, much lower than that of the nonketotic hyperglycinemia, but this determination has not proved either to be constant through all the evolution of the disease or present in all confirmed patients.^{6,14}

EEG is normal at the beginning of the disease and progressively shows diffuse lentification of basal activity with multifocal paroxysms. Visual- and auditory-evoked response potentials appear normal at onset and later show an increase in latencies until disappearance of all waves. All these findings are unspecific and can be seen in several neurodegenerative diseases. Electromyography and motor conduction velocity are normal, in contrast to other leucodystrophies such as metachromatic leukodystrophy.⁶

Genetic studies have proved an association between this disease and molecular mutations in five genes (*eIF2B1–5*) encoding the five subunits of eukaryotic translation initiation factor eIF2B (*eIF2Bα–ε*), with the mutations in *eIF2B5* being the most frequent ones in previous reports.^{15–17}

It is known that eIF2B is responsible for initiating mRNA translation to polypeptides, and therefore it is essential to protein synthesis.^{17,18} It is also known that cells are prepared for protein synthesis inhibition in stress situations, to save energy, and to prevent denatured proteins from accumulating. Under stress, eIF2B is inactivated, and therefore mRNA translation cannot begin.¹⁷ It has been reported that mutations in the genes encoding eIF2B could affect protein synthesis inhibition, rendering the cell more vulnerable to stress.¹⁸ Knowing that eIF2B is distributed among different types of cells, it is surprising to find that only glia cells are affected by this vulnerability to stress while neurons and other cells are spared.^{4,18,19} These cells are responsible for forming myelin and providing support and protection for neurons; therefore, their vulnerability may produce an alteration of the myelin.

Histopathological studies confirmed the diagnosis, though nowadays, thanks to advances in genetics and neuroimaging, it is not necessary to take cerebral biopsies or necropsy studies to diagnose this disease.

Until now no curative treatment has been found. What seems to be effective is the prevention of the acute deterioration, avoiding cranial trauma and treating infection aggressively because this seems to prevent or at least foreshorten the deterioration associated with the disease, and it may increase survival.^{1,6} Nevertheless, chronic progression is unavoidable.

Molecular genetic studies are of great help in confirming the diagnosis and providing genetic counseling and prenatal diagnosis to the families.

Our aim was to register all the cases diagnosed to date in Spain and compare them to other series.

Material and Methods

We have retrospectively studied all cases with clinical findings, neuroimaging and, more recently, genetics that appear to be compatible with VWMD in the last 30 years. All information was confidentially compiled according to the Declaration of Helsinki, and no personal data were used. We found 21 patients throughout the country; 2 of them were diagnosed 30 years ago after a necropsy study. We obtained and re-examined some samples from their necropsies. The next 3 were diagnosed by both clinical and radiological criteria, following van der Knaap radiological criteria,⁴ and in recent years, 16 were genetically confirmed. We revised clinical signs, complementary study outcomes, and survival of all 21 children.

The first patients (cases 1, 2, 3, and 4) were diagnosed before 1980s, and they underwent tomographies and necropsies. The rest of the children have magnetic resonance images although some of them have tomography images too. When collecting the images, we chose T1 and T2-weighted MR images to show abnormalities in the intensity of the white matter, and FLAIR images to show the cystic degeneration in it. Besides, we collected information of spectroscopy studies when available.

Regarding genetic studies, they were mostly carried out in the Department of Pediatrics and Child Neurology, VU University Medical Center, Amsterdam, Netherlands Van der Knaap et al, and consisted of sequence analysis of the entire coding region of the five genes. Once in a child was found a mutation, genetic family testing was performed. Sequencing of primers is described elsewhere.²⁰

Finally, with respect to necropsy studies, we found it difficult because only few samples from patients 1 and 2 were available and dated from 1980s. We examined macroscopic and microscopic samples, being the latter preserved in two



kinds of staining: hematoxylin—eosin staining and Kluver— Barrera staining.

We are aware that we were limited by the fact that some cases were retrospectively compiled, and we only had medical reports in some of them.

Results

We found 21 confirmed VWMD cases, 13 girls and 8 boys. Age at diagnosis was between 18 months and 8 years. Among all these patients, there were 3 children (2 girls and 1 boy) who could be cataloged in the late-childhood-onset form (with 5.5, 6, and 8 years of age at the first clinical signs, respectively). The rest were included in the early childhood-onset form. No prenatal or juvenile onset forms have been found in our country to date.

There were two pairs of affected siblings; one of these pairs had consanguineous parents. The rest of the children did not have affected brothers or sisters but one of them had a brother who died at a premature age of unknown cause.

None of these children had antecedents of personal history but in three a mild developmental delay (motor delay in two and speech delay in one of them) had been observed.

Among them, 10 children have survived to the present date, with ages from 2.7 to 13 years. A total of 10 children died at 2.1–32 years of age. The longest survival was that for a patient who was diagnosed with VWMD at 2 years of age and died at 32 years of age.

Most of our patients (16 out of 21) suffered a chronic progressive course with episodes of deterioration, and 5 presented an acute and rapid course. Children with chronic progressive course underwent from 1 to 12 episodes of deterioration (mean 6.6 episodes). These episodes were because of banal infections (17 patients suffered at least one) or mild cranial trauma (15 children). Only one child was reported to have episodes secondary to intense fright. In all, 7 of the 15 children with a chronic course had already died after 4–30 years of progressive deterioration.

Among the patients who followed an acute course, four have already died, all of them during the course of a banal

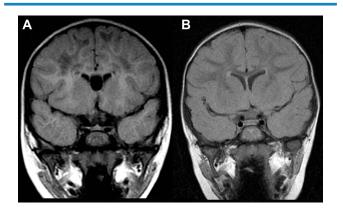

Figure 1. (**A**) Axial FSE T2-weighted image. Diffuse high signal intensity of the white matter can be seen. Basal ganglia and cortex show no abnormalities. No cystic areas can be identified on this sequence (patient n.11, five years old). (**B**) Age-matched control image.

respiratory infection, which led in two cases to a status epilepticus with a quick deterioration and death a few days after. The fifth one is still alive but it is only seven months on from his diagnosis.

The most important clinical findings were progressive pyramidal signs. At the onset of the disease, 16 of the 21 patients showed progressive ataxia (6 of them considered to be "severe"), one girl had bilateral palpebral ptosis, another girl had dystonia, and yet another one showed hemiparesis, but the main symptom in all of them was progressive spasticity.

In all, 16 patients lost autonomous deambulation between 18 months and 11 years of age. Five children are still able to walk (2–12 years of age at present).

Cognitive functions were preserved some time after motor loss was established. Children with a rapid progression of the disease began the cognitive impairment when they were 2-4 years old, while patients with a chronic course had normal functions until 6.5–16 years of age. We have nine children still with normal cognitive function, ranging in age from 2.5–12 years.

Nine patients suffered seizures during the evolution of the disease. Three of them had a rapid progression, and they had seizures at 2–3 years of age; the other six patients followed a more chronic course with epilepsy at 4–12 years of age. Mainly they were generalized tonic—clonic seizures, which may have had a focal origin in some patients, and the EEG showed from normal to very slow activity with paroxystic events. There were two children who developed a status epilepticus in the course of a banal respiratory infection resistant to antiepileptic treatment.

Other clinical signs found were optic atrophy and macrocephaly. Optic atrophy was detected in four children, unrelated to age at onset or type of evolution. We also detected progressive macrocephaly in three children.

All patients underwent neuroimaging. The first four cases, who were diagnosed in the 1970s and 1980s, underwent

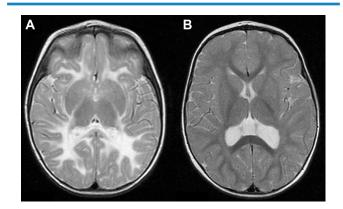

Figure 2. (**A**) Coronal FLAIR T2-weighted image. White matter has a diffuse high signal intensity. There are subcortical areas of hypointensity that correspond to white matter rarefaction with cystic degeneration that cannot be identified in A. Note the presence within these areas of preserved tissue strands. Cerebellar white matter is also affected (patient n.11, five years old). (**B**) Age-matched control image.

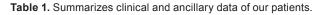



PATIENT	GENDER	AFF. SIBLINGS	AGE ONSET	AGE EXITUS	INITIAL MOTOR DEV	COURSE	EPISODES	PROV. FACTORS	ΑΤΑΧΙΑ
1	F	N°2	2,5y	11,5y	Normal	C+E	2	CT+inf	N
2	М	N°1	2,7y	6y	Normal	RP	4	CT+inf	Y+
3	Μ	N°4	1,5y	Зу	Normal	RP	2	Inf	Y+++
4	М	N°3	1,5y	4у	Normal	RP	2	Inf	Y+
5	F	Ν	6у	18y	Normal	C+E	5	Inf	N
6	F	N	2,3y	19y	Normal	C+E	9	Inf	N
7	М	Ν	3,5y	11y	Normal	C+E	12	CT+inf	Y++
8	F	Y?	1,7y	30y	Mild delay	C+E	4	CT+inf	N
9	F	N	1,7y	2,1y	Normal	RP	2	CT+inf	Y+
10	Μ	N	2,5y	(7y)	Normal	C+E	4	CT+inf	Y+
11	F	Ν	2,3y	(3y)	Normal	RP	1	Inf	Y+
12	М	Ν	2,7у	(12,5y)	Normal	C+E	6	CT+inf+ stress	Y+++
13	F	N	3,6y	4,3y	Normal	RP	1	Inf	Y+
14	F	N	2,5y	7у	Normal	C+E	3	CT+inf	Y
15	М	N	2,5y	(4y)	Normal	C+E	3	CT+inf	N
16	М	N	5,5y	(12y)	Normal	C+E	1	СТ	Y
17	F	Ν	3,5y	(4,5y)	Normal	C+E	3	СТ	Y+++
18	F	Ν	2,7у	7у	Normal	C+E	2	Inf	Y+++
19	F	Ν	8y	(13y)	Normal	C+E	3	CT+inf	Y+++
20	F	Ν	3,6y	(4,9y)	Mild delay	C+E	1	СТ	Y+++
21	F	Ν	2,5y	(3y)	Normal	C+E	2	СТ	Y++

cranial tomography. The rest of the children underwent one or more brain MRI (15/21) (Figs. 1 and 2). These examinations showed an important, diffuse alteration of the white matter signal, with cystic degeneration in children at the end-stages.

Proton magnetic-resonance spectroscopy showed stagedependent abnormalities; in the initial stages, the white matter signals appeared normal, but at the final stages signals of normal white matter had disappeared and only a spectrum similar to that of the CSF is seen in chronic forms.

In the 1980s, glycine determinations in CSF and blood in four patients and a glycine CSF/plasma ratio were mildly elevated in all of them (0.055–0.092).

Genetic studies showed mutations in the eIF2B5 (in 13 cases), eIF2B3 (in 2 cases), and eIF2B4 (in 1 case) genes (see Table 1). We found 10 different mutations in eIF2B5 gene: c.338G>A with the amino acid substitution R113H (9 in 7 patients, 2 of them in homozygosis) and c.318A>T with the amino acid substitution L106F (8 in 6 patients, 2 of them in homozygosis) being the most frequent ones.

We also detected two children with mutations in *eIF2B3* (c.136G>A corresponding to the protein change V46I).

These were two siblings with consanguineous parents, and one child with mutations in eIF2B4 (mutations c.1090C>T and c.1120C>T, with amino acid substitutions R364 W and R374C, respectively).

We also have found novel mutations: c.1090C>T in *eIF2B4*, c.314A>G in *eIF2B5*, and c.877C>T in *eIF2B5*. We did not find any mutations in *eIF2B2* or *eIF2B1* genes. Table 2 reflects genetics results of our patients. All mutations have been indicated with the internationally accepted form included in Human Genome Variation Society Web (http://www.hgvs.org/mutnomen/recs-DNA.html).

No genetics studies could be made on five patients who died before 2001 as DNA was not available. The diagnosis of the first two children was made with necropsy study and in the latter three cases with the radiological and clinical criteria.

The necropsy findings were consistent with previously reported and included brain atrophy, which spared both the cortex and the cerebellum and was associated with ventricle dilation, with a decrease in the white matter of the centrum semiovale and the corpus callosum, while some of the U fibers were better preserved. Microscopically, we found that



SPASTICITY	AGELOST WALKING	COGNITIVE DETERIOR.	EPILEPSY	OPTICATROPHY	MACROCEPH.	AGE 1ST NEUROIM.	GLY B/CSF	NECROPSY
Y+++	3,2y	9y	Ν	Ν	N	2,5y (T)	Ν	Y
Y+++	Зу	4y	Y_3y	N	N	2,7y (T)	N	Y
Y+++	18 m	2у	Ν	N	N	1,5y (T)	N	N
Y+++	18 m	Зу	Ν	Y	N	1,5y (T)	72/780 (0.092)	N
Y+++	9y	12y	Y_8y	N	N	6,1y (T)	N	N
Y+++	7,8y	16y	Y_8y	Y	N	5,6y	N	N
Y+++/ ptosis	4,1y	9y	Ν	N	N	3,5y (T)	21/382 (0.055)	N
Y+++	3,4у	6,4y	N	Ν	Y	2у	Ν	Ν
 Y+++	1,7y	2у	Y_2y	N	N	1,7y	14/191 (0.073)	N
Y+++	Зу	No_5y	Y_4.1y	N	N	3,7у	N	N
Y+	2,6y	No_2,6y	Y_2,6y	N	N	2,3y	N	N
Y+++	3,1y	6у	N	Y	Y	2,8y	Ν	N
 Y+	N_4,6y	No_4,6y	N	N	N	3,6y	N	N
Y+++	6y	N	Y_6,8y	N	N	3,5y	N	N
Y++	N_4y	N	N	N	N	2,7y	N	N
Y+++	Ν	N	N	N	N	5y (T)	N	N
Y	Ν	Ν	N	Ν	Ν	3,5y	14.5/216 (0.067)	N
Y++	4y	6y	Y_3y	Y	N	2,7y	N	N
Y+++	11y	8y	Y_12y	N	N	8y	N	N
Y+	3,9y	Ν	Ν	N	Y	3,9y	Ν	Ν
Left hemipar.	N	N	N	N	N	2,6y	N	N

the cortex was quite preserved, but the affected white matter showed important myelin loss, vacuolation, and cystic changes, with some glial septa inside the cysts. There was also an infiltration of T lymphocytes and astrocytes, which mostly affected the white matter and also the cortex. The cerebellum was less affected (Figs. 3–6).

We tried corticosteroids in the first three patients to diminish the potential inflammation secondary to the white matter destruction, but we saw no clinical improvement. We did not try this treatment in the rest of the patients because of its limited benefits and adverse effects.

Discussion

VWM leukoencephalopathy is a disease of cerebral white matter. It was described by Van der Knaap and colleagues in 1996 after the finding of cystic degeneration of the cerebral white matter in the necropsy of nine patients. Some case reports in the 1960s and 1970s might correspond to this disease.^{1,7,21,22}

VWM disease has an autosomal recessive mode of inheritance. In our series, we found two pairs of siblings,

and the family of one of these pairs was consanguineous. Nevertheless, some autosomal dominant forms have been reported, such as one described by Labauge et al in $2005.^{23}$

Typical signs and symptoms comprise an initial motor deterioration, with pyramidal signs and cerebellar ataxia, with the pyramidal signs being the most evident. Cognitive impairment is less evident and appears later.¹ We reported nine patients with normal cognitive functions nowadays, and it may be because they are following a chronic course and only few years have passed since their diagnoses. There can also be epileptic seizures all along the course of the disease; in our cases, 42% of the children suffered from them. Other clinical forms can develop tremor, dystonia, or chorea. Additional signs have been reported, such as optic atrophy (only seen in four of our children) and progressive macrocephaly (seen in three cases in our series). We did not find an association between these findings and the course of the disease, because they appear both in chronic and acute forms with similar proportions. One of our children had bilateral palpebral ptosis at the onset of the disease, which Table 2. Epidemiological and clinical data of our patients.

PATIENT	AGE ONSET	AGE EXITUS	EVOLUTION	MUTATION	AMINOACID CHANGE	ID RS (http:// www.ensembl.org/)
1	2,5y	11,5y	Chronic+epis	Not done		
2	2,7y	6у	Acute progr.	Not done		
3	1,5y	Зу	Acute progr.	<i>eIF2B3</i> : c.136G>A/c.136G>A	p.Val46lle/Val46lle	rs113994021
4	1,5y	4y	Acute progr.	<i>elF2B3</i> : c.136G>A/c.136G>A	p.Val46lle/Val46lle	rs113994021
5	6y	18y	Chronic+epis	Not done		
6	2,3y	19y	Chronic+epis	Not done		
7	3,5y	11y	Chronic+epis	Not done		
8	1,7y	32y	Chronic+epis	elF2B5: c.338G>A/c.468C>G	p.Arg113His/IIe156Met	rs113994049/no rs
9	1,7y	2,1y	Acute progr.	e <i>IF2B4</i> : c.1090C > T /c.1120C>T	p.Arg364Trp/Arg374Cys	No rs/no rs
10	2,5y	Alive_7y	Chronic+epis	e <i>IF2B5</i> : c.314A > G /c.338G>A	<i>p.His</i> 105 <i>Arg</i> /Arg113His	<i>No rs</i> /rs113994050
11	2,3y	Alive_3y	Acute progr.	<i>eIF2B5</i> : c.406C>T/c.406C>T	p.Arg136Cys/Arg136Cys	rs113994051/rs113994051
12	2,7y	Alive_12,5y	Chronic+epis	<i>eIF2B5</i> : c.318A>T/c.338G>A	p.Leu106Phe/Arg113His	rs113994048/rs113994049
13	3,6y	Alive_4,3y	Chronic+epis	<i>elF2B5</i> : c.896G>A/c.943C>T/ <i>c.877C>T</i>	p.Arg299His/Arg315Cys/ <i>Ala</i> 293 <i>Ser</i>	rs113994060/rs113994063
14	2,5y	7у	Chronic+epis	<i>eIF2B5</i> : c.338G>A/c.805C>T	p.Arg113His/Arg269Stop	rs113994049/no rs
15	2,5y	Alive_4y	Chronic+epis	<i>elF2B5</i> : c.318A>T/c.318A>T	p.Leu106Phe/Leu106Phe	rs113994048/rs113994048
16	5,5y	Alive_12y	Chronic+epis	<i>elF2B5</i> : c.338G>A/c.338G>A	p.Arg113His/Arg113His	rs113994049/rs113994049
17	3,5y	Alive_4,5y	Chronic+epis	<i>elF2B5</i> : c.318A>T/c.318A>T	p.Leu106Phe/Leu106Phe	rs113994048/rs113994048
18	2,7y	7у	Chronic+epis	<i>eIF2B5</i> : c.318A>T/c.406C>T	p.Leu106Phe/Arg136Cys	rs113994048/rs113994051
19	8y	Alive_13y	Chronic+epis	<i>elF2B5</i> : c.318A>T/c.338G>A	p.Leu106Phe/Arg113His	rs113994048/rs113994049
20	3,6y	Alive_4,9y	Chronic+epis	<i>elF2B5</i> : c.338G>A/c.338G>A	p.Arg113His/Arg113His	rs113994049/rs113994049
21	2,5y	Alive_2,7y	Chronic+epis	<i>elF2B5</i> : c.318A>T/c.395G>C	p.Leu106Phe/Gly132 Ala	rs113994048/no rs

Notes: In Cursive, Novel Mutations. In parenthesis, still alive.

Abbreviations: Gender: M, male; F, female; N, no; Y, yes; y, years; C+E, chronic+ episodes; RP, rapid progressive.

is an infrequent but already described symptom²⁴; another girl showed hemiparesis as her first symptom, which is also uncommon.²⁵

It still remains to be revealed why clinical signs start at a particular moment though there is evidence of altered white matter signal in magnetic resonance in pre-symptomatic patients¹⁷; all our children had suffered from respiratory infections or mild trauma before the onset of the disease, and they had not deteriorated after those episodes. At a particular stage, there is some change that makes the child vulnerable to these episodes. It is still unknown why the course can be very fast or slower, with no clear relation to genetic mutations or age at onset. In our series, as mentioned above, we had a pair of brothers, one of whom followed an acute progressive course and the other a chronic progression.

It is of interest that two of our children underwent a status epilepticus during an intercurrent infection with a rapid deterioration and demise in a few days time. None of the rest of the children suffered from a status epilepticus, but they had shorter seizures after which they partially or completely recovered their cognitive functions. A girl who was diagnosed at 2.5 years of age has to date experienced an acute course and has an important cognitive deterioration with seizures, but she is still alive at 12 years.

Concerning neuroimaging, there is a homogeneous abnormal signal in the cerebral white matter which is already obvious at the onset of the disease (T2-weighted and FLAIR hyperintense signal, and T1-weighted hypointense signal) and remains

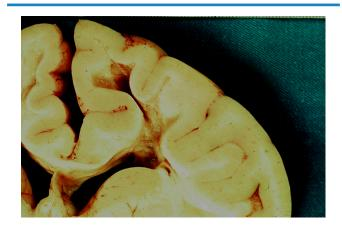

Figure 3. Patient n.1: macroscopic detail: hemispheric white matter with cystic degeneration from subcortical to periventricular areas.





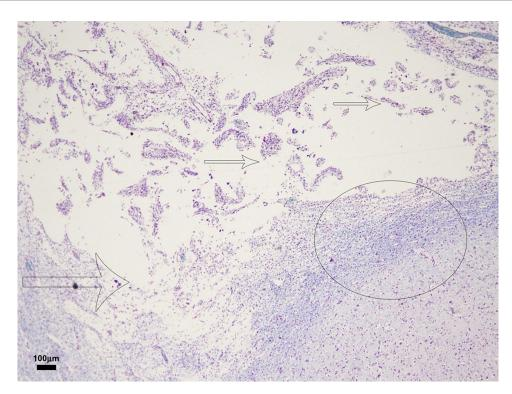

Figure 4. Patient n.1: microscopic detail: this image shows a well-preserved cortex (circle), with underlying white matter destruction. In the rarefacted white matter, some glial septum appears (small arrows). There is also a disappearance of a part of U-fiber (big arrow).

constant all through the course of the disease, though there can be progressively appearing signs of cystic degeneration. $^{10}\,$

The evolution of the proton MR spectroscopy is typical, showing a spectrum similar to that of the CSF in

final stages.^{9,10,13} We have only observed these findings in the children with a chronic course, perhaps because the more acute forms may lead to death before these changes become evident.

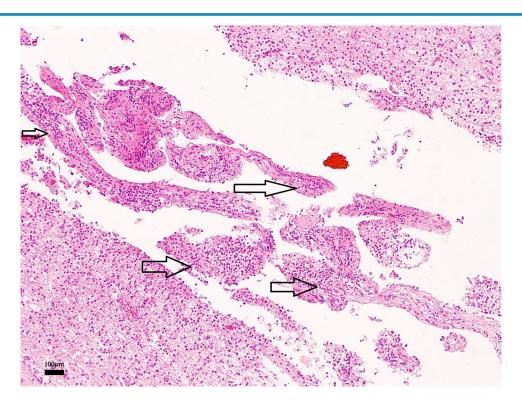

Figure 5. Patient n.1: hematoxylin—eosin staining: cellular infiltration inside the glial septum; some glial septa are marked with arrows. These cells are shown as small, dark, round nucleus and appear to be oligodendrocytes.



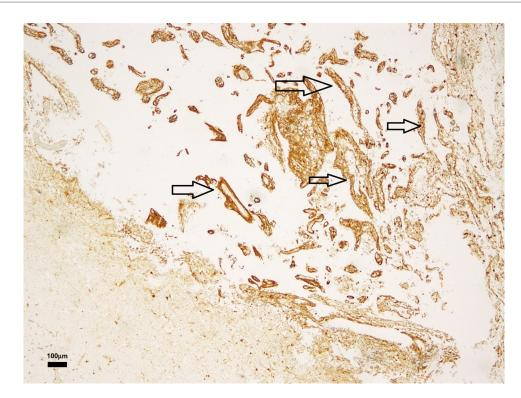

Figure 6. Patient n.1: Kluver–Barrera staining: glial septum inside the white matter cysts. Some glial septa are marked with arrows. This staining highlights myelin fibers.

Other examinations are of little help in the diagnosis of VWM. We determined glycine CSF/plasma ratio in four patients, and it was mildly elevated in all of them. We did not repeat this procedure in the rest of the children because this alteration has not been shown to be a consistent marker of the disease, as it has proved neither to be constant through all the evolution of the disease nor present in all confirmed patients.

There have been important advances in the diagnosis of VWM because of genetics since 1996. VWM leukoencephalopathy is caused by mutations in the five genes (*eIF2B1*–5) encoding the five subunits of eukaryotic translation initiation factor eIF2B (*eIF2Ba*, β , δ , γ , and ε).

Epidemiological investigations have proved that the most prevalent mutations affect the eIF2B5 (57%), eIF2B4 (17%), and eIF2B2 (15%) genes.^{6,15} In 2004, Fogli et al²⁶ studied 93 patients (78 families) and found that 89% of them had mutations in eIF2B1-5 genes; 64% of them had mutations affecting eIF2B5 and 71% of them had the R113H mutation, the most prevalent mutation. A larger series, reported in 2006 by Van der Knaap, studied 102 families, 69 of whom had mutations in eIF2B5, 18 in eIF2B2, 8 in eIF2B4, 5 in eIF2B3, and 2 in eIF2B1 genes.⁴ In our study, we found eIF2B5 mutations in 13 patients, eIF2B3 mutations in 2 patients, and eIF2B4 in 1 patient, which results in 81% of our studied children having a mutation in eIF2B5, which is similar to previous reports. Among children with mutations in eIF2B5, we found seven patients with the R113H mutation (54%).

We had 13 patients with mutations in eIF2B5 (81%), 2 patients with mutations in eIF2B3 (12%), and 1 patient with mutations in eIF2B4 (6%). We are aware that our series is too small to draw any conclusions, but with the exception of the consanguineous brothers with mutations in eIF2B3, the rest of the children had similar mutation proportions to those in previous reports.

We want to remark upon the relatively high frequency of the mutation c.318A>T corresponding to the amino acid substitution L106H; this is a previously known mutation affecting *eIF2B5* but it is not defined as a frequent one.¹⁴ This amino acid substitution results in a truncated *eIF2Be* subunit, with a loss of its function and a failure to form complexes with the other four subunits.

In our series, perhaps because it is located in a different country than previous series, it is the second most frequent mutation detected, after the mutation codifying R113H. These children have been diagnosed in different hospitals in several cities, and there is no familial association among them. They come from widely separated cities such as Jaén, Almería and Cordova (Andalusia), Burgos (Castile), and Barakaldo (the Basque Country).

There is evidence of a genotype-phenotype relation, as suggested by previous authors, especially in mutations in eIF2B5 gene^{27,28}; for instance, it has been proven that the c.338G>A mutation in eIF2B5 gene (R113H) in homozygous state is associated with a more chronic and slower course of the disease.²² All our patients with this well-known mutation



had a chronic course, in both heterozygous and homozygous states. There are other mutations related to a chronic disease, such as c.213E>G and c.1459G>A, in the *eIF2B5* gene too.²¹ c.584G>A mutation in *eIF2B5* (R195H) in homozygous state has been associated with the neonatal form, with a rapid course (Cree encephalopathy).²⁸

We also found that patients with the mutation c.318A>T (amino acid substitution L106F) all followed a chronic slow course, both in homozygous and heterozygous states. There are no other reports that confirm this observation to date.

No relation has been reported between the *eIF2B3* mutation c.136G>A and a rapid progression of the disease; we found that two siblings with this mutation in homozygous state underwent a very rapid progression of the disease, but we think the present series is too small to draw any conclusion.

We also found some mutations not described in previous reports: c.1090C>T in *eIF2B4* with a rapid progressive course and optic atrophy, c.314A>G in *eIF2B5*, and c.877C>T in *eIF2B5*. The last two mutations affected two children with a more chronic course. None of these three patients showed any exceptional symptom, which differs from patients with other mutations.

Conclusions

VWM leukoencephalopathy is one of the most prevalent hereditary diseases of white matter in childhood. Clinical and neuroimaging findings are very typical, and they suggest this diagnosis. Molecular genetic studies confirm up to 90% of affected patients. Nevertheless, it is still unknown why this disease starts up at a particular moment and why it follows an acute or chronic form. To date, no curative treatment has been found.

With this report, we want to describe the most frequent clinical and genetic traits of the children diagnosed in Spain and especially highlight the correlation between clinical signs and mutations c.318A>T in *eIF2B5* gene and c.136G>A in *eIF2B3*.

We have described mutations not previously reported: c.1090C>T in *eIF2B4*, c.314A>G in *eIF2B5*, and c.877C>T in *eIF2B5*. This last mutation is the third mutation found in the same patient, and therefore, this situation must be taken into consideration with caution. In spite of the fact that this mutation is considered to be pathogenic in all the databases consulted, it might be considered as a clinical modulator and not as a primary cause of the disease because the patient in question already had two other well-known mutations. Functional studies are still to be made in this case to find out whether it is either a pathogenic mutation or a benign polymorphism.

Author Contributions

Conceived and designed the experiments: ETV and MP. Analyzed the data: ETV, MP, VC, ELL, RLP, LGGS, DCM, CSC, NOH, MMG, JAR, VGA, MOC, JM and JAM. Wrote the first draft of the manuscript: ET and MP. Contributed to the writing of the manuscript: ETV, MP, VC, ELL, RLP, LGGS, DCM, CSC, NOH, MMG, JAR, VGA, MOC, JM and JAM. Agree with manuscript results and conclusions: ETV, MP, VC, ELL, RLP, LGGS, DCM, CSC, NOH, MMG, JAR, VGA, MOC, JM and JAM. Jointly developed the structure and arguments for the paper: ETV, MP, VC, ELL, RLP, LGGS, DCM, CSC, NOH, MMG, JAR, VGA, MOC, JM and JAM. Made critical revisions and approved final version: ETV, MP, VC, JM and JAM. All authors reviewed and approved of the final manuscript.

REFERENCES

- Schiffmann R, Moller JR, Trapp BD, et al. Childhood ataxia with diffuse central nervous system hypomyelination. *Ann Neurol.* 1994;35:331–40.
- Bugiani M, Boor I, Powers JM, Scheper GC, van der Knaap MS. Leukoencephalopathy with vanishing white matter: a review. *J Neuropathol Exp Neurol*. 2010;69(10):987–96.
- Kaczorowska M, Kucynski D, Jurkiewicz E, Scheper GC, van der Knaap MS, Jozwiak S. Acute fright induces onset of symptoms in vanishing white matter disease-case report. *Eur J Paediatr Neurol.* 2006;10(4):192–3.
- Van Der Knaap MS, Pronk JC, Scheper GC. Vanishing white matter disease. Lancet Neurol. 2006;5:413–23.
- Pineda M, R-Palmero A, Baquero M, et al. Vanishing white matter disease associated with progressive macrocephaly. *Neuropediatrics*. 2008;39:29–32.
- Shiffmann R, Fogli A, Van Der Knaap MS, Boespflug-Tanguy O. Childhood ataxia with central nervous system hypomyclination/vanishing white matter. In: Pagon RA, Bird TD, Dolan CR, et al, eds. *GeneRewiews*TM. [Internet] [Updated 2010 Feb 9]; 2003.
- Hanefeld F, Holzbach U, Kruse B, Wilichowski E, Christen HJ, Frahm J. Diffuse white matter disease in three children: an encephalopathy with unique features on magnetic resonance imaging and proton magnetic resonance spectroscopy. *Neuropediatrics*. 1993;24:244–8.
- Lyon G, Fattal-Valevski A, Kolodny EH. Leukodystrophies. Clinical and genetic aspects. *Top Magn Reson Imaging*. 2006;17:219–42.
- Sijens PE, Boon M, Meiners LC, Brouwer OF, Oudkerk M. 1H chemical shift imaging, MRI, and diffusion-weighted imaging in vanishing white matter disease. *Eur Radiol.* 2005;15:2377–9.
- Tedeschi G, Schiffmann R, Barton NW, et al. Proton magnetic resonance spectroscopic imaging in childhood ataxia with diffuse central nervous system hypomyelination. *Neurology*. 1995;45:1526–32.
- De Santos-Moreno MT, Campos-Castelló J. Non-specific leukodystrophy. A new case of vacuolizing leukoencephalopathy with megalencephaly. *Rev Neurol.* 2002;34(1):19–27.
- Serafini G, Pompili M, Innamorati M, et al. White matter hyperintensities and self-reported depression in a sample of patients with chronic headache. J Headache Pain. 2012;13:661–7.
- Schiffmann R, Van der Knaap MS. Invited article: an MRI-based approach to the diagnosis of white matter disorders. *Neurology*. 2009;72:750–9.
- Vanderver A, Schiffmann R, Timmons M, et al. Decreased asialotransferrin in cerebrospinal fluid of patients with childhood-onset ataxia and central nervous system hypomyelination/vanishing white matter disease. *Clin Chem.* 2005;51(11):2031–42.
- Scali O, Di Perri C, Federico A. The spectrum of mutations for the diagnosis of vanishing white matter disease. *Neurol Sci.* 2006;27:271–7.
- Pronk JC, Van Kollenburg B, Scheper C, Van Der Knaap MS. Vanishing white matter disease: a review with focus on its genetics. *Ment Retard Dev Disabil Res Rev.* 2006;12:123–8.
- Leegwater PAJ, Pronk JC, Van Der Knaap MS. Leukoencephalopathy with vanishing white matter: from magnetic resonance imaging pattern to five genes. *J Child Neurol.* 2003;18:639–45.
- Schiffmann R, Elroy-Stein O. Childhood ataxia with CNS hypomyelination/ vanishing white matter disease – a common leukodystrophy caused by abnormal control of protein synthesis. *Mol Genet Metab.* 2006;88:7–15.
- Van Der Knaap MS, Barth PG, Gabreëls FJ, et al. A new leukoencephalopathy with vanishing white matter. *Neurology*. 1997;48:845–55.
- Leegwater PA, Vermeulen G, Könst AA, et al. Subunits of the translation initiation factor eIF2B are mutant in leukoencephalopathy with vanishing white matter. *Nat Genet.* 2001;29:383–8.
- Lee HN, Koh SH, Lee KY, Ki CS, Lee YJ. Late-onset vanishing white matter disease with compound heterozygous *eIF2B5* gene mutations. *Eur J Neurol*. 2009 Mar;16(3):e42–3.



- Maletkovic J, Schiffmann R, Gorospe JR, et al. Genetic and clinical heterogeneity in eIF2B-related disorder. J Child Neurol. 2008;23(2):205–15.
- Labauge P, Fogli A, Castelnovo G, et al. Dominant form of vanishing white matter-like leukoencephalopathy. *Ann Neurol.* 2005;58:634–9.
- 24. Sharma S, Arya R, Raju KN, et al. Vanishing white matter disease associated with ptosis and myoclonic seizures. *J Child Neurol*. 2011 Mar;26(3):366–8.
- Ramaswamy V, Chan A, Kolski H. Vanishing white matter disease with periodic (paroxymal) hemiparesis. *Pediatr Neurol.* 2006;35:65–8.
- 26. Fogli A, Schiffmann R, Bertini E, et al. The effect of genotype on the natural history of eIF2B-related leukodystrophies. *Neurology*. 2004;62:1509–17.
- Van der Knaap MS, Kamphorst W, Barth PG, Kraaijeveld CL, Gut E, Valk J. Phenotypic variation in leukoencephalopathy with vanishing white matter. *Neurology*. 1998;51:540–7.
- Fogli A, Dionisi-Vici C, Deodato F, Bartuli A, Boespflug-Tanguy O, Bertini E. A severe variant of childhood atàxia with central nervous system hypomyelination/ vanishing white matter leukoencephalopathy related to *eIF2B5* mutation. *Neurology*. 2002;59:1966–8.