## An uncommon cause of tinea: Trichophyton violaceum in a German kindergarten – outbreak report and quantitative analysis of epidemiological data from Europe

#### Eine seltene Ursache von Tinea: Trichophyton violaceum in einem deutschen Kindergarten – Ausbruchsbericht und quantitative Analyse epidemiologischer Daten aus Europa

#### Abstract

**Background:** Global mobility is increasingly associated with the emergence of "unusual" infectious agents. At the beginning of 2019, a putative outbreak of *Impetigo contagiosa* occurred in a kindergarten in Regensburg, Germany, that was mainly attended by children with a migrant background. After thorough examination, the outbreak was classified as infection with *Trichophyton (T.)* violaceum.

**Methods:** Based on case investigations, infection control measures, disinfection, and cleaning were implemented. Microscopy of native specimens, fungal cultures, and polymerase chain reaction were used for diagnosis. Additionally, a systematic literature search in Medline, followed by a quantitative analysis of epidemiological data from Europe, were performed.

**Results:** Between January and November 2019, 12 cases of tinea were diagnosed in 7 educators and 2 household members. Children were initially not affected. *T. violaceum* was only detected in 2 patients. No extensive screening measures were carried out after risk-benefit assessment. Studies on *T. violaceum* in Europe are heterogeneous, and the number of cases and the prevalence vary considerably. The pathogen is mainly found in children of African descent who clinically present with *tinea capitis*.

**Discussion:** In the present case, the source of infection and the chain of transmission remained unclear. The pathogen could only be diagnosed in 2 cases. In Europe, the (re)emergence of pathogens such as *T. violaceum* is likely to be caused by increasing migration and travel. Pathogens should be identified for epidemiological reasons in all cases. In outbreaks, measures must be adapted to the dynamics of the individual outbreak after assessment of the risks, benefits, and proportionality.

**Keywords:** dermatomycosis, kindergarten, Trichophyton violaceum, outbreak, epidemiology

#### Zusammenfassung

**Hintergrund:** Globale Mobilität wird zunehmend mit dem Aufkommen "ungewöhnlicher" Infektionserreger in Verbindung gebracht. Anfang 2019 kam es in einem Kindergarten in Regensburg, Deutschland, der hauptsächlich von Kindern mit Migrationshintergrund besucht wurde, zu einem mutmaßlichen Ausbruch von *Impetigo contagiosa*. Nach eingehender Untersuchung wurde der Ausbruch als Infektion mit *Trichophyton (T.)violaceum* eingestuft.

**Methoden**: Auf der Basis von Falluntersuchungen wurden Infektionsschutz-, Desinfektions- und Reinigungsmaßnahmen implementiert. Zur Diagnostik kamen Mikroskopie von Nativpräparaten, Pilzkulturen und

#### Claudia Feußner<sup>1</sup> Sigrid Karrer<sup>2</sup> Benedikt M. J. Lampl<sup>1,3</sup>

- 1 Regensburg Department of Public Health, Regensburg, Germany
- 2 Department of Dermatology, University Medical Center Regensburg, Regensburg, Germany
- 3 Department of Epidemiology and Preventive Medicine, Faculty of Medicine, University of Regensburg, Regensburg, Germany



Polymerase-Kettenreaktion zum Einsatz. Ergänzend wurde eine systematische Literaturrecherche in Medline mit anschließender quantitativer Analyse epidemiologischer Daten aus Europa durchgeführt.

**Ergebnisse**: Zwischen Januar und November 2019 wurden 12 Fälle von Tinea bei 7 Erziehern und 2 Haushaltsmitgliedern diagnostiziert. Kinder waren zunächst nicht betroffen. *T. violaceum* wurde nur bei 2 der Patienten nachgewiesen. Nach Nutzen-Risiko-Abwägung wurden keine umfangreichen Screening-Maßnahmen durchgeführt. Studien zu *T. violaceum* in Europa sind heterogen, die Fallzahlen und die Prävalenz variieren erheblich. Der Erreger wird hauptsächlich bei Kindern afrikanischer Abstammung gefunden, die sich klinisch mit einer *Tinea capitis* präsentieren.

**Diskussion**: Im vorliegenden Fall blieben die Infektionsquelle und die Übertragungskette unklar. Der Erreger konnte nur in 2 Fällen diagnostiziert werden. In Europa wird das (Wieder-)Auftreten von Krankheitserregern wie *T. violaceum* wahrscheinlich durch zunehmende Migration und Reisen verursacht. Krankheitserreger sollten grundsätzlich aus epidemiologischen Gründen bei allen Fällen identifiziert werden. Bei Ausbrüchen müssen die Maßnahmen nach Abwägung von Risiken, Nutzen und Verhältnismäßigkeit an die Dynamik des einzelnen Ausbruchs angepasst werden.

Schlüsselwörter: Dermatomykose, Kindergarten, Trichophyton violaceum, Ausbruch, Epidemiologie

### Background

Trichophyton (T.) violaceum is a pathogen of the Trichophyton rubrum complex, which is rather rare in Europe, but currently endemic mainly in Africa and Asia. T. violaceum usually causes tinea capitis in children from endemic areas. T. violaceum spreads along the hair follicles within the hair shafts (endothrix infection) and may cause scaling plaques on the skin. These plaques are often associated with minimal inflammatory reactions but may be protracted and become chronic. Dermatophytes grow slowly at temperatures under 30 °C and do not result in systemic fungal infection [1]. The anthropophilic T. violaceum dermatophyte is transmitted from human to human. Transmission via objects is also possible. Therapy usually consists of the topical application of imidazole or cyclopyroxolamine [1], [2], [3], [4].

The outbreaks of *Microsporum audouinii* in a daycare center in Munich in 2011 and in daycare centers and schools in Bonn in 2015 showed that species that are endemic in Africa and Asia but not autochthonous in Europe may become relevant for infection control because of increased migration and travel [5], [6], [7], [8].

Impetigo contagiosa, in contrast, is a superficial skin infection caused by *Staphylococcus aureus* or streptococci, which are widespread in Europe. *Tinea*, particularly nonbullous *tinea*, has to be considered as a possible differential diagnosis of *impetigo contagiosa* [9].

The following study describes an outbreak of *T. violaceum* in a German kindergarten that was first reported as impetigo contagiosa. Additionally, studies on the epidemiology of *T. violaceum* in Europe were analyzed.

### Methods

# Case investigations and infection control measures

Case investigations and infection control measures were carried out according to the German Infection Protection Act (IfSG), sections 16, 25, 28, and 34. Disinfection and cleaning procedures corresponded to the guideline *"Tinea capitis"* of the German Society of Hospital Hygiene [10]. As a surface disinfectant, Terralin<sup>®</sup> liquid (25 g ethanol [94%]/100 g, 35 g propan-1-ol/100 g) was applied. Although Terralin<sup>®</sup> liquid is not declared as fungicidal, its spectrum of activity includes dermatophytes such as *M. audouinii* and *T. gypseum* as well as molds within the declared exposure time of 5 minutes [11].

#### **Microbiological diagnostics**

Mycological diagnostics included direct microscopy of skin scrapings taken from the actively growing edge of the suspicious skin areas and placed in 7.5% potassium hydroxide solution. Sabouraud's dextrose agar was used for fungal cultures in Petri dishes. In the second reported case, a polymerase chain reaction (PCR) test for the *Trichophyton rubrum* complex and further PCR diagnostics were carried out to identify the pathogen in a special microbiological laboratory. The latter comprised PCR testing after additional sequencing of the entire internal transcribed spacer area of the ribosomal deoxyribonucleic acid and the translation elongation factor 1-alpha with a

subsequent database comparison of the sequencing results.

#### Literature search and analysis of data

A literature search in Medline was conducted on 8 December 2020 using the following search terms: "Outbreak", "*Trichophyton violaceum*", and "Europe". Results were limited to the period between 1 January 2000 and 8 December 2020. Forty-six results were found and evaluated. Only original papers containing epidemiological data were included and analyzed (37 studies). For statistical analysis, the Wilcoxon rank-sum test was used to test whether the median value differed between groups (level of significance p<0.05). Statistics were done using Microsoft Excel 2016 and a web-based calculator for the Wilcoxon rank-sum test [12]. Further relevant literature was included selectively for discussion.

### Results

#### **Outbreak report**

On 2 January 2019, the responsible public health department was notified by a municipal childcare facility about 4 educators with symptoms of impetigo contagiosa. In the respective kindergarten, about 70 children - mainly from families seeking asylum - were cared for by 18 educators. First, the health department gave advice on hygiene measures such as disinfecting and cleaning procedures. Second, all affected persons were recommended to consult a dermatologist. A ban on visiting the facility for up to 24 hours after the start of effective antibiotic therapy or until healing of all affected skin areas was issued for the cases [13]. Further cases were reported in the week after the detection of the outbreak: 3 employees, the husband of an infected employee, and the husband of a previously unaffected employee. At this stage, dermatologists suspected dermatomycosis possibly transmitted by a pet. At that time, 7 educators and 2 household contact persons were affected; none of the affected persons had previously travelled abroad.

Because initially only employees of the kindergarten and their household members but none of the children were affected, the investigations first concentrated on the pets of the employees. Because a farm was also identified as a possible source of infection, the entire animal population (4 dogs, 3 cats, and 25 chickens) was examined by a veterinarian, which did not result in any pathological findings.

Because of the clinical diagnosis of *tinea corporis*, topical therapy was started, consisting of a cyclopyroxolamine cream applied to the affected skin areas of the patients. The efflorescence of the *tinea* was found in the area of the face and neck and, in 1 patient, on the arm; the capillitium was not affected in any of the initial cases. *Microsporum audouinii* was also considered to be a potential pathogen, because about 90% of the children in the

facility were from migrant families (including 13 children from Africa). The facility was closed for two weeks [10], during which the entire premises were cleaned and disinfected in 300 working hours on 5 consecutive days. A total of 40 L of the surface disinfectant Terralin<sup>®</sup> liquid was applied. All objects and surfaces were disinfected (games, books, materials for handicrafts and painting, balls from the ball pit, pictures, and pieces of furniture, beds, and decorations). The public health department ordered every employee and child of the kindergarten to be examined by a dermatologist and to present a medical certificate before re-admission.

Overall, 9 cases of tinea had occurred by the end of January 2019 (7 educators and 2 household members; see Figure 1). No further cases, in particular no children, had been reported by that time.

The *Trichophyton rubrum* complex was detected in 1 employee in both the PCR test and the fungal cultures. Further diagnostics were initiated because the culture showed an unusual white color. A rare, white variant of *Trichophyton violaceum*, a species of the *Trichophyton rubrum* complex, was detected in the PCR test. Despite multiple attempts, fungal cultures of the other affected persons did not yield any results, probably because of the antimycotic treatment initiated previously.

Four months after the diagnosis of the last case, a child at the kindergarten (of Nigerian descent) was diagnosed with tinea capitis, and *Trichophyton rubrum* could be cultured. No further measures were initiated, since no connection with the outbreak in the kindergarten was established because of impaired communication when the patient was examined by the dermatologist. Systemic therapy was administered without any complications until a negative culture was obtained.

Another case became known in July 2019. Because of the diagnosis of *tinea corporis*, the patient was examined by a dermatologist who initiated calculated topical therapy with cyclopyroxolamine cream. In November 2019, the last known case was a child from the kindergarten who also showed the white variant of *T. violaceum*. Clinically, the patient showed discreet scaling on the left side of the neck (Figure 2).

#### Analysis of studies from Europe

The 37 studies analyzed [14], [15], [16], [17], [18], [19], [20], [21], [22], [23], [24], [25], [26], [27], [28], [29], [30], [31], [32], [33], [34], [35], ,[36] [37], [38], [39], [40], [41], [42], [43], [44], [45], [46], [47], [48], [49], [50] had been conducted in Italy [16], [19], [20], [21], [22], [40], [46], Spain [24], [27], [29], [33], [43], [47], Greece [17], [23], [25], [31], [37], [41], Switzerland [14], [30], [45], the UK [32], [44], Sweden [34], [42], Croatia [35], [48], Slovakia [15], the Republic of Macedonia [26], the Republic of Ireland [28], Bosnia and Herzegovina [36], Belgium [38], Malta [39], France [49], and Slovenia [50]. 26 of 37 publications (70%) were from southern and southeastern European countries. Most studies were



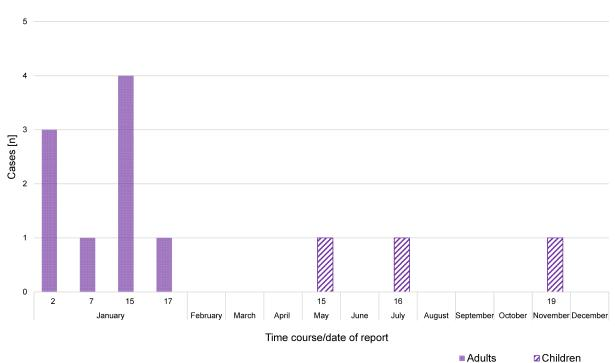

Children

Figure 1: Epidemic curve of an outbreak of tinea in a German kindergarten in 2019

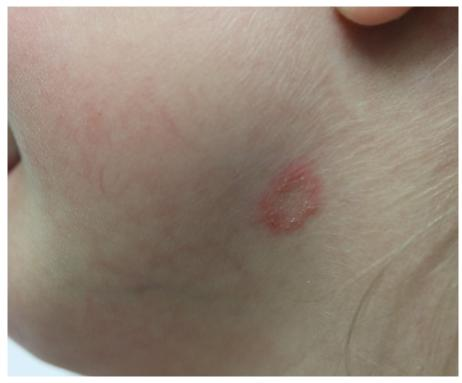

Figure 2: Manifestation of Trichophyton violaceum on the neck (photo: S. Karrer)

retrospective; 3 studies were prospective or cross sectional [20], [33], [47], and 1 was a case report [16].

Seventeen studies focused on the epidemiology of dermatophytoses and the prevalence of T. violaceum in dermatophytic and dermatomycotic infections [15], [17], [18], [23], [26], [27], [29], [35], [39], [41], [42], [44], [45], [46], [47], [48], [50]. Thirteen studies reported mainly on tinea capitis [20], [24], [28], [30], [31], [32], [33], [34], [36], [37], [38], [43], [49]. Five studies only included children [20], [28], [33], [34], [38]. Six studies only reported on infections with T. violaceum [14], [16], [19], [21], [25], [40] (Table 1), and 1 study solely focused on tinea manuum [20].

Three studies on T. violaceum in different age groups provided detailed data on the age of patients with T. violaceum [19], [21], [31]. The mean age of the overall reported 78 patients was 20.1 years (median age 8 years, IQR: 4.8-38.0). Seven studies presented detailed data



Study/Design/Period (country)	Cases [n]	Age [years]	Origin of Cases	Outbreak	Affected skin area (n)
Romano et al. 2000/Retrospective/ 1985–1997 (Italy) [40]	45	Mean 22.8 [1–65]	<ul> <li>Somalia: 10</li> <li>Italy: 9</li> <li>Ethiopia: 9</li> <li>Senegal: 5</li> <li>Kenia: 3</li> <li>Eritrea: 3</li> <li>Egypt: 2</li> <li>Tunisia: 2</li> <li>Nigeria: 2</li> </ul>	1	<ul> <li>Tinea capitis (25)</li> <li>Tinea corporis</li> <li>disseminated form (6)</li> <li>localized form (2)</li> <li>Tinea manuum (6)</li> <li>Tinea pedis (3)</li> <li>Tinea cruris (2)</li> <li>Onychomycosis (1)</li> </ul>
Frangoulis et al. 2005/Retrospective/ 1989–2003 (Greece) [25]	104	58 children [55.8%]	<ul> <li>Greece: 74</li> <li>Albania: 15</li> <li>Egypt: 4</li> <li>Ethiopia: 2</li> <li>Russia: 2</li> <li>Iraq: 1</li> <li>Nigeria: 1</li> <li>Nigeria: 1</li> <li>Pakistan: 2</li> <li>Jordan: 1</li> <li>Sudan: 1</li> <li>Sierra Leone: 1</li> </ul>	23 infections in 7 families, no asymptomatic carriers	Tinea capitis (85, 57 children)
Calabrò et al. 2011/Case report (Italy) [16]	1	26	<ul> <li>Senegal</li> </ul>	I	<ul> <li>Scalp/groin (1)</li> </ul>
Romano et al. 2013/Retrospective/ 5 years (Italy) [19]	36	Median 19, all of the 18 children <10	<ul> <li>Mostly African (11 of 13 primary cases)</li> </ul>	7 epidemic foci, source of contagion: 13 children adopted from orphanages	<ul> <li>Tinea capitis (17)</li> <li>Tinea faciei (5)</li> <li>Tinea corporis (18)</li> </ul>
Farina et al. 2015/Retrospective/ 2005–2013 (Italy) [21]	23	Median: 6	<ul> <li>Ethiopia: 15</li> <li>Italy: 3</li> <li>India: 1</li> <li>Morocco: 1</li> <li>Burkina Faso: 1</li> </ul>	1	<ul> <li>Tinea capitis (17)</li> <li>Tinesa corporis (7)</li> </ul>
Gaviria Morales et al. 2019/ Retrospective/ 2007–2018 (Switzerland) [14]	44	27 of 30 <13	<ul> <li>Mostly from Eritrea</li> </ul>	I	Tinea capitis (30/44)

Table 1: European studies on dermal infection with Trichophyton violaceum only (6 of 37, ranked by year of publication)

Feußner et al.: An uncommon cause of tinea: Trichophyton violaceum ...



on the nationality of the patients [20], [21], [25], [31], [32], [38], [40]: 145/277 (52.3%) patients with *T. violaceum* dermatophytosis were of African descent (most frequently from Ethiopia [29%], Egypt [9.7%], and Somalia [6.9%]), 123 (44.4%) from Europe, and 9 (3.2%) from Asia.

Sample numbers of dermatophytosis and prevalence of *T. violaceum* were available or could be calculated from 14 studies [17], [23], [26], [27], [29], [35], [39], [41], [42], [44], [45], [47], [48], [50]. Both sample size and prevalence showed considerable variance (Table 2). The sample size ranged from 238 to 15,333 samples. The median prevalence of all studies was 1.7% (IQR: 0.7% to 4.8%). No trend over time concerning the prevalence of *T. violaceum* was detected between 2002 and 2016.

Eleven studies reported cases of *T. capitis* [20], [24], [28], [30], [32], [34], [36], [37], [38], [43], [49]. The median prevalence of *T. violaceum* was 27.3% (IQR: 3.2% to 47.2%), and the number of patients diagnosed with *T. capitis* ranged from 33 to 383. Taking only the studies into account that reported on *T. capitis* in children [20], [28], [34], [38], the case numbers ranged from 70 to 120, with a median prevalence of 32.6% for *T. violaceum* (IQR: 6.9% to 63.2%). The comparison of case numbers and prevalence of *T. violaceum* between studies focusing on *T. capitis* in general [22], [28], [30], [34], [35], [41], [47] and those on *T. capitis* in children only [20], [28], [34], [38] did not yield statistically significant differences (Figure 3); the median prevalence of *T. capitis* in general was 27.3% and 32.6% in children only.

In one study [31] of 1360 patients with *T. capitis*, 34 household members of 15 patients were screened for asymptomatic carriage; 97% were asymptomatic carriers, and 59% showed infection with *T. violaceum*.

### Discussion

In the described outbreak, fungal skin disease – initially diagnosed as *Impetigo contagiosa* – arose in a kindergarten; later on, *Trichophyton rubrum* complex was detected in 2 patients. Although this pathogen was not detected in the other cases, an outbreak had to be assumed because of the epidemiological connection. Ideally, cultures should be started before the initiation of a calculated therapy, but treatment must not be delayed because of potential complications or spread of the infection. For epidemiological reasons, the underlying pathogen should be identified (or genotyped) in all affected persons.

In the present case, the source of infection and the chain of transmission remained unclear. Examination by a dermatologist and the collection of mycological samples and cultures for all household members and persons with close contact to the children (approx. 70 children) initially appeared disproportionate, as it was a delayed outbreak. Furthermore, any possible positive results of the mycological cultures would have taken up to 8 weeks and, in the case of asymptomatic carriers, would not have had any therapeutic consequences, because positive results are not an indication for systemic therapy (in children, systemic therapy constitutes off-label use, and "complete" treatment without any visible manifestation may be difficult to achieve with topical application only). In the case of an outbreak, some authors have recommended extensive screening of all contact persons, for instance, by using a procedure termed hairbrush method, and the treatment of asymptomatic carriers [6], [51], [52]. However, the question arises as to how sensitive this method is if other body parts apart from the scalp are affected (macroscopically not at all or only barely visible). Moreover, neither the hairbrush method nor detection by means of a PCR test are currently standard procedures in mycological diagnostics. Because of the plasticity of fungi, different types of dermatophytes may look the same, whereas the same dermatophytes may look different, which makes reliable identification of the pathogen in cultures difficult [53]. PCR tests have not yet been adequately established for certain pathogens, but may at least partially solve this problem in the future [52], [53], [54]. Furthermore, T. violaceum is not a highly virulent pathogen; thus, it would have been disproportionate to close a facility until the results of the cultures of all contact persons were available. Because of the low dynamics of the described outbreak, the authors favored active surveillance and regular contact with the facility to detect any new cases or a new outbreak at an early stage.

Studies on the epidemiology of T. violaceum from Europe report a different prevalence of T. violaceum, depending on the assessed population or the number of samples examined. Most studies were conducted in southern or southeastern European countries. A higher prevalence of T. violaceum is seen in people of African descent [20], [21], [25], [31], [32], [38], [40], indicating an obvious association with migration. Infections with T. violaceum mainly appear clinically as T. capitis and are most prevalent in children [17], [18], [19], [20], [21], [22], [23], [24], [25], [26], [27], [28], [29], [30], [31], [32], [33], [34], [35], [36], [37], [38], [39], [40], [41], [42], [43], [44], [45], [46], [47], [48], [49], [50], although our analysis did not yield any statistically significant difference in prevalence between the studies on T. capitis in general and those on children only. Asymptomatic carriage seems to be important with regard to the spread of *T. violaceum*, but this phenomenon has been seldom addressed in clinical studies [31]. Overall, due to the heterogeneity of the populations considered in the available studies, there is no clear trend with regard to the prevalence of T. violaceum over time. Limitations of this study are its secondary evaluation and the highly selective underlying primary data.



Study	Dermatophytic samples [n]	Prevalence of <i>T. violaceum</i> [%]
Monod et al., 2002 [45]	4,193	1.7
Brajac et al., 2003 [48]	1,888	4.8
Monzón de la Torre et al., 2003 [47]	491	1.6
Vella Zahra at al., 2003 [39]	371	0.3
García-Martos et al., 2004 [29]	238	4.9
Dolenc-Voljc et al., 2005 [50]	8,286	1.1
Borman et al., 2007 [44]	15,333	0.5
Juncosa et al., 2008 [27]	275	18.5
Starova et al., 2010 [26]	600	1.7
Drakensjö et al., 2011 [42]	8,419	5.9
Tsoumani et al., 2011 [41]	769	0.4
Maraki et al., 2012 [23]	392	0.8
Kastelan et al., 2014 [35]	– (only abstract available)	3.2
Maraki et al., 2016 [17]	272	0.7

 Table 2: Dermatophytic samples examined and prevalence of Trichophyton violaceum in 14 European studies (ranked by year of publication)

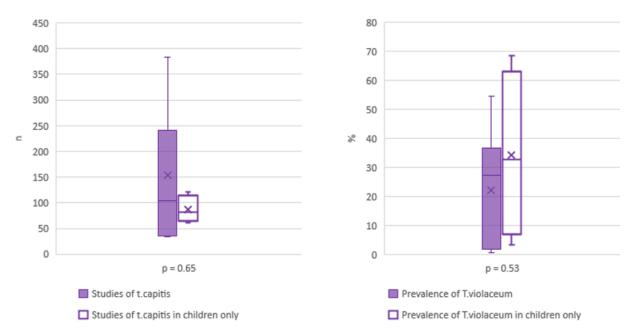

Figure 3: Reported case numbers of *Tinea capitis* (left) and prevalence of *Trichophyton violaceum* (right) reported in studies focusing on *Tinea capitis* in the general population [24], [30, [32], [36], [37], [43], [49] and in children only [20], [28], [34], [38].

### Conclusions

Global mobility is associated with the (re)occurrence of "unusual" infectious agents. PCR diagnostics will increasingly become relevant for mycotic diseases in the near future. In case of dermatophytic outbreaks, extensive screening and treatment of asymptomatic carriers must be considered after risk-benefit assessment, depending on the dynamics of the individual outbreak. Data on the epidemiology of *T. violaceum* in Europe are heterogeneous, scarce and limited by selection bias.

#### Notes

#### **Conflict of interest**

The authors declare that there is no conflict of interest.

#### Funding

No funding was received.

#### Acknowledgement

We thank Professor Pietro Nenoff for conducting the specific PCR diagnostics and Monika Schöll for the linguistic revision of the manuscript.



### References

- 1. Tietz HJ. Hautmykosen Alte und neue Erreger. Der Allgemeinarzt. 2017;2017(5):42-6.
- Nenoff P, Krüger C. Dermatophyten-Infektionen der Haut, Haare und Nägel – ein Update: Teil 1: Klinische Aspekte. Akt Dermatol. 2012;38:347-59.
- Witte F. Dermatomykosen: Pilzinfektionen von Haut und Nägeln korrekt diagnostizieren. Wien: Universimed; 2018 Mar 15. Avaiable from: https://www.Universimed.com/fachthemen/9412
- Nenoff P, Krüger C. Dermatophyten-Infektionen der Haut, Haare und Nägel – ein Update: Teil 2: Mykologische Diagnostik und Therapie. Akt Dermatol. 2012;38:432-41.
- Zink A, Papanagiotou V, Todorova A, Seidl HP, Niedermeier A, Ring J, Traidl-Hoffmann C. Outbreak of Microsporum audouinii in Munich--the return of infectious fungi in Germany. Mycoses. 2014 Dec;57(12):765-70. DOI: 10.1111/myc.12242
- Stingl W. Mykosen: Kehrt der Kopfpilz M. audouinii zurück? ÄrzteZeitung. 2011 Dec 08. Available from: https://www.aerztezeitung.de/Medizin/Kehrt-der-Kopfpilz-M-audouinii-zurueck-261721.html
- Braubach A, Kieth S, Heyer I. Microsporum audouinii: Management eines Ausbruchs in Bonner Gemeinschaftseinrichtungen im Jahr 2015. Epid Bull. 2019 Jan 31;2019(5):39-45. DOI: 10.25646/5875
- Brasch J, Müller S, Gräser Y. Unusual strains of Microsporum audouinii causing tinea in Europe. Mycoses. 2015 Oct;58(10):573-7. DOI: 10.1111/myc.12358
- Deutsche Dermatologische Gesellschaft; Berufsverband Deutscher Dermatologen; Deutsche Gesellschaft für Infektiologie (DGI); Deutsche Gesellschaft für Hygiene und Mikrobiologie (DGHM); Deutsche Gesellschaft für Pädiatrische Infektiologie (DGPI); Paul Ehrlich Gesellschaft für Chemotherapie (PEG). S2k + IDA Leitlinie: Diagnostik und Therapie Staphylococcus aureus bedingter Infektionen der Haut und Schleimhäute. AWMF-Register Nr. 013/038. AWMF; 2011. Available from: https://dgpi.de/s2kida-leitlinie-diagnostik-und-therapie-staphylococcus-aureusbedingter-infektionen-der-haut-und-schleimhaute/
- 10. Deutsche Gesellschaft für Krankenhaushygiene e.V. Wissenschaftlich begründete Leitlinien für Diagnostik und Therapie der AWMF-Fachgesellschaft Dermatologie/Mykologie: Tinea capitis. Hyg Med. 2003;28(12).
- Kramer A, Reichwagen S, Below H, Heldt P, Weber U, Widulle H, Nürnberg W. Alkohole. In: Kramer A, Assadian O (Hrsg) Wallhäußers Praxis der Sterilisation, Antiseptik und Konservierung. Stuttgart:Thieme;2008. pp. 648-9.
- 12. Mann Whitney U test calculator. Statistics Kingdom. 2017 [last accessed 2021 Nov 14]. Available from: http://www.statskingdom.com/170median\_mann\_whitney.html
- LGL-Merkblatt: Empfehlungen zur Wiederzulassung in Gemeinschaftseinrichtungen. Verfügbar unter: https:// www.lgl.bayern.de/downloads/gesundheit/hygiene/doc/ merkblatt\_wiederzulassung\_gemeinschaftseinrichtungen.pdf
- Gaviria Morales E, Iorizzo M, Martinetti Lucchini G, Mainetti C. Trichophyton violaceum: An Emerging Pathogen in Southern Switzerland. Dermatology. 2019;235(5):434-9. DOI: 10.1159/000501271
- Baranová Z, Kampe T, Dorko E, Rimárová K. Epidemiological and clinical aspects of dermatophytoses in Eastern Slovakia: a retrospective three-year study. Cent Eur J Public Health. 2018 Dec;26 Suppl:S72-S75. DOI: 10.21101/cejph.a5279
- Calabrò G, Nino M, La Bella S, Gallo L. Trichophyton violaceum infection in an adult black patient in Europe. Int J Dermatol. 2011 Jun;50(6):761-3. DOI: 10.1111/j.1365-4632.2009.04487.x

- Maraki S, Mavromanolaki VE. Epidemiology of Dermatophytoses in Crete, Greece. Med Mycol J. 2016;57(4):E69-E75. DOI: 10.3314/mmj.16-00008
- Antuori A, Fernández G, Fernández A, Alcaide M, Boada A, Bielsa MI, Romaní N, Matas L. Epidemiology of dermatophytic infections between 2008 and 2017 in Barcelona, Spain. Enferm Infecc Microbiol Clin (Engl Ed). 2019 Dec;37(10):642-7. DOI: 10.1016/j.eimc.2019.02.010
- 19. Romano C, Feci L, Fimiani M. Thirty-six cases of epidemic infections due to Trichophyton violaceum in Siena, Italy. Mycoses. 2014 May;57(5):307-11. DOI: 10.1111/myc.12164
- Mapelli ET, Cerri A, Bombonato C, Menni S. Tinea capitis in the paediatric population in Milan, Italy: the emergence of Trichophyton violaceum. Mycopathologia. 2013 Oct;176(3-4):243-6. DOI: 10.1007/s11046-013-9637-0
- Farina C, Fazii P, Imberti G, Lombardi G, Passera M, Andreoni S; Italian Association of Clinical Microbiology (AMCLI) Dermatophytes' Study Group; AMCLI Dermatophytes' Study Group. Trichphyton violaceum and T. soudanese: re-emerging pathogens in Italy, 2005-2013. New Microbiol. 2015 Jul;38(3):409-15.
- 22. Veraldi S, Schianchi R, Benzecry V, Gorani A. Tinea manuum: A report of 18 cases observed in the metropolitan area of Milan and review of the literature. Mycoses. 2019 Jul;62(7):604-8. DOI: 10.1111/myc.12914
- Maraki S. Epidemiology of dermatophytoses in Crete, Greece between 2004 and 2010. G Ital Dermatol Venereol. 2012 Jun;147(3):315-9.
- Lova-Navarro M, Gómez-Moyano E, Martínez Pilar L, Fernandez-Ballesteros MD, Godoy-Díaz DJ, Vera-Casaño A, Crespo-Erchiga V. Tinea capitis in adults in southern Spain. A 17-year epidemiological study. Rev Iberoam Micol. 2016 Apr-Jun;33(2):110-3. DOI: 10.1016/j.riam.2015.02.007
- Frangoulis E, Papadogeorgakis H, Athanasopoulou B, Katsambas A. Superficial mycoses due to Trichophyton violaceum in Athens, Greece: a 15-year retrospective study. Mycoses. 2005 Nov;48(6):425-9. DOI: 10.1111/j.1439-0507.2005.01159.x
- Starova A, Balabanova-Stefanova M, V'lckova-Laskoska M. Dermatophytes in Republic of Macedonia. Prilozi. 2010;31(1):317-26.
- Juncosa T, Aguilera P, Jaen A, Vicente A, Aguilar AC, Fumadó V. Trichophyton violaceum: un patógeno emergente [Trichophyton violaceum: an emerging pathogen]. Enferm Infecc Microbiol Clin. 2008 Oct;26(8):502-4.
- Hackett BC, O'Connell K, Cafferkey M, O'Donnell BF, Keane FM. Tinea capitis in a paediatric population. Ir Med J. 2006 Nov-Dec;99(10):294-5.
- García-Martos P, Ruiz-Aragón J, García-Agudo L, Linares M. Dermatofitosis por Microsporum gypseum: descripción de ocho casos y revisión de la literature [Dermatophytoses due to Microsporum gypseum: report of eight cases and literature review]. Rev Iberoam Micol. 2004 Sep;21(3):147-9.
- Kieliger S, Glatz M, Cozzio A, Bosshard PP. Tinea capitis and tinea faciei in the Zurich area – an 8-year survey of trends in the epidemiology and treatment patterns. J Eur Acad Dermatol Venereol. 2015 Aug;29(8):1524-9. DOI: 10.1111/jdv.12908
- Dessinioti C, Papadogeorgaki E, Athanasopoulou V, Antoniou C, Stratigos AJ. Screening for asymptomatic scalp carriage in household contacts of patients with tinea capitis during 1997–2011: a retrospective hospital-based study. Mycoses. 2014 Jun;57(6):366-70. DOI: 10.1111/myc.12166
- Alexander CL, Brown L, Shankland GS. Epidemiology of fungal scalp infections in the West of Scotland 2000–2006. Scott Med J. 2009 May;54(2):13-6. DOI: 10.1258/rsmsmj.54.2.13



- 33. Pérez-González M, Torres-Rodríguez JM, Martínez-Roig A, Segura S, Griera G, Triviño L, Pasarín M. Prevalence of tinea pedis, tinea unguium of toenails and tinea capitis in school children from Barcelona. Rev Iberoam Micol. 2009 Dec;26(4):228-32. DOI: 10.1016/j.riam.2009.03.006
- Hällgren J, Petrini B, Wahlgren CF. Increasing tinea capitis 34. prevalence in Stockholm reflects immigration. Med Mycol. 2004 Dec;42(6):505-9. DOI: 10.1080/13693780310001644725
- Kaštelan M, Utješinović-Gudelj V, Prpić-Massari L, Brajac I. 35. Dermatophyte Infections in Primorsko-Goranska County, Croatia: a 21-year Survey. Acta Dermatovenerol Croat. 2014;22(3):175-9.
- 36. Prohic A. An epidemiological survey of tinea capitis in Sarajevo, Bosnia and Herzegovina over a 10-year period. Mycoses. 2008 Mar;51(2):161-4. DOI: 10.1111/j.1439-0507.2007.01451.x
- Devliotou-Panagliotidou D, Koussidou-Eremondi T, Chaidemenos 37. GC, Theodoridou M, Minas A. Tinea capitis in adults during 1981-95 in northern Greece. Mycoses. 2001 Nov;44(9-10):398-400. DOI: 10.1046/j.1439-0507.2001.00675.x
- Kolivras A, Lateur N, De Maubeuge J, Scheers C, Wiame L, Song 38. M. Tinea capitis in Brussels: epidemiology and new management strategy. Dermatology. 2003;206(4):384-7. DOI: 10.1159/000069964
- Vella Zahra L, Gatt P, Boffa MJ, Borg E, Mifsud E, Scerri L, Vella 39. Briffa D, Pace JL. Characteristics of superficial mycoses in Malta. Int J Dermatol. 2003 Apr;42(4):265-71. DOI: 10.1046/j.1365-4362.2003.01789.x
- Romano C, Massai L, Difonzo EM. Dermatophytosis due to 40. Trichophyton violaceum in Tuscany from 1985 to 1997. Mycoses. 2000;43(5):169-72. DOI: 10.1046/j.1439-0507.2000.00567.x
- Tsoumani M, Jelastopulu E, Bartzavali C, Vamvakopoulou S, 41. Dimitracopoulos G, Anastassiou ED, Christofidou M. Changes of dermatophytoses in southwestern Greece: an 18-year survey. Mycopathologia. 2011 Jul;172(1):63-7. DOI: 10.1007/s11046-011-9397-7
- 42. Drakensjö IT, Chryssanthou E. Epidemiology of dermatophyte infections in Stockholm, Sweden: a retrospective study from 2005-2009. Med Mycol. 2011 Jul;49(5):484-8. DOI: 10.3109/13693786.2010.540045
- Rubio-Calvo C, Gil-Tomas J, Rezusta-Lopez A, Benito-Ruesca R. 43. The aetiological agents of tinea capitis in Zaragoza (Spain). Mycoses. 2001;44(1-2):55-8. DOI: 10.1046/j.1439-0507.2001.00617.x
- 44. Borman AM, Campbell CK, Fraser M, Johnson EM. Analysis of the dermatophyte species isolated in the British Isles between 1980 and 2005 and review of worldwide dermatophyte trends over the last three decades. Med Mycol. 2007 Mar;45(2):131-41. DOI: 10.1080/13693780601070107
- Monod M, Jaccoud S, Zaugg C, Léchenne B, Baudraz F, Panizzon 45. R. Survey of dermatophyte infections in the Lausanne area Switzerland. Dermatology. 2002;205(2):201-3. DOI: 10.1159/000063913
- 46. Asticcioli S, Di Silverio A, Sacco L, Fusi I, Vincenti L, Romero E. Dermatophyte infections in patients attending a tertiary care hospital in northern Italy. New Microbiol. 2008 Oct;31(4):543-8.
- Monzón de la Torre A, Cuenca-Estrella M, Rodríguez-Tudela JL. 47. Estudio epidemiológico sobre las dermatofitosis en España (abril-junio 2001) [Epidemiological survey of dermatophytosis in Spain (April-June 2001)]. Enferm Infecc Microbiol Clin. 2003 Nov;21(9):477-83. DOI: 10.1016/s0213-005x(03)72991-7
- 48. Brajac I, Prpic-Massari L, Stojnic-Sosa L, Gruber F. Dermatomycoses in the Rijeka area, Croatia, before, during and after the war 1990-1999. Mycoses. 2003 Jun;46(5-6):213-7. DOI: 10.1046/j.1439-0507.2003.00862.x

- Foulet F, Curvale-Fauchet N, Cremer G, Pérignon A, Bourée P, 49. Estrangin E, Revuz J, Bretagne S, Botterel F. Epidémiologie des teignes du cuir chevelu. Etude rétrospective sur 5 ans dans 3 centres hospitaliers du Val-de-Marne [Epidemiology of tinea capitis. Five-year retrospective study in three hospitals in the Val de Marne]. Presse Med. 2006 Sep;35(9 Pt 1):1231-4. DOI: 10.1016/s0755-4982(06)74794-7
- 50. Dolenc-Voljc M. Dermatophyte infections in the Ljubljana region, Slovenia, 1995-2002. Mycoses. 2005 May;48(3):181-6. DOI: 10.1111/j.1439-0507.2005.01122.x
- 51. Donghi D, Hauser V, Bosshard PP. Microsporum audouinii tinea capitis in a Swiss school: assessment and management of patients and asymptomatic carriers. Med Mycol. 2011 Apr;49(3):324-8. DOI: 10.3109/13693786.2010.522602
- Mayser P. Tinea capitis diagnostische Maßnahmen in der 52. Ausbruchssituation: Fallbericht und Literaturübersicht [Tinea capitis-diagnostic measures in an outbreak situation: Case report and review of the literature]. Hautarzt. 2019 Aug;70(8):594-600. DOI: 10.1007/s00105-019-4428-2
- 53. Wiegand C, Burmester A, Tittelbach J, Darr-Foit S, Goetze S, Elsner P, Hipler UC. Dermatophytosen, verursacht durch seltene anthropophile und zoophile Erreger [Dermatophytosis caused by rare anthropophilic and zoophilic agents]. Hautarzt. 2019 Aug;70(8):561-74. DOI: 10.1007/s00105-019-4429-1
- 54. Nenoff P, Mayser P, Gräser Y. Mykologie 2019 [Mycology 2019]. Hautarzt. 2019 Aug;70(8):558-60. DOI: 10.1007/s00105-019-4450-4
- Kupsch C, Gräser Y. Genomnachweis von Dermatophyten: 55. Aktuelle Erkenntnisse aus dem Ringversuch [Genome detection of dermatophytes: Current findings from the external quality assessment test]. Hautarzt. 2019 Aug;70(8):627-37. DOI: 10.1007/s00105-019-4435-3
- Uhrlaß S, Wittig F, Koch D, Krüger C, Harder M, Gaajetaan G, 56. Dingemans G, Nenoff P. Halten die neuen molekularen Teste -Microarray und Realtime-Polymerasekettenreaktion - zum Dermatophytennachweis das, was sie versprechen? [Do the new molecular assays-microarray and realtime polymerase chain reaction-for dermatophyte detection keep what they promise?]. Hautarzt. 2019 Aug;70(8):618-26. DOI: 10.1007/s00105-019-4447-z

#### Corresponding author:

Benedikt M. J. Lampl, MD

Regensburg Department of Public Health, Division of Infection Control and Prevention, Altmühlstr. 3, 93059 Regensburg, Germany, Phone: +49 941 4009 523 benedikt.lampl@lra-regensburg.de

#### Please cite as

Feußner C, Karrer S, Lampl BMJ. An uncommon cause of tinea: Trichophyton violaceum in a German kindergarten – outbreak report and quantitative analysis of epidemiological data from Europe. GMS Hyg Infect Control. 2022;17:Doc02. DOI: 10.3205/dgkh000405, URN: urn:nbn:de:0183-dgkh0004050

#### This article is freely available from https://doi.org/10.3205/dgkh000405

Published: 2022-01-27

#### Copyright

©2022 Feußner et al. This is an Open Access article distributed under the terms of the Creative Commons Attribution 4.0 License. See license information at http://creativecommons.org/licenses/by/4.0/.

