ORIGINAL ARTICLE

Veterinary Research Forum. 2017; 8 (3) 185 - 193

Journal Homepage: vrf.iranjournals.ir

# Anti-atherosclerotic effect of *Cynodon dactylon* extract on experimentally induced hypercholesterolemia in rats

Belal Pashaie<sup>1</sup>, Rahim Hobbenaghi<sup>1\*</sup>, Hassan Malekinejad<sup>2,3</sup>

<sup>1</sup> Department of Pathobiology, Faculty of Veterinary Medicine, Urmia University, Urmia, Iran; <sup>2</sup> Department of Basic Sciences, Faculty of Veterinary Medicine, Urmia University, Urmia, Iran; <sup>3</sup> Department of Pharmacology and Toxicology, Faculty of Pharmacy, Urmia University of Medical Sciences, Urmia, Iran.

Article Info	Abstract
Article history:	<i>Cynodon dactylon</i> (Bermuda grass) is a perennial plant traditionally used as an herbal medicine in many countries. In the present study, anti-atherosclerotic property of ethanolic
Received: 23 February 2017	extract of <i>C. dactylon</i> was investigated in the experimentally induced hypercholesterolemia in
Accepted: 19 April 2017	rats. In this study, 36 male Wistar rats were selected and allocated into six groups (n = 6). The
Available online: 15 September 2017	control group received a normal diet, sham group received a high cholesterol diet (HCD; 1.50% cholesterol and 24.00% fat) and other groups received a HCD and ethanolic extract of <i>C</i> .
Key words:	<i>dactylon</i> at low (100 mg kg <sup>-1</sup> ), moderate (200 mg kg <sup>-1</sup> ) and maximum (400 mg kg <sup>-1</sup> ) doses via gavages. The last group received atorvastatin (10 mg kg <sup>-1</sup> ) through gavage with a HCD. The
Atherosclerosis	study period for all groups was six months. At the end of this period, parameters including total
Cynodon dactylon	cholesterol (TC), triglyceride (TG), low-density lipoprotein cholesterol (LDL-C) and high-density
Hypercholesterolemia	lipoprotein cholesterol (HDL-C) were assessed in the blood samples. Additionally,
Lipid profile	histopathological and immunohistochemical examinations on coronary and aorta arteries sections were performed. The results showed an increase in vessels wall thickness and proliferation of smooth muscle cells in the HCD group, while these pathological changes were not seen in <i>C. dactylon</i> -treated groups. Treatment of HCD animals with <i>C. dactylon</i> positively changed lipid profile by lowering of TC, TG and LDL-C. The results indicate that <i>C. dactylon</i> prevents from early atherosclerotic changes in the vessels wall.
	© 2017 Urmia University. All rights reserved.

اثر ضد آترواسکلروزی عصاره *سینودون داکتیلون* بر هیپر کلسترولمی تجربی در موش های صحرایی

#### چکیدہ

سیودون داکتیلون (علف برمودا) گیاهی چندساله می باشد که به شکل سنتی به عنوان دارویی گیاهی در بسیاری از کشورها مورد استفاده قرار می گیرد. در مطالعه حاضر، خاصیت ضد آترواسکلروزی عصاره اتانولی سینودون داکتیلون در هیپر کلسترولدی تجربی در موش های صحرایی مورد بررسی قرار گرفت. در این مطالعه، ۳۶ قطعه موش صحرایی نر نژاد ویستار انتخاب و به شش گروه شش تایی تقسیم شدند. گروه شاهد جیره طبیعی دریافت کرد، گروه شم جیره ای با میزان کلسترول بالا (۱۸/۰ درصد کلسترول و ۲۰۰۰ درصد چربی) دریافت نمودند وسایر گروه ها جیره با میزان کلسترول بالا به همراه عصاره اتانولی سینودون داکتیلون با دوزهای پایین (۱۰۰ میلی گرم بر کیلوگرم)، متوسط (۲۰۰ میلی گرم بر کیلوگرم) و بالا (۲۰۰ میلی گرم بر کیلوگرم) را از طریق گاواژ دریافت نمودند. گروه آخر آتورواستاتین را به میزان ۱۰ میلی گرم بر کیلوگرم از طریق گاواژ به همراه جیره با میزان کلسترول بالا دریافت نمود. مدت مطالعه برای تمامی گروه ها شش ماه بود. در پایان این دوره، فراسنجه هایی مانند تری گلیسرید، کلسترول تام، کلسترول LDL و کلسترول LDL در نمونه های خون مورد ارزیابی قرار گرفتند. همچنین، ارزیابی های هیستوپاتولوژیکی و ایمونه ویستو شیسترول بالا نشان داد، در گیاو گرم یان این دوره، فراسنجه هایی مانند تری گلیسرید، انجام گرفت. نتایج افزایشی را در طریق گاواژ به همراه جیره با میزان کلسترول بالا دریافت نمود. مدت مطالعه برای تمامی گروه ها شش ماه بود. در پایان این دوره، فراسنجه هایی مانند تری گلیسرید، کلسترول تام، کلسترول تام، کلسترول الله ال الله ایمایچه ای صاف در گروه دریافت کنده جیره با میزان کلسترول بالا نشان داد، در حالی که این تغیرات پاتولوژیکی در گروه های انجام گرفت. نتایج افزایشی را در ضخامت دیواره عروق و تراید سلول های ماهیچه ای صاف در گروه دریافت کنده جیره با میزان کلسترول تام، تری گلیسترول می می در میزه در گلی و به واسطه کاهش کلسترول تام، تری گلیرو در می در گروه های درمان شده با سینودون داکتلون مشاهده نگردید. تیمار حیوانات دریافت کلسترول بالا با سینودون داکتیلون به واسطه کاهش کلسترول تام، تری گلیسرده و کلسترول لمه در گروه های درمان شده با سینودون داکتلون مشاهده نگردید. تیمان دریافت دریوان کلسترول بالا با سینودون داکتیلون به واسطه کاهش کلسترول تام، تری گلیرو داکتیرو دارل کلیروزیک

**واژه های کلیدی:** آترواسکلروز، پروفایل چربی، *سینودون داکتیلون*، هیپر کلسترولمی

\*Correspondence: Rahim Hobbenaghi. DVM, DVSc Department of Pathobiology, Faculty of Veterinary Medicine, Urmia University, Urmia, Iran. E-mail: r.hobbenaghi@urmia.ac.ir

## Introduction

Atherosclerosis is one of the major pathological conditions for cardiovascular disease, characterized by lipid and cholesterol deposition on the inner lining of arteries, resulting in plaque formation, narrowing of the lumen and eventually blood flow turbulence.<sup>1</sup> There are several risk factors for atherosclerosis including abnormal lipid metabolism. inflammatory reactions and dysfunction of endothelial lining of arteries.<sup>2</sup> The association between plasma lipid levels and risk of atherosclerosis has been reported.<sup>3,4</sup> Dysfunctions of endothelial lining of lesionprone areas of the arterial vasculature are early markers for atherosclerosis.5 Atherosclerotic plaque should be considered as an inflammatory response to injury.<sup>6</sup> An increase in blood concentration of apolipoprotein B containing of low-density lipoprotein (LDL) is the most prevalent cause of atherosclerosis.7 The abnormal attachment of LDL to intimal proteoglycans is an important step for disease initiation which may potentially explain the atherosclerosis proneness of adaptive intimal thickenings. There are also reports indicating atherosclerosis development even at lower levels of LDL in combination with other risk factors facilitating atherosclerosis (multifactorial disease). These risk factors include smoking, hypertension, diabetes mellitus, male sex and a complex genetic susceptibility to the disease.<sup>8</sup> Monocytes, macrophages and macrophage-derived foam cells exert manifold effects on lesion development and participate in the processes mediating the progression of atherosclerotic plaque composed of lipid, secretion of proinflammatory and cytotoxic factors and extracellular matrix (ECM) remodeling.9,10

Atorvastatin (STN) is routinely prescribed as a therapeutic agent for atherosclerosis because of its blood lipid-lowering. anti-inflammatory and endothelial protective activities.<sup>11</sup> Statins inhibit 3-hydroxy-3methylglutarylcoenzyme A reductase competitively, reduce LDL levels and lower triglyceride levels in hypertriglyceridemic patients.12 Statins antiatherosclerotic effects correlate positively with LDL cholesterol reduction and are independent of their hypolipidemic action; nevertheless statins have side effects such as liver and muscle toxicities.<sup>13</sup>

*Cynodon dactylon* (Bermuda grass) is a perennial plant found in all over the world and particularly is native to the warm temperate and tropical regions.<sup>14</sup> The plant is traditionally used as an agent to control diabetes in India and the extract of *C. dactylon* leaf has been declared to have antidiabetic, antioxidant, hypolipidemic and immunomodulatory effects.<sup>14</sup> *Cynodon dactylon* has potent 2, 2-diphenyl-1-picrylhydrazyl free radical and nitric oxide scavenging activities.<sup>15,16</sup> The plant is rich in metabolites remarkably proteins, carbohydrates, minerals, flavonoids, carotenoids, alkaloids, glycosides and triterpenoides.<sup>17</sup>

Whole plant of C. dactylon shows several biological activities such as antimicrobial, antiviral and wound properties.<sup>17</sup> Important phyto-constituents healing reported from this plant were flavonoids including apigenin, luteolin, orientin and vitexin.<sup>18</sup> Flavonoids may play a major role as they have been proven as antiinflammatory agents due to their inhibitory effects on enzymes involved in production of inflammatory mediators.<sup>19</sup> There are studies indicating that *C. dactvlon* possess similar capabilities as STN does, thereby making it a candidate for considering in atherosclerosis therapy.<sup>20</sup> Therefore, the aim of this study was to evaluate the cholesterol lowering and anti-atherogenic properties of C. dactylonin compared to STN in diet-induced hypercholesterolemia in rats.

### **Materials and Methods**

**Animals.** Adult healthy male Wistar rats weighing about 200 to 250 g were obtained from Urmia University, Department of Basic Sciences and used in this study. All of the animals were fed with a pellet diet (standard commercial diet) and water was provided *ad libitum*. Prior to experiments, the rats were acclimatized for a period of 7 days in standard environmental conditions including temperature ( $24 \pm 2$  °C), relative humidity (45 to 55%) and 12/12 hr dark/light cycle. The experiments were performed on animals in accordance with the guidelines of the ethical committee for research on laboratory animals of Urmia University.

**Hypercholestrolemia induction.** The 24 weeks old male rats were fed with a high cholesterol diet (HCD) for six months.<sup>21,22</sup> Hypercholestrolemia was induced as described previously, with the addition of dried egg yolk (50.00%) to the whole feed and providing diet with 1.50% cholesterol and 24.00% fat.<sup>23</sup> Also, 0.20% propylthiouracil (PTU) was added to the daily diet in order to decrease the amount of thyroid hormone produced by thyroid gland and block the conversion of thyroxineto T3.<sup>24</sup> Thyroid hormone directly promotes cholesterol metabolism by the liver and PTU induces high blood levels of cholesterol.<sup>24,25</sup> The rats in the control group were fed with standard laboratory diet.

**Preparation of** *C. dactylon* **extract**. *C. dactylon* rhizomes were collected from the suburbs of Urmia (West Azerbaijan, Iran) identified and authenticated by a plant taxonomist in Urmia University, Faculty of Agriculture. The plants were cleaned and dried at room temperature for 10 days and coarsely powdered. Extraction was performed with 20 g of powdered plant material and 200 mL 70% ethanol in a soxhlet extractor at 45 to 50 °C. The extraction was continued until the solvent in the thimble became clear indicating the completion of extraction. After each extraction, the solvent was distilled under vacuum below 50 °C using a rotary evaporator. The yield was 11.66%

(w/w). Such dried extracts were stored in the refrigerator until using for bioassay tests.

**Experimental design.** Before the experimental procedures, rats were randomly divided into control and test groups (n = 6) as follows:

Group I (Control): the animals in this group were served as control and received normal saline (1 mL per rat) via gastric tubes for six months; Group II: the animals in this group were served as sham group and received hypercholesterolemic diet for six months; Group III: the animals in this group were received hypercholesrolemic diet and 100 mg kg<sup>-1</sup> extract of *C. dactylon* via gastric tubes for six months; Group IV: the animals in this group were received hypercholesrolemic diet and 200 mg kg<sup>-1</sup> extract of *C. dactylon* via gastric tubes for six months; Group V: the animals in this group were received hypercholesrolemic diet and 400 mg kg<sup>-1</sup> extract of *C. dactylon* via gastric tubes for six months and Group VI: the animals were received hypercholesrolemic diet and STN (10 mg kg<sup>-1</sup>) via gastric tubes for six months.

**Serum preparation and tissue samples collections.** Following anesthesia with diethyl ether, blood samples were collected directly from the heart. The blood samples were centrifuged at 3000 g for 10 min to obtain sera which were stored at -20 °C for further analyses. Anesthetized animals were humanely euthanized using CO<sub>2</sub> gas in a special device and immediately the heart and aorta were removed and rinsed with chilled normal saline. The samples were fixed in 10% phosphate buffered saline (PBS) formalin for pathological examinations.

**Lipid profile measurement.** Concentrations of total cholesterol (TC), total triglycerides (TG), high-density lipoprotein cholesterol (HDL-C) and low-density lipoprotein (LDL-C) in serum were determined by enzymatic colorimetric methods using commercial kits (Pars Azmoon, Tehran, Iran).

**Histopathological analysis.** The samples of heart and aorta were fixed in 10% paraformaldehyde for histological studies. The washed tissues were dehydrated in increasing gradient of ethanol and finally cleared in toluene. The tissues were then embedded in molten paraffin wax. Sections were cut at 5  $\mu$ m thickness and stained with hematoxylin and eosin (H & E) for microscopical examinations. Heidenhain's Azan trichrome staining was performed to show connective tissue, especially muscle, collagen and nuclear chromatin in histological sections. This method was used to study the changes of aortic wall and coronary arteries.

Immunohistochemical (IHC) analyses for proliferating cell nuclear antigen (PCNA). The IHC staining was done in order to analyze the PCNA positive cell distribution. Before staining, the tissue sections (5  $\mu$ m) were heated at 60 °C for approximately 25 min in a hot air oven (Venticell, MMM, Einrichtungen, Germany). The sections were then de-paraffinized in xylene (two changes)

and rehydrated using alcohol gradients (96%, 90%, 80%, 70% and 50%). The antigen retrieval process was performed in 10 mM sodium citrate buffer (pH: 7.20). The IHC staining was conducted according to the manufacturer's protocol (Biocare Medical, Concord, USA). Briefly; endogenous peroxidase was blocked in a peroxidase blocking solution (0.03% hydrogen peroxide containing sodium acid) for 5 min. Tissue sections were then washed gently with PBS (pH: 7.0) and subsequently incubated with PCNA (1: 800) biotinylated primary antibodies (Biocare Medical) overnight at 4 °C in a humidified chamber. The sections were rinsed gently with PBS. After that, the slides were incubated with 50-100  $\mu L$  of streptavidin–horseradish peroxidase (Sigma-Aldrich, Darmstadt, Germany) for 20 min. Subsequently, the tissue sections were rinsed gently in washing buffer and placed in a buffer bath. A DAB chromogen was added to the tissue sections and incubated for 10 min. Then, the slides were counter stained with hematoxylin for 10 sec. The sections were then dipped in weak ammonia (0.037 mL) 10 times, rinsed with distilled water and cover slipped.

**Statistical analysis.** Statistical differences were calculated using one-way analysis of variance (ANOVA) followed by Bonferroni post hoc test using Graph-Pad Prism version 6.07; GraphPad software Inc., San Diego, USA). For evaluating the pixel based frequency of IHC staining, the images were taken by on-board camera (Sony Corporation, Tokyo, Japan) and analyzed by Image pro-insight software (version 9.00; Cybermetric Co., Phoenix, USA). A *p*-value less than 0.05 was considered as statistically significant.

## Results

**Plasma level of cholesterol, LDL and HDL.** Feeding rats with high cholesterol supplemented diet resulted in a significant increase in plasma cholesterol, LDL and HDL levels (Table 1). The levels of cholesterol and LDL significantly (p < 0.05) reduced after administration of *C. dactylon* extract and STN in test groups. The extract reduced TC levels to 29.90%, 40.94% and 42.51% by 100 mg kg<sup>-1</sup>, 200 mg kg<sup>-1</sup> and 400 mg kg<sup>-1</sup> doses, respectively. Moreover, treatment with STN (10 mg kg<sup>-1</sup>) significantly (85.19%) reduced TC level (Table 1), (p < 0.05).

**Plasma level of TG.** The blood triglyceride levels were increased significantly in HCD group (Table 1) compared to control rats (p < 0.05). In treatment groups, blood triglyceride levels significantly decreased.

**Histopathological findings.** Figure 1 represents the intima and media thickness of thoracic aortas from different groups. As shown in figure 2, the aortic intimal surface is smooth and intact in control group, while intimal and medial layers of aorta in HCD rats showed abnormalities, characterized by medial and internal elastic

are presented as means ± 5D.						
Parameters	Control	HCD	HCD+L	HCD+M	HCD+H	HCD+STN
Total cholesterols (mg dL <sup>-1</sup> )	76.6 0 ± 4.45	$127.00 \pm 3.47^{a}$	89.00 ± 3.91 <sup>b</sup>	$75.40 \pm 2.90^{b}$	$73.60 \pm 3.58^{b}$	$18.80 \pm 3.30^{ab}$
HDL (mg dL <sup>-1</sup> )	37.80 ± 2.22	$50.40 \pm 3.44^{a}$	$36.60 \pm 2.46^{b}$	$42.20 \pm 1.24$	$40.80 \pm 1.46^{b}$	$44.20 \pm 1.59^{a}$
LDL (mg dL <sup>-1</sup> )	76.00 ± 2.12	$127.40 \pm 2.56^{a}$	$84.40 \pm 2.83^{b}$	$75.80 \pm 3.26^{b}$	$74.80 \pm 1.59^{b}$	$18.80 \pm 1.77^{ab}$
Triglycerides (mg dL-1)	52.20 ± 3.92	$109.80 \pm 11.12^{a}$	$47.00 \pm 3.16^{b}$	$43.40 \pm 2.97^{b}$	$22.40 \pm 2.90^{ab}$	$11.20 \pm 1.46^{ab}$

**Table 1.** Effects of ethanolic extract of *C. dactylon* on plasma lipid profile after six months in control and experimental animals (n = 6). Data are presented as means ± SD.

HCD: high cholesterol diet, HCD+L: low dose (100 mg kg<sup>-1</sup>) of *C. dactylon*, HCD+M: medium dose (200 mg kg<sup>-1</sup>) of *C. dactylon*, HCD+H: high dose (400 mg kg<sup>-1</sup>) of *C. dactylon*, and HCD+STN: atorvastatin (10 mg kg<sup>-1</sup>) group. <sup>ab</sup> indicate significant difference compared to control and HCD groups, respectively at p < 0.05.

 $\mathbf{H}_{150}^{200} = \mathbf{H}_{150}^{*} \mathbf{H}_{150}^{*}$ 

Control HCD HCD+L HCD+M HCD+H HCD+STN

**Fig. 1.** Measurements of intima and media layers thickness of thoracic aortas from rats treated with or without *C. dactylon* (n=6). \*# indicate significant differences compared to control and non-treated HCD groups at p < 0.05, respectively. HCD: high cholesterol diet; HCD+L: low dose of *C. dactylon*; HCD+M: medium dose of *C. dactylon*; HCD+H: high dose of *C. dactylon* and HCD+STN: HCD+atorvastatin.

lamina thickness and irregularity. Also, there was an increase in aortic wall diameter after chronic consumption of HCD. These histopathological changes were not seen in

treatment groups, as in high dose of the extract, histological appearance of aorta is very similar to control and STN groups. Cross sections of coronary artery wall from HCD group showed medial thickness and vascular fibrosis characterized by high density of blue color fiber appearance. In 400 mg kg<sup>-1</sup> treated group, vascular fibrosis and blue density were lowered (Fig. 3).

Immunostaining of coronary arteries and aorta walls (Figs. 4 and 5) with PCNA revealed a large amount of vascular smooth muscle cells (VSMC) proliferation in HCD group. However, the expressions of PCNA were reduced conspicuously in *C. dactylon*-administrated groups especially in high doses.

## Discussion

There are plenty of evidence that hyperlipidemia, inflammatory reactions and oxidative stress contribute to the development of atherosclerosis.<sup>26</sup> The extract of *C. dactylon* has been used for treatment of diabetes mellitus and management of hyperlipidemia.<sup>20,27</sup> However, the

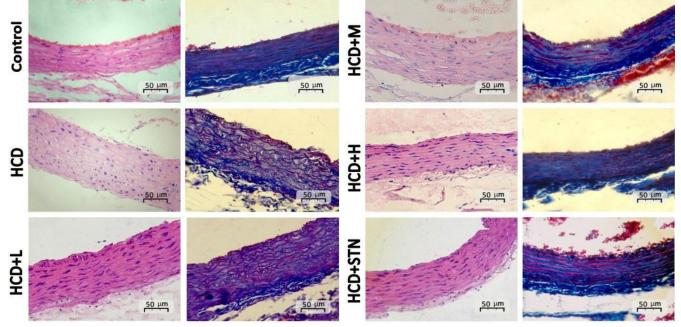

**Fig. 2.** Photomicrographs of H & E (left) and Azan trichrome (right) cross sections of the thoracic aortas of control, high cholesterol diet (HCD), low dose (100 mg kg<sup>-1</sup>) of *C. dactylon* (HCD+L), medium dose (200 mg kg<sup>-1</sup>) of *C. dactylon* (HCD+M), high dose (400 mg kg<sup>-1</sup>) of *C. dactylon* (HCD+H) and atorvastatin (10 mg kg<sup>-1</sup>) group (HCD+STN).

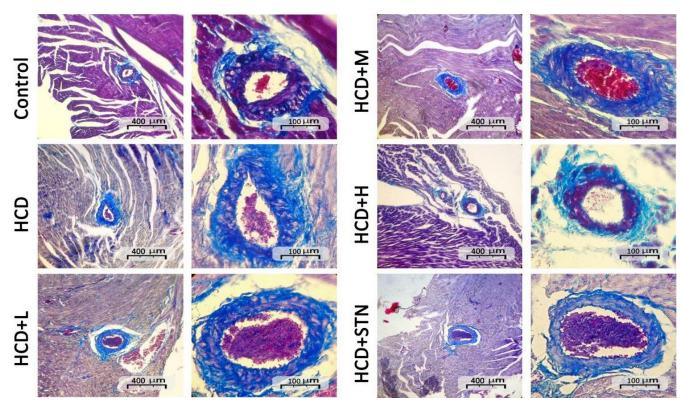

**Fig. 3.** Photomicrographs of Azan trichrome cross sections of the coronary artery. Density of blue colored fibers indicates vascular wall fibrosis. HCD: high cholesterol diet; HCD+L: low dose of *C. dactylon*; HCD+M: medium dose of *C. dactylon*; HCD+H: high dose of *C. dactylon* and HCD+STN: HCD+atorvastatin.

effects of this plant in the pathogenesis and development of atherosclerosis have not been investigated. In this study, we elucidated the ameliorative effects of C. dactvlon extract on the pathogenesis of atherosclerosis in HCD rats. Microscopical examinations of aortic tissue sections showed the lesions involve intimal and medial layers in HCD group. Atherosclerotic plaques initially develop as intimal precursor lesions at sites which are predisposed to lesion formation.8 Researchers have classified atherosclerotic lesions into six categories based on light microscopical morphology. They have classified type I and II as fatty streak precursor type lesions. Type III has been considered as a transition stage lesion leading to type IV which is the classical atheroma. Type V is the complicated plaque with features of fibrosis and calcification and type VI is the full blown complicated lesion with surface erosions, fissures, plaque hematomas and surface thrombi with or without plaque rupture.<sup>28,29</sup> Rats have been known as cholesterol resistant laboratory animals .<sup>30</sup> To overcome this tolerance, along with HCD, we inhibit the secretion of thyroid hormones by PTU. Since thyroid hormone directly promotes cholesterol metabolism by liver, PTU induces high blood levels of cholesterol.24

Vascular fibrosis observed in microscopical examinations of coronary artery characterized by lumen diameter reduction and arterial wall thickness can be attributed to excessive deposition of ECM. According to previous report, vascular fibrosis involves VSMC proliferation, ECM accumulation and inhibition of matrix degradation.<sup>31</sup> Vascular smooth muscle cells have important functions in normal physiology; however, in the microenvironment of injured artery wall, VSMC regulate development and growth of plaque. These cells in the plaque are mainly derived from tunica media, although normal intima has some VSMC. Other possible sources of VSMC are adventitia and bone marrow derived precursor cells in the circulation.32 Recently, in vivo studies have shown that mature medial VSMC may become activated and transdifferentiate to macrophage-like cells.33In order to identify proliferating cells (e.g., VSMC) within developing early atherosclerotic lesions, aorta and coronary arteries of HCD and treated groups were analyzed with PCNA monoclonal antibody technique. Negative immunoreactivity was revealed in the vascular wall of control group. Instead, proliferative index of VSMC was higher in HCD group. Our study showed that high dose of C. dactylon extract inhibits cellular proliferation in HCD arteries. The mechanism by which C. dactylon can reduce VSMC proliferation and atherosclerosis in injured arteries is probably at least in part related to its antioxidant and anti-inflammatory properties. Based on previous studies, hypercholesterolemia, increased circulating levels of oxidized LDL, can promote fibrosis and VSMC proliferation by stimulation of expression

and synthesis of TGF-beta.<sup>34-36</sup> In this study, vascular wall lesions were microscopically observed in rats fed HCD (higher egg yolk). This finding is in agreement with previous studies indicating that higher egg yolk consumption is associated with an increased prevalence of subclinical coronary atherosclerosis and carotid plaque.<sup>37-41</sup>In line with that, early stage of egg consumption related coronary atherosclerosis may be partially attributed to the dietary cholesterol in the yolk. Several mechanisms may explain the association between egg yolk

consumption and coronary atherosclerosis. Early studies have mainly focused on the link between dietary cholesterol, serum cholesterol and cardiovascular diseases.<sup>38</sup> In this study, we found some abnormalities in routine lipid profiles including increase of TC, triglycerides and LDL to HDL ratio. These findings indicated the association between egg yolk consumption and subclinical coronary atherosclerosis. Egg yolk consumption may also increase the risk of diabetes as a strong risk factor for atherosclerosis.<sup>42,43</sup> Several studies have shown that diets

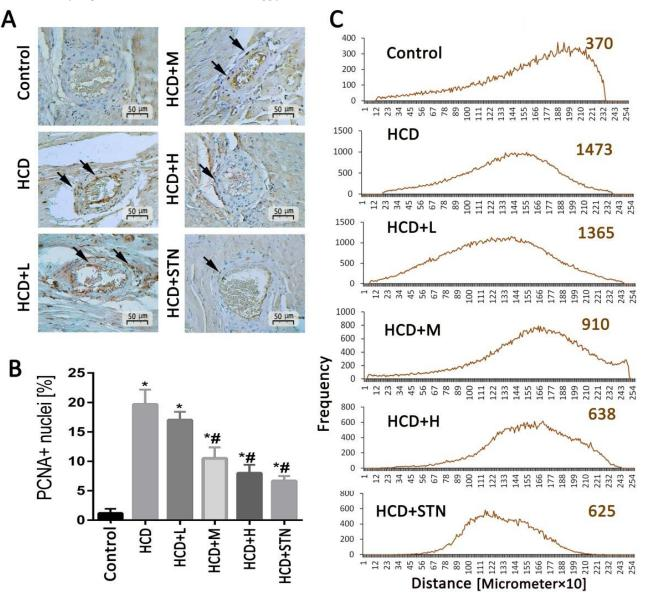

**Fig. 4.** Analysis of cellular proliferation. A) Nuclear positivity for proliferating cell nuclear antigen (PCNA) immunostaining (arrows) increases within coronary artery regions indicate the association of observed vascular remodeling with smooth muscle cells proliferation, PCNA immunostaining, B) Analysis of the density of PCNA-positive cells. C) Software analyses for distribution of PCNA positive cells (pixel-based histogram). Each value represents the average positive-cell density and the mean  $\pm$  SD of six animals. \*# indicate significant differences compared to control and non-treated HCD groups at *p* < 0.05, respectively. HCD: high cholesterol diet; HCD+L: low dose of *C. dactylon*; HCD+M: medium dose of *C. dactylon*; HCD+H: high dose of *C. dactylon* and HCD+STN: HCD+atorvastatin.

enriched with egg yolk result in elevated plasma glucose.<sup>44</sup> Previous studies have shown that infiltration of LDL in the arterial initiates an inflammatory response in the aorta wall and other large or medium-sized arteries.<sup>8</sup> Oxidation of LDL in the arterial wall of all vertebrates is thought to be a very important step in atherogenesis.<sup>845</sup> Thereby, reducing of serum level of LDL could be a preventive step in the development of atherosclerosis. We have observed that ethanolic extract of *C. dactylon* dosedependently decreases blood cholesterol and LDL level in HCD rats. It was assumed that prevention of atherosclerosis with antioxidants can be resulted from their

ability to protect LDL from oxidation and lower serum cholesterol.46 It has been suggested that hypercholesterolemia diminishes antioxidant defense capacity and whereby elevates lipid peroxide contents<sup>47</sup> confirming our findings. A decrease in lipid peroxidation leads to a reduction of atherosclerosis caused by hypercholesterolemia.47 The antioxidant potential of C. dactylon has shown greater in vitro ability based on estimating non-enzymatic hemoglobin glycosylation.<sup>16</sup> Hypertriglyceridemia itself is an independent risk factor and can accelerate the development of atherosclerosis.48 Most of medications do not decrease TG levels, however,

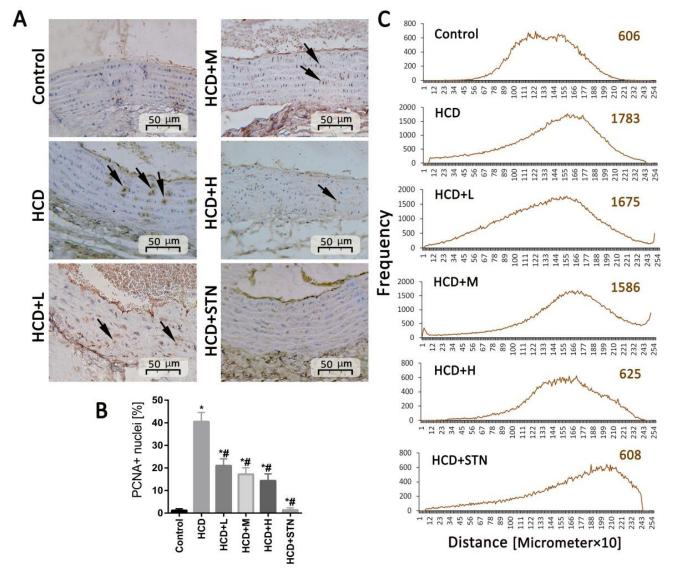

**Fig. 5.** Proliferating cell nuclear antigen (PCNA) staining of aortic cross sections. A) Nuclear positivity for PCNA immunostaining (arrows) increases with in aorta wall indicate that observed vascular remodelling is associated with smooth muscle cells proliferation, PCNA immunostaining. B) Analysis of the density of PCNA-positive cells. C) Software analyses for distribution of PCNA positive cells (pixel-based histogram). Each value represents the average positive-cell density and the mean  $\pm$  SD of six animals. \*,# indicate significant differences compared to control and non-treated HCD groups at *p* < 0.05, respectively. HCD: high cholesterol diet; HCD+L: low dose of *C. dactylon*; HCD+M: medium dose of *C. dactylon*; HCD+H: high dose of *C. dactylon* and HCD+STN: HCD+atorvastatin.

our results showed that *C. dactylon* not only reduces the lipid levels but also lowers the plasma level of TG. The TG accumulation caused by dietary cholesterol may be contributed to the reduction of fatty acid beta oxidation and the preference of cholesterol ester to afflux to LDL during the onset of biosynthesis and secretion of LDL.<sup>49</sup> The significant decline in the serum TG concentration observed in the *C. dactylon* extract-treated rats supports the cardiovascular protective effects of this extract. The mechanism by which *C. dactylon* extract lowered serum TG concentration could be either through very low-density lipoprotein (VLDL) synthesis reduction, by channeling VLDL through pathways other than to LDL, or an increase in lipoprotein lipase activity.<sup>21</sup>

It can be concluded that ethanolic extract of *C. dactylon* lowers LDL and prevents from early atherosclerotic changes in heart vessel wall and aorta.

## References

- 1. Ye P, Cheah IK, Halliwell B. High fat diets and pathology in the guinea pig. Atherosclerosis or liver damage? Biochim Biophys Acta 2013; 1832(2): 355-364.
- 2. Jaipersad AS, Lip GY, Silverman S, et al. The role of monocytes in angiogenesis and atherosclerosis. J Am Coll Cardiol 2014; 63(1): 1-11.
- 3. Zhang L, Ovchinnikova O, Jonsson A, et al. The tryptophan metabolite 3-hydroxyanthranilic acid lowers plasma lipids and decreases atherosclerosis in hypercholesterolaemic mice. Eur Heart J 2012; 33(16): 2025-2034.
- 4. Matsumoto S, Gotoh N, Hishinuma S, et al. The role of hypertriglyceridemia in the development of atherosclerosis and endothelial dysfunction. Nutrients 2014; 6(3): 1236-1250.
- 5. Gimbrone MA, Jr., Garcia-Cardena G. Endothelial cell dysfunction and the pathobiology of atherosclerosis. Circ Res 2016; 118(4): 620-636.
- 6. Zhang J, Liang R, Wang L, et al. Effects of an aqueous extract of *Crataegus pinnatifida* Bge. var. major N.E.Br. fruit on experimental atherosclerosis in rats. J Ethnopharmacol 2013; 148(2): 563-569.
- 7. Williams PT, Zhao XQ, Marcovina SM, et al. Levels of cholesterol in small LDL particles predict atherosclerosis progression and incident CHD in the HDL-atherosclerosis treatment study (HATS). PloS One 2013; 8(2): 1-9.
- Bentzon JF, Otsuka F, Virmani R, et al. Mechanisms of plaque formation and rupture. Circ Res 2014; 114(12): 1852-1866.
- Fenyo IM, Gafencu AV. The involvement of the monocytes/macrophages in chronic inflammation associated with atherosclerosis. Immunobiology 2013; 218(11): 1376-1384.
- 10. Kinoshita H, Matsumura T, Ishii N, et al. Apocynin

suppresses the progression of atherosclerosis in apoEdeficient mice by inactivation of macrophages. Biochem Biophys Res Commun 2013; 431(2): 124-130.

- 11. Aikawa M, Rabkin E, Sugiyama S, et al. An HMG-CoA reductase inhibitor, cerivastatin, suppresses growth of macrophages expressing matrix metalloproteinases and tissue factor *in vivo* and *in vitro*. Circulation 2001; 103(2): 276-283.
- 12. Stancu C, Sima A. Statins: Mechanism of action and effects. J Cell Mol Med 2001; 5(4): 378-387.
- 13. Beltowski J, Wojcicka G, Jamroz-Wiśniewska A. Adverse effects of statins mechanisms and consequences. Curr Drug Saf 2009; 4(3): 209-228.
- 14. Devi KMS, Annapoorani S, Ashokkumar K. Evaluation of the immunomodulatory activities for ethyl acetate fraction of *Cynodon dactylon* in Balb/c mice. J Agricl Sci 2011; 3(3): 182-185.
- 15. Khlifi D, Hayouni EA, Valentin A, et al. LC–MS analysis, anticancer, antioxidant and antimalarial activities of *Cynodon dactylon* L. extracts. Ind Crops Prod 2013; 45: 240-247.
- 16. Rai PK, Jaiswal D, Rai DK, et al. Antioxidant potential of oral feeding of *Cynodon dactylon* extract on diabetes-induced oxidative stress. J Food Biochem 2010; 34(1): 78-92.
- Ashokkumar K, Selvaraj K, Muthukrishnan SD. *Cynodon dactylon* (L.) Pers.: An updated review of its phytochemistry and pharmacology. J Med Plants Res 2013; 7(48): 3477-3483.
- Johnson AW, Snook ME, Wiseman BR. Green leaf chemistry of various turfgrasses technical contribution No. 4646 of the South Carolina Agric. Exp. Stn., Clemson Univ. Crop Sci 42:2004-2010.
- 19. Bhangale J, Acharya S. Antiarthritic activity of *Cynodon dactylon* (L.) Pers. Indian J Exp Biol 2014; 52(3): 215-222.
- 20. Kaup SR, Arunkumar N, Bernhardt LK, et al. Antihyperlipedemic activity of *Cynodon dactylon* extract in high-cholesterol diet fed Wistar rats. Genomic Med Biomarkers Health Sci 2011; 3(3-4): 98-102.
- 21. Pang J, Xu Q, Xu X, et al. Hexarelin suppresses high lipid diet and vitamin D3-induced atherosclerosis in the rat. Peptides 2010; 31(4): 630-638.
- 22. Mallick N, Khan RA. Antihyperlipidemic effects of *Citrus sinensis, Citrus* paradisi, and their combinations. J Pharm Bioallied Sci 2016; 8(2): 112-118.
- 23. Omole JO, Ighodaro OM. Comparative studies of the effects of egg yolk, oats, apple, and wheat bran on serum lipid profile of Wistar rats. ISRN Nutr 2013; http://dx.doi.org/10.5402/2013/730479.
- 24. Wang P, Xu T-Y, Guan Y-F, et al. Vascular smooth muscle cell apoptosis is an early trigger for hypothyroid atherosclerosis. Cardiovas Res 2014; 102(3): 448-459.
- 25. Biondi B, Klein I. Hypothyroidism as a risk factor for

cardiovascular disease. Endocrine 2004; 24(1):1-13.

- 26. Singh V, Tiwari RL, Dikshit M, et al. Models to study atherosclerosis: A mechanistic insight. Curr Vasc Pharmacol 2009; 7(1): 75-109.
- 27. Karthik D, Ravikumar S. A study on the protective effect of *Cynodon dactylon* leaves extract in diabetic rats. Biomed Environ Sci 2011;24(2):190-199.
- 28. Stary HC, Chandler AB, Dinsmore RE, et al. A definition of advanced types of atherosclerotic lesions and a histological classification of atherosclerosis. Circulation 1995; 92(5): 1355-1374.
- 29. Stary HC. Natural history and histological classification of atherosclerotic lesions: An update. Arterioscler Thromb Vasc Biol 2000; 20(5): 1177-1178.
- Park K, Son H, Kim SW, et al. Initial validation of a novel rat model of vasculogenic erectile dysfunction with generalized atherosclerosis. Int J Impot Res 2005; 17(5): 424-430.
- 31. Lan TH, Huang XQ, Tan HM. Vascular fibrosis in atherosclerosis. Cardiovasc Pathol 2013; 22(5): 401-407.
- Gomez D, Owens GK. Smooth muscle cell phenotypic switching in atherosclerosis. Cardiovasc Res 2012; 95(2): 156-164.
- 33. Feil S, Fehrenbacher B, Lukowski R, et al. Transdifferentiation of vascular smooth muscle cells to macrophage-Like cells during atherogenesis. Circ Res 2014; 115(7): 662-667.
- 34. Song CY, Kim BC, Hong HK, et al. Oxidized LDL activates PAI-1 transcription through autocrine activation of TGF-beta signaling in mesangial cells. Kidney Int 2005; 67(5): 1743-1752.
- 35. Chatauret N, Favreau F, Giraud S, et al. Diet-induced increase in plasma oxidized LDL promotes early fibrosis in a renal porcine auto-transplantation model. J Transl Med 2014; 12 76. doi: 10.1186/1479-5876-12-76.
- 36. Deng S, Jin T, Zhang L, et al. Mechanism of tacrolimusinduced chronic renal fibrosis following transplantation is regulated by ox-LDL and its receptor, LOX-1. Mol Med Rep 2016; 14(5): 4124-4134.
- 37. Jiang ZR, Sim J. Effect of feeding egg yolk powder on the plasma and tissue cholesterol levels in rats. Poult Sc 1991; 70(2): 401-403.
- 38. Spence JD, Jenkins DJ, Davignon J. Egg yolk consumption and carotid plaque. Atherosclerosis 2012;

224(2): 469-473.

- 39. Franczyk-Zarow M, Kostogrys RB, Szymczyk B, et al. Functional effects of eggs, naturally enriched with conjugated linoleic acid, on the blood lipid profile, development of atherosclerosis and composition of atherosclerotic plaque in apolipoprotein E and lowdensity lipoprotein receptor double-knockout mice (apoE/LDLR-/-). Br J Nutr 2008; 99(1): 49-58.
- 40. Robbins JM, Petrone AB, Ellison RC, et al. Association of egg consumption and calcified atherosclerotic plaque in the coronary arteries: The NHLBI family heart study. E-Spen Eur E J Clin Nutr Metab 2014; 9(3): e131-e135.
- 41. Djoussé L, Gaziano JM, Buring JE, et al. Egg consumption and risk of type 2 diabetes in men and women. Diabetes Care 2009; 32(2): 295-300.
- 42. Li Y, Zhou C, Zhou X, et al. Egg consumption and risk of cardiovascular diseases and diabetes: A meta-analysis. Atherosclerosis 2013; 229(2): 524-530.
- 43. Virtanen JK, Mursu J, Tuomainen TP, et al. Egg consumption and risk of incident type 2 diabetes in men: The Kuopio ischaemic heart disease risk factor study. Am J Clin Nutr 2015; 101(5): 1088-1096.
- 44. Adamopoulos PN, Papamichael CM, Zampelas A, et al. Cholesterol and unsaturated fat diets influence lipid and glucose concentrations in rats. Comp Biochem Physiol B Biochem Mol Biol 1996; 113(3): 659-663.
- Hansson GK. Inflammation, atherosclerosis, and coronary artery disease. N Engl J Med 2005; 352(16): 1685-1695.
- 46. Anila L, Vijayalakshmi NR. Antioxidant action of flavonoids from Mangifera indica and Emblica officinalis in hypercholesterolemic rats. Food Chem 2003; 83(4): 569-574.
- 47. Shysh A, Pashevin DO, Dosenko V, et al. Correction of lipid peroxidation and antioxidant system disorders by bioflavonoids during modeling of cholesterol atherosclerosis in rabbits. Fiziol Zh 2011; 57(2): 19-26.
- 48. Lisak M, Demarin V, Trkanjec Z, et al. Hypertriglyceridemia as a possible independent risk factor for stroke. Acta Clin Croat 2013; 52(4): 458-463.
- 49. Wang YM, Zhang B, Xue Y, et al. The mechanism of dietary cholesterol effects on lipids metabolism in rats. Lipids Health Dis 2010; 9: 4.