

Case Report

A Novel *EMD* Mutation Identified by Whole-Exome Sequencing in Twins with Emery–Dreifuss Muscular Dystrophy

Xiafei Dai,^{1,2} Rong Luo,³ Yang Chen,^{1,2} Chenqing Zheng,⁴ Yibin Tang,² Hongmei Zhang,² Ye Su,^{1,2} Tao He,^{1,2} and Xiaoping Li ^{1,2}

¹School of Medicine, University of Electronic Science and Technology of China, Chengdu, Sichuan 610054, China

²Department of Cardiology, Sichuan Academy of Medical Sciences and Sichuan Provincial People's Hospital, Chengdu, Sichuan 610072, China

³Institute of Cardiovascular Disease, Chengdu Medical College, Chengdu, Sichuan 610500, China

⁴Shenzhen RealOmics (Biotech) Co., Ltd., Shenzhen 518081, China

Correspondence should be addressed to Xiaoping Li; lixiaoping0119@163.com

Received 19 February 2020; Revised 4 August 2020; Accepted 13 August 2020; Published 24 August 2020

Academic Editor: Mohnish Suri

Copyright © 2020 Xiafei Dai et al. This is an open access article distributed under the Creative Commons Attribution License, which permits unrestricted use, distribution, and reproduction in any medium, provided the original work is properly cited.

This case reports a novel hemizygous frameshift *EMD* mutation (c.487delA, p.Ser163fs) in twins of an Emery–Dreifuss muscular dystrophy family with severe cardiac involvement and mild muscle weakness. Their mother carried the same heterozygous mutation.

1. Introduction

Emery–Dreifuss muscular dystrophy (EDMD) is a rare genetic disease with an estimated incidence of 3/1,000,000 [1]. EDMD is clinically characterized by a triad of (1) slowly progressive scapulo-humero-peroneal muscle weakness at childhood, (2) early joint contractures of the elbow flexors, Achilles tendons, and neck extensors, and (3) cardiomyopathy with conduction block, arrhythmia, such as atrial flutter, which may result in sudden death [2–5]. Genetically, at least six genes (*EMD*, *LMNA*, *FHL1*, *TMEM43*, *SYNE1*, and *SYNE2*) are associated with EDMD, where *EMD* and *FHL1* are the most familiar [6, 7]. To date, 357 mutations have been identified in the *EMD* gene (<https://www.ncbi.nlm.nih.gov/clinvar/>). The *EMD* gene consists of six exons, which are located at Xq28 and encode a protein termed emerin [8]. Emerin contains three domains of a hydrophilic nucleoplasmic domain, a transmembrane region, and a short C-terminal tail [9]. Emerin is a ubiquitously expressed protein in skeletal and cardiac muscle, and it plays an important role in gene expression, cell signaling, and protein-protein interactions.

Herein, we report here a novel hemizygous frameshift *EMD* mutation (c.487delA, p.Ser163fs) in twins of an EDMD family with severe cardiac involvement and mild muscle weakness.

2. Material and Methods

Four subjects (Figure 1, II-2, III-1, III-2, and III-3) in a family from Sichuan Province of China were enrolled in our study. This study was approved by the Ethics Committee of the Sichuan Academy of Medical Sciences and Sichuan Provincial People's Hospital. Written informed consent was obtained from each of the participants. The medical history of the pedigree was recorded in detail. Whole-exome sequencing (WES) was performed in the proband.

2.1. Whole-Exome Sequencing and Sanger Sequencing Validation. Qualified genomic DNA of a proband (Figure 1) was hybridized with the AIExomeV1 58 M enrichment kit (iGeneTech, Beijing, China) to enrich exonic DNA for constructing a sequencing library. We then performed sequencing on the Illumina Xten platform (Illumina, Shanghai, China) with paired-end 150 bp readings independently for the

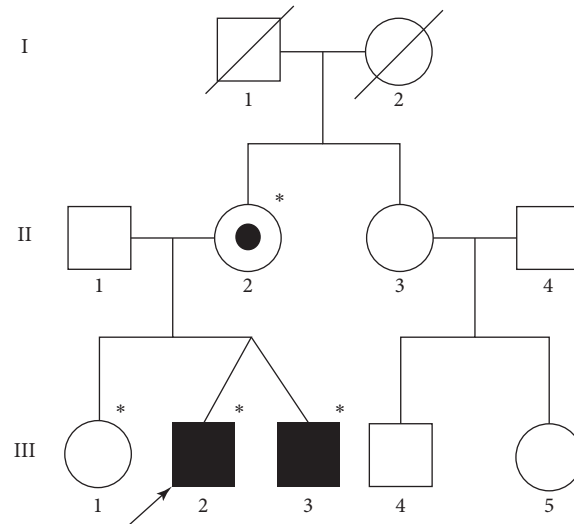

FIGURE 1: Pedigree structure. Square: male; circle: female; black square: affected; white circle/square: unaffected; white circle/square with a black dot: carrier. The arrow indicates the proband. *Sequenced family members.

captured library to ensure that this sample had average coverage of 137-fold.

2.2. Data Preprocessing. Samples were aligned to the NCBI human genome reference assembly (hg19) using Burrows–Wheeler Aligner. We then used Picard MarkDuplicates (<http://broadinstitute.github.io/picard/>) to mark the duplicate readings to mitigate biases introduced by data generation, such as PCR amplification. Binary Alignment Map (BAM) files were processed using the Genome Analysis Toolkit (GATK v3.7; <https://software.broadinstitute.org/gatk/>) to perform realignment around known indels. We then recalibrated the base quality scores for the individual base calls in each sequence reading.

2.3. Discovery of Variants. Germline short variant discovery was carried out using analysis-ready BAM files, and it produced variant calls. GATK (v3.7) HaplotypeCaller was used to call variants per sample in targeted and flanking regions for each individual to produce a file in genome variant call file (GVCF) format. We then performed joint genotyping to combine the multisample GVCF. We used genotype GVCFs to obtain multisample genotypes for all sites. Finally, a hard filter was applied for filtering to produce the final multisample call set with the desired balance of precision and sensitivity.

2.4. Annotation. SnpEff (<http://snpeff.sourceforge.net>) was used to separate single-nucleotide variants into different functional categories according to their gene location and their expected effect on encoded gene products, based on information from the reference sequence database. All variants were further annotated by the control population of the 1000 Genomes Project (October 2014 release, <http://www.1000genomes.org>), ExAC (<https://exac.broadinstitute.org>), EVS (<http://evs.gs.washington.edu/EVS>), the disease

databases of ClinVar (<http://www.ncbi.nlm.nih.gov/clinvar>), and OMIM (<http://www.omim.org>).

2.5. Case Report. The proband was the elder brother of the twins, aged 23 years, and he was admitted to our hospital with palpitation. Both of the twins had difficulty in straightening their elbows since birth and no muscle weakness and spine involvement according to their description. The proband had a suspicious history of viral myocarditis at the age of 7 years, and he then received radiofrequency ablation for atrial flutter in our hospital at the age of 23 (Figure 2(d)). After the operation, he recovered with junctional escape rhythm, third-degree atrioventricular block (Figure 2(e)). But the proband refused to receive pacemaker implantation and medication. Echocardiography imaging showed enlargement of the right atrium (59 × 50 mm), right ventricle (46 mm), and left ventricle (58 mm). Laboratory tests showed that levels of creatinine kinase (685U/L, normal range: 50–310 U/L), creatinine kinase-MB (25.3 ng/ml, normal range: 0–6.6 ng/ml), and myoglobin (283.3 ng/ml, normal range: 0–140.1 ng/ml) were elevated. Postoperation echocardiography of the proband is shown in Figure 3. An electrocardiogram (ECG) of the proband's brother showed second-degree atrioventricular block (Figure 2(c)). ECGs of the sister and mother were normal (Figures 2(a) and 2(b)). Before genetic testing, the proband was misdiagnosed with dilated cardiomyopathy.

3. Results

Mutation analysis showed a novel hemizygous frameshift mutation (NM_000117.2:c.487delA [p.Ser163fs]) in exon 6 of the *EMD* gene in the twins. This mutation was validated by Sanger sequencing. Family aggregation analyses showed that the twin's mother carried the same heterozygous mutation, but she was asymptomatic. This finding indicated that this mutation was X-linked inherited. This mutation was not detected in other family members (Figure 4).



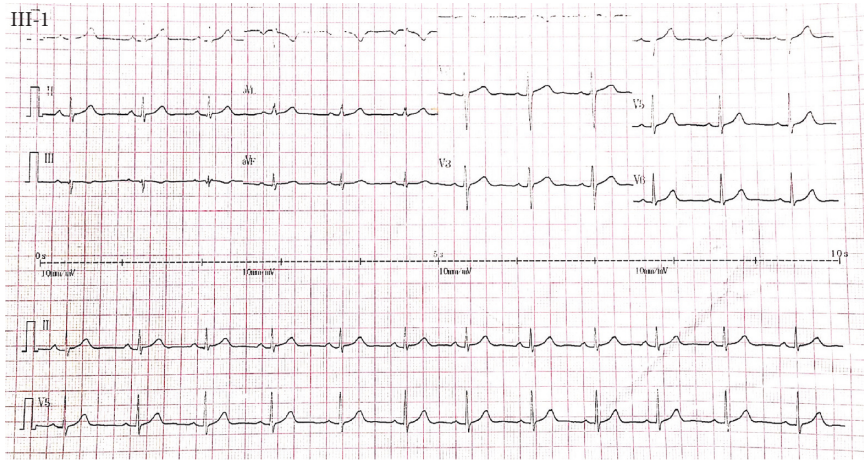

(a)



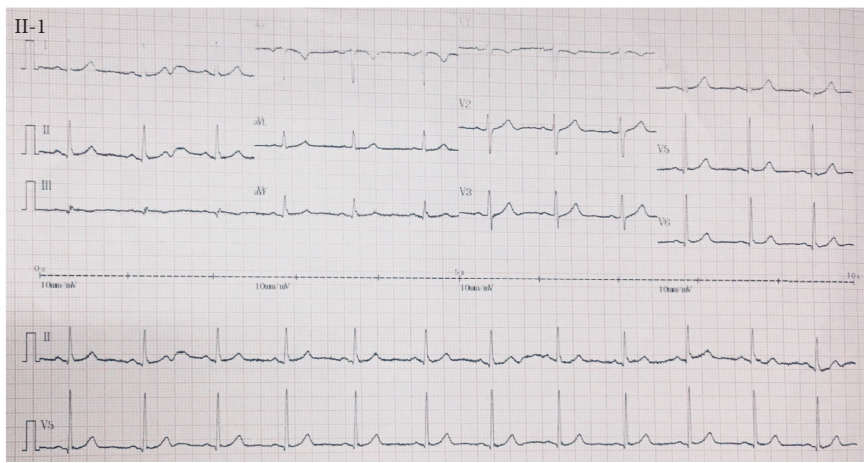

(b)

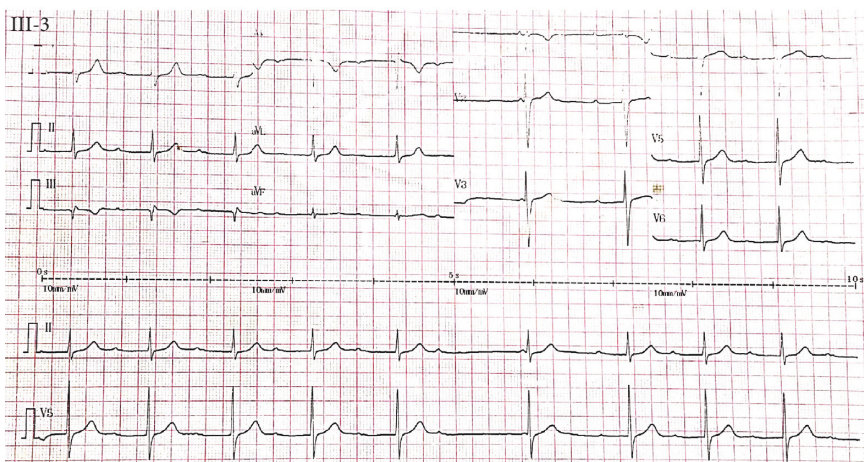

(c)

FIGURE 2: Continued.

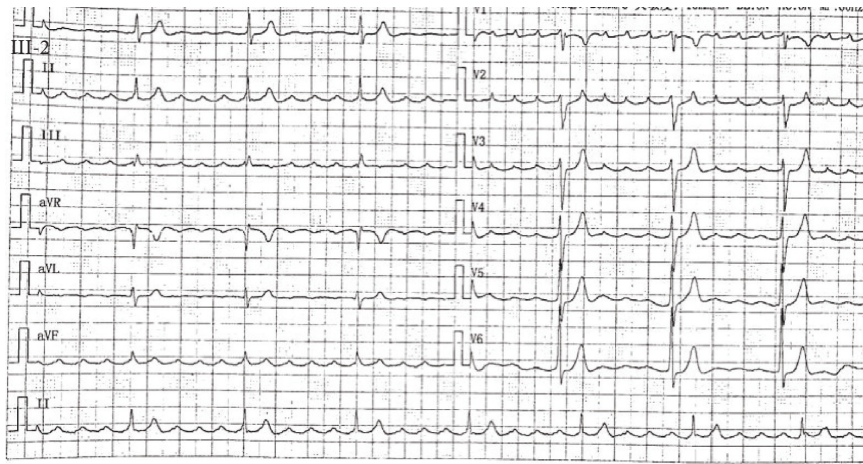

(d)

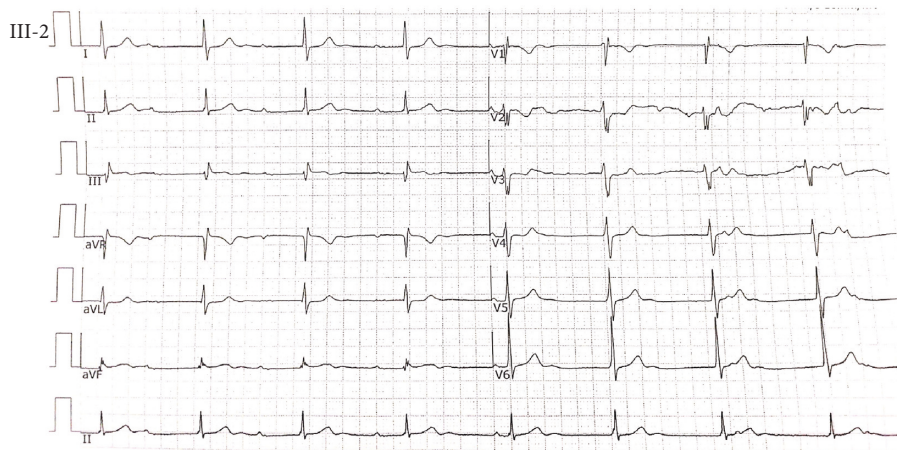

(e)

FIGURE 2: ECGs of the pedigree (II-2, III-1, III-2, and III-3). (a) III-1 was normal. (b) II-2 was normal. (c) III-3 showed second-degree atrioventricular block and bradycardia. (d) An ECG of III-2 showed atrial flutter and third-degree atrioventricular block before the operation. (e) An ECG of III-2 showed a junctional escape rhythm, third-degree atrioventricular block.



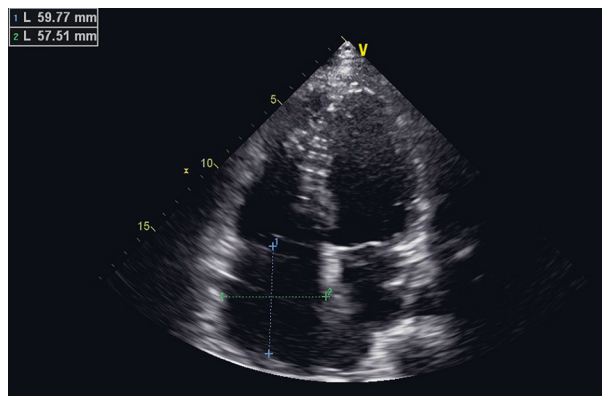

(a)



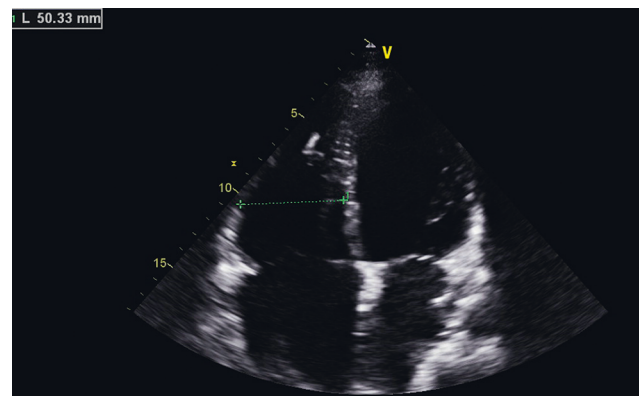

(b)

FIGURE 3: Continued.

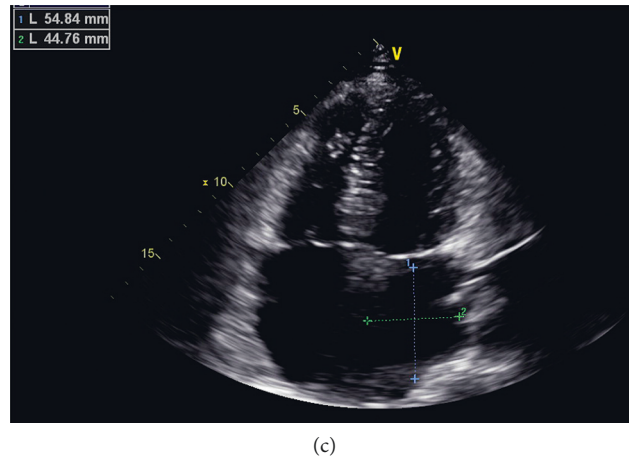

FIGURE 3: Echocardiography of the proband. (a) Right atrium (59 × 57 mm). (b) Right ventricle (50 mm). (c) Left atrium (54 × 44 mm).

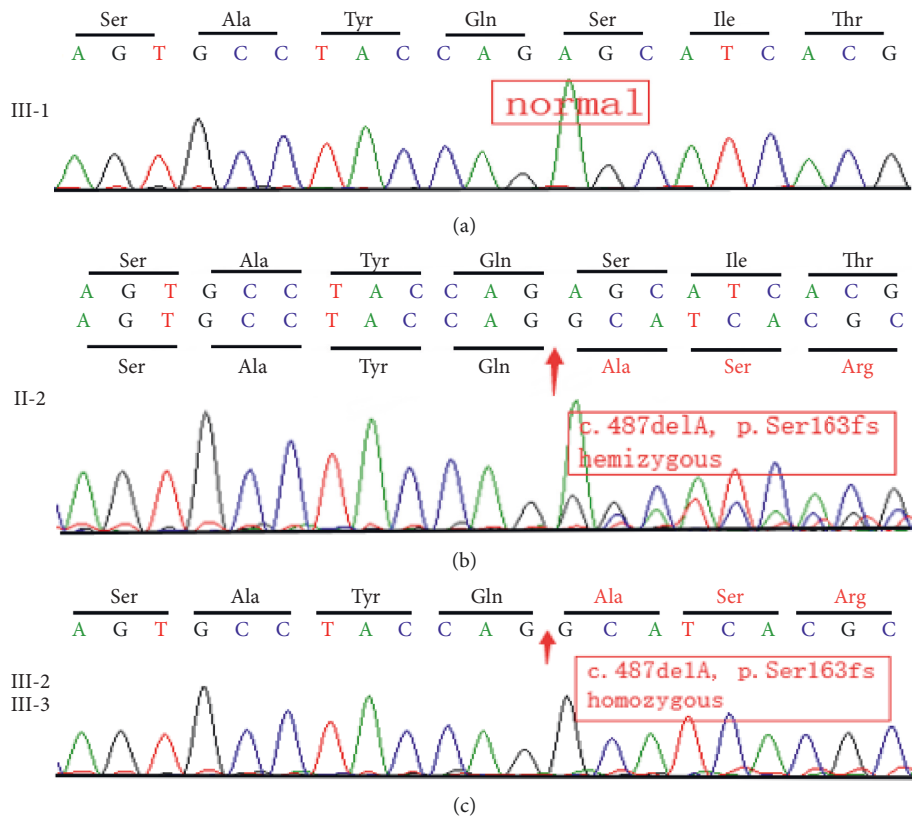

FIGURE 4: Sanger sequencing DNA chromatogram of the pedigree (II-2, III-1, III-2, and III-3). (a) III-1 was normal. (b) II-2 presented with a heterozygous frameshift mutation (c.487delA, p.Ser163fs). (c) III-2 and III-3 showed a hemizygous frameshift mutation (c.487delA, p.Ser163fs).

4. Discussion

In this study, we identified a novel hemizygous deletion (c.487delA) in exon 6 of the *EMD* gene in twins suffering from EDMD. This mutation, we speculated, may result in a frameshift and a premature stop codon after amino acid 163 (p.Ser163fs) according to the reference. To the best of our knowledge, this mutation is novel and has not been reported yet.

The *EMD* gene is 2100 bp in length and is located in Xq28 [9]. This gene has six exons encoding a ubiquitous protein termed emerin, which contains 254 amino acids. Emerin plays important roles in maintaining nuclear structure, function, and stability via interaction with other inner nuclear membrane proteins, such as lamina-associated polypeptide, lamin, and B receptor, particularly in muscle [10–13]. In the heart, emerin protein is specifically situated at desmosomes and fasciae adherentes. Mutations in *EMD*

might lead to truncated emerin and damage and degeneration of myocytes. The clinical manifestations of EDMD are variable, which might be associated with the position of mutations. Shigehisa et al. [7] reported two probands with *EMD* gene mutations (c.153_154insC in exon 2 and c.359_362delCAGT in exon 4) who presented with a diverse mild echocardiogram and ECG. Recently, Zhou et al. [14] reported a novel frameshift mutation (c.253_254insT, p.Y85Lfs*8) in exon 3 of *EMD*, where the proband showed generalized cardiomegaly. A splice acceptor site mutation, c.450-2A > G (p.Arg150fs), was identified in the *EMD* gene of another patient who presented with no cardiomegaly, as reported by Yuan et al. [9]. In addition, according to the CA Brown et al. [6] and Nevo et al. [15], mutations in exon 2 in *EMD* is a hotspot. Typical pathogenic variant types in *EMD* are point mutations and small deletions.

In this study, the consequences of a frameshift mutation (p.Ser163fs) in the proband were encoding of a truncated emerin protein with 163 amino acids. This caused the absence of the transmembrane region and a short C-terminal tail. A lack of emerin in the heart might change myocardial cell adhesion and electrophysiology, which could contribute to cardiac conduction block [16]. Clinically, our patient presented with mild joint contracture and muscle weakness. However, he had serious cardiac involvement with atrial flutter, sick sinus syndrome, high-degree atrioventricular conduction block, and enlargement of the right ventricle, right atrium, and left atrium. These findings are different from those in the aforementioned studies. Therefore, we speculate that the novel mutation in our patient had a more severe effect on cardiac than skeletal muscle [17–19].

Interestingly, because of this novel frameshift mutation (p.Ser163fs), the elder twin had a more severe phenotype than the younger twin. The elder twin presented with enlargement of the heart, mainly the right ventricle and right atrium, atrial flutter and third-degree atrioventricular block, and a junctional escape rhythm after the operation. However, the younger twin only showed second-degree atrioventricular block in an ECG. Both of them had mild joint contracture and muscle weakness. This discrepancy in the phenotype might be due to individual heterogeneity and incomplete penetrance of the mutation. Environmental deviation should also be taken into consideration. We conclude that the clinical manifestations were disparate, even with the same mutation. Additionally, the same heterozygous mutation was detected in the twin's mother without any symptoms, which indicated that EDMD was inherited in the form of X-linked recession. Female carriers of this mutation should be aware of the risk of developing lethal cardiac conduction defects [15, 20, 21].

In conclusion, a novel frameshift mutation, which was identified in twins, has expanded the spectrum of *EMD* gene mutations and provided a more accurate diagnosis clinically. Because the twins in our study presented with various clinical presentations, we conclude that the phenotype of EDMD is different, even with the same mutation. Therefore, follow-up for the pedigree is necessary.

Data Availability

No data were used to support this study.

Conflicts of Interest

The authors declare that they have no conflicts of interest.

Authors' Contributions

Xiafei Dai and Rong Luo are the authors contributed equally to this work.

Acknowledgments

This work was supported by research grants from the National Natural Science Foundation of China (grant nos. 81470521 and 81770379) and Key R&D Projects of the Science and Technology Department of Sichuan Province (grant no. 2019YFS0345).

References

- [1] A. Madej-Pilarczyk, "Clinical aspects of Emery-Dreifuss muscular dystrophy," *Nucleus*, vol. 9, no. 1, pp. 268–274, 2018.
- [2] K. Small and S. T. Warren, "Emerin deletions occurring on both Xq28 inversion backgrounds," *Human Molecular Genetics*, vol. 7, no. 1, pp. 135–139, 1998.
- [3] F. L. M. Norwood, C. Harling, P. F. Chinnery, M. Eagle, K. Bushby, and V. Straub, "Prevalence of genetic muscle disease in Northern England: in-depth analysis of a muscle clinic population," *Brain*, vol. 132, no. 11, pp. 3175–3186, 2009.
- [4] A. E. Emery and F. E. Dreifuss, "Unusual type of benign X-linked muscular dystrophy," *Journal of Neurology, Neurosurgery & Psychiatry*, vol. 29, no. 4, pp. 338–342, 1966.
- [5] K. Takamoto, K. Hirose, and M. Uono, "A genetic variant of Emery-Dreifuss disease," *Archives of Neurology*, vol. 41, no. 12, pp. 1292–1293, 1984.
- [6] C. A. Brown, J. Scharner, K. Felice et al., "Novel and recurrent *EMD* mutations in patients with Emery-Dreifuss muscular dystrophy, identify exon 2 as a mutation hot spot," *Journal of Human Genetics*, vol. 56, no. 8, pp. 589–594, 2011.
- [7] S. Ura, Y. K. Hayashi, K. Goto et al., "Limb-girdle muscular dystrophy due to emerin gene mutations," *Archives of Neurology*, vol. 64, no. 7, pp. 1038–1041, 2007.
- [8] S. Bione, K. Small, V. M. Aksmanovic et al., "Identification of new mutations in the Emery-Dreifuss muscular dystrophy gene and evidence for genetic heterogeneity of the disease," *Human Molecular Genetics*, vol. 4, no. 10, pp. 1859–1863, 1995.
- [9] J. Yuan, M. Ando, I. Higuchi et al., "Partial deficiency of emerin caused by a splice site mutation in *EMD*," *Internal Medicine*, vol. 53, no. 14, pp. 1563–1568, 2014.
- [10] G. Bonne and S. Quijano-Roy, "Emery-Dreifuss muscular dystrophy, laminopathies, and other nuclear envelopathies," *Handbook of Clinical Neurology*, vol. 113, pp. 1367–1376, 2013.
- [11] T. Yorifuji, T. Ishihara, T. Naka, S. Kondo, and E. Shimizu, "Purification and characterization of polyamine aminotransferase of *Arthrobacter* sp. TMP-1," *Journal of Biochemistry*, vol. 122, no. 3, pp. 537–543, 1997.

- [12] R. Ozawa, Y. K. Hayashi, and M. Ogawa, "Emerin-lacking mice show minimal motor and cardiac dysfunctions with nuclear-associated vacuoles," *American Journal of Pathology*, vol. 168, no. 3, pp. 907–917, 2016.
- [13] M. N. Astejada, K. Goto, A. Nagano et al., "Emerinopathy and laminopathy clinical, pathological and molecular features of muscular dystrophy with nuclear envelopathy in Japan," *Acta Myologica: Myopathies and Cardiomyopathies: Official Journal of the Mediterranean Society of Myology*, vol. 26, no. 3, pp. 159–164, 2007.
- [14] J. Zhou, H. Li, and X. Li, "A novel EMD mutation in a Chinese family with initial diagnosis of conduction cardiomyopathy," *Brain Behav*, vol. 9, no. 1, Article ID e01167, 2019.
- [15] Y. Nevo, S. Ahituv, Y. Yaron et al., "Novel mutations in the emerin gene in Israeli families," *Human Mutation*, vol. 17, no. 6, p. 522, 2001.
- [16] K. Sakata, M. Shimizu, H. Ino et al., "High incidence of sudden cardiac death with conduction disturbances and atrial cardiomyopathy caused by a nonsense mutation in the STA gene," *Circulation*, vol. 111, no. 25, pp. 3352–3358, 2005.
- [17] L. Cartegni, M. R. di Barletta, and R. Barresi, "Heart-specific localization of emerin: new insights into Emery-Dreifuss muscular dystrophy," *Human Molecular Genetics*, vol. 6, no. 13, pp. 2257–2264, 1997.
- [18] S. Vohanka, M. Vytopil, J. Bednarik et al., "A mutation in the X-linked Emery-Dreifuss muscular dystrophy gene in a patient affected with conduction cardiomyopathy," *Neuromuscular Disorders*, vol. 11, no. 4, pp. 411–413, 2001.
- [19] E. Pancheri, S. Bozzetti, and P. Rimessi, "A novel emerin gene mutation in Emery Dreifuss muscular dystrophy patient with spontaneous chordae tendinae rupture," *Clinical Neurology and Neurosurgery*, vol. 186, Article ID 105536, 2019.
- [20] J. R. W. Yates, J. Bagshaw, V. M. A. Aksmanovic et al., "Genotype-phenotype analysis in X-linked Emery-Dreifuss muscular dystrophy and identification of a missense mutation associated with a milder phenotype," *Neuromuscular Disorders*, vol. 9, no. 3, pp. 159–165, 1999.
- [21] M. Puckelwartz and E. M. McNally, "Emery-Dreifuss muscular dystrophy," *Handbook of Clinical Neurology*, vol. 10, 2011.