



OPEN ACCESS

# OCT angiography measured changes in the foveal avascular zone area after glaucoma surgery

Takuhei Shoji ,<sup>1</sup> Junji Kanno,<sup>1</sup> Robert N Weinreb ,<sup>2</sup> Yuji Yoshikawa,<sup>1</sup> Izumi Mine,<sup>1</sup> Hirokazu Ishii,<sup>1</sup> Hisashi Ibuki,<sup>1</sup> Kei Shinoda <sup>1</sup>

<sup>1</sup>Department of Ophthalmology, Saitama Medical University, Iruma, Saitama, Japan  
<sup>2</sup>Hamilton Glaucoma Center and Shiley Eye Institute, Viterbi Family Department of Ophthalmology, University of California San Diego, La Jolla, California, USA

## Correspondence to

Takuhei Shoji, Department of Ophthalmology, Saitama Medical University, 38 Morohongo Moroyama-machi, Iruma, Saitama 350-0495, Japan; shooji@gmail.com

Received 9 June 2020

Revised 10 September 2020

Accepted 3 October 2020

Published Online First

5 November 2020

## ABSTRACT

**Background/Aims** To evaluate quantitative changes in the foveal avascular zone (FAZ) area after glaucoma surgery using swept-source optical coherence tomography angiography (SS-OCTA).

**Methods** Fifty-four consecutive patients with primary open-angle glaucoma (POAG) who met the inclusion criteria and underwent unilateral glaucoma surgery to reduce intraocular pressure (IOP) between April 2018 and July 2019.

Eyes underwent IOP-lowering glaucoma surgery and their fellow (non-surgical) eyes were included. OCTA of the macula was performed in both eyes before glaucoma surgery and 3 months postoperatively. Two blinded examiners reviewed the image quality. Within- and between-group comparisons of the FAZ area and correlation of the FAZ area with age, IOP, central sensitivity and clinical variables.

**Results** The mean ( $\pm$ SD) age was 66.7 $\pm$ 11.3 years. After surgery, the IOP and FAZ area significantly decreased from 22.1 $\pm$ 9.5 mmHg to 10.3 $\pm$ 3.5 mmHg and from 0.485 $\pm$ 0.193 mm<sup>2</sup> to 0.446 $\pm$ 0.174 mm<sup>2</sup>, respectively (both  $p < 0.001$ ). Conversely, in the non-surgery group, the preoperative and postoperative mean FAZ areas (0.398 $\pm$ 0.119 mm<sup>2</sup> and 0.396 $\pm$ 0.110 mm<sup>2</sup>, respectively) did not significantly differ ( $p = 0.469$ ). Change in the FAZ area significantly correlated with the preoperative FAZ area, preoperative foveal sensitivity and change in IOP (all  $p < 0.05$ ).

**Conclusions** The FAZ area is decreased with IOP-lowering surgery in patients with POAG, and change in the FAZ area was significantly correlated with both preoperative foveal sensitivity and change in IOP.

## INTRODUCTION

Primary open-angle glaucoma (POAG) is a progressive optic neuropathy and a leading cause of blindness worldwide. The role of impaired ocular blood flow and alterations in retinal microvasculature in patients with glaucoma is debatable.<sup>1–2</sup> Previous studies used fluorescein angiography to evaluate retinal microvasculature in vivo; however, optical coherence tomography angiography (OCTA) has recently been applied to a broad spectrum of diseases.<sup>3–5</sup> OCTA allows non-invasive evaluation of retinal and choroidal vascular circulation without dye injection.<sup>6</sup>

The foveal avascular zone (FAZ) area is sensitive to ischaemic events and has been implicated in pathological processes. Previous studies have reported enlarged FAZ areas in retinal ischaemic

diseases, such as diabetic retinopathy,<sup>7</sup> and retinal vascular obstruction.<sup>8</sup> The FAZ has also been evaluated in glaucoma.<sup>9–10</sup>

Several studies have demonstrated the reversibility of various ocular structures following intraocular pressure (IOP)-lowering in patients with glaucoma. Reversible optic disc cupping may occur following acute IOP-lowering with medical or surgical therapy, particularly in young individuals.<sup>11–13</sup> Reversal of glaucomatous morphological features such as optic disc cupping,<sup>14</sup> lamina cribrosa displacement,<sup>15</sup> ocular blood flow<sup>16</sup> and vessel density using OCTA<sup>17</sup> after IOP-lowering treatment has been reported. OCTA has revealed increased peripapillary or optic nerve head (ONH) vessel density in patients with glaucoma with lowered IOP.<sup>18</sup> However, the effect of IOP reduction by glaucoma surgery on the FAZ microcirculation in patients with glaucoma is unclear.<sup>19</sup> We hypothesised that the structure of perifoveal vascular (corresponding to the central visual field (VF)) changes due to decrease in IOP. Here, we evaluated the size and shape of the OCTA-derived FAZ area in glaucomatous eyes before and after glaucoma surgery.

## METHODS

### Study population

This prospective study was approved by the Ethics Committee of Saitama Medical University (No. 20 013.01) and conducted in accordance with the tenets of the Declaration of Helsinki. We prospectively enrolled patients with POAG aged >20 years who fulfilled the eligibility requirements, signed informed consent after being informed of all possible consequences of the study and were scheduled to undergo unilateral glaucoma surgery at the investigation centre between April 2018 and July 2019.

All patients underwent a comprehensive ophthalmic examination, including slit-lamp biomicroscopy, IOP measurement with Goldmann applanation tonometry and fundus photography (CX-1, Canon, Tokyo, Japan). We measured the axial length (AL) and central corneal thickness (CCT) (Optical Biometer OA-2000, Tomey Corp., Nagoya, Japan). We performed an automated VF assessment using the 24-2 pattern Swedish interactive threshold algorithm standard strategy (Humphrey field analyser (HFA); Carl Zeiss Meditec, Dublin, CA, USA) to diagnose glaucoma and assess its severity. All participants had experience with VF examinations; we excluded unreliable VFs, defined as fixation losses greater than 25% or false-positive responses greater than 15%.<sup>20</sup> Foveal



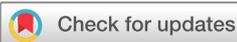

© Author(s) (or their employer(s)) 2022. Re-use permitted under CC BY-NC. No commercial re-use. See rights and permissions. Published by BMJ.

**To cite:** Shoji T, Kanno J, Weinreb RN, et al. *Br J Ophthalmol* 2022;**106**:80–86.

sensitivity and central-4-point mean sensitivity were calculated in dB using individual test points, with each point converted to a linear scale ( $1/\text{Lambert} = 10^{0.1 \times \text{dB}}$ ; linear sensitivity)<sup>21</sup> and averaged to obtain the mean sensitivity values.

We measured the retinal nerve fibre layer (RNFL) using spectral-domain OCT (SD-OCT) (Spectralis OCT, Heidelberg Engineering, Heidelberg, Germany).

Glaucoma was diagnosed from the following findings: (1) glaucomatous changes in the ONH, according to fundus photography, such as a vertical cup-to-disc ratio of 0.7, rim notch with a rim width  $\leq 0.1$  and/or an RNFL defect (with its edge at the ONH margin greater than that at a major retinal vessel) diverging in an arcuate or wedge shape; (2) glaucomatous VF defects that met at least one of the Anderson-Patella's criteria, that is, a cluster of  $\geq 3$  points in the pattern deviation plot in a single hemifield (superior/inferior) with  $p < 0.05$ , one of which must have been  $p < 0.01$ ; a glaucoma hemifield test result outside of normal limits; or an abnormal pattern SD with  $p < 0.05$ .<sup>22</sup> Other inclusion criteria were best-corrected visual acuity of at least 20/400, spherical refraction  $\geq -8.0$  D and  $< +3.0$  D and cylindrical correction of  $-3.0$  D to  $3.0$  D.

We excluded participants with a history of intraocular surgery (except for uncomplicated cataract or glaucoma surgery); coexisting retinal pathologies; non-glaucomatous optic neuropathy; uveitis; ocular trauma; strabismus or fusion disorder; or history of Parkinson's disease, Alzheimer's disease, dementia or stroke. Ocular hypotensive medications were continued up to the time of surgery. Preoperative IOP was defined as the average of two measurements within 2 weeks before surgery. For all eyes, we obtained macula scans by OCTA before the glaucoma surgery and 3 months postoperatively.

### Optical coherence tomography angiography

A  $3 \times 3$  mm ( $1024 \times 1024$  pixels) OCTA image centred on the fovea was scanned using swept-source (SS)-OCTA (PlexElite 9000, Version 1.6.0.21130; Carl Zeiss Meditec). The SS-OCTA has a central wavelength of 1060 nm, an A-scan rate of 100 000 scans per second, and axial and transverse tissue resolutions of 6  $\mu\text{m}$  and 20  $\mu\text{m}$ , respectively. The angiography image was processed using both phase/Doppler shift and amplitude variation (optical micro-angiography). The superficial retinal layer was defined as the area between the internal limiting membrane and inner plexiform layers. The device automatically segmented the superficial capillary plexus.

### Qualitative protocol

The qualitative protocol has been described.<sup>23 24</sup> In brief, two blinded investigators (YY and HI) reviewed all images independently. Poor-quality scans were excluded if any of the following criteria were met: (1) poor-clarity images, (2) weak local signal caused by artefacts such as visual floaters, (3) residual motion artefacts visible as irregular vessel patterns or disc boundaries on enface angiography and (4) images with an off-centre fovea.<sup>25</sup> Discrepancies were resolved by consensus or adjudication by a third experienced investigator (TS). Images with poor quality (image signal strength  $< 8$  due to signal noise; 1 = minimum, 10 = maximum) were excluded from the analysis.

### OCTA measurement of the FAZ area

The FAZ area was that within the locus of the connected points along the borderline of the identifiable capillary network in the parafoveal area. We calculated the FAZ area ( $\text{mm}^2$ ) using ImageJ and an original macro language (Kanno-Saitama Macro (KSM) program); detailed methods have been published.<sup>24</sup> In brief, KSM is an automated analysis program that extracts the FAZ area. The

extracted FAZ area showed excellent reproducibility and was comparable to manual measurement. We adjusted the magnification effect due to AL according to the manufacturer's correction formula and confirmed that the correction was comparable to that in a previous study.<sup>26</sup>

### Statistical analysis

We assessed the distribution of numerical variables by inspecting histograms and using the Shapiro-Wilk W test of normality. Normally distributed variables are reported as mean  $\pm$  SD. Non-normally distributed variables are reported as median (IQR). The frequency of medication use between surgery and non-surgery groups, both before and after surgery, was compared using McNemar's test. We used paired t-test to compare the FAZ area between preoperative and postoperative measurements and between eyes that underwent surgery and those that did not within patients. The Kruskal-Wallis test and post hoc Steel-Dwass test was used to independently compare changes in the FAZ area among the three groups (non-surgery, glaucoma surgery alone and glaucoma surgery combined with cataract surgery). We analysed the relationship between the preoperative FAZ area and variables such as age, AL, CCT, topical medication use, foveal sensitivity and central-4-point sensitivity by HFA 24-2 using a linear mixed model, whereby each participant was treated as a random effect. Subsequently, the relationship between the change in the FAZ area and various structural and functional parameters was evaluated using a linear mixed model. Variables with  $p < 0.10$  in the univariate analysis were used for multivariate analysis.

A  $p$  value  $< 0.05$  was considered to indicate a statistically significant difference. We used the JMP version 10.1 software (SAS Institute, Cary, NC, USA) and Stata software version 15 (StataCorp LP, College Station, TX, USA).

### RESULTS

Seventy consecutive patients were enrolled. Of these, 3 and 13 eyes were excluded for off-centre images and poor image quality, respectively. The data of 54 patients were divided into a surgery group (eyes that underwent surgery) and a non-surgery group (fellow eyes) and analysed. Table 1 summarises the participants' demographics and ocular characteristics. The mean patient age was  $66.7 \pm 11.3$  years; 29 patients (53.7%) were women. The median mean deviation (MD) values in the surgery non-surgery groups were  $-17.4$  ( $-24.5$ ,  $-11.0$  (IQR)) dB and  $-8.5$  ( $-16.1$ ,  $-1.7$ ) dB, respectively ( $p < 0.001$ ). The mean IOP was  $22.1 \pm 9.5$  mmHg preoperatively and  $10.3 \pm 3.5$  mmHg 3 months postoperatively ( $p < 0.001$ ).

Table 2 shows the distribution of glaucoma medication use in the two groups preoperatively and postoperatively. Use of glaucoma medication in the surgery group was significantly lower postoperatively (all  $p < 0.001$ ); in the non-surgery group (fellow eyes), it tended to decrease, although this was not statistically significant. Table 2 shows the number of eyes that either discontinued or started topical medications after surgery.

### Representative case

Figure 1 shows two eyes of representative cases from the surgery group. Case 1 was a 55-year-old man. His left visual acuity was  $-0.08$  (logarithm of the minimum angle of resolution (LogMAR)) and foveal sensitivity was 33 dB. Compared to preoperative OCTA images, two inner plexus vessels were confirmed at the superior FAZ area in the postoperative OCTA images. Superimposing the preoperative and postoperative images showed that the FAZ area had decreased.

**Table 1** Demographics and ocular characteristics of the study population

	Surgery group	Non-surgery group	P value
Patients (n)	54		
Age (years)	66.7±11.3		
Gender (male/female)	25/29		
Eyes (n)	54	54	
BCVA (LogMAR)	0.09 (−0.08, 0.24)	0.00 (−0.08, 0.09)	0.047
CCT (µm)	506±35	512±32	0.061
Axial length (mm)	24.9±1.7	24.9±1.7	0.932
Preoperative IOP (mmHg)	22.1±9.5	16.9±4.4	<0.001
Postoperative IOP (mmHg)	10.3±3.5	16.5±3.5	<0.001
HFA 24-2 MD (dB)	−17.4 (−24.5, −11.0)	−8.5 (−16.1, −1.7)	<0.001
Central-4-point mean sensitivity (dB)	24.2 (18.2, 27.0)	30.8 (27.2, 33.7)	<0.001
Foveal sensitivity (dB)	32.0 (29.0, 35.0)	35.0 (30.0, 36.25)	0.072
Preoperative image score	9.1±0.7	9.1±0.7	0.727
Postoperative image score	9.0±0.7	9.2±0.6	0.077
Preoperative vessel density (%)	41.4±5.0	42.3±5.8	0.157
Combined cataract surgery, n (%)	31 (57.4)	n.a.	
Type of glaucoma surgery, n (%)		n.a.	
Ab interno trabeculotomy	12 (22.2)		
Filtering surgery	40 (74.1)		
Tube shunt (Ahmed glaucoma valve)	2 (3.7)		
Medications			
Preoperative β-blocker, n (%)	44 (81.5)	35 (64.8)	<0.001
Preoperative PG analogue, n (%)	51 (94.4)	39 (72.2)	<0.001
Postoperative β-blocker, n (%)	8 (14.8)	28 (51.8)	<0.001
Postoperative PG analogue, n (%)	9 (16.7)	30 (55.6)	<0.001

For normally distributed variables, results are shown as mean±SD; for non-normally distributed variables, results are shown as median (IQR). Data expressed as mean±SD were compared with paired t-test. Data expressed as the median (IQR) were compared using the non-parametric Wilcoxon signed-rank test. McNemar's test was used to compare the frequencies of medication use between surgery group and non-surgery group. BCVA, best correlated visual acuity; CCT, central corneal thickness; HFA, Humphrey field analyser; IOL, intraocular lens; IOP, intraocular pressure; LogMAR, logarithm of the minimum angle of resolution; MD, mean deviation; n.a., not applicable; PG, prostaglandin; SE, spherical equivalent.

Case 2 was a 67-year-old man. His right visual acuity was 0.05 (LogMAR) and foveal sensitivity was 25 dB. An inner plexus vessel was partially confirmed in the preoperative OCTA image but was unclear. Postoperative OCTA revealed the vessels more clearly.

### Quantitative assessment

Table 3 and figure 2 show the comparison between the preoperative and postoperative FAZ areas in the surgery and non-surgery groups. Figure 3 shows the distribution of change in the FAZ area in the surgery group and the non-surgery group. The FAZ area was significantly larger in the surgery group than in the non-surgery group both preoperative- and postoperatively (all  $p < 0.05$ ). In the surgery group, the postoperative FAZ area was significantly smaller than the preoperative measurement ( $p < 0.001$ ); preoperative and postoperative measurements were similar in the non-surgery group ( $p = 0.469$ ). Box plots comparing the change in the FAZ area of eyes in the three groups are shown in figure 4. There was a significant difference between eyes in the non-surgery and both glaucoma surgery groups; there was no difference between those in the glaucoma surgery-alone and glaucoma surgery combined with cataract surgery groups.

**Table 2** Glaucoma medication use in the surgery and non-surgery groups between the preoperative and postoperative status

Medications	Preoperative use	Postoperative use	P value*	Discontinued/ Started
Surgery group				
β-Blocker, n (%)	44 (81.4)	8 (14.8)	<0.001	37 (68.5)/1 (1.9)
PG analogue, n (%)	51 (94.4)	9 (16.7)	<0.001	42 (77.8)/0 (0)
CAI, n (%)	47 (87.0)	12 (22.2)	<0.001	37 (68.5)/2 (3.7)
α-Agonists, n (%)	42 (77.8)	1 (1.9)	<0.001	42 (77.8)/1 (1.9)
ROCK inhibitor, n (%)	30 (55.6)	3 (5.6)	<0.001	29 (53.7)/2 (3.7)
Non-surgery group				
β-Blocker, n (%)	35 (64.8)	28 (51.8)	0.065	9 (16.7)/2 (3.7)
PG analogue, n (%)	39 (72.2)	30 (55.6)	0.023	11 (20.4)/2 (3.7)
CAI, n (%)	37 (68.5)	30 (55.6)	0.065	9 (16.7)/2 (3.7)
α-Agonists, n (%)	27 (50.0)	21 (38.9)	0.146	9 (16.7)/3 (5.6)
ROCK inhibitor, n (%)	16 (29.6)	14 (25.9)	0.727	4 (7.4)/2 (3.7)

\*McNemar's test was used to compare the frequencies of medication use between surgery and non-surgery groups and between preoperative and postoperative status. CAI, carbonic anhydrase inhibitors; PG, prostaglandin; ROCK, Rho-associated coiled-coil-containing protein kinase.

Table 4 shows the results of univariate and multivariate models investigating putative factors for the preoperative FAZ area in all eyes ( $n = 108$ ) using the mixed model. Only CCT ( $p = 0.002$ ), HFA 24-2 ( $p = 0.008$ ), foveal sensitivity ( $p < 0.001$ ), the central-4-point mean measurement ( $p < 0.001$ ) and prostaglandin (PG) analogue use ( $p = 0.025$ ) were significantly associated with FAZ area in the univariate models. Neither baseline age ( $p = 0.254$ ) nor IOP ( $p = 0.496$ ) were related to FAZ area. We separately examined foveal sensitivity and central-4-point sensitivity in two different multivariable models, adjusted for age, HFA 24-2, CCT and PG analogue use, because there was a statistically significant correlation between them ( $r = 0.794$ ,  $p < 0.001$ ); the result showed multicollinearity, CCT, foveal sensitivity and central-4-point sensitivity correlated significantly with the preoperative FAZ area after adjusting for these factors.

Table 5 shows the results from the univariate and multivariate models investigating putative factors, change in the FAZ area and related factors in all eyes ( $n = 108$ ) using the mixed model. CCT ( $p = 0.004$ ), preoperative foveal sensitivity ( $p < 0.001$ ), preoperative FAZ area ( $p < 0.001$ ), change in IOP ( $p < 0.001$ ) and glaucoma surgery (glaucoma surgery alone and glaucoma surgery combined with cataract surgery;  $p = 0.001$  and  $p < 0.001$ , respectively) were significantly associated with change in the FAZ area in the univariate models. We separately examined change in IOP and glaucoma surgery in two different multivariable models. In multivariate analysis, foveal sensitivity, preoperative FAZ area, change in IOP and glaucoma surgery were significantly correlated with change in the FAZ area (all  $p < 0.05$ ).

### DISCUSSION

Following IOP-lowering surgery, we demonstrated that the FAZ area was significantly smaller and perifoveal microcirculation was enhanced. In contrast, it did not change in the fellow eye during the follow-up period. Moreover, the preoperative FAZ area significantly correlated with preoperative foveal sensitivity, and change in the FAZ area significantly correlated with both preoperative foveal sensitivity and change in IOP after adjusting for age.

Recent studies have reported that FAZ area is related to central visual-function status in patients with glaucoma.<sup>9 10 27 28</sup> Kwon *et al* reported an enlarged FAZ area in the perifoveal region,



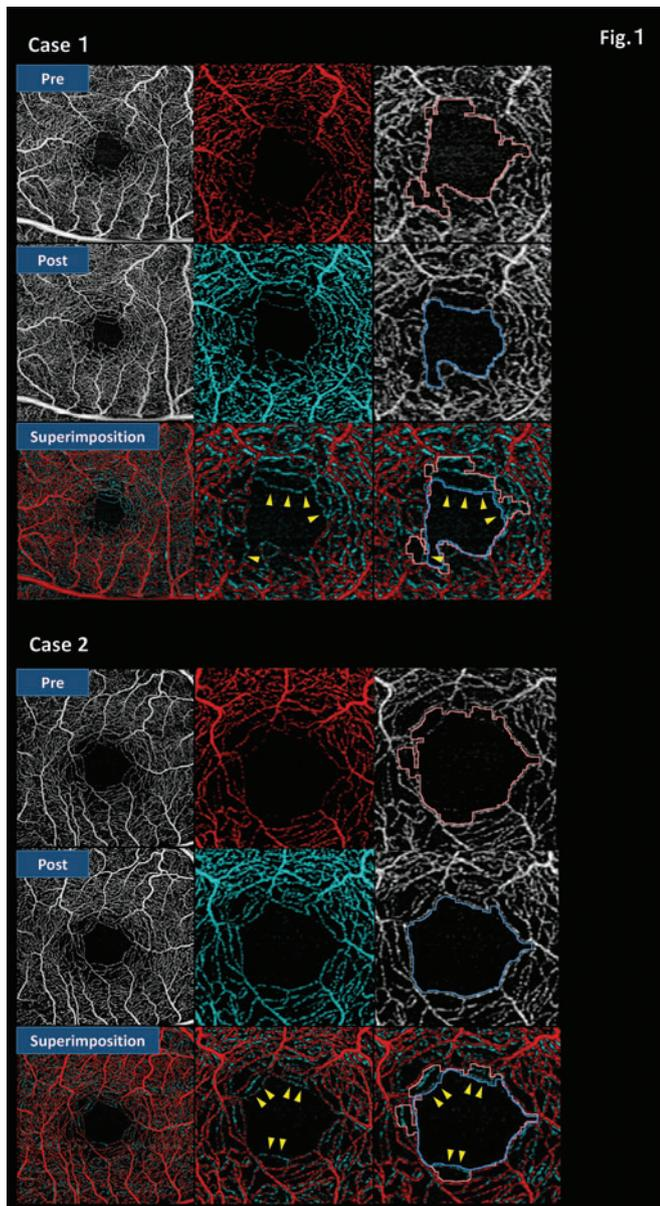

**Figure 1** Representative cases from the surgery group of preoperative, postoperative and superimposition OCTA images. The preoperative OCTA images are shown in the first row. (upper right) Magnified view and extracted red-coloured FAZ boundary using the KSM program. The postoperative OCTA images are shown in the second row. (middle right) Magnified view and extracted pink-coloured FAZ boundary using the KSM program. The superimposition OCTA images are shown in the third row. These images comprise the comparison between the preoperative and postoperative OCTA images. (bottom centre) Inner plexus microvasculature could be confirmed in postoperative images (yellow arrow) even though this plexus microvasculature was not observable on the preoperative OCTA images. (bottom right) Superimposed images after extracting the FAZ boundary using an automated macro language. The postoperative FAZ area (blue-coloured extracted) was significantly smaller than the preoperative FAZ area (pink-coloured extracted). FAZ, foveal avascular zone; KSM, Kanno-Saitama Macro; OCTA, optical coherence tomography angiography.

which was spatially correlated with central VF loss in patients with glaucoma.<sup>27</sup> They subsequently demonstrated that the FAZ area has significant diagnostic value in discriminating glaucomatous eyes with central VF defects from normal eyes.<sup>10</sup> However,

**Table 3** FAZ area in the surgery group and non-surgery group between the preoperative and postoperative status

FAZ area (mm <sup>2</sup> )	Preoperative	Postoperative	P value**
Surgery group	0.485±0.193	0.446±0.174	<0.001
Non-surgery group	0.398±0.119	0.396±0.110	0.469
P value*	<0.001	0.019	

\* and \*\*, paired t-test was used for both analysis.

FAZ, foveal avascular zone.

another study reported that subjectively measured FAZ area did not differ between normal controls and patients with glaucoma.<sup>9</sup> We measured FAZ area objectively using an automated program<sup>24</sup> and confirmed an inverse association between FAZ area and degree of preoperative foveal sensitivity, suggesting that FAZ area enlargement in patients with POAG is associated with central VF loss.

We demonstrated that perifoveal microcirculation was enhanced after glaucoma surgery. Possibly because they were below the detection threshold, some inner capillary blood vessels not observed on the preoperative OCTA images were seen postoperatively as shown in figure 1. The FAZ border comprises a single-layered capillary arcade that lies within the ganglion cell layer,<sup>29</sup> and retinal ganglion cells (RGCs) depend on regional capillary networks to meet their high metabolic requirements. Moreover, deriving its oxygen supply from multiple retinal capillary plexuses,<sup>30 31</sup> the macula is one of the most metabolically active human tissues. Thus, we speculate that the observed enhancement of the microvasculature could lead to a reversibility of macula RGC function after glaucoma surgery and IOP reduction.

We found that glaucoma surgery with IOP reduction improved perifoveal microcirculation and the corresponding FAZ area up to 3 months postoperatively. Conversely, Ch'ng *et al* reported an increase in the mean size of the FAZ area followed by a gradual reduction and return to the baseline sizes after 1 year.<sup>19</sup> They speculated that surgical inflammation contributed to the enlargement of the FAZ in the immediate postoperative phase. We excluded poor-quality scans that were possibly due to surgical inflammation. Moreover, the repeatability of the intra-OCTA device was high, whereas reproducibility among other devices has been shown to be unfavourable.<sup>32</sup> This discrepancy may be attributed to a difference in instruments (RTVue vs PLEX Elite), OCT type (SD-OCT in RTVue vs SS-OCTA in PLEX Elite), algorithm (split-spectrum amplitude decorrelation angiography in RTVue<sup>6</sup> vs optical micro-angiography in PLEXelite<sup>33</sup>) and glaucoma severity (−10.1 dB of MD in Ch'ng *et al*<sup>19</sup> and −17.4 dB of MD in this study).

It is noteworthy that changes in the FAZ area before and after surgery correlated independently with both the preoperative FAZ area and preoperative foveal sensitivity. To our knowledge, correlation between changes in OCTA-derived FAZ area and a functional index has not been previously reported. Lesk *et al* suggested that improved blood flow in response to therapy might be a good prognostic sign in glaucoma.<sup>34</sup> A recent study showed that photopic negative response amplitude increased after IOP reduction in eyes with glaucoma.<sup>35</sup> Another electrophysiological study reported reversal of RGC dysfunction with surgical IOP reduction.<sup>36</sup> Further, recent cross-sectional and longitudinal studies have shown that macular vessel density correlated more strongly with visual function than OCT-derived inner macular thickness.<sup>25 37 38</sup> Our results support the hypothesis of RGC-function reversibility with IOP reduction,<sup>36</sup> and we speculate that



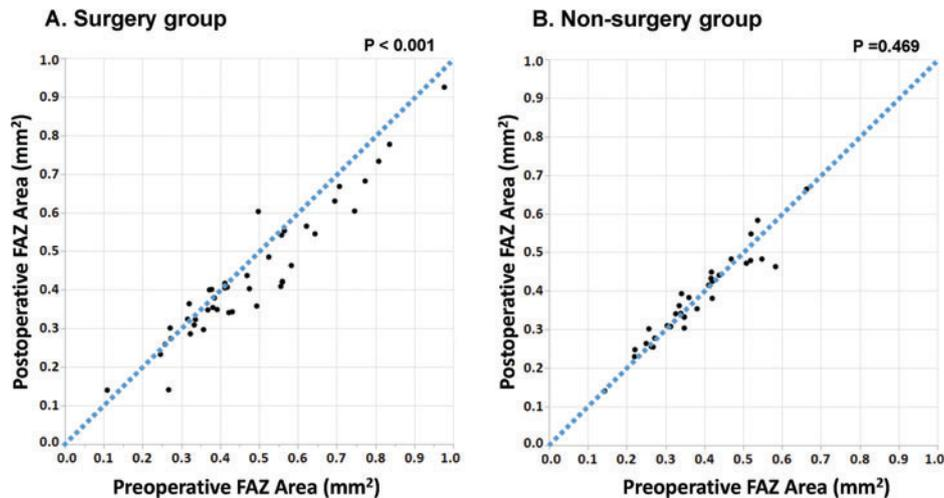

**Figure 2** Scatter plots showing the comparison between the preoperative and postoperative FAZ area in the surgery group and the non-surgery group, respectively. FAZ, foveal avascular zone.



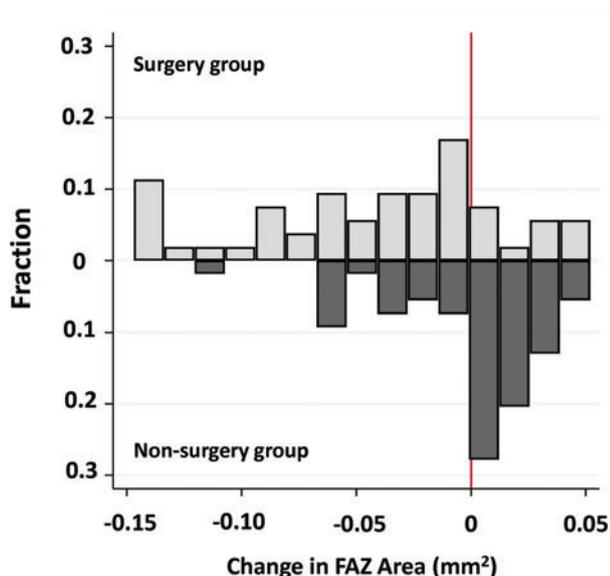

**Figure 3** Distribution of change in the FAZ area in the surgery group and the non-surgery group. FAZ, foveal avascular zone.



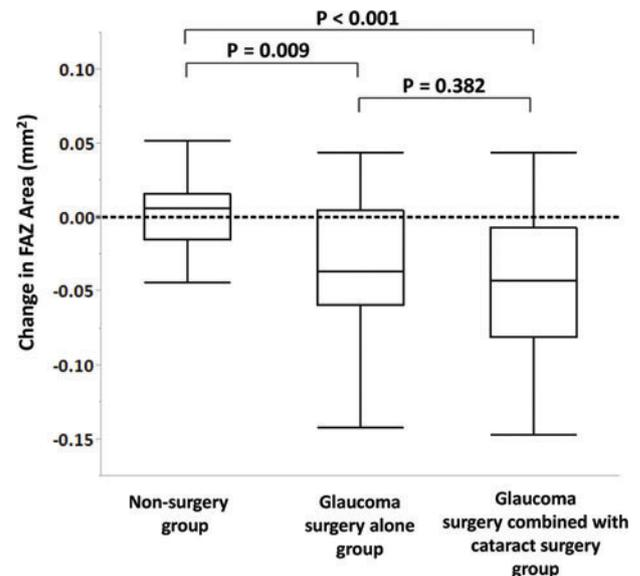

**Figure 4** Box plots showing the comparison of the change in the FAZ area among non-surgery, glaucoma surgery–alone and glaucoma surgery combined with cataract surgery groups. FAZ, foveal avascular zone.

OCTA-derived FAZ metrics have a role as biomarkers for RGC activity and visual function.

Unexpectedly, CCT was significantly associated with preoperative FAZ area. Although CCT may be a true independent risk factor for progression due to the relationship between scleral thickness and structural properties of the posterior globe,<sup>39</sup> how corneal properties are related to susceptibility to glaucomatous damage remains unclear. Corneal properties, including a thin CCT, might have a greater risk of progression despite apparently well-controlled IOP.<sup>39</sup> Asian populations, including the Japanese population, have higher prevalence of normal-tension glaucoma (NTG),<sup>40</sup> and CCT was found to be associated with the MD of VF defects in patients with NTG.<sup>41</sup> Therefore, enlargement of the FAZ area may be partially related to corneal thickness, scleral thickness and structural properties of the posterior globe, as well as glaucoma progression. Further study is needed to clarify these associations.

In this study, various eye drops were discontinued after surgery. In addition, eye drops administered to the non-operative eye

could have also affected the ocular haemodynamics in the surgical eye (table 2). It is known that topical ocular hypotensive medications can influence blood flow.<sup>42–43</sup> We observed that the FAZ area improved in many of the operated eyes despite discontinuation of eye drops after surgery, and the effects of topical medications on the FAZ area were less significant than other factors such as central visual sensitivity or CCT (table 3).

This study had several limitations. First, the follow-up period was only 3 months. It is possible that reversal of the FAZ would not persist if the IOP remained well controlled after this time. Second, all participants were Asian (ie, Japanese). Previous studies have revealed different foveal pit morphologies across ethnicities. The FAZ area correlated significantly with foveal pit morphology<sup>44</sup>; therefore, its utility may not be generalisable. Third, combined cataract surgery may influence quantitative measurements on OCTA imaging. Yu *et al* reported that lens opacities significantly influenced retinal blood flow measurements on SS-OCTA.<sup>45</sup> In this study, more than half of the patients

**Table 4** Association between the preoperative FAZ area and ocular variables: univariate and multivariable analyses (n=108 eyes)

Variables	Preoperative FAZ area, mm <sup>2</sup>					
	Univariate model		Multivariate model 1		Multivariate model 2	
	Coefficients (95% CI)	P value	Coefficients (95% CI)	P value	Coefficients (95% CI)	P value
Age (years) per 10 years	0.020 (−0.014 to 0.053)	0.254	−0.006 (−0.038 to 0.026)	0.751	−0.003 (−0.036 to 0.03)	0.860
Sex (male/female)	0.058 (−0.017 to 0.133)	0.129				
CCT (μm) per 100 μm	<b>−0.152 (−0.25 to −0.054)</b>	<b>0.002*</b>	<b>−0.113 (−0.214 to −0.013)</b>	<b>0.036**</b>	<b>−0.12 (−0.22 to −0.019)</b>	<b>0.019**</b>
Axial length (mm) per 1 mm	0.033 (−0.194 to 0.259)	0.777				
Preoperative IOP (mmHg) per 10 mmHg	0.013 (−0.024 to 0.049)	0.496				
HFA 24-2 MD (dB) per 10 dB	−0.040 (−0.069 to −0.01)	0.008	−0.006 (−0.039 to 0.026)	0.701	0.015 (−0.029 to 0.058)	0.512
Foveal Sensitivity (1/Lambert) per 1000 unit	<b>−0.032 (−0.047 to −0.017)</b>	<b>&lt;0.001*</b>	<b>−0.022 (−0.039 to −0.005)</b>	<b>0.012**</b>		
Central-4point mean sensitivity (1/Lambert) per 1000 unit	<b>−0.057 (−0.085 to −0.029)</b>	<b>&lt;0.001*</b>			<b>−0.057 (−0.101 to −0.012)</b>	<b>0.013**</b>
Topical glaucoma medications (yes/no)						
β-Blocker	0.049 (−0.017 to 0.115)	0.144				
PG analogue	<b>0.084 (0.011 to 0.158)</b>	<b>0.025*</b>	0.039 (−0.04 to 0.118)	0.337	0.019 (−0.057 to 0.096)	0.619
CAI	0.041 (−0.024 to 0.107)	0.218				
α-Agonists	0.011 (−0.051 to 0.073)	0.729				
ROCK inhibitor	0.024 (−0.036 to 0.084)	0.436				

\*p&lt;0.10, univariate analysis.

\*\*p&lt;0.05, multivariate analysis.

CAI, carbonic anhydrase inhibitors; CCT, central corneal thickness; FAZ, foveal avascular zone; HFA, Humphrey field analyser; IOP, intraocular pressure; MD, mean deviation; PG, prostaglandin; ROCK, Rho-associated coiled-coil-containing protein kinase.

**Table 5** Association between change in the FAZ area and ocular variables: univariate and multivariable analyses (n=108 eyes)

Variables	Change in the FAZ area, mm <sup>2</sup>					
	Univariate model		Multivariate model 1		Multivariate model 2	
	Coefficients (95% CI)	P value	Coefficients (95% CI)	P value	Coefficients (95% CI)	P value
Age (years) per 10 years	−0.002 (−0.010 to 0.007)	0.667	0.006 (−0.026 to 0.038)	0.154	−0.005 (−0.013 to 0.003)	0.244
Gender (male/female)	0.000 (−0.019 to 0.020)	0.855				
CCT (μm) per 100 μm	<b>0.043 (0.015 to 0.071)</b>	<b>0.004*</b>	0.113 (−0.013 to 0.214)	0.103	−0.021 (−0.005 to 0.047)	0.108
Axial length (mm) per 1 mm	−0.002 (−0.008 to 0.004)	0.523				
Foveal sensitivity (1/Lambert) per 1000 units	<b>−0.011 (0.015 to −0.007)</b>	<b>&lt;0.001*</b>	<b>−0.022 (−0.039 to −0.005)</b>	<b>0.010**</b>	<b>−0.005 (−0.010 to −0.001)</b>	<b>0.018**</b>
Preoperative FAZ area (mm <sup>2</sup> ) per mm <sup>2</sup>	<b>−0.158 (−0.207 to −0.109)</b>	<b>&lt;0.001*</b>	<b>−0.111 (−0.166 to −0.055)</b>	<b>&lt;0.001**</b>	<b>−0.137 (−0.192 to −0.083)</b>	<b>&lt;0.001**</b>
Change in IOP (mmHg) per 10 mmHg	<b>−0.017 (−0.026 to −0.007)</b>	<b>0.001*</b>			<b>−0.010 (−0.019 to −0.002)</b>	<b>0.013**</b>
Surgery						
Glaucoma surgery alone (yes/no)	<b>−0.033 (−0.052 to −0.014)</b>	<b>0.001*</b>	<b>−0.022 (−0.039 to −0.004)</b>	<b>0.016**</b>		
Glaucoma surgery combined with cataract surgery (yes/no)	<b>−0.046 (−0.063 to −0.029)</b>	<b>&lt;0.001*</b>	<b>−0.031 (−0.047 to −0.014)</b>	<b>&lt;0.001**</b>		

\*p&lt;0.10, univariate analysis.

\*\*p&lt;0.05, multivariate analysis.

IOP, intraocular pressure; CCT, central corneal thickness; FAZ, foveal avascular zone; OCTA, optical coherence tomography angiography; PG, prostaglandin.

(57%) underwent glaucoma surgery combined with cataract surgery. Thus, improved image quality due to cataract extraction may have affected the decreased FAZ area that was observed postoperatively. We found that both glaucoma surgery alone and glaucoma surgery combined with cataract surgery were correlated with change in the FAZ area (table 5). Additionally, change in image signal strength was not correlated with change in the FAZ area. Thus, although several factors are implicated in the change in the FAZ area, this study showed that change in the FAZ area was significantly correlated with glaucoma surgery and the change in IOP. Fourth, we measured the FAZ area using an

automated programme. Recent reports have found perfect intrascan variability, but good inter-session variability, of FAZ measurements in healthy and glaucomatous eyes using automated programs.<sup>24 27</sup> Thus, we excluded poor-quality scans and images with low signal strength. Last, there was a difference in the preoperative and postoperative medical regimen in eyes that underwent surgery that may have influenced macula blood flow and OCT-derived FAZ area. IOP-lowering medications administered to the contralateral eye also could have affected the operated eye. Further study is needed to understand better the effect of topical medications on macular haemodynamics.

In conclusion, we showed that FAZ area is decreased and perifoveal microcirculation is enhanced with IOP-lowering surgery in patients with open-angle glaucoma. Further, it is shown that change in the FAZ area was significantly correlated with foveal sensitivity, preoperative FAZ area, change in IOP and glaucoma surgery. Longitudinal studies are warranted to elucidate further the relationship between visual function and alterations in OCTA-derived FAZ metrics.

**Contributors** Design and conduct of the study: TS, YY and KS. Data collection: TS, JK, YY, IM, HI (Hirokazu Ishii), HI (Hisashi Ibuki). Analysis and interpretation of data: TS, JK, RNW and KS. Writing: TS. Critical revision: TS, RNW and KS. Approval of the manuscript: TS, JK, RNW, IM, YY, HI (Hirokazu Ishii), HI (Hisashi Ibuki) and KS.

**Funding** This study was supported in part by the Japan Society for the Promotion of Science grant (KAKENHI grant number 19K09976), Saitama Medical University (01E107) and the National Eye Institute (R01 EY029058).

**Competing interests** None declared.

**Provenance and peer review** Not commissioned; externally peer reviewed.

**Data availability statement** Data are available upon reasonable request.

**Open access** This is an open access article distributed in accordance with the Creative Commons Attribution Non Commercial (CC BY-NC 4.0) license, which permits others to distribute, remix, adapt, build upon this work non-commercially, and license their derivative works on different terms, provided the original work is properly cited, appropriate credit is given, any changes made indicated, and the use is non-commercial. See: <http://creativecommons.org/licenses/by-nc/4.0/>.

#### ORCID iDs

Takuhei Shoji <http://orcid.org/0000-0002-5464-2573>

Robert N Weinreb <http://orcid.org/0000-0001-9553-3202>

Kei Shinoda <http://orcid.org/0000-0002-1543-9345>

#### REFERENCES

- Weinreb RN, Khaw PT. Primary open-angle glaucoma. *Lancet* 2004;363:1711–20.
- Flammer J, Orgul S, Costa VP, et al. The impact of ocular blood flow in glaucoma. *Prog Retin Eye Res* 2002;21:359–93.
- Takase N, Nozaki M, Kato A, et al. Enlargement of foveal avascular zone in diabetic eyes evaluated by en face optical coherence tomography angiography. *Retina* 2015;35:2377–83.
- Rao HL, Pradhan ZS, Weinreb RN, et al. Regional comparisons of optical coherence tomography angiography vessel density in primary open-angle glaucoma. *Am J Ophthalmol* 2016;171:75–83.
- Kashani AH, Lee SY, Moshfeghi A, et al. Optical coherence tomography angiography of retinal venous occlusion. *Retina* 2015;35:2323–31.
- Jia Y, Tan O, Tokayer J, et al. Split-spectrum amplitude-decorrelation angiography with optical coherence tomography. *Opt Express* 2012;20:4710–25.
- Tang FY, Ng DS, Lam A, et al. Determinants of quantitative optical coherence tomography angiography metrics in patients with diabetes. *Sci Rep* 2017;7:2575.
- Koullis N, Kim AY, Chu Z, et al. Quantitative microvascular analysis of retinal venous occlusions by spectral domain optical coherence tomography angiography. *PLoS One* 2017;12:e0176404.
- Choi J, Kwon J, Shin JW, et al. Quantitative optical coherence tomography angiography of macular vascular structure and foveal avascular zone in glaucoma. *PLoS One* 2017;12:e0184948.
- Kwon J, Choi J, Shin JW, et al. Glaucoma diagnostic capabilities of foveal avascular zone parameters using optical coherence tomography angiography according to visual field defect location. *J Glaucoma* 2017;26:1120–9.
- Bowd C, Weinreb RN, Williams JM, et al. The retinal nerve fiber layer thickness in ocular hypertensive, normal, and glaucomatous eyes with optical coherence tomography. *Arch Ophthalmol* 2000;118:22–6.
- Caprioli J, de Leon JM, Azarod P, et al. Trabeculectomy can improve long-term visual function in glaucoma. *Ophthalmology* 2016;123:117–28.
- Lee EJ, Kim TW. Lamina cribrosa reversal after trabeculectomy and the rate of progressive retinal nerve fiber layer thinning. *Ophthalmology* 2015;122:2234–42.
- Pederson JE, Herschler J. Reversal of glaucomatous cupping in adults. *Arch Ophthalmol* 1982;100:426–31.
- Lee EJ, Kim TW, Weinreb RN. Reversal of lamina cribrosa displacement and thickness after trabeculectomy in glaucoma. *Ophthalmology* 2012;119:1359–66.
- Berisha F, Schmetterer K, Vass C, et al. Effect of trabeculectomy on ocular blood flow. *Br J Ophthalmol* 2005;89:185–8.
- Zeboulon P, Leveque PM, Brasnu E, et al. Effect of surgical intraocular pressure lowering on peripapillary and macular vessel density in glaucoma patients: an optical coherence tomography angiography study. *J Glaucoma* 2017;26:466–72.
- In JH, Lee SY, Cho SH, et al. Peripapillary vessel density reversal after trabeculectomy in glaucoma. *J Ophthalmol* 2018;2018:8909714.
- Ch'ng TW, Gillmann K, Hoskens K, et al. Effect of surgical intraocular pressure lowering on retinal structures - nerve fibre layer, foveal avascular zone, peripapillary and macular vessel density: 1 year results. *Eye* 2019;
- Bengtsson B, Heijl A. False-negative responses in glaucoma perimetry: indicators of patient performance or test reliability? *Invest Ophthalmol Vis Sci* 2000;41:2201–4.
- Hood DC, Kardon RH. A framework for comparing structural and functional measures of glaucomatous damage. *Prog Retin Eye Res* 2007;26:688–710.
- Anderson D, Patella. VM. *Automated static perimetry second ed.* Mosby, 1999.
- Shoji T, Yoshikawa Y, Kanno J, et al. Reproducibility of macular vessel density calculations via imaging with two different swept-source optical coherence tomography angiography systems. *Transl Vis Sci Technol* 2018;7:31.
- Ishii H, Shoji T, Yoshikawa Y, et al. Automated measurement of the foveal avascular zone in swept-source optical coherence tomography angiography images. *Transl Vis Sci Technol* 2019;8:28.
- Shoji T, Zangwill LM, Akagi T, et al. Progressive macula vessel density loss in primary open-angle glaucoma: a longitudinal study. *Am J Ophthalmol* 2017;182:107–17.
- Moghimi S, Hosseini H, Riddle J, et al. Measurement of optic disc size and rim area with spectral-domain OCT and scanning laser ophthalmoscopy. *Invest Ophthalmol Vis Sci* 2012;53:4519–30.
- Kwon J, Choi J, Shin JW, et al. Alterations of the foveal avascular zone measured by optical coherence tomography angiography in glaucoma patients with central visual field defects. *Invest Ophthalmol Vis Sci* 2017;58:1637–45.
- Kwon J, Choi J, Shin JW, et al. An optical coherence tomography angiography study of the relationship between foveal avascular zone size and retinal vessel density. *Invest Ophthalmol Vis Sci* 2018;59:4143–53.
- Browning DJ. *Retinal vein occlusions: evidence-based management.* Springer Science & Business Media, 2012.
- Yu DY, Cringle SJ, Balaratnasingam C, et al. Retinal ganglion cells: energetics, compartmentation, axonal transport, cytoskeletons and vulnerability. *Prog Retin Eye Res* 2013;36:217–46.
- Yu DY, Yu PK, Cringle SJ, et al. Functional and morphological characteristics of the retinal and choroidal vasculature. *Prog Retin Eye Res* 2014;40:53–93.
- Lei J, Pei C, Wen C, et al. Repeatability and reproducibility of quantification of superficial peri-papillary capillaries by four different optical coherence tomography angiography devices. *Sci Rep* 2018;8:17866.
- Bojikian KD, Chen CL, Wen JC, et al. Optic disc perfusion in primary open angle and normal tension glaucoma eyes using optical coherence tomography-based microangiography. *PLoS One* 2016;11:e0154691.
- Lesk MR, Hafez AS, Descovich D. Relationship between central corneal thickness and changes of optic nerve head topography and blood flow after intraocular pressure reduction in open-angle glaucoma and ocular hypertension. *Arch Ophthalmol* 2006;124:1568–72.
- Niyadurupola N, Luu CD, Nguyen DQ, et al. Intraocular pressure lowering is associated with an increase in the photopic negative response (PhNR) amplitude in glaucoma and ocular hypertensive eyes. *Invest Ophthalmol Vis Sci* 2013;54:1913–19.
- Sehi M, Grewal DS, Goodkin ML, et al. Reversal of retinal ganglion cell dysfunction after surgical reduction of intraocular pressure. *Ophthalmology* 2010;117:2329–36.
- Penteado RC, Zangwill LM, Daga FB, et al. Optical coherence tomography angiography macular vascular density measurements and the central 10-2 visual field in glaucoma. *J Glaucoma* 2018;27:481–9.
- Moghimi S, Zangwill LM, Penteado RC, et al. Macular and optic nerve head vessel density and progressive retinal nerve fiber layer loss in glaucoma. *Ophthalmology* 2018;125:1720–8.
- Susanna BN, Ogata NG, Jammal AA, et al. Corneal biomechanics and visual field progression in eyes with seemingly well-controlled intraocular pressure. *Ophthalmology* 2019;126:1640–6.
- Iwase A, Suzuki Y, Araie M, et al. The prevalence of primary open-angle glaucoma in Japanese: the tajimi study. *Ophthalmology* 2004;111:1641–8.
- Lin W, Aoyama Y, Kawase K, et al. Relationship between central corneal thickness and visual field defect in open-angle glaucoma. *Jpn J Ophthalmol* 2009;53:477–81.
- Liu CJ, Ko YC, Cheng CY, et al. Effect of latanoprost 0.005% and brimonidine tartrate 0.2% on pulsatile ocular blood flow in normal tension glaucoma. *Br J Ophthalmol* 2002;86:1236–9.
- Chihara E, Dimitrova G, Chihara T. Increase in the OCT angiographic peripapillary vessel density by ROCK inhibitor ripasudil instillation: a comparison with brimonidine. *Graefes Arch Clin Exp Ophthalmol* 2018;256:1257–64.
- Wagner-Schuman M, Dubis AM, Nordgren RN, et al. Race- and sex-related differences in retinal thickness and foveal pit morphology. *Invest Ophthalmol Vis Sci* 2011;52:625–34.
- Yu S, Frueh BE, Steinmair D, et al. Cataract significantly influences quantitative measurements on swept-source optical coherence tomography angiography imaging. *PLoS One* 2018;13:e0204501.