Case Report

Reexpansion Pulmonary Edema following Laparoscopy-Assisted Distal Gastrectomy for a Patient with Early Gastric Cancer: A Case Report

Kazuhito Yajima,¹ Tatsuo Kanda,¹ Ryo Tanaka,¹ Yu Sato,¹ Takashi Ishikawa,¹ Shin-ichi Kosugi,¹ Tadayuki Honda,² and Katsuyoshi Hatakeyama¹

¹ Division of Digestive and General Surgery, Niigata University Graduate School of Medical and Dental Sciences, 1-757 Asahimachi-dori, Niigata 951-8510, Japan

² Advanced Disaster Medical and Emergency Critical Care Center, Niigata University Medical and Dental Hospital, 1-754 Asahimachi-dori, Niigata 951-8520, Japan

Correspondence should be addressed to Kazuhito Yajima, yajikazu@nifty.com

Received 11 October 2012; Accepted 4 November 2012

Academic Editors: G. Rallis, M. Rangarajan, and C. Schmitz

Copyright © 2012 Kazuhito Yajima et al. This is an open access article distributed under the Creative Commons Attribution License, which permits unrestricted use, distribution, and reproduction in any medium, provided the original work is properly cited.

We report here a case of reexpansion pulmonary edema following laparoscopy-assisted distal gastrectomy (LADG) for early gastric cancer. A 57-year-old Japanese woman with no preoperative comorbidity was diagnosed with early gastric cancer. The patient underwent LADG using the pneumoperitoneum method. During surgery, the patient was unintentionally subjected to single-lung ventilation for approximately 247 minutes due to intratracheal tube dislocation. One hour after surgery, she developed severe dyspnea and produced a large amount of pink frothy sputum. Chest radiography results showed diffuse ground-glass attenuation and alveolar consolidation in both lungs without cardiomegaly. A diagnosis of pulmonary edema was made, and the patient was immediately intubated and received ventilatory support with high positive end-expiratory pressure. The patient gradually recovered and was weaned from the ventilatory support on the third postoperative day. This case shows that single-lung ventilation may be a risk factor for reexpansion pulmonary edema during laparoscopic surgery with pneumoperitoneum.

1. Introduction

Due to advances in instruments and surgical techniques, laparoscopic surgery has been widely used in recent years for the treatment of early gastric cancer [1]. The many advantages of laparoscopic gastrectomy, including reduced surgical invasiveness, less postoperative pain, better cosmetic outcomes, and faster recovery after surgery, are well documented [2, 3]. Although surgical stress and tissue damage are minimized by laparoscopic techniques, laparoscopic surgery is associated with the risk of serious adverse events that are laparoscopic specific. These complications are mainly a result of prolonged pneumoperitoneum with concomitant high intraabdominal pressure. Reexpansion pulmonary edema (RPE) is a potentially life-threatening complication. Morbidity is caused by the rapid reexpansion of collapsed lungs, a process associated with the treatment of pleural effusion, pneumothorax, and single-lung ventilation. We herein report a case of reexpansion pulmonary edema following laparoscopy-assisted distal gastrectomy (LADG) associated with unintended single-lung ventilation.

2. Case Report

A 57-year-old Japanese woman (body height: 146 cm; body weight: 54.3 kg; body mass index: 25.3 kg/m²) was diagnosed with early adenocarcinoma of the middle third of the stomach. She had no history of smoking, lung disease, or heart disease. Preoperative laboratory data were normal. Respiratory function tests showed that her vital capacity was 2160 mL, and forced expiratory volume in one second

was 1640 mL. Chest radiography did not reveal any notable findings. Blood gas analysis (BGA) was not performed preoperatively.

Upper gastrointestinal endoscopy revealed a depressedtype tumor in the greater curvature of the middle third of the stomach. The tumor was classified as a moderately to poorly differentiated adenocarcinoma by biopsy. Endoscopically, the tumor invasion was evaluated as not reaching the submucosa, but the tumor had a concomitant peptic ulcer scar (Figure 1). Accordingly, distal gastrectomy using a laparoscopic approach was recommended for this early gastric cancer (cT1N0M0, stage IA).

The LADG procedure in the present case was carried out as follows: the patient was positioned in the supine position with the legs apart and head-up tilt. A pneumoperitoneum was created using carbon dioxide via a Veress needle, and the maximum pneumoperitoneum pressure was set at 10 mmHg. Distal gastrectomy was completed with laparoscopic manipulations through five trocars, and a D1 lymphadenectomy with dissection of stations 8a, 9, and 11p [4] was also performed. The resected stomach was removed from a 5 cm minilaparotomy placed in the upper middle abdomen, and a gastrojejunostomy was made extracorporeally using the Roux-en-Y procedure. Intraoperative findings are shown in Figure 2. The total operative time and the duration of pneumoperitoneum were 309 minutes and 214 minutes, respectively. The blood loss was less than 10 mL.

General anesthesia was induced using propofol (1% Diprivan injection, AstraZeneca Co., Osaka, Japan) and rocuronium bromide (Eslax Intravenous, MSD K.K., Tokyo, Japan). Remifentanil hydrochloride (Ultiva, Janssen Pharmaceutical K.K., Tokyo, Japan) was also administered. An epidural anesthesia using ropivacaine hydrochloride hydrate (Anapeine injection, AstraZeneca Co., Osaka, Japan) was also administered. The intratracheal tube (7.0 mm ID) was inserted transorally and placed 21 cm from the incisors and inflated with 4 mL of cuff air. Upon noticing a decrease in the monitored SpO₂ levels, the intratracheal tube was pulled back 1 cm under bronchofiberscopic observation 247 minutes after the start of anesthesia. The results of BGA during anesthesia and the postoperative course are shown in Table 1.

The total time under anesthesia was 409 minutes. The total administered fluid intake was 2560 mL, and urine output during surgery was 330 mL. Blood pressure and heart rate remained stable throughout the surgery. Figure 3(a) shows the chest radiograph that was taken in the operating room just after surgery was completed.

The patient was extubated in the operating room and returned to the surgical ward as her respiratory condition was regarded as acceptable. One hour after surgery, the patient complained of dyspnea and rapidly developed respiratory failure: pulse oximetry revealed that the blood oxygen saturation decreased to 85% despite the use of an oxygen mask (10 L/min). Arterial BGA indicated the following results: pH 7.237, pO₂ 56.2 mmHg, and pCO₂ 63.9 mmHg. A large amount of pink frothy sputum was discharged from the airway and nasogastric tube. A chest radiograph demonstrated progression of diffuse ground glass

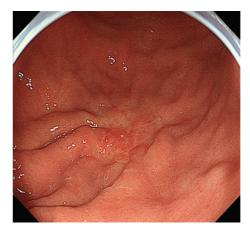

FIGURE 1: Gastrointestinal endoscopy revealed a depressed-type tumor in the greater curvature of the middle third of the stomach. Biopsy specimens showed a moderately to poorly differentiated adenocarcinoma of the stomach.

attenuation and the appearance of alveolar consolidation (Figure 3(b)). On the basis of these findings, a diagnosis of pulmonary edema was made.

The patient was immediately intubated and received ventilatory support using the Puritan Bennett 840 Ventilator System (Covidien, Tokyo, Japan), set on the synchronized intermittent mandatory ventilation plus pressure support (PS) mode, with a tidal volume of 450 mL, frequency of 20 breaths/minutes, positive end-expiratory pressure (PEEP) of 10 mmHg, PS of 8 mmHg, and FiO₂ of 100%, in the intensive care unit. A dose of 500 mg of methylprednisolone sodium succinate (Solu-Medrol, Pfizer Japan, Tokyo, Japan) was administered by intravenous bolus, and sivelestat sodium hydrate (Elaspol, Ono Pharmaceutical Co., Ltd, Osaka, Japan), a selective inhibitor of neutrophil elastase, was also administered (0.23 mg/kg/hr) for three days. Fiber optic bronchoscopy revealed that the frothy secretions originated from both lungs.

The patient's respiratory condition improved gradually, and she was extubated on the third postoperative day (POD) (Figure 3(c)). Thereafter, the patient recovered uneventfully. She started a diet on the fifth POD and was discharged on the 15th POD.

3. Discussion

We have described a 57-year-old woman who developed severe bilateral pulmonary edema following LADG for early gastric cancer. To characterize this rare but life-threatening disease, we searched the PUBMED and Japana Centra Revuo Medicina (Vor.5) databases using the keywords "laparoscopy" and "pulmonary edema." As of October 2011, there were only nine case reports including reference lists describing pulmonary edema following laparoscopic surgery. The nine published cases and the current case are summarized in Table 2 [5–12]. Four cases were from Japan [5, 6, 9, 10], three from South Korea [7, 11, 12], and the remaining two from the United States [8].

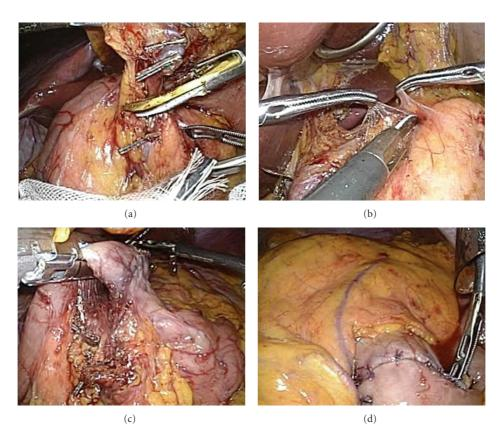

FIGURE 2: Intraabdominal findings from the laparoscopy-assisted distal gastrectomy with lymphadenectomy. (a) Dissection of the infrapyloric lymph nodes (station 6) from the pancreatic head: the right gastroepiploic vessels were exposed and divided. (b) Dissection of lymph node stations 7, 8a, 9, and 11p: suprapancreatic lymph nodes and lymph nodes around the celiac axis were dissected along the common hepatic artery and the splenic artery. (c) Transection of the duodenum: the duodenum was cut 1 cm distal to the pylorus using an endoscopic stapling device (Endo GIA, Duet TRS, Covidien, Tokyo, Japan). (d) Anastomosis: a Roux-en Y gastrojejunostomy was made. The jejunal limb was pulled up through the retrocolic route.

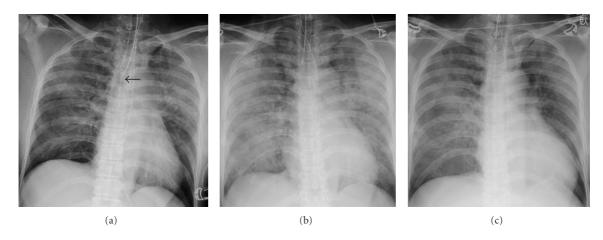

FIGURE 3: (a) A postoperative chest radiograph taken in the operating room showed bilateral diffuse ground glass attenuation. The central shadow was not widened: the cardiopulmonary rate was 48%. The tip of the intratracheal tube was located near the tracheal bifurcation (black arrow). (b) A chest radiograph demonstrated progression of the diffuse ground glass attenuation and appearance of alveolar consolidation. The photograph was taken in the intensive care unit 2 hours after surgery. (c) A chest radiograph revealed significant resolution of pulmonary abnormalities 3 days after the operation.

Case Reports in Surgery

	Start of anesthesia	During surgery*	Bedroom	Reintubation	1 POD	3 POD	7 POD
Respirator mode	SIMV	SIMV		† SIMV (VC) + PS	† SIMV (VC) + PS	[†] Spont/PEEP + PS	
Tidal volume	400 mL	400 mL		450 mL	450 mL	450 mL	
Frequency	20 times	20 times	None	20 times	20 times	20 times	None
PS	0 mmHg	0 mmHg		10 mmHg	12 mmHg	10 mmHg	
PEEP	0 mmHg	0 mmHg		10 mmHg	10 mmHg	5 mmHg	
BGA							
FiO ₂	0.4	0.5	10 L mask	1.0	0.65	0.4	Room air
рН	7.414	7.384	7.237	7.328	7.338	7.397	7.420
$pO_2 (mmHg)$	178.5	86.2	56.2	158.6	137.6	74.4	88.2
<i>p</i> CO ₂ (mmHg)	41.6	41.4	63.9	39.4	48.5	53.4	42.3
B.E. (mmol/L)	1.3	0.8	-2.4	-2.0	-0.9	6.4	1.0

TABLE 1: Perioperative ventilatory support information and arterial blood gas analysis results.

SIMV: synchronized intermittent mandatory ventilation; VC: volume control; PS: pressure support; Spont: spontaneous respiration; PEEP: positive endexpiratory pressure; BE: base excess; POD: postoperative day; BGA: blood gas analysis; *During surgery: 229 minutes after the initiation of surgery. [†]Puritan Bennett 840 Ventilator System.

Of the 10 cases with pulmonary edema following laparoscopic surgery (Table 2), five patients were men and five were women with a median age of 44.5 years (range: 23–73 years). Three patients had preoperative comorbidity: however, only one patient had preoperative cardiopulmonary comorbidities (Case 7). Three patients had a malignant disease, which included cecal cancer, prostate cancer, and gastric cancer. In three patients, pulmonary edema was associated with accidental single-lung ventilation during surgery. The median operative time was 166 minutes (range: 50–330 minutes), and median infusion during the surgery was 2225 mL (range: 1750–8000 mL). The pulmonary edema was unilateral in five patients and bilateral in five patients.

Common causes of pulmonary edema include heart failure with left ventricular dysfunction, fluid overload, and renal failure. Morrisroe et al. [8] reported two cases of pulmonary edema following laparoscopic living-donor nephrectomy. The infusion volumes during surgery for these two nephrectomy cases were 7700 mL in 5 hours and 8000 mL in 5.5 hours, respectively. The authors presumed that the infusion overload may have been the main cause of the postoperative pulmonary edema. Patient position during an operation is also an important issue to consider when determining the association between volume overload and perioperative pulmonary edema. Several reports suggested that a steep Trendelenburg position could be one of the risks for perioperative pulmonary edema [5, 11–13]. Stoelting [13] reported a case of severe pulmonary edema following total pelvic exenteration in a 30-year-old woman with alveolar rhabdomyosarcoma of the pelvis. Stoelting [13] presumed that the steep Trendelenburg position was a possible cause: the steep position led to further elevation of the high central venous pressure thereby provoking the development of pulmonary edema.

In the present case, the chest radiograph taken at the end of the operation did not show cardiomegaly, and the infused volume for this patient (2560 mL lactated Ringer's solution in 5 hours) did not appear to be an overload. Moreover, the patient was positioned with a head-up tilt during the laparoscopic surgery. Cardiac failure or fluid overload was unlikely to account for perioperative pulmonary edema in the present case.

RPE is a particular form of pulmonary edema. In general, RPE is well known as a complication associated with treatment for pleural effusion and pneumothorax [14]. The reported incidence rate of RPE following spontaneous pneumothorax ranges from 0.9% to 14% [15, 16]. The clinical presentations of RPE are rapid onset of dyspnea and/or tachypnea. Pink frothy sputum is one of the important signs used to make a clinical diagnosis. Mahfood et al. [17] reviewed 47 cases of RPE reported between 1958 and 1987. Based on their study, 64% of the patients developed RPE within one hour of lung reexpansion, and the remainder developed it within 24 hours. Interestingly, RPE could occur not only in the collapsed lung but also in the contralateral lung or in both lungs. It is noteworthy that the study indicated that middle-aged women were more likely to be affected by RPE: the cohort was composed of 9 men and 38 women with an average age of 42 years.

RPE associated with surgery can occur after singlelung ventilation, although the exact pathophysiology is still unknown. Many cases of RPE following single-lung ventilation occurred in patients undergoing thoracoscopic surgery, which requires intentional single-lung ventilation [18-21]. Hong et al. [7] reported a case of RPE that occurred in a patient with a body mass index of 38.6 kg/m^2 who underwent laparoscopic gastric banding. In that case, single-lung ventilation accidentally occurred during surgery and continued for approximately 50 minutes. Cephalad movement of the carina during laparoscopic surgery was confirmed to cause this and may have been associated with high insufflation pressure [22]. In the present case, the results of BGA worsened with time during surgery after initiation of pneumoperitoneum. Moreover, a chest radiograph indicated that the top of the intubation tube was positioned just above the tracheal bifurcation even though the tube

ase	Year [Ref.]	Age Sex	Case Year [Ref.] Age Sex Comorbidity	Disease	Laparoscopic procedure	Position	Single-lung ventilation Operation time Infusion Urinary output	Operation tim	e Infusion L	Jrinary output	Pulmonary edema
	1995 [5]* 32 y F	32 y F	None	Sterility	Diagnostic laparotomy	Trendelenburg	Present	80 min	2000 mL	ND	Unilateral
	2000 [6]	31 y F	Obesity, pregnancy	Cushing's synd.	Adrenalectomy	Lateral	None	150 min	$2150\mathrm{mL}$	$1100\mathrm{mL}$	Unilateral
	2005 [7]	23 y F	Obesity	Obesity	Bariatric surgery	ND	Present	140 min	$2400\mathrm{mL}$	120 mL	Unilateral
	2007 [8]	32 y M	None	Donor	Nephrectomy	Lateral	None	$300\mathrm{min}$	$7700 \mathrm{mL}$	$1550\mathrm{mL}$	Unilateral
	2007 [8]	44 y M	None	Donor	Nephrectomy	Lateral	None	330 min	$8000\mathrm{mL}$	2750 mL	Unilateral
	$2010[9]^{*}$	45 y M	None	Cecal cancer	Ileocecal resection	ND	None	182 min	$3460\mathrm{mL}$	$1330\mathrm{mL}$	Bilateral
	$2010 [10]^{*}$	* 73 y M	HT, DM, angina	Cholecystitis	Cholecystectomy	ND	None	128 min	$2150\mathrm{mL}$	$290\mathrm{mL}$	Bilateral
	2010 [11]	25 y F	None	Ectopic pregnancy	ND	Trendelenburg	None	50 min	$1750\mathrm{mL}$	ND	Bilateral
	2010 [12]	63 y M	None	Prostate cancer	Prostatectomy	Trendelenburg	None	256 min	$2500\mathrm{mL}$	800 mL	Bilateral
0	2011^{\dagger}	57 y F	None	Gastric cancer	Distal gastrectomy	Head-up tilt	Present	309 min	$2150\mathrm{mL}$	$290 \mathrm{mL}$	Bilateral

ment of the office of the offi	aparoscopic surger y.
	-
- II or man	GIIIMOIIO
਼ਪੁ	4
od anno	eneilla
T. T. T. Donouted man of unlinear adam	TABLE 2. REPUTED CASES OF PULITORIALY

Case Reports in Surgery

was relocated during surgery. These findings suggested that unintended single-lung ventilation, which might be caused by upward-migration of the diaphragm associated with pneumoperitoneum, triggered RPE in the present case.

Carbon dioxide (CO_2) is generally used for pneumoperitoneum because it is quickly absorbed from the peritoneal cavity into the circulation. However, the absorbed CO2 might induce hemodynamic, pulmonary, renal, splanchnic, and endocrine pathophysiological changes [23]. Pulmonary complications of laparoscopic surgery with CO2 pneumoperitoneum are represented by hypercapnia, hypoxemia, acidosis, barotrauma, pulmonary edema, atelectasis, gas embolism, and pneumothorax. Karapolat et al. [24] demonstrated histologically that CO₂ pneumoperitoneum caused oxidative stress injury to lung tissue including intraalveolar hemorrhage, congestion, and leukocyte infiltration in a rodent model. However, at present there is no clinical evidence indicating that CO₂ pneumoperitoneum is a risk for pulmonary edema. The clinical significance of hypercapnia associated with pneumoperitoneum is more important, because an increasing number of cancer surgeries are being performed using a laparoscopic approach, a process that requires prolonged pneumoperitoneum and has an increased risk for hypercapnia.

The treatment for pulmonary edema is supplementary oxygen and ventilatory support with a high PEEP. The use of steroids, diuretics, and bronchodilators is also beneficial. As rapid reexpansion of a collapsed lung or a sudden increase in the negative intrapleural pressure can lead to fluid transudation across the capillaries and alveolar membranes, inhibitors of neutrophil elastase may serve as a rational treatment for patients with RPE. Trachiotis et al. [25] recommended that the lateral decubitus position was beneficial because it facilitated the recovery of insulted lungs from reduced perfusion and interstitial edema. Differential lung ventilation was recently advocated as a useful treatment for RPE [26]. Tung et al. [27] reported a case of severe RPE that developed bilaterally, in which they successfully cured the patient using extracorporeal membrane oxygenation. The reported mortality rate for RPE is very high. Mahfood et al. [17] reported that 11 of 47 patients with RPE died: the mortality rate is estimated as higher than 20%. It is likely that the early introduction of ventilatory support with high PEEP and the timely use of steroids and a neutrophil elastase inhibitor were beneficial for the complete recovery of the patient in the present case.

In conclusion, we have described a case of RPE following an uneventful LADG for early gastric cancer. Single-lung ventilation may be a risk factor for RPE during laparoscopic surgery with pneumoperitoneum. Surgeons and anesthesiologists involved in laparoscopic surgery should be aware of the risk for this life-threatening disease.

Conflict of Interests

K. Yajima and other coauthors have no conflict of interests.

References

- S. Nomura and M. Kaminishi, "Surgical treatment of early gastric cancer," *Digestive Surgery*, vol. 24, no. 2, pp. 96–100, 2007.
- [2] K. Shehzad, K. Mohiuddin, S. Nizami et al., "Current status of minimal access surgery for gastric cancer," *Surgical Oncology*, vol. 16, no. 2, pp. 85–98, 2007.
- [3] S. Kitano, N. Shiraishi, I. Uyama et al., "A multicenter study on oncologic outcome of laparoscopic gastrectomy for early cancer in Japan," *Annals of Surgery*, vol. 245, no. 1, pp. 68–72, 2007.
- [4] Japanese Gastric Cancer Association, "Japanese classification of gastric carcinoma—2nd English Edition," *Gastric Cancer*, vol. 1, pp. 10–24, 1998.
- [5] K. Koshiba, F. Suzuki, F. Asato, and F. Goto, "Unilateral pulmonary edema following accidental endobronchial intubation," *Journal of Clinical Anesthesia*, vol. 19, pp. 1201–1202, 1995.
- [6] Y. M. Nakashima, Y. Itonaga, H. Inoue, and S. Takahashi, "Pulmonary edema after laparoscopic adrenalectomy in a pregnant patient with Cushing's syndrome," *Journal of Anesthesia*, vol. 14, no. 3, pp. 157–159, 2000.
- [7] S. J. Hong, J. Y. Lee, J. H. Choi, H. J. Lee, and C. H. Choi, "Pulmonary edema following laparoscopic bariatric surgery," *Obesity Surgery*, vol. 15, no. 8, pp. 1202–1206, 2005.
- [8] S. N. Morrisroe, R. T. Wall, and A. D. Lu, "Unilateral pulmonary edema after laparoscopic donor nephrectomy: report of two cases," *Journal of Endourology*, vol. 21, no. 7, pp. 760–762, 2007.
- [9] T. Yamada, K. Kito, M. Kawamura, H. Ohata, and S. Ota, "Acute pulmonary edema after extubation," *Journal of Clinical Anesthesia*, vol. 34, pp. 603–604, 2010.
- [10] R. Takabayashi, O. Tajiri, H. Ito, and Y. Yago, "A case of pulmonary edema due to excessive hypertension following extubation," *Japanese Journal of Anesthesiology*, vol. 59, no. 12, pp. 1487–1489, 2010.
- [11] J. H. Shim, W. J. Shin, and S. H. Lee, "Bilateral upper lobe pulmonary edema during gynecologic laparoscopic surgery in the Trendelenberg position," *Korean Journal of Anesthesiology*, vol. 59, pp. S163–S166, 2010.
- [12] J. Y. Hong, Y. J. Oh, K. H. Rha, W. S. Park, Y. S. Kim, and H. K. Kil, "Pulmonary edema after da Vinci-assisted laparoscopic radical prostatectomy: a case report," *Journal of Clinical Anesthesia*, vol. 22, no. 5, pp. 370–372, 2010.
- [13] R. K. Stoelting, "Acute pulmonary edema during anesthesia and operation in a healthy young patient," *Anesthesiology*, vol. 33, no. 3, pp. 366–369, 1970.
- [14] S. M. Neustein, "Reexpansion pulmonary edema," *Journal of Cardiothoracic and Vascular Anesthesia*, vol. 21, no. 6, pp. 887–891, 2007.
- [15] J. Rozenman, A. Yellin, D. A. Simansky, and R. J. Shiner, "Re-expansion pulmonary oedema following spontaneous pneumothorax," *Respiratory Medicine*, vol. 90, no. 4, pp. 235– 238, 1996.
- [16] Y. Matsuura, T. Nomimura, H. Murakami, T. Matsushima, M. Kakehashi, and H. Kajihara, "Clinical analysis of reexpansion pulmonary edema," *Chest*, vol. 100, no. 6, pp. 1562–1566, 1991.
- [17] S. Mahfood, W. R. Hix, B. L. Aaron, P. Blaes, and D. C. Watson, "Reexpansion pulmonary edema," *Annals of Thoracic Surgery*, vol. 45, no. 3, pp. 340–345, 1988.
- [18] A. P. C. Yim and H. P. Liu, "Complications and failures of video-assisted thoracic surgery: experience from two centers

in Asia," Annals of Thoracic Surgery, vol. 61, no. 2, pp. 538–541, 1996.

- [19] W. R. Smythe, N. D. Bridges, J. W. Gaynor, S. Nicolson, B. J. Clark, and T. L. Spray, "Reexpansion pulmonary edema after VATS successfully treated with continuous positive airway pressure," *Annals of Thoracic Surgery*, vol. 70, no. 2, pp. 669– 671, 2000.
- [20] N. Barbetakis, G. Samanidis, D. Paliouras, and C. Tsilikas, "Re-expansion pulmonary edema following video-assisted thoracic surgery for recurrent malignant pleural effusion," *Interactive Cardiovascular and Thoracic Surgery*, vol. 7, no. 3, pp. 532–534, 2008.
- [21] C. Y. Chang, M. H. Hung, H. C. Chang et al., "Delayed onset of contralateral pulmonary edema following reexpansion pulmonary edema of a collapsed lung after video-assisted thoracoscopic surgery," *Acta Anaesthesiologica Taiwanica*, vol. 47, no. 2, pp. 87–91, 2009.
- [22] N. Morimura, K. Inoue, and T. Miwa, "Chest roentgenogram demonstrates cephalad movement of the carina during laparoscopic cholecystectomy," *Anesthesiology*, vol. 81, no. 5, pp. 1301–1302, 1994.
- [23] C. N. Gutt, T. Oniu, A. Mehrabi et al., "Circulatory and respiratory complications of carbon dioxide insufflation," *Digestive Surgery*, vol. 21, no. 2, pp. 95–105, 2004.
- [24] S. Karapolat, S. Gezer, U. Yildirim et al., "Prevention of pulmonary complications of pneumoperitoneum in rats," *Journal of Cardiothoracic Surgery*, vol. 6, no. 1, article 4, 2011.
- [25] G. D. Trachiotis, L. A. Vricella, B. L. Aaron, and W. R. Hix, "Reexpansion pulmonary edema: updated in 1997," *Annals of Thoracic Surgery*, vol. 63, no. 4, pp. 1206–1207, 1997.
- [26] S. R. Cho, S. L. Jeong, and S. K. Mun, "New treatment method for reexpansion pulmonary edema: differential lung ventilation," *Annals of Thoracic Surgery*, vol. 80, no. 5, pp. 1933–1934, 2005.
- [27] Y. W. Tung, F. Lin, M. S. Yang, C. W. Wu, and K. S. Cheung, "Bilateral developing reexpansion pulmonary edema treated with extracorporeal membrane oxygenation," *Annals* of *Thoracic Surgery*, vol. 89, no. 4, pp. 1268–1271, 2010.