Check for updates

OPEN ACCESS

EDITED BY Gönül Tanır, Dr Sami Ulus Child Health and Diseases Training and Research Hospital, Turkey

REVIEWED BY

Mohammad Bagher Rahmati, Hormozgan University of Medical Sciences, Iran Martin Brizuela, Hospital Velez Sarsfield, Argentina

*CORRESPONDENCE Heda Melinda Nataprawira heda_1155@yahoo.com

SPECIALTY SECTION

This article was submitted to Pediatric Infectious Diseases, a section of the journal Frontiers in Pediatrics

RECEIVED 27 May 2022 ACCEPTED 20 September 2022 PUBLISHED 28 October 2022

CITATION

Risan NA, Febrianda RD and Nataprawira HM (2022) Case Report: Congenital disseminated tuberculosis neonate born to tuberculosis-COVID-19 mother. Front. Pediatr. 10:941570.

doi: 10.3389/fped.2022.941570

COPYRIGHT

© 2022 Risan, Febrianda and Nataprawira. This is an open-access article distributed under the terms of the Creative Commons Attribution License (CC BY). The use, distribution or reproduction in other forums is permitted, provided the original author(s) and the copyright owner(s) are credited and that the original publication in this journal is cited, in accordance with accepted academic practice. No use, distribution or reproduction is permitted which does not comply with these terms.

Case Report: Congenital disseminated tuberculosis neonate born to tuberculosis-COVID-19 mother

Nelly Amalia Risan, Rilda Dwi Febrianda and Heda Melinda Nataprawira*

Department of Child Health, Faculty of Medicine Universitas Padjadjaran Dr. Hasan Sadikin General Hospital, Bandung, West Java, Indonesia

We report a case of a 26-day-old male neonate with high suggestive of congenital disseminated tuberculosis (TB) [tuberculous meningitis (TBM), pulmonary TB, and ocular TB] at term, low birth weight born cesarean section from a confirmed COVID-19 and pulmonary TB mother who hospitalized in the isolation room and never seen her son for three weeks. The baby had a fever for two weeks after birth and a history of seizures. A nasopharyngeal swab for RT-PCR SARS-CoV-2 yielded a negative result. He was initially diagnosed as having a sepsis-like syndrome and then hospitalized. Chest x-ray revealed bilateral infiltrate, cerebrospinal fluid analysis (CSF) showed clear, cell count was 9 with dominant mononuclear cell, and gastric lavages did not yield acid-fast bacilli. X-pert MTB/RIF from gastric lavage specimen detected Mycobacterium tuberculosis rifampicin sensitive. Anti-tuberculosis drugs for TBM were started. Abdominal sonography identified multiple hypoechoic nodules in the liver and spleen. Neuroimaging studies did not identify hydrocephalus, meningeal enhancement, infarct, or tuberculoma. A Video-EEG examination showed electrical seizure after initiation of phenobarbital. Video-EEG evaluation showed no epileptiform discharge. Upon follow-up, he showed slightly delayed motor development, pan-uveitis, retinal detachment, and cataracts. We assumed that ocular TB resulted from a paradoxical reaction following TB treatment. Retinal detachment was improved and lens replacement was done.

KEYWORDS

tuberculosis, COVID-19, meningitis, disseminated, congenital

Introduction

The COVID-19 pandemic has had a major impact on healthcare delivery worldwide. The risks to the fetus due to COVID-19 during pregnancy are not fully known, and coinfection with pulmonary tuberculosis can further complicate the situation (1). The actual incidence of congenital TB has rarely been reported (2). It has a significant mortality rate of up to 50% (3, 4). *Mycobacterium tuberculosis* can spread beyond the pulmonary into the systemic circulation, causing the dissemination of infection involving the gastrointestinal tract, spleen, kidney, adrenals, bone marrow, and meninges (3, 5). The sepsis-like syndrome can be present if there is widespread dissemination (5). Disseminated TB is an important cause of morbidity and mortality in developing countries, especially among children under five years (5). Early identification and management are essential to prevent ongoing disease transmission (5). The diagnosis of congenital TB is challenging due to the non-specific presentation in infants, hence it is necessary to monitor pregnant women with TB during this pandemic with early detection of TB in newborns to prevent further and more severe TB (2–4, 6).

During the pandemic, TB and COVID-19 tests can be carried out simultaneously because of the same clinical features of both diseases, simultaneous exposure to both diseases, and the presence of risk factors for a poor outcome for both diseases (7).

Case presentation

A 26-day-old male neonate was brought with complaints of recurrent fever and a history of seizures since two weeks old. He was born at term, 2,400 gr, *via* cesarean section to a confirmed COVID-19 and TB mother. A nasopharyngeal swab for RT-PCR SARS CoV-2 of the baby was negative. He was discharged in good condition from the hospital on the 3rd day and was separated from his mother for 3 weeks. He was never given TB prophylaxis after birth.

At the presentation, he was alert and feverish. No abnormal respiratory findings nor seizures, but tachycardia was identified. An abdominal examination revealed liver and spleen enlargement. The laboratory findings showed decreased platelet counts, an elevated liver function test, and an increase in total bilirubin and c-reactive protein. The HIV serology result was non-reactive, while the viral load was not investigated. A chest x-ray revealed bilateral pneumonia (Figure 1) and an abdominal radiograph concluded a liver enlargement. He was initially diagnosed with late-onset neonatal sepsis and was given a course of empiric antibiotics. The patient had previously received phenobarbital 20 mg/kg body weight at the previous hospital and was immediately referred to our hospital. The drug was discontinued when the seizures stopped without an EEG examination. On the 3rd day of hospitalization, he had tonic posturing, suggestive of meningitis. We did a lumbar puncture and the CSF was clear with increased cell count (9 cells/HPF, mononuclear cells dominant). An X-pert MTB/RIF from gastric lavage detected rifampicin-sensitive Mycobacterium tuberculosis. He has been diagnosed with TBM and decided to start a TB drug regimen. However, we could not give rifampicin and isoniazid due to the increase in ALT and direct bilirubin level, so he was given levofloxacin and ethambutol. The patient did not show any sign of a seizure. However, the video-EEG result showed an

electrical seizure (Figure 2). A brain MRI did not show any abnormalities or signs of meningitis.

After starting the TB regimen, his condition slowly improved. The fever was down and there were no clinical seizures. Abdominal sonography showed multiple hypoechoic nodules that were suggestive of liver and splenic TB. He was then diagnosed with suspected congenital disseminated TB. During hospitalization, his liver function improved. Rifampicin and isoniazid were introduced and were well tolerated. After 30 days of hospitalization, evaluation using the EEG showed no epileptiform discharge, and phenobarbital was discontinued. On day 33, he was discharged in good condition.

At three months old, he showed poor neurodevelopmental progress with gross motor delay and poor visual acuity test results (i.e., not following light). We referred the patient for a complete ophthalmology examination which revealed panuveitis complicated with cataracts, and exudative retinal detachment of the left eye (Figure 3). He was given acetate, levofloxacin, prednisolone and homatropine hydrobromide eye drops. He also underwent lens replacements for cataracts and the retinal detachment was resolved.

At six months, a follow-up MRI was normal. Brain Evoked Response Audiometry (BERA) was also normal. Amiel-Tison's neurological assessment showed mild abnormal motoric development with slight spasticity. He still takes the TB regimen regularly and we continue the therapy for 12 months.

His mother had a cough symptom since the 6th month of pregnancy but was not evaluated for TB. A cesarean section was planned because of breech presentation. Three days before the cesarean section, she had a low-grade fever, and the PCR result prior to the cesarean delivery was positive. Because the mother's chest x-ray after the delivery showed an infiltrate that was suggestive of TB, further evaluation for TB was done. The AFB sputum smear result was positive, so she was started on a TB regimen. Unfortunately, this was not accompanied by a TB investigation for the baby. The baby was discharged without TB prophylaxis. The placenta was not examined in the previous hospital. A further contact TB investigation result from her family was negative.

Discussion

Pregnant women are at increased risk of developing TB, and this is associated with poor outcomes including premature birth, intrauterine growth retardation, and low birth weight. COVID-19 and tuberculosis co-infection in pregnancy is rare (1, 8). In the general population, one study from China reveals the TB prevalence among COVID-19 patients ranged between 0.47 to 4.47% %. TB status might play a role in the development of

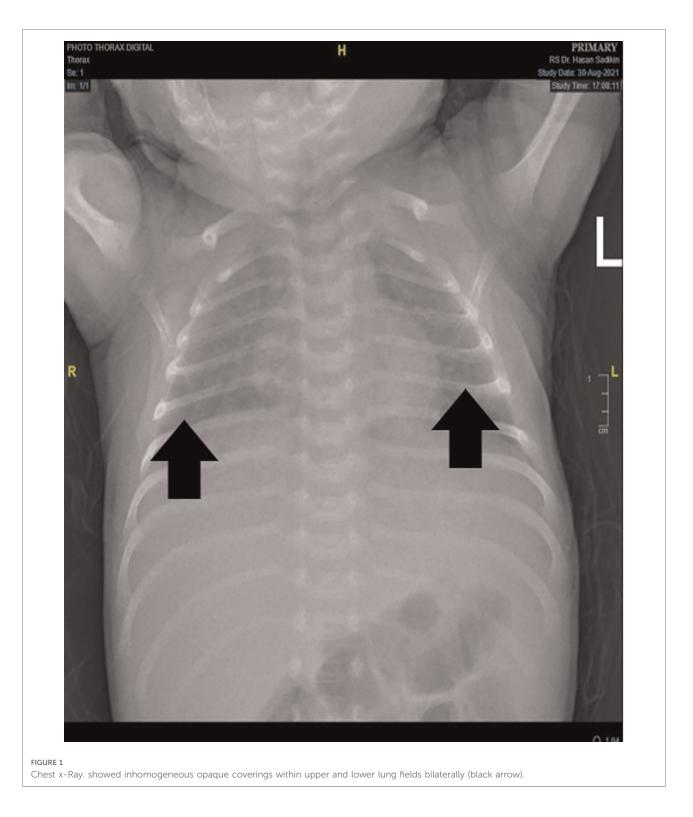

COVID-19 infection, exacerbation of the course of the disease, and vice-versa (9).

Here, we described the outcome of an infant with congenital disseminated TB born from a mother with COVID-19 and TB co-infection. Immune suppression caused by the SARS-CoV-2

virus may result in certain difficulties in the diagnosis and treatment of tuberculosis. Furthermore, long-term lymphopenia, hyperinflammation, lung tissue injury, and imbalance in CD4+ T cell subsets associated with COVID-19 could propagate M. tuberculosis infection and disease

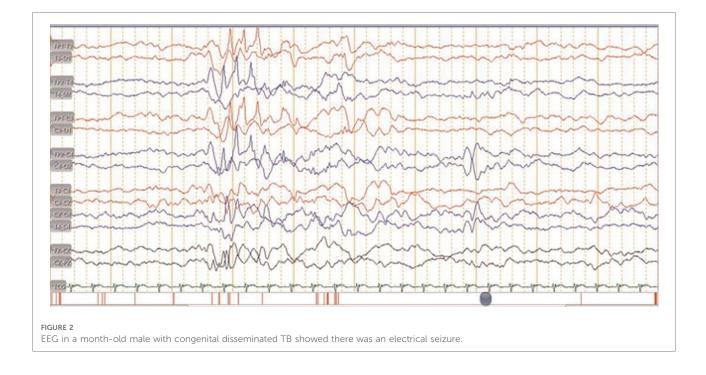

progression (10). The nasopharyngeal swab for RT-PCR SARS CoV-2 of the baby was negative, which likely indicated that no vertical transmission occurred (11). Congenital TB is a fatal disease that must be diagnosed as early as possible to avoid devastating outcomes (2-4). In a newborn child, the clinical presentation of the disease is non-specific, which often delays the diagnosis (6, 12). The transmission is most commonly from hematogenous spread via the umbilical vein, infected amniotic fluid aspiration, or ingestion of infected secretions (6, 12). The primary complex in the liver, along with caseating granuloma, is the definitive lesion of congenital tuberculosis (2-4). Unfortunately, we cannot prove this case was congenital in origin as we did not perform the liver biopsy and placental histopathology examination to find caseating tubercles for diagnosing congenital TB. The suspicion of TB in pregnant mothers is necessary for diagnosing TB in neonates and must be considered in countries where TB incidence is high (13). The most common symptoms attributed to congenital TB are fever (70%), hepatic and/or splenic enlargement (67%), and lethargy with periods of irritability (40%), as identified in our case (3, 5).

Cantwell modified the criteria diagnosis of congenital TB; it requires (a) *Mycobacterium tuberculosis* lesion and (b) 1 of the following secondary findings: (1) Primary hepatic complex (caseating granuloma) on biopsy, (2) lesions from any source (i.e., pulmonary, hepatic, and skin) in the first weeks after birth, (3) exclusion of postnatal transmission through a thorough investigation of contacts, or (4) TB infection of the maternal genital tract and/or placenta (3, 14). Congenital TB, in this case, has not been established because the histopathological examination of the placenta was not performed. However, we excluded post-natal transmission by thorough investigation through history taking and AFB sputum smear. In this case, we assumed he had TB congenitally transmitted, and the patient had developed symptoms of TB since the age of 2 weeks before contact with his mother. The age at the beginning of congenital TB is not uniform. Infants with congenital TB may be asymptomatic at birth, but symptoms can occur within days to weeks after birth. This is due to the different immune statuses of each newborn and the onset of disease may be slower in some children (15). The symptoms of congenital TB mainly occur until 3 months after birth, at an average age of 28 days with the longest duration between birth and the onset of symptoms being 154 days (15). He had severe manifestations of congenital disseminated tuberculosis (i.e., TBM, pulmonary TB, and ocular TB).

Active TB in pregnancy is associated with adverse maternal and fetal outcomes. Early diagnosis of TB is important to prevent significant maternal and perinatal complications. Newborns from mothers with pulmonary TB must be given tuberculosis preventive treatment (TPT) and should be separated until both have been evaluated (14, 16).. Unfortunately, the patient did not receive TPT from the previous hospital.

Congenital TB could develop into meningitis TB with seizures as its primary symptoms; therefore we should consider the possibility of meningitis TB (12, 14). Neonatal seizures, if prolonged and untreated, can cause permanent damage due to decreased oxygen flow and excessive brain cell

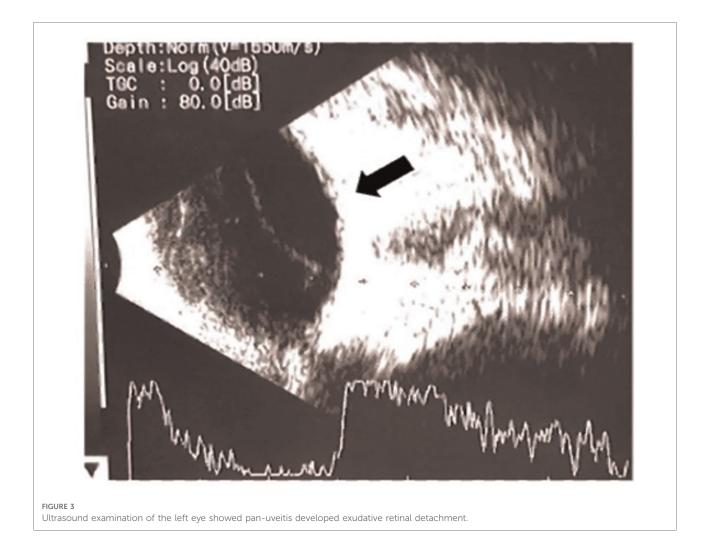

activity. Subtle or electrical seizures are common in neonates, described as subtle because the symptoms are frequently overlooked (17). Electrographic or electrical seizures, namely EEG electrical seizure activity without apparent clinical manifestation, are more common after the initiation of an antiepileptic drug such as phenobarbital (17).

The anti-epileptic drug can suppress the clinical manifestation of seizure but not the EEG ictal discharge (17). An electrographic seizure could be a sign of poor prognosis (17). We suspected that ocular TB in this patient was due to a paradoxical reaction following TB treatment. In the beginning, the patient's eyes were found to be normal but during monitoring, there were complications in the patient's eyes (i.e., pan-uveitis, cataracts, and retinal detachment). A paradoxical reaction in patients with TBM is characterized by the worsening of pre-existing tuberculous lesions or the appearance of new tuberculous lesions in patients whose clinical symptoms initially improved and had been on antituberculosis treatment for at least 10 days (18). This case illustrates the important obstacles in managing a newborn

with TB. A placenta examination was not performed, resulting in the delay of diagnosis, and not giving TPT may worsen the patient's outcome. A bone marrow puncture (BMP) was not performed due to decreasing platelet count of <50.000/mm³. This case showed up on monitoring, and various complications were discovered. Therefore, this is an important issue that must be considered to improve the diagnosis and treatment that can reduce morbidity and mortality in TBM.

Our limitation is that we do not know whether TB in this patient is of congenital origin or not because there is no confirmation data from placental histopathology.

Conclusions

In this case, we described a baby from a COVID-19 and TBpositive mother with severe congenital TB. It is necessary to monitor pregnant women with TB during this pandemic and early detection of TB in newborns to prevent further and more severe TB. It is important to follow up with TB patients to ensure that a paradoxical reaction does not occur as it did with this patient. Despite the severity of congenital TB, prompt and rigorous treatment of seizures and the management of eye complications had good outcomes in this case.

Data availability statement

The original contributions presented in the study are included in the article/Supplementary Material, further inquiries can be directed to the corresponding author/s.

Ethics statement

Ethical review and approval were not required for the study on human participants in accordance with the local legislation and institutional requirements. Written informed consent to participate in this study was provided by the parents.

Author contributions

HMN: conceptualized and designed the study and was involved in first drafting the manuscript, and critical revision; NAR, RDF: was involved in drafting the manuscript and

References

1. Modi P, Khanna R, Reddy N, Patankar A, Patel S, Nair G, et al. COVID-19 and tuberculosis co-infection in pregnancy - A case series and review. *J Mother Child.* (2021) 25:127–34. doi: 10.34763/jmotherandchild.20212502.d-21-00002

2. Yeh J-J, Lin S-C, Lin W-C. Congenital tuberculosis in a neonate: a case report and literature review. *Front Pediatr.* (2019) 7:1-6. doi: 10.3389/fped.2019.00001

3. Varimo T, Nieminen T, Aronniemi J, Kekomäki S, Teivaanmäki T, Metsäranta M. A case of congenital tuberculosis with a favorable outcome in a full term neonate. *Clin Case Rep.* (2020) 8:1802–5. doi: 10.1002/ccr3.2988

4. Saramba MI, Zhao D. A perspective of the diagnosis and management of congenital tuberculosis. J Pathog. (2016) 2016:1–8. doi: 10.1155/2016/8623825

5. Khan FY. Review of literature on disseminated tuberculosis with emphasis on the focused diagnostic workup. *J Family Community Med.* (2019) 26:83–91. doi: 10.4103/jfcm.JFCM_106_18

6. Kumari N, Khatri A. Congenital tuberculosis: a review article. Int J Contemp Pediatr. (2019) 6:2750. doi: 10.18203/2349-3291.ijcp20194770

7. World Health Organization. Tuberculosis and COVID-19: Considerations for tuberculosis care (2020). Available from: https://www.who.int/docs/default-source/ documents/tuberculosis/infonote-tb-covid-19.pdf (Accessed April 28, 2022).

8. Nguyen Y, McNabb KC, Farley JE, Warren N. Examining family planning and adverse pregnancy outcomes for women with active tuberculosis disease: a systematic review. *BMJ Open*. (2022) 12:1–10. doi: 10.1136/ bmjopen-2021-054833

9. Visca D, Ong CWM, Tiberi S, Centis R, D'Ambrosio L, Chen B, et al. Tuberculosis and COVID-19 interaction: a review of biological, clinical and public health effects. *Pulmonology*. (2021) 27:151–65. doi: 10.1016/j.pulmoe.2020.12.012

10. Starshinova AA, Kudryavtsev I, Malkova A, Zinchenko U, Karev V, Kudlay D, et al. Molecular and cellular mechanisms of M.tuberculosis and SARS-CoV-2

critical revision All authors contributed to the article and approved the submitted version.

Acknowledgments

The authors are thankful to Tetty Yuniati who referred this patient to the pediatric respirology and neurology division. We thank Sri Sudarwati as the patient's respirologist and Mayasari Wahyu as the patient's ophthalmologist.

Conflict of interest

The authors declare that the research was conducted in the absence of any commercial or financial relationships that could be construed as a potential conflict of interest.

Publisher's note

All claims expressed in this article are solely those of the authors and do not necessarily represent those of their affiliated organizations, or those of the publisher, the editors and the reviewers. Any product that may be evaluated in this article, or claim that may be made by its manufacturer, is not guaranteed or endorsed by the publisher.

infections—unexpected similarities of pathogenesis and what to expect from coinfection. Int J Mol Sci. (2022) 23:1–14. doi: 10.3390/ijms23042235

11. Naz S, Rahat T, Memon FN. Vertical transmission of SARS-CoV-2 from COVID-19 infected pregnant women: a review on intrauterine transmission. *Fetal Pediatr Pathol.* (2021) 40:80–92. doi: 10.1080/15513815.2020.1865491

12. Sade S, Wainstock T, Sheiner E, Pariente G. Perinatal outcome and longterm infectious morbidity of offspring born to women with known tuberculosis. *J Clin Med.* (2020) 9:1–11. doi: 10.3390/jcm9092768

13. Duro EA, Rizzo EM. Early diagnosis and treatment problems with perinatal tuberculosis as a challenge to health care providers. *Int J Infect Dis Ther.* (2017) 3:22–4. doi: 10.11648/j.ijidt.20170201.15

14. Coulter JBS. Perinatal tuberculosis. Ann Trop Paediatr. (2011) 31:11-3. doi: 10.1179/146532811X12925735813760

15. Li C, Liu L, Tao Y. Diagnosis and treatment of congenital tuberculosis: a systematic review of 92 cases. *Orphanet J Rare Dis.* (2019) 14:1–7. doi: 10.1186/s13023-018-0972-6

16. World Health Organization. WHO Consolidated guidelines on tuberculosis. Module 1: prevention. tuberculosis preventive treatment. tuberculosis, lung diseases. *HIV Infection*. (2021):186–92. https://www.who.int/publications/i/ item/9789240001503

17. McBride MC, Laroia N, Guillet R. Electrographic seizures in neonates correlate with poor neurodevelopmental outcome. *Neurology.* (2000) 55:506–13. doi: 10.1212/WNL.55.4.506

18. Singh AK, Malhotra HS, Garg RK, Jain A, Kumar N, Kohli N, et al. Paradoxical reaction in tuberculous meningitis: presentation, predictors and impact on prognosis. *BMC Infect Dis.* (2016) 16:1–11. doi: 10.1186/s12879-016-1625-9