CrossMark

Three-dimensional Imaging Methods for Quantitative Analysis of Facial Soft Tissues and Skeletal Morphology in Patients with Orofacial Clefts: A Systematic Review

Mette A. R. Kuijpers^{1,2*}, Yu-Ting Chiu³, Rania M. Nada¹, Carine E. L. Carels^{1,2}, Piotr S. Fudalej^{1,4,5}

1 Department of Orthodontics and Craniofacial Biology, Radboud University Medical Centre, Nijmegen, the Netherlands, 2 Cleft Palate Craniofacial Unit, Radboud University Medical Centre, Nijmegen, The Netherlands, 3 Department of Dentistry and Craniofacial Center, Chang Gung Memorial Hospital, Taipei, Taiwan, 4 Department of Orthodontics and Dentofacial Orthopedics, University of Bern, Bern Switzerland, 5 Department of Orthodontics, Palacky University Olomouc, Olomouc, Czech Republic

Abstract

Background: Current guidelines for evaluating cleft palate treatments are mostly based on two-dimensional (2D) evaluation, but three-dimensional (3D) imaging methods to assess treatment outcome are steadily rising.

Objective: To identify 3D imaging methods for quantitative assessment of soft tissue and skeletal morphology in patients with cleft lip and palate.

Data sources: Literature was searched using PubMed (1948–2012), EMBASE (1980–2012), Scopus (2004–2012), Web of Science (1945–2012), and the Cochrane Library. The last search was performed September 30, 2012. Reference lists were hand searched for potentially eligible studies. There was no language restriction.

Study selection: We included publications using 3D imaging techniques to assess facial soft tissue or skeletal morphology in patients older than 5 years with a cleft lip with/or without cleft palate. We reviewed studies involving the facial region when at least 10 subjects in the sample size had at least one cleft type. Only primary publications were included.

Data extraction: Independent extraction of data and quality assessments were performed by two observers.

Results: Five hundred full text publications were retrieved, 144 met the inclusion criteria, with 63 high quality studies. There were differences in study designs, topics studied, patient characteristics, and success measurements; therefore, only a systematic review could be conducted. Main 3D-techniques that are used in cleft lip and palate patients are CT, CBCT, MRI, stereophotogrammetry, and laser surface scanning. These techniques are mainly used for soft tissue analysis, evaluation of bone grafting, and changes in the craniofacial skeleton. Digital dental casts are used to evaluate treatment and changes over time.

Conclusion: Available evidence implies that 3D imaging methods can be used for documentation of CLP patients. No data are available yet showing that 3D methods are more informative than conventional 2D methods. Further research is warranted to elucidate it.

Systematic review registration: International Prospective Register of Systematic Reviews, PROSPERO CRD42012002041

Citation: Kuijpers MAR, Chiu Y-T, Nada RM, Carels CEL, Fudalej PS (2014) Three-dimensional Imaging Methods for Quantitative Analysis of Facial Soft Tissues and Skeletal Morphology in Patients with Orofacial Clefts: A Systematic Review. PLoS ONE 9(4): e93442. doi:10.1371/journal.pone.0093442

Editor: Irina Kerkis, Instituto Butantan, Brazil

Received September 24, 2013; Accepted March 4, 2014; Published April 7, 2014

Copyright: © 2014 Kuijpers et al. This is an open-access article distributed under the terms of the Creative Commons Attribution License, which permits unrestricted use, distribution, and reproduction in any medium, provided the original author and source are credited.

Funding: These authors have no support or funding to report.

Competing Interests: The authors have declared that no competing interests exist.

* E-mail: orthodontics@dent.umcn.nl

Introduction

Patients with cleft lip and palate (CLP) are treated for an extended period of time. They often undergo several types of surgery as well as other treatment procedures by specialists collaborating with interdisciplinary teams from infancy until adulthood. The surgical procedures are necessary to reconstruct the anatomy of the alveolar arch and the face, and to restore the functions of the palate, lip muscles, and nose. Although treatment improves function and esthetics, it potentially can lead to tissue

distortion and have a negative effect on craniofacial growth [1]. This may lead to less optimal facial esthetics along with negative psychosocial effects on a patient's well-being [2,3].

Many treatment protocols exist for the management of patients with CLP. Therefore, evaluating the results of treatment becomes more and more important. The Eurocleft study [4] evaluated treatment outcomes in Europe in the 1990s and recently the Americleft study [5,6–9] examined treatment outcome in the US. Both studies proposed documentation and record taking for evaluation of treatment outcomes at certain time points, while they

Table 1. PubMed search strategy.

((((((4D[tiab] OR 4-dimensional[tiab])) OR (Four Dimensional Computed Tomography[tiab]))) OR (((((Tomography, X-Ray Computed[Mesh] OR Tomography, X-Ray Computed[tiab])) OR (Computed Tomography[tiab]) OR (Computed Tomography[tiab])) OR (Computed Tomography[tiab])) OR (Four Dimensional Computed Tomography[tiab]))) OR (((Photogrammetry[Mesh] OR Photogrammetry[tiab])) OR (stereophotogrammetr*[tiab]))) OR ((((computed tomography[tiab]))) OR (computer assisted tomography[tiab]))) OR ((((Tomography, X-Ray Computed[Mesh] OR Spiral Cone Beam Computed Tomography[tiab]))) OR ((((computed tomography[tiab]))) OR (computer assisted tomography[tiab]))) OR ((((Tomography, X-Ray Computed[Mesh] OR Tomography, X-Ray Computed[Itab]))) OR (Computed Tomography[tiab])) OR (Computer assisted tomography[tiab])) OR ((((Tomography, X-Ray Computed[Mesh] OR Computed Tomography[tiab])) OR (Computed Tomography[tiab]) OR (Computed Tomography[tiab])) OR ((((Magnetic Resonance Imaging[Mesh] OR Magnetic Resonance Images[tiab] OR Magnetic Resonance Images[tiab] AND (mage[tiab] AND (mage[tiab] OR (maging[tiab]))) OR ((((LP[tiab])) OR (Computed Tomography])) OR ((((LP[tiab]))) OR ((((LP[tiab]))) OR ((((LP[tiab]))) OR ((((LP[tiab]))) OR ((((LP[tiab])))) OR (((LLP[tiab]))))) OR (((LLP[tiab]))) OR (((LLP[tiab]))) OR (((LLP[tia

doi:10.1371/journal.pone.0093442.t001

leave liberty for records at other time points. For record taking it appears that the first most complete data records are generally not documented earlier than age 5 [4,5]. At this age, some records, especially dental casts, have a predictive value for growth and further treatment [10,11].

It is expected that the majority of cleft palate treatment teams will use newly introduced three dimensional (3D) imaging technology to assess their treatment results. An increasing number of papers have been published regarding 3D evaluation of facial morphology and treatment outcomes in patients with clefts. Pharyngeal space is assessed with magnetic resonance imaging (MRI), computed tomography (CT), or cone beam computed tomography (CBCT). Results of bone grafting are evaluated with CT or CBCT. The jaw relationship, dental and alveolar arch, and the effects of surgery are examined with digital models and CBCT. The guidelines derived from Eurocleft, and later from Americleft, are still based on two-dimensional (2D) evaluation, except for dental casts, which are 3D by nature. Further evaluation may be

Table 2.	Quality	assessment	instrument.
----------	---------	------------	-------------

I.

l. Study design (7 🗸)	
A. Objective-objective clearly formulated (/)
B. Sample size-considered adequate (v)	
C. Sample size-estimated before collection	of data (v)
D. Selection criteria–clearly described (Y)	
E. Baseline characteristics-similar baseline of	haracteristics (v)
F. Timing-prospective (Y)	
G. Randomization-stated (v)	
II. Study measurements (3 v)	
H. Measurement method-appropriate to th	e objective (v)
I. Blind measurement–blinding (\)	
J. Reliability-adequate level of agreement (V)
III. Statistical analysis (5\/)	
K. Dropouts-dropouts included in data and	llysis (V)
L. Statistical analysis–appropriate for data (Y)
M. Confounders-confounders included in a	nalysis (v)
N. Statistical significance level-P value state	ed (V)
O. Confidence intervals provided (v) Maximum number of $\gamma s = 15$	

(Gordon JM, Rosenblatt M, Witmans M, Carey JP, Heo G, Major PW, et al. Rapid palatal expansion effects on nasal airway dimensions as measured by acoustic rhinometry. A systematic review. *Angle Orthod*. 2009;79(5): 1000–1007.). doi:10.1371/journal.pone.0093442.t002

needed to determine whether guidelines are necessary for the newer craniofacial imaging technologies.

A recent systematic review [12] about methods to quantify softtissue based facial growth and treatment outcomes in children younger than 6 years of age concluded that stereophotogrammetry seems to be the best method to longitudinally assess facial growth in these children. Studies on infants with CLP using 3D imaging techniques have been performed mainly to evaluate lip changes after surgery [13–15] and the effect of nasoalveolar molding [16].

A systematic review of existing 3D technologies for assessing treatment outcome in patients with CLP would provide clues for evaluating treatment effects and planning, as well as a comparison of treatment possibilities. Therefore, the objective of this systematic review was to identify 3D imaging methods that enable a quantitative analysis of facial soft tissues, velopharyngeal function and airway, skeletal morphology, and dentition in patients with cleft lip and palate.

Methods

Protocol and Registration

Inclusion criteria and methods of analysis were specified in advance and registered as a protocol in the International Prospective Register of Systematic Reviews, PROSPERO (http://www.crd.york.ac.uk/Prospero/). The registration number is: CRD42012002041. The protocol for this systematic review and supporting PRISMA checklist are available as supporting information; see Checklist S1 and Protocol S1.

Eligibility Criteria

Primary publications eligible for inclusion were those using 3D imaging techniques for assessing facial soft tissue or skeletal morphology in CLP patients. Further inclusion criteria were 1) cleft lip with or without cleft palate; 2) sample size larger than 10 for at least one cleft type; 3) patients 5 years of age or older; and 4) publications with quantitative assessment. Patients 5 years and older were included, because it appears that the first most complete data records are generally not documented earlier than age 5 [4,5]. Exclusion criteria were: 1) craniofacial syndromes; 2) imaging only of neurocranium; 3) injury and trauma; 4) use of only 2D imaging techniques; and 5) reviews, expert opinions, letters, and case reports.

No restrictions were made for language, publication date, and publication status.

Information Resources

To identify publications, literature was searched until September 2012 using PubMed (1948–2012), EMBASE (1980–2012), Scopus (2004–2012), Web of Science (1945–2012), and the

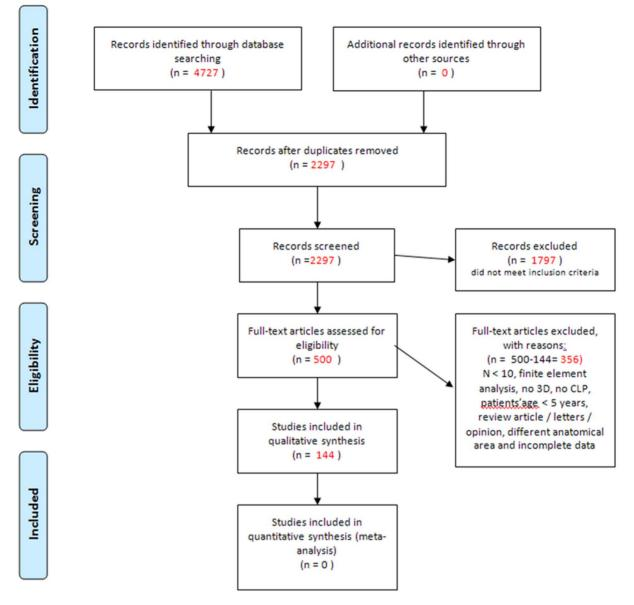

Figure 1. PRISMA flow chart of the study selection process. doi:10.1371/journal.pone.0093442.g001

Cochrane Library. The last search was performed September 30th, 2012. Reference lists of identified manuscripts were then hand searched for potentially eligible studies. Digital full text publications were retrieved from licensed digital publishers and paper publications were retrieved from the university library. Authors were contacted when publications could not be retrieved. Gray literature was not searched.

Search Strategy

A search strategy and list of terms were developed and databases were selected with the help of a senior librarian specialized in health sciences. Medical subject headings and text words in the title and abstract were used for the search strategy in PubMed (Table 1) and search strategies for other databases were derived from this approach.

The terms used in the search strategy were:

- 1- <u>Concerning cleft lip and palate</u>: Cleft lip, cleft palate, CLP, UCLP, BCLP
- 2-<u>Three dimensional</u>: Imaging three-dimensional, 3D, three dimensional, image, images, imaging, 3D image, 3D images, 3D imaging
- 3- <u>*CT*</u>: Tomography, X-ray computed, computed tomographic, CT, volumetric CT, computed tomography, computer assisted tomography
- 4- <u>*CBCT*</u>: Cone beam computed tomography, CBCT, spiral cone beam computed tomography
- 5- *Photos*: Photogrammetry, stereophotogrammetr*
- 6- <u>MRI</u>: Magnetic resonance imaging, magnetic resonance image*, MRI
- 7- <u>4D</u>: 4D, 4-dimensional, four dimensional computed tomography
- 8- Ultrasound: Ultrasonography, echography

First author	Year	Topic	Stu	Study design	ub				Š	Measure		Statistics	tics			Score	ē
			۲	8	υ	0	ш	ט	I	-	-	¥	_	Σ	o z		
Ras	1997	sagittal position maxilla	>	>	0	>	0 >	•	>		>		>	>	0 >	75%	
Van der Meij	2001	bone graft quantity	>	>	0	>	0 >	•	>		>	>	>	0	0 >	%69	-
Kawakami	2003	bone graft height, density	>	0	0	>	ہ ۲	•	>		>	>	>	>	0 >	%69	
Van der Meij	2003	bone graft	>	>	0	>	0 >	•	>		0	>	>	>	>	77%	
Kita	2004	need bone graft	>	>	0	>	0 >	•	>		0	>	· >	>	> >	77%	
Schliephake	2006	maxillary arch width	>	>	0	>	0 >	•	>		0	>	>	0	ہ ۲	62%	
Kim	2008	bone graft size, volume	>	0	0	>	> >	•	>	•	>	>	>	>	0 >	77%	
Suri	2008	midface, maxilla	>	0	0	>	0 >	•	>		>		>	>	ہ ۲	66%	
Alonso	2010	bone graft size, volume	>	o	0	0	>	>	>	>	>	>	>	>	0 >	73%	
Saijo	2010	ossification pal suture	>	>	0	>	0 >	•	>		0		>		>	20%	
Lee	2011	pterygomaxillary region	>	0	0	>	0 >	•	>	0	>		>	>	0 >	62%	
	2011	maxilla	>	>	0	>	0 >	•	>		>		>	>	0 >	75%	
Tulunoglu	2011	cephalometry 2d vs 3D	>	o	0	>	0 >	•	>		>		>		0 >	63%	
Choi	2012	ossification pal suture	>	>	0	>	0 >	•	>	·	0		>	>	0 >	67%	
Seike	2012	bone graft size, density	>	>	0	>	•	•	>	•	0		>		0 >	60%	
Ye	2012	palatal shelf elevation	>	>	0	>	0 >	·	>		>	>	>	0	0 >	%69	
Y = Fulfilled satisfactorily the methodological criteria:	ical criteria;																

Table 3. Methodological quality scores of CT studies with an overall quality score of $\ge 60\%$.

o = Did not fulfil the methodological criteria; . = Not applicable. doi:10.1371/journal.pone.0093442.t003

Table 4. Methodological quality scores	of CBCT s	Table 4. Methodological quality scores of CBCT studies with an overall quality score of \ge 60%.														
First author	Year	Topic	Study design	y des	ign			Measure	sure		Sta	Statistics	S		••	Score
			A B	U m	٥	ш	ш	т	-	-	¥	_	Σ	z	0	
Dickinson	2008	bone graft	0 >	0	>	>	>	> >	>	>	>	>		>	0	79%
Nagasao	2008	nasal septum	> >	0	>	>	0	>		>		>	>	>	0	75%
Oberoi	2009	bone graft volume	0 >	0	>	>	>	>	•	>	>	>	>	>	~	85%
Oberoi	2010	canine	0 >	0	>	>	0	>	·	>	>	>		>	>	75%
Shirota	2010	bone graft volume	0 >	0	>		0	>	>	>		>	>	>	0	67%
Li, F.	2011	maxilla	> >	0	>	>	0	>		>	>	>		>	0	%69
Veli	2011	Mandible	0 >	0	>	>	0	>	0	>		>		>	>	67%
Leenarts	2012	dental arches (Goslon)	0 >	0	>	>	0	>	·	>		>		>	>	73%
C.	2012	Nose	0 >	0	>	>	0	>	·	>		>		>	0	63%
Trindade-Suedam	2012	bone graft	> >	0	>	>	>	>		>		>	>	>	0	83%
Zhou	2013	tooth length	> >	>	>	0	0	>	0	>	•	>	0	>	>	69%
V = Fulfilled satisfactorily the methodological criteria; o = Did not fulfill the methodological criteria; . = Not applicable. doi:10.1371/journal.pone.0093442.t004																

The title and abstract of studies were first independently screened by two reviewers (YC and MK). The reviewers were chosen based on their experience of 3D-techniques and cleft lip and palate treatment. Disagreements were resolved by discussion and consensus. After review of only the abstracts, they were scored as" included", "excluded", or "unclear". Then, the full text was retrieved for included articles and articles with unclear abstracts. Full text assessments were performed independently by the same two reviewers. Disagreements were resolved by discussion and consensus. All studies were categorized by the method of imaging used

Quality Assessment

The included studies were evaluated according to the quality assessment instrument used by Gordon et al [17]. This instrument includes an assessment of study bias and criteria, as shown in Table 2. Two reviewers utilized the quality assessment instrument (QAI) independent of each other (MK and YC). After that, disagreements were resolved by discussion and consensus. When no consensus could be reached, a senior researcher (PF) experienced with this QAI and also familiar with cleft lift and palate treatment made the final decision.

A checkmark was scored when a criterion was fulfilled. Depending on the study design, a maximum of 15 criteria could be scored. When certain criteria were not applicable for the study design, less than 15 criteria were scored and the non-applicable criteria were not used for assessing the overall study quality. Study quality was expressed as the number of criteria fulfilled divided by the total number of applicable criteria multiplied by 100. The studies were grouped according to the method of imaging. In cases where criteria were not applicable to the study design, the scoring was marked with a dot. Arbitrarily, a cut-off of 60% or higher was graded (after evaluation of the data) as good quality and below 60% was graded as poor quality [18].

Statistics

Cohens's kappa statistics were used to assess the inter-observer reliability of the selection of articles based on the full text. The inter-rater reliability of the quality assessment was calculated using kappa statistics on 23 randomly selected articles scored by two reviewers (MK and YC). The strength of agreement was defined according to Landis and Koch [19]: poor (kappa < 0.20), fair (kappa = 0.21 - 0.40), moderate (kappa = 0.41 - 0.60), good (kappa = 0.61 - 0.80, and very good (kappa = 0.81 - 1.00). Fisher's exact test was performed to test for differences in quality between groups of methods with a cut-off score of 60% for the QAI. SPSS version 19.0 was used.

Results

Study Selection

The inter-observer kappa for the reliability of study selection based on the full text was 0.76, which qualified as good [19]. The searches in PubMed, EMBASE, Cochrane Library, Web of Science, and Scopus yielded a total of 4727 citations and the hand search provided no additional publications. After adjusting for duplicates, the title and abstract of 2297 citations were screened. After this screening, 1797 articles were excluded because they did not meet the inclusion criteria. The full text was assessed for the 500 remaining articles. All of these articles were retrieved. All, except 2, articles were available in e-journals. Two articles were retrieved by contacting the author. Reasons for excluding studies after full text assessment were: different anatomical region; articles were letters, opinions, or reviews; and the studies applying finite

Table 5. Methodological quality scores of MRI studies with an overall quality score of ≥60%.	Study design Measure Statistics Score	A B C D E F G H I J K L M N O	velopharyngeal space after palatal repair Y O O Y Y O . Y Y Y Y O Y Y 69%	
/ scores of MF	Topic		velopharyngeal	leoparachaolori
lological quality	Year Topic		2010	0100
Table 5. Method	First author		Tian	Tian

Imaging	Methods	for	CLP

element models. A total of 144 studies met the inclusion criteria. The PRISMA flow diagram is shown in Figure 1. Of the 144 included studies for this review, 49 used CT as a 3D imaging modality, 23 used CBCT, 21 studies involved 3D stereophotogrammetry, 26 studies used laser surface scanning (including n = 53D digital dental casts), 7 used MRI, and another method of 3D analysis was used in 18 studies [10,11,20-159].

Quality Assessment of Studies

The inter-rater reliability for all 15 criteria of the OAI were between -0.42 and 1 (inter-observer kappa). The kappa's for the different criteria (A to O) were: A = 1: B = 0.76: C = 1: D = 0: E = 0.39; F = 0.6; G = 0.52; H = -0.42; I = 0.28; I = 0.48; K = 0.64; L = 0.34; M = 0.67; N = 0.73; and O = 0.46. Eight of 15 criteria had a kappa of 0.50 or higher. The inter-rater reliability for criteria D (selection criteria - clearly described) and H (measurement method - appropriate to the objective) were below 0.20 with the reviewers disagreeing on 3 out of 23 articles.

The assessment of the methodological quality of all reviewed studies resulted in scores ranging from 8% to 92%. Of the 144 included studies, 63 (43.8%) qualified as good according to a methodological quality score $\geq 60\%$ (Tables 3 to 8). Complete score summaries for the different imaging techniques are shown in Tables S1 to S6. Fisher's exact test (p = 0.232) showed no statistically significant difference in the number of studies with good methodological quality among the groups of methods. The numbers of good (score >60%) and low quality studies were comparable for each method.

CT scanning was the most commonly applied method for 3D imaging of the head in patients with clefts (N = 49 studies; Table 3 and Table S1) [20-68]. CT scanning was mainly used to evaluate the results of bone grafting of the alveolar cleft. In addition, the technique was utilized to evaluate bone formation in the palatal cleft, nasal and sinus deformities, and the effects of surgery on the maxilla. The mean methodological score was 54% (range 25-77%). Sixteen (32,7%) of 49 studies [22,27,33-35,41,46,48, 51,53,56–58,61,64,66] had a good methodological quality (score of 60% or higher) and the highest score was 77%.

CBCT (N = 23 studies; Table 4 and Table S2) was also used to evaluate the results of bone grafting and to assess the amount of bone needed [69-91]. Yet, in the majority of the studies other structures were also assessed such as the pharyngeal airway, canines, alveolar bone adjacent to the cleft, mandible, and nasal morphology. The mean methodological score was 58% (range 18-85%). Of all 23 studies, 11 (47.8%) had a good quality score with the highest score being 85% [73-73,77-79,81,84,85,89,91].

MRI (N = 7 studies; Table 5 and Table S3) was utilized for speech assessments. The velopharyngeal space before and after palatal repair was studied as well as mobility of the lateral pharyngeal wall and the velum [92-98]. The mean methodological score was 40% (range 8-69%). The highest quality score was 69% and two studies (28.6%) had good methodological quality [97,98].

Thirteen (61.9%) [100,103,105,107-111,114,116,118,119] of the 21 studies [99-119] using stereophotogrammetry (Table 6 and Table S4) had good quality methodological scores and 92% was the highest score. The mean methodological score was 64% (range 30-92%). Stereophotogrammetry was used for asymmetry assessment of the face, nose, and lips as well as for soft tissue changes after bone grafting or treatment with a Delaire protraction appliance. It was also used for treatment evaluation of lip repair.

Laser scanners (N = 24; Table 7 and Table S5) were used for scanning faces to assess asymmetries and to evaluate changes of the nose, lips, and facial soft tissue before and after surgery

Fulfilled satisfactorily the methodological criteria;

o = Did not fulfill the methodological criteria;

doi:10.1371/journal.pone.0093442.t00

applicable

= Not ľ

First author	Year	Topic	Stud	Study design	Ĕ				Measure	ure		Stat	Statistics				Score
			A	8	- U	0	ш	U	Ŧ	-	7	×	-	Σ	z	0	
Ras	1994	facial asymmetry	>	>	0	>	0		>		>		>	>	>	0	67%
Al-Omari	2003	facial deformity scoring	>	>	0	>	0		>		>		>		>	>	80%
Devlin	2007	nasal symmetry	>	0	0	>	0		>		>		>		>	0	%09
Bugaighis	2010	facial shape	>	>	>	>	> >		>		>	·	>	>	>	0	92%
Hoefert	2010	soft tissue changes face	>	0	0	>	> >		>		0	>	>	0	>	>	%69
Hoefert	2010	soft tissue changes face	>	>	0	>	0 >		>		>	>	0				20%
Tanikawa	2010	Lips	>	>	0	>	0		>		>		>	0	>	0	64%
Van Loon	2010	Nose	>	>	0	>	0		>		>	·	>	>	>	>	75%
Clark	2011	Lips	>	>	0	>	0 >		>	>	0	>	>	>	>	0	71%
Kau	2011	maxilla/lip after bone graft	>	0	0	>	> 0		>	>	0		>	>	0	>	62%
Sander	2011	Nose	>	>	0	>	> >		>	0	>	>	>	>	>	0	%62
Zreaqat	2012	lips, eyes, nose, chin with controls	>	>	0	>	0		>		>	·	>	>	>	>	77%
Millar	2013	facial asymmetry and scars	>	>	>	0	ہ ۲		>		0		>	>	>	0	67%

Table 6. Methodological quality scores of stereophotogrammetry studies with an overall quality score of \ge 60%.

o = Did not fulfill the methodological criteria; . = Not applicable. doi:10.1371/journal.pone.0093442.t006

Table 7. Methodological qual	lity scores	Table 7. Methodological quality scores of laser surface scanning studies with an overall quality score of \ge 60%.	score of \geq 60%.					
First author	Year	Topic	Study design	Measure		Statistics	s	Score
			ABCDEFG	- 1	-	K K	0	
Bennun	1999	Nose	× × × × ×	0 >	0	> > >	0 7	71%
Duffy	2000	chin, nose, lips	、 0 、 × 0 0 ×	>	>	>	0	64%
Honda	2002	maxillofacial morphology	· • * • * • *	>	>	> > > > >	0 7	77%
Mori	2005	nose, lips	· • • • • • •	>	0	>	0	64%
Meyer-Marcotty	2009	asymmetry face lay vs specialist	. 0 / / 0 / /	>	>	>	0 7	73%
Smahel	2009	palatal morph	· • • • • • •	>	>	>	0 7	73%
Meyer-Marcotty	2010	Face	× o × × o v	>	>	> > >	0	69%
Asquith	2012	dental arches (5-yr-olds' index)	· • • • · • · · ·	>	>	> > >	0	67%
Chawla	2012	dental arches (5-yr-olds' index)	· • • • • • • • • • • • • • • • • • • •	> >	>	>	. 7	78%
Dogan	2012	dental arches (Goslon)	· · · · · · · · ·	> >	>	>	. 7	78%
Chawla	2013	dental arches (5-yr-olds' index)	. o	≻	>	>		78%
 Y = Fulfilled satisfactorily the methodological criteria; o = Did not fulfil the methodological criteria; . = Not applicable. doi:10.1371/journal.pone.0093442.t007 	ogical criteria riteria;							

÷.

Imaging Methods for CLP

[6,7,120-141]. They were also used to reconstruct digital dental models. The dental models were used to study palatal morphology and dental arch relationships. The dental arch relationship scores on 3D models were compared with plaster cast scores and 2D pictures to evaluate if digital dental models can be used for intercenter studies concerning treatment outcome. The mean methodological score was 58% (range 23-78%). Eleven (45.8%) of 24 studies [6,7,122-125,129-131,140,141] had a good methodological quality and the highest score was 78%.

Various other methods (Table 8 and Table S6) were used that provide 3D coordinates of anatomical structures [142–159], like structured lights to create Moiré patterns, reflex microscopy, electromagnetic digitizers, and video tracking. Several studies evaluated palatal morphology, other studies looked at facial asymmetry, nasal asymmetry, and nasal and lip esthetics. One study measured the effect of nasoalveolar molding on the nose [144]. The mean methodological score was 62% (range 36–75%). The highest quality score in this group was 75% and nine of 18 studies (50%) had a good methodological quality [143,148,153-159].

Reliability

Scores for reliability and measurement errors of the studies with good methodological quality (score >60%) are shown in Table 9. The majority of the studies reported inter- and intra-rater reliability and the methods used to assess these factors were appropriate for the measurements performed. However, the magnitude of the random error was reported only in a minority of studies.

Discussion

The number of publications listed in PubMed on 3D-imaging in CLP patients is steadily rising. A wide variety of different 3D imaging techniques and evaluation methods are used for the craniofacial skeleton and surrounding soft tissues. Below, we discuss the results of this systematic review concerning the 3Dtechniques for facial soft tissues, velopharyngeal function and the airway, the craniofacial skeleton, and dentition.

Soft Tissue Analysis

The majority of the studies concerning soft tissues that had a methodological quality $\geq 60\%$ were performed with laser surface scanning (Table 6) or stereophotogrammetry (Table 7). However, only a few studies reported the magnitude of the measurement error (Table 9). The maximum reported error for soft tissue measurements with 3D-stereophotogrammetry and laser surface scanning was 0.55 mm [109]. Bilwatsch [155] and Stauber [156] used an optical 3D sensor to acquire facial surface data (Table 8) and they reported a measurement error <1 mm. Only one study reported a measurement error for volume measurements of the nose, with a maximum of 147.40 mm^3 [111].

Based on the measurement errors in the good quality studies, laser surface scanning and 3D stereophotogrammetry seem to be reliable methods for quantitatively measuring asymmetry and 3dimensional changes in soft tissues after treatment. For qualitative scoring of asymmetry and esthetics using an expert panel, it is necessary to familiarize the panel members with 3D-stereophotogrammetrical images prior to the scoring task [103]. Dynamic 4Dassessment of soft tissues can register functional repair, but this technique still is in its infancy as only 1 high quality study was found [158].

Table 8. Methodological quality :	scores of oth	Table 8. Methodological quality scores of other studies with an overall quality score of ${\geq}60\%$.	ore of	≥60%												
First author	Year	Topic	Study	Study design	_			Measure	re		Sta	Statistics	s		s	Score
			A	U B	٥	ш	ъ г	т	-	-	×	-	Σ	o z		
Kilpelainen	1996	asymmetry palate	>	0 >	>	>	0	>		0	•	>	>	0 >		67%
Russell	2001	Nose	>	0 >	>		0	>		>	•	>	>	0 >		73%
Smahel	2003	Palate	>	∘ ≻	>	>	0	>		>	•	>		ہ ۲		73%
Smahel	2004	Palate	>	0 >	>	>	0	>		>	·	>		0 >		73%
Bilwatsch	2006	Nose	>	0 0	>	>	0	>	•	>	•	>	>	0 >		67%
Stauber	2008	Nose	>	0 >	0		0	>		>	·	>	>	0 >		64%
Krey	2009	dental arches	>	0 >	>	>	0	>		0	•	>		0 >		64%
Trotman	2010	Lips	>	> >	>	>	0 >	>			·	>	0	0 >		75%
Russell	2011	Nose	>	0 >	>	>	0	>	>	0	•	>	>	0 >		69%
 V = Fulfilled satisfactorily the methodological criteria; Did not fulfill the methodological criteria; N = Not applicable. I = 100:1371/journal.pone.0093442.008 	al criteria; ia;															

Velopharyngeal Function and the Airway

CT and CBCT were used to assess the bony structures of the nose and development of sinuses. Some CBCT and CT studies examined the distances and volumes of the pharyngeal airway space [28,60,82,90]. None of these studies had a high quality score; therefore, we are not able to draw conclusions on the value of CT and CBCT for measuring the airway space in CLP. In two high quality studies, MRI was used to evaluate velopharyngeal function at rest and during phonation, but the random error was not reported [97,98]. This may indicate that MRI is an adequate, although expensive, technique for measuring the space and motion of the pharyngeal airway.

Craniofacial Skeleton

CT and CBCT are mainly used for planning orthognathic surgery before and after treatment and for assessing anatomical differences in the nose [47,56,79,81,85]. These techniques are also used for treatment planning and measuring the results of bone grafting [30,33–35,46,64,73,75,77,78,89]. Most studies report that no systematic measurement error was present, but the magnitude of the random error was hardly ever reported.

CBCT is a recent radiological technique that became more widely available for imaging the craniofacial region after 2005. CT, which has a much higher radiation dose, was the most commonly used technique for 3D-imaging before CBCT. The SEDENTEXCT Consortium stated, in regards to the radiation dose, that "the application of CBCT in cleft lip and palate patients was found to be the simplest to support" in dentistry [160]. They further stated that CBCT may be preferred in situations where CT scanning is currently used for the assessment of cleft lip and palate. The few studies concerning CT or CBCT that reported the reliability showed an acceptable measurement error for both techniques. Therefore, CBCT imaging could be the preferred method for assessing bone volume, as well as for surgical planning, since it has a lower radiation dose than CT scanning. However, further investigation is necessary to determine the influence of this new 3D facial imaging modality on treatment planning, treatment outcome, and treatment evaluation.

Dentition

Laser surface scanning, CT, CBCT, or moiré photography are used for reconstruction of digital dental casts from plaster casts or from scanning of the impressions [6,7,41,66,84,130,140– 142,153,154,157]. The majority of these studies reported good reliability. Some studies compared digital models, plaster models, and 2D photographs to assess if digital models can be used to assess outcome and future treatment expectations with the GOSLON yardstick or the 5-year olds' index [84,140,141]. When overlooking the measurement errors in the high quality studies, it seems that digital models obtained with the aid of 3D imaging are a valid alternative for plaster models when assessing treatment outcome with a yardstick as well as for assessment of arch width and palatal morphology.

The dentition has also been studied with CT and CBCT. The bone height of teeth next to the bone graft, eruption, and dental abnormalities have been studied [77,79,91] and good reliability was reported. Although the SEDENTEXCT statement [160] includes CLP as one of the few justified reasons for a CBCT in dentistry, there are currently no studies that confirm changes in the diagnosis lead to better treatment planning or outcome in CLP patients when three-dimensional X-rays were used instead of 2D X-rays [18–160]. Therefore, the cost benefit of 3D radiology in this situation should be considered.

first author	Year	Topic	raters	subjects/objects included in error analysis	duplicate measurements	reliability corr coeff	systematic error determined	Random error	weighted kappa
C1									
Ras	1997	maxilla, position(mm)	2	17	2		Y		
van der Meij	2001	bone graft quantity, surface (mm^2)	-	1	10			1.95%*	
Kawakami	2003	bone graft density (grading scale)	-	19	2	0.99	×		
van der Meij	2003	bone graft, surface (mm²)	I	I	1				
Kita	2004	bone graft, need (grading scale)	2	24	0				
Schliephake	2006	maxillary arch width (mm)	I	1	1				
Kim	2008	bone graft, volume(mm ³)	-	15	2		×		
			2	15	2		×		
Suri	2008	midface (mm)	1	3	3		×		
Alonso	2010	bone graft, bone fill (%)	-	16	2		Y		
Saijo	2010	pal suture, ossification (mm)	I	I	I				
Lee	2011	pterygomaxillary region (mm)	I	10	2		λ	0.4	
Ľ	2011	maxilla (mm)	-	1	2		×		
Tulunoglu	2011	cephalometry 3D (mm, degrees)	-	15	2	0.88–0.99			
Choi	2012	pal suture, ossification (mm)	I	I	I				
Seike	2012	bone graft, size (mm), bone graft, density (mg Calcium)	I	1	1				
Ye	2012	maxillary arch width (mm)	-	30	S	0.84			
CBCT									
Dickinson	2008	bone graft (grading system)	ε	I	1			1.9%*	
Nagasao	2008	nasal septum (mm)	I	1	1				
Oberoi	2009	bone graft, bone fill (%)	1	5	2	>0.9			
			2	5	2	>0.9			
Oberoi	2010	Canine, eruption (mm)	2	10	2			0.3-1.03	
Shirota	2010	bone graft, volume(cm ³)	-	13	3				
ц, F	2011	Maxilla, position (mm)	-	20	2	0.98			
Veli	2011	Mandible (mm, mm ³)	I	15	2		Y		
Leenarts	2012	dental arch relationship (1–5 Goslon grading scale)	4	26	2	0.83-0.97	٨	0.18-0.45	0.72-0.93
c	2012	Nose, angles (degrees)	2	16	2	0.98–0.99			
			-	16	2	0.94–0.99			
Trindade–Suedam	2012	bone graft, presence of bone (grading scale)	ε	1	2		×		
1									

ò (4 _

first author	Year	Topic	raters	subjects/objects included in error analysis	duplicate measurements	reliability corr coeff	systematic error determined	Random error	weighted kappa
MRI									
Tian	2010	velopharyngeal space(mm)	-	2	2	0.92-0.99			
			2	2	2	0.89-0.98			
Tian	2010	velopharyngeal motion (mm, ratios)	-	6	2	0.92-0.99			
			2	9	2	0.89-0.98			
Stereophotogrammetry	metry								
Ras	1994	face, asymmetry (mm)	-	10	4		٨		
Al-Omari	2003	face, deformity scoring (rating scale)	10	31	2				0.42-0.72
Devlin	2007	nose, symmetry (mm)	-	1	10			0.46	
Bugaighis	2010	face, shape (mm)	I	1	I			0.5	
Hoefert	2010	face, controls (mm)	-	7	10				
		CLP (mm)	-	22	10				
Hoefert	2010	face (mm)	-	29	10			0.31-0.55	
Tanikawa	2010	lips (mm)	-	10	2				
van Loon	2010	Nose, volume (mm ³)	-	12	2	0.97-1.00	λ	55.68-129.86	
			2	12	2	0.96-1.00	Х	56.32-147.40	
Clark	2011	lips (mm)	I	I	I				
Kau	2011	maxilla/lip (mm)	I	I	I				
Sander	2011	Nose (mm)	-	6	ю	0.99			
Zreaqat	2012	face (mm)	-	20	2	0.97-0.98			
Millar	2013	facial asymmetry, scars (algorithm score, ratios, scale)	1	1	1				
Laser surface scanning	nning								
Bennun	1999	Nose (mm)	I	I	I				
Duffy	2000	chin, nose, lips (mm)	2	16	2			0.47-5.4%*	
Honda	2002	Maxillary dental arch (mm, mm², degrees)	T	1	I				
Mori	2005	nose, lips (mm, degrees)	I	I	1				
Meyer-Marcotty	2009	Face, asymmetry (mm)	I	1	2			<0.006	
Smahel	2009	palate (mm)	ı	1	I	>0.98		0.03-2.45	
Meyer-Marcotty	2010	Face (mm)	T	1	2			<0.006	
Chawla	2012	dental arches (1–5grading scale of 5-yr-olds' index)	ds' 7	45	2				0.67-0.88
Asquith	2012	dental arches (1–5 grading scale of 5-yr-olds' index)	lds' 3	30	2				062-0.83

Table 9. Cont.									
first author	Year	Topic	raters	subjects/objects included in error analysis	duplicate measurements	reliability corr coeff	systematic error determined	Random error	weighted kappa
Chawla	2013	dental arches (1–5grading scale of 5-yr-olds' index)	ds' 3	45	2				0.74–0.83
Other									
Kilpelainen	1996	palate (mm, degrees)	I	I	1				
Russell	2001	Nose (degrees, VAS scale)	6	28	-	0.74			
Smahel	2003	Palate (mm, mm ²)	-	I	2	>0.95		0.03	
Smahel	2004	Palate (mm, mm ²)	-	I	2	>0.95		0.03	
Bilwatsch	2006	nose (mm, degrees)	I	22	2		٨	<1mm, < 1.5 ⁰	
Stauber	2008	nose (mm, degrees)	I	40	2		y	<1mm, < 1.5 ⁰	
Krey	2009	dental arches (mm)	I	I	1				
Trotman	2010	Lips, distances and movements (mm)	T	I	I				
Russell	2011	Nose (VAS),	9	48	1	0.74			
= maximum of variable of landmark/c doi:10.1371/journal.pone.0093442.t009	ariable of lar I.pone.00934	* = maximum of variable of landmark/distance reproducibility. doi:10.1371/journal.pone.0093442.t009							

Limitations of this Systematic Review

The methodological qualities of the selected articles were assessed according to a scoring system repeatedly used in systematic reviews in orthodontics, which was originally developed by Lagravere [161] and later adapted by Gordon [17]. The method is mainly used for assessing the quality of prospective randomized studies. Only 63 out of 142 studies qualified as being of good methodological quality. The studies were mostly retrospective with relatively small sample sizes and often used descriptive outcome variables. Some criteria used for this study (Table 2), such as the estimation of appropriate sample size before data collection (C), prospective study design (F), randomization (G), and blinding (I), which are all are crucial criteria for high quality studies, were rarely scored as being fulfilled satisfactorily in our systematic review. This was partly due to the patient populations, which make blinding as well as randomization difficult. These were limitations inherent to the scoring system used. Yet, we decided to use this scoring system for the assessment of methodological quality of non-randomized studies [162] as there is no other obvious candidate for assessing these type of studies [162]. Other quality assessment instruments, like the Newcastle-Ottawa scale [162] or Jadad scale [163,164], used for retrospective studies produce highly arbitrary results [162,163]. There is still a need for a validated quality assessment instrument that is applicable for a wide range of study designs.

The range of inter-observer kappa values for the quality assessment score was -0.42 to 1.0, indicating strengths of agreement from extremely poor to almost perfect. The low kappa values for criteria D (selection criteria) and H (measurement method) in the quality assessment can be explained by the kappa value being influenced by *trait prevalence*. A single disagreement in scoring between two observers could determine whether the kappa value is 1.0 or 0.0. The absence of adequate instructions for the QAI may lead to different interpretations of the data. In addition, difficulties in interpretation of the data due to its presentation and a lack of information concerning methodology in the published papers may explain the wide range in inter-rater kappa scores.

Conclusions

CT, CBCT, MRI, stereophotogrammetry, and laser surface scanning are the most frequently used 3D techniques in cleft lip and palate patients. These techniques are mainly used for soft tissue analysis, evaluation of bone grafting, and changes in the craniofacial skeleton. MRI seems to be a reliable, although expensive method to determine velopharyngeal function. Digital dental casts are used to evaluate treatment and changes over time. Available evidence implies that 3D imaging methods can be used for documentations of CLP patients. However, there is no data yet showing that 3D methods are more informative than conventional 2D methods. Further research is warranted to elucidate this and to enable the development of new guidelines for documentation and record taking in cleft lip and palate patients.

Supporting Information

 Table S1
 Methodological quality scores of CT studies.

 (DOCX)
 (DOCX)

 Table S2
 Methodological quality scores of CBCT studies.

 (DOCX)
 Image: Comparison of CBCT studies.

 Table S3
 Methodological quality scores of MRI studies.

 (DOCX)
 Image: Constraint of the studies of the studie

(DOCX)

Table S5Methodological quality scores of laser surface scanningstudies.

(DOCX)

Table S6Methodological quality scores of other studies.(DOCX)

Checklist S1 PRISMA checklist.

(DOCX)

References

- Kuijpers-Jagtman AM, Long RE (2000) The Influence of surgery and orthopedic treatment on maxillofacial growth and maxillary arch development in patients treated for orofacial clefts. Cleft Pal Craniofac J 37: 527[1] – 527[12].
- Bos A, Prahl C (2011) Oral health-related quality of life in Dutch children with cleft lip and/or palate. Angle Orthod 81: 865–71.
- Wehby GL, Cassel CH (2010) The impact of orofacial clefts on quality of life and healthcare use and costs. Oral Dis 16;3–10.
- Shaw WC, Semb G, Nelson P, Brattström V, Mølstred K, et al. (2000) The Eurocleft Project 1996–2000. IOS Press, Amsterdam.
- American Cleft Palate Association (2009) Guidelines for team evaluation American Cleft Palate Association. Available: http://www.acpa-cpf.org/ uploads/site/Parameters_Rev_2009.pdf. Accessed 2014 Mar 16.
- Long RE Jr, Hathaway R, Daskalogiannakis J, Mercado A, Russell K, et al. (2011) The Americleft study: an inter-center study of treatment outcomes for patients with unilateral cleft lip and palate part 1. Principles and study design. Cleft Palate Craniofac J 48: 239–243.
- Hathaway R, Daskalogiannakis J, Mercado A, Russell K, Long RE Jr, et al. (2011) The Americleft study: an inter-center study of treatment outcomes for patients with unilateral cleft lip and palate part 2. Dental arch relationships. Cleft Palate Craniofac J 48: 244–251.
- Mercado A, Russell K, Hathaway R, Daskalogiannakis J, Sadek H, et al. (2011) The Americleft study: an inter-center study of treatment outcomes for patients with unilateral cleft lip and palate part 4. Nasolabial aesthetics. Cleft Palate Craniofac J 48: 259–264.
- Russell K, Long RE Jr, Hathaway R, Daskalogiannakis J, Mercado A, et al. (2011) The Americleft study: an inter-center study of treatment outcomes for patients with unilateral cleft lip and palate part 5. General discussion and conclusions. Cleft Palate Craniofac J 48: 265–270.
- Asquith J, McIntyre G (2012). Dental arch relationships on three-dimensional digital study models and conventional plaster study models for patients with unilateral cleft lip and palate. Cleft Palate Craniofac J 49: 530–4.
- Chawla O, Deacon SA, Atack NE, Ireland AJ, Sandy JR (2011) The 5-yearolds' Index: determining the optimal format for rating dental arch relationships in unilateral cleft lip and palate. Eur J Orthod 2012 34: 768–72.
- Brons S, van Beusichem ME, Bronkhorst EM, Draaisma J, Bergé SJ, et al. (2012) Methods to quantify soft-tissue based facial growth and treatment outcomes in children: a systematic review. PLoS ONE 7: e41898.
- Ayoub A, Garrahy A, Millett D, Bowman A, Siebert JP, et al. (2011) Threedimensional assessment of early surgical outcome in repaired unilateral cleft lip and palate: Part 1. Nasal changes. Cleft Palate Craniofac J 48: 571–577.
- Ayoub A, Bell A, Simmons D, Bowman A, Brown D, et al. (2011) Threedimensional assessment of early surgical outcome in repaired unilateral cleft lip and palate: part 2. Lip changes. Cleft Palate Craniofac J 48: 578–583.
- van Loon B, Reddy SG, van Heerbeek N, Ingels KJ, Maal TJ, et al. (2011) 3D stereophotogrammetric analysis of lip and nasal symmetry after primary cheiloseptoplasty in complete unilateral cleft lip repair. Rhinology 49: 546–553.
- Simanca E, Morris D, Zhao L, Reisberg D, Viana G (2011) Measuring progressive soft tissue change with nasoalveolar molding using a threedimensional system. J Craniofac Surg 22: 1622–1625.
- Gordon JM, Rosenblatt M, Witmans M, Carey JP, Heo G, et al. (2009) Rapid palatal expansion effects on nasal airway dimensions as measured by acoustic rhinometry. A systematic review. Angle Orthod 79: 1000–1007.
- van Vlijmen OJ, Kuijpers MA, Bergé SJ, Schols JG, Maal TJ, et al. (2012) Evidence supporting the use of cone-beam computed tomography in orthodontics. J Am Dent Assoc 143: 241–52.
- Landis JR, Koch GG (1977) The measurement of observer agreement for categorical data. Biometrics 33: 159–174.
- Dado DV, Rosenstein SW, Alder ME, Kernahan DA (1997) Long-term assessment of early alveolar bone grafts using three-dimensional computerassisted tomography: a pilot study. Plast Reconstr Surg 99: 1840–1845.
- McCance AM, Moss JP, Fright WR, Linney AD, James DR, et al. (1997) Three-dimensional analysis techniques–Part 4: Three-dimensional analysis of

Protocol S1 Protocol for the systematic review as registered in PROSPERO (registration number: CRD42012002041).

(PDF)

Acknowledgments

We are grateful to our librarian of health sciences, Elmie Peters, for her support in the development of the search strategies.

Author Contributions

Conceived and designed the experiments: MK YC. Performed the experiments: MK YC RN. Analyzed the data: MK YC RN. Wrote the paper: MK PF. Intellectually evaluated the paper: MK YC RN CC PF.

bone and soft tissue to bone ratio of movements in 24 cleft palate patients following Le Fort I osteotomy: a preliminary report. Cleft Palate Craniofac J 34: 58–62.

- Ras F, van Aalten L, Janse A, Mobers S, Prahl-Andersen B (1997) Sagittal position of the left and right maxillary segment in children with cleft lip and palate. Cleft Palate Craniofac J 34: 438–442.
- Rosenstein SW, Long RE Jr, Dado DV, Vinson B, Alder ME (1997) Comparison of 2-D calculations from periapical and occlusal radiographs versus 3-D calculations from CAT scans in determining bone support for cleftadjacent teeth following early alveolar bone grafts. Cleft Palate Craniofac J 34: 199–205.
- Santiago PE, Grayson BH, Cutting CB, Gianoutsos MP, Brecht LE, et al. (1998) Reduced need for alveolar bone grafting by presurgical orthopedics and primary gingivoperiosteoplasty. Cleft Palate Craniofac J 35: 77–80.
- Denny AD, Talisman R, Bonawitz SC (1999) Secondary alveolar bone grafting using milled cranial bone graft: A retrospective study of a consecutive series of 100 patients. Cleft Palate Craniofac J 36: 144–153.
- Honma K, Kobayashi T, Nakajima T, Hayasi T (1999) Computed tomographic evaluation of bone formation after secondary bone grafting of alveolar clefts. J Oral Maxillofac Surg 57: 1209–1213.
- Suzuki H, Yamaguchi T, Furukawa M (1999) Rhinologic computed tomographic evaluation in patients with cleft lip and palate. Arch Otolaryngol Head Neck Surg 125: 1000–1004.
- Suzuki H, Yamaguchi T, Furukawa M (2000) Maxillary sinus development and sinusitis in patients with cleft lip and palate. Auris Nasus Larynx 27: 253–256.
- Tai CC, Sutherland IS, McFadden L (2000) Prospective analysis of secondary alveolar bone grafting using computed tomography. J Oral Maxillofac Surg 58: 1241–1249.
- Van der Meij AJ, Baart JA, Prahl-Andersen B, Valk J, Kostense PJ, et al. (2001) Bone volume after secondary bone grafting in unilateral and bilateral clefts determined by computed tomography scans. Oral Surg Oral Med Oral Pathol Oral Radiol Endod 92: 136–141.
- Kolbenstvedt A, Aalokken TM, Arctander K, Johannessen S (2002) CT appearances of unilateral cleft palate 20 years after bone graft surgery. Acta radiologica 43: 567–570.
- Raphaël B, Morand B, Bettega G, Lesne C, Lesne V (2002) Alveolar and hard palate repair by tibial periosteal graft in complete unilateral cleft lip and palate. Long-term follow-up about 51 clinical cases. Ann Chir Plast Esthet 47: 196– 203.
- Kawakami S, Hiura K, Yokozeki M, Takahashi T, Seike T, et al. (2003) Longitudinal Evaluation of Secondary Bone Grafting into the Alveolar Cleft. Cleft Palate Craniofac J 40: 569–576.
- 34. van der Meij AW, Baart JA, Prahl-Andersen B, Kostense PJ, van der Sijp JR, et al. (2003) Outcome of bone grafting in relation to cleft width in unilateral cleft lip and palate patients. Oral Surg Oral Med Oral Pathol Oral Radiol Endod 96: 19–25.
- Kita H, Kochi S, Kamiya N, Yamada A, Mitani H (2004) Alveolar ridge notching as a predictor for secondary bone grafting in incomplete alveolar clefts. Cleft Palate Craniofac J 41: 36–41.
- Arctander K, Kolbenstvedt A, Aalokken TM, Abyholm F, Froslie KF (2005) Computed tomography of alveolar bone grafts 20 years after repair of unilateral cleft lip and palate. Scand J Plast Reconstr Surg Hand Surg 39: 11– 14.
- 37. Iino M, Ishii H, Matsushima R, Fukuda M, Hamada Y, et al. (2005) Comparison of intraoral radiography and computed tomography in evaluation of formation of bone after grafting for repair of residual alveolar defects in patients with cleft lip and palate. Scand J Plast Reconstr Surg Hand Surg 39: 15–21.
- Yin N, Ma L, Zhang Z (2005) Bone regeneration in the hard palate after cleft palate surgery. Plast Reconstr Surg 115: 1239–1244.
- Chowdhury SKR, Menon PS, Vasant MR, Jayan B, Dhiman RK, et al. (2006) Secondary and delayed bone grafting in alveolar and anterior palatal clefts. Med J Armed Forces India 62: 231–235.

- Feichtinger M, Mossbock R, Karcher H (2006) Evaluation of bone volume following bone grafting in patients with unilateral clefts of lip, alveolus and palate using a CT-guided three-dimensional navigation system. J Craniomaxillofac Surg 34: 144–149.
- Schliephake H, Donnerstag F, Berten JL, Lonquist N (2006) Palate morphology after unilateral and bilateral cleft lip and palate closure. Int J Oral Maxillofac Surg 35: 25–30.
- Feichtinger M, Mossbock R, Karcher H (2007) Assessment of bone resorption after secondary alveolar grafting using three-dimensional computed tomography: A three-year study. Cleft Palate Craniofac J 44: 142–148.
- Herford AS, Boyne PJ, Rawson R, Williams RP (2007) Bone morphogenetic protein-induced repair of the premaxillary cleft. J Oral Maxillofac Surg 65: 2136–2141.
- 44. Ozawa T, Omura S, Fukuyama E, Matsui Y, Torikai K, et al. (2007) Factors influencing secondary alveolar bone grafting in cleft lip and palate patients: prospective analysis using CT image analyzer. Cleft Palate Craniofac J 44: 286–291.
- Feichtinger M, Zemann W, Mossbock R, Karcher H (2008) Three-dimensional evaluation of secondary alveolar bone grafting using a 3D- navigation system based on computed tomography: a two-year follow-up. Br J Oral Maxillofac Surg 46: 278–282.
- Kim KR, Kim S, Baek SH (2008) Change in grafted secondary alveolar bone in patients with UCLP and UCLA. Angle Orthod 78: 631–640.
- Nagasao T, Miyamoto J, Yasuda S, Ogata H, Imanishi Y, et al. (2008) An anatomical study of the three-dimensional structure of the nasal septum in patients with alveolar clefts and alveolar-palatal clefts. Plast Reconstr Surg 121: 2074–2083.
- Suri S, Utreja A, Khandelwal N, Mago SK (2008) Craniofacial Computerized Tomography Analysis of the midface of patients with repaired complete unilateral cleft lip and palate. Am J Orthod Dentofac Orthop 134: 418–429.
- 49. Nagasao T, Miyamoto J, Konno E, Ogata H, Nakajima T, et al. (2009) Dynamic analysis of the effects of upper lip pressure on the asymmetry of the facial skeleton in patients with unilateral complete cleft lip and palate. Cleft Palate Craniofac J 46: 154–160.
- Nagasao T, Ogata H, Miyamoto J, Jiang H, Kaneko T, et al (2009). Alveolar bone grafting for patients with unilateral complete alveolar and palatal clefts improves the bony structure of the nose. Cleft Palate Craniofac J 46: 9–18.
- 51. Alonso N, Tanikawa DY, Freitas RS, Canan L Jr, Ozawa TO, et al. (2010) Evaluation of maxillary alveolar reconstruction using a resorbable collagen sponge with recombinant human bone morphogenetic protein-2 in cleft lip and palate patients. Tissue engineering Part C, Methods 16: 1183–1189.
- Mikoya T, Inoue N, Matsuzawa Y, Totsuka Y, Kajii TS, et al. (2010) Monocortical mandibular bone grafting for reconstruction of alveolar cleft. Cleft Palate Craniofac J 47: 454–46.
- 53. Saijo H, Mori Y, Fujihara H, Kanno Y, Chikazu D, et al. (2010) Evaluation and analysis of formation of bone at the palate in patients with cleft lip and palate after palatoplasty based on computed tomograms and three-dimensional data. Scand J Plast Reconstr Surg Hand Surg 44: 21–25.8.
- Ye B, Ruan C, Hu J, Yang Y, Ghosh A, et al. (2010) A comparative study on dental-arch morphology in adult unoperated and operated cleft palate patients. J Craniofac Surg 21: 811–815.
- Chen PKT, Por YC, Liou EJW, Chang FCS (2011) Maxillary distraction osteogenesis in the adolescent cleft patient: Three-dimensional computed tomography analysis of linear and volumetric changes over five years. Cleft Palate Craniofac J 48: 445–454.
- Lee SH, Lee SH, Mori Y, Minami K, Park HS, et al. (2011) Evaluation of pterygomaxillary anatomy using computed tomography: are there any structural variations in cleft patients? I Oral Maxillofac Surg 69: 2644–2649.
- Li H, Yang Y, Chen Y, Wu Y, Zhang Y, et al. (2011) Three-dimensional reconstruction of maxillae using spiral computed tomography and its application in postoperative adult patients with unilateral complete cleft lip and palate. J Oral Maxillofac Surg 69: e549–e557.
- Tulunoglu O, Esenlik E, Gulsen A, Tulunoglu I (2011) A comparison of threedimensional and two-dimensional cephalometric evaluations of children with cleft lip and palate. Eur J Dent 5: 451–458.
- Agarwal R, Parihar A, Mandhani PA, Chandra R (2012) Three-Dimensional Computed Tomographic Analysis of the Maxilla in Unilateral Cleft Lip and Palate: Implications for Rhinoplasty. J Craniofac Surg 23: 1338–42.
- 60. Aras I, Olmez S, Dogan S (2012) Comparative Evaluation Of Nasopharyngeal Airways Of Unilateral Cleft Lip And Palate Patients using 3 Dimensional And 2 Dimensional Methods. Cleft Palate Craniofac J 49: e75–81.
- Choi J, Kwon GY, Kim S, Choi TH (2012) The long-term changes of hard palatal bony cleft defects after palatoplasty in unilateral complete cleft lip and palate. J Plast Reconstr Aesthet Surg 65: 1461–7.
- Hegab AF (2012) Closure of the alveolar cleft by bone segment transport using an intraoral tooth-borne custom-made distraction device. J Oral Maxillofac Surg 70: e337–348.
- Rychlik D, Wojcicki P (2012) Bone graft healing in alveolar osteoplasty in patients with unilateral lip, alveolar process, and palate clefts. J Craniof Surg 23: 118–123.
- Seike T, Hashimoto I, Matsumoto K, Tanaka E, Nakanishi H (2012) Early postoperative evaluation of secondary bone grafting into the alveolar cleft and its effects on subsequent orthodontic treatment. J Med Invest 59: 152–165.

- Wu Y, Yang Y, Chen Y, Zhang Y, Wang GM (2013) Measurement and Evaluation of Alar Base in Unilateral Secondary Lip Nasal Deformities by Three-dimensional Computed Tomography. Cleft Palate Craniofac J 50: 696– 703.
- 66. Ye B, Ruan C, Hu J, Yang Y, Thomas J, et al. (2012) A comparative study on the measurements of palatal shelf area and gradient for adult patients with unoperated cleft palate. Cleft Palate Craniofac J 49: 561–5.
- Yoshida S, Suga K, Nakano Y, Sakamoto T, Takaki T, et al. (2013). Postoperative Evaluation of Grafted Bone in Alveolar Cleft Using Three-Dimensional Computed Data." Cleft Palate Craniofac J 50: 671–7
- Zhang Y, Yang YS, Wu YL, Liang Y, Wang GM (2012) Measurement of the volume absorption of alveolar bone grafting. Shanghai Kou Qiang Yi Xue 21: 308–311.
- Yin N, Ma L, Yang B (2001) The bone regeneration in cleft palate after surgical repair (a prelimilnary observation). Chin J Stomatol 36: 133–135.
- Hamada Y, Kondoh T, Noguchi K, Iino M, Isono H, et al. (2005) Application of limited cone beam computed tomography to clinical assessment of alveolar bone grafting: A preliminary report. Cleft Palate Craniofac J 42: 128–137.
- Korbmacher H, Kahl-Nieke B, Schöllchen M, Heiland M (2007) Value of two cone-beam computed tomography systems from an orthodontic point of view. J Orofac Orthop 68: 278–89.
- Miyamoto J, Nagasao T, Nakajima T, Ogata H (2007) Cone beam computed evaluation of cleft lip bony depression of piriform margin and nasal deformity with tomography: "Retruded-like" appearance and anteroposterior position of the Alar base. Plast Reconstr Surg 120: 1612–1620.
- Dickinson BP, Ashley RK, Wasson KL, O'Hara C, Gabbay J, et al. (2008) Reduced morbidity and improved healing with bone morphogenic protein-2 in older patients with alveolar cleft defects. Plast Reconstr Surg 121: 209–217.
- 74. Nagasao T, Miyamoto J, Hikosaka M, Yoshikawa K, Ishii N, et al. (2008) A new method to quantify subtle morphological deformities in nasal profile curvatures and its application for analysis of unilateral cleft lip noses. J Craniomaxillofac Surg 36: 321–334.
- Oberoi S, Chigurupati R, Gill P, Hoffman WY, Vargervik K (2009) Volumetric assessment of secondary alveolar bone grafting using cone beam computed tomography. Cleft Palate Craniofac J 46: 503–511.
- Miyamoto J, Nakajima T (2010) Anthropometric evaluation of complete unilateral cleft lip nose with cone beam CT in early childhood. J Plast Reconstr Aesthet Surg 63: 9–14.
- Oberoi S, Gill P, Chigurupati R, Hoffman WY, Hatcher DC, et al. (2010) Three-dimensional assessment of the eruption path of the canine in individuals with bone-grafted alveolar clefts using cone beam computed tomography. Cleft Palate Craniofac J 47: 507–512.
- Shirota T, Kurabayashi H, Ogura H, Seki K, Maki K, et al. (2010) Analysis of bone volume using computer simulation system for secondary bone graft in alveolar cleft. Int J Oral Maxillofac Surg 39: 904–908.
- Li F, Wang JG (2011) Measurement of tooth length of upper canines in complete unilateral cleft lip and palate patients with cone-beam computed tomography. Hua Xi Kou Qiang Yi Xue Za Zhi 29: 161–163, 167.
- Contreras V, Carrasco-Labra A, Andrews N, Brignardello-Petersen R, Pantoja R (2011) Morphological study of the inferior meatus in three planes in patients with operated unilateral clefts. J Maxilo 33: 105–108.
- Veli I, Uysal T, Ucar FI, Eruz M, Ozer T (2011) Cone-beam computed tomography assessment of mandibular asymmetry in unilateral cleft lip and palate patients. Korean J Orthod 41: 431–439.
- Cheung T, Oberoi S (2012) Three dimensional assessment of the pharyngeal airway in individuals with non-syndromic cleft lip and palate. PLoS ONE 7: e43405.
- Garib DG, Yatabe MS, Ozawa TO, da Silva Filho OG (2012) Alveolar bone morphology in patients with bilateral complete cleft lip and palate in the mixed dentition: cone beam computed tomography evaluation. Cleft Palate Craniofac J 49: 208–14.
- Leenarts CMR, Bartzela TN, Bronkhorst EM, Semb G, Shaw WC, et al. (2012) Photographs of dental casts or digital models: Rating dental arch relationships in bilateral cleft lip and palate. Int J Oral Maxillofac Surg 41: 180–185.
- Li JT, Shi B, Liu K, Zheng Q (2012) A preliminary study on the hard-soft tissue relationships among unoperated secondary unilateral cleft nose deformities. Oral Surg Oral Med Oral Pathol Oral Radiol 113: 300–307.
- Miyamoto J, Miyamoto S, Nagasao T, Nakajima T, Kishi K (2012) Anthropometric evaluation of bilateral cleft lip nose with cone beam computed tomography in early childhood: Estimation of nasal tip collapse. J Plast Reconstr Aesthet Surg 65: 169–74.
- Padricelli G, Monsurro A, Grassia V, Perillo L (2012) The frequency of dental anomalies in subjects with cleft lip and palate. Mondo Ortodontico 37: 46–55.
- Quereshy FA, Barnum G, Demko C, Horan M, Palomo JM, et al. (2012) Use of cone beam computed tomography to volumetrically assess alveolar cleft defects-preliminary results. J Oral Maxillofac Surg 70: 188–191.
- Trindade-Suedam IK, da Silva Filho OG, Carvalho RM, de Souza Faco RA, Calvo AM, et al. (2012) Timing of alveolar bone grafting determines different outcomes in patients with unilateral cleft palate. J Craniofac Surg 23: 1283– 1286.
- Yoshihara M, Terajima M, Yanagita N, Hyakutake H, Kanomi R, et al. (2012) Three-dimensional analysis of the pharyngeal airway morphology in growing

Japanese girls with and without cleft lip and palate. Am J Orthod Dentofac Orthop 141(4 SUPPL): S92–S101.

- Zhou W, Li W, Lin J, Liu D, Xie X, et al. (2013) Tooth Lengths of the Permanent Upper Incisors in Patients with Cleft Lip and Palate Determined with Cone Beam Computed Tomography. Cleft Palate Craniofac J 50: 88–95.
- Yamawaki Y, Nishiniura Y, Suzuki Y (1999). Eustachian tube cartilage and medial movement of lateral pharyngeal wall on phonation. Plast Reconstr Surg 104: 350–356.
- Ozgur F, Tuncbilek G, Cila A (2000) Evaluation of velopharyngeal insufficiency with magnetic resonance imaging and nasoendoscopy. Ann Plast Surg 44: 8–13.
- Vadodaria S, Goodacre TE, Anslow P (2000). Does MRI contribute to the investigation of palatal function? Br J Plast Surg 53: 191–199.
- Sehhati-Chafai-Leuwer S, Wenzel S, Bschorer R, Seedorf H, Kucinski T, et al. (2006) Pathophysiology of the Eustachian tube - relevant new aspects for the head and neck surgeon. J Craniomaxillofac Surg. 34: 351–4.
- Atik B, Bekerecioglu M, Tan O, Etlik O, Davran R, et al. (2008) Evaluation of dynamic magnetic resonance imaging in assessing velopharyngeal insufficiency during phonation. J Craniofac Surg 19: 566–572.
- Tian W, Yin H, Li Y, Zhao S, Zheng Q, Shi B (2010) Magnetic resonance imaging assessment of velopharyngeal structures in Chinese children after primary palatal repair. J Craniofac Surg 21: 568–77.
- Tian W, Li Y, Yin H, Zhao SF, Li S, et al. (2010) Magnetic resonance imaging assessment of velopharyngeal motion in Chinese children after primary palatal repair. J Craniofac Surg 21: 578–587.
- Ras F, Habets LLMH, Van Ginkel FC, Prahl-Andersen B (1994) Facial leftright dominance in cleft lip and palate: Three-dimension evaluation. Cleft Palate Craniofac J 31: 461–465.
- Ras F, Habets LLMH, Van Ginkel FC, Prahl-Andersen B (1994) Threedimensional evaluation of facial asymmetry in cleft lip and palate. Cleft Palate Craniofac J 31: 116–121.
- Ras F, Habets LL, van Ginkel FC, Prahl-Andersen B (1995) Method for quantifying facial asymmetry in three dimensions using stereophotogrammetry. Angle Orthod 65: 233–9.
- 102. Ras F, Habets LLMH, Van Ginkel FC, Prahl-Andersen B (1995) Longitudinal study on three-dimensional changes of facial asymmetry in children between 4 to 12 years of age with unilateral cleft lip and palate. Cleft Palate Craniofac J 32: 463–468.
- Al-Omari I, Millett DT, Ayoub A, Bock M, Ray A, et al. (2003) An appraisal of three methods of rating facial deformity in patients with repaired complete unilateral cleft lip and palate. Cleft Palate Craniofac J 40: 530–537.
- Proff P, Weingartner J, Rottner K, Bayerlein T, Schoebel S, et al. (2006) Functional 3-D analysis of patients with unilateral cleft of lip, alveolus and palate (UCLAP) following lip repair. J Cranio Maxillofac Surg (SUPPL. 2): 26– 30.
- Devlin MF, Ray A, Raine P, Bowman A, Ayoub AF (2007) Facial symmetry in unilateral cleft lip and palate following alar base augmentation with bone graft: a three-dimensional assessment. Cleft Palate Craniofac J 44: 391–395.
- Grewal NS, Kawamoto HK, Kumar AR, Correa B, Desrosiers AE 3rd, et al. (2009) Correction of secondary cleft lip deformity: the whistle flap procedure. Plast Reconstr Surg 124: 1590–1598.
- 107. Bugaighis I, O'Higgins P, Tiddeman B, Mattick C, Ben Ali O, et al. (2010) Three-dimensional geometric morphometrics applied to the study of children with cleft lip and/or palate from the North East of England. Eur J Orthod 32: 514–521.
- Hoefert CS, Bacher M, Herberts T, Krimmel M, Reinert S, et al. (2010) 3D soft tissue changes in facial morphology in patients with cleft lip and palate and class III mal occlusion under therapy with rapid maxillary expansion and delaire facemask. J Orofac Orthop 71: 136–151.
- 109. Hoefert CS, Bacher M, Herberts T, Krimmel M, Reinert S, et al. (2010) Implementing a superimposition and measurement model for 3D sagittal analysis of therapy-induced changes in facial soft tissue: a pilot study. J Orofac Orthop 71: 221–234.
- Tanikawa C, Takada K, van Aalst J, Trotman CA (2010) Objective threedimensional assessment of lip form in patients with repaired cleft lip. Cleft Palate Craniofac J 47: 611–622.
- 111. van Loon B, Maal TJ, Plooij JM, Ingels KJ, Borstlap WA, et al. (2010) 3D Stereophotogrammetric assessment of pre- and postoperative volumetric changes in the cleft lip and palate nose. Int J Oral Maxillofac Surg 39: 534– 540.
- 112. Ayoub A, Bell A, Simmons D, Bowman A, Brown D, et al (2011) 3D Assessment of Lip Scarring and Residual Dysmorphology Following Surgical Repair of Cleft Lip and Palate: A Preliminary Study. Cleft Palate Craniofac J 48: 379–387.
- Clark SL, Teichgraeber JF, Fleshman RG, Shaw JD, Chavarria C, et al. (2011).
 "Long-term treatment outcome of presurgical nasoalveolar molding in patients with unilateral cleft lip and palate." J Craniofac Surg 22: 333–336.
- 114. Kau CH, Medina L, English JD, Xia J, Gateno J, et al. (2011) A comparison between landmark and surface shape measurements in a sample of cleft lip and palate patients after secondary alveolar bone grafting. Orthodontics (Chic.) 12: 188–195.
- Krimmel M, Schuck N, Bacher M, Reinert S (2011) Facial surface changes after cleft alveolar bone grafting. J Oral Maxillofac Surg 69: 80–83.

- Sander M, Daskalogiannakis J, Tompson B, Forrest C (2011) Effect of alveolar bone grafting on nasal morphology, symmetry, and nostril shape of patients with unilateral cleft lip and palate. Cleft Palate Craniofac J 48: 20–27.
- Oh TS, Choi JW, Koh KS (2011) Upper lip asymmetry perception using threedimensional anthropometry in patients with unilateral cleft lip deformity. J Craniofac Surg 22: 2080–2083.
- Zreaqat M, Hassan R, Halim AS (2012) Facial dimensions of Malay children with repaired unilateral cleft lip and palate: A three dimensional analysis. Int J Oral Maxillofac Surg 41: 783–788.
- 119. Miilar K, Bell A, Bowman A, Brown D, Lo TW, et al. (2013) Psychological status as a function of residual scarring and facial asymmetry after surgical repair of cleft lip and palate. Cleft Palate Craniofac J 50(2): 150–7.
- Stewart A, McCance AM, James DR, Moss JP (1996) Three-dimensional nasal changes following maxillary advancement in cleft patients. Int J Oral Maxillofac Surg 25: 171–177.
- 121. McCance AM, Moss JP, Fright WR, Linney AD, James DR (1997) Threedimensional analysis techniques - Part 1: Three-dimensional soft-tissue analysis of 24 adult cleft palate patients following Le Fort I maxillary advancement: A preliminary report. Cleft Palate Craniofac J 34: 36–45.
- 122. Bennun RD, Perandones C, Sepliarsky VA, Chantiri SN, Ines Ulfe Aguirre M, et al. (1999) Nonsurgical correction of nasal deformity in unilateral complete cleft lip: A 6-year follow-up. Plast Reconstr Surg 104: 616–630.
- Duffy S, Noar JH, Evans RD, Sanders R (2000) Three-dimensional analysis of the child cleft face. Cleft Palate Craniofac J 37: 137–144.
- Honda Y, Suzuki A, Nakamura N, Ohishi M (2002) Relationship between primary palatal form and maxillofacial growth in Japanese children with unilateral cleft lip and palate: infancy to adolescence. Cleft Palate Craniofac J 39: 527–534.
- Mori A, Nakajima T, Kaneko T, Sakuma H, Aoki Y (2005) Analysis of 109 Japanese children's lip and nose shapes using 3-dimensional digitizer. Brit J Plast Surg 58: 318–329.
- 126. Nakamura N, Suzuki A, Takahashi H, Honda Y, Sasaguri M, et al. (2005) A longitudinal study on influence of primary facial deformities on maxillofacial growth in patients with cleft lip and palate. Cleft Palate Craniofac J 42: 633– 640.
- 127. Schwenzer-Zimmerer K, Chaitidis D, Berg-Boerner I, Krol Z, Kovacs L, et al. (2008) Quantitative 3D soft tissue analysis of symmetry prior to and after unilateral cleft lip repair compared with non-cleft persons (performed in Cambodia). J Craniomaxillofac Surg 36: 431–438.
- Schwenzer-Żimmerer K, Chaitidis D, Boerner I, Kovacs L, Schwenzer NF, et al. (2008) Systematic contact-free 3D topometry of the soft tissue profile in cleft lips. Cleft Palate Craniofac J 45: 607–613.
- Meyer-Marcotty P, Stellzig-Eisenhauer A (2009) Dentofacial self-perception and social perception of adults with unilateral cleft lip and palate. J Orofac Orthop 70: 224–236.
- 130. Smahel Z, Veleminska J, Trefny P, Mullerova Z (2009) Three-dimensional morphology of the palate in patients with bilateral complete cleft lip and palate at the stage of permanent dentition. Cleft Palate Craniofac J 46: 399–408.
- 131. Meyer-Marcotty P, Alpers GW, Gerdes AB, Stellzig-Eisenhauer A (2010) Impact of facial asymmetry in visual perception: a 3-dimensional data analysis. Am J Orthod Dentofacial Orthop 137: 168 e161–168.
- 132. Nakamura N, Okawachi T, Nishihara K, Hirahara N, Nozoe E (2010) Surgical technique for secondary correction of unilateral cleft lip-nose deformity: clinical and 3-dimensional observations of preoperative and postoperative nasal forms. J Oral Maxillofac Surg 68: 2248–2257.
- 133. Vasiliauskas A, Sidlauskas A, Saferis V, Adaskevicius R, Linkeviciene L (2010) Applications of 3D Maxillary Dental Arch Scanning for Mathematical Prediction of Orthodontic Treatment need for Complete Unilateral Cleft Lip and Palate Patients. Elektronika Ir Elektrotechnika: 107–112.
- 134. Wojtaszek-Slominska A, Renkielska A, Dobke M, Gosman A, Slominski W (2010) Orthodontic characteristics of maxillary arch deficiency in 5-year-old patients undergoing unilateral cleft lip and palate repair with and without early gingivoplasty. J Craniomaxillofac Surg 38: 155-159.
- 135. Meyer-Marcotty P, Kochel J, Boehm H, Linz C, Klammert U, et al. (2011) Face perception in patients with unilateral cleft lip and palate and patients with severe Class III malocclusion compared to controls. J Craniomaxillofacial Surg 39: 158–163.
- 136. Nakamura N, Okawachi T, Nozoe E, Nishihara K, Matsunaga K (2011) Three-dimensional analyses of nasal forms after secondary treatment of bilateral cleft lipnose deformity in comparison to those of healthy young adults. J Oral Maxillofacial S 69: e469–e481.
- 137. Nakamura N, Sasaguri M, Okawachi T, Nishihara K, Nozoe E (2011) Secondary correction of bilateral cleft lip nose deformity - Clinical and threedimensional observations on pre- and postoperative outcome. J Craniomaxillofac Surg 39: 305–312.
- Okawachi T, Nozoe E, Nishihara K, Nakamura N (2011) 3-dimensional analyses of outcomes following secondary treatment of unilateral cleft lip nose deformity. J Oral Maxillofac Surg 69: 322–332.
- 139. Bejdová S, Krajíček V, Peterka M, Trefný P, Velemínská J (2012) Variability in palatal shape and size in patients with bilateral complete cleft lip and palate assessed using dense surface model construction and 3D geometric morphometrics. J Craniomaxillofac Surg 40: 201–8.
- Dogan S, Olmez S, Semb G (2012) Comparative assessment of dental arch relationships using goslon yardstick in patients with unilateral complete cleft lip

and palate using dental casts, two-dimensional photos, and three-dimensional images. Cleft Palate Craniofac J. 49: 347–51.

- 141. Chawla O, Atack NE, Deacon S, Leary SD, Ireland AJ, et al. (2013) Threedimensional digital models for rating dental arch relationships in unilateral cleft lip and palate. Cleft Palate Craniofac J 50: 182–6.
- Kilpelainen PV, Laine-Alava MT (1996) Palatal asymmetry in cleft palate subjects. Cleft Palate Craniofac J 33: 483–488.
- Kilpelainen PV, Laine-Alava MT, Lammi S (1996). Palatal morphology and type of clefting. Cleft Palate Craniofac J 33: 477–482.
- Maull DJ, Grayson BH, Cutting CB, Brecht LL, Bookstein FL, et al. (1999). Long-term effects of nasoalveolar molding on three-dimensional nasal shape in unilateral clefts. Cleft Palate Craniofac J 36: 391–397.
- Kratzsch H, Opitz C (2000) Investigations on the palatal rugae pattern in cleft patients. Part II: Changes in the distances from the palatal rugae to maxillary points. J Orofac Orthop 61: 421–431.
- Kratzsch H, Opitz C (2000) Investigations on the palatal rugae pattern in cleft patients. Part I: A morphological analysis. J Orofac Orthop 61: 305–317.
- Trotman CA, Faraway JJ, Essick GK (2000) Three-dimensional nasolabial displacement during movement in repaired cleft lip and palate patients. Plast Reconstr Surg 105: 1273–1283.
- 148. Russell KA, Waldman SD, Tompson B, Lee JM (2001) Nasal morphology and shape parameters as predictors of nasal esthetics in individuals with complete unilateral cleft lip and palate. Cleft Palate Craniofac J 38: 476–485.
- 149. Ferrario VF, Sforza C, Dellavia C, Tartaglia GM, Colombo A, et al. (2003) A quantitative three-dimensional assessment of soft tissue facial asymmetry of cleft lip and palate adult patients. J Craniofac Surgery 14: 739–746.
- 150. Ferrario VF, Sforza C, Dellavia C, Tartaglia GM, Sozzi D, et al. (2003) A quantitative three-dimensional assessment of abnormal variations in facial soft tissues of adult patients with cleft lip and palate. Cleft Palate Craniofac J 40: 544–549.
- Ferrario VF, Sforza C, Dellavia C, Vizzotto L, Caru A (2003) Threedimensional nasal morphology in cleft lip and palate operated adult patients. Ann Plast Surg 51: 390–397.
- Ferrario VF, Sforza C, Tartaglia GM, Sozzi D, Caru A (2003) Threedimensional lip morphometry in adults operated on for cleft lip and palate. Plast Reconstr Surg 111: 2149–2156.
- 153. Smahel Z, Trefny P, Formanek P, Mullerova Z, Peterka M (2003) Three-Dimensional Morphology of the Palate in Subjects with Isolated Cleft Palate at the Stage of Permanent Dentition. Cleft Palate Craniofac J 40: 577–584.

- 154. Smahel Z, Trefny P, Formanek P, Mullerova Z, Peterka M (2004) Threedimensional morphology of the palate in subjects with unilateral complete cleft lip and palate at the stage of permanent dentition. Cleft Palate Craniofac J 41: 416–423.
- 155. Bilwatsch S, Kramer M, Hacusler G, Schuster M, Wurm J, et al. (2006) Nasolabial symmetry following Tennison-Randall lip repair: A three-dimensional approach in 10-year-old patients with unilateral clefts of lip, alveolus and palate. J Craniomaxillofac Surg 34: 253–262.
- 156. Stauber I, Vairaktaris E, Holst A, Schuster M, Hirschfelder U, et al. (2008) Three-dimensional analysis of facial symmetry in cleft lip and palate patients using optical surface data. J Orofac Orthop 69: 268–282.
- Krey KF, Borngen J, Dannhauer KH (2009) Three-dimensional analysis of the deciduous dentition of patients with bilateral cleft lip and palate and delayed cleft closure. Journal of Orofacial Orthopedics 70: 237–246.
- Trotman CA, Faraway JJ, Phillips C, Van Aalst J (2010) Effects of lip revision surgery in cleft lip/palate patients. J Dent Res 89: 728–732.
- Russell KA, Milne AD, Varma D, Josephson K, Lee JM (2011) Threedimensional morphologic nasal surface characteristics that predict the extremes of esthetics in patients with repaired cleft lip and palate. Cleft Palate Craniofac J 48: 28–37.
- European Commission (2012) Radiation protection no 172. Cone beam CT for dental and maxillofacial radiology (evidence based guidelines). Available: http://www.sedentexct.eu/files/radiation_protection_172.pdf. Accessed 2014 Mar 16.
- Lagravere MO, Major PW, Flores-Mir C (2005) Long-term skeletal changes with rapid maxillary expansion: a systematic review. Angle Orthod 75: 1046– 1052.
- Sanderson S, Tatt ID, Higgins JP (2007) Tools for assessing quality and susceptibility to bias in observational studies in epidemiology: a systematic review and annotated bibliography. Int J Epidemiol 36: 666–676.
- Stang A (2010) Critical evaluation of the Newcastle-Ottawa scale for the assessment of the quality of nonrandomized studies in meta-analyses Eur J Epidemiol. 2010;25: 603–605.
- Clark HD, Wells GA, Huet C, McAlister FA, Salmi LR, et al. (1999) Assessing the quality of randomized trials: reliability of the Jadad scale. Control Clin Trials. 20: 448–452.