



# Case Report: Carcinoma en Cuirasse in a Middle-Aged Woman Mimicking Postirradiation Morphea

Haiqing Wang<sup>1</sup>, Chengbei Bao<sup>1</sup>, Ting Gong<sup>2\*</sup> and Chao Ji<sup>1\*</sup>

<sup>1</sup> Department of Dermatology, The First Affiliated Hospital of Fujian Medical University, Fuzhou, China, <sup>2</sup> Central Laboratory, The First Affiliated Hospital of Fujian Medical University, Fuzhou, China

Breast carcinoma en cuirasse (CeC) is an extremely rare form of cutaneous metastases of breast cancer, characterized by diffuse sclerodermoid induration of the skin. It may be difficult to distinguish CeC from some skin diseases, including postirradiation morphea, inflammatory breast cancer, radiation dermatitis, and other cutaneous metastases, but it can be easily discerned by histology. Because of the small number of documented cases, the treatment consensus has not been clearly defined. Here, we show a 45-year-old woman with grade III infiltrating ductal carcinoma manifesting as CeC to the chest wall. Early diagnosis and treatment are essential to prevent the catastrophic natural progression of this rare malignancy.

Keywords: carcinoma en cuirasse, breast cancer, cutaneous metastases, postirradiation morphea, radiation dermatitis

# **OPEN ACCESS**

## Edited by:

Yazid Belkacemi, Hôpitaux Universitaires Henri Mondor, France

#### Reviewed by:

John E. Mignano, Tufts University School of Medicine, United States Tasleem Arif, Ellahi Medicare Clinic, Srinagar, India

#### \*Correspondence:

Ting Gong derma123@126.com Chao Ji jichaofy@fjmu.edu.cn

#### Specialty section:

This article was submitted to Radiation Oncology, a section of the journal Frontiers in Oncology

Received: 26 July 2021 Accepted: 29 September 2021 Published: 21 October 2021

#### Citation:

Wang H, Bao C, Gong T and Ji C (2021) Case Report: Carcinoma en Cuirasse in a Middle-Aged Woman Mimicking Postirradiation Morphea. Front. Oncol. 11:747123. doi: 10.3389/fonc.2021.747123

## INTRODUCTION

Carcinoma en cuirasse (CeC), also known as scirrhous carcinoma (1), is a rare form of cutaneous metastasis of breast cancer. It appears as diffuse cutaneous and subcutaneous carcinomatous infiltration of the mammary region that may invade the chest wall and abdomen (2). In most cases, CeC tends to develop after the initial intervention of the primary tumor (3). Due to the rarity of cases, clinical data on this type of malignancy are limited. This makes differentiating CeC from other skin disorders or other cutaneous metastases hard. We describe here a case of a patient who developed CeC and discuss the literature about clinical manifestation, differential diagnosis, and treatment approach of this aggressive malignancy.

# **CASE REPORT**

A 45-year-old female presented in August 2017 with an enlarging right breast mass. She was nulliparous with a 20-pack-year smoking history. Fine-needle aspiration and excisional biopsy were consistent with grade III infiltrating ductal carcinoma. She received several cycles of radio- and chemotherapy followed by right modified radical mastectomy. In May 2021, she was referred to us with a painful, sclerodermoid lesion over the chest wall. On examination, the chest wall and abdomen were diffusely indurated with erythematous nodules coalescing into diffuse sclerodermoid plaques in a background of erythema, and the right upper arm was also involved (**Figure 1**). On the

1

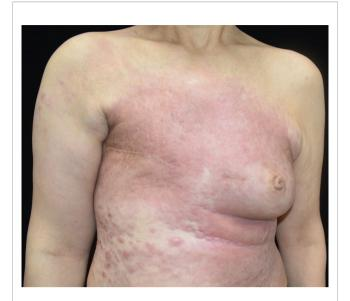

FIGURE 1 | Clinical picture of the patient. Elevated, keloid-like, fine nodules coalescing into diffuse sclerodermoid plaques in a background of erythema were found on the right upper arm, chest wall, and abdomen.

basis of her previous history of radiotherapy as well as the current clinical presentation, a diagnosis of postirradiation morphea was firstly considered.

A biopsy of chest lesion showed a proliferation of monomorphous atypical tumor cells with a cytoplasm rich in vacuoles, presenting a single-file pattern or in small clusters (**Figures 2A, B**). Immunohistochemical staining revealed atypical cells were positive for cytokeratin 7 and estrogen

receptor, but cytokeratin 20, progesterone receptor, and GCDFP-15 were negative (**Figures 2C, D**). Taken together, the clinical and histopathological findings were consistent with CeC. Bone and computed tomography scans of the chest and abdomen showed no distant disease. She was referred to the oncology department and received palliative treatment with carboplatin and gemcitabine, at the time of writing this case.

# **DISCUSSION**

Breast cancer is the most frequently diagnosed malignancy in women throughout the world (4), and cutaneous metastasis of breast cancer is associated with advanced stage of cancer and poorer prognosis (5). Median survival of cutaneous metastases in breast cancer patients was 13.8 months with a 3.1% 10-year survival rate (6).

CeC is a rare clinicopathologic type of skin metastasis with a few cases reported to date. It is more common in patients with tumor recurrence after mastectomy, radiation, or chemotherapy and characterized by diffuse sclerodermoid induration of the skin (7). The clinical presentation of CeC includes two stages. It begins to manifest as scattered, flesh-colored nodules in a background of erythematous skin surface and eventually coalesces into a sclerodermoid plaque (8).

The specific clinical manifestations of CeC lead to confusion with some skin diseases, including postirradiation morphea, inflammatory breast cancer, radiation dermatitis, and other cutaneous metastases. Postirradiation morphea is an uncommon complication after radiation therapy which often demonstrates as an erythematous indurated plaque and may be mistaken for metastatic carcinoma (9). In the beginning, postirradiation morphea was listed

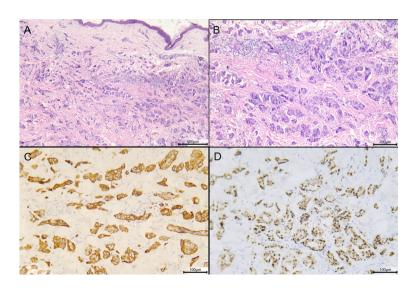

**FIGURE 2** | Skin histopathology of the patient. **(A, B)** Biopsy specimen of the chest showed single files or small clusters of monomorphous atypical cells with a cytoplasm rich in vacuoles seen in the dermis **[(A)** hematoxylin and eosin, ×50; **(B)** hematoxylin and eosin, ×100]. **(C, D)** Immumohistochemical staining showed the tumor cells were CK7+ **(C)** and ER+ **(D)** (×200).

as diagnostic consideration; however, it can be discerned by histology. Histopathologically, it is characterized by thick collagen bundles, loss of adventitial fat, and atrophic eccrine glands, and unlike findings in CeC, there is no atypical tumor cell infiltrate. Radiation dermatitis and inflammatory breast cancer are associated with inflammatory changes distinct from CeC (10).

There is no treatment consensus for CeC due to the rarity of this type of malignancy, but it has been reported that chemotherapy, local irradiation, skin graft, hormonal antagonists, and non-steroidal anti-inflammatory drug therapy showed some success (5, 11, 12).

We hereby report a case of CeC developing as a presentation of invasive ductal breast cancer to highlight the phenomenon of cutaneous metastasis. The diagnosis of CeC relies on clinical and histopathologic features to distinguish it from other entities described herein. Although rare, early detection, diagnosis, and intervention of CeC are critical for dermatologists.

## DATA AVAILABILITY STATEMENT

The original contributions presented in the study are included in the article/**Supplementary Material**. Further inquiries can be directed to the corresponding authors.

## REFERENCES

- Kurashige Y, Kurashige K, Nagatani T, Hayashi M. Primary Breast Carcinoma En Cuirasse Derived From Invasive Lobular Carcinoma: The First Case Report. J Dermatol (2014) 41(12):1122-3. doi: 10.1111/1346-8138.12671
- Oliveira GM, Zachetti DB, Barros HR, Tiengo A, Romiti N. Breast Carcinoma En Cuirasse-case Report. *Bras Dermatol* (2013) 88(4):608–10. doi: 10.1590/ abd1806-4841.20131926
- 3. Siddiqui MA, Zaman MN. Primary Carcinoma En Cuirasse. *J Am Geriatr Soc* (1996) 44(2):221–2. doi: 10.1111/j.1532-5415.1996.tb02455.x
- Fahad Ullah M. Breast Cancer: Current Perspectives on the Disease Status. Adv Exp Med Biol (2019) 1152:51–64. doi: 10.1007/978-3-030-20301-6\_4
- Reich A, Samotij D, Szczęch J, Woźniak Z, Szepietowski J. Carcinoma En Cuirasse as an Initial Manifestation of Inflammatory Breast Cancer. Postepy Dermatol Alergol (2016) 33(2):142–5. doi: 10.5114/pdia.2015.48069
- Schoenlaub P, Sarraux A, Grosshans E, Heid E, Cribier B. Survie Après Métastases Cutanées: Étude De 200 Cas [Survival After Cutaneous Metastasis: A Study of 200 Cases]. Ann Dermatol Venereol (2001) 128 (12):1310-5.
- Alani A, Roberts G, Kerr O. Carcinoma En Cuirasse. BMJ Case Rep (2017). doi: 10.1136/bcr-2017-222121
- Xu P, Tan C. Primary Breast Carcinoma En Cuirasse. J Dtsch Dermatol Ges (2016) 14(6):614–6. doi: 10.1111/ddg.12877
- Morganroth PA, Dehoratius D, Curry H, Elenitsas R. Postirradiation Morphea: A Case Report With a Review of the Literature and Summary of the Clinicopathologic Differential Diagnosis. Am J Dermatopathol (2010) 32:509–13. doi: 10.1097/DAD.0b013e3181cb3fdd

## **ETHICS STATEMENT**

The studies involving human participants were reviewed and approved by the Medical Technology Clinical Application Ethics Committee of the First Affiliated Hospital of Fujian (No. [2021] 105). Written informed consent was obtained from the individual(s) for the publication of any potentially identifiable images or data included in this article.

#### **AUTHOR CONTRIBUTIONS**

HW and CB were responsible for collecting the clinical data and drafting the article. CJ and TG took charge of revising the article. All authors contributed to the article and approved the submitted version.

## SUPPLEMENTARY MATERIAL

The Supplementary Material for this article can be found online at: https://www.frontiersin.org/articles/10.3389/fonc.2021. 747123/full#supplementary-material

- Whitaker-Worth DL, Carlone V, Susser WS, Phelan N, Grant-Kels JM. Dermatologic Diseases of the Breast and Nipple. J Am Acad Dermatol (2000) 43(5 Pt 1):733–51; quiz 752-4. doi: 10.1067/mjd.2000.109303
- Lauren CT, Antonov NK, McGee JS, de Vinck DC, Hibshoosh H, Grossman ME. Carcinoma En Cuirasse Caused by Pleomorphic Lobular Carcinoma of the Breast in a Man. JAAD Case Rep (2016) 2(4):317–9. doi: 10.1016/j.jdcr.2016.06.006
- Vernon CC, Hand JW, Field SB, Machin D, Whaley JB, van der Zee J, et al. Radiotherapy With or Without Hyperthermia in the Treatment of Superficial Localized Breast Cancer: Results From Five Randomized Controlled Trials. International Collaborative Hyperthermia Group. *Int J Radiat Oncol Biol Phys* (1996) 35(4):731–44. doi: 10.1016/0360-3016(96)00154-X

**Conflict of Interest:** The authors declare that the research was conducted in the absence of any commercial or financial relationships that could be construed as a potential conflict of interest.

**Publisher's Note:** All claims expressed in this article are solely those of the authors and do not necessarily represent those of their affiliated organizations, or those of the publisher, the editors and the reviewers. Any product that may be evaluated in this article, or claim that may be made by its manufacturer, is not guaranteed or endorsed by the publisher.

Copyright © 2021 Wang, Bao, Gong and Ji. This is an open-access article distributed under the terms of the Creative Commons Attribution License (CC BY). The use, distribution or reproduction in other forums is permitted, provided the original author(s) and the copyright owner(s) are credited and that the original publication in this journal is cited, in accordance with accepted academic practice. No use, distribution or reproduction is permitted which does not comply with these terms.