Check for updates

OPEN ACCESS

EDITED BY Guang-Zhong Wang, Shanghai Institute of Nutrition and Health (CAS), China

REVIEWED BY Helen He, Mount Sinai Hospital, United States Peicong Ge, Capital Medical University, China Lin Ma, Capital Medical University, China

*CORRESPONDENCE Peiguang Wang, wpg2370@163.com

SPECIALTY SECTION This article was submitted to Human and Medical Genomics, a section of the journal Frontiers in Genetics

RECEIVED 13 May 2022 ACCEPTED 21 July 2022 PUBLISHED 09 September 2022

CITATION

Wang Y, Song H, Yu L, Wu N, Zheng X, Liang B and Wang P (2022), A novel mutation in SPINK5 gene underlies a case of atypical Netherton syndrome. *Front. Genet.* 13:943264. doi: 10.3389/fgene.2022.943264

COPYRIGHT

© 2022 Wang, Song, Yu, Wu, Zheng, Liang and Wang. This is an open-access article distributed under the terms of the Creative Commons Attribution License (CC BY). The use, distribution or reproduction in other forums is permitted, provided the original author(s) and the copyright owner(s) are credited and that the original publication in this journal is cited, in accordance with accepted academic practice. No use, distribution or reproduction is permitted which does not comply with these terms.

A novel mutation in *SPINK5* gene underlies a case of atypical Netherton syndrome

Yu Wang^{1,2,3,4}, Hanqing Song^{1,2,3,4}, Lingling Yu^{1,2,3,4}, Nan Wu^{1,2,3,4}, Xiaodong Zheng^{1,2,3,4}, Bo Liang^{1,2,3,4} and Peiguang Wang^{1,2,3,4}*

¹Department of Dermatology, The First Affiliated Hospital, Anhui Medical University, Hefei, China, ²Institute of Dermatology, Anhui Medical University, Hefei, China, ³Key Laboratory of Dermatology, Anhui Medical University, Ministry of Education, Hefei, China, ⁴Provincial Laboratory of Inflammatory and Immune Mediated Diseases, Hefei, China

Netherton syndrome (NS, OMIM #256500) is a rare autosomal recessive disease characterized by a triad of congenital ichthyosiform erythroderma (CIE) or ichthyosis linearis circumflexa (ILC), trichorrhexis invaginata (TI), and atopic predisposition. The disease is caused by a mutation in the *SPINK5* gene (serine protease inhibitor of Kazal type 5) encoding LEKTI (lymphoepithelial Kazal type-related inhibitor). We performed whole-exome sequencing on one Chinese NS family and made genotype–phenotype correlation analysis on the patients clinically diagnosed with NS or congenital ichthyosis erythroderma. We identified a novel frameshift mutation c.2474_2475del (p.Glu825Glyfs*2) in the *SPINK5* gene. The N-terminal mutations of LEKT1 cause a severer phenotype, while the C-terminal mutations of LEKT1 are related to a milder phenotype. Our findings suggest that Netherton syndrome may be underestimated clinically, and our findings further expand the reservoir of *SPINK5* mutations in Netherton syndrome.

KEYWORDS

Netherton syndrome, SPINK5, congenital ichthyosiform erythroderma, mutation, phenotype

Introduction

Netherton syndrome (NS, OMIM #256500) was first described in 1958 by Earl Netherton. This disorder was characterized by a classical triad of congenital ichthyosiform erythroderma (CIE) or ichthyosis linearis circumflexa (ILC), trichorrhexis invaginata (TI), and atopic diathesis. The exact incidence of NS is unknown, but estimates range from 1:100,000 to 1:200,000 live births (Abdalrheem et al., 2020). Congenital ichthyosiform erythroderma is usually present at birth or shortly thereafter and manifests as generalized erythroderma with desquamation. Ichthyosis linearis circumflexa is characterized by migratory, serpiginous, erythematous patches with double-edged scales at the periphery. ILC is usually not permanent and can flare up after an interval (Hovnanian, 2013). The other common features of NS are recurrent infections, abnormal IgG level, bowel disease,

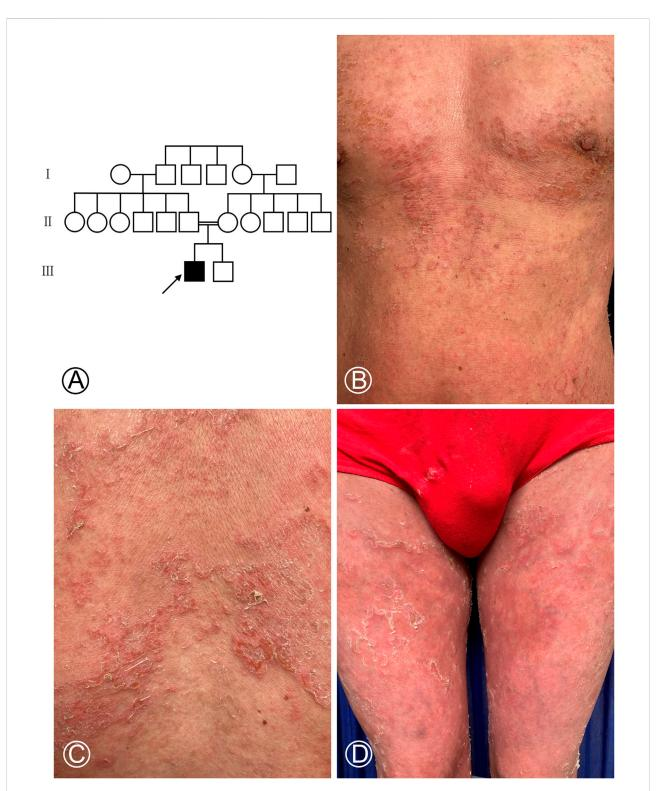

FIGURE 1

Pedigree chart of the NS-affected family and cutaneous manifestations of the proband. (A) Proband is marked with an arrow. Females were indicated by circles, while males were indicated by squares. The blackened symbol represented a diseased member. (B–D) Diffuse erythema covered with greyish white scales on the chest, abdomen, and both thighs and scattered multiple blisters in the chest.

hypernatremia, elevated IgE level, and low albuminemia (Śmigiel et al., 2017). NS is caused by a loss-of-function mutation of *SPINK5* (serine protease inhibitor of Kazal type 5) on chromosome 5q31-32 that encodes a lymphoepithelial Kazal-type related inhibitor (LEKTI) (Sarri et al., 2017; Herz-Ruelas et al., 2021). The LEKTI plays a critical role in maintaining skin barrier function and regulating the desquamation of keratinocytes (Chavanas et al., 2000; Flora and Smith, 2020).

Currently, there is no cure or satisfactory treatments for NS. Some modalities are used to relieve the disease, such as topical emollients, topical calcineurin inhibitors, narrowband ultraviolet B, psoralen plus UVA, topical or systemic corticosteroids, and topical or systemic acitretin (Lazaridou et al., 2009; Maatouk et al., 2012). Intravenous immunoglobulin and infliximab were attempted to treat a few NS patients with severe illness (Small and Cordoro, 2016; Roda et al., 2017).

Clinically, it is very difficult to distinguish atypical NS from congenital ichthyosiform erythroderma or other types of ichthyosis. Therefore, the mutation analysis of *SPINK5* gene is an important method in the diagnosis of atypical NS cases.

Case presentation

Ethical compliance

Following written informed consent, skin biopsies and hair samples were collected from the patient for histopathological examination and scanning electron microscope study at the Dermatology Clinic of The First Affiliated Hospital of Anhui Medical University, and blood samples were obtained from the patient and his family members for genetic analysis. This study was approved by the Ethics Committee of The First Affiliated Hospital of Anhui Medical University, and all procedures adhered to the principles of the Declaration of Helsinki.

Report

A 35-year-old male was admitted to our outpatient department for generalized erythema on his body with pruritus. The marriage of his parents was consanguineous. Some erythematous skin lesions were noted on his body 3 months after birth and gradually spread throughout the body with age. Sometimes, some blisters occurred. He denied a history of atopic dermatitis, asthma, or allergic rhinitis. Dermatological examination showed diffuse erythema with desquamation, and multiple flaccid vesicles over his whole body (Figure 1). His palms, soles, and oral mucosa were spared. His scalp hairs looked yellowish and lusterless and were easily plucked. His parents and younger brother lacked cutaneous abnormalities. However, his younger brother suffered from deafness since birth. Laboratory examination showed normal peripheral eosinophil counts and a significant increase in the serum IgE level with 749.95 IU/ mL (normal range <200 IU/mL). Biochemical tests and serum levels of IgG, IgA, and IgM were all within normal limits. The histopathology of a biopsy revealed remarkable hyperkeratosis, parakeratosis, hypergranulosis, and acanthosis, as well as dermal perivascular lymphocytic infiltrates (Figure 2). Under the scanning electron microscope, his hairs showed the absence of trichorrhexis invaginata/trichorrhexis nodosa. Some hair cuticles were damaged, deformed, and exfoliated on twothirds of the lower part of the hair shaft, while the hair cuticles were normal on the upper one-third of the hair shaft (Figure 2). Initially, we considered the diagnosis as bullous congenital ichthyosiform erythroderma (BCIE, OMIM #113800) based on the patient's history and clinical and histopathological findings. None of the mutations in the related genes (KRT1, KRT10, and KRT2e) was found by Sanger sequencing in this family. Subsequently, whole-exome sequencing was performed to screen out a homozygous frameshift mutation in SPINK5 gene, which was verified by Sanger sequencing. Although there was absence of trichorrhexis invaginata, the serum IgE level was significantly elevated, so this patient was finally diagnosed as affected by NS. According to the European guidelines for the management of congenital ichthyoses (Mazereeuw-Hautier et al., 2019), we recommended this patient be treated with oral acitretin, topical emollients, and topical corticosteroid ointment. Because the patient worried about adverse reactions to acitretin, he chose self-administered oral prednisone (10-15 mg/d) combined with topical emollients and topical corticosteroid ointment and maintained treatment for 6 months. The skin lesions on his chest and back improved significantly after 6 months of follow-up.

Methods

Peripheral blood collection and DNA extraction

After obtaining informed consent from all participants (including the proband, his parents, and his younger brother), EDTA-anticoagulated venous blood samples were collected from the patient and his family members for DNA analysis. DNA was extracted from peripheral blood with the use of the QIAamp DNA Mini kit (Qiagen, Valencia, CA, United States) according to the manufacturer's instructions. The DNA concentration was measured using the Qubit 3.0 Fluorometer (Invitrogen, Life Technologies, Van Allen Way, Carlsbad, CA, United States), and DNA that met the criteria was selected and stored at -80° C.

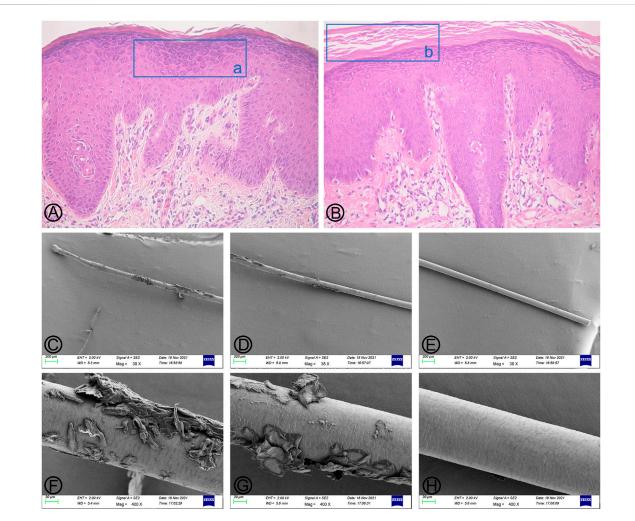

FIGURE 2

Findings of histopathological and hair scanning electron microscopy (SEM). (A,B) (HEx100) Marked hyperkeratosis, parakeratosis, hypergranulosis, and acanthosis, as well as dermal perivascular lymphocytic infiltrates. The blue box (a) indicates hypergranulosis, and the blue box (b) indicates hyperkeratosis. (C–E) (Magx38); (F–H) (Magx400) No characteristic bamboo hair was found under SEM. Some hair cuticles were damaged, deformed, and exfoliated in the two-thirds of the lower part of the hair shaft, while the hair cuticles were normal on the upper one-third of the hair shaft.

Mutation analysis of *KRT1*, *KRT10*, and *KRT2e* genes by Sanger sequencing

The mutations of *KRT1*, *KRT10*, and *KRT2e* genes in the proband, his parents, and his younger brother were analyzed by Sanger sequencing. Primers flanking all coding regions in *KRT1*, *KRT10*, and *KRT2e* were designed using Primer Premier 5.0 software (Primer Biosystems, Foster City, CA, United States). Primer sequences were provided in the supplementary data. The PCR system was configured, and the Veriti (ABI, Foster City, CA, United States) was set according to the standardized operation process, and the amplification was carried out according to the following conditions: 35 cycles of 30 s at 95°C; 30 s at 57°C; 120 s at 72°C. The reaction was ended with 20 min incubation at 72°C. PCR

products were detected by 1.5% agarose gel electrophoresis. The Gel & PCR Clean-Up Kit D2000 (Omega Bio-Tek, Norcross, GA, United States) operation instructions were followed to purify and recycle the product. PCR products purified from genomic DNA were sequenced using an ABI 3730XL DNA Analyzer (ABI, Foster City, CA, United States). The sequencing results were analyzed using Finch TV (Version 1.5).

Whole-exome sequencing

Since none of the mutations in *KRT1*, *KRT10*, or *KRT2e* genes was detected in the proband, his parents, or his younger brother, whole-exome sequencing (WES) was then performed on

this family to screen for the deleterious mutation of the pathogenic gene. The patient and his younger brother were selected for WES. Genomic DNA was randomly broken into DNA fragments of 150-250 bp using a Covaris ultrasonic disintegrator (Covaris, Inc., Woburn, Massachusetts, United States). DNA libraries were prepared by repairing the ends and adding the Y-junction at both ends of the connecting fragment after the A-tail. Liquid phase hybridization was performed by pooling DNA libraries and whole-exome probes. All exons were captured through NimbleGen (Roche NimbleGen, Inc., Basel, Switzerland) with streptavidin-coated magnetic beads. The library quality was tested after linear PCR amplification, and then qualified libraries were used for highthroughput sequencing. High-throughput sequencing was performed on the Illumina HiseqXTen platform (Illumina, San Diego, CA, United States) using 2 × 100 bp paired-end (Diociaiuti et al., 2016; Nijman et al., 2014).

Data analysis and interpretation

BWA-MEM was applied to compare the WES data with the HG19 version of the human genome. Quality control, variation comparison, variation identification, and annotation were performed on the raw data, and all possible pathogenic mutations were screened by comparison with allele frequency population databases such as ExAC database (http://exac.broad. institute.org/dbsnp), 1000 Genomes database (http://www.inter. nationalge.nome.org/data-portal/sample), and KEGG database (https://www.kegg.jp/). The frequency of the identified variant in the Asian population has to be equal to zero or less than 1% in all the databases used. The identified variation was assessed by browsing databases including NCBI dbSNP (http://www.ncbi.nlm.nih.gov/ SNP/), OMIM (http://www.omim.org/), HGMD (http://www. hgmd.cf.ac.uk/ac/index.php), and NCBI ClinVar (https://www. ncbi.nlm.nih.gov/ clinvar/). Combined with the phenotype of the proband, mutation interpretation was conducted according to the ACMG genetic variation classification criteria and guidelines.

Verification by Sanger sequencing

All reported mutations should be confirmed by Sanger sequencing, as false-positive results may occur with WES. When a mutation in the *SPINK5* gene was found by WES analysis, Sanger sequencing of *SPINK5* exons was performed in the proband, his parents, his younger brother, and 10 healthy controls independent of this family. PCR and Sanger sequencing of the *SPINK5* gene were performed using the aforementioned method to verify the genetic segregation pattern of this family. The sequences of primers used for validation sequencing were *SPINK5*-E25-26-Forward primer: GCCTGACTCTTGGAAAGA AA and *SPINK5*-E25-26-Reverse primer: CAGTTGTCACTG

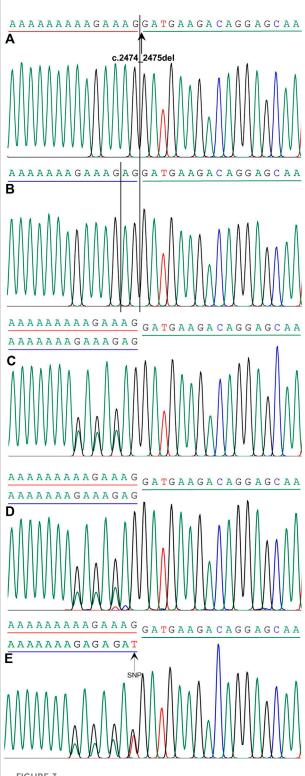

FIGURE 3

Mutation analysis of *SPINK5* gene in this family. **(A)** Homozygous frameshift mutation c.2474_2475del in *SPINK5* gene was identified in the proband. Reference sequencing of *SPINK5* gene in normal controls **(B)**, proband's younger brother **(C)**, his father **(D)**, and his mother **(E)**. Also, single nucleotide polymorphism (SNP) in the DNA sequence of the proband's mother was observed. GTTCTACA. The variation was identified by comparing with the reported cDNA reference sequences (GenBank Accession Number: NM_00112698, https://www.ncbi.nlm.nih.gov/genbank/). Also, Chromas (version 2.6.5) and PowerPoint were used to draw the sequence diagram of mutant genes (Figure 3).

Clinical and genetic data collection

To further analyze the genotype-phenotype correlation of NS syndrome, we searched "Netherton syndrome" and "mutation" from the PubMed\Embase\MEDLINE\LILACS\Cochrane database and collected 91 relevant literature works in the last decade. By deleting duplicate literature works, removing review articles, and reading titles, abstracts, and full texts, 23 literature works with definite mutation sites in NS patients were obtained. A total of 25 NS patients were reported in detail. We summarized the clinical and genetic data of patients with Netherton syndrome.

Results

Mutation analysis of *KRT1*, *KRT10*, and *KRT2e* genes

The Sanger sequencing showed none of the mutations in *KRT1*, *KRT10*, *or KRT2e* gene in the patient, his younger brother, and his parents.

WES and Sanger sequencing

We considered only substitutions, insertions, and deletions in the coding region, variants at canonical splicing sites in the noncoding region, and variations at canonical splicing sites, excluding variations with a minor allele frequency greater than 0.01 in different common and local resources. A homozygous frameshift mutation in the *SPINK5* gene (NM_001127698), c.2474_2475del (p.Glu825Glyfs*2) in exon 26, was identified after integrative analysis (Figure 3). The mutation was not present in ExAC, 1000 Genomes databases, KEGG databases, and others and leads to a frameshift and a premature stop codon. Sanger sequencing showed that this variation was not observed in other family members with normal skin phenotypes or in 10 healthy controls independent of this family. His parents and his younger brother were the heterozygous carriers of this mutation (Figure 3).

Clinical and genetic data analysis

The clinical and genetic data of 25 individuals with NS were summarized (Table 1). Only 12 (48%) patients exhibited the

classical triad of congenital ichthyosiform erythroderma (CIE) or ichthyosis linearis circumflexa (ILC), trichorrhexis invaginata (TI), and atopic diathesis. All patients showed scaly erythroderma. However, this condition was absent at birth in six patients. About half of the patients were presented with ILC. TI, atopic diathesis, and high IgE levels were observed in 20 (80%), 15 (60%), and 13 (52%) patients, respectively. Two patients died of skin barrier destruction and septicemia among 25 NS patients. However, their IgE levels were normal or mildly elevated, suggesting that the IgE levels are not correlated with the severity of the disease.

Genotype-phenotype correlation analysis

So far, more than 80 different mutations in the *SPINK5* gene have been reported. Most of the mutations in *SPINK5* responsible for the NS phenotype introduce a premature termination codon (PTC), resulting in a lack of detectable LEKTI expression (Zelieskova et al., 2020; Hovnanian, 2013). The phenotypes of NS were variable with manifestations from mild clinical signs to life-threatening complications, especially during the neonatal period. Some patients with truncated mutations located early in the coding sequence have a more severe phenotype, while the mutations in *SPINK5* gene that interrupt coding frames near the C-terminus may allow the retention of functional LEKTI fragments, leading to a milder phenotype.

Discussion

Netherton syndrome is a rare autosomal recessive disease with skin, hair, and immune abnormalities. The anomaly of the hair shaft is highly specific in NS patients, but the absence of this condition does not rule out the diagnosis of NS (Torchia and Schachner, 2011). The scalp hairs, eyebrows, or eyelashes may be lusterless, sparse, and brittle. Light microscopy examination almost always shows characteristic bamboo hair or trichorrhexis invaginata (TI), which refers to the cup-shaped protrusion of the distal part of the hair shaft toward the proximal part (Hovnanian, 2013). Hair examination is sometimes difficult because not every hair is affected. The eyebrows are considered a prior choice to visualize this abnormality (Bittencourt et al., 2015). In addition, a few patients with NS only have ichthyosis linearis circumflexa (ILC) but do not have the changes of trichorrhexis invaginata (TI) (Guerra et al., 2015; Özyurt et al., 2019).

Two-thirds of NS patients suffer from allergic diseases including atopic dermatitis, allergic asthma, allergic rhinitis, anaphylactic reactions to food, urticaria, and angioedema, as well as elevated serum IgE level and blood hypereosinophilia (Erden et al., 2020). Some severe comorbidities were also seen in a TABLE 1 Summary of the clinical phenotype and genotype from patients with Netherton syndrome.

	Age ¹	Sex	SE]	Diagnostic paramet	ers	LEKTI detection		Treatment							
										ILE/ CIE	TI	Atopic manifestation	Other systemic finding		Location (exon)	Pathogenic variant	Nucleotide change
1	3 years	М	+	ILC	+	E, EO, and H-IgE: 35,200 U/ml	-	NM	Exon 2	c.80A > G	p.Gln27Arg	Zhang et al. (2021)	IVIG therapy				
2	1 month	ND	+	CIE	ND	-	HN	NM	Exon 3	c.153delT	p.Gln52LysfsTer6	Tiryakioğlu et al. (2017)	Specially prepared ointments				
3	13 years	М	+	CIE	+	NM	NM	NM	Exon 4	c.238_239insG	p.Ala80fs	Schepis et al. (2019)	NM				
4	20 years	F	+	CIE	+	NM	NM	NM	Exon 4	c.238_239insG	p.Ala80fs	Schepis et al. (2019)	NM				
5	23 years	F	+	ILC	+	A, AR, FA, and H-IgE: 1,373 U/ml	-	NM	Exon 5 Exon 26	c.316_317delGA c.2468dupA	p.Asp106TrpfsTer7 p.Les824GlufsTer3	Kogut et al. (2015)	Topical calcineurin inhibitors and moisturizers				
6	18 years	F	+	ILC	+	H-IgE: 2,176 U/ml	-	Negative	Exon 5	c.318G > A	p.Asp106Ter	Xi-Bao et al. (2012)	NM				
7	6 months	F	+	CIE	+	FA and H-IgE: 708 U/ml	HN	NM	Exon 5 Exon 25	c.377_378delAT c.2368C > T	p.Tyr126Ter p.Arg790Ter	Konishi et al. (2014)	NM				
8	2 years	М	+	ILC	+	H-IgE: 528 U/ml	-	Negative	Exon 6 Exon 19	c.474G > A c.1732C > T	p.Gln158 = p.Arg578Ter	Numata et al. (2016)	NM				
9	6 years	F	-	CIE	+	FA	GR	NM	Exon 7	c.581_82delGT	p.Cys194fsTer4	Aydın et al. (2014)	Growth hormone therapy				
10	22 years	М	-	ILC	+	FA and H-IgE: 1,878 U/ml	-	NM	Exon 8 Exon 11	c.649C > T c.957_960dupTGGT	p.Arg217Ter p.Pro321TrpfsTer23	Alpigiani et al. (2012)	NM				
11	10 months	М	+	CIE	+	H-IgE: 951 U/ml	GR, HP, and IN	Negative	Exon 8	c.652C > T	p.Arg218Ter	Wang et al. (2021)	IVIG therapy, topical emollients, corticosteroid cream, and antibiotic cream				
12	11 months	F	-	CIE	+	-	GR, HN, IA, and IN	NM	Exon 11	c.995delT	p.Met332SerfsX43	Nevet et al. (2017)	Acitretin 1 mg/kg and topica humectants (death)				
13	10 years	М	+	ILC	+	E and H-IgE: >10,000U/ml	IN	NM	Exon 11	c.997C > T	p.Gln333Ter	Fong et al. (2011)	Topical emollients and corticosteroid cream				
14	5 years	F	-	ILC	+	_	IN	NM	Exon 13	c.1099dupT	p.Cys367Leufs*3	Konishi et al. (2014)	NM				
15	6 months	М	+	CIE	+	-	AN, HN, HP, IN, and SZ	Negative	Exon 25 Exon 13	c.2368C > T c.1111C > T	p.Arg790Ter p.Arg371X	Diociaiuti et al. (2013)	(Death)				
16	2 years	М	-	ILC	-	NM	NM	Negative	Exon 15 Intron 14	c.1258G > A c.1302+4A > T	p.Glu420Lys	Guerra et al. (2015)	Topical steroid				

10.3389/fgene.2022.943264

(Continued on following page)

	Age ¹	Sex	SE]	Diagnostic paramet	ers	LEKTI detection		Treatment			
						ILE/ CIE	ΤI	Atopic manifestation	Other systemic finding		Location (exon)	Pathogenic variant	Nucleotide change
17	15 years	М	+	CIE	ND	H-IgE: 10,700 U/ml	ALL and IN	NM	Exon 17	c.1530C > A	p.Cys510Ter	Skoczen et al. (2020)	Chemotherapy, topical emollients, and corticosteroid cream
18	2 years	М	+	ILC	+	-	GR, HN, HO, HP, and IN	NM	Exon 17	c.1530C > A	p.Cys510Ter	Zelieskova et al. (2020)	IVIG therapy
19	50 months	М	+	ILC	+	AO and H-IgE: 11,425 U/ml	-	Negative	Exon 19	c.1772delT	p.Leu591GlnfsTer124	Hannula-Jouppi et al. (2016)	Acitretin treatment showed no benefit
20	42 years	М	+	ILC	ND	E	IN and IVL	Negative	Exon 26	c.2468dupA	p.Les824GlufsTer3	Albluwi et al. (2020)	Topical emollients, antibiotic cream, and oral antibiotics
									Intron 4	c.283-2A > T			
21	6 moths	М	-	ILC	+	E, EO, and H-IgE: 453 U/ml	_	NM	Intron 5	c.410 +1G > A		Cicek et al. (2021)	Infliximab therapy
22	8 months	М	+	CIE	+	-	BH, HN, HO, and IN	NM	Intron 15	c.1431-12G > A		Śmigiel et al. (2017)	NM
									Intron 19	c.1816-1820 + 21delinsCT			
23	5 months	М	+	CIE	+	-	HN and HO	NM	Intron 17	c.1608-1G>a		Okulu et al. (2018)	ECMO support, topical Aquaphor, and bronchodilators
24	20 years	М	+	CIE	+	H-IgE: >2,000 U/ml	-	NM	Intron 17	c.1608-1G>a		Erden et al. (2020)	NM
25	4 years	М	+	ILC	-	E, AO, and H-IgE: 3,420 U/ml	-	NM	Intron 22	c.2112+2T > A		Özyurt et al. (2019)	Acitretin 0.5 mg/kg and topical moisturizers

TABLE 1 (Continued) Summary of the clinical phenotype and genotype from patients with Netherton syndrome.

Abbreviations: A, asthma; ALL, acute lymphoblastic leukemia; AN, anemia; AO, angioedema; AR, allergic rhinitis; BH, bilateral hypoacusia; CIE, congenital ichthyosiform erythroderma; E, eczematous-like rashes; ECMO, extracorporeal membrane oxygenation; EO, eosinophilia; F, female; FA, food allergy; GR, growth retardation; H-IgE, hyper-IgE; HN, hypernatronemia; HO, hypoxemia; HP, hypoproteinemia; IA, intestinal atresia; ILC, ichthyosis linearis circumflexa; IN, infection; IVIG, intravenous immunoglobulin; IVL, inflammatory vegetative lesions; M, male; NM, not mentioned; SE, scaly erythroderma at birth; SZ, seizure; TI, trichorrhexis invaginata.

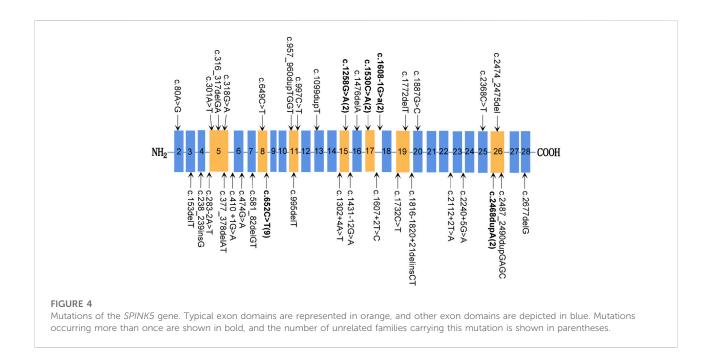

minority of NS neonates, such as skin infection, enteropathy, hypernatremia, hypoproteinemia, sepsis, and growth retardation (Hernández-Martín and González-Sarmiento, 2015).

The diagnosis of NS is straightforward in the presence of characteristic cutaneous manifestations, trichorrhexis invaginata, atopic diathesis, and a positive family history (Leung et al., 2018). However, it is still challenging to make an accurate diagnosis for the NS cases that lack a typical clinical phenotype. Some powerful diagnostic tests have facilitated the recognition of these cases of NS, such as LEKTI immunodetection in the skin and mutation analysis of *SPINK5* gene (Lacroix et al., 2012).

The SPINK5 gene contains 33 exons spanning 61 kb and encodes LEKTI expressing in the skin, mucosa, and thymic epithelium (Hovnanian, 2013). The pathogenic mutations in the SPINK5 gene result in a truncation of LEKTI, which reduce LEKTI's ability to inhibit skin serine proteases (Kasparek et al., 2017; Tiryakioğlu et al., 2017). The deficiency of LEKTI leads to hyperactivation of skin kallikreins (KLK) and increased degradation of desmosine and corneodesmosomal cadherins. Consequently, the defect of the skin barrier occurs following abnormal skin homeostasis and detachment of the stratum corneum. KLK5 can activate protease-activated receptor 2 (PAR-2) and lead to increased expression of thymic stromal lymphopoietin (TSLP), TNF-a, IL-8, and ICAM-1 through the KLK5-PAR2 cascade, thereby enhancing the inflammatory process (Stuvel et al., 2020). The loss of LEKTI expression in the trachea can lead to the destruction of the airway epithelial barrier, further making NS patients more susceptible to inhaled allergens (Berthold et al., 2016). LEKTI deficiency leads to increased cleavage of cross-linkage in hair keratin structures, local defect of the inner root sheath, and morphological change of trichorrhexis invaginata (Bittencourt et al., 2015). The decreased expression of LEKTI in the sinonasal epithelium is associated with allergic rhinitis (Hannula-Jouppi et al., 2014).

To date, more than 80 kinds of mutations have been identified in intronic and exonic regions of the SPINK5 gene. Most of the SPINK5 mutations causing NS introduce a premature termination codon (PTC) which results in a lack of detectable LEKTI expression (Furio et al., 2014). The primary structure of LEKTI consists of 15 serine protease inhibitory domains (Śmigiel et al., 2017), in which the D6-D9 domains of LEKTI possess the most effective inhibiting activity on KLK (Guerra et al., 2015). A more severe phenotype was observed in some patients with truncated mutations located early in the coding sequence, which may be due to a substantial reduction or complete lack of LEKTI expression (Diociaiuti et al., 2013; Nevet et al., 2017), whereas a milder phenotype was related to the SPINK5 mutations interrupting coding frames near the C-terminus, which allow the retention of functional LEKTI fragments (Guerra et al., 2015). In addition, some deep intronic mutations activate the hidden splicing sites and cause a milder phenotype (Śmigiel et al., 2017).

Genotype-phenotype correlation analysis shows that more severe phenotypes were associated with the mutations of exons 1–25 in the *SPINK5* gene (Table 1; Figure 4). None of the mutations in the downstream of exon 28 was detected in the NS patients. Mostly, the mutations of exon 26 were compound heterozygous mutations [c.283-2A > T in intron 4 and c.2468dupA in exon 26 (Albluwi et al., 2020); c.316_317delGA in exon 5 and c.2468dupA in exon 26 (Kogut et al., 2015); and c.2260A > T in exon 24 and c.2468delA in exon 26 (Chao et al., 2003)]. In our study, the patient carried a homozygous mutation c.2474_2475del on exon 26 and displayed a milder phenotype, which is probably related to the mutation site near the C-terminal of LEKTI. The number of mutations in exons 1–17 of *SPINK5* gene was significantly more than that in exons 18–33 (Figure 4), which may be related to neglecting of those patients with the milder phenotype. The prevalence of NS is likely underestimated. Therefore, it is recommended to make gene panel (*KRT1, KRT10, KRT2e*, and *SPINK5*) testing for those patients with congenital ichthyosiform erythroderma (CIE) or ichthyosis linearis circumflexa (ILC). The method is beneficial to improve the diagnosis of NS. The diagnosis of this patient was demonstrated by mutation analysis of the *SPINK5* gene.

In conclusion, we describe a case of Netherton syndrome without the appearance of trichorrhexis invaginata and a novel homozygous *SPINK5* frameshift mutation. Our findings further expand the spectrum of both clinical phenotypes of NS and mutations of *SPINK5* gene.

Data availability statement

The datasets for this article are not publicly available due to concerns regarding participant/patient anonymity. Requests to access the datasets should be directed to the corresponding author.

Ethics statement

The studies involving human participants were reviewed and approved by the Ethics Committee of The First Affiliated Hospital of Anhui Medical University. The patients/ participants provided their written informed consent to participate in this study. Written informed consent was obtained from the individual(s) for the publication of any potentially identifiable images or data included in this article.

Author contributions

YW conducted Sanger sequencing and wrote the manuscript. HS, XZ, and BL performed whole-exome sequencing and wrote

References

Abdalrheem, W. O., Alluhayyan, O. B., and Alharbi, A. (2020). A case report on Netherton syndrome. *Cureus* 12 (7), e9166. doi:10.7759/cureus.9166 the manuscript. NW and LY collected clinical data and blood samples and performed DNA extraction. PW was responsible for the study design and guiding the study implementation and revising the manuscript. All authors contributed to the manuscript and approved the submitted version.

Funding

The authors did not use any funding sources for this report. The authors have no conflicts of interest to declare.

Acknowledgments

The authors thank all the patients and their family members for participating in this study.

Conflict of interest

The authors declare that the research was conducted in the absence of any commercial or financial relationships that could be construed as a potential conflict of interest.

Publisher's note

All claims expressed in this article are solely those of the authors and do not necessarily represent those of their affiliated organizations, or those of the publisher, the editors, and the reviewers. Any product that may be evaluated in this article, or claim that may be made by its manufacturer, is not guaranteed or endorsed by the publisher.

Supplementary material

The Supplementary Material for this article can be found online at: https://www.frontiersin.org/articles/10.3389/fgene. 2022.943264/full#supplementary-material

Aydın, B. K., Baş, F., Tamay, Z., Kılıç, G., Süleyman, A., Bundak, R., et al. (2014). Netherton syndrome associated with growth hormone deficiency. *Pediatr. Dermatol.* 31 (1), 90–94. doi:10.1111/pde.12220

Berthold, E., Metze, D., Kogut, M., Enk, A., and Haenssle, H. A. (2016). Diagnostic criteria of Netherton syndrome using noninvasive reflectance confocal microscopy. *J. Dtsch. Dermatol Ges.* 14 (5), 519–521. doi:10.1111/ddg.12876

Bittencourt, M., Moure, E. R., Pies, O. T., Mendes, A. D., Deprá, M. M., and Mello, A. L. (2015). Trichoscopy as a diagnostic tool in trichorrhexisinvaginata and Netherton syndrome. *An. Bras. Dermatol.* 90 (1), 114–116. doi:10.1590/abd1806-4841.20153011

Albluwi, S., Maza, A., Severino-Freire, M., Tournier, E., and Mazereeuw-Hautier, J. (2020). Inflammatory vegetative lesions of the perineum: A rare and severe clinical presentation of Netherton syndrome. *Acta Derm. Venereol.* 100 (8), adv00123. doi:10.2340/00015555-3446

Alpigiani, M. G., Salvati, P., Schiaffino, M. C., Occella, C., Castiglia, D., Covaciu, C., et al. (2012). A new SPINK5 mutation in a patient with Netherton syndrome: A case report. *Pediatr. Dermatol.* 29 (4), 521–522. doi:10.1111/j.1525-1470.2011.01525.x

Chao, S. C., Tsai, Y. M., and Lee, J. Y. (2003). A compound heterozygous mutation of the SPINK5 gene in a Taiwanese boy with Netherton syndrome. *J. Formos. Med. Assoc.* 102 (6), 418–423.

Chavanas, S., Bodemer, C., Rochat, A., Hamel-Teillac, D., Ali, M., Irvine, A. D., et al. (2000). Mutations in SPINK5, encoding a serine protease inhibitor, cause Netherton syndrome. *Nat. Genet.* 25 (2), 141–142. doi:10.1038/75977

Cicek, F., Cekic, S., and Kilic, S. S. (2021). Infliximab therapy in an infant with Netherton syndrome. *Pediatr. Dermatol.* 38 (3), 714–716. doi:10.1111/pde.14590

Diociaiuti, A., Castiglia, D., Fortugno, P., Bartuli, A., Pascucci, M., Zambruno, G., et al. (2013). Lethal Netherton syndrome due to homozygous p.Arg371X mutation in SPINK5. *Pediatr. Dermatol.* 30 (4), e65–e67. doi:10.1111/pde.12076

Diociaiuti, A., El Hachem, M., Pisaneschi, E., Giancristoforo, S., Genovese, S., Sirleto, P., et al. (2016). Role of molecular testing in the multidisciplinary diagnostic approach of ichthyosis. *Orphanet J. Rare Dis.* 11, 4. doi:10.1186/s13023-016-0384-4

Erden, E., Ceylan, A. C., and Emre, S. (2020). A new splice-site mutation of SPINK5 gene in the Netherton syndrome with different clinical features: A case report. *Balk. J. Med. Genet.* 23 (1), 91–94. doi:10.2478/bjmg-2020-0012

Flora, A., and Smith, A. (2020). Netherton's syndrome: A case of two male siblings diagnosed in adulthood. *Case Rep. Dermatol.* 12 (1), 64–69. doi:10.1159/000507359

Fong, K., Akdeniz, S., Isi, H., Taskesen, M., McGrath, J. A., and Lai-Cheong, J. E. (2011). New homozygous SPINK5 mutation, p.Gln333X, in a Turkish pedigree with Netherton syndrome. *Clin. Exp. Dermatol.* 36 (4), 412–415. doi:10.1111/j.1365-2230.2010.03976.x

Furio, L., de Veer, S., Jaillet, M., Briot, A., Robin, A., Deraison, C., et al. (2014). Transgenic kallikrein 5 mice reproduce major cutaneous and systemic hallmarks of Netherton syndrome. *J. Exp. Med.* 211 (3), 499–513. doi:10.1084/jem.20131797

Guerra, L., Fortugno, P., Pedicelli, C., Mazzanti, C., Proto, V., Zambruno, G., et al. (2015). Ichthyosis linearis circumflexa as the only clinical manifestation of Netherton syndrome. *Acta Derm. Venereol.* 95 (6), 720–724. doi:10.2340/00015555-2075

Hannula-Jouppi, K., Laasanen, S. L., Heikkilä, H., Tuomiranta, M., Tuomi, M. L., Hilvo, S., et al. (2014). IgE allergen component-based profiling and atopic manifestations in patients with Netherton syndrome. J. Allergy Clin. Immunol. 134 (4), 985–988. doi:10.1016/j.jaci.2014.07.008

Hannula-Jouppi, K., Laasanen, S. L., Ilander, M., Furio, L., Tuomiranta, M., Marttila, R., et al. (2016). Intrafamily and interfamilial phenotype variation and immuture immunity in PatientsWithNetherton syndrome and Finnish SPINK5 founder mutation. *JAMA Dermatol.* 152 (4), 435–442. doi:10.1001/ jamadermatol.2015.5827

Hernández-Martín, A., and González-Sarmiento, R. (2015). Recent advances in congenital ichthyoses. *Curr. Opin. Pediatr.* 27 (4), 473–479. doi:10.1097/MOP. 00000000000239

Herz-Ruelas, M. E., Chavez-Alvarez, S., Garza-Chapa, J. I., Ocampo-Candiani, J., Cab-Morales, V. A., and Kubelis-López, D. E. (2021). Netherton syndrome: Case report and review of the literature. *Skin. Appendage Disord.* 7 (5), 346–350. doi:10. 1159/000514699

Hovnanian, A. (2013). Netherton syndrome: Skin inflammation and allergy by loss of protease inhibition. *Cell Tissue Res.* 351 (2), 289–300. doi:10.1007/s00441-013-1558-1

Kasparek, P., Ileninova, Z., Zbodakova, O., Kanchev, I., Benada, O., Chalupsky, K., et al. (2017). KLK5 and KLK7 ablation fully rescues lethality of Netherton syndrome-like phenotype. *PLoS Genet.* 13 (1), e1006566. doi:10.1371/journal.pgen. 1006566

Kogut, M., Salz, M., Hadaschik, E. N., Kohlhase, J., and Hartmann, M. (2015). New mutation leading to the full variety of typical features of the Netherton syndrome. J. Dtsch. Dermatol Ges. 13 (7), 691–693. doi:10.1111/ddg.12453

Konishi, T., Tsuda, T., Sakaguchi, Y., Imai, Y., Ito, T., Hirota, S., et al. (2014). Upregulation of interleukin-33 in the epidermis of two Japanese patients with Netherton syndrome. *J. Dermatol.* 41 (3), 258–261. doi:10.1111/1346-8138.12410

Lacroix, M., Lacaze-Buzy, L., Furio, L., Tron, E., Valari, M., Van der Wier, G., et al. (2012). Clinical expression and new SPINK5 splicing defects in Netherton syndrome: Unmasking a frequent founder synonymous mutation and unconventional intronic mutations. *J. Invest. Dermatol.* 132 (3), 575–582. doi:10. 1038/jid.2011.366

Lazaridou, E., Apalla, Z., Patsatsi, A., Trigoni, A., and Ioannides, D. (2009). Netherton's syndrome: Successful treatment with isotretinoin. *J. Eur. Acad. Dermatol. Venereol.* 23 (2), 210–212. doi:10.1111/j.1468-3083.2008.02795.x

Leung, A., Barankin, B., and Leong, K. F. (2018). An 8-year-old child with delayed diagnosis of Netherton syndrome. *Case Rep. Pediatr.* 2018, 9434916. doi:10.1155/2018/9434916

Maatouk, I., Moutran, R., and Tomb, R. (2012). Narrowband ultraviolet B phototherapy associated with improvement in Netherton syndrome. *Clin. Exp. Dermatol.* 37 (4), 364–366. doi:10.1111/j.1365-2230.2011.04231.x

Mazereeuw-Hautier, J., Vahlquist, A., Traupe, H., Bygum, A., Amaro, C., Aldwin, M., et al. (2019). Management of congenital ichthyoses: European guidelines of care, part one. *Br. J. Dermatol.* 180 (2), 272–281. doi:10.1111/bjd.17203

Nevet, M. J., Indelman, M., Ben-Ari, J., and Bergman, R. (2017). A case of Netherton syndrome with intestinal atresia, a novel SPINK5 mutation, and a fatal course. *Int. J. Dermatol.* 56 (10), 1055–1057. doi:10.1111/ijd.13730

Nijman, I. J., van Montfrans, J. M., Hoogstraat, M., Boes, M. L., van de Corput, L., Renner, E. D., et al. (2014). Targeted next-generation sequencing: A novel diagnostic tool for primary immunodeficiencies. *J. Allergy Clin. Immunol.* 133 (2), 529–534. doi:10.1016/j.jaci.2013.08.032

Numata, S., Teye, K., Krol, R. P., Okamatsu, Y., Hashikawa, K., Matsuda, M., et al. (2016). A compound synonymous mutation c.474G>A with p.Arg578X mutation in SPINK5 causes splicing disorder and mild phenotype in Netherton syndrome. *Exp. Dermatol.* 25 (7), 568–570. doi:10.1111/exd.13011

Okulu, E., Tunc, G., Erdeve, O., Mumcu, Y., Atasay, B., Ince, E., et al. (2018). Netherton syndrome: A neonatal case with respiratory insufficiency. *Arch. Argent. Pediatr.* 116 (4), e609–e611. doi:10.5546/aap.2018.eng.e609

Özyurt, K., Atasoy, M., Ertaş, R., Ulaş, Y., Akkuş, M. R., Kiraz, A., et al. (2019). Netherton syndrome previously misdiagnosed as hyper IgE syndrome caused by a probable mutation in SPINK5 C. *Turk. J. Pediatr.* 61 (4), 604–607. doi:10.24953/ turkjped.2019.04.020

Roda, Â., Mendonça-Sanches, M., Travassos, A. R., Soares-de-Almeida, L., and Metze, D. (2017). Infliximab therapy for Netherton syndrome: A case report. *JAAD Case Rep.* 3 (6), 550–552. doi:10.1016/j.jdcr.2017.07.019

Sarri, C. A., Roussaki, S. A., Vasilopoulos, Y., Zafiriou, E., Patsatsi, A., Stamatis, C., et al. (2017). Netherton syndrome: A genotype-phenotype review. *Mol. Diagn. Ther.* 21 (2), 137–152. doi:10.1007/s40291-016-0243-y

Schepis, C., Siragusa, M., Centofanti, A., Vinci, M., and Calì, F. (2019). Two siblings affected by Netherton/Comèl syndrome. Diagnostic pathology and description of a new SPINK5 variant. *Dermatol. Online J.* 25 (7), 13030–qt0881q3sk. doi:10.5070/d3257044805

Skoczen, S., Stepien, K., Mlynarski, W., Centkowski, P., Kwiecinska, K., Korostynski, M., et al. (2020). Genetic signature of acute lymphoblastic leukemia and Netherton syndrome Co-incidence-First report in the literature. *Front. Oncol.* 9, 1477. doi:10.3389/fonc.2019.01477

Small, A. M., and Cordoro, K. M. (2016). Netherton syndrome mimicking pustular psoriasis: Clinical implications and response to intravenous immunoglobulin. *Pediatr. Dermatol.* 33 (3), e222–e223. doi:10.1111/pde.12856

Śmigiel, R., Królak-Olejnik, B., Śniegórska, D., Rozensztrauch, A., Szafrańska, A., Sasiadek, M. M., et al. (2017). Is c.1431-12G>A A common European mutation of SPINK5? Report of a patient with Netherton syndrome. *Balk. J. Med. Genet.* 19 (2), 81–84. doi:10.1515/bjmg-2016-0040

Stuvel, K., Heeringa, J. J., Dalm, V., Meijers, R., van Hoffen, E., Gerritsen, S., et al. (2020). Comel-netherton syndrome: A local skin barrier defect in the absence of an underlying systemic immunodeficiency. *Allergy* 75 (7), 1710–1720. doi:10.1111/all.14197

Tiryakioğlu, N. O., Önal, Z., Saygili, S. K., Önal, H., and ErsoyTunali, N. (2017). Treatment of ichthyosis and hypernatremia in a patient with Netherton syndrome with a SPINK5 c.153delT mutation using kallikrein inhibiting ointment. *Int. J. Dermatol.* 56 (1), 106–108. doi:10.1111/ijd.13248

Torchia, D., and Schachner, L. A. (2011). Picture of the month. Comèl-Netherton syndrome without bamboo hair. *Arch. Pediatr. Adolesc. Med.* 165 (8), 763. doi:10. 1001/archpediatrics.2011.120-a

Wang, Q., Qiu, F., Wu, H., and Fan, Y. M. (2021). New compound heterozygous SPINK5 mutations in a Chinese infant with Netherton syndrome. *J. Eur. Acad. Dermatol. Venereol.* 35 (11), e782–e784. doi:10.1111/jdv.17457

Xi-Bao, Z., San-Quan, Z., Yu-Qing, H., Yu-Wu, L., Quan, L., and Chang-Xing, L. (2012). Netherton syndrome in one Chinese adult with a novel mutation in the SPINK5 gene and immunohistochemical studies of LEKTI. *Indian J. dermatol.* 57 (4), 265–268. doi:10.4103/0019-5154.97660

Zelieskova, M., Banovcin, P., Kozar, M., Kozarova, A., Nudzajova, Z., and Jesenak, M. (2020). A novel SPINK5 mutation and successful subcutaneous immunoglobulin replacement therapy in a child with Netherton syndrome. *Pediatr. Dermatol.* 37 (6), 1202–1204. doi:10.1111/pde.14318

Zhang, Z., Pan, C., Wei, R., Li, H., Yang, Y., Chen, J., et al. (2021). Netherton syndrome caused by compound heterozygous mutation, c.80A>G mutation in SPINK5 and largesized genomic deletion mutation, and successful treatment of intravenous immunoglobulin. *Mol. Genet. Genomic Med.* 9 (3), e1600. doi:10.1002/mgg3.1600