



Differentiated Thyroid Cancer, From Active Surveillance to Advanced Therapy: Toward a Personalized Medicine

Antonio Matrone^{1*}, Maria Cristina Campopiano¹, Alice Nervo², Giulia Sapuppo³, Martina Tavarelli³ and Simone De Leo⁴

¹ Endocrinology Unit 1, Department of Clinical and Experimental Medicine, University of Pisa, Pisa, Italy, ² Oncological Endocrinology Unit, Department of Medical Sciences, School of Medicine, Cittá della Salute e della Scienza Hospital, University of Turin, Turin, Italy, ³ Division of Endocrinology, Department of Clinical and Experimental Medicine, Garibaldi-Nesima Medical Center, University of Catania, Catania, Italy, ⁴ Division of Endocrine and Metabolic Diseases, IRCCS, Istituto Auxologico Italiano, Milan, Italy

OPEN ACCESS

Edited by:

Domenico Salvatore, University of Naples Federico II, Italy

Reviewed by: Giuseppe Costante,

Institut Jules Bordet, Belgium Trevor Edmund Angell, University of Southern California, United States Rocco Bruno, ASM Matera, Italy

> *Correspondence: Antonio Matrone

anto.matrone@yahoo.com

Specialty section:

This article was submitted to Thyroid Endocrinology, a section of the journal Frontiers in Endocrinology

Received: 04 October 2019 Accepted: 03 December 2019 Published: 08 January 2020

Citation:

Matrone A, Campopiano MC, Nervo A, Sapuppo G, Tavarelli M and De Leo S (2020) Differentiated Thyroid Cancer, From Active Surveillance to Advanced Therapy: Toward a Personalized Medicine. Front. Endocrinol. 10:884. doi: 10.3389/fendo.2019.00884

Differentiated thyroid cancer (DTC) is the most frequent endocrine malignancy and represents the most rapidly increasing cancer diagnosis worldwide. In the last 20 years, this increase has been mostly due to a higher detection of small papillary thyroid cancers, with doubtful effects on patients' outcome. In fact, despite this growth, cancer-related death remained stable over the years. The growing detection of microcarcinomas associated to the indolent behavior of these cancers led to the development of strategies of active surveillance in selected centers of different countries. Moreover, toward a more personalized approach in the management of DTC patients, surgical treatments became more conservative, favoring less extensive options in patients at low risk of recurrence. The rise in lobectomy in low-risk cases and the need to avoid further therapies, with controversial impact on recurrences and cancer-related death in selected intermediate risk cases, led to reconsider the use of radioiodine treatment, too. Since clinicians aim to treat different patients with different modalities, the cornerstone of DTC follow-up (i.e., thyroglobulin, thyroglobulin autoantibodies, and neck ultrasound) should be interpreted consistently with this change of paradigm. The introduction of novel molecular target therapies (i.e., tyrosine kinase inhibitors), as well as a better understanding of the mechanisms of immune checkpoint inhibitor therapies, is radically changing the management of patients with advanced DTC, in whom no treatment option was available. The aim of this review is to analyze the most recent developments of the management of DTC, focusing on several key issues: active surveillance strategies, initial treatment, dynamic risk re-stratification, and therapeutic options in advanced DTC.

Keywords: differentiated thyroid cancer, active surveillance, radioiodine (¹³¹I) treatment, tirosine kinase inhibitors, dynamic risk stratification

INTRODUCTION

The recent advances in knowledge about differentiated thyroid cancer (DTC) showed the need of a personalized management approach. Despite the increased diagnosis of DTC, in particular small papillary thyroid cancers, cancer-related death remained stable over time. The clinical challenge is moving toward the identification of patients with indolent tumors, who can be treated and followed with a more conservative approach, as opposed to those in which aggressive therapy and intensive follow-up should be recommended. This paper discusses the key points of DTC management, from active surveillance to advanced therapy.

ACTIVE SURVEILLANCE

Active surveillance has been proposed as an alternative to immediate surgery to avoid overtreatment in unifocal intrathyroidal papillary microcarcinoma (mPTC), without metastatic lymph nodes or aggressive cytological features (1).

Many retrospective papers showed the excellent outcome of mPTC over time (2, 3) likely related to the indolent behavior of mPTC, rather than the efficacy of treatments. For the first time at Kuma Hospital in Japan, in 1993, a conservative approach for selected mPTC patients was hypothesized, and then, active surveillance was introduced in clinical practice (4).

To date, in the Japanese series, active surveillance has the same outcome of immediate surgery. After 10-year observation, only 8 and 3.8% of 1, 235 mPTC under active surveillance showed nodule enlargement or appearance of lymph node metastases, respectively (5). None of the patients who underwent surgery after disease progression showed higher rates of recurrence or mortality compared to patients who performed immediate surgery (5).

Neither clinical nor pathological features, like sex, familial history of thyroid cancer, and multifocality, were related to mPTC progression (6). Conversely, the estimated lifetime probability of mPTC progression was related to the age at diagnosis, being 60.3% for younger (25 years) and 3.5% for older patients (75 years) (7). Therefore, older mPTC patients represent the best candidates for active surveillance. However, ~40% of younger patients could be safely followed up without requiring surgical treatments during lifetimes, corroborating the feasibility of active surveillance.

Active surveillance is a likely safe and feasible strategy also in pregnancy: only 8% of pregnant women showed mPTC progression, and the following postpartum thyroidectomy was completely curative (8).

Based on the Japanese experience, active surveillance was introduced in mPTC management also in other countries, confirming the safety of this approach (9–11). It was observed that mPTC changes in volume during time, rather than in maximum diameter, represent a more sensitive tool to select those patients who could benefit from a more careful monitoring or surgical treatment. Currently, this conservative approach in clinical practice is mainly limited by the burden of cancer diagnosis, its impact on patients' everyday life, and the wide skepticism shown also by general practitioners, different specialists, and institutions (11–13). The assessment of the quality of life and the long-term results of active surveillance, also outside Japan, might improve the patients' acceptability and their compliance in future.

A risk stratification of mPTC patients according to a clinical framework (14, 15) has been proposed: clinical features (nodules with well-defined margins without evidence of extrathyroidal extension and cN0, cM0) and sociocultural and psychological evaluation (willing to accept this approach, aware of possible surgical treatment in the future, compliant to follow-up) are critical to identify the ideal candidate for active surveillance.

Several issues remain open, such as the ideal frequency of follow-up evaluations, currently recommended every 6 months for the first 2 years and yearly afterwards, the optimal timing for surgery in progressive cases, the availability of more precise radiologic tools to improve the detection of minimal extrathyroidal extension, and the identification of molecular biomarkers. To date, the role of genetic mutations (e.g., BRAF, RAS, TERT, etc.) and/or rearrangements (such as RET/PTC) are not completely understood in mPTC during active surveillance. These biomarkers could be able to distinguish the more aggressive forms of mPTC.

INITIAL TREATMENT

Surgery

Accurate preoperative staging is essential to evaluate the primary tumor and the presence of lymph node metastasis to guide the extent of surgical treatment. Clinical and ultrasonographic evaluation of the neck (nUS) is the cornerstone of the initial assessment. Cross-sectional imaging (i.e., CT scan with IV contrast) might be useful in selected, locally advanced cases.

Many changes in the extent of surgery for DTC have been recently advocated. In the past (16), total thyroidectomy (TTx) was recommended for all DTC >1 cm, regardless of other pathological features, based on several studies that showed lower recurrence rates in patients treated by TTx compared to lobectomy (17–19). Currently, lobectomy is recommended for low-risk and well-differentiated unifocal thyroid cancer ≤ 4 cm (1, 20). In this setting, the use of nUS before surgery is essential: any suspicion of extrathyroidal extension, multifocal disease, or lymph node metastasis should lead to TTx. Lobectomy can avoid postoperative hypoparathyroidism and the need of thyroid hormone replacement (21). Conversely, in patients who perform TTx, there is no need for completion thyroidectomy, thyroglobulin (Tg) can be used as marker of recurrence, and ¹³¹I treatment can be performed, if needed.

For all DTC >4 cm, or \leq 4 cm with aggressive features, TTx is usually recommended (1, 20).

In the presence of clinically evident lymph node metastasis of the central or latero-cervical compartment, an oriented therapeutic lymph node dissection is recommended (1, 22– 26) because it is associated with lower recurrence (27) and disease-specific mortality rates (28, 29). Prophylactic lymph node dissection of central compartment is still debated and, to date, not routinely recommended (1, 20).

POSTOPERATIVE RADIOIODINE TREATMENT WITH ¹³¹I

Radioiodine treatment with ¹³¹I (RAI) is not generally recommended after lobectomy (1, 20). After TTx, RAI could be used for three different purposes (30):

- Remnant ablation: to eliminate any thyroid tissue/cells left over the surgery, making the measurement of serum Tg more specific for persistent/recurrent disease;
- (2) Adjuvant treatment: to eliminate any potential foci of thyroid cancer, which might be present after surgery and to destroy small-volume microscopic lymph node metastasis;
- (3) Treatment of known disease: to treat the tumor residual disease in the case of advanced stage, both at local and distant level.

Moreover, RAI treatment allows to perform a posttherapeutic whole-body scan, with or without single-photon emission CT-CT (SPECT-CT), to evaluate the presence of radio avid local or distant metastasis, which could change the initial staging and theoretically further treatments (31).

Initial treatment of DTC consisted of TTx plus RAI for all patients until few years ago; nowadays, patients treated with RAI should be selected on the basis of the initial risk stratification (low, intermediate, and high) (1, 20, 32). Furthermore, the decision making to perform RAI should be in agreement with postoperative evaluation, too (1, 33–35). To increase thyroid-stimulating hormone (TSH) levels (36), to rise ¹³¹I uptake in thyroid cells, RAI can be performed after thyroid hormone withdrawal (THW) or administration of recombinant human TSH (rhTSH).

In high-risk patients, routine postoperative RAI with high activities is required because it improves the specific cancer survival (37). Activities up to 150 mCi are generally recommended when RAI is used as remnant ablation or adjuvant therapy. In the presence of known distant metastasis, higher activities can be used (1, 20). Furthermore, major guidelines (1, 20, 26) suggest THW preparation, while more data are needed before recommending for or against rhTSH.

In low- and intermediate-risk cases, two randomized noninferiority trials comparing low and high activities of radioiodine, each with either THW or rhTSH, demonstrated that the ablation rate was similar in the four groups (38, 39). In addition, recurrence rates are similar in patients prepared with THW or rhTSH, both in low- (40, 41) and intermediate-risk patients (42). However, the preparation with rhTSH significantly improves quality of life (43, 44) and reduces both whole-body irradiation (45) and hospitalization time (46, 47).

Selective use of RAI is advocated for patients with intermediate risk. Aggressive variants have a worse prognosis than classic variant, and RAI increased cancer-specific survival rate (48, 49). The role of microscopic extrathyroidal extension (mETE) in deciding to perform RAI or not is debated; some studies demonstrated a risk of death (50), while others did not (51). The presence of BRAF V600E mutation is associated with increased cancer-specific mortality (52) and a higher

risk of recurrence (53) compared to wild-type tumors. In intermediate-risk BRAF-positive tumors, reasonably, the associated histological features have more relevance in deciding to perform RAI, compared to the presence of mutation alone. Therefore, RAI should be performed, with low or high activities (i.e., 30–150 mCi) and after rhTSH or THW, in selected intermediate-risk cases with advanced age, aggressive histology, and higher volume of lymph node metastasis (1, 20). In other clinical scenarios (i.e., mETE, small lymph node metastasis, and intrathyroidal PTC with BRAF mutation), postoperative evaluation should guide the decision (1, 20).

In low-risk cases, including those with positive BRAF mutation and small volume metastatic lymph node involvement, RAI is not recommended anymore because the cancer-specific mortality and the persistent/recurrent disease is negligible and therefore not improved by RAI (54–56). Accordingly, based on the postoperative evaluation and in selected cases, RAI should be performed with low activity (i.e., 30–50 mCi) and after rhTSH stimulation (1, 20).

DYNAMIC RISK RESTRATIFICATION

Follow-Up After Initial Treatment and Dynamic Risk Stratification (DRS)

In the last few years, DTC follow-up has changed. Differently from the past, dynamic risk stratification (DRS) is widely performed at both the first postoperative and the subsequent evaluations, and it takes into account information obtained during follow-up (1).

After Lobectomy

DTC is often multifocal and bilateral and is inclined to spread to the loco-regional lymph nodes. After lobectomy, all patients should undergo basal serum Tg and TgAb measurement and periodical nUS. When patients are carefully selected to surgery, the recurrence rate is low, ranging from 1 to 7%, with no impact on overall survival (1, 57, 58). In addition, if properly treated, most of these patients remain free of disease also after recurrences.

A predefined threshold value of Tg, to recognize those patients with an incomplete response after initial treatment or with recurrence, is difficult to obtain because of the presence of the remaining lobe. For the same reason, TgAb trend loses its meaning during follow-up. However, it could be argued that a stable, non-stimulated value of Tg <30 ng/dl, in the absence of a suspicious nUS, could be predictor of an excellent response (59). On the contrary, a rising trend of Tg may predict a structural disease.

Similarly to TTx, in patients treated by lobectomy, response to treatment can be divided into four classes (20, 59):

- (1) Excellent response: stable basal serum Tg levels related to the presence of a contralateral thyroid lobe and negative neck US;
- Biochemical incomplete response: basal serum Tg not related to the presence of a contralateral thyroid lobe, or increasing basal serum Tg levels without evidence of structural disease;

- (3) Structural incomplete response: evidence of structural disease;
- (4) Indeterminate response: non-specific findings on neck US and doubtful trends of Tg.

Accordingly, clinicians should tailor the intensity of treatment and follow-up.

TSH Targets During Short and Long-Term Follow-Up

In these patients, little evidence is available on the TSH level to be maintained during follow-up. In low-risk patients treated by lobectomy, TSH should be maintained between 0.5 and 2 mU/l, and levo-thyroxine is generally not recommended for all patients with a TSH value $\leq 2 \text{ mU/l}$ (1, 20). In iodine-deficient areas, levo-thyroxine can be indicated according to patient age and comorbidities to reduce nodular hyperplasia of the remaining lobe (20).

After TTx With or Without RAI

Postoperative evaluation should be performed after 4–12 months from diagnosis and includes Tg, using high-sensitive Tg assay, TgAb measurement, and nUS (33–35). Additional imaging evaluations could be useful in selected cases.

Patients are re-evaluated over time according to the DRS and are classified into four groups, regardless of RAI (1, 20, 32, 59):

- Excellent response: non-stimulated Tg <0.2 ng/ml (both for TTx and TTx + RAI) and/or stimulated Tg <1 (TTx + RAI) or 2 ng/ml (TTx alone) plus undetectable TgAb and negative imaging;
- (2) Indeterminate response: non-stimulated Tg 0.2-1 ng/ml (TTx + RAI) or 0.2-5 ng/ml (TTx alone) and/or stimulated Tg 1-10 ng/ml (TTx + RAI) or 2-10 ng/ml (TTx alone) and TgAb levels stable or declining, in the absence of structural or functional disease or non-specific findings on imaging studies or faint uptake in thyroid bed on RAI scanning;
- (3) Biochemical incomplete response: non-stimulated Tg ≥1 ng/ml (TTx + RAI) or >5 ng/ml (TTx alone) and/or stimulated Tg ≥10 ng/ml or rising TgAb levels plus negative imaging;
- (4) Structural incomplete response: structural or functional evidence of disease regardless of Tg or TgAb levels.

The risk of recurrence depends on DRS status rather than initial risk category. The impact of DRS has likely more relevance for intermediate and high-risk patients with an excellent response during follow-up (decreased risk of recurrence up to 1-2%) (60–62).

TSH Targets During Short and Long-Term Follow-Up

The appropriate degree and duration of TSH suppression remains to be established. Currently, the international guidelines (1, 20) suggest a degree of TSH suppression according to the risk classification after initial treatment:

- (1) High risk: TSH \leq 0.1 mU/l
- (2) Intermediate risk: TSH 0.1–0.5 mU/l
- (3) Low risk: TSH in the normal range (0.5-2 mU/l).

Despite an improved outcome in high-risk patients, currently, the use of TSH suppression is being reconsidered both in

intermediate- and high-risk cases (63); no evidence of benefits has been documented in low-risk cases (55, 64). Moreover, in patients with associate comorbidities (at high risk of adverse effects by TSH suppression therapy), TSH values should be individualized, balancing risks, harms, and benefits (65).

TSH values should be titrated also after the restratification process during the follow-up:

- Excellent response (clinically and biochemically free of disease): TSH 0.5-2 mU/l (in patients with high-risk disease at diagnosis, TSH 0.1-0.5 mU/l during the first 5 years)
- (2) Biochemical incomplete or indeterminate response: TSH 0.1-0.5 mU/l
- (3) Structural incomplete response: TSH \leq 0.1 mU/l.

ADVANCED THERAPY

Despite patients with DTC usually having an excellent prognosis, a small subgroup could develop distant metastasis or become radioiodine refractory (RAI-R), with a significant impact on survival rates (66). There is no fully consensus on the definition of RAI-R disease (67). According to the American Thyroid Association guidelines (1), it refers to the absence of radioiodine uptake in all or some lesions, at the first posttherapeutic whole-body scan or after previous evidence of RAI-avid disease, or in the case of progression of disease despite RAI uptake. Furthermore, also the existence of a maximum cumulative RAI dose to be administered is still debated. These patients with a structural disease should be assessed by biochemical and imaging evaluation. Tg may give an estimate of tumor burden, and Tg doubling time <1 year is associated with a poor prognosis (68). However, imaging techniques (US, MRI, and CT scan) provide the most precise information on tumor burden to evaluate tumor growth and define tumor progression according to the response evaluation criteria in solid tumors (69-71). Positron emission tomography with 2-deoxy-2-fluorine-18fluoro-D-glucose/CT (18FDG-PET/CT) may provide additional prognostic information, since 18FDG-PET positive lesions usually have a more aggressive behavior (72, 73).

Differences among the main referral guidelines regarding the management of RAI-R DTC are reported in **Table 1**.

In general, in patients with oligometastatic, rapidly progressive, or symptomatic disease, a local treatment should be preferred. Surgery is the most widely used therapeutic procedure in these scenarios. Other techniques include thermal ablation (radiofrequency and cryoablation), ultrasound-guided percutaneous ethanol ablation, transarterial chemoembolization, cementoplasty, and external beam radiotherapy. Thermal ablation has been used to treat metastatic lymph nodes and distant metastasis to the bone, lung, and liver. Radiofrequency thermoablation takes advantage of the heat produced by the radiofrequency generator, while cryoablation alternates cycles of freezing and thawing to destroy tumor cells. These procedures are safe and have a high therapeutic success rate (74, 75). Ultrasound-guided percutaneous ethanol ablation has the main role for neck recurrences (76). Transarterial chemoembolization is used for small and diffuse liver metastases.

Radioiodine-refractory locally advanced/metastatic DTC			
	Active surveillance	Locoregional treatments	Systemic treatments
ATA 2015	Serial radiographic imaging (every 3–12 months) in patients with asymptomatic, stable, or minimally progressive disease, not likely to develop rapidly progressive, clinically significant complications. TSH-suppressive thyroid hormone therapy to be continued.	In case of symptoms and risk of local complications before systemic treatment (or during systemic therapy in case of progression of a single lesion): surgery, external beam radiotherapy (EBRT), percutaneous approach (i.e., radiofrequency, laser ablation, ethanol injection, cryoablation, cementoplasty) in selected cases.	Approved kinase inhibitor (KI; i.e., lenvatinib, sorafenib) in rapidly progressive, symptomatic, and/or imminently threatening disease not otherwise controlled using other approaches. Second-line KI therapy in case of progression or prohibitive adverse effects on first-line treatment (ideally within the context of clinical trials). Few data and disappointing results about conventional chemotherapy; to be considered after failure of KI therapy. Bisphosphonates (especially zoledronic acid every 3 months) or denosumab in case of diffuse and/or symptomatic bone metastases.
Italian Consensus 2018	Cross-sectional imaging at regular intervals (every 3–12 months) in case of stable disease without symptoms, with a slow progression during the follow-up and without lesions at risk of life. TSH-suppressive thyroid hormone therapy to be continued.	Strongly suggested in case of progression related to a single lesion treatable with a local and selective approach: surgery, EBRT, other local procedures (i.e., thermoablation, ethanol injection, chemoembolization).	Approved KI (i.e., sorafenib, lenvatinib) for rapidly progressive, significantly symptomatic, and/or with life threatening lesions not suitable for local therapies. In case of progressive disease during KI therapy, indication to another KI based on evidence of high probability of efficacy. Traditional chemotherapy only in case of failure or contraindication of KI.
NCCN 2019	In case of non-progressive and indolent disease, distant from critical structures. TSH-suppressive thyroid hormone therapy to be continued.	To be considered in case of progressive and/or symptomatic disease if feasible, depending of the site, and the number of tumoral foci: surgery, EBRT, other interventional procedures (i.e., ethanol ablation, cryoablation, radiofrequency, embolization) in selected patients.	Lenvatinib (preferred) or Sorafenib for progressive and/or symptomatic disease. Other commercially available KI to be considered if clinical trials not available or appropriate. Minimal efficacy of cytotoxic chemotherapy. Intravenous bisphosphonates or denosumab if bone metastases.

 TABLE 1 | Recommendations of the American Thyroid Association (ATA) Guidelines (2015), Italian Consensus (2018), and National Comprehensive Cancer Network (NCCN) (2019) about the management of radioiodine-refractory locally advanced/metastatic differentiated thyroid cancer (DTC) patients.

placing chemotherapy and embolic agents directly into the hepatic artery and permit to treat multiple metastases in the same session treatment, when surgery and local ablative therapy have a limited role (77). In cases of osteolytic bone lesions, cementoplasty has been used to provide bone reinforcement and pain relief (78). In these cases, bisphosphonates (Zoledronic acid) and monoclonal antibodies (Denosumab) may reduce skeletalrelated adverse events, such as pathological fractures, metastatic spinal cord compression, and malignant hypercalcemia (79). Finally, external beam radiotherapy was widely used in the past, but its efficacy is questionable, and it may be considered only for palliative purposes in patients with locally advanced disease.

When these local treatments are not feasible or in patients with widespread metastatic disease, a systemic therapy should be initiated. These patients had no effective therapeutic options, until few years ago, but their management has dramatically changed with the availability of tyrosine kinase inhibitors (TKIs). Sorafenib and Lenvatinib, two oral multitargeted TKIs with antiproliferative and antiangiogenetic effects, were approved by the US Food and Drug Administration and European Medicines Agency after the publication of two phase 3, randomized, doubleblind, multicenter trials (80, 81). No head-to-head comparison between Sorafenib and Lenvatinib in DTC patients has been conducted so far. In the DECISION trial, Sorafenib significantly prolonged median progression-free survival in patients with advanced DTC (10.8 vs. 5.8 months with placebo) and led to an overall response rate increase (12.2 vs. 0.5%) (80). Similarly, in

the SELECT trial, advanced DTC patients treated with Lenvatinib showed a significant prolongation of median progression-free survival in comparison to placebo (18.3 vs. 3.6 months), with a marked improvement in the response rate (64.8 vs. 1.5%). It must be underlined that patients treated with Sorafenib were all TKI naive; by contrast, Lenvatinib represented a second-line TKI therapy for $\sim 25\%$ of treated patients in the trial (81). No significant conclusions can be drawn on overall survival in TKItreated patients, due to the crossover design of both studies which potentially misrepresents the real effect of the two TKIs. Most of TKI-treated patients experienced adverse events (AEs) in both phase III trials. The most frequent AEs reported on Sorafenib were hand-foot syndrome, diarrhea, alopecia, and rash (80). During treatment with Lenvatinib, more than half of the treated group experienced hypertension, diarrhea, fatigue, and decreased appetite (81). At least for Lenvatinib, AEs seemed to be more severe in older patients (82). In most cases, AE management was achieved by supportive care and by dose reduction or transient drug interruption. Efficacy and tolerability results of the phase III trials were confirmed in the real-life setting (83, 84), leading to an increasing awareness of the management of these patients to prevent major AEs, who are lifelong treated (85, 86). Lenvatinib discontinuation might be necessary in a limited number of cases for toxicity or marked progression. For these patients, salvage therapy with a different TKI is generally recommended, but their availability is restricted to the clinical trial setting or to the "off-label" use (1, 20, 26). Recently, immune

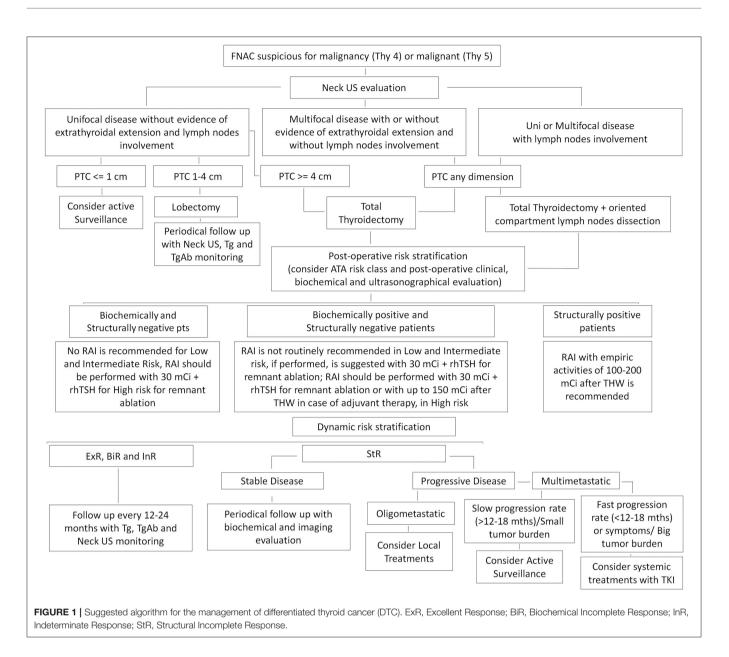

checkpoint inhibitors have been tested in preliminary trials for the treatment of advanced thyroid cancer (87). The antitumor activity of the antiprogrammed cell death-1 monoclonal antibody Pembrolizumab has been evaluated in advanced PD-L1-positive DTC with promising results (88).

A suggested algorithm for the management of DTC from active surveillance to advanced therapies is reported in **Figure 1**.

CONCLUSIONS

The management of DTC is changing, and currently, a personalized approach, based on an accurate pre- and postoperative risk stratification of the patients, is required. Active surveillance and conservative surgeries are recommended

for low risk, while a selective use of radioiodine treatment is advocated for the intermediate-risk patients. The introduction in the clinical practice of TKI treatments allowed to have further options in the treatment of the advanced cases.

AUTHOR CONTRIBUTIONS

All authors listed have made a substantial, direct and intellectual contribution to the work, and approved it for publication.

ACKNOWLEDGMENTS

We would like to thank our colleagues Cosimo Durante, Eleonora Molinaro, and Gabriella Pellegriti for the continuing support.

REFERENCES

- Haugen BR, Alexander EK, Bible KC, Doherty GM, Mandel SJ, Nikiforov YE, et al. American Thyroid Association Management Guidelines for Adult Patients with Thyroid Nodules and Differentiated Thyroid Cancer: The American Thyroid Association Guidelines Task Force on Thyroid Nodules and Differentiated Thyroid Cancer. *Thyroid.* (2016) 26:1–133. doi: 10.1089/thy.2015.0020
- Mazzaferri EL. Management of low-risk differentiated thyroid cancer. Endocrine Pract. (2007) 13:498–512. doi: 10.4158/EP.13.5.498
- Hay ID. Management of patients with low-risk papillary thyroid carcinoma. Endocr Pract. (2007) 13:521–33. doi: 10.4158/EP.13.5.521
- Ito Y, Uruno T, Nakano K, Takamura Y, Miya A, Kobayashi K, et al. An observation trial without surgical treatment in patients with papillary microcarcinoma of the thyroid. *Thyroid.* (2003) 13:381–7. doi: 10.1089/105072503321669875
- Ito Y, Miyauchi A, Kihara M, Higashiyama T, Kobayashi K, Miya A. Patient age is significantly related to the progression of papillary microcarcinoma of the thyroid under observation. *Thyroid*. (2014) 24:27–34. doi: 10.1089/thy.2013.0367
- Ito Y, Miyauchi A, Inoue H, Fukushima M, Kihara M, Higashiyama T, et al. An observational trial for papillary thyroid microcarcinoma in Japanese patients. *World J Surg.* (2010) 34:28–35. doi: 10.1007/s00268-009-0303-0
- Miyauchi A, Kudo T, Ito Y, Oda H, Sasai H, Higashiyama T, et al. Estimation of the lifetime probability of disease progression of papillary microcarcinoma of the thyroid during active surveillance. *Surgery*. (2018) 163:48–52. doi: 10.1016/j.surg.2017.03.028
- 8. Ito Y, Miyauchi A, Kudo T, Ota H, Yoshioka K, Oda H, et al. Effects of pregnancy on papillary microcarcinomas of the thyroid re-evaluated in the entire patient series at kuma hospital. *Thyroid.* (2016) 26:156–60. doi: 10.1089/thy.2015.0393
- Kwon H, Oh HS, Kim M, Park S, Jeon MJ, Kim WG, et al. Active surveillance for patients with papillary thyroid microcarcinoma: a single center's experience in Korea. J Clin Endocr Metabol. (2017) 102:1917–25. doi: 10.1210/jc.2016-4026
- Tuttle RM, Fagin JA, Minkowitz G, Wong RJ, Roman B, Patel S, et al. Natural history and tumor volume kinetics of papillary thyroid cancers during active surveillance. *JAMA Otolaryngol Head Neck Surg.* (2017) 143:1015–20. doi: 10.1001/jamaoto.2017.1442
- Molinaro E, Campopiano MC, Pieruzzi L, Matrone A, Agate L, Bottici V, et al. Active surveillance in papillary thyroid microcarcinomas is feasible and safe: experience at one single Italian center. *J Clin Endocrinol Metabol.* (2019) dgz113. doi: 10.1210/clinem/dgz113. [Epub ahead of print].
- 12. Ito Y, Miyauchi A, Kudo T, Oda H, Yamamoto M, Sasai H, et al. Trends in the implementation of active surveillance for low-risk papillary thyroid microcarcinomas at kuma hospital: gradual increase and heterogeneity in the acceptance of this new management option. *Thyroid*. (2018) 28:488–95. doi: 10.1089/thy.2017.0448
- Sugitani I, Ito Y, Miyauchi A, Imai T, Suzuki S. Active surveillance versus immediate surgery: questionnaire survey on the current treatment strategy for adult patients with low-risk papillary thyroid microcarcinoma in Japan. *Thyroid.* (2019) 29:1563–71. doi: 10.1089/thy.2019.0211
- Brito JP, Ito Y, Miyauchi A, Tuttle RM. A clinical framework to facilitate risk stratification when considering an active surveillance alternative to immediate biopsy and surgery in papillary microcarcinoma. *Thyroid.* (2016) 26:144–9. doi: 10.1089/thy.2015.0178
- Tuttle RM, Zhang L, Shaha A. A clinical framework to facilitate selection of patients with differentiated thyroid cancer for active surveillance or less aggressive initial surgical management. *Exp Rev Endocrinol Metabol.* (2018) 13:77–85. doi: 10.1080/17446651.2018.1449641
- Cooper DS, Doherty GM, Haugen BR, Kloos RT, Lee SL, Mandel SJ, et al. Revised american thyroid association management guidelines for patients with thyroid nodules and differentiated thyroid cancer. *Thyroid*. (2009) 19:1167–214. doi: 10.1089/thy.2009.0110
- Bilimoria KY, Bentrem DJ, Ko CY, Stewart AK, Winchester DP, Talamonti MS, et al. Extent of surgery affects survival for papillary thyroid cancer. *Annals Surg.* (2007) 246:375–81; discussion 81–4. doi: 10.1097/SLA.0b013e31814697d9

- Grant CS, Hay ID, Gough IR, Bergstralh EJ, Goellner JR, McConahey WM. Local recurrence in papillary thyroid carcinoma: is extent of surgical resection important? *Surgery*. (1988) 104:954–62.
- Hay ID, Grant CS, Bergstralh EJ, Thompson GB, van Heerden JA, Goellner JR. Unilateral total lobectomy: is it sufficient surgical treatment for patients with AMES low-risk papillary thyroid carcinoma? *Surgery*. (1998) 124:958–64; discussion 64–6. doi: 10.1016/S0039-6060(98)70035-2
- Pacini F, Basolo F, Bellantone R, Boni G, Cannizzaro MA, De Palma M, et al. Italian consensus on diagnosis and treatment of differentiated thyroid cancer: joint statements of six Italian societies. *J Endocrinol Invest.* (2018) 41:849–76. doi: 10.1007/s40618-018-0884-2
- Stoll SJ, Pitt SC, Liu J, Schaefer S, Sippel RS, Chen H. Thyroid hormone replacement after thyroid lobectomy. *Surgery*. (2009) 146:554–8; discussion 8–60. doi: 10.1016/j.surg.2009.06.026
- Carty SE, Cooper DS, Doherty GM, Duh QY, Kloos RT, Mandel SJ, et al. Consensus statement on the terminology and classification of central neck dissection for thyroid cancer. *Thyroid.* (2009) 19:1153–8. doi: 10.1089/thy.2009.0159
- Perros P. Introduction to the updated guidelines on the management of thyroid cancer. *Clin Med.* (2007) 7:321–2. doi: 10.7861/clinmedicine.7-4-321
- 24. Pacini F, Schlumberger M, Dralle H, Elisei R, Smit JW, Wiersinga W. European consensus for the management of patients with differentiated thyroid carcinoma of the follicular epithelium. *Eur J Endocrinol.* (2006) 154:787–803. doi: 10.1530/eje.1.02158
- Robbins KT, Shaha AR, Medina JE, Califano JA, Wolf GT, Ferlito A, et al. Consensus statement on the classification and terminology of neck dissection. Arch Otolaryngol Head Neck Surg. (2008) 134:536–8. doi: 10.1001/archotol.134.5.536
- Haddad RI, Nasr C, Bischoff L, Busaidy NL, Byrd D, Callender G, et al. NCCN guidelines insights: thyroid carcinoma, Version 2.2018. J Natl Comprehens Cancer Netw. (2018) 16:1429–40. doi: 10.6004/jnccn.2018.0089
- Lundgren CI, Hall P, Dickman PW, Zedenius J. Clinically significant prognostic factors for differentiated thyroid carcinoma: a populationbased, nested case-control study. *Cancer.* (2006) 106:524–31. doi: 10.1002/cncr.21653
- Sugitani I, Fujimoto Y, Yamada K, Yamamoto N. Prospective outcomes of selective lymph node dissection for papillary thyroid carcinoma based on preoperative ultrasonography. *World J Surg.* (2008) 32:2494–502. doi: 10.1007/s00268-008-9711-9
- Podnos YD, Smith D, Wagman LD, Ellenhorn JD. The implication of lymph node metastasis on survival in patients with well-differentiated thyroid cancer. *Am Surg.* (2005) 71:731–4.
- 30. Tuttle RM, Ahuja S, Avram AM, Bernet VJ, Bourguet P, Daniels GH, et al. Controversies, consensus, and collaboration in the Use of. (131)I therapy in differentiated thyroid cancer: a joint statement from the american thyroid association, the european association of nuclear medicine, the society of nuclear medicine and molecular imaging, and the european thyroid association. *Thyroid*. (2019) 29:461–70. doi: 10.1089/thy.2018.0597
- Avram AM. Radioiodine scintigraphy with SPECT/CT: an important diagnostic tool for thyroid cancer staging and risk stratification. J Nucl Med. (2012) 53:754–64. doi: 10.2967/jnumed.111.104133
- 32. Tuttle RM, Tala H, Shah J, Leboeuf R, Ghossein R, Gonen M, et al. Estimating risk of recurrence in differentiated thyroid cancer after total thyroidectomy and radioactive iodine remnant ablation: using response to therapy variables to modify the initial risk estimates predicted by the new American Thyroid Association staging system. *Thyroid*. (2010) 20:1341–9. doi: 10.1089/thy.2010.0178
- Matrone A, Gambale C, Piaggi P, Viola D, Giani C, Agate L, et al. Postoperative thyroglobulin and neck ultrasound in the risk restratification and decision to perform 131I ablation. *J Clin Endocrinol Metabol.* (2017) 102:893–902. doi: 10.1210/jc.2017-00617
- 34. Ibrahimpasic T, Nixon IJ, Palmer FL, Whitcher MM, Tuttle RM, Shaha A, et al. Undetectable thyroglobulin after total thyroidectomy in patients with lowand intermediate-risk papillary thyroid cancer–is there a need for radioactive iodine therapy? *Surgery*. (2012) 152:1096–105. doi: 10.1016/j.surg.2012.08.034
- Mourao GF, Rosario PW, Calsolari MR. Low postoperative nonstimulated thyroglobulin as a criterion to spare radioiodine ablation. *Endocr Related Cancer.* (2016) 23:47–52. doi: 10.1530/ERC-15-0458

- Edmonds CJ, Hayes S, Kermode JC, Thompson BD. Measurement of serum TSH and thyroid hormones in the management of treatment of thyroid carcinoma with radioiodine. *Br J Radiol.* (1977) 50:799–807. doi: 10.1259/0007-1285-50-599-799
- Sacks W, Fung CH, Chang JT, Waxman A, Braunstein GD. The effectiveness of radioactive iodine for treatment of low-risk thyroid cancer: a systematic analysis of the peer-reviewed literature from 1966 to April 2008. *Thyroid*. (2010) 20:1235–45. doi: 10.1089/thy.2009.0455
- Schlumberger M, Catargi B, Borget I, Deandreis D, Zerdoud S, Bridji B, et al. Strategies of radioiodine ablation in patients with low-risk thyroid cancer. N Engl J Med. (2012) 366:1663–73. doi: 10.1056/NEJMoa1108586
- Mallick U, Harmer C, Yap B, Wadsley J, Clarke S, Moss L, et al. Ablation with low-dose radioiodine and thyrotropin alfa in thyroid cancer. N Engl J Med. (2012) 366:1674–85. doi: 10.1056/NEJMoa1109589
- Tuttle RM, Brokhin M, Omry G, Martorella AJ, Larson SM, Grewal RK, et al. Recombinant human TSH-assisted radioactive iodine remnant ablation achieves short-term clinical recurrence rates similar to those of traditional thyroid hormone withdrawal. J Nucl Med. (2008) 49:764–70. doi: 10.2967/jnumed.107.049072
- 41. Molinaro E, Giani C, Agate L, Biagini A, Pieruzzi L, Bianchi F, et al. Patients with differentiated thyroid cancer who underwent radioiodine thyroid remnant ablation with low-activity. (1)(3)(1)I after either recombinant human TSH or thyroid hormone therapy withdrawal showed the same outcome after a 10-year follow-up. *J Clin Endocrinol Metabol.* (2013) 98:2693–700. doi: 10.1210/jc.2012-4137
- 42. Castagna MG, Cevenini G, Theodoropoulou A, Maino F, Memmo S, Claudia C, et al. Post-surgical thyroid ablation with low or high radioiodine activities results in similar outcomes in intermediate risk differentiated thyroid cancer patients. *Eur J Endocrinol.* (2013) 169:23–9. doi: 10.1530/EJE-12-0954
- 43. Pacini F, Ladenson PW, Schlumberger M, Driedger A, Luster M, Kloos RT, et al. Radioiodine ablation of thyroid remnants after preparation with recombinant human thyrotropin in differentiated thyroid carcinoma: results of an international, randomized, controlled study. *J Clin Endocrinol Metabol.* (2006) 91:926–32. doi: 10.1210/jc.2005-1651
- 44. Taieb D, Sebag F, Cherenko M, Baumstarck-Barrau K, Fortanier C, Farman-Ara B, et al. Quality of life changes and clinical outcomes in thyroid cancer patients undergoing radioiodine remnant ablation. (RRA) with recombinant human TSH. (rhTSH): a randomized controlled study. *Clin Endocrinol.* (2009) 71:115–23. doi: 10.1111/j.1365-2265.2008.03424.x
- 45. Hanscheid H, Lassmann M, Luster M, Thomas SR, Pacini F, Ceccarelli C, et al. Iodine biokinetics and dosimetry in radioiodine therapy of thyroid cancer: procedures and results of a prospective international controlled study of ablation after rhTSH or hormone withdrawal. *J Nucl Med.* (2006) 47:648–54.
- 46. Borget I, Remy H, Chevalier J, Ricard M, Allyn M, Schlumberger M, et al. Length and cost of hospital stay of radioiodine ablation in thyroid cancer patients: comparison between preparation with thyroid hormone withdrawal and thyrogen. *Eur J Nucl Med Mol Imaging*. (2008) 35:1457–63. doi: 10.1007/s00259-008-0754-9
- Molinaro E, Viola D, Passannanti P, Agate L, Lippi F, Ceccarelli C, et al. Recombinant human TSH. (rhTSH) in 2009: new perspectives in diagnosis and therapy. Q J Nucl Med Mol Imaging. (2009) 53:490–502.
- Kazaure HS, Roman SA, Sosa JA. Aggressive variants of papillary thyroid cancer: incidence, characteristics and predictors of survival among 43,738 patients. *Annals Surg Oncol.* (2012) 19:1874–80. doi: 10.1245/s10434-011-2129-x
- Regalbuto C, Malandrino P, Frasca F, Pellegriti G, Le Moli R, Vigneri R, et al. The tall cell variant of papillary thyroid carcinoma: clinical and pathological features and outcomes. *J Endocrinol Invest.* (2013) 36:249–54. doi: 10.3275/8515
- Ruel E, Thomas S, Dinan M, Perkins JM, Roman SA, Sosa JA. Adjuvant radioactive iodine therapy is associated with improved survival for patients with intermediate-risk papillary thyroid cancer. J Clin Endocrinol Metabol. (2015) 100:1529–36. doi: 10.1210/jc.2014-4332
- Nixon IJ, Ganly I, Patel S, Palmer FL, Whitcher MM, Tuttle RM, et al. The impact of microscopic extrathyroid extension on outcome in patients with clinical T1 and T2 well-differentiated thyroid cancer. *Surgery*. (2011) 150:1242–9. doi: 10.1016/j.surg.2011.09.007

- Xing M, Alzahrani AS, Carson KA, Viola D, Elisei R, Bendlova B, et al. Association between BRAF V600E mutation and mortality in patients with papillary thyroid cancer. *JAMA*. (2013) 309:1493–501. doi: 10.1001/jama.2013.3190
- Tufano RP, Teixeira GV, Bishop J, Carson KA, Xing M. BRAF mutation in papillary thyroid cancer and its value in tailoring initial treatment: a systematic review and meta-analysis. *Medicine*. (2012) 91:274–86. doi: 10.1097/MD.0b013e31826a9c71
- Schvartz C, Bonnetain F, Dabakuyo S, Gauthier M, Cueff A, Fieffe S, et al. Impact on overall survival of radioactive iodine in low-risk differentiated thyroid cancer patients. J Clin Endocrinol Metabol. (2012) 97:1526–35. doi: 10.1210/jc.2011-2512
- Jonklaas J, Sarlis NJ, Litofsky D, Ain KB, Bigos ST, Brierley JD, et al. Outcomes of patients with differentiated thyroid carcinoma following initial therapy. *Thyroid.* (2006) 16:1229–42. doi: 10.1089/thy.2006.16.1229
- Jonklaas J, Cooper DS, Ain KB, Bigos T, Brierley JD, Haugen BR, et al. Radioiodine therapy in patients with stage I differentiated thyroid cancer. *Thyroid*. (2010) 20:1423–4. doi: 10.1089/thy.2010.0308
- Gartland RM, Lubitz CC. Impact of extent of surgery on tumor recurrence and survival for papillary thyroid cancer patients. *Annals Surg Oncol.* (2018) 25:2520–5. doi: 10.1245/s10434-018-6550-2
- Vaisman F, Momesso D, Bulzico DA, Pessoa CH, da Cruz MD, Dias F, et al. Thyroid lobectomy is associated with excellent clinical outcomes in properly selected differentiated thyroid cancer patients with primary tumors greater than 1 cm. J Thyroid Res. (2013) 2013:398194. doi: 10.1155/2013/398194
- Momesso DP, Vaisman F, Yang SP, Bulzico DA, Corbo R, Vaisman M, et al. Dynamic risk stratification in patients with differentiated thyroid cancer treated without radioactive iodine. *J Clin Endocrinol Metabol.* (2016) 101:2692–700. doi: 10.1210/jc.2015-4290
- 60. Castagna MG, Maino F, Cipri C, Belardini V, Theodoropoulou A, Cevenini G, et al. Delayed risk stratification, to include the response to initial treatment. (surgery and radioiodine ablation), has better outcome predictivity in differentiated thyroid cancer patients. *Eur J Endocrinol.* (2011) 165:441–6. doi: 10.1530/EJE-11-0466
- Han JM, Kim WB, Yim JH, Kim WG, Kim TY, Ryu JS, et al. Long-term clinical outcome of differentiated thyroid cancer patients with undetectable stimulated thyroglobulin level one year after initial treatment. *Thyroid*. (2012) 22:784–90. doi: 10.1089/thy.2011.0322
- 62. Verburg FA, Stokkel MP, Duren C, Verkooijen RB, Mader U, van Isselt JW, et al. No survival difference after successful. (131)I ablation between patients with initially low-risk and high-risk differentiated thyroid cancer. *Eur J Nucl Med Mol Imaging*. (2010) 37:276–83. doi: 10.1007/s00259-009-1315-6
- 63. Klubo-Gwiezdzinska J, Auh S, Gershengorn M, Daley B, Bikas A, Burman K, et al. Association of thyrotropin suppression with survival outcomes in patients with intermediate- and high-risk differentiated thyroid cancer. JAMA Netw Open. (2019) 2:e187754. doi: 10.1001/jamanetworkopen.2018.7754
- 64. Sugitani I, Fujimoto Y. Does postoperative thyrotropin suppression therapy truly decrease recurrence in papillary thyroid carcinoma? A randomized controlled trial. *J Clin Endocrinol Metabol.* (2010) 95:4576–83. doi: 10.1210/jc.2010-0161
- Biondi B, Cooper DS. Benefits of thyrotropin suppression versus the risks of adverse effects in differentiated thyroid cancer. *Thyroid*. (2010) 20:135–46. doi: 10.1089/thy.2009.0311
- 66. Durante C, Haddy N, Baudin E, Leboulleux S, Hartl D, Travagli JP, et al. Long-term outcome of 444 patients with distant metastases from papillary and follicular thyroid carcinoma: benefits and limits of radioiodine therapy. *J Clin Endocrinol Metabol.* (2006) 91:2892–9. doi: 10.1210/jc.2005-2838
- Van Nostrand D. Radioiodine refractory differentiated thyroid cancer: time to update the classifications. *Thyroid.* (2018) 28:1083–93. doi: 10.1089/thy.2018.0048
- Miyauchi A, Kudo T, Miya A, Kobayashi K, Ito Y, Takamura Y, et al. Prognostic impact of serum thyroglobulin doubling-time under thyrotropin suppression in patients with papillary thyroid carcinoma who underwent total thyroidectomy. *Thyroid*. (2011) 21:707–16. doi: 10.1089/thy.2010.0355
- Eisenhauer EA, Therasse P, Bogaerts J, Schwartz LH, Sargent D, Ford R, et al. New response evaluation criteria in solid tumours: revised RECIST guideline. (version 1.1). *Eur J Cancer*. (2009) 45:228–47. doi: 10.1016/j.ejca.2008.10.026

- Sabra MM, Sherman EJ, Tuttle RM. Tumor volume doubling time of pulmonary metastases predicts overall survival and can guide the initiation of multikinase inhibitor therapy in patients with metastatic, follicular cell-derived thyroid carcinoma. *Cancer.* (2017) 123:2955–64. doi: 10.1002/cncr.30690
- Sabra MM, Sherman E, Tuttle RM. Prolongation of tumour volume doubling time. (midDT) is associated with improvement in disease-specific survival in patients with rapidly progressive radioactive iodine refractory differentiated thyroid cancer selected for molecular targeted therapy. *Clin Endocrinol.* (2019) 90:617–22. doi: 10.1111/cen.13941
- 72. Deandreis D, Al Ghuzlan A, Leboulleux S, Lacroix L, Garsi JP, Talbot M, et al. Do histological, immunohistochemical, and metabolic. (radioiodine and fluorodeoxyglucose uptakes) patterns of metastatic thyroid cancer correlate with patient outcome? *Endocr -Related Cancer*. (2011) 18:159–69. doi: 10.1677/ERC-10-0233
- Robbins RJ, Wan Q, Grewal RK, Reibke R, Gonen M, Strauss HW, et al. Realtime prognosis for metastatic thyroid carcinoma based on 2-[18F]fluoro-2deoxy-D-glucose-positron emission tomography scanning. J Clin Endocrinol Metabol. (2006) 91:498–505. doi: 10.1210/jc.2005-1534
- 74. Lee SJ, Jung SL, Kim BS, Ahn KJ, Choi HS, Lim DJ, et al. Radiofrequency ablation to treat loco-regional recurrence of well-differentiated thyroid carcinoma. *Kor J Radiol.* (2014) 15:817–26. doi: 10.3348/kjr.2014.15.6.817
- 75. Cazzato RL, Bonichon F, Buy X, Godbert Y, de Figuereido BH, Pointillart V, et al. Over ten years of single-institution experience in percutaneous image-guided treatment of bone metastases from differentiated thyroid cancer. *Eur J Surg Oncol.* (2015) 41:1247–55. doi: 10.1016/j.ejso.2015. 06.005
- 76. Hay ID, Lee RA, Davidge-Pitts C, Reading CC, Charboneau JW. Longterm outcome of ultrasound-guided percutaneous ethanol ablation of selected "recurrent" neck nodal metastases in 25 patients with TNM stages III or IVA papillary thyroid carcinoma previously treated by surgery and 131I therapy. *Surgery.* (2013) 154:1448–54; discussion 54–5. doi: 10.1016/j.surg.2013. 07.007
- Fromigue J, De Baere T, Baudin E, Dromain C, Leboulleux S, Schlumberger M. Chemoembolization for liver metastases from medullary thyroid carcinoma. J Clin Endocrinol Metabol. (2006) 91:2496–9. doi: 10.1210/jc.20 05-2401
- Cazzato RL, Garnon J, Koch G, Shaygi B, Tsoumakidou G, Caudrelier J, et al. Current role of interventional radiology in the management of visceral and bone metastases from thyroid cancer. *Gland Surg.* (2018) 7:80–8. doi: 10.21037/gs.2017.12.08
- Orita Y, Sugitani I, Takao S, Toda K, Manabe J, Miyata S. Prospective evaluation of zoledronic acid in the treatment of bone metastases from differentiated thyroid carcinoma. *Ann Surg Oncol.* (2015) 22:4008–13. doi: 10.1245/s10434-015-4497-0

- Brose MS, Nutting CM, Jarzab B, Elisei R, Siena S, Bastholt L, et al. Sorafenib in radioactive iodine-refractory, locally advanced or metastatic differentiated thyroid cancer: a randomised, double-blind, phase 3 trial. *Lancet.* (2014) 384:319–28. doi: 10.1016/S0140-6736(14)60421-9
- Schlumberger M, Tahara M, Wirth LJ, Robinson B, Brose MS, Elisei R, et al. Lenvatinib versus placebo in radioiodine-refractory thyroid cancer. N Engl J Med. (2015) 372:621–30. doi: 10.1056/NEJMoa1406470
- Brose MS, Worden FP, Newbold KL, Guo M, Hurria A. Effect of age on the efficacy and safety of lenvatinib in radioiodine-refractory differentiated thyroid cancer in the phase III SELECT trial. J Clin Oncol. (2017) 35:2692–9. doi: 10.1200/JCO.2016.71.6472
- Berdelou A, Borget I, Godbert Y, Nguyen T, Garcia ME, Chougnet CN, et al. Lenvatinib for the treatment of radioiodine-refractory thyroid cancer in real-life practice. *Thyroid*. (2017). doi: 10.1089/thy.2017.0205
- 84. Yu ST, Ge JN, Luo JY, Wei ZG, Sun BH, Lei ST. Treatment-related adverse effects with TKIs in patients with advanced or radioiodine refractory differentiated thyroid carcinoma: a systematic review and meta-analysis. *Cancer Manage Res.* (2019) 11:1525–32. doi: 10.2147/CMAR.S191499
- Capdevila J, Newbold K, Licitra L, Popovtzer A, Moreso F, Zamorano J, et al. Optimisation of treatment with lenvatinib in radioactive iodinerefractory differentiated thyroid cancer. *Cancer Treat Rev.* (2018) 69:164–76. doi: 10.1016/j.ctrv.2018.06.019
- Cabanillas ME, Takahashi S. Managing the adverse events associated with lenvatinib therapy in radioiodine-refractory differentiated thyroid cancer. *Semin Oncol.* (2019) 46:57–64. doi: 10.1053/j.seminoncol.2018.11.004
- Varricchi G, Loffredo S, Marone G, Modestino L, Fallahi P, Ferrari SM, et al. The immune landscape of thyroid cancer in the context of immune checkpoint inhibition. *Int J Mol Sci.* (2019) 20:3934. doi: 10.3390/ijms20163934
- Mehnert JM, Varga A, Brose MS, Aggarwal RR, Lin CC, Prawira A, et al. Safety and antitumor activity of the anti-PD-1 antibody pembrolizumab in patients with advanced, PD-L1-positive papillary or follicular thyroid cancer. *BMC Cancer*. (2019) 19:196. doi: 10.1186/s12885-019-5380-3

Conflict of Interest: The authors declare that the research was conducted in the absence of any commercial or financial relationships that could be construed as a potential conflict of interest.

Copyright © 2020 Matrone, Campopiano, Nervo, Sapuppo, Tavarelli and De Leo. This is an open-access article distributed under the terms of the Creative Commons Attribution License (CC BY). The use, distribution or reproduction in other forums is permitted, provided the original author(s) and the copyright owner(s) are credited and that the original publication in this journal is cited, in accordance with accepted academic practice. No use, distribution or reproduction is permitted which does not comply with these terms.