# A case of severe cutaneous adverse reaction following administration of the Janssen Ad26.COV2.S COVID-19 vaccine



Kristen Lospinoso, BS, <sup>a,b</sup> Cameron S. Nichols, MD, <sup>a</sup> Stephen J. Malachowski, MD, <sup>a</sup> Mark C. Mochel, MD, <sup>a,c</sup> and Fnu Nutan, MD <sup>a</sup> Richmond, Virginia

Key words: AGEP; COVID-19; DRESS; severe adverse cutaneous reaction; vaccine.

#### INTRODUCTION

On 21 January 2021, an interim analysis of a phase-3 clinical trial revealed that the investigational, recombinant-vector COVID-19 vaccine developed by Janssen Pharmaceuticals, Janssen Ad26.COV2.S, was both effective and safe in preventing moderate and severe COVID-19 in adults. The vaccine was approved in late February 2021 by the Food and Drug Administration, following Pfizer's BNT162b2 and Moderna's messenger RNA-1273 approval in in December 2020. All 3 vaccines are considered safe by clinical trials. Fatigue, myalgias, and headaches have been reported in up to 10% of both of the Pfizer and Moderna vaccine recipients. About 1.5% of the patients who received the Moderna vaccine reported hypersensitivity reactions, such as rash and urticaria, and similar morbilliform hypersensitivity rashes have been reported with the Pfizer vaccine.<sup>3,4</sup> Johnson and Johnson's vaccine had generally mild side effects in clinical trials, including fever in 9% of volunteers.<sup>1</sup>

As the number of vaccinated individuals in the general population rises, sporadic, atypical reactions are more likely to be observed and reported. Herein, we report a case of a 74-year old man who experienced a severe cutaneous adverse reaction (SCAR) following administration of the Janssen Ad26.COV2.S vaccine. The differential diagnosis included acute generalized exanthematous pustulosis (AGEP), drug reaction with eosinophilia and

Abbreviations used:

AGEP: acute generalized exanthematous

pustulosis

DRESS: drug reaction with eosinophilia and sys-

temic symptoms

SCAR: severe cutaneous adverse reaction

systemic symptoms (DRESS), and AGEP-DRESS overlap.

#### CASE REPORT

A 74-year-old man with panhypopituitarism secondary to craniopharyngioma resection, vision loss of the left eye, neurogenic bladder, and obstructive sleep apnea presented to the emergency room at Virginia Commonwealth University Medical Center with a new-onset rash beginning 3 days (t + 3) after receiving the Janssen Ad26.COV2.S vaccine; he reported ipsilateral arm discomfort, including the axilla, within 24 hours of administration. Sulfa drugs and amoxicillin-clavulanic acid were his only known allergies; no prior vaccination-related reactions were reported. He denied recent illness or medication changes prior to onset. Of note, he took prednisone 5 mg daily for adrenal insufficiency, but his community dermatologist increased this to 20 mg daily for a suspected stasis dermatitis flare when this eruption was mostly on his lower extremities.

From the Deparment of Dermatology, Virginia Commonwealth University Health System<sup>a</sup>; Virginia Commonwealth University School of Medicine<sup>b</sup>; and Department of Pathology, Virginia Commonwealth University Health System.<sup>c</sup>

Funding sources: None.

Correspondence to: Stephen J. Malachowski, MD, Department of Dermatology, Nelson Clinic at Virginia Commonwealth University Medical Center, 401 North 11th Street, 5th Floor, Suite 520, Box 980164, Richmond, VA 23298-0164. E-mail: Stephen.Malachowski@vcuhealth.org. JAAD Case Reports 2021;13:134-7. 2352-5126

© 2021 by the American Academy of Dermatology, Inc. Published by Elsevier, Inc. This is an open access article under the CC BY-NC-ND license (http://creativecommons.org/licenses/by-nc-nd/4.0/).

https://doi.org/10.1016/j.jdcr.2021.05.010

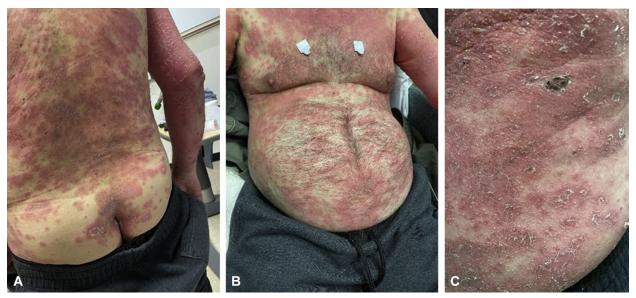

Fig 1. Widespread, erythematous plaques (A and B) with small, non-follicular pustules and scale (C).

Physical examination revealed a generalized distribution (50% of the body surface area) of erythematous plaques, studded with numerous small, non-follicular pustules (Fig 1). The rash spared the face, genitals, and mucosae. Significant acral swelling was observed in the absence of palpable lymphadenopathy.

Laboratory test results at presentation (t + 13)were notable for an elevated white blood cell count reflecting absolute neutrophilia and an elevated eosinophil count (Table I). Within 24 hours, his eosinophil count roughly tripled to  $1.6 \times 10^9$  cells/L. Hepatic function panel results were within the normal limits, and creatinine levels elevated transiently but returned to normal. A biopsy from the right shoulder revealed epidermal spongiosis with focal, occasional, subcorneal neutrophilic pustules and dermal neutrophilic inflammation with eosinophils, consistent with a spongiotic and pustular drug eruption (Fig 2). A direct immunofluorescence study from the same site was negative.

Based on the clinical findings and workup, the differential diagnosis included AGEP, DRESS, and AGEP-DRESS overlap. He responded to oral prednisone 20 mg PO daily and topical steroids. At follow up (t+20), his liver enzymes and creatinine level remained stable and within the normal limits, his absolute eosinophil count was also within the normal range, and his skin had improved (Fig 3). The acral swelling was also reduced.

#### **DISCUSSION**

SCARs to drugs encompass a broad spectrum of conditions, mainly DRESS syndrome or druginduced hypersensitivity syndrome, Johnson syndrome, toxic epidermal necrolysis, and AGEP. SCARs are more commonly associated with certain drug categories, including anticonvulsants, antipsychotics, antibiotics, and allopurinol. Less frequently, cases of systemic and severe cutaneous reactions have been observed after vaccine administration.<sup>6</sup> Specifically, Stevens-Johnson syndrome, toxic epidermal necrolysis, and AGEP are serious, rare adverse events associated with a variety of vaccines, including those for pneumonia, influenza, and measles-mumps-rubella.

Severe systemic and cutaneous responses to vaccinations, although rare, pose a considerable risk for morbidity and mortality for affected patients. The current case demonstrates a SCAR in close temporal association with administration of the Janssen COVID-19 vaccine. Of the various conditions classified as severe cutaneous drug reactions, this case exhibited many features that could suggest AGEP, such as timing of the rash, absolute neutrophilia, lack of visceral involvement, and clinical morphology, although DRESS could not be definitively excluded. Absolute eosinophilia and acral swelling are compatible with DRESS but can be seen in AGEP, and the clinical and histologic morphologies of DRESS and AGEP can overlap.<sup>8,9</sup>

**Table I.** Results of the main diagnostic workup during admission. The workup was generally unremarkable, with the exception of neutrophilia and the eosinophil count; the eosinophil count later increased by a factor of 3 (data not shown). The electrocardiogram was within normal limits

Biochemistry			
Component	Value w/units	Normal range	
Sodium	124 mmol/L	135-145	
Potassium	5.5 mmol/L	3.6-5.1	
Chloride	91 mmol/L	100-110	
Carbon dioxide	27 mmol/L	21-33	
Anion gap	6 mmol/L	0-12	
Glucose	127 mg/dL	65-100	
BUN	19 mg/dL		
Creatinine	1.08 mg/dL	0.60-1.20	
Calcium	8.8 mg/dL	8.9-10.7	
AST	16 units/L	0-50	
ALT	7 units/L	0-60	
Alkaline Phosphatase	87 units/L	0-120	
Bilirubin, total	0.6 mg/dL	0.0-1.3	
Bilirubin, conjugated	0.3 mg/dL	0.0-0.4	

Complete	blood	count
----------	-------	-------

Component	Value w/units	Normal range
White blood cells	19.7 10 <sup>9</sup> /L	3.7-9.7
Red blood cells	4.47 10 <sup>12</sup> /L	4.54-5.78
Hemoglobin	14.6 g/dL	13.3-17.2
Hematocrit	43%	38.9-50.9
Platelets	359 10 <sup>9</sup> /L	179-373
% Neutrophils	92.10%	
% Lymphocytes	2.30%	
% Monocytes	2.50%	
% Eosinophils	2.80%	
% Basophils	0.30%	
Neutrophils	18.1 10 <sup>9</sup> /L	2.0-6.7
Lymphocytes	0.5 10 <sup>9</sup> /L	1.1-3.3
Monocytes	0.5 10 <sup>9</sup> /L	0.2-0.7
Eosinophils	0.6 10 <sup>9</sup> /L	0.0-0.4
Basophils	0.1 10 <sup>9</sup> /L	0.0-0.1
% Nucleated red blood cells	0.00%	0.0-0.2

Respiratory pathogen panel

Pathogen	Value w/units	Normal range
Adenovirus	Not Detected	
Coronavirus 229E	Not Detected	
Coronavirus HKU1	Not Detected	
Coronavirus NL63	Not Detected	
Coronavirus OC43	Not Detected	
Influenza A	Not Detected	
Influenza B	Not Detected	
Human	Not Detected	
metapneumovirus		
Parainfluenza 1	Not Detected	

Continued

Table I. Cont'd

Respiratory	pathogen panel	
Pathogen	Value w/units	Normal range
Parainfluenza 2	Not Detected	
Parainfluenza 3	Not Detected	
Parainfluenza 4	Not Detected	
Respiratory syncytial virus	Not Detected	
Rhinovirus/enterovirus	Not Detected	
Bordetella pertussis	Not Detected	
Chlamydophila pneumoniae	Not Detected	
Mycoplasma pneumoniae	Not Detected	
SARS-CoV-2, NAA	Not Detected	
Otl	her tests	
Component	Value w/units	Normal range
Erythrocyte sedimentation rate	14 mm/hour	0-15
C-reactive protein	8.7 mg/dL	0-0.5
Antinuclear antibody	Negative	
Cytomegalovirus DNA	0.00 (log)	
Epstein-Barr virus DNA	0.00 (log)	
Hepatitis A IgM/IgG	Not detected	

Hepatitis C core Not detected antibody Hepatitis B core antibody Positive IgG IgM Equivocal Hepatitis B surface Negative antigen Hepatitis B surface Positive antibody Hepatitis B viral DNA 0.00 (log) HIV screening Negative Negative Chlamydia NAA Neisseria gonorrhea NAA Negative Urinalysis WNL Blood culture Negative

ALP, Alkaline phosphatase; ALT, alanine aminotransferase; AST, aspartate aminotransferase; BUN, blood urea nitrogen; NAA, nucleic acid amplification; WNL, within normal limits.

Although urticarial lesions have been described in patients who have received all 3 of the currently approved COVID-19 vaccines, this case describes a SCAR that was temporally-associated with administration of Johnson and Johnson's Janssen Ad26.COV2.S vaccine. Concerns about possible adverse events may make patients hesitant to receive the vaccine, and physicians should remain up to date on this rapidly-evolving front so as to best advise and educate patients.

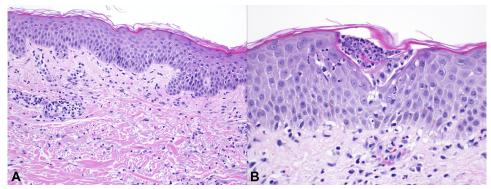

Fig 2. Histopathology of a biopsy from the right shoulder with (A) epidermal spongiosis and dermal neutrophilic inflammation with occasional eosinophils (hematoxylin-eosin staining; original magnification, ×200) and (**B**) scattered subcorneal neutrophilic pustules. (Hematoxylin-eosin staining; original magnification, ×400.)

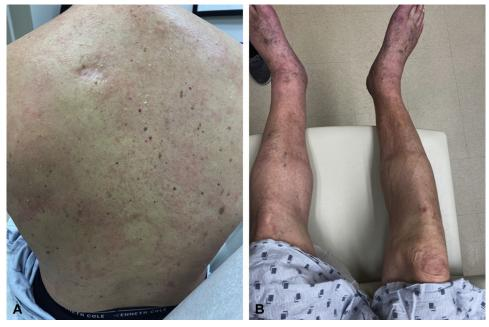

Fig 3. Markedly reduced density and decreased intensity of erythematous plaques on the torso and extremities (A and B) compared with the initial presentation (Fig 1). Improving lower extremity edema was also seen (B) but not pictured in Fig 1.

### Conflicts of interest

None declared.

## REFERENCES

- 1. Livingston EH, Malani PN, Creech CB. The Johnson & Johnson vaccine for COVID-19. JAMA. 2021;325(15):1575.
- 2. Wadman M. Public needs to prep for vaccine side effects. Science. 2020;370(6520):1022.
- 3. Wei N, Fishman M, Wattenberg D, Gordon M, Lebwohl M. 'COVID arm': a reaction to the Moderna vaccine. JAAD Case Rep.
- 4. Jedlowski PM, Jedlowski MF. Morbilliform rash after administration of Pfizer-BioNTech COVID-19 mRNA vaccine. Dermatol Online J. 2021;27(1):13030/qt4xs486zg.

- 5. Duong TA, Valeyrie-Allanore L, Wolkenstein P, Chosidow O. Severe cutaneous adverse reactions to drugs. Lancet. 2017; 390(10106):1996-2011.
- 6. Rosenblatt AE, Stein SL. Cutaneous reactions to vaccinations. Clin Dermatol. 2015;33(3):327-332.
- 7. Stone CA Jr, Rukasin CRF, Beachkofsky TM, Phillips EJ. Immune-mediated adverse reactions to vaccines. Br J Clin Pharmacol. 2019;85(12):2694-2706.
- 8. Kim DH, Koh YI. Comparison of diagnostic criteria and determination of prognostic factors for drug reaction with eosinophilia and systemic symptoms syndrome. Allergy Asthma Immunol Res. 2014;6(3):216-221.
- 9. Szatkowski J, Schwartz RA. Acute generalized exanthematous pustulosis (AGEP): a review and update. J Am Acad Dermatol. 2015;73(5):843-848.