Retinal Neural and Vascular Structure in Isolated Growth Hormone Deficiency Children and Evaluation of Growth Hormone Treatment Effect

Özge Yüce¹, O Nuriye Gökçen Yalçın², Aysun Bideci¹, Esra Döğer¹, Hamdi Cihan Emeksiz¹, Murat Hasanreisoğlu²,
Zeynep Aktaş², O Orhun Çamurdan¹, Peyami Cinaz¹

¹Gazi University Faculty of Medicine, Department of Pediatric Endocrinology, Ankara, Turkey ²Gazi University Faculty of Medicine, Department of Ophthalmology, Ankara, Turkey

What is already known on this topic?

Reduced retinal vasculature has been shown in patients with growth hormone (GH) deficiency and insensitivity. However, retinal neural morphology in these patients evaluated in different studies, reported different results. Unlike retinal vascularization, data regarding retinal neural structure are discrepant between different studies. Some studies reported increased, while others reported decreased retinal nerve fibre layer thickness or macular thickness. Additionally, different parameters have been used in the limited number of studies evaluating the effect of GH treatment on ocular tissues.

What this study adds?

Our findings suggest that GH deficiency may lead to decreased retinal vascularization. However, retinal neural growth and differentiation were not affected by GH deficiency. We also evaluated the effect of GH treatment on the retina and observed that GH treatment did not cause any retinal changes.

Abstract

Objective: To evaluate neural and vascular retinal morphology of children with isolated growth hormone deficiency (GHD) and to determine any retinal changes due to GH treatment.

Methods: Twenty-eight children with isolated GHD and 53 age-, gender- and body mass index-matched healthy volunteers were enrolled in this prospective study. The retinal nerve fibre layer (RNFL) and macular thickness (MT) were measured, as well as intraocular pressure (IOP). The number of retinal vascular branching points were calculated. Effect of GH treatment on the retina and IOP was evaluated after one year of treatment. Measurements were also made in the control group at baseline and following the initial examination. Pre- and post-treatment changes were compared. The findings were also compared with those of the controls. The correlation between ocular dimensions and insulin-like growth factor-I (IGF-1) levels were also analysed.

Results: The number of branching points was significantly lower in GHD patients as compared with control subjects $(15.11 \pm 2.67 \text{ and } 19.70 \pm 3.37$, respectively, p = 0.05 for all comparisons). No statistically significant differences were found in mean RNFL, MT and IOP values between GHD patients and control subjects. GH treatment did not create any significant changes in the retinal vascularization or other retinal neural parameters and IOP either within the patient group or when compared with the control group. No correlations were observed between ocular dimensions and IGF-1 levels.

Conclusion: Our findings suggest that isolated GHD may lead to decreased retinal vascularization. However, retinal neural growth and differentiation were not affected by GHD. These findings may be related to the fetal development process of pituitary somatotropic cells and the retina. Additionally, GH treatment did not cause any changes in retinal neural and vascular tissues.

Keywords: Growth hormone deficiency, retinal neural development, retinal vascularization, growth hormone treatment



Address for Correspondence: Özge Yüce MD,

Introduction

Growth hormone (GH) is released from pituitary somatotrophs into the circulation and is essential for postnatal growth and development. Experimental models have demonstrated the presence and effect of pituitary GH in many extrapituitary sites, including the nervous, reproductive, immune and vascular systems (1,2). The ocular neural and vascular system is one of these sites.

The possible role and effect of pituitary GH and subsequently generated insulin-like growth factor-1 (IGF-1) on retinal development is controversial. However, a few recent human studies have emphasized its functional role. Although GH and various growth factors (IGFs, vascular endothelial growth factor, fibroblast growth factor and transforming growth factor-beta) are often thought to be produced locally and act in autocrine/paracrine ways to promote the maintenance, survival and differentiation of retinal tissues, this is only partially true for the vascularization and neurogenesis of the retina before the functional differentiation of pituitary somatotrophs (3).

Abnormal ocular findings such as optic nerve hypoplasia, disc dysfunction, increased corneal thickness, reduced retinal vascularization and short axial length in GHD patients demonstrate the effect of reduced GH production on the developing ocular tissues (4,5,6,7,8). Presence of pituitary GH in the human retina and vitreous fluid also provides further evidence for a possible role of GH in ocular development (9,10). Consequently, ocular tissues seem to represent a target site for pituitary GH action, as suggested by several human and animal studies. Based on these studies, we aimed to evaluate retinal neural and vascular structure in isolated GHD patients. Another objective of this study was to assess any retinal changes developing as a result of GH treatment.

Methods

This prospective study consisted of 28 patients with severe short stature (height standard deviation score less than -3) at diagnosis and whose growth velocity was lower than 4 cm/year or below expectations for the pubertal stage. Patients were excluded if they had a history of being preterm or small for gestational age at birth; a history of cardiovascular, thyroid, hepatic or renal disease or obesity; current hypertension, chromosomal abnormalities or, in addition to their already known ocular disease, had severe refractive errors or a family history of ocular hypertension/ glaucoma. Pubertal staging was assessed by Tanner stage according to breast development in girls and genital development in boys (11). Routine biochemical tests, complete blood counts, thyroid function tests and serum tissue transglutaminase antibodies were obtained in all patients. Bone age was evaluated by using the Greulich and Pyle atlas. Pituitary magnetic resonance imaging (MRI) was performed in all to exclude presence of a structural anomaly. All patients underwent a GH stimulation test performed with L-Dopa and Clonidine. IGF-1 and IGF-binding protein-3 (IGFBP-3) levels were also measured. A peak GH responses below 10 µg/L after two stimulation tests was accepted as GH deficiency. The diagnosis of GHD was confirmed according to the clinical, auxological and biochemical criteria of the Growth Hormone Research Society (12). In diagnosed patients, recombinant human GH treatment was started at an initial daily dose of 0.025 mg/kg. During the study, IGF-1 and IGFBP-3 levels were measured at intervals of 3-6 months and the GH dose was adjusted to maintain serum IGF-1 levels above + 2 standard deviation (SD), but not exceeding + 3 SD levels.

Fifty-three healthy children who were carefully matched for age, gender, body mass index (BMI) and pubertal staging were recruited as the control group from the siblings of patients and children who had presented to the health care unit for a routine examination. Healthy volunteers were recalled at the end of the first year following the initial selection. The study protocol was approved by the ethics committee of Gazi University, Faculty of Medicine (approval number: 357-14/07/2014). Parents of the patients and controls were informed about the study and informed consent was obtained.

Assessment of Retinal Vascularization and Retinal Thickness

All patients and controls underwent a complete ophthalmologic examination, including an autorefractometer (RM8900; Topcon), best-corrected visual acuity measurements with a 6 meter Snellen eye chart, slitlamp biomicroscopy, fundus examination and intraocular pressure (IOP) measurement. The subjects also underwent an examination with the Heidelberg Spectralis-OCT (Spectralis; Heidelberg Engineering, Heidelberg, Germany). Central subfield macular thickness (MT) and peripapillary retinal nerve fibre layer (RNFL) thickness were assessed to evaluate retinal neurogenesis. The RNFL measurements were determined globally and for six regions including temporal, supertemporal, supernasal, nasal, inferotemporal and inferonasal regions. The number of retinal vascular branching points was obtained from infrared images. Optic nerve head (ONH) centered near-infrared reflectance pictures were obtained with a 30° field of view. A frame to

calculate retinal vascular branching points was set for each eye to minimize individual disparity. Temporal border of the fovea was defined as the temporal border of the frame. The other borders were calculated as 4000 μm away from the center of the ONH.

RNFL thickness, MT and retinal vascularity were evaluated again after 12 months of treatment and any retinal IOP changes, were recorded. Additionally, the correlation of changes with IGF-1 levels were calculated. The controls were also called back one year following their initial examination to record any retinal changes associated with age and puberty.

Statistical Analysis

All statistical calculations were performed using SPSS version 20 (SPSS, IBM Inc., Chicago). The subjects' right eyes were selected for statistical analysis. Descriptive statistics were computed as means \pm SD. Parameters with normal distribution were analysed with the t-test and parameters with non-normal distribution with the Mann-Whitney U test. Differences between values before and after GH treatment were evaluated using paired samples t-tests. The linear relationships between variables were evaluated using Pearson's correlation tests. A p value < 0.05 was considered statistically significant.

Results

A total of 28 (female/male ratio: 14:14) isolated GHD patients and 53 (female/male ratio: 33:20) age- and gendermatched healthy children aged 12.46 ± 2.41 and 11.32 ± 3.1 years, respectively, were included in the study. No statistical difference was observed among the groups in terms of age, gender or BMI (p>0.05). Puberty was compatible with Tanner stage 1 in nine patients and in 19 control subjects (p>0.05). Tanner stage 2 and 3 occurred in the remaining subjects (8 patients and 15 control subjects in stage 2; 11 patients and 19 control subjects in stage 3). Routine biochemical tests, complete blood counts, thyroid function tests and serum tissue transglutaminase antibodies were within normal limits. Pituitary MRI was normal in all patients.

The best corrected visual acuities of all subjects were 6/6. None of the differences in spherical equivalent, MT and four quadrant RNFL thickness, IOP among patients and control subjects were significant (p > 0.05). The mean number of vascular branching points was 15.11 ± 2.67 in the study group and 19.70 ± 3.37 in the control group (p < 0.01, Figure 1). All ocular parameters of both groups are compared in Table 1.

At the end of the first year, eye parameters of all 28 patients were checked. No significant changes were observed in

| Table 1. Ocular parameters of patient and o | control groups |
|---|----------------|
| at baseline | |

| Variables | Groups | | |
|-------------------------------------|--------------------|-----------------------|---------|
| | Patients (n = 28) | Controls ($n = 53$) | p value |
| IOP | 16.18±2.79 | 15.47 <u>+</u> 2.55 | 0.27 |
| CSFMT | 268.07 ± 18.70 | 266.38 ± 20.94 | 0.711 |
| Ν | 70.21 ± 13.44 | 70.58 ± 10.39 | 0.899 |
| Ι | 243.18±42.16 | 255.19 <u>+</u> 26.15 | 0.177 |
| Т | 73.32 ± 8.87 | 74.53 ± 10.79 | 0.592 |
| S | 240.75 ± 41.64 | 250.09 <u>+</u> 28.35 | 0.293 |
| G | 96.39±12.28 | 99.72 <u>+</u> 8.30 | 0.206 |
| Number of branching points | 15.11 ± 2.67 | 19.70 ± 3.37 | < 0.001 |

n: number, IOP: intraocular pressure, CSFMT: central subfield macular thickness, N: nasal, I: inferior, T: temporal, S: superior, G: global

| Table 2. Ocular parameters of patients before and after |
|---|
| 1-year of growth hormone treatment |

| Variables | Patients $(n = 28)$ | | |
|----------------------------------|---------------------|--------------------|---------|
| | Before treatment | After treatment | p value |
| IOP | 17.28 ± 1.90 | 16.46±1.68 | 0.093 |
| CSFMT | 260.14 ± 20.15 | 260.79 ± 21.86 | 0.661 |
| Ν | 69.71 ± 12.04 | 72.93 ± 14 | 0.08 |
| Ι | 253.64 ± 35.50 | 241.36 ± 44.50 | 0.157 |
| Т | 71.36 ± 7.38 | 71.21 ± 90 | 0.889 |
| S | 238.71 ± 48.53 | 238.57 ± 47 | 0.976 |
| G | 94.57 ± 10.17 | 95.93 ± 13.22 | 0.254 |
| Number of branching points | 14.43 ± 2.10 | 13.14±1.90 | 0.079 |

n: number, IOP: intraocular pressure, CSFMT: central subfield macular thickness, N: nasal, I: inferior, T: temporal, S: superior, G: global

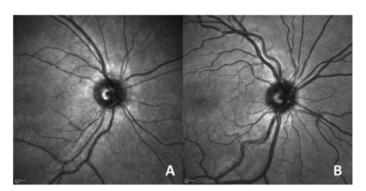

Figure 1. Infrared images; A) reduced retinal vascularization in a 10-year-old growth hormone deficiency patient, B) normal retinal vascularization in a 10-year-old healthy subject the MT, RNFL thickness, IOP and the number of vascular branching points after treatment (p > 0.05; Table 2). In one GHD patient, optic disc drusen were detected and the patient was followed.

Additionally, retinal vascularization, IOP, MT and RNFL thickness did not show any significant correlation with an increase in IGF-1 levels (r = 0.003; r = 0.12; r = -0.06; r = 0.16, respectively, p > 0.05 for all).

The first-year evaluation of the control group could be performed in only 17 subjects. No significant differences in ocular parameters related to pubertal development and age were observed in these subjects. The stastistical results of the initial comparison were not different from the statistical results of the second comparison in which we compared the retinal measurements of the patients that were under treatment with GH and the controls.

Discussion

In this prospective study, we have essentially examined the retinal neural and vascular structures in patients with isolated GHD to explore whether GH treatment will cause any retinal change. We observed that the MT and RNFL thickness of patients was not different from healthy controls, while retinal vascularization decreased. On the other hand, GH treatment did not cause any retinal neuro-vascular changes.

Hellström et al (7) first reported reduced retinal vasculature in isolated GHD patients. These authors also drew attention to the importance of GH and IGF-1 for normal retinal vascularization. More recently, Pereira-Gurgel et al (13) reported moderate reduction of retinal vascular branching points in isolated GHD patients. Another recent study also evaluated the effects of the GH/IGF-1 axis on retinal vascular branching and other characteristics in patients with GH insensitivity and reported reduced retinal vasculature and tortuosity of the retinal vessels (14). Similarly, our patients also showed reduced retinal vasculature. Based on these data, we suggest that the GH/ IGF-1 axis has an effect on retinal vasculature. However, we cannot show that pituitary GH has an effect on retinal neural development. In fact, GH and GH mRNA proteins have also been identified in retinal ganglion cells and can be traced within their axons in the retina within the optic fibre layer and outside the retina within the optic nerve, optic chiasm and optic tract (10,15,16). In view of this knowledge, we expected that the GHD would have led to greater thinning of the MT and RNFL thickness, but our findings did not support this expectation. Decreased peripapillary nerve fiber thickness and decreased optic disc size were previously described in some children with congenital GHD (17,18). The differences between these reports and our findings are probably due to the variety of causes of GHD as well as to differences in methodology.

The reason why retinal neural structure shows normal development while retinal vascularization is decreased in GH deficiency can be partially explained by the embryonic development process of these structures and somatotrop cells. GH producing cells can be identified at nine weeks of gestation (19), while embryonic neural development occurs in an earlier period. Therefore, it can be assumed that the development of the nervous system in its early stages is independent of GH and shows normal development, despite the lack of pituitary GH, or that its development is affected by GH produced in an extra pituitary site. Our findings also suggest that locally produced GH and factors are more effective in neural retinal development. This possibility is supported by the presence of GH immunoreactivity in the brain prior to the ontogeny of the pituitary gland and somatotroph differentiation, as has been demonstrated in the human and chicken brain (20,21). Vascularization of the retina normally starts at approximately 12 weeks of gestation, while pituitary somatotroph GH production has already begun and continues during fetal development, with little or no vascularization after birth (22,23). Normally, it is accepted that IGF-2 has a greater effect when fetal somatic and ocular development is considered. However, the effect of GH and IGF-1 on retinal vessels cannot be ignored. This hypothesis is supported by several studies showing a decrease in retinal vascularization in patients with GHD and GH insensitivity (24).

Another finding of this study was that GH treatment did not create any significant retinal changes, nor changes in IOP. The effect of a lack of effect of GH treatment on the retina can be explained in various ways. One proposal suggests that GH and IGF-1 cannot pass from the inner retinal barrier (25). Other proposals suggest that normalized GH and IGF-1 levels might not be sufficient to lead to significant retinal changes or that the follow-up time may be inadequate to evaluate retinal changes (26).

Previous data suggesting induction of neovascularization by IGF-1 following investigation of clinical conditions where an excess of IGF-1 is present in the serum (27,28,29,30). Treatment with GH, on the other hand, aims to normalize IGF-1 levels as much as possible and is not expected to induce a sustained excess of IGF-1, as in acromegaly or in patients with diabetic retinopathy. Another explanation may also be related to the impairment of the retinal blood barrier permeability and/or impairment of integrity in diabetic retinopathy.

Study Limitations

Our study has some limitations. As was the case with other similar studies, the lack of a genetic diagnosis was

the most significant limitation. Another limitation was the use of a semi-quantitative system to assess the retinal vascularization. Long-term treatment outcomes should be evaluated to determine correct and more extensive information about the effect of HGH treatment on the retina and this was also a potential limitation of our study.

Conclusion

The best of our knowledge, the current study is the first comprehensive prospective study to evaluate retinal structure (neural and vascular) in isolated GHD children. A selective reduction of retinal vascularization and normal retinal neural architecture may suggest that the GH/IGF-1 axis regulates retinal vascular development, but not the neural retina. Besides, our findings suggested that GH treatment is not associated with retinal changes. However, monitoring time, treatment dose and the etiology of GHD should be taken into consideration when stating that HGH treatment has no effect on ocular parameters. We recommend, therefore, that ophthalmologic evaluations should be performed in all GHD patients before institution of GH treatment and that these be repeated annually. Also, further studies with larger groups are required to clarify the functional role of GH on ocular growth and differentiation by using advanced measurement techniques.

Ethics

Ethics Committee Approval: The ethics committee Gazi University, Faculty of Medicine, Ankara (approval number: 357-14/07/2014).

Informed Consent: Informed consent was taken.

Peer-review: Externally peer-reviewed.

Authorship Contributions

Concept: Aysun Bideci, Özge Yüce, Design: Aysun Bideci, Özge Yüce, Murat Hasanreisoğlu, Data Collection or Processing: Özge Yüce, Esra Döğer, Hamdi Cihan Emeksiz, Nuriye Gökçen Yalçın, Analysis or Interpretation: Özge Yüce, Nuriye Gökçen Yalçın, Zeynep Aktaş, Peyami Cinaz, Literature Search: Özge Yüce, Orhun Çamurdan, Writing: Özge Yüce, Nuriye Gökçen Yalçın, Zeynep Aktaş.

Financial Disclosure: No financial support was received for this submission.

References

 Arámburo C, Alba-Betancourt C, Luna M, Harvey S. Expression and function of growth hormone in the nervous system: a brief review. Gen Comp Endocrinol 2014;203:35-42. Epub 2014 May 13

- Bartke A, Sun LY, Longo V. Somatotropic signaling: trade-offs between growth, reproductive development, and longevity. Physiol Rev 2013;93:571-598.
- Hellström A, Ley D, Hansen-Pupp I, Hallberg B, Ramenghi LA, Löfqvist C, Smith LE, Hård AL. Role of Insulinlike Growth Factor 1 in Fetal Development and in the Early Postnatal Life of Premature Infants. Am J Perinatol 2016;33:1067-1071. Epub 2016 Sep 7
- 4. Stewart C, Garcia-Filion P, Fink C, Ryabets-Lienhard A, Geffner ME, Borchert M. Efficacy of growth hormone replacement on anthropometric outcomes, obesity, and lipids in children with optic nerve hypoplasia and growth hormone deficiency. Int J Pediatr Endocrinol 2016;2016:5. Epub 2016 Mar 2
- Cemeroglu AP, Coulas T, Kleis L. Spectrum of clinical presentations and endocrinological findings of patients with septo-optic dysplasia: a retrospective study. J Pediatr Endocrinol Metab 2015;28:1057-1063.
- Nalcacioglu-Yuksekkaya P, Sen E, Elgin U, Hocaoglu M, Ozturk F, Yilmaz SA, Kendirci HN, Cetinkaya S, Aycan Z. Corneal properties in children with congenital isolated growth hormone deficiency. Int J Ophthalmol 2014;7:317-320.
- Hellström A, Svensson E, Carlsson B, Niklasson A, Albertsson-Wikland K. Reduced retinal vascularization in children with growth hormone deficiency. J Clin Endocrinol Metabol 1999;84:795-798.
- 8. Parentin F, Tonini G, Perissutti P. Refractive evaluation in children with growth defect. Curr Eye Res 2004;28:11-15.
- Harvey S, Parker E, Macdonald I, Sanders EJ. Growth hormone is present in the human retina and vitreous fluid. Neurosci Lett 2009;455:199-202. Epub 2009 Mar 27
- Sanders EJ, Parker E, Harvey S. Endogenous growth hormone in human retinal ganglion cells correlates with cell survival. Mol Vis 2009;15:920-926. Epub 2009 May 4
- 11. Marshall WA, Tanner JM. Variations in pattern of pubertal changes in girls. Arch Dis Child 1969;44:291-303.
- 12. Growth Hormone Research Society. Consensus guidelines for the diagnosis and treatment of growth hormone (GH) deficiency in childhood and adolescence: summary statement of the GH Research Society. J Clin Endocrinol Metab 2000;85:3990-3993.
- Pereira-Gurgel VM, Faro AC, Salvatori R, Chagas TA, Carvalho-Junior JF, Oliveira CR, Costa UM, Melo GB, Hellström A, Aguiar-Oliveira MH. Abnormal vascular and neural retinal morphology in congenital lifetime isolated growth hormone deficiency. Growth Horm IGF Res 2016;30:11-15. Epub 2016 Jul 27
- 14. Sekeroglu HT, Kadayıfcılar S, Kasım B, Arslan U, Ozon A. Effects of GH/IGF-1 Axis on Retinal Vascular Morphology: Retinal Vascular Characteristics in a Clinical Setting with Severe IGF-1 Deficiency. Ophthalmic Genet 2016;37:53-58. Epub 2014 Jul 31
- 15. Baudet ML, Hassanali Z, Sawicki G, List EO, Kopchick JJ, Harvey S. Growth hormone action in the developing neural retina: a proteomic analysis. Proteomics 2008;8:389-401.
- Baudet ML, Rattray D, Harvey S. Growth hormone and its receptor in projection neurons of the chick visual system: Retinofugal and tectotubular tracts. Neuroscience 2007;148:151-163. Epub 2007 Jul 9
- 17. Nalcacioglu-Yuksekkaya P, Sen E, Yilmaz S, Elgin U, Gunaydin S, Aycan Z. Decreased retinal nerve fiber layer thickness in patients with congenital isolated growth hormone de- ficiency. Eur J Ophthalmol 2014;6:873-878. Epub 2014 May 1
- Collette-Solberg PF, Liu GT, Satin-Smith M, Katz LL, Moshang T Jr. Pseudopapilledema and congenital disc anomalies in growth hormone deficiency. J Pediatr Endocrinol Metab 1998;11:261-265.
- Sperling M. Disorders of Growth Hormone/Insulin-like growth factor secretion and action. Pediatric endocrinology. 2nd ed. Philadelphia, PA: WB Saunders, 2002;221-288.

- Pérez-Ibave DC, Rodríguez-Sánchez IP, Garza-Rodríguez Mde L, Barrera-Saldaña HA. Extrapituitary growth hormone synthesis in humans. Growth Horm IGF Res 2014;24:47-53. Epub 2014 Feb 12
- Martínez-Moreno C, Andres A, Giterman D, Karpinski E, Harvey S. Growth hormone and retinal ganglion cell function: QNR/D cells as an experimental model. Gen Comp Endocrinol 2014;195:183-189. Epub 2013 Nov 13
- 22. Hard AL, Smith LE, Hellström A. Nutrition, insulin-like growth factor-1 and retinopathy of prematurity. Semin Fetal Neonatal Med 2013;18:136-142.
- 23. Ashton N. Retinal angiogenesis in the human embryo. Br Med Bull 1970;26:103-106.
- 24. Cuthbertson RA, Beck F, Senior PV, Haralambidis J, Penshchow JD, Coghlan JP. Insulin-like growth factor II may play a local role in the regulation of ocular size. Development 1989;107:123-130.

- 25. Chawla R, Tripathy K, Temkar S, Kumar V. Internal limiting membrane: The innermost retinal barrier. Med Hypotheses 2017;98:60-62. Epub 2016 Nov 25
- 26. Blank D, Riedl M, Reitner A, Schnack C, Schernthaner G, Clodi M, Frisch H, Luger A. Growth hormone replacement therapy is not associated with retinal changes. J Clin Endocrinol Metab 2000;85:634-636.
- 27. Grant MB, Mames RN, Fitzgerald C, Hazariwala KM, Cooper-DeHoff R, Caballero S, Estes KS. The efficacy of octreotide in the therapy of severe nonproliferative and early proliferative diabetic retinopathy: a randomized controlled study. Diabetes Care 2000;23:504-509.
- 28. Wilkinson-Berka JL, Wraight C, Werther G. The role of growth hormone, insulin-like growth factor and somatostatin in diabetic retinopathy. Curr Med Chem 2006;13:3307-3317.
- 29. Azzoug S, Chentli F. Diabetic retinopathy in acromegaly. Indian J Endocrinol Metab 2014;18:407-409.
- 30. Tran HA, Petrovsky N, Field AJ. Severe diabetic retinopathy: a rare complication of acromegaly. Intern Med J 2002;32:52-54.