Access this article online

Quick Response Code:



Website:

www.jlponline.org

DOI:

10.4103/0974-2727.199623

Immunohistochemistry-based comparative study in detection of Hirschsprung's disease in infants in a Tertiary Care Center

Bedabrata Mukhopadhyay, Moumita Sengupta¹, Chhanda Das¹, Madhumita Mukhopadhyay¹, Shibsankar Barman², Biswanath Mukhopadhyay³

Abstract:

BACKGROUND: Hirschsprung's disease (HD) is the major cause of pediatric intestinal obstruction with a complex pattern of inheritance. The absence of ganglion cells along with an analysis of hypertrophy and hyperplasia of nerves in the nerve plexus of submucosa and muscularis mucosae is regarded as a potential hallmark for its diagnosis.

AIMS AND OBJECTIVES: This study was undertaken to ascertain the (1) clinical profile, (2) mode of presentation, and (3) to compare the role of calretinin immunostaining with acetylcholinesterase in the diagnosis of HD.

MATERIALS AND METHODS: This prospective and observational study was conducted in the Department of Pathology, IPGME & R from June 2014 to May 2015. One hundred and four patients clinically and radiologically diagnosed with HD underwent surgery were included in the study. The data of every patient including age, sex, and presenting symptoms were recorded. Eventually, histopathological, calretinin, and acetylcholinesterase immunohistochemical examination were done.

RESULTS: Total numbers of cases studied were 104, which aged between 0 days and 365 days. Male preponderance (76.92%) was noted. The overall sensitivity, specificity, positive, and negative predictive value of acetylcholinesterase were 100%, 86.44%, 84.91%, and 100%, respectively. The concordance of detection of ganglion cells and nerve fibers, and thereby diagnosis of Hirschsprung's and non-HD using calretinin and the gold standard was statistically in strong agreement ($\kappa = 0.749$, 95% confidence interval: 0.635–0.863).

CONCLUSIONS: Calretinin stands out as the single and indispensable tool that differentiates HD from other mimickers.

Keywords:

Acetylcholinesterase, calretinin, Hirschsprung's disease, infants

Introduction

Hirschsprung's disease (HD), a genetic disorder with a complex pattern of inheritance, is the major cause of pediatric intestinal obstruction. Failure of migration of ganglion cells from neural crest leads to the development of aganglionic segments which varies from ultra-short to total intestinal involvement. According to a recent survey, the incidence of HD is 1 in 5343 live births with male preponderance. [4]

Qualitative and morphological evaluation of ganglion cells along with an analysis of hypertrophy and hyperplasia of nerves in the nerve plexus of submucosa and muscularis propria are regarded as a potential hallmark for diagnosis of HD.[5,6] Reliable diagnosis in hematoxylin and eosin (H and E) staining depends on observer's ability to analyze several serial sections.^[7] To maximize the diagnostic accuracy, especially in ultra-short segment HD, additional laboratory methods were introduced including enzyme histochemistry and immunohistochemistry (IHC) using neuronal markers. Aganglionic segments reveal increased enzyme histochemical acetylcholinesterase reaction in parasympathetic nerve fibers of lamina propria.[8-10] However, an alternative neuronal marker is essential to reduce false negative cases.[11,12] Qualitative evaluation of

How to cite this article: Mukhopadhyay B, Sengupta M, Das C, Mukhopadhyay M, Barman S, Mukhopadhyay B. Immunohistochemistry-based comparative study in detection of Hirschsprung's disease in infants in a Tertiary Care Center. J Lab Physicians 2017;9:76-80.

BHU, Varanasi, Uttar Pradesh. ¹Department of Pathology, Institute of Post Graduate Medical Education and Research, ²Department of Pediatric Surgery, NilRatan Sircar Medical College and Hospital, ³Department of Paediatric Surgery, Apollo Gleneagles Hospital, Kolkata, West Bengal, India

Department of

Biochemistry, IMS.

Address for correspondence:

Dr. Chhanda Das, 31 Eastern Park, Santoshpur, Kolkata - 700 075, West Bengal, India. E-mail: chhhdas@gmail.

Submission: 06-02-2016 Accepted: 29-06-2016 This is an open access article distributed under the terms of the Creative Commons Attribution-NonCommercial-ShareAlike 3.0 License, which allows others to remix, tweak, and build upon the work non-commercially, as long as the author is credited and the new creations are licensed under the identical terms.

For reprints contact: reprints@medknow.com

ganglion cells by calretinin IHC yielded no misdiagnosis or major discrepancies between observers.

Calretinin, a calcium-binding protein, plays an important role in the diagnosis of the aganglionic segment in HD. Calretinin expression is observed in ganglionic cells within the submucosal and myenteric plexus of normal bowel whereas aganglionic regions of HD lack calretinin expression. [13] In our study, we attempt to find the role of this novel method in the diagnosis of HD and compare the same with the acetylcholinesterase immunohistochemical technique considering H and E as the gold standard.

Materials and Methods

After obtaining Ethical Committee approval, this prospective and descriptive study was conducted in the Department of Pathology in collaboration with Department of Pediatric Surgery. Two pathologists conducted the histopathological and immunohistochemical interpretation blindly without knowing the clinical diagnosis. The final histological diagnosis was then compared with the immunohistochemical findings.

This study was undertaken from June 2014 to May 2015 taking 104 infants (age range: 0–365 days) with clinically and radiologically suspected HD. Radiological diagnosis was made after evaluation of the following parameters: (1) Transitional zone, (2) rectosigmoid index, (3) irregular contraction, (4) cobblestone appearance, (5) filling defect, and (6) lack of meconium defecation during the first 48 h. Anorectal manometry was also done in radiologically unequivocal cases. Patients with inadequate clinical information were not included in this study. After taking valid consent from the parents, a detailed history was taken, and clinical examination along with any presence of malformation was noted preoperatively.

The biopsy specimens were sent for histopathological examination. Two hundred and fifteen blocks (188 from biopsies and 27 from total colectomy specimens) were sectioned and stained with H and E stain. Representative sections from spastic segment, transitional zone, and ganglionic region were embedded. One distal colon full thickness sample and one proximal colon full thickness sample with microscopic evidence of ganglion cells were taken as positive controls. One slide of a previously diagnosed case of HD was taken as negative control.

All slides were examined under the light microscope by two observers. Positive interpretation (non-Hirschsprung's disease [NHD]) was based on the identification of at least one ganglion cell in representative sections. The absence of ganglion cells with or without hypertrophic nerve fiber in submucosa and muscularis propria is considered as HD.

Unbinding and comparing with immunohistochemical findings

One hundred and five blocks were selected for immunohistochemical staining. Blocks without representative tissue or containing only superficial mucosa were eliminated. Exactly 3 µm sections were taken on poly-l-lysine-coated slides. Ready-to-use Calretinin from cell Dako (FLEX Monoclonal Mouse Anti-Human Calretinin Clone DAK-Calret 1) was used for immunostaining after deparaffinization, clearing, and rehydration. The antibody used predominantly stained

cytoplasm and nuclei of ganglion cells. Calretinin was considered as positive if any specific staining was present either within the submucosal or the myenetric plexus. Mast cell staining was considered as internal positive control.

Acetylcholinesterase (AChE) is a marker of cholinergic nerves. For AChE IHC ready to use (BIORBYT :Protein & Antibodies Manufacturer &Supp,Headquarters Cambridge) AChE antibody (orb38623) was used on conventional formalin-fixed, paraffin-embedded tissue. It is a rabbit polyclonal anti-human immunoglobulin G. Detection of immunoreactive nerve bundles in the submucosa and muscularis externa along with aganglionosis is a strong indicator of HD [Figure 1]. Thickened nerves are detected by Labomed Pixel Pro $^{\rm TM}$ Software using ruler and diameter more than 40 μ m is considered as thickened nerve.

Statistical analysis

Histopathological diagnosis was taken as the "gold standard" and the other procedures were statistically analyzed using Chi-square test, sensitivity, specificity, positive predictive value, negative predictive value, and diagnostic accuracy, etc. Software used in statistical analysis of our study was MedCalc version 11.6 (MedCalc Software 2011, Mariakerke, Belgium). Agreements between two observers were analyzed.

Results

A total of 104 patients considered for the specified period that satisfied the inclusion and exclusion criteria were enrolled in our study.

Clinical profile

A total no of 104 cases were included in this study of which 80 patients were male (76.92%) and the rest 24 patients (23.08%) were female [Figure 2]. The age ranged was from 0 days to 1 year. Sixty-two (59.62%) of 104 cases were neonates. Five (4.8%) were from 0 days to 2 days, 57 (54.80%) were from 3 days to 28 days and remaining 42 (40.4%) presented 29 days–1 year. Delayed passage of meconium (37.5%) was the main diagnostic symptom in most cases, followed by abdominal distension (32.7%). Other presenting symptoms

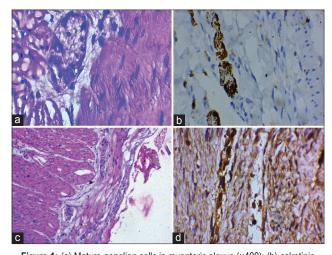

Figure 1: (a) Mature ganglion cells in myenteric plexus (×400); (b) calretinin positive immunohistochemistry; (c) hypertrophic nerve fibers; (d) acetylcholine positive nerve fiber

were gastrointestinal perforation, bilious vomiting, and meconium ileus [Table 1].

Histopathological examination

To define the site of involvement in Hirschsprung's disease, we subdivided as follows: (1) Rectosigmoid (short segment), (2) long segment, (3) ultra-short segment, (4) total colonic, and (5) total intestinal.

Table 2 shows that the most common site of involvement was a rectosigmoid region (79.8%).

Two hundred and fifteen histopathological slides were examined by two pathologists blindly. A discrepancy was noted in only one case. High consensus was found between two observers (P < 0.001).

Acetylcholinesterase immunohistochemistry

Regarding AChE IHC examination, 105 slides from 104 patients were examined. Satisfactory concordance was obtained between H and E reports and AChE study. Overall sensitivity, specificity, positive, and negative predictive value were 100%, 86.44%, 84.91%, and 100%, respectively [Table 3].

Immunohistochemistry profiling of calretinin

One hundred and five blocks were selected for calretinin IHC. All representative areas including lamina propria, submucosa, and muscularis mucosae were examined for detection of calretinin positivity by two pathologists blindly. Satisfactory concordance was obtained between H and E reports and calretinin study. Overall sensitivity, specificity, positive, and negative predictive value were 100%, 92.73%, 92.45%, and 100%, respectively [Table 4].

Cross tabulation of findings obtained by the two observers of both immunohistochemical staining on 105 slides from 104 patients with suspected Hirschsprung's disease

The calretinin results were compared with the gold standard. The concordance of detection of ganglion cells and nerve fibers, and thereby diagnosis of Hirschsprung's and NHD using calretinin and the gold standard was statistically in strong agreement ($\kappa = 0.749, 95\%$ confidence interval 0.635–0.863) [Table 5, correction of both IHC].

Discussion

Being the major cause of pediatric intestinal dysmotility, priority is given to the early diagnosis of HD which is characterized by aganglionosis and cholinergic hyperactivity. [114] Diagnostic modalities are broadly divided into (1) clinical examination, (2) radiological examination, and (3) histopathological examination of the biopsy specimens. De Lorijn *et al.* stated the highest sensitivity (93%) and specificity (100%) of rectal suction biopsies among all diagnostic methods. [15] Biopsy specimens can be subdivided into the following categories depending on depth of the biopsies - biopsy specimens containing mucosa and muscularis mucosae; mucosa, muscularis mucosae, submucosa, and muscularis propria; muscularis propria only; mucosa, muscularis mucosae, and submucosa; and mucosa, muscularis mucosae, and submucosa; and mucosa, muscularis mucosae, and superficial submucosa.

Table 1: Clinical manifestation of patients with Hirschsprung's disease

Symptoms and signs	n (%)
Delayed passage of meconium	39 (37.5)
Abdominal distention	34 (32.7)
GI perforation	21 (20.19)
Bilious vomiting	8 (7.69)
Meconium ileus	2 (1.92)

GI = Gastrointestinal

Table 2: Distribution of different types of involved segment

Length of bowel involved	Number of cases (%)
Rectosigmoid (short segment)	83 (79.8)
Long segment	11 (10.58)
Total colonic	9 (8.65)
Ultra short segment	1 (0.97)
Total intestinal	0
Total cases	104 (100)

Table 3: Detection of ganglion cells and nerve fibers by routine hematoxylin and eosin staining and acetylcholinesterase immunohistochemical analysis in patients suspected of having Hirschsprung's disease

Number of cases	H and E	AChE	MM-s	MM	SM-s	SM	MP	MP-o
			0	E	0	0	46	
51	+	+	0	5	0	0	46	U
8	-	+	0	3	0	0	5	0
00	+	-	0	0	0	0	0	0
45	-	-	0	15	0	0	30	0

H and E = Hematoxylin and eosin, AChE = Acetylcholinesterase, MM = Biopsy specimens containing mucosa and muscularis mucosae, MM-s = Mucosa and superficial muscularis mucosae, MP = Mucosa, muscularis mucosae, submucosa, and muscularis propria, MP-o = Muscularis propria only, SM = Mucosa, muscularis mucosae, and submucosa, SM-s = Mucosa, muscularis mucosae, and submucosa

Table 4: Detection of ganglion cells by routine hematoxylin and eosin staining and calretinin immunohistochemical analysis in patients suspected of having Hirschsprung's disease

Total	H and E	Calret	MM-s	MM	SM-s	SM	MP	MP-o
51	+	+	0	5	0	0	46	0
4	-	+	0	4	0	0	0	0
0	+	-	0	0	0	0	0	0
49	_	_	0	18	0	0	31	0

MM = Biopsy specimens containing mucosa and muscularis mucosae, MM-s = Mucosa and superficial muscularis mucosae, MP = Mucosa, muscularis mucosae, submucosa, and muscularis propria, MP-o = Muscularis propria only, SM = Mucosa, muscularis mucosae, and submucosa, SM-s = Mucosa, muscularis mucosae, and superficial submucosa, Calret = Calretinin

In conventional H and E stain, NHD and HD are categorized depending on the presence and absence of ganglion cells in one or more tissue sections. [17] False positive interpretation of HD is usually contributed by the following factors (1) minimally appreciable submucosa depending on the biopsy obtained, (2) inappreciable and infrequent ganglion cells in submucosa, (3) difficulty in identification of immature ganglion cells specially in neonates, and (4) observers' error due to lack of experience.

Table 5: Correlation between acetylcholinesterase immunohistochemistry and calretinin immunohistochemistry

Calret		AchE method						
method	HD	NHD	SUSP	Total				
HD	43	4	2	49				
NHD	2	47	6	55				
SUSP	0	0	0	0				
Total	45	51	8	104				

Calret = Calretinin, AchE = Acetylcholinesterase, HD = Hirschsprung's disease, NHD = Non-Hirschsprung's disease, SUSP = Suspicious of Hirschsprung's disease

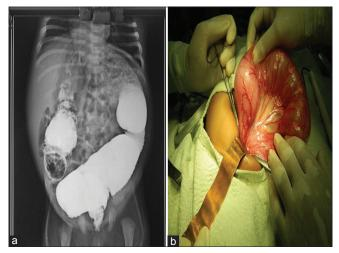

Figure 2: (a) Transitional zone in barium enema; (b) intraoperative dilated colon

To minimize false positive cases of HD, especially in case of hypoganglionosis, other ancillary investigations such as enzyme histochemistry and IHC were introduced. The principle of histochemistry is based on detection of enzyme AChE secreted by extrinsic preganglionic parasympathetic nerves that accumulate in excess in muscularis mucosae and circular muscle. In spite of several advantages of AChE histochemistry, technical difficulties and pitfalls were reported by several authors. The requirement of fresh frozen tissue is considered as one of main obstacles in routine laboratory method followed by certain diagnostic pitfalls like an age-pattern relationship (Pattern I). In part of the property of the proper

In our study, we selected AChE IHC to overcome the disadvantages of histochemistry. We also compare the utilization of AChE IHC along with calretinin which is a general neuronal marker of both mature and immature neurons. Calretinin IHC was found superior to AChE IHC in our study considering the following aspects:

- Being a calcium binding protein, calretinin express in submucosal and myenteric plexus of the ganglionic bowel.
 Qualitative evaluation of calretinin is simple and specific.
 However, interpretation in case of AChE IHC depends on the level of parasympathetic hypersecretion
- Monoclonal mouse anti-human calretinin antibody stained cytoplasm and nuclei of ganglion cells. Although AChE is considered as usual marker of cholinergic nerves, many studies revealed that AChE-stained noncholinergic peripheral neurons also^[20]

- Calretinin expression can be assessed in biopsy containing mucosa and muscularis mucosae only, but submucosal tissue is essential in evaluation of AChE IHC^[21]
- In our study, we came across certain difficulties in AChE IHC interpretation, especially in neonates. However, calretinin expression is uniform in all infants
- Calretinin IHC kits stored at 4°C but -20°C temperature is required in case of AChE antibody storage
- In our laboratory, the use of AChE antibody is restricted to the diagnosis of HD whereas calretinin IHC kit is kept as a regular stain.

We found calretinin negative staining in one case of ultra-short segment HD in our study. However, AChE IHC plays a complementary role in this case revealing hypertrophic nerve fibers.

Conclusion

In spite of various immunohistochemical markers such as cholinergic marker, neuropeptides, synaptic markers, and supporting cell markers, calretinin stands out as the single and indispensable tool that differentiates HD from other mimickers such as pseudo-Hirschsprung's disease, megacystis-microcolon hypoperistalsis syndrome, and visceral neuropathies and myopathies.

Financial support and sponsorship Nil

Conflicts of interest

There are no conflicts of interest.

References

- Dasgupta R, Langer JC. Hirschsprung disease. Curr Probl Surg 2004;41:942-88.
- Newgreen D, Young HM. Enteric nervous system: Development and developmental disturbances – Part 2. Pediatr Dev Pathol 2002;5:329-49.
- 3. Newgreen D, Young HM. Enteric nervous system: Development and developmental disturbances Part 1. Pediatr Dev Pathol 2002;5:224-47.
- Suita S, Taguchi T, Ieiri S, Nakatsuji T. Hirschsprung's disease in Japan: Analysis of 3852 patients based on a nationwide survey in 30 years. J Pediatr Surg 2005;40:197-201.
- Garver KL, Law JC, Garver B. Hirschsprung disease: A genetic study. Clin Genet 1985;28:503-8.
- Badner JA, Sieber WK, Garver KL, Chakravarti A. A genetic study of Hirschsprung disease. Am J Hum Genet 1990;46:568-80.
- Heitz PU, Komminoth P. Biopsy diagnosis of Hirschsprung's disease and related disorders. Curr Top Pathol 1990;81:257-75.
- 8. Lake BD, Risdon RA, Malone MT. Letter to the editor. Pediatr Surg Int 1988;3:373-4.
- Babu MK, Kini U, Das K, Alladi A, D'Cruz AJ. A modified technique for the diagnosis of Hirschsprung disease from rectal biopsies. Natl Med J India 2003;16:245-8.
- 10. Martucciello G, Pini Prato A, Puri P, Holschneider AM, Meier-Ruge W, Jasonni V, *et al.* Controversies concerning diagnostic guidelines for anomalies of the enteric nervous system: A report from the fourth International Symposium on Hirschsprung's disease and related neurocristopathies. J Pediatr Surg 2005;40:1527-31.

- 11. Athow AC, Filipe MI, Drake DP. Problems and advantages of acetylcholinesterase histochemistry of rectal suction biopsies in the diagnosis of Hirschsprung's disease. J Pediatr Surg 1990;25:520-6.
- Moore SW, Johnson G. Acetylcholinesterase in Hirschsprung's disease. Pediatr Surg Int 2005;21:255-63.
- 13. Barshack I, Fridman E, Goldberg I, Chowers Y, Kopolovic J. The loss of calretinin expression indicates aganglionosis in Hirschsprung's disease. J Clin Pathol 2004;57:712-6.
- 14. Meier-Ruge W. Histological diagnosis and differential diagnosis. In: Holschneider AM, Puri P, editors. Hirschsprung's Disease and Allied Disorders. Amsterdam: Harwood; 2000. p. 252-65.
- 15. De Lorijn F, Reitsma JB, Voskuijl WP, Aronson DC, Ten Kate FJ, Smets AM, *et al.* Diagnosis of Hirschsprung's disease: A prospective, comparative accuracy study of common tests. J Pediatr 2005;146:787-92.
- Karim S, Hession C, Marconi S, Gang DL, Otis CN. The identification of ganglion cells in Hirschsprung disease by the immunohistochemical detection of ret oncoprotein. Am J Clin Pathol 2006;126:49-54.

- Kini U, Babu MK, Yadav L, Mohanty S, Divya P, Saleem KM, et al. Role of syanptophysin in leveling circumferential full thickness (doughnut) bowel. Indian J Pathol Microbiol 2012;55:s10.
- Kakita Y, Oshiro K, O'Briain DS, Puri P. Selective demonstration of mural nerves in ganglionic and aganglionic colon by immunohistochemistry for glucose transporter-1: Prominent extrinsic nerve pattern staining in Hirschsprung disease. Arch Pathol Lab Med 2000;124:1314-9.
- Chentanez V, Chittmittrapap S, Cheepsoonthorn P, Agthong S. New classification of histochemical staining patterns of acetylcholinesterase activity in rectal suction biopsy in Hirschsprung's disease. J Med Assoc Thai 2000;83:1196-201.
- Schemann M, Sann H, Schaaf C, M\u00e4der M. Identification of cholinergic neurons in enteric nervous system by antibodies against choline acetyltransferase. Am J Physiol 1993;265(5 Pt 1):G1005-9.
- Yadav L, Kini U, Das K, Mohanty S, Puttegowda D. Calretinin immunohistochemistry versus improvised rapid acetylcholinesterase histochemistry in the evaluation of colorectal biopsies for Hirschsprung disease. Indian J Pathol Microbiol 2014;57:369-75.