

Case Report



Thiamine Deficiency in a Child with **Short Bowel Syndrome and Review**

Ioannis Roilides 🕞, Konstantina Vasilaki 🕞, Ioannis Xinias 🕞, Elias Iosifidis 🕞, Charalampos Antachopoulos 🕞, and Emmanuel Roilides 🕞

3rd Department of Pediatrics, Hippokration General Hospital, Thessaloniki, Greece



Received: Jul 24, 2018 Revised: Oct 15, 2018 Accepted: Oct 21, 2018

Correspondence to

Emmanuel Roilides

3rd Department of Pediatrics, Hippokration Hospital, Konstantinoupoleos 49, Thessaloniki GR-54642, Greece.

E-mail: roilides@med.auth.gr

Copyright © 2019 by The Korean Society of Pediatric Gastroenterology, Hepatology and Nutrition

This is an open-access article distributed under the terms of the Creative Commons Attribution Non-Commercial License (https:// creativecommons.org/licenses/by-nc/4.0/) which permits unrestricted non-commercial use, distribution, and reproduction in any medium, provided the original work is properly cited.

ORCID iDs

Ioannis Roilides 🕩



https://orcid.org/0000-0002-2044-1300 Konstantina Vasilaki 🕩

https://orcid.org/0000-0002-1638-3603 Ioannis Xinias 🔟

https://orcid.org/0000-0003-3058-6551

Elias Iosifidis 🕩 https://orcid.org/0000-0001-9881-451X

Charalampos Antachopoulos (D) https://orcid.org/0000-0003-1416-8878

Emmanuel Roilides (D) https://orcid.org/0000-0002-0202-364X

Conflict of Interest

The authors have no financial conflicts of interest related to this paper.

ABSTRACT

Thiamine (vitamin B₁) is a water-soluble vitamin that is not endogenously synthesized in humans. It is absorbed by the small intestine, where it is activated. Its active form acts as a coenzyme in many energy pathways. We report a rare case of thiamine deficiency in a 3.5-year old boy with short bowel syndrome secondary to extensive bowel resection due to necrotizing enterocolitis during his neonatal age. The patient was parenteral nutritiondependent since birth and had suffered from recurrent central catheter-related bloodstream infections. He developed confusion with disorientation and unsteady gait as well as profound strabismus due to bilateral paresis of the abductor muscle. Based on these and a very low thiamine level he was diagnosed and treated for Wernicke encephalopathy due to incomplete thiamine acquisition despite adequate administration. He fully recovered after thiamine administration. After 1999 eight more cases have been reported in the PubMed mostly of iatrogenic origin.

Keywords: Wernicke encephalopathy; Total parenteral nutrition; Thiamine deficiency; Short bowel syndrome

INTRODUCTION

Thiamine or vitamin B₁ is a water-soluble vitamin that is not endogenously synthesized in humans and therefore must be provided through food. It is absorbed by the small intestinal epithelial cells, mainly in the jejunum, where it is phosphorylated into its active form, pyrophosphate thiamine, which acts as a coenzyme in many energy pathways [1,2].

Unlike other vitamins of the B complex family, such as B₁₂, thiamine is not stored in tissues in large amounts. A healthy diet provides sufficient thiamine stores for a few weeks under normal circumstances. Foods rich in thiamine are liver, meat, milk, cereals, nuts, and legumes. Diarrhea can largely affect the amount of thiamine absorbed and stored, leading to shortage rather quickly.

Traditionally, in the pediatric population, thiamine deficiency has been attributed to poor socioeconomic status and low availability of thiamine in Asian rice-based diets. A classic

493 https://pghn.org



syndrome developing in such settings is beri-beri [3]. However, food fortified worldwide with thiamine has significantly decreased the number of these cases, and deficiency is now noted in settings of acute or chronic disease, such as cancer and gastrointestinal disease. In children, a sequel to such a deficiency is non-alcoholic Wernicke encephalopathy. Typical clinical findings described are ophthalmoplegia, ataxia, and deterioration of conscience, although these findings are not always present in the pediatric population [3]. Brain magnetic resonance imaging (MRI) reveals specific pathognomonic findings, which usually make or confirm the diagnosis [4].

For children critically ill because of malignancies or gastrointestinal diseases, adequate nutrition and caloric intake should be provided through parenteral nutrition (PN). Total parenteral nutrition (TPN) with inadequate vitamin supplementation remains an important predisposing factor for thiamine deficiency [5].

Home PN is often administered via industrially ready three-chamber plastic bags. Adjustments to reach caloric goals per age and weight are made by removing certain quantities per bag compartment. Trace elements and vitamins are not included and are added separately. Thiamine is included in a multivitamin product along with other water-soluble vitamins.

In this report, we describe a case of a 3.5-year-old boy with short bowel syndrome presenting Wernicke encephalopathy due to vitamin B_1 deficiency; we also review the literature. Our patient differed from the previously presented cases because he was being adequately treated with thiamine.

CASE REPORT

The 3.5-year-old boy with PN dependence was referred to our institution at 2.5 years of age because of severe malnutrition and recurrent central catheter-related bloodstream infections.

He was born prematurely, at the gestational age of 30 weeks. At day 5 he presented with necrotizing enterocolitis, and a very large portion of his bowel was resected because of extensive ischemic and necrotic lesions. The remaining bowel included 10 cm of jejunum past the ligament of Treitz, surgically lengthened, the ascending and traverse colon and sigmoid. TPN was continued throughout his second year of life, with all attempts to wean him off and increase oral intake failing. His caregivers were trained in how to prepare and administer the PN at home. During his first 2.5 years of life, multiple tunneled central venous catheters were replaced because of accidental removal by the patient or recurrent bloodstream infections and colonization of central catheters with pathogens, which further complicated and increased morbidity and days of hospitalization.

Upon referral to our department at the age of 2.5 years old, the child was on partial PN and oral intake of food. His weight was 10 kg and his height was 83 cm (body mass index [BMI]: 14.5 kg/m², <5th percentile). Fine motor skills, language, and speech development were all delayed. Overall, his clinical exam was unremarkable aside from the anticipated signs of malnutrition.

PN was continued with addition of lipid- and water-soluble (Soluvit N®; Fresenius Kabi AB, Uppsala, Sweden, including 3.1 mg of thiamine) vitamins and trace elements, and with thorough education of his caregivers on how to prevent central catheter-related



infections while at home, along with monthly sessions of ethanol lock therapy aimed at reducing morbidity from infections. Bacterial overgrowth, a common short bowel syndrome complication, was treated with cyclic administration of rifaximin and probiotics. Furthermore, cholestyramine was administered daily to reduce malabsorption and high stool-volume output. No cholestasis or liver disease occurred.

After a year of close follow-up, significant clinical improvement was achieved: weight, 13 kg (weight gain, 3 kg); height, 93 cm; BMI, 15 kg/m² (25th percentile) no catheter-related infections; minimal stool volume; and decrease of PN volume to 720 mL. The PN provided 66 kcal/kg/day (total, 140 kcal/kg/day), 2.1 g/kg protein, and 2.1 g/kg lipids. Fat-soluble vitamins added to his home PN included retinol (0.69 mg), ergocalciferol (0.01 mg), alpha-tocopherol (6.4 g), and phytonadione (0.2 mg) daily. Water-soluble vitamins were also added daily, including all of the vitamin B complex and ascorbic acid. Finally, trace elements contained in a separate ampoule were added daily; these included 2.5 mg zinc, 0.2 mg copper, 0.1 mg manganese, 0.2 mg selenium, 0.57 mg fluorine, and 0.01 mg iodine. Oral feedings included two servings of commercially fortified fruit sauce and two servings of meat and pasta.

In this clinical setting, our patient presented with acute bilateral onset of strabismus. Preceding this symptom, the caregivers mentioned a 10-day history of decreased appetite, two or three occasions of vomiting and loose stools, low-grade fever, and moments of decreased consciousness. A family history of vomiting and low-grade fever was reported. Upon examination, our patient seemed confused and disoriented, with a profound strabismus. Neurological exam was normal apart from an unsteady gait. His vital signs were within normal range, and he was afebrile. An ophthalmology exam and fundoscopy revealed bilateral paresis of the abductor muscle and no papilledema.

Initial laboratory results showed no electrolyte imbalances (Ca, 9.2 mg/dL; P, 3.8 mg/dL; K, 3.6 mmol/L; Na, 136 mmol/L; Mg, 2.6 mg/dL); normal levels of zinc, 142 µg/dL (reference range, 70–150 μg/dL); no blood gas disturbances (pH, 7.39; HCO₃-, 19 mmol/L; pCO₂, 32 mmHg); normal renal function (blood urea nitrogen, 58 mg/dL; creatinine, 0.54 mg/dL), and normal liver function tests (aspartate transaminase, 34 U/L; alanine transaminase, 19 U/L; glucose, 138 mg/dL; total protein, 6.1 g/dL; albumin, 4.0 g/dL; aluminium phosphide, 294 U/L; total bilirubin, 0.24 mg/dL; γ-glutamyltransferase, 25 U/L; prothrombin time, 13 seconds; international normalized ratio, 1.1). Brain MRI showed bilateral symmetric hyper-intense signals in the periventricular grey matter, in the periaqueductal area, and in both medial thalami (Fig. 1A). These findings suggested Wernicke encephalopathy, and our patient was treated with intramuscular administration of thiamine. Prior to starting the treatment, serum thiamine was measured, and a lumbar puncture was performed to exclude other infectious causes of encephalopathy. Results from cerebrospinal fluid analysis (culture, biochemical) were negative for infection. Also, an electroencephalogram showed low frequency waves for his age. Blood levels of ethanol prior to and after performing a locktherapy session were measured, and both were too low to detect. Blood levels of retinol were 0.28 mg/L (reference range, 0.2–0.43 mg/L), of alpha-tocoferol 12.4 mg/L (reference range, 5.5–9 mg/L), of 25-hydroxy vitamin D 11.3 ng/mL, riboflavin 10.7 µg/L (reference range, 3–15 μg/L), B₁₂ 630 pg/mL (reference range, 211–911 pg/mL), and folic acid 6.8 ng/mL (reference range, >5.38 ng/mL).

Thiamine was administered intramuscularly (25 mg/day) as part of a multivitamin complex that included vitamins B₁, B₆ and B₁₂. Improvements in the patient's symptoms were

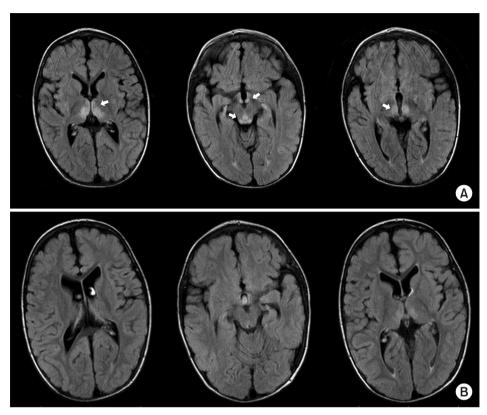

Fig. 1. (A) Brain magnetic resonance imaging (MRI) findings prior to intramuscular thiamine supplementation therapy: bilateral symmetric hyper-intense signals in the periventricular grey matter, in the periaqueductal area, and both medial thalami (arrows). (B) Brain MRI findings reversed 10 days after therapy.

noted in less than 48 hours, and the strabismus completely diminished after three days of supplementation. MRI findings were also reversed 10 days after treatment (**Fig. 1B**). Levels of plasma thiamine prior to treatment and 17 days later were 10 and 55 µg/L, respectively (normal values, 28–85 µg/L). Intramuscular thiamine was administered for a total of 17 days.

DISCUSSION

The patient reported had been receiving PN for short bowel syndrome secondary to necrotizing enterocolitis during his neonatal period. In comparison to previously reported cases, our patient presented with Wernicke encephalopathy even though he was on daily intravenous vitamin supplementation, including thiamine. Diagnosis was based on clinical findings (ophthalmoplegia and neurocognitive impairment) and medical history, confirmed by brain MRI findings as well as by low plasma levels of thiamine. These were further supported by rapid improvement and complete resolution of symptoms and MRI findings after vitamin B_1 administration.

This unusual setting prompted us to review the literature on PubMed using the keywords "total parenteral nutrition", "Wernicke encephalopathy", and "children". We included all cases after 1999 of children below 18 years of age who developed Wernicke encephalopathy while receiving TPN. We found eight cases that met our criteria (**Table 1**) [5-12].

Table 1. Demographic and clinical features of pediatric patients on total parenteral nutrition with Wernicke's encephalopathy

Case	Age (yr)	Gender	Country	Underlying disease	TPN	MRI finding	Thiamin level	Thiamin treatment	Duration	Outcome
Vasconcelos et al. 1999 [5]	3	Woman	Brazil	Surgery for bowel obstruction and perforation caused by ascariasis	2 mo without thiamin supplementation	Bilateral high T2 intensity affecting the putamen, caudate nucleus and cerebral peduncles	NA	IV	2 mo	Improvement within 48 h (died from pneumonia and sepsis
D'Aprile et al. 2000 [6]	13	Woman	Italy	AML		Bilateral lesions: thalamus, periaqueductal gray matter, caudate nucleus, putamen, front and parietal cortex	NA	IV	1 mo	Resolution
Muwakkit et al. 2009 [7]	16	Man	Lebanon	ALL and acute pancreatitis	2 wk without vitamin supplementation	High T2 intensity in both mamillary bodies and right thalamus	NA	IV 50 mg daily	2 d	Complete in 48 h, treatment continued with oral vitamin B1, B6, B12 until pancreatitis resolved
Han et al. 2012 [8]	10	Man	Korea	Allogeneic BMT	3 wk		0.2 U/L (normal levels: 2–7)	IV		Improvement within 2 wk (died from pneumonia and sepsis)
Benidir et al. 2014 [9]	8	Woman	Canada	SBS secondary to gastroschisis	TPN dependent without thiamin supplementation for three months	basal ganglia, mammillary	Undetectable	100 mg IV daily		Complete resolution within 48 h
Arslan et al. 2014 [10]	13	Man	Turkey	Gastoduodenostomy for duodenal stenosis	18 mo without thiamin supplementation	Hyper-intense areas in the peri-aqueductal area and both medial thalami	NA	100 mg IV daily		Improvement within 24–48 hr, after 1st wk of therapy converted to per os 50 mg/kg
Long et al. 2014 [11]	17	Woman	China	Incomplete intestinal obstruction	3 wk without thiamin supplementation	Symmetrical hyper-intense signals in the bilateral thalamus, mid-brain, pons and medulla	NA	100 mg IV daily		Improvement in 24 hr and complete resolution in 1 wk
Darlington et al. 2015 [12]	5	Woman	USA	Neuroblastoma	3 wk without thiamin supplementation	Bilateral enhancement of the medial thalami, hippocampi and mammillary bodies	26 nmol/L (normal levels, 70–180)	100 mg IM daily		Improvement within 24 hr and complete resolution in 1 wk
Present case	3	Man	Greece	SBS secondary to NEC	PN dependent with 3.1 mg thiamin	Bilateral symmetric hyper intense signals in the periaqueductal area and both medial thalami	10 μg/L (normal levels, 28–85)	25 mg IM daily		Improvement within 48 hr and complete resolution in 36 hr

TPN: total parenteral nutrition, MRI: magnetic resonance imaging, AML: acute myeloid leukemia, ALL: acute lymphoblastic leukemia, BMT: bone marrow transplantation, SBS: short bowel syndrome, NEC: necrotizing enterocolitis, NA: non-applicable, IV: intravenously, IM: intramuscularly.

In 2009, Francini-Pesenti et al. [13] reported the recurrence of Wernicke encephalopathy in a case series of adult patients receiving TPN and concluded that vitamin supplementation was not routinely provided. In 1999, Vasconcelos et al. [5] presented the first case series of pediatric patients with Wernicke encephalopathy. They concluded that children receiving PN comprised the second-largest risk group for developing Wernicke encephalopathy after patients with malignancies. They attributed this finding mainly to a shortage of intravenous multivitamins for PN. Our review of pediatric patients after 1999 showed that all patients who were receiving TPN and ultimately developed Wernicke encephalopathy were not routinely receiving vitamin supplementation. Out of the eight cases, one was due to caregivers' non-compliance [9] and one to discontinuation after a presumed hypersensitivity reaction [12]. Therefore, despite no shortage in parenteral vitamin supplementation, iatrogenic non-alcoholic Wernicke encephalopathy remains a problem, which must be addressed with increasing awareness.

The reported patient was regularly receiving five times the recommended daily allowance of thiamine parenterally before he developed Wernicke encephalopathy. A dose of 3.1 mg was added daily to his PN, whereas the recommended daily allowance for his age was 0.6 mg [2].



Since he was receiving adequate thiamine, several possible causes of thiamine insufficiency were considered, with parental non-compliance being the most likely explanation. First, even though our patient's general condition had improved (increase in BMI, significant improvement in signs of malabsorption, no diarrhea or metabolic acidosis), the recent history of a virus-like illness in the family that also affected our patient (low-grade fever, anorexia, two episodes of vomiting) could have caused a shortage of thiamine because of the excessive requirements [3].

Second, the method of administration of the PN at home was reviewed with the caregivers to rule out the possibility of degradation of the water-soluble vitamins (including thiamine) because of photosensitivity [14]. Mixing the water-soluble vitamin preparation and administering it within the lipid-containing three-compartmental bag of the PN protected it, as stated on the manufacturer's product leaflet.

Third, the possibility of alcoholic Wernicke encephalopathy was entertained, since our patient routinely underwent lock therapy of his central venous catheter with ethanol to prevent bloodstream infection and catheter colonization. Although the volume of ethanol and the technique used ensured that all ethanol was removed from the catheter, not released into circulation, a small amount every time could have been released into the circulation. We ruled out this possibility by measuring blood levels of ethanol prior to and after performing a lock-therapy session; both levels were too low to be detected.

Finally, the caregivers were asked if, during home administration of the PN, vitamin supplementation had been omitted. They denied such a possibility, but it remains a likely cause, since our patient was greatly improved clinically, and considering that even medical staff can underevaluate the significance of vitamin supplementation in these settings, as shown in our case series (Table 1) [5-12], a caregiver is even more likely to underappreciate their importance.

In our case series, thiamine levels, when measured (in half the cases), were below normal levels. This finding reinforces the common practice of initiating treatment with thiamine supplementation when Wernicke encephalopathy is suspected, without waiting for thiamine concentration results or even ordering such a test [15]. Treatment should be initiated based on presentation and clinical setting, and a brain MRI can be valuable for excluding other causes of neurologic derangement and ophthalmoplegia, but also for confirming the diagnosis [4].

There are no guidelines for treatment of thiamine deficiency-caused Wernicke encephalopathy in children in terms of dosing, preferred route of administration, duration of therapy, or maintenance therapy. The most frequent therapy includes administration of 100 mg of thiamine intravenously daily (**Table 1**) [5-12]. However, we achieved similar results—that is, improvement within 48 hours and complete reversion of clinical and imaging findings—with a lower dose of 25 mg of thiamine administered intramuscularly. Overdosing may seem harmless, but given the controversy over whether excessive supplementation can promote tumor growth [3], we suggest that it may be best to refrain from administering higher dosages.

In conclusion, Wernicke encephalopathy remains a serious complication of certain gastrointestinal diseases, including short bowel syndrome. PN-dependent patients have

an increased risk of developing thiamine deficiency. Medical staff and caregivers should be aware of the importance of vitamin supplementation including thiamine. More data is needed for specific treatment recommendation in children; however, high suspicion and immediate parenteral supplementation remain generally accepted practice to prevent serious complications and fatal outcomes.

REFERENCES

- 1. Santarpia L, Alfonsi L, Pasanisi F, Contaldo F. Wernicke's encephalopathy in a patient with short bowel syndrome on total parenteral nutrition: a case report. E Spen Eur E J Clin Nutr Metab 2009;4:e245-7.
- Institute of Medicine (US) Standing Committee on the Scientific Evaluation of Dietary Reference Intakes, Institute of Medicine (US) Panel on Folate, Other B Vitamins, and Choline. Dietary reference intakes for thiamin, riboflavin, niacin, vitamin B6, folate, vitamin B12, pantothenic acid, biotin, and choline. Washington DC: National Academies Press, 1998.
- Lallas M, Desai J. Wernicke encephalopathy in children and adolescents. World J Pediatr 2014;10:293-8.
 PUBMED | CROSSREF
- Zuccoli G, Siddiqui N, Bailey A, Bartoletti SC. Neuroimaging findings in pediatric Wernicke encephalopathy: a review. Neuroradiology 2010;52:523-9.

 PUBMED | CROSSREF
- Vasconcelos MM, Silva KP, Vidal G, Silva AF, Domingues RC, Berditchevsky CR. Early diagnosis of pediatric Wernicke's encephalopathy. Pediatr Neurol 1999;20:289-94.
 PUBMED | CROSSREF
- D'Aprile P, Tarantino A, Santoro N, Carella A. Wernicke's encephalopathy induced by total parenteral nutrition in patient with acute leukaemia: unusual involvement of caudate nuclei and cerebral cortex on MRI. Neuroradiology 2000;42:781-3.
- 7. Muwakkit S, Al-Aridi C, Saab R, Hourani R, Yazbeck N, Abboud M. Wernicke's encephalopathy during total parenteral nutrition in a child with acute lymphoblastic leukemia and acute pancreatitis. Neuropediatrics 2009;40:249-51.
 - PUBMED | CROSSREF

PUBMED | CROSSREF

- 8. Han JW, Lim S, Shin HS, Park HJ, Jung WJ, Kwon SY, et al. Two cases of Wernicke's encephalopathy in young age patients receiving allogeneic hematopoietic stem cell transplantation. Yonsei Med J 2012;53:1049-53.
 - PUBMED | CROSSREF
- Benidir AN, Laughlin S, Ng VL. Visual disturbances in total parenteral nutrition dependent liver transplant pediatric patient. Gastroenterology 2014;146:e10-1.
 PUBMED | CROSSREF
- POBMED | CROSSNEI
- Arslan EA, Ekinci S, Akkuş PZ, Göçmen R, Haliloğlu G. Wernicke encephalopathy due to thiamine deficiency after surgery on a child with duodenal stenosis. Pediatr Neurol 2014;51:840-2.
 PUBMED | CROSSREF
- 11. Long L, Cai XD, Bao J, Wu AM, Tian Q, Lu ZQ. Total parenteral nutrition caused Wernicke's encephalopathy accompanied by wet beriberi. Am J Case Rep 2014;15:52-5.
- Darlington WS, Pinto N, Hecktman HM, Cohn SL, LaBelle JL. Stem cell transplant-associated Wernicke encephalopathy in a patient with high-risk neuroblastoma. Pediatr Blood Cancer 2015;62:2232-4.

 PUBMED | CROSSREF
- Francini-Pesenti F, Brocadello F, Manara R, Santelli L, Laroni A, Caregaro L. Wernicke's syndrome during parenteral feeding: not an unusual complication. Nutrition 2009;25:142-6.
 PUBMED | CROSSREF
- 14. Shenkin A. Basics in clinical nutrition: trace elements and vitamins in parenteral and enteral nutrition. E Spen Eur E J Clin Nutr Metab 2008;3:e293-7.
- 15. Berger MM, Shenkin A. Vitamins and trace elements: practical aspects of supplementation. Nutrition 2006;22:952-5.
 - PUBMED | CROSSREF