## COVID-19 nasopharyngeal swab causing a traumatic cerebrospinal fluid leak

In 2020, the COVID-19 outbreak has emerged as a globally significant pandemic. Accurate diagnosis of cases has been identified as a key step in the public health response to this disease.<sup>1</sup> Nasopharyngeal swabs have emerged as an accurate means of diagnosing patients with COVID-19.<sup>2</sup> These swabs carry a risk of trauma to the anterior skull base, with one previous report of a cerebrospinal fluid (CSF) leak following a nasal swab in a patient with a preexisting skull base defect.<sup>3</sup> We describe the first reported case of a CSF leak caused by a COVID-19 swab in a patient with no prior history of rhinologic or skull base surgery.

Informed consent was obtained from the patient discussed. A 34-year-old lady with 2 days of malaise in conjunction with upper respiratory tract symptoms underwent a nasopharyngeal COVID-19 swab. She had no known history of a skull base defect, previous nasal surgery or idiopathic intracranial hypertension. The swab was performed at a drive-through clinic where the patient remained in her car whilst undergoing the swab. She experienced a significant amount of pain during the swab with epistaxis immediately following the procedure. Forty-eight hours following the swab, she developed intermittent clear rhinorrhoea from the right nostril that was precipitated by bending forwards or straining. Several days later, she presented to an emergency department where she was discharged without testing for beta-2-transferrin. She then presented to our institution's emergency department 5 days after the development of rhinorrhoea (7 days after the swab). She was neurologically intact with no features of meningism. A sample at this time was found to be positive for beta-2-transferrin, confirming CSF rhinorrhoea.

Rigid nasoendoscopy demonstrated no major visible skull base defect. Computed tomography of the skull base demonstrated regions of bone thinning on the right side of the cribriform plate but no definite region of dehiscence (Fig. 1). Magnetic resonance (MR) imaging and MR venography showed no major abnormality or evidence of dural venous sinus thrombosis. The CSF leak was managed conservatively and resolved spontaneously. However, 3 weeks after discharge, she experienced recurrence of clear rhinorrhoea, with the fluid again testing positive for beta-2-transferrin. Rigid nasoendoscopy at this time still demonstrated no visible skull base defect. Once again, the rhinorrhoea resolved spontaneously with conservative management. Fundoscopic examination demonstrated no papilloedema to suggest idiopathic intracranial hypertension. A delayed MR imaging again demonstrated no major abnormality.

Surgical intervention has not yet been performed in this patient, but in the event of a further episode of rhinorrhoea that is positive for beta-2-transferrin, the plan is for intrathecal fluorescein plus examination of the nose under anaesthesia with skull base repair to be performed if required. There is one previously reported case of a CSF leak occurring in a patient post COVID swab.<sup>3</sup> This patient had a skull base defect at the fovea ethmoidalis with an associated encephalocele that was traumatized by the swab and underwent surgical repair.<sup>3</sup> Our patient did not have a known existing skull base defect or another condition predisposing to spontaneous CSF leak such as idiopathic intracranial hypertension. We hypothesize that the swab was directed cranially on entering the nose and that the high degree of force utilized was sufficient to penetrate the thin cribriform plate, resulting in the CSF leak. Figure 2 details the likely trajectory of the swab. The size of the defect would not have been large and it is not surprising that the leak eventually resolved spontaneously.

Massive numbers of nasopharyngeal swabs are currently being performed in attempts to manage and control the spread of COVID-19. Testing is currently recommended in patients who are symptomatic or who have been a close contact of a known COVID-19 case.<sup>4</sup> The increased demand for these swabs has potentially resulted in an inadequate supply of practitioners with experience in performing this test. The correct technique for performing a nasopharyngeal swab has previously been described.<sup>5</sup> Advancing the swab parallel to the palate allows sampling of the nasopharynx and avoids unintended trauma to

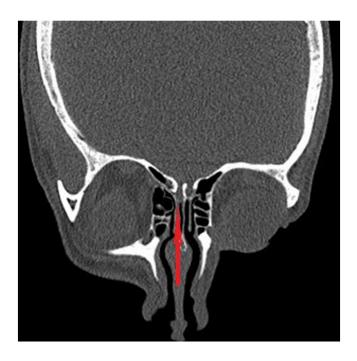

Fig 1. Coronal computed tomography slice demonstrating region of thin bone on the right side of cribriform plate.

Fig 2. Sagittal computed tomography slice demonstrating likely trajectory of nasal swab.

the anterior skull base. The high volume of testing currently being performed makes rare complications more likely to occur on a population level. Clinicians should be aware of this rare complication.

This is the first reported case of a CSF leak following a nasopharyngeal swab in a patient without an existing skull base defect. Although rare, iatrogenic CSF leak is a real risk of nasopharyngeal swabs. Ensuring appropriate technique while obtaining the swab may help to minimize the possibility of this complication.

## **Author Contributions**

Christopher Ovenden: Conceptualization; data curation; formal analysis; writing-original draft; writing-review & editing. Vishal Bulsara: Data curation; formal analysis; writing-review & editing. Sandy Patel: Data curation; formal analysis; software; writing-review & editing. Erich Vsykocil: Writing-original draft; writing-review & editing. Rowan Valentine: Methodology; supervision; validation; visualization; writing-original draft; writing-review & editing. Alkis Psaltis: Investigation; supervision; writing-review & editing.

## References

- World Health Organization. WHO report of the WHO-China joint mission on coronavirus disease 2019 (COVID-19). 2020. [Cited Nov 2020.] Available from https://www.who.int/docs/default-source/coronaviruse/whochina-joint-mission-on-covid-19-final-report.pdf
- Patel MR, Carroll D, Ussery E *et al.* Performance of oropharyngeal swab testing compared with nasopharyngeal swab testing for diagnosis of coronavirus disease 2019—United States, January 2020–February 2020. *Clin. Infect. Dis.* 2020; **72**: 403–410.
- Sullivan CB, Schwalje AT, Jensen M et al. Cerebrospinal fluid leak after nasal swab testing for coronavirus disease 2019. JAMA Otolaryngol. Head Neck Surg. 2020; 146: 1179–81.
- Kovoor JG, Tivey DR, Williamson P *et al.* Screening and testing for COVID-19 before surgery. *ANZ J. Surg.* 2020; **90**: 1845–56.
- Marty FM, Chen K, Verrill KA. How to obtain a nasopharyngeal swab specimen. N. Engl. J. Med. 2020; 382: e76.

Christopher Ovenden,\*† MBBS Vishal Bulshara,‡ MD Sandy Patel,§ MBBS, RANZCR Erich Vsykocil,¶ MD

Rowan Valentine,‡ MBBS, PhD, FRACS (Otolaryngology) Alkis Psaltis,¶ MBBS (Hons), PhD, FRACS (Otolaryngology) Amal Abou-Hamden,\* MBBS (Hons), FRACS (Otolaryngology) \*Department of Neurosurgery, Royal Adelaide Hospital, Adelaide, South Australia, Australia, †Faculty of Health and Medical Sciences, The University of Adelaide, Adelaide, South Australia, Australia, ‡Department of Otolaryngology, Royal Adelaide Hospital, Adelaide, South Australia, Australia, §Department of Radiology, Royal Adelaide Hospital, Adelaide, South Australia, Australia and ¶Department of Otolaryngology Head and Neck Surgery, The Queen Elizabeth Hospital, Adelaide, South Australia, Australia

doi: 10.1111/ans.16910

## Three pathologies in one: band adhesion strangulating neuroendocrine tumour-containing Meckel's diverticulum

A 57-year-old man presented to hospital with sudden onset abdominal pain, vomiting and obstipation. Significant past history included an open appendicectomy 37 years ago, and three previous bowel obstructions that were conservatively managed (presumed related to adhesions).

On examination, the patient's vital signs were stable. His abdomen was distended and most tender over the right lower quadrant. Abdominal and pelvic computed tomography scan demonstrated dilated loops of small bowel within the right iliac fossa with a transition point in the terminal ileum (Fig. 1). There was no evidence of a Meckel's diverticulum. The patient was admitted under general surgery for a trial of conservative management. A nasogastric tube was inserted for decompression and the patient was kept nil orally. On review the following day, the patient's pain had worsened significantly and his abdomen was peritonitic on examination. The patient was taken to theatre immediately for a laparoscopic division of adhesions. Findings included a band adhesion causing a closed loop obstruction of the distal small bowel, with a necrotic Meckel's diverticulum (found 50 cm from the ileocaecal valve) strangulated by an adhesive band (Fig. 2). The small bowel was dilated but appeared viable. Given the findings, the operation was converted to an open procedure to facilitate resection. A diverticulectomy was performed with an Endo GIA stapler (Medtronic, NSW, Australia) (Fig. 3).

The patient's post-operative course was complicated by an ileus which resolved after four days. Oral intake was upgraded until the