



Article Primary Ovarian Mesothelioma: A Case Series with Electron Microscopy Examination and Review of the Literature

Luigi Vimercati ¹⁽¹⁾, Domenica Cavone ¹⁽¹⁾, Maria Celeste Delfino ¹, Biagio Bruni ², Luigi De Maria ¹, Antonio Caputi ¹⁽¹⁾, Stefania Sponselli ¹, Roberta Rossi ³, Leonardo Resta ³⁽¹⁾, Francesco Fortarezza ⁴⁽¹⁾, Federica Pezzuto ⁴,*,[†]⁽¹⁾ and Gabriella Serio ³,*,[†]⁽¹⁾

- ¹ Interdisciplinary Department of Medicine, Occupational Medicine-Section Ramazzini, University of Bari Aldo Moro, 70124 Bari, Italy; luigi.vimercati@uniba.it (L.V.); domenica.cavone@uniba.it (D.C.); maria.delfino@uniba.it (M.C.D.); luigi.demaria@uniba.it (L.D.M.); antonio.caputi@uniba.it (A.C.); stefania.sponselli@uniba.it (S.S.)
- ² Ultrastructure Laboratory, Istituto Superiore di Sanità, 00161 Rome, Italy; biagio.bruni@iss.it
- ³ Department of Emergency and Organ Transplantation (DETO), Pathological Anatomy Section, University of Bari Aldo Moro, 70124 Bari, Italy; roberta.rossi@policlinico.ba.it (R.R.); leonardo.resta@uniba.it (L.R.)
- ⁴ Department of Cardiac, Thoracic, Vascular Sciences and Public Health, University of Padova Medical School, 35121 Padova, Italy; francesco.fortarezza@aopd.veneto.it
- * Correspondence: federica.pezzuto@phd.unipd.it (F.P.); gabriella.serio1@uniba.it (G.S.)
- + These authors contributed equally to this work and share senior authorship.

Simple Summary: Primary ovarian mesothelioma is a rare and aggressive neoplastic disease with a poor prognosis. The rarity of this entity and the challenging differential diagnosis with other ovarian and peritoneal neoplasms may lead to frequent misdiagnosis and some concerns about its histogenesis. This case series describes four histologically and ultrastructurally documented primary ovarian mesotheliomas in exposed patients, as reported in the medical history. Because of the few cases described, we reviewed the English literature on ovarian mesothelioma and on its possible risk factors, already known and recognized for pleural, pericardial, peritoneal, tunica vaginalis mesothelioma. Describing such rare cases and summarizing the knowledge so far is fundamental to gain greater awareness of this neoplasm and try to answer unsolved questions on its origin.

Abstract: Primary ovarian mesothelioma is a rare, aggressive neoplastic disease with a poor prognosis. At onset, the tumor is only rarely limited to the ovaries and usually already widespread in the peritoneum. The rarity of this entity and the difficulties differentiating it from either ovarian carcinoma or peritoneal mesothelioma may lead to frequent misdiagnoses and may raise some concerns about its histogenesis. Thus, reporting such rare cases is fundamental to gain greater awareness of this neoplasm and try to answer unsolved questions. Herein, we described four cases of histological diagnoses of ovarian mesothelioma extrapolated by the regional mesothelioma register of Apulia (southern Italy). In all cases, a detailed medical history was collected according to national mesothelioma register guidelines. A broad panel of antibodies was used for immunohistochemistry to confirm the diagnoses. Moreover, ovarian tissue samples were also examined by transmission and scanning electron microscopy, detecting asbestos fibers and talc crystals in two cases. Because of the few cases described, we reviewed the English literature in the Medline database, focusing on articles about ovarian mesothelioma "misclassification", "misdiagnosis", "diagnostic challenge" or "diagnostic pitfall" and on unsolved questions about its histogenesis and possible risk factors.

Keywords: mesothelioma; ovarian mesothelioma; asbestos; talc; misdiagnosis

1. Introduction

Mesothelioma is a rare malignancy that usually arises in the pleura and less commonly in the peritoneum or rare sites, such as the pericardium and gonads [1-3]. From the data of



Citation: Vimercati, L.; Cavone, D.; Delfino, M.C.; Bruni, B.; De Maria, L.; Caputi, A.; Sponselli, S.; Rossi, R.; Resta, L.; Fortarezza, F.; et al. Primary Ovarian Mesothelioma: A Case Series with Electron Microscopy Examination and Review of the Literature. *Cancers* **2021**, *13*, 2278. https://doi.org/10.3390/ cancers13092278

Academic Editors: Charles B. Simone, Jari Räsänen and Ilkka Ilonen

Received: 23 March 2021 Accepted: 29 April 2021 Published: 10 May 2021

Publisher's Note: MDPI stays neutral with regard to jurisdictional claims in published maps and institutional affiliations.



Copyright: © 2021 by the authors. Licensee MDPI, Basel, Switzerland. This article is an open access article distributed under the terms and conditions of the Creative Commons Attribution (CC BY) license (https:// creativecommons.org/licenses/by/ 4.0/). the Italian National Mesothelioma Registry (ReNaM) in the period from 1993 to 2015, 79 out of 27,356 cases of mesotheliomas (0.3%) affected the vaginal tunic (VI report ReNaM) [4]. In women, a primary gonadal mesothelioma can originate from the germinative epithelium that is located in the most superficial portion of the organ and represents a specialization of peritoneum that, passing from the mesovary on the surface of the ovary, turns into an epithelium of the cubic type [5].

Due to its anatomical constitution, the female peritoneum is vulnerable to the entry of carcinogenic agents through the reproductive organs [6–8]. Although the etiology of cancer malignancies is supposed to be multifactorial [9], asbestos fibers and contaminated talc can contribute to neoplastic degeneration [10–13].

As mesothelioma and other ovarian epithelial neoplasms share the same cell of origin, the differential diagnosis between epithelial ovarian cancers and mesotheliomas is difficult with overlapping radiological findings and morphological features [14]. Pathogenetic mechanisms for serous ovary carcinoma are well defined. High-grade forms arise from tubal-type epithelium that can be found in the fallopian fimbria and ovarian surface or inclusion cysts lined by ovary epithelium [15]. Instead, for ovarian mesothelioma, the pathogenetic pathways remains unclear.

Since the end of the late 1990s, immunohistochemistry has made a strong contribution to identifying the correct neoplastic phenotype with the introduction of sensible and specific antibodies [16,17]. Moreover, even though electron microscopy (transmission electron microscopy—TEM) is an ancillary technique mainly used in the field of scientific research [18], it may continue to have a purpose in the pathological diagnosis of difficult cases, as also reported in the latest statement for the pathological diagnosis of mesothelioma [19]. In fact, with ultrastructural examination, it is possible to identify cellular details that reveal the mesothelial origin, such as elongated and branching microvilli as well as giant desmosomes and evident intracytoplasmic tonofilaments [20–24]. Scanning electron microscopy (SEM) equipped with an X-ray microanalysis system (EDS) on pathological specimens may also be considered as an additional tool for the research of fibers or crystals eventually attributable to a previous exposure history.

Awareness of the existence of this rare form of mesothelioma is important to prevent misdiagnosis and for consequences in terms of therapeutic treatment [25–27].

Herein, we described four cases of ovarian mesothelioma reported in the regional mesothelioma register of Apulia (southern Italy) and histologically documented. A broad panel of antibodies was used for immunohistochemistry to confirm the diagnoses. Ovarian tissue samples were also examined by transmission and scanning electron microscopy to deepen both the diagnosis and the possible previous exposure to known risk factors for mesothelioma of other sites.

Given the rarity of the tumor and the numerous debates on the topic, we reviewed the English literature in the Medline database, focusing on articles about ovarian mesothelioma "misclassification", "misdiagnosis", "diagnostic challenge" or "diagnostic pitfall" and on unsolved questions.

2. Materials and Methods

2.1. Medical Records and Questionnaires for the Assessment of Exposure to Asbestos

From the review of the Apulia Mesothelioma Register through the ReNaM from 1995 to 2017, four cases had been diagnosed as ovary mesotheliomas [4]. An informed consent for revision and further analyses was collected before the inclusion in the study. Patients' medical records were carefully reviewed to assess exposure to asbestos according to the guidelines of the National Mesothelioma Register [28]. Work, family, residential history, habits of life, habits of free time, any domestic exposures and personal hygiene attitudes were thoroughly investigated.

2.2. Histological Findings and Immunohistochemical Staining

In all 4 cases initially diagnosed with primary ovarian mesothelioma, hematoxylin and eosin histological slides as well as formalin-fixed and paraffin-embedded tissue samples obtained at the time of diagnosis were available for re-evaluation. According to diagnostic guidelines [19,29], a broad panel of antibodies was used for immunohistochemistry analysis using calretinin (Pab, Zymed, San Francisco, CA, USA), BAP1 (BRCA1-associated protein 1, clone C4, Santa Cruz, 1:50), CEA (Carcino-Embryonic Antigen, Pab, preluited, NeoMarker, Fremont, CA, USA), MOC 31 (Epithelial Specific Antigen/Ep-CAM, (Mab, preluited, DAKO, CA, USA), WT1 (Wilm' Tumor-1, clone WT49, Novocastra, dilution 1:40) and Podoplanin (clone D2-40, preluited, DAKO). Immunohistochemical analyses were carried out using the Envision Detection System (Dako, Glostrup, Denmark) with diaminobenzidine (DAB) as chromogenic substrate, on the Dako Techmate automatic stainer (Carpinteria, CA, USA). For fluorescence in situ hybridization (FISH) analysis, the FISH locus specific CDKN2A (9p21) probe (Abbott, Abbott Park, IL, USA) was used, as previously described [30].

2.3. Transmission and Scanning Electron Microscopy

Ultrastructural examination was performed as previously described [18]. Briefly, after fixation in 2.5% glutaraldehyde and an overnight wash in the same buffer, the samples were post-fixed with 1% osmium tetroxide in PBS for 2 h at 4 °C, before being processed for embedding in Epoxy Resin-Araldite(M) CY212 (TAAB, Aldermaston, UK). Semi-thin sections 2 µm thick were stained with Toluidine blue. Images of semi-thin sections were captured using a Nikon photomicroscope equipped with a Nikon Digital sight DS-U1 camera (Nikon Instruments SpA, Calenzano, Italy). Ultra-thin sections were mounted on Formvar-coated nickel grids and stained routinely with uranyl acetate and lead citrate. Ultra-thin sections were observed using a transmission electron microscope Morgagni 268 (FEI Company, Milan, Italy).

The search for fibers in ovarian paraffin-embedded tissues was performed with the aid of scanning electron microscopy (SEM) (SEM XL 30 of the FEI) [31–34]. The extraction methodology was performed as opportune [35–37]. Specifically, the samples analyzed appeared to be made up of small fragments of ovarian neoplastic tissue that was formalin-fixed paraffin-embedded. The samples were carefully dewaxed and dried. To study and analyze the inorganic particles within the tissues, the organic part was destroyed according to standard procedures for the digestion of the tissue, and ovarian tissue underwent a chemical attack through sodium hypochlorite digestion. Subsequently the solution was filtered on a polycarbonate membrane with a diameter of 25 mm and porosity of 0.4 μ m nuclepore filters (PolyCarbonate filter). The membrane was then washed by filtering double-distilled water preheated to 60 °C to eliminate the sodium hypochlorite crystals that formed during digestion. At this point the membrane, once dried, was mounted on a suitable support, coated with an Au film and was examined by electron microscopy equipped with an energy-dispersive spectrometer.

3. Results

From 1995 to 2017, 138 cases of peritoneal mesothelioma were uncounted in female patients in the Apulia mesothelioma register. Four cases were classified as primary ovarian mesotheliomas based on exclusive localization on the ovary without any peritoneal spreading (stage T1b, based on TNM system of ovarian cancer).

The mean age of the patients was 52.2 years, and the mean survival was 52 months. Regarding the assessment of exposure to asbestos, the information from the Mesothelioma Register reports an average duration of exposure of approximately 24 years and an average latency of 40 years.

The detailed data of each patient are shown in Tables 1 and 2. In Figures 1–3 some explicative images of each case are reported.

Case Number	Year of Diagnosis	Year of Birth	Age at Diagnosis (Year)	Year of Death	Survival (Months)	Exposure (Calendar Years)	Duration of Exposure (Years)	Latency (Years)
1	1995	1957	38	lost to follow up (2005)	120 *	domestic (1975–1985)	10	20
2	1998	1933	65	2003	48	domestic (1938–1980 cosmetic talc)	42	60
3	2001	1947	54	2001	6	domestic (1947–1985 cosmetic talc)	38	54
4	2007	1955	52	lost to follow up (2010)	36 *	Familial (1981–1990)	9	26

Table 1. Main clinical features and exposure history of the four patients affected by ovarian mesothelioma.

* lost to follow up.

Table 2. Morphological, immunohistochemical and ultrastructural features of ovarian mesothelioma.

Case Number	Year of Diagnosis	Histological Diagnosis (TNM)	IHC	IHC/FISH Review 2020	TEM Ovarian Tissue Analysis	SEM Ovarian Tissue Analysis	Pathological Progression
1	1995	Bilateral well-differentiated papillary primary ovarian mesothelioma (T1b)	CA125–, EMA+++ vimentin+– –, calretinin+++	CDKN2a- BAP1- CEA-, MOC 31- Calretinin+++ WT1+++ D2-40 +++	Surface neoplastic cell with microvilli-like expansions and conspicuous cytoplasmic irregularity.	Talc crystals, fragments and an artificial fiber of glass wool, fragments of quartz. No asbestos fibers were identified.	Not available
2	1998	Bilateral biphasic malignant ovarian mesothelioma predominantly well differentiated papillary epitheliomorphic without invasive aspects(T1b)	Cytokeratin CK22 KL1+++ HMBE1+++ Vimentin+——	CDKN2a- BAP1- CEA- MOC 31- Calretinin+++ WT1+++ D2-40++++	Neoplastic cells delimiting a fissure superficial with numerous microvilli. Cell of mesothelial type with microvilli and deep cytoplasmic incisions. Presence of intermediate filaments (cytokeratin) in place paranuclear.	Many crystals of talc, amphibole fiber tremolite, artificial fragments and fibers of glass wool, quartz crystals.	Pleural plaques (2000), secondary pleural and peritoneal mesothelioma (2002)
3	2001	Primary epithelial mesothelioma of the left ovary with papillary aspects of the ovarian cortex(T1b)	Cytokeratin+++ Vimentin+ Calretinin+++ CD15- CEA-	BAP1- CEA- MOC 31- Calretinin+++ WT1+++ D2-40++++	Not available not executable	Not available not executable	Secondary malignant tumor of the peritoneum diffuse miliary peritoneal carcinosis, 12 months after the diagnosis
4	2007	Malignant epithelial mesothelioma with deciduous aspects involving the surface of the right ovary(T1b)	Desmin– Calretinin+++ WT1 +++ AE1-AE3 +++	BAP1- CEA- MOC 31- Calretinin+++ WT1+++ D2-40++++	Not available not executable	Not available not executable	Not available

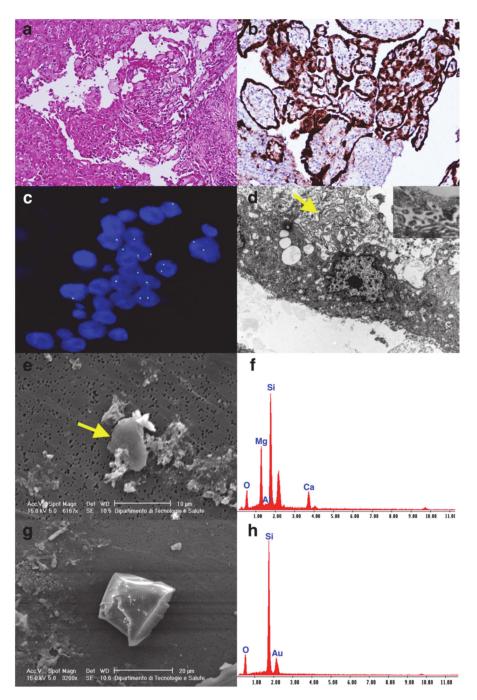

Figure 1. Case 1. Histological section of papillary ovarian mesothelioma ((**a**) hematoxylin and eosin stain, original magnification ×200). The neoplastic cells were strongly positive for calretinin ((**b**) immunohistochemistry, original magnification ×200). FISH analysis showed CDKN2a (p16) heterozygous deletion (**c**). Upon ultrastructural examination, the neoplastic cells showed microvilli-like expansion (arrow, inset) on the luminal surface ((**d**) original magnification ×4400; inset original magnification ×30,000). The SEM micrograph of foliated talc crystals ((**e**) arrow) and EDX analysis spectrum of the particle (**f**) were compatible with its general chemical formula (Mg₃Si₄O₁₀(OH)₂). SEM image of quartz crystal and EDX analysis spectrum (**g**,**h**).

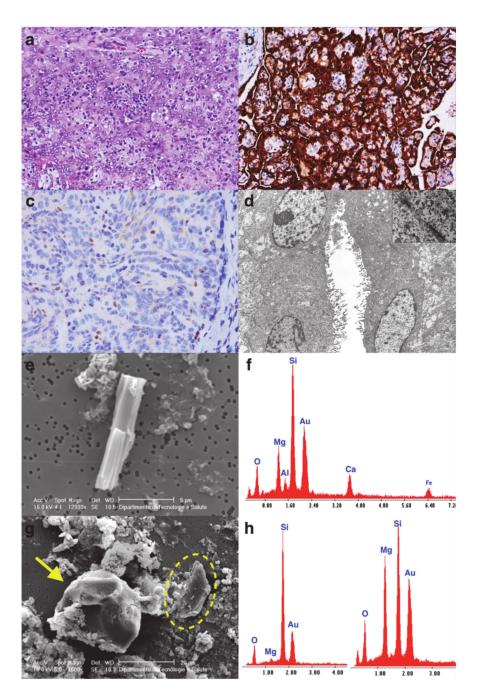

Figure 2. Case 2. Histological section of ovarian mesothelioma with solid and trabecular patterns ((**a**) hematoxylin and eosin stain, original magnification $\times 200$) and diffusely immunoreactive calretinin ((**b**) immunohistochemistry, original magnification $\times 200$). Lack of nuclear expression of BAP1 ((**c**) immunohistochemistry, original magnification $\times 400$). The neoplastic cells showed numerous elongated and branching microvilli on the luminal surface ((**d**) original magnification $\times 4400$). At higher magnification, desmosome-like junctions and intracytoplasmic tonofilaments were evident (inset, original magnification $\times 10,000$). The SEM micrograph (**e**) and EDX analysis (**f**) spectrum were morphologically and chemically (chemical formula: Ca2Mg5Si8O22(OH)2) compatible with tremolite fiber. In the same specimen, quartz ((**g**) arrow) and talc crystals ((**g**) dashed lines) were also evident with the respective EDX analysis spectrum ((**h left**) quartz; (**h right**) talc crystal).

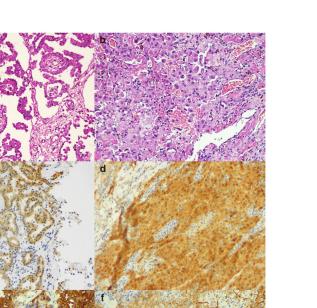

Figure 3. Case 3: Histological section of ovarian mesothelioma with papillary pattern ((**a**) hematoxylin and eosin stain, original magnification $\times 200$) and diffusely immunoreactive calretinin ((**c**) immunohistochemistry, original magnification $\times 200$), and D2-40 ((**e**) immunohistochemistry, original magnification $\times 200$). Case 4: Histological section of ovarian mesothelioma with solid pattern and deciduoid cytology ((**b**) hematoxylin and eosin stain, original magnification $\times 200$) and diffusely immunoreactive calretinin ((**d**) immunohistochemistry, original magnification $\times 200$), and D2-40 ((**f**) immunohistochemistry, original magnification $\times 200$) and diffusely immunoreactive calretinin ((**d**) immunohistochemistry, original magnification $\times 200$), and D2-40 ((**f**) immunohistochemistry, original magnification $\times 200$).

4. Discussion

In this study, we reported four cases of primary ovarian mesothelioma, two of which involved both ovaries [29]. Each case was histologically diagnosed, reviewed and confirmed by the immunohistochemical phenotype, with a TNM classification (T1b) which lays for primary tumors [38,39]. The mean age of the patients and the mean survival agreed with the literature [14]. Regarding the average duration of exposure and the latency, as well as known in the literature for pleural or peritoneal malignant mesothelioma, the effects are observed after long latencies with cumulative dose effects also relative to low-intensity exposures [40–43].

No tissue samples were available for electron microscope examinations in two of these cases (case 3 and 4), instead in the other two cases (case 1 and 2), ultrastructural examination (TEM) was also performed, thus highlighting some ultrastructural findings most in favor of the mesothelial origin. Furthermore, the analyses performed in SEM-EDX have generally highlighted the presence of both natural (such as asbestos, talc and silica fibers) and artificial (such as artificial glass fibers) inorganic material. This is an interesting finding in our case series, which is in agreement with the literature that has highlighted the possible role of asbestos and contaminated talc in the pathogenesis of ovarian mesothelioma, even when it is apparently not possible to trace a history of exposure. This may represent a bias, as most cases may remain unknown due to the long latency of the disease and the consequent possibility of not remembering remote exposure events (recall bias), for example, concerning the use of contaminated talc in pediatric age. This could be overcome by a careful reconstruction of exposure to asbestos, as happened in our case series that enabled us to obtain a comprehensive exposure history through a standardized approach.

In case 1, only domestic exposure due to an ironing board coated with asbestos-containing material used for approximately 10 years until 1985 was documented. The case was classified as "domestic exposure" according to ReNaM code 6 as follows: subjects not professionally exposed but who have been exposed to asbestos during domestic activities (use of asbestos furnishings) (ReNaM Guidelines) [28]. It is well known that in the period between 1950 and 1980, the risk of domestic exposure to asbestos was high in houses due to the presence of products containing asbestos, especially those used for thermal insulation, such as ironing board covers, hairdryers, ovens and stoves [44–46]. The analyses in SEM-EDS did not detect asbestos fibers but highlighted the presence of both natural inorganic material, such as talc and quartz, and artificial such as glass fibers. With regard to the use of cosmetic talc for perineal hygiene, the subject did not remember its use but at the same time did not exclude its use, which presumably occurred when she was an infant. In case 2, it was possible to exclude occupational exposure, and no family member was professionally exposed. The only reported exposure was also domestic. The patient reported the use of cosmetic talc for perineal hygiene from birth (1933) until 1980. It is well documented that until 1976, cosmetic talc was frequently contaminated by asbestos [31,47-51]. SEM-EDS analyses revealed the presence of fibers probably attributable to asbestos tremolite. They also highlighted the presence of both natural inorganic material such as talc and quartz and artificial such as glass fibers. Tremolite is usually found as an accessory mineral in talc due to its common mineral origin [35,52]. This information could help complete the picture of the subject's possible exposure. In addition, in case 3, the only reported exposure was domestic. The patient reported the use of cosmetic talc for perineal hygiene from birth (1947) until 1985. In case 4, the patient had inhaled asbestos from washing her husband's work clothes who was occupationally exposed to asbestos. Moreover, asbestos exposure may have also occurred through the transvaginal pathway crossed by fibers during sexual intercourse [53].

According to the current WHO definition [15], "the ovaries may rarely represent the main site of (mesothelioma) involvement, mimicking a carcinoma". Until the definition of the lineage origin by the WHO, ovarian mesotheliomas may have been reported under a wide variety of diagnostic terms (e.g., adenomatoid tumors) [54–63]. In our review, we only focused on the 11 articles that referred to ovarian mesothelioma as such (listed in Table 3) [64–72].

Year	Author	Cases Number	Age (Years)	Ovary Site	Asbestos Exposure	Reference Number
1972	Ferenczy	2	44	Right	Not Investigated	[64]
1979	Russell	2	42	Right	Not Investigated	[65]
			74	Left	Not Investigated	
1983	Addis and Fox	1	67	Left	No	[66]
1988	Hirakawa	1	61	Left	Not Investigated	[67]
1989	Vazquez	1	41	Bilateral	Not Investigated	[68]
1995	Goldblum	5	38	Bilateral	No	[69]
			58	Bilateral	No	
			71	Left	No	
			47	Bilateral	No	
			72	Bilateral	No	
1996	Clement	2	16	Right	No	[25]
			61	Bilateral	No	
2000	Attanoos and Gibbs	4	47	Right	No	[16]
			61	Left	Yes	
			66	Left	No	
			66	Right	Yes	
2006	Oh	1	43	Right	No	[70]
2017	Wills	1	41	Right	No	[71]
2019	Sun	1	50	Left	No	[72]

Table 3. List of the twenty-one "ovarian mesothelioma" cases reported in the literature.

4.1. The Histogenesis and the Role of Electron Microscopy

The plausible histogenesis of primary ovarian mesothelioma has been debated in the literature. Endothelial, mesothelial, mesonephric and Mullerian origins have been proposed and investigated by several authors. Since the first evidence, the most accredited theory favors mesothelial origin, according to which mesothelium, stroma and glands of all types are derived from the embryonic coelomic epithelium that undergoes metaplasia into different cell lineages [6,11,59,64,73–77]. More recently, the ovarian surface epithelium (OSE), peritoneum and subjacent connective tissue have been demonstrated to originate from the pleuripotential embryonic coelomic epithelium and subcoelomic mesenchyme [78,79].

During embryonic development, this epithelium overlies the gonadal area. Through several proliferation and differentiation phases, it gives rise to part of the gonadal blastema. Near the gonads, invagination originates in the Mullerian (paramesonephric) ducts, the primordia for the epithelia of the oviduct, endometrium and endocervix [80]. Compared to the pelvic peritoneum, the OSE is less differentiated, and CA125, usually expressed by extraovarian mesothelium, is absent or only occasionally expressed [81].

The ultrastructural features of ovarian carcinoma and mesothelioma are similar, and they are composed of channels different in size that are lined by a single or double layer of flattened or low cuboidal cells with a papillary growth pattern. However, some morphological characteristics can be more in favor of a mesothelioma rather than an ovarian carcinoma. For example, the presence of numerous microvilli with hierarchical branching, bundles of cytoplasmic filaments and desmosomes longer than $1 \mu m$ (i.e., giant desmosomes) are most consistent with a mesothelial derivation [74,82,83]. In 1979, Blaustein et al. [84] compared the histological and ultrastructural features of ovary and pelvic peritoneum cells. These authors reported that in cases of cystadenocarcinoma of the ovary, the ovary surface cells, and the contiguous pelvic peritoneum underwent similar changes. In a subsequent study, Foyle et al. [85] found that in 10 out of 25 papillary peritoneal mesotheliomas, the histological structure was superimposable on ovary serous papillary tumors (so-called ovary papillary mesothelioma). One year later, Warhol [86] demonstrated that mesothelioma had longer and more complex microvilli than carcinomas and a greater content of tonofilaments according to electron microscopy analysis. In particular, tonofilament content is extremely useful to discriminate between ovarian carcinomas and mesotheliomas. If the tumor has features of either tubal- or intestinal-type epithelium, cilia, abundant mucin or dense core granules, it should be considered of ovarian origin [67]. Ultrastructural examination has been proven useful in distinguishing mesotheliomas from carcinomas [20-24]. Currently, the differential diagnosis is based on ancillary techniques, mainly a broad panel of immunohistochemical antibodies [87,88]. However, electron microscopy remains an additional tool in cases of mesothelioma arising in unusual sites or of dubious interpretation, as confirmed in the last consensus statement for the diagnosis of pleural mesothelioma [19].

4.2. Differential Diagnosis: The Real Challenge

Several differential diagnoses should be taken into account when dealing with mesothelial proliferation involving the ovary. Secondary involvement by peritoneal mesothelioma, a serous papillary tumor and a borderline tumor of the ovary with peritoneal deposits represent the most difficult diagnostic challenge. Their distinction is fundamental for correct patient care, as it implies different etiological considerations, clinical courses and treatments [60,85,86,89].

The risk of underestimating primary ovarian mesothelioma also exists [90]. Barber et al. [91], according to previous evidence [76,92,93], reported, in a case series, how peritoneal metastases of ovarian tumors had been misdiagnosed as multiple primary cancers. Likewise, Young et al. [94] highlighted that some rare variants of malignant mesothelioma of the female genital tract and peritoneum with ovarian involvement may be underdiagnosed.

From an etymological point of view, many synonyms have been attributed to serous surface papillary carcinomas (SSPCs) originating from the ovaries, including "ovarian mesothelioma". A multicentric and synchronous origin from peritoneum and ovarian surfaces has also been speculated [95]. Based on a continuous histological spectrum of peritoneal and ovarian tumors in women, ranging from epithelial malignant mesothelioma to SSPC, it is not surprising that such misclassifications and erroneous attributions of the site of origin of the tumor occur, mainly when diagnostic tools are lacking.

Several cases of secondary involvement of the ovary by diffuse malignant peritoneal mesothelioma have been reported in the literature; more rarely, ovarian primary malignant mesothelioma may involve the peritoneum [81,82]. Indeed, clinical and morphological distinction between some entities (e.g., well-differentiated peritoneal mesothelioma or florid peritoneal mesothelial proliferations) may be difficult due to some overlapping morphological and immunohistochemical (IHC) features, including papillary structures, clinical symptoms and imaging findings [96–113]. This is mainly true if we also consider the new knowledge on the emerging entity of the mesothelioma in situ that can remain hidden for a long time [114,115].

Nonetheless, some histological clues helpful for defining the tumor origin have been searched [69]. The diagnosis of malignant mesothelioma may be favored by the detection of extensive tumor necrosis, marked cytological atypia, absence of marked nuclear pleomorphism, absence of a high mitotic rate, focal biphasic growth pattern, infiltrative growth pattern, prominent tubulopapillary pattern, polygonal cells with eosinophilic cytoplasm and the presence of intracellular acid (PAS negative) mucin rather than neutral (PAS positive) mucin. Likewise, psammoma bodies, hierarchical branching of papillae, higher cellular stratification, detached cell clusters, higher nuclear atypia with frequent anaplastic or bizarre nuclei, abnormal mitotic figures and higher mitotic rates are more in favor of serous carcinoma [112,116].

To date, the gold standard for the correct diagnosis is the definition of the immunohistochemical phenotype. For mesotheliomas arising in other sites, the final diagnosis of mesothelioma must be achieved by the combination of positive and negative markers of mesothelial origin [16,19–22,26,88,97,109,111,113,117–127]. The International Mesothelioma Panel recommends that at least two mesothelial markers and two markers for other tumors (dependent on the differential diagnosis based on morphology) with a sensitivity and specificity greater than 80% should be performed [128]. Mesothelial cells are generally positive for calretinin, thrombomodulin, cytokeratin 5/6, WT1, D2-40, vimentin, HBME-1 and CD44H, while polyclonal and monoclonal carcinoembryonic antigen, Ber-EP4, Leu-M1, CA-125, B72.3, PAX8, MOC 31, CA19-9 and ER are the most common markers of carcinoma. Comin et al. [129] reported that H-CD h-caldesmon, calretinin, ER estrogen receptors and Ber-EP4 were the markers with the best performance in differentiating epithelioid peritoneal mesothelioma from serous papillary carcinoma of the ovary. Nasit et al. [128] reported that calretinin, WT-1, D2-40, h-caldesmon and thrombomodulin were the best positive markers for mesothelioma. More recently, the loss of immunohistochemical expression of BAP1 has been suggested to strongly support the diagnosis of mesothelioma in women presenting with abdominal disease [113,125,126]. Ito et al. [130] proposed the detection of the homozygous deletion of p16/CDKN2A (p16) by FISH as an effective tool for the diagnosis of malignant mesothelioma, which is now also considered a prognostic factor [30]. Moreover, new chromosomal mutations in mesothelioma have also been suggested as sensitive and specific diagnostic tools in mesothelioma [131].

4.3. Asbestos and Contaminated Talc vs. Primary Ovary Mesothelioma and Ovarian Cancer

The pathogenetic role of asbestos and contaminated talc in these forms is still debated. Asbestos exposure has been identified and debated as a possible risk factor for the development of ovarian cancer in some previous reviews and epidemiological studies [1,132–147].

The first evidence of this association dated back to 1967 when Graham et al. [10] showed for the first time the association between asbestos exposure and ovarian cancer followed by the results obtained by Newhouse et al. [133]. A high rate of death from ovarian cancer was found in women who worked in close contact with asbestos in several countries [143,144,148–164].

An increased risk of cancer incidence and mortality for ovarian cancer was also identified in women exposed to blue asbestos (crocidolite) during childhood at Wittenoom [165,166]. Henley et al. [167] examined the geographic co-occurrence of mesothelioma and ovarian cancer incidence rates in the US during 2003–2015. The authors reported a linear correlation between the two malignancies, indirectly providing the carcinogenic role of asbestos in both diseases. The hypothesis of a dose-dependent effect of asbestos in causing neoplastic degeneration was studied in former German asbestos workers, but the results were inconclusive [168].

The ultrastructural detection of a large amount of asbestos fibers (chrysotile and crocidolite) in ovaries and fallopian tubes was demonstrated by Heller et al. [53,169] and Langseth et al. [36]. Interestingly, most women were exposed to asbestos through household contacts with asbestos workers, by sexual relations (transvaginal route during coitus) [170] and by cosmetic perineal talc contaminated with asbestos [13].

The association between asbestos exposure, independent of the type [170], and the development of lung, laryngeal and ovarian cancers was finally confirmed by the Monograph 100c of the International Agency for Research on Cancer (IARC) [171].

Asbestos fibers persist in ovarian tissue [36,53], and they may likely reach the ovaries through retrograde movement in the reproductive tract [53,172]. Alternatively, the fibers may cross the mesothelium or the bladder wall and penetrate the ovary. In women, the peritoneum is 'open' at the ostium of the fallopian tubes, thus providing easily accessible entry of asbestos into the pelvic peritoneum and on the ovarian surface [16]. The persistence of fibers leads to chronic inflammation with macrophage activation, tissue injury, generation of oxygen reactive species, generation of nitrogen reactive species, genotoxicity, aneuploidy, polyploidy, epigenetic alteration, activation of signaling pathways and avoidance of apoptosis [173].

Concerning the role of contaminated talc, the first reports that suggested cosmetic talc use in the genital region as a possible factor for ovarian cancer date back to the 1970s [12,174,175], and until 1976 cosmetic talc was frequently contaminated by asbestos [31,47–51]. However, this remains an open debate with not yet conclusive results. [176–181].

Despite the FDA in 1973 had proposed using a polarizing microscope to ascertain a purity of talc at least 99.9%, manufacturing companies opted for the label "asbestos not detected" instead of "asbestos free", considering this methodology not feasible [50]. In addition, the FDA found asbestos in cosmetic talc until 2018 when on 52 samples analyzed asbestos fibers were found to be present in 9 samples. The products were selected based on various factors including type of talc-containing powder cosmetic products, price range (i.e., low-end to high-end products), popular products on social media and in advertisements, children's products, as well as certain products that had been reported by third parties to be contaminated with asbestos. On May 2020 a well-known manufacturer of talc-based baby powder withdrew the product from the sale in the United States. [182]. Apart from the contamination of talc with asbestos until the end of the 1970s and beyond [183,184], the presence of tainted talc in commercially available powder formulations has varied over time in various brands of products, resulting in difficulties for epidemiological studies to define an ascertained genital talc exposure [185] and to avoid statistical bias [186].

Several epidemiologic studies have evaluated the correlation between the use of perineal talc and the development of ovarian cancer [13,187–203]. A significantly higher risk of ovarian cancer was found in several studies [13,192,204–207]. In 2006, the International Agency for Research Cancer declared talc a possible carcinogenic factor for humans (group 2B) [172,208–210]. In 2008, Langseth et al. [211] reviewed 21 studies in which the perineal use of talc was found to be associated with ovarian cancer risk and suggested that the mechanism of carcinogenicity could be related to inflammation due to the latency between the age of the first use and the dose of exposure. Interestingly, a significantly increased risk was also found in women affected by borderline tumors of the ovary [212].

The debate on the role of talc as a carcinogen has continued until now. In 2011, Huncharek and Muscat [213] applied Bradford Hill's criteria to epidemiological studies

and concluded that a causal association between perineal talc use and ovarian cancer was not sufficiently proven. In contrast, Terry et al. [185] analyzed 8525 cases and 9859 controls, and they found that genital powder use was associated with a small-to-moderate increase in the risk of epithelial ovarian cancer. Gordon et al. [214] further investigated talc by electron microscopy. The type and number of fibers that could potentially be inhaled during normal use of talcum powder were found to be superimposable on those detected in the lung tissue of a woman who died of mesothelioma. The debate sparked by this paper led to several works focusing on this topic until last year with controversial results [35,37,184,215–224]. For example, it should be emphasized that no excesses of pleural mesothelioma nor talc pneumoconiosis were found in studies of miners in talc mines [177,225–228].

Similar to what was aforementioned for asbestos, talc applied to the genital area or on sanitary napkins, diaphragms or condoms may reach the ovary through retrograde movement in the reproductive tract [229,230], having been detected in benign and malignant ovarian tissue [36,191,231]. Alternatively, during ovulation, entrapment of the surface epithelium of the ovary into the ovarian stroma occurs, and either talc or other particulates might be incorporated into these inclusion cysts, acting as an "incessant ovulation" [232,233]. Moreover, some occupational studies have also suggested the migration of inhaled talc particles from the lung to the ovary [234]. The mechanism of carcinogenicity may be related to chronic inflammation that develops due to the persistence of talc crystals [235,236]. A certain role of estrogen and/or prolactin on macrophages and the inflammatory response to talc was also suggested [219,237].

The present study has several limitations. The unavailability of sufficient material and the low number of cases did not allow comprehensive clinic-pathological correlations or advanced molecular analyses. However, the clinical course, the whole histological, immunohistochemical, and ultrastructural features led us to be more in favor of a mesothelial origin rather than other neoplasms. The observation in two cases of crystals and inorganic material probably attributable to talc and tremolite does not claim to demonstrate a certain causal link between exposure and development of ovarian mesothelioma but could represent a starting point for more in-depth future mechanistic and epidemiologic studies that may or may not confirm the role of exposure in these rare neoplasms. Furthermore, the reported cases underline the importance of the mesothelioma registry both from an epidemiological point of view and in promoting research projects for the evaluation of the association between cases of mesothelioma and asbestos exposure.

5. Conclusions

In our case series, we described four cases diagnosed with primary ovarian mesothelioma. The rarity of this entity and the difficulties to be differentiated either from ovarian carcinoma or peritoneal mesothelioma may lead to frequent misdiagnoses with underestimation of this tumor and may raise some concerns about their histogenesis.

Ovarian tumors and mesothelioma are strictly embryologically related, and both can be associated with asbestos or contaminated talc exposure. Nevertheless, the injury caused by the persistence of asbestos fibers and talc crystals may lead to the same carcinogenetic pathway occurring in mesotheliomas of other sites, thus reinforcing the existence of this kind of mesothelioma.

A combination of histological findings, immunohistochemical staining and electron microscopy analyses is mandatory to distinguish the different entities as relevant for correct patient care, for the choice of treatment and for prognosis. Thus, the report of such rare cases is fundamental to gain greater awareness of this neoplasm, to try and answer unsolved questions and to stress the importance of taking a comprehensive exposure history in these patients. **Author Contributions:** Conceptualization, D.C., L.V. and G.S.; methodology, D.C., R.R. and B.B.; software, D.C.; validation, L.R., G.S., F.P. and F.F.; formal analysis, R.R., B.B., G.S., F.P. and F.F.; investigation, M.C.D., L.D.M., A.C. and S.S.; data curation, D.C.; writing—original draft preparation, D.C., G.S. and F.P.; writing—review and editing, D.C., L.V., G.S. and F.P.; supervision, L.V. All authors have read and agreed to the published version of the manuscript.

Funding: This research received no external funding.

Institutional Review Board Statement: The study was conducted in accordance with the Declaration of Helsinki and national and institutional standards. The study was approved by the local Ethics Committee of the Policlinico-Hospital, Bari, Italy (accession number 5062, 22 June 2016) Written informed consent to the use of tissue for additional studies and for research purpose was obtained from the patients.

Informed Consent Statement: Informed consent was obtained from all subjects involved in the study.

Data Availability Statement: Data sharing is not applicable to this article.

Conflicts of Interest: The authors declare no conflict of interest.

References

- 1. Vimercati, L.; Cavone, D.; Delfino, M.C.; De Maria, L.; Caputi, A.; Ferri, G.M.; Serio, G. Asbestos exposure and malignant mesothelioma of the tunica vaginalis testis, a systematic review and the experience of the Apulia (southern Italy) mesothelioma register. *Environ. Health* **2019**, *18*, 78. [CrossRef]
- 2. Serio, G.; Pezzuto, F.; Marzullo, A.; Scattone, A.; Cavone, D.; Punzi, A.; Fortarezza, F.; Gentile, M.; Buonadonna, A.L.; Barbareschi, M.; et al. Peritoneal Mesothelioma with Residential Asbestos Exposure. Report of a Case with Long Survival (Seventeen Years) Analyzed by Cgh-Array. *Int. J. Mol. Sci.* **2017**, *18*, 1818. [CrossRef]
- 3. Serio, G.; Pagliarulo, V.; Marzullo, A.; Punzi, A.; Pezzuto, F.; Gentile, M.; Pennella, A.; Nazzaro, P.; Buonadonna, A.L.; Covelli, C.; et al. Molecular changes of malignant mesothelioma in the testis and their impact on prognosis, Analyses of two cases. *Int. J. Clin. Exp. Pathol.* **2016**, *9*, 7658–7667.
- 4. VI Rapporto Registro Nazionale Mesoteliomi (ReNaM). Available online: https//www.inail.it/cs/internet/comunicazione/ pubblicazioni/catalogo-generale/pubbl-registro-nazionale-mesoteliomi-6-rapporto.html (accessed on 5 November 2020).
- 5. Gray's Anatomy: The Anatomical Basis of Clinical Practice, 41st ed.; Elsevier: Amsterdam, The Netherlands, 2016; ISBN 978-0-7020-5230-9.
- 6. Parmley, T.H.; Woodruff, J.D. The ovarian mesothelioma. *Am. J. Obstet. Gynecol.* **1974**, 120, 234–241.
- 7. Woodruff, J.D. The pathogenesis of ovarian neoplasia. *Johns Hopkins Med. J.* **1979**, 144, 117–120.
- 8. Lauchlan, S.C. The secondary müllerian system revisited. Int. J. Gynecol. Pathol. 1994, 13, 73–79. [CrossRef]
- 9. Shoham, Z. Epidemiology, etiology, and fertility drugs in ovarian epithelial carcinoma, where are we today? *Fertil. Steril.* **1994**, *62*, 433–448. [CrossRef]
- 10. Graham, J.; Graham, R. Ovarian cancer and asbestos. Environ. Res. 1967, 1, 115–128. [CrossRef]
- 11. Julian, C.G. Germinal epithelial neoplasia of the ovary. Clin. Obstet. Gynecol. 1974, 17, 241–257. [CrossRef]
- 12. Longo, D.L.; Young, R.C. Cosmetic talc and ovarian cancer. Lancet 1979, 2, 1011–1012. [CrossRef]
- 13. Cramer, D.W.; Welch, W.R.; Scully, R.E.; Wojciechowski, C.A. Ovarian cancer and talc, a case-control study. *Cancer* **1982**, 50, 372–376.
- 14. Rai, A.J.; Flores, R.M. Association of malignant mesothelioma and asbestos related conditions with ovarian cancer, shared biomarkers and a possible etiological link? *Clin. Chem. Lab. Med.* **2011**, *49*, 5–7. [CrossRef]
- 15. WHO. Female Genital Tumours: WHO Classification of Tumours, 5th ed.; IARC: Lyon, France, 2020.
- 16. Attanoos, R.L.; Gibbs, A.R. Primary malignant gonadal mesotheliomas and asbestos. Histopathology 2000, 37, 150–159. [CrossRef]
- 17. Ordóñez, N.G. Value of immunohistochemistry in distinguishing peritoneal mesothelioma from serous carcinoma of the ovary and peritoneum, a review and update. *Adv. Anat. Pathol.* **2006**, *13*, 16–25. [CrossRef]
- Signorile, A.; De Rasmo, D.; Cormio, A.; Musicco, C.; Rossi, R.; Fortarezza, F.; Palese, L.L.; Loizzi, V.; Resta, L.; Scillitani, G.; et al. Human Ovarian Cancer Tissue Exhibits Increase of Mitochondrial Biogenesis and Cristae Remodeling. *Cancers* 2019, 11, 1350.
 [CrossRef]
- Husain, A.N.; Colby, T.V.; Ordóñez, N.G.; Allen, T.C.; Attanoos, R.L.; Beasley, M.B.; Butnor, K.J.; Chirieac, L.R.; Churg, A.M.; Dacic, S.; et al. Guidelines for Pathologic Diagnosis of Malignant Mesothelioma 2017 Update of the Consensus Statement From the International Mesothelioma Interest Group. *Arch. Pathol. Lab. Med.* 2018, 142, 89–108. [CrossRef]
- 20. Ordonez, N.G. The diagnostic utility of immunohistochemistry and electron microscopy in distinguishing between peritoneal mesotheliomas and serous carcinomas, a comparative study. *Mod. Pathol.* **2006**, *19*, 34–48. [CrossRef]
- 21. Lloreta-Trull, J. Extrathoracic mesothelial proliferations and their mimics. Ultrastruct. Pathol. 2006, 30, 37–51. [CrossRef]
- 22. Merino, M.J. Malignant mesothelioma mimicking ovarian cancer. Int. J. Surg. Pathol. 2010, 18, 178S–180S. [CrossRef]
- 23. Pinto, V.; Rossi, A.C.; Fiore, M.G.; D'Addario, V.; Cicinelli, E. Laparoscopic diagnosis and treatment of pelvic benign multicystic mesothelioma associated with high CA19.9 serum concentration. *J. Minim. Invasive Gynecol.* **2010**, *17*, 252–254. [CrossRef]

- 24. Oczypok, E.A.; Oury, T.D. Electron microscopy remains the gold standard for the diagnosis of epithelial malignant mesothelioma, a case study. *Ultrastruct. Pathol.* **2015**, *39*, 153–158. [CrossRef]
- 25. Clement, P.B.; Young, R.H.; Scully, R.E. Malignant mesotheliomas presenting as ovarian masses. A report of nine cases; including two primary ovarian mesotheliomas. *Am. J. Surg. Pathol.* **1996**, *20*, 1067–1080. [CrossRef]
- Attanoos, R.L.; Webb, R.; Dojcinov, S.D.; Gibbs, A.R. Value of mesothelial and epithelial antibodies in distinguishing diffuse peritoneal mesothelioma in females from serous papillary carcinoma of the ovary and peritoneum. *Histopathology* 2002, 40, 237–244.
- 27. Carey, J.C. The importance of case reports in advancing scientific knowledge of rare diseases. *Adv. Exp. Med. Biol.* **2010**, *686*, 77–86. [CrossRef]
- 28. Available online: https://www.inail.it/cs/internet/docs/renamlineeguida2005-pdf.pdf (accessed on 5 November 2020).
- 29. WHO Classification of Tumours of Female Reproductive Organs. In WHO Classification of Tumours, 4th ed.; Kurman, R.J.; Carcangiu, M.L.; Herrington, C.S.; Young, R.H. (Eds.) IARC Press: Lyon, France, 2014; ISBN 978-92-832-2435-8.
- Pezzuto, F.; Serio, G.; Fortarezza, F.; Scattone, A.; Caporusso, C.; Punzi, A.; Cavone, D.; Pennella, A.; Marzullo, A.; Vimercati, L. Prognostic Value of Ki67 Percentage, WT-1 Expression and p16/CDKN2A Deletion in Diffuse Malignant Peritoneal Mesothelioma: A Single-Centre Cohort Study. *Diagnostics* 2020, 10, 386. [CrossRef]
- 31. Paoletti, L.; Caiazza, S.; Donelli, G.; Pocchiari, F. Evaluation by electron microscopy techniques of asbestos contamination in industrial, cosmetic, and pharmaceutical talcs. *Regul. Toxicol. Pharmacol.* **1984**, *4*, 222–235. [CrossRef]
- 32. Roggli, V.L. The role of analytical SEM in the determination of causation in malignant mesothelioma. *Ultrastruct. Pathol.* **2006**, *30*, 31–35. [CrossRef]
- Dodson, R.F.; Hammar, S.P.; Poye, L.W. A technical comparison of evaluating asbestos concentration by phase-contrast microscopy (PCM), scanning electron microscopy (SEM), and analytical transmission electron microscopy (ATEM) as illustrated from data generated from a case report. *Inhal. Toxicol.* 2008, 20, 723–732. [CrossRef]
- 34. Paoletti, L.; Bruni, B.M. Caratterizzazione dimensionale di fibre anfiboliche nel polmone e nella pleura di casi di mesotelioma da esposizione ambientale [Size distribution of amphibole fibres from lung and pleural tissues sampled from mesothelioma cases due to environmental exposure]. *Med. Lav.* 2009, 100, 11–20.
- Steffen, J.E.; Tran, T.; Yimam, M.; Clancy, K.M.; Bird, T.B.; Rigler, M.; Longo, W.; Egilman, D.S. Serous Ovarian Cancer Caused by Exposure to Asbestos and Fibrous Talc in Cosmetic Talc Powders—A Case Series. *J. Occup. Environ. Med.* 2020, 62, e65–e77. [CrossRef]
- Langseth, H.; Johansen, B.V.; Nesland, J.M.; Kjaerheim, K. Asbestos fibers in ovarian tissue from Norwegian pulp and paper workers. Int. J. Gynecol. Cancer 2007, 17, 44–49. [CrossRef]
- Moline, J.; Bevilacqua, K.; Alexandri, M.; Gordon, R.E. Mesothelioma Associated with the Use of Cosmetic Talc. J. Occup. Environ. Med. 2020, 62, 11–17. [CrossRef]
- McCluggage, W.G.; Judge, M.J.; Clarke, B.A.; Davidson, B.; Gilks, C.B.; Hollema, H.; Ledermann, J.A.; Matias-Guiu, X.; Mikami, Y.; Stewart, C.J.; et al. Data set for reporting of ovary, fallopian tube and primary peritoneal carcinoma: Recommendations from the International Collaboration on Cancer Reporting (ICCR). *Mod. Pathol.* 2015, 28, 1101–1122. [CrossRef]
- 39. TNM Classification of Malignant Tumours, 8th ed.; James, D.B.; Mary, K.G.; Christian, W. (Eds.) Wiley-Blackwell: Hoboken, NJ, USA, 2016; ISBN 978-1-119-26357-9.
- Pinto, C.; Novello, S.; Torri, V.; Ardizzoni, A.; Betta, P.G.; Bertazzi, P.A.; Casalini, G.A.; Fava, C.; Fubini, B.; Magnani, C.; et al. Second Italian consensus conference on malignant pleural mesothelioma, state of the art and recommendations. *Cancer Treat. Rev.* 2013, *39*, 328–339. [CrossRef]
- Magnani, C.; Fubini, B.; Mirabelli, D.; Bertazzi, P.A.; Bianchi, C.; Chellini, E.; Gennaro, V.; Marinaccio, A.; Menegozzo, M.; Merler, E.; et al. Pleural mesothelioma: Epidemiological and public health issues. Report from the Second Italian Consensus Conference on Pleural Mesothelioma. *Med. Lav.* 2013, 104, 191–202.
- Magnani, C.; Bianchi, C.; Chellini, E.; Consonni, D.; Fubini, B.; Gennaro, V.; Marinaccio, A.; Menegozzo, M.; Mirabelli, D.; Merler, E.; et al. III Italian Consensus Conference on Malignant Mesothelioma of the Pleura. Epidemiology, Public Health and Occupational Medicine related issues. *Med. Lav.* 2015, *106*, 325–332.
- 43. Novello, S.; Pinto, C.; Torri, V.; Porcu, L.; Di Maio, M.; Tiseo, M.; Ceresoli, G.; Magnani, C.; Silvestri, S.; Veltri, A.; et al. The Third Italian Consensus Conference for Malignant Pleural Mesothelioma, State of the art and recommendations. *Crit. Rev. Oncol. Hematol.* **2016**, *104*, 9–20. [CrossRef]
- 44. Magnani, C.; Agudo, A.; González, C.A.; Andrion, A.; Calleja, A.; Chellini, E.; Dalmasso, P.; Escolar, A.; Hernandez, S.; Ivaldi, C.; et al. Multicentric study on malignant pleural mesothelioma and non-occupational exposure to asbestos. *Br. J. Cancer* **2000**, *83*, 104–111. [CrossRef]
- 45. Available online: https://www.epa.gov/asbestos (accessed on 5 November 2020).
- 46. Available online: https://www.hse.gov.uk/asbestos/common-materials.htm (accessed on 5 November 2020).
- 47. Cralley, L.J.; Key, M.M.; Groth, D.H.; Lainhart, W.S.; Ligo, R.M. Fibrous and mineral content of cosmetic talcum products. *Am. Ind. Hyg. Assoc. J.* **1968**, *29*, 350–354. [CrossRef]
- 48. Rohl, A.N.; Langer, A.M.; Selikoff, I.J.; Tordini, A.; Klimentidis, R.; Bowes, D.R.; Skinner, D.L. Consumer talcums and powders, mineral and chemical characterization. *J. Toxicol. Environ. Health* **1976**, *2*, 255–284. [CrossRef]

- 49. CTFA Compendium of Cosmetic Ingredient Composition, Specifications CTFA; Nikitakis, J.M.; McEwen, G.N., Jr. (Eds.) Personal Care Products Council:: Washington, DC, USA, 1990.
- 50. Rosner, D.; Markowitz, G.; Chowkwanyun, M. "Nondetected", The Politics of Measurement of Asbestos in Talc, 1971–1976. *Am. J. Public Health* **2019**, *109*, 969–974. [CrossRef]
- 51. Tran, T.H.; Steffen, J.E.; Clancy, K.M.; Bird, T.; Egilman, D.S. Talc, Asbestos, and Epidemiology: Corporate Influence and Scientific Incognizance. *Epidemiology* **2019**, *30*, 783–788. [CrossRef]
- 52. Finley, B.L.; Pierce, J.S.; Phelka, A.D.; Adams, R.E.; Paustenbach, D.J.; Thuett, K.A.; Barlow, C.A. Evaluation of tremolite asbestos exposures associated with the use of commercial products. *Crit. Rev. Toxicol.* **2012**, *42*, 119–146. [CrossRef]
- 53. Heller, D.S.; Gordon, R.E.; Westhoff, C.; Gerber, S. Asbestos exposure and ovarian fiber burden. *Am. J. Ind. Med.* **1996**, *29*, 435–439. [CrossRef]
- 54. Golden, A.; Ash, J.E. Adenomatoid Tumors of the Genital Tract. Am. J. Pathol. 1945, 21, 63–79.
- 55. Morehead, R.P. Angiomatoid formations in the genital organs with and without tumor formation. Arch. Pathol. 1946, 42, 56–63.
- 56. Lee, M.J., Jr.; Dockerty, M.B.; Thompson, G.J.; Waugh, J.M. Benign mesotheliomas (adenomatoid tumors) of the genital tract. *Proc. Staff Meet. Mayo Clin.* **1950**, *25*, 665–672.
- 57. Horn, R.C.; Lewis, G.C. Mesothelioma of the female genital tract; review of the literature and report of five cases involving the uterus. *Am. J. Clin. Pathol.* **1951**, *21*, 251–259. [CrossRef]
- 58. Teel, P. Adenomatoid tumors of the genital tract with special reference to the female. *Am. J. Obstet. Gynecol.* **1958**, *75*, 1347–1353. [CrossRef]
- 59. Jackson, J. The histogenesis of the adenomatoid tumor of the genital tract. Cancer 1958, 11, 337–350. [CrossRef]
- 60. Swerdlow, M. Mesothelioma of the pelvic peritoneum resembling papillary cystadenocarcinoma of the ovary, case report. *Am. J. Obstet. Gynecol.* **1959**, *77*, 197–200. [CrossRef]
- 61. Williamson, H.; Moore, M. Ovarian and Paraovarian Adenomatoid Tumors, Case Reports. Am. J. Obstet. Gynecol. 1964, 90, 388–394.
- 62. Jones, E.G.; Donovan, A.J. Adenomatoid Tumor of The Ovary Versus Mesothelial Reaction. *Am. J. Obs. Gynecol.* **1965**, *92*, 694–698. [CrossRef]
- 63. Ersan Erdem, B.; Yaprak Bayrak, B.; Vural, C.; Muezzinoglu, B. Non-random adenomatoid tumours of the female genital system: A comparative clinicopathologic analysis of 14 cases. *Ann Diagn Pathol.* **2020**, *47*, 151553. [CrossRef]
- 64. Ferenczy, A.; Fenoglio, J.; Richart, R.M. Observations on benign mesothelioma of the genital tract (adenomatoid tumor). *A comparative ultrastructural study. Cancer* **1972**, *30*, 244–260. [CrossRef]
- 65. Russell, P. The pathological assessment of ovarian neoplasms. III, The malignant "epithelial" tumours. *Pathology* **1979**, *11*, 493–532. [CrossRef]
- 66. Addis, B.J.; Fox, H. Papillary mesothelioma of ovary. *Histopathology* 1983, 7, 287–298. [CrossRef]
- 67. Hirakawa, T.; Tsuneyoshi, M.; Enjoji, M. Adenomatoid tumor of the ovary, an immunohistochemical and ultrastructural study. *Jpn. J. Clin. Oncol.* **1988**, *18*, 159–166.
- Alcántara Vazquez, A.; Oropeza Rechy, G.; Hernández Gonzalez, M.; Rosales, M.L. Mesotelioma papilar de la superficie ovárica. Presentación de un caso [Papillary mesothelioma of the ovarian surface. Presentation of a case]. *Ginecol. Obstet. Mex.* 1989, 57, 298–301.
- 69. Goldblum, J.; Hart, W.R. Localized and diffuse mesotheliomas of the genital tract and peritoneum in women. A clinicopathologic study of nineteen true mesothelial neoplasms; other than adenomatoid tumors; multicystic mesotheliomas; and localized fibrous tumors. *Am. J. Surg. Pathol.* **1995**, *19*, 1124–1137. [CrossRef]
- 70. Oh, H.E.; Song, J.S.; Ryu, K.Y.; Lee, S. Well differentiated papillary mesothelioma of the ovarian surface. A case report. *Korean J. Pathol.* **2006**, *40*, 311–313.
- 71. Wills, G.S.; Gowri, B. Para Ovarian Benign Multicystic Mesothelioma-A Case Report. Biomed. J. Sci. Tech. Res. 2017, 1, 1. [CrossRef]
- 72. Sun, R.; Chen, Y.; Huang, Z. 18F-FDG PET/CT Findings of Ovarian Mesothelioma, A Case Study. *Clin. Nucl. Med.* 2019, 44, 925–926. [CrossRef]
- 73. Evans, N. Mesotheliomas of the uterine and tuba1 serosa and the tunica vaginalis testis. Am. J. Pathol. 1943, 19, 461–471.
- 74. Fajers, C.M. Mesotheliomas of genital tract; report of 5 new cases and survey of literature. *Actn Pathol. Microhiol. Scand.* **1949**, 26, 1–23.
- 75. Hertig, A.T.; Gore, H. *Tumors of the Female Sex Organs*; Fascicle of the Armed Forces Institute; Armed Forces Institute of Pathology: Washington, DC, USA, 1961; Volume 3, p. 164.
- 76. Woodruff, J.D.; TeLinde, R.W. The histology and histogenesis of ovarian neoplasia. Cancer 1976, 3, 411–413. [CrossRef]
- 77. Warhol, M.J.; Hunter, N.J.; Corson, J.M. An ultrastructural comparison of mesotheliomas and adenocarcinomas of the ovary and endometrium. *Int. J. Gynecol. Pathol.* **1982**, *1*, 125–134.
- 78. Auersperg, N.; Wong, A.S.; Choi, K.C.; Kang, S.K.; Leung, P.C. Ovarian surface epithelium, biology, endocrinology, and pathology. *Endocr. Rev.* **2001**, *22*, 255–288.
- Losi, L.; Botticelli, L.; Taccagni, G.; Longinotti, E.; Lancellotti, C.; Scurani, L.; Zannoni, G.F. Malignant peritoneal mesothelioma in a woman with bilateral ovarian serous borderline tumour, Potential interactions between the two diseases. *Gynecol. Oncol. Rep.* 2018, 24, 39–42. [CrossRef]

- 80. Sajjad, Y. Development of the genital ducts and external genitalia in the early human embryo. J. Obstet. Gynaecol. Res. 2010, 36, 929–937.
- 81. Jacobs, I.; Bast, R.C. The CA 125 tumour-associated antigen, a review of the literature. Hum. Reprod. 1989, 4, 1–12. [CrossRef]
- 82. Marcus, J.B.; Lynn, J.A. Ultrastructural comparison of an adenomatoid tumor, lymphangioma, hemangioma, and mesothelioma. *Cancer* **1970**, *25*, 171–175. [CrossRef]
- 83. MacKay, B.; Bennington, J.L.; Skoglund, R.W. The adenomatoid tumor, Fine ultrastructural evidence for a mesothelial origin. *Cancer* **1971**, 27, 109–111.
- 84. Blaustein, A.; Lee, H. Surface cells of the ovary and pelvic peritoneum, a histochemical and ultrastructure comparison. *Gynecol. Oncol.* **1979**, *8*, 34–43.
- 85. Foyle, A.; Al-Jabi, M.; McCaughey, W.T.E. Papillary peritoneal tumours in women. Am. J. Surg. Pathol. 1981, 5, 241–249.
- 86. Gitsch, E.; Salzer, H. The management in ovarian cancer at the First Dept. of Obstetrics and Gynecology, University of Vienna. *Eur. J. Gynaecol. Oncol.* **1992**, *13*, 61–64.
- 87. Ordóñez, N.G. Role of immunohistochemistry in distinguishing epithelial peritoneal mesotheliomas from peritoneal and ovarian serous carcinomas. *Am. J. Surg. Pathol.* **1998**, *22*, 1203–1214. [CrossRef]
- Husain, A.N.; Colby, T.V.; Ordóñez, N.G.; Krausz, T.; Borczuk, A.; Cagle, P.T.; Chirieac, L.R.; Churg, A.; Galateau-Salle, F.; Gibbs, A.R.; et al. Guidelines for pathologic diagnosis of malignant mesothelioma, a consensus statement from the International Mesothelioma Interest Group. Arch. Pathol. Lab. Med. 2009, 133, 1317–1331. [CrossRef]
- 89. Kannerstein, M.; Churg, J.; McCaughey, W.T.; Hill, D.P. Papillary tumors of the peritoneum in women, mesothelioma or papillary carcinoma. *Am. J. Obstet. Gynecol.* **1977**, *127*, 306–314. [CrossRef]
- 90. Falkson, C.I. Mesothelioma or ovarian carcinoma? A case report. S. Afr. Med. J. 1985, 68, 676-677.
- 91. Barber, H.R. Ovarian cancer. CA Cancer J. Clin. 1986, 36, 149–184. [CrossRef]
- 92. Stern, J.; Buscema, J.; Parmley, T.; Woodruff, J.D.; Rosenshein, N.B. Atypical epithelial proliferations in the fallopian tube. *Am. J. Obstet. Gynecol.* **1981**, *140*, 309–312. [CrossRef]
- 93. McCaughey, W.T. Papillary peritoneal neoplasms in females. Pathol. Annu. 1985, 2, 387-404.
- 94. Young, R.H.; Clement, P.B. Malignant lesions of the female genital tract and peritoneum that may be underdiagnosed. *Semin. Diagn. Pathol.* **1995**, *12*, 14–29.
- 95. Rothacker, D.; Möbius, G. Varieties of serous surface papillary carcinoma of the peritoneum in northern Germany, a thirty-year autopsy study. *Int. J. Gynecol. Pathol.* **1995**, *14*, 310–318. [CrossRef]
- 96. McCluggage, W.G.; Wilkinson, N. Metastatic neoplasms involving the ovary, a review with an emphasis on morphological and immunohistochemical features. *Histopathology* **2005**, 47, 231–247. [CrossRef]
- 97. Clement, P.B. Selected miscellaneous ovarian lesions, small cell carcinomas, mesothelial lesions, mesenchymal and mixed neoplasms, and non-neoplastic lesions. *Mod. Pathol.* **2005**, *18*, S113–S129. [CrossRef]
- 98. Mani, H.; Merino, M.J. Mesothelial neoplasms presenting as, and mimicking, ovarian cancer. *Int. J. Gynecol. Pathol.* **2010**, *29*, 523–528. [CrossRef]
- 99. Park, E.K.; Johnson, A.R.; Yates, D.H.; Thomas, P.S. Evaluation of ovarian cancer biomarkers in subjects with benign asbestosrelated pleural diseases. *Clin. Chem. Lab. Med.* **2011**, *49*, 147–150. [CrossRef]
- 100. Oparka, R.; McCluggage, W.G.; Herrington, C.S. Peritoneal mesothelial hyperplasia associated with gynaecological disease, a potential diagnostic pitfall that is commonly associated with endometriosis. *J. Clin. Pathol.* **2011**, *64*, 313–318. [CrossRef]
- 101. Malpica, A.; Sant'Ambrogio, S.; Deavers, M.T.; Silva, E.G. Well-differentiated papillary mesothelioma of the female peritoneum, a clinicopathologic study of 26 cases. *Am. J. Surg. Pathol.* **2012**, *36*, 117–127. [CrossRef]
- 102. Brenne, K.; Nymoen, D.A.; Hetland, T.E.; Trope', C.G.; Davidson, B. Expression of the Ets transcription factor EHF in serous ovarian carcinoma effusions is a marker of poor survival. *Hum. Pathol.* **2012**, *43*, 496–505. [CrossRef]
- 103. Brecht, I.B.; Agaimy, A.; Besendörfer, M.; Carbon, R.; Thiel, F.C.; Rompel, O.; Osinski, D.; Langer, T.; Metzler, M.; Holter, W. Malignant peritoneal mesothelioma in a 16-year-old girl, presentation of a rare disease. *Klin. Padiatr.* 2012, 224, 170–173. [CrossRef]
- 104. Dunder, I.; Baykal, C.; Turkmen, I.; Başsüllü, N.; Doğusoy, G.B.; Demir, G. Malignant primary peritoneal mesothelioma, report of two cases and review of literature. *Eur. J. Gynaecol. Oncol.* **2012**, *33*, 549–551.
- 105. Taşkın, S.; Gümüş, Y.; Kiremitçi, S.; Kahraman, K.; Sertçelik, A.; Ortaç, F. Malignant peritoneal mesothelioma presented as peritoneal adenocarcinoma or primary ovarian cancer, case series and review of the clinical and immunohistochemical features. *Int. J. Clin. Exp. Pathol.* **2012**, *5*, 472–478.
- 106. Dellaportas, D.; Kairi-Vassilatou, E.; Lykoudis, P.; Mavrigiannaki, P.; Mellou, S.; Kleanthis, C.K.; Kondi-Pafiti, A. Peritoneal mesotheliomas mimicking adnexal tumors. Clinicopathological characteristics of four cases and a short literature review. *Eur. J. Gynaecol. Oncol.* 2012, 33, 101–104.
- Singh, A.; Chatterjee, P.; Pai, M.C.; Chacko, R.T. Multicystic peritoneal mesothelioma, not always a benign disease. *Singap. Med. J.* 2013, 54, e76–e78.
- 108. Gill, S.E.; Ruple, S.M.; Wolff, C.M.; Puls, L.E. Simultaneous occurrence of well differentiated papillary mesothelioma and endometrioid ovarian cancer, a case report. *Gynecol. Oncol. Case Rep.* **2013**, *4*, 53–55. [CrossRef]
- 109. Grzankowski, K.S.; Brightwell, R.M.; Kasznica, J.M.; Odusi, K.O. Malignant peritoneal mesothelioma without asbestos exposure, an ovarian cancer imitator. *Gynecol. Oncol. Rep.* **2014**, *11*, 10–12. [CrossRef]

- Okuda, T.; Ogino, Y.; Yamashita, S.; Ishii, H.; Kin, S.; Nagata, A.; Otsubo, M.; Kataoka, H.; Kitawaki, J. Diagnostic laparoscopy identifies a peritoneal adenomatoid-like mesothelioma masquerading as ovarian cancer, a case report. *Eur. J. Gynaecol. Oncol.* 2014, 35, 91–94.
- 111. Kapoor, R.; Kuttikat, P.G.; Vaiphei, K.; Rai, B.; Patel, F.D. A case report of peritoneal malignant mesothelioma presenting as primary ovarian mass. *J. Cancer Res.* 2015, *11*, 654. [CrossRef]
- 112. Hancock, K.L.; Clinton, C.M.; Dinkelspiel, H.E.; Saab, J.; Schneider, B.; Caputo, T.A. A case of mesothelioma masquerading pre-operatively as ovarian cancer and brief review of the literature. *Gynecol. Oncol. Rep.* **2016**, *17*, 26–28. [CrossRef]
- 113. Chapel, D.B.; Husain, A.N.; Krausz, T.; McGregor, S.M. PAX8 Expression in a Subset of Malignant Peritoneal Mesotheliomas and Benign Mesothelium has Diagnostic Implications in the Differential Diagnosis of Ovarian Serous Carcinoma. *Am. J. Surg. Pathol.* 2017, 41, 1675–1682. [CrossRef]
- Churg, A.; Dacic, S.; Galateau-Salle, F.; Attanoos, R.; de Perrot, M. Malignant Mesothelioma In Situ: Clinical and Pathologic Implications. J. Thorac. Oncol. 2020, 15, 899–901. [CrossRef]
- 115. Beasley, M.B.; Galateau-Salle, F.; Dacic, S. Pleural mesothelioma classification update. Virchows Arch. 2021, 478, 59–72. [CrossRef]
- 116. Baker, P.M.; Oliva, E. Immunohistochemistry as a tool in the differential diagnosis of ovarian tumors, an update. *Int. J. Gynecol. Pathol.* **2005**, 24, 39–55.
- 117. Yaziji, H.; Battifora, H.; Barry, T.S.; Hwang, H.C.; Bacchi, C.E.; McIntosh, M.W.; Kussick, S.J.; Gown, A.M. Evaluation of 12 antibodies for distinguishing epithelioid mesothelioma from adenocarcinoma, identification of a three-antibody immunohistochemical panel with maximal sensitivity and specificity. *Mod. Pathol.* 2006, *19*, 514–523.
- 118. Ordóñez, N.G. Value of estrogen and progesterone receptor immunostaining in distinguishing between peritoneal mesotheliomas and serous carcinomas. *Hum. Pathol.* **2005**, *36*, 1163–1167. [CrossRef]
- 119. Nofech-Mozes, S.; Khalifa, M.A.; Ismiil, N.; Saad, R.S.; Hanna, W.M.; Covens, A.; Ghorab, Z. Immunophenotyping of serous carcinoma of the female genital tract. *Mod. Pathol.* **2008**, *21*, 1147–1155.
- 120. Takeshima, Y.; Amatya, V.J.; Kushitani, K.; Inai, K. A useful antibody panel for differential diagnosis between peritoneal mesothelioma and ovarian serous carcinoma in Japanese cases. *Am. J. Clin. Pathol.* **2008**, *130*, 771–779.
- 121. Portugal, R.; Oliva, E. Calretinin, diagnostic utility in the female genital tract. Adv. Anat. Pathol. 2009, 16, 118–124.
- 122. Laury, A.R.; Hornick, J.L.; Perets, R.; Krane, J.F.; Corson, J.; Drapkin, R.; Hirsch, M.S. PAX8 reliably distinguishes ovarian serous tumors from malignant mesothelioma. *Am. J. Surg. Pathol.* **2010**, *34*, 627–635.
- 123. Davidson, B. The diagnostic and molecular characteristics of malignant mesothelioma and ovarian/peritoneal serous carcinoma. *Cytopathology* **2011**, 22, 5–21. [CrossRef]
- 124. Husain., A.N.; Colby, T.; Ordonez, N.; Krausz, T.; Attanoos, R.; Beasley, M.B.; Borczuk, A.C.; Butnor, K.; Cagle, P.T.; Chirieac, L.R.; et al. Guidelines for pathologic diagnosis of malignant mesothelioma, 2012 update of the consensus statement from the International Mesothelioma Interest Group. *Arch. Pathol. Lab. Med.* **2013**, *137*, 647–667. [CrossRef]
- 125. Andrici, J.; Sheen, A.; Sioson, L.; Wardell, K.; Clarkson, A.; Watson, N.; Ahadi, M.S.; Farzin, M.; Toon, C.W.; Gill, A.J. Loss of expression of BAP1 is a useful adjunct; which strongly supports the diagnosis of mesothelioma in effusion cytology. *Mod. Pathol.* 2015, 28, 1360–1368. [CrossRef]
- 126. Andrici, J.; Jung, J.; Sheen, A.; D'Urso, L.; Sioson, L.; Pickett, J.; Parkhill, T.R.; Verdonk, B.; Wardell, K.L.; Singh, A.; et al. Loss of BAP1 expression is very rare in peritoneal and gynecologic serous adenocarcinomas and can be useful in the differential diagnosis with abdominal mesothelioma. *Hum. Pathol.* **2016**, *51*, 9–15. [CrossRef]
- 127. Nakamura, K.; Nakayama, K.; Nagaoka, R.; Nishisako, K.; Ishikawa, M.; Katagiri, H.; Ishibashi, T.; Sato, E.; Amano, C.; Kyo, S. The diagnostic utility of PAX8 immunostaining of malignant peritoneal mesothelioma presenting as serous ovarian carcinoma, a single-center report of two cases. *Oncol. Lett.* **2017**, *13*, 263–266. [CrossRef]
- 128. Nasit, J.G.; Dhruva, G. Well-differentiated papillary mesothelioma of the peritoneum, a diagnostic dilemma on fine-needle aspiration cytology. *Am. J. Clin. Pathol.* 2014, 142, 233–242. [CrossRef]
- 129. Comin, C.E.; Saieva, C.; Messerini, L. h-caldesmon; calretinin; estrogen receptor; and Ber-EP4, a useful combination of immunohistochemical markers for differentiating epithelioid peritoneal mesothelioma from serous papillary carcinoma of the ovary. *Am. J. Surg. Pathol.* 2007, *31*, 1139–1148. [CrossRef]
- 130. Ito, T.; Hamasaki, M.; Matsumoto, S.; Hiroshima, K.; Tsujimura, T.; Kawai, T.; Shimao, Y.; Marutsuka, K.; Moriguchi, S.; Maruyama, R.; et al. p16/CDKN2A FISH in Differentiation of Diffuse Malignant Peritoneal Mesothelioma from Mesothelial Hyperplasia and Epithelial Ovarian Cancer. Am. J. Clin. Pathol. 2015, 143, 830–838. [CrossRef]
- 131. Serio, G.; Vimercati, L.; Pennella, A.; Gentile, M.; Cavone, D.; Buonadonna, A.L.; Scattone, A.; Fortarezza, F.; De Palma, A.; Marzullo, A. Genomic changes of chromosomes 8p23.1 and 1q21, Novel mutations in malignant mesothelioma. *Lung Cancer* 2018, 126, 106–111. [CrossRef]
- 132. Gardner, M.J.; Winter, P.D.; Pannett, B.; Powell, C.A. Follow up study of workers manufacturing chrysotile asbestos cement products. *Br. J. Ind. Med.* **1986**, *43*, 726–732.
- 133. Newhouse, M.L.; Berry, G.; Wagner, J.C.; Turok, M.E. A study of the mortality of female asbestos workers. *Br. J. Ind. Med.* **1972**, 29, 134–141. [CrossRef]
- 134. Newhouse, M.L.; Sullivan, K.R. A mortality study of workers manufacturing friction materials, 1941–1986. Br. J. Ind. Med. 1989, 46, 176–179. [CrossRef]

- 135. Rosler, J.A.; Woitowitz, H.J.; Lange, H.J.; Woitowitz, R.H.; Ulm, K.; Rodelsperger, K. Mortality rates in a female cohort following asbestos exposure in Germany. J. Occup. Med. 1994, 36, 889–893.
- 136. Airoldi, C.; Ferrante, D.; Miligi, L.; Piro, S.; Stoppa, G.; Migliore, E.; Chellini, E.; Romanelli, A.; Sciacchitano, C.; Mensi, C.; et al. Estimation of Occupational Exposure to Asbestos in Italy by the Linkage of Mesothelioma Registry (ReNaM) and National Insurance Archives. Methodology and Results. *Int. J. Environ. Res. Public Health* 2020, *17*, 1020. [CrossRef]
- 137. Szeszenia-Dabrowska, N.; Urszula, W.; Szymczak, W.; Strzelecka, A. Mortality study of workers compensated for asbestosis in Poland. *Int. J. Occup. Med. Environ. Health* **2002**, *15*, 267–278.
- 138. Langseth, H.; Kjaerheim, K. Ovarian cancer and occupational exposure among pulp and paper employees in Norway. *Scand. J. Work Environ. Health* **2004**, *30*, 356–361.
- 139. Wilczynska, U.; Szymczak, W.; Szeszenia-Dabrowska, N. Mortality from malignant neoplasms among workers of an asbestos processing plant in Poland, results of prolonged observation. *Int. J. Occup. Med. Environ. Health* **2005**, *18*, 313–326.
- 140. McDonald, J.C.; Harris, J.M.; Berry, G. Sixty years on, the price of assembling military gas masks in 1940. *Occup. Environ. Med.* **2006**, *63*, 852–855. [CrossRef]
- 141. Hein, M.J.; Stayner, L.T.; Lehman, E.; Dement, J.M. Follow-up study of chrysotile textile workers, cohort mortality and exposureresponse. *Occup. Environ. Med.* 2007, 64, 616–625. [CrossRef]
- 142. Harding, A.H.; Darnton, A.; Wegerdt, J.; McElvenny, D. Mortality among British asbestos workers undergoing regular medical examinations (1971–2005). *Occup. Environ. Med.* **2009**, *66*, 487–495.
- 143. Reid, A.; de Klerk, N.; Musk, A.W. Does exposure to asbestos cause ovarian cancer? A systematic literature review and meta-analysis. *Cancer Epidemiol. Biomark. Prev.* 2011, 20, 1287–1295. [CrossRef]
- 144. Camargo, M.C.; Stayner, L.T.; Straif, K.; Reina, M.; Al-Alem, U.; Demers, P.A.; Landrigan, P.J. Occupational exposure to asbestos and ovarian cancer, a meta-analysis. *Environ. Health Perspect.* **2011**, *119*, 1211–1217. [CrossRef]
- 145. Bounin, A.; Charbotel, B.; Fervers, B.; Bergeret, A. Facteurs de risques professionnels du cancer de l'ovaire. Revue de la littérature [Professional risk factors associated with the cancer of the ovary. Literature review]. *Bull. Cancer* **2014**, *101*, 1089–1108. [CrossRef]
- 146. Reid, B.M.; Permuth, J.B.; Sellers, T.A. Epidemiology of ovarian cancer, a review. *Cancer Biol. Med.* **2017**, *14*, 9–32. [CrossRef]
- 147. Slomovitz, B.; de Haydu, C.; Taub, M.; Coleman, R.L.; Monk, B.J. Asbestos and ovarian cancer, examining the historical evidence. *Int. J. Gynecol. Cancer* **2020**, 9. [CrossRef]
- 148. Wignall, B.K.; Fox, A.J. Mortality of female gas mask assemblers. Br. J. Ind. Med. 1982, 39, 4–38.
- 149. Acheson, E.D.; Gardner, M.J.; Pippard, E.C.; Grime, L.P. Mortality of two groups of women who manufactured gas masks from chrysotile and crocidolite asbestos, a 40-year follow-up. *Br. J. Ind. Med.* **1982**, *39*, 344–348. [CrossRef]
- 150. Vasama-Neuvonen, K.; Pukkala, E.; Paakkulainen, H.; Mutanen, P.; Weiderpass, E.; Boffetta, P.; Shen, N.; Kauppinen, T.; Vainio, H.; Partanen, T. Ovarian cancer and occupational exposures in Finland. *Am. J. Ind. Med.* **1999**, *36*, 83–89. [CrossRef]
- 151. Tarchi, M.; Orsi, D.; Comba, P.; De Santis, M.; Pirastu, R.; Battista, G.; Valiani, M. Cohort mortality study of rock salt workers in Italy. *Am. J. Ind. Med.* **1994**, *25*, 251–256. [CrossRef]
- 152. Germani, D.; Belli, S.; Bruno, C.; Grignoli, M.; Nesti, M.; Pirastu, R.; Comba, P. Cohort mortality study of women compensated for asbestosis in Italy. *Am. J. Ind. Med.* **1999**, *36*, 129–134. [CrossRef]
- 153. Bulbulyan, M.A.; Ilychova, S.A.; Zahm, S.H.; Astashevsky, S.V.; Zaridze, D.G. Cancer mortality among women in the Russian printing industry. *Am. J. Ind. Med.* **1999**, *36*, 166–171. [CrossRef]
- 154. Berry, G.; Newhouse, M.L.; Wagner, J.C. Mortality from all cancers of asbestos factory workers in east London. *Occup. Environ. Med.* **2000**, *57*, 782–785.
- 155. Pira, E.; Pelucchi, C.; Buffoni, L.; Palmas, A.; Turbiglio, M.; Negri, E.; Piolatto, P.G.; La Vecchia, C. Cancer mortality in a cohort of asbestos textile workers. *Br. J. Cancer* 2005, *92*, 580–586. [CrossRef]
- 156. Ferrante, D.; Bertolotti., M.; Todesco, A.; Mirabelli, D.; Terracini, B.; Magnani, C. Cancer mortality and incidence of mesothelioma in a cohort of wives of asbestos workers in Casale Monferrato, Italy. *Environ. Health Perspect.* **2007**, *115*, 1401–1405.
- 157. Magnani, C.; Barone-Adesi, F.D.F. Cancer risk after cessation of asbestosexposure, a cohort study of Italian Asbestos Cement Workers. *Occup. Environ. Med.* 2008, 65, 164–170.
- 158. Wang, X.; Lin, S.; Yu, I.; Qiu, H.; Lan, Y.; Yano, E. Cause-specific mortality in a Chinese chrysotile textile worker cohort. *Cancer Sci.* **2013**, *104*, 245–249. [CrossRef]
- 159. Pira, E.; Romano, C.; Violante, F.S.; Farioli, A.; Spatari, G.; La Vecchia, C.; Boffetta, P. Updated mortality study of a cohort of asbestos textile workers. *Cancer Med.* 2016, *5*, 2623–2628. [CrossRef]
- 160. Ferrante, D.; Chellini, E.; Merler, E.; Pavone, V.; Silvestri, S.; Miligi, L.; Gorini, G.; Bressan, V.; Girardi, P.; Ancona, L.; et al. Italian pool of asbestos workers cohorts, mortality trends of asbestos-related neoplasms after long time since first exposure. Occup. Environ. Med. 2017, 74, 887–898. [CrossRef]
- Oddone, E.; Ferrante, D.; Tunesi, S.; Magnani, C. Mortality in asbestos cement workers in Pavia, Italy, A cohort study. Am. J. Ind. Med. 2017, 60, 852–866. [CrossRef]
- 162. Kang, D.M.; Kim, J.E.; Kim, Y.K.; Lee, H.H.; Kim, S.Y. Occupational Burden of Asbestos-Related Diseases in Korea; 1998–2013, Asbestosis, Mesothelioma, Lung Cancer, Laryngeal Cancer, and Ovarian Cancer. J. Korean Med. Sci. 2018, 33, e226. [CrossRef]
- 163. Park, S.; Park, J.; Lee, E.; Eom, H.; Shin, M.Y.; Kim, J.; Kang, D.; Lee, S. Ovarian cancer in a former asbestos textile factory worker, a case report. *Ann. Occup. Environ. Med.* **2018**, *30*, 65. [CrossRef]

- 164. Luberto, F.; Ferrante, D.; Silvestri, S.; Angelini, A.; Cuccaro, F.; Nannavecchia, A.M.; Oddone, E.; Vicentini, M.; Barone-Adesi, F.; Cena, T.; et al. Cumulative asbestos exposure and mortality from asbestos related diseases in a pooled analysis of 21 asbestos cement cohorts in Italy. *Environ. Health* **2019**, *18*, 71. [CrossRef]
- 165. Reid, A.; Segal, A.; Heyworth, J.S.; de Klerk, N.H.; Musk, A.W. Gynecologic and breast cancers in women after exposure to blue asbestos at Wittenoom. *Cancer Epidemiol. Biomark. Prev.* **2009**, *18*, 140–147. [CrossRef]
- 166. Reid, A.; Franklin, P.; Olsen, N.; Sleith, J.; Samuel, L.; Aboagye-Sarfo, P.; de Klerk, N.; Musk, A.W. All-cause mortality and cancer incidence among adults exposed to blue asbestos during childhood. *Am. J. Ind. Med.* 2013, *56*, 133–145. [CrossRef]
- Henley, S.J.; Peipins, L.A.; Rim, S.H.; Larson, T.C.; Miller, J.W. Geographic Co-Occurrence of Mesothelioma and Ovarian Cancer Incidence. J. Women's Health Larchmt 2020, 29, 111–118. [CrossRef]
- 168. Rajput, Z.; Hering, K.G.; Kraus, T.; Tannapfel, A.; Sonnenschein, G.; Centmayer, A.; Radon, K.; Nowak, D.; Weinmann, T. Investigating the association between occupational exposure to asbestos and ovarian carcinoma, results from a pilot study in Germany. *BMC Public Health* 2019, 19, 1341. [CrossRef]
- 169. Heller, D.S.; Gordon, R.E.; Katz, N. Correlation of asbestos fiber burdens in fallopian tubes and ovarian tissue. *Am. J. Obstet. Gynecol.* **1999**, *181*, 346–347. [CrossRef]
- 170. Bunderson-Schelvan, M.; Pfau, J.C.; Crouch, R.; Holian, A. Nonpulmonary outcomes of asbestos exposure. *J. Toxicol. Environ. Health B Crit. Rev.* 2011, 14, 122–152. [CrossRef]
- 171. Arsenic, Metals, Fibres and Dusts; IARC Monographs on the Evaluation of Carcinogenic Risks to Humans; No.100C; International Agency for Research on Cancer: Lyon, France, 2012; ISBN 978-9283213208.
- Baan, R.; Straif, K.; Grosse, Y.; Secretan, B.; El Ghissassi, F.; Cogliano, V.; WHO International Agency for Research on Cancer Monograph Working Group. Carcinogenicity of carbon black, titanium dioxide, and talc. *Lancet Oncol.* 2006, 7, 295–296. [CrossRef]
- 173. Straif, K.; Benbrahim-Tallaa, L.; Baan, R.; Grosse, Y.; Secretan, B.; El Ghissassi, F.; Bouvard, V.; Guha, N.; Freeman, C.; Galichet, L.; et al. A review of human carcinogens—Part C, metals, arsenic, dusts, and fibres. *Lancet Oncol.* 2009, 10, 453–454. [CrossRef]
- 174. Henderson, W.J.; Joslin, C.A.; Turnbull, A.C.; Griffiths, K. Talc and carcinoma of the ovary and cervix. *J. Obstet. Gynaecol. Br. Commonw.* **1971**, *78*, 266–272. [CrossRef]
- 175. Larkin, T.; Ford, G. Does Talc Used in the Genital Area Cause Ovarian Cancer? Mo Med. 2020, 117, 21.
- 176. Roggli, V.L.; Carney, J.M.; Sporn, T.A.; Pavlisko, E.N. Talc and mesothelioma: Mineral fiber analysis of 65 cases with clinicopathological correlation. *Ultrastruct. Pathol.* 2020, 44, 211–218. [CrossRef]
- 177. Finley, B.L.; Benson, S.M.; Marsh, G.M. Cosmetic talc as a risk factor for pleural mesothelioma: A weight of evidence evaluation of the epidemiology. *Inhal. Toxicol.* 2017, 29, 179–185. [CrossRef]
- 178. Rosner, D.; Markowitz, G. Baby Powders and the Precautionary Principle. Am. J. Public Health 2020, 110, 1378–1379. [CrossRef]
- 179. Madigan, D.; Egilman, D.; Finkelstein, M.M.; Tran, T.; Yimam, M. Response to Marsh, G.M.; Ierardi, A.M.; Benson, S.M.; Finley, B.L. Occupational exposures to cosmetic talc and risk of mesothelioma: An updated pooled cohort and statistical power analysis with consideration of latency period. Inhalation toxicology, 31(6), 213–223. *Inhal. Toxicol.* 2019, 31, 385–386. [CrossRef]
- Pierce, J.S.; Riordan, A.S.; Miller, E.W.; Gaffney, S.H.; Hollins, D.M. Evaluation of the presence of asbestos in cosmetic talcum products. *Inhal. Toxicol.* 2017, 29, 443–456. [CrossRef]
- 181. Berge, W.; Mundt, K.; Luu, H.; Boffetta, P. Genital use of talc and risk of ovarian cancer: A meta-analysis. *Eur. J. Cancer Prev.* **2018**, 27, 248–257. [CrossRef]
- 182. FDA Releases Data from the Agency's Year-Long Sampling Assignment to Test Talc-Containing Cosmetic Products for the Presence of Asbestos. Available online: https://www.fda.gov/news-events/fda-brief/fda-brief-fda-releases-final-report-talc-containing-cosmetic-products-tested-asbestos (accessed on 16 February 2021).
- 183. Whittemore, A.S.; Wu, M.L.; Paffenbarger, R.S.; Sarles, D.L.; Kampert, J.B.; Grosser, S.; Jung, D.L.; Ballon, S.; Hendrickson, M. Personal and environmental characteristics related to epithelial ovarian cancer. II. Exposures to talcum powder, tobacco, alcohol, and coffee. Am. J. Epidemiol. 1988, 28, 1228–1240. [CrossRef]
- 184. O'Brien, K.M.; Tworoger, S.S.; Harris, H.R.; Anderson, G.L.; Weinberg, C.R.; Trabert, B.; Kaunitz, A.M.; D'Aloisio, A.A.; Sandler, D.P.; Wentzensen, N. Association of Powder Use in the Genital Area with Risk of Ovarian Cancer. JAMA 2020, 323, 49–59. [CrossRef]
- 185. Terry, K.L.; Karageorgi, S.; Shvetsov, Y.B.; Merritt, M.A.; Lurie, G.; Thompson, P.J.; Carney, M.E.; Weber, R.P.; Akushevich, L.; Lo-Ciganic, W.H.; et al. Genital powder use and risk of ovarian cancer, a pooled analysis of 8525 cases and 9859 controls. *Cancer Prev. Res.* 2013, *6*, 811–821. [CrossRef]
- 186. Narod, S.A. Talc and ovarian cancer. Gynecol. Oncol. 2016, 141, 410–412. [CrossRef]
- 187. Newhouse, M.L. Cosmetic talc and ovarian cancer. Lancet 1979, 2, 528. [CrossRef]
- 188. Hartge, P.; Hoover, R.; Lesher, L.P.; McGowan, L. Talc and ovarian cancer. JAMA 1983, 250, 1844.
- 189. Natow, A.J. Talc, need we beware? Cutis 1986, 37, 328–329.
- 190. Harlow, B.L.; Weiss, N.S. A case-control study of borderline ovarian tumors, the influence of perineal exposure to talc. *Am. J. Epidemiol.* **1989**, *130*, 390–394. [CrossRef]
- 191. Booth, M.; Beral, V.; Smith, P. Risk factors for ovarian cancer, a case-control study. Br. J. Cancer 1989, 60, 592–598. [CrossRef]

- 192. Harlow, B.L.; Cramer, D.W.; Bell, D.A.; Welch, W.R. Perineal exposure to talc and ovarian cancer risk. *Obstet. Gynecol.* **1992**, *80*, 19–26.
- 193. Chen, Y.; Wu, P.C.; Lang, J.H.; Ge, W.J.; Hartge, P.; Brinton, L.A. Risk factors for epithelial ovarian cancer in Beijing, China. *Int. J. Epidemiol.* **1992**, *21*, 23–29. [CrossRef]
- 194. Tzonou, A.; Polychronopoulou, A.; Hsieh, C.C.; Rebelakos, A.; Karakatsani, A.; Trichopoulos, D. Hair dyes, analgesics, tranquilizers and perineal talc application as risk factors for ovarian cancer. *Int. J. Cancer* **1993**, *55*, 408–410. [CrossRef]
- 195. Purdie, D.; Green, A.; Bain, C.; Siskind, V.; Ward, B.; Hacker, N.; Quinn, M.; Wright, G.; Russell, P.; Susil, B. Reproductive and other factors and risk of epithelial ovarian cancer, an Australian case-control study. Survey of Women's Health Study Group. *Int. J. Cancer* 1995, 62, 678–684. [CrossRef]
- 196. Harlow, B.L.; Hartge, P.A. A review of perineal talc exposure and risk of ovarian cancer. *Regul. Toxicol. Pharmacol.* **1995**, 21, 254–260. [CrossRef]
- 197. Chang, S.; Risch, H.A. Perineal talc exposure and risk of ovarian carcinoma. Cancer 1997, 79, 2396–2401. [CrossRef]
- 198. Cook, L.S.; Kamb, M.L.; Weiss, N.S. Perineal powder exposure and the risk of ovarian cancer. *Am. J. Epidemiol.* **1997**, *145*, 459–465. [CrossRef]
- 199. Wong, C.; Hempling, R.E.; Piver, M.S.; Natarajan, N.; Mettlin, C.J. Perineal talc exposure and subsequent epithelial ovarian cancer, a case-control study. *Obstet. Gynecol.* **1999**, *93*, 372–376. [CrossRef]
- 200. Merritt, M.A.; Green, A.C.; Nagle, C.M.; Webb, P.M.; Australian Cancer Study (Ovarian Cancer); Australian Ovarian Cancer Study Group. Talcum powder; chronic pelvic inflammation and NSAIDs in relation to risk of epithelial ovarian cancer. *Int. J. Cancer* 2008, 122, 170–176. [CrossRef]
- 201. Houghton, S.C.; Reeves, K.W.; Hankinson, S.E.; Crawford, L.; Lane, D.; Wactawski-Wende, J.; Thomson, C.A.; Ockene, J.K.; Sturgeon, S.R. Perineal powder use and risk of ovarian cancer. *J. Natl. Cancer Inst.* **2014**, *106*, dju208. [CrossRef]
- Gonzalez, N.L.; O'Brien, K.M.; D'Aloisio, A.A.; Sandler, D.P.; Weinberg, C.R. Douching, Talc Use, and Risk of Ovarian Cancer. Epidemiology 2016, 27, 797–802. [CrossRef]
- 203. Schildkraut, J.M.; Abbott, S.E.; Alberg, A.J.; Bandera, E.V.; Barnholtz-Sloan, J.S.; Bondy, M.L.; Cote, M.L.; Funkhouser, E.; Peres, L.C.; Peters, E.S.; et al. Association between Body Powder Use and Ovarian Cancer, The African American Cancer Epidemiology Study (AACES). *Cancer Epidemiol. Biomark. Prev.* 2016, 25, 1411–1417. [CrossRef]
- 204. Rosenblatt, K.A.; Szklo, M.; Rosenshein, N.B. Mineral fiber exposure and the development of ovarian cancer. *Gynecol. Oncol.* **1992**, 45, 20–25. [CrossRef]
- 205. Cramer, D.W.; Liberman, R.F.; Titus-Ernstoff, L.; Welch, W.R.; Greenberg, E.R.; Baron, J.A.; Harlow, B.L. Genital talc exposure and risk of ovarian cancer. *Int. J. Cancer* **1999**, *81*, 351–356. [CrossRef]
- 206. Gertig, D.M.; Hunter, D.J.; Cramer, D.W.; Colditz, G.A.; Speizer, F.E.; Willett, W.C.; Hankinson, S.E. Prospective study of talc use and ovarian cancer. J. Natl. Cancer Inst. 2000, 92, 249–252. [CrossRef]
- Mills, P.K.; Riordan, D.G.; Cress, R.D.; Young, H.A. Perineal talc exposure and epithelial ovarian cancer risk in the Central Valley of California. *Int. J. Cancer* 2004, 112, 458–464. [CrossRef]
- Carbon Black, Titanium Dioxide, and Talc; IARC Monographs on the Evaluation of Carcinogenic Risks to Humans; IARC: Lyon, France, 2010; Volume 93, ISBN 978-92-832-1593-6.
- 209. Weiderpass, E.; Labrèche, F. Malignant tumors of the female reproductive system. Saf. Health Work 2012, 3, 166–180. [CrossRef]
- 210. Hunn, J.; Rodriguez, G.C. Ovarian cancer, etiology, risk factors, and epidemiology. Clin. Obstet. Gynecol. 2012, 55, 3–23. [CrossRef]
- 211. Langseth, H.; Hankinson, S.E.; Siemiatycki, J.; Weiderpass, E. Perineal use of talc and risk of ovarian cancer. *J. Epidemiol. Community Health* **2008**, *62*, 358–360. [CrossRef]
- Rosenblatt, K.A.; Weiss, N.S.; Cushing-Haugen, K.L.; Wicklund, K.G.; Rossing, M.A. Genital powder exposure and the risk of epithelial ovarian cancer. *Cancer Causes Control.* 2011, 22, 737–742. [CrossRef]
- 213. Huncharek, M.; Muscat, J. Perineal talc use and ovarian cancer risk, a case study of scientific standards in environmental epidemiology. *Eur. J. Cancer Prev.* 2011, 20, 501–507. [CrossRef]
- Gordon, R.E.; Fitzgerald, S.; Millette, J. Asbestos in commercial cosmetic talcum powder as a cause of mesothelioma in women. *Int. J. Occup. Environ. Health* 2014, 20, 318–332. [CrossRef]
- 215. Lee, R.; Van Orden, D. Asbestos in commercial cosmetic talcum powder as a cause of mesothelioma in women. *Int. J. Occup. Environ. Health* **2015**, *21*, 337–341. [CrossRef]
- 216. Gordon, R.E. Response to RE: Gordon R, Fitzgerald S, and Millette, J. Asbestos in commercial cosmetic talcum powder as a cause of mesothelioma in women. *Int. J. Occup. Environ. Health* **2014**, *20*, 318–332.
- 217. Lee, R.; Van Orden, D.; Sanchez, M. Response to Gordon 2016. Int. J. Occup. Environ. Health 2017, 23, 172–176. [CrossRef]
- 218. Gordon, R.E. Response to Second Letter by Lee et al. of 2016. Int. J. Occup. Environ. Health 2017, 23, 177–180. [CrossRef]
- Cramer, D.W.; Vitonis, A.F.; Terry, K.L.; Welch, W.R.; Titus, L.J. The Association Between Talc Use and Ovarian Cancer, A Retrospective Case-Control Study in Two US States. *Epidemiology* 2016, 27, 334–346. [CrossRef]
- Penninkilampi, R.; Eslick, G.D. Perineal Talc Use and Ovarian Cancer, a Systematic Review and Meta-Analysis. *Epidemiology* 2018, 29, 41–49. [CrossRef]
- 221. Stoiber, T.; Fitzgerald, S.; Leiba, N.S. Asbestos Contamination in Talc-Based Cosmetics: An Invisible Cancer Risk. *Environ. Health Insights* **2020**, *14*, 1178630220976558.

- 222. Gabriel, I.M.; Vitonis, A.F.; Welch, W.R.; Titus, L.; Cramer, D.W. Douching, Talc Use, and Risk for Ovarian Cancer and Conditions Related to Genital Tract Inflammation. *Cancer Epidemiol. Biomark. Prev.* **2019**, *28*, 1835–1844. [CrossRef]
- 223. Kadry Taher, M.; Farhat, N.; Karyakina, N.A.; Shilnikova, N.; Ramoju, S.; Gravel, C.A.; Krishnan, K.; Mattison, D.; Wen, S.W.; Krewski, D. Critical review of the association between perineal use of talc powder and risk of ovarian cancer. *Reprod. Toxicol.* 2019, 90, 88–101. [CrossRef]
- 224. Emory, T.S.; Maddox, J.C.; Kradin, R.L. Malignant mesothelioma following repeated exposures to cosmetic talc, A case series of 75 patients. *Am. J. Ind. Med.* **2020**, *63*, 484–489. [CrossRef]
- 225. Wergeland, E.; Gjertsen, F.; Vos, L.; Grimsrud, T.K. Cause-specific mortality and cancer morbidity in 390 male workers exposed to high purity talc, a six-decade follow-up. *Am. J. Ind. Med.* **2017**, *60*, 821–830. [CrossRef]
- 226. Pira, E.; Coggiola, M.; Ciocan, C.; Romano, C.; La Vecchia, C.; Pelucchi, C.; Boffetta, P. Mortality of Talc Miners and Millers From Val Chisone, Northern Italy: An Updated Cohort Study. J. Occup. Environ. Med. 2017, 59, 659–664. [CrossRef]
- 227. Mirabelli, D. Letter on: "Cosmetic talc as a risk factor for pleural mesothelioma: A weight of evidence evaluation of the epidemiology". *Inhal. Toxicol.* 2017, 29, 341. [CrossRef]
- 228. Finkelstein, M.M. Re: Mortality of Talc Miners and Millers from Val Chisone, Northern Italy. J. Occup. Environ. Med. 2017, 59, e194. [CrossRef]
- 229. Ayisha, S.; Muhsina., R.; Sivapriya., S.; Thomas, I.; Mathew, A. Harmful Effects of Talc and Asbestos-A Review. *Indo Am. J. Pharm. Sci.* **2019**, *6*, 14989–14996. [CrossRef]
- McDonald, S.A.; Fan, Y.; Welch, W.R.; Cramer, D.W.; Godleski, J.J. Migration of Talc from the Perineum to Multiple Pelvic Organ Sites. Am. J. Clin. Pathol. 2019, 152, 590–607. [CrossRef]
- McDonald, S.A.; Fan, Y.; Welch, W.R.; Cramer, D.W.; Stearns, R.C.; Sheedy, L.; Katler, M.; Godleski, J.J. Correlative polarizing light and scanning electron microscopy for the assessment of talc in pelvic region lymph nodes. *Ultrastruct Pathol.* 2019, 43, 13–27. [CrossRef]
- 232. Terry, K.L.; Titus-Ernstoff, L.; McKolanis, J.R.; Welch, W.R.; Finn, O.J.; Cramer, D.W. Incessant ovulation, mucin 1 immunity, and risk for ovarian cancer. *Cancer Epidemiol. Biomark. Prev.* 2007, *16*, 30–35. [CrossRef]
- Casagrande, J.T.; Louie, E.W.; Pike, M.C.; Roy, S.; Ross, R.K.; Henderson, B.E. "Incessant ovulation" and ovarian cancer. *Lancet* 1979, 2, 170–173. [CrossRef]
- 234. Muscat, J.E.; Huncharek, M.S. Perineal talc use and ovarian cancer, a critical review. *Eur. J. Cancer Prev.* 2008, 17, 139–146. [CrossRef]
- 235. Ness, R.B.; Cottreau, C. Possible role of ovarian epithelial inflammation in ovarian cancer. J. Natl. Cancer Inst. **1999**, 91, 1459–1467. [CrossRef]
- Ness, R.B.; Grisso, J.A.; Cottreau, C.; Klapper, J.; Vergona, R.; Wheeler, J.E.; Morgan, M.; Schlesselman, J.J. Factors related to inflammation of the ovarian epithelium and risk of ovarian cancer. *Epidemiology* 2000, *11*, 111–117. [CrossRef]
- Cramer, D.W.; Welch, W.R.; Berkowitz, R.S.; Godleski, J.J. Presence of talc in pelvic lymph nodes of a woman with ovarian cancer and long-term genital exposure to cosmetic talc. *Obstet. Gynecol.* 2007, 110, 498–501. [CrossRef]