RESEARCH ARTICLE

Recovery of posterior communicating artery aneurysm induced oculomotor nerve palsy: a comparison between surgical clipping and endovascular embolization

Li-giang Tian¹ and Qing-xi Fu^{2*}

Abstract

Background: Oculomotor nerve palsy (ONP) is a common symptom of posterior communicating artery aneurysm (PcomAA) that can lead to impaired eye movement and pupil dilation. Currently, surgical clipping and endovascular embolization are the two most popular treatment methods for PcomAA-induced ONP; however, the recovery outcome between the two methods remains to be elucidated.

Methods: In the present study, we thoroughly compared the pretreatment factors and recovery outcome of the two treatments on 70 patients with PcomAA-induced ONP. The patients were separated into two groups based on the treatment that was received. Pretreatment factors, including age, sex, time period between ONP onset and treatment, ONP type, aneurysm diameter, status of subarachnoid hemorrhage and aneurysm rupture were recorded for each individual patient. Recovery outcome of the patients was assessed over a 12-month period.

Results: No significant differences were observed in any of the analyzed factors. Importantly, we revealed a significantly higher full recovery rate for the patients receiving the surgical clipping treatment than the ones that received the endovascular embolization treatment. In addition, we showed that patients' age was negatively correlated with the recovery extent in both treatment groups.

Conclusions: The outcome of our study suggests that surgical clipping might be a better option to treat PcomAAinduced ONP.

Keywords: Aneurysm, Nerve palsy, Surgical clipping, Endovascular embolization

Highlights

- A total of 70 PcomAA-induced ONP patients were treated with either the surgical clipping or the endovascular embolization method.
- Baseline status of the patients was comparable between the two treatment groups.

Full list of author information is available at the end of the article

• Patients receiving the surgical clipping treatment achieved a significantly higher full recovery rate compared to the endovascular embolization treatment.

• Age might be a prognostic factor for PcomAAinduced ONP full recovery

Background

Posterior communicating artery (PcomA) is part of the circle of Willis that supplies blood to the brain and surrounding tissues, including floor of third ventricle, optic

© The Author(s), 2020 Open Access This article is licensed under a Creative Commons Attribution 4.0 International License. which permits use, sharing, adaptation, distribution and reproduction in any medium or format, as long as you give appropriate credit to the original author(s) and the source, provide a link to the Creative Commons licence, and indicate if changes were made. The images or other third party material in this article are included in the article's Creative Commons licence, unless indicated otherwise in a credit line to the material. If material is not included in the article's Creative Commons licence and your intended use is not permitted by statutory regulation or exceeds the permitted use, you will need to obtain permission directly from the copyright holder. To view a copy of this licence, visit http://creativecommons.org/licenses/by/4.0/. The Creative Commons Public Domain Dedication waiver (http://creativecommons.org/publicdomain/zero/1.0/) applies to the data made available in this article, unless otherwise stated in a credit line to the data.

* Correspondence: qingxifu_lyph@163.com

²Department of Neurology, Linyi People's Hospital, Linyi 276003, Shandong Province, China





Open Access



chiasm and tract, thalamus, hypothalamus, internal capsule and pituitary stalk. It connects the internal carotid artery to the anterior and middle cerebral arteries on the anterior side of the brain and communicates with the posterior cerebral artery on the posterior side. PcomA aneurysm (PcomAA) is the second most common intracranial aneurysm, accounting for approximately 25% of the total cases [1]. One of the most common consequence arisen from PcomAA is oculomotor nerve palsy (ONP) due to the increased compression from the enlarged PcomA [2]. A few mechanisms have been proposed for the PcomAA-induced ONP, including direct mass effect on the oculomotor nerve, pulsating effect from the aneurysm and subarachnoid hemorrhage (SAH)-induced nerve irritation [3, 4]. Ptosis, ophthalmoplegia and diplopia are common symptoms of ONP and treatment is required to prevent aneurysm rupture.

Surgical clipping is a standard treatment option for PcomAA-induced ONP, where a metal clip is placed at the weakened site of the blood vessel via a small incision on the skull [1]. Endovascular embolization has become a popular alternative since its successful application on the International Subarachnoid Aneurysm Trial [5]. A spring-shaped coil made of platinum material is delivered to the aneurysm by a catheter via a groin artery under the guidance of X-ray. Although extensive studies have been carried out to determine which one of the two methods is the better option for ONP treatment [4, 6–11], controversy still exists in the field.

In the present study, we performed a retrospective analysis on surgical clipping or endovascular embolization treated PcomAA patients with ONP to assess the efficacy of the two methods on the functional recovery of PcomA-induced ONP.

Methods

Study design

The study protocol was approved by the local institutional review board of the Linyi People's Hospital. Verbal consent was obtained from all patients for participating the study at the time of diagnosis.

The study was carried out on patients treated between 2015 and 2018 at Linyi People's Hospital. A total of 70 patients with PcomAA-induced ONP were included in the study. Aneurysm treatment followed the standard recommendation from the International Study of Unruptured Intracranial Aneurysms [12]. Each patient was individually evaluated by the neurointerventional physicians and neurosurgeons for risk assessment based on their characteristics. The entire procedure of the two treatment methods was carefully explained to the patients by the doctor. If the patient did not have a preference, they will be randomly assigned to the two groups. Otherwise, their preferred treatment method was used.

Patients with SAH symptom were intravenously administered with nimodipine and tranexamic acid on a daily basis before the treatment after admission.

The inclusion criteria were patients with PcomAAinduced ONP, treated with either the surgical clipping or the endovascular embolization methods. In addition, only patients who had at least one postoperative angiographic image taken and were followed for 12 months were included in this study. On the other hand, patients with diabetic ophthalmoplegia and/or hypertension and patients followed for less than 12 months were excluded from the study.

Basic patient characteristics, such as age, gender and time to treatment were recorded for each individual patient (Tables S1). In addition, ONP and aneurysm-related characteristics, including ONP type, aneurysm diameter, SAH grade, presence of aneurysm rupture were also individually recorded (Table S1). All characteristics were selected based on previously published similar studies [13–16].

Treatment procedures

Surgical clipping was performed according to a previously described pterional approach [17]. Endovascular embolization was performed with coil packing according to previously reported guidance [18].

Patient follow-up

The patients were monitored on a daily basis after the treatment and further followed for a 12-month period after being discharged from the hospital to assess their recovery state. At the end of the 12-month follow-up period, the patient was defined to be fully recovered if all the diagnostic symptoms of ONP was disappeared. If 1 or more symptoms remained, a partial recovery was defined for the patient. We followed the previously published diagnostic criteria for ONP [19], including ipsilateral ptosis, ophthalmoplegia, diplopia, mydriasis and impaired pupillary light reflex. The time to full recovery was recorded on the day of assessment when all symptoms were eliminated. Degree of ONP was evaluated by professional neuro-ophthalmologists, who were blinded for the treatment modality.

Statistical analysis

SPSS software was used for statistical analysis. Unpaired t test and rank sum test were respectively used for parametrically and non-parametically distributed data to compare the variables between the two groups, where p < 0.05 was considered as statistical significance. Multivariate logistic regression analysis was used to examine the pretreatment factors that predict the surgical clipping and endovascular embolization outcome.

Table 1 Comparison of the pretreatment factors between the two groups

Characteristic	SC group (<i>n</i> = 31)	EE group (<i>n</i> = 39)	P value
Sex (male:female)	14:17	21:18	P = 0.4356
Aneurysm diameter (mm)	7.6 ± 2,9	7.9 ± 3,0	P = 0.6891
time period between ONP onset and treatment (day)	28,2 ± 13.0	23.2 ± 14.7	P = 0.1386
ONP type (CO:PO)	23:8	32:7	P = 0.1542
% of SAH	6.5% (2/31)	12.8% (5/39)	
% of aneurysm rupture	9.7% (3/31)	10.1% (4/39)	

CO complete ONP, PO partial ONP, SC surgical clipping, EE endovascular embolization

Results

Patient characteristics before treatment

The 70 patients with PcomAA-induced ONP were selected from a total of 713 intracranial aneurysm cases treated at our hospital. PcomAA was confirmed by the dual usage of computed tomography angiography and digital subtraction angiography. The patients were separated into two groups based on the treatment they received: the surgical clipping group consisted of 31 patients and the endovascular embolization group consisted of 39 patients.

To compare the characteristics of patients between the clipping and embolization groups, we first performed univariate analysis on gender, aneurysm diameter, time to treatment, ONP type, percentage of patients with SAH and percentage of patients with aneurysm rupture. No significant differences were observed in any of these characteristics (Table 1). We further performed multivariate logistic regression analysis on these characteristics and observed the same prediction of outcome (Table 2). Taken together, these results suggest that all the typical patient characteristics between the two treatment groups are comparable prior to the treatment.

Among all the symptoms of ONP, ipsilateral ptosis was the most common one that were observed in 86% (60 out of 70) of the patients. There were 2 and 5 cases of SAH in the surgical clipping and the endovascular embolization groups, respectively (Table S1). Aneurysm rupture was observed in 3 and 4 patients of the two groups, respectively (Table S1).

Patient recovery

A significant difference in the rate of full recovery was observed between the two groups. A 84.0% full recovery rate (26 out of 31) was achieved by patients in the surgical clipping group, whereas patients in the endovascular embolization group only reached a full recovery rate of 64.1% (25 out of 39) (Table 3). Statistical significance (P = 0.0154) was detected for the full recovery rate between the two groups (Table 3). However, no difference was observed for the average time period to full recovery between the two groups, likely due to the relatively large standard deviation values (Table 3).

To seek the potential causes that influence the full recovery rate, we analyzed the distribution of various prognostic factors in the fully and partially recovered patients of the two treatment groups. We found that there was a significant age difference between patients that were fully or partially recovered in both treatment groups, where the partially recovered patients were significantly older than the fully recovered ones (Fig. 1a-b). No differences were observed for other factors, such as length of the pretreatment period and aneurysm diameter (Fig. 1c-f).

In addition, we also checked the remaining ONP symptoms in patients who achieved partial recovery. We found that ipsilateral ptosis was the symptom that had the highest rate of recovery, while the impaired pupillary light reflex symptom had the lowest rate of recovery (Table 4). Other symptoms, such as ophthalmoplegia, diplopia and mydriasis had similar recovery rate (Table 4). In general,

Table 2 Multivariate logistic regression analysis of the pretreatment factors between the two groups

Characteristic	Regression coefficient	Standard error	P-value	OR (95% CI)
Age	-0.036	1.232	0.854	0.758 (0.324–8.546)
Sex (male:female)	-0.215	0.912	0.456	0.832 (0.467–6.435)
Aneurysm diameter (mm)	-0.463	0.253	0.786	0.764 (0.896–6.854)
time period between ONP onset and treatment (day)	-0.089	0.575	0.689	0.908 (1.121–7.549)
ONP type (CO:PO)	-2.432	0.934	0.965	0.674 (0.954–6.794)
% of SAH	-0.768	0.345	0.435	0.865 (1.134–7.658)
% of aneurysm rupture	-0.203	0.635	0.768	0.793 (1.675–8.954)

CO complete ONP, PO partial ONP

Table 3 Comparison of the recovery outcomes between the two groups

	SC group ($n = 31$)	EE group (<i>n</i> = 39)	P value
Recovery status (FR:PR)	26:5	25:14	P = 0.0154
time period to full recovery (day)	118.4 ± 51.8	107.0 ± 54.1	P = 0.3757

FR full recovery, PR partial recovery, SC surgical clipping, EE endovascular embolization

no difference was observed in any of the remaining symptoms between the clipping and embolization groups.

Discussion

Surgical clipping and endovascular embolization are the two most common treatment options for aneurysm-induced ONP. However, a long debate has been going on in the clinical field to determine which method has more advantages. Here, we performed a retrospective study to examine the recovery status of 70 PcomAA-induced ONP patients treated by the two methods. We showed that patients receiving the surgical clipping treatment achieved a significantly higher rate of full recovery than the patients receiving the endovascular embolization treatment, despite of a comparable time period to full recovery. This favors surgical clipping as a preferred method to treat PcomAA-induced ONP. In addition, we found that age of the patient was negatively correlated with the recovery extent. Our observation agrees with some of the previous studies that analyzed the treatment of ONP secondary to PcomAA with the clipping and

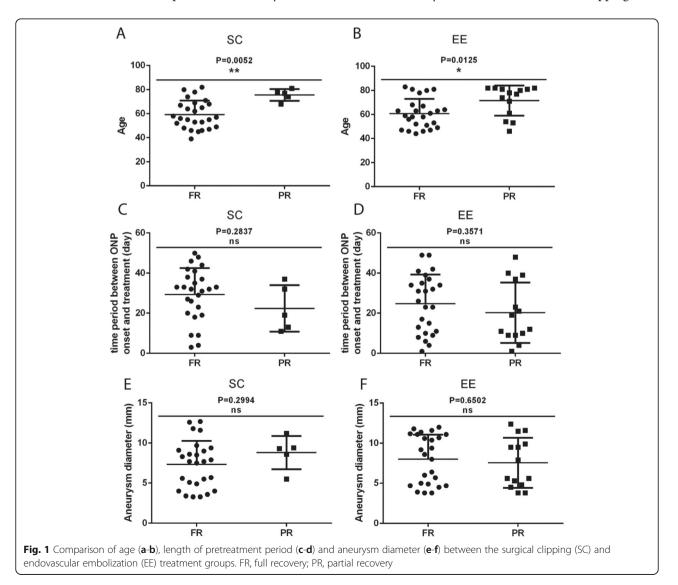

 Table 4 Comparison of the remaining incompletely recovered

 ONP symptoms between the two groups

Incomplete ONP symptoms	SC group (<i>n</i> = 5)	EE group (<i>n</i> = 14)
ipsilateral ptosis	1 (20%)	2 (14.3%)
ophthalmoplegia	3 (60%)	8 (57.1%)
diplopia	2 (40%)	9 (64.3%)
mydriasis	4 (80%)	9 (64.3%)
impaired pupillary light reflex	5 (100%)	11 (78.6%)

SC surgical clipping, EE endovascular embolization

coiling methods [13, 16], although a recently published study revealed no significant difference between the two [14].

In the present study, patients' background characteristics and prognostic factors were comparable between the SC and EE treatment groups. Therefore, a relatively fair comparison was carried out between the two groups. Previous studies have reported that the full recovery rates of ONP after the surgical clipping and endovascular embolization treatments fall between 30 and 86%, and 0 and 100%, respectively [2, 3, 7, 20, 21]. We achieved 84.0 and 64.1% full recovery rate for the two treatments, both of which are within the reported ranges and well above many of the previous reports. Consistent with previous studies [15], all patients diagnosed with partial ONP, except 1 from each treatment group, achieved full recovery. The two partially recovered patients diagnosed with partial ONP were both above the age of 80, which might account for their decreased recovery extent. This is supported by our observation that partially recovered patients were significantly older than the fully recovered ones in both treatment groups.

There are a few limitations with this study. First, we cannot perform a randomized study since we have to follow the patients' final decision on the choice of treatment. In addition, the number of patient with PcomAA-induced ONP is rather limited. Bigger sample size would provide more reliable insights on the outcomes of the two treatments. Moreover, all patients were treated in a single hospital (Linyi People's Hospital), which might generate some potential biases to the analysis. Inclusion of patients from multiple hospitals would cover different treatment environments to minimize the chances of such biases.

Conclusion

In summary, our results indicate that surgical clipping might be a better treatment for PcomAA-induced ONP in term of the recovery extent.

Supplementary information

Supplementary information accompanies this paper at https://doi.org/10. 1186/s12883-020-01847-5.

Additional file 1: Table S1. Characteristics of the 70 participated patients. CO, complete ONP; PO, partial ONP; FR, full recovery; PR, partial recovery; SC, surgical clipping; EE, endovascular embolization.

Abbreviations

ONP: Oculomotor nerve palsy; PcomAA: Posterior communicating artery aneurysm; PcomA: Posterior communicating artery

Acknowledgements

Not applicable.

Authors' contributions

LT collected, analyzed and interpreted the data. QF designed the study and wrote the manuscript. All authors read and approved the final manuscript.

Funding

This study was supported by the Shandong Provincial Natural Science Foundation (ZR2016HL16). The funders had no role in the design of the study and collection, analysis, and interpretation of data and in writing the manuscript.

Availability of data and materials

All data generated or analysed during this study are included in this published article and its supplementary information files.

Ethics approval and consent to participate

The study protocol was approved by the local institutional review boards of the Linyi People's Hospital. Verbal consent for participating the study was obtained from each patient at the time of diagnosis. The purpose and design of the study was carefully explained to all individual participants accompanied by their close relatives before verbal consent was obtained according to the guidance provided by the ethical committee. Verbal consent was selected due to the limited writing ability of some participants. This procedure has been approved by the ethical committee.

Consent for publication

Not applicable.

Competing interests

The authors declare that they have no competing interests.

Author details

¹Department of Neurosurgery, Linyi People's Hospital, Linyi 276003, Shandong Province, China. ²Department of Neurology, Linyi People's Hospital, Linyi 276003, Shandong Province, China.

Received: 2 April 2020 Accepted: 28 June 2020 Published online: 18 September 2020

References

- Golshani K, Ferrell A, Zomorodi A, Smith TP, Britz GW. A review of the management of posterior communicating artery aneurysms in the modern era. Surg Neurol Int. 2010;1:88.
- Kassis SZ, Jouanneau E, Tahon FB, Salkine F, Perrin G, Turjman F. Recovery of third nerve palsy after endovascular treatment of posterior communicating artery aneurysms. World Neurosurg. 2010;73(1):11–6 discussion e2.
- Giombini S, Ferraresi S, Pluchino F. Reversal of oculomotor disorders after intracranial aneurysm surgery. Acta Neurochir. 1991;112(1–2):19–24.
- Nam KH, Choi CH, Lee JI, Ko JG, Lee TH, Lee SW. Unruptured intracranial aneurysms with Oculomotor nerve palsy : clinical outcome between surgical clipping and coil embolization. J Korean Neurosurg Soc. 2010;48(2): 109–14.
- Molyneux AJKR, Birks J, Ramzi N, Yarnold J, Sneade M, Rischmiller J. ISAT Collaborators. Risk of recurrent subarachnoid haemorrhage, death, or dependence and standardised mortality ratios after clipping or coiling of an

intracranial aneurysm in the International Subarachnoid Aneurysm Trial (ISAT): long-term follow-up. Lancet Neurol. 2009;8:427–33.

- Ahn JY, Han IB, Yoon PH, Kim SH, Kim NK, Kim S, et al. Clipping vs coiling of posterior communicating artery aneurysms with third nerve palsy. Neurology. 2006;66(1):121–3.
- Brigui M, Chauvet D, Clarencon F, Degos V, Sourour NA, Nouet A, et al. Recovery from oculomotor nerve palsy due to posterior communicating artery aneurysms: results after clipping versus coiling in a single-center series. Acta Neurochir. 2014;156(5):879–84.
- Chen PR, Amin-Hanjani S, Albuquerque FC, McDougall C, Zabramski JM, Spetzler RF. Outcome of oculomotor nerve palsy from posterior communicating artery aneurysms: comparison of clipping and coiling. Neurosurgery. 2006;58(6):1040–6 discussion –6.
- Guresir E, Schuss P, Setzer M, Platz J, Seifert V, Vatter H. Posterior communicating artery aneurysm-related oculomotor nerve palsy: influence of surgical and endovascular treatment on recovery: single-center series and systematic review. Neurosurgery. 2011;68(6):1527–33 discussion 33-4.
- Khan SA, Agrawal A, Hailey CE, Smith TP, Gokhale S, Alexander MJ, et al. Effect of surgical clipping versus endovascular coiling on recovery from oculomotor nerve palsy in patients with posterior communicating artery aneurysms: a retrospective comparative study and meta-analysis. Asian J Neurosurg. 2013;8(3):117–24.
- Mino M, Yoshida M, Morita T, Tominaga T. Outcomes of Oculomotor nerve palsy caused by internal carotid artery aneurysm: comparison between microsurgical clipping and endovascular coiling. Neurol Med Chir (Tokyo). 2015;55(12):885–90.
- Wiebers DO, Whisnant JP, Huston J 3rd, Meissner I, Brown RD Jr, Piepgras DG, et al. Unruptured intracranial aneurysms: natural history, clinical outcome, and risks of surgical and endovascular treatment. Lancet. 2003; 362(9378):103–10.
- McCracken DJ, Lovasik BP, McCracken CE, Caplan JM, Turan N, Nogueira RG, et al. Resolution of Oculomotor nerve palsy secondary to posterior communicating artery aneurysms: comparison of clipping and coiling. Neurosurgery. 2015;77(6):931–9 discussion 9.
- Signorelli F, Pop R, Ganau M, Cebula H, Scibilia A, Gallinaro P, et al. Endovascular versus surgical treatment for improvement of oculomotor nerve palsy caused by unruptured posterior communicating artery aneurysms. J Neurointerv Surg. 2020;12(10):964–7.
- Tan H, Huang G, Zhang T, Liu J, Li Z, Wang Z. A retrospective comparison of the influence of surgical clipping and endovascular embolization on recovery of oculomotor nerve palsy in patients with posterior communicating artery aneurysms. Neurosurgery. 2015;76(6):687–94 discussion 94.
- Zheng F, Dong Y, Xia P, Mpotsaris A, Stavrinou P, Brinker G, et al. Is clipping better than coiling in the treatment of patients with oculomotor nerve palsies induced by posterior communicating artery aneurysms? A systematic review and meta-analysis. Clin Neurol Neurosurg. 2017;153:20–6.
- Yasargil MGAJ, Laciga R, Jain KK, Hodosh RM, Smith RD. Microsurgical pterional approach to aneurysms of the basilar bifurcation. Surg Neurol. 1976;6(2):83–91.
- Byrne JV, Molyneux AJ, Brennan RP, Renowden SA. Embolisation of recently ruptured intracranial aneurysms. J Neurol Neurosurg Psychiatry. 1995;59(6): 616–20.
- Yanovitch T, Buckley E. Diagnosis and management of third nerve palsy. Curr Opin Ophthalmol. 2007;18(5):373–8.
- Birchall D, Khangure MS, McAuliffe W. Resolution of third nerve paresis after endovascular management of aneurysms of the posterior communicating artery. AJNR Am J Neuroradiol. 1999;20(3):411–3.
- Stiebel-Kalish H, Maimon S, Amsalem J, Erlich R, Kalish Y, Rappaport HZ. Evolution of oculomotor nerve paresis after endovascular coiling of posterior communicating artery aneurysms: a neuro-ophthalmological perspective. Neurosurgery. 2003;53(6):1268–73 discussion 73-4.

Publisher's Note

Springer Nature remains neutral with regard to jurisdictional claims in published maps and institutional affiliations.

Ready to submit your research? Choose BMC and benefit from:

- fast, convenient online submission
- thorough peer review by experienced researchers in your field
- rapid publication on acceptance
- support for research data, including large and complex data types
- gold Open Access which fosters wider collaboration and increased citations
- maximum visibility for your research: over 100M website views per year

At BMC, research is always in progress.

Learn more biomedcentral.com/submissions

