

Almost Complete Response with a Single Administration ²²⁵Ac-DOTATATE in a Patient with a Metastatic Neuroendocrine Tumor of Unknown Primary

Primeri Bilinmeyen Metastatik Nöroendokrin Tümörlü Hastaya Tek Doz ²²⁵Ac-DOTATATE Uygulaması Sonrası Tam/Tama Yakın Yanıt

Abstract

Neuroendocrine tumors (NETs) are being seen increasingly frequently, and the only known curative treatment method is surgical resection. Peptide receptor radionuclide therapy (PRRT) is a treatment option that the most contributes to progression-free survival and overall survival in metastatic cases.β-emitting radionuclides are traditionally used for PRRT. Nowadays, alpha particle-emitting radionuclides are being developed, with advantages in terms of very high energy and a short path length, which should theoretically show higher efficacy. In this case; in a patient with NET diagnosis who had multiple (>50) lesions in the abdomen, almost all the lesions disappeared with a single dose application. This paper aims to present a case in which we observed the efficacy of ²²⁵Ac-DOTATATE treatment, which is an alpha treatment.

Keywords: 225 Ac targeted alpha therapy, neuroendocrine tumors, peptide receptor radionuclide therapy

Öz

Nöroendokrin tümörler (NET) son yıllarda giderek artan hızda ortaya çıkmakta olup bilinen tek küratif tedavi yöntemi cerrahi rezeksiyondur. Peptid reseptör radyonüklid tedavisi (PRRT) ise metastatik olgularda progresyonsuz sağkalımı ve genel sağkalıma en çok katkı sağlayan bir tedavi seçeneğidir. Ancak PRRT'de en sık tercih edilen ¹⁷⁷Lu radyonükliti bir beta partikül yayıcısıdır. Son zamanlarda radyobiyolojik özellikleri daha güçlü olan, yüksek enerjili ve kısa menzil avantajı sunan 225Ac gibi alfa ışını yayan radyonüklidler ile PRRT'nin yapılması gündeme gelmiştir. Bu olguda; batın içerisinde çok sayıda (>50) lezyonları olan NET tanılı hastada tek doz uygulamayla lezyonların neredeyse tamamı tedavi sonrasında saptanmamıştır. Bu yazının amacı bir alfa tedavi olan ²²⁵Ac-DOTATATE tedavisinin etkinliğini gözlediğimiz olguyu sunmaktır.

Anahtar kelimeler: ²²⁵Ac hedeflendirilmiş alfa tedavisi, nöroendokrin tümörler, peptid reseptör radyonüklid tedavisi

Address for Correspondence: Levent Kabasakal Prof. MD, İstanbul University-Cerrahpaşa, Cerrahpaşa Faculty of Medicine, Department of Nuclear Medicine, İstanbul, Turkey

Phone: +90 532 366 79 08 E-mail: lkabasakal@tsnn.org ORCID ID: orcid.org/0000-0002-4050-1972
Received: 30.07.2021 Accepted: 07.01.2022

©Copyright 2022 by Turkish Society of Nuclear Medicine Molecular Imaging and Radionuclide Therapy published by Galenos Yayınevi.

Yeditepe University Faculty of Medicine, Department of Nuclear Medicine, İstanbul, Turkey

²İstanbul University Faculty of Pharmacy, Department of Pharmaceutical Technology, İstanbul, Turkey

³Yeditepe University Faculty of Medicine, Department of Medical Oncology, İstanbul, Turkey

⁴İstanbul University-Cerrahpaşa, Cerrahpaşa Faculty of Medicine, Department of Nuclear Medicine, İstanbul, Turkey

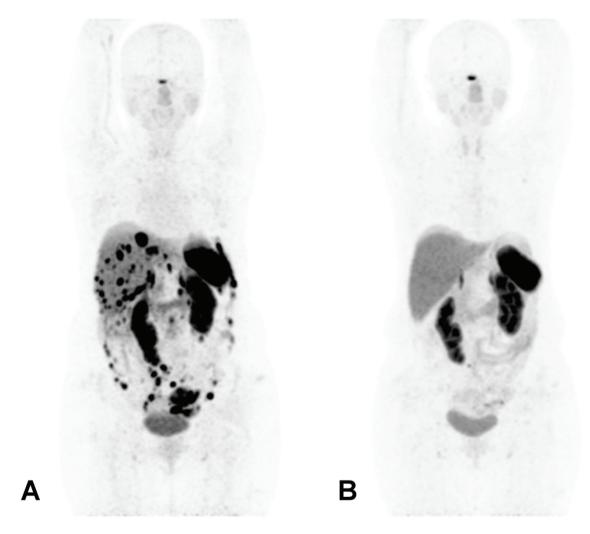

Figure 1. A 46-year-old woman was admitted to an oncology clinic with epigastric pain and weakness five years ago. Magnetic resonance imaging showed a retroperitoneal mass lesion along with peritoneal carcinomatosis. Resection of the retroperitoneal tumor revealed a metastatic neuroendocrine tumor of an unknown primary site (WHO grade 2). After carboplatin and etoposide treatment, thermal ablation and hyperthermic intraperitoneal chemotherapy, which to control the disease for 4 years, the recurrence was observed based on up-to-date [68Ga]Ga-DOTATATE PET/CT scan examination (somatostatin receptor positive more than 50 lesions in abdomen, liver and peritoneal space). For this purpose, the patient was referred to our department for ¹⁷⁷Lu DOTATATE treatment. After several investigations with consideration the specific conditions of the patient, a single administration of 10 MBq [²²⁵Ac-DOTATATE was administered to the patient as treatment. The radiopharmaceutical was injected slowly for 5 minutes. To lower radiation-absorbed doses of the kidney, an amino acid solution started 30-60 minutes before treatment and maintained for 4 hours according to the recommendations of current peptide receptor radionuclide therapy (PRRT) guidelines. The patient had a slow onset of abdominal pain which was resolved after corticosteroid treatment. The results of the post therapy [68Ga]Ga-DOTATATE positron emission tomography/computed tomography scan, which was performed 3 months after the therapy, showed almost complete response. All lesions in the abdomen with the exception of 5 mm lymph node in the paraaortic area disappeared.

Among the various therapeutic options, PPRT such as radioactive labeling DOTATATE conjugate molecule is highly effective and a well-tolerated therapy, improving progression-free survival and probably overall survival (1). Despite the multiple treatment options in NET, a considerable number of patients are found to be non-responders to the available therapy options. In this group, the use of high linear energy transfer (LET) alpha-emitting radioisotopes such as ²²⁵Ac and ²¹³Bi instead of low LET beta-emitting radioisotopes like 90Y and 177Lu is a promising option (2,3,4). Although there are not enough studies on this topic in the literature, limited studies have shown that ²²⁵Ac-DOTATATE is a promising treatment option, which adds a new dimension in patients especially who are refractory to ¹⁷⁷Lu-DOTATATE (5). Our case was the first case who received actinium in the first step and almost complete response at a single dosage in the PubMed.

Ethics

Informed Consent: Obtained from the patient. **Peer-review:** Externally and internally peer-reviewed.

Authorship Contributions

Surgical and Medical Practices: L.K., N.A.S., E.D., Concept: L.K., Design: N.A.S., E.D., Data Collection or Processing: E.D., T.T., M.O., S.E., Analysis or Interpretation: T.T., M.O., Literature Search: T.T., M.O., Writing: L.K., N.A.S., E.D., T.T., M.O.

Conflict of Interest: No conflict of interest was declared by the authors.

Financial Disclosure: The authors declared that this study received no financial support.

References

 Bodei L, Kidd M, Paganelli G, Grana CM, Drozdov I, Cremonesi M, Lepensky C, Kwekkeboom DJ, Baum RP, Krenning EP, Modlin IM. Longterm tolerability of PRRT in 807 patients with neuroendocrine tumours: the value and limitations of clinical factors. Eur J Nucl Med Mol Imaging 2015;42:5-19.

- Navalkissoor S, Grossman A. Targeted alpha particle therapy for neuroendocrine tumours: the next generation of peptide receptor radionuclide therapy. Neuroendocrinology 2019;108:256-264.
- 3. Nayak TK, Norenberg JP, Anderson TL, Prossnitz ER, Stabin MG, Atcher RW. Somatostatin-receptor-targeted alpha-emitting 213Bi is therapeutically more effective than beta(-)-emitting 177Lu in human pancreatic adenocarcin
- Ocak M, Toklu T, Demirci E, Selçuk N, Kabasakal L. Post-therapy imaging of 225Ac-DOTATATE treatment in a patient with recurrent neuroendocrine tumor. Eur J Nucl Med Mol Imaging 2020;47:2711-2712.
- Ballal S, Yadav MP, Bal C, Sahoo RK, Tripathi M. Broadening horizons with 225Ac-DOTATATE targeted alpha therapy for gastroenteropancreatic neuroendocrine tumour patients stable or refractory to 177Lu-DOTATATE PRRT: first clinical experience on the efficacy and safety. Eur J Nucl Med Mol Imaging 2020;47:934-946.