

A Study of Clinical, Dermoscopic and Histopathological Correlation in Follicular Keratotic Diseases: Preliminary Observations in 30 Cases

Abstract

Context: Follicular keratotic disorder is an abnormal keratinization affecting the follicular orifices and clinically characterized by hyperkeratotic follicular papules affecting various sites. Dermoscopy is a non-invasive diagnostic tool and differentiates closely resembling diseases as well as possibly prevents need for an invasive biopsy. **Aim:** This study was aimed to find the correlation between clinical, dermoscopic and histopathological findings in follicular keratotic diseases and to establish the dermoscopic criteria in the diagnosis of primary follicular keratotic diseases. **Materials and Methods:** This was a hospital-based prospective cross-sectional study of 30 consecutive patients clinically diagnosed with follicular keratotic diseases, irrespective of age and duration of the disease. **Results:** The study consisted of 30 patients with a mean age of 19.57 ± 9.69 years. The most common primary follicular keratotic disease observed was phrynoderma and secondary follicular keratotic disease was follicular lichen planus (lichen planopilaris). The predominant dermoscopic finding among all the follicular keratotic diseases was perifollicular scaling 29 (96.7%) followed by keratotic plug 28 (93.3%). The most common histopathological feature was dilated follicular infundibulum 22 (73.3%) followed by follicular plug 15 (50%) and dermal perivascular infiltration 22 (73.3%). The clinical and dermoscopic features showed a significant statistical association with the histopathological findings. **Conclusion:** Dermoscopy is a simple, non-invasive diagnostic tool that helps in differentiating and diagnosing the closely resembling follicular keratotic diseases.

Keywords: Dermoscopy, follicular keratotic diseases, histopathology

Introduction

Follicular keratotic disease is an abnormal keratinization affecting the follicular orifices. It clinically presents as hyperkeratotic papules with prominent keratin plug affecting various sites and histologically characterized by orthokeratosis of follicular ostium and infundibulum. Follicular keratotic diseases can be grouped as (a) primary follicular keratotic diseases – phrynoderma, keratosis pilaris, lichen spinulosus and pityriasis rubra pilaris and (b) follicular variants of psoriasis, lichen planus, eczema, etc.^[1,2]

This study was carried out to find the correlation between clinical, histopathological and dermoscopic findings in follicular keratotic diseases and propose diagnostic dermoscopic criteria. Formulating objective and reproducible dermoscopic criteria would assert the clinical diagnosis and differentiate closely

resembling diseases and possibly prevent the need for an invasive biopsy.

Materials and Methods

The study was a hospital-based cross-sectional study of 30 patients clinically diagnosed with follicular keratotic diseases, irrespective of age, sex or duration of the disease. Patients with ongoing or having received treatment in the past 4 weeks were not included. Informed consent was obtained from all the participating subjects. Institutional ethical committee clearance was obtained for the study.

Biodata of the patients, relevant history, clinical and dermoscopic examination findings were recorded. The skin lesions were evaluated using DermLite™ DL3 (3Gen Inc., San Juan Capistrano, CA, USA) under polarized mode. Skin biopsy for histopathological examination

Meghana Gangadhar, Keshavmurthy A. Adya, Arun C. Inamadar

Department of Dermatology, Venereology and Leprosy, Shri B. M. Patil Medical College, Hospital and Research Center, BLDE (Deemed to be University), Vijayapur, Karnataka, India

Address for correspondence:

Dr. Arun C. Inamadar, Professor and Head, Department of Dermatology, Venereology and Leprosy, SBMP Medical College, Hospital and Research Center, BLDE (Deemed to be University), Vijayapur - 586 103, Karnataka, India.
E-mail: aruninamadar@gmail.com

Access this article online

Website: www.idoj.in

DOI: 10.4103/idoj.IDOJ_96_21

Quick Response Code:



This is an open access journal, and articles are distributed under the terms of the Creative Commons Attribution-NonCommercial-ShareAlike 4.0 License, which allows others to remix, tweak, and build upon the work non-commercially, as long as appropriate credit is given and the new creations are licensed under the identical terms.

For reprints contact: WKHLRPMedknow_reprints@wolterskluwer.com

How to cite this article: Gangadhar M, Adya KA, Inamadar AC. A study of clinical, dermoscopic and histopathological correlation in follicular keratotic diseases: Preliminary observations in 30 cases. Indian Dermatol Online J 2021;12:731-40.

Received: 10-Feb-2021. **Revised:** 11-Mar-2021.

Accepted: 15-Apr-2021. **Published:** 02-Aug-2021.

was performed. Dermoscopic and histopathological features of individual follicular keratotic disorders were studied. The data obtained were subjected to statistical analysis using the SPSS software version 23 (IBM Statistics, Chicago, USA). Results were presented as mean \pm SD, counts and percentages. Categorical variables were compared using Chi-square test while the quantitative variables were compared using independent t test. For all the tests, significance was achieved at $P < 0.05$. All statistical tests performed were two tailed.

Results

Among the 30 patients clinically diagnosed with follicular keratotic diseases, primary follicular keratotic diseases were observed in 22 (73.3%) and secondary follicular keratotic diseases in 8 (26.7%). All the patients had follicular keratotic papules distributed in a discrete [26 (86.7%)], or grouped manner [4 (13.3%)]. Majority had the lesions confined to upper extremities and trunk.

Dermoscopy and histopathological findings

The predominant dermoscopic finding observed was perifollicular scaling in 29 (96.7%) patients followed by keratotic plug in 28 (93.3%), and majority of the patients showed white scales 29 (96.7%). The dermoscopic findings of individual follicular keratotic diseases observed were perifollicular white halo, interfollicular hyperpigmentation with prominent skin markings in phrynoderma; perifollicular erythema, coiled and twisted hair in keratosis pilaris; perifollicular erythema with irregularly arranged red dots in pityriasis rubra pilaris; perifollicular white areas with normal interfollicular area in lichen spinulosus; perifollicular erythema and white halo, interfollicular area blue-gray dots, white dots and reduced follicular ostia in follicular lichen planus; regular arrangement of follicular red dots in follicular psoriasis; and interfollicular hyperpigmentation with prominent skin markings and irregularly arranged red dots were observed in one case of follicular eczema [Table 1].

The predominant histopathological findings observed among all the patients were dilated hair follicle [22 (73.3%)], follicular plugs [15 (50%)], keratin [9 (30%)], and perivascular [22 (73.3%)] and perifollicular [17 (56.7%)] lymphocytic infiltration. Additionally, follicular lichen planus showed basal cell vacuolization and pigment incontinence. Elongated, club-shaped rete ridges and dilated capillaries were seen in one patient each of follicular psoriasis. Perifollicular spongiosis, perifollicular orthokeratosis and dilated capillaries were seen in follicular eczema [Table 2]. The dermoscopic-histologic correlation observed has been outlined in Table 3.

Regarding the dermoscopic-histopathologic correlation [Table 3], follicular features like keratotic plugs observed on dermoscopy correspond to keratin-filled follicular

infundibula in histology; perifollicular features like erythema and white halo correspond to dilated perifollicular dilated dermal vessels and fibrosis, respectively. The perifollicular pigmentation with prominent skin markings seen in phrynoderma correspond to the hyperkeratosis and acanthosis of the interfollicular epidermis, and the interfollicular red dots and blue-gray dots correspond to the dilated dermal vessels and pigment incontinence.

Discussion

Follicular keratotic disease is an abnormal keratinization affecting the follicular orifices, clinically presenting as hyperkeratotic papules with prominent keratin plug affecting various sites of the body and histologically characterized by orthokeratosis of follicular ostium and infundibulum.^[1,2] Dermoscopy is a non-invasive imaging technique that serves as a useful rapid diagnostic tool.^[3] The use of dermoscopy to assert the clinical diagnosis and differentiate closely resembling follicular keratotic diseases is the highlight of this study.

In this cross-sectional study, we report findings in 30 patients with follicular keratotic diseases. Among 30 patients, 14 (46.7%) were males and 16 (53.3%) were females (F:M ratio 1.14:1). The age of patients ranged from 4 years to 40 years with a mean age of 19.57 ± 9.69 years. Adolescents in the age group of 10-19 years constituted the majority of study population with a maximum of 12 (40%) patients followed by adult population 8 (26.7%) in the age group 20-29 years.

Dermoscopy and histopathology findings in primary follicular keratotic diseases

Phrynoderma

Phrynoderma is a type of follicular keratosis that occurs due to multiple nutritional deficiencies such as vitamin A, vitamin B-complex, vitamin E and essential fatty acid deficiency and protein-calorie malnutrition. It is clinically characterized by follicular papules with keratotic plug predominantly distributed over extensor aspects of elbows, knees, gluteal area, extensor arms and forearms, thighs and back [Figure 1a].^[4]

Among the 7 (23.3%) cases of phrynoderma, dermoscopy revealed perifollicular white halo in 5 (71.42%), and interfollicular hyperpigmentation with prominent skin markings in 4 (57.14%) patients each. Also, coiled hair were seen in 3 (42.86%) patients followed by twisted hair in one (14.28%) patient [Figure 1b]. The dermoscopic features of phrynoderma have not been reported in the literature thus far. The predominant histopathological findings were epidermal hyperkeratosis, dilated hair follicles, follicular plug and keratin, and periadnexal, perivascular and perifollicular lymphocytic infiltration. These observations were similar to those made in a study by Raghunatha *et al.*^[4] The dermoscopic-histopathologic correlation is depicted in Figure 2a and b.

Table 1: Dermoscopic findings of follicular keratotic diseases

Dermoscopic findings	Phrynoderma (n=7) n (%)	Keratosis pilaris (n=6) n (%)	PRP (n=5) n (%)	Lichen spinulosus (n=4) n (%)	Follicular LP (n=5) n (%)	Follicular psoriasis (n=2) n (%)	Follicular eczema (n=1) n (%)	P
Follicular & perifollicular features								
Perifollicular scaling	7 (100%)	5 (83.3%)	5 (100%)	4 (100%)	5 (100%)	2 (100%)	1 (100%)	0.658
Keratotic plug	7 (100%)	6 (100%)	4 (80%)	3 (75%)	5 (100%)	2 (100%)	1 (100%)	0.535
Perifollicular erythema	1 (14.28)	5 (83.3%)	3 (60%)	0 (0.0)	3 (60%)	0 (0.0)	0 (0.0)	0.0437*
Perifollicular fibrosis	5 (71.48%)	0 (0.0)	0 (0.0)	2 (50%)	3 (60%)	0 (0.0)	0 (0.0)	0.036*
Perifollicular White areas	0 (0.0)	0 (0.0)	0 (0.0)	3 (75%)	0 (0.0)	0 (0.0)	0 (0.0)	<0.001*
Interfollicular area								
Normal	2 (28.57%)	3 (50%)	2 (40%)	4 (100%)	1 (20%)	2 (100%)	0 (0.0)	0.117
Hyperpigmentation	4 (57.14%)	3 (50%)	1 (20%)	0 (0.0)	4 (80%)	0 (0.0)	1 (100%)	0.109
Erythema	0 (0.0)	1 (16.7%)	0 (0.0)	0 (0.0)	0 (0.0)	0 (0.0)	0 (0.0)	0.658
Prominent skin markings	4 (57.14%)	0 (0.0)	1 (20%)	0 (0.0)	0 (0.0)	0 (0.0)	1 (100%)	0.026*
White area	0 (0.0)	0 (0.0)	1 (20%)	0 (0.0)	0 (0.0)	0 (0.0)	0 (0.0)	0.522
Blue-gray dots	0 (0.0)	0 (0.0)	0 (0.0)	0 (0.0)	5 (100%)	0 (0.0)	0 (0.0)	<0.001*
White dots	0 (0.0)	0 (0.0)	0 (0.0)	0 (0.0)	5 (100%)	0 (0.0)	0 (0.0)	<0.001*
Reduced follicular ostia	0 (0.0)	0 (0.0)	0 (0.0)	0 (0.0)	5 (100%)	0 (0.0)	0 (0.0)	<0.001*
Color of scales								
White	7 (100%)	5 (83.3%)	5 (100%)	4 (100%)	5 (100%)	2 (100%)	1 (100%)	0.658
Type of hair								
Coiled	3 (42.86%)	6 (100%)	0 (0.0)	0 (0.0)	0 (0.0)	0 (0.0)	0 (0.0)	0.001*
Twisted	1 (14.28%)	4 (66.7%)	0 (0.0)	0 (0.0)	0 (0.0)	2 (100%)	0 (0.0)	0.007*
Type of vessel								
Red dots	0 (0.0)	0 (0.0)	3 (60%)	0 (0.0)	0 (0.0)	2 (100%)	1 (100%)	0.001*
Total	7 (100%)	6 (100%)	5 (100%)	4 (100%)	5 (100%)	2 (100%)	1 (100%)	

Keratosis pilaris

Keratosis pilaris is characterized by keratin plugs in the follicular orifices with or without perifollicular erythema.^[5] It is characterized by minute, gooseflesh-like, horny plugs at the follicular orifices distributed predominantly on the posterolateral aspect of the thighs, upper arms, gluteal area and legs [Figure 3a].^[6]

The predominant dermoscopic findings observed among the six cases were perifollicular erythema, interfollicular hyperpigmentation and coiled and twisted hair [Figure 3b]. Our observations were in concurrence with the study by Thomas *et al.*^[5] and Sonthalia *et al.*^[7] wherein they observed perifollicular erythema, perifollicular scaling and coiled and twisted hair. Histopathology in our study revealed epidermal orthokeratosis, dilated hair follicles, follicular plug, keratin, perifollicular parakeratosis and orthokeratosis, and perivascular and periadnexal lymphocytic infiltrate as predominant findings. These features were in line with those observed by Sonthalia *et al.*^[7] The dermoscopic-histopathologic correlation is depicted in Figure 4a and b.

Pityriasis rubra pilaris

Pityriasis rubra pilaris (PRP) is a rare chronic disorder of keratinization characterized by keratotic follicular papules,

palmoplantar keratoderma and reddish orange scaly plaques that coalesce to form widespread lesions with islands of normal skin (nappes claires).^[8]

In this present study, follicular plugging was the most frequent observation on dermoscopy followed by perifollicular erythema. Interfollicular hyperpigmentation and lichenification were observed in one patient each. Red dots arranged in irregular pattern were seen in 3 (60%) patients [Table 1]. A similar dermoscopic pattern was observed by Moretta *et al.*,^[9] Kumar *et al.*^[10] and Nair *et al.*^[11]

The predominant histopathological findings were epidermal parakeratosis, hyperkeratosis, orthokeratosis and acanthosis. Spongiosis and broad and shortened rete ridges were observed in 3 (60%) patients each. This was in line with the observations made by Sehgal *et al.*^[12] and Nair *et al.*^[11]

Lichen spinulosus

Lichen spinulosus (LS) is a disorder of keratinization of hair follicles usually seen in association with atopy, infections, id reaction to fungal infection or drug reactions. It is characterized by the development of grouped, asymptomatic minute, flesh colored, follicular horny papules, with central spinous process distributed

Table 2: Histopathological findings of follicular keratotic diseases

Histopathological findings	Phrynoderma (n=7) n (%)	Keratosis pilaris (n=6) n (%)	PRP (n=5) n (%)	Lichen spinulosus (n=4) n (%)	Follicular LP (n=5) n (%)	Follicular psoriasis (n=2) n (%)	Follicular eczema (n=1) n (%)	P
Epidermal changes								
Hyperkeratosis	4 (57.14%)	0 (0.0)	1 (20%)	0 (0.0)	1 (20%)	2 (100%)	1 (100%)	0.0273*
Parakeratosis	1 (14.28%)	0 (0.0)	4 (80%)	0 (0.0)	0 (0.0)	1 (50%)	0 (0.0)	0.001*
Orthokeratosis	0 (0.0)	1 (16.67%)	1 (20%)	1 (25%)	0 (0.0)	0 (0.0)	0 (0.0)	0.7415
Acanthosis	2 (28.7%)	0 (0.0)	1 (20%)	0 (0.0)	0 (0.0)	0 (0.0)	0 (0.0)	0.5137
Spongiosis	1 (14.28%)	0 (0.0)	3 (60%)	0 (0.0)	0 (0.0)	0 (0.0)	0 (0.0)	0.0477*
Basal layer	0 (0.0)	0 (0.0)	0 (0.0)	0 (0.0)	2 (40%)	0 (0.0)	0 (0.0)	0.097
a) Vacuolization								
b) Pigment incontinence	0 (0.0)	0 (0.0)	0 (0.0)	0 (0.0)	5 (100%)	0 (0.0)	0 (0.0)	<0.001*
Reteridges	0 (0.0)	0 (0.0)	3 (60%)	0 (0.0)	0 (0.0)	1 (50%)	0 (0.0)	0.018*
Epidermal thinning	1 (14.28%)	2 (33.3%)	0 (0.0)	0 (0.0)	0 (0.0)	1 (50%)	0 (0.0)	0.374
Dermal changes								
a) Hair changes	6 (85.71%)	6 (100%)	1 (20%)	3 (75%)	5 (100%)	1 (50%)	1 (100%)	0.0326*
Dilated hair follicle								
Keratin	4 (57.14%)	2 (33.3%)	0 (0.0)	0 (0.0)	2 (40%)	0 (0.0)	1 (100%)	0.041*
Follicular plug	4 (57.14%)	4 (66.67%)	1 (20%)	1 (25.0)	4 (80%)	0 (0.0)	1 (100%)	0.163
Perifollicular parakeratosis	0 (0.0)	1 (16.67%)	0 (0.0)	0 (0.0)	0 (0.0)	0 (0.0)	0 (0.0)	0.658
Perifollicular orthokeratosis	0 (0.0)	1 (16.67%)	0 (0.0)	0 (0.0)	0 (0.0)	0 (0.0)	1 (100%)	0.0108*
Perifollicular spongiosis	0 (0.0)	0 (0.0)	0 (0.0)	0 (0.0)	0 (0.0)	0 (0.0)	1 (100%)	<0.001*
b) Blood vessels								
c) Sebaceous glands	0 (0.0)	0 (0.0)	2 (40%)	0 (0.0)	0 (0.0)	1 (50%)	0 (0.0)	0.085
d) Inflammation	0 (0.0)	1 (16.67%)	0 (0.0)	0 (0.0)	0 (0.0)	0 (0.0)	0 (0.0)	0.658
Lymphocytic infiltration								
i) perifollicular	3 (42.86%)	3 (50%)	2 (40%)	3 (75%)	4 (80%)	1 (50%)	1 (100%)	0.721
ii) perivascular	4 (57.14%)	5 (83.33%)	4 (80%)	4 (100%)	2 (40%)	2 (100%)	1 (100%)	0.418
Lymphohistiocytic	5 (71.42%)	2 (33.33%)	2 (40%)	2 (50.0%)	3 (60%)	0 (0.0)	1 (100%)	0.499
Infiltration								
i) perifollicular	1 (14.28)	1 (16.67%)	0 (0.0)	0 (0.0)	1 (20%)	0 (0.0)	0 (0.0)	0.207
ii) perivascular	1 (14.28)	1 (16.67%)	0 (0.0)	0 (0.0)	0 (0.0)	0 (0.0)	0 (0.0)	0.082
e) Fibrosis	0 (0.0)	1 (16.67%)	0 (0.0)	0 (0.0)	0 (0.0)	0 (0.0)	0 (0.0)	0.6580



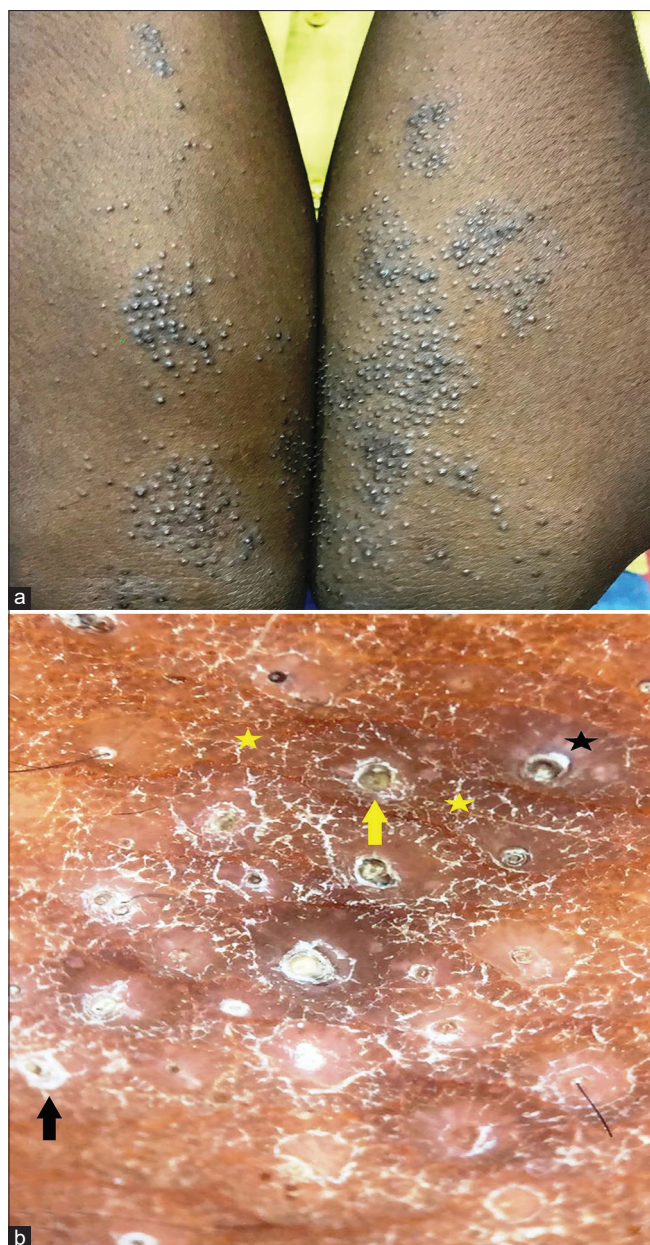

Figure 1: Phrynoderma: discrete and confluent, skin colored and hyperpigmented follicular papules with central keratinous plug over elbows and forearms [a]. Dermoscopy shows perifollicular scaling (black arrow), keratin plug (yellow arrow), perifollicular gray-white halo indicative of fibrosis (black star), and hyperpigmentation with prominent skin markings of the interfollicular area (yellow stars) [b]. [Dermoscopy, polarized non-contact, x10]

symmetrically on the trunk, limbs and buttocks with sparing of face, hands and feet [Figure 5a].^[13]

Dermoscopy showed perifollicular scaling and normal interfollicular area in all the patients. Keratotic plug and perifollicular white areas were the other findings [Figure 5b]. The dermoscopic features of LS have not been reported in the literature as yet.

Histopathology showed no significant changes in the epidermis. The dermis showed dilated

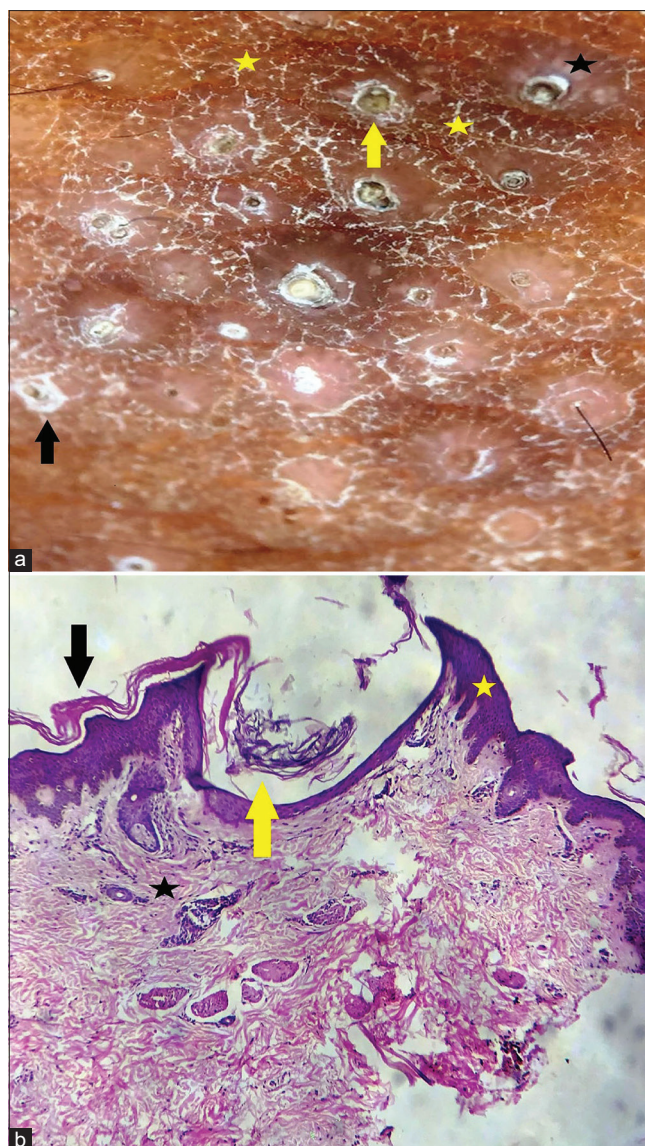

Figure 2: Dermoscopic-histopathologic correlation in phrynoderma [a and b]: The follicular plugging on dermoscopy corresponds to the dilated follicular infundibulum filled with keratin debris (yellow arrow), perifollicular scaling to the hyperkeratosis of stratum corneum (black arrow), perifollicular white halo to the dermal fibroplasias around the follicles (black star) and the interfollicular hyperpigmentation with prominent skin markings to the acanthosis, papillomatosis and elongation of rete ridges of the epidermis (yellow star). [Dermoscopy, polarized non-contact, x10; H and E, x10]

follicular infundibulum, follicular plug, perivascular, perifollicular and periadnexal lymphocytic infiltration. This was in accordance with the findings of Kim *et al.*^[13] The dermoscopic-histologic correlation is described in Figure 6a and b.

Secondary follicular keratotic diseases

Follicular lichen planus (lichen planopilaris)

Lichen planopilaris is the most common form of follicular LP and is characterized by inflammation of the upper portion of the hair follicle that results in follicular scarring

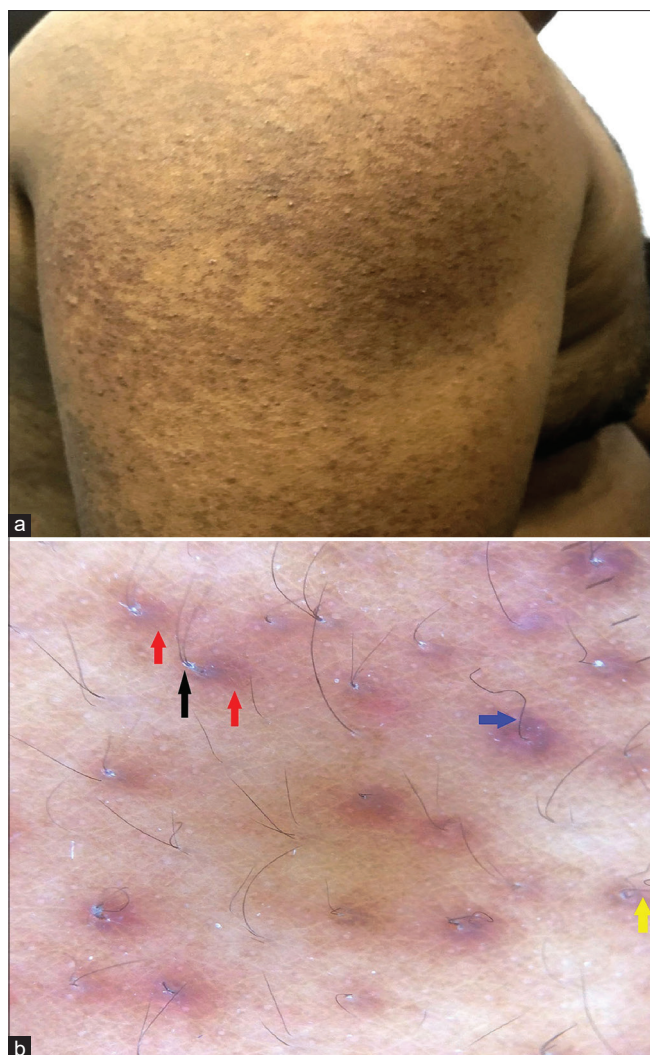

Figure 3: Keratosis pilaris: discrete erythematous and hyperpigmented follicular keratotic papules over upper arms and back [a]. Dermoscopy shows perifollicular scaling (black arrow), perifollicular erythema (red arrows), coiled (yellow arrow) and twisted (blue arrow) hair [b]. [Dermoscopy, polarized non-contact, x10]

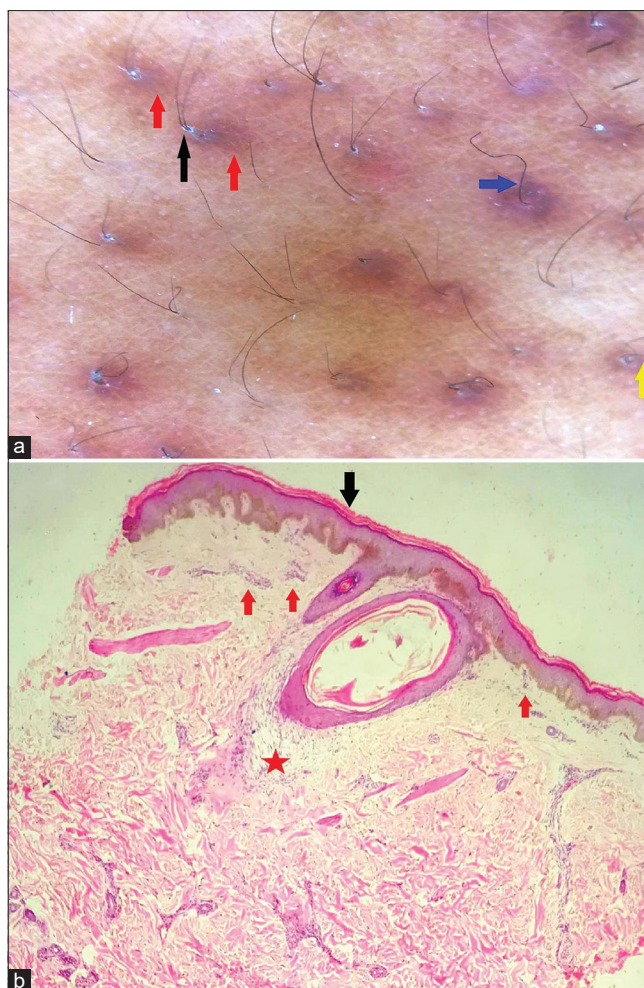

Figure 4: Dermoscopic-histopathologic correlation in keratosis pilaris [a and b]: The perifollicular scaling on dermoscopy corresponds to the hyperkeratosis around the follicles (black arrow) and the perifollicular erythema to the inflammatory reaction around the follicles as shown by dilated vessels with perivascular infiltrate (red arrows) and perifollicular infiltrate (red star). [Dermoscopy, polarized non-contact, x10; H and E, x5]

and irreversible hair loss.^[14] The dermoscopic findings in our study revealed follicular keratin plug, perifollicular scaling, interfollicular blue-gray and white dots, and reduced follicular ostia in all the patients. Perifollicular erythema and perifollicular white halo were seen in 3 (60%) patients each [Figure 7a]. Nirmal *et al.*^[15] have observed similar features.

The predominant histopathological findings were epidermal hyperkeratosis, basal cell vacuolization, pigment incontinence in the basal layer, dilated follicular infundibulum, follicular plugging and band-like lymphocytic infiltration in the upper dermis [Figure 7b]. These observations were in accordance with those made by Nirmal *et al.*^[15]

Follicular psoriasis

Follicular psoriasis is an underrecognized entity and affects adults more commonly than children. In adults, it presents

Table 3: Statistical association between dermoscopic and histopathological correlation

Dermoscopy features	HPE findings	P
Perifollicular scaling	Hyperkeratosis	0.611
Prominent skin markings with hyperpigmentation	hyperkeratosis and acanthosis with melanin	0.014*
Perifollicular white halo	Dermal fibrosis	0.472
Keratotic plug	Keratin-filled follicular infundibula	1.000
Blue-gray dots	Pigment incontinence into the dermis	<0.001*
Red dots	Dilated dermal blood vessels	0.001*

as multiple, discrete and follicular hyperkeratotic papules predominantly, and in children as asymmetric, grouped, follicular and keratotic papules predominantly affecting the

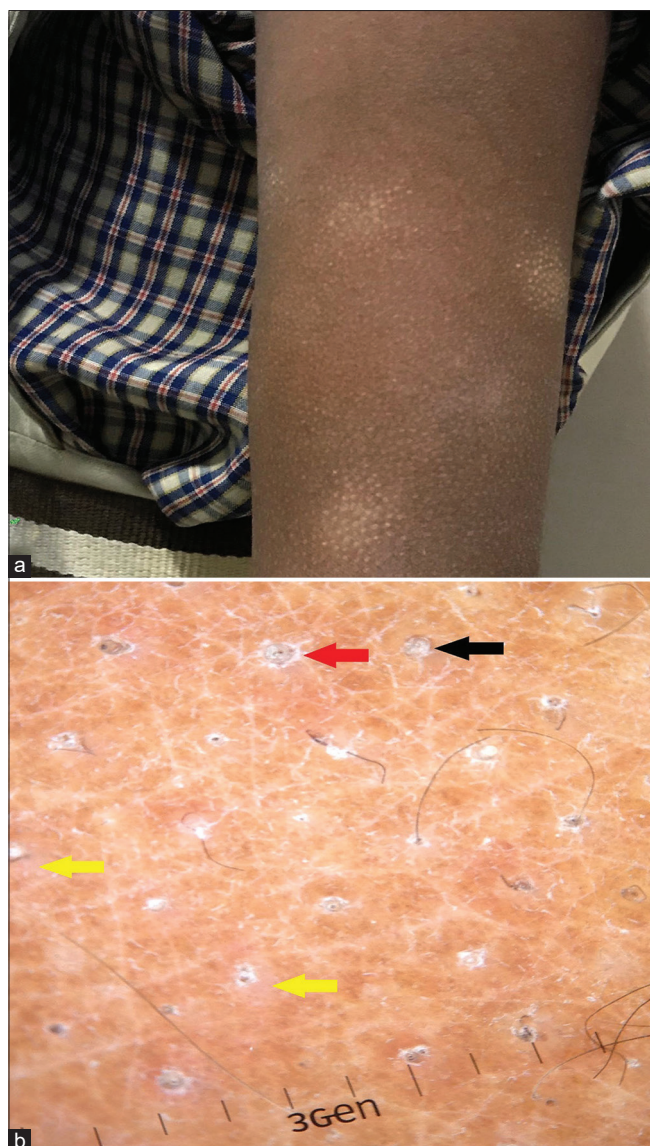

Figure 5: Lichen spinulosus: Clusters of grouped follicular keratotic papules with central spinous process present over arm [a]. Dermoscopy of lichen spinulosus shows perifollicular scaling (red arrow), follicular plug (black arrow), perifollicular white halo (yellow arrows) with normal interfollicular area [b]. [Dermoscopy, polarized non-contact, x10]

trunk, axilla and extensor aspects of limbs and resembling PRP [Figure 8a].^[16]

The predominant dermoscopic observations in the two cases were perifollicular scaling, keratotic plug with normal interfollicular area and twisted hair. Regular arrangement of follicular red dots was observed in both the patients [Figure 8b]. Similar features have been reported by Behera *et al.*^[17] The histopathological features seen were epidermal hyperkeratosis, parakeratosis, elongated club-shaped rete ridges, dilated hair follicle, and perivascular and perifollicular lymphocytic infiltration with dilated papillary dermal capillaries. The dermoscopic findings of perifollicular scaling and regularly arranged

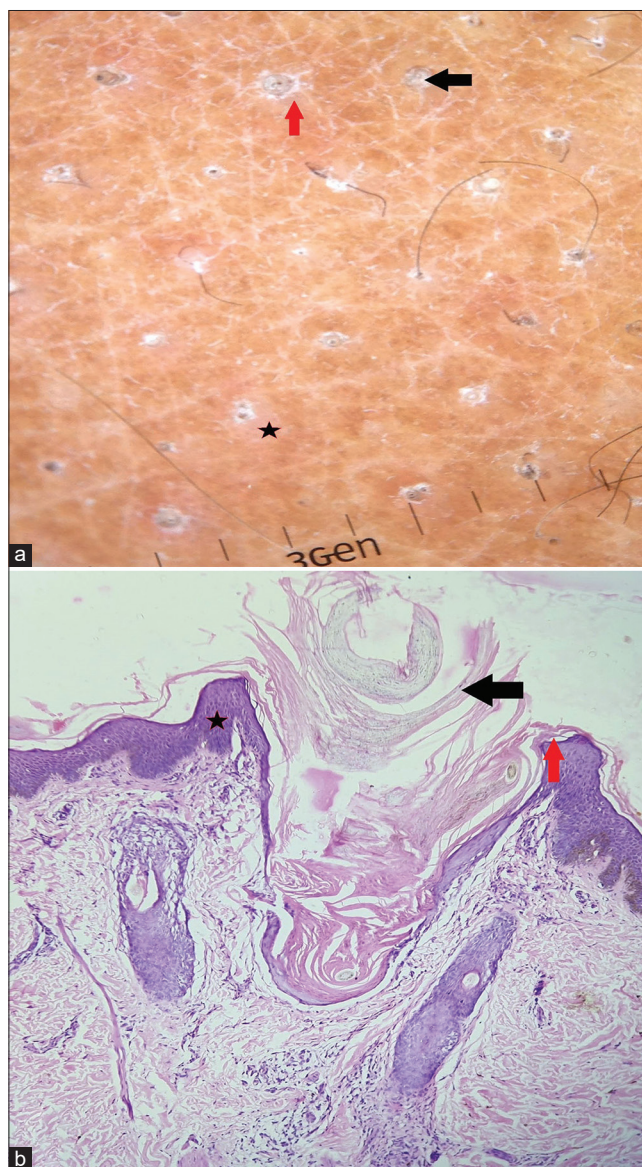

Figure 6: Dermoscopic-histopathologic correlation in lichen spinulosus [a and b]: Perifollicular scaling corresponds to the perifollicular hyperkeratosis (red arrow), follicular plug to the keratinous material in the follicular orifice (black arrow) and the perifollicular white halo to the acanthosis of the perifollicular epidermis (black star). [Dermoscopy, polarized non-contact, x10; H and E, x5]

blood vessels correspond to hyperkeratosis and dilated capillaries histologically. The dermoscopic-histologic correlation is described in Figure 9a and b.

Follicular eczema

Follicular eczema is usually seen on the extensor aspect of the extremities [Figure 10a].^[18] The dermoscopic features observed were follicular keratotic plug with perifollicular scaling, interfollicular hyperpigmentation with prominent skin markings and irregularly arranged red dots [Figure 10b]. Dermoscopic features of follicular eczema have not yet been reported in the literature.

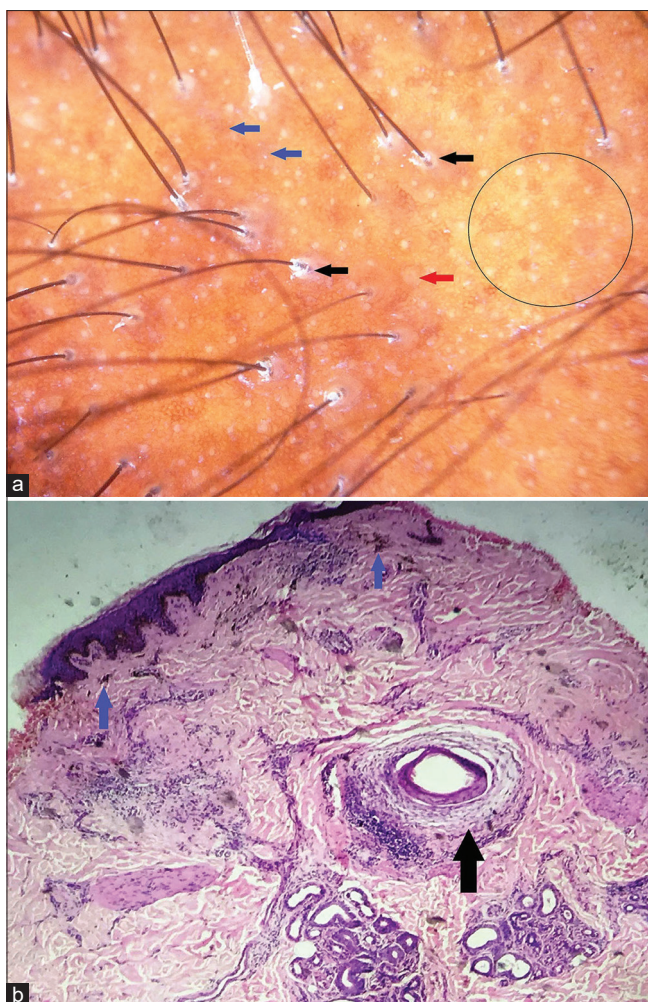

Figure 7: Lichen planopilaris: Dermoscopy shows perifollicular scaling (black arrows), follicular fibrosis (red arrow), areas of absent follicles (black circle) and interfollicular blue-gray dots (blue arrows) [a]. Histologically, the blue-gray dots correspond to the upper dermal melanin incontinence (blue arrows) and perifollicular scaling to the infundibular hyperkeratosis (black arrows) [b]. [Dermoscopy, polarized non-contact, x10; H and E, x5]

Histopathology revealed epidermal hyperkeratosis and spongiosis; dilated follicular infundibulum with keratin plug, perifollicular spongiosis, perifollicular orthokeratosis, and perifollicular; perivascular, periadnexal and lymphocytic infiltration. Sardana *et al.*^[18] in their study noted a similar finding of spongiotic dermatitis localized to the upper portion of hair follicle.

Limitations of the study

The main limitation of the study is the low sample size, and hence, the proposed algorithm for dermoscopic diagnosis of primary follicular keratotic disorders needs further validation.

Conclusion

Our study describes the utility of dermoscopy is a non-invasive, quick and office-based diagnostic tool

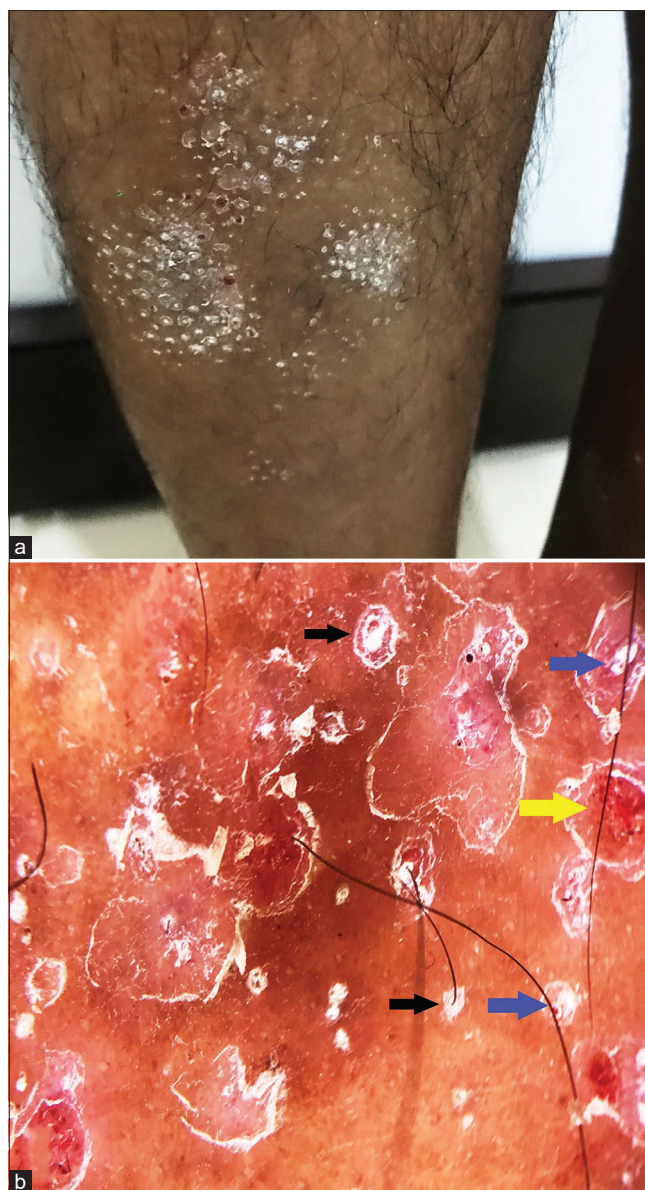

Figure 8: Follicular psoriasis: Grouped follicular white scaly keratotic papules on the shin [a]. Dermoscopy shows follicular keratotic plugging (blue arrows), perifollicular white scaling (black arrows), and follicular red dots (yellow arrow) [b]. [Dermoscopy, polarized non-contact, x10]

to differentiate closely resembling follicular keratotic diseases.

Dermoscopically, perifollicular white areas in lichen spinulosus; the coiled and twisted hair in keratosis pilaris, phrynoderma and follicular psoriasis; interfollicular area blue-gray dots, white dots, reduced follicular ostia in lichen planopilaris, and the interfollicular red dots in PRP, follicular eczema and follicular psoriasis showed a strong statistical association as outlined in Table 1. Figure 11 depicts the proposed dermoscopic algorithm for primary follicular keratotic diseases.

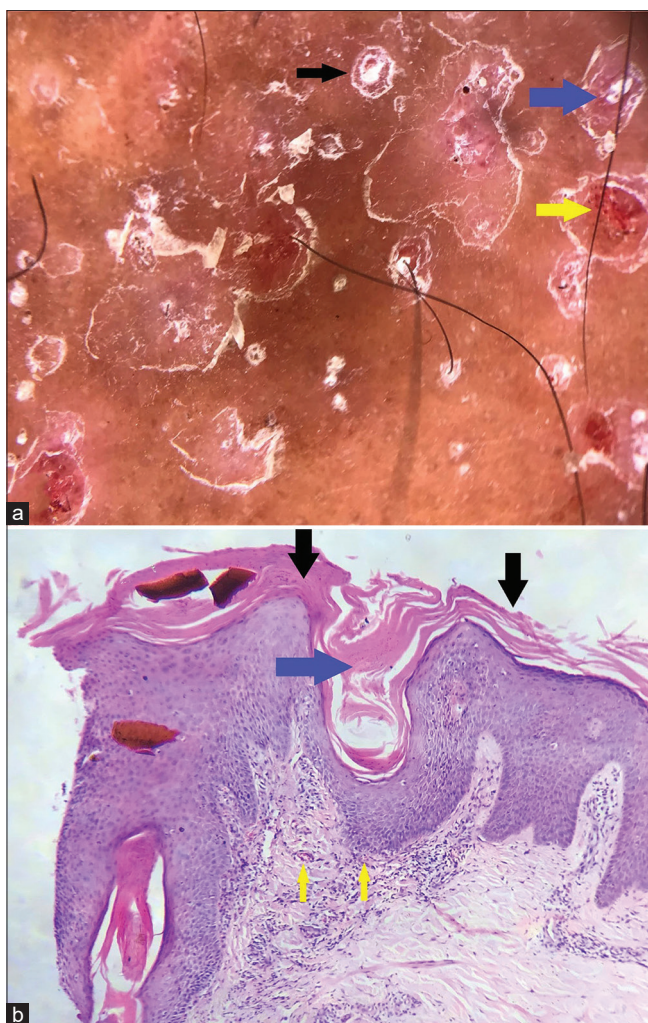

Figure 9: Dermoscopic-histopathologic correlation in follicular psoriasis [a and b]: The follicular plugging corresponds to keratin-filled follicular infundibulum (blue arrows), perifollicular scaling to the hyperkeratosis and parakeratosis around the follicles (black arrows), and the follicular red dots to the perifollicular dilated vessels (yellow arrows). [Dermoscopy, polarized non-contact, x10; H and E, x5]



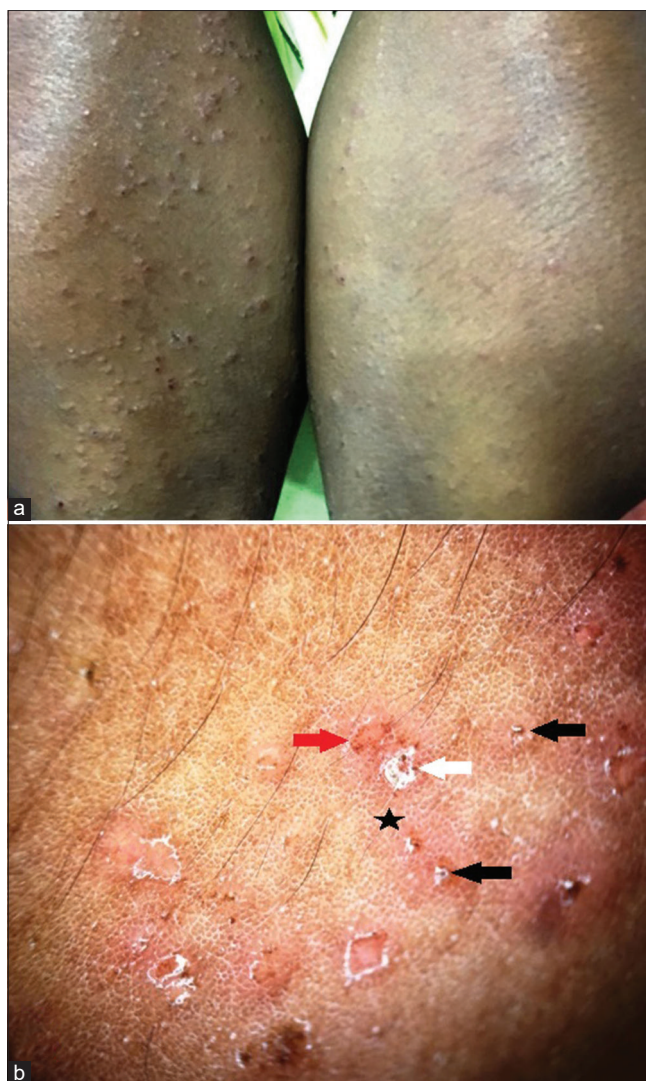

Figure 10: Follicular eczema: Follicular and non-follicular erythematous papules on the extensor forearms [a]. Dermoscopy shows follicular keratotic plugging (black arrows), perifollicular white scaling (white arrows), interfollicular red dots (red arrow), and interfollicular hyperpigmentation and prominent skin markings (black star) [b]. [Dermoscopy, polarized non-contact, x10]

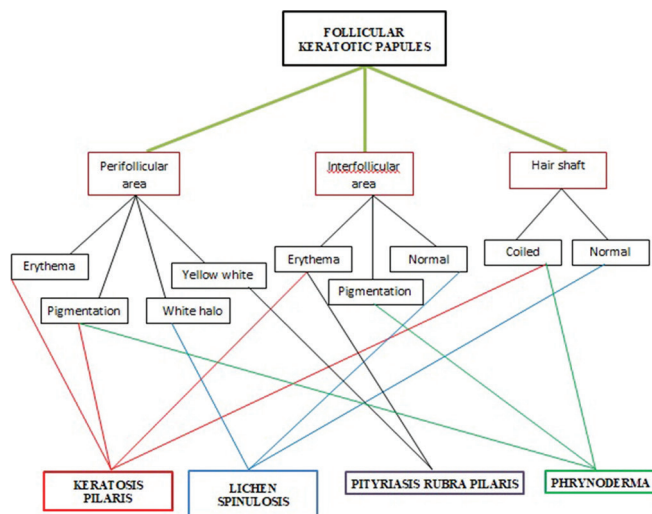

Figure 11: Proposed dermoscopic algorithm for diagnosis of primary follicular keratotic disorders

Financial support and sponsorship

Nil.

Conflicts of interest

There are no conflicts of interest.

References

1. Hsiao JL, Leslie KS, McMichael AJ, Curtis AR, Sanchez DG. Folliculitis and other follicular disorders. In: Bologna JL, Schaffer JV, Cerroni L, editors. Dermatology. 4th ed. Philadelphia: Elsevier Saunders; 2018. p. 615-32.
2. Bruckner AL. Keratosis Pilaris and other follicular keratotic disorders. In: Kang S, Amagai M, Bruckner AL, Enk AH, Margolis DJ, McMichael AJ, Orringer JS, editors. Fitzpatrick's Dermatology in General Medicine. 9th ed. McGraw-Hill; 2019. p. 867-76.
3. Zalaudek I, Argenziano G, Di Stefani A, Ferrara G,

- Marghoob AA, Hofmann- Wellenhof R, *et al.* Dermoscopy in general dermatology. *Dermatology* 2006;212:7-18.
4. Ragunatha S, Kumar VJ, Muruges SB. A clinical study of 125 patients with phrynoderma. *Indian J Dermatol* 2011;56:389-92.
 5. Thomas M, Khopkar US. Kerotosis pilaris revisited: Is it more than just a Follicular Keratosis? *Int J Trichology* 2012;4:255-8.
 6. Chu AC, Teixeira F. Acquired disorders of epidermal keratinization. In: Griffiths C, Barker J, Bleiker T, Chalmers R, Creamer D, editors. *Rook's Textbook of Dermatology*. 9th ed. London: Blackwell Science; 2016. p. 87.1-87.30.
 7. Sonthalia S, Bhatia J, Thomas M. Dermoscopy of keratosis pilaris. *Indian Dermatol Online J* 2019;10:613-4.
 8. Chu AC. Pityriasis rubra pilaris. In: Griffiths C, Barker J, Bleiker T, Chalmers R, Creamer D, editors. *Rook's Textbook of Dermatology*. 9th ed. London: Blackwell Science; 2016. p. 36.1-36.7.
 9. Moretta G, De Luca EV, Di Stefani A. Management of refractory pityriasis rubra pilaris: Challenges and solutions. *Clin Cosmet Investig Dermatol* 2017;10:451-7.
 10. Kumar S, Vinay K, Radotra BD. Dermoscopy of erythrodermic pityriasis rubra pilaris. *Indian Dermatol Online J* 2019;10:500-1.
 11. Nair PA, Sheth N. Dermoscopy of juvenile circumscribed pityriasis rubra pilaris. *Indian Dermatol Online J* 2018;9:474-6.
 12. Sehgal VN, Srivastava G, Dogra S. Adult onset pityriasis rubra pilaris. *Indian J Dermatol Venereol Leprol* 2008;74:311-21.
 13. Kim SH, Kang JH, Seo JK, Hwang SW, Sung HS, Lee D. Successful treatment of lichen spinulosus with topical tacalcitol cream. *Pediatr Dermatol* 2010;27:546-7.
 14. Messenger AG, Sinclair RD, Farrant P, Berker DAR. Acquired disorders of hair. In: Griffiths C, Barker J, Bleiker T, Chalmers R, Creamer D, editors. *Rook's Textbook of Dermatology*. 9th ed. London: Blackwell Science; 2016. p. 89.1-89.77
 15. Nirmal B, George R, Kodiatte TA. Invisible lichen planopilaris unmasked by dermoscopy. *Int J Trichology* 2017;9:76-8.
 16. Souza BC, Bandeira LG, Cunha TAC, Valente NYS. Follicular psoriasis: An underdiagnosed entity? *An Bras Dermatol* 2018;94:116-8.
 17. Behera B, Gochhait D, Remya R, Resmi MR, Kumari R, Thappa DM. Follicular psoriasis - dermoscopic features at a glance. *Indian J Dermatol Venereol Leprol* 2017;83:702-4.
 18. Sardana K, Arora P, Mishra D. Follicular eczema: A commonly misdiagnosed dermatosis. *Indian Pediatr* 2012;49:599.