

COVID-19 messenger ribonucleic acid vaccination and abnormal radiopharmaceutical uptake in the axilla visualized on ^{68}Ga -DOTATATE positron-emission tomography/computed tomography

ABSTRACT

As COVID-19 vaccination rates continue to rise, it is becoming increasingly important to understand diagnostic imaging associations' resultant from the vaccines. Here, we report a case of a 59-year-old female who was in remission for gastrointestinal neuroendocrine carcinoma and presented for standard follow-up imaging evaluation. Positron-emission tomography (PET) images from a ^{68}Ga -DOTATATE PET (NETSPOT) demonstrated moderate focal radiotracer uptake in the right axilla. Interestingly, this uptake localized to several normal-sized lymph nodes on the corresponding computed tomography (CT). A medical history revealed the patient received both doses of an ipsilateral COVID-19 messenger ribonucleic acid vaccine injection at 17 and 38 days before the PET/CT study. Subsequent scans 2 months later revealed no radiotracer uptake.

Keywords: ^{68}Ga -DOTATATE, COVID-19, NETSPOT, positron-emission tomography, vaccination

INTRODUCTION

As of April 18, 2021, 206 million doses of COVID-19 vaccinations have been given in the United States.^[1] As vaccination rates continue to rise, it is becoming increasingly important to understand incidental imaging findings resultant from these new messenger ribonucleic acid (mRNA) vaccines. Recently, there have been several groups that have reported fludeoxyglucose (FDG) uptake on positron-emission tomography/computed tomography (PET/CT) regarding COVID-19-related findings.^[2-4] The most commonly reported features visualized on FDG-PET/CT in patients with COVID-19 include FDG uptake in pulmonary parenchymal lesions that are typically peripheral, bilateral, and ground-glass opacities.^[3] In addition to this, COVID-19 disease having an association with radiopharmaceutical uptake in FDG-PET/CT, mRNA vaccinations have also been implicated with benign axillary node uptake.^[5] False-positive associations can lead to unwarranted additional testing and biopsies of benign etiologies. With the growing uncertainty of COVID-19, it is critical that we understand and report diagnostic false positives on a variety of imaging modalities to ensure best practices.

One diagnostic agent used in the detection and characterization of neuroendocrine tumors is gaining substantial ground in clinical practice. Specifically, NETSPOT PET/CT utilizes a somatostatin analog to capture whole-body imaging of somatostatin receptor expression. The speed of ^{68}Ga -DOTATATE PET/CT relative to FDG-PET/CT allows for the detection of smaller somatostatin-avid tumors such as neuroendocrine neoplasms.^[6] Here, we report a rare false-positive case of right

JOSHUA PHILIP WEISSMAN, TWYLA BARTEL¹

Department of Radiology, Northwestern University Feinberg, School of Medicine, Northwestern University Feinberg, Chicago, IL, ¹Department of Radiology, Global Advanced Imaging, PLLC, Little Rock, Arkansas, USA

Address for correspondence: Dr. Twyla Bartel, Global Advanced Imaging, PLLC, 225 E. Chicago Ave., Box 93, Little Rock - 72223, Arkansas, USA.
E-mail: twylabb@hotmail.com


Submitted: 02-May-2021, **Revised:** 24-May-2021

Accepted: 24-May-2021, **Published:** 20-Aug-2021

This is an open access journal, and articles are distributed under the terms of the Creative Commons Attribution-NonCommercial-ShareAlike 4.0 License, which allows others to remix, tweak, and build upon the work non-commercially, as long as appropriate credit is given and the new creations are licensed under the identical terms.

For reprints contact: WKHLRPMedknow_reprints@wolterskluwer.com

How to cite this article: Weissman JP, Bartel T. COVID-19 messenger ribonucleic acid vaccination and abnormal radiopharmaceutical uptake in the axilla visualized on ^{68}Ga -DOTATATE positron-emission tomography/computed tomography. World J Nucl Med 2021;20:392-4.

Access this article online	
Website: www.wjnm.org	Quick Response Code 
DOI: 10.4103/wjnm.wjnm_54_21	

axillary radiopharmaceutical nodal uptake visualized with ^{68}Ga -DOTATATE PET/CT for a patient who presented to our nuclear medicine department for neuroendocrine indications. A medical history revealed that the patient received both doses of an ipsilateral COVID-19 mRNA vaccine injection at 17 and 38 days before the PET/CT evaluation.

CASE REPORT

In January of 2021, a 59-year-old female with a known history of gastrointestinal neuroendocrine carcinoma presented to our clinic for the status of disease and was evaluated with ^{68}Ga -DOTATATE PET/CT. The PET scan displayed focal uptake of the somatostatin analog in the right axilla [Figure 1]. The intensity of uptake was moderate and corresponded to several normal-sized lymph nodes with no enlargement [Figure 2] on CT. Upon questioning, it was discovered that the patient had received both doses of a COVID-19 mRNA vaccination at 17 days and 38 days prior to this PET/CT. The ipsilateral COVID vaccine injection at 17 days and 38 days prior to imaging was given in the right deltoid. These findings were not present on a previous scan 4 months earlier (not shown). Subsequent scan 2 months later for standard treatment follow-up demonstrated resolution of infiltrates and associated radiopharmaceutical uptake (not shown).

DISCUSSION

The COVID-19 pandemic has caused significant mortality throughout the world as well as social and economic disturbances. In the field of nuclear medicine, we describe some impactful imaging findings associated with the COVID-19 mRNA vaccinations.

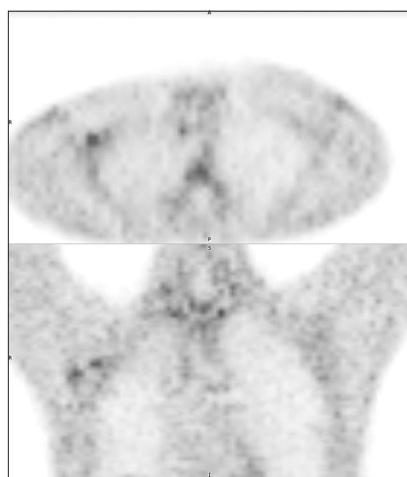

Figure 1: Axial (top) and Coronal (bottom) ^{68}Ga -DOTATATE positron-emission tomography/computed tomography images demonstrate focal uptake in the right axilla. Intensity of uptake is moderate

The increase in reported incidental findings of COVID-19 on FDG-PET/CT imaging highlights the role nuclear medicine may have outside of the oncologic setting. FDG-PET/CT plays a role in evaluating various infectious, inflammatory, and other hypermetabolic diseases which may guide patient management and treatment. A few case reports and series have identified radiopharmaceutical uptake on FDG-PET/CT due to both COVID-19 disease and vaccination.^[7,8] However, the association between NETSPOT PET/CT and COVID-19 vaccinations has not been previously reported.

In our case, a patient in remission for neuroendocrine cancer presented to our clinic for routine screening, and we observed benign uptake using ^{68}Ga -DOTATATE PET/CT. The patient had previously received a right ipsilateral COVID-19 injection 17 and 38 days prior to imaging. This was consistent with the observed findings. It is important that the clinician be aware of potential false positives when imaging with this radiopharmaceutical. We anticipate the utility of NETSPOT will gain a wider clinical approval within the coming years, and with the uncertainty of COVID-19, we must understand potential false-positive associations with this imaging modality. Documenting any vaccination prior to imaging may help to avoid false interpretation of the PET/CT scan. Current documented false-positive findings for ^{68}Ga -DOTATATE PET/CT include prostatitis, splenosis, pancreatic uncinate process activity, paraganglioma, meningioma, and osteoblastic activity among others.^[7] This case adds COVID-19 vaccination to the list. With the growing number of worldwide COVID-19 cases, and the continued use of NETSPOT for somatostatin receptor-avid neoplasms, it is imperative that diagnostic measures of this disease are clearly understood. This case highlights the importance of including

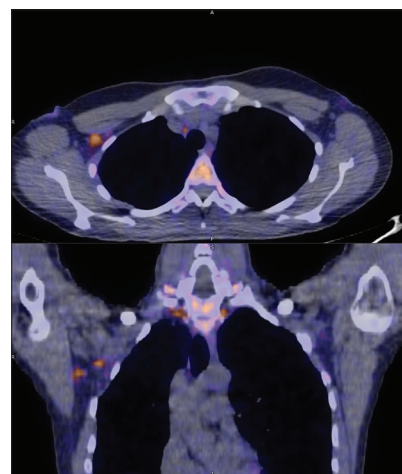

Figure 2: Axial (top) and coronal (bottom) ^{68}Ga -DOTATATE positron-emission tomography/computed tomography fusion images demonstrate that the uptake corresponds to several normal-sized and benign-appearing lymph nodes. Seventeen days before the scan, the patient had received an ipsilateral COVID vaccine injection on this side

COVID-19 vaccinations as a potential false positive when radiopharmaceutical uptake appears on NETSPOT PET/CT.

Declaration of patient consent

The authors certify that they have obtained all appropriate patient consent forms. In the form the patient(s) has/have given his/her/their consent for his/her/their images and other clinical information to be reported in the journal. The patients understand that their names and initials will not be published and due efforts will be made to conceal their identity, but anonymity cannot be guaranteed.

Financial support and sponsorship

Nil.

Conflicts of interest

There are no conflicts of interest.

REFERENCES

- Centers for Disease Control and Prevention. Understanding mRNA COVID-19 Vaccines. Atlanta, Georgia: Centers for Disease Control and Prevention. Available from: <https://www.cdc.gov/coronavirus/2019-ncov/vaccines/different-vaccines/mrna.html>. [Last accessed 2021 Apr 18].
- Albano D, Bertagna F, Bertoli M, Bosio G, Lucchini S, Motta F, *et al*. Incidental findings suggestive of COVID-19 in asymptomatic patients undergoing nuclear medicine procedures in a high-prevalence region. *J Nucl Med* 2020;61:632-6.
- Qin C, Liu F, Yen TC, Lan X. 18F-FDG PET/CT findings of COVID-19: A series of four highly suspected cases. *Eur J Nucl Med Mol Imaging* 2020;47:1281-6.
- Lütje S, Marinova M, Kütting D, Attenberger U, Essler M, Bundschuh RA. Nuclear medicine in SARS-CoV-2 pandemic: 18F-FDG-PET/CT to visualize COVID-19. *Nuklearmedizin* 2020;59:276-80.
- Xu G, Lu Y. COVID-19 mRNA vaccination-induced lymphadenopathy mimics lymphoma progression on FDG PET/CT. *Clin Nucl Med* 2021;46:353-4.
- Hofman MS, Lau WF, Hicks RJ. Somatostatin receptor imaging with ⁶⁸Ga DOTATATE PET/CT: Clinical utility, normal patterns, pearls, and pitfalls in interpretation. *Radiographics* 2015;35:500-16.
- Guedj E, Million M, Dudouet P, Tissot-Dupont H, Bregeon F, Cammilleri S, *et al*. 18F-FDG brain PET hypometabolism in post-SARS-CoV-2 infection: Substrate for persistent/delayed disorders? *Eur J Nucl Med Mol Imaging* 2021;48:592-5.
- Mortazavi S. Coronavirus Disease (COVID-19) Vaccination Associated Axillary Adenopathy: Imaging Findings and Follow-Up Recommendations in 23 Women. *AJR Am J Roentgenol*. 2021 Feb 24. doi: 10.2214/AJR.21.25651. Epub ahead of print. PMID: 33624520