

**Keywords:** colorectal cancer; ALK mutation; ALK gene amplification; ALK expression; survival

# ALK gene amplification is associated with poor prognosis in colorectal carcinoma

P Bavi<sup>1,7</sup>, Z Jehan<sup>1,7</sup>, R Bu<sup>1</sup>, S Prabhakaran<sup>1</sup>, N Al-Sanea<sup>2</sup>, F Al-Dayel<sup>3</sup>, M Al-Assiri<sup>4</sup>, T Al-Halouly<sup>5</sup>, R Sairafi<sup>4</sup>, S Uddin<sup>1</sup> and K S Al-Kuraya<sup>\*,1,6</sup>

<sup>1</sup>Human Cancer Genomic Research, Research Center, King Faisal Specialist Hospital and Research Center, Riyadh 11211, Saudi Arabia; <sup>2</sup>Colorectal Unit, Department of Surgery, King Faisal Specialist Hospital and Research Center, Riyadh 11211, Saudi Arabia; <sup>3</sup>Department of Pathology, King Faisal Specialist Hospital and Research Center, Riyadh 11211, Saudi Arabia; <sup>4</sup>Department of Surgery, Security Forces Hospital, Riyadh, Saudi Arabia; <sup>5</sup>Department of Pathology, Security Forces Hospital, Riyadh, Saudi Arabia and <sup>6</sup>Department of Pathology, College of Medicine, Alfaisal University, Riyadh, Saudi Arabia

**Background:** Recently, the anaplastic lymphoma kinase (ALK) has been found to be altered in several solid and haematological tumours. ALK gene copy number changes and mutations in colorectal cancers (CRCs) are not well characterised. We aimed to study the prevalence of ALK copy number changes, translocations, gene mutations and protein expression in 770 CRC patients, and correlate these findings with molecular and clinico-pathological data.

**Methods:** ALK gene copy number variations and ALK expression were evaluated by fluorescence *in situ* hybridisation (FISH) and immunohistochemistry, respectively.

**Results:** Translocations of the ALK gene were not observed; 3.4% (26 out of 756) of the CRC patients tested had an increase in ALK gene copy number either amplification or gain. Interestingly, increased ALK gene copy number alteration was associated with poor prognosis ( $P=0.0135$ ) and was an independent prognostic marker in multivariate Cox proportional hazards model. The study reveals a significant impact of ALK gene copy number alterations on the outcome of patients with CRC.

**Conclusion:** The findings of our study highlight a potential role of targeting ALK in advanced CRCs by using ALK FISH and ALK IHC as a screening tool to detect ALK alterations. Based on these findings, a potential role of ALK inhibitor as a therapeutic agent in a subset of CRC merits further investigation.

Colorectal cancer (CRC) is a cause of high morbidity and mortality worldwide. The incidence of CRC in Saudi Arabia is rising despite significant advances in the management of CRC. According to the Saudi Cancer Registry, it is the most common cancer in males across all ages in Saudi Arabia (Al-Eid and Manalo, 2007). Identification of a new targeted therapy that allows progress in the management of CRC and improves survival is warranted.

Anaplastic lymphoma kinase (ALK) is a tyrosine kinase that was first identified as part of chromosomal rearrangement as a fusion partner of nucleophosmin (Morris *et al*, 1994). Other fusion partners to ALK such as *KIF5B* (Takeuchi *et al*, 2009), *NPM1*

(Morris *et al*, 1994), *RET* (Takeuchi *et al*, 2012), *ROS* (Takeuchi *et al*, 2012), *VCL* (Debelenko *et al*, 2011) and *TFG* (Hernandez *et al*, 1999) genes have also been described. The products of these fusion proteins have lead to constitutively activated ALK tyrosine kinase (Morris *et al*, 1994; Griffin *et al*, 1999; Hernandez *et al*, 1999; Lamant *et al*, 1999; Lawrence *et al*, 2000; Bridge *et al*, 2001; Debelenko *et al*, 2003; Debiec-Rychter *et al*, 2003; Gascoyne *et al*, 2003; Lamant *et al*, 2003; Ma *et al*, 2003; Armstrong *et al*, 2007; Soda *et al*, 2007; Debelenko *et al*, 2011; Takeuchi *et al*, 2011). Furthermore, many recent reports have shown that the ALK kinase is constitutively activated by additional mechanisms such as

\*Correspondence: Professor KS Al-Kuraya; E-mail: Kkuraya@kfshrc.edu.sa

<sup>7</sup>These authors contributed equally to this paper.

Received 22 May 2013; revised 14 September 2013; accepted 23 September 2013; published online 15 October 2013

© 2013 Cancer Research UK. All rights reserved 0007–0920/13

activating mutations (Chen *et al*, 2008; George *et al*, 2008; Janoueix-Lerosey *et al*, 2008) and *ALK* gene amplification (Salido *et al*, 2011; Tuma, 2012; van Gaal *et al*, 2012).

The discovery of *ALK* gene dysregulation and its potential utility as a biomarker in many solid tumours such as inflammatory myofibroblastic tumours (Griffin *et al*, 1999; Panagopoulos *et al*, 2006), oesophageal squamous cell carcinoma (Jazii *et al*, 2006; Du *et al*, 2007), breast carcinoma (Tuma, 2012), lung adenocarcinoma (Salido *et al*, 2011; Takeuchi *et al*, 2012), paediatric renal cell carcinoma (Debelenko *et al*, 2011) and ovarian cancer (Jazii *et al*, 2006; Du *et al*, 2007) have led to the development of *ALK* inhibitors with promising results in preclinical models and early clinical trials (Panagopoulos *et al*, 2006; Corao *et al*, 2009; Katayama *et al*, 2011; Grob *et al*, 2012; La Madrid *et al*, 2012; Sugawara *et al*, 2012; Tuma, 2012). Two recent studies have detected *EML4* and *C2orf44* as fusion partners of *ALK* in CRC (Lin *et al*, 2009; Lipson *et al*, 2012). This has prompted us to study the potential role of *ALK* gene alterations in a very large cohort of CRC in Saudi Arabian patients. In addition, mutations in *KRAS* and *BRAF* are known to influence response to treatment. Therefore, an attempt was also made to investigate the microsatellite instability (MSI) and mutational status of these genes to study their correlation with *ALK* alterations in CRC.

In this work, we sought to perform detailed analysis of *ALK* gene copy number, rearrangement and mutation, as well as expression pattern of *ALK*. We then correlated *ALK* alterations with clinical data including survival analysis, pathological parameters and key molecular alterations in CRC.

## MATERIALS AND METHODS

**Patients selection and TMA construction.** A total of 770 patients with CRC diagnosed between 1990 and 2011 were randomly selected from King Faisal Specialist Hospital and Research Centre (KFSHRC) and Security Forces Hospital, Riyadh. A colorectal progression tissue microarray (TMA) that represents the entire spectrum of lesions in colorectal carcinogenesis was constructed comprising 770 CRC samples, 229 adjacent normal colorectal mucosa, 24 adenoma and 47 lymph node metastasis as described previously (Bavi *et al*, 2010). Clinical and histopathological data were available for all these patients. Patients with colon cancer underwent surgical colonic resection and those with rectal cancer underwent anterior resection or abdominoperineal resection. All node-positive colon cancers received 5-fluorouracil-based adjuvant chemotherapy. A vast majority of the rectal cancers received radiotherapy alone or chemoradiotherapy before surgery, followed by adjuvant chemotherapy after surgery. Colorectal Unit, Department of Surgery (KFSHRC and Security Forces Hospital), provided long-term follow-up data about the date and cause of death for this cohort of patients. Follow-up was calculated from the date of resection of the primary tumour, and all surviving cases were censored for survival analysis on 31 December 2011. Two pathologists (PB and SP) reviewed all tumours for grade and histological subtype. The institutional review board of the KFSHRC approved the study.

**ALK expression analysis (immunohistochemistry).** As described earlier, TMA slides were processed and stained manually (Bavi *et al*, 2011b). Primary *ALK* antibody (clone D5F3; CST; 1:100 dilution; Dako Target Retrieval, pH 9) was applied and incubated overnight. Antigen-antibody reaction was visualised by an enhanced polymer-based detection system, Envision Plus dual-link System-HRP, for 1 h. Diaminobenzidine (DAB+; Dako, Glostrup, Denmark) was used for 5 min as the chromogen. The positive control was from a known CD30-positive ALCL case. The negative control was a mouse immunoglobulin G1 serum substitution for the primary antibody (*ALK*). Earlier reports have

shown that *ALK* protein expression is always lower in *ALK*-rearranged lung adenocarcinomas (1:100) relative to *ALK*-rearranged ALCLs (1:1000). (Mino-Kenudson *et al*, 2010). Taking into consideration the limitation of using ALCL as a positive control because of high concentration of *ALK* protein epitopes as compared with solid tumours, we used a lower dilution of the *ALK* antibody (1:100) to ensure optimal detection of low concentration of the *ALK* protein in CRC.

Two pathologists (PB and SP) performed immunohistochemistry (IHC) scoring to determine a H score as reported earlier (Thunnissen *et al*, 2012), and consensus was established by reviewing the slides together in the case of discrepant scores. A final H score (range 0–300) was obtained by adding the sum of scores obtained for each intensity and proportion of area stained (Abubaker *et al*, 2009). X-tile plots were constructed for assessment of biomarker and optimisation of cutoff points based on outcome as has been described earlier (Camp *et al*, 2004). Colorectal cancers were grouped into two groups based on X-tile plots: one with complete absence (H score = 0) and the other group with *ALK* expression (H score > 0), depending on the H score.

**Fluorescence *in situ* hybridisation.** Fluorescence *in situ* hybridization (FISH) assay for *ALK* gene rearrangement and amplification was performed on a TMA (Bavi *et al*, 2011a). Bacterial artificial chromosome (BAC) corresponding to *ALK* gene was selected to analyse copy number variation. The BAC clone was selected by browsing Ensembl Genome Browser <http://ensembl.org/>. Bacterial artificial chromosome RP11-328L16 corresponding to the *ALK* gene were purchased from Children's Hospital Oakland Research Institute (Oakland, CA, USA). The BAC clone was cultured, DNA was isolated and labelled with Digoxigenin using the DNA labelling kit from Roche (Hamburg, Germany). A commercially available centromeric probe for chromosome 2 CEP2 (Abbott Molecular, Des Plaines, IL, USA) was utilised as an internal control. Centromere 2 was selected as a reference gene to rule out polyploidy based on earlier reports, which indicate that background numeric aberrations affecting chromosome 2 in CRC are very rare (Rooney *et al*, 2001; Carvalho *et al*, 2009; Beroukhim *et al*, 2010). Fluorescence *in situ* hybridization on CRC TMA was performed as previously described (Jehan *et al*, 2009). Tissue samples were classified with an *ALK*/centromere 2 ratio of 1.0 as normal; between 1.0 and 2.0 as having *ALK* gains; and 2.5 and above as amplified (Salido *et al*, 2011). A minimum of 50 cells were scored for the presence of both centromeric and *ALK* signals.

Fluorescence *in situ* hybridisation assay for the *ALK* gene rearrangement was performed on the CRC TMA slides with the use of an *ALK* break-apart probe set obtained from Vysis LSI *ALK* Dual break-apart rearrangement probe (Abbott Molecular). The slides were pre-processed with a paraffin pre-treatment reagent kit. The FISH assays were performed according to the manufacturer's instructions. The occurrence of an *ALK* rearrangement (*ALK* FISH positive) was concluded if > 15% of tumour cells showed split red and green signals and/or single red signals in addition to a single-fused signal; otherwise, the specimen was classified as *ALK* FISH negative (Kwak *et al*, 2010). A positive and negative slide for rearrangement available from Vysis (Abbott Molecular) were used as controls. Increase in the number of fused signals were considered to be amplifications and gains. A minimum of 50 cells per sample were scored for *ALK* rearrangement.

**DNA isolation.** DNA was extracted from paraffin-embedded CRC tissues using Genra DNA isolation kit (Genra, Minneapolis, MN, USA) following the manufacturer's recommendations as described previously (Abubaker *et al*, 2008).

**Quantitative real-time PCR.** Further confirmation of FISH results were done by quantitative PCR (qPCR). DNA from formalin-fixed, paraffin-embedded samples of colon cancer with

normal and increased ALK copy number by FISH were selected for validation by quantitative real-time (qRT) PCR. DNA content was normalised to that of long interspersed elements (LINE1), a repetitive element for which copy number per haploid genome is similar in both the normal DNA sample and DNA from cancer cells. Primers were designed by Primer express 3.0 software (Applied Biosystems, Foster City, CA, USA) to hybridise to sequences of genomic DNA for ALK. The primers to the genomic sequences were ALK and LINE1, and are provided in Supplementary Table 1 (Jehan *et al*, 2008). The PCR conditions and Light Cycler PCR protocol were as previously described (Abubaker *et al*, 2009). The Pfaffle method for relative quantification was used to calculate the fold change for colon cancer samples that showed normal copy number and amplification of ALK gene (Pfaffl *et al*, 2002). The relative copy number ratio of a target gene is calculated based on the efficiency and crossing point deviation of samples (normal) vs colon cancer, and is expressed in comparison with a reference gene (LINE1). For a normal cell, the copy number of a gene per haploid genome should be 1.

**PCR and DNA sequencing for ALK, KRAS and BRAF gene.** ALK mutational analysis was performed on 101 CRC samples that have high expression of ALK protein by IHC. Primer express 3.0 software (Applied Biosystems) was used to design the primers for exons of tyrosine kinase domain (exons 20–28) and their flanking intronic sequences of ALK gene (Supplementary Table 2); exon 1 of BRAF; exons 1 and 2 of KRAS (Supplementary Table 3). The PCR sequencing protocol for ALK was same as described with minor change in the annealing temperature being 60 °C for 45 s (Abubaker *et al*, 2009). The samples were finally analysed on an ABI PRISM 3100 × 1 genetic analyzer (Applied Biosystems).

**Microsatellite markers and analyses.** Allelic imbalances were measured by performing microsatellite analysis on all matched normal and tumour tissue by PCR amplification. A reference panel of five pairs of microsatellite primers comprising two mononucleotide microsatellites (BAT25 and BAT26) and three dinucleotide microsatellites (DS123, D5S346 and D17S250) were used to determine tumour MSI status (Boland *et al*, 1998). Multiplex PCR was performed in a total volume of 25 µl using 50 ng of genomic DNA, 2.5 µl 10 × Taq buffer, 1.5 µl MgCl<sub>2</sub> (25 mM), 10 pmol of fluorescent-labelled primers, 0.05 µl dNTP (10 mM) and 0.2 µl Taq polymerase (1 U µl<sup>-1</sup>; all reagents were obtained from Qiagen Inc., Valencia, CA, USA). PCR was performed using an MJ Research PTC-200 thermocycler (Bruno, QC, Canada).

**Statistical analysis.** The JMP 9.0 (SAS Institute Inc., Cary, NC, USA) software package was used for data analyses. Survival curves were generated using the Kaplan–Meier method, with significance evaluated using the Mantel–Cox log-rank test. Risk ratio was calculated using the Cox proportional hazard model in both univariate and multivariate analyses. The values of *P* < 0.05 were considered statistically significant.

**RESULTS**

**Clinico-pathological data.** The characteristics of the 770 CRC patients are summarised in Table 1. The median age at the time of surgery was 57 years (interquartile range (IQR) 47.7–68.0 years). The median length of follow-up available for surviving patients was 43.0 months (IQR 20–65 months). The overall median 5-year overall survival for the study population was 35 months (IQR 15–60 months).

**ALK protein expression by IHC.** One hundred and three cases out of 703 representative cases were positive by IHC, representing 14.6% of all cases studied by IHC. Anaplastic lymphoma kinase IHC expression was non-informative in 67 (8.7%) TMA spots

Table 1. Clinico-pathological variables for the patient cohort (n = 770)

Age	
Median	57.0
Range (IQR)	47.7–68.0
Gender	
Male	401 (52.0)
Female	369 (48.0)
Status	
Alive	574 (74.5)
Dead	179 (23.2)
Unknown	17 (2.2)
Histological type	
Adenocarcinoma	685 (88.9)
Mucinous carcinoma	85 (11.1)
Histological grade	
Well differentiated	75 (9.7)
Moderately differentiated	601 (78.1)
Poorly differentiated	94 (12.2)
Tumour site	
Left	612 (79.5)
Right	123 (16.0)
Unknown	35 (4.5)
AJCC stage	
I	89 (12.2)
II	257 (35.3)
III	292 (40.1)
IV	90 (12.4)
Unknown	42 (5.5)
Survival duration in months	
Median	35.0
Range (IQR) <sup>a</sup>	15–60

Abbreviations: AJCC = American Joint Committee on Cancer; IQR = interquartile range.

mainly because of the loss of tissue core during processing of the slide or because of the TMA spot being non-representative of tumour. The staining pattern ranged from an intense 3+ staining in the cytoplasm and/or membrane (Figure 1A and B) to 2+ moderate cytoplasmic staining and 1+ faint cytoplasmic staining (Figure 1–E). A small subset of CRC tumours showed punctate coarse granular cytoplasmic staining seen in 1.4% (10 out of 703) of the CRC spots and was observed in 20–100% of the tumour cells in each spot. Anaplastic lymphoma kinase expression was not observed in the 300 normal colorectal mucosa. However, 29.2% (7 out of 24) of adenomas analysed showed ALK expression, thereby indicating that altered ALK expression is a potential early event in colorectal carcinogenesis.

**ALK copy number alterations and translocations.** In our series of 770 CRC samples, 756 were analysable by FISH utilising the BAC probe RP11–328L16, as well as the ALK rearrangement probe. Fourteen TMA spots (1.8%) were non-representative either because of lack of tumour or absence of tissue spot. Of the spots analysed, 20 cases (2.6%) showed amplification of ALK gene (Figure 2A and C). No high level amplification of ALK gene was observed in these 20 samples. We found ALK copy number gains





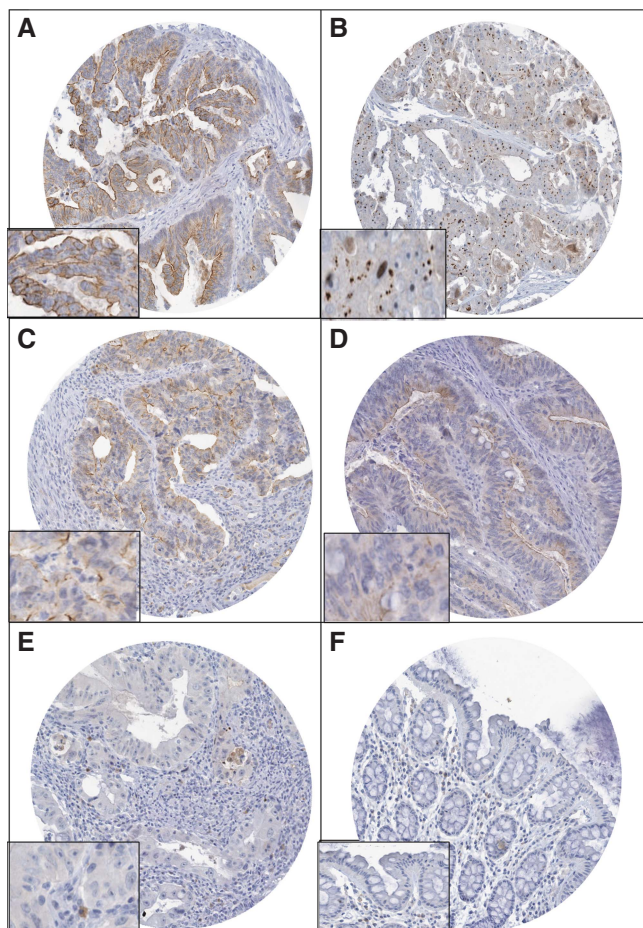

**Figure 1.** Tissue microarray based immunohistochemical analysis of ALK in CRC patients. An IHC H score was assigned to each case according to the following criteria: 3+, intense, cytoplasmic and/or granular staining; 2+, moderate, smooth cytoplasmic staining; 1+, faint cytoplasmic staining; and 0, no staining and the proportion of the tumour staining for that intensity was recorded as 5% increments from a range of 0–100. (A) CRC array spot showing ALK overexpression with membranous staining. (B) A CRC array spot showing ALK overexpression with strong, granular cytoplasmic staining (3+). (C) A CRC array spot showing ALK overexpression with moderate cytoplasmic staining (2+). (D) A CRC array spot showing low cytoplasmic expression of ALK (1+). (E) Colorectal cancer tissue array spots with no cytoplasmic expression of ALK (0). (F) Normal colon tissue array spots showing no expression of ALK (0). All figures had  $\times 10$  magnified image captured with an Aperio ScanScope XT (Aperio Technologies, Vista, CA, USA; objective insets: magnified view  $\times 40$  magnified image).

in six (0.8%) cases and none of them showed polysomy. In the majority of these cases, gains in *ALK* gene were seen in at least 30% of the tumour cells. Colorectal cancer cases with either amplification or gain in *ALK* gene were combined in one subgroup and referred to ALK amplification/gain. Table 2 lists the clinicopathological correlation of these CRC patients with ALK amplification/gain. We did not observe any *ALK* gene amplification or gain in copy number in colorectal adenomas or normal colorectal mucosa. The FISH findings were further confirmed by qPCR analysis on a few selected amplified and non-amplified CRC samples (Figure 2E). We investigated the presence of *EML4* fusion with ALK and found no translocation of these two genes. Analysis of other uncommon fusion genes such as *TFG* and *KIF5B*, which have been previously reported in lung cancer, were not investigated (Shinmura *et al*, 2008; Takeuchi *et al*, 2009).



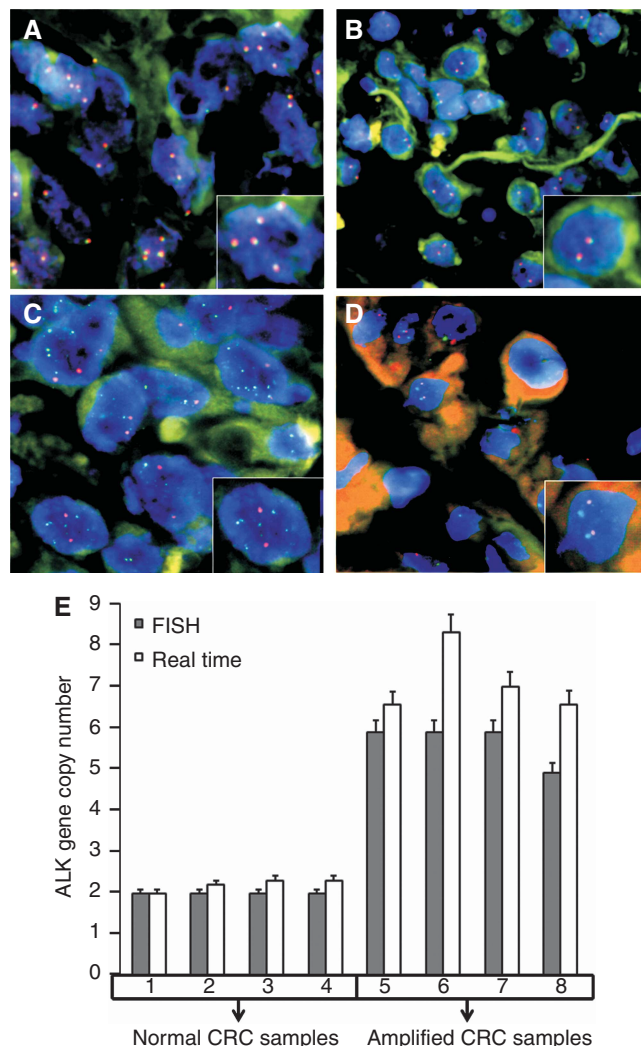

**Figure 2.** Determination of ALK gene copy number by fluorescence *in situ* hybridization (FISH) and qPCR in ALK-amplified and ALK-non-amplified CRC samples. A minimum of 20 cells with both the centromeric and *ALK* gene signals were scored to give conclusive data. (A) Colorectal cancer ALK-amplified sample hybridised with ALK break-apart probe showing six red and green fused signals (inset showing a single cell with amplification). (B) Colorectal cancer ALK-non-amplified sample hybridised with ALK break-apart probe showing normal tissue with two red and green fused signals (inset showing a single cell). (C) Colorectal cancer ALK-amplified sample hybridised with BAC probe RP11–328L16 and CEP2 probe showing two red CEP2 signals and 5–6 green signals representing the *ALK* gene amplification (inset showing a single cell with amplification). (D) Colorectal cancer ALK-non-amplified sample hybridised with BAC probe RP11–328L16 and CEP2 probe showing two red CEP2 signals and two green signals representing normal *ALK* copy number (inset showing a single cell). ( $\times 20/0.70$  objective on an Olympus BX 51 microscope (Olympus America Inc, Center Valley, PA, USA) with the inset showing a  $\times 40/0.85$  aperture magnified view of the same for Figure 1A–C). (E) Verification of the *ALK* gene copy number by qRT-PCR. Histogram showing *ALK* gene copy number obtained from normal colon samples 1–4 with two normal copies of *ALK* gene, and samples 5–8 are amplified colon cancer samples.

**Correlation of *ALK* gene copy number alteration and clinicopathological features.** The number of cases that were overlapping with FISH and immunohistochemical analysis for *ALK* gene was 697, that is, data were available for both IHC and FISH in 697

Table 2. Correlation of ALK (FISH) gene amplification and gain in copy number with clinico-pathological parameters in colorectal carcinoma

	Total		ALK-amplified + gain		ALK normal		P-value
	N	%	N	%	N	%	
<b>Total number of cases</b>	756		26	3.5	730	96.5	
<b>Age</b>							
< 50 years	218	28.8	6	2.7	212	97.3	0.5003
> 50 years	538	71.2	20	3.7	518	96.3	
<b>Sex</b>							
Male	393	52.0	13	3.3	380	96.7	0.8368
Female	363	48.0	13	3.6	350	96.4	
<b>Tumour site<sup>a</sup></b>							
Left colon	599	83.1	22	3.7	577	96.3	0.4859
Right colon	122	16.9	3	2.5	119	97.5	
<b>Histological type</b>							
Adenocarcinoma	673	89.0	25	3.7	648	96.3	0.1792
Mucinous carcinoma	83	11.0	1	1.2	82	98.8	
<b>Tumour stage<sup>a</sup></b>							
I	89	12.5	4	4.5	85	95.5	0.7904
II	250	35.0	9	3.6	241	96.4	
III	281	39.4	7	2.5	274	97.5	
IV	94	13.2	3	3.2	91	96.8	
<b>Differentiation<sup>a</sup></b>							
Well/moderate	656	87.6	21	3.2	635	96.8	0.3142
Poor	93	12.4	5	5.4	88	94.6	
<b>ALK IHC<sup>a</sup></b>							
High	100	14.3	4	4.0	96	96.0	0.8130
Low	597	85.7	21	3.5	576	96.5	
<b>P53 mutation<sup>a</sup></b>							
Positive	181	31.3	5	2.8	176	97.2	0.7397
Negative	397	68.7	13	3.3	384	96.7	
<b>Braf mutation<sup>a</sup></b>							
Positive	17	2.4	1	5.9	16	94.1	0.6024
Negative	689	97.6	23	3.3	666	96.7	
<b>Kras mutation<sup>a</sup></b>							
Positive	198	28.0	6	3.0	192	97.0	0.7325
Negative	508	72.0	18	3.5	490	96.5	
<b>MSI-molecular<sup>a</sup></b>							
MSI-H	83	11.4	5	6.0	78	94.0	0.2086
MSI-S/L	642	88.6	20	3.1	622	96.9	
<b>Overall survival</b>							
5 Years	—	—	—	53.5	—	70.9	0.0135

Abbreviations: ALK = anaplastic lymphoma kinase; FISH = fluorescence *in situ* hybridization; IHC = immunohistochemistry; MSI = microsatellite instability. Note: missing data were excluded from analysis.

<sup>a</sup>Data were not available (NA) for some cases for tumour site (NA = 35), Stage (NA = 42), Differentiation (NA = 7), ALK IHC (NA = 59), P53 mutation (NA = 178), Braf mutation (NA = 50), Kras mutation (NA = 50) and MSI-molecular (NA = 31).



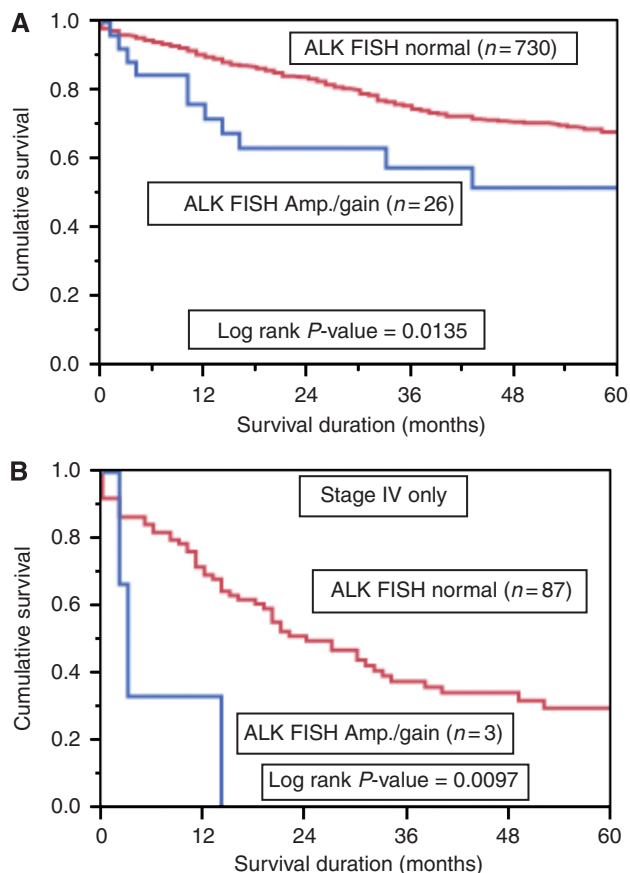

**Figure 3.** Prognostic significance of ALK in CRC and the Kaplan–Meier survival analysis. **(A)** Colorectal cancer patients with FISH amplification/gain and increased copy number had reduced overall survival of 53.5% at 5 years compared with 70.9% with normal FISH ( $P = 0.0135$ ). **(B)** In stage IV CRC, patients with FISH gain/amplification and increased copy number had reduced median overall survival of 3 months as compared with a median survival of 27 months with normal FISH ( $P = 0.0097$ ).

TMA spots. Although *ALK* gene amplification did not correlate with ALK protein expression in all CRC samples ( $P = 0.8130$ ), a good concordance was observed between *ALK* gene copy number and ALK expression ( $P = 0.0246$ ) in advanced CRC subgroup: Stage III–IV CRC subgroup. In addition, *ALK* gene amplification alone was significantly associated with poor tumour differentiation (Supplementary Table 4) in advanced CRC subgroup: Stage IV ( $P = 0.0233$ ). However, there were only three samples in Stage IV CRC subgroup that showed ALK amplification/gain in advanced CRC subgroup: Stage IV. In all CRC samples, ALK amplification and ALK gain did not show any association with age ( $P = 0.5003$ ), gender ( $P = 0.8368$ ), histology subtype ( $P = 0.1792$ ), tumour grade ( $P = 0.3142$ ) and stage ( $P = 0.7904$ ; Table 2).

**ALK mutations.** Although ALK expression was seen in 103 samples, 2 samples did not have sufficient DNA and 101 CRC samples were analysed for ALK mutations. One heterozygous missense mutation was detected in the *ALK* gene among the 101 CRC samples that showed ALK expression. This mutation at base 3421, a G > A substitution, was seen in exon 21 and located in the tyrosine kinase domain region. This resulted in an amino-acid change from an aspartic acid to an asparagine residue at codon 1141 (Supplementary Figure 1). This is a novel mutation and we further investigated whether this was a somatic or a germline mutation. DNA from corresponding normal colon from this patient was again analysed for the presence of this mutation.

**Table 3.** ALK gene amplification: Cox regression analysis for overall survival of patients with colorectal carcinoma

Clinical parameters	Univariate		Multivariate	
	Risk ratio (95% CI)	P-value	Risk ratio (95% CI)	P-value
<b>Age</b>				
Above 50	1.11 (0.80–1.58)	0.5273	0.97 (0.69–1.38)	0.8608
<b>Sex</b>				
Male	1.12 (0.82–1.53)	0.4645	1.21 (0.89–1.65)	0.2241
<b>Stage</b>				
IV	4.23 (2.98–5.91)	<0.0001	6.33 (4.57–8.72)	<0.0001
<b>Grade</b>				
Poor	1.55 (1.01–2.28)	0.0426	1.70 (1.10–2.52)	0.0175
<b>MSI status</b>				
MSI-H	1.34 (0.80–2.44)	0.2749	1.64 (0.99–2.91)	0.0559
<b>ALK FISH</b>				
Amplified/gain	2.12 (1.08–3.72)	0.0303	2.61 (1.28–4.76)	0.0107

Abbreviations: ALK = anaplastic lymphoma kinase; FISH = fluorescence *in situ* hybridization; MSI = microsatellite instability.

Presence of the same novel mutation in the normal tissue confirmed that this mutation is a germline mutation. Although germline mutations of *ALK* gene have been previously identified in familial neuroblastoma, family history was negative in this CRC patient. This patient with an activating germline mutation was a male patient with a Stage II, moderately differentiated adenocarcinoma on the left side with a negative family history, and showed ALK expression that was both cytoplasmic and membranous. However, there was lack of *ALK* gene amplification or gain in copy number.

**KRAS and BRAF gene mutation analysis.** Analysis of the common altered known gene mutations in CRC were analysed and we studied their correlations with *ALK* gene alteration. A total of 717 of the CRC samples included in this study had been analysed for KRAS and BRAF mutations. We found BRAF mutations in only 17 out of 717 (2.3%) CRC samples, whereas KRAS mutation was found in 201 out of 717 CRC samples (28.0%). Microsatellite instability analysis data was available in 741 samples, and the incidence of MSI-H, microsatellite low and microsatellite stable was 11.2% (83 out of 741), 18.6% (138 out of 741) and 70.2% (520 out of 741), respectively. A mutual exclusivity was observed between KRAS and BRAF mutations ( $P = 0.0183$ ). No correlation was observed between present *ALK* gene alteration and known oncogenic mutations in *KRAS* and *BRAF* genes or MSI status in CRC.

**ALK gene alteration and overall survival.** The prognostic significance of *ALK* gene amplification and ALK protein expression was analysed using the Kaplan–Meier method. The results showed that the prognosis was poor ( $P = 0.0135$ ) in patients with *ALK* gene amplification and gain in copy number as compared with CRC with normal *ALK* gene copy number (Figure 3A). In the multivariate analysis using the Cox proportional hazard model (Table 3) for multiple factors such as age, gender, AJCC stage, MSI and tumour differentiation, the relative risk was 2.61 (for *ALK* gene



amplification and gain in copy number (95% CI 1.28–4.76;  $P=0.0107$ ) and 6.33 for advanced AJCC stage (95% CI 4.57–8.72;  $P<0.0001$ ). Thus, *ALK* gene amplification and gain in copy number was an independent prognostic marker for poor survival in CRC across all stages. We also assessed the overall survival of *ALK*-amplified/gain tumours in advanced Stage IV subgroup only. In Stage IV, CRC with *ALK* amplification/gain had a poor overall survival of only 3 months as compared with 27 months in CRC with normal copy number of *ALK* gene ( $P=0.0097$ ).

## DISCUSSION

Recent reports have shown that *ALK* tyrosine kinase receptor is a strong biomarker and a good therapeutic target for a significant number of cancer patients (Kelleher and McDermott, 2010; Grande *et al*, 2011). Because receptor tyrosine kinases may be activated in human malignancies by genomic amplification, chromosome translocation or point mutations (Blume-Jensen and Hunter, 2001), we sought to comprehensively analyse *ALK* gene alteration in a large series of CRC. The goal of the present study was to identify the frequency and nature of *ALK* alterations and to determine whether there was a relationship between these alterations and clinico-pathological findings including clinical outcome. This was accomplished by screening 770 CRC patients treated at KFSHRC and Security Forces Hospital.

We identified increased *ALK* gene copy number (amplification/gain) in 26 out of 756 CRC samples, representing 3.4% of all CRC samples studied, suggesting that *ALK* copy number increase characterise a small proportion of Saudi Arabian CRC. Furthermore, if we limit our analysis to advanced stage of CRC (Stage IV), *ALK* amplification showed significant association with poor differentiation, which is indicative of aggressive phenotype. Interestingly, patients harbouring *ALK*-increased copy number had a significant poor clinical outcome across all stages and also in advanced Stage IV subgroup only. Remarkably, this clinical outcome association was independent of age, gender, tumour stage, grade, histological subtype and MSI status in all CRC cases, thereby confirming that *ALK* gene amplification/gain is an independent prognostic marker for poor survival in CRC.

Screening all colorectal carcinomas for the alterations in *ALK* gene copy number would not be practical owing to the low frequency of *ALK* amplifications/gain observed. It may be more feasible to screen only the advanced clinical stage CRC to detect *ALK* amplifications that would benefit from the addition of *ALK* inhibitor. In contrast to earlier studies in which an excellent correlation was observed between *ALK* translocations and *ALK* expression, in colorectal carcinoma, increased *ALK* gene copy number does not translate to increased *ALK* protein expression, thereby resulting in poor correlation between *ALK* FISH and *ALK* IHC. At present, we do not fully understand this mechanism but propose possible mechanisms such as post-transcriptional silencing (Adjei, 2001; Del Grosso *et al*, 2011) cancer subtype and site-specific effects modulating *ALK* expression and other upstream regulator of *ALK* that could be having a role in this mechanism (Perez-Pinera *et al*, 2007; Palmer *et al*, 2009; Takagi *et al*, 2013). A similar lack of correlation has been reported in oesophageal cancer and pulmonary sarcomatoid carcinoma (Preusser *et al*, 2013; Schoppmann *et al*, 2013).

Existing techniques in the detection of *ALK* IHC protein and *ALK* gene copy number alterations need to be refined as is evident from the elegant work done by Nitta *et al* (2013) who developed a dual bright-field assay for concurrent detection of *ALK* protein expression and *ALK* gene rearrangement with much more sensitivity. Given the relative advantages and disadvantages of current *ALK* IHC and *ALK* FISH assays, testing of both types

might be required for accurate *ALK* status evaluation in tumours. Recently, Sun *et al* (2012) have reported *ALK* inhibitor crizotinib to be responsive in a NSCL patient that was negative for *ALK* gene rearrangement but was positive for *ALK* expression by IHC. The possibility that crizotinib affected the MET or ROS1 pathways leading to responsiveness was ruled out by investigation of these genes and demonstrating lack of any aberrations (Sun *et al*, 2012). Considering these important findings, Stage IV CRC with *ALK* expression alone without *ALK* gene amplification also may benefit from treatment with *ALK* inhibitors in future clinical trials.

C2orf44-*ALK* and EML4-*ALK* fusion (a novel variant novel variant E21;20) have been reported earlier in 2.5% (1 out of 40) and 2.4% (2 out of 83) CRCs, respectively (Lin *et al*, 2009; Lipson *et al*, 2012). In this study, concurrent rearrangement of *ALK*/*EML4* by FISH was negative, and we did not test for the rearrangement of other fusion partners to *ALK* such as C2orf44 (Lipson *et al*, 2012), KIF5B (Takeuchi *et al*, 2009), NPM1 (Morris *et al*, 1994), VCL (Debelenko *et al*, 2011) TFG (Hernandez *et al*, 1999), RET (Takeuchi *et al*, 2012), ROS (Takeuchi *et al*, 2012), VCL (Debelenko *et al*, 2011) and TFG (Hernandez *et al*, 1999). Therefore, a concurrent alteration of these loci cannot be excluded. To investigate the role of *ALK* gene alterations other than structural rearrangements in colorectal carcinogenesis, we analysed 101 CRC samples for *ALK* mutations having *ALK* overexpression. Only one patient was found to have single-nucleotide heterozygous missense mutation at base 3421; a G>A substitution was seen in exon 21 and located in the tyrosine kinase domain region. The absence of *ALK* rearrangement together with the very low percentage of activating mutation in the *ALK* suggest that these alterations might not be relevant events in CRC.

In conclusion, *ALK* amplification and copy number gain is an important genetic change in CRC and is associated with poor patient outcome. The findings of our study highlight a potential role of targeting *ALK* in advanced CRCs by using *ALK* FISH and *ALK* IHC as a screening tool to detect *ALK* alterations. However, these findings need to be validated in future studies in which *ALK* alterations can be used to identify CRC subsets that can maximally benefit from *ALK* inhibitors.

## ACKNOWLEDGEMENTS

We thank Valorie Balde, Padmanaban Annaiyappanaidu, Khadija Abdul Rahman Alobaisi, Wael Haqqawi, Hassan Al Dossarie, Mohsen Al Hazmi for their technical assistance, and Zeeshan Qadri for data analysis.

## CONFLICT OF INTEREST

The authors declare no conflict of interest.

## REFERENCES

- Abubaker J, Bavi P, Al-Haqawi W, Sultana M, Al-Harbi S, Al-Sanea N, Abduljabbar A, Ashari LH, Alhomoud S, Al-Dayel F, Uddin S, Al-Kuraya KS (2009) Prognostic significance of alterations in KRAS isoforms KRAS-4A/4B and KRAS mutations in colorectal carcinoma. *J Pathol* **219**: 435–445.
- Abubaker J, Jehan Z, Bavi P, Sultana M, Al-Harbi S, Ibrahim M, Al-Nuaim A, Ahmed M, Amin T, Al-Fehaily M, Al-Sanea O, Al-Dayel F, Uddin S, Al-Kuraya KS (2008) Clinicopathological analysis of papillary thyroid cancer with PIK3CA alterations in a Middle Eastern population. *J Clin Endocrinol Metab* **93**: 611–618.
- Adjei AA (2001) Blocking oncogenic Ras signaling for cancer therapy. *J Natl Cancer Inst* **93**: 1062–1074.

- Al-Eid HS, Manalo MS (2007) *Saudi Cancer Registry. Saudi Arabia Cancer Incidence and Survival Report 2007*, A-ZA Bazarbashi S (ed.) King Faisal Specialist Hospital & Research Centre: Riyadh, Saudi Arabia.
- Armstrong F, Lamant L, Hieblot C, Delsol G, Touriol C (2007) TPM3-ALK expression induces changes in cytoskeleton organisation and confers higher metastatic capacities than other ALK fusion proteins. *Eur J Cancer* **43**: 640–646.
- Bavi P, Prabhakaran SE, Abubaker J, Qadri Z, George T, Al-Sanea N, Abduljabbar A, Ashari LH, Alhomoud S, Al-Dayel F, Hussain AR, Uddin S, Al-Kuraya KS (2010) Prognostic significance of TRAIL death receptors in Middle Eastern colorectal carcinomas and their correlation to oncogenic KRAS alterations. *Mol Cancer* **9**: 203.
- Bavi P, Uddin S, Ahmed M, Jehan Z, Bu R, Abubaker J, Sultana M, Al-Sanea N, Abduljabbar A, Ashari LH, Alhomoud S, Al-Dayel F, Prabhakaran S, Hussain AR, Al-Kuraya KS (2011a) Bortezomib stabilizes mitotic cyclins and prevents cell cycle progression *via* inhibition of UBE2C in colorectal carcinoma. *Am J Pathol* **178**: 2109–2120.
- Bavi P, Uddin S, Bu R, Ahmed M, Abubaker J, Balde V, Qadri Z, Ajarim D, Al-Dayel F, Hussain AR, Al-Kuraya KS (2011b) The biological and clinical impact of inhibition of NF-kappaB-initiated apoptosis in diffuse large B cell lymphoma (DLBCL). *J Pathol* **224**: 355–366.
- Beroukhi R, Mermel CH, Porter D, Wei G, Raychaudhuri S, Donovan J, Barretina J, Boehm JS, Dobson J, Urashima M, Mc Henry KT, Pinchback RM, Ligon AH, Cho YJ, Haery L, Greulich H, Reich M, Winckler W, Lawrence MS, Weir BA, Tanaka KE, Chiang DY, Bass AJ, Loo A, Hoffman C, Prensner J, Liefeld T, Gao Q, Yecies D, Signoretti S, Maher E, Kaye FJ, Sasaki H, Tepper JE, Fletcher JA, Taberner J, Baselga J, Tsao MS, Demicheli F, Rubin MA, Janne PA, Daly MJ, Nucera C, Levine RL, Ebert BL, Gabriel S, Rustgi AK, Antonescu CR, Ladanyi M, Letai A, Garraway LA, Loda M, Beer DG, True LD, Okamoto A, Pomeroy SL, Singer S, Golub TR, Lander ES, Getz G, Sellers WR, Meyerson M (2010) The landscape of somatic copy-number alteration across human cancers. *Nature* **463**: 899–905.
- Blume-Jensen P, Hunter T (2001) Oncogenic kinase signalling. *Nature* **411**: 355–365.
- Boland CR, Thibodeau SN, Hamilton SR, Sidransky D, Eshleman JR, Burt RW, Meltzer SJ, Rodriguez-Bigas MA, Fodde R, Ranzani GN, Srivastava S (1998) A National Cancer Institute Workshop on microsatellite instability for cancer detection and familial predisposition: development of international criteria for the determination of microsatellite instability in colorectal cancer. *Cancer Res* **58**: 5248–5257.
- Bridge JA, Kanamori M, Ma Z, Pickering D, Hill DA, Lydiatt W, Lui MY, Colleoni GW, Antonescu CR, Ladanyi M, Morris SW (2001) Fusion of the ALK gene to the clathrin heavy chain gene, CLTC, in inflammatory myofibroblastic tumor. *Am J Pathol* **159**: 411–415.
- Camp RL, Dolled-Filhart M, Rimm DL (2004) X-tile: a new bio-informatics tool for biomarker assessment and outcome-based cut-point optimization. *Clin Cancer Res* **10**: 7252–7259.
- Carvalho B, Postma C, Mongera S, Hopmans E, Diskin S, Van De Wiel MA, Van Criekinge W, Thas O, Matthai A, Cuesta MA, Terhaar Sive Droste JS, Craanen M, Schrock E, Ylstra B, Meijer GA (2009) Multiple putative oncogenes at the chromosome 20q amplicon contribute to colorectal adenoma to carcinoma progression. *Gut* **58**: 79–89.
- Chen Y, Takita J, Choi YL, Kato M, Ohira M, Sanada M, Wang L, Soda M, Kikuchi A, Igarashi T, Nakagawara A, Hayashi Y, Mano H, Ogawa S (2008) Oncogenic mutations of ALK kinase in neuroblastoma. *Nature* **455**: 971–974.
- Corao DA, Biegel JA, Coffin CM, Barr FG, Wainwright LM, Ernst LM, Choi JK, Zhang PJ, Pawel BR (2009) ALK expression in rhabdomyosarcomas: correlation with histologic subtype and fusion status. *Pediatr Dev Pathol* **12**: 275–283.
- Debelenko LV, Arthur DC, Pack SD, Helman LJ, Schrupp DS, Tsokos M (2003) Identification of CARS-ALK fusion in primary and metastatic lesions of an inflammatory myofibroblastic tumor. *Lab Invest* **83**: 1255–1265.
- Debelenko LV, Raimondi SC, Daw N, Shivakumar BR, Huang D, Nelson M, Bridge JA (2011) Renal cell carcinoma with novel VCL-ALK fusion: new representative of ALK-associated tumor spectrum. *Mod Pathol* **24**: 430–442.
- Debiec-Rychter M, Marynen P, Hagemeyer A, Pauwels P (2003) ALK-AT1C fusion in urinary bladder inflammatory myofibroblastic tumor. *Genes Chromosomes Cancer* **38**: 187–190.
- Del Grosso F, De Mariano M, Passoni L, Luksch R, Tonini GP, Longo L (2011) Inhibition of N-linked glycosylation impairs ALK phosphorylation and disrupts pro-survival signaling in neuroblastoma cell lines. *BMC Cancer* **11**: 525.
- Du XL, Hu H, Lin DC, Xia SH, Shen XM, Zhang Y, Luo ML, Feng YB, Cai Y, Xu X, Han YL, Zhan QM, Wang MR (2007) Proteomic profiling of proteins dysregulated in Chinese esophageal squamous cell carcinoma. *J Mol Med* **85**: 863–875.
- Gascoyne RD, Lamant L, Martin-Subero JI, Lestou VS, Harris NL, Muller-Hermelink HK, Seymour JF, Campbell LJ, Horsman DE, Auvigne I, Espinos E, Siebert R, Delsol G (2003) ALK-positive diffuse large B-cell lymphoma is associated with Clathrin-ALK rearrangements: report of 6 cases. *Blood* **102**: 2568–2573.
- George RE, Sanda T, Hanna M, Frohling S, Luther 2nd W, Zhang J, Ahn Y, Zhou W, London WB, McGrady P, Xue L, Zozulya S, Gregor VE, Webb TR, Gray NS, Gilliland DG, Diller L, Greulich H, Morris SW, Meyerson M, Look AT (2008) Activating mutations in ALK provide a therapeutic target in neuroblastoma. *Nature* **455**: 975–978.
- Grande E, Bolos MV, Arriola E (2011) Targeting oncogenic ALK: a promising strategy for cancer treatment. *Mol Cancer Ther* **10**: 569–579.
- Griffin CA, Hawkins AL, Dvorak C, Henkle C, Ellingham T, Perlman EJ (1999) Recurrent involvement of 2p23 in inflammatory myofibroblastic tumors. *Cancer Res* **59**: 2776–2780.
- Grob TJ, Heilenkotter U, Geist S, Paluchowski P, Wilke C, Jaenicke F, Quaaas A, Wilczak W, Choschick M, Sauter G, Lebeau A (2012) Rare oncogenic mutations of predictive markers for targeted therapy in triple-negative breast cancer. *Breast Cancer Res Treat* **134**: 561–567.
- Hernandez L, Pinyol M, Hernandez S, Bea S, Pulford K, Rosenwald A, Lamant L, Falini B, Ott G, Mason DY, Delsol G, Campo E (1999) TRK-fused gene (TFG) is a new partner of ALK in anaplastic large cell lymphoma producing two structurally different TFG-ALK translocations. *Blood* **94**: 3265–3268.
- Janoueix-Lerosey I, Lequin D, Brugieres L, Ribeiro A, De Pontual I, Combaret V, Raynal V, Puisieux A, Schleiermacher G, Pierron G, Valteau-Couanet D, Frebourg T, Michon J, Lyonnet S, Amiel J, Delattre O (2008) Somatic and germline activating mutations of the ALK kinase receptor in neuroblastoma. *Nature* **455**: 967–970.
- Jazji FR, Najafi Z, Malekzadeh R, Conrads TP, Ziaee AA, Abnet C, Yazdznbod M, Karkhane AA, Salekdeh GH (2006) Identification of squamous cell carcinoma associated proteins by proteomics and loss of beta tropomyosin expression in esophageal cancer. *World J Gastroenterol* **12**: 7104–7112.
- Jehan Z, Bavi P, Sultana M, Abubaker J, Bu R, Hussain A, Alsbeih G, Al-Sanea N, Abduljabbar A, Ashari LH, Alhomoud S, Al-Dayel F, Uddin S, Al-Kuraya KS (2009) Frequent PIK3CA gene amplification and its clinical significance in colorectal cancer. *J Pathol* **219**: 337–346.
- Jehan Z, Siraj AK, Abubaker J, Ruiz C, Simon R, Sultana M, Uddin S, Bavi P, Hussain A, Razack S, Ezzat A, Al-Dayel F, Sauter G, Al-Kuraya KS (2008) Distinct gene expression profiles: nodal versus extranodal diffuse large B-cell lymphoma. *Oncology* **75**: 71–80.
- Katayama R, Khan TM, Benes C, Lifshits E, Ebi H, Rivera VM, Shakespeare WC, Iafrate AJ, Engelman JA, Shaw AT (2011) Therapeutic strategies to overcome crizotinib resistance in non-small cell lung cancers harboring the fusion oncogene EML4-ALK. *Proc Natl Acad Sci USA* **108**: 7535–7540.
- Kelleher FC, McDermott R (2010) The emerging pathogenic and therapeutic importance of the anaplastic lymphoma kinase gene. *Eur J Cancer* **46**: 2357–2368.
- Kwak EL, Bang YJ, Camidge DR, Shaw AT, Solomon B, Maki RG, Ou SH, Dezube BJ, Janne PA, Costa DB, Varella-Garcia M, Kim WH, Lynch TJ, Fidias P, Stubbs H, Engelman JA, Sequist LV, Tan W, Gandhi L, Mino-Kenudson M, Wei GC, Shreeve SM, Ratain MJ, Settleman J, Christensen JG, Haber DA, Wilner K, Salgia R, Shapiro GI, Clark JW, Iafrate AJ (2010) Anaplastic lymphoma kinase inhibition in non-small-cell lung cancer. *N Engl J Med* **363**: 1693–1703.
- La Madrid AM, Campbell N, Smith S, Cohn SL, Salgia R (2012) Targeting ALK: a promising strategy for the treatment of non-small cell lung cancer, non-Hodgkin's lymphoma, and neuroblastoma. *Target Oncol* **7**: 199–210.
- Lamant L, Dastugue N, Pulford K, Delsol G, Mariame B (1999) A new fusion gene TPM3-ALK in anaplastic large cell lymphoma created by a (1;2)(q25;p23) translocation. *Blood* **93**: 3088–3095.
- Lamant L, Gascoyne RD, Duplantier MM, Armstrong F, Raghav A, Chhanabhai M, Rajcan-Separovic E, Raghav J, Delsol G, Espinos E (2003) Non-muscle myosin heavy chain (MYH9): a new partner fused to ALK in anaplastic large cell lymphoma. *Genes Chromosomes Cancer* **37**: 427–432.
- Lawrence B, Perez-Atayde A, Hibbard MK, Rubin BP, Dal Cin P, Pinkus JL, Pinkus GS, Xiao S, Yi ES, Fletcher CD, Fletcher JA (2000) TPM3-ALK and



- TPM4-ALK oncogenes in inflammatory myofibroblastic tumors. *Am J Pathol* **157**: 377–384.
- Lin E, Li L, Guan Y, Soriano R, Rivers CS, Mohan S, Pandita A, Tang J, Modrusan Z (2009) Exon array profiling detects EML4-ALK fusion in breast, colorectal, and non-small cell lung cancers. *Mol Cancer Res* **7**: 1466–1476.
- Lipson D, Capelletti M, Yelensky R, Otto G, Parker A, Jarosz M, Curran JA, Balasubramanian S, Bloom T, Brennan KW, Donahue A, Downing SR, Frampton GM, Garcia L, Juhn F, Mitchell KC, White E, White J, Zwirko Z, Peretz T, Nechushtan H, Soussan-Gutman L, Kim J, Sasaki H, Kim HR, Park SI, Ercan D, Sheehan CE, Ross JS, Cronin MT, Janne PA, Stephens PJ (2012) Identification of new ALK and RET gene fusions from colorectal and lung cancer biopsies. *Nat Med* **18**: 382–384.
- Ma Z, Hill DA, Collins MH, Morris SW, Sumegi J, Zhou M, Zuppan C, Bridge JA (2003) Fusion of ALK to the Ran-binding protein 2 (RANBP2) gene in inflammatory myofibroblastic tumor. *Genes Chromosomes Cancer* **37**: 98–105.
- Mino-Kenudson M, Chirieac LR, Law K, Hornick JL, Lindeman N, Mark EJ, Cohen DW, Johnson BE, Janne PA, Iafrate AJ, Rodig SJ (2010) A novel, highly sensitive antibody allows for the routine detection of ALK-rearranged lung adenocarcinomas by standard immunohistochemistry. *Clin Cancer Res* **16**: 1561–1571.
- Morris SW, Kirstein MN, Valentine MB, Dittmer KG, Shapiro DN, Saltman DL, Look AT (1994) Fusion of a kinase gene, ALK, to a nucleolar protein gene, NPM, in non-Hodgkin's lymphoma. *Science* **263**: 1281–1284.
- Nitta H, Tsuta K, Yoshida A, Ho SN, Kelly BD, Murata LB, Kosmeder J, White K, Ehser S, Towne P, Schemp C, McElhinny A, Ranger-Moore J, Bieniarz C, Singh S, Tsuda H, Grogan TM (2013) New methods for ALK status diagnosis in non-small-cell lung cancer: an improved ALK immunohistochemical assay and a new, brightfield, dual ALK IHC-*in situ* hybridization assay. *J Thorac Oncol* **8**: 1019–1031.
- Palmer RH, Vernersson E, Grabbe C, Hallberg B (2009) Anaplastic lymphoma kinase: signalling in development and disease. *Biochem J* **420**: 345–361.
- Panagopoulos I, Nilsson T, Domanski HA, Isaksson M, Lindblom P, Mertens F, Mandahl N (2006) Fusion of the SEC31L1 and ALK genes in an inflammatory myofibroblastic tumor. *Int J Cancer* **118**: 1181–1186.
- Perez-Pinera P, Garcia-Suarez O, Menendez-Rodriguez P, Mortimer J, Chang Y, Astudillo A, Deuel TF (2007) The receptor protein tyrosine phosphatase (RPTP)beta/zeta is expressed in different subtypes of human breast cancer. *Biochem Biophys Res Commun* **362**: 5–10.
- Pfaffl MW, Horgan GW, Dempfle L (2002) Relative expression software tool (REST) for group-wise comparison and statistical analysis of relative expression results in real-time PCR. *Nucleic Acids Res* **30**: e36.
- Preusser M, Berghoff AS, Ilhan-Mutlu A, Magerle M, Dinhof C, Widhalm G, Dieckmann K, Marosi C, Wohrer A, Hackl M, Zochbauer-Muller S, von Deimling A, Schoppmann SF, Zielinski CC, Streubel B, Birner P (2013) ALK gene translocations and amplifications in brain metastases of non-small cell lung cancer. *Lung Cancer* **80**(3): 278–283.
- Rooney PH, Boonsong A, McKay JA, Marsh S, Stevenson DA, Murray GI, Curran S, Haites NE, Cassidy J, McLeod HL (2001) Colorectal cancer genomics: evidence for multiple genotypes which influence survival. *Br J Cancer* **85**: 1492–1498.
- Salido M, Pijuan L, Martinez-Aviles L, Galvan AB, Canadas I, Rovira A, Zanui M, Martinez A, Longaron R, Sole F, Serrano S, Bellosillo B, Wynes MW, Albanell J, Hirsch FR, Arriola E (2011) Increased ALK gene copy number and amplification are frequent in non-small cell lung cancer. *J Thorac Oncol* **6**: 21–27.
- Schoppmann SF, Streubel B, Birner P (2013) Amplification but not translocation of anaplastic lymphoma kinase is a frequent event in oesophageal cancer. *Eur J Cancer* **49**: 1876–1881.
- Shimura K, Kageyama S, Tao H, Bunai T, Suzuki M, Kamo T, Takamochi K, Suzuki K, Tanahashi M, Niwa H, Ogawa H, Sugimura H (2008) EML4-ALK fusion transcripts, but no NPM-, TPM3-, CLTC-, ATIC-, or TFG-ALK fusion transcripts, in non-small cell lung carcinomas. *Lung Cancer* **61**: 163–169.
- Soda M, Choi YL, Enomoto M, Takada S, Yamashita Y, Ishikawa S, Fujiwara S, Watanabe H, Kurashina K, Hatanaka H, Bando M, Ohno S, Ishikawa Y, Aburatani H, Niki T, Sohara Y, Sugiyama Y, Mano H (2007) Identification of the transforming EML4-ALK fusion gene in non-small-cell lung cancer. *Nature* **448**: 561–566.
- Sugawara E, Togashi Y, Kuroda N, Sakata S, Hatano S, Asaka R, Yuasa T, Yonese J, Kitagawa M, Mano H, Ishikawa Y, Takeuchi K (2012) Identification of anaplastic lymphoma kinase fusions in renal cancer: large-scale immunohistochemical screening by the intercalated antibody-enhanced polymer method. *Cancer* **118**: 4427–4436.
- Sun JM, Choi YL, Won JK, Hirsch FR, Ahn JS, Ahn MJ, Park K (2012) A dramatic response to crizotinib in a non-small-cell lung cancer patient with IHC-positive and FISH-negative ALK. *J Thorac Oncol* **7**: e36–e38.
- Takagi D, Tatsumi Y, Yokochi T, Takatori A, Ohira M, Kamijo T, Kondo S, Fujii Y, Nakagawara A (2013) Novel adaptor protein Shf interacts with ALK receptor and negatively regulates its downstream signals in neuroblastoma. *Cancer Sci* **104**: 563–572.
- Takeuchi K, Choi YL, Togashi Y, Soda M, Hatano S, Inamura K, Takada S, Ueno T, Yamashita Y, Satoh Y, Okumura S, Nakagawa K, Ishikawa Y, Mano H (2009) KIF5B-ALK, a novel fusion oncogene identified by an immunohistochemistry-based diagnostic system for ALK-positive lung cancer. *Clin Cancer Res* **15**: 3143–3149.
- Takeuchi K, Soda M, Togashi Y, Ota Y, Sekiguchi Y, Hatano S, Asaka R, Noguchi M, Mano H (2011) Identification of a novel fusion, SQSTM1-ALK, in ALK-positive large B-cell lymphoma. *Haematologica* **96**: 464–467.
- Takeuchi K, Soda M, Togashi Y, Suzuki R, Sakata S, Hatano S, Asaka R, Hamanaka W, Ninomiya H, Uehara H, Lim Choi Y, Satoh Y, Okumura S, Nakagawa K, Mano H, Ishikawa Y (2012) RET, ROS1 and ALK fusions in lung cancer. *Nat Med* **18**: 378–381.
- Thunnissen E, Bubendorf L, Dietel M, Elmberger G, Kerr K, Lopez-Rios F, Moch H, Olszewski W, Pauwels P, Penault-Llorca F, Rossi G (2012) EML4-ALK testing in non-small cell carcinomas of the lung: a review with recommendations. *Virchows Arch* **461**: 245–257.
- Tuma RS (2012) ALK gene amplified in most inflammatory breast cancers. *J Natl Cancer Inst* **104**: 87–88.
- van Gaal JC, Flucke UE, Roeffen MH, De Bont ES, Sleijfer S, Mavinkurve-Groothuis AM, Suurmeijer AJ, van der Graaf WT, Versleijen-Jonkers YM (2012) Anaplastic lymphoma kinase aberrations in rhabdomyosarcoma: clinical and prognostic implications. *J Clin Oncol* **30**: 308–315.

This work is published under the standard license to publish agreement. After 12 months the work will become freely available and the license terms will switch to a Creative Commons Attribution-NonCommercial-Share Alike 3.0 Unported License.

Supplementary Information accompanies this paper on British Journal of Cancer website (<http://www.nature.com/bjc>)