

**OPEN ACCESS** 

For entire Editorial Board visit : http://www.surgicalneurologyint.com Ather Enam, M.D., Aga Khan University, Karachi, Sindh, Pakistan

# Case Report

# Resolution of symptomatic secondary empty sella syndrome following lumbar-peritoneal shunt

Waseem Mehmood Nizamani, Mubbashira Siddiqui<sup>1</sup>, Sehrish Nizar Ali Momin<sup>2</sup>, Muhammad Waqas<sup>3</sup>, Rashid Jooma<sup>3</sup>

Departments of Radiology, <sup>1</sup>Medicine, <sup>2</sup>Surgery and <sup>3</sup>Neurosurgery, The Aga Khan University Hospital, Karachi, Pakistan

E-mail: Waseem Mehmood Nizamani - dr\_waseemayub@hotmail.com; Mubbashira Siddiqui - mobi.siddiqui@gmail.com; Sehrish Nizar Ali Momin - sehrish.nizar@yahoo.com; Muhammad Waqas - shaiq\_waqas@hotmail.com; \*Rashid Jooma - rashid.jooma@aku.edu \*Corresponding author

Received: 25 September 17 Accepted: 05 March 18 Published: 05 April 18

### Abstract

**Background:** Post-surgical empty sella is related to the removal of pituitary tumors either from the transcranial or transphenoidal route, rendering diaphragma sellae incompetent at the end of the procedure. This subsequently leads to herniation of the third ventricle and optic apparatus into the empty sella. Studies have shown that in 50% of the cases, individuals with primary and secondary empty sella syndrome have developed defects in the visual fields. Benign increased intracranial pressure, cerebrospinal rhinorrhea, papilledema, and abnormalities affecting visual acuity may also occur as a result of empty sella.

**Case Description:** This case report discusses a rare treatment option for the symptomatic secondary empty sella syndrome. Patient underwent lumbar drain placement and that resulted in astonishingly significant improvement in vision. Keeping in view the beneficial effect of lumbar drain, lumbar-peritoneal (LP) shunt was inserted which showed drastic improvement in vision.

**Conclusion:** The surgical outcome of symptomatic cases of ESS is favorable. Various common surgical options were reported in literature; however, we have discussed an unconventional surgical option with an impressive outcome.



Access this article online

Website:

Key Words: Empty sella turcica, optic chiasma, pituitary adenoma, visual fields

## **INTRODUCTION**

Post-surgical empty sella is related to the removal of pituitary tumors either from the transcranial or transphenoidal route, rendering diaphragma sellae incompetent at the end of the procedure.<sup>[1]</sup> This subsequently leads to herniation of the third ventricle and optic apparatus into the empty sella.<sup>[1,2]</sup> Studies have shown that in 50% of the cases, individuals with primary and secondary empty sella syndrome have developed defects in the visual fields.<sup>[2]</sup> Benign increased intracranial pressure, cerebrospinal rhinorrhea, papilledema, and abnormalities affecting visual acuity may also occur as a result of empty sella.<sup>[1,2]</sup> In this report we have described the case of a patient who developed empty sella syndrome after transsphenoidal surgery. She presented with

For reprints contact: reprints@medknow.com

How to cite this article: Nizamani WM, Siddiqui M, Ali Momin SN, Waqas M, Jooma R. Resolution of symptomatic secondary empty sella syndrome following lumbar-peritoneal shunt. Surg Neurol Int 2018;9:72. http://surgicalneurologyint.com/Resolution-of-symptomatic-secondary-empty-sella-syndrome-following-lumbar-peritoneal-shunt/

This is an open access journal, and articles are distributed under the terms of the Creative Commons Attribution-NonCommercial-ShareAlike 4.0 License, which allows others to remix, tweak, and build upon the work non-commercially, as long as appropriate credit is given and the new creations are licensed under the identical terms.

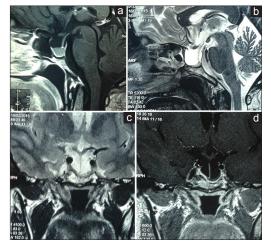

Figure 1: (a) Presurgical contrast enhanced TI Sagittal MR image of the pituitary gland showing macroadenoma. Post surgical images (b) Sagittal T2 (c) Coronal T2 and (d) Post contrast TI weighted Coronal images of the pituitary gland showing residual gland and evident empty sella turcica with downward herniation of optic chiasm and suprasellar structures

profound visual impairment. She was treated successfully using a lumbo-peritoneal shunt.

#### **CASE REPORT**

A 51-year-old lady was admitted in Aga Khan University Hospital, Karachi, with complaints of headache and blurring of vision. She was diagnosed as having pituitary macroadenoma [Figure 1a] 8 months back for which she underwent endoscopic pituitary adenoma resection. The patient had persistent generalized headache that ameliorated on head elevation up to 40°-45° and got worse in the morning. It was associated with phonophobia but not associated with nausea or vomiting. She had bitemporal hemianopia with decreased visual acuity in both eyes. The symptoms got worsened following surgery. She also developed increased urinary frequency post-operatively. Other than pituitary macroadenoma resection, the patient underwent partial thyroidectomy for a solitary nodule in 2000 (euthyroid), and hysterectomy in 2001 due to dysfunctional uterine bleeding. She had a medical history of hepatitis C treatment with interferon 10 years back. Currently, she is on selective serotonin reuptake inhibitor (SSRI), desmopressin nasal spray, and certain analgesics. An examination showed significant bitemporal hemianopia without papilloedema. Higher mental functions and motor and sensory examination were unremarkable. Cranial nerves were all intact. Magnetic resonance imaging (MRI) of the brain showed evident empty sella turcica with downward herniation of optic chiasm [Figure 1b-d]. The patient was planned for lumbar drain insertion to lower down intracranial pressure (ICP) which would help in ameliorating downward herniation of optic chiasm. The opening pressure of more than 35 cm of H<sub>2</sub>O was measured.

http://www.surgicalneurologyint.com/content/9/1/72

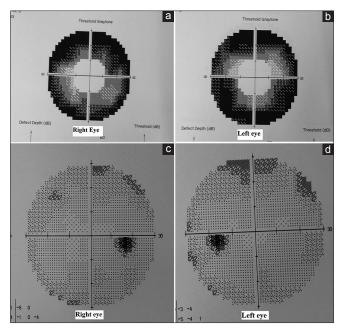

Figure 2: (a and b) Right and left eye visual field before LP shunt insertion (c and d) Right and left eye Visual field after LP shunt insertion. Visual field testing results obtained showed dramatic improvement of the preprocedural visual field defects

The outcome of the intervention was noticed soon after the surgery with transient improvement in vision. For long-term outcome, lumbar-peritoneal (LP) shunt was placed after a period of 1 month which resulted in both subjective and objective improvement in visual acuity [Figures 2 and 3]. Inclusively, associated diabetes insipidus got better.

#### DISCUSSION

This case report highlights a rare treatment option for the symptomatic secondary empty sella syndrome resulting from post-surgical pituitary resection. Various studies have mentioned ways to prevent downward herniation of optic chiasma that have been resulting in visual defects in subjects. Around 50% of patients show visual field defects associated with both primary and secondary empty sella syndromes.<sup>[1]</sup> Visual alterations may be due to traction on the chiasm or involvement of chiasmal blood vessels. In secondary empty sella syndrome, the incidence is much higher because of the underlying sellar pathology. Clinically, the patients complain about clouding of vision, color vision defects, photophobia, and various visual field defects (bitemporal hemi- or quadrantanopia, generalized field constriction, quadrine constriction, central scotoma, homonymous hemiachromatopsia mimicking the lesion in patients with a suprasellar pituitary tumor).<sup>[2]</sup> Secondary empty sella has been noted to follow the below:

- a. Sellar or parasellar surgery
- b. Radiation therapy for an intrasellar expansion
- c. Bromocriptine therapy for a pituitary adenoma.

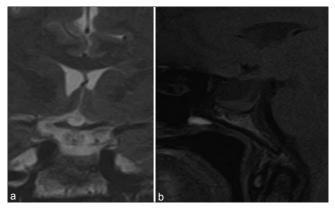

Figure 3: (a and b) T1 and T2 weight MR images from the sellar region following Lumbar-Peritoneal shunt procedure shows a reversal of chiasmatic herniation and reduction in the degree of empty sella turcica

Radiation-induced vascular changes or strangulation of the optic nerves or chiasm are thought to compromise local blood flow. Downward herniation of the optic pathways is present in the majority of cases.<sup>[5]</sup> Several materials have been suggested for filling the sellar space and reconstruction of the sellar floor. They include bioabsorbable materials, muscle, fat, dural substitutes, cartilage, bone fragments, ceramic substances, titanium plates, and others.<sup>[3,4]</sup> The surgical process of propping up the optic chiasm is called chiasmopexy, which includes inserting muscle, cartilage, or silicone sponge under optic chiasm, packing the sella with fat, muscle, or cartilage to elevate the pituitary gland, pituitary stalk, and chiasm and transsphenoidal placement of a detachable balloon.<sup>[6]</sup> Lumbar drain insertion has a mechanism of reducing the cerebrospinal fluid (CSF) pressure that may build up and contribute in downward optic chaisma herniation.

The ultimate possible improvement in symptoms of a patient with secondary empty sella syndrome is placing ventriculoperitoneal shunt for long-term beneficial effects.

#### **Declaration of patient consent**

The authors certify that they have obtained all appropriate patient consent forms. In the form the patient(s) has/have given his/her/their consent for his/her/their images and other clinical information to be reported in the journal. The patients understand that their names and initials will not be published and due efforts will be made to conceal their identity, but anonymity cannot be guaranteed.

#### **Financial support and sponsorship** Nil.

#### **Conflicts of interest**

There are no conflicts of interest.

#### REFERENCES

- Fouad W. Review of empty sella syndrome and its surgical management. Alexandria J Med 2011;47:139-47.
- Guinto G, del Valle R, Nishimura E, Mercado M, Nettel B, Salazar F.Primary empty sella syndrome: The role of visual system herniation. Surg Neurol 2002;58:42-7.
- Kaptain GJ, Vincent DA, Laws Jr ER. Cranial base reconstruction after transsphenoidal surgery with bioabsorbable implants: Technical note. Neurosurgery 2001;48:232-4.
- Seiler RW, Mariani L. Sellar reconstruction with resorbable Vicryl patches, gelatin foam, and fibrin glue in transsphenoidal surgery: A 10-year experience with 376 patients. J Neurosurg 2000;93:762-5.
- Thomé C, Zevgaridis D. Delayed visual deterioration after pituitary surgery-a review introducing the concept of vascular compression of the optic pathways. Acta Neurochir (Wien) 2004;146:1131-5; discussion 1135-6.
- Cybulski GR, Stone JL, Geremia G, Anson J. Intrasellar balloon inflation for treatment of symptomatic empty sella syndrome. Neurosurgery 1989;24:105-9.