

# Sprouting and intussusceptive angiogenesis in postpneumonectomy lung growth: mechanisms of alveolar neovascularization

Maximilian Ackermann · Jan P. Houdek · Barry C. Gibney · Alexandra Ysasi · Willi Wagner · Janeil Belle · Johannes C. Schittny · Frieder Enzmann · Akira Tsuda · Steven J. Mentzer · Moritz A. Konerding

Received: 28 May 2013 / Accepted: 7 October 2013 / Published online: 23 October 2013  
© The Author(s) 2013. This article is published with open access at Springerlink.com

**Abstract** In most rodents and some other mammals, the removal of one lung results in compensatory growth associated with dramatic angiogenesis and complete restoration of lung capacity. One pivotal mechanism in neo-alveolarization is neovascularization, because without angiogenesis new alveoli can not be formed. The aim of this study is to image and analyze three-dimensionally the different patterns of neovascularization seen following pneumonectomy in mice on a sub-micron-scale. C57/BL6

mice underwent a left-sided pneumonectomy. Lungs were harvested at various timepoints after pneumonectomy. Volume analysis by microCT revealed a striking increase of 143 percent in the cardiac lobe 14 days after pneumonectomy. Analysis of microvascular corrosion casting demonstrated spatially heterogenous vascular densities which were in line with the perivascular and subpleural compensatory growth pattern observed in anti-PCNA-stained lung sections. Within these regions an expansion of the vascular plexus with increased pillar formations and sprouting angiogenesis, originating both from pre-existing bronchial and pulmonary vessels was observed. Also, type II pneumocytes and alveolar macrophages were seen to participate actively in alveolar neo-angiogenesis after pneumonectomy. 3D-visualizations obtained by high-resolution synchrotron radiation X-ray tomographic microscopy showed the appearance of double-layered vessels and bud-like alveolar baskets as have already been described in normal lung development. Scanning electron microscopy data of microvascular architecture also revealed a replication of perialveolar vessel networks through septum formation as already seen in developmental alveolarization. In addition, the appearance of pillar formations and duplications on alveolar entrance ring vessels in mature alveoli are indicative of vascular remodeling. These findings indicate that sprouting and intussusceptive angiogenesis are pivotal mechanisms in adult lung alveolarization after pneumonectomy. Various forms of developmental neoalveolarization may also be considered to contribute in compensatory lung regeneration.

Maximilian Ackermann and Jan P. Houdek have contributed equally to this work.

**Electronic supplementary material** The online version of this article (doi:10.1007/s10456-013-9399-9) contains supplementary material, which is available to authorized users.

M. Ackermann · J. P. Houdek · W. Wagner ·  
M. A. Konerding (✉)  
Institute of Functional and Clinical Anatomy, University  
Medical Center of the Johannes Gutenberg-University Mainz,  
55128 Mainz, Germany  
e-mail: konerdin@uni-mainz.de

B. C. Gibney · A. Ysasi · J. Belle · S. J. Mentzer  
Laboratory of Adaptive and Regenerative Biology, Brigham and  
Women's Hospital, Harvard Medical School, Boston, MA, USA

J. C. Schittny  
Institute of Anatomy, University of Bern, Bern, Switzerland

F. Enzmann  
Computer Tomography Lab, Institute of Geosciences, Johannes  
Gutenberg-University Mainz, Mainz, Germany

A. Tsuda  
Molecular and Integrative Physiological Sciences, Harvard  
School of Public Health, Boston, MA, USA

**Keywords** Intussusceptive angiogenesis ·  
Pneumonectomy · Septal alveolarization · Corrosion  
cast · Synchrotron radiation tomographic microscopy ·  
Lung surgery

## Introduction

In 2010, more than 50 million individuals worldwide were suffering from life-threatening end-stage lung diseases in the US alone, with 240,000 patients undergoing lung surgery [1, 2]. In contrast to humans, pneumonectomy in small laboratory animals results in compensatory lung growth with complete restoration of the lung capacity [3]. In humans, recent evidence suggests that compensatory growth may occur—but the time course is months to years rather than days to weeks [4]. One key element of this regenerative process is lung angiogenesis during the formation of new alveoli. New blood vessel formation after pneumonectomy shows many parallels to angiogenesis during normal lung development [5]. Between birth and adolescence in lung development, a 23-fold increase in the lung volume becomes apparent. Lung microvasculature grows even more: capillary volume increases by a factor of 35. The development of the alveolar capillary meshwork is a complex morphogenetic process requiring not only blood vessel and alveolus construction, but also the efficient matching of ventilation and blood flow.

In a previous paper on post-pneumonectomy lung growth we focused on the time course and distribution of proliferation and gene transcription [5]. These studies revealed heterogeneously distributed cell proliferation and gene transcription in the various lung lobes which peaked 6 days after pneumonectomy [5]. The highest activities were seen in the cardiac lobe of the right lung which was shifted into the empty left pleural cavity and the subpleural regions. We concluded that the heterogeneities were most likely attributable to the differences in local mechanical stretch load. Stretch appears to play a central role in the growth and development of many organs, particularly in the lung. Moreover, micromechanical stretch, shear-stress and changes in blood flow are assumed to be decisive factors in pulmonary angiogenesis besides the roles of various pro-angiogenic growth factors (e.g., VEGF, FGF, and PDGF) [6, 7].

Blood vessel growth can take place either by sprouting or by non-sprouting, intussusceptive angiogenesis. The latter is a well-characterized morphogenetic process which can be observed during growth and remodeling of pre-existing networks [8, 9]. A distinguishing anatomic feature of intussusceptive angiogenesis is the intussusceptive pillar. The intussusceptive pillar is a 1–5  $\mu\text{m}$  [10] transvascular tissue bridge that spans the vessel lumen; its small size typically requires corrosion casting and scanning electron microscopy (SEM) or synchrotron radiation-based tomographic microscopy (SRXTM) for visualization. Physical expansion or growth of the pillar along the vessel axis between two branching points divides the lumen, resulting in vascular duplication. In contrast to sprouting angiogenesis, intussusceptive angiogenesis is a rapid recovery adaption of existing

microvascular network that does not rely solely on immediate endothelial cell proliferation, but instead emerges due to a reorganization of endothelial cells and the invasion of endothelial precursor cells. In a previous paper [5] we have already provided evidence of the involvement of both sprouting and intussusceptive angiogenesis during post-pneumonectomy lung growth [5].

In the present report, we have investigated the different mechanisms of angiogenesis originating from pre-existing bronchial and pulmonary vessels in compensatory neoalveolarization after pneumonectomy in mice on a submicron-scale.

## Methods

### Animals

A total of 72 C57/B6 mice (Charles River Laboratories, Sulzfeld, Germany), 8–12 weeks old, housed in an approved animal care facility with 12-h light/dark cycles were used in the experiments. Food and water were provided ad libitum. The care of the animals was consistent with legal guidelines and was approved by the Institutional Animal Care and Use Committee of Rhineland-Palatinate (Koblenz, Germany).

### Pneumonectomy

Animals were anesthetized with an intraperitoneal injection of ketamine 100 mg/kg (Pfizer, Berlin, Germany) and Xylazine 6 mg/kg (Bayer, Leverkusen, Germany). The glottis was directly visualized and intubation carried out with a 20G catheter (B. Braun, Melsungen, Germany) connected to a Harvard rodent ventilator (Harvard Apparatus, Holliston, MA, USA) at 200 beats per min, 10 ml/kg, and a positive end-expiratory pressure of 2 cm H<sub>2</sub>O with a pressure-limited constant flow profile of 30 cm H<sub>2</sub>O. The pneumonectomy was performed through a left 5th intercostal space thoracotomy. With minimal manipulation of the lung, the hilum was ligated en bloc with a 5-0 surgical silk tie (Ethicon, Norderstedt, Germany). The entire left lung distal to the hilar ligature was excised, the lung removed, and the thoracotomy closed with interrupted 5-0 silk sutures (Ethicon). Once spontaneous muscle activity returned, the animal was extubated and transferred to a warming cage. Sham pneumonectomy involved an identical left thoracotomy incision and closure without surgical manipulation of the left lung. Lungs were harvested 0, 3, 5, 7, 9, 14, and 21 days after pneumonectomy.

### Scanning electron microscopy

After systemic heparinization with 2,000 U/kg heparin IP, the mice were thoracotomized in deep anesthesia. The

pulmonary artery was cannulated through the right ventricle with an olive-tipped cannula and perfused with 5 ml of 37 °C saline, followed by 5 ml of a buffered 2.5 % glutaraldehyde solution (Sigma Aldrich, Munich, Germany) at pH 7.40. After casting of the microcirculation with 3 ml of the polyurethane-based casting resin PU4ii (vasQtec, Zurich, Switzerland) and caustic digestion, the microvascular corrosion casts were imaged after coating with gold in an argon atmosphere with a Philips ESEM XL30 scanning electron microscope (Philips, Eindhoven, Netherlands). Stereopair images were obtained by using tilt angles of 6°.

### MicroCT

CT scans alone were obtained with a GE eXplore 120 CT scanner at 50  $\mu\text{m}/\text{pixel}$  resolution. The serial DICOM images were exported for use in custom-made finite element software, as previously described [11]. 3D finite element geometric models of the murine lung pre- and

post-pneumonectomy underwent volume analysis as previously described by Filipovic et. al [12].

### Synchrotron radiation tomographic microscopy

The samples were scanned at an X-ray wavelength of 1 Å (corresponding to an energy of 12.398 keV) at the microtomography station of the Materials Science Beamline at the Swiss Light Source of the Paul Scherrer Institut (Villigen, Switzerland). The monochromatic X-ray beam ( $\Delta E/E = 0.014\%$ ) was tailored by a slits system to a profile of  $1.4^2 \text{ mm}^2$ . After penetration of the sample, X-rays were converted into visible light by a thin Ce-doped YAG scintillator screen (Crismatec Saint-Gobain, Nemours, France). Projection images were further magnified by diffraction-limited microscope optics and finally digitalized by a high-resolution CCD camera (Photonic Science, East Sussex, United Kingdom). For the tissue samples, the optical magnification was set to  $\times 10$ , vascular casts were scanned without binning with an optical magnification,



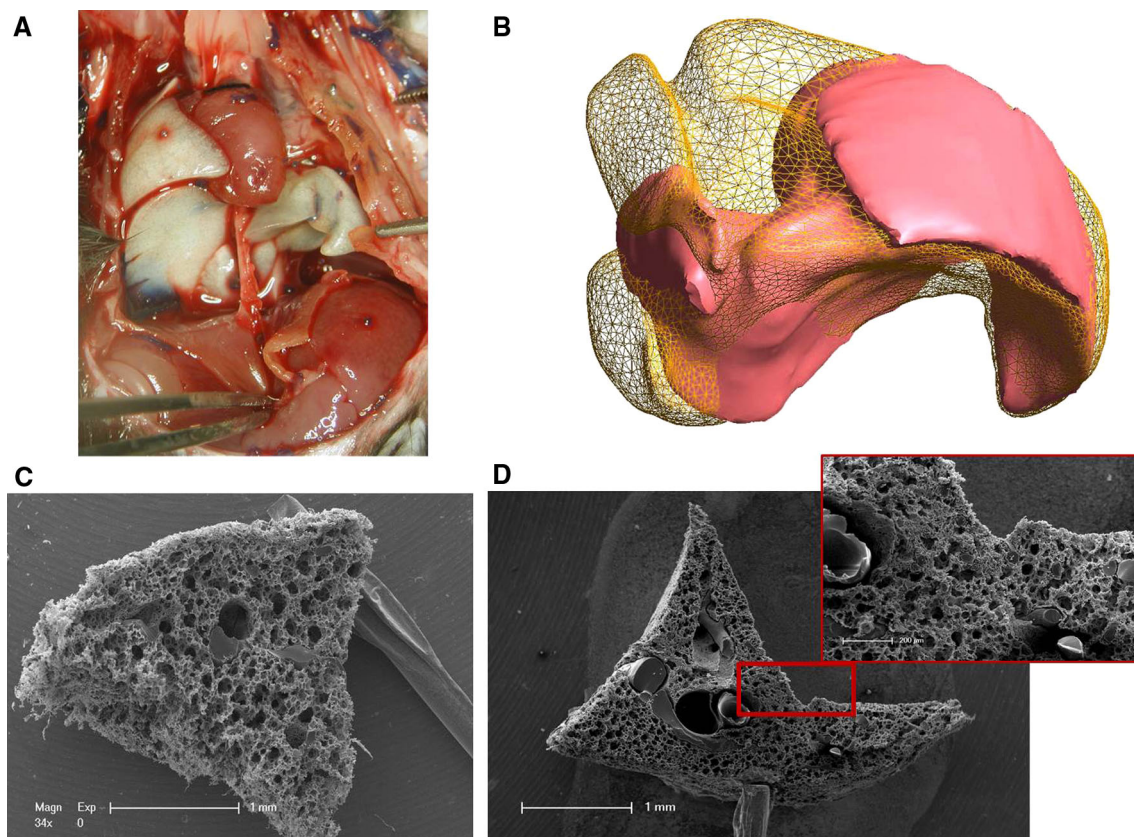

**Fig. 1** Compensatory lung growth in the cardiac lobe. Left pneumonectomy in mice results in compensatory growth of the right lung. The cardiac lobe in particular extends dramatically into the left pleural cavity enabling restoration of the vital capacity within 21 days. **a** The cardiac lobe fills out the left pleural cavity almost completely, already 14 days after surgery. **b** Finite element reconstructions of the cardiac lobe originating from microCT data reveal an

increase of 143 percent in volume 14 days after pneumonectomy. Reconstruction created by Nenad Filipovic, University of Kragujevac, Serbia. **c, d** Contrary to the vasculature of control cardiac lobes (**c**), low power SEM images of microvascular corrosion casts showing heterogeneous vascular densities and distributions 7 days after surgery



resulting in a voxel size  $0.7^3 \mu\text{m}^3$ . For each measurement, 1,001 projections were acquired along with dark and periodic flat field images at an integration time of 4 s each without binning. Data were postprocessed and rearranged into flat field-corrected sinograms online. Reconstruction of the volume of interest was performed on a 16-node Linux PC Farm (Pentium 4, 2.8 GHz, 512 megabytes RAM) using highly optimized filtered back-projection. A global thresholding approach was used for surface rendering. For 3-D visualization and surface rendering, Amira software (Burlington, MA, USA) was installed on an Athlon 64 3500-based computer.

### Light and transmission electron microscopy

Lungs designated for microscopy were harvested after cannulation of the trachea. The tissue was fixed by instillation of 2.5 % buffered glutaraldehyde into the bronchial system followed by the instillation of 50 % Tissue-Tek® O.C.T.™ (Fisher Scientific, Schwerte, Germany) in saline. Post-fixation samples of the cardiac lobe were harvested and processed according to standard protocols and embedded in Epon (Serva, Heidelberg, Germany). Semi-thin sections ( $0.5 \mu\text{m}$ ) were stained with toluidine blue (Sigma Aldrich, Munich, Germany) and analysed with a Zeiss Axiophot



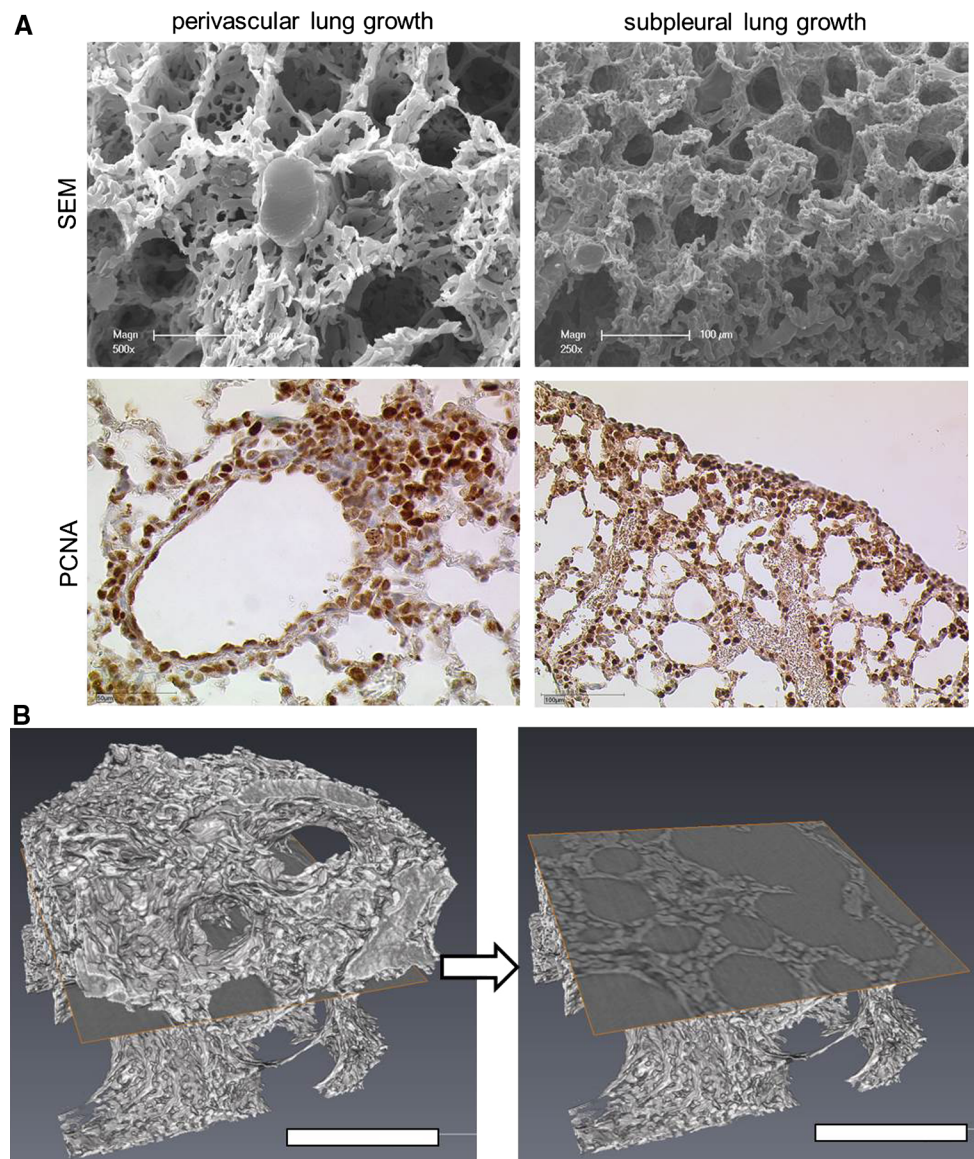

**Fig. 2** Spatial growth pattern of cardiac lobe. **a** The spatial heterogeneity of different lung growth can be seen in SEM-images of microvascular corrosion casts (*above*) and anti-PCNA-staining (*below*): perivascular lung growth located mainly in central parts of

the lung (*left panel*) and subpleural lung growth (*right panel*) containing numerous anastomoses with pleural vessels. **b** High resolution synchrotron radiation tomography revealed the compact zones of vascular growth upon cross-section. *Bar* = 100 μm



microscope (Zeiss, Oberkochen, Germany). 700 Å ultrathin sections were analysed using a Leo 906 digital transmission electron microscope (Leo, Oberkochen, Germany).

## Results

### Compensatory lung growth in the cardiac lobe

The removal of the left lung results in a compensatory growth of the right lung with the highest activity in the cardiac lobe that expands dramatically in the left pleural chest (Fig. 1a). MicroCT measurements of different volumes of the cardiac lobe after pneumonectomy showed a steep augmentation of 143 % on day 14 as a result of the high increase in proliferation that peaks on day six after pneumonectomy as detailed in our previous work. Spatial visualization of the increase in cardiac lobe by finite element reconstructions showed a volume uptake from the

regions close to the heart towards the chest wall (Fig. 1b). SEM evaluation of microvascular corrosion casts demonstrated a heterogeneous distribution of vascular growth spots which were highly evident in the indentation close to the heart (Fig. 1c, d).

### Spatial growth heterogeneity

A comparative evaluation of microvascular corrosion casts with anti-PCNA stained lung slides illustrates the spatial coherence of regenerative capillary growth after pneumonectomy (Fig. 2). Thus, a concentric perivascular growth pattern is evident, mostly in central parts of the cardiac lobe, whereas in peripheral zones a dynamic growth pattern can be observed in subpleural areas of the cardiac lobe. Hereby, a large number of anastomoses interconnect the pleural plexus with marginal vessels. As shown in Fig. 1d the subpleural growth pattern is decisively pronounced in regions of the cardiac lobe.



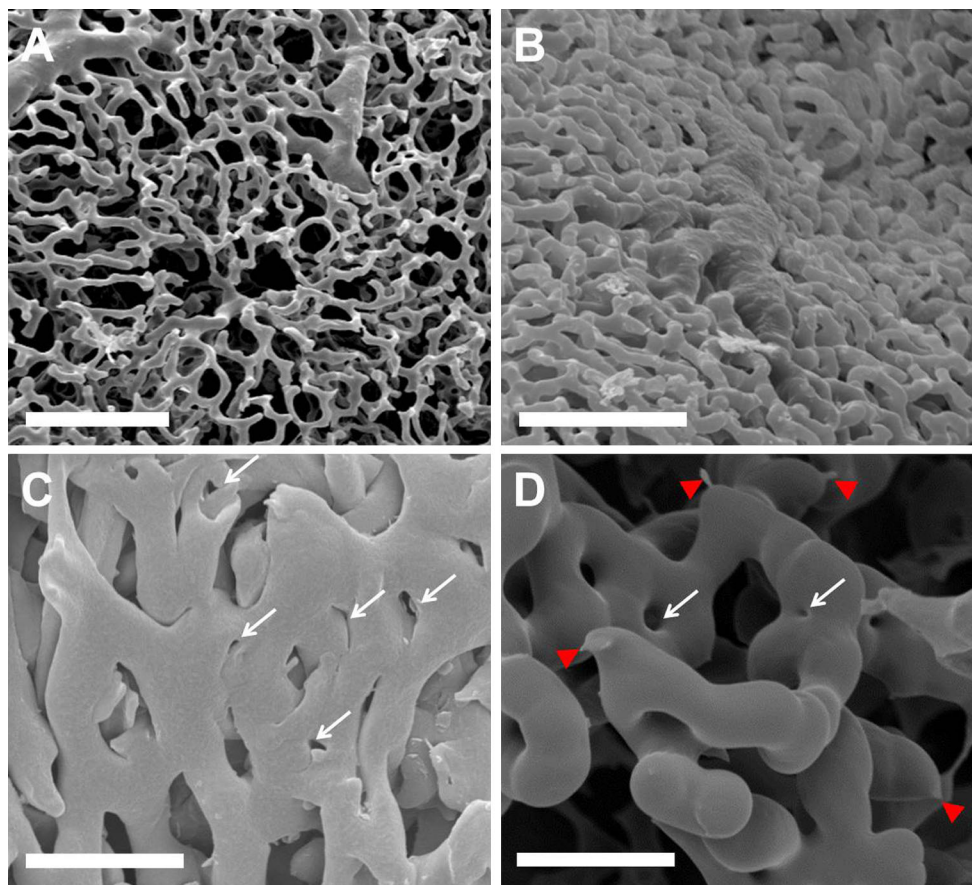

**Fig. 3** Sprouting and intussusceptive angiogenesis on pleural plexus. The pleural surface of the cardiac lobe is underlaid by a highly ramified capillary plexus originating from and draining to pulmonary vessel branches. **a** Coverage of approximately 15–25 % of the pleural surface. **Bar** = 50 µm. **b** 7 days after pneumonectomy this plexus increases in density, focally resulting in coverage of up to 85 %.

**Bar** = 50 µm. **c** Numerous small caliber holes with diameters of between 1 and 5 µm as hallmarks of pillar formation (*white arrows*) show the high intussusceptive angiogenesis activity. **Bar** = 25 µm. **d** In less densely packed areas sprouts (*red arrowheads*) as well as pillars are evident. **Bar** = 20 µm

**Fig. 4** Transmission electron micrographs. **a** Transcapillary pillar formation indicates the occurrence of intussusceptive angiogenesis during compensatory lung growth which can be seen as protrusive interendothelial junctions. *Pil* denotes pillar, *al* alveolus, *am* alveolar membrane, *ec* endothelial cell; *Bar* = 10  $\mu$ m **b** Semi-thin sections reveal the close spatial relationship between alveolar macrophages (*black stars*) and type II pneumocytes (*red arrowheads*), indicated in the subpleural region (*P<sub>L</sub>*: pleura). *Bar* = 50  $\mu$ m **c, d** Appearance of monocytes, alveolar macrophages, and type II pneumocytes indicates their proangiogenic relevance for alveolar morphogenesis. *ATII*, type II pneumocytes; *mo* monocyte; *c* capillary; *M $\Phi$* ; alveolar macrophage. **c** *Bar* = 15  $\mu$ m; **d** *Bar* = 30  $\mu$ m



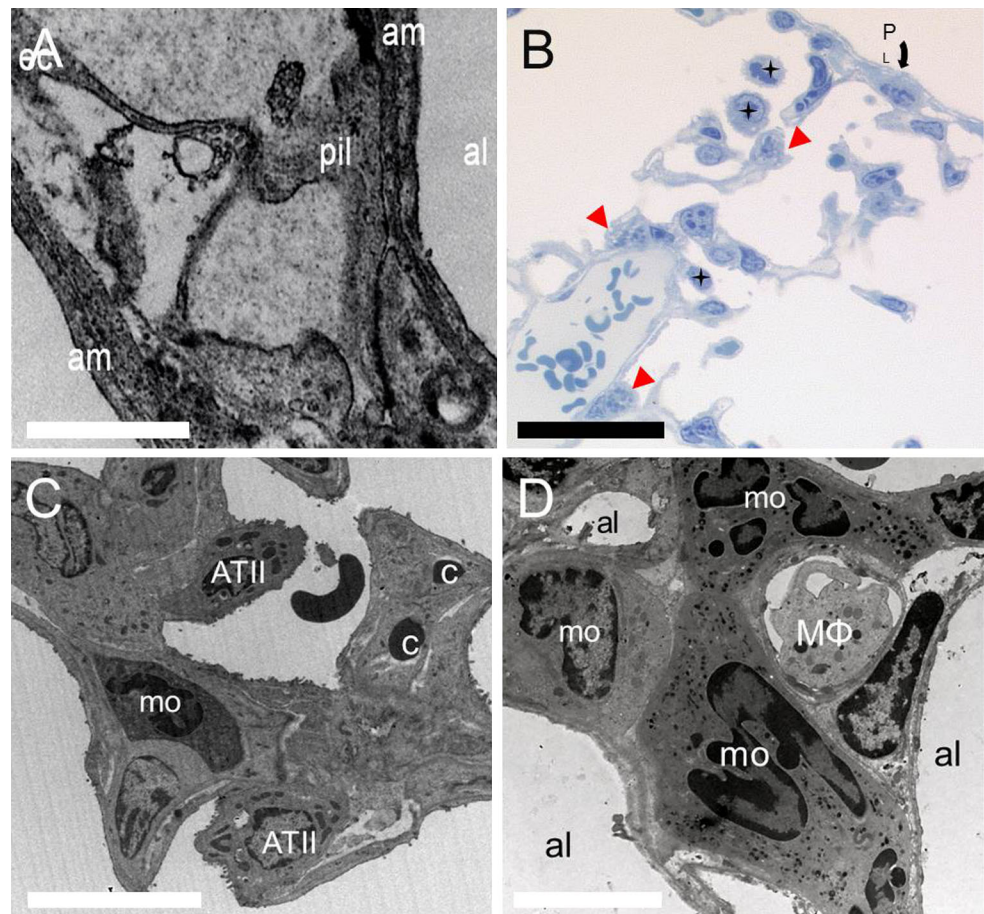

### Sprouting and intussusceptive angiogenesis

The spatially heterogeneous compensatory lung growth is mainly driven by two different forms of angiogenesis: sprouting and non-sprouting (intussusceptive) angiogenesis. In the subpleural vascular plexus both forms are involved (Fig. 3). High resolution synchrotron radiation tomography revealed in growth zones around the major vessels predominantly intussusceptive pillars (Fig. 6c). The expansion of the pleural vascular plexus is carried out principally by the vasodilation and the incidence of intussusceptive pillars. In addition to our SEM-results, this finding was confirmed by the occurrence of transcapillary pillar formation in transelectron microscopy (Fig. 4a). The rapid expansion of central vascular network is paralleled by an extensive recruitment of proangiogenic cells as alveolar macrophages and pneumocytes type II. A subcellular analysis of alveolar cell structure revealed a close spatial relationship between pneumocytes type II and alveolar macrophages participating in alveolar morphogenesis of post-pneumectomy lung growth (Fig. 4b–d).

### Formation of a new alveolar septum

The assessment of microvascular corrosion casts detected the evidence of new alveolar septum formation by alveolar duplication and capillary remodeling in compensatory lung growth after pneumectomy. SEM- and high resolution SRXTM images of microvascular casts revealed in early stages of new alveolus formation an elevated vessel in the midline of alveolar cavity crossed by an underlying vessel (Fig. 5a). The maturation of these alveolar septa continues by lifting off of this ridge-like vessel that is dumbbell-shaped connected to the perialveolar plexus vessels on both sides (Fig. 5b). The elevation of the ridge is accompanied by the occurrence of intussusceptive angiogenesis ensuring a rapid expansion of the alveolar microvascular network and vascular duplications of the septal vessels (Fig. 5c). A second double-layered ring can be observed at the point when upfolding of the new alveolar septum reaches the same level as the alveolar entrance ring (AER) (Fig. 5d). In the completely developed alveoli, an elevated formation of new septa is evident in the midline (Fig. 5e). Maturation of alveolar vascular network is then modified and finished by



**Fig. 5** Corrosion casts of new alveolar septum formation. **a** In the midline of the alveolar cavity, an elevated vessel (*dotted red line*) starts to upfold, whereby another double-layered vessel crosses under it. **b** The septal vessel continues to elevate tightened dumbbell-shaped by two vessel at the end (*white arrows*). **c** A septal ridge (*red dotted line*) can be seen in the middle of the alveolar cavity whose local influxes (*white arrows*) are increasing by pillar formation (*yellow stars*) and vascular duplications. **d** Upfolding of a new alveolar septum (*red dotted line*) starts towards the alveolar entrance ring (AER). A second double-layered ring (*orange dotted line*) is developing by intussusceptive angiogenesis (*yellow stars*). **e** In the developed new alveoli with AERs (*red dotted lines*), an elevation and formation of new septa (*red lines*) is present in the midline. **f** Vascular remodeling modifies and expands the alveolar basket by the occurrence of pillars, typical hallmarks of intussusceptive angiogenesis (*circle*)



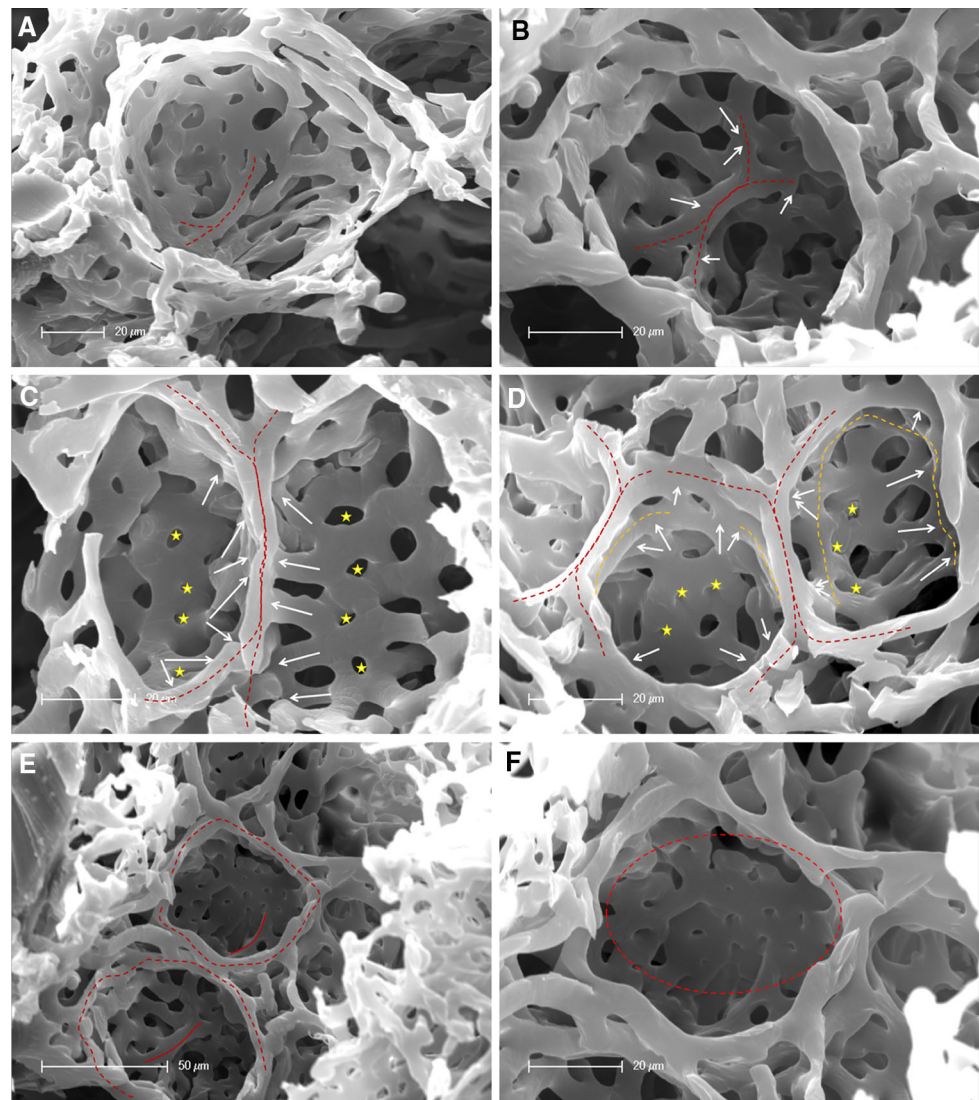

the appearance of vascular remodeling and intussusceptive angiogenesis (Fig. 5f). A tomographic analysis of microvascular corrosion casts acquired by synchrotron-radiation confirmed these observations (Fig. 6).

#### Vascular remodeling of the alveolar entrance ring

Analysis of microvascular corrosion casts revealed a cylindrical morphology of alveolar ring vessels that are connected to the second tier vessels. Extensive structural changes in vascular morphology at the site of the alveolar entrance ring were evident. The effects of vascular remodeling could be observed in the appearance of intussusceptive angiogenesis at the site of the alveolar ring vessels (Fig. 7a). Transluminal pillars on the ring interconnections and vessel duplications on the ring boundaries (Fig. 7b, c) may emerge as a consequence of stretch due to ventilation pressure.

#### Discussion

The present study looked at the morphogenetic evidence of angiogenesis in compensatory lung growth after pneumonectomy. The data obtained demonstrate the implication of sprouting and intussusceptive angiogenesis for alveolar tissue neoalveolarization on a sub-micron-scale using TEM, SEM and SRXTM, which is notably evident in subpleural capillary plexuses emerging from large caliber vessels. Additionally, there was a marked increase in the number of type II pneumocytes and alveolar macrophages in compensatory post-pneumonectomy lung growth. Furthermore, the findings indicate that neoalveolarization is closely associated with the upfolding of new alveolar septum formation and the appearance of features of lung development. Finally, analysis of corrosion casts revealed the occurrence of vascular remodeling in the form of intussusceptive angiogenesis at the site of the alveolar entrance ring (Fig. 8a–e).





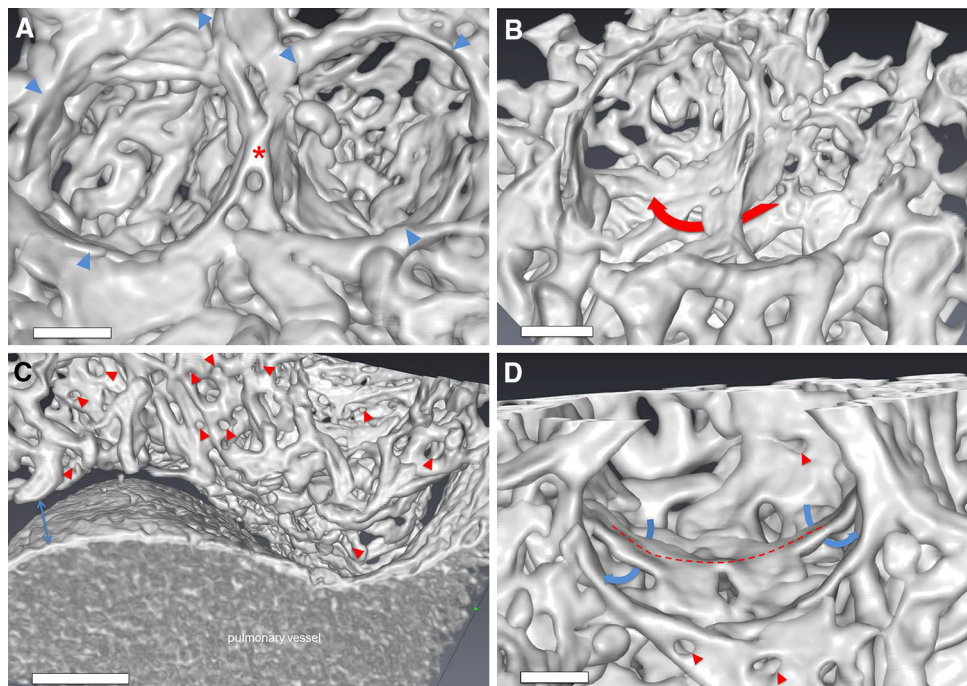

**Fig. 6** Synchrotron radiation tomographic microscopy. **a** Three-dimensional evaluation of microvascular corrosion casts by SRXTM illustrating the alveolar basket structure accompanied by the limiting AER vessels (*blue arrowheads*) and the elevated ridge (*asterisk*). *Bar* = 15  $\mu\text{m}$ . **b** A typical example of double-layered vessels (*red arrow*) during alveolarization. *Bar* = 20  $\mu\text{m}$ . **c** Analysis of central areas of the cardiac lobe revealed an increased density of intussusceptive holes (*red arrowheads*) indicative of the occurrence of

intussusceptive angiogenesis around larger vessel structures. *Bar* = 60  $\mu\text{m}$  **d** In lung alveolarization a ridge (*dashed line*) can be seen in the midline of the alveolar basket accompanied by double capillary layers (*blue arrows*) enabling the lifting-off of the inter-air-space septum. The rapid expansion by intussusceptive angiogenesis (*red arrowheads*) allows the pacing of isotropic lung growth after pneumonectomy. *Bar* = 10  $\mu\text{m}$  (see movies in supplemental material)

The findings suggest the spatial dependency of lung growth after pneumonectomy can be observed constantly within the cardiac lobe. However, the indentation and cavity adjacent to the heart showed the highest proliferative activity. These findings may reflect the impact of a constant high tension due to cardiac movements on vascular growth. Another observation reflecting the evidence of angiogenesis as the main force in compensatory neoalveolarization was the expansion of the pleural plexus through sprouting and intussusceptive angiogenesis. The necessary supply of pleural and subpleural vessels is ensured, notably by the abundant supply of both the systemic bronchial and pulmonary vessels [13]. This pre-existing vascular pleural plexus might be assumed as being a prerequisite condition for alveolar construction. Hereby, intussusceptive angiogenesis might primarily represent a general fast recovery adaption to growth requirements [14] and to a rapid expansion of pre-existing pleural expansion.

Growth and elongation of intussusceptive pillars along the vessel axis between two branching points enable vessel duplications. In flatly extended vessel plexuses such as the perialveolar plexus, the intussusceptive pillars enlarge the meshwork width and vessel density for optimized gas

exchange. Increases in alveolar size following the unfolding of the alveolar septa require increases in vessel coverage: a newly formed alveolus with a small diameter, e.g., 20  $\mu\text{m}$ , requires significantly less vessels than are needed to cover a mature alveolus with a diameter of 70  $\mu\text{m}$ .

In addition, our finding of a highly predominant occurrence of intussusceptive angiogenesis corresponds with the spatial heterogeneity of post-pneumonectomy lung growth which points to the importance and capacity of intussusceptive angiogenesis in tissue regeneration. This finding is consistent with our observation of high compaction of pillars abutted concentrically around the larger vessels in the cardiac lobe. Mechanical stress and the related changes in blood flow are thought to play pivotal roles in the initiation of the intussusceptive microvascular growth, in microvascular maturation and in remodeling. In mature alveoli, the appearance of pillar formation and vascular duplications at the site of the alveolar ring entrance could be seen. These scaffolding vessels contribute to the alveolar opening and bear mechanical stress.

In a similar manner, Wagner et al. [15] described an intense tissue remodeling in the visceral pleura after left pulmonary artery ligation as evidenced by a markedly



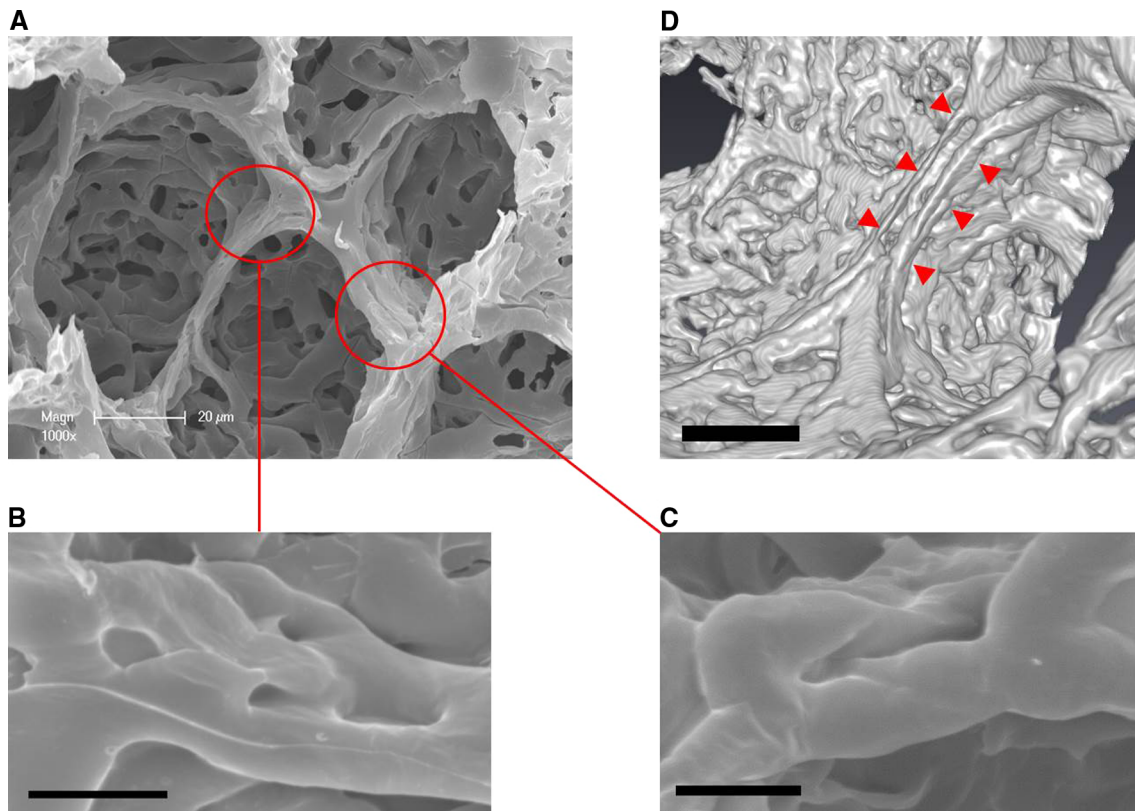

**Fig. 7** Vascular remodeling of the alveolar vascular ring. **a** Microvascular corrosion casts and SEM of vascular rings at the alveolar opening depict the incidence of remodeling due to intussusceptive angiogenesis. **b** The appearance of transluminal pillars on the interconnections between the alveolar entry rings indicates the

occurrence of intussusceptive angiogenesis at the site of the alveolar opening. *Bar* = 15  $\mu$ m. **c** Elongation of such transluminal pillars results in a vessel duplication of ring blood vessels. *Bar* = 15  $\mu$ m. **d** High-resolution Synchrotron radiation tomographic microscopy demonstrates a vascular duplication (*red arrowheads*). *Bar* = 20  $\mu$ m

increased amount of alveolar macrophages and type II pneumocytes. The transmission electron micrographs obtained also indicated that there was a marked increase in the number of macrophages, interstitial monocytes and type II pneumocytes in the alveolar airspace, after pneumonectomy. These findings are in line with our own previous flow cytometry data [16] on alveolar macrophage dynamics which demonstrated a significant upregulation of angiogenesis-related gene transcription in alveolar macrophages. In addition, the steep increase in the number of alveolar macrophages after pneumonectomy was related to local proliferation and not to blood-borne precursor cells. Pneumocyte type II cells participate in a way that is similar to that of the contribution of alveolar macrophages to alveolar angiogenesis. Recent studies on alveolar type II cell transplantation in rats have shown a stimulation of lung regeneration in the remnant lung after pneumonectomy [17].

As already shown in developmental alveolarization by Schittny et al. [18], we revealed a replication of existing alveoli by the unfolding of newly forming alveolar septa and capillary duplications. The microvascular growth and maturation of the alveolar capillary network is accompanied by

the appearance of intussusceptive angiogenesis, which emphasizes the importance of intussusceptive angiogenesis in fast-expanding tissue regeneration. Double-layered vessels cover the bottom of the new alveoli and enable the lifting off of the new septa. Hence, the formation of a double-layered vascular network on the bottom of the alveoli due to intussusceptive angiogenesis is an incessant prerequisite for septal alveolarization after pneumonectomy, just as it is in lung development [19]. Recent clinical evidence suggests that alveolarization continues throughout childhood and adolescence in humans, thus underlining its important clinical implications for lung recovery in early human life [20].

In summary, this study provides evidence suggesting that compensatory lung regrowth is mainly driven by sprouting and intussusceptive angiogenesis. Our findings on structural neoalveolarization suggest that many mechanisms of developmental alveolarization might also be transferrable to post-pneumonectomy lung growth. These insights have a pronounced clinical significance for patients as far as the promotion of alveolar perfusion and lung capacity are concerned. On the basis of the results reported in this study, further molecular and functional



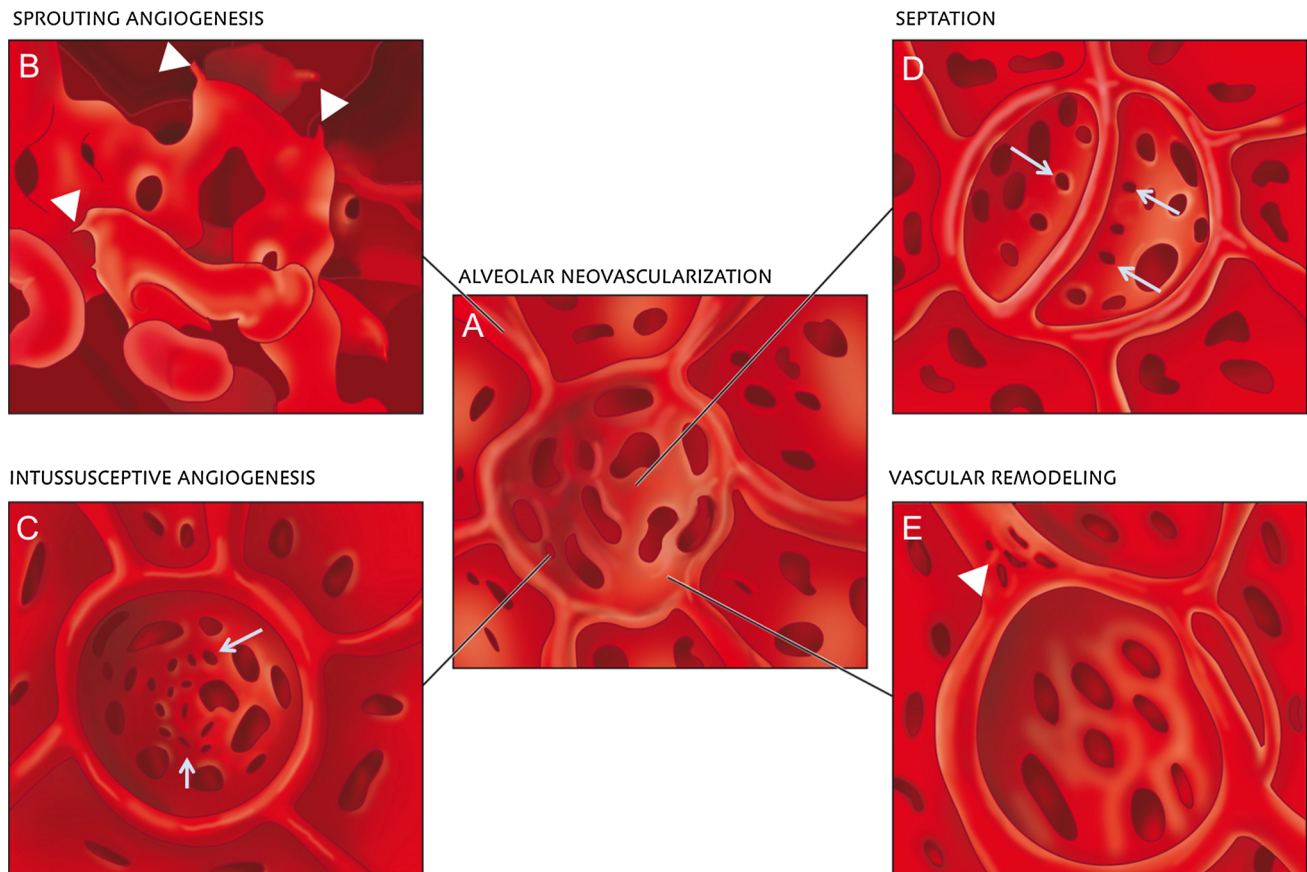

**Fig. 8** Schematic illustration of alveolar neovascularization (a) as seen in microvascular corrosion cast replicas with sprouting angiogenesis (b), which is frequently seen subpleurally and in compact growth zones. Sprouts are evident as blind ends or protrusions (arrowheads). c Alveolar intussusceptive angiogenesis, recognizable by the presence of numerous small caliber holes with diameters between 1 and 5  $\mu\text{m}$  as hallmarks of pillar formation (arrows). d The

formation of new alveolar septa is accompanied by the occurrence of parallelly orientated intussusceptive pillars (arrows)—visible in the cast as holes—ensuring a rapid expansion of the alveolar microvascular network. e Vascular remodeling also occurs on the AER vessels (arrowhead). Intussusceptive pillars may merge and split up the primary vessel

studies are warranted for a substantiation of the observations presented here.

**Acknowledgments** This work was supported by NIH Grants HL75426, HL94567 and HL007734 to SJM, AT, and MAK. The authors acknowledge skillful technical assistance of Ms Kerstin Bahr and thank Julius Ecke, Munich, for the illustrations of Fig. 8. The authors state no conflict of interest.

**Open Access** This article is distributed under the terms of the Creative Commons Attribution License which permits any use, distribution, and reproduction in any medium, provided the original author(s) and the source are credited.

## References

1. U.S. Department of Health and Human Services. National Institutes of Health. National Heart Lung and Blood Institute. Morbidity and Mortality (2012) Chartbook on Cardiovascular, Lung and Blood Diseases
2. Ott HC, Clippinger B, Conrad C, Schuetz C, Pomerantseva I, Ikonomidou L, Kotton D, Vacanti JP (2010) Regeneration and orthotopic transplantation of a bioartificial lung. *Nat Med* 16(8):927–933. doi:10.1038/nm.2193 Epub 2010 Jul 13
3. Gibney BC, Lee GS, Houdek JP, Lin M, Miele LF, Chamoto K, Konerding MA, Tsuda A, Mentzer SJ (2011) Dynamic determination of oxygenation and lung compliance in murine pneumonectomy. *Exp Lung Res* 37(5):301–309. doi:10.3109/01902148.2011.561399 Epub 2011 May 16
4. Butler JP, Loring SH, Patz S, Tsuda A, Yablonskiy DA, Mentzer SJ (2012) Evidence for adult lung growth in humans. *N Engl J Med* 367(3):244–247. doi:10.1056/NEJMoa1203983
5. Konerding MA, Gibney BC, Houdek JP, Chamoto K, Ackermann M, Lee GS, Lin M, Tsuda A, Mentzer SJ (2012) Spatial dependence of alveolar angiogenesis in post-pneumonectomy lung growth. *Angiogenesis* 15(1):23–32. doi:10.1007/s10456-011-9236-y Epub 2011 Oct 4
6. Makanya AN, Hlushchuk R, Djonov VG (2009) Intussusceptive angiogenesis and its role in vascular morphogenesis, patterning, and remodeling. *Angiogenesis* 12(2):113–123. doi:10.1007/s10456-009-9129-5 Epub 2009 Feb 5
7. Quinn TP, Schlueter M, Soifer SJ, Gutierrez JA (2002) Cyclic mechanical stretch induces VEGF and FGF-2 expression in



- pulmonary vascular smooth muscle cells. *Am J Physiol Lung Cell Mol Physiol* 282(5):L897–L903
8. Ackermann M, Morse BA, Delventhal V, Carvajal IM, Konerding MA (2012) Anti-VEGFR2 and anti-IGF-1R-Adnectins inhibit Ewing's sarcoma A673-xenograft growth and normalize tumor vascular architecture. *Angiogenesis* 15(4):685–695. doi:[10.1007/s10456-012-9294-9](https://doi.org/10.1007/s10456-012-9294-9) Epub 2012 Aug 23
  9. Konerding MA, Turhan A, Ravnic DJ, Lin M, Fuchs C, Secomb TW, Tsuda A, Mentzer SJ (2010) Inflammation-induced intussusceptive angiogenesis in murine colitis. *Anat Rec (Hoboken)* 293(5):849–857. doi:[10.1002/ar.21110](https://doi.org/10.1002/ar.21110)
  10. Burri PH, Hlushchuk R, Djonov V (2004) Intussusceptive angiogenesis: its emergence, its characteristics, and its significance. *Dev Dyn* 231(3):474–488
  11. Milasinovic DZ, Ivanovic MR, Filipovic ND, Kojic MR (2008) Software tools for automatic generation of finite element mesh and application of biomechanical calculation in medicine. *Hem Ind* 62:177–180
  12. Filipovic N, Gibney BC, Nikolic D, Konerding MA, Mentzer SJ, Tsuda A (2012). Computational analysis of lung deformation after murine pneumonectomy. *Comput Methods Biomech Biomed Engin* (Epub ahead of print)
  13. Marchand P, Gilroy JC, Wilson VH (1950) An anatomical study of the bronchial vascular system and its variations in disease. *Thorax* 5(3):207–221
  14. Patan S, Munn LL, Tanda S, Roberge S, Jain RK, Jones RC (2001) Vascular morphogenesis and remodeling in a model of tissue repair: blood vessel formation and growth in the ovarian pedicle after ovariectomy. *Circ Res* 89(8):723–731
  15. Wagner EM, Jenkins J, Perino MG, Sukkar A, Mitzner W (2011) Lung and vascular function during chronic severe pulmonary ischemia. *J Appl Physiol* 110(2):538–544. doi:[10.1152/jappphysiol.01308.2010](https://doi.org/10.1152/jappphysiol.01308.2010) Epub 2010 Dec 9
  16. Chamoto K, Gibney BC, Ackermann M, Lee GS, Lin M, Konerding MA, Tsuda A, Mentzer SJ (2012) Alveolar macrophage dynamics in murine lung regeneration. *J Cell Physiol* 227(9):3208–3215. doi:[10.1002/jcp.24009](https://doi.org/10.1002/jcp.24009)
  17. Wada H, Yoshida S, Suzuki H, Sakairi Y, Mizobuchi T, Komura D, Sato Y, Yokoi S, Yoshino I (2012) Transplantation of alveolar type II cells stimulates lung regeneration during compensatory lung growth in adult rats. *J Thorac Cardiovasc Surg* 143(3):711–719. doi:[10.1016/j.jtcvs.2011.09.024](https://doi.org/10.1016/j.jtcvs.2011.09.024) Epub 2011 Oct 27
  18. Schittny JC, Mund SI, Stampanoni M (2008) Evidence and structural mechanism for late lung alveolarization. *Am J Physiol Lung Cell Mol Physiol* 294(2):L246–L254 Epub 2007 Nov 21
  19. Mund SI, Stampanoni M, Schittny JC (2008) Developmental alveolarization of the mouse lung. *Dev Dyn* 237(8):2108–2116. doi:[10.1002/dvdy.21633](https://doi.org/10.1002/dvdy.21633)
  20. Narayanan M, Owers-Bradley J, Beardsmore CS, Mada M, Ball I, Garipov R, Panesar KS, Kuehni CE, Spycher BD, Williams SE, Silverman M (2012) Alveolarization continues during childhood and adolescence: new evidence from helium-3 magnetic resonance. *Am J Respir Crit Care Med* 185(2):186–191. doi:[10.1164/rccm.2011107-1348OC](https://doi.org/10.1164/rccm.2011107-1348OC) Epub 2011 Oct 27