Surgical Neurology International

SNI: Stereotactic, a supplement to Surgical Neurology International

OPEN ACCESS

For entire Editorial Board visit : http://www.surgicalneurologyint.com

Antonio A. F. DeSalles, MD University of California, Los Angeles, CA, USA

Editor

The amygdala as a target for behavior surgery

Jean-Philippe Langevin^{1,2}

¹Service of Neurosurgery, Southern Arizona VA Healthcare System, ²Division of Neurosurgery, University of Arizona, Tucson, AZ, USA

E-mail: *Jean-Philippe Langevin - jean-philippe.langevin@va.gov *Corresponding author

Received: 25 November 11

Published: 14 January 12

This article may be cited as:

Langevin J. The amygdala as a target for behavior surgery. Surg Neurol Int 2012;3:S40-6. Available FREE in open access from: http://www.surgicalneurologyint.com/text.asp?2012/3/2/40/91609

Accepted: 20 December 11

Copyright: © 2012 Langevin J. This is an open-access article distributed under the terms of the Creative Commons Attribution License, which permits unrestricted use, distribution, and reproduction in any medium, provided the original author and source are credited.

Abstract

The amygdala was a popular target during the era of psychosurgery, specifically for the treatment of intractable aggression. This mesiotemporal structure was thought to primarily mediate fear and anger. However, recent evidence suggests that the amygdala is part of a complex network that mediates the formation of a larger repertoire of positive and negative emotions. Dysfunctions within the network or the amygdala itself can lead to various mental illnesses. In those cases, deep brain stimulation (DBS) applied focally may treat the symptoms. This review presents data supporting the potential therapeutic role of DBS of the amygdala in the treatment of anxiety disorders, addiction, and mood disorders. The success of DBS for psychiatric conditions will likely depend on our ability to precisely determine the optimal target for a specific case.



Key Words: Addiction, amygdala, deep brain stimulation, depression, post-traumatic stress disorder

INTRODUCTION

The current treatment of psychiatric illnesses depends largely on the pharmacological agents that correct neurotransmiter imbalances, in combination with psychotherapy that uses the mind to heal the disease. Deep brain stimulation (DBS) is currently under investigation to offer another strategy of treatment for otherwise refractory psychiatric illnesses.[18,33,34] The success of DBS for the treatment of various psychiatric disorders will depend primarily on our understanding of the anatomy and the pathophysiology of the underlying condition.^[40] This knowledge would help translate psychiatric illnesses in "neurosurgical terms," and thus it would allow us to identify and intervene in the areas of the brain most responsible for the dysfunction. For instance, a patient with neuropathic pain may have a problem originating from a nerve, a root, or the central nervous system. A clinician combines information

from the examination, history, and additional studies to determine which part of the network is primarily dysfunctional. This knowledge then guides the treatment. Psychiatric illnesses are more likely to result from dysfunctional circuits accomplishing abstract functions rather than the malfunction of a specific cerebral region. Such a circuit could be dysfunctional because of an aberrant component, a combination of aberrant components, or even miscommunication between components. The symptoms could be very similar despite different underlying pathologies.

In this review, we present the amygdala as a component of a larger network. The role of the amygdala is portrayed through some of the disorders where it plays a pivotal role. The central aim of the article is to show the importance of the interconnections within the network. An aberrant network component will manifest into various disorders depending on the "weight" of its specific connections and on the activity of its neighboring components. As such the amygdala can be the source of various mental illnesses when giving more or less weight to certain afferents and efferents.

ANATOMY AND FUNCTION

The amygdala is a nucleus located in the mesiotemporal lobe bilaterally with an approximate volume of 1700 mm³.^[7] It is composed of multiple sub-nuclei including the lateral nucleus, the basal nucleus, and the central nucleus. The basal nucleus can be further subdivided into a basomedial, a basolateral, and a basoventral division.^[3] The lateral nucleus is the main sensory input to the amygdala; it possesses dense reciprocal connections to higher-level sensory cortical regions.[21] The central nucleus is the main output from the amygdala for the physiological expression of emotions.^[23] Therefore, the central nucleus has multiple connections with the hypothalamus and the brainstem. The basal nucleus receives multiple connections from the lateral nucleus and sends out efferents to the central nucleus,^[1] thus acting as a relay nucleus within the amygdala. The basal nucleus forms a connectivity loop with the medial prefrontal cortex (mPFC).^[14] This reciprocal connection is thought to be important for the cortical (i.e. top-down) control of the amygdala.

The function of the amygdala is to link sensory inputs

with psychological and physiological processes.^[39] For instance, the sight of palatable food raises the blood pressure of primates, a response that disappears after destructive lesions to the amygdala.^[8] The amygdala also plays a critical role in fear conditioning where it links innocuous stimuli with aversive ones through initial pairing of the stimuli.^[31,43] By linking specific autonomic and psychological processes to sensory stimuli, the amygdala establishes the basis of emotional responses to events and situations. In essence, the amygdala helps assigning positive or negative emotions to a given context. In turn, the emotional response improves the subject's readiness to the situation. Because of its basic function, the amygdala influences a vast repertoire of human behaviors and experiences. This influence is carried out through a network of interconnections with critical neural circuits including the memory system, the motivational system, the sympathetic and parasympathetic systems, and higher-order sensory cortices [Figure 1].

ROLE OF THE AMYGDALA IN ANXIETY DISORDERS

The critical role of the amygdala in fear conditioning is well established.^[31,43] In this paradigm, a noxious stimulus (unconditioned stimulus) is paired with an innocuous stimulus (conditioned stimulus). Once fear conditioning has been established, the conditioned stimulus presented

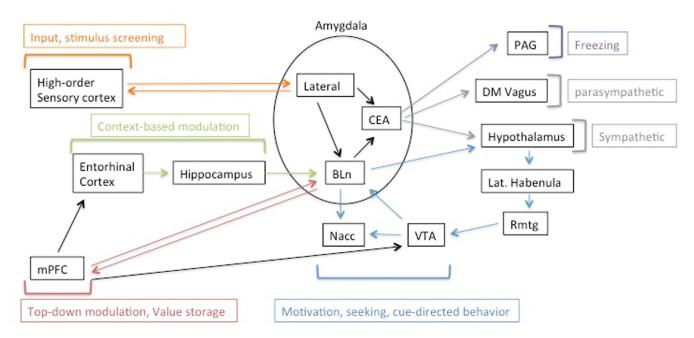

Figure 1:The amygdala and its network. This figure shows selected afferents and efferents of the amygdala. Functional groups are color coded. The amygdala screens stimuli received from high-order sensory cortices (orange pathway). The response of the amygdala to the incoming stimulus is determined by the activity of several modulation pathways. These pathways include a context- and memory-based modulation (green pathway), a top-down modulation (red pathway), and a reward-based modulation (blue pathway). BLn: Basolateral nucleus, CEA: Central nucleus of the amygdala, DM Vagus: Dorsal motor nucleus of the Vagus, Lat. Habenual: Lateral habenula, mPFC: medial prefrontal cortex, Nacc: Nucleus accumbens, PAG: Periacqueductal gray area, Rmtg: Rostromedial tegmental nucleus, VTA: Ventral tegmental area

SNI: Stereotactic 2012, Vol 3, Suppl 1 - A Supplement to Surgical Neurology International

by itself produces the same behavioral response as the unconditioned stimulus. The neural mechanisms involved in fear conditioning are thought to be the basis of certain anxiety disorders such as post-traumatic stress disorder (PTSD). PTSD is a syndrome characterized by flashbacks, hyperarousal, and avoidance that occur as a result of the exposure to a life-threatening event.

A number of recent discoveries have highlighted the role of the amygdala in the pathophysiology of PTSD. In several studies, PTSD patients were exposed to cues (images or sounds) reminiscent of their trauma and then scanned with functional magnetic resonance imaging (fMRI), positron emission tomography computerized tomography (PET CT), or single-photon emission computerized tomography (SPECT). Using this paradigm, the amygdala of PTSD patients was shown to be "overactive" compared to normal controls.[13,47] A meta-analysis of these functional neuroimaging studies confirmed the finding and further located the focus of hyperactivity in the basal portion of the amygdala.^[10] The intensity of BOLD signals on fMRI and regional blood flow on CT PET in the amygdala correlated with the severity of PTSD symptoms.^[4,51] In addition, patients who responded to cognitive-behavioral therapy by an improvement of their PTSD symptoms displayed a reduction in pre- to post-treatment amygdala hyperactivity.[11,45]

Functional neuroimaging studies can rarely establish a causal effect between areas of activity and the underlying condition. However, lesioning studies are more successful in this regard. Koenigs *et al.*^[28] studied veterans in the Vietnam Head Injury Study (VHIS) to see if there was a correlation between the location of the brain damage and the incidence of PTSD. In the control group (i.e. combat veterans without brain injury), the prevalence of PTSD was 48%. However, the prevalence dropped to 0% in the group where the damage was to the amygdala.^[28]

Taken together, these results reveal the importance of the amygdala in mediating the symptoms of PTSD. Functional inhibition of the amygdala using DBS may therefore prove successful at treating PTSD. We tested this hypothesis^[30] in a rat model using inescapable shocks which produce long-lasting behavior changes that mimic PTSD faithfully.^[36] Recently, Mikics et al.^[37] demonstrated that rats traumatized by inescapable shocks, in the presence of a conspicuous object, had the tendency to bury the object when re-exposed to it 28 days later. Burying behavior does not occur normally in rats. In this experiment, 10 rats underwent the implantation of an electrode in the right basolateral nucleus of the amygdala (BLn) and then were subjected to inescapable shocks in the presence of a miniature ball. Half of the animals received DBS therapy for 4 hours/day for 7 days, whereas the other half was connected to the pulse generator but received

no stimulation (i.e. sham). Seven days later, all the rats were re-exposed to the ball and the burying behavior was timed. The difference in behavior was striking. The sham control rats spent, on average, 13 times more time burying the ball then the DBS-treated rats (P < 0.005).^[30] More recently, we used the same animal model to compare the effects of DBS to paroxetine. Paroxetine is a selective serotonin-reuptake inhibitor approved for the treatment of PTSD. Our results confirmed the superiority of DBS over paroxetine.^[55]

The decision to choose the BLn as a target was motivated by the fact that it is thought to be critical in both the acquisition and expression of fear conditioning. In addition, it plays a critical role in the modulation of amygdalary activity. The BLn receives important afferents from the mPFC and the hippocampus [Figure 1, red and green pathways]. The input from the mPFC is thought to mediate extinction of fear. Unfortunately, this region shows reduced activity in PTSD patients,^[13,52] presumably leading to the failure of fear extinction seen in this population. The hippocampus input likely relates contextual information regarding the event. This allows the encapsulation of the emotional response within a specific context. However, in periods of stress, this neutral contextual information is not memorized reliably.^[44] This lack of control may allow the amygdala to generalize the emotional response (e.g. fear) across multiple contexts where it is not appropriate (e.g. peaceful situation).

ROLE OF THE AMYGDALA IN ADDICTION

The rewarding and pleasurable effects of drugs of addiction are thought to arise from the activity of the mesolimbic system whereby the dopaminergic neurons of the ventral tegmental area (VTA) activate the nucleus accumbens (Nacc) through changes in their tonic and phasic activity.^[48] In addition, recurring use leads to synaptic changes at the VTA–Nacc junction that render the drug less effective, a mechanism thought to be responsible for physical dependence. Although this model may explain the initial effects of the drugs and subsequent withdrawal symptoms, the daunting challenge of addiction treatment revolves largely around the prevention of long-term relapse.^[50]

Relapse is the return to drug consumption after a long period of successful abstinence. Relapse in animal models of addiction occurs as a result of re-exposure to a small dose of the drug, exposure to stress, or exposure to environmental cues of the drug administration. The latter form of relapse can be described as a form of conditioning where an environmental cue is associated with the pleasurable effect of the drug, and later, when presented by itself triggers the seeking behavior associated with the drug. This phenomenon appears to play a significant role in human addiction where reminders of drug consumption (e.g. drug paraphernalia, specific building or room) can trigger relapse. Presentation of the cue, even long after withdrawal has resolved, can activate the circuits involved in the drug effect.^[15,29,42] In turn, this activation triggers craving and seeking behavior. The action of pairing a stimulus (e.g. drug) to a behavior and an emotional state is reminiscent of the function of the amygdala.

The BLn is closely linked to the mesolimbic system, making it a potential mediator of the cue-conditioning phenomenon at the basis of relapse [Figure 1, blue pathway]. The BLn receives dopaminergic afferents from the VTA^[12] that increases its activity.^[17] In addition, the BLn has reciprocal connections with the Nacc involved with the formation of seeking behavior.^[2] Rats presented with an environmental cue (e.g. light or tone) at the time of drug self-administration will relapse into drug administration when re-exposed to the same cue several days following abstinence. See et al.[49] demonstrated that tetradoxine inactivation of the BLn at the time of the initial period of cocaine self-administration or at the time of the cue re-exposure prevented relapse. These results show that the BLn mediates both the initial acquisition of the cue conditioning and the subsequent expression of the relapse.

Frenois *et al.*^[15] also demonstrated that the BLn mediates the acquisition of aversive conditioning related to withdrawal in a morphine addiction model. As previously mentioned, the amygdala links cues related to drug intake to positive rewarding emotions. However, it also links cues related to the absence of drug or withdrawal to negative emotions. Therefore, rats re-exposed to environmental reminders of a previous period of withdrawal also have a tendency to relapse in drug self-administration in order to avoid reliving withdrawal. Frenois *et al.*^[15] illustrated the role of the BLn in mediating this response through elevated levels of c-fos protein.

Substance abuse leads to diffuse changes in the cortical surface and the mesolimbic system. These changes are likely to contribute to persistent drug self-administration behavior in patients suffering from addiction. Nevertheless, the amygdala and, in particular, the BLn appear to play a critical role in certain forms of relapse related to exposure of reminders of drug intake or drug withdrawal. In individuals with intractable and life-threatening substance abuse disorder, BLn DBS could improve the chance of remission by reducing the incidence of relapse.

ROLE OF THE AMYGDALA IN MOOD DISORDER

The importance of the frontal-limbic circuitry in depression has been shown in several studies. Notably,

Mayberg et al.[35] demonstrated, through a series of experiments using functional neuroimaging, that depressive states were associated with overactivity of a ventral frontal-limbic component and hypoactivity of a dorsal frontal-limbic component. The rostral anterior cingulate (cg24a) is located in between these two regions and may mediate the poorly understood shift between ventral and dorsal activity. Successful treatment is associated with a correlational normalization of the activity of the ventral and dorsal components. Presumably, the correction of one component leads to the correction of the other through interconnections. Therefore, in an effort to treat chronic refractory depression, DBS was applied to the overactive ventral frontal-limbic circuit. The subgenual cingulate gyrus, a component of this ventral circuit, was chosen as the specific target. This therapy has led to a long-term response rate of 64.3% for patients who were otherwise refractory to conventional treatments.^[24]

An analysis of the position of DBS electrodes in those patients confirmed that the optimal location is the subgenual cingulate gyrus (cg25), which has dense connections with the amygdala, Nacc, hypothalamus, and the orbitofrontal cortex.^[22] Several other studies have demonstrated sustained increased activity in the amygdala of depressed patients on SPECT, PET, or fMRI. The current model presented by Mayberg et al.^[35] suggests that depression occurs primarily as a result of imbalance in the cortical activity which then translates into abnormal activity within subcortical structures such as the amygdala in a top-down mechanism. Although this view appears correct for a majority of patients based on the striking results obtained with Cg25 DBS, it is conceivable that in a number of patients depression occurs primarily as a result of a bottom-up mechanism. In this view, abnormal activity in subcortical structures such as the amygdala would then lead to the imbalance in cortical activity. As previously mentioned, the BLn forms a loop with the mPFC [Figure 1, red pathway]. Despite interconnections in the frontal-limbic circuit, a treatment focused at an area adjacent to the true epicenter would work through indirect modulation and may only offer a partial response.

Some evidence suggests that the amygdala could act as a primary focus in depression. For instance, several patients suffering from PTSD with symptoms associated with overactivity of the amygdala area often suffer from co-morbid depression. In addition, direct stimulation of the amygdaloid area in humans may lead to dysphoria, anger, fear, and tension.^[19,56] However, the expression of those negative emotions with electrical stimulation may also depend of the underlying mental state of the patient at the time of the experiment.^[56] More recently, Piacentini *et al.*^[46] reported a case where inadvertent unilateral DBS of the left stria terminalis, the main

SNI: Stereotactic 2012, Vol 3, Suppl 1 - A Supplement to Surgical Neurology International

output from the amygdala, led a man to suffer from depression with psychotic features. The symptoms reversed after re-positioning the electrode. The precise mechanism through which the amygdala could generate depression is still unclear. Siegle et al.[53] showed that depressed subjects have persistent amygdala activation, on fMRI, following the presentation of an emotionally negative word compared to normal subjects. This sustained activation could represent a neural correlate for the rumination of negative emotions seen in depressed patients. Murray et al. [40] studied the effects of lesions of the amygdala or the orbital PFC on devaluation tasks in monkeys. These tasks are based on the premise that objects have different values depending on the context. For instance, the value of a certain food will be lowered if the animal just ate this specific product to satiety. Further, the value of a given object may be increased or lowered depending on the likelihood of being rewarded for selecting it. These experiments demonstrated that the amygdala is necessary for screening objects and constantly updating their value. On the other hand, the orbital PFC stores and retrieves the assigned value, therefore allowing decision making based on it. Assigning value to objects and activities is an important aspect of mood regulation. An inability to recognize positive value to specific objects or events could lead to anhedonia and apathy. Ultimately, the inability to assign value to oneself would lead to low self-esteem as seen in depressed patients. This problem could occur as a result of a dysfunction within the PFC or the amygdala. Potentially, DBS of the amygdala could normalize the value-assignment function and reduce the vegetative symptoms associated with depression.

EXPERIENCE FROM STEREOTACTIC AMYGDALOTOMY FOR INTRACTABLE AGGRESSION

The main experience using the amygdala as a target in behavior surgery comes from stereotactic amygdalotomy for intractable aggression. The role of the amygdala in mediating aggression or violent behavior has long been recognized. For instance, Kluver and Bucy^[27] demonstrated that the bilateral destruction of the mesiotemporal structures, including the amygdala, led to hypersexuality, hyperorality, and loss of anger or fear responses. Based in part on this work, Narabayashi^[41] introduced the stereotactic amygdalotomy. Initially, the procedure was offered to patients suffering from epilepsy or EEG abnormality in addition to aggressive behavior, but eventually it was offered more broadly to patients suffering from "intractable aggression." Following this initial report, several other authors reported their outcomes for the treatment of aggression and over a thousand cases have been studied.^[6,9,20] The overall improvement in symptoms was reported to range between

improvement.^[38] The complication rate across different studies ranged from 0 to 42%. The large variation across these reports may be related to the heterogeneity among the treated patients. "Intractable aggression" is not a pathological entity defined as a diagnosis in the DSM-IV TR. Aggression is a behavior found in a variety of psychological disorders including cognitive disorders, substance abuse, psychosis, and personality disorders.^[54] These entities vary widely in their underlying neural substrates, and it follows that the response to the amygdalotomy may differ. Depending on the specific condition leading to aggression, the optimal target of treatment may be different. After an initial period of increasing popularity, the stereotactic amygdalotomy has become nearly obsolete. It is now performed only rarely in the US.^[32] Nevertheless, important knowledge can be gained from the complications listed from this early experience. Few complications were reported from the transfrontal approach, but several side effects were noted after lesioning the amygdala. Kiloh et al.^[25] reported seven complications following 18 operations. There were four cases of new-onset epilepsy and three cases of hypersexuality behavior. Fortunately, the epilepsy resolved over a period of several months.

33 and 100%, with most authors reporting 70-85%

The surgical technique has improved since these reports. Nevertheless, the risks of amygdala DBS include anger, mood disturbances, neuropsychological deterioration, and seizures. Interestingly, very few patients who underwent electrical stimulation at low frequency and high amplitude reported anger.^[19] Some authors have suggested that the specific symptoms experienced with stimulation depend on the underlying mental state of the patient. For instance, only aggressive patients tend to report anger with amygdala stimulation;^[26] fear was experienced primarily by patients who were apprehensive of the session.^[56] Seizures have been reported in humans following electrical simulation of the mesiotemporal structures.^[19] However, the number of seizures elicited was relatively low given that the patients were suffering from mesiotemporal epilepsy and were stimulated at high amplitude.^[19] Bawden and Racine^[5] reported that electrical stimulation of the amygdala with a charge density below the threshold to produce afterdischarges does not significantly lower the afterdischarge threshold in rats over time. Other authors^[16,58] have reported that electrical stimulation of the amygdala and the hippocampus, respectively, raise the threshold for electroconvulsion, therefore leading to protection against seizure. In humans, chronic high-frequency stimulation of the mesiotemporal structures has been shown to raise the seizure threshold. For instance, Velasco et al.[57] reported that the chronic high-frequency stimulation of the normal or the sclerotic hippocampus reduces the incidence of seizures in refractory epileptic patients without causing side effects.

CONCLUSION

The fundamental role of the amygdala is to link stimuli or events to a series of physiological and psychological processes. The constellation of these processes translates into a specific emotion within the mind. Whether the emotion is negative or positive depends on the nature of the processes activated by the amygdala. In turn, the decision making of the amygdala is determined by several modulatory inputs including the hippocampus (context modulation), the VTA (motivation, reward motivation), and the PFC (higher-order modulation).

This basic function of the amygdala is recruited to participate in several complex behaviors and human experiences. A dysfunction of the amygdala can therefore manifest in different mental illnesses depending on the relative "weight" of individual connections within the circuit and on the activity of other components of the circuit. DBS of the amygdala and, in particular, of the BLn can likely be utilized for the treatment of some mental illnesses. However, the success of this strategy will depend on our ability to determine pre-operatively the likelihood that the symptoms are caused by amygdalary dysfunction.

REFERENCES

- Aggleton JP.A description of intra-amygdaloid connections in Old World monkeys. Exp Brain Res 1985;57:390-9.
- Ambroggi F, Ishikawa A, Fields H, Nicola SM. Basolateral amygdala neurons facilitate reward-seeiking behavior by exciting nucleus accumbens neurons. Neuron 2008;59:648-61.
- Amunts K, Kedo O, Kindler M, Pieperhoff P, Mohlberg H, Shah N, et al. Cytoarchitectonic mapping of the human amygdala, hippocampal region and entorhinal cortex: Intersubject variability and probability maps. Anat Embryol 2005;210:343-52.
- Armony JL, Corbo V, Clement MH, Brunet A.Amygdala response in patients with acute PTSD to masked and unmasked emotional facial expressions. Am J Psychiatry 2005;162:1961-3.
- Bawden H, Racine R. Effects of bilateral kindling or bilateral sub-threshold stimulation of the amygdala or septum on muricide, ranacide, intraspecific aggression and passive avoidance in the rat. Phys Behav 1979;22:115-23.
- Balasubramaniam V, Kanaka TS. Amygdalotomy and hypothalamotomy- A comparative stud. Confin Neurol 1975;37:195-201.
- Bierley B, Shaw P, David AS. The Human amygdala: A systematic review and meta-analysis of volumetric magnetic resonance imaging. Brain Res Rev 2002;39:84-109.
- Braesicke K, Parkinson JA, Reekie Y, Man MS, Hpewell L, Pears A, et al. Autonomic arousal in an appetitive context in primates: A behavioural an neural analysis. Eur J Neurosci 2005;2:1733-40.
- Chitanondh H. Stereotaxic amygdalotomy in the treatment of olfactory seizures and psychiatric disorders with olfactory hallucination. Confin Neurol 1966;27:181-96.
- Etkin A, Wager TD. Functional neuroimaging of anxiety: A meta-analysis of emotional processing in PTSD, social anxiety disorder, and specific phobia. Am J Psychiatry 2007;164:1476-88.
- Felmingham K, Kemp A, Williams L, Das P, Hughes G, Peduto A, et al. Changes in anterior cingulate and amygdala after cognitive behavior therapy of posttraumatic stress disorder. Psychol Sci 2007;18:127-9.
- Ford CP, Mark GP, Williams JT. Properties and opioid inhibition of mesolimbic dopamine neurons vary according to target location. J Neurosci 2006;26:2788-97.

- Francati V, Vermetten E, Bremner JD. Functional neuroimaging studies in posttraumatic stress disorder: Review of current methods and findings. Depress Anxiety 2007;24:202-18.
- Freese J, Amaral D. Neuroanatomy of the primate amygdala. In: Whalen P, Phelps E, editors. The human amygdala. Guilford Press; 2009. p. 25.
- Frenois F, Stinus L, Di Blasi F, Cador M, Le Moine C.A specific limbic circuit underlies opiate withdrawal memories. J Neurosci 2005;25:1366-74.
- Goodman J, Berger R, Tcheng T. Preemptive low-frequency stimulation decreases the incidence of amygdala-kindled seizures. Epilepsia 2005;16:1-7.
- Grace AA, Rosenkranz JA. Regulation of conditioned responses of basolateral amygdala neurons. Physiol Behav 2002;77:489-93.
- Greenberg BD, Malone DA, Friehs GM, Rezai AR, Kubu CS, Malloy PF, et al. Three-year outcomes in deep brain stimulation for highly resistant obsessivecompulsive disorder. Neuropsychopharmacology 2006;31:2384-93.
- Halgren E, Walter RD, Cherlow DG, Crandall PH. Mental phenomena evoked by electrical stimulation of the human hippocampal formation and amygdala. Brain 1978;101:83-117.
- Heimburger RF, Whitlock CC, Kalsbeck JE. Stereotaxic amygdalotomy for epilepsy with aggressive behavior. JAMA 1966;198:741-5.
- Heimer L, Van Hoesen GW. The limbic lobe and its output channels: Implications for emotional functions and adaptive behavior. Neurosci Biobehav Rev 2006;30:126-47.
- Johansen-Beg H, Gutman DA, Behrens TE, Matthews PM, Rushworth MF, Katz E, et al. Anatomical connectivity of the subgenual cingulate region targeted with deep brain stimulation for treatment-resistant depression. Cereb Cortex 2008;18:3174-83.
- Kapp BS, Whalen PJ, Supple WF, Pascoe JP. Amygdala contributions to conditioned arousal and sensory information processing. In: Aggleton JP, editor. The amygdala: Neurobiological aspects of emotion, memory, and mental dysfunction. Wiley-Liss inc.; 1992. p. 229-54.
- Kennedy SH, Giacobbe P, Rizvi SJ, Placenza FM, Nishikawa Y, Mayberg HS, et al. Deep brain stimulation for treatment-resistant depression: Follow-up after 3 to 6 years. Am J Psychiatry 2011;168:502-10.
- Kiloh LG, Gye RS, Rushworth RG, Bell DS, White RT. Stereotactic amygdaloidotomy for aggressive behavior. J Neurol Neurosurg Psychiatry 1974;37:437-44.
- Kim YK, Umbach W. Combined and stereotaxic lesions for treatment of behavioral disorders and severe pain. In: Laitinen LV, Livingston KE, editors. Surgical Approaches in Psychiatry. University Park Press; 1973. p. 182-95.
- Kluver H, Bucy PC. Psychic blindness and other symtpoms following bilateral temporal lobectomy in Rhesus monkeys. Am J Physiol 1937;119:352-3.
- Koenigs M, Huey ED, Raymont V, Cheon B, Solomon B, Wasserman EM, et al. Focal brain damage protects against post-traumatic stress disorder in combat veterans. Nat Neurosci 2008;11:232-7.
- Koob GF, Le Moal M. Drug addiction, dysregulation of reward, and allostasis. Neuropsychopharmacology 2001;24:97-129.
- Langevin JP, De Salles AA, Kosoyan H, Krahl S. Deep brain stimulation alleviates posttraumatic stress disorder in a rat model. J Psychiatr Res 2010;44:1241-5.
- 31. LeDoux JE. Emotion circuits in the brain. Annu Rev Neurosci 2000;23:155-84.
- Lee GP, Bechara A, Adolphs R, Arena J, Meador KJ, Loring DW, et al. Clinical and physiological effects of stereotaxic bilateral amygdalotomy for intractable aggression. J Neuropsychiatr Clin Neurosci 1998;10:413-20.
- Lozano AM, Mayberg HS, Giacobbe P, Hamani C, Craddock RC, Kennedy SH. Subcallosal cingulate gyrus deep brain stimulation for treatment-resistant depression. Biol Psychiatry 2008;64:461-7.
- Malone DA Jr, Dougherty DD, Rezai AR, Carpenter LL, Friehs GM, Eskandar EN, et al. Deep brain stimulation of the ventral capsule/ventral striatum for treatment resistant depression. Biol Psychiatry 2009;65:267-75.
- Mayberg HS, Liotti M, Brannan SK, McGinnis S, Mahurin RK, Jerabek PA, et al. Reciprocal limbic-cortical function and negative mood: converging PET findings in depression and normal sadness. Am J Psychiatry 1999;156:675-82.
- Margis R, Dalmaz C, Goncalves CA. Posttraumatic Stress: Concepts, Models and Neurochemical Alterations. In: Kume G, editor. Posttraumatic Stress: New research. Nova Science Publishers; 2006. p. 115-45.
- Mikics E, Baranyi J, Haller J. Rats exposed to traumatic stress bury unfamiliar objects – A novel measure of hyper-vigilance in PTSD models? Physiol Behav 2008;94:341-8.
- Mpakopoulou M, Gatos H, Brotis A, Paterakis K, Fountas K. Stereotactic amygdalotomy in the management of severe aggressive behavioral disorders. Neurosurg Focus 2008;25:E6.

SNI: Stereotactic 2012, Vol 3, Suppl 1 - A Supplement to Surgical Neurology International

- Murrray EA, Izquierdo A, Malkova L. Amygdala function in positive reinforcement. In: Whalen PJ, Phelps EA, editors. The human amygdala. The Guilford Press; 2009. p. 82-104.
- Murray EA, Wise SP, Drevets WC. Localization of dysfunction in major depressive disorder: Prefrontal cortex and amygdala. Biol Psychiatry 2011;69:e43-54.
- Narabayashi H, Nagao T, Saito Y, Yoshida M, Naghata M. Stereotaxic amygdalotomy for behavior disorders. Arch Neurol 1963;9:11-26.
- Neisewander JL, Baker DA, Fuchs RA, Tran-Nguyen LT, Palmer A, Marshall JF. Fos protein expression and cocaine-seeking behavior in rats after exposure to a cocaine self-administration environment. J Neurosci 2000;20:798-805.
- Ohman A. Human fear conditioning and the amygdala. In:Whalen P, Phelps E, editors. The Human Amygdala. Guilford Press; 2009. p. 119.
- Payne J, Jackson E, Ryan L, Hoscheidt S, Jacobs J, Nadel L. The impact of stress on neutral and emotional aspects of episodic memory. Memory 2006;14:1-16.
- Peres JF, Newberg AB, Mercante JP, Simao M, Albuquerque VE, Peres MJ, et al. Cerebral blood flow changes during retrieval of traumatic memories before and after psychotherapy: A SPECT study. Psychol Med 2007;37:1481-97.
- Piacentini S, Romito L, Franzini A, Granato A, Broggi G, Albanese A. Mood disorder following DBS of the left amygdoloid region in a dystonia patient with a disloged electrode. Mov Disord 2008;23:147-50.
- Protopopescu X, Pan H, Tuescher O, Cloitre M, Goldstein M, Engelien W, et al. Differential time courses and specificity of amygdala activity in posttraumatic stress disorder subjects and normal control subjects. Biol Psychiatry 2005;57:464-73.
- 48. Schultz W. Potential Vulnerabilities of neuronal reward, risk and decision mechanisms to addictive drugs. Neuron 2011;69:603-17.
- See RE, Fuchs RA, Ledford CC, McLaughlin J. Drug addiction, relapse, and the amygdala. Ann NY Acad Sci 2003;985:294-307.
- 50. Shaham Y, Shalev U, Lu L, De Wit H, Stewart J. The reinstatement model of

drug relapse: History, methodology and major findings. Psychopharmacology (Berl) 2003;168:3-20.

- Shin LM, Kosslyn SM, McNally RJ, Alpert NM, Thompson WL, Rauch SL, et al. Visual imagery and perception in posttraumatic stress disorder. A positron emission tomographic investigation. Arch Gen Psychiatry 1997;54:233-41.
- Shin LM, Orr SP, Carson MA, Rauch SL, Macklin ML, Lasko NB, et al. Regional cerebral blood flow in the amygdala and medial prefrontal cortex during traumatic imagery in male and female Vietnam veterans with PTSD. Arch Gen Psychiatry 2004;61:168-76.
- Siegle GJ, Steinhauer SR, Thase ME, Stenger VA, Carter C. Can't shake that feeling: Event-relates fMRI assessment of sustained amygdala activity in response to emotional information in depressed individuals. Biol Psychiatry 2002;51:693-707.
- 54. Siever LJ. Neurobiology of aggression and violence. Am J Psychiatry 2008;165:429-42.
- Stidd DA, Langevin JP, Fellous JM. Effect of intraperitoneal paroxetine in a rat model of posttraumatic stress disorder. Society for Neuroscience Abstracts; 2011 Nov 12-16; Washington, USA.
- Van Buren JM. Sensory, Motor and autonimi effects of mesial temporal stimulation in man. J Neurosurg 1961;18:273-88.
- Velasco AI, Velasco F, Velasco M, Trejo D, Castro G, Carrillo-Ruiz JD. Electrical situation of the hippocampal epileptic foci for seizure control: A double-blind, long-term follow-up study. Epilepsia 2007;48:1895-903.
- Wyckhuys T, Raedt R, Vonck K, Wadman W, Boon P. Comparison of hippocampal deep brain stimulation with high (130 Hz) and low frequency (5Hz) on afterdischarges in kindled rats. Epilepsy Res 2010;88:239-46.

Disclaimer: The authors of this paper have received no outside funding, and have nothing to disclose.

ELEKTA

Publication of this manuscript has been made possible by an educational grant from