An unusual non-metastatic, mismatch repair-deficient primary gastric squamous cell carcinoma presenting as a large, exophytic, bleeding tumor: A case report

JAGODA JAKUBIK 1,2 , ALICJA MAJOS 3 , DOROTA JESIONEK-KUPNICKA 4 , EWA WRONA 5 , AGNIESZKA KAUFMAN-SZYMCZYK 1 , KATARZYNA LUBECKA-GAJEWSKA 1* and JAROSLAW JAKUBIK 6*

¹Department of Biomedical Chemistry, Faculty of Health Sciences, Medical University of Lodz, 92-215 Lodz;
²International Doctoral School, Medical University of Lodz, 90-647 Lodz; ³Department of General and Transplant Surgery, Medical University of Lodz, 90-153 Lodz; ⁴Department of Pathology, Chair of Oncology, Medical University of Lodz, 92-213 Lodz; Departments of ⁵Chemotherapy and ⁶Surgical Oncology, Medical University of Lodz, 93-513 Lodz, Poland

Received September 28, 2022; Accepted December 20, 2022

DOI: 10.3892/ol.2023.13668

Abstract. Primary gastric squamous cell carcinoma (GSCC) is an extremely rare malignancy with a poor prognosis. Despite the improved knowledge regarding its pathogenesis and biology, the treatment options remain limited. The present study reported on the unique case of a mismatch repair-deficient (dMMR) primary GSCC in a 79-year-old woman reporting fatigue and symptoms of upper gastrointestinal tract bleeding. Physical examination revealed abdominal pain at palpation. Gastroscopy revealed a large, exophytic, bleeding tumor. Medical imaging confirmed a mushroom-like polyp in the lumen of the stomach, with no signs of disease spread. Total gastrectomy and D2 lymphadenectomy were performed. Pathological examination of the post-operational material confirmed a well-differentiated SCC invading the mucosa, submucosa and muscle layer. There were no signs of dissemination observed in any of the 32 excised lymph nodes. Notably, according to the last follow-up, the patient remains well, supporting the 5-year GSCC survival rate statistics. To the best of our knowledge, this is the first such GSCC case reported in the Surgical Oncology Outpatient Clinic (Copernicus Memorial Hospital, Lodz, Poland) and these

Correspondence to: Ms. Jagoda Jakubik, Department of Biomedical Chemistry, Faculty of Health Sciences, Medical University of Lodz, 6/8 Mazowiecka Street, 92-215 Lodz, Poland E-mail: jagoda.jakubik@stud.umed.lodz.pl

Dr Jaroslaw Jakubik, Department of Surgical Oncology, Medical University of Lodz, 22 Pabianicka Street, 93-513 Lodz, Poland E-mail: jaroslaw.jakubik@umed.lodz.pl

*Contributed equally

Key words: case report, diagnosis, gastric cancer; mismatch repair deficiency, primary gastric squamous cell carcinoma, surgical treatment, 5-year survival rate

findings add to the limited data on GSCC. Although this is a very rare condition, it should always be considered during the process of diagnosis of gastric tumors.

Introduction

Cancer is a global health problem and the second leading cause of death in developed countries (1). A significant part of that problem is gastric cancer, being the fifth most common cancer worldwide (2). Despite numerous improvements in systemic treatment, patients diagnosed at an advanced stage have poor prognosis (3), and in such cases, medical procedures may be more of a palliative nature (4). For some patients with metastatic, unresectable, microsatellite instability-high (MSI-H), or mismatch repair-deficiency solid tumors, the US Food and Drug Administration (FDA) has approved treatment with immune checkpoint inhibitors such as pembrolizumab (5).

Primary squamous cell carcinoma of the stomach (GSCC) is an extremely rare condition, described for the first time in 1895 (6,7). The first guidelines for GSCC histopathological diagnosis were published in 1965 (8). The current incidence of GSCC is described as 0.04 to 0.07% of all gastric carcinomas (9-13). GSCC is more common in men, with a male-to-female ratio of 5 to 1 (14). GSCC patients are usually diagnosed in the sixth decade of life (13,15), in an advanced stage of the disease. The tumor stage is recognized to be the most important prognostic factor (15). Most commonly, a GSCC tumor is located in the upper third of the stomach (16). Although the chemotherapeutic options continue to develop, surgery remains the most effective therapeutic option (12,13). Even so, the prognosis for GSCC patients, especially those in advanced stages, is poor (17).

Case report

In December 2017, a 79-year-old Polish woman suffering from fatigue, abdominal pain, melena, and anemia was admitted to Surgical Oncology Outpatient Clinic (Medical University of Lodz, Copernicus Memorial Hospital, Lodz, Poland). She

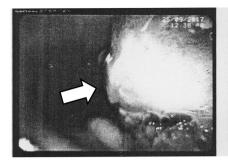

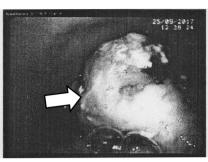

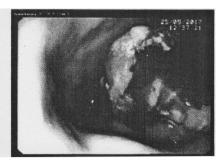

Figure 1. Diagnostic gastroscopy. The arrow indicates a large tumor that is visible in the upper part of the stomach body, in the greater curvature of the stomach.

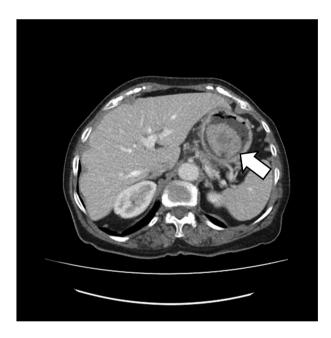

Figure 2. The abdominal CT before the operation. The arrow indicates the massive tumor in the lumen of the stomach, in the fundus area.

denied chronic diseases and ongoing pharmacological treatment. Her past medical history included adenocarcinoma of the endometrium (treated with panhysterectomy and radiotherapy in 2012), appendectomy due to appendicitis, left inguinal hernioplasty, and stroke. Physical examination revealed abdominal tenderness without any pathological mass detectable, with negative peritoneal symptoms and no lymph nodes palpable. A diagnostic gastroscopy (Fig. 1) was performed. A large, exophytic, bleeding tumor was found in the upper part of the stomach body.

Abdominal ultrasonography did not reveal any pathology. An abdominal Computer Tomography (CT) (Fig. 2) scan showed a pedicled mass (49x40x42 mm) in the lumen of the stomach in the fundus area, without features of surrounding fatty tissue invasion, and no pathological abdominal lymph nodes. There were no signs of disease spread in medical imaging.

Taking into consideration the patient's condition and test results, particularly the signs of active gastrointestinal bleeding, a strong suspicion of gastric cancer arose. The patient was informed about the clinical diagnosis and surgical treatment was proposed. The patient initially declined, but changed

her mind after one month and was immediately admitted to the Surgical Oncology Department. Radical gastrectomy with Roux-en-Y loop and D2 lymphadenectomy was performed without complications. The patient was discharged home in good general condition 10 days later, without any clinically-significant blood morphology deviations.

The tumor specimen used for histopathological analysis were taken by surgery. The histopathological analysis of post-operational material (Fig. 3) revealed a large tumor (5x6x4 cm) with central ulceration and bleeding signs in the lumen of the stomach, located 10 cm from the proximal end of the specimen. The tumor had invaded the mucosa, submucosa and muscle layer. The radial margin was assessed as 0.2 cm. Immunostaining was positive for p63 (Fig. 3F), and negative for CK7 (Fig. 3E), CK19, CK20, and CDX2. Histochemical staining with AB/PAS was negative (Fig. 3C). Additionally, no vascular invasion was apparent in the tumor (anti-CD31 staining) (Fig. 3D). This all favored a diagnosis of squamous cell carcinoma G2. All 32 removed regional lymph nodes were free from cancer cells.

A selected representative block of tumor tissue was stained immunohistochemically (IHC) with MSH2 (Monoclonal Mouse Anti-Human antibody, Clone FE11), MSH6 (Monoclonal Rabbit Anti-Human antibody, Clone EP49), MLH1 (Monoclonal Mouse Anti-Human antibody, Clone ES05), and PMS2 (Monoclonal Rabbit Anti-Human antibody, Clone EP51) (Agilent Dako, Glostrup, Denmark) to characterize DNA-mismatch repair (MMR) protein expression patterns. Immunohistochemistry (IHC) was performed in tissue sections of formalin-fixed, paraffin-embedded (FFPE). We used EnVision FLEX+, Mouse, High pH (Link) (Dako) in Autostainer Link 48 with the HIER (heat-induced epitope retrieval) method using the panel of following antibodies: CK-7 (Clone OV-TL 12/30, Mouse monoclonal, Catalog No. IR619), CK19 (Clone RCK108, Mouse monoclonal, Catalog No. IR615), CK20 (Clone Ks20.8, Mouse monoclonal, Catalog No. IR777), CDX2 (Clone DAK-CDX2, Mouse monoclonal, Catalog No. IR080), CD31 (Clone JC70A, Mouse monoclonal, Catalog No. IR610), p63 (Clone DAK-P63, Mouse monoclonal, Catalog No. IR662), MLH1 (Clone ES05, Mouse monoclonal, Catalog No. IR076), PSM2 (Clone EP51, Rabbit monoclonal, Catalog No. IR087), MSH2 (Clone FE11, Mouse monoclonal, Catalog No. IR085), MSH6 (Clone EP49, Rabbit monoclonal, Catalog No. IR086), all provided by DAKO, Agilent. All primary antibodies were ready-to-use (RTU), and the incubation time was 20 min at

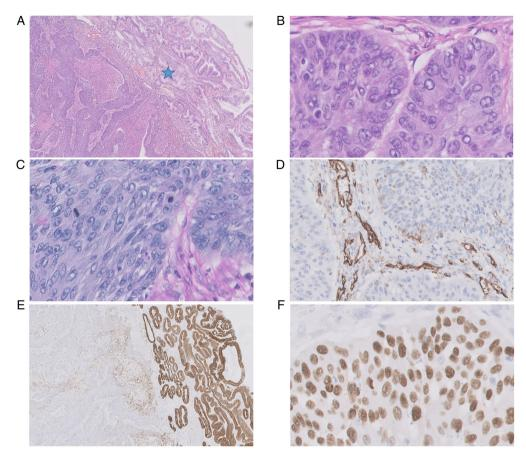

Figure 3. Histopathological picture of primary gastric squamous cell carcinoma in the antrum. (A and B) Tumor cells showed only squamous cell differentiation without any formation of glands with central necrosis (HE 20x, 400x); (C) AB/PAS histochemical staining was completely negative in tumor cells (AB/PAS, 400x); (D) no vascular invasion was seen in the tumor, CD31 was positive in the endothelial cells of stromal vessels [IHC reaction with anti-CD31 antibody (DAKO), 400x]; the pre-existent prepyloric mucosa was intact, (A) with no infiltration by carcinoma (asterisk) and was (E) positive in anti-CK7 staining (IHC reaction with anti-CK7 antibody (DAKO), 20x); (F) p63 IHC positive expression in squamous cell carcinoma (IHC reaction with anti-p63 antibody (DAKO), 400x). AB/PAS, alcian blue/periodic acid-Schiff; HE, hematoxylin and eosin; IHC, immunohistochemical.

room temperature. To distinguish mucins in tissue sections, we used Alcian Blue/PAS Stain Kit, Artisan, Ready-to-use (Catalog No. AR178, DAKO, Agilent), which is intended to identify acidic and neutral mucins in tissue sections on the Artisan Link Staining Systems.

A positive external control was performed on normal gastric tissue (Fig. 4D, inset). Positive nuclear staining was performed for each MMR protein in lymphocytes, stroma and endothelial cells as a positive internal control (Fig. 4A-D) (18).

A lack of nuclear reactivity was considered as loss of expression (negative in 100% of tumor cells) (MMR-deficient). At least 1% nuclear staining of each antibody in tumor cells was considered as *retained expression* (positive in tumor cells) (MMR-proficient) (19). As the IHC indicated MSH2 loss of expression, the tumor was diagnosed as mismatch-repair deficient.

The existence of metabolically-active malignant-type lesions was excluded by whole-body PET-CT scan (Fig. 5), and the diagnosis of GSCC was maintained.

In 2018, a routine CT scan failed to find any sign of disease recurrence. Interestingly, five years after surgery (in 2022), the patient is in good health condition and remains under the supervision of the Outpatient Clinic. Due to a past history of endometrial cancer (in 2012) and diagnosed dMMR in GSCC tissue, the patient was referred for genetic counseling (Fig. 6).

Discussion

Almost 100 cases of primary gastric squamous cell carcinoma had been published by the year 2016 (20). The most frequent localization of GSCC is the proximal 1/3 of the gastric wall (11,17). Diagnosis of GSCC can be excluded by esophagus invasion and localization in gastric cardia (21). Pathogenetic differences between GSCC and gastric adenocarcinoma are still unclear. One metastatic theory suggests that basal cells in the gastric mucosa can transform into squamous cells, then into squamous cell carcinoma cells (7). One study proposes that squamous differentiation may occur in previously-existing adenocarcinoma (9), while Takita et al suggest that the Epstein-Barr virus may play a part in this process: they confirmed the presence of the Epstein-Barr in surgically removed GSCC (22). However, there is no information about previous stomach malignancies or Epstein-Barr infection in records of the currently-described patient.

Generally, the established risk factors for GSCC include male sex, with a male-to-female incidence ratio ranging from 5: 1 (11,15,23) to 2.3: 1 (17), African/Caribbean ethnicity (17), presence of squamous cell metaplasia and tobacco use (24,25). In addition, five-year survival depends on the stage at which the treatment was started. At stages I and IV, survival rates do not differ significantly between GSCC and gastric

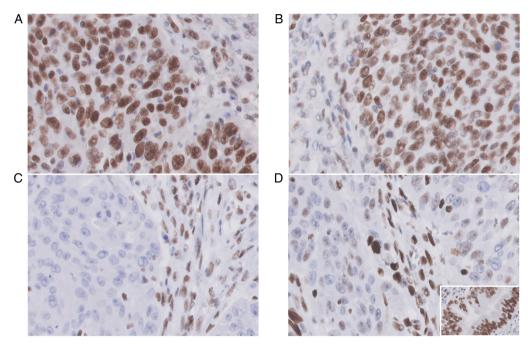

Figure 4. MMR protein expression patterns showed positive nuclear staining (MMR-proficient) of (A) MLH1 protein (anti-MLH1 ES05, 400x) and (B) PSM2 protein (anti-PSM2 EP51); (C) MSH2 nuclear staining was totally negative (MMR-deficient) (anti-MSH2 FE11, 400x); (D) The staining pattern for MSH6 immunoexpression was heterogeneous (anti-MSH6 EP49, 400x) with only a partial loss of nuclear staining; (D, inset) The external control was positive in the benign glandular epithelium; (A-D) The internal control was positive in lymphocytes, stroma and endothelial cells for each MMR protein staining.

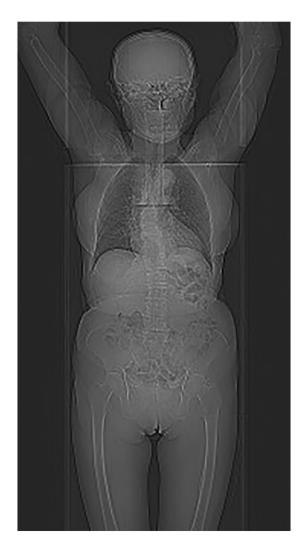

Figure 5. Whole body PET-CT scan: no metabolically-active foci are present.

adenocarcinoma (I-80% vs. 79%, II-67.5% vs. 43.2%, III-39.7% vs. 28.7%, IV-6% vs. 5%); however, GSCC patients are rarely diagnosed in early stage (stage I-7.4% vs. 22.8% in gastric adenocarcinoma). Results of the treatment depend strongly on initial qualification for surgical treatment (yes-5-year OS 59.2%, no-17.4%) (17). The patient described herein was diagnosed in stage IB (pT2pN0cM0), which gives her an 80% possibility of 5-year survival according to Dong *et al* (17).

Surprisingly, the pathological report revealed a deficiency in mismatch repair mechanisms, with negative staining for MSH2. Given her past medical history of endometrial cancer, the patient was referred to genetic counseling to revise the hereditary dMMR background and perform differentiation diagnostics of Lynch Syndrome type II OMIM#120435 and Muir-Torre Syndrome OMIM#158320. A literature search using EMBASE, MEDLINE, PubMed and Cochrane databases with the terms gastric cancer, squamous cell carcinoma and mismatch repair deficiency did not reveal any other case of mismatch repair deficient, primary gastric squamous cell carcinoma ever published.

Although chemotherapy and radiotherapy have well-established places in the algorithms of gastric adenocarcinoma treatment (26,27), no indications exist for GSCC, since the outcome of chemotherapy in these patients is unknown. Data on GSCC treatment is only available from case reports or series with the largest cohorts reaching 56 patients. Based on existing literature, GSCC treatment in Europe is based around cisplatin, 5-fluorouracil, oxaliplatin, capecitabine, docetaxel, gemcitabine and S1; however, a Japanese publication (11) notes that mitomycin, epirubicin and bleomycin can also be applied in both systemic and intrahepatic infusions.

Although the majority of publications describe chemotherapy in a palliative setting (28), a few radical resections

Relevant Past Medical History

* Panhysterectomy

* Radiotherapy

*Appendicitis → appendectomy

* Left inguinal hernioplasty *Stroke * Adenocarcinoma of endometrium in 2012 Main symptoms Fatigue Abdominal pain Melena Anaemia 2017 Diagnostic technique Control gastroscopy tumor in the upper part of the stomach body 09.2017 Physical examination → abdominal tenderness → pathological mass detectable negative peritoneal symptoms no lymph nodes palpable Diagnostic technique **Surgical Oncology Department** CT Treatment Medical gastrectomy pedicled mass in the lumen of the stomach Lymphadenectomy in the fundus area Histopathology results 12.2017 gastric squamous cell carcinoma Follow-up → removal of the sutures Control PET/CT 01.2018 → no metabolically active foci with the features of malignant growth Follow-up 09.2020 → Patient in a good condition Additional staining 11.2022 - reveled dMMR in resected tumor → Patient referred for genetic counseling

Figure 6. Case report timeline.

with adjuvant chemotherapy (29) and radiation were noted (11,25,30). Only one patient was reported to undergo neoadjuvant treatment, which resulted in partial response to 5-FU/cisplatin systemic treatment (11); nevertheless, 5-FU/cisplatin seems to be chosen most often in the reviewed publications. Unfortunately, as no randomized clinical trials have been conducted on GSCC patients, decisions on chemotherapy should be made individually by the multidisciplinary team. In the present case, adjuvant chemotherapy was not advised by the medical oncologist, based on the presence of upper gastrointestinal bleeding prior to the surgery and the poor performance status of the patient post gastrectomy (according to Eastern Cooperative Oncology Group-ECOG 2). The patient's treatment was standard and included only surgical intervention.

In our case, negative IHC nuclear staining of MSH2 indicates possible microsatellite instability (MSI). Furthermore, based on recent reports, weak, heterogeneous nuclear expression of MSH2 protein requires testing for MSI mutations; in our case, the MSH6 protein showed only focally weak nuclear expression in a few cells. It should be emphasized that molecular testing is mandatory in cases with loss/patchy MMR-IHC in daily clinical practice, to avoid misdiagnosis and consequently inadequate therapeutic choices (31).

Immune checkpoint inhibitors have been approved by the FDA and they have demonstrated survival benefits among patients with MSI-H/dMMR diagnosis (3). Hence, pembrolizumab appears an attractive potential treatment option in the case of GSCC relapse or dissemination.

It is important to emphasize the major limitations of our case report. Firstly, diagnostic MMR analysis was not initially performed, as the patient did not have metastatic cancer, which would have required other treatment options and the aforementioned MMR testing. Upon additional diagnostics, we detected IHC MSH2 negative nuclear staining, indicating possible microsatellite instability (MSI). Secondly, the limitation of our study is also the lack of assessment of the microvessel density with CD31 expression, which may be a potential prognostic biomarker. CD31 immunohistochemical staining was performed to assess tumor angioinvasion.

As a particularly rare malignancy, GSCC presents a challenging problem in setting a correct diagnosis and in planning optimal treatment. Nevertheless, despite its generally serious prognosis and poor treatment outcomes, early diagnosis and effective treatment are possible. There is a need for further research in the field of GSCC, especially for developing diagnostic methods and new systemic treatment options.

The presented case report adds to the limited amount of data available on GSCC. More importantly, it serves as an important reminder that despite being a very rare condition, it should still be a consideration when diagnosing patients with gastric tumors.

This is the first reported case of dMMR primary gastric squamous cell cancer. Based on the reviewed literature, the MSI/MMR status of previously published GSCC cases remains unknown. Therefore, in the event of a diagnosis of GSCC, we encourage clinicians to consider MSI/MMR testing. This could directly benefit the patients by indicating the need for immune checkpoint inhibition implementation in cases with disseminated disease.

Acknowledgements

The Department of Surgical Oncology is the scientific, structural part of the Medical University of Lodz, located in the Copernicus Memorial Hospital in Lodz. The Surgical Oncology Outpatient Clinic is the medical, structural part of the Copernicus Memorial Hospital in Lodz.

Funding

No funding was received.

Availability of data and materials

All data generated or analyzed during this study are included in this published article.

Authors' contributions

JarJ, AM, JagJ and KLG conceptualized the study; JarJ, DJK and AM performed an operation or performed histopathological examination of the patient's cancer tissue; JagJ, AM, EW and KLG wrote and prepared the original draft; EW reviewed the literature and treatment methods; JagJ, AM, EW, JarJ, AKS and KLG analyzed the data; JagJ, AM, EW, JarJ, KLG, DJK and AKS reviewed and edited the manuscript. JagJ, KLG and JarJ confirm the authenticity of all the raw data. All authors read and approved the final manuscript.

Ethics approval and consent to participate

Not applicable.

Patient consent for publication

The patient provided written informed consent for the publication of any data and/or accompanying images.

Competing interests

The authors declare that they have no competing interests.

References

- 1. Siegel RL, Miller KD, Fuchs HE and Jemal A: Cancer statistics, 2021. CA Cancer J Clin 71: 7-33, 2021.
- 2. Yu H, Xu L, Yin S, Jiang J, Hong C, He Y and Zhang C: Risk factors and prognostic impact of postoperative complications in patients with advanced gastric cancer receiving neoadjuvant chemotherapy. Curr Oncol 29: 6496-6507, 2022.
- 3. Rihawi K, Ricci AD, Rizzo A, Brocchi S, Marasco G, Pastore LV, Llimpe FLR, Golfieri R and Renzulli M: Tumor-associated macrophages and inflammatory microenvironment in gastric cancer: Novel translational implications. Int J Mol Sci 22: 3805, 2021.
- Ricci AD, Rizzo A, Rojas Llimpe FL, Di Fabio F, De Biase D and Rihawi K: Novel HER2-directed treatments in advanced gastric carcinoma: AnotHER paradigm shift? Cancers (Basel) 13: 1664, 2021.
- carcinoma: AnotHER paradigm shift? Cancers (Basel) 13: 1664, 2021.

 5. Ricci AD, Rizzo A and Brandi G: DNA damage response alterations in gastric cancer: Knocking down a new wall. Future Oncol 17: 865-868, 2021.
- 6. Segura S, Pender J, Dodge J, Brandwein SL and El-Fanek H: Primary squamous cell carcinoma of the stomach: A case report and review of the literature. Conn Med 80: 209-212, 2016.
- Altshuler JH and Shaka JA: Squamous cell carcinoma of the stomach. Review of the literature and report of a case. Cancer 19: 831-838, 1966.

- 8. Boswell JT and Helwig EB: Squamous cell carcinoma and adenoacanthoma of the stomach. A clinicopathologic study. Cancer 18: 181-192, 1965.
- 9. Straus R, Heschel S and Fortmann DJ: Primary adenosquamous carcinoma of the stomach. A case report and review. Cancer 24: 985-995, 1969.
- 10. Muto M, Hasebe T, Muro K, Boku N, Ohtsu A, Fujii T, Ono M, Taijiri H, Mukai K and Yoshida S: Primary squamous cell carcinoma of the stomach: A case report with a review of Japanese and Western literature. Hepatogastroenterology 46: 3015-3018, 1999.
- Amuluru K and Gupta H: Primary squamous cell carcinoma of the stomach: A case report. J Gastrointest Cancer 41: 24-26, 2010.
- Bonnheim DC, Sarac OK and Fett W: Primary squamous cell carcinoma of the stomach. Am J Gastroenterol 80: 91-94, 1985.
- 13. Schmidt C, Schmid A, Lüttges JE, Kremer B and Henne-Bruns D: Primary squamous cell carcinoma of the stomach. Report of a case and review of literature. Hepatogastroenterology 48: 1033-1036, 2001.
- 14. González-Sánchez JA, Vitón R, Collantes E and Rodríguez-Montes JA: Primary squamous cell carcinoma of the stomach. Clin Med Insights Oncol 11: 1179554916686076, 2017.
- 15. Hwang SH, Lee JH, Kim K, Shin DH, Kim JY, Sol MY and Choi KU: Primary squamous cell carcinoma of the stomach: A case report. Oncol Lett 8: 2122-2124, 2014.
- 16. Wakabayashi H, Matsutani T, Fujita I, Kanazawa Y, Nomura T, Hagiwara N, Hosone M, Katayama H and Uchida E: A rare case of primary squamous cell carcinoma of the stomach and a review of the 56 cases reported in Japan. J Gastric Cancer 14: 58-62,
- 17. Dong C, Jiang M, Tan Y, Kong Y, Yang Z, Zhong C, Li D and Yuan Y: The clinicopathological features and prognostic factors of gastric squamous cell carcinoma. Medicine (Baltimore) 95: e4720, 2016.
- 18. Kato A, Sato N, Sugawara T, Takahashi K, Kito M, Makino K, Sato T, Shimizu D, Shirasawa H, Miura H, et al: Isolated loss of PMS2 immunohistochemical expression is frequently caused by heterogenous MLH1 promoter hypermethylation in Lynch syndrome screening for endometrial cancer patients. Am J Surg Pathol 40: 770-776, 2016.
- 19. Sharma M, Yang Z and Miyamoto H: Loss of DNA mismatch repair proteins in prostate cancer. Medicine (Baltimore) 99: e20124, 2020.
- 20. Callacondo D, Ganoza-Salas A, Anicama-Lima W, Quispe-Mauricio A and Longacre TA: Primary squamous cell carcinoma of the stomach with paraneoplastic leukocytosis: A case report and review of literature. Hum Pathol 40: 1494-1498, 2009.
- 21. Parks RE: Squamous neoplasms of the stomach. Am J Roentgenol Radium Ther Nucl Med 101: 447-449, 1967.

- 22. Takita J, Kato H, Miyazaki T, Nakajima M, Fukai Y, Masuda N, Manda R, Fukuchi M and Kuwano H: Primary squamous cell carcinoma of the stomach: A case report with immunohistochemical and molecular biologic studies. Hepatogastroenterology 52: 969-974, 2005.
- 23. Volpe CM, Hameer HR, Masetti P, Pell M, Shaposhnikov YD and Doerr RJ: Squamous cell carcinoma of the stomach. Am Surg 61: 1076-1078, 1995.
- 24. Chen Y, Zhu H, Xu F, Cao Y, Gu X, Wan Y and Gou H: Clinicopathological characteristics, treatment, and prognosis of 21 patients with primary gastric squamous cell carcinoma. Gastroenterol Res Pract 2016: 306254, 2016.
- 25. von Waagner W, Wang Z and Picon AI: A rare case of a primary squamous cell carcinoma of the stomach presenting as a submucosal mas. Case Rep Surg 2015: 482342, 2015.
- 26. Karaca M, Tural D, Kocoglu H, Selcukbiricik F, Bilgetekin I and Özet A: Adjuvant chemotherapy for gastric cancer in elderly patients has same benefits as in younger patients. J Cancer Res Ther 14: 593-596, 2018.
- 27. Yang J, Liu J, Gao S, Yang Y, Kong W, Ren W, Zhu L, Yang M, Wei J, Zou Z et al: Use of simultaneous radiation boost achieves high treatment response rate in patients with metastatic gastric cancer. J Cancer Res Ther 14: 36-39, 2018.
- 28. Meng Y, Zhang J, Wang H, Zhang Y, Sun R, Zhang Z, Gao F, Huang C and Zhang S: Poorer prognosis in patients with advanced gastric squamous cell carcinoma compared with adenocarcinoma of the stomach: Case report. Medicine (Baltimore) 96: e9224, 2017.
- 29. Guzman Rojas P, Parikh J, Vishnubhotla P and Oharriz JJ: Primary gastric squamous cell carcinoma. Cureus 10: e2389,
- 30. Gülçiçek OB, Solmaz A, Özdoğan K, Erçetin C, Yavuz E, Yiğitbaş H, Çelebi F and Altınay S: Primary squamous cell carcinoma of the stomach. Ulus Cerrahi Derg 32: 221-223,
- 31. Zito Marino F, Amato M, Ronchi A, Panarese I, Ferraraccio F, De Vita F, Tirino G, Martinelli E, Troiani T, Facchini G, *et al*: Microsatellite status detection in gastrointestinal cancers: PCR/NGS is mandatory in negative/patchy MMR immunohistochemistry. Cancers (Basel) 14: 2204, 2022.



This work is licensed under a Creative Commons Attribution-NonCommercial-NoDerivatives 4.0 International (CC BY-NC-ND 4.0) License.