



Article Onset of Oral Lichenoid Lesions and Oral Lichen Planus Following COVID-19 Vaccination: A Retrospective Analysis of about 300,000 Vaccinated Patients

Moritz Hertel¹, Andrea-Maria Schmidt-Westhausen², Stephanie Wendy¹, Max Heiland¹, Susanne Nahles¹, Robert Preissner³ and Saskia Preissner^{1,*}

- ¹ Department of Oral and Maxillofacial Surgery, Charité—Universitätsmedizin Berlin, Corporate Member of Freie Universität Berlin, Humboldt-Universität zu Berlin, and Berlin Institute of Health, Augustenburger Platz 1, 13353 Berlin, Germany; moritz.hertel2208@gmail.com (M.H.); stephanie.wendy@charite.de (S.W.); max.heiland@charite.de (M.H.); susanne.nahles@charite.de (S.N.)
- ² Department of Periodontology, Oral Medicine and Oral Surgery, Charité—Universitätsmedizin Berlin, Corporate Member of Freie Universität Berlin, Humboldt-Universität zu Berlin, and Berlin Institute of Health, Aßmannshauser Str. 4–6, 14197 Berlin, Germany; schmidt-westhausen@charite.de
- ³ Institute of Physiology and Science-IT, Charité—Universitätsmedizin Berlin, Corporate Member of Freie Universität Berlin, Humboldt-Universität zu Berlin, and Berlin Institute of Health, Philippstr. 12, 10115 Berlin, Corporate and Science and Berlin Institute of Health, Philippstr. 12,
- 10115 Berlin, Germany; robert.preissner@charite.de * Correspondence: saskia.preissner@charite.de

Abstract: Introduction: Onset of oral lichenoid lesions (OLL) or oral lichen planus (OLP) can be rare adverse reactions to vaccines. Recently, the first solitary cases were reported after COVID-19 vaccination. The aim of the present study was to assess if an increased frequency of OLL/OLP can be found after COVID-19 vaccination within a large real-world cohort. It was assumed that the incidence of OLL/OLP was significantly higher in subjects who received COVID-19 vaccine (cohort I) compared to individuals who were not vaccinated (cohort II). Patients and Methods: Initial cohorts of 274,481 vaccinated and 9,429,892 not vaccinated patients were retrieved from the TriNetX database (TriNetX, Cambridge, Massachusetts, USA), and matched for age, gender and the frequency of use of non-steroidal anti-inflammatory drugs, beta blockers, and angiotensin-converting enzyme inhibitors. Results: After matching each cohort, we accounted for 217,863 patients. Among cohort I, 146 individuals had developed OLL/OLP within 6 days after COVID-19 vaccination (88 and 58 subjects had received mRNA- and adenovirus vector-based vaccines), whereas in cohort II, 59 patients were newly diagnosed with OLL/OLP within 6 days after having visited the clinic for any other reason. The risk of developing OLL/OLP was calculated as 0.067% vs. 0.027%, for cohorts I and II, whereby the risk difference was highly significant (p < 0.001; log-rank test). RR and OR were 2.475 (95% CI = 1.829; 3.348) and 2.476 (95% CI = 1.830; 3.350), respectively. Discussion: The hypothesis was confirmed. Accordingly, the obtained results suggest that the onset of OLL/OLP is a rare adverse drug reaction to COVID-19 vaccines, especially to mRNA vaccines. Thus far, it remains unknown if specific components of the formulations cause a type IV hypersensitive reaction corresponding to OLL, or if the immune response post vaccination triggers a T cell-driven autoimmune reaction directed against the basal layer of keratinocytes of the oral mucosa in terms of OLP. Although OLL and OLP are both classified as premalignant lesions, spontaneous remission may be expected over time, at least in the case of OLL. Therefore, the presented findings should not place any limitation toward the use of COVID-19-vaccines in broad levels of the population.

Keywords: oral lichenoid lesion; oral lichen planus; adverse drug reaction; COVID-19 vaccine; SARS-CoV-2; real-world data



Citation: Hertel, M.; Schmidt-Westhausen, A.-M.; Wendy, S.; Heiland, M.; Nahles, S.; Preissner, R.; Preissner, S. Onset of Oral Lichenoid Lesions and Oral Lichen Planus Following COVID-19 Vaccination: A Retrospective Analysis of about 300,000 Vaccinated Patients. *Vaccines* **2022**, *10*, 480. https://doi.org/10.3390/ vaccines10030480

Academic Editor: Moriya Tsuji

Received: 16 February 2022 Accepted: 18 March 2022 Published: 20 March 2022

Publisher's Note: MDPI stays neutral with regard to jurisdictional claims in published maps and institutional affiliations.



Copyright: © 2022 by the authors. Licensee MDPI, Basel, Switzerland. This article is an open access article distributed under the terms and conditions of the Creative Commons Attribution (CC BY) license (https:// creativecommons.org/licenses/by/ 4.0/).

1. Introduction

Since the first cases arose in 2019, the coronavirus disease (COVID-19) caused by the severe acute respiratory coronavirus 2 (SARS-CoV-2) became a worldwide pandemic, and it is widely seen as today's major challenge to the world's healthcare systems [1]. A potential relief has been provided by the development of the SARS-CoV-2 (COVID-19) vaccines. Most of the sera are based on the presentation of the viral spike protein to the hosts immune system leading to active immunization by inducing an antigen-specific humoral response, specifically the formation of neutralizing antiviral immunoglobulins. The active agents are either mRNA coated in lipid nanoparticles (LNP) (e.g., BNT162b2 (BioNTech/Pfizer) and mRNA-1273 (Moderna)) or adenovirus vectors (e.g., ChAdOx1 nCoV-19 (Astra Zeneca), Ad26.COV2.S (Johnson & Johnson) and Gam-COVID-19-Vac (Gamaleya National Centre of Epidemiology and Microbiology)). Different from this approach, inactivated SARS-CoV-2 is available for vaccination as well (CoronaVac (Sinovac)). Clinical trials have shown both high reactivity and protection against COVID-19, especially regarding severe courses of the disease. Furthermore, safety profiles were found to be acceptable, despite minor adverse effects such as pain, fever, chills and fatigue having been reported [2–10]. However, severe adverse drug reactions (ADR) and adverse drug events (ADE) have emerged as new obstacles to the efforts to bring the pandemic to an end. In this regard, eosinophilic lung disease, cerebral venous sinus thrombosis, (CVST) pulmonary embolism and vaccineinduced immune thrombocytopenia (VITT) were found to be associated with the use of COVID-19 vaccines, especially the adenovirus vector-based sera [11-17]. Due to the fact that all COVID-19 vaccines have been produced, tested and delivered at unparalleled speed, more undesirable long-term effects as well as rare adverse events might become evident over time. Although reports on risks and complications may contribute to vaccine hesitancy, it is of uncontroversial ethical relevance that potential ADRs are well investigated and reported to the public, especially as a vast majority might choose vaccination over no vaccination due to the overweight of advantages.

The subject was brought into the focus of the authors when two patients presented themselves in the Department of Oral and Maxillofacial Surgery at the Charité —Universitätsmedizin Berlin (Head: Univ.-Prof. Dr. Dr. Max Heiland) after having developed multifocal oral lichenoid lesions (OLL) following COVID-19 vaccination. In September 2021, a 50-year-old male presented with bilateral whitish papules and plaques of the buccal mucosa (Figure 1A–C), which had appeared nine days after having received a second dose of mRNA-LNP spike protein BNT162b2. Eleven days later, a 57-year-old female was referred to the clinic for having developed whitish striae in the upper and lower vestibules 14 days after application of a second course of the same vaccine. Both subjects underwent biopsies, whereby the suspicion of oral lichenoid lesions (OLL)/oral lichen planus (OLP) was confirmed histologically.

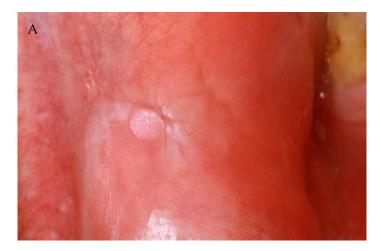

Figure 1. Cont.

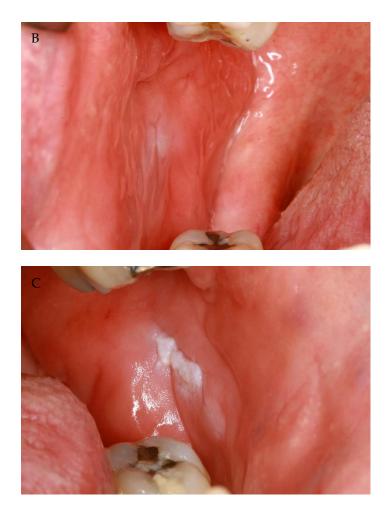

Figure 1. (A–C): Fifty-year old male with bilateral whitish papules and plaques of the buccal mucosa, which had appeared nine days after having received a second dose of mRNA-LNP spike protein BNT162b2.

Lichen planus (LP) is an autoimmune disease of unknown cause. It potentially affects the skin and/or the mucous membranes, including the oral mucosa. Different from LP/OLP, OLL is a type IV hypersensitive reaction toward noxious agents, such as corrosion products, or certain medication, e.g., non-steroidal anti-inflammatory drugs (NSAIDs), beta-blockers and angiotensin-converting enzyme (ACE) inhibitors. Therefore, OLL is termed lichenoid drug eruption as well [18]. Neither from clinical nor from histopathological characteristics can OLP and OLL be safely distinguished. As a consequence, we refer to both entities as OLL/OLP hereinafter. Efflorescences of both OLP and OLL vary from whitish lesions, specifically striae, plaques and papules to reddish alterations, which correspond to atrophy, erosion/ulceration or bullae. These lesions can occur solely or in any combination. The typical histopathology of OLP and OLL is characterized by an immunologic reaction dominated by CD8+ cytotoxic T cells, which directs against the basal layer of keratinocytes [19]. Hence, apoptotic cells can be found within the oral squamous epithelium (so-called Civatte bodies). Lichen planus and lichenoid drug eruption were previously described as extremely rare adverse reactions to vaccination, especially related to hepatitis B vaccine [20]. Drago and Rebora assumed that HBsAg and a sensitizing protein S play a role in the pathogenesis of OLL/OLP secondary to hepatitis B vaccination. The authors emphasized that protein S provides epitopes similar to keratinocytes, which might trigger an autoimmune response driven by cytotoxic T lymphocytes [21]. Furthermore, hepatitis B and rabies vaccination were observed to be associated with pediatric LP [22]. Regarding COVID-19 vaccination, an associated onset of cutaneous LP was recently reported by Hiltun et al., Merhy et al., Piccolo et al., as well as Belina et al. [23–26]. McMahon and co-workers found four cases with "lichen-like" histopathologic pattern among biopsies of 803 cutaneous reactions to COVID-19 vaccines [27]. A subsequently performed search of the recent literature revealed two reports of oral lichen planus following COVID-19 vaccine [28,29]. One male patient had received vector-based Ad26.COV2.S [28], whereas in the second report, "COVID-19 vaccine" was not further specified [29].

The aim of the present study was to investigate if an association between COVID-19 vaccination and the onset of OLL/OLP can be found not only in individual cases, but in a larger cohort based on real-world data. It was hypothesized that the incidence of OLL/OLP was significantly higher in patients who received COVID-19 vaccination compared to subjects who were not vaccinated.

To access data on the subject, the TriNetX Global Health Research Network (TriNetX, Cambridge, Massachusetts, USA) appeared to be appropriate, as it provides real-world data in high numbers. Medical records of more than 250 million patients have been implemented into the database by October 2021. TriNetX is a research network fed with clinical data by over 120 health care organizations (HCO) from 19 countries. Its intent is to connect healthcare institutes and contract research sites and biopharmaceutical companies to access longitudinal medical data, and to provide state-of-the-art analytics. It has already been used to research the COVID-19 pandemic [30,31].

2. Patients and Methods

2.1. Inclusion and Exclusion Criteria

TriNetX was accessed on October 24th, 2021, and the eligibility period was limited back to December 1st, 2020. The database was initially searched for both patients who had received at least one intramuscular injection of mRNA LNP- or adenovirus vector-based COVID-19 vaccine, and individuals who were not vaccinated against COVID-19. The initial cohorts together accounted for over 40 million subjects, which by far is above the capacity of the analysis tools of TriNetX. Hence, further inclusion criteria were defined as a visit of the HCO for evaluation and management services, and a most recent body mass index (BMI) value of 19–30 kg/m².

2.2. Matching Process

Stratified and balanced sub-cohorts across current age and gender distribution, as well as the frequencies of the use of NSAIDs, beta-blockers and ACE inhibitors within the last three months before visiting the HCO, were retrieved from the initial cohorts as shown in Figure 2 in order to mitigate confounder bias via propensity score.

2.3. Statistical Analysis

After defining the primary outcome as "onset of OLL/OLP" within 6 days after COVID-19 vaccination regarding cohort I, and 6 days after visit of the HCO for any other reason for cohort II, Kaplan–Meier analysis was performed, and risk ratio (RR) as well as odds ratio (OR) were calculated for the respective groups. Statistical analysis was performed applying the log-rank test, whereby $p \le 0.05$ was defined as significance threshold.



CONSORT 2010 Flow Diagram

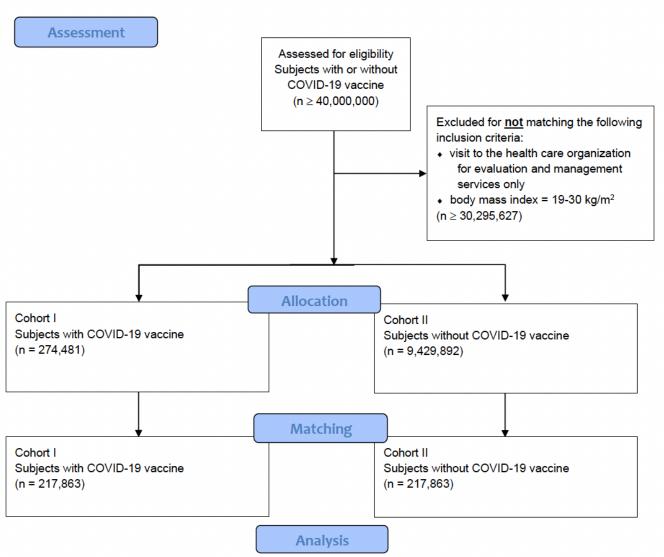

Figure 2. Modified CONSORT flow chart. Note that the number of eligible subjects was \geq 40,000,000, which is above the analysis capacity of TriNetX. As a consequence, additional inclusion criteria were necessary to restrict the enclosure of patients.

3. Results

According to the inclusion and exclusion criteria, 274,481 and 9,429,892 individuals were eligible for cohorts I and II, respectively. After matching each cohort, we accounted for 217,863 patients. The demographic characteristics and the frequencies of the use of NSAIDs, beta-blockers and ACE inhibitors are displayed in Table 1. Despite the described matching process, a difference in the proportion of the subjects using NSAIDs remained (n cohort I: 48769 (22.39%) vs. cohort II: 47993 (22.03%); p = 0.046).

		Before M	latching		After Matching				
	Cohort I	Cohort II	р	Standardized Mean Difference	Cohort I	Cohort II	p	Standardized Mean Difference	
Number of patients (n)	274,481	9,429,892			217,863	217,863			
Female	155,976 (56.85%)	5,017,913 (53.24%)	< 0.001	0.0726	122,267 (56.12%)	121,547 (55.80%)	0.028	0.0066	
Male	118,447 (43.15%)	4,409,276 (46.76)	< 0.001	0.0725	95,555 (43.88%)	96,080 (44.20%)	0.109	0.0048	
Mean current age	54.14	45.49	< 0.001	0.3902	53.10	53.00	0.145	0.0044	
Standard deviation	21.43	22.87			21.81	22.54			
Minimum	12	0			12	12			
Maximum	90	90			90	90			
Use of:									
NASIDs	78,580 (28.62%)	269,470 (2.86%)	< 0.001	0.7565	48,769 (22.39%)	47,993 (22.03%)	0.046	0.0085	
beta- blockers	82,560 (30.08%)	307,846 (3.27%)	< 0.001	0.7710	38,832 (17.82%)	38,371 (17.61%)	0.067	0.0055	
ACE inhibitors	50,575 (18.43%)	181,469 (1.92%)	< 0.001	0.5673	28,638 (13.15%)	28,700 (13.17%)	0.781	0.0008	

Table 1. Demographic characteristics and the frequencies of the use of NSAIDs, beta-blockers and ACE inhibitors of the cohorts I and II after matching process.

NSAIDs, non-steroidal anti-inflammatory drugs; ACE, angiotensin-converting enzyme.

Among the subjects of cohort I, 146 individuals had developed OLL/OLP within 6 days after COVID-19 vaccination. Eighty-eight and 58 subjects had received mRNA LNPand adenovirus vector-based vaccines. In cohort II, 59 patients were newly diagnosed with OLL/OLP within 6 days after having visited the HCO for any other reason. Accordingly, the risk of developing OLL/OLP was calculated as 0.067% vs. 0.027%, for cohorts I and II. The obtained risk difference of 0.04% was statistically highly significant (p < 0.001; 95% confidence interval (CI) = 0.00027; 0.00053). RR and OR were 2.475 (95% CI = 1.829; 3.348) and 2.476 (95% CI = 1.830; 3.350), respectively (Figure 3).

		ſ	Cohort Statistics				
Cohort		Patients in Cohort		atients with Outcome	Risk		
1 COVID-19 vaccine		217,863		146	0.067%		
2 No COVID-19 vaccine		217,863		59	0.027%		
ſ	Ris Differe		J	[Risk ————————————————————————————————————		Odds ———————————————————————————————————
Risk Difference	95 % C	il z	р	Risk Ratio	95 % CI	Odds Ratio	95 % CI
0.04%	(0.027%,0.0	053%) 6.078	< 0.0001	2.475	(1.829,3.348)	2.476	(1.83,3.35)

Figure 3. Number of patients with and without COVID-19 vaccination and risk of onset of oral lichen planus (OLP)/oral lichenoid lesions (OLL) within 6 days.

4. Discussion

The aim of the present study was to evaluate if the frequency of the onset of OLL/OLP was higher in patients who were immunized against COVID-19 (cohort I) than in individuals who were not vaccinated (cohort II). It was expected that the incidence of OLL/OLP was significantly higher among cohort I compared to cohort II. The hypothesis was confirmed

referring to a 6-day period after vaccination/visit of the HCO. Accordingly, OLL/OLP appears to be a potential adverse drug reaction to COVID-19 vaccines, especially against mRNA LNP. However, the presented analysis found cases of newly diagnosed OLL/OLP in which adenovirus vectors had been administered as well. It may therefore be carefully assumed that the presentation of the viral spike protein to the hosts immune system might play a role in the pathological mechanism, causing OLL/OLP following COVID-19 vaccination. Despite this evidence, it remains unknown which exact component of the vaccines might be responsible for causing OLL/OLP. Furthermore, future studies are required to reveal the underlying pathological mechanisms. In the case of OLL, a certain cause is needed to unleash a type IV hypersensitive reaction, which might directly be an ingredient of the formulation. As for OLP, the immune stimulation following vaccination might presumably trigger a T cell-driven autoimmunologic reaction against the basal layer of keratinocytes of the oral mucosa. In accordance, long-term immunologic response to Ad26.COV2.S, including CD4+ and CD8+ T cell activation was shown inter alia by Alter et al. [32]. It has furthermore been discussed that the pathogenesis of COVID-19 might theoretically be enhanced by the presence of subneutralizing or cross-reactive nonneutralizing antibodies through ADRs/ADEs [33,34].

Despite the fact that OLL and OLP can cause complaints through erosion, ulceration or formation of bullae both are classified as premalignant lesions with an augmented risk of transformation into an oral squamous cell carcinoma (OSCC) [18]. Therefore, the presented findings implicate a potential risk of severe secondary consequential morbidity. However, spontaneous remission may be expected, at least in the case of OLL, which is why the risk of formation of OSCC can be cautiously estimated as being extremely low.

Along with the retrospective nature of the study, come certain limitations, which further studies may address, as outlined in the introduction, OLL and OLP cannot be distinguished, neither from the clinical presentation nor from histopathology. Thus, it remains uncertain if the recorded cases were OLL or OLP. If clinical follow-up would reveal a spontaneous remission over time, OLL could be diagnosed with relative certainty. In contrast, OLP/LP can be distinguished from OLL through the presence of cutaneous manifestations. Prospective clinical studies may consider differentiating between both entities. Thus far, it can be assumed that the majority of the lesions were OLL, as it is known to be associated with the use of different types of medication [18]. In this context, it needs to be discussed that the applied matching process could not completely eliminate the distribution difference in the frequency of the use of NSAIDs between both cohorts. As the percentage of patients using NSAIDs was higher in the cohort I (22.39 vs. 22.03%; p = 0.046) this might have at least contributed to the obtained results. To overcome the expressed limitations, future research might consider using a prospective approach to evaluate if the presented results can be confirmed thus far.

5. Conclusions

The results obtained from real-world data suggest that the onset of OLL/OLP is a rare adverse drug reaction to COVID-19 vaccines, especially to mRNA LNP. However, spontaneous remission may be expected over time, at least in the case of OLL. Hence, the findings of the present study should not place any limitation toward the use of COVID-19 vaccines in broad levels of the population.

Author Contributions: Conceptualization: R.P., S.P., M.H. (Moritz Hertel); methodology: R.P., S.P.; software: R.P.; validation: M.H. (Max Heiland), S.N., S.W.; formal analysis: S.W., A.-M.S.-W.; investigation: S.P., M.H. (Moritz Hertel); resources: R.P., M.H. (Max Heiland); data curation: A.-M.S.-W., S.W., S.P., M.H. (Moritz Hertel); writing—original draft preparation: M.H. (Moritz Hertel); writing—review and editing: M.H. (Moritz Hertel), M.H. (Max Heiland), A.-M.S.-W., R.P., S.P.; visualization: S.P., M.H. (Moritz Hertel); supervision: R.P., S.P.; project administration: S.P.; funding acquisition: R.P. All authors have read and agreed to the published version of the manuscript.

Funding: This work was supported by TRR295, KFO339 (RP).

Institutional Review Board Statement: Not applicable.

Informed Consent Statement: Not applicable.

Data Availability Statement: Raw data is available upon reasonable request.

Conflicts of Interest: The authors declare having no conflict of interest.

Ethics Approval: TriNetX is compliant with the Health Insurance Portability and Accountability Act (HIPAA), the United States federal law that protects the privacy and security of healthcare data. TriNetX is certified to the ISO 27001:2013 standard and maintains an Information Security Management System (ISMS) to ensure the protection of the healthcare data it has access to and to meet the requirements of the HIPAA Security Rule. Any data displayed on the TriNetX Platform in aggregate form, or any patient level data provided in a dataset generated by the TriNetX Platform, only contains de-identified data as per the de-identification standard defined in Section §164.514(a) of the HIPAA Privacy Rule. The process by which the data is de-identified is attested to through a formal determination by a qualified expert as defined in Section §164.514(b)(1) of the HIPAA Privacy Rule. This formal determination by a qualified expert, refreshed in December 2020, supersedes the need for TriNetX's previous waiver from the Western Institutional Review Board (IRB). The TriNetX network contains data provided by participating Healthcare Organizations (HCOs), each of which represents and warrants that it has all necessary rights, consents, approvals and authority to provide the data to TriNetX under a Business Associate Agreement (BAA), as long as their name remains anonymous as a data source and their data are utilized for research purposes. The data shared through the TriNetX Platform are attenuated to ensure that they do not include sufficient information to facilitate the determination of which HCO contributed which specific information about a patient [35].

References

- Pollard, C.A.; Morran, M.P.; Nestor-Kalinoski, A.L. The COVID-19 pandemic: A global health crisis. *Physiol. Genom.* 2020, 52, 549–557. [CrossRef] [PubMed]
- Ramasamy, M.N.; Minassian, A.M.; Ewer, K.J.; Flaxman, A.L.; Folegatti, P.M.; Owens, D.R.; Voysey, M.; Aley, P.K.; Angus, B.; Babbage, G.; et al. Safety and immunogenicity of ChAdOx1 nCoV-19 vaccine administered in a prime-boost regimen in young and old adults (COV002): A single-blind, randomised, controlled, phase 2/3 trial. *Lancet* 2021, 396, 1979–1993. [CrossRef]
- Voysey, M.; Clemens, S.A.C.; Madhi, S.A.; Weckx, L.Y.; Folegatti, P.M.; Aley, P.K.; Angus, B.; Baillie, V.L.; Barnabas, S.L.; Bhorat, Q.E.; et al. Safety and efficacy of the ChAdOx1 nCoV-19 vaccine (AZD1222) against SARS-CoV-2: An interim analysis of four randomised controlled trials in Brazil, South Africa, and the UK. *Lancet* 2021, 397, 99–111. [CrossRef]
- Falsey, A.R.; Sobieszczyk, M.E.; Hirsch, I.; Sproule, S.; Robb, M.L.; Corey, L.; Neuzil, K.M.; Hahn, W.; Hunt, J.; Mulligan, M.J.; et al. Phase 3 Safety and Efficacy of AZD1222 (ChAdOx1 nCoV-19) Covid-19 Vaccine. N. Engl. J. Med. 2021, 385, 2348–2360. [CrossRef] [PubMed]
- 5. Skowronski, D.M.; De Serres, G. Safety and Efficacy of the BNT162b2 mRNA Covid-19 Vaccine. *N. Engl. J. Med.* **2021**, *384*, 1576–1577. [CrossRef] [PubMed]
- Polack, F.P.; Thomas, S.J.; Kitchin, N.; Absalon, J.; Gurtman, A.; Lockhart, S.; Perez, J.L.; Perez Marc, G.; Moreira, E.D.; Zerbini, C.; et al. Safety and Efficacy of the BNT162b2 mRNA Covid-19 Vaccine. *N. Engl. J. Med.* 2020, 383, 2603–2615. [CrossRef] [PubMed]
- Baden, L.R.; El Sahly, H.M.; Essink, B.; Kotloff, K.; Frey, S.; Novak, R.; Diemert, D.; Spector, S.A.; Rouphael, N.; Creech, C.B.; et al. Efficacy and Safety of the mRNA-1273 SARS-CoV-2 Vaccine. N. Engl. J. Med. 2021, 384, 403–416. [CrossRef]
- Sadoff, J.; Gray, G.; Vandebosch, A.; Cardenas, V.; Shukarev, G.; Grinsztejn, B.; Goepfert, P.A.; Truyers, C.; Fennema, H.; Spiessens, B.; et al. Safety and Efficacy of Single-Dose Ad26.COV2.S Vaccine against Covid-19. N. Engl. J. Med. 2021, 384, 2187–2201. [CrossRef]
- Tanriover, M.D.; Doganay, H.L.; Akova, M.; Guner, H.R.; Azap, A.; Akhan, S.; Kose, S.; Erdinc, F.S.; Akalin, E.H.; Tabak, O.F.; et al. Efficacy and safety of an inactivated whole-virion SARS-CoV-2 vaccine (CoronaVac): Interim results of a double-blind, randomised, placebo-controlled, phase 3 trial in Turkey. *Lancet* 2021, 398, 213–222. [CrossRef]
- 10. Nogrady, B. Mounting evidence suggests Sputnik COVID vaccine is safe and effective. Nature 2021, 595, 339–340. [CrossRef]
- Schultz, N.H.; Sorvoll, I.H.; Michelsen, A.E.; Munthe, L.A.; Lund-Johansen, F.; Ahlen, M.T.; Wiedmann, M.; Aamodt, A.H.; Skattor, T.H.; Tjonnfjord, G.E.; et al. Thrombosis and Thrombocytopenia after ChAdOx1 nCoV-19 Vaccination. *N. Engl. J. Med.* 2021, 384, 2124–2130. [CrossRef] [PubMed]
- 12. Bayas, A.; Menacher, M.; Christ, M.; Behrens, L.; Rank, A.; Naumann, M. Bilateral superior ophthalmic vein thrombosis, ischaemic stroke, and immune thrombocytopenia after ChAdOx1 nCoV-19 vaccination. *Lancet* **2021**, *397*, e11. [CrossRef]
- 13. Gangi, A.; Mobashwera, B.; Ganczakowski, M.; Ayto, R. Imaging and Hematologic Findings in Thrombosis and Thrombocytopenia after ChAdOx1 nCoV-19 (AstraZeneca) Vaccination. *Radiology* **2021**, *302*, 211546. [CrossRef] [PubMed]
- Strobel, D.; Haberkamp, S.; Zundler, S. Portal Vein Thrombosis due to Vaccine-Induced Immune Thrombotic Thrombocytopenia (VITT) after Covid Vaccination with ChAdOx1 nCoV-19. Ultraschall Med. 2021, 42, 551–552. [CrossRef] [PubMed]

- 15. Greinacher, A.; Thiele, T.; Warkentin, T.E.; Weisser, K.; Kyrle, P.A.; Eichinger, S. Thrombotic Thrombocytopenia after ChAdOx1 nCov-19 Vaccination. *N. Engl. J. Med.* **2021**, *384*, 2092–2101. [CrossRef]
- Scully, M.; Singh, D.; Lown, R.; Poles, A.; Solomon, T.; Levi, M.; Goldblatt, D.; Kotoucek, P.; Thomas, W.; Lester, W. Pathologic Antibodies to Platelet Factor 4 after ChAdOx1 nCoV-19 Vaccination. N. Engl. J. Med. 2021, 384, 2202–2211. [CrossRef] [PubMed]
- 17. Simon, H.U.; Karaulov, A.V.; Bachmann, M.F. Strategies to Prevent SARS-CoV-2-Mediated Eosinophilic Disease in Association with COVID-19 Vaccination and Infection. *Int. Arch. Allergy Immunol.* **2020**, *181*, 624–628. [CrossRef]
- 18. Alrashdan, M.S.; Cirillo, N.; McCullough, M. Oral lichen planus: A literature review and update. *Arch. Dermatol. Res.* **2016**, *308*, 539–551. [CrossRef]
- Chanprapaph, K.; Pomsoong, C.; Tankunakorn, J.; Eden, C.; Suchonwanit, P.; Rutnin, S. Comparative Analyses of Clinical Features, Histopathology, and CD123 Immunohistochemistry of Oral Lupus Erythematosus, Lichen Planus, and Other Lichenoid Lesions. *Dermatology* 2021, 1, 1–12. [CrossRef]
- 20. Lai, Y.C.; Yew, Y.W. Lichen planus and lichenoid drug eruption after vaccination. Cutis 2017, 100, E6-E20. [PubMed]
- 21. Drago, F.; Rebora, A. Cutaneous immunologic reactions to hepatitis B virus vaccine. *Ann. Intern. Med.* **2002**, *136*, 780–781. [CrossRef] [PubMed]
- Bansal, D.; Kamboj, M.; Anand, R.; Pandiar, D.; Narwal, A.; Sivakumar, N.; Devi, A. Association of childhood vaccination with pediatric lichen planus: A systematic review. *Int. J. Dermatol.* 2021, *48*, 344–351. [CrossRef]
- Hiltun, I.; Sarriugarte, J.; Martinez-de-Espronceda, I.; Garces, A.; Llanos, C.; Vives, R.; Yanguas, J.I. Lichen planus arising after COVID-19 vaccination. J. Eur. Acad. Dermatol. Venereol. 2021, 35, e414–e415. [CrossRef]
- Merhy, R.; Sarkis, A.S.; Kaikati, J.; El Khoury, L.; Ghosn, S.; Stephan, F. New-onset cutaneous lichen planus triggered by COVID-19 vaccination. J. Eur. Acad. Dermatol. Venereol. 2021, 35, e729–e730. [CrossRef]
- 25. Piccolo, V.; Mazzatenta, C.; Bassi, A.; Argenziano, G.; Cutrone, M.; Grimalt, R.; Russo, T. COVID vaccine-induced lichen planus on areas previously affected by vitiligo. *J. Eur. Acad. Dermatol. Venereol.* **2021**, *36*, e28–e30. [CrossRef] [PubMed]
- Belina, M.E.; Sarver, M.M.; Al-Rohil, R.; Fresco, A. Lichen striatus post-COVID-19 vaccination. JAAD Case Rep. 2021, 16, 16–18. [CrossRef] [PubMed]
- McMahon, D.E.; Kovarik, C.L.; Damsky, W.; Rosenbach, M.; Lipoff, J.B.; Tyagi, A.; Chamberlin, G.; Fathy, R.; Nazarian, R.M.; Desai, S.R.; et al. Clinical and pathologic correlation of cutaneous COVID-19 vaccine reactions including V-REPP: A registry-based study. J. Am. Acad. Dermatol. 2021, 86, 113–121. [CrossRef]
- Troeltzsch, M.; Gogl, M.; Berndt, R.; Troeltzsch, M. Oral lichen planus following the administration of vector-based COVID-19 vaccine (Ad26.COV2.S). Oral. Dis. 2021, 47, 12–18. [CrossRef]
- 29. Sharda, P.; Mohta, A.; Ghiya, B.C.; Mehta, R.D. Development of oral lichen planus after COVID -19 vaccination-a rare case. *J. Eur. Acad. Dermatol. Venereol.* 2021, *36*, e82–e83. [CrossRef] [PubMed]
- 30. Mura, C.; Preissner, S.; Nahles, S.; Heiland, M.; Bourne, P.E.; Preissner, R. Real-world evidence for improved outcomes with histamine antagonists and aspirin in 22,560 COVID-19 patients. *Signal Transduct. Target. Ther.* **2021**, *6*, 267. [CrossRef] [PubMed]
- 31. Seeland, U.; Coluzzi, F.; Simmaco, M.; Mura, C.; Bourne, P.E.; Heiland, M.; Preissner, R.; Preissner, S. Evidence for treatment with estradiol for women with SARS-CoV-2 infection. *BMC Med.* **2020**, *18*, 369. [CrossRef] [PubMed]
- Alter, G.; Yu, J.; Liu, J.; Chandrashekar, A.; Borducchi, E.N.; Tostanoski, L.H.; McMahan, K.; Jacob-Dolan, C.; Martinez, D.R.; Chang, A.; et al. Immunogenicity of Ad26.COV2.S vaccine against SARS-CoV-2 variants in humans. *Nature* 2021, 596, 268–272. [CrossRef] [PubMed]
- Bournazos, S.; Gupta, A.; Ravetch, J.V. The role of IgG Fc receptors in antibody-dependent enhancement. *Nat. Rev. Immunol.* 2020, 20, 633–643. [CrossRef] [PubMed]
- 34. Zheng, J.; Deng, Y.; Zhao, Z.; Mao, B.; Lu, M.; Lin, Y.; Huang, A. Characterization of SARS-CoV-2-specific humoral immunity and its potential applications and therapeutic prospects. *Cell. Mol. Immunol.* **2021**, *19*, 150–157. [CrossRef] [PubMed]
- 35. Publication Guidelines. Available online: https://trinetx.com/trinetx-publication-guidelines/ (accessed on 18 January 2022).