

## Article

# Gandouling Mitigates CuSO<sub>4</sub>-Induced Heart Injury in Rats

Shuzhen Fang<sup>1,2,†</sup>, Wenming Yang<sup>2,\*,†</sup>, Kangyi Zhang<sup>3</sup> and Chuanyi Peng<sup>3</sup>

<sup>1</sup> University Hospital, Anhui Agricultural University, 130 Changjiang Road West, Shushan District, Hefei 230036, China

<sup>2</sup> Department of Neurology, The First Affiliated Hospital of Anhui University of Chinese Medicine, 117 Meishan Road, Shushan District, Hefei 230031, China

<sup>3</sup> School of Tea and Food Science & Technology, Anhui Agricultural University, 130 Changjiang Road West, Shushan District, Hefei 230036, China

\* Correspondence: yangwm8810@126.com

† These authors contributed equally to this work.

**Simple Summary:** Wilson's disease (WD) is a rare autosomal recessive inherited disorder of copper (Cu) metabolism, which is one of the few neurogenetic diseases with a cure. Cu deposition in the heart tissue is a mechanism of cardiac involvement. Importantly, Gandouling (GDL) effectively promotes the excretion of intracellular Cu. Therefore, the purpose of this study was to evaluate the protective effects of GDL on heart injuries and the underlying mechanisms in a copper sulfate (CuSO<sub>4</sub>)-induced animal model. The results showed that the protective effect of GDL on the heart was superior to that of penicillamine.

**Abstract:** We assessed the protective effects of Gandouling (GDL) on copper sulfate (CuSO<sub>4</sub>)-induced heart injuries in Sprague–Dawley rats, which were randomly divided into the control, CuSO<sub>4</sub>, GDL + CuSO<sub>4</sub> and penicillamine + CuSO<sub>4</sub> groups. The rats received intragastric GDL (400 mg/kg body weight) once per day for 42 consecutive days after 56 days of CuSO<sub>4</sub> exposure, and penicillamine was used as a positive control. The levels of plasma inflammatory cytokines (IMA, hFABP, cTn-I and BNP) were determined using the enzyme-linked immunosorbent assay. The histopathological symptoms were evaluated using hematoxylin and eosin staining and transmission electron microscopy. To determine the underlying mechanism, Western blotting was conducted for the detection of the heme oxygenase 1 (HO-1) expression. The results revealed that GDL supplementation alleviated the histopathological symptoms of the rat heart tissue, promoted Cu excretion to attenuate impairment, and significantly decreased inflammatory cytokine levels in the plasma ( $p < 0.01$ ). In addition, GDL increased the HO-1 expression in the rat hepatic tissue. The protective effect of GDL on the heart was superior to that of penicillamine. Overall, these findings indicate that GDL alleviates hepatic heart injury after a Cu overaccumulation challenge, and GDL supplements can be beneficial for patients with Wilson's disease.

**Keywords:** Gandouling; copper-induced; heart injury; hepatolenticular degeneration; cardioprotective protection



**Citation:** Fang, S.; Yang, W.; Zhang, K.; Peng, C. Gandouling Mitigates CuSO<sub>4</sub>-Induced Heart Injury in Rats. *Animals* **2022**, *12*, 2703. <https://doi.org/10.3390/ani12192703>

Academic Editors: In Ho Kim, Shanmugam Sureshkumar and Balamuralikrishnan Balasubramanian

Received: 18 July 2022

Accepted: 26 September 2022

Published: 8 October 2022

**Publisher's Note:** MDPI stays neutral with regard to jurisdictional claims in published maps and institutional affiliations.



**Copyright:** © 2022 by the authors. Licensee MDPI, Basel, Switzerland. This article is an open access article distributed under the terms and conditions of the Creative Commons Attribution (CC BY) license (<https://creativecommons.org/licenses/by/4.0/>).

## 1. Introduction

Hepatolenticular degeneration or Wilson's disease (WD) is a rare autosomal recessive inherited disorder of copper (Cu) metabolism [1,2]. It was first defined by Kinnear Wilson in 1912 [3]. WD, characterized by the overaccumulation of Cu in the kidneys, brain, liver, and other vital organs, results from a ceruloplasmin synthesis obstacle and abnormal biliary Cu excretion induced by the *ATP7B* mutation [1,4]. The morbidity rate of WD is approximately 1–3 per 30,000 individuals worldwide [5,6]. Because of the latent onset of WD, early diagnosis and treatment can delay or stop disease progression.

Studies have mainly focused on the effects of WD on the liver, kidneys, brain, skeleton, cornea, and nervous system [1,2,7–9], with few studies evaluating the concurrent symptoms of cardiac injuries. Damages caused by WD can be categorized into cardiovascular disorders, such as cardiomyopathy, arrhythmia, and sudden cardiac death, and autonomic nervous system disorders. Therefore, in addition to the brain and liver, the heart is one of the primarily affected organs in patients with WD [10]. Azevedo evaluated the heart biopsy of a patient with WD and mild liver disease and discovered moderate myocardial injury. Moreover, the Cu content in the patient's heart muscles was 10 times that in normal heart muscles [11], suggesting that the myocardial injury was related to Cu deposition.

WD is one of few neurogenetic diseases with a cure. Regarding conventional Western medicine, metal chelation therapy, such as penicillamine therapy [9,12,13], is the first line of treatment for reducing Cu accumulation. However, this therapy causes allergic reactions and immunologic injuries [9,13], thereby limiting its clinical application. Traditional Chinese herbal medicines, such as Xiaoyao powder, Bushen Jianpi decoction, and Gandou [2], are advantageous because of their multi-channel, multi-target, and synergistic effects on WD [14–16]. Gandouling (GDL), a Chinese herbal medicine, was developed by the First Affiliated Hospital of Anhui University of Chinese Medicine [17] and has been widely used in the treatment of WD for decades with great therapeutic effect and less side effects for the past many years. In our previous studies, GDL improved cerebrovascular [9] and hepatic injuries [1], promoted the proliferation and differentiation of neural stem cells [2], and inhibited excessive mitophagy [18]. This study evaluated the protective effects of GDL on heart injuries and the underlying mechanisms in a copper sulfate ( $\text{CuSO}_4$ )-induced animal model.

## 2. Materials and Methods

### 2.1. Chemical Reagents

This study used GDL tablets (0.3 g/tablet) produced by the First Affiliated Hospital of Anhui University of Chinese Medicine, as described previously [2]. Penicillamine (0.125 g/tablet) was purchased from the Xinyi general pharmaceutical factory of Shanghai Fosun Pharmaceutical (Group) Co., Ltd (Shanghai, China).  $\text{CuSO}_4$  was of the highest grade and was purchased from Sigma (St. Louis, MO, USA). Heme oxygenase 1 (HO-1) was purchased from Shanghai Yuanye Biotechnology Co., Ltd. (Shanghai, China). Ischemia-modified albumin (IMA), cardiac troponin I (cTn-I), and heart-type fatty acid binding-protein (hFABP) were obtained from Nanjing Jiancheng Bioengineering Institute (Nanjing, China). Natriuretic peptide (BNP) commercial kits were purchased from Shanghai Yuanye Biotechnology Co., Ltd (Shanghai, China). Other reagents used were of the highest available grade.

### 2.2. Animals and Treatments

A total of 50 healthy male Sprague–Dawley rats weighing 200 to 260 g were obtained from the Experimental Animal Center of Anhui Medical University (Hefei, China). The animals were provided food and water ad libitum and were housed in a controlled environment at  $22 \pm 1$  °C with 50–60% humidity and under a 12 h light–dark cycle (8:00–20:00 light conditions). All animal experiments were performed in accordance with the National Institutes of Health Guide for the Care and Use of Laboratory Animals (NIH Publications No. 8023, revised 1978) and were reviewed and approved by the Institutional Animal Care and Use Committee of Anhui University of Chinese Medicine (ethical approval code: AUCM2014030311).

Experiments were designed to investigate the cardioprotective effects of GDL on  $\text{CuSO}_4$ -induced subacute heart injury (Figure 1). The dosages of GDL and penicillamine were used as previously described [9,18]. After one week of acclimation on laboratory food, the rats were randomly divided into four groups ( $n = 10$  per group): (a) control (saline only), (b)  $\text{CuSO}_4$ , (c) GDL (intragastrically administered, 400 mg/kg body weight [b.w.]) +  $\text{CuSO}_4$ , and (d) penicillamine (intragastrically administered, 100 mg/kg b.w.) +  $\text{CuSO}_4$ . Group (a)

served as a control and had free access to saline solution. Animals in the  $\text{CuSO}_4$ -exposed groups, including the groups (b), (c), and (d), received 0.185% (*m/v*)  $\text{CuSO}_4$  aqueous solution as drinking water and 1 g/kg (*m/m*)  $\text{CuSO}_4$  in the diet for 56 consecutive days before GDL and penicillamine exposure.  $\text{CuSO}_4$  exposed through drinking water and diet continued in the subsequent 42 days.



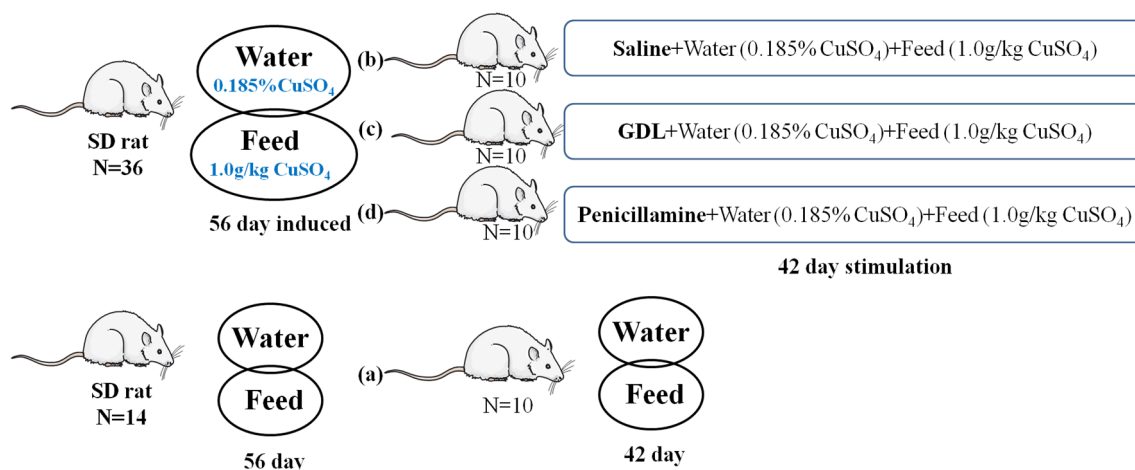

**Figure 1.** Schematic of the experimental design.

The rats were anesthetized and sacrificed by cervical dislocation 24 h after the end of the stimulation period. Plasma was obtained through the centrifugation of blood samples at 3000 rpm for 10 min and was stored at  $-80\text{ }^\circ\text{C}$  until analysis [19]. Some heart tissues were rinsed in ice-cold phosphate-buffered saline and were stored at  $-80\text{ }^\circ\text{C}$  for Cu analysis, and the remaining tissues were fixed with 4% paraformaldehyde and 2.5% glutaraldehyde at  $4\text{ }^\circ\text{C}$  for histopathological analyses.

### 2.3. Measurements for Assessing heart Damage

Blood samples were collected from the abdominal aorta. The levels of inflammatory cytokines, including IMA, hFABP, cTn-I, and BNP, in the plasma supernatant were determined using the enzyme-linked immunosorbent assay (ELISA) according to the manufacturer's protocols.

### 2.4. Determination of Cu Concentration

The wet decomposition method with  $\text{HNO}_3$ ,  $\text{H}_2\text{SO}_4$ , and  $\text{H}_2\text{O}_2$  was employed to digest the heart samples [20]. The digestive solutions were filtered through  $0.45\text{ }\mu\text{m}$  cellulose acetate membranes before being injected into an apparatus. Cu concentrations were determined using an inductively coupled plasma-optical emission spectrometer (ICP-OES, iCAP 6300 Series, Thermo, Waltham, MA, USA) [20], and the standard curve method was used for quantification. Each sample was analyzed in triplicate.

### 2.5. Histopathological Examination of the Heart Tissues

Heart histology was assessed using hematoxylin and eosin (H&E) staining (Wang et al., 2020). Paraffin blocks of the heart tissue were cut into  $4\text{ }\mu\text{m}$  thick sections (LKB-2088, Bromma, Sweden), and stained with H&E according to the standard protocol. The pathological analysis of the heart was performed as described in a study [19,21].

### 2.6. Ultrastructural Examination of the Heart tissue by Using a Transmission Electron Microscope

Samples were prepared as described previously [22] with some minor revisions. In brief, the heart tissues were fixed in 2.5% precooled glutaraldehyde with  $0.1\text{ mol/L}$  cacodylate buffer ( $\text{pH} = 7.4$ ), followed by post-fixation in 1% osmium tetroxide and dehydration. Subsequently, ultrathin sections ( $60\text{--}80\text{ nm}$ ) were randomly prepared on Cu grids, stained

with lead citrate and uranyl acetate, and observed using a transmission electron microscope (JEM-1230, Jeol, Tokyo, Japan).

### 2.7. Western Blot Analysis

Proteins were extracted from the frozen heart tissue lysates by using radioimmuno-precipitation assay buffer (Sigma-Aldrich, Shanghai, China) containing 1% phosphatase inhibitor cocktail (Sigma-Aldrich, Shanghai, China) and protease (Sigma-Aldrich, Shanghai, China). The lysates were centrifuged at  $13,000 \times g$  for 20 min at 4 °C [19], and the proteins were separated using an SDS-PAGE Gel Preparation Kit (Sangon Biotech, Shanghai, China) and were transferred to PVDF membranes. The membranes were incubated overnight with primary HO-1 or  $\beta$ -actin monoclonal antibodies (Proteintech, Wuhan, China) at 4 °C, followed by incubation with a secondary antibody (Proteintech, Wuhan, China). The target antigens were detected using standard chemiluminescence methods, and the band intensities were measured using Image J software (NIH Shareware, Ver. 1.47t, Bethesda, MD, USA) [18,19]. The relative intensity of the target band was defined as the ratio of the target band intensity to  $\beta$ -actin (internal control) band intensity.

### 2.8. Statistical Analysis

Data from the independent experiments are presented as means  $\pm$  standard deviations (SDs), and graphs were constructed using Prism 5.0 (GraphPad Software, La Jolla, CA, USA). On the basis of the results of Bartlett's test for equal variance, one-way analysis of variance was performed for determining differences among multiple groups. A post hoc analysis was conducted using either Dunnett's or Tukey's test for multiple comparisons. All statistical analyses were conducted using the GraphPad software, and two-sided  $p$  values of  $<0.05$  and  $<0.01$  were considered statistically significant [19,21].

## 3. Results

### 3.1. GDL Protect against $\text{CuSO}_4$ -Induced Heart Injury in Rats

To determine the effects of GDL on a  $\text{CuSO}_4$ -induced heart injury, GDL was intragastrically administered to the rats. The plasma levels of plasma IMA, hFABP, cTn-I, and BNP were determined using ELISA after 42 days of exposure. The plasma levels of IMA, hFABP, cTn-I, and BNP significantly increased after the  $\text{CuSO}_4$  exposure ( $p < 0.01$ ). GDL significantly attenuated the increases ( $p < 0.01$ ; Figure 2A–D) and exerted a much stronger effect than the positive control, that is, penicillamine ( $p < 0.01$ ). The results indicated that GDL provided more powerful protection against a  $\text{CuSO}_4$ -induced heart injury. To confirm the protective effects of GDL on a  $\text{CuSO}_4$ -induced heart injury, we analyzed the histopathological changes in the rat heart with H&E staining (Figure 3). Compared with the control heart, the heart in the  $\text{CuSO}_4$ -induced heart injury group exhibited some characteristics, such as slightly edematous, lightly stained, and even disappearing cells (Figure 3C,D). Both GDL and penicillamine significantly eliminated these pathological alterations. The histopathological observations in the GDL-treated rats were consistent with the levels of plasma inflammatory cytokines.

### 3.2. Effect of GDL on Ultrastructural Changes in the Heart Tissue

To further explore the protection against a  $\text{CuSO}_4$ -exposed heart injury from the GDL protective effects, the ultrastructure of myocardial tissue was observed and examined. As can be seen from Figure 4, compared with the control (Figure 4A,B), Cu overaccumulation led to a gradual rupture of the myofilament in the myocardial tissue, as well as mitochondrial vacuolation and obscurity to disappearance of the ridge line (Figure 4C,D). Interestingly, GDL stimulation significantly eliminated these pathological alterations (Figure 4E,F), which makes the protection effect better than the penicillamine stimulation, as shown in Figure 4G,H.



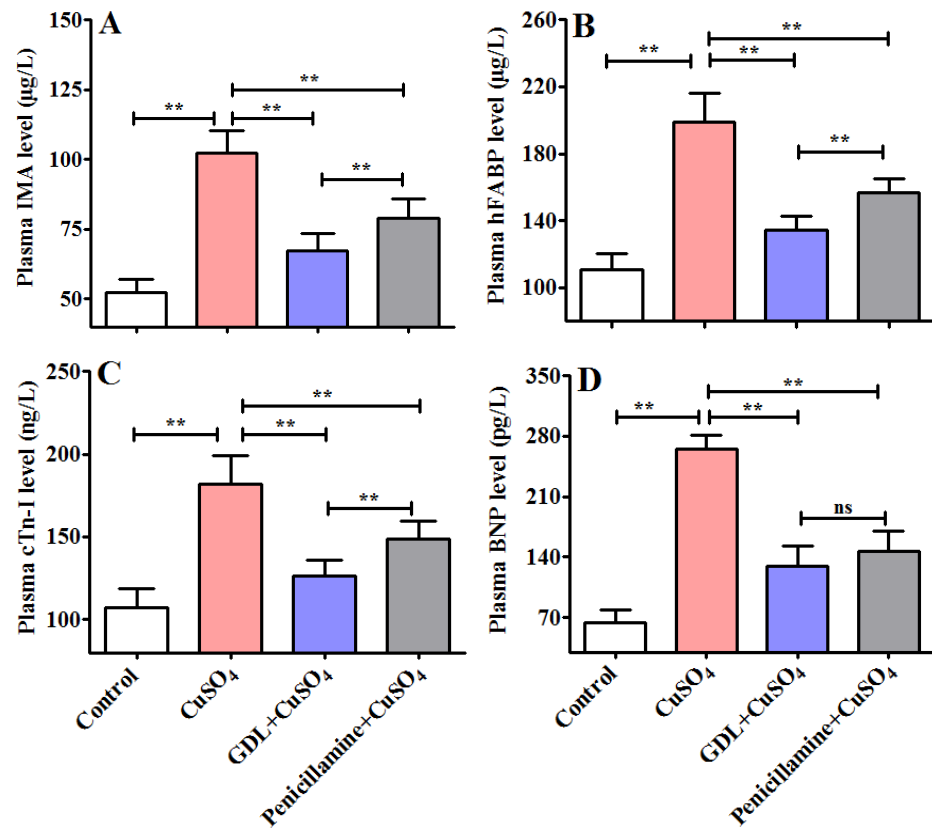

**Figure 2.** Effects of Gandouling (GDL) on copper sulfate (CuSO<sub>4</sub>)-induced heart injury in rats. (A) Plasma ischemia-modified albumin (IMA). (B) Plasma heart-type fatty acid binding-protein (Hfabp). (C) Plasma cardiac troponin I (cTn-I). (D) Plasma Natriuretic peptide (BNP). (A–D) Data are presented as mean ± SD (n = 10). \*\* p < 0.01. ns: no significance.



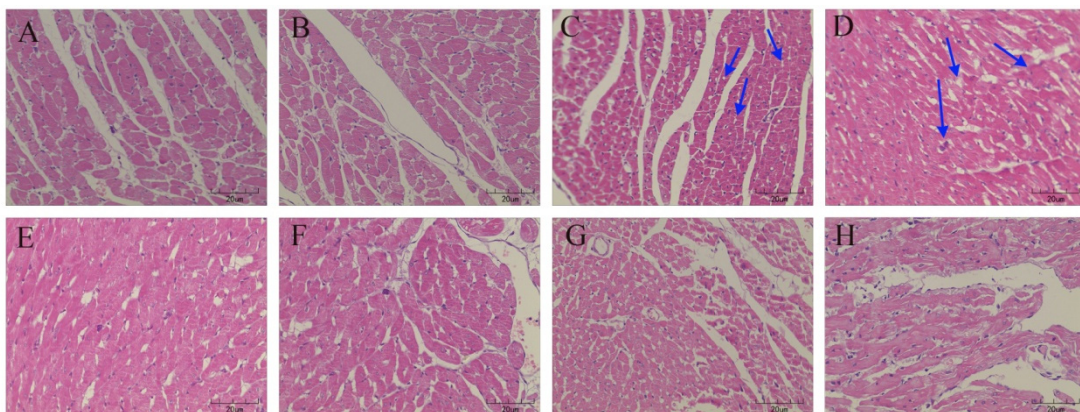

**Figure 3.** The results of pathological changes in the rat heart tissue after different treatments. (H&E staining × 400). (A,B) Control; (C,D) CuSO<sub>4</sub>; (E,F) GDL + CuSO<sub>4</sub>; (G,H) Penicillamine + CuSO<sub>4</sub>. The arrows indicated the pathological changes in the rat heart tissue after CuSO<sub>4</sub> exposure.



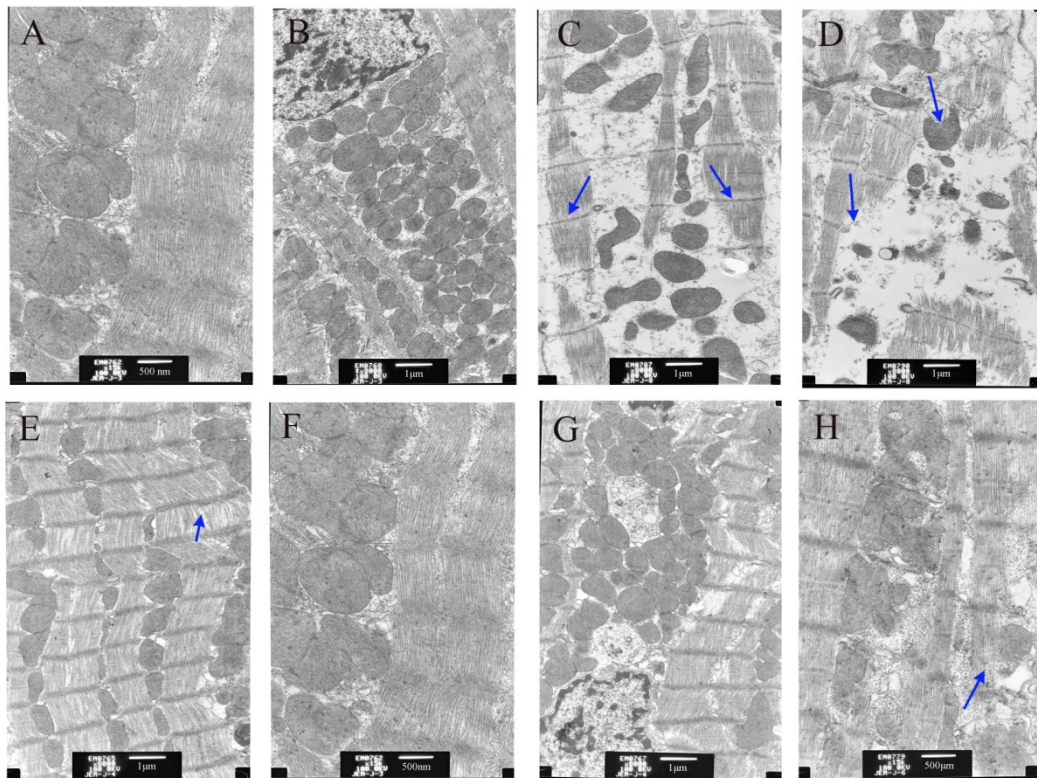

**Figure 4.** Ultrastructure of the rat heart tissue after different treatments under electron microscope. (A,B) Control; (C,D)  $\text{CuSO}_4$ ; (E,F) GDL +  $\text{CuSO}_4$ ; (G,H) Penicillamine +  $\text{CuSO}_4$ . The arrows indicated the ultrastructural changes after  $\text{CuSO}_4$  exposure, GDL and penicillamine treatments.

### 3.3. GDL Promotes Cu Excretion in the Heart Tissue to Attenuate Impairment

Cu overaccumulation in the heart tissues may contribute to WD development [3,4]. To determine the effects of GDL on Cu excretion in the heart tissue, Cu levels in the heart tissues were determined after 42 h of exposure by using an ICP-OES. The Cu level in the  $\text{CuSO}_4$ -induced heart tissues was 8.28  $\mu\text{g/g}$ , which was higher than that in the control heart tissue (6.01  $\mu\text{g/g}$ ,  $p < 0.01$ ); however, GDL significantly promoted Cu excretion to achieve the level of 6.60  $\mu\text{g/g}$  ( $p < 0.01$ ; Figure 5). The ability of GDL against Cu accumulation was equivalent to that of penicillamine ( $p > 0.05$ ).



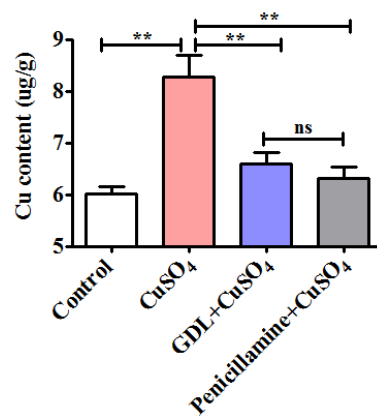

**Figure 5.** Effects of GDL on Cu excretion in the heart tissue. Data are presented as mean  $\pm$  SEM ( $n = 10$ ). \*\*  $p < 0.01$ . ns: no significance.

### 3.4. GDL Augments HO-1 Expression in the Heart Tissue

As shown in Figure 6, CuSO<sub>4</sub> exposure significantly downregulated the expression of HO-1, which ranged from 1.35 to 0.58 ( $p < 0.01$ ). However, GDL augmented the HO-1 expression, with the effect being significantly higher and better than that of penicillamine.



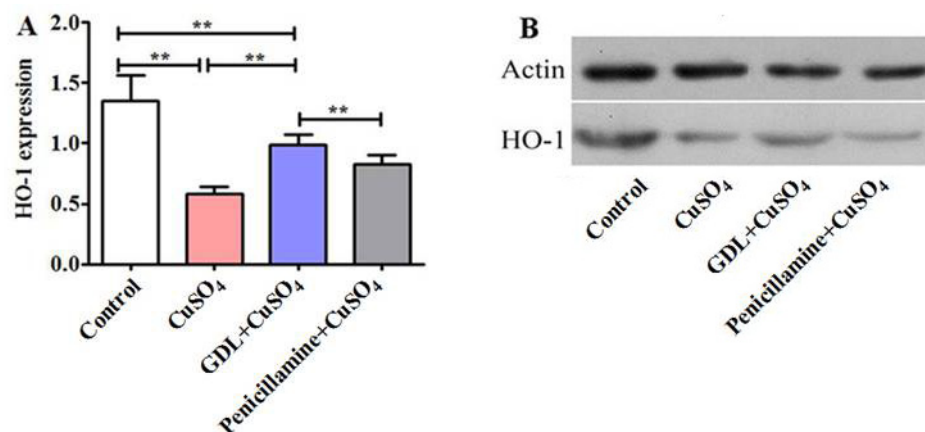

**Figure 6.** Effect of HO-1 protein in the heart tissue after different treatments (A). HO-1 and Action (B). Data are presented as mean ± SEM ( $n = 10$ ). \*\*  $p < 0.01$ .

## 4. Discussion

GDL, a traditional Chinese herbal medicine, was developed by the First Affiliated Hospital of Anhui University of Chinese Medicine and approved by the National Medical Product Administration (approval number: Z20050071). GDL was commercialized and reported to exhibit several biological functions, such as antioxidant, blood activation, anti-inflammatory, and neuroprotective functions and promotion of Cu excretion [1,2,9,14]. However, few studies have evaluated the cardioprotective effects of GDL, and heart injury is a complication of Cu overaccumulation. Thus, this work aimed to assess the protective effects on heart injury from GDL and underlying mechanisms in an animal model.

We investigated the protective effects of GDL on a CuSO<sub>4</sub>-induced heart injury by evaluating the histopathological changes, ultrastructural changes, plasma inflammatory responses, and HO-1 expression changes. Cu deposition in the heart tissue is a mechanism of cardiac involvement in patients with WD. It is reported that Cu overaccumulation can damage the organs [1,2,7–9].

GDL consists of *Radix et Rhizoma Rhei*, *Rhizoma coptidis*, *Radix Scutellariae*, *Salvia miltiorrhiza*, *Curcuma longa*, *Curcuma aromatica*, and *Caulis Spatholobi*. GDL effectively promotes the excretion of intracellular Cu [14]. Modern medical studies have demonstrated that *Radix et Rhizoma Rhei* and *Rhizoma coptidis* can promote bile secretion and excretion, thereby facilitating the excretion of Cu in bile acids through feces. In addition, berberine in *Rhizoma coptidis* improves oxygenation and reduces oxygen consumption in heart tissues [23], as well as *Salvia miltiorrhiza* [24,25]. *Curcuma longa* and *Curcuma aromatica* inhibit myocardial fibrosis, inflammatory reaction and apoptosis to achieve myocardial protection [26–28]. Through ingredient-target network analysis, Zhang et al. identified 324 active compounds in the GDL tables used for WD treatment [29]. GDL has abundant physiologically active components to protect the heart.

Cu is one of the essential trace elements in the human body, and Cu deficiency may lead to heart issues, such as cardiac hypertrophy and compromised contractile function [30–32]. Cu overaccumulation causes irreparable damage to several organs and systems of the human body, and the heart exhibits high sensitivity to Cu [33]. CuSO<sub>4</sub> exposure significantly increased the plasma levels of inflammatory cytokines, including IMA, hFABP, cTn-I, and BNP, which are strongly associated with increased risks of myocardial injury and ischemia. It is well known that IMA has been evaluated as a potential biomarker of early myocardial ischemia in clinical models of heart injury recognized by the United States Food and Drug

Administration [34,35]; hFABP is a specific biomarker and immediately functions as a myocardial fatty acid transporter when myocardial injury occurs [36]; cTn-I, a specific contractile protein on the myocardial fibers, is a non-enzymatic serum marker for detecting myocardial injury with high specificity and sensitivity [37]; and BNP is a validated risk marker in cardiac diseases and can provide a remarkable guidance in cardiovascular complications prediction [38]; HO-1, a crucial part of the Nrf2/HO-1 signaling pathway, plays a physiological role through its anti-inflammatory and anti-oxidant actions [19,39]. In previous studies, HO-1 up-regulation decreased myocardial ischemia-reperfusion injury and effectively promoted the recovery of cardiac function through the activation of the Nrf2/HO-1 pathway [40,41]. Studies have revealed that GDL promoted neurogenesis and alleviated symptoms by the activation of the Nrf2/HO-1 pathway in WD models [2]. In the current study, GDL effectively promoted Cu excretion, reducing the Cu concentration in the heart tissue and inflammatory responses in the blood to achieve cardioprotective effects. Future studies should analyze more indexes of the Nrf2/HO-1 pathway to corroborate our initial findings.

## 5. Conclusions

The protective effects of GDL against CuSO<sub>4</sub> exposure complication, i.e., heart injury, were investigated. GDL supplementation ameliorated the histopathological symptoms of the heart tissue, promoted Cu excretion, and decreased inflammatory cytokines levels in the plasma significantly. For a practical application of the results obtained herein, GDL dramatically alleviates hepatic heart injury, with a protective effect even better than that of penicillamine, caused by Cu overaccumulation in the heart tissue.

**Author Contributions:** Conceptualization, S.F. and W.Y.; methodology, S.F.; validation, S.F. and W.Y.; formal analysis, S.F.; investigation, S.F.; resources, S.F. and W.Y.; data curation, S.F. and W.Y.; writing—original draft preparation, S.F. and K.Z.; writing—review and editing, C.P. and W.Y.; visualization, S.F.; supervision, W.Y.; project administration, S.F. and W.Y.; funding acquisition, W.Y. All authors have read and agreed to the published version of the manuscript.

**Funding:** National Administration of Traditional Chinese Medicine: 2019 Project of building evidence based practice capacity for TCM (No. 2019XZZX-NB001), National Natural Science Foundation of China (81973825) and The University Synergy Innovation Program of Anhui Province (No. GXXT-2020-025).

**Institutional Review Board Statement:** The animal study protocol was approved by the Institutional Animal Care and Use Committee of Anhui University of Chinese Medicine (ethical approval code: AUCM2014030311).

**Informed Consent Statement:** Not applicable.

**Data Availability Statement:** Not applicable.

**Acknowledgments:** We thank all editors and reviewers for their help with our paper.

**Conflicts of Interest:** The authors declare that they have no known competing financial interests or personal relationships that could have appeared to influence the work reported in this paper.

## References

1. Gao, M.; Geng, H.; Wu, P.; Dong, J.; Cheng, N. Gandou decoction, a Chinese medicinal formula, in the treatment of hepatic injury by Wnt/ $\beta$ -catenin pathway regulation in models of Wilson disease. *Ann. Palliat. Med.* **2020**, *9*, 2872–2885. [\[CrossRef\]](#)
2. Dong, T.; Wu, M.C.; Tang, L.L.; Jiang, H.L.; Zhou, P.; Kuang, C.J.; Tian, L.W.; Yang, W.M. GanDouLing promotes proliferation and differentiation of neural stem cells in the mouse model of Wilson's disease. *Biosci. Rep.* **2021**, *41*, BSR20202717. [\[CrossRef\]](#) [\[PubMed\]](#)
3. Shah, B.; Limbu, S. A Case Report of Misdiagnosis of Psychotic Symptoms Predominant Wilson's Disease. *J. Neurosci. Rural. Pract.* **2018**, *9*, 616–618. [\[CrossRef\]](#)
4. Loudianos, G.; Zappu, A.; Lepori, M.B.; Incollu, S.; Dessi, V.; Mameli, E.; Garrucciu, G.; De Virgiliis, S.; Cao, A. Wilson's disease in two consecutive generations: The detection of three mutated alleles in the ATP7B gene in two Sardinian families. *Dig. Liver Dis.* **2013**, *45*, 342–345. [\[CrossRef\]](#)
5. Xie, J.J.; Wu, Z.Y. Wilson's Disease in China. *Neurosci. Bull.* **2017**, *33*, 323–330. [\[CrossRef\]](#)



6. Sandahl, T.D.; Laursen, T.L.; Munk, D.E.; Vilstrup, H.; Weiss, K.H.; Ott, P. The Prevalence of Wilson's Disease: An Update. *Hepatology* **2020**, *71*, 722–732. [[CrossRef](#)]
7. Holscher, S.; Leinweber, B.; Hefter, H.; Reuner, U.; Gunther, P.; Weiss, K.H.; Oertel, W.H.; Moller, J.C. Evaluation of the Symptomatic Treatment of Residual Neurological Symptoms in Wilson Disease. *Eur. Neurol.* **2010**, *64*, 83–87. [[CrossRef](#)]
8. Avcioglu, S.N.; Altinkaya, S.O.; Kucuk, M.; Zafer, E.; Demircan Sezer, S.; Odabasi, A.R. Wilson's disease presenting with HELLP syndrome; A case report. *Turk. J. Obstet. Gynecol.* **2015**, *12*, 56–59. [[CrossRef](#)]
9. Chen, Y.H.; Zhang, B.; Cao, S.J.; Huang, W.; Liu, N.; Yang, W.M. GanDouLing combined with Penicillamine improves cerebrovascular injury via PERK/eIF2 $\alpha$ /CHOP endoplasmic reticulum stress pathway in the mouse model of Wilson's disease. *Biosci. Rep.* **2018**, *38*, BSR20180800. [[CrossRef](#)]
10. Kuan, P. Fatal cardiac complications of Wilson's disease. *Am. Heart J.* **1982**, *104 Pt 1*, 314–316. [[CrossRef](#)]
11. Azevedo, E.M.; Scaff, M.; Barbosa, E.R.; Gouveia Neto, A.E.; Canelas, H.M. Heart involvement in hepatolenticular degeneration. *Acta Neurol. Scand.* **1978**, *58*, 296–303. [[CrossRef](#)] [[PubMed](#)]
12. Medici, V.; Di Leo, V.; Lamboglia, F.; Bowlus, C.L.; Tseng, S.C.; D'Inca, R.; Irato, P.; Burra, P.; Martines, D.; Sturniolo, G.C. Effect of penicillamine and zinc on iron metabolism in Wilson's disease. *Scand. J. Gastroenterol.* **2007**, *42*, 1495–1500. [[CrossRef](#)] [[PubMed](#)]
13. Sohtaoglu, M.; Ergin, H.; Ozekmekci, S.; Gokdemir, S.; Sonsuz, A.; Arici, C. Patient with late-onset Wilson's disease: Deterioration with penicillamine. *Mov. Disord.* **2006**, *22*, 290–291. [[CrossRef](#)] [[PubMed](#)]
14. Li, W.J.; Wang, J.F.; Wang, X.P. Wilson's disease: Update on integrated Chinese and Western medicine. *Chin. J. Integr. Med.* **2013**, *19*, 233–240. [[CrossRef](#)] [[PubMed](#)]
15. Wang, Y.; Xie, C.L.; Fu, D.L.; Lu, L.; Lin, Y.; Dong, Q.Q.; Wang, X.T.; Zheng, G.Q. Clinical efficacy and safety of Chinese herbal medicine for Wilson's disease: A systematic review of 9 randomized controlled trials. *Complement. Ther. Med.* **2012**, *20*, 143–154. [[CrossRef](#)] [[PubMed](#)]
16. Xu, M.B.; Rong, P.Q.; Jin, T.Y.; Zhang, P.P.; Zheng, G.Q. Chinese Herbal Medicine for Wilson's Disease: A Systematic Review and Meta-Analysis. *Front. Pharmacol.* **2019**, *10*, 277. [[CrossRef](#)] [[PubMed](#)]
17. Yang, R.M. Treatment of hepatolenticular degeneration with integrated traditional Chinese and Western medicine. *Chin. J. Integr. Tradit. West. Med.* **2007**, *27*, 773–775.
18. Zhang, J.; Tang, L.L.; Li, L.Y.; Cui, S.W.; Jin, S.; Chen, H.Z.; Yang, W.M.; Xie, D.J.; Yu, G.R. Gandouling Tablets Inhibit Excessive Mitophagy in Toxic Milk (TX) Model Mouse of Wilson Disease via Pink1/Parkin Pathway. *Evid. -Based Complement. Altern. Med.* **2020**, *2020*, 3183714. [[CrossRef](#)] [[PubMed](#)]
19. Wang, D.; Zhang, M.; Wang, T.; Liu, T.; Guo, Y.; Granato, D. Green tea polyphenols mitigate the plant lectins-induced liver inflammation and immunological reaction in C57BL/6 mice via NLRP3 and Nrf2 signaling pathways. *Food Chem. Toxicol.* **2020**, *144*, 111576. [[CrossRef](#)] [[PubMed](#)]
20. Momen, A.A.; Zachariadis, G.A.; Anthemidis, A.N.; Stratis, J.A. Investigation of four digestion procedures for multi-element determination of toxic and nutrient elements in legumes by inductively coupled plasma-optical emission spectrometry. *Anal. Chim. Acta* **2006**, *565*, 81–88. [[CrossRef](#)]
21. Wang, D.; Gao, Q.; Zhao, G.; Kan, Z.; Wang, X.; Wang, H.; Huang, J.; Wang, T.; Qian, F.; Ho, C.T.; et al. Protective Effect and Mechanism of Theanine on Lipopolysaccharide-Induced Inflammation and Acute Liver Injury in Mice. *J. Agric. Food Chem.* **2018**, *66*, 7674–7683. [[CrossRef](#)]
22. Xu, W.; Fu, Y.; Jiang, L.; Yang, Z.; Wang, Y.; Tang, W.; Fang, X. Cardiopulmonary resuscitation ameliorates myocardial mitochondrial dysfunction in a cardiac arrest rat model. *Am. J. Emerg. Med.* **2020**, *38*, 65–72. [[CrossRef](#)] [[PubMed](#)]
23. Che, Y.; Shen, D.F.; Wang, Z.P.; Jin, Y.G.; Wu, Q.Q.; Wang, S.S.; Yuan, Y. Protective role of berberine in isoprenaline-induced cardiac fibrosis in rats. *MC Cardiovasc. Disord.* **2019**, *19*, 219. [[CrossRef](#)]
24. Yang, R.H.; Yao, W.P.; Liu, Y.F.; Wang, X.J.; Liang, J.G.; Liu, J.C. Salvia miltiorrhiza injection ameliorates myocardial ischemia-reperfusion injury via downregulation of PECAM-1. *Trop. J. Pharm. Res.* **2019**, *18*, 1467–1473.
25. Lin, R.; Duan, J.; Mu, F.; Bian, H.; Zhao, M.; Zhou, M.; Li, Y.; Wen, A.; Yang, Y.; Xi, M. Cardioprotective effects and underlying mechanism of *Radix Salvia miltiorrhiza* and *Lignum Dalbergia odorifera* in a pig chronic myocardial ischemia model. *Int. J. Mol. Med.* **2018**, *42*, 2628–2640. [[CrossRef](#)] [[PubMed](#)]
26. Guo, A.M.; Ya-Jun, L.I.; Cao, H.; Zhou, H.T.; Cao, J.M.; Ge, H.U.; Niu, Y.L.; Ren, Y. Protective Effect of Curcumin on Cardiomyocyte Apoptosis Induced by Overtraining in Rats. *Sci. Technol. Food Ind.* **2019**, *40*, 304–310.
27. Hahalis, G.N.; Leopoulou, M.; Tsigkas, G.; Xanthopoulou, I.; Patsilinos, S.; Patsourakos, N.G.; Ziakas, A.; Kafkas, N.; Koutouzis, M.; Tsiafoutis, I.; et al. Multicenter Randomized Evaluation of High Versus Standard Heparin Dose on Incident Radial Arterial Occlusion After Transradial Coronary Angiography The SPIRIT OF ARTEMIS Study. *JACC Cardiovasc. Interv.* **2018**, *11*, 2241–2250. [[CrossRef](#)] [[PubMed](#)]
28. Keihanian, F.; Saeidinia, A.; Bagheri, R.K.; Johnston, T.P.; Sahebkar, A. Curcumin, hemostasis, thrombosis, and coagulation. *J. Cell. Physiol.* **2018**, *233*, 4497–4511. [[CrossRef](#)] [[PubMed](#)]
29. Zhang, J.; Chen, H.; Bao, Y.C.; Xie, D.J.; Yang, W.M.; Jiang, H.Z.; Dong, T.; Han, H. System Pharmacology-Based Strategy to Decode the Synergistic Mechanism of GanDouLing for Wilson's Disease. *Evid. Based Complement. Altern. Med.* **2021**, *2021*, 1248920. [[CrossRef](#)] [[PubMed](#)]
30. Relling, D.P.; Esberg, L.B.; Johnson, W.T.; Murphy, E.J.; Carlson, E.C.; Lukaski, H.C.; Saari, J.T.; Ren, J. Dietary interaction of high fat and marginal copper deficiency on cardiac contractile function. *Obesity* **2007**, *15*, 1242–1257. [[CrossRef](#)]

31. Wold, L.E.; Saari, J.T.; Ren, J. Isolated ventricular myocytes from copper-deficient rat hearts exhibit enhanced contractile function. *Am. J. Physiol Heart Circ. Physiol.* **2001**, *281*, H476–H481. [[CrossRef](#)]
32. Liu, Y.; Miao, J. An Emerging Role of Defective Copper Metabolism in Heart Disease. *Nutrients* **2022**, *14*, 700. [[CrossRef](#)]
33. Tural, K.; Ozden, O.; Bilgi, Z.; Kubat, E.; Ermutlu, C.S.; Merhan, O.; Findik Guvendi, K.; Kucuker, S.A. The protective effect of betanin and copper on heart and lung in endorgan ischemia reperfusion injury. *Bratisl. Med. J. Bratisl. Lek. Listy* **2020**, *121*, 211–217. [[CrossRef](#)] [[PubMed](#)]
34. Bakula, M.; Milicevic, G.; Bakula, M.; Kozic, I.; Rumenjak, V.; Dominkovic, A. Kinetics of Ischemia-Modified Albumin Following Exercise-Induced Myocardial Ischemia. *Clin. Lab.* **2016**, *62*, 563–571. [[CrossRef](#)] [[PubMed](#)]
35. Chek, J.; Dusek, J.; Stasek, J.; Vojacek, J.; Bis, J.; Ulrychova, M.; Tichy, M.; Tomko, T.; Bukac, J. Role of ischemia-modified albumin in estimating the extent and scope of cardiac ischemia in patients with ST elevation myocardial infarction. *Heart Vessel.* **2011**, *26*, 622–627. [[CrossRef](#)]
36. Muehlschlegel, J.D.; Perry, T.E.; Liu, K.Y.; Fox, A.A.; Collard, C.D.; Shernan, S.K.; Body, S.C. Heart-Type Fatty Acid Binding Protein Is an Independent Predictor of Death and Ventricular Dysfunction After Coronary Artery Bypass Graft Surgery. *Anesth. Analg.* **2010**, *111*, 1101–1109. [[CrossRef](#)]
37. Gu, W.; Tang, W.; Zhang, Z.J.; Xu, M.Y. Two different troponin isoforms for detecting early myocardial injury after curative resection of oesophageal cancer. *J. Cardiothorac. Surg.* **2020**, *15*, 189. [[CrossRef](#)]
38. Dhir, S.; Dhir, A. Cardiovascular Risk Assessment for Noncardiac Surgery: Are We Ready for Biomarkers? *J. Cardiothor. Vas. An.* **2020**, *34*, 1914–1924. [[CrossRef](#)]
39. Zhang, S.H.; Lu, S.; Ge, J.B.; Guo, J.X.; Chen, P.; Li, T.; Zhang, P.; Jia, Z.Q.; Ma, K.T.; Liu, Y.G.; et al. Increased heme oxygenase-1 expression in infarcted rat hearts following human bone marrow mesenchymal cell transplantation. *Microvasc. Res.* **2005**, *69*, 64–70. [[CrossRef](#)]
40. Liu, X.; Lin, X.; Zhang, S.; Guo, C.; Li, J.; Mi, Y.; Zhang, C. Lycopene ameliorates oxidative stress in the aging chicken ovary via activation of Nrf2/HO-1 pathway. *Aging* **2018**, *10*, 2016–2036. [[CrossRef](#)]
41. Xie, K.; Wang, W.; Chen, H.; Han, H.; Liu, D.; Wang, G.; Yu, Y. Hydrogen-Rich Medium Attenuated Lipopolysaccharide-Induced Monocyte-Endothelial Cell Adhesion and Vascular Endothelial Permeability via Rho-Associated Coiled-Coil Protein Kinase. *Shock* **2015**, *44*, 58–64. [[CrossRef](#)]