

Ocular Surface Inflammatory Disorders (OSID): A Collective of Systemic Etiologies Which Cause or Amplify Dry Eye Syndrome

Matias Soifer^{1,2}, Nadim S. Azar^{1,2}, Hazem M. Mousa^{1,2} and Victor L. Perez^{1,2*}

¹ Foster Center for Ocular Immunology, Duke Eye Institute, Durham, NC, United States, ² Department of Ophthalmology, Duke University Medical Center, Durham, NC, United States

The ocular surface inflammatory disorders (OSID) are caused by systemic disorders that conduct a persistent inflammatory reaction in the ocular adnexal connective tissues, such as the conjunctiva, lacrimal gland (LG) and meibomian glands (MGs), which cause an inflammatory dry eye. The etiologies of OSID are a subset of systemic pathologies such as graft versus host disease, Sjögren's syndrome, allergies, cicatrizing conjunctivitis, and more. These cause a purely inflammatory dry eye syndrome as a consequence of the persistent surrounding inflammation in the adnexal tissues, which is distinct from the age-related dry eye disease. A limitation toward management of these conditions is the lack of available biomarkers that can detect presence of inflammation and quantify damage on the conjunctiva and LG, even though these are considered to be drivers of the inflammatory milieu. The OSID and dry eye syndrome are caused by different immune cells which are not exclusively limited to T cell lymphocytes, but rather derive from an orchestrated multicellular immunologic response. Recognition of this syndrome is crucial to direct research in a direction that clarifies the potential role of inflammation and its associated immune phenotype on the conjunctiva and adnexal ocular tissues in OSID and dry eye syndrome. On this paper, we review the basic and clinical research evidence for the existence of OSID with focus on the different immune cells involved, the target tissues and potential consequences and OSIDs diagnostic and therapeutic implications.

Keywords: dry eye, inflammation, conjunctiva, lacrimal gland, meibomian gland, ocular surface inflammation, inflammatory dry eye

INTRODUCTION

Dry eye disease (DED) is a multifactorial ocular surface disorder which causes signs and symptoms on a high global estimated prevalence that ranges from 5 to 50% (1).

This is a relevant and complex pathology which continues to be misclassified and mistreated despite facing a growing prevalence and producing a substantial societal cost. Commonly, diagnostic tests for DED are focused on corneal damage and tear film biomarkers, which detect the end result on the cornea and tear film, meanwhile the conjunctiva, lacrimal gland (LG), meibomian glands (MGs), and ocular adnexal tisues are often underappreciated. Importantly, these tissues are in different degrees known targets of evident inflammation in systemic inflammatory disorders,

OPEN ACCESS

Edited by:

Yu-Chi Liu, Singapore National Eye Centre, Singapore

Reviewed by:

Kendrick Co Shih, The University of Hong Kong, Hong Kong SAR, China Mee Kum Kim, Seoul National University, South Korea

*Correspondence: Victor L. Perez victor.perez.quinones@duke.edu

Specialty section:

This article was submitted to Ophthalmology, a section of the journal Frontiers in Medicine

Received: 20 May 2022 **Accepted:** 20 June 2022 **Published:** 06 July 2022

Citation:

Soifer M, Azar NS, Mousa HM and Perez VL (2022) Ocular Surface Inflammatory Disorders (OSID): A Collective of Systemic Etiologies Which Cause or Amplify Dry Eye Syndrome. Front. Med. 9:949202. doi: 10.3389/fmed.2022.949202

1

such as ocular allergies, rosacea, Sjögren's syndrome (SS), graft versus host disease (GVHD), different cicatrizing conjunctivitis syndromes and more. These share a key element in common, which is the infiltration of inflammatory cells in the ocular local connective tissues, that results in Ocular Surface Inflammatory Disorders (OSID), which cause an inflamed and dry ocular surface environment. The OSID are instigated by a subset of systemic pathologies that conduct inflammation in local ocular connective tissues and causes a purely inflammatory DED. We will review the OSID with experimental and *in vivo* evidence for their existence, immunological basis, target tissues and implications. Finally, we will dive into current pharmacologic therapies for dry eye and OSIDs and future directions.

Methodology and Goal of the Review

The goal of this review is to present a narrative perspective on OSID assimilating studies published in the literature integrating evidence for the role of adnexal inflammation on the inflammatory dry eye circuit. The review is based on pertinent publications from 1990 to 2021 using the terms "ocular surface inflammation" "Dry eye"; "Conjunctiva"; "Lacrimal gland"; Meibomian gland," "ocular graft versus host disease," "Sjögren's," "Stevens Johnson's," " allergy," "pemphigoid." These were retrieved by a selective PubMed search and on the authors' own clinical and scientific experience.

Ocular Surface Inflammatory Disorders

Dry eye disease is an "umbrella" term that encompasses various disorders of the ocular surface, such as evaporative dry eye or aqueous deficient dry eye. Alternatively, DED can be classified according to the symptoms as neurotrophic or neuropathic pain. Similarly, DED can be classified as being caused by a systemic inflammatory disorder or not. The OSID occur when there is persistent presence of adnexal connective tissue inflammation as a result of a systemic immunologic disorder, which precipitate a dry eye syndrome either by causing it or amplifying it. They are commonly the result of autoimmune disorders that involve an influx of inflammatory cells to the conjunctiva, MGs, lids, and the LG (Table 1). These disorders conduct inflammation even though they do not represent the common condition of keratoconjunctivitis sicca or "age related" DED (2). In this way, the OSID are a pure form of inflammatory dry eve that arises from the systemic inflammatory influx to the ocular surface and adnexal tissues. As an example, in ocular GVHD, the DED appears as a result of the attack of the donor T cells in the hosts ocular surface after the hematopoietic stem cell transplant. The DED is a consequence, not a cause, of the inflammatory insult. The OSID collective pathological sign is cellular inflammation that chronically infiltrates the subconjunctival ocular surface tissues, MGs, and LG, further perpetuating the autoinflammatory insult to the ocular surface, causing loss of homeostasis that results in signs and symptoms of DED (Figure 1). The findings include: (1) Persistent conjunctival leukocyte infiltration, leading to conjunctival vasodilation and trasudation (3); (2) Cellular infiltration around meibomian glands with release of myeloperoxidase (4), leading to meibomian gland disorders (5); (3) Cellular infiltration into the LG acini, which leads to gland atrophy and decreased tear production (6); (4) Infiltration into the conjunctiva subepithelial layer leading to direct inflammatory injury of the conjunctival epithelium (7); (5) Low-grade inflammatory infiltration into the corneal leading to corneal nerve damage and/or injury to the corneal epithelium (8–10). Nonetheless, the confirmatory diagnosis of these disorders includes a conjunctival biopsy which is seldomly performed, since these illnesses are diagnosed clinically. Importantly, although the role of the tear film and corneal epithelial cells have been extensively described, that of LG and conjunctiva remains far less explored clinically, even though these are considered to be drivers of the inflammatory milieu.

The Link Between Ocular Surface Inflammatory Disorders and Dry Eye Disease: Inflammation

One key factor that has been repeatedly recognized in DED is the role of inflammation (11), which is thought to act in a vicious cycle fashion as the disruption of the wet ocular surface environment promotes influx of inflammatory cells, that in turn injuries the epithelium and adnexal structures, promoting the persistence of an unstable ocular surface. Even though the presence of inflammation in the DED cycle is undeniable, the nature of this inflammation is unresolved and controversial. One of the pivotal elements responsible for the inflammatory casqued are the T Cell Lymphocytes which after being recruited and activated in the ocular surface release cytokines that perpetuate the existence of an inflamed ocular surface microenvironment. Evidence for this comes from mouse models of dry eye, on which CD4 T cells were transferred to T-cell-deficient mice, with a consequent inflammation in the LG, cornea, and conjunctiva, resulting in decreased tear production and conjunctival goblet cell loss (12). Note that the influx of inflammatory cells was not only observed on the cornea, but similarly on the adnexal connective tissues. Likewise, in experimental dry eye models treated with topical cyclosporine (an immunomodulatory agent of T cell lymphocytes) a successful inhibition of dry eye mediated conjunctival epithelial apoptosis was observed (13). The evidence for inflammation is also noticeable through tear film proinflammatory cytokine detection which revealed an increased detection of Interleukin (IL)-1, IL-6, and IL-8 in dry eve patients (14, 15). Interestingly in diverse OSID, similar mechanisms of disease and results have been demonstrated, such as presence of these cytokines in tear film of ocular GVHD patients (16), SJS (17) and ocular cicatricial pemphigoid (OCP) (18) compared to normal controls. Data for positive presence of inflammation on these conditions is likewise observable in impression cytology of bulbar and tarsal conjunctiva (19) and through in vivo confocal imaging of the ocular surface (20). Importantly, we and others have consistently reported dry eye disease signs and symptoms on patients suffering from OSIDs (21-23).

However, the scope of ocular surface inflammation in DED and OSID is not only dependent of T effector lymphocytes, but is rather an orchestrated response that combines the adaptive and innate immunity as well, namely through macrophages (24) and

TABLE 1 | Ocular surface inflammatory disorders (OSID) and "reported prevalence" of dry eye disease.

Etiologies	Immunologic main mechanism	Prevalence of DED
Graft Versus Host Disease	Donor T-lymphocytes, specifically CD8 lymphocytes, attack ocular adnexal tissues	50-60% (24)
Primary Sjögren syndrome	Lymphocytic infiltration in lacrimal gland	88.1–94% (58, 59)
Stevens Johnsons Syndrome	Type 3 hypersensitivity on adnexal tissues	27-59% (60)
Ocular Allergic Disorders	IgE hypersensitivity response and/or cell-mediated responses on conjunctiva	28.4% (59)
Rosacea	Cellular pattern recognition receptors and dysregulated inflammatory mediators on conjunctiva and meibomian glands	17.6% (59)
Ocular Cicatricial Pemphigoid	Immunoglobulin or complement component deposition at the epithelial basement membrane zone in the conjunctiva	68–77.3% (61)
Rheumatoid Arthritis	Lymphocytic infiltration of lacrimal glands (secondary Sjögren's syndrome)	6-53% (62)
systemic lupus erythematosus	Tissue-binding autoantibodies and immune complexes. mononuclear cell infiltration of both the major and accessory lacrimal glands.	39.5% (63)
Mixed-connective tissue disease	Tissue-binding autoantibodies and immune complexes	14.5-56% (64)

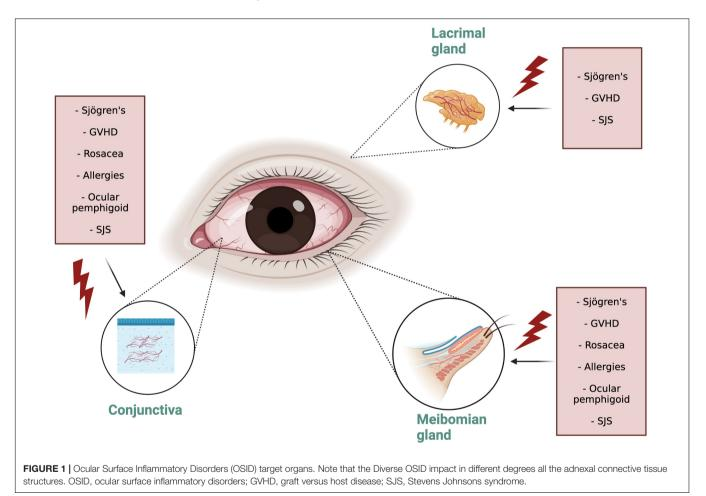

neutrophiles (25–28). These immune elements are responsible for the initial or acute phase of DED driven *via* a non-specific innate immune response which is typically followed by an adaptive immune response. Most patients will present episodic rebounds of inflammation which present with an exacerbation of signs and symptoms of ocular surface instability commonly caused by diverse factors (29) including exacerbation of systemic inflammatory disorders (3). Essentially, the hyperosmolar stress created has a direct pro-inflammatory effect on the ocular surface epithelial cells which respond by activating mitogenactivated protein kinases (MAPKs) (30), stimulating secretion of pro-inflammatory chemokines and cytokines (31), in addition to matrix metalloproteinases (32, 33). These contribute to the inflammatory cascade by cleaving pro-cytokines and establishing chemokine gradients attracting more inflammatory cells and increasing the hyperimmune drive.

It is thought that the antigen presenting cells (APCs) phagocyte and later present to naïve T cells autoantigens, which are theorized to be exposed by the desiccating stress or altered cell differentiation. While antigen presentation is often perceived to be their main role, all these mononuclear phagocytes also secrete proinflammatory cytokines (TNF-a, IL-6, and IL-12) and chemokines when activated. Recently, plasmacytoid dendritic cells have also been recognized as a driver of inflammation (34). The components of the innate cell response described play a key role in the initiation and propagation of the DED and this might explain why most FDA approved anti-inflammatory therapies for DE (which target exclusively T cell inhibition) have shown only partial and/or moderate improvement in signs and/or symptoms of DED in clinical trials: These drugs do not possess a mechanism of action to completely suppress all the immune cell players in the cycle of inflammation. A limitation of DED clinical trials is a lack of differentiation of the included study population in OSID versus "non-OSID" dry eye since the ocular surface of the latter is not under the same persistent adnexal inflammatory influx as the OSID. Recognizing the syndrome allows for better categorization of study populations which will impact trial results and ultimately patient management guidelines.

Evidence of Ocular Surface Inflammatory Disorders Mechanisms in Experimental Dry Eye Models

While in vivo human evidence for the conduction of OSID into DED is scarce, animal models have provided useful data for its mechanisms as these emulate the intrinsic mechanisms of OSID to produce a DED. We have learned that APCs play a decisive role in linking the innate immune with the adaptive immune response via chronic CD4 + T cell-driven response (35). This was validated through animal models in which diminished APC populations inhibited the generation of autoreactive CD4 + T cells and blocked disease progression (36). When active, the T-cell response results in a plethora of ubiquitous inflammatory components that carry out DED progression (12). Such components consist of a variety of inflammatory cytokines mainly Th1 and Th17 related, as well as other mediators, which result in an immune-mediated damage of the ocular surface (37). In addition to the aggravated abundance of pro-inflammatory agents, a dysfunctional immune-regulatory unit is equally complicit in the pathogenesis of DED and OSIDs. Reduction in either quantity or quality of T-regulatory cells (T-regs) in murine models results in exacerbated disease, highlighting their key role in regulating inflammation of the ocular surface (38). Th-17 cells and associated cytokines have been consistently implicated in a variety of autoimmune ocular surface diseases such as SS, GVHD, and allergic eye disease (38-41). Moreover, Recent studies have suggested that proinflammatory components in the tears plays a key role in the pathogenesis of dry eye disease as was seen in SS (42) GVHD (43), and allergic eye disease (26). Animal model limitations are their translational obstacles, since mice have different anatomical components (nictitating membrane and a harderian gland) which may differ from human tear film dynamics. Also,

these have one specific manipulated disorder (gene knockout), whereas humans tend to have a myriad of comorbidities. Plus, the conditions in which mice are maintained are "sterile," as compared to the human daily environmental challenges. Lastly, there is an inability to detect and measure symptoms of mice, as these represent a big burden on patients. As such, the delicate balance between pro-inflammatory mediators, innate and adaptive immunity cells has been revealing that OSIDs, *via* different inciting events, cause an inflamed ocular surface which culminates in dry eye.

Damage to the Target Organs in Ocular Surface Inflammatory Disorders and Potential Implications

The conjunctiva is a mucous membrane that provides coverage for the ocular surface, composed of a stratified epithelium and an underlying loose stroma, which is mainly composed of Collagen IV. The conjunctival epithelial cells produces water, through aquaporins (44), mucins (45) and proteins such as lubricin (46). On the outermost epithelial layer, mucin is secreted from intraepithelial vesicles, which forms a glycocalyx that confers wettability to the hydrophobic epithelium surface anchoring the soluble mucin to the conjunctival surface. These wide range of functions makes the conjunctiva a key element in the maintenance of ocular surface homeostasis and, at the same time, quite reactive to small environmental changes and even prone to alterations. In OSID, the persistent presence of leukocytes in the conjunctiva alters its functions in ways that are not fully appreciated (**Figure 2**).

In conjunctival biopsies with immunohistochemistry of SS patients, a lymphocytic infiltration has been documented with CD4 + T prevalence, and in a lower quantity of CD8 + T cells and B cells (47). Additionally, impression cytology specimens from SS eyes, as compared to controls and other conditions, present more squamous metaplasia, goblet cell loss and inflammatory cells intercalated with epithelial cells (48). Can the persistent conjunctival inflammation play a role in modifying gene expression of epithelial cells? A recent study comparing the conjunctival gene expression of SS patients with controls resulted in the discovery of 53 differentially expressed genes between both groups, indicating that SS patients, and potentially the OSIDs, exhibit a phenotype of immune activation which contributes to dysregulation of the conjunctiva and ocular surface (7). Interestingly, SS patients have also been reported to exhibit greater number of lymphocytes in the tarsal conjunctiva than controls (49), which supports that OSIDs have an impact not only the classically defined targets (as the LG in in SS), but likewise in the conjunctival epithelium (48) and MG (49) (Figure 1).

In different OSIDs, similar observations have been made: In the conjunctiva of patients with OCP, high expression of IL-8 and its receptor were noted *via* impression cytology (50). In GVHD, epithelial HLA-DR expression and CD8-positive lymphocytes were more frequently observed than in controls. Additionally, in patients with vernal keratoconjunctivitis a decrease in goblet cell density has been detected (51), which, when treated with cyclosporine, exhibited a significant increase (52). This advocates

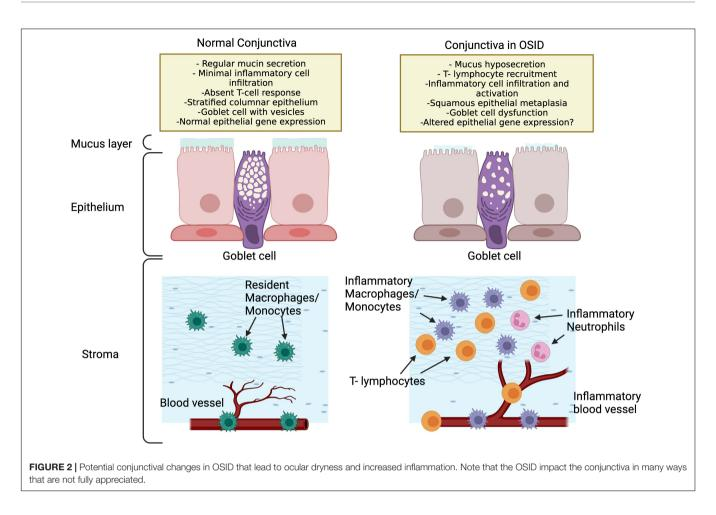

that OSIDs damage the conjunctiva in many ways, but likewise that decreasing the inflammatory state aids in conjunctival functionality, which further corrects the ocular dryness.

Concerning the tarsal conjunctiva and MGD, it is being more understood that inflammation plays a key role in its dysfunction. In GVHD, notorious damage to the MG occurs (22) and *via* IVCM, infiltration of inflammatory cells in the MG has been noted, supporting that the inflammation is responsible for the extensive damage to these glands (53). Likewise, in a chronic inflammatory model of allergic eye disease in mice, it was shown that neutrophils promoted meibomian glands obstruction (26). This was shown as well, *in vivo* on human patients, on whom analysis of leukocytes in tears of MGD showed an increase in PMN numbers compared to healthy subjects (26). Collectively, these findings argument a role for OSID in conducting immune mediated MGD.

The LG is another known target of OSID in preclinical models, however *in vivo* data is hard to compile, mainly because there are not currently available devices for LG observation on a cellular level. In SS, LG biopsies showed a progressive lymphocytic infiltration and an increase of pro-inflammatory cytokines with consequent acinar atrophy, tissue fibrosis, and interlobular inflammation (54, 55). In mice models of GVHD immunohistochemistry sections of the LG revealed periductal fibrosis and dense infiltrates of macrophages and lymphocytes

(56). These further indicates that in OSIDs potentially all the structures of the ocular adnexa are involved in the inflammatory drive, which synergistically leads to a dry and inflamed ocular surface.

Current Anti-inflammatory Therapies for Dry Eye: Acute Episodes

Acute management classically derives from topical corticosteroids which can down-regulate both innate and adaptive immune response pathways and inhibit signaling pathways and transcription of relevant cytokine and chemokines within hours. In mouse models of DED, corticosteroids suppress IL-1, IL-6, MMP-9 as well as activation of MAPKs stress-signaling (57). However, known side effects limit their long-term use. Recently, Eysuvis (loteprednol etabonate 0.25%, Kala pharmaceuticals) was granted FDA approval for the short-term treatment of the signs and symptoms of dry eye disease for the first time.

Current Anti-inflammatory Therapies for Dry Eye: Chronic Disease

Because of the adverse effects provoked by steroids it is of extreme importance to possess (as in other rheumatologic inflammatory disorders) steroid sparing therapies for chronic inflammatory dry eye management. For this, only three medications are approved by the FDA, and these are Restasis (Cyclosporine 0.05%), Xiidra (lifitegrast 5%) and Cequa (Cyclosporine 0.09%). Restasis (Allergan) inhibits the production of cytokines involved in the regulation of T-cell activation. It received FDA approval for dry eye presumed to be triggered by inflammation by showing increased tear production, as compared to controls. Cequa (Sun pharmaceutical industries), was approved for the same indication as Restasis. Xiidra (Novartis), is a lymphocyte function-associated antigen 1 (LFA-1) antagonist, which received approval for treatment dry eye signs and symptoms, after demonstrating better outcomes of inferior corneal staining and symptoms measured than placebo. These three drugs act by inhibiting the adaptive immunity, through exclusive T cell inhibition but may not act against the other cell lineages that have been discussed previously leaving a potential gap in their mechanism of action toward halting inflammation in DED. Additionally, these have only shown statistically significant differences in regard to one or two components of the broad manifestations that OSID and DED can cause because these drugs were approved on the basis of tear film and/or corneal parameter changes, without evaluating the impact on the adnexal elements (LG, conjunctiva, and meibomian glands) discussed. Hence, current anti-inflammatory therapies do not necessarily represent a cure, but rather are being approved on their capacity to attenuate the final insult of OSID and DED on the cornea or the tear film. This paradigm disregards the progression of disease in the lacrimal gland, conjunctiva, and adnexal tissues, which are key targets in the origin, propagation, and termination of OSID.

CONCLUSION

Ocular surface inflammatory disorders (OSID) are caused by a collective of systemic disorders that produce a spectrum of inflammatory reactions in the ocular adnexal connective tissues causing an inflamed ocular surface. The resulting dry eye disease

REFERENCES

- Stapleton F, Alves M, Bunya VY, Jalbert I, Lekhanont K, Malet F, et al. TFOS DEWS II epidemiology report. *Ocul Surf.* (2017) 15:334–65. doi: 10.1016/j.jtos. 2017.05.003
- De Paiva CS. Effects of aging in dry eye. Int Ophthalmol Clin. (2017) 57:47–64. doi: 10.1097/IIO.00000000000170
- Perez VL, Stern ME, Pflugfelder SC. Inflammatory basis for dry eye disease flares. *Exp Eye Res.* (2020) 201:108294. doi: 10.1016/J.EXER.2020.108294
- Arafat SN, Suelves AM, Spurr-Michaud S, Chodosh J, Foster CS, Dohlman C, et al. Neutrophil collagenase, gelatinase, and myeloperoxidase in tears of patients with stevens-johnson syndrome and ocular cicatricial pemphigoid. *Ophthalmology*. (2014) 121:79–87. doi: 10.1016/J.OPHTHA.2013.06.049
- Qazi Y, Kheirkhah A, Blackie C, Trinidad M, Williams C, Cruzat A, et al. Clinically relevant immune-cellular metrics of inflammation in meibomian gland dysfunction. *Invest Ophthalmol Vis Sci.* (2018) 59:6111–23. doi: 10.1167/ IOVS.18-25571
- Whitcher JP, Shiboski CH, Shiboski SC, Heidenreich AM, Kitagawa K, Zhang S, et al. A simplified quantitative method for assessing keratoconjunctivitis sicca from the Sjögren's syndrome international registry. *Am J Ophthalmol.* (2010) 149:405–15. doi: 10.1016/J.AJO.2009.09.013

is a consequence, not a cause, of the surrounding inflammation. A limitation toward management of these conditions is the lack of available biomarkers that can detect presence of inflammation and quantify the damage to the conjunctiva and LG.

Recognition of the OSID entity as a sub classification of DED is crucial to direct research in a direction that clarifies the potential role of inflammation and its associated immune phenotype on the conjunctiva and adnexal ocular tissues as well as the ocular surface and cornea both in OSID, as in non-OSID DED. This will lead to an understanding of how to categorize these populations in clinical trials, what anti-inflammatory therapies must be diligently selected to dampen the inflammatory insult, and what features should be selected on a drug to successfully penetrate a deeply inflamed conjunctival tissue.

DATA AVAILABILITY STATEMENT

The original contributions presented in this study are included in the article/supplementary material, further inquiries can be directed to the corresponding author.

AUTHOR CONTRIBUTIONS

MS and VP: conception or design of the work. MS, HM, and NA: data collection and data analysis and interpretation. MS: drafting the article. NA: figures edition. VP: final approval of the version to be published. All authors contributed to the article and approved the submitted version.

FUNDING

VP: National Institutes of Health/National Eye Institute grants: R01EY030283 and R01EY024485: Duke NIH Center Core Grant and Duke Research to Prevent Blindness Unrestricted Grant.

- de Paiva CS, Trujillo-Vargas CM, Schaefer L, Yu Z, Britton RA, Pflugfelder SC. Differentially expressed gene pathways in the conjunctiva of Sjögren syndrome keratoconjunctivitis sicca. *Front Immunol.* (2021) 12:2862. doi: 10. 3389/FIMMU.2021.702755/BIBTEX
- Levine H, Hwang J, Dermer H, Mehra D, Feuer W, Galor A. Relationships between activated dendritic cells and dry eye symptoms and signs. *Ocul Surf.* (2021) 21:186–92. doi: 10.1016/J.JTOS.2021.06.001
- Lin H, Li W, Dong N, Chen W, Liu J, Chen L, et al. Changes in corneal epithelial layer inflammatory cells in aqueous tear-deficient dry eye. *Invest Ophthalmol Vis Sci.* (2010) 51:122–8. doi: 10.1167/IOVS.09-3629
- Bron AJ, Co-Chair F, De Paiva CS, Bonini S, Gabison EE, Jain S, et al. TFOS DEWS II pathophysiology report. *Ocul Surf.* (2017) 15:438–510. doi: 10.1016/ j.jtos.2017.05.011
- Jy N, Me S, Sc P, De Paiva CS, Corrales RM, Gao J, et al. Desiccating stress induces T cell-mediated Sjögren's Syndrome-like lacrimal keratoconjunctivitis. J Immunol. (2006) 176:3950–7.

- Strong B, Farley W, Stern ME, Pflugfelder SC. Topical cyclosporine inhibits conjunctival epithelial apoptosis in experimental murine keratoconjunctivitis sicca. *Cornea*. (2005) 24:80–5. doi: 10.1097/01.ICO.0000133994.22392.47
- VanDerMeid KR, Su SP, Krenzer KL, Ward KW, Zhang JZ. A method to extract cytokines and matrix metalloproteinases from Schirmer strips and analyze using Luminex. *Mol Vis.* (2011) 17:1056.
- Lam H, Bleiden L, de Paiva CS, Farley W, Stern ME, Pflugfelder SC. Tear cytokine profiles in dysfunctional tear syndrome. *Am J Ophthalmol.* (2009) 147:198.–205. doi: 10.1016/J.AJO.2008.08.032
- Jung JW, Han SJ, Song MK, Kim TI, Kim EK, Min YH, et al. Tear cytokines as biomarkers for chronic graft-versus-host disease. *Biol Blood Marrow Transplant*. (2015) 21:2079–85. doi: 10.1016/J.BBMT.2015.08.020
- Koduri MA, Prasad D, Upadhyaya S, Jaffet J, Shanbhag SS, Basu S, et al. Differential expression of tear film cytokines in Stevens–Johnson syndrome patients and comparative review of literature. *Sci Rep.* (2021) 11:1–11. doi: 10.1038/s41598-021-97575-y
- Chan MF, Sack R, Quigley DA, Sathe S, Vijmasi T, Li S, et al. Membrane array analysis of tear proteins in ocular cicatricial pemphigoid. *Optom Vis Sci.* (2011) 88:1005. doi: 10.1097/OPX.0B013E31821DDC6C
- Tsubota K, Fukagawa K, Fujihara T, Shimmura S, Saito I, Saito K, et al. Regulation of human leukocyte antigen expression in human conjunctival epithelium. *Invest Ophthalmol Vis Sci.* (2021) 40:28–34.
- Wakamatsu TH, Sato EA, Matsumoto Y, Ibrahim OM, Dogru M, Kaido M, et al. Conjunctival in vivo confocal scanning laser microscopy in patients with Sjögren syndrome. *Invest Ophthalmol Vis Sci.* (2010) 51:144–50. doi: 10.1167/IOVS.08-2722
- Mousa HM, Starr CE, Soifer M, Savarain C, Perez VL. Ocular cicatricial pemphigoid. *Curr Ophthalmol Rep.* (2020) 8:11–8. doi: 10.1007/s40135-020-00226-0
- Mousa HM, Starr CE, Soifer M, Savarain C, Perez VL. Ocular graft-versushost disease topic review. *Curr Ophthalmol Rep.* (2020) 8:36–43. doi: 10.1007/ \$40135-020-00227-Z
- Soifer M, Mousa HM, Levy RB, Perez VL. Understanding immune responses to surgical transplant procedures in Stevens Johnsons syndrome patients. *Front Med.* (2021) 8:688. doi: 10.3389/fmed.2021.656998
- You IC, Coursey TG, Bian F, Barbosa FL, Pflugfelder SC. Macrophage phenotype in the ocular surface of experimental murine dry eye disease HHS public access. Arch Immunol Ther Exp Warsz. (2015) 63:299–304. doi: 10.1007/ s00005-015-0335-0
- Postnikoff CK, Held K, Viswanath V, Nichols KK. Enhanced closed eye neutrophil degranulation in dry eye disease. *Ocul Surf.* (2020) 18:841–51. doi: 10.1016/J.JTOS.2020.08.011
- Reyes NJ, Yu C, Mathew R, Kunnen CM, Kalnitsky J, Redfern RL, et al. Neutrophils cause obstruction of eyelid sebaceous glands in inflammatory eye disease in mice. *Sci Transl Med.* (2018) 10:9164. doi: 10.1126/ SCITRANSLMED.AAS9164
- Mahajan A, Hasíková L, Hampel U, Grüneboom A, Shan X, Herrmann I, et al. Aggregated neutrophil extracellular traps occlude meibomian glands during ocular surface inflammation. *Ocul Surf.* (2021) 20:1–12. doi: 10.1016/J.JTOS. 2020.12.005
- Sonawane S, Khanolkar V, Namavari A, Chaudhary S, Gandhi S, Tibrewal S, et al. Ocular surface extracellular DNA and nuclease activity imbalance: a new paradigm for inflammation in dry eye disease. *Invest Ophthalmol Vis Sci.* (2012) 53:8253–63. doi: 10.1167/IOVS.12-10430
- Karakus S, Mathews PM, Agrawal D, Henrich C, Ramulu PY, Akpek EK. Impact of dry eye on prolonged reading. *Optom Vis Sci.* (2018) 95:1105–13. doi: 10.1097/OPX.00000000001303
- 30. De Paiva CS, Corrales RM, Villarreal AL, Farley WJ, Li DQ, Stern ME, et al. Corticosteroid and doxycycline suppress MMP-9 and inflammatory cytokine expression, MAPK activation in the corneal epithelium in experimental dry eye. *Exp Eye Res.* (2006) 83:526–35. doi: 10.1016/J.EXER.2006.02.004
- 31. Yoon KC, Jeong IY, Park YG, Yang SY. Interleukin-6 and tumor necrosis factor- α levels in tears of patients with dry eye syndrome. *Cornea*. (2007) 26:431–7. doi: 10.1097/ICO.0B013E31803DCDA2
- Soifer M, Mousa HM, Stinnett SS, Galor A, Perez VL. Matrix metalloproteinase 9 positivity predicts long term decreased tear production: MMP-9 positivity predicts decreased tear production. *Ocul Surf.* (2020) 19:270–4. doi: 10.1016/j.jtos.2020.10.003

- 33. Luo L, Li DQ, Doshi A, Farley W, Corrales RM, Pflugfelder SC. Experimental dry eye stimulates production of inflammatory cytokines and MMP-9 and activates MAPK signaling pathways on the ocular surface. *Invest Ophthalmol Vis Sci.* (2004) 45:4293–301. doi: 10.1167/IOVS.03-1145
- Jamali A, Kenyon B, Ortiz G, Abou-Slaybi A, Sendra VG, Harris DL, et al. Plasmacytoid dendritic cells in the eye. *Prog Retin Eye Res.* (2021) 80:100877. doi: 10.1016/J.PRETEYERES.2020.100877
- Stern ME, Pflugfelder SC. What we have learned from animal models of dry eye. Int Ophthalmol Clin. (2017) 57:109. doi: 10.1097/IIO.000000000000169
- Schaumburg CS, Siemasko KF, De Paiva CS, Wheeler LA, Niederkorn JY, Pflugfelder SC, et al. Ocular surface APCs are necessary for autoreactive T cellmediated experimental autoimmune lacrimal keratoconjunctivitis. *J Immunol.* (2011) 187:3653–62. doi: 10.4049/JIMMUNOL.1101442
- Pflugfelder SC, de Paiva CS. The pathophysiology of dry eye disease: what we know and future directions for research. *Ophthalmology*. (2017) 124:S4–13. doi: 10.1016/J.OPHTHA.2017.07.010
- Niederkorn JY, Stern ME, Pflugfelder SC, De Paiva CS, Corrales RM, Gao J, et al. Desiccating stress induces T cell-mediated Sjögren's syndrome-like lacrimal keratoconjunctivitis. *J Immunol.* (2006) 176:3950–7. doi: 10.4049/ JIMMUNOL.176.7.3950
- Chauhan SK, El Annan J, Ecoiffier T, Goyal S, Zhang Q, Saban DR, et al. Autoimmunity in dry eye is due to resistance of Th17 to Treg suppression. *J Immunol.* (2009) 182:1247–52. doi: 10.4049/JIMMUNOL.182.3.1247
- Saban DR, Calder V, Kuo CH, Reyes NJ, Dartt DA, Ono SJ, et al. New twists to an old story: novel concepts in the pathogenesis of allergic eye disease. *Curr Eye Res.* (2013) 38:317–30. doi: 10.3109/02713683.2012.747617
- Del Palomar AP, Montolío A, Cegoñino J, Dhanda SK, Lio CT, Bose T. The innate immune cell profile of the cornea predicts the onset of ocular surface inflammatory disorders. *J Clin Med.* (2019) 8:2110. doi: 10.3390/JCM812 2110
- de Paiva CS, Pflugfelder SC. Mechanisms of disease in Sjögren syndromenew developments and directions. *Int J Mol Sci.* (2020) 21:650. doi: 10.3390/ IJMS21020650
- Hu B, Qiu Y, Hong J. Tear cytokine levels in the diagnosis and severity assessment of ocular chronic graft-versus-host disease(GVHD). Ocul Surf. (2020) 18:298–304. doi: 10.1016/J.JTOS.2019.12.005
- Levin MH, Verkman AS. Aquaporin-dependent water permeation at the mouse ocular surface: in vivo microfluorimetric measurements in cornea and conjunctiva. *Invest Ophthalmol Vis Sci.* (2004) 45:4423–32. doi: 10.1167/IOVS. 04-0816
- Dartt DA. Regulation of mucin and fluid secretion by conjunctival epithelial cells. *Prog Retin Eye Res.* (2002) 21:555–76. doi: 10.1016/S1350-9462(02) 00038-1
- 46. Schmidt TA, Sullivan DA, Knop E, Richards SM, Knop N, Liu S, et al. Transcription, translation, and function of lubricin, a boundary lubricant, at the ocular surface. *JAMA Ophthalmol.* (2013) 131:766–76. doi: 10.1001/ JAMAOPHTHALMOL.2013.2385
- Stern ME, Gao J, Schwalb TA, Ngo M, Tieu DD, Chan CC, et al. Conjunctival T-cell subpopulations in Sjögren's and non-Sjögren's patients with dry eye. *Invest Ophthalmol Vis Sci.* (2002) 43:2609–14.
- Pflugfelder SC, Huang AJW, Feuer W, Chuchovski PT, Pereira IC, Tseng SCG. Conjunctival cytologiec features of primary Sjögren's syndrome. *Ophthalmology.* (1990) 97:985–91. doi: 10.1016/S0161-6420(90)32478-8
- Shimazaki J, Goto E, Ono M, Shimmura S, Tsubota K. Meibomian gland dysfunction in patients with Sjögren syndrome. *Ophthalmology*. (1998) 105:1485–8. doi: 10.1016/S0161-6420(98)98033-2
- Bruscolini A, Lambiase A, Segatto M, La Cava M, Nebbioso M, Sacchetti M. Evaluation of IL8 pathway on the ocular surface: new insights in patients with ocular mucous membrane pemphigoid. *Acta Ophthalmol.* (2020) 98:e173–7. doi: 10.1111/AOS.14240
- Hu Y, Matsumoto Y, Dogru M, Okada N, Igarashi A, Fukagawa K, et al. The differences of tear function and ocular surface findings in patients with atopic keratoconjunctivitis and vernal keratoconjunctivitis. *Allergy.* (2007) 62:917–25. doi: 10.1111/J.1398-9995.2007.01414.X
- Keklikci U, Soker SI, Sakalar YB, Unlu K, Ozekinci S, Tunik S. Efficacy of topical cyclosporin A 0.05% in conjunctival impression cytology specimens and clinical findings of severe vernal keratoconjunctivitis in children. *Jpn J Ophthalmol.* (2008) 52:357–62. doi: 10.1007/S10384-008-0577-Z

- Ban Y, Ogawa Y, Ibrahim OMA, Tatematsu Y, Kamoi M, Uchino M, et al. Morphologic evaluation of meibomian glands in chronic graft-versus-host disease using in vivo laser confocal microscopy. *Mol Vis.* (2011) 17:2533.
- Matsumoto I, Tsubota K, Satake Y, Kita Y, Matsumura R, Murata H, et al. Common T cell receptor clonotype in lacrimal glands and labial salivary glands from patients with Sjögren's syndrome. *J Clin Invest.* (1996) 97:1969–77. doi: 10.1172/JCI118629
- Saito I, Terauchi K, Shimuta M, Nishiimura S, Yoshino K, Takeuchi T, et al. Expression of cell adhesion molecules in the salivary and lacrimal glands of sjogren's syndrome. *J Clin Lab Anal.* (1993) 7:180–7. doi: 10.1002/JCLA. 1860070309
- Herretes S, Ross DB, Duffort S, Barreras H, Yaohong T, Saeed AM, et al. Recruitment of donor t cells to the eyes during ocular GVHD in recipients of MHC-matched allogeneic hematopoietic stem cell transplants. *Immunol Microbiol Invest Ophthalmol Vis Sci.* (2015) 56:2348–57. doi: 10.1167/iovs.14-15630
- De Paiva CS, Villarreal AL, Corrales RM, Rahman HT, Chang VY, Farley WJ, et al. Dry eye-induced conjunctival epithelial squamous metaplasia is modulated by interferon-gamma. *Invest Ophthalmol Vis Sci.* (2007) 48:2553– 60. doi: 10.1167/IOVS.07-0069
- Tan JCK, Tat LT, Francis KB, Mendoza CG, Murrell DF, Coroneo MT. Prospective study of ocular manifestations of pemphigus and bullous pemphigoid identifies a high prevalence of dry eye syndrome. *Cornea.* (2015) 34:443–8. doi: 10.1097/ICO.000000000000335
- Uhlig T, Kvien TK, Jensen JL, Axéll T. Sicca symptoms, saliva and tear production, and disease variables in 636 patients with rheumatoid arthritis. *Ann Rheum Dis.* (1999) 58:415–22. doi: 10.1136/ARD.58.7.415
- Ong Tone S, Elbaz U, Silverman E, Levy D, Williams S, Mireskandari K, et al. Evaluation of Dry eye disease in children with systemic lupus erythematosus and healthy controls. *Cornea.* (2019) 38:581–6. doi: 10.1097/ICO.000000000001902
- 61. Usuba FS, Lopes JB, Fuller R, Yamamoto JH, Alves MR, Pasoto SG, et al. Sjögren's syndrome: an underdiagnosed condition in mixed connective tissue

disease. Clin Sao Paulo Braz. (2014) 69:158-62. doi: 10.6061/CLINICS/ 2014(03)02

- Fernandez Castro M, Sánchez-Piedra C, Andreu JL, Martínez Taboada V, Olivé A, Rosas J. Factors associated with severe dry eye in primary Sjögren's syndrome diagnosed patients. *Rheumatol Int*. (2018) 38:1075–82. doi: 10.1007/ S00296-018-4013-5/FIGURES/1
- Vehof J, Snieder H, Jansonius N, Hammond CJ. Prevalence and risk factors of dry eye in 79,866 participants of the population-based lifelines cohort study in the Netherlands. *Ocul Surf.* (2021) 19:83–93. doi: 10.1016/J.JTOS.2020.04.005
- Catt CJ, Hamilton GM, Fish J, Mireskandari K, Ali A. Ocular manifestations of Stevens-Johnson syndrome and toxic epidermal necrolysis in children. *Am J Ophthalmol.* (2016) 166:68–75. doi: 10.1016/J.AJO.2016.03.020

Conflict of Interest: VP was employed by Alcon, Evolve by Nature, Pelican Pharma; Asclepix, Azura, Dompe, Dompe, Kala, Kiora, Novartis, Oyster Point, Sight Sciences, Sun Pharma.

The remaining authors declare that the research was conducted in the absence of any commercial or financial relationships that could be construed as a potential conflict of interest.

Publisher's Note: All claims expressed in this article are solely those of the authors and do not necessarily represent those of their affiliated organizations, or those of the publisher, the editors and the reviewers. Any product that may be evaluated in this article, or claim that may be made by its manufacturer, is not guaranteed or endorsed by the publisher.

Copyright © 2022 Soifer, Azar, Mousa and Perez. This is an open-access article distributed under the terms of the Creative Commons Attribution License (CC BY). The use, distribution or reproduction in other forums is permitted, provided the original author(s) and the copyright owner(s) are credited and that the original publication in this journal is cited, in accordance with accepted academic practice. No use, distribution or reproduction is permitted which does not comply with these terms.