CASE REPORT

A Case of Atrophoderma of Pasini and Pierini Associated with *Borrelia burgdorferi* Infection Successfully Treated with Oral Doxycycline

Yoonhee Lee, M.D., Yoonseok Oh, M.D., Seok-yong Ahn, M.D., Hwa-young Park, Ph.D., Eung Ho Choi, Ph.D.

Department of Dermatology, Yonsei University Wonju College of Medicine, Wonju, Korea

Atrophoderma of Pasini and Pierini is a form of dermal atrophy that manifests as either single or multiple, sharply demarcated, hyperpigmented, non-indurated patches. These patches are marked by a slight depression of the skin, with an abrupt edge (i.e., the "cliff-drop" borders), usually located on the backs of adolescents or young adults. The pathophysiology of the disease is unknown, but some authors have suggested a role of Borrelia burgdorferi infection. A 35-year-old woman visited our department because of asymptomatic, hypopigmented, depressed patches on her chest and back lasting for three months. Laboratory evaluations were normal, except for positive serum antibodies to Borrelia burgdorferi. Histologic examination revealed a significantly decreased thickness of the dermis. The patient underwent treatment with oral doxycycline 200 mg/day for six weeks, after which the depth of depression was improved. Herein, we report a case of atrophoderma of Pasini and Pierini, associated with Borrelia burgdorferi infection, successfully treated with oral doxycycline. (Ann Dermatol 23(3) 352~356, 2011)

-Keywords-

Atrophoderma pasini pierini, Borrelia burgdorferi, Doxycycline

Received June 29, 2010, Accepted for publication July 9, 2010

Corresponding author: Eung Ho Choi, Ph.D., Department of Dermatology, Yonsei University Wonju College of Medicine, 162 Ilsan-dong, Wonju 220-701, Korea. Tel: 82-33-741-0624, Fax: 82-33-748-2650, E-mail: choieh@yonsei.ac.kr

This is an Open Access article distributed under the terms of the Creative Commons Attribution Non-Commercial License (http://creativecommons.org/licenses/by-nc/3.0) which permits unrestricted non-commercial use, distribution, and reproduction in any medium, provided the original work is properly cited.

INTRODUCTION

In 1923, Pasini¹ described a case of pigmentary atrophoderma that was both clinically and histologically unique from any other known atrophy, including localized scleroderma, under the name of progressive idiopathic atrophoderma. In 1936, in Argentina, Pierini and Vivoli² extensively studied and defined the condition and its possible link to morphea. In 1958, the disorder was first introduced into the American dermatologic literature by Canizares et al.3, who reviewed Pierini's findings and renamed the disorder the idiopathic atrophoderma of Pasini and Pierini. They believed that the idiopathic atrophoderma of Pasini and Pierini differed sufficiently from morphea to classify it as a distinct entity. The clinical appearance of atrophoderma of Pasini and Pierini has been likened to "footprints in snow" or depressions with "cliff drop" borders⁴. The trunk is the most commonly involved site, especially the back and the abdomen⁵. The cause of atrophoderma of Pasini and Pierini is not known yet. Some authors have suggested a role for the infection with Borrelia burgdorferi⁶. We report a case of atrophoderma of Pasini and Pierini, associated with Borrelia burgdorferi infection and successfully treated with oral doxycycline.

CASE REPORT

A 35-year-old woman presented with a three-month history of asymptomatic, hypopigmented, depressed patches on her chest and back. The lesions developed after a mountain climbing trip three months prior and became aggravated in the three weeks prior to her presentation at the clinic. She suffered from psoriasis

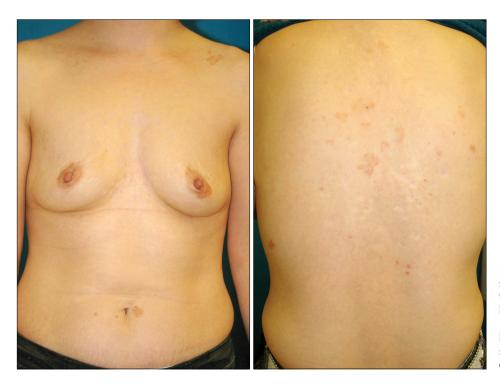

Fig. 1. Variably-sized round- to oval-shaped, hypopigmented patches on the intermammarial area and on the back, with preexisting psoriatic lesions. The lesions were depressed below the level of the surrounding skin and coalesced to form large depressed plaques.

Table 1. The results of serum antibody analyses for *Borrelia burgdorferi* using three test approaches (i.e., the IFA, the ELISA and Western blot)

	IFA		ELI	ELISA		Western blot	
	lgG	lgM	lgG	lgM	lgG	IgM	
First vistit day Starting day of Tx Closing day of Tx	1:128 1:128 1:128	1:16 1:16 1:16	- (0.48) - (0.53) - (0.39)	+ (1.59) + (1.92) + (1.71)	- (1) - (1) - (1)	+ (8) + (8) + (8)	

IFA: indirect fluorescence assay, ELISA: enzyme-linked immunosorbent assay, Tx: treatment.

vulgaris and was undergoing treatment with topical steroids and narrow-band ultraviolet B phototherapy. Physical examination revealed numerous skin lesions, composed of variably-sized round- to oval-shaped, hypopigmented patches on the intermammarial area and on the back, along with preexisting psoriatic lesions. The lesions were depressed below the level of the surrounding skin and coalesced to form large depressed areas (Fig. 1). Their distinct margins and 1~4-mm depressions gave them the typical "cliff-drop" appearance. There was no induration, sclerosis, or symptoms. Laboratory investigations, includeing a complete blood count, liver function tests, urinalysis, and electrolytes were all within normal limits. However, the serum IgM antibodies for Borrelia burgdorferi were positive according to three different test approaches (i.e., the indirect fluorescence assay, the emzyme-linked immunosorbent assay and Western blot) (Table 1). Skin biopsies were taken from one of the atrophic lesions and from perilesional normal skin on the back. The atrophic lesion showed no epidermal abnormalities, but had a markedly thinned dermis, compared to that of the perilesional normal skin (Fig. 2). Based on the clinical and pathologic findings, the patient was diagnosed with atrophoderma of Pasini and Pierini, associated with *Borrelia burgdorferi* infection. She underwent treatment with oral doxycycline 200 mg/day for three weeks, and the depressed depths of the lesions improved (Fig. 3). She took oral doxycycline 200 mg/day for an additional three weeks after that, but there was no further improvement. Her lesions were deemed stabilized, and the treatment was ended.

DISCUSSION

Atrophoderma of Pasini and Pierini is a form of dermal atrophy that manifests as either single or multiple, sharply

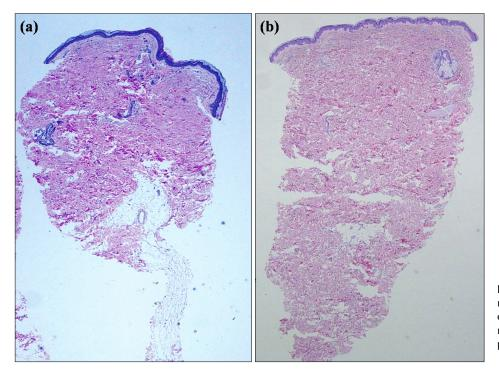

Fig. 2. Histopathologic examination revealed a markedly thinned dermis, compared with that of the perilesional normal skin (a: lesion, b: perilesional normal skin) (H&E, ×12.5).

demarcated, hyperpigmented, non-indurated patches. These patches are marked by a slight depression of the skin with an abrupt edge (i.e., the "cliff-drop" borders), usually located on the backs of adolescents or young adults. The lesions may be discrete or confluent, and the affected skin appears thinned and discolored, but the consistency and feel of the affected skin remains normal⁶. Distribution is often symmetric and bilateral; however, reports have described solely unilateral cases^{7,8}. The lesions have been traditionally described as hyperpigmented; however, Saleh et al.9 described a retrospective study of 16 Lebanese patients in whom the lesions were rather hypopigmented (56%) and skincolored (25%). The histopathologic changes, often minimal and non-diagnostic, consist of a decrease in the size of the dermal papillae, with flattening of the rete pegs. The epidermis is usually normal or slightly atrophic. Melanin is increased in the basal layer, and interstitial edema and a mild perivascular infiltrate, consisting of lymphocytes and histiocytes, may be present. The collagen bundles show varying degrees of homogenization and clumping in the mid and reticular dermis, with a normal papillary dermis. When compared with adjacent normal skin, the dermal thickness is reduced. The sweat glands and the pilosebaceous units are not affected^{6,10}.

The cause of atrophoderma of Pasini and Pierini is not known yet¹¹. Buechner and Rufli⁶ studied the sera of 26 patients with typical atrophoderma of Pasini and Pierini

lesions. Ten (38%) of the 26 patients had significantly elevated titers of IgG anti-*Borrelia burgdorferi* antibodies (1:128 or higher). However, none of the patients had an elevated IgM titer. Six (14%) of 43 control subjects, i.e., healthy volunteers with no history or symptoms of *Borrelia* infection, had a reactive IgG titer.

In our case, the lesions were found after the patient had gone mountain climbing, and the IgM antibodies for *Borrelia burgdorferi* were positive in three different test approaches. We analyzed the serum IgM and IgG antibodies for *Borrelia burgdorferi* on the first and final days of oral doxycycline treatment (Table 1). The results were identical to those of the first clinic visit, i.e., there were no interval changes in either the IgM or the IgG titer. Results did not meet the positive criteria for Lyme disease, defined as an increase in IgG titer of more than four-fold, but this could be due to the antibiotic treatment. Moreover, the IgM antibodies were constantly positive in the three test approaches. Therefore, we concluded that the patient had *Borrelia burgdorferi* infection, which contributed to the atrophoderma of Pasini and Pierini.

No treatment is consistently effective for atrophoderma of Pasini and Pierini, but some patients respond to topical corticosteroids, antibiotics, or antimalarials. Nevertheless, the results of medical treatment with antibiotics have been inconclusive. In patients with new, early-stage, idiopathic atrophoderma of Pasini and Pierini, especially those with a positive *Borrelia burgdorferi* antibody titer, the standard recommended therapy for Lyme disease is suggested. A

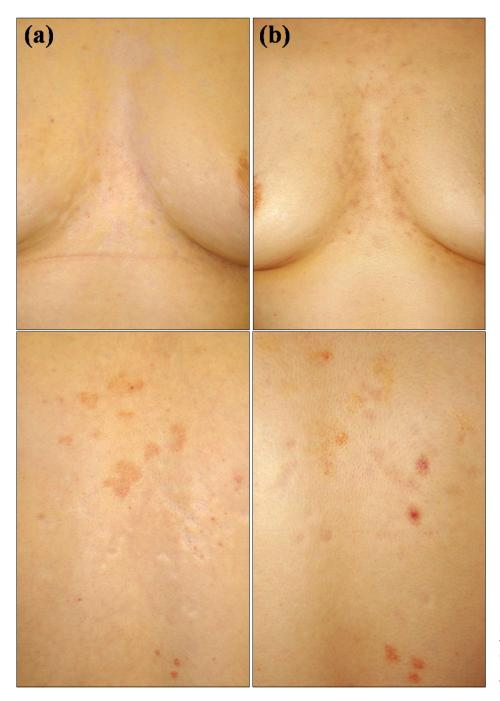

Fig. 3. After a three-week treatment with oral doxycycline 200 mg/day (b), the depths of the lesions were improved, compared with those of the pre-treatment state (a).

retrospective evaluation of 25 patients treated with either oral penicillin (2 million IU/d) or oral tetracycline (500 mg three times/day) for 2~3 weeks showed clinical improvement, with no new active lesions in 20 patients (80%). The same study also showed no progressive disease in four of six patients who did not receive treatment⁶.

In this case, the patient underwent treatment with oral doxycycline (200 mg/d) for six weeks. After the six-week treatment, there were no new lesions, and the depths of the depressions in the pre-existing lesions were improved. Herein, we report a case of atrophoderma of Pasini and Pierni associated with Borrelia burgdorferi infection, which clinically improved with oral doxycycline.

REFERENCES

- 1. Pasini A. Atrofodermia idiopathica progressiva. G Ital Dermatol 1923;58:785-809.
- 2. Pierini LE, Vivoli D. Atrophodrmia idiopathica progressiva

- (Pasini). G Ital Dermatol 1936;77:403-409.
- 3. Canizares O, Sachs PM, Jaimovich L, Torres VM. Idiopathic atrophoderma of Pasini and Pierini. AMA Arch Derm 1958:77:42-58.
- 4. Pullara TJ, Lober CW, Fenske NA. Idiopathic atrophoderma of Pasini and Pierini. Int J Dermatol 1984;23:643-645.
- 5. Franck JM, MacFarlane D, Silvers DN, Katz BE, Newhouse J. Atrophoderma of Pasini and Pierini: atrophy of dermis or subcutis? J Am Acad Dermatol 1995;32:122-123.
- 6. Buechner SA, Rufli T. Atrophoderma of Pasini and Pierini. Clinical and histopathologic findings and antibodies to Borrelia burdorferi in thirty-four patients. J Am Acad Dermatol 1994;30:441-446.
- 7. Shin BJ, Ahn SW, Seo SJ, Hong CK. A case of unilateral

- idiopathic atrophoderma of Pasini and Pierini. Ann Dermatol 2002;14:35-37.
- 8. Miteva L, Kadurina M. Unilateral idiopathic atrophoderma of Pasini and Pierini. Int J Dermatol 2006;45:1391-1393.
- 9. Saleh Z, Abbas O, Dahdah MJ, Kibbi AG, Zaynoun S, Ghosn S. Atrophoderma of Pasini and Pierini: a clinical and histopathological study. J Cutan Pathol 2008;35:1108-1114.
- 10. Kernohan NM, Stankler L, Sewell HF. Atrophoderma of Pasini and Pierini. An immunopathologic case study. Am J Clin Pathol 1992;97:63-68.
- 11. Murphy PK, Hymes SR, Fenske NA. Concomitant unilateral idiopathic atrophoderma of Pasini and Pierini (IAPP) and morphea. Observations supporting IAPP as a variant of morphea. Int J Dermatol 1990;29:281-283.