# Kambo Frog Poison as a Cause of Esophageal Rupture

Ernesto S. Robalino Gonzaga<sup>1</sup>, Maria Chamorro<sup>2</sup>, Latha Ganti<sup>2, 3, 4</sup>, Robert Schneider<sup>2</sup>

1. Internal Medicine, University of Central Florida College of Medicine, Orlando, USA 2. Emergency Medicine, University of Central Florida College of Medicine, Orlando, USA 3. Emergency Medicine, Envision Physician Services, Plantation, USA 4. Emergency Medical Services, Polk County Fire Rescue, Bartow, USA

Corresponding author: Latha Ganti, latha.ganti@ucf.edu

## Abstract

The authors present a case of a patient who used Kambo frog poison for body cleansing that induced severe vomiting and led to esophageal rupture followed by tension pneumothorax and septic shock. Kambo is the waxy substance secreted by the nocturnal giant tree frog *Phyllomedusa bicolor*. Kambo, which is poisonous, is commonly believed in South America to have cleansing and healing properties. As alternative medicine becomes more common, and as more tourists frequent our hospitals, knowledge of these types of ritual related exposures is important for the practicing emergency physician to be aware of.

Categories: Emergency Medicine, Gastroenterology Keywords: esophageal rupture

# Introduction

Esophageal rupture is an uncommon pathology but carries high mortality and morbidity if not recognized early and managed appropriately [1,2]. Although rupture can occur in even a healthy individual, damaged epithelium and increased intra-esophageal pressure make the pathology more likely. Outcomes largely depend on the extent of rupture, intra-thoracic complications, and timeliness of interventions. The case below highlights an interesting agent, Kambo, which is a frog poison obtained from the secretions of the Amazon tree frog, that has been used for "ritual cleansing." However, it can induce vomiting that increases intra-esophageal pressure and lead to rupture.

### **Case Presentation**

A 62-year-old woman with a past medical history of major depressive disorder, alcohol, and nicotine dependence presented to the emergency department with shortness of breath, epigastric abdominal pain, nausea, and non-bloody emesis for one day after using "Kambo" frog poison cream for body cleansing. Physical exam was relevant for tachycardia and oxygen saturation 95% on room air. She exhibited decreased breath sounds on auscultation and minimal crepitus on palpation near the base of the neck bilaterally, mild epigastric tenderness, and a soft abdomen with normal bowel sounds, no guarding or rebound. Laboratory evaluation showed leukocytosis with white blood cell count of 17 k/mm<sup>3</sup>, hemoglobin of 15 g/dl, lactic acidosis, and normal amylase and lipase. Chest radiograph was concerning for left-sided moderate sized tension pneumothorax and pneumomediastinum (Figure 1).

Review began 09/17/2020 Review ended 09/26/2020 Published 09/27/2020

#### © Copyright 2020

Robalino Gonzaga et al. This is an open access article distributed under the terms of the Creative Commons Attribution License CC-BY 4.0., which permits unrestricted use, distribution, and reproduction in any medium, provided the original author and source are credited.

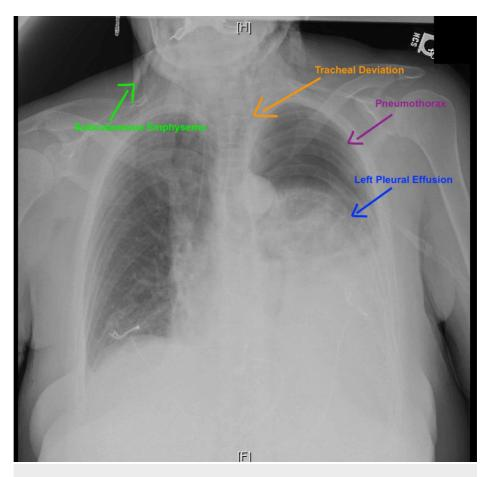

# FIGURE 1: Chest radiograph demonstrating pneumothorax, pleural effusion, tracheal deviation, and subcutaneous emphysema

CT chest and abdomen with IV contrast showed a large left-sided tension pneumothorax and a large left pleural effusion, and hyperdense material throughout the gastrointestinal tract suggesting of perforated esophagus. A left-sided chest tube was placed, and intubation for airway protection was performed (Figure *2*).

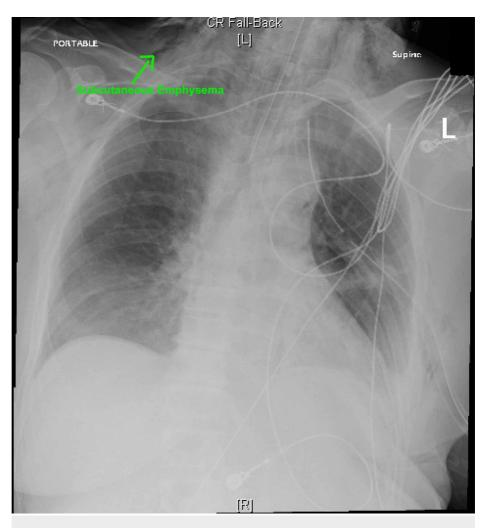

#### FIGURE 2: Chest radiograph post endotracheal intubation

The patient underwent esophageal repair via left thoracotomy and primary repair of esophageal perforation with placement of intracostal muscle flap.

### **Discussion**

Esophageal rupture occurs under conditions that increase intraesophageal pressure, including severe straining, vomiting, seizures, childbirth, prolonged coughing, or weightlifting. Additionally, conditions such as eosinophilic esophagitis, Barrett's esophagus, strictures, or ulcerations can damage the esophageal mucosa and increase risk for rupture [2-5].

Kambo frog poison is obtained from the secretions of the Amazon tree frog, *Phyllomedusa bicolor*, that has been used as a traditional ritual for body cleansing. It contains opioid peptides and phyllocaerulein, a vasoactive molecule that induces intense vomiting. Other peptides found within the agent are sauvagine, a vasoactive molecule that can lead to hypotension, tachycardia, and diarrhea; phyllomedusin, a tachykinin peptide that can cause vasodilation and smooth muscle contraction and modify endocrine and exocrine secretory processes; and phyllokinin which relaxes arterial smooth muscle by acting on bradykinin receptors. In combination, these agents can increase risk of rupture through increased intra-esophageal pressure against the negative intra-thoracic pressure. There is little medical evidence regarding Kambo's medicinal use while its use carries great risks, including sudden death [6,7].

There have been several case reports describing adverse events associated with Kambo use. In one case, a 44-year-old woman developed transient syndrome of inappropriate antidiuretic hormone after drinking six liters of water after a Kambo ritual [8]. An overweight man with a history of coronary disease was found dead after using Kambo. It is believed the cause of his death can be attributed to the vasoactive component that caused hypotension and tachycardia, leading to reduced myocardial perfusion. As is evident, there are a number of consequences that have been reported from the use of Kambo. However, no other reports of esophageal rupture have been made. Ruptures can lead to multiple complications, such as mediastinitis due to gastric content leaking into the mediastinal spaces, bacterial infections leading to mediastinal necrosis,

pleural effusions, cardiac tamponade, sepsis, and organ failure [1,2,9].

Management of this pathology depends on hemodynamic status of the patient and location of the perforation. Conservative management can be considered in hemodynamically stable patients with contained perforation within the neck, mediastinum, or between the mediastinum and visceral lung pleura in non-neoplastic tissue injury, or proximal to an obstruction. Unstable patients or those with evidence of diffuse extravasation at site of perforation, progression of pneumomediastinum or pneumothorax, or development of empyema require immediate surgical intervention via open thoracotomy [4,10]. Endoscopic management can be considered for patients with high-risk surgical intervention [10]. Multiple techniques including stent placement, stent with endoscopic suturing, or endoluminal vacuum therapy can be utilized [11].

#### Conclusions

This is a case of a female who used Kambo frog poison for body cleansing that induced severe vomiting and led to tension pneumothorax, septic shock, and esophageal rupture.

# **Additional Information**

#### Disclosures

Human subjects: Consent was obtained by all participants in this study. HCA Centralized Algorithms for Research Rules on IRB Exemptions (CARRIE)/ IRB manager issued approval 2020-611. HCA Centralized Algorithms for Research Rules on IRB Exemptions (CARRIE)/ IRB manager issued approval 2020-611. Based on the information provided and attested as true, the research plan described does not require IRB oversight. This is because you are either a) not engaging in research with human subjects as defined by federal regulations; b) engaging in research with human subjects deemed excluded from IRB oversight per 45CFR46.102(1) OR c) engaging in research with sufficient human subject protections in the design to meet one or more IRB exemption criteria set forth in 45CFR46.104. **Conflicts of interest**: In compliance with the ICMJE uniform disclosure form, all authors declare the following: **Payment/services info**: All authors have declared that no financial support was received from any organization for the submitted work. **Financial relationships:** All authors have declared that they have no financial relationships at present or within the previous three years with any organizations that might have an interest in the submitted work. **Other relationships:** All authors have declared that there are no other relationships or activities that could appear to have influenced the submitted work.

#### Acknowledgements

This research was supported (in whole or in part) by HCA Healthcare and/or an HCA Healthcare affiliated entity. The views expressed in this publication represent those of the author(s) and do not necessarily represent the official views of HCA Healthcare or any of its affiliated entities.

#### **References**

- Maurya V, Sharma P, Ravikumar R, Bhatia M: Boerhaave's syndrome. Med J Armed Forces India. 2016, 72:105-107. 10.1016/j.mjafi.2015.12.004
- 2. Turner A, Turner S: Boerhaave Syndrome. StatPearls Publishing, Treasure Island, FL; 2017.
- Ahmad W, Kwong W: Boerhaave's syndrome: a window to the heart. Clin Gastroenterol Hepatol. 2018, 16:77-78. 10.1016/j.cgh.2017.08.052
- Rokicki M, Rokicki W, Moj M, Bsoul T, Rydel M: Boerhaave syndrome: over 290 years of surgical experiences. Can the disorder recur?. Pol J Surg. 2018, 91:27-29. 10.5604/01.3001.0012.0974
- James R, Bhanu C, Hapuarachi S, Leyva Caraballo E: Facial swelling and dysphonia during labour: a case of Hamman's syndrome. BMJ Case Rep. 2019, 12:e227489. 10.1136/bcr-2018-227489
- da Silva FVA, Monteiro WM, Bernarde PS: "Kambô" frog (Phyllomedusa bicolor): use in folk medicine and potential health risks. Rev Soc Bras Med Trop. 2019, 52:e20180467. 10.1590/0037-8682-0467-2018
- Aquila I, Gratteri S, Sacco M, et al.: The biological effects of Kambo: Is there a relationship between its administration and sudden death?. J Forensic Sci. 2018, 63:965-968. 10.1111/1556-4029.13641
- Leban V, Kozelj G, Brvar M: The syndrome of inappropriate antidiuretic hormone secretion after giant leaf frog (Phyllomedusa bicolor) venom exposure. Toxicon. 2016, 120:107-109. 10.1016/j.toxicon.2016.07.007
- Mureşan M, Mureşan S, Balmoş I, Sala D, Suciu B, Torok A: Sepsis in acute mediastinitis: a severe complication after oesophageal perforations. A review of the literature. J Crit Care Med. 2019, 5:49-55. 10.2478/jccm-2019-0008
- Kim Y, Do Y, Cho J, Kim E, Lee D: Successful treatment using endoluminal vacuum therapy after failure of primary closure in Boerhaave syndrome. Korean J Gastroenterol. 2019, 73:219-224. 10.4166/kjg.2019.73.4.219
- Chen A, Kim R: Boerhaave syndrome treated with endoscopic suturing. VideoGIE. 2019, 4:118-119. 10.1016/j.vgie.2018.12.005