Neglected Diseases

Liver Fluke Induces Cholangiocarcinoma

Banchob Sripa^{*}, Sasithorn Kaewkes, Paiboon Sithithaworn, Eimorn Mairiang, Thewarach Laha, Michael Smout, Chawalit Pairojkul, Vajaraphongsa Bhudhisawasdi, Smarn Tesana, Bandit Thinkamrop, Jeffrey M. Bethony, Alex Loukas, Paul J. Brindley^{*}

Opisthorchiasis and Clonorchiasis: Major Regional Public Health Problems

Liver fluke infection caused by *Opisthorchis viverrini*, *O. felineus*, and *Clonorchis sinensis* is a major public health problem in East Asia and Eastern Europe. Currently, more than 600 million people are at risk of infection with these trematodes [1]. *O. viverrini* is endemic in Southeast Asian countries, including Thailand, Lao People's Democratic Republic, Vietnam, and Cambodia [2], and *C. sinensis* infection is common in rural areas of Korea and China. Opisthorchiasis has been extensively studied in Thailand, where an estimated 6 million people are infected with the liver fluke (calculated from overall 9.4% prevalence within the population in 2001) [3].

Infection with these food-borne parasites is prevalent in areas where uncooked cyprinoid fish are a staple of the diet. Due to poor sanitation practices and inadequate sewerage infrastructure, people infected with O. viverrini and C. sinensis pass parasite eggs in their faeces into natural water reservoirs, where the parasite eggs are eaten by intermediate host snails, for example, aquatic snails of the genus Bithynia, the first intermediate host of O. viverrini. After hatching, free swimming parasites, called cercariae, are released from the infected snails. Cercariae then locate their next intermediate host, cyprinoid fishes, encyst in the fins, skin, and muscles of the fish, and become metacercariae. The metacercariae are infective to humans and other fish-eating mammals upon ingestion of raw or undercooked fish in dishes such as koi-pla (Figure 1), and in turn the parasite's life cycle is completed (Figure 2).

Most people with opisthorchiasis or clonorchiasis have no symptoms. Only 5%–10% of infected people, in general those with heavy fluke infections, have non-specific symptoms such as right upper quadrant abdominal pain, flatulence, and fatigue [4,5]. Enlargement of the gall bladder can be detected by ultrasonography, and is reversed after elimination of flukes by praziquantel [6]. Nonetheless, heavy, long-standing infection is associated with a number of hepatobiliary diseases, including cholangitis, obstructive jaundice, hepatomegaly, fibrosis of the periportal system, cholecystitis, and cholelithiasis [7–10]. Moreover, both experimental and epidemiologic evidence strongly implicates liver fluke infection in the aetiology of one of the liver cancer subtypes—cholangiocarcinoma (CCA), or cancer of the bile ducts [2,11].

The pathology of clonorchiasis was recently reviewed in detail by Rim [12]. Unlike *O. viverrini, C. sinensis* is not considered a Group I carcinogen (known to be carcinogenic in humans) [2], despite its widespread prevalence [13]. In

The Neglected Diseases section focuses attention either on a specific disease or describes a novel strategy for approaching neglected health issues in general.



doi:10.1371/journal.pmed.0040201.g001

Figure 1. Preparation of a Meal of *Koi-Pla* Using Uncooked Cyprinoid Fishes

(A) Fluke-infected fish are plentiful in the local rivers such as the Chi River in Khon Kaen province, Thailand. (B) Local people catch the fish in nets and prepare the fish-based meals with local herbs, spices, and condiments. (C) The finished dish of *koi-pla* accompanied by rice and vegetables. This dish is a dietary staple of many northeastern Thai villagers and is a common source of infection with *O. viverrini*.

Funding: We gratefully acknowledge support from the United States National Institute of Allergy and Infectious Diseases, grant number 1UO1 Al065871, and the Sandler Family Supporting Foundation. Neither the National Institute of Allergy and Infectious Diseases nor the Sandler Foundation was involved in the preparation of this article or in the decision to publish.

Competing Interests: PJB is the Principal Investigator of the National Institute of Allergy and Infectious Diseases grant number 1UO1 Al065871, which deals with liver fluke–induced cholangiocarcinoma.

Citation: Sripa B, Kaewkes S, Sithithaworn P, Mairiang E, Laha T, et al. (2007) Liver fluke induces cholangiocarcinoma. PLoS Med 4(7): e201. doi:10.1371/journal.pmed.0040201

Copyright: © 2007 Sripa et al. This is an open-access article distributed under the terms of the Creative Commons Attribution License, which permits unrestricted use, distribution, and reproduction in any medium, provided the original author and source are credited.

Abbreviations: CCA, cholangiocarcinoma; ES, excretory/secretory; HCC, hepatocellular carcinoma; NO, nitric oxide

Banchob Sripa and Chawalit Pairojkul are with the Department of Pathology; Sasithorn Kaewkes, Paiboon Sithithaworn, Thewarach Laha, and Smarn Tesana are with the Department of Parasitology; Eimorn Mairiang is with the Department of Radiology; Vajaraphongsa Bhudhisawasdi is with the Department of Surgery; and Bandit Thinkamrop is with the Faculty of Public Health at Khon Kaen University, Khon Kaen, Thailand. Banchob Sripa, Sasithorn Kaewkes, Paiboon Sithithaworn, Chawalit Pairojkul, and Vajaraphongsa Bhudhisawasdi are also with the Liver Fluke and Cholangiocarcinoma Research Center, Khon Kaen University, Khon Kaen, Thailand. Michael Smout and Alex Loukas are with the Helminth Biology Laboratory, Immunology and Infectious Diseases, Queensland Institute of Medical Research, Herston, Queensland, Australia. Jeffrey M. Bethony is with the Department of Microbiology, Immunology, and Tropical Medicine, George Washington University, Washington, District of Columbia, United States of America. Paul J. Brindley is with the Department of Tropical Medicine, Tulane University Health Sciences Center, New Orleans, Louisiana, United States of America.

* To whom correspondence should be addressed. E-mail: banchob@kku.ac.th (BS); paul.brindley@tulane.edu (PJB)

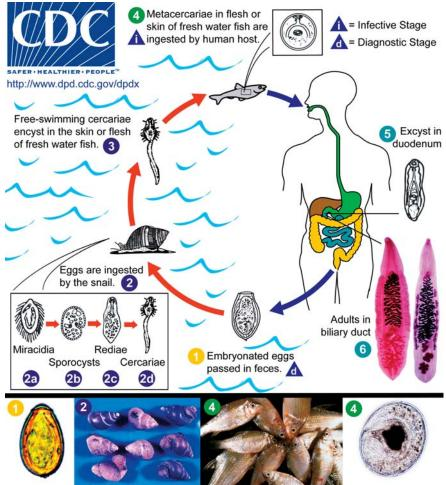

doi:10.1371/journal.pmed.0040201.g002

Figure 2. Life Cycles of O. viverrini and C. sinensis

Embryonated eggs are discharged in the biliary ducts and in the stool (1). Eggs are ingested by a suitable snail intermediate host (2); there are more than 100 species of snails that can serve as intermediate hosts. Each egg releases a miracidium (2a), which goes through several developmental stages (sporocyst [2b], redia [2c], and cercaria [2d]. The cercaria is released from the snail and after a short period of free-swimming time in water, it penetrates the flesh of a freshwater fish, such as *Cyclocheilichthys armatus or Puntius leiacanthus*, where it encysts as a metacercaria (3). Humans are infected through ingestion of undercooked, salted, pickled, or smoked freshwater fishes (4). After ingestion, the metacercaria excysts in the duodenum (5) and ascends the biliary tract through the ampulla of Vater. Maturation to adulthood (right, *O. viverrini;* left, *C. sinensis*) takes approximately one month (6). The adult flukes (measuring 10–25 mm) reside in the small and medium-sized biliary ducts. In addition to humans, carnivorous animals can serve as reservoir hosts. (Adapted from http://www.dpd.cdc.gov/DPDx/HTML/Opisthorchiasis.htm.)

this review we therefore focus on opisthorchiasis, where the link between fluke infection and CCA is more robust than for clonorchiasis. Further, the article reviews the molecular pathogenesis of opisthorchiasis and associated cholangiocarcinogenesis, particularly nitrative and oxidative DNA damage and clinical manifestations of CCA that were either not addressed or available in our previous review [14].

Liver Fluke Infection and Cholangiocarcinoma

Second to tobacco use, infections are the most important preventable source of human malignancies [15–17] (Table 1). The association between the occurrence of CCA and the presence of liver flukes has been known for about 50 years [18].

In Thailand, the first evidence for such an association came from hospital case series. CCA was observed in a high percentage of liver cancers from northeast Thailand, where the prevalence of *O. viverrini* infection is higher than elsewhere in this country [19]. More formal correlation studies showed that the incidence of CCA in the five major regions of Thailand varied by at least 12-fold and had a strong positive correlation with the prevalence of *O. viverrini* infection, as measured by anti-*O. viverrini* antibody titres in the general population (Figure 3) [20,21]. Similar correlations have been observed in populations in Laos [22,23]. Hepatocellular carcinoma (HCC) shows no such relationship.

Several similar surveys of Thai villagers showed a strong association between the intensity of *O. viverrini* infection, parasite-specific antibody response, and abnormalities of the biliary tract, including suspected CCA [8,24]. A linear trend of the frequency of suspected CCA and *O. viverrini* faecal egg count was observed, where an odds ratio of 14.1 was found in a group with elevated egg counts [25]. Moreover, elevated anti-*O. viverrini* antibody titres increase the risk of appearance of CCA by up to 27-fold [26].

The geographical pattern of liver fluke infection in Thailand is not uniform, with the greatest prevalence

1149

Pathogen Type	Pathogens	Malignancies	Non-Malignant Diseases	Percent of 2002 Cancers
Viruses	Human papilloma virus: 13 carcinogenic strains	Ano-genital, mouth, pharynx, and cervical cancer	Warts, condyloma	5.2
	Hepatitis B or C viruses	Hepatocellular carcinoma	Hepatitis, cirrhosis	4.9
	Epstein-Barr virus	Nasopharyngeal carcinoma, Burkitt, Hodgkin, and immunoblastic lymphoma	Infectious mononucleosis	1.0
	Human immunodeficiency virus with human herpes virus 8	Kaposi sarcoma, non-Hodgkin lymphoma, and other AIDS-associated cancers	AIDS	0.9
	Human T cell lymphotrophic virus type 1	Adult T cell leukaemia		0.03
Bacteria	H. pylori	Gastric carcinoma, MALT lymphoma	Gastritis, peptic ulcers	5.5
lelminths	<i>Schistosoma haematobium</i> (blood fluke)	Bladder carcinoma	Schistosomiasis	0.1
	<i>O. viverrini</i> (liver fluke)	Cholangiocarcinoma	Opisthorchiasis	0.02
Гotal				17.8

According to the International Agency for Research on Cancer. Adapted from [15,16]. doi:10.1371/journal.pmed.0040201.t001

occurring in the north (19.3%) and northeast (15.7%), compared with the central (3.8%) and southern regions (0%) [3]. Khon Kaen province in northeast Thailand has the highest incidence of this type of cancer in the world [27,28].

In Thailand, despite widespread implementation of chemotherapy with praziquantel in the past, the prevalence of *O. viverrini* in some endemic areas approaches 70%. Moreover, in Thailand, liver cancer is the most prevalent of the fatal neoplasias, and rates of CCA in regions where the parasite is endemic are unprecedented. By way of comparison, CCA is responsible for about 19% of liver cancers in the United States, compared with 71% in Khon Kaen, Thailand, representing the highest incidence of CCA in the world in this region [28].

Clinical Manifestations

Most primary malignant liver cancers are of two main histologic types distinguished by their cellular origin. HCC derives from hepatocytes, the main cells in the liver, and is the most common form of liver cancer throughout the world. There are several important risk factors that have been demonstrated with varied mechanisms of action; 75%-80% of cases are attributable to hepatitis B and C infection [29,30]. CCA is derived from cholangiocytes, which form the epithelial lining of both intrahepatic and extrahepatic bile ducts, except for those of the gallbladder. This form of liver cancer has a lower operable rate than HCC and most cases are currently untreatable except for complete liver transplantation [31]. Compared to HCC, CCA is a considerably less common form of liver cancer, except in regions within East Asia where infection with O. viverrini, and to a lesser extent, C. sinensis, is widespread [32].

CCA represents a formidable diagnostic and treatment challenge [33]. The wide variation in CCA biology and the rarity of the condition (which represents only 3% incidence of all gastrointestinal cancers) have significantly increased the difficulty of any studies involving this cancer, because of broad variations in presentation and low study participant numbers [34]. The disease's rarity, combined with its lack of early symptoms and a range of possible alternative diagnoses, contributes to the challenge of identifying and investigating this deadly cancer [35]. Practically all cases are derived from glandular tissue, making them adenocarcinomas. Details of the gross morphology, histology, mode of spreading, and clinical manifestations are outlined in Figure 4 [36,37]. [36,37]

Pathogenesis of Liver Fluke-Induced CCA

Mechanical injury and fluke metabolic products. Mechanical injury from the activities of feeding and migrating flukes contributes to biliary damage in the human host. Both oral and ventral suckers of the fluke hook onto the biliary epithelium, resulting in tissue damage even early in infection [38]. As the parasite matures, the lesion becomes more pronounced and ulcerates. Fluke eggs become entrapped in the periductal tissue through the ulcer and induce granulomatous inflammation around the eggs. The granulomata are readily visualized in experimental hamster infections and occasionally in human cases with bile duct obstruction.

The liver fluke secretes or excretes metabolic products, some of which are highly immunogenic, from the tegument and excretory openings into the bile or culture medium in vitro [39,40]. Apart from inducing host immune responses, the metabolic products themselves may be toxic to or interact with the biliary epithelium [41]. Indeed, mouse fibroblasts co-cultured with *O. viverrini* adult worms (but physically separated in Transwell plates) underwent more than 4-fold greater proliferation than cells in media alone [42].

Gene microarrays were recently used to explore transcriptional changes induced in these murine fibroblasts that were co-cultured with *O. viverrini*, and the fluke molecules induced over-expression of several mRNAs encoding growth-promoting proteins such as transforming growth factor [43]. Moreover, we observed that human CCA cell lines underwent excessive proliferation upon stimulation with *O. viverrini* soluble excretory/secretory (ES) products (B. Sripa et al., unpublished data). These studies clearly indicate that metabolic products of *Opisthorchis* contain mitogen-like activity and can induce cell proliferation. This is in agreement with earlier findings of hyperplasia of biliary epithelial cells in opisthorchiasis [38,44].

It is intriguing that *O. viverrini* would secrete a protein that promotes cell proliferation and eventually cancer, since the

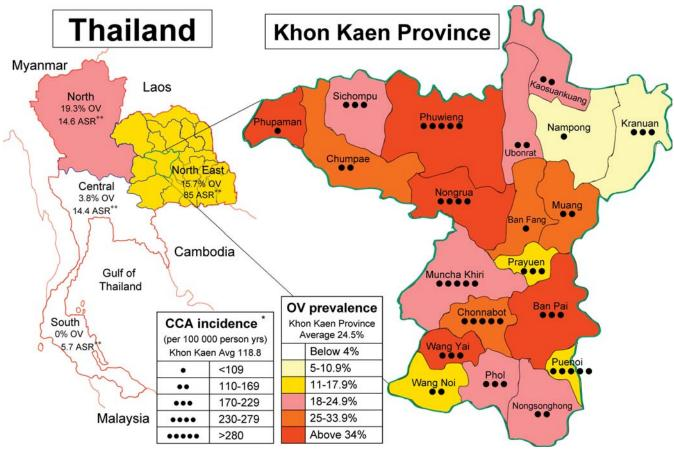

doi:10.1371/journal.pmed.0040201.g003

Figure 3. Incidence of CCA and *O. viverrini* in Thailand from 1990–2001

Increasing intensity of red represents increasing prevalence of *O. viverrini*, while increasing number of dots represents increasing cancer rates. In general, higher *O. viverrini* prevalence correlates with a higher CCA burden, although sporadic anthelmintic therapy has influenced this relationship. It should be noted that even one spot represents significant cancer rates anywhere else in the world. *Truncated age-standardised incidence from 35–64 years. **Age-standardised incidence of CCA throughout registered regions. Adapted from [20].

benefit to the parasite is unclear. One possibility might be that over-production of biliary cells may provide an abundant food source for the flukes, which graze on epithelial cells and/or their secreted mucins, though it has been proposed that *C. sinensis* ingests host blood through the damaged mucosa [12].

Immunopathology. It has long been suspected that host immune responses and immunopathologic processes mediate hepatobiliary damage in opisthorchiasis [38,45,46]. Sripa and Kaewkes [40] showed that inflammation around infected hamster bile ducts was a consequence of the host's cellular response to *Opisthorchis* antigens. Marked infiltration of inflammatory cells at the periportal areas of infected hamster liver was associated with the presence of parasite antigens in the bile duct epithelium as detected by immunohistochemistry. Small bile ducts, the first-order ducts (where flukes do not reside because the diameter of the ducts is too small), were also positive for *O. viverrini* antigens and were markedly inflamed. *Opisthorchis* antigens were also observed in macrophages, epithelioid cells, and giant cells of the granuloma [40].

Biliary cell damage induced by *O. viverrini* likely also stems from the actions of oxygen radicals such as nitric oxide (NO) released from effector cells activated by inflammatory cytokines [47,48]. These radicals can induce oxidative DNA damage to the infected biliary epithelium. Moreover, excess NO and other reactive oxygen intermediates produced by inflammatory cells during infection might exert direct cytotoxic and mutagenic effects and cause increased cell proliferation [49–51]. Increased formation of 8-nitroguanine (8-NO₂-G) and 8-oxo-7,8-dihydro-2'-deoxyguanosine (8-oxodG) is associated with various pathological conditions [52,53], and 8-oxodG is considered to be mutagenic.

Recently, we reported diffuse nitrative and oxidative DNA damage (8-nitroguanine and 8-oxodG) in biliary epithelium of hamsters infected with O. viverrini [48], and these DNA lesions still remained in the epithelium at least 180 days post-infection. Moreover, repeated infections with liver fluke result in enhanced biliary DNA damage [54]. This may be explained by the fact that repeated infection increased inducible nitric oxide synthase expression in the bile duct epithelium. The DNA damage in infected biliary cells is proven to be a result of the inflammatory response caused by O. viverrini because 8-nitroguanine and 8-oxodG disappeared after praziquantel treatment [55]. Usually genotoxic events with DNA damage lead to either DNA-mismatch repair mechanisms or, if the damage is beyond repair, to cell death through apoptosis. NO not only induces DNA damage but has been reported to mediate DNA repair inhibition [56,57]. Moreover, NO has also been demonstrated to inhibit

CCA Subtype	Dimensions	Location (Intra or Extra-hepatic)	Pathology	Method of Spread	Symptoms of Bile Duct Obstruction?
Mass forming	Central mass; depends on location (IH up to 15 cm; EH 1–2 cm)	Intra-hepatic Extra-hepatic	Gray white mass Poor cellular differ Well defined, wavy lobulated borders May have central fi and necrosis	r, or venous plexus • Intrahenatic metastasis	Symptoms occasionally occur
Periductal- infiltrating	0.5–6 cm long (up to 1cm in the case of EH tumors)	A A A A A A A A A A A A A A A A A A A	Concentric thicken bile duct wall Later stages appea branch-like Usually highly diffe	Invades bile duct wall Spreads along axis of bile ducts	Viscous mucus produced by the tumor can impede bile flow and produce intermittent obstructive symptoms
Intraductal growing	Usually small and flat; later stages may fill bile duct lumen	-	• Tumors within lume • Frond-like foldings	cells can initiate	Narrowing of bile ducts eventually leads to symptoms

doi:10.1371/journal.pmed.0040201.g004

Figure 4. Characteristics of CCA

Morphologically this cancer falls into three subtypes: mass forming, periductal infiltrating, and intraductal. This classification is independent of the location of the affected bile duct, which may be intrahepatic (within the liver) or extrahepatic (outside the liver, excluding the gallbladder). The line between these subtypes tends to blur as the malignancy matures. Tumour dimensions, mode of spreading, and clinical manifestations are noted. Adapted from [36,37] by Giovanni Maki.

apoptosis downstream of cytochrome c [58]. All of these manifestations facilitate carcinogenesis.

Characterisation of the host immune responses—including the cytokine phenotypes—to *O. viverrini* and their roles in immune/inflammatory cell-induced tissue damage, as well as their relationship with host susceptibility, will likely yield a more complete understanding of the immunopathologic process involved in liver fluke–induced CCA.

Multi-factorial aetiology of CCA. Liver fluke-induced CCA is therefore generally accepted to be the result of chronic inflammation [53,58,59]. Several mechanisms by which O. viverrini infection may enhance cholangiocarcinogenesis have been proposed above, and are summarised in Figure 5. Indeed, it is almost certain that a combination of those pathologies described above (mechanical damage, parasite secretions, and immunopathology) culminate in CCA after chronic infection with O. viverrini. The primary pathologic change, i.e., epithelial desquamation, may be due to mechanical irritation caused by the liver fluke and/or its metabolic products. However, immunopathologic processes may contribute to the long-standing hepatobiliary damage. During liver fluke infection, inflammation, periductal fibrosis, and proliferative responses, including epithelial hyperplasia, goblet cell metaplasia, and adenomatous hyperplasia, may represent predisposing lesions that enhance susceptibility of DNA to carcinogens [11,60]. Several N-nitroso compounds and their precursors occur at low levels in fermented food such as preserved mud fish paste, *pla-ra*, a condiment that is a ubiquitous component of the cuisine of northeastern Thailand and Laos.

Indeed, it has been hypothesised that *N*-nitroso compounds (e.g., nitrosamine) are a primary carcinogen leading to CCA in humans in this region [61,62]. We recently reported dissimilar gene expression profiles in CCA tissues from

patients from sites endemic for *O. viverrini* in Thailand versus non-endemic areas in Japan [63]. Of particular interest was the selective up-regulation in Thai patients with CCA of genes involved in xenobiotic metabolism, implying that these genes may be involved in the detoxification of possible carcinogens such as nitrosamines [63]. CCA can be reliably induced in hamsters experimentally infected with *O. viverrini* and exposed to sub-carcinogenic doses of nitrosamine, but not in liver fluke–infected hamsters not exposed to nitrosamine [11].

Apart from exogenous carcinogens, however, endogenous nitrosation caused by liver fluke infection has also been investigated in animals and humans. Experimental Opisthorchis infection in hamsters can induce NO synthase expression by immune effector cells in inflamed areas surrounding the bile ducts and increased endogenous nitrosation of thiazolidine-4-carboxylic acid (thioproline) [64]. Several human studies suggest that infected people have a higher endogenous nitrosation potential than uninfected people [65,66]. Restricted diet studies clearly demonstrated an increase in endogenous generation of NO and N-nitroso compounds as indicated by increased levels of plasma, urinary nitrate and nitrite, and by nitrosation of proline and thioproline among infected men compared to members of an uninfected control group [25]. Moreover, the difference was specifically abolished by praziquantel treatment and by co-administration of ascorbic acid with proline. Enhanced immune responses to O. viverrini are also associated with an increase of endogenous nitrosation in infected individuals [67]. Both exogenous and in situ nitrosamine formation may lead to DNA alkylation and deamination in predisposed and inflamed tissues [49-51].

Apoptosis is rarely observed in either *O. viverrini*–infected hamster liver or in biliary cells that are co-cultured with

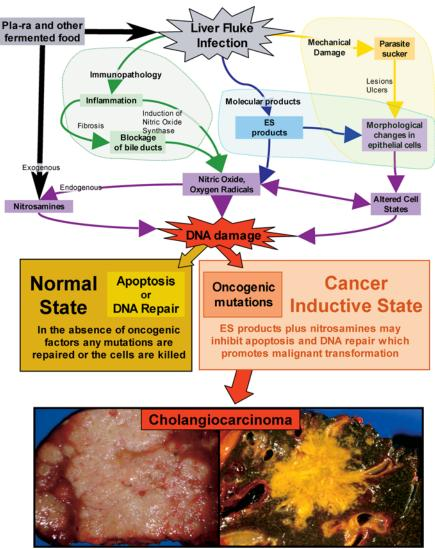

doi:10.1371/journal.pmed.0040201.g005

Figure 5. Proposed Mechanisms of Opisthorchis-Derived CCA Initiation

The three proposed pathways linking the parasite to CCA initiation are mechanical damage (in yellow), molecular products (in blue), and immunopathology (in green). Combined, these mechanisms result in several common elements (purple) that all lead to DNA damage. The inhibition of a normal DNA damage response is the final oncogenic factor proposed to dramatically increase the likelihood of a malignant transformation. This invariably leads to progression of CCA. (Adapted from [10].) The photographs underneath the schematic show two livers with advanced CCA.

flukes in vitro (B. Sripa et al., unpublished data). This may be explained by the mechanisms described above and/or the effect of bile acids [58]. Elevation of bile acids has also been reported in opisthorchiasis [68]. Bile acids are potent tumour promoters and have also been shown to block protein degradation of myeloid cell leukemia protein 1 (MCL-1), a potent anti-apoptotic protein of the BCl-2 family, via activation of *EGFR* signalling [69]. Anti-apoptosis has been described in infection-associated cancers such as those caused by *Helicobacter pylori* [70,71]. In the case of *O. viverrini* infection, DNA damage is caused in biliary epithelial cells while apoptotic mechanisms are dysregulated, resulting in genetic alterations which may become fixed, leading to malignant transformation.

Implications for Improving Public Health

From a public health perspective, thorough cooking of the fish hosts efficiently blocks infection with these parasites.

In this regard, liver fluke–associated CCA is preventable by changes in eating habits. Unfortunately, age-old culinary preferences for uncooked dishes such as *koi-pla* (Figure 1) do not readily allow for this possibility. Moreover, fish farming of grass carp and other susceptible species in ponds that are routinely contaminated by untreated sewage has resulted in the establishment of infection in fish populations at large, which, along with the involvement of animal reservoir hosts, makes control of liver fluke infection even more challenging [13,72]. Nonetheless, given this extraordinary linkage between a metazoan parasite and a tumour, characterisation of the nature and action of carcinogens of *O. viverrini* or *C. sinensis* may provide fundamental insights into carcinogenesis at large.

In the short term, enhanced knowledge of pathogenesis, particularly inflammation and its associated DNA damage both nitrative and oxidative—may assist in disease control, provided the at-risk populations can be educated of the elevated risk of CCA from repeated infections. Also, dietary changes that include natural products rich in anti-oxidants may provide enhanced protection against CCA. In the longer term, it should be feasible to develop specific and sensitive techniques for detection of oxidative damage markers in serum, urine, or faeces for early cancer screening of the atrisk populations. We and others are now actively engaged in this endeavour.

Supporting Information

Alternate Language Summary S1. A summary of the article translated into Thai by BS

Found at doi:10.1371/journal.pmed.0040201.sd001 (29 KB DOC).

Acknowledgments

The authors appreciate the generous in-kind support for the "Pathogenesis of liver fluke–induced cancer in Thailand" project provided by our institutions: Khon Kaen University, Tulane University, Queensland Institute of Medical Research, and George Washington University.

References

- Keiser J, Utzinger J (2005) Emerging foodborne trematodiasis. Emerg Infect Dis 11: 1507–1514.
- [No authors listed] (1994) Schistosomes, liver flukes and *Helicobacter pylori*. IARC Working Group on the Evaluation of Carcinogenic Risks to Humans. Lyon, 7–14 June 1994. IARC Monogr Eval Carcinog Risks Hum 61: 1–241.
- Jongsuksuntigul P, Imsomboon T (2003) Opisthorchiasis control in Thailand. Acta Trop 88: 229–232.
- Pungpak S, Bunnag D, Harinasuta T (1983) Clinical and laboratory evaluation of praziquantel in opisthorchiasis. Southeast Asian J Trop Med Public Health 14: 363–366.
- 5. Upatham ES, Viyanant V, Kurathong S, Rojborwonwitaya J, Brockelman WY, et al. (1984) Relationship between prevalence and intensity of *Opisthorchis viverrini* infection, and clinical symptoms and signs in a rural community in north-east Thailand. Bull World Health Organ 62: 451–461.
- Mairiang E, Haswell-Elkins MR, Mairiang P, Sithithaworn P, Elkins DB (1993) Reversal of biliary tract abnormalities associated with *Opisthorchis viverrini* infection following praziquantel treatment. Trans R Soc Trop Med Hyg 87: 194–197.
- Harinasuta C, Harinasuta T (1984) Opisthorchis viverrini: Life cycle, intermediate hosts, transmission to man and geographical distribution in Thailand. Arzneimittelforschung 34: 1164–1167.
- Mairiang E, Elkins DB, Mairiang P, Chaiyakum J, Chamadol N, et al. (1992) Relationship between intensity of *Opisthorchis viverrini* infection and hepatobiliary disease detected by ultrasonography. J Gastroenterol Hepatol 7: 17–21.
- Sithithaworn P, Haswell-Elkins MR, Mairiang P, Satarug S, Mairiang E, et al. (1994) Parasite-associated morbidity: Liver fluke infection and bile duct cancer in northeast Thailand. Int J Parasitol 24: 833–843.
- 10. Vatanasapt V, Sripa B, Sithithawon P, Mairiang P (1999) Liver flukes and liver cancer. Cancer Surveys 33: 313–343.
- 11. Thamavit W, Bhamarapravati N, Sahaphong S, Vajrasthira S, Angsubhakorn S (1978) Effects of dimethylnitrosamine on induction of cholangiocarcinoma in *Opisthorchis viverrini*-infected Syrian golden hamsters. Cancer Res 38: 4634–4639.
- 12. Rim HJ (2005) Clonorchiasis: An update. J Helminthol 79: 269–281.
- Lun ZR, Gasser RB, Lai DH, Li AX, Zhu XQ, et al. (2005) Clonorchiasis: A key foodborne zoonosis in China. Lancet Infect Dis 5: 31–41.
- Sripa B (2003) Pathobiology of opisthorchiasis: An update. Acta Trop 88: 209–220.
- Parkin DM (2006) The global health burden of infection-associated cancers in the year 2002. Int J Cancer 118: 3030–3044.
- Herrera LA, Benitez-Bribiesca L, Mohar A, Ostrosky-Wegman P (2005) Role of infectious diseases in human carcinogenesis. Environ Mol Mutagen 45: 284–303.
- Kuper H, Adami HO, Trichopoulos D (2000) Infections as a major preventable cause of human cancer. J Intern Med 248: 171–183.
- Hou PC, Pang SC (1956) Chorionepithelioma: An analytical study of 28 necropsied cases, with special reference to the possibility of spontaneous retrogression. J Pathol Bacteriol 72: 95–104.
- Vatanasapt V, Parkin DM, Sriamporn S (2000) Epidemiology of liver cancer in Thailand. In: Vatanasapt V, Sripa B, editors. Liver cancer in Thailand: Epidemiology, diagnosis and control. Khon Kaen (Thailand): Siriphan Press. pp. 1–28.
- Sriamporn S, Pisani P, Pipitgool V, Suwanrungruang K, Kamsa-ard S, et al. (2004) Prevalence of *Opisthorchis viverrini* infection and incidence of cholangiocarcinoma in Khon Kaen, Northeast Thailand. Trop Med Int Health 9: 588–594.

- Srivatanakul P, Ohshima H, Khlat M, Parkin M, Sukarayodhin S, et al. (1991) Endogenous nitrosamines and liver fluke as risk factors for cholangiocarcinoma in Thailand. IARC Sci Publ: 88–95.
- 22. Chai JY, Park JH, Han ET, Guk SM, Shin EH, et al. (2005) Mixed infections with *Opisthorchis viverrini* and intestinal flukes in residents of Vientiane Municipality and Saravane Province in Laos. J Helminthol 79: 283–289.
- Rim HJ, Chai JY, Min DY, Cho SY, Eom KS, et al. (2003) Prevalence of intestinal parasite infections on a national scale among primary schoolchildren in Laos. Parasitol Res 91: 267–272.
- 24. Elkins DB, Haswell-Elkins MR, Mairiang E, Mairiang P, Sithithaworn P, et al. (1990) A high frequency of hepatobiliary disease and suspected cholangiocarcinoma associated with heavy *Opisthorchis viverrini* infection in a small community in north-east Thailand. Trans R Soc Trop Med Hyg 84: 715–719.
- Haswell-Elkins MR, Satarug S, Tsuda M, Mairiang E, Esumi H, et al. (1994) Liver fluke infection and cholangiocarcinoma: Model of endogenous nitric oxide and extragastric nitrosation in human carcinogenesis. Mutat Res 305: 241–252.
- 26. Honjo S, Srivatanakul P, Sriplung H, Kikukawa H, Hanai S, et al. (2005) Genetic and environmental determinants of risk for cholangiocarcinoma via *Opisthorchis viverrini* in a densely infested area in Nakhon Phanom, northeast Thailand. Int J Cancer 117: 854–860.
- Vatanasapt V, Uttaravichien T, Mairiang EO, Pairojkul C, Chartbanchachai W, et al. (1990) Cholangiocarcinoma in north-east Thailand. Lancet 335: 116–117.
- Parkin DM, Whelan SL, Ferlay J, Teppo L, Thomas DBE (2002) Cancer incidence in five continents. Volume VIII. Lyon: International Agency for Research on Cancer. pp. 1–781.
- Tabor E (1992) Hepatitis C virus and hepatocellular carcinoma. AIDS Res Hum Retroviruses 8: 793–796.
- Bosch FX, Ribes J, Diaz M, Cleries R (2004) Primary liver cancer: Worldwide incidence and trends. Gastroenterology 127: S5–S16.
- Anderson CD, Pinson CW, Berlin J, Chari RS (2004) Diagnosis and treatment of cholangiocarcinoma. Oncologist 9: 43–57.
- Srivatanakul P, Sriplung H, Deerasamee S (2004) Epidemiology of liver cancer: An overview. Asian Pac J Cancer Prev 5: 118–125.
- Olnes MJ, Erlich R (2004) A review and update on cholangiocarcinoma. Oncology 66: 167–179.
- Vauthey JN, Blumgart LH (1994) Recent advances in the management of cholangiocarcinomas. Semin Liver Dis 14: 109–114.
- van Leeuwen DJ, Reeders JW (1999) Primary sclerosing cholangitis and cholangiocarcinoma as a diagnostic and therapeutic dilemma. Ann Oncol 10 (Suppl 4): 89–93.
- Lim JH (2003) Cholangiocarcinoma: Morphologic classification according to growth pattern and imaging findings. AJR Am J Roentgenol 181: 819–827.
- Lim JH, Park CK (2004) Pathology of cholangiocarcinoma. Abdom Imaging 29: 540–547.
- Bhamarapravati N, Thammavit W, Vajrasthira S (1978) Liver changes in hamsters infected with a liver fluke of man, *Opisthorchis viverrini*. Am J Trop Med Hyg 27: 787–794.
- 39. Wongratanacheewin S, Bunnag D, Vaeusorn N, Sirisinha S (1988) Characterization of humoral immune response in the serum and bile of patients with opisthorchiasis and its application in immunodiagnosis. Am J Trop Med Hyg 38: 356–362.
- Sripa B, Kaewkes S (2000) Localisation of parasite antigens and inflammatory responses in experimental opisthorchiasis. Int J Parasitol 30: 735–740.
- Harinasuta T, Riganti M, Bunnag D (1984) Opisthorchis viverrini infection: Pathogenesis and clinical features. Arzneimittelforschung 34: 1167–1169.
- Thuwajit C, Thuwajit P, Kaewkes S, Sripa B, Uchida K, et al. (2004) Increased cell proliferation of mouse fibroblast NIH-3T3 in vitro induced by excretory/secretory product(s) from *Opisthorchis viverrini*. Parasitology 129: 455–464.
- 43. Thuwajit C, Thuwajit P, Uchida K, Daorueang D, Kaewkes S, et al. (2006) Gene expression profiling defined pathways correlated with fibroblast cell proliferation induced by *Opisthorchis viverrini* excretory/secretory product. World J Gastroenterol 12: 3585–3592.
- 44. Sripa B, Kaewkes S (2000) Relationship between parasite-specific antibody responses and intensity of *Opisthorchis viverrini* infection in hamsters. Parasite Immunol 22: 139–145.
- Flavell DJ, Flavell SU (1986) Opisthorchis viverrini: Pathogenesis of infection in immunodeprived hamsters. Parasite Immunol 8: 455–466.
- 46. Haswell-Elkins MR, Sithithaworn P, Mairiang E, Elkins DB, Wongratanacheewin S, et al. (1991) Immune responsiveness and parasitespecific antibody levels in human hepatobiliary disease associated with *Opisthorchis viverrini* infection. Clin Exp Immunol 84: 213–218.
- 47. Pinlaor S, Hiraku Y, Ma N, Yongvanit P, Semba R, et al. (2004) Mechanism of NO-mediated oxidative and nitrative DNA damage in hamsters infected with *Opisthorchis viverrini*: A model of inflammation-mediated carcinogenesis. Nitric Oxide 11: 175–183.
- Pinlaor S, Yongyanit P, Hiraku Y, Ma N, Semba R, et al. (2003) 8nitroguanine formation in the liver of hamsters infected with *Opisthorchis* viverrini. Biochem Biophys Res Commun 309: 567–571.
- Miwa M, Stuehr DJ, Marletta MA, Wishnok JS, Tannenbaum SR (1987) Nitrosation of amines by stimulated macrophages. Carcinogenesis 8: 955–958.

- 50. Oshima M, Tsuchiya M, Yagasaki M, Orita T, Hasegawa M, et al. (1991) cDNA clones of Japanese hepatitis C virus genomes derived from a single patient show sequence heterogeneity. J Gen Virol 72 (Pt 11): 2805–2809.
- 51. Nguyen T, Brunson D, Crespi CL, Penman BW, Wishnok JS, et al. (1992) DNA damage and mutation in human cells exposed to nitric oxide in vitro. Proc Natl Acad Sci U S A 89: 3030–3034.
- 52. Ohshima H, Sawa T, Akaike T (2006) 8-nitroguanine, a product of nitrative DNA damage caused by reactive nitrogen species: formation, occurrence, and implications in inflammation and carcinogenesis. Antioxid Redox Signal 8: 1033–1045.
- 53. Kawanishi S, Hiraku Y (2006) Oxidative and nitrative DNA damage as biomarker for carcinogenesis with special reference to inflammation. Antioxid Redox Signal 8: 1047–1058.
- 54. Pinlaor S, Ma N, Hiraku Y, Yongvanit P, Semba R, et al. (2004) Repeated infection with *Opisthorchis viverrini* induces accumulation of 8-nitroguanine and 8-oxo-7,8-dihydro-2'-deoxyguanine in the bile duct of hamsters via inducible nitric oxide synthase. Carcinogenesis 25: 1535–1542.
- 55. Pinlaor S, Hiraku Y, Yongvanit P, Tada-Oikawa S, Ma N, et al. (2006) iNOSdependent DNA damage via NF-kappaB expression in hamsters infected with *Opisthorchis viverrini* and its suppression by the antihelminthic drug praziquantel. Int J Cancer 119: 1067–1072.
- 56. Jaiswal M, LaRusso NF, Burgart LJ, Gores GJ (2000) Inflammatory cytokines induce DNA damage and inhibit DNA repair in cholangiocarcinoma cells by a nitric oxide-dependent mechanism. Cancer Res 60: 184–190.
- 57. Jaiswal M, LaRusso NF, Shapiro RA, Billiar TR, Gores GJ (2001) Nitric oxide-mediated inhibition of DNA repair potentiates oxidative DNA damage in cholangiocytes. Gastroenterology 120: 190–199.
- Sirica AE (2005) Cholangiocarcinoma: Molecular targeting strategies for chemoprevention and therapy. Hepatology 41: 5–15.
- Holzinger F, Z'graggen K, Buchler MW (1999) Mechanisms of biliary carcinogenesis: a pathogenetic multi-stage cascade towards cholangiocarcinoma. Ann Oncol 10 Suppl 4: 122–126.
- Kim YI (1984) Liver carcinoma and liver fluke infection. Arzneimittelforschung 34: 1121–1126.

- Migasena P, Reaunsuwan W, Changbumrung S (1980) Nitrates and nitrites in local Thai preserved protein foods. J Med Assoc Thai 63: 500–505.
- 62. Srisraluang T, Boriboon P (1988) Nitrosamines in meat products. J Nutr Assoc Thai 21: 163–185.
- 63. Jinawath N, Chamgramol Y, Furukawa Y, Obama K, Tsunoda T, et al. (2006) Comparison of gene expression profiles between *Opisthorchis viverrini* and non-*Opisthorchis viverrini* associated human intrahepatic cholangiocarcinoma. Hepatology 44: 1025–1038.
- 64. Oshima Y, Kobayashi K, Hidaka C, Izu S, Imada N (1994) Differences in the drug-metabolizing enzyme activities among fish and bivalves living in waters near industrial and non-industrial areas. Bull Environ Contam Toxicol 53: 106–112.
- Srianujata S, Tonbuth S, Bunyaratvej S, Valyasevi A, Promvanit N, et al. (1987) High urinary excretion of nitrate and N-nitrosoproline in opisthorchiasis subjects. IARC Sci Publ: 544–546.
- 66. Srivatanakul P, Ohshima H, Khlat M, Parkin M, Sukaryodhin S, et al. (1991) Opisthorchis viverrini infestation and endogenous nitrosamines as risk factors for cholangiocarcinoma in Thailand. Int J Cancer 48: 821–825.
- 67. Satarug S, Haswell-Elkins MR, Sithithaworn P, Bartsch H, Ohshima H, et al. (1998) Relationships between the synthesis of N-nitrosodimethylamine and immune responses to chronic infection with the carcinogenic parasite, *Opisthorchis viverrini*, in men. Carcinogenesis 19: 485–491.
- Migasena S, Egoramaiphol S, Tungtrongchitr R, Migasena P (1983) Study on serum bile acids in opisthorchiasis in Thailand. J Med Assoc Thai 66: 464–469.
- 69. Yoon JH, Werneburg NW, Higuchi H, Canbay AE, Kaufmann SH, et al. (2002) Bile acids inhibit Mcl-1 protein turnover via an epidermal growth factor receptor/Raf-1-dependent mechanism. Cancer Res 62: 6500–6505.
- Hofman P, Waidner B, Hofman V, Bereswill S, Brest P, et al. (2004) Pathogenesis of *Helicobacter pylori* infection. Helicobacter 9 (Suppl 1): 15–22.
- Matysiak-Budnik T, Megraud F (2006) *Helicobacter pylori* infection and gastric cancer. Eur J Cancer 42: 708–716.
- Despommier DD, Gwadz RW, Hotez PJ, Knirsch CA (2005) Parasitic diseases. New York: Apple Trees Productions. pp. 230–233.

Sign up for e-content alerts

New articles are published regularly at plosmedicine.org. Keep up with the cutting edge of medical research by signing up for E-mail notification each

time new material is posted.